

ULDIS ZARINS

ANATOMY OF FACIAL EXPRESSION



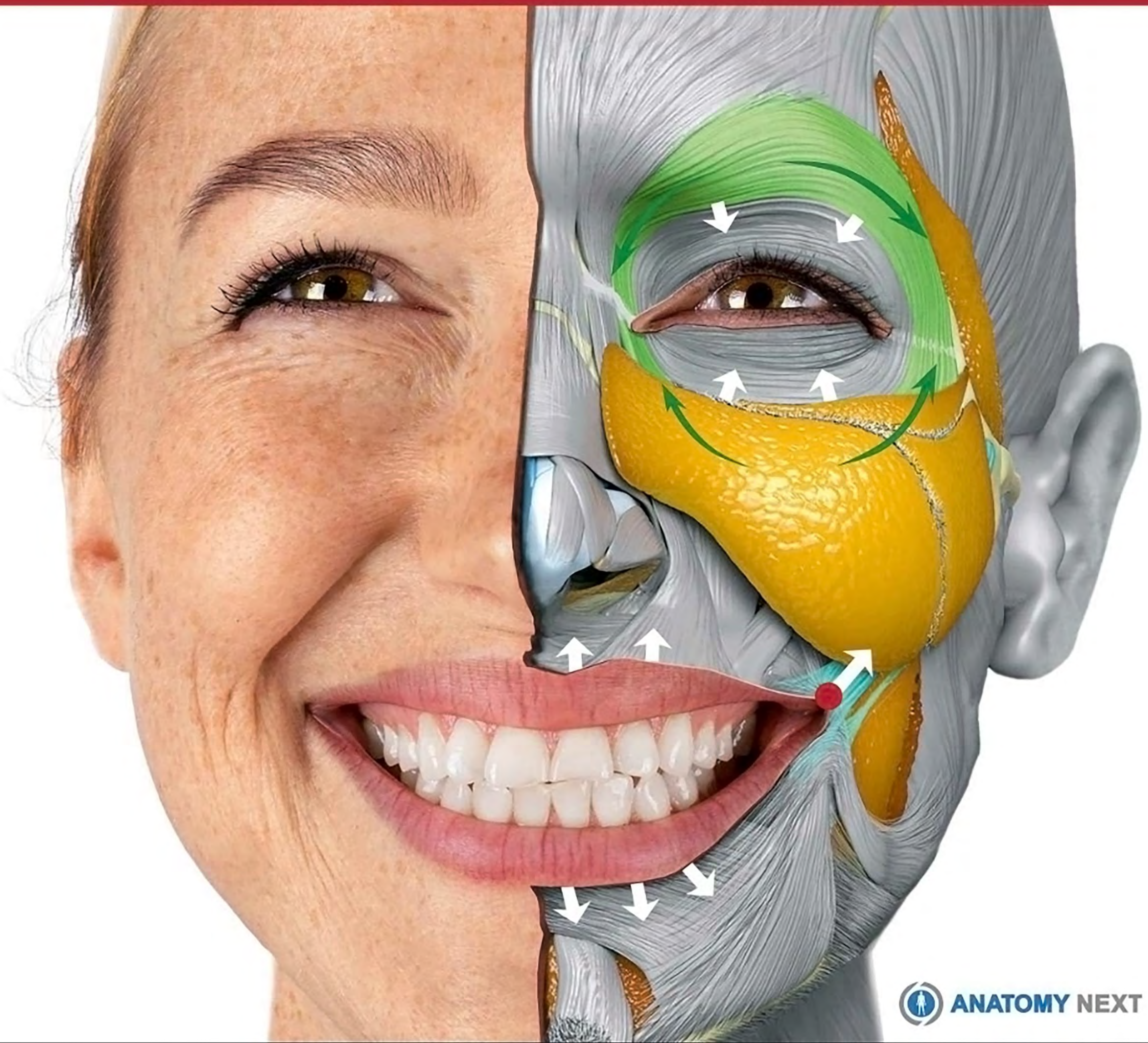

ULDIS ZARINS

ANATOMY OF FACIAL EXPRESSION

Author and Designer: Uldis Zarins
Project Director: Sandis Kondrats
Layout and Graphic Designer: Janis Pauzers
Photography: Uldis Zarins
Editor: Ieva Grinberga
Editor: Dr. Pauls Keire
Proofreading: Monika Hanley
3D Artist: Jon Hanzelka
3D Artist: Kristaps Raits
3D Artist: Arturs Vitols
3D Artist: Leandro Alves dos Santos

Copyright 2017 EXONICUS, INC.

All rights reserved. This book is protected by copyright.
No part of this book may be reproduced in any form or by any means,
including photocopying or utilized by any information storage and retrieval
system without written permission from the copyright owner.

Printed in EU

First Edition, 2017

The publishers have made every effort to trace the copyright holders of
borrowed material. If they have inadvertently overlooked any, they will be
pleased to make the necessary arrangements at the first opportunity.

To purchase additional copies of this book visit anatomy4sculptors.com

Foreword Anatomy of Facial Expression

Whether you are a beginner or a pro, every artist, past, present, and into the future, has and will benefit from anatomical knowledge. This in depth, beautifully designed work by Uldis Zarins epitomizes this type of timeless knowledge and is clearly an essential book on any artist's bookshelf. It continues the tradition of passing on anatomical knowledge, adding to the tradition that we have inherited that goes back as far as ancient Egypt, through the Golden Age of Greece, the Renaissance, and through the centuries thereafter onto us from our teachers and to our students, the new generation of artists.

As with the past work by Uldis, this newest labor of love, Anatomy of Facial Expression, is an epic work never before seen to this degree. The combination of art, science, and technology, makes this body of work possible, through the use of so many new tools available to us. Uldis is at the cutting edge of that technology taking full advantage of its vast applications. In this book lies many of the secrets of how we as humans communicate non-verbally.

Being at the top of the evolutionary ladder means, that with our great brain power, we have also evolved to have the most sophisticated facial muscles on this planet. We need many muscles to create the minute nuances that drive you to ask your best friend "What's wrong, what happened?" In fact, we virtually have to be experts to hide our emotions; having a "poker face" requires practice because our faces are constantly speaking for us. To hide this requires that we work against nature, our nature, human nature. So fellow artists, fellow students, as we should be all of our lives, in this great book not only can you learn to draw or paint the face better, or add to your animation toolbox, you will also certainly be reminded of how wondrous our faces are. The face is, after all, our humanity. As an educator and artist, I only wish I had this when I was a student but will certainly learn from it now. I cannot think of my bookshelf or classroom complete without this work.



By **Rey Bustos**

Assistant Professor at the Art Center College of Design
I also teach at the Los Angeles Academy of Figurative Art
New Masters Academy
and CGMA (Computer Graphics Masters Academy)
and have taught at Disney Feature Animation

TABLE OF CONTENTS

6 | Skeleton

MAJOR BONES OF THE SKULL	8
TOPOGRAPHY OF THE SKULL	12
BONY LANDMARKS OF THE SKULL	16
BROW RIDGE (or supraorbital ridge, superciliary arch)	16
FRONTAL EMINENCE	18
ORBITAL MARGINS	20
TEMPORAL LINE	22
NASAL BONES, NASAL APERTURE AND	
ANTERIOR NASAL SPINE	24
GONIAL ANGLE OF THE MANDIBLE	26
THE SKULL	28
MAIN DIFFERENCES BETWEEN MALE	
AND FEMALE SKULLS	28
AGE-RELATED MORPHOLOGICAL CHANGES	
OF THE SKULL	30
SOME MORPHOLOGICAL TRAITS OF THE SKULL OF	
MAJOR ETHNIC GROUPS OF REGIONAL ANCESTRY	32

34 | Muscles

MUSCLES OF THE HEAD	36
FRONTAL VIEW	36
3/4 FRONTAL VIEW	37
PROFILE VIEW	38
3/4 BACK VIEW	39
BACK VIEW	40
TOP VIEW	41
FRONTAL VIEW	42
3/4 FRONTAL VIEW	43
PROFILE VIEW	44
3/4 BACK VIEW	45
BACK VIEW	46
TOP VIEW	47
MUSCLES OF MASTICATION AND	
FACIAL MUSCLES	48
REGIONS OF THE HEAD	50
MUSCLES OF THE FRONTAL AND PARIETAL REGIONS	52
OCCIPITOFRONTALIS MUSCLE	52
MUSCLES OF THE GLABELLAR REGION	54
ACTION UNIT 4 (Brow Lowerer): CORRUGATOR	
SUPERCILII, PROCERUS, DEPRESSOR	
SUPERCILII	54
FACIAL MUSCLES	56
ACTION UNIT 5 (Upper Lid Raiser):	
LEVATOR PALPEBRAE SUPERIORIS AND	
SUPERIOR TARSAL MUSCLES	56
ORBICULARIS OCULI MUSCLE (O.O.)	58
ACTION UNIT 6 (Upper Lid Raiser):	
CHEEK RAISER AND LID COMPRESSOR	
ORBICULARIS OCULI (orbital part)	59
MUSCLES OF THE ORBITAL REGION	60
ACTION UNIT 7 (Lid Tightener):	
ORBICULARIS OCULI (palpebral part)	60

ACTION UNITS 7E, 6, 43E, and 9:	
ORBICULARIS OCULI, L. L. S. A. N.*	61
EXTRAOCULAR MUSCLES	62
SUPERIOR RECTUS, LATERAL RECTUS,	
MEDIAL RECTUS, INFERIOR RECTUS,	
SUPERIOR OBLIQUE, INFERIOR OBLIQUE,	
AND LEVATOR PALPEBRAE SUPERIORIS	62
ACTION UNIT 61 (Eyes looking left): LATERAL	
RECTUS, MEDIAL RECTUS MUSCLES	64
ACTION UNIT 63 (Eyes Up): SUPERIOR RECTUS,	
INFERIOR OBLIQUE MUSCLES	66
ACTION UNIT 64 (Eyes Down): INFERIOR	
RECTUS, SUPERIOR OBLIQUE MUSCLES	68
COMBINED MUSCLE ACTIONS OF THE ORBITAL	
REGION	70
ACTION UNIT 64 (Eyes Down) AND	
COMBINATION AU64+2	70
MUSCLES OF THE ORBITAL REGION	71
ACTION UNIT 43 (Eyes Closed): LEVATOR	
PALPEBRAE SUPERIORIS ORBICULARIS OCULI	
(palpebral part) MUSCLES	71
COMBINED EXTRAOCULAR MUSCLE	
MOVEMENTS	72
ACTION UNITS 64, 62 (Eyes turned down	
and to the right side): INFERIOR RECTUS	
(right eye), SUPERIOR OBLIQUE (left eye)	72
ACTION UNIT M68 (Eyes turned upward to	
the right side): SUPERIOR RECTUS	
(right eye), INFERIOR OBLIQUE (left eye)	73
MUSCLES OF THE NASAL AND	
MIDFACIAL REGION	74
PROCERUS, L.L.S.A.N.*, NASALIS (transverse	
portion), NASALIS (alar portion), DEPRESSOR SEPTI	
NASI, COMPRESSOR NARIUM MINOR,	
DILATOR NARIS ANTERIOR	74
ORIGINS OF MUSCLES L.L.S.A.N.*, NASALIS	
(transverse portion), NASALIS (alar portion),	
DEPRESSOR SEPTI NASI, COMPRESSOR	
NARIUM MINOR, DILATOR NARIS ANTERIOR	75
LEVATOR LABII SUPERIORIS ALAEQUE NASI (L.L.S.A.N.)	76
NASAL DILATOR MUSCLES	78
ACTION UNITS 38 (Nostril Dilator) DILATOR NARIS	
ANTERIOR, NASALIS (alar portion), DEPRESSOR	
SEPTI NASI	78
NASAL COMPRESSOR MUSCLES	80
ACTION UNITS 39 (Nostril Compressor):	
NASALIS (transverse part), COMPRESSOR	
NARIUM MINOR	80
MUSCLES OF THE ORAL REGION	82
ORBICULARIS ORIS, L.L.S.A.N.*, LEVATOR LABII	
SUPERIORIS, ZYGOMATICUS MINOR,	
ZYGOMATICUS MAJOR, LEVATOR ANGULI ORIS,	
BUCCINATOR, RISORII, DEPRESSOR ANGULI	
ORIS, DEPRESSOR LABII INFERIORIS, MENTALIS	82
MUSCLES OF THE ORAL GROUP	84
ORBICULARIS ORIS, BUCCINATOR AND MENTALIS	
MUSCLES	84

ORBICULARIS ORIS	86
ACTION UNIT 18 (Lip Pucker): ORBICULARIS ORIS AND MENTALIS MUSCLES	87
ACTION UNIT 23 (Lip Tightener): ORBICULARIS ORIS AND MENTALIS MUSCLES	88
ACTION UNIT 22 (Lip Funneler), 25 (Lips Part), 9 (Nose Wrinkler): ORBICULARIS ORIS AND L.L.S.A.N MUSCLES	90
MIXED ACTION UNITS 22 (Lip Funneler) AND 23 (Lip Tightener): ORBICULARIS ORIS MUSCLES	92
MIXED ACTION UNITS 18 (Lip Pucker) AND 25 (Lips Part): DEPRESSOR LABII INFERIORIS ORBICULARIS ORIS MUSCLES	93
ACTION UNIT 14 (Dimpler): BUCCINATOR MUSCLE	94
ACTION UNIT 33 (Cheek blow)	96
MENTALIS	98
ACTION UNIT 17 (Chin raiser): MENTALIS MUSCLE	99
DEPRESSOR ANGULI ORIS	100
ACTION UNIT 15 (Lip corner depressor) AND ACTION UNIT 17 (Chin raiser): DEPRESSOR ANGULI ORIS, PLATYSMA AND MENTALIS MUSCLES	101
ZYGOMATICUS MAJOR	102
ACTION UNIT 12: ZYGOMATICUS MAJOR	103
ZYGOMATIC MINOR	104
ACTION UNIT 11 (Nasolabial Deepener): ZYGOMATIC MINOR	105
DEPRESSOR LABII INFERIORIS	106
ACTION UNITS 16 (Lower Lip Depressor), 25 (Lips Part): DEPRESSOR LABII INFERIORIS	107
LEVATOR ANGULI ORIS	108
ACTION UNITS 13 (Sharp Lip Puller): LEVATOR ANGULI ORIS	109
LEVATOR LABII SUPERIORIS	110
ACTION UNITS 10 (Upper Lip Raiser): LEVATOR LABII SUPERIORIS	111
RISORIIUS	112
ACTION UNITS 20 (Lip Stretcher): RISORIIUS, PLATYSMA	113
MUSCLES OF THE NECK	114
PLATYSMA	114
ACTION UNITS 20 (Lip Stretcher), 25 (Lips Part): RISORIIUS, PLATYSMA	115
PRIMARY MUSCLES OF MASTICATION	116
MASSETER, TEMPORALIS, MEDIAL PTERYGOID, LATERAL PTERYGOID	116
ORIGINS AND INSERTIONS	117
TEMPORALIS	118
MASSETER	120
ACTION UNITS 31 (Jaw Clencher): MASSETER	121
MEDIAL PTERYGOID	122
LATERAL PTERYGOID	124

126 Ligaments and Fats

SOFT TISSUES OF THE FACE	128
MAJOR SUBCUTANEOUS FAT	
COMPARTMENTS OF THE FACE	129
DEEP FAT COMPARTMENTS OF THE FACE	130
CONNECTIVE TISSUES OF THE FACE	132

134 FACIAL EXPRESSIONS

SMILE: ACTION UNITS 6+12+25 ZYGOMATICUS MAJOR, ORBICULARIS OCULI (orbital portion), DEPRESSOR LABII INFERIORIS, ORBICULARIS ORIS	136
SMILE	138
RAGE: ACTION UNITS 9+6+4+25+26	
CONTRACTED: LEVATOR LABII SUPERIORIS ALAEQUE NASI, CORRUGATOR SUPERCILII, PROCERUS, DEPRESSOR SUPERCILII, ORBICULARIS OCULI (ORBITAL PORTION), DEPRESSOR LABII INFERIORIS, LATERAL PTERYGOID; RELAXED: TEMPORALIS, MASSETER, MEDIAL PTERYGOID MUSCLES AND ORBICULARIS ORIS	146
RAGE	148
SURPRISE: ACTION UNITS 1+2+5+25+26	
CONTRACTED: FRONTALIS, DEPRESSOR LABII INFERIORIS; DEEP MUSCLES: LEVATOR PALPEBRAE SUPERIORIS, SUPERIOR TARSAL AND LATERAL PTERYGOID MUSCLES RELAXED: TEMPORALIS, MASSETER, MEDIAL PTERYGOID AND ORBICULARIS ORIS MUSCLES	154
SURPRISE	156
FEAR: ACTION UNITS 1+5+11+20+25+26	
CONTRACTED: FRONTALIS, CORRUGATOR SUPERCILII, ZYGOMATIC MINOR, DEPRESSOR LABII INFERIORIS, RISORIIUS, PLATYSMA; DEEP MUSCLES: LEVATOR PALPEBRAE SUPERIORIS, SUPERIOR TARSAL AND LATERAL PTERYGOID MUSCLES. RELAXED: TEMPORALIS, MASSETER, MEDIAL PTERYGOID AND ORBICULARIS ORIS MUSCLES	162
FEAR	164
DISGUST: ACTION UNITS 4+6+9+11+15+17	
CORRUGATOR SUPERCILII, PROCERUS, DEPRESSOR SUPERCILII, ZYGOMATIC MINOR, LEVATOR LABII SUPERIORIS ALAEQUE NASI, ORBICULARIS OCULI (orbital portion), DEPRESSOR ANGULI ORIS AND MENTALIS MUSCLES	170
DISGUST	172
SADNESS: ACTION UNITS 1+4+15:	
FRONTALIS, CORRUGATOR SUPERCILII, DEPRESSOR SUPERCILII, AND DEPRESSOR ANGULI ORIS MUSCLES	178
CONTEMPT: ACTION UNITS 6+12+14	
BUCCINATOR, ZYGOMATICUS MAJOR, ORBICULARIS OCULI (orbital portion)	186
ANGER: ACTION UNITS 4+5+23+38	
CORRUGATOR SUPERCILII, PROCERUS, DEPRESSOR SUPERCILII, LEVATOR PALPEBRAE SUPERIORIS, SUPERIOR TARSAL, NASALIS (alar portion), ORBICULARIS ORIS, MENTALIS, DILATOR NARIS ANTERIOR, AND DEPRESSOR SEPTI NASI MUSCLES	194
ANGER	196

202 FACS List of Action Units

FACS	204
EYE MOVEMENT CODES	212





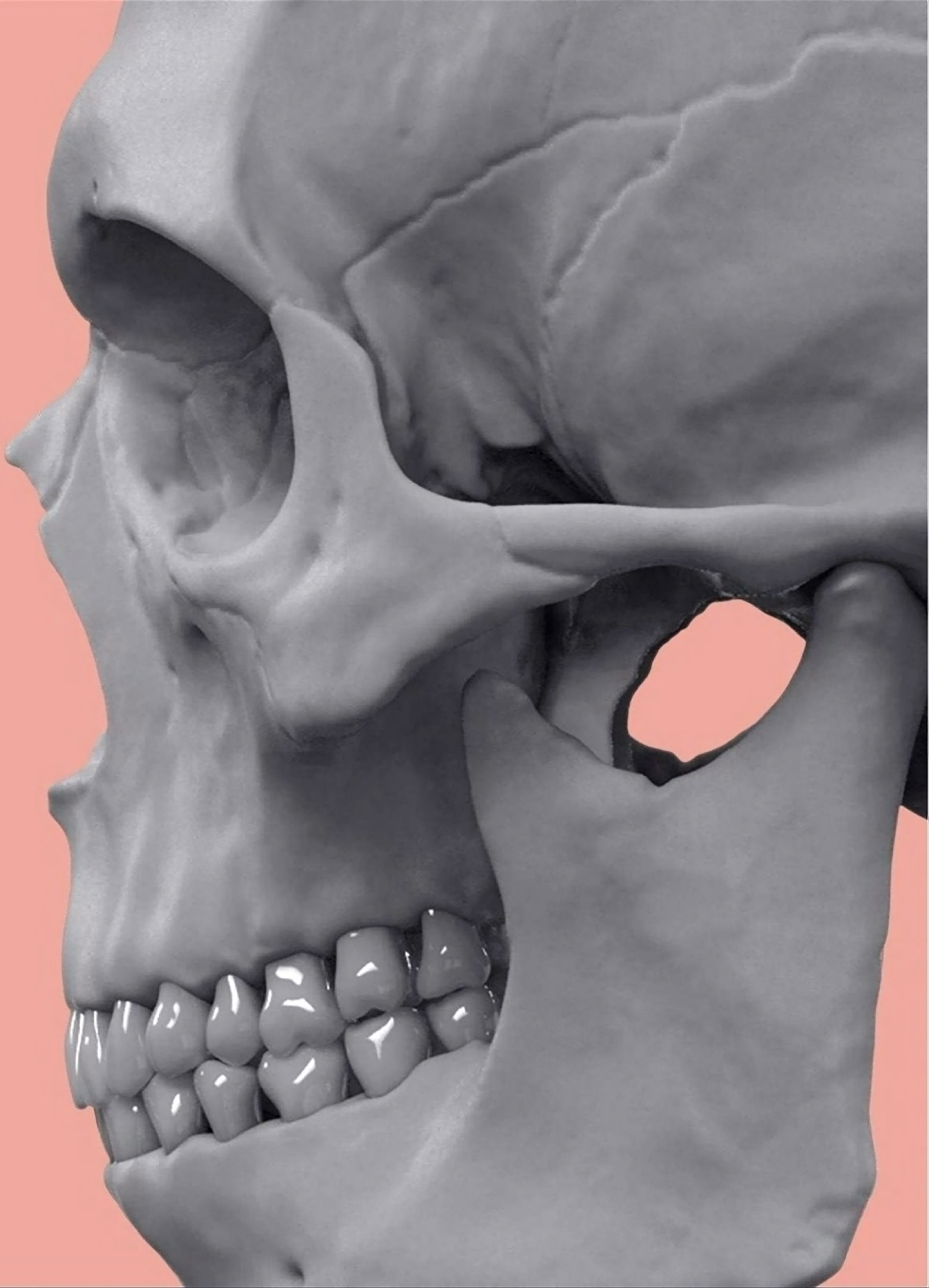

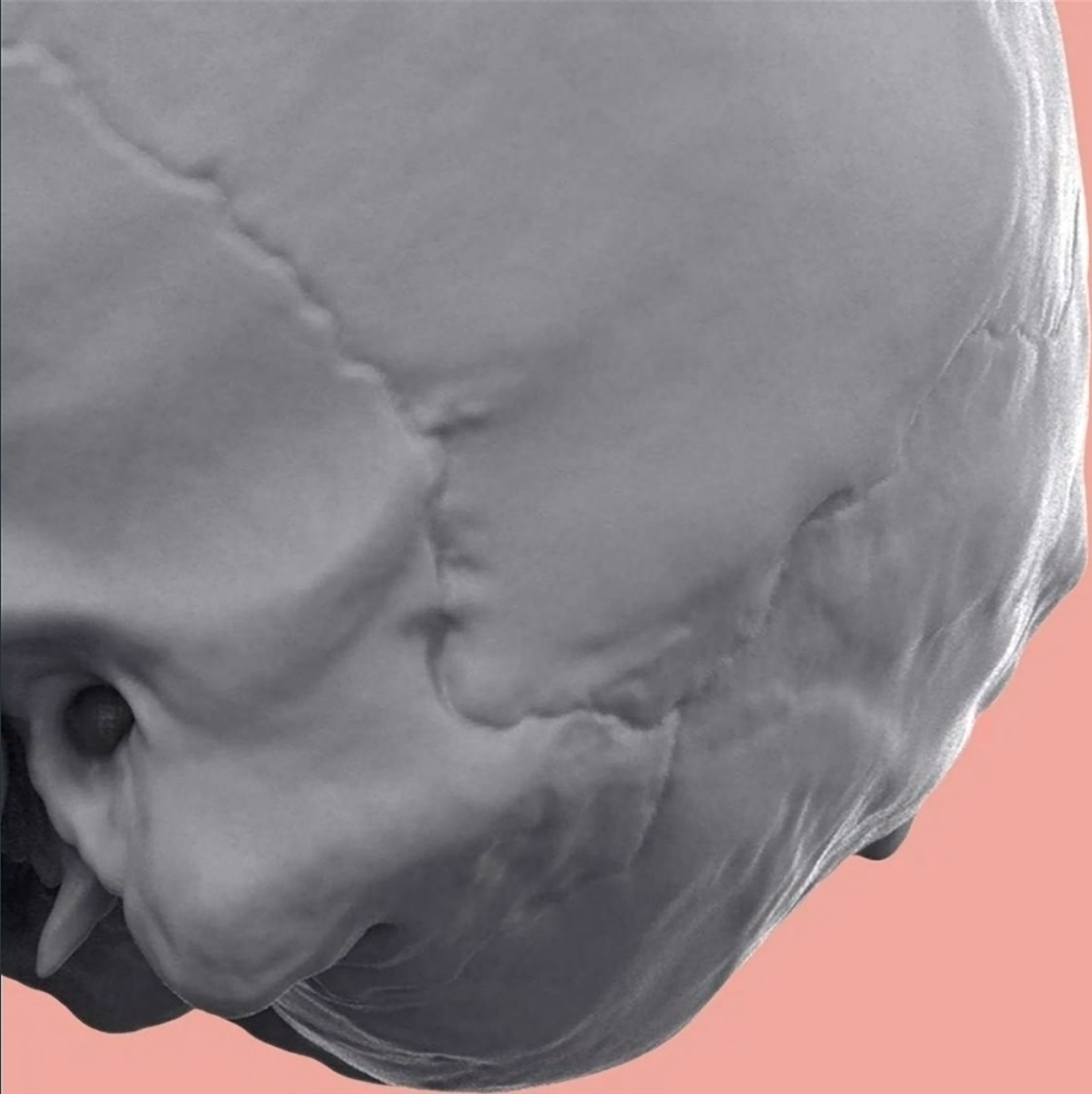

SKELETON

MAJOR BONES OF THE SKULL



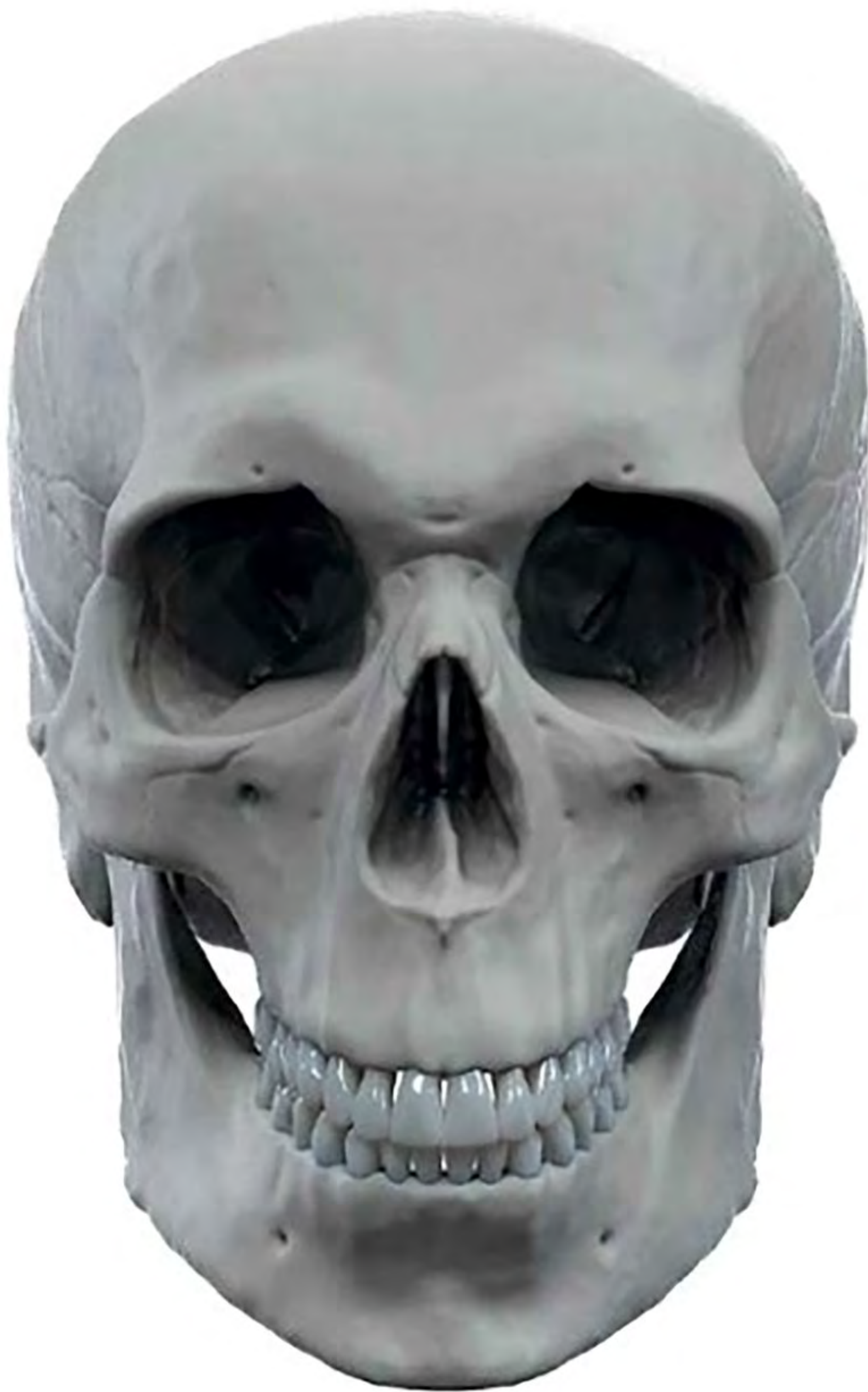

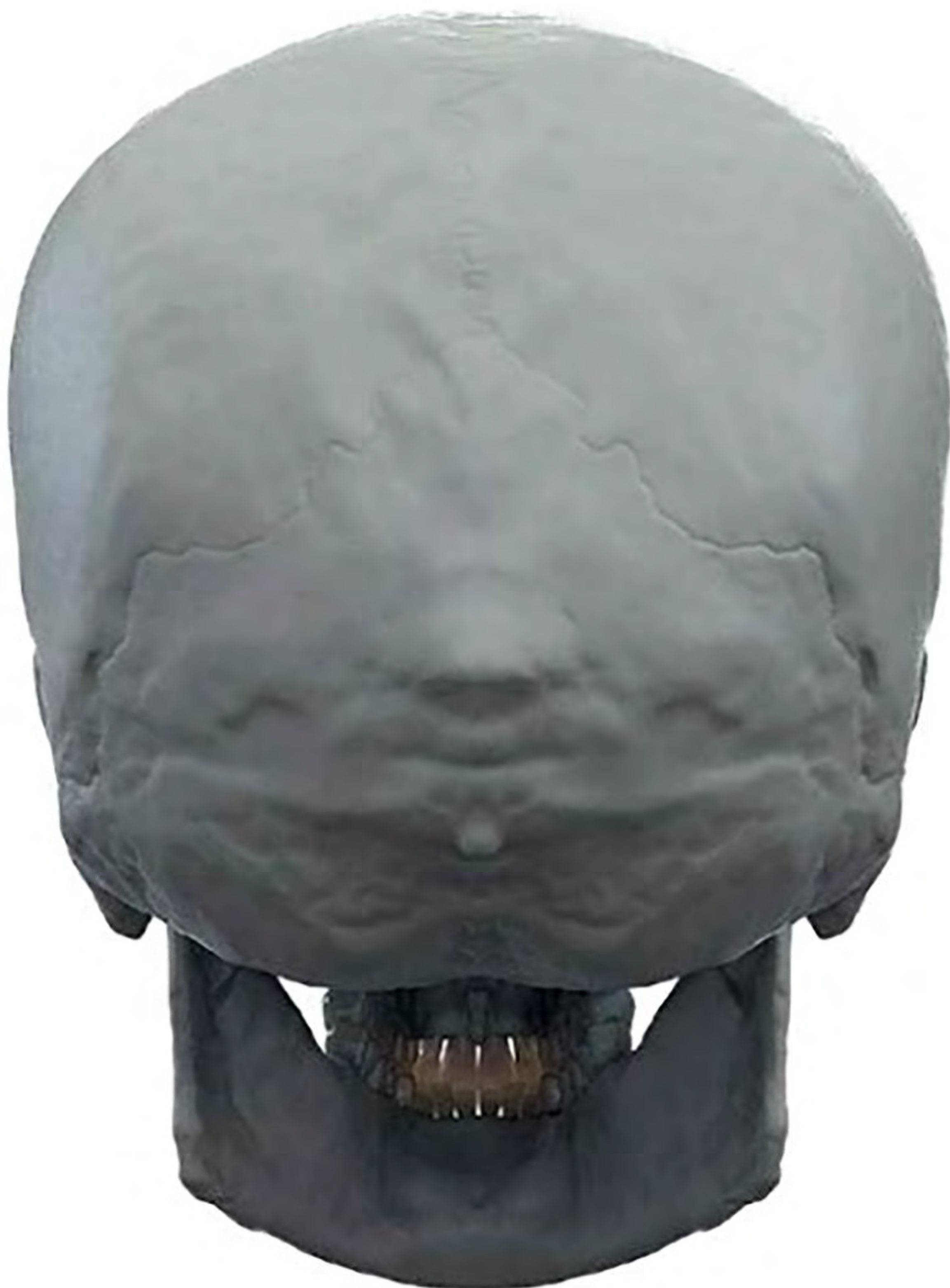

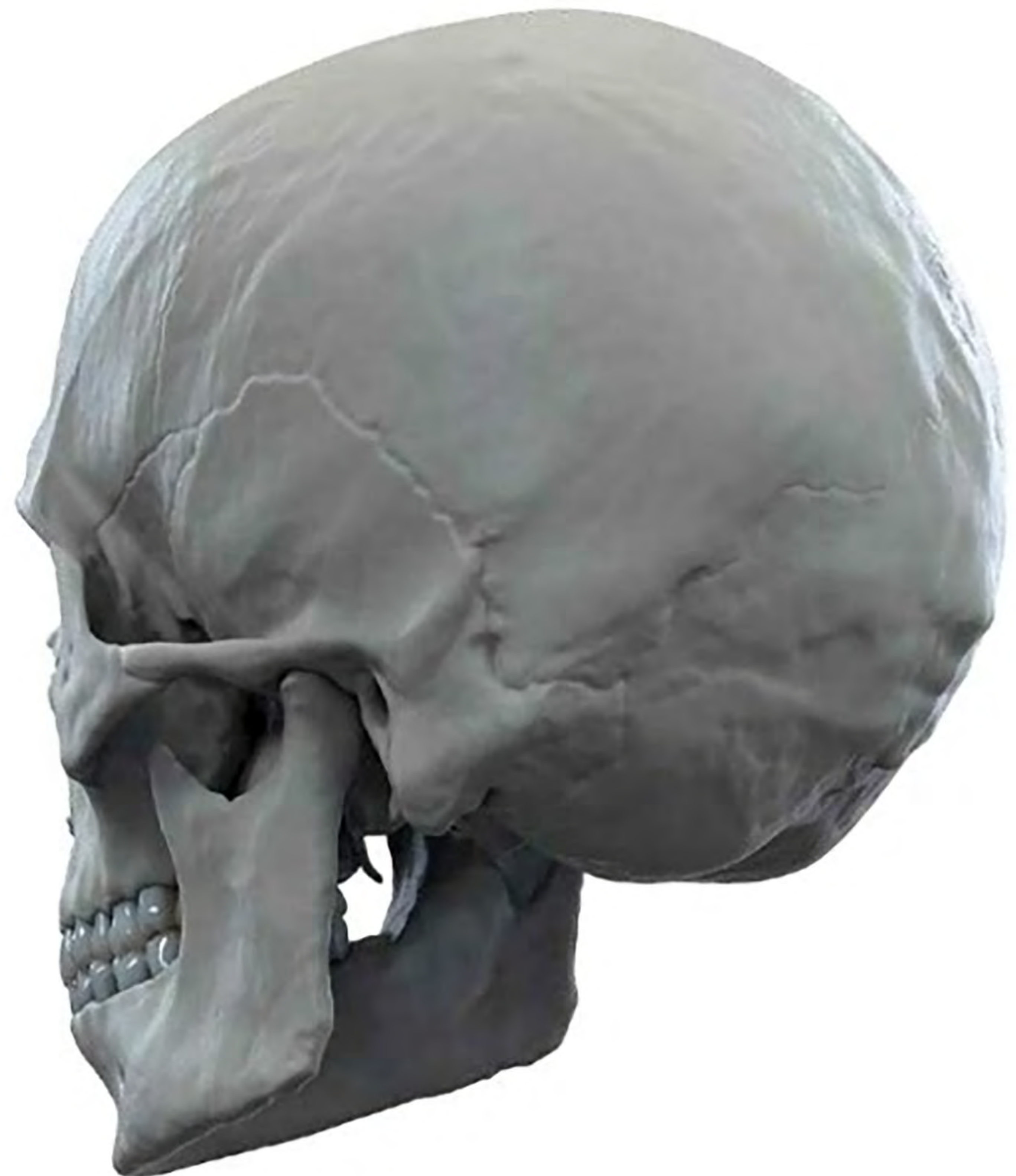

MAJOR BONES OF THE SKULL



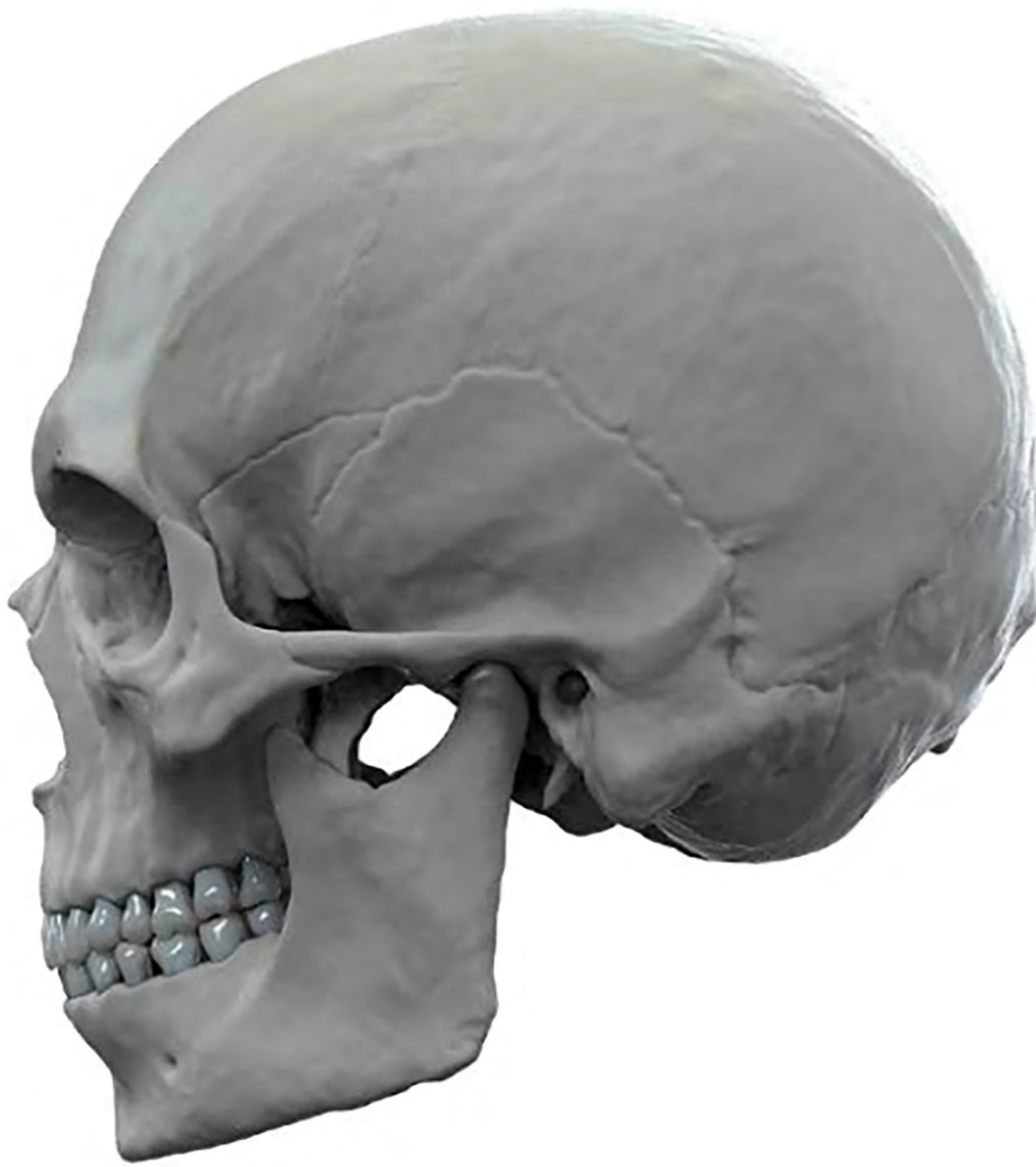

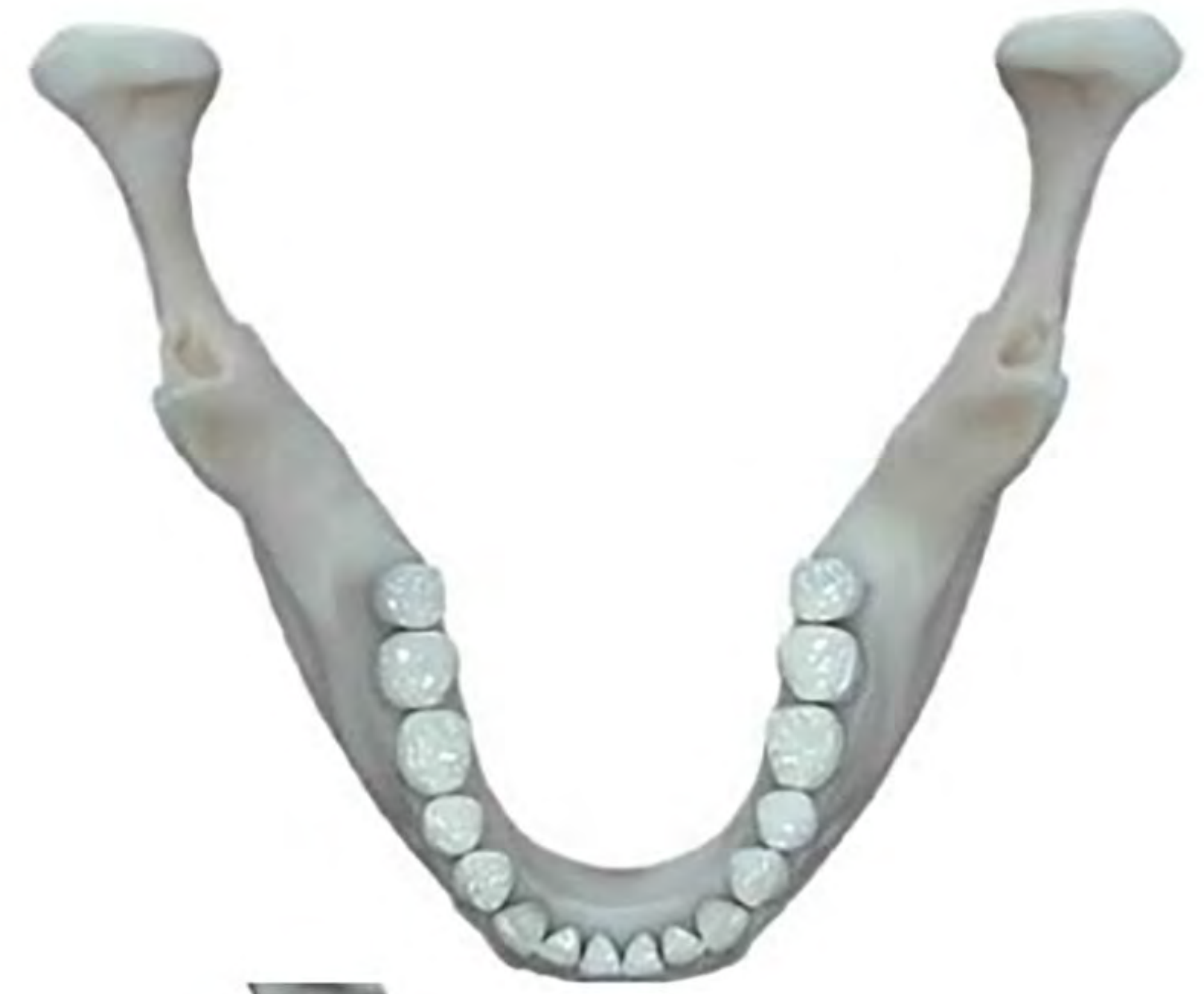

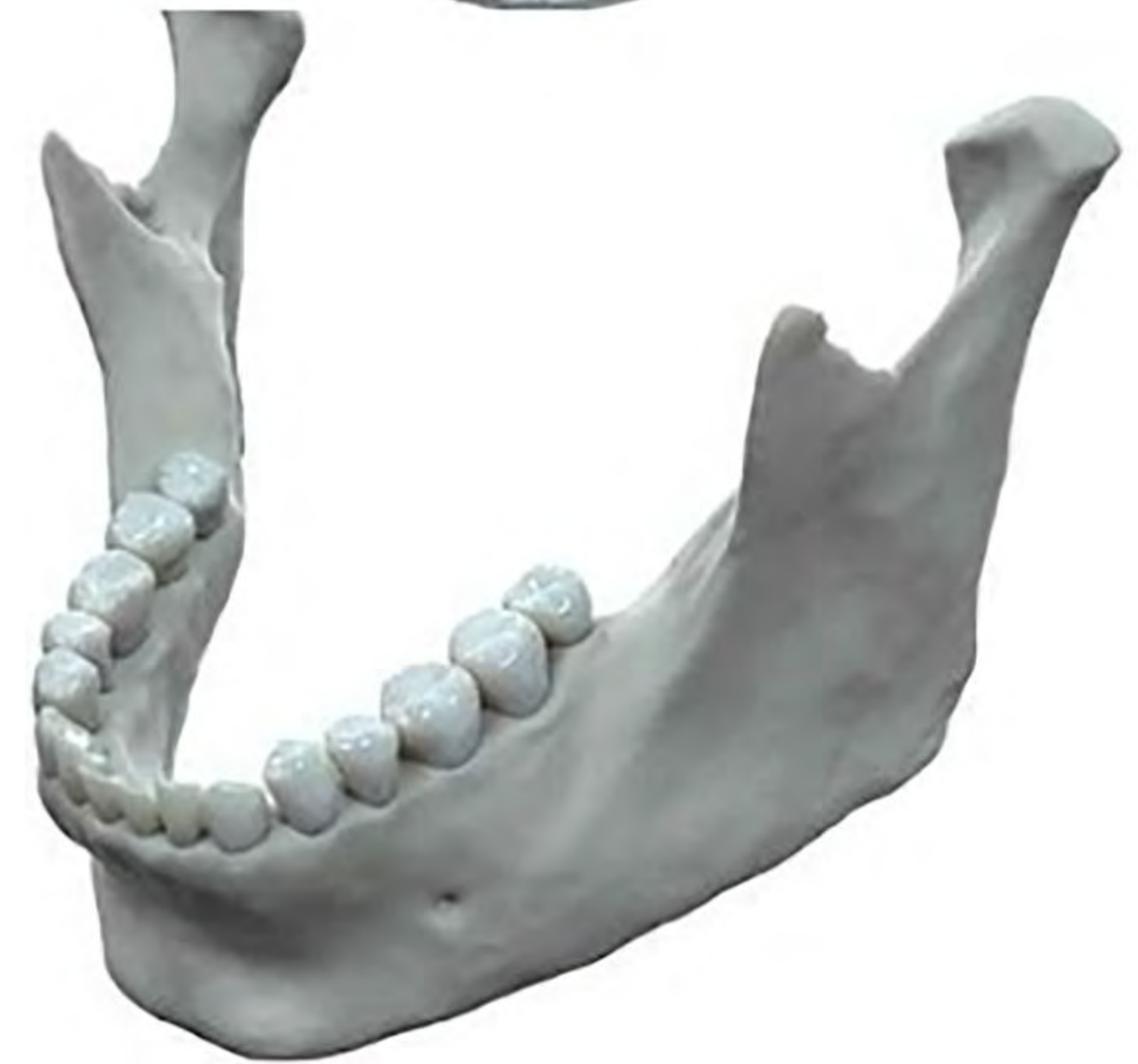

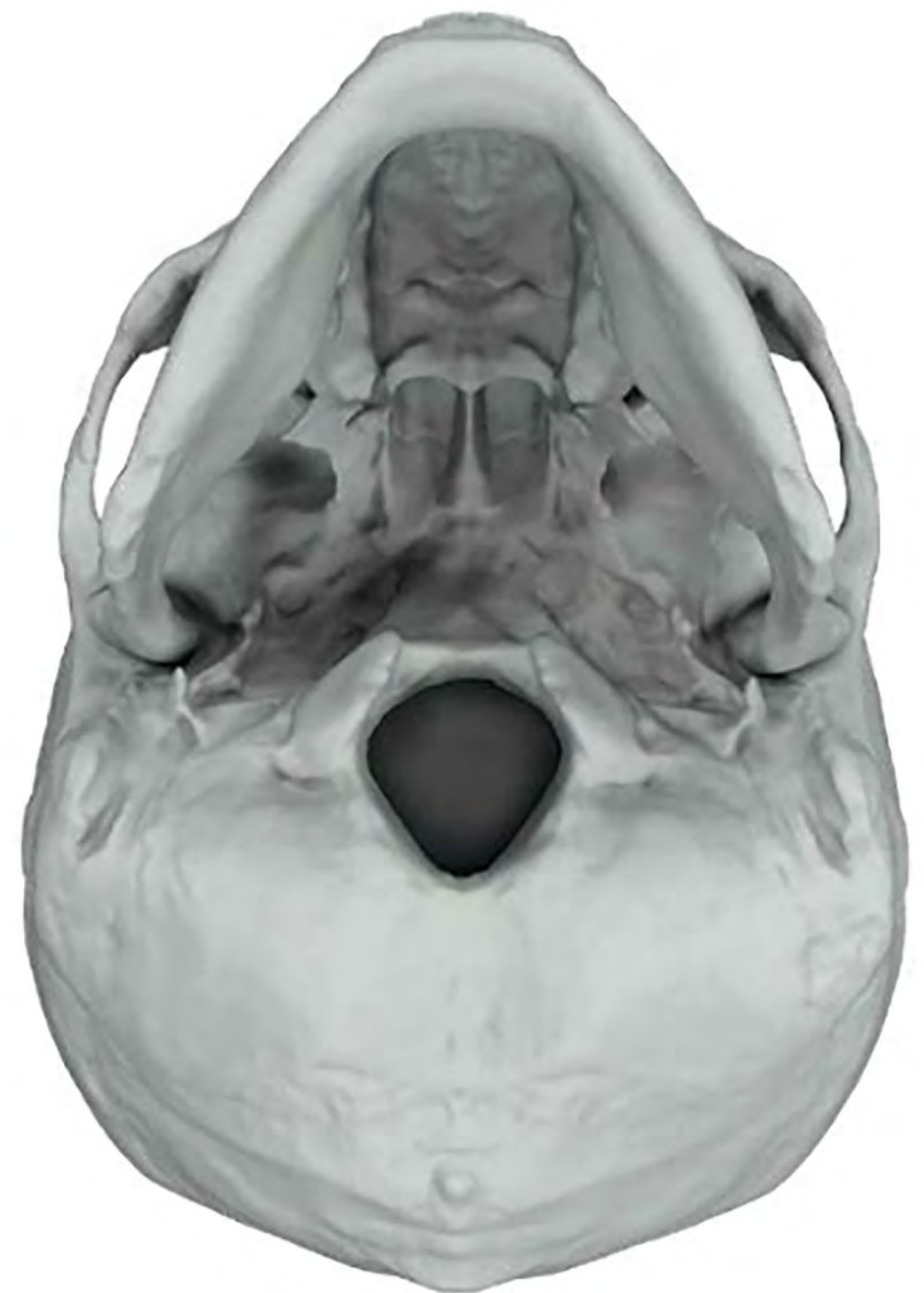

MAJOR BONES OF THE SKULL



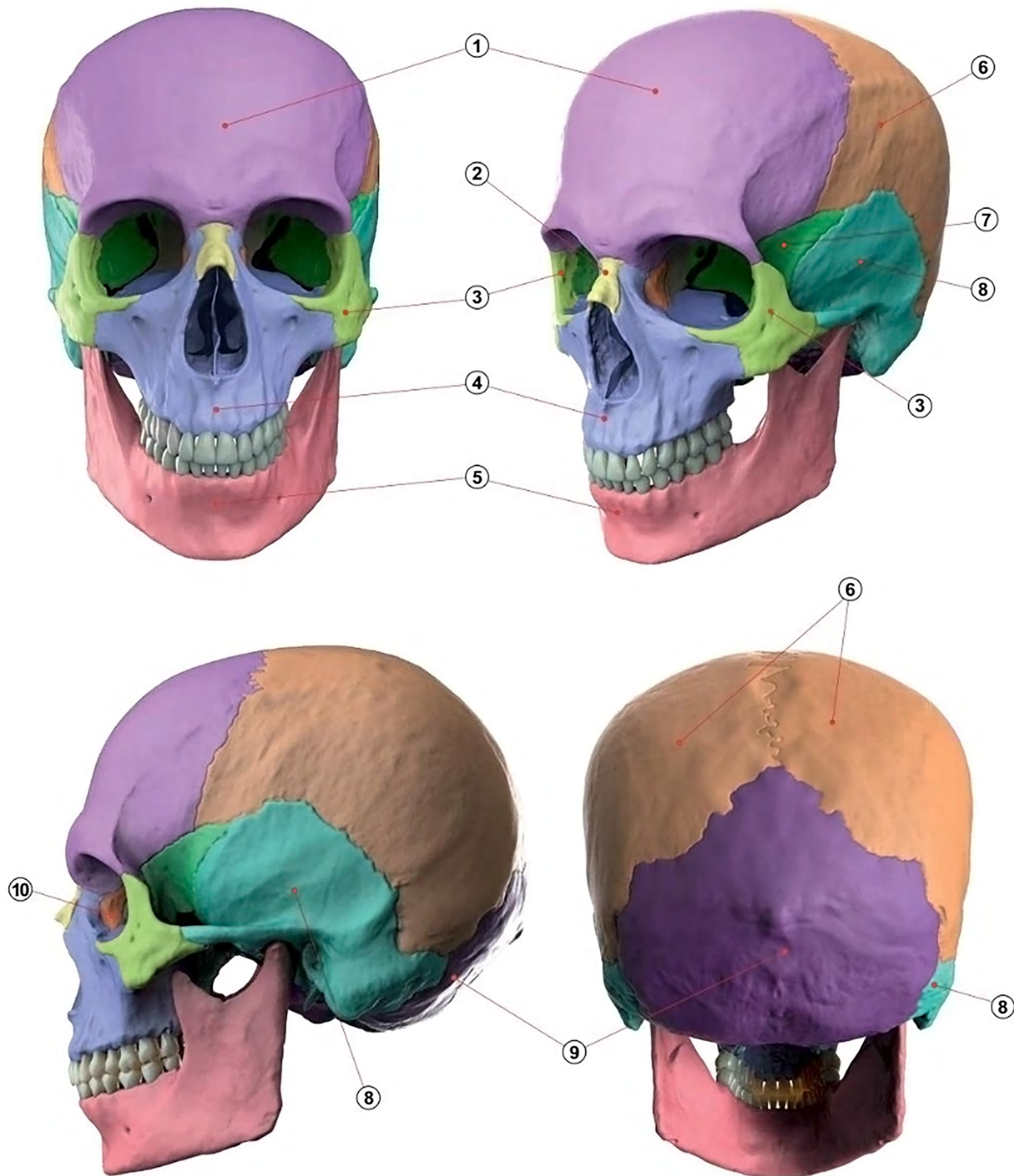

MAJOR BONES OF THE SKULL



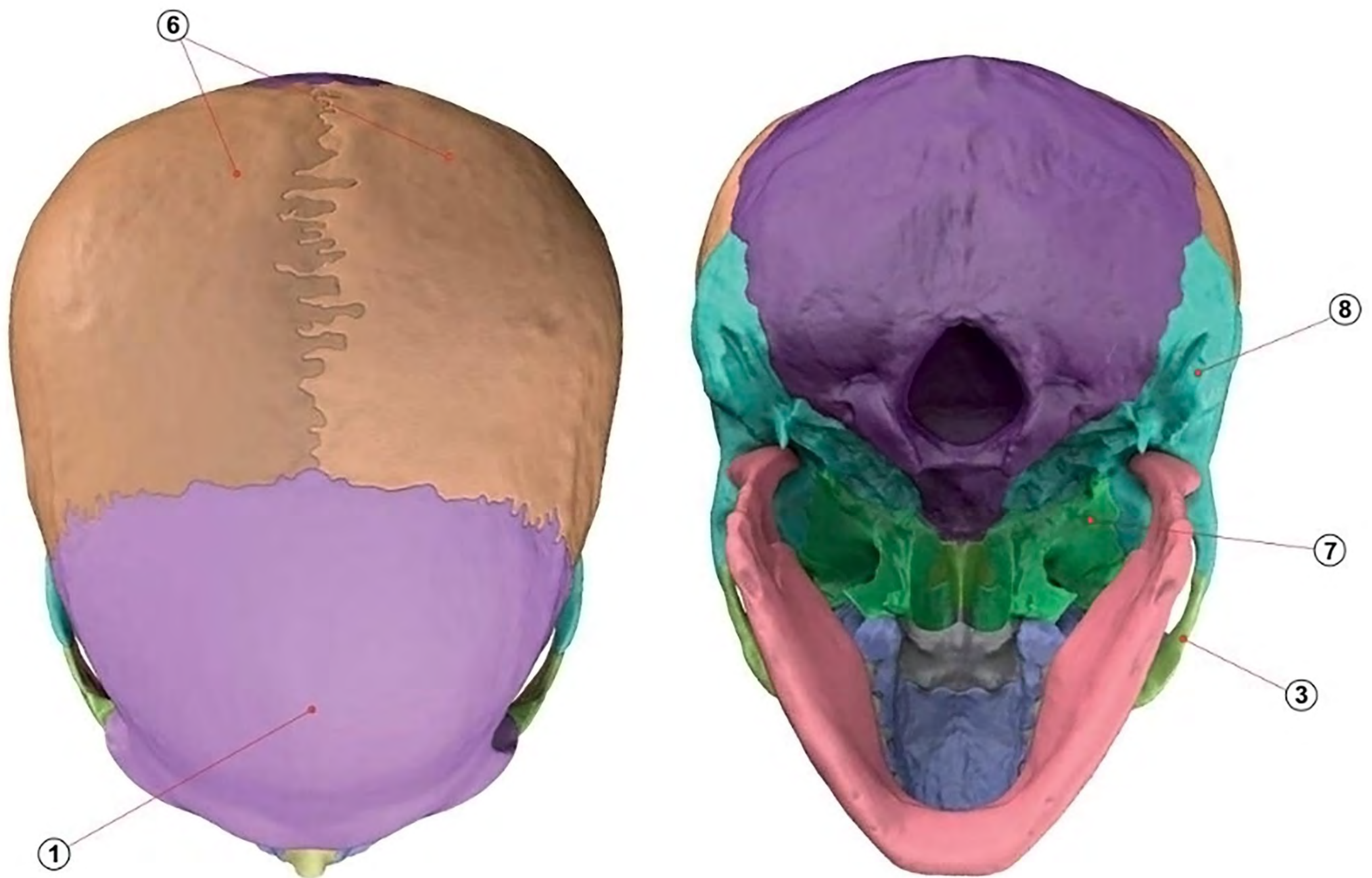

① FRONTAL BONE

② NASAL BONE

③ ZYGOMATIC BONE

④ MAXILLA

⑤ MANDIBLE

⑥ PARIETAL BONE

⑦ SPHENOID BONE

⑧ TEMPORAL BONE

⑨ OCCIPITAL BONE

⑩ LACRIMAL BONE

TOPOGRAPHY OF THE SKULL



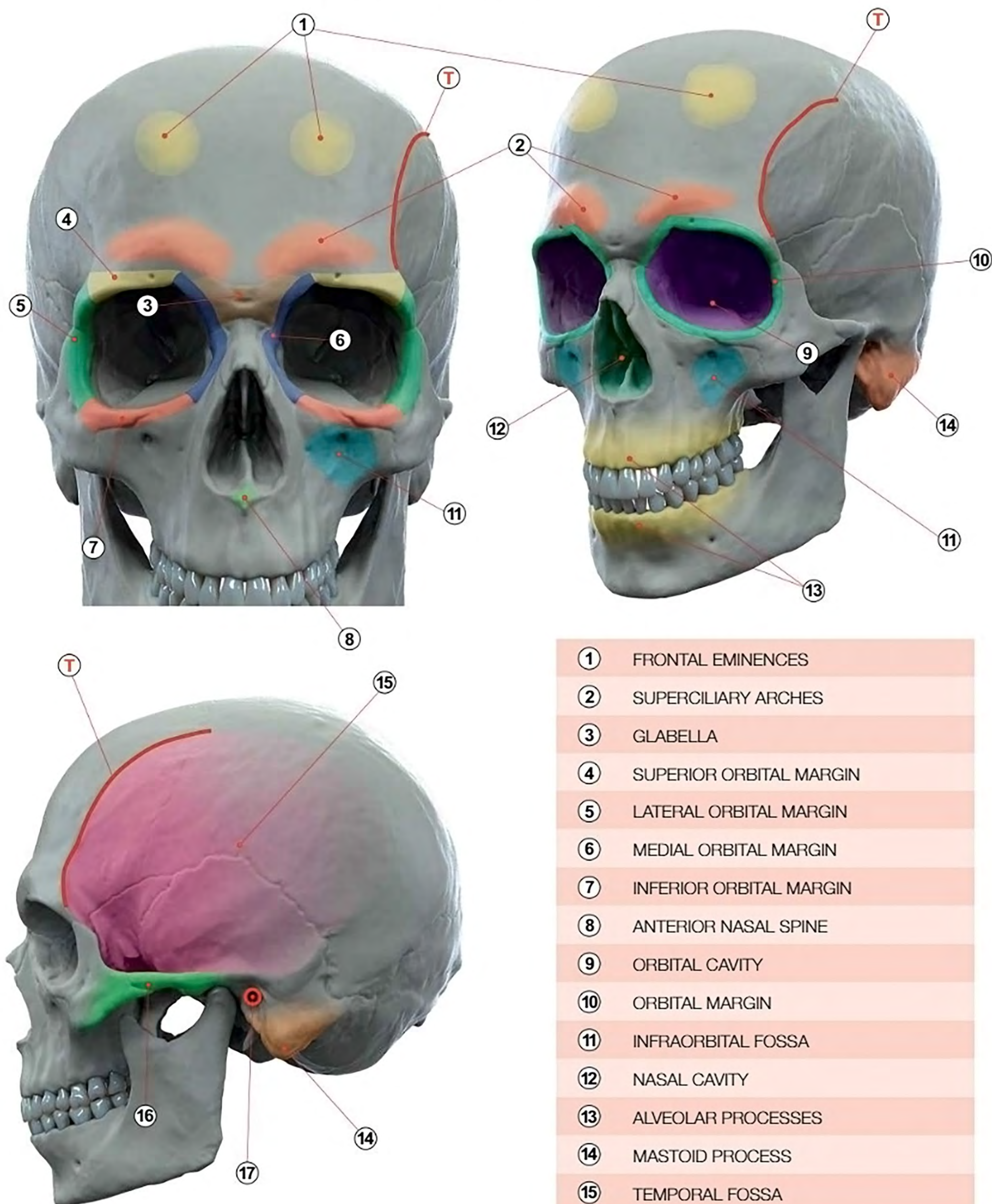

- | | |
|---|-------------------------|
| ① | FRONTAL EMINENCES |
| ② | SUPERCILIARY ARCHES |
| ③ | GLABELLA |
| ④ | SUPERIOR ORBITAL MARGIN |
| ⑤ | LATERAL ORBITAL MARGIN |
| ⑥ | MEDIAL ORBITAL MARGIN |
| ⑦ | INFERIOR ORBITAL MARGIN |
| ⑧ | ANTERIOR NASAL SPINE |
| ⑨ | ORBITAL CAVITY |
| ⑩ | ORBITAL MARGIN |
| ⑪ | INFRAORBITAL FOSSA |
| ⑫ | NASAL CAVITY |
| ⑬ | ALVEOLAR PROCESSES |
| ⑭ | MASTOID PROCESS |
| ⑮ | TEMPORAL FOSSA |

TOPOGRAPHY OF THE SKULL



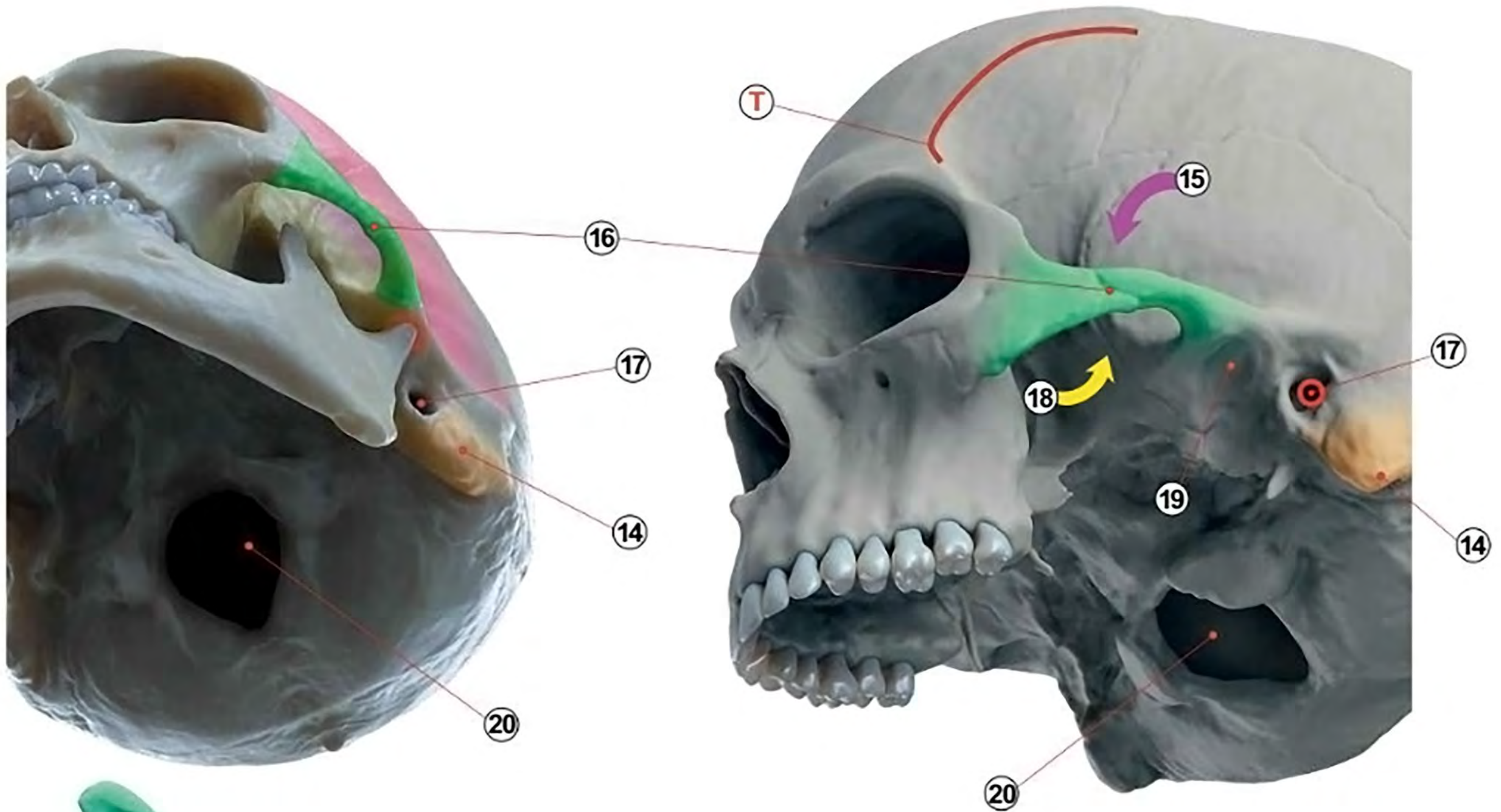

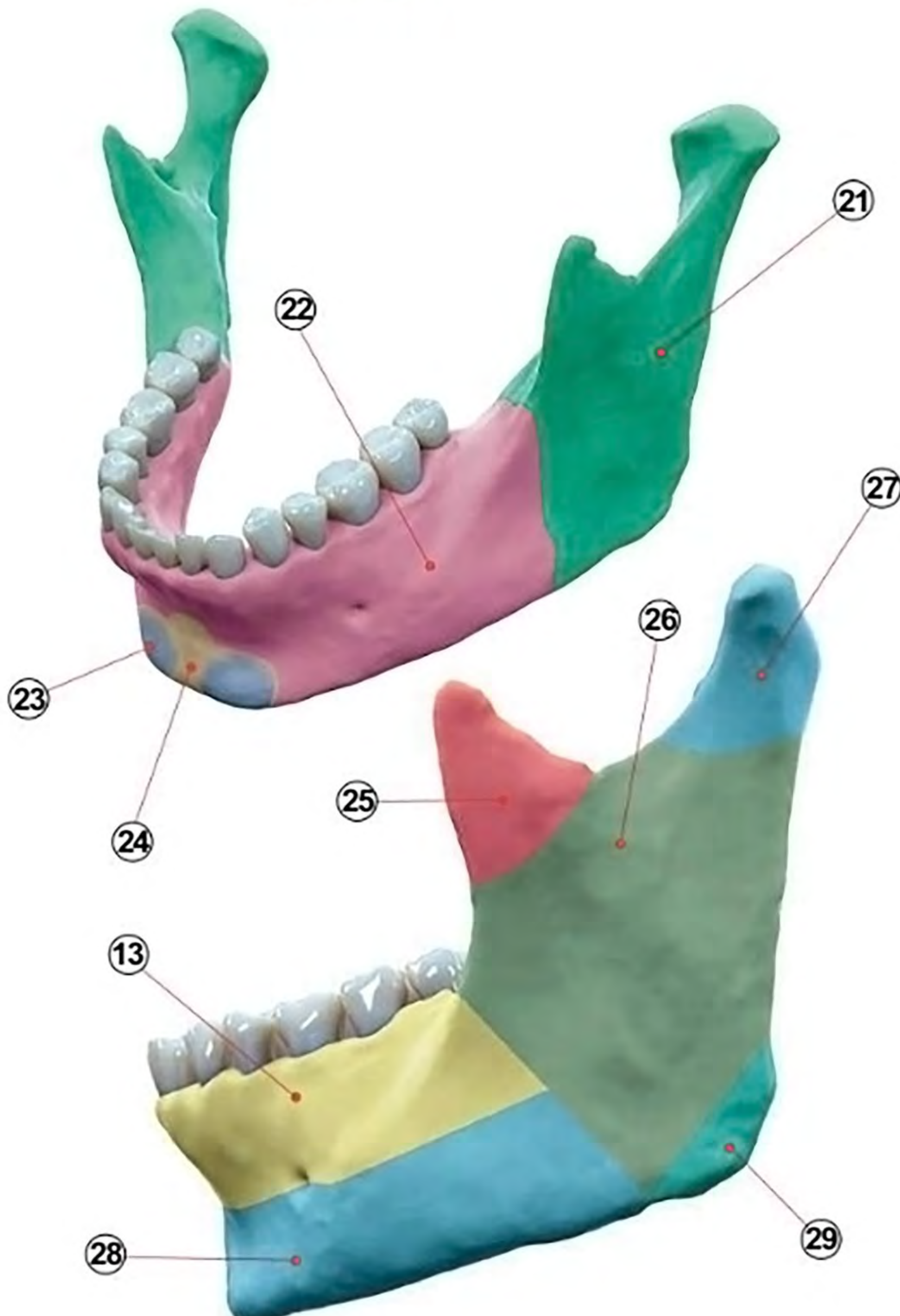

- | | |
|----|----------------------------------|
| ①⑥ | ZYGOMATIC ARCH |
| ①⑦ | EAR APERTURE |
| ①⑧ | INFRATEMPORAL FOSSA |
| ①⑨ | MANDIBULAR FOSSA |
| ②⑩ | FORAMEN MAGNUM |
| ②① | RAMUS OF THE MANDIBLE |
| ②② | BODY OF THE MANDIBLE |
| ②③ | MENTAL TUBERCLE |
| ②④ | MENTAL PROTUBERANCE |
| ②⑤ | CORONOID PROCESS |
| ②⑥ | MANDIBULAR NOTCH |
| ②⑦ | CONDYLAR PROCESS OF THE MANDIBLE |
| ②⑧ | BASE OF THE MANDIBLE |
| ②⑨ | ANGLE OF THE MANDIBLE |
| T | TEMPORAL LINE |

TOPOGRAPHY OF THE SKULL

- ① INCISIVE FOSSA (maxilla)
- ② CANINE EMINENCE (maxilla)
- ③ CANINE FOSSA (maxilla)
- ④ ANTERIOR BORDER OF THE RAMUS
- ⑤ OBLIQUE LINE OF THE MANDIBLE
- ⑥ FRONTAL PROCESS (maxilla)
- ⑦ ZYGOMATIC PROCESS (frontal)
- ⑧ FRONTAL PROCESS (zygomatic)
- ⑨ BODY (zygomatic bone)
- ⑩ MAXILLARY BORDER (zygomatic)
- ⑪ TEMPORAL PROCESS (zygomatic)
- ⑫ ZYGOMATIC PROCESS (temporal)



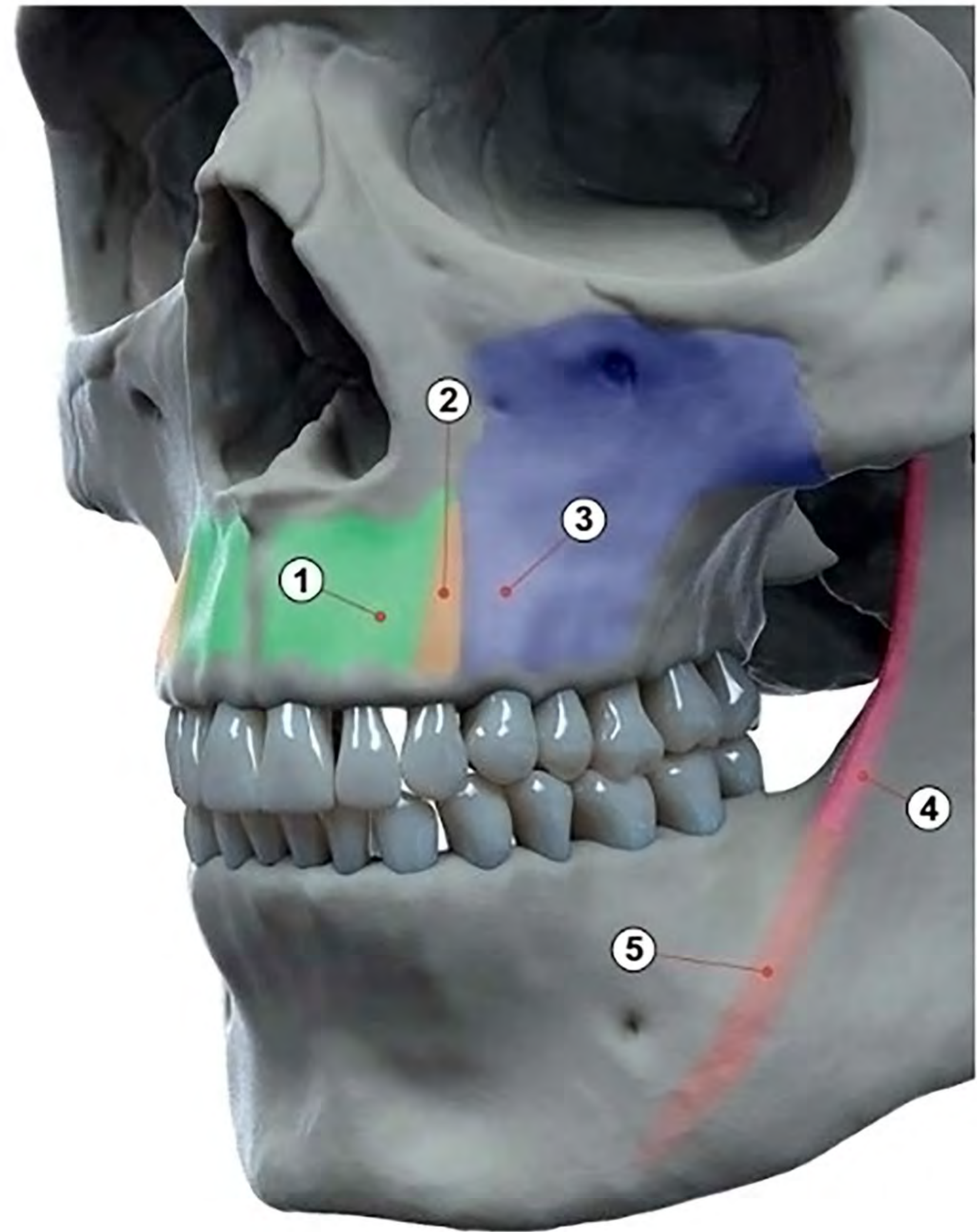

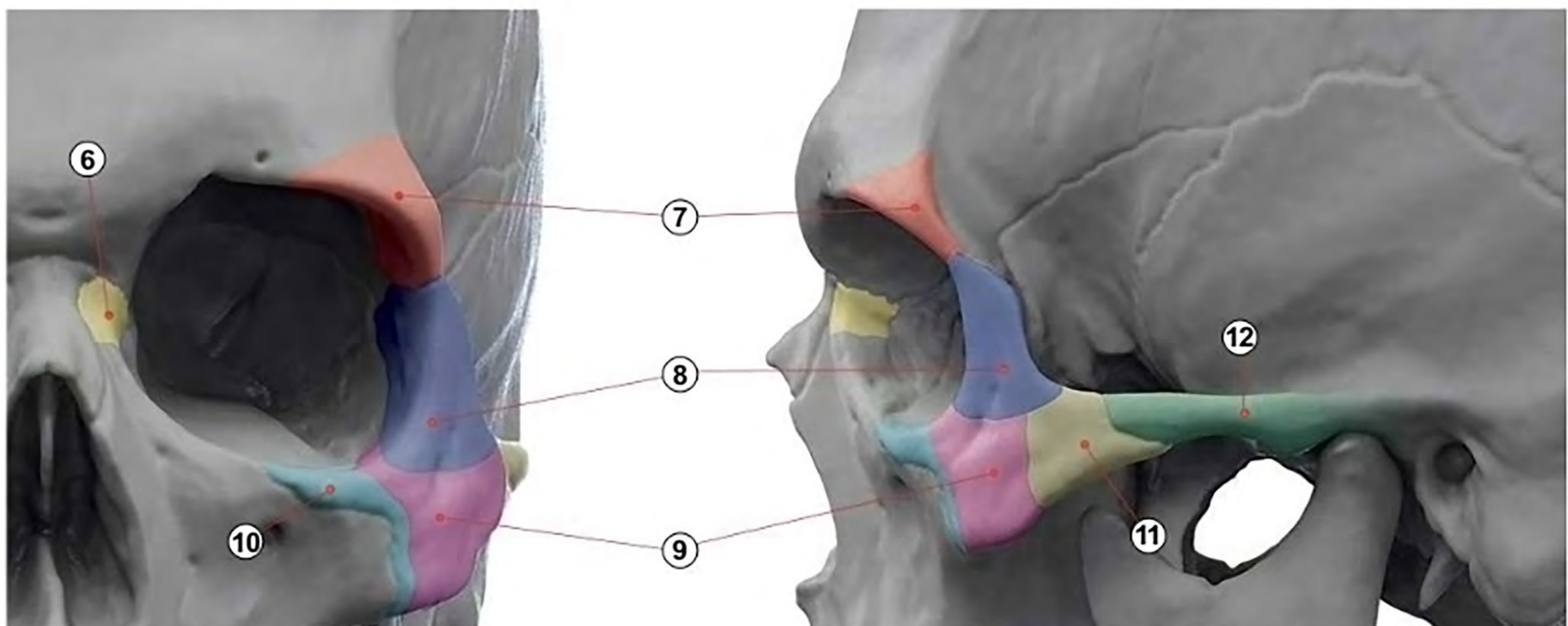

TOPOGRAPHY OF THE SKULL

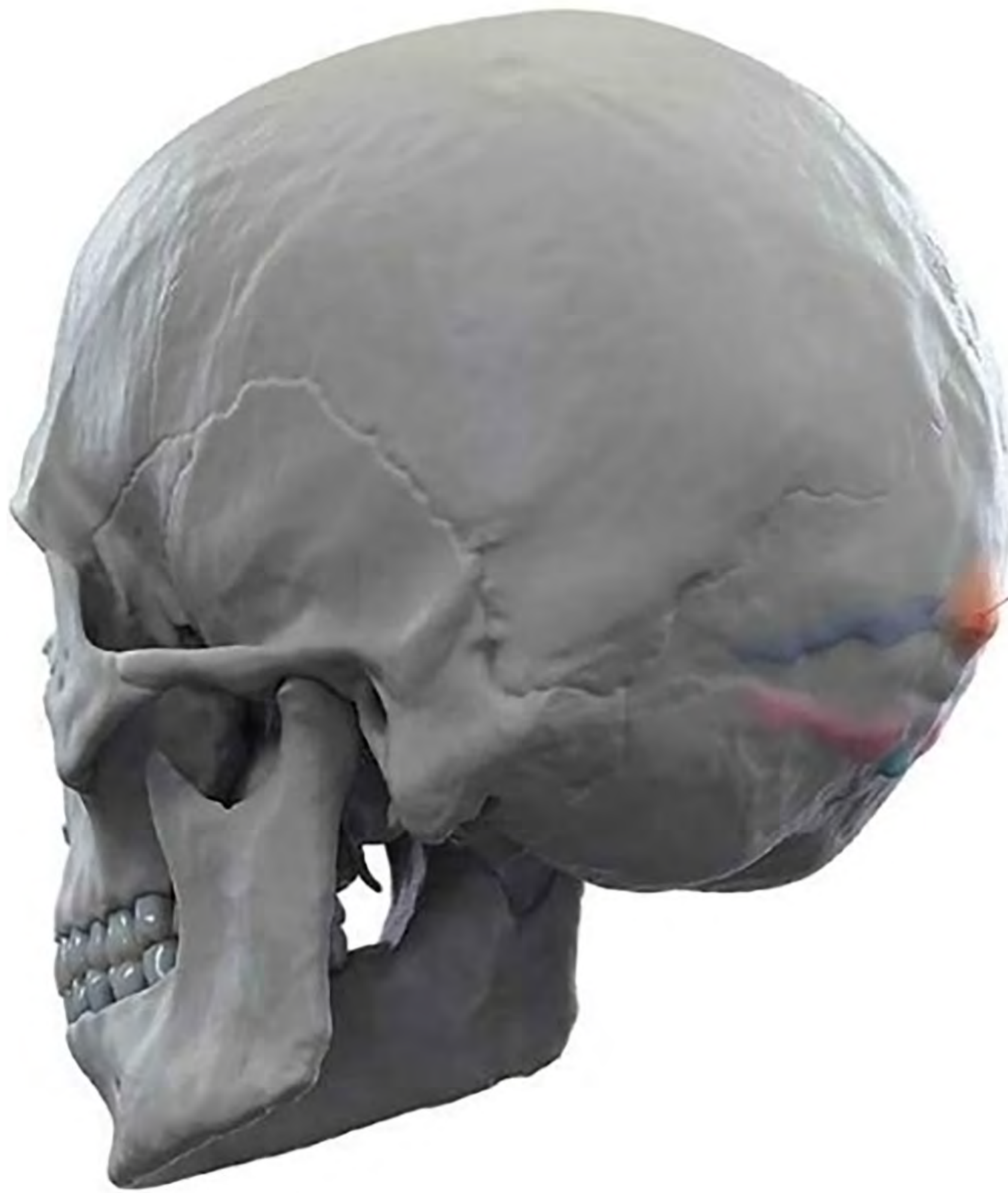

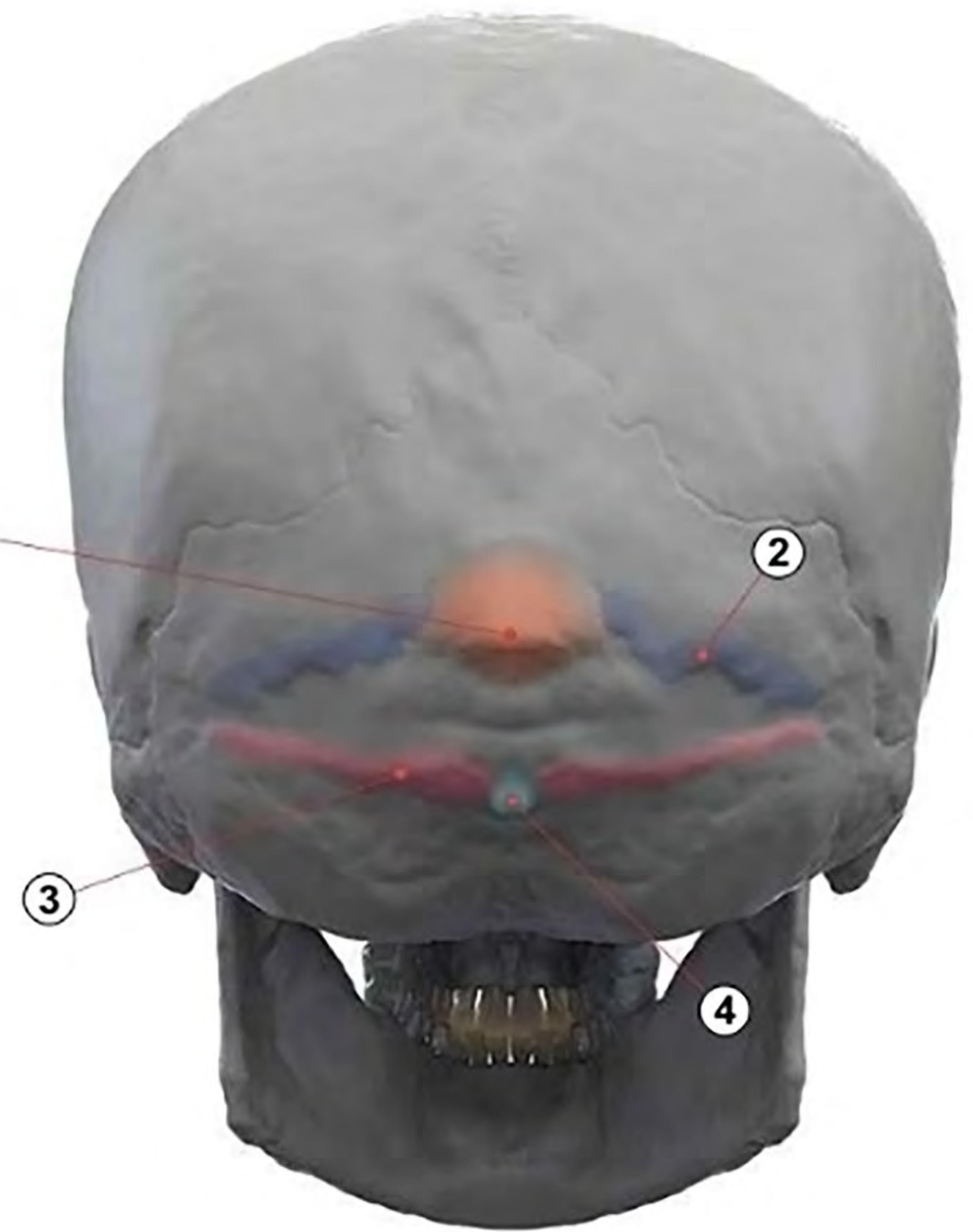

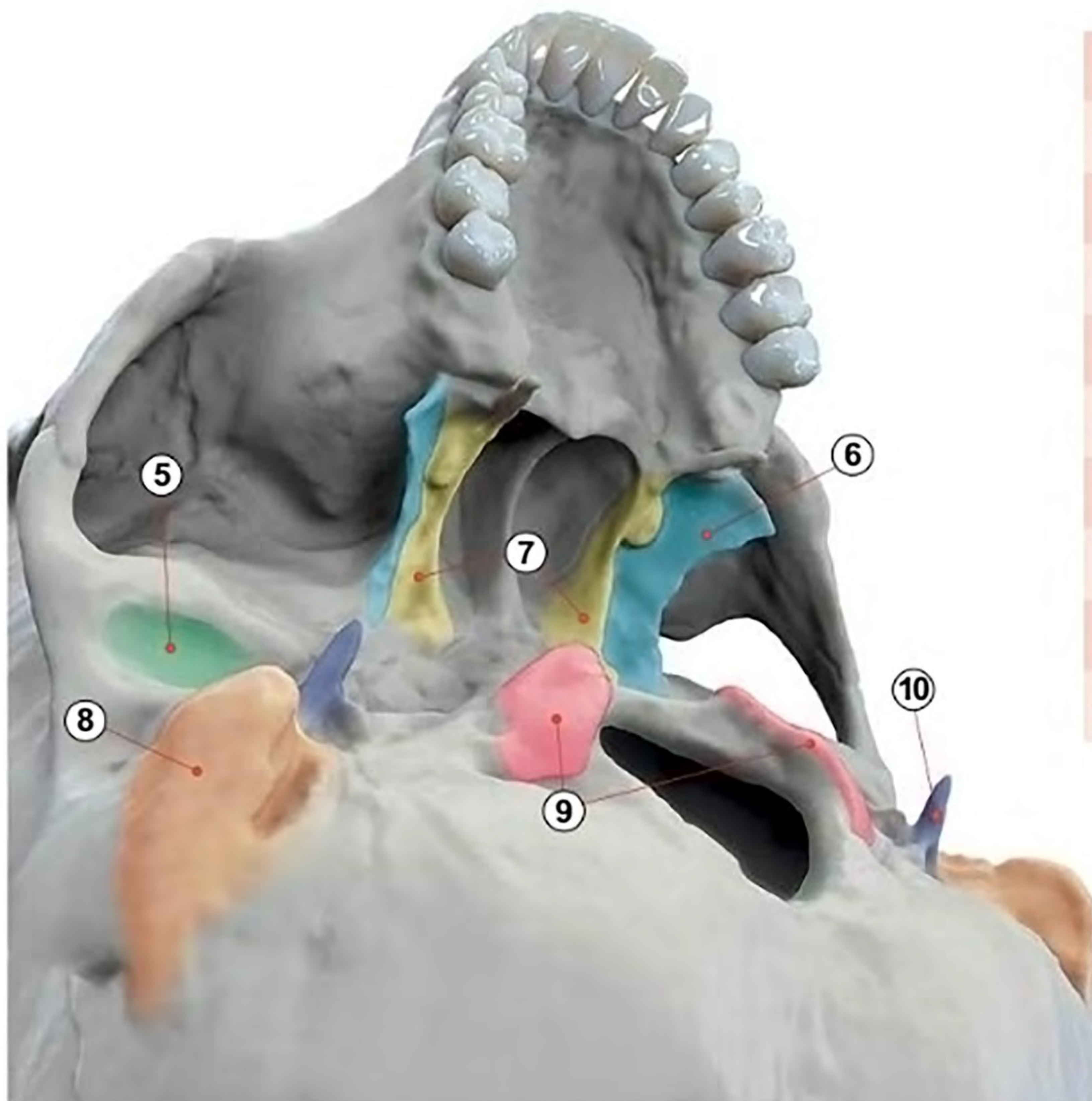

- | | |
|---|-------------------------------------|
| ① | EXT. OCCIPITAL PROTUBERANCE |
| ② | SUPERIOR NUCHAL LINE (occipital b.) |
| ③ | INFERIOR NUCHAL LINE (occipital b.) |
| ④ | OCCIPITAL CREST |
| ⑤ | MANDIBULAR FOSSA (sphenoid b.) |
| ⑥ | LAT. PTERYGOID PLATE (sphenoid b.) |
| ⑦ | MED. PTERYGOID PLATE (sphenoid b.) |
| ⑧ | MASTOID PROCESS (sphenoid b.) |
| ⑨ | OCCIPITAL CONDYLES |
| ⑩ | STYLOID PROCESS (sphenoid b.) |

BONY LANDMARKS OF THE SKULL

BROW RIDGE (or supraorbital ridge, superciliary arch)

A CREST OF BONE SITUATED ON THE FRONTAL BONE FORMING THE SEPARATION BETWEEN THE FOREHEAD AND THE ROOF OF THE SOCKETS, THERE ARE RIDGE ARCHES OVER EACH EYE AND ARE JOINED TO ONE ANOTHER BY A SMOOTH ELEVATION CALLED THE **GLABELLA**; THE ARCHES WITH PROMINENT **GLABELLA** CAN FORM A SINGLE RIDGE RUNNING ABOVE THE EYES. MASCULINE PEOPLE TEND TO HAVE THICKER AND MORE OBVIOUS BROWS, WITH A FOREHEAD THAT ANGLES BACK SLIGHTLY, WHILE WOMEN HAVE FLATTER BROWS AND MORE STRAIGHT-UP-AND-DOWN FOREHEADS.



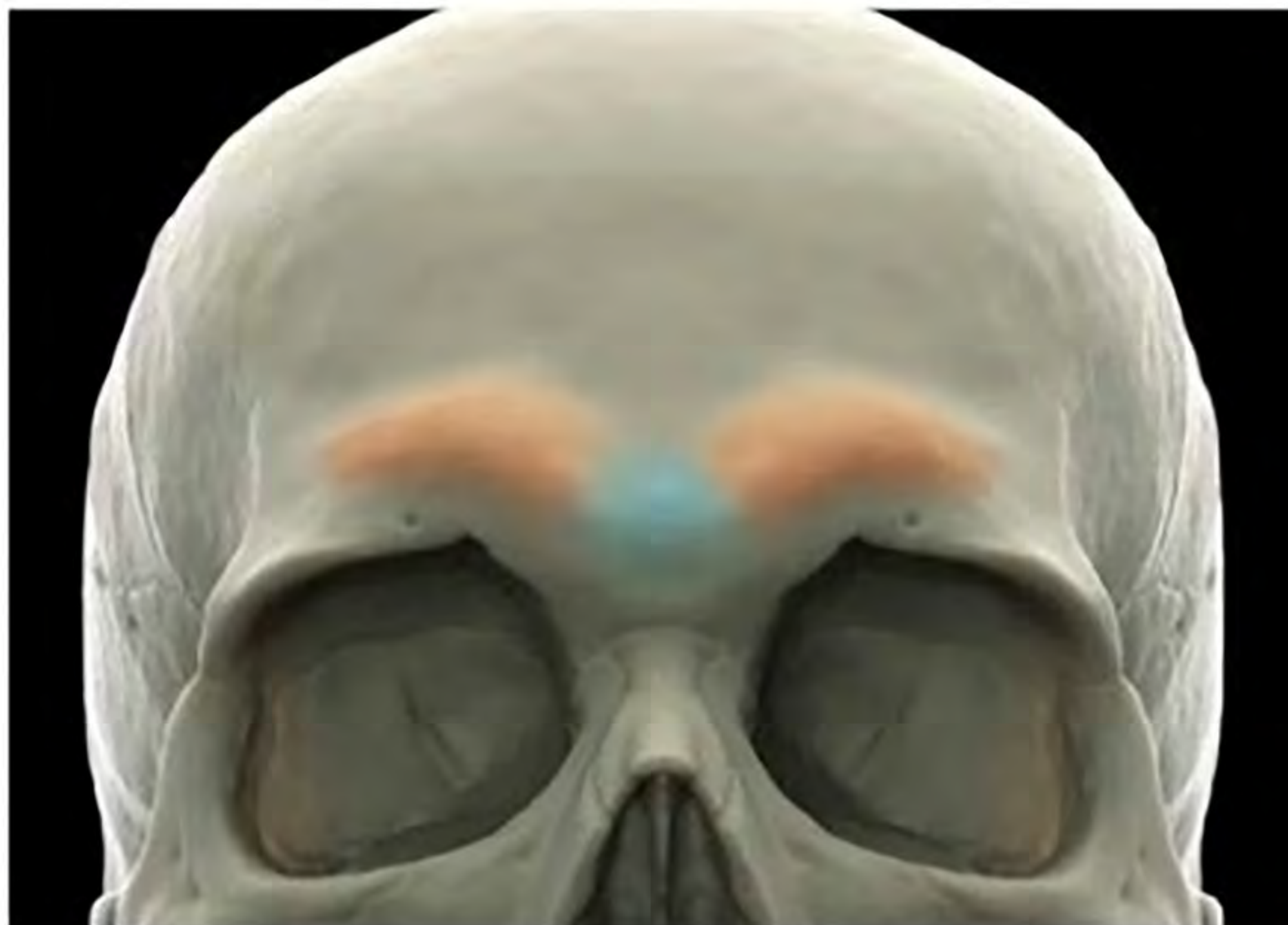

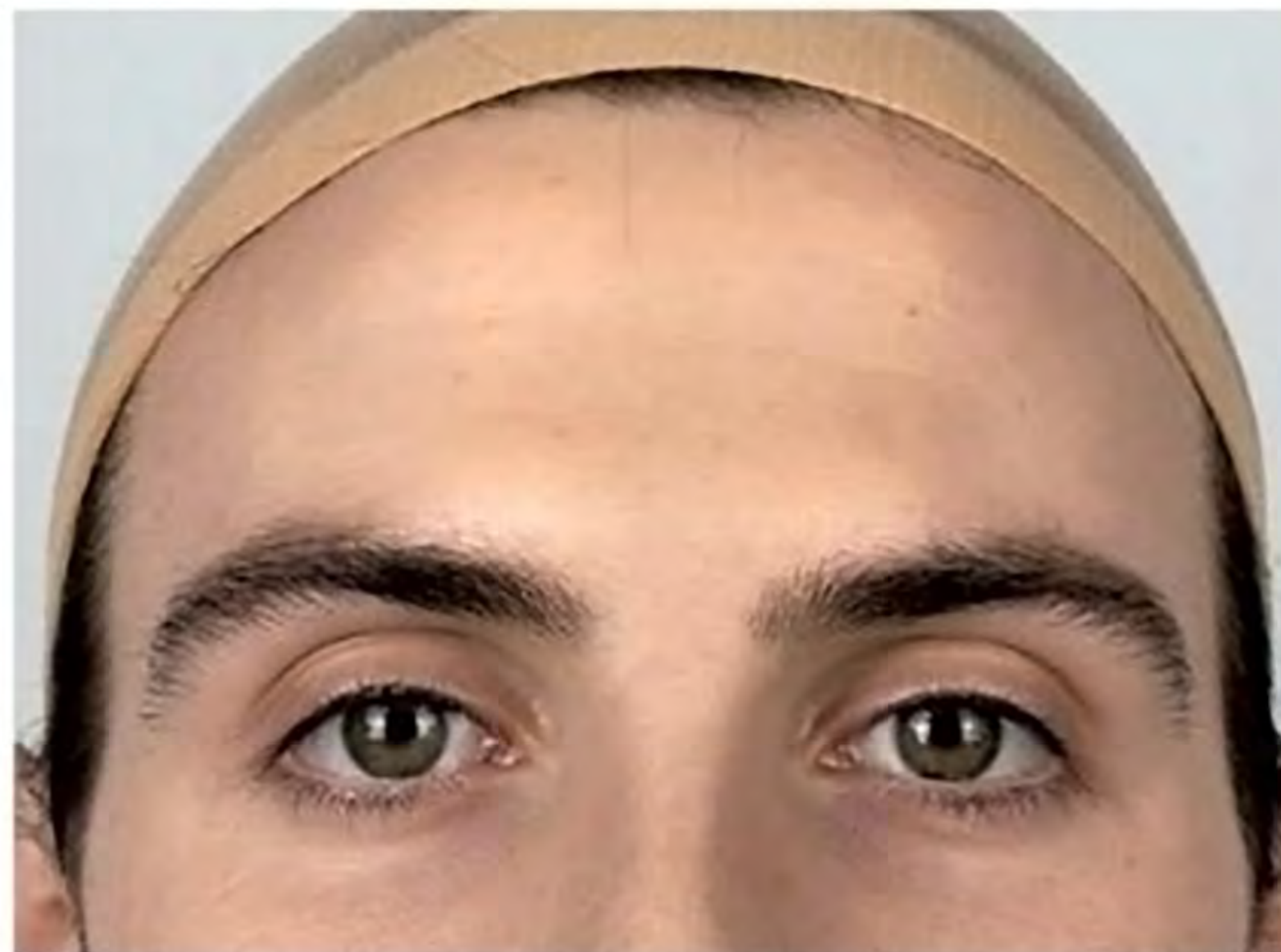

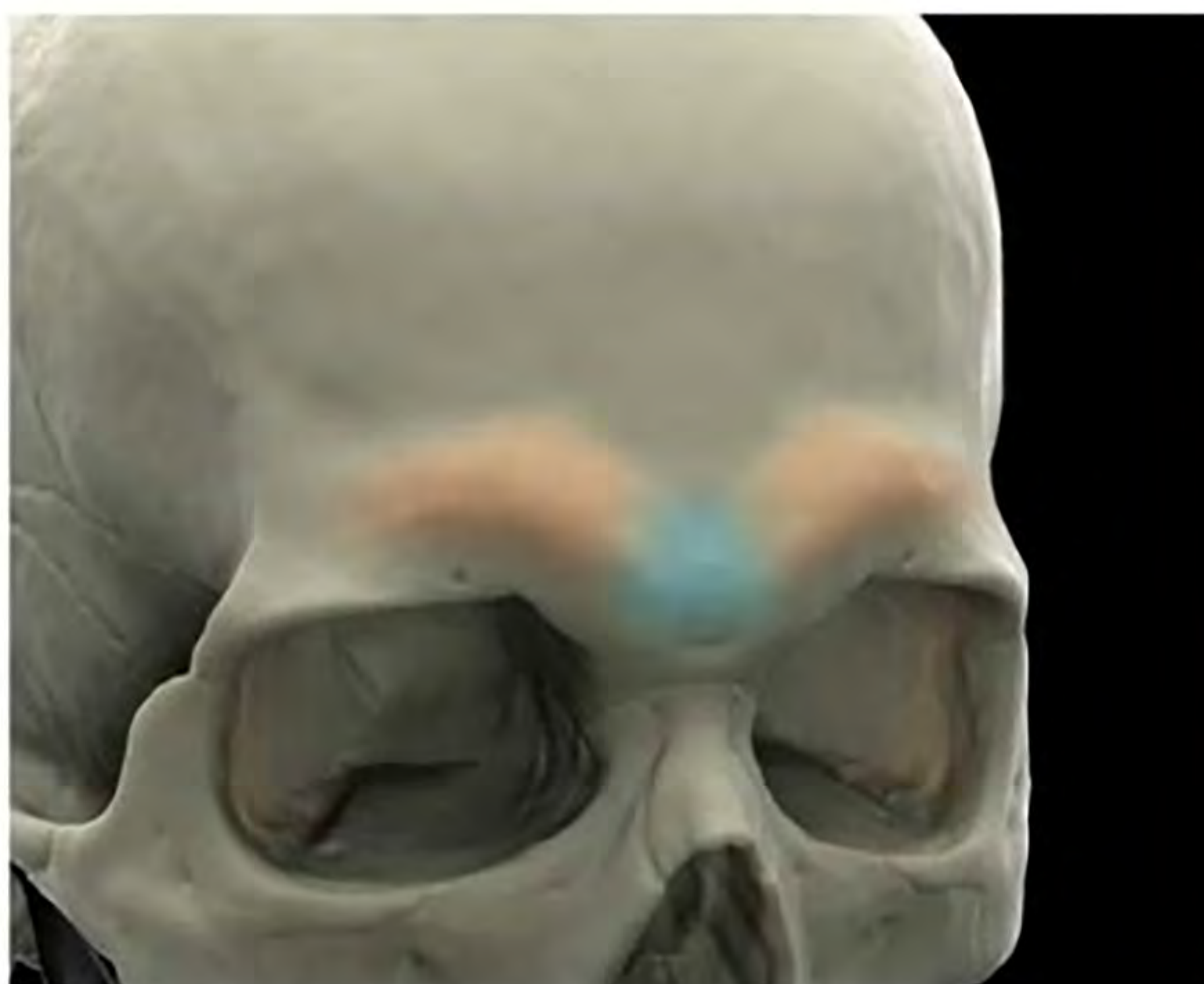

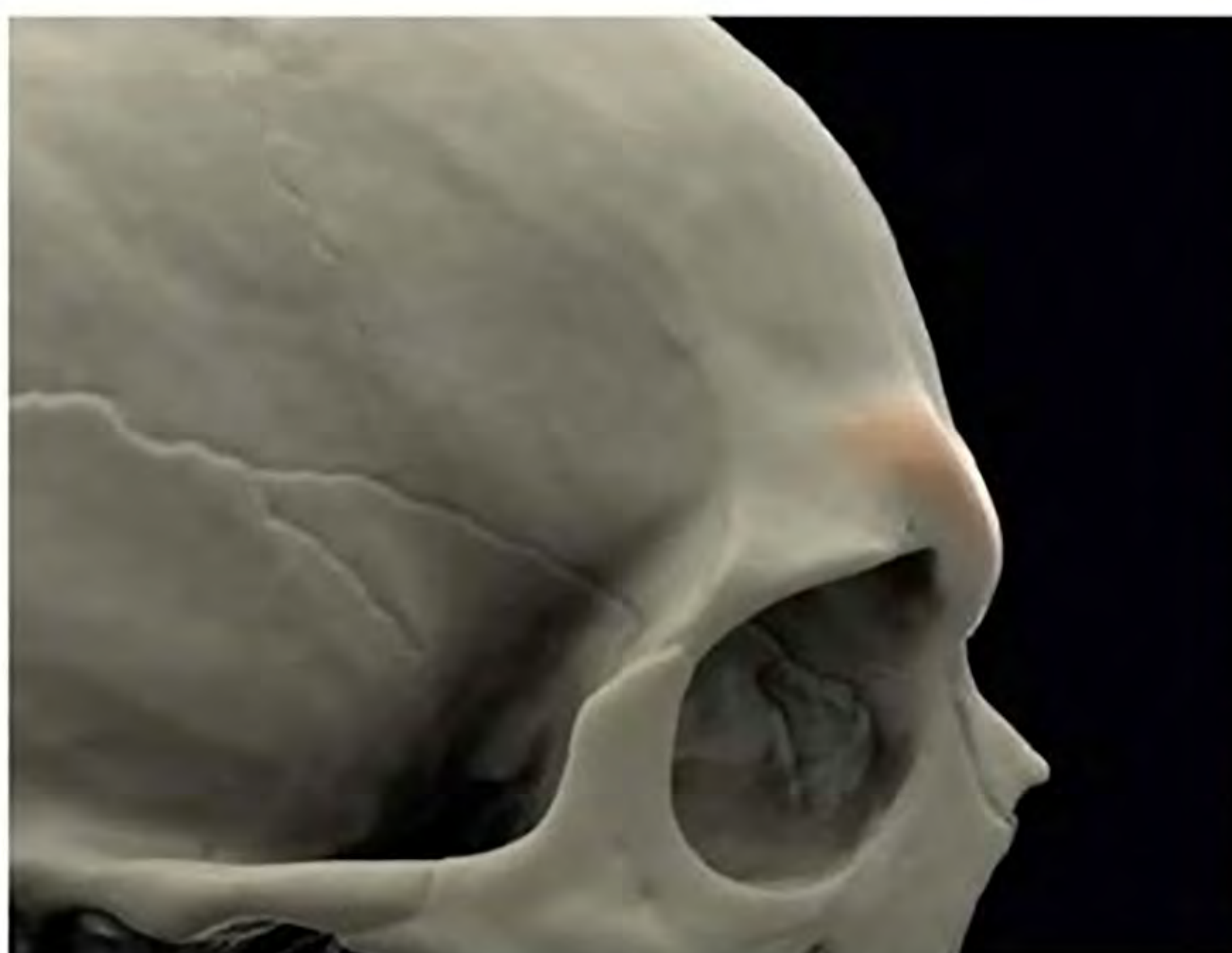

BONY LANDMARKS OF THE SKULL

BROW RIDGE (or supraorbital ridge, superciliary arch)



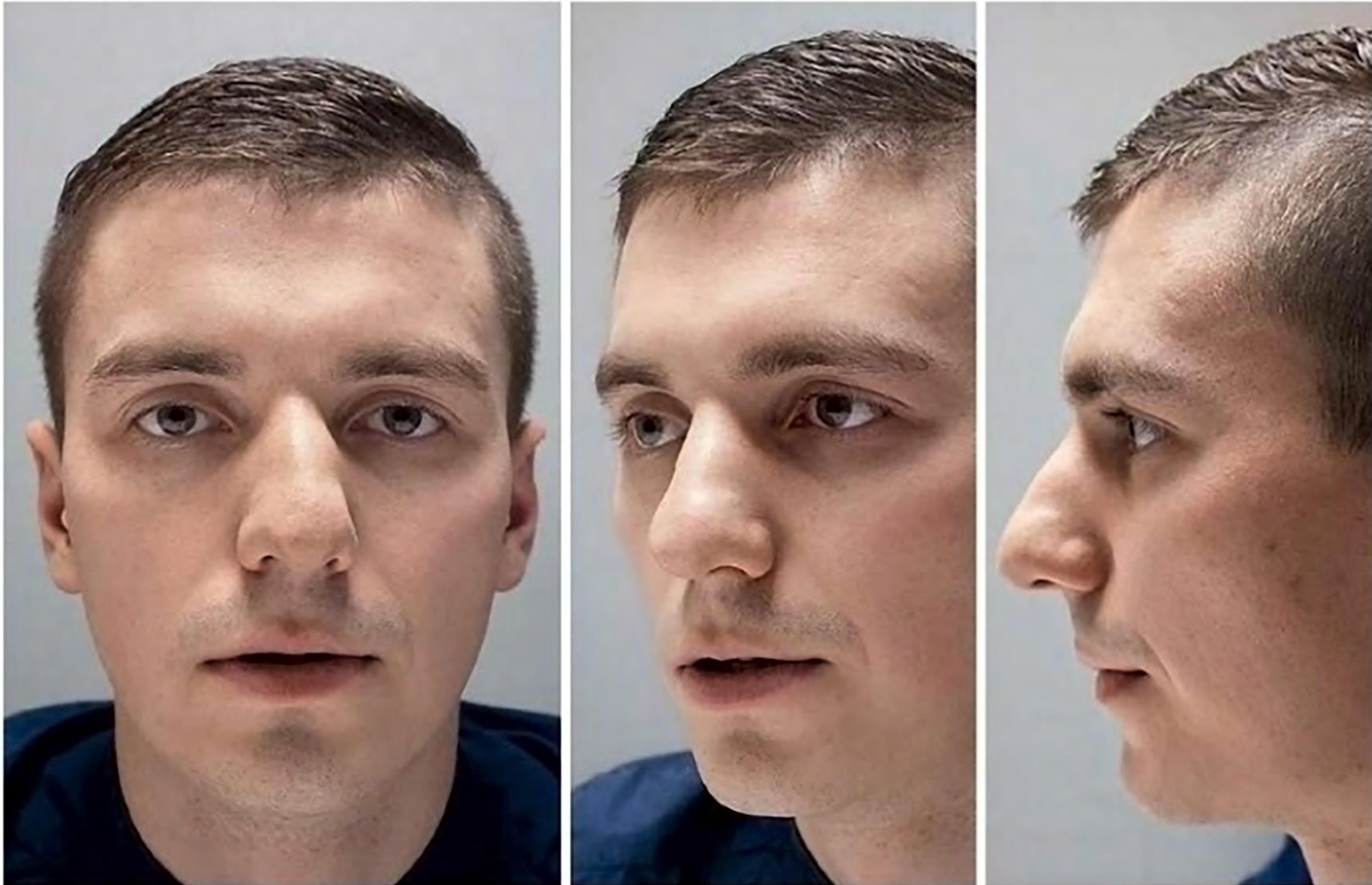

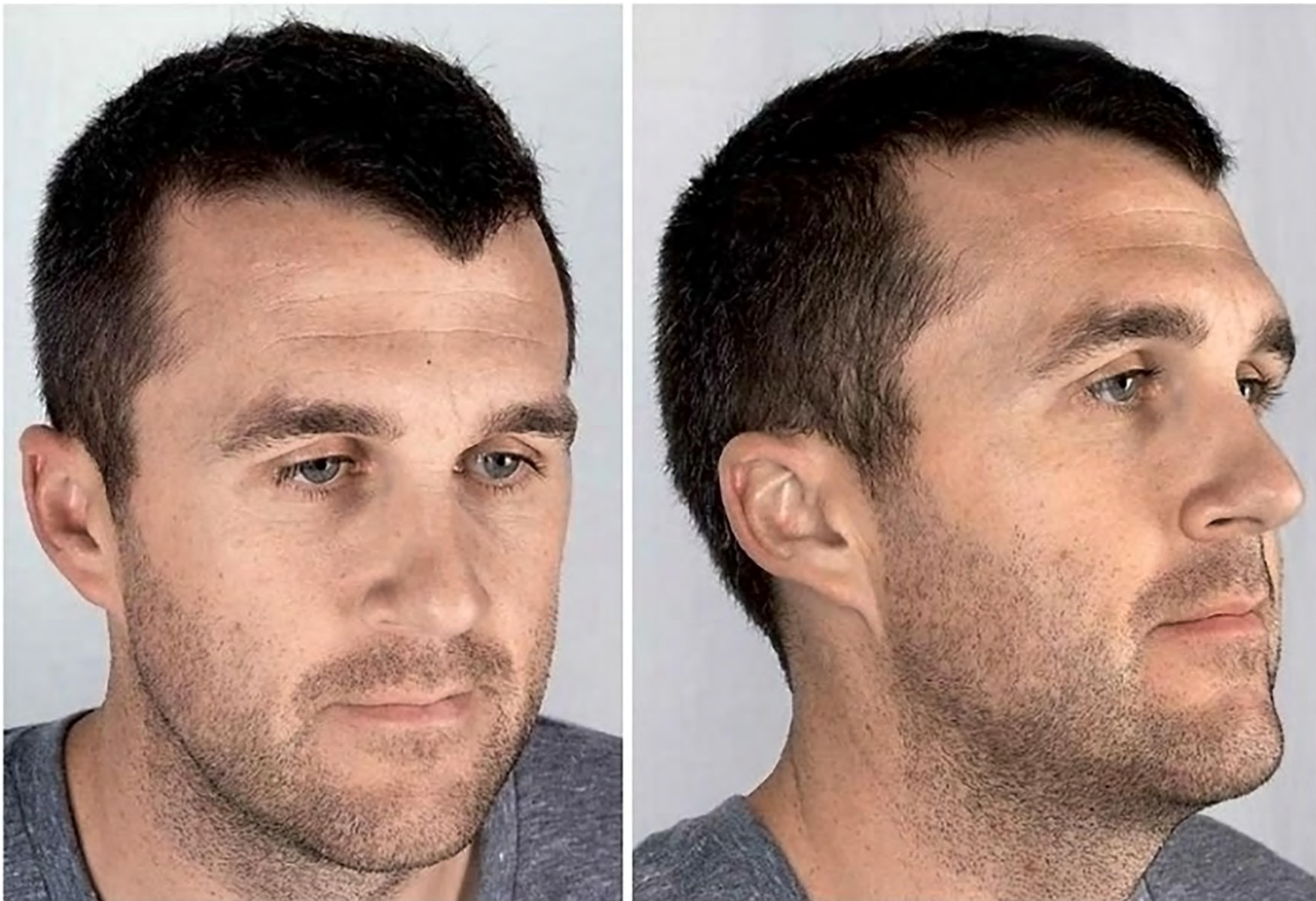

BONY LANDMARKS OF THE SKULL

FRONTAL EMINENCE

A FRONTAL EMINENCE (or tuber frontale) REFERS TO ONE OR TWO ROUNDED ELEVATIONS ON THE FRONTAL BONE ABOVE THE SUPERCILIARY ARCH. FRONTAL EMINENCES VARY IN SIZE IN DIFFERENT INDIVIDUALS AND ARE ESPECIALLY PROMINENT IN YOUNG AND FEMALE SKULLS.



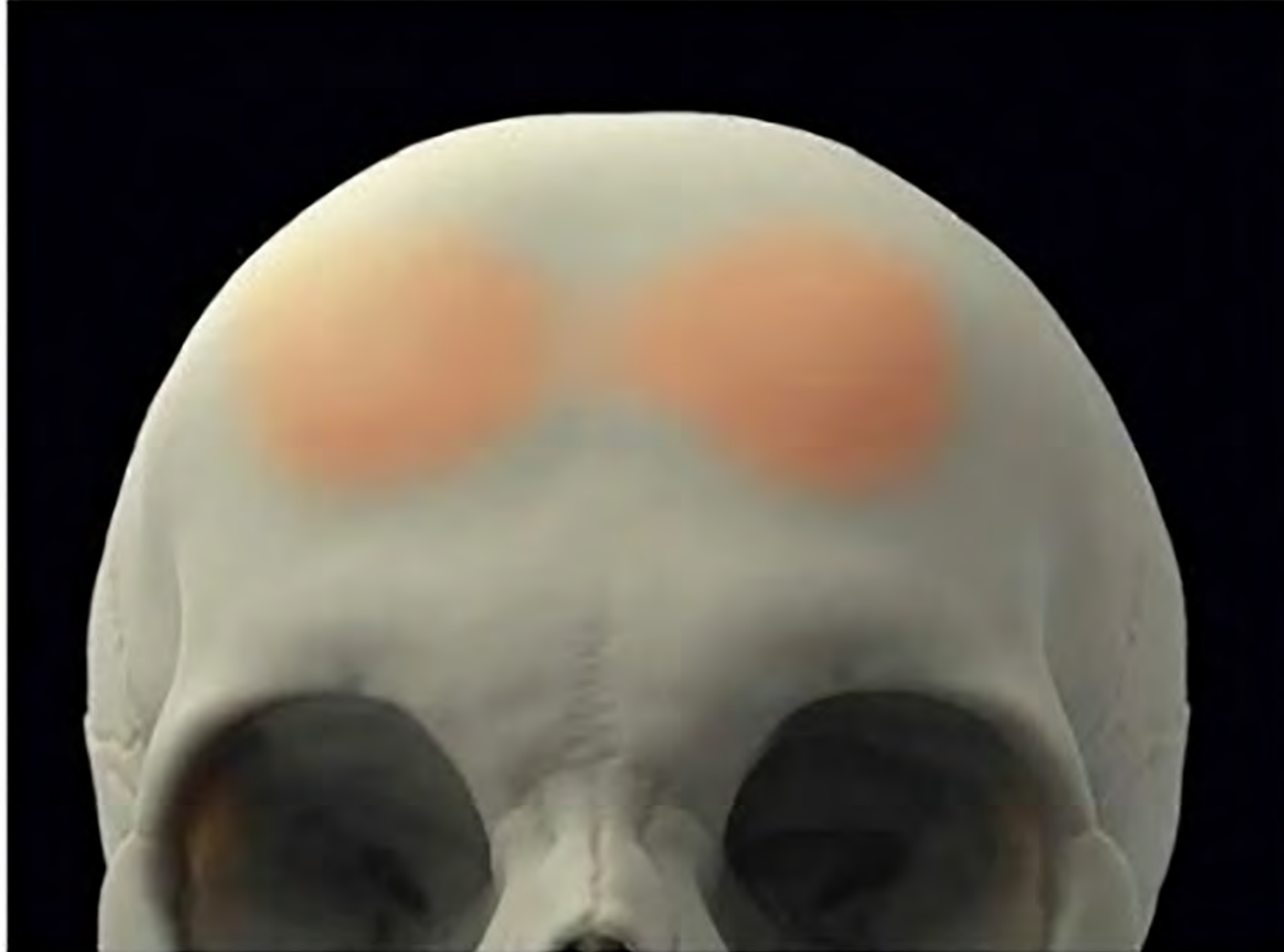

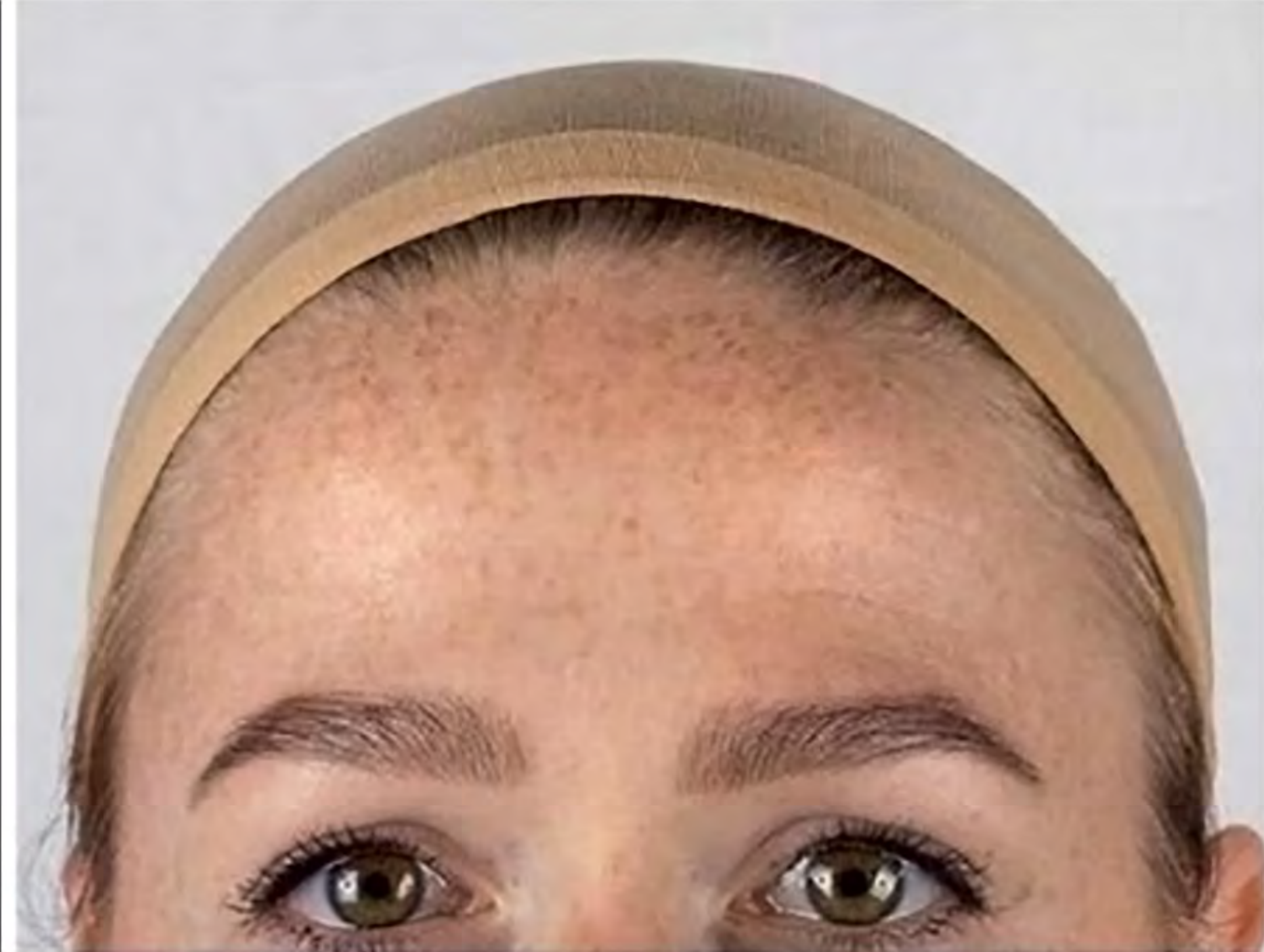

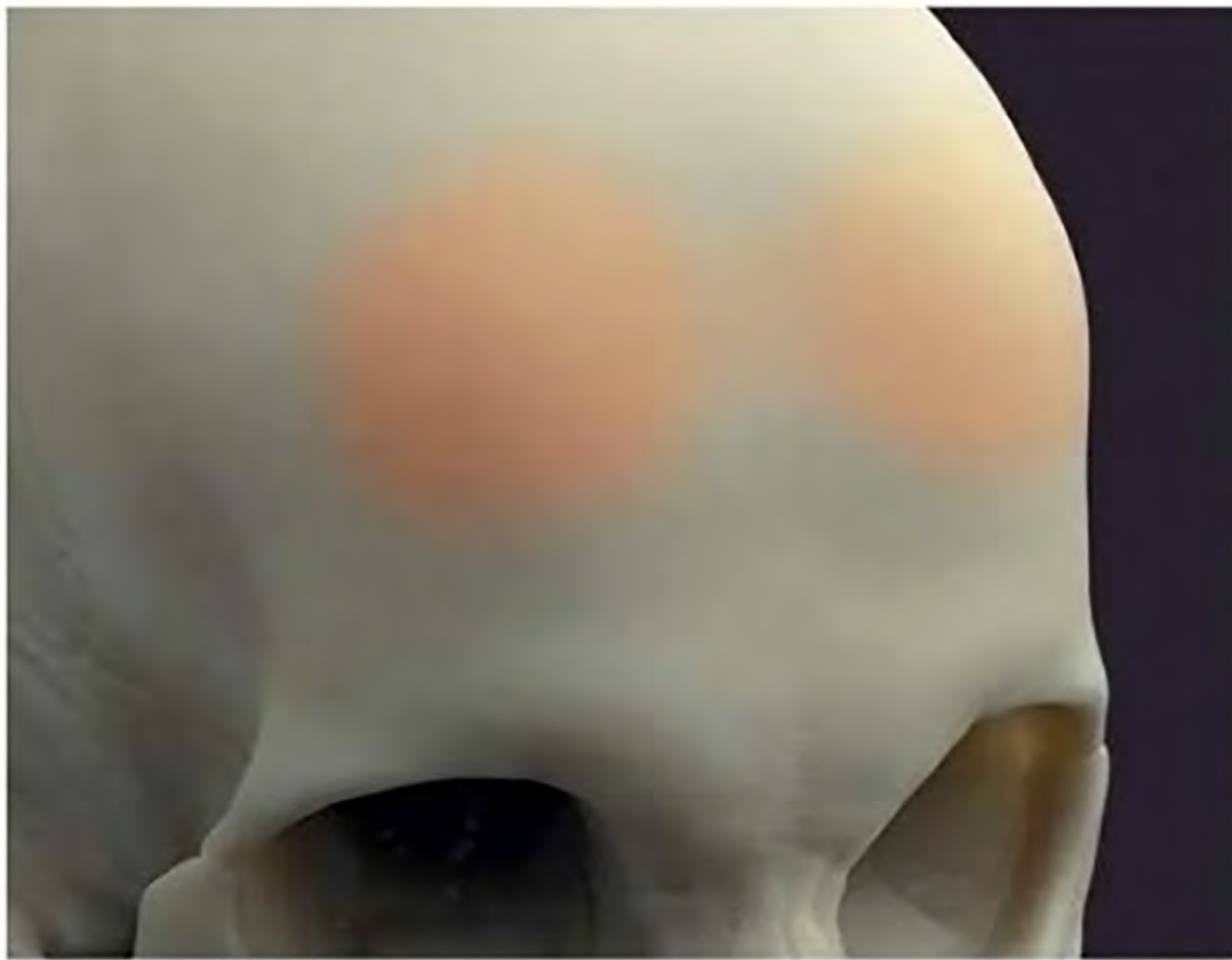

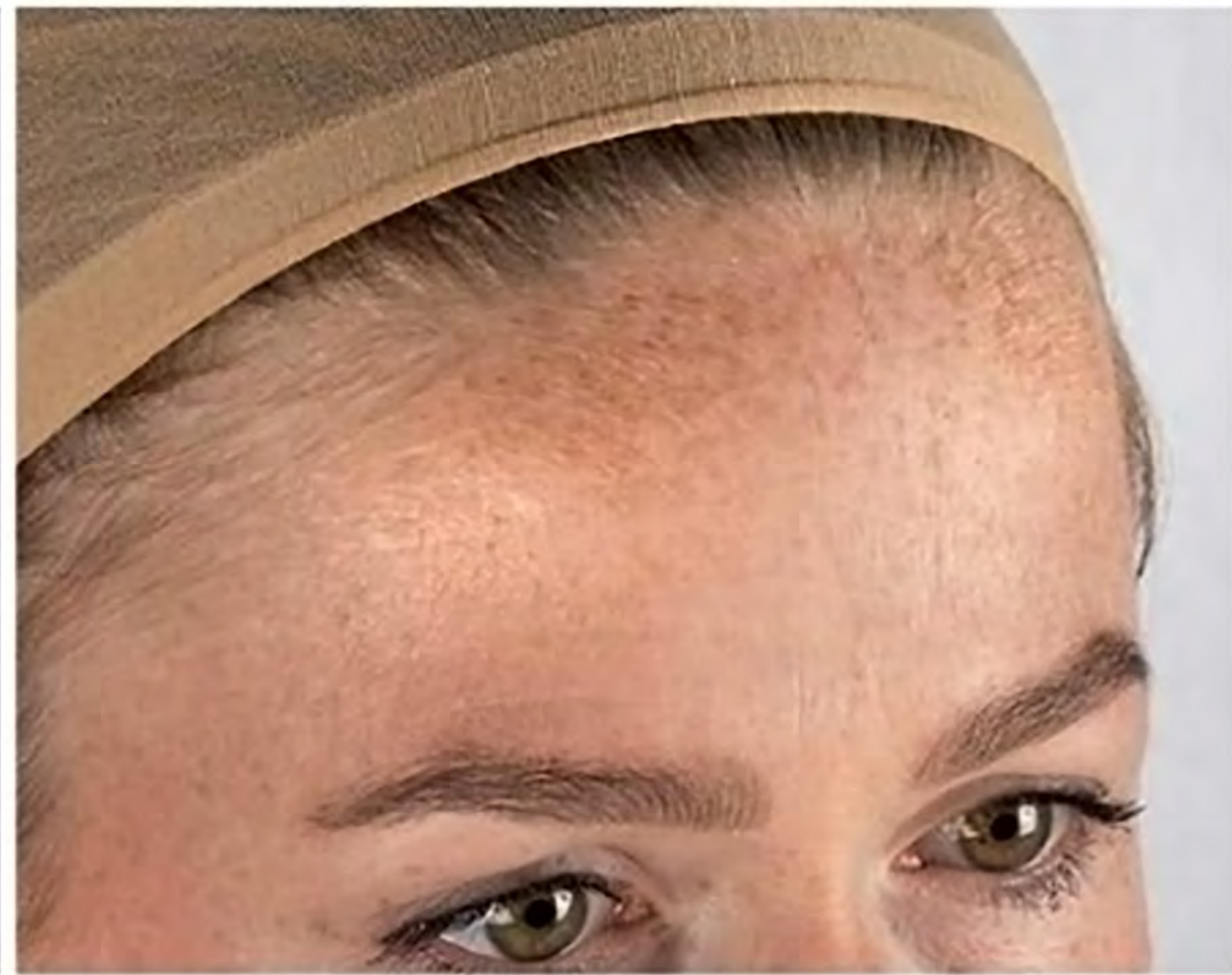

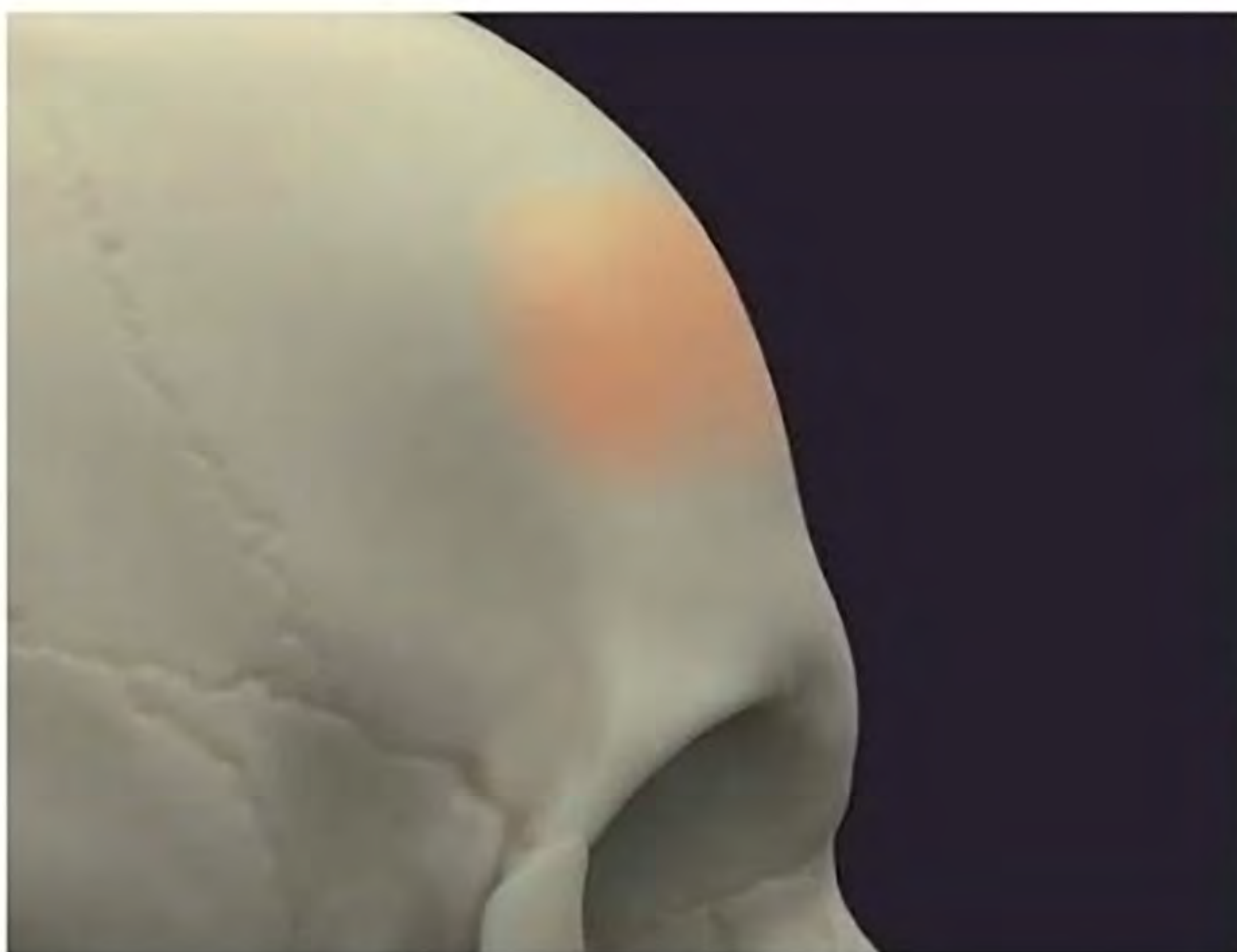

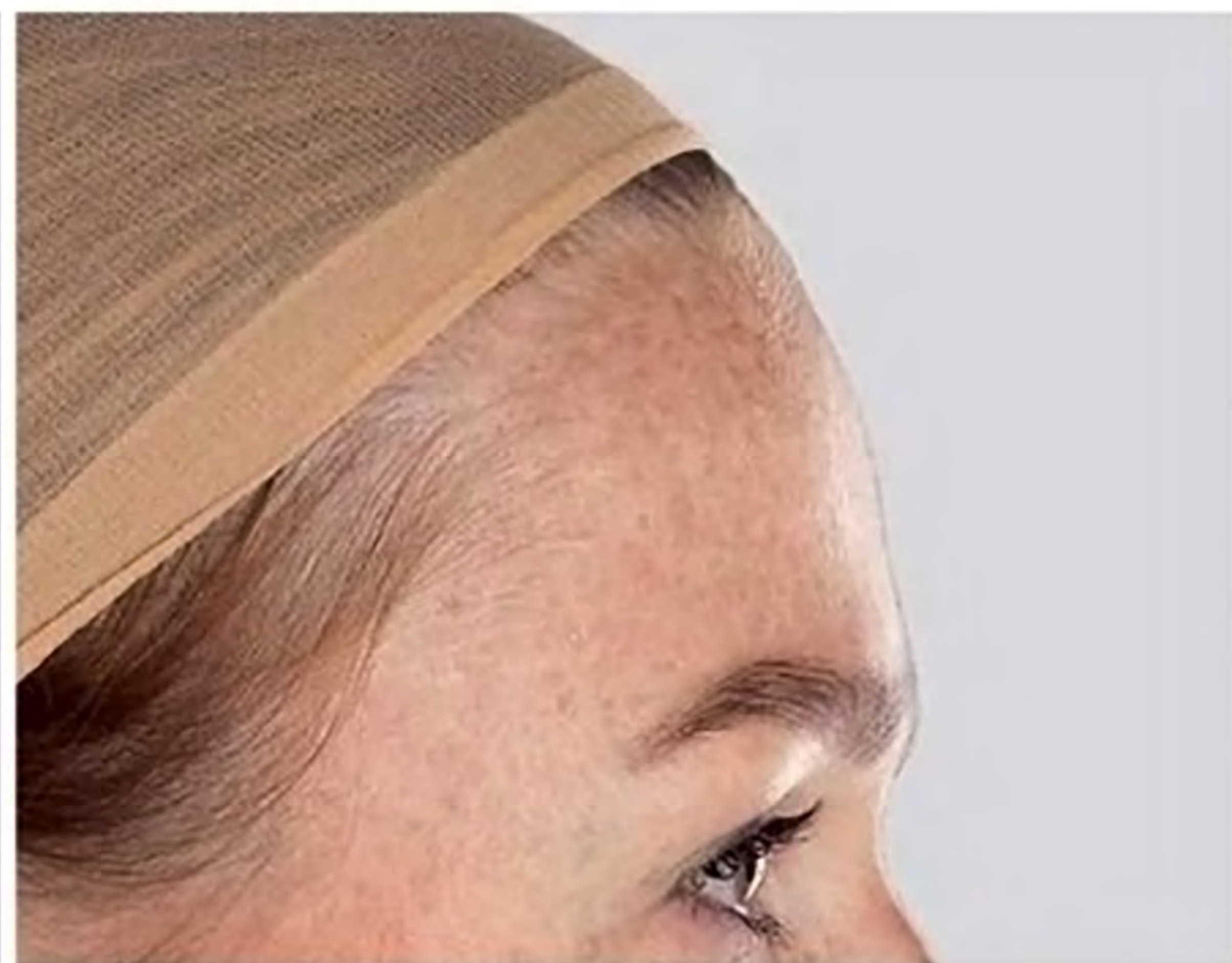

BONY LANDMARKS OF THE SKULL

FRONTAL EMINENCE



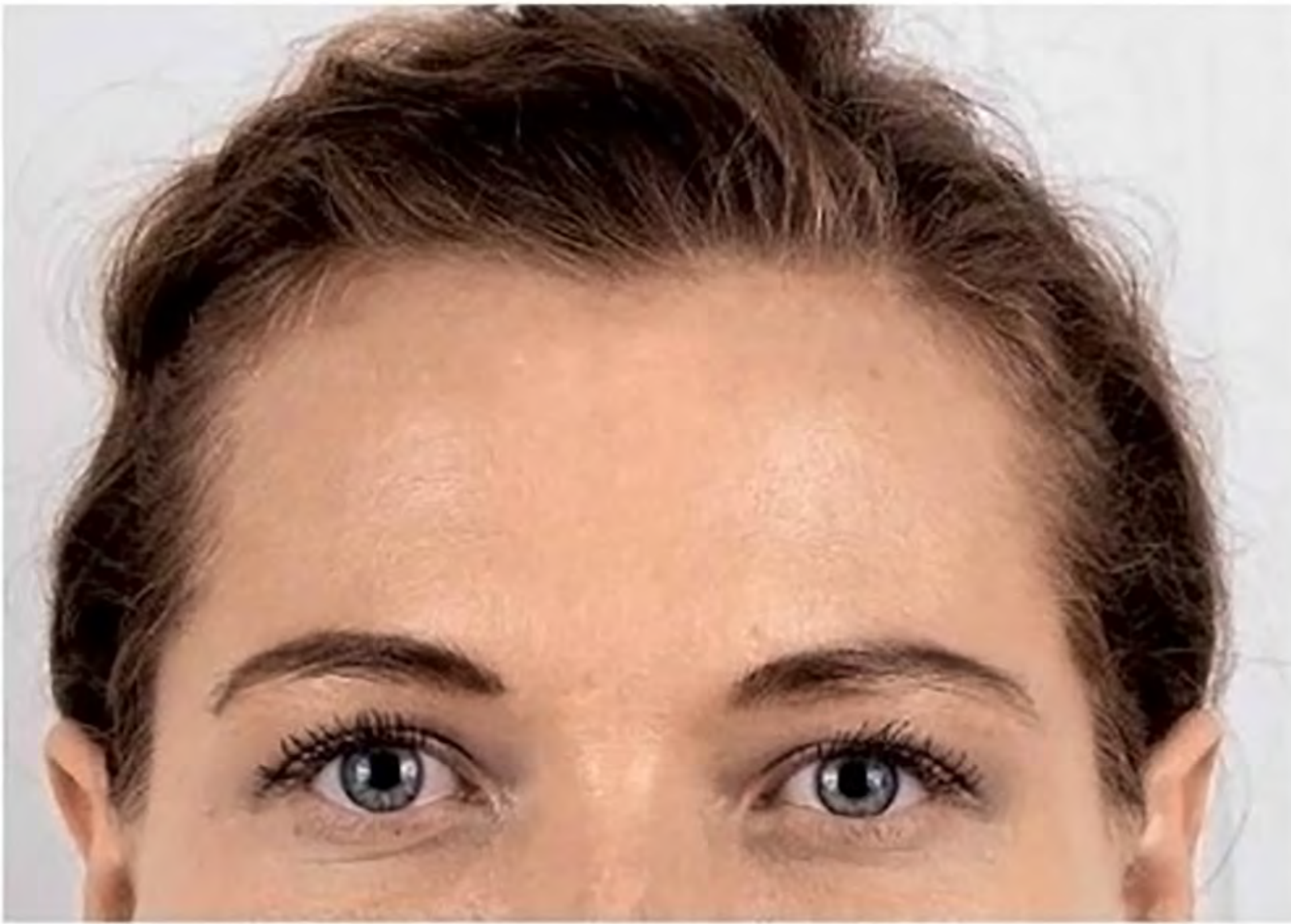

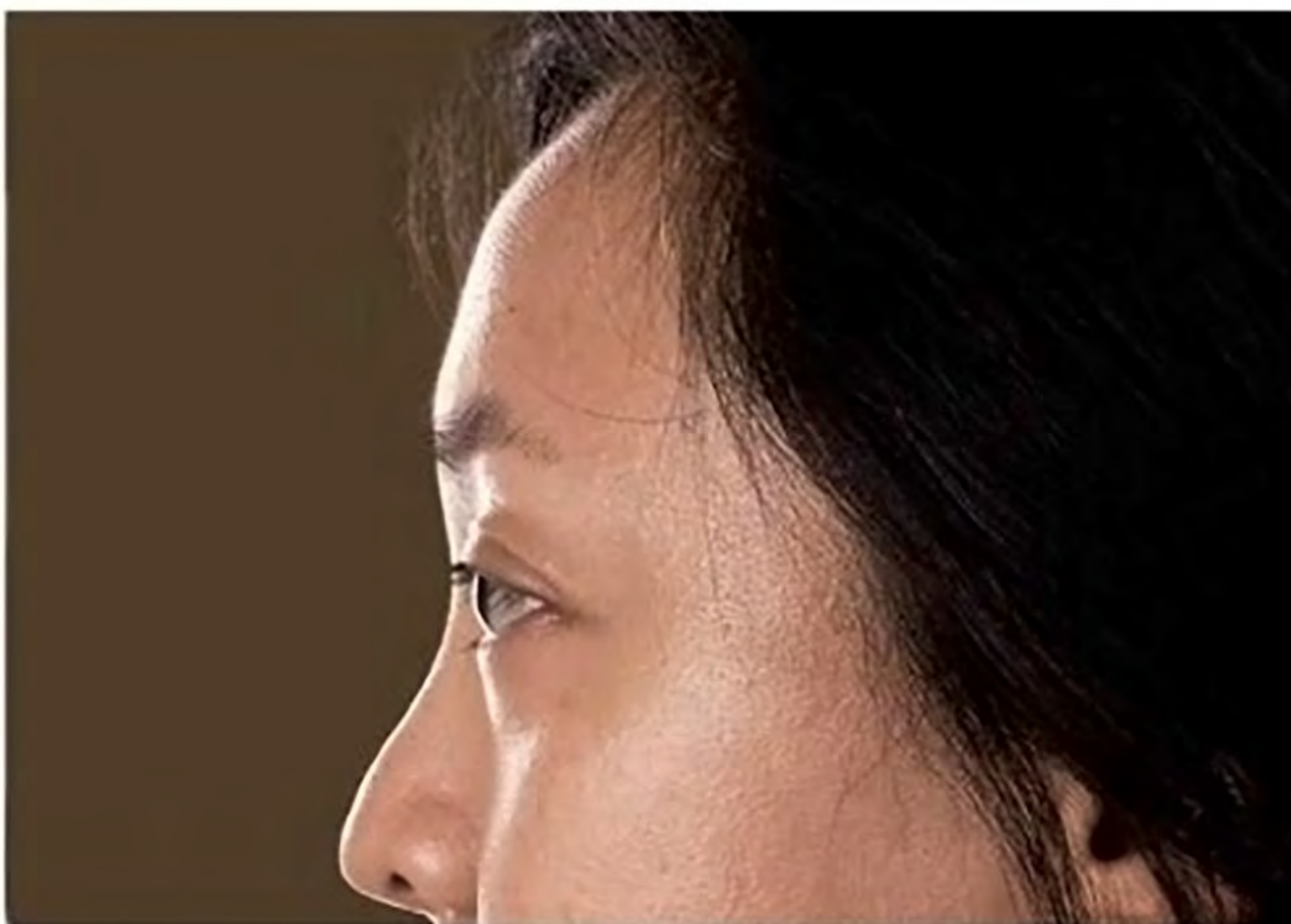

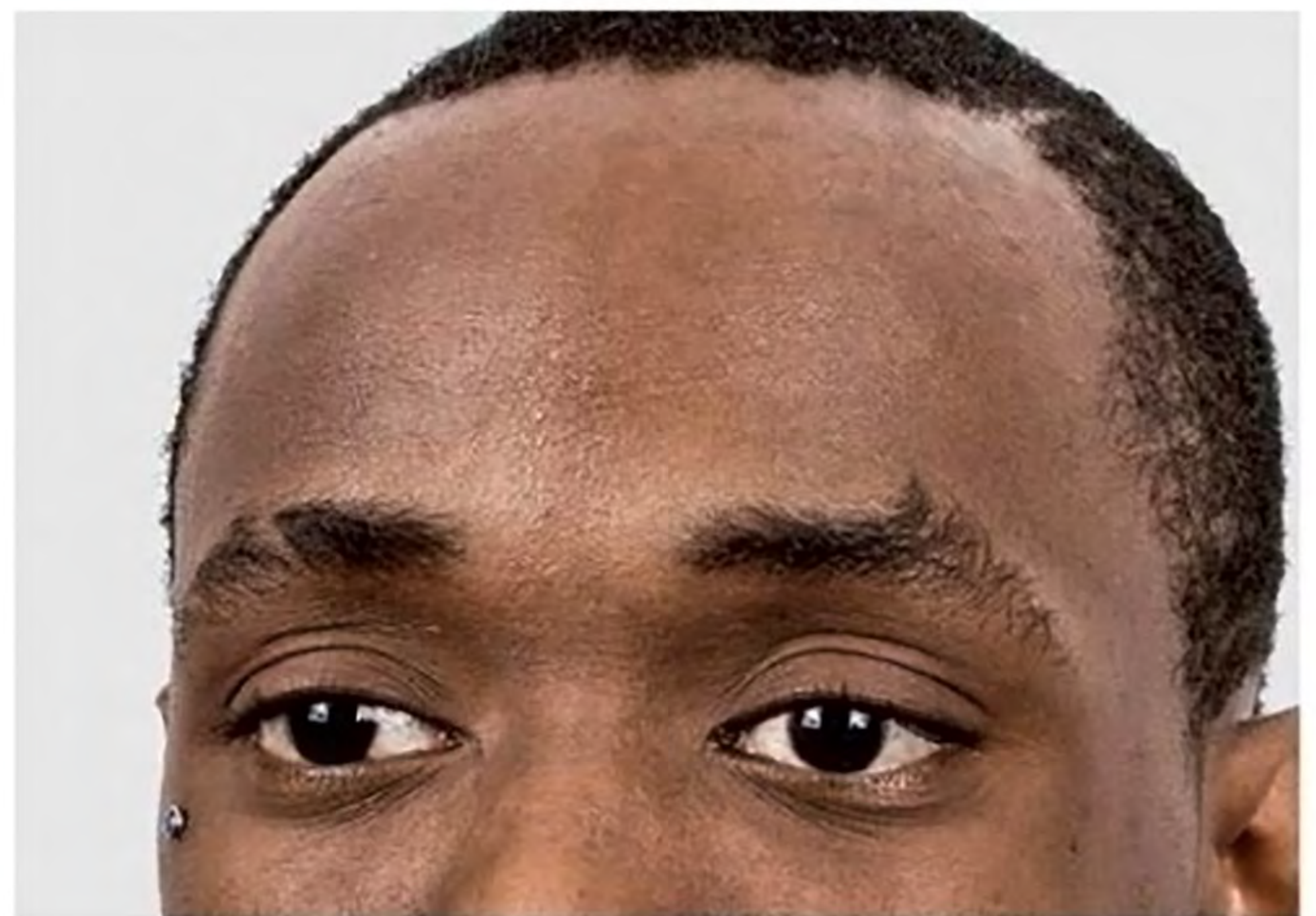

BONY LANDMARKS OF THE SKULL

ORBITAL MARGINS

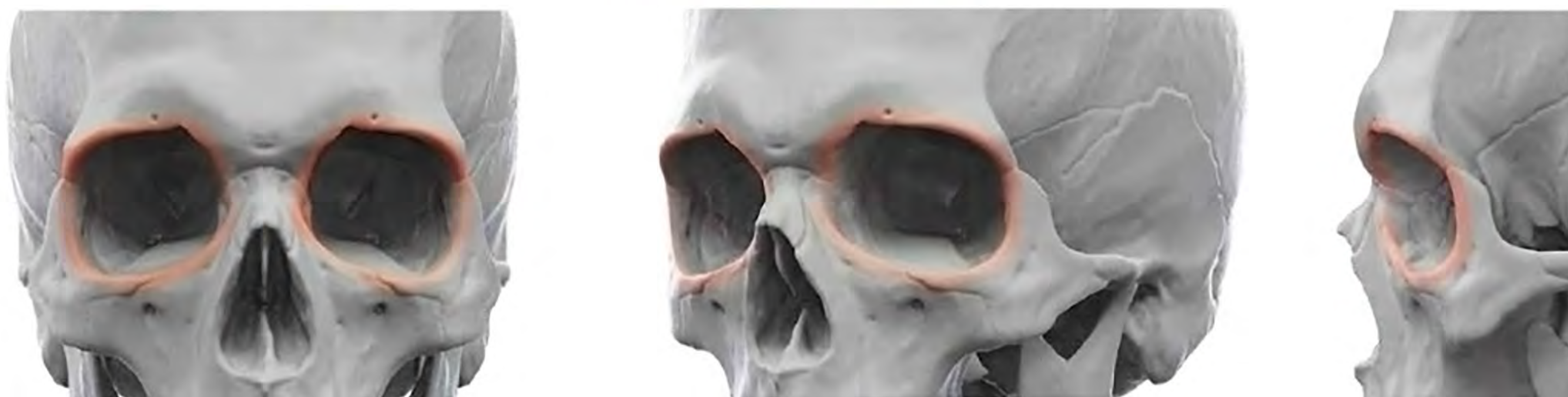

THE BONY MARGINS OF THE ORBIT DO NOT DERIVE FROM A SINGLE BONE, BUT ARE RATHER A MOSAIC OF THE MULTIPLE EMBRYOLOGICALLY DISTINCT STRUCTURES.

SUPERIOR MARGIN (S): IS FORMED BY THE FRONTAL BONE;

INFERIOR MARGIN (I): BY THE MAXILLARY AND ZYGOMATIC BONES;

MEDIAL MARGIN (M): LACRIMAL, FRONTAL, AND MAXILLA; **LATERAL MARGIN (L):** ZYGOMATIC AND FRONTAL BONES.



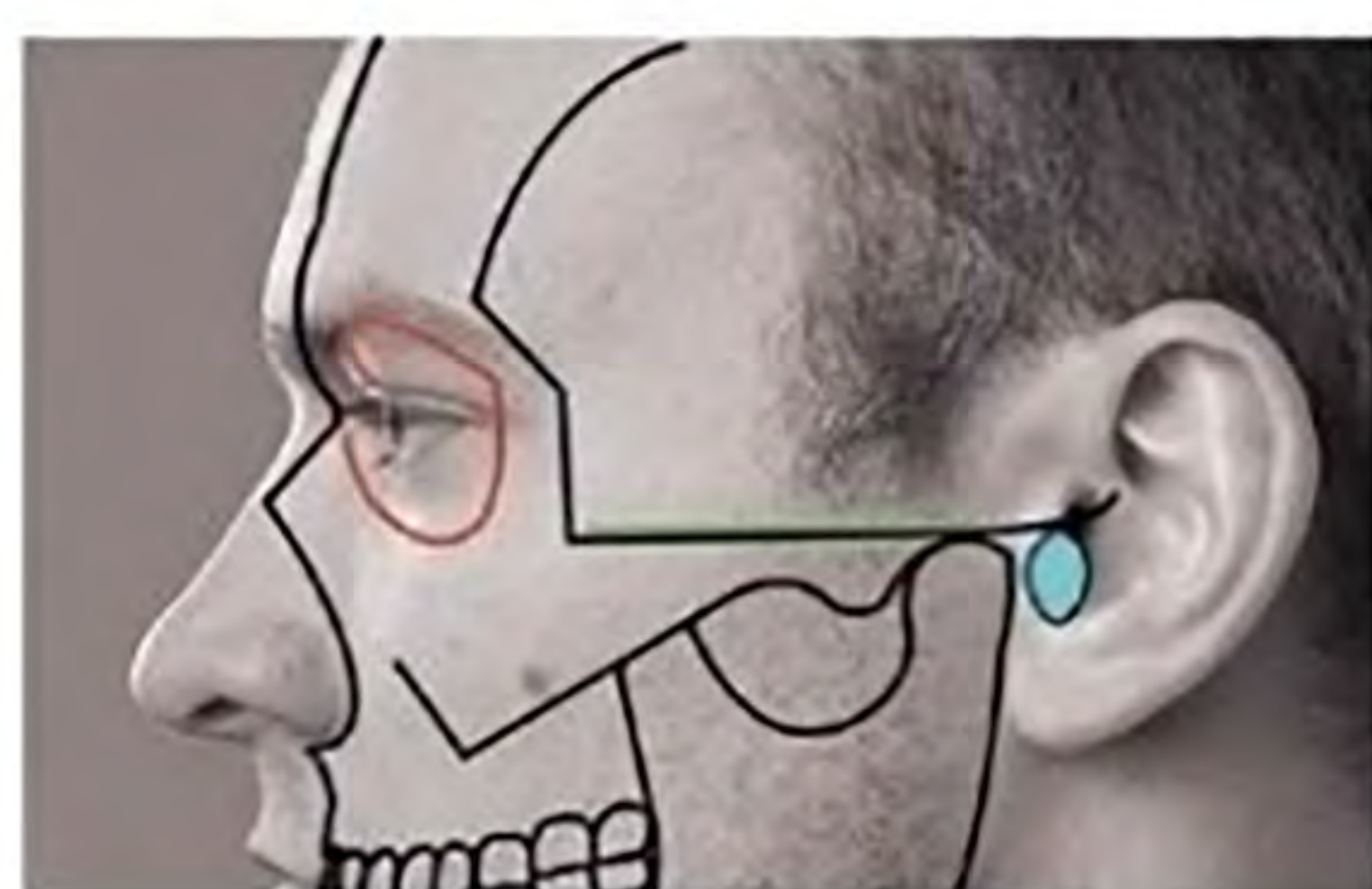

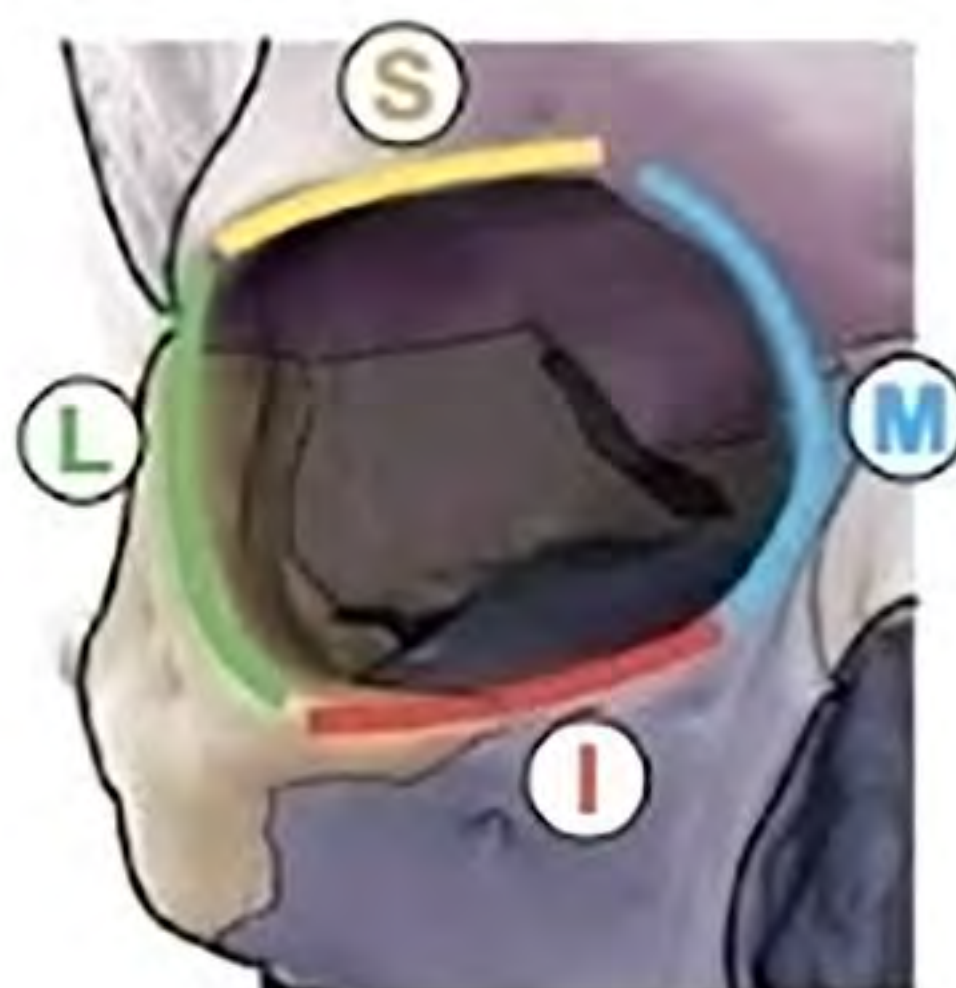

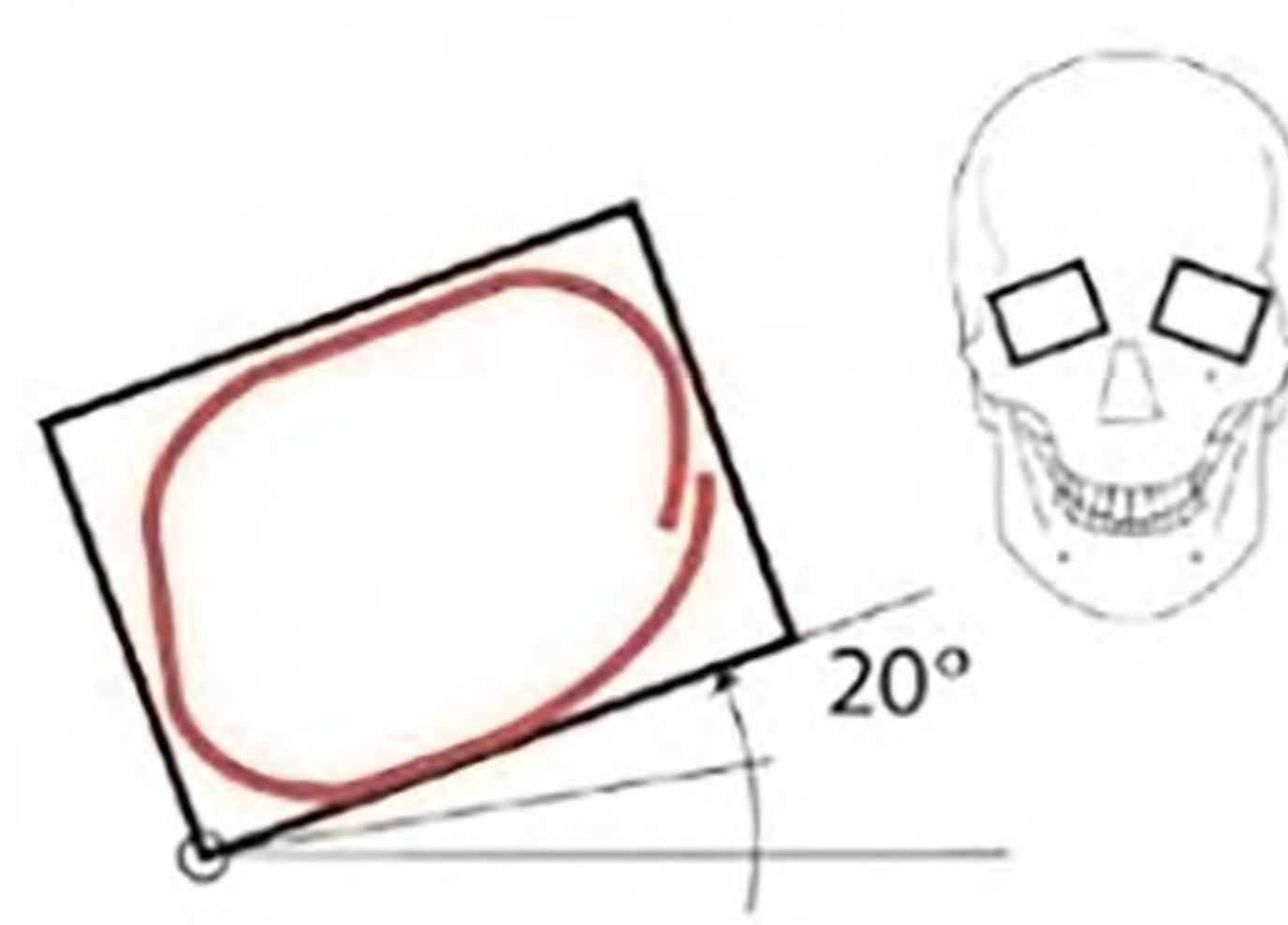

EUROPEAN MALE



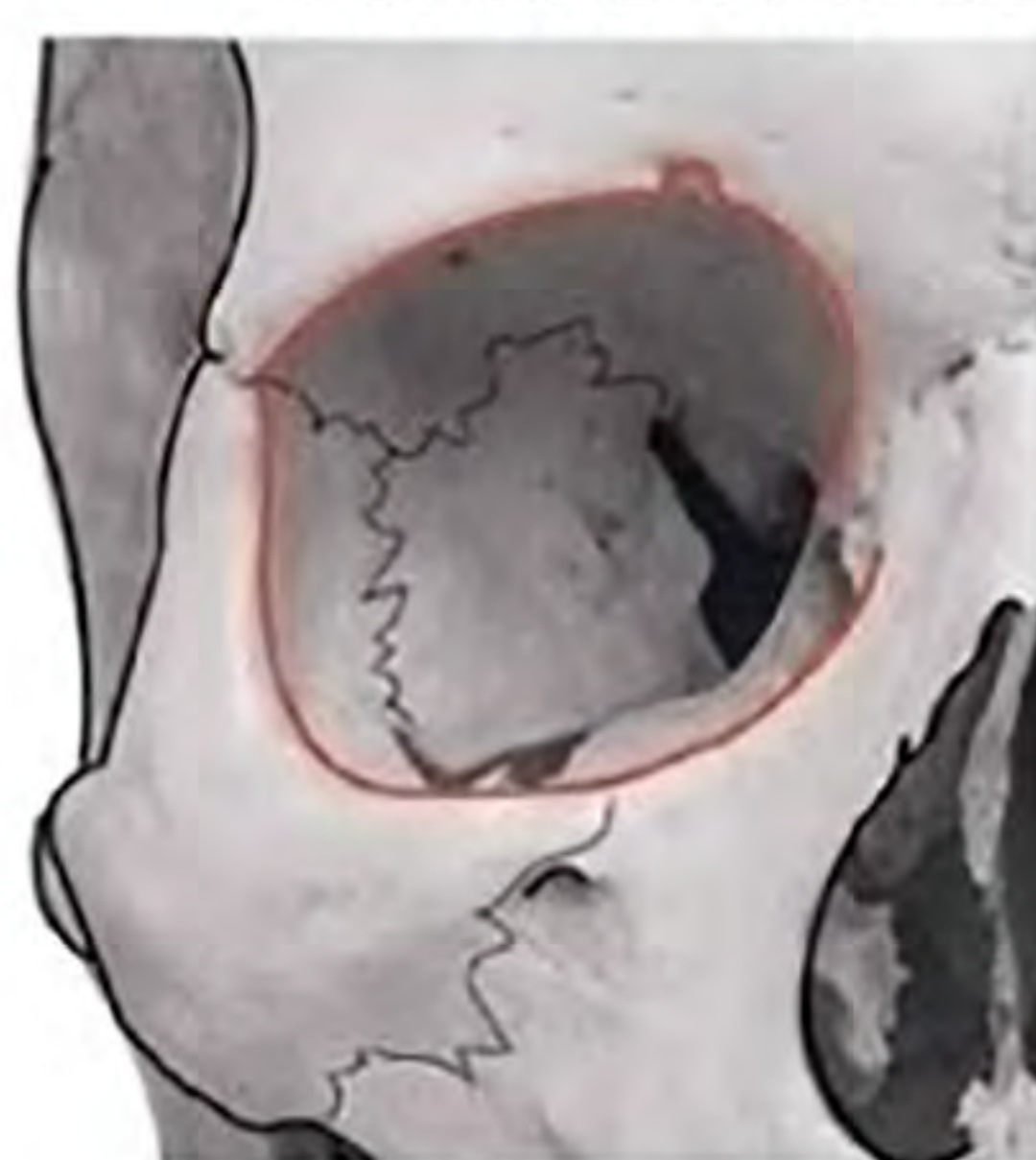

EUROPEAN FEMALE



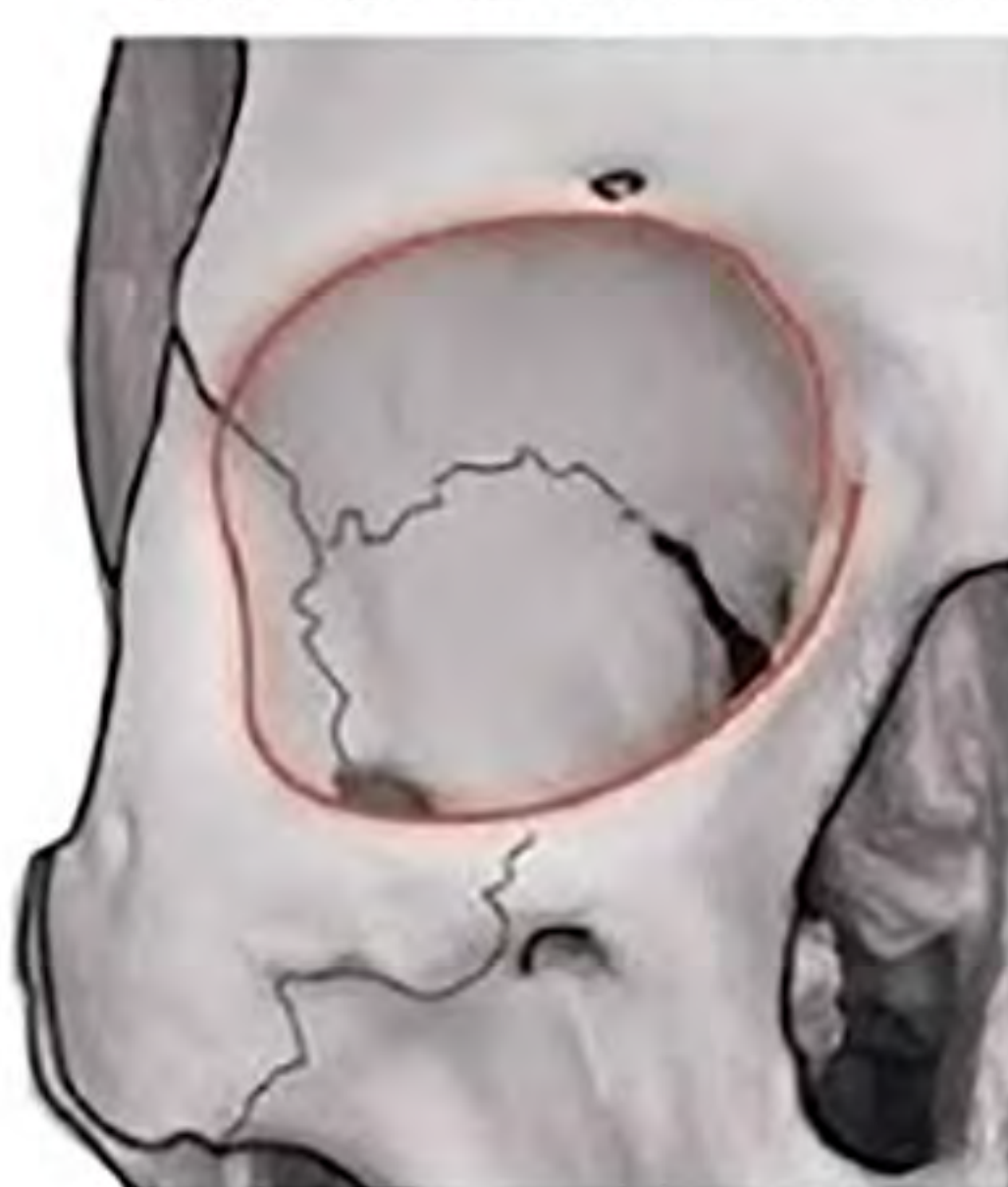

EUROPEAN CHILD



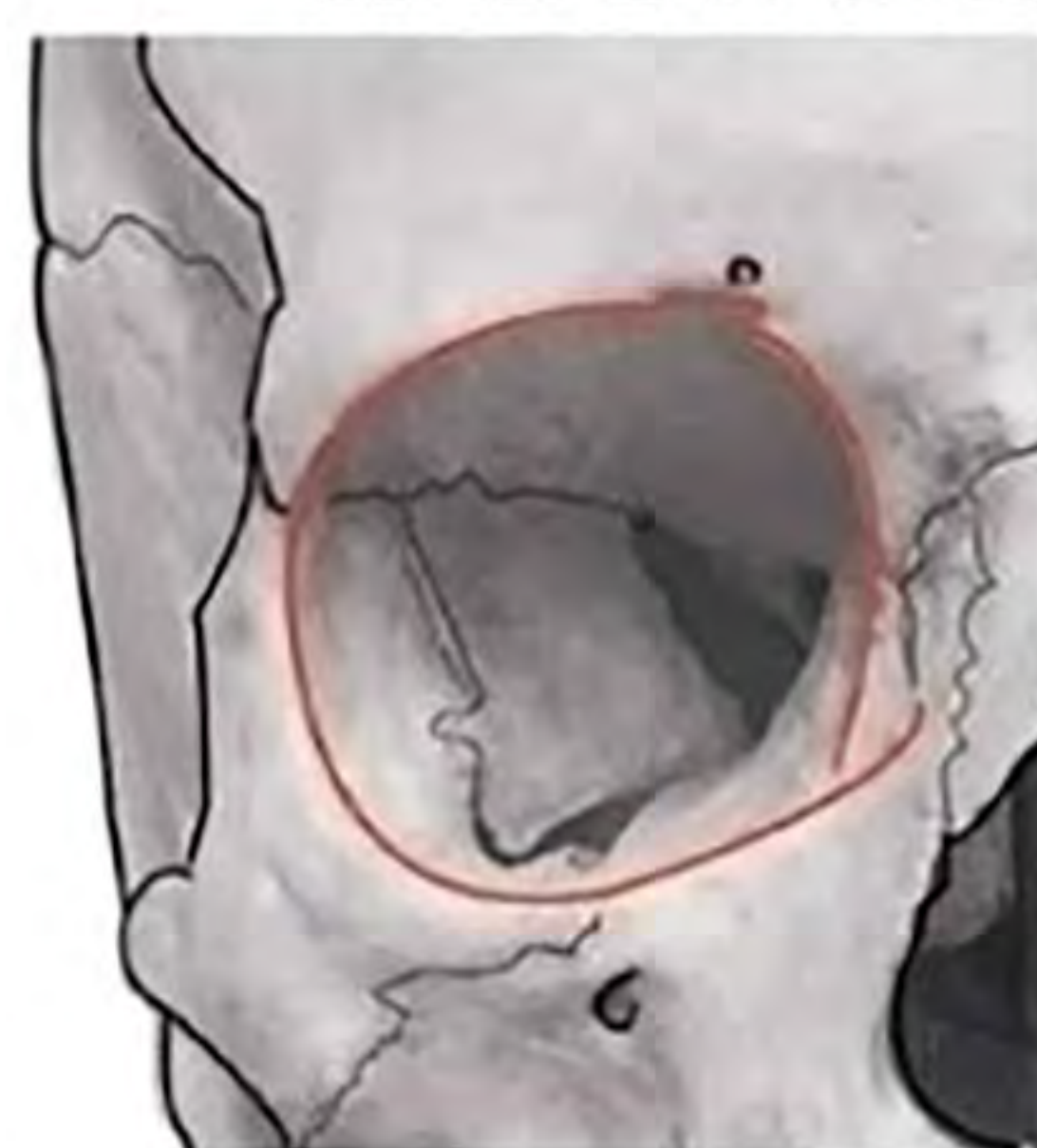

EUROPEAN ELDERLY MALE



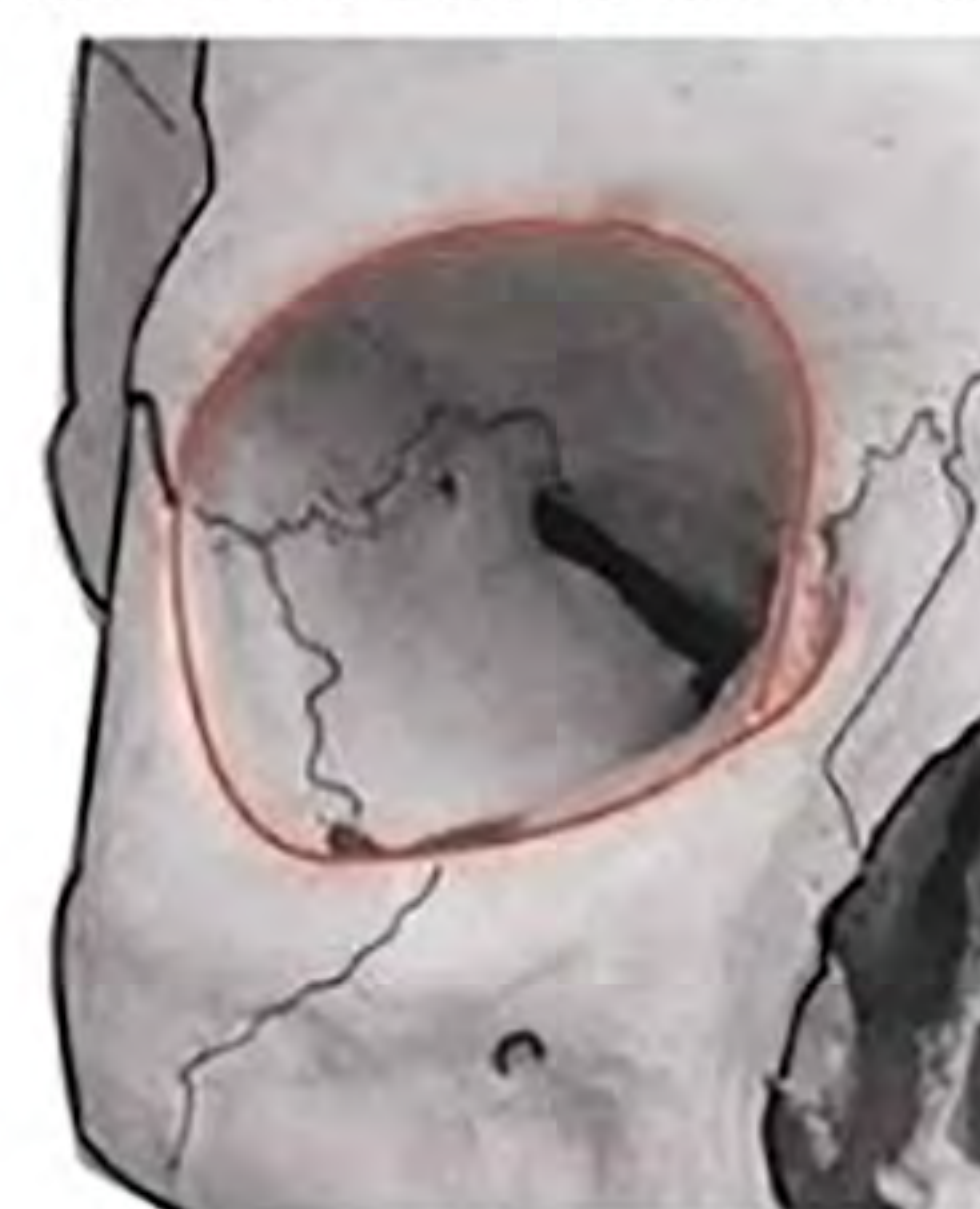

AUSTRALIAN MALE



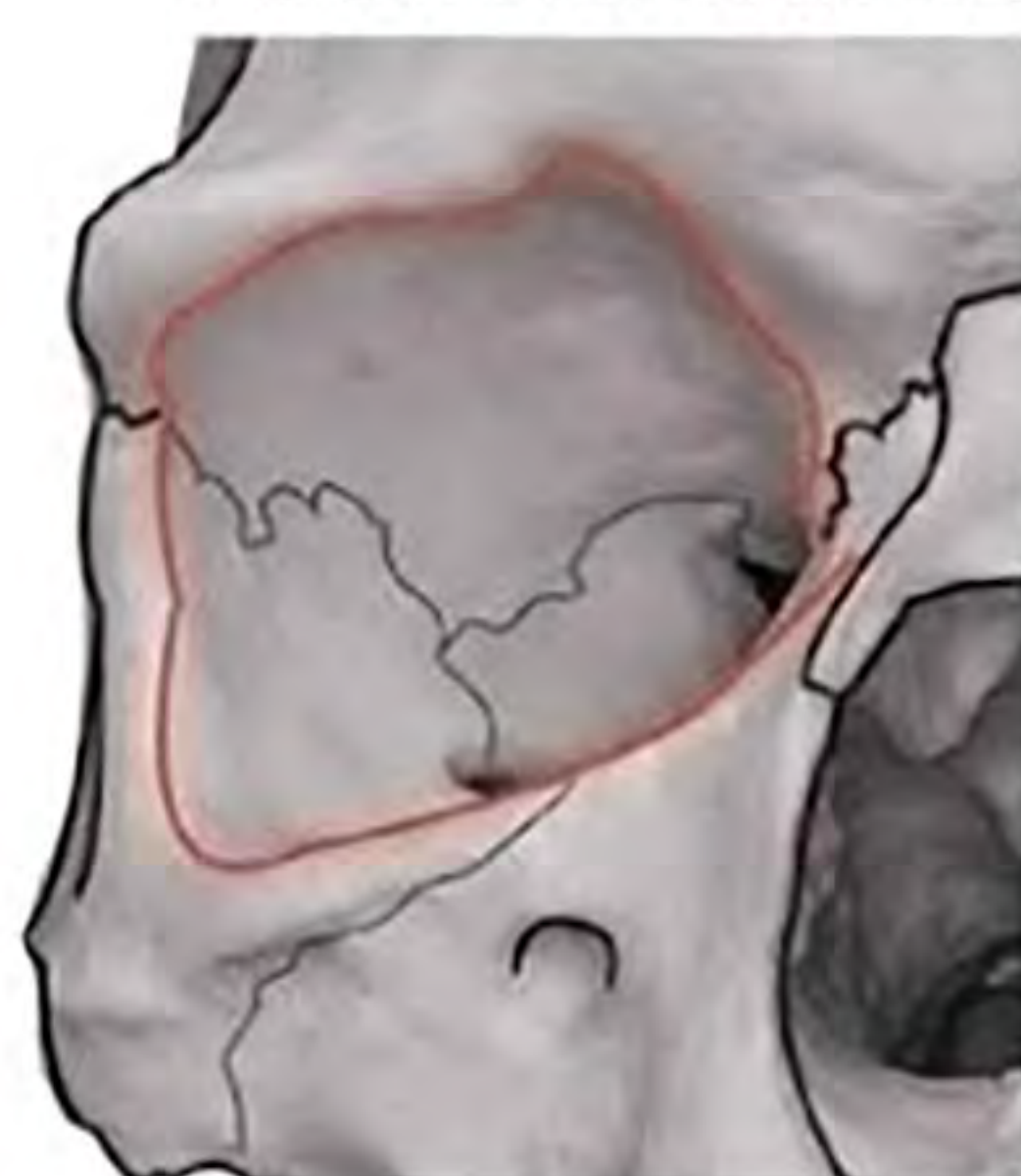

ROBUST ASIAN MALE



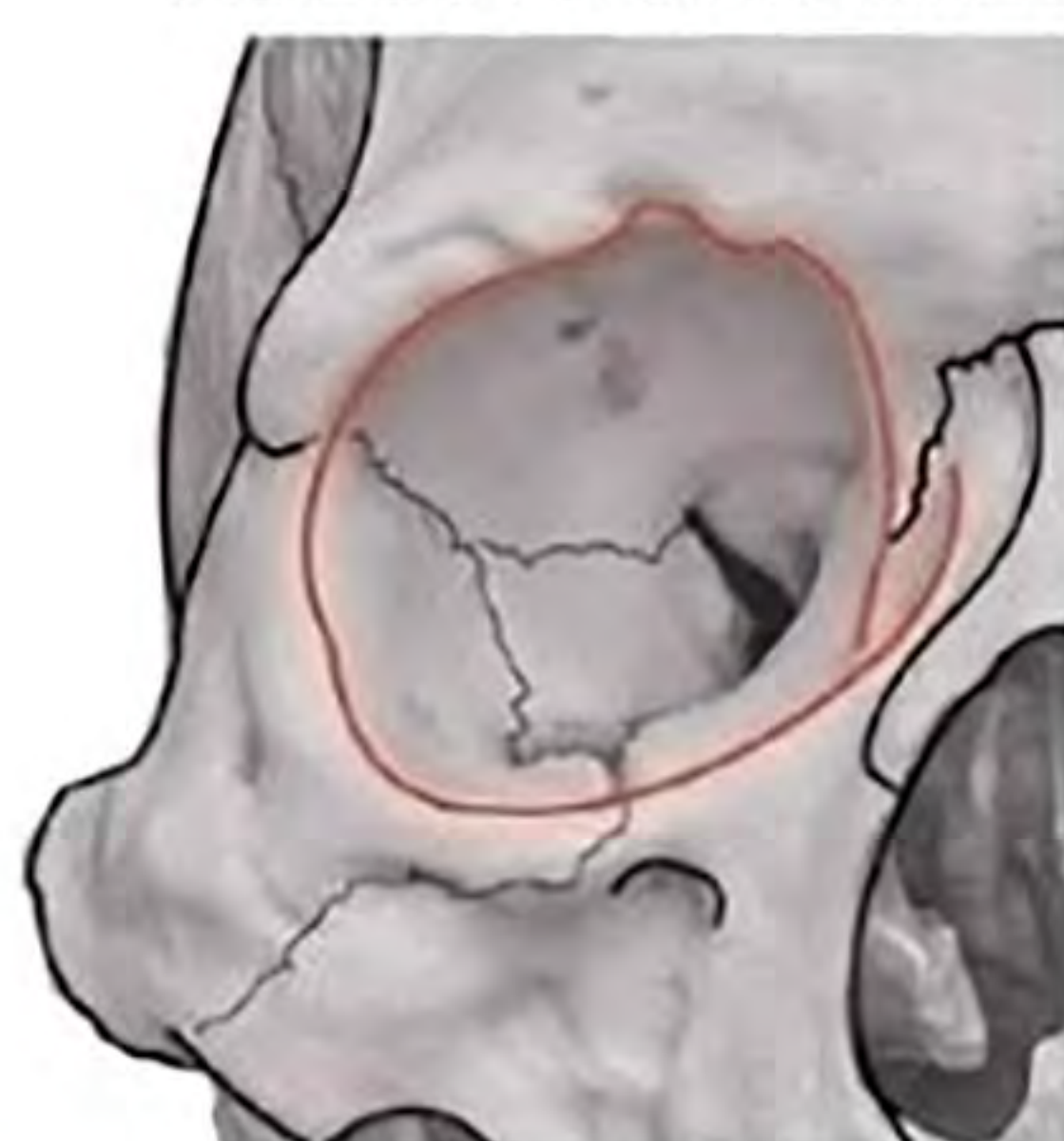

AFRICAN MALE



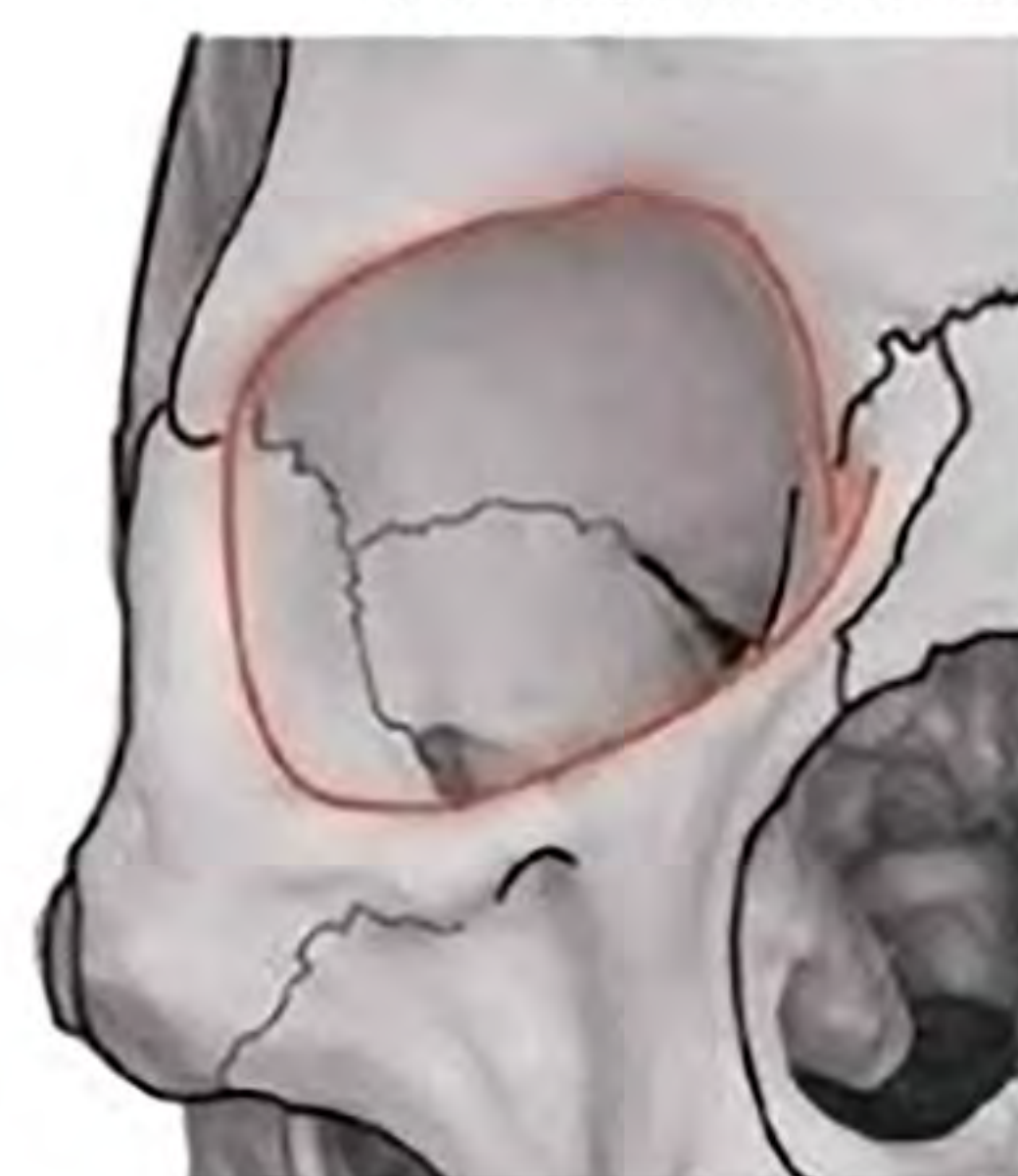

ASIAN MALE



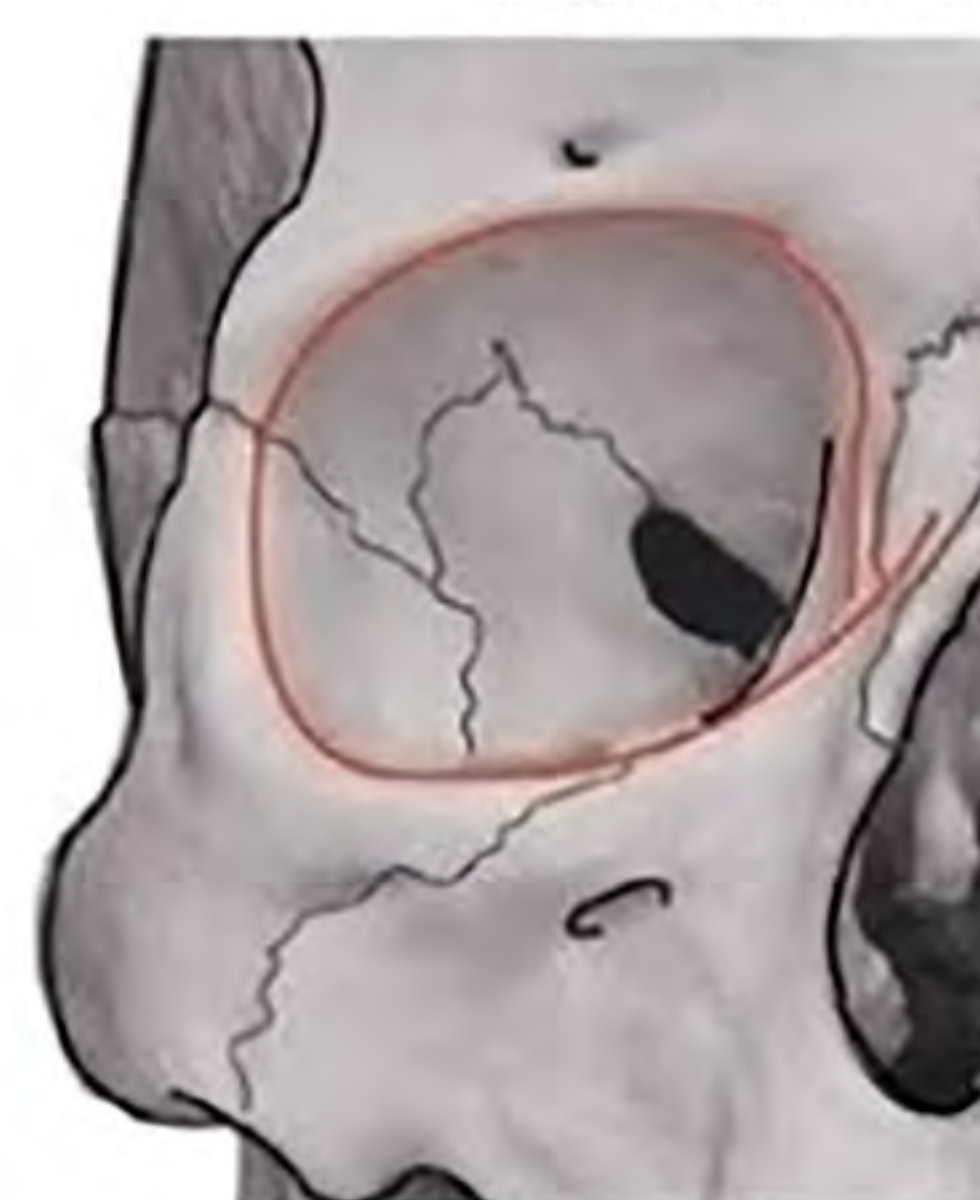

BONY LANDMARKS OF THE SKULL

ORBITAL MARGINS

FEMALE



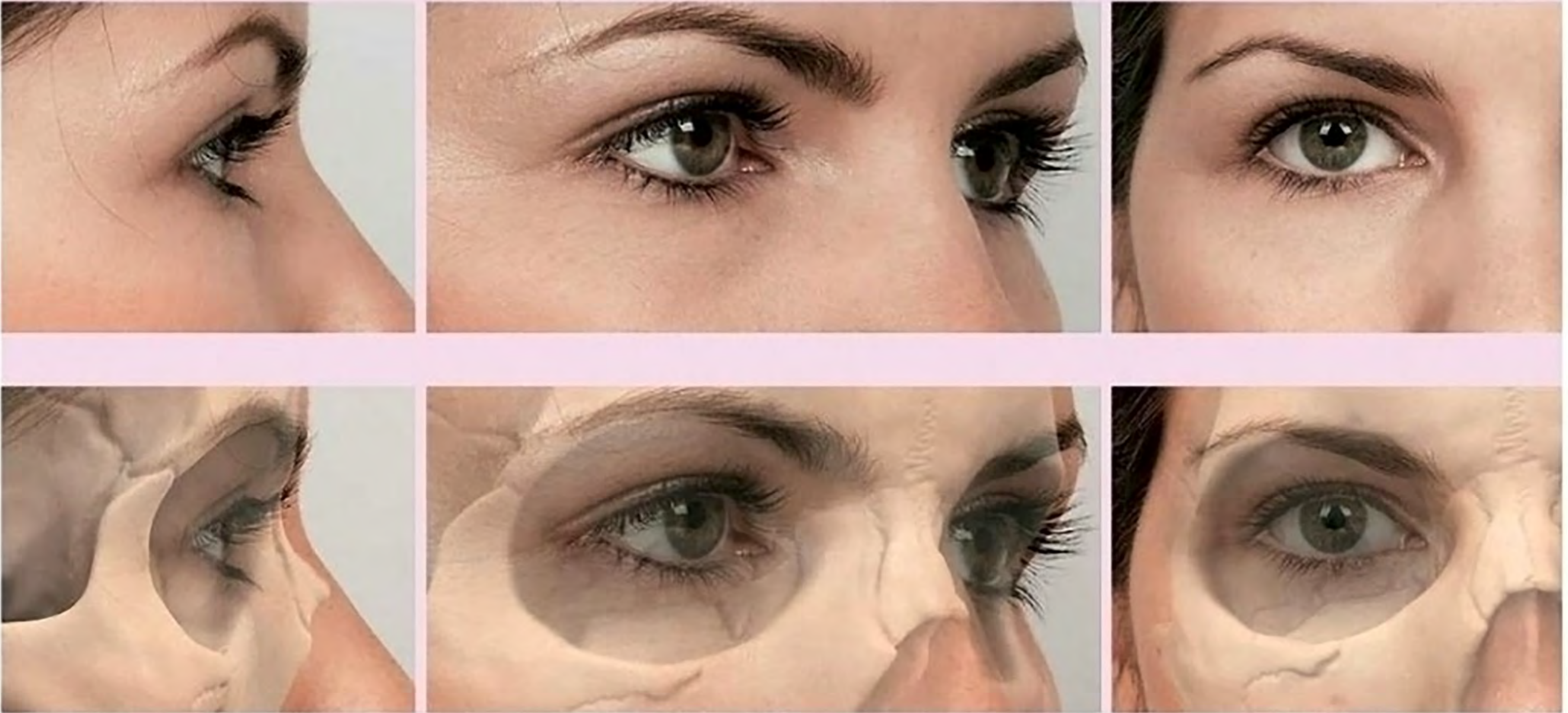

MALE



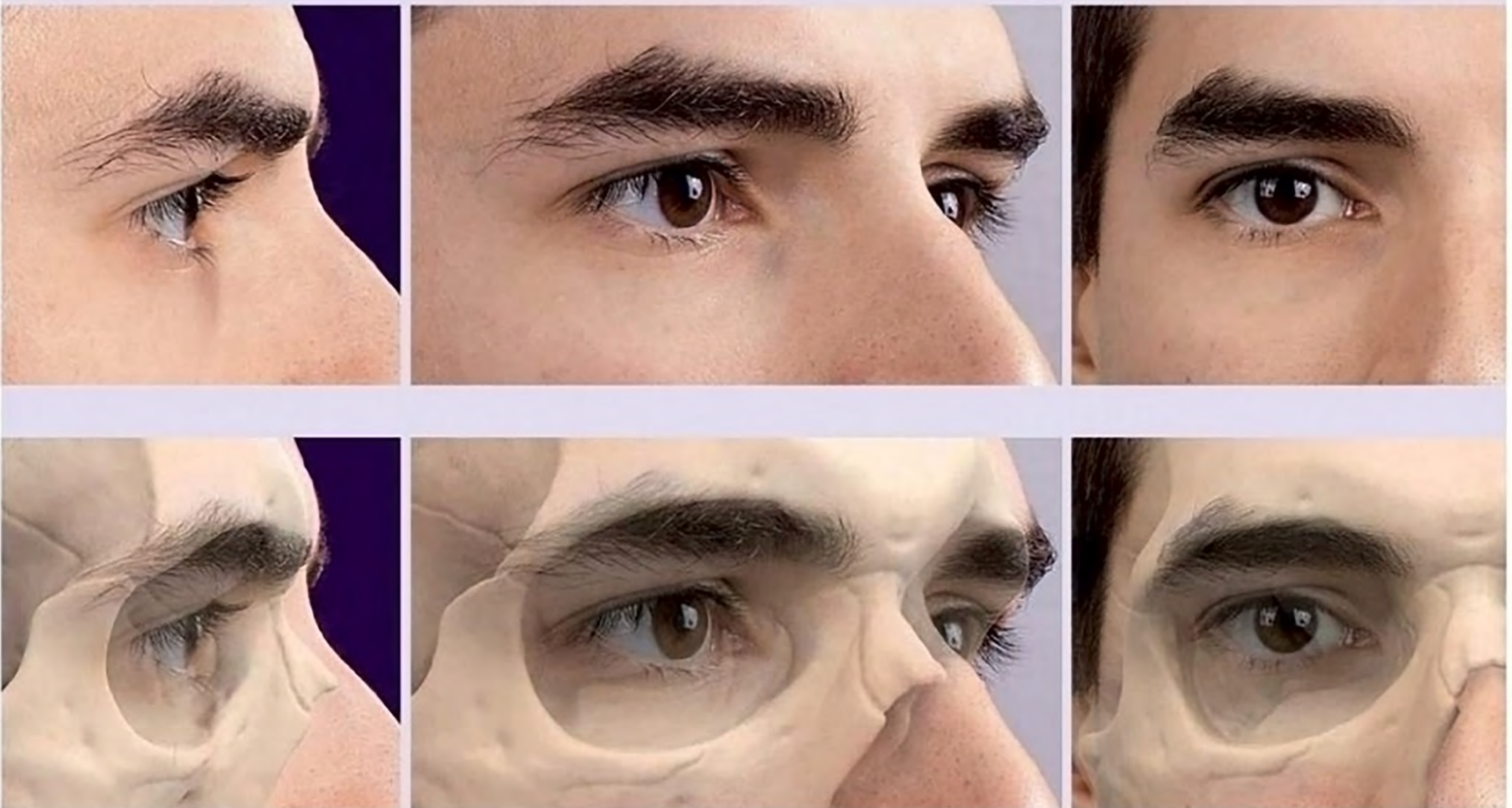

BONY LANDMARKS OF THE SKULL

TEMPORAL LINE

TEMPORAL LINES ARE CURVED RIDGES THAT ARE FOUND ON BOTH SIDES OF THE SKULL. ON REAL LIVE MODELS THIS LINE LOOKS LIKE A SINGLE RIDGE ON EACH SIDE, BUT, ACTUALLY, ON THE SKULL THERE ARE TWO LINES WITH ONE SITTING ABOVE THE OTHER, ALMOST PARALLEL. THE TOP LINE IS CALLED THE **SUPERIOR TEMPORAL LINE** BUT, ACTUALLY, IT IS WHERE THE TEMPORAL FASCIA (1) (a tough fan-shaped aponeurosis overlying the **temporalis muscle**) ATTACHES. AND THE LOWER ONE – THE **INFERIOR TEMPORAL LINE** – MARKS A PLACE OF ATTACHMENT FOR THE **TEMPORALIS MUSCLE** (2) ATTACHES AND BEGINS.

IN REALISTIC FIGURATIVE ART TERMS, THE TEMPORAL LINE IS USUALLY USED FOR THE **SUPERIOR TEMPORAL LINE**. THE TEMPORAL LINE RUNS ALONG THE SIDE OF THE HEAD ACROSS TWO SEPARATE **FRONTAL BONES** (3), WHICH FORM THE FOREHEAD, AND THE **PARIETAL BONES** (4) THAT FORM THE "ROOF" OF THE HEAD.

MOST OF THE **TEMPORAL LINE** IS OBSCURED BY HAIR (unless, of course, the individual in question is losing their hair) **TEMPORAL LINES** ARE LANDMARKS THAT CAN APPEAR PROMINENT ON OLDER MALES.



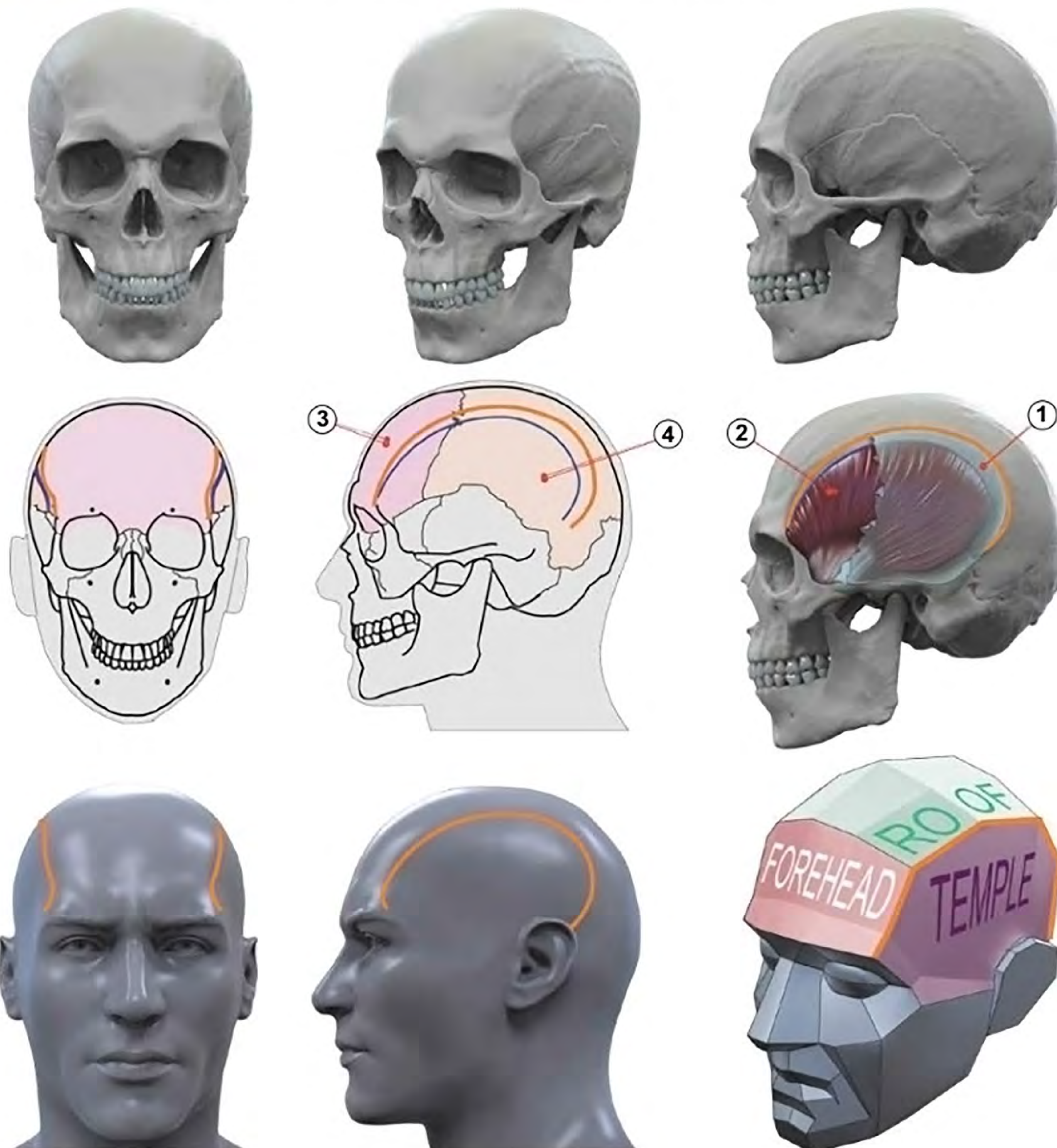

BONY LANDMARKS OF THE SKULL

TEMPORAL LINE



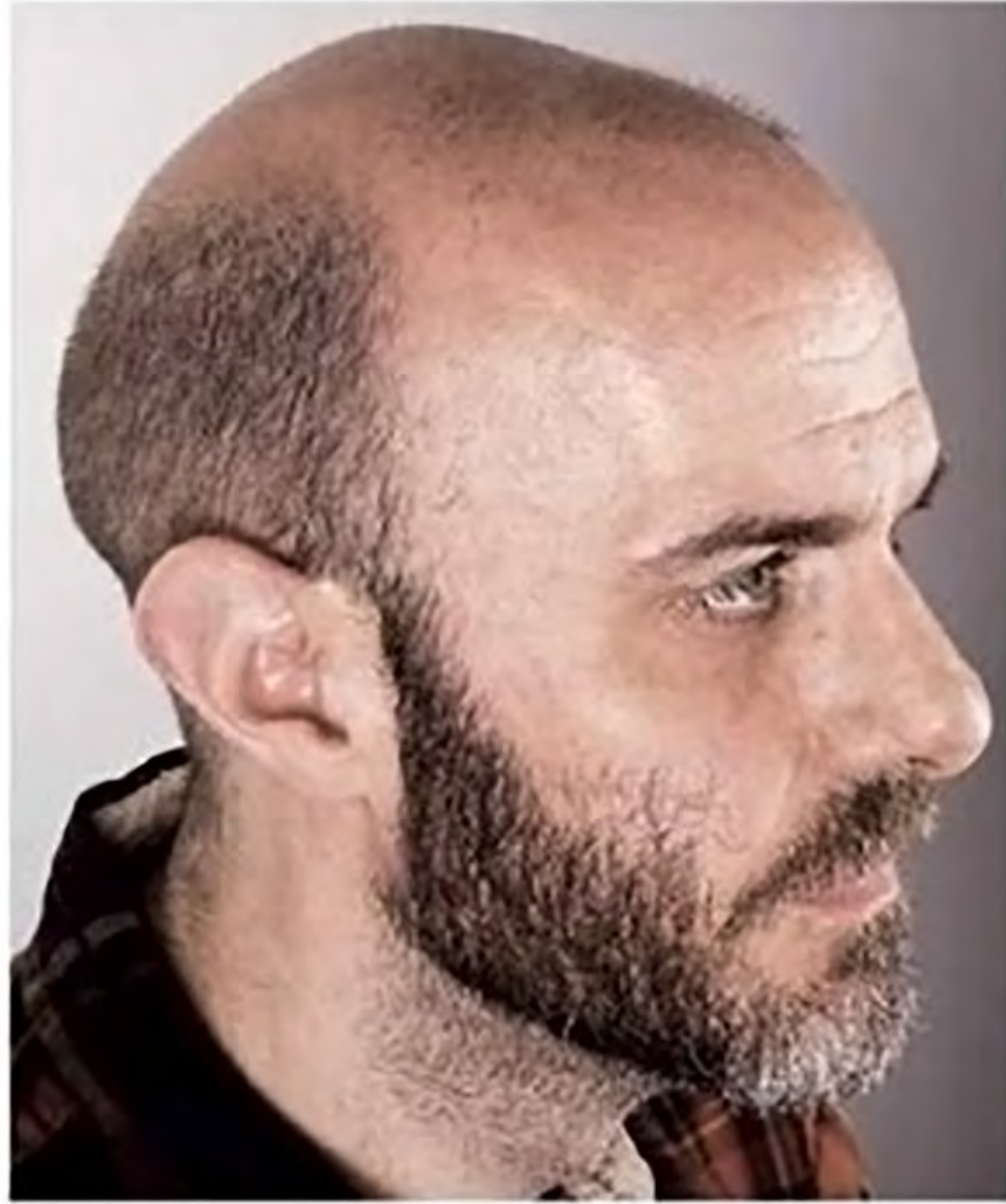

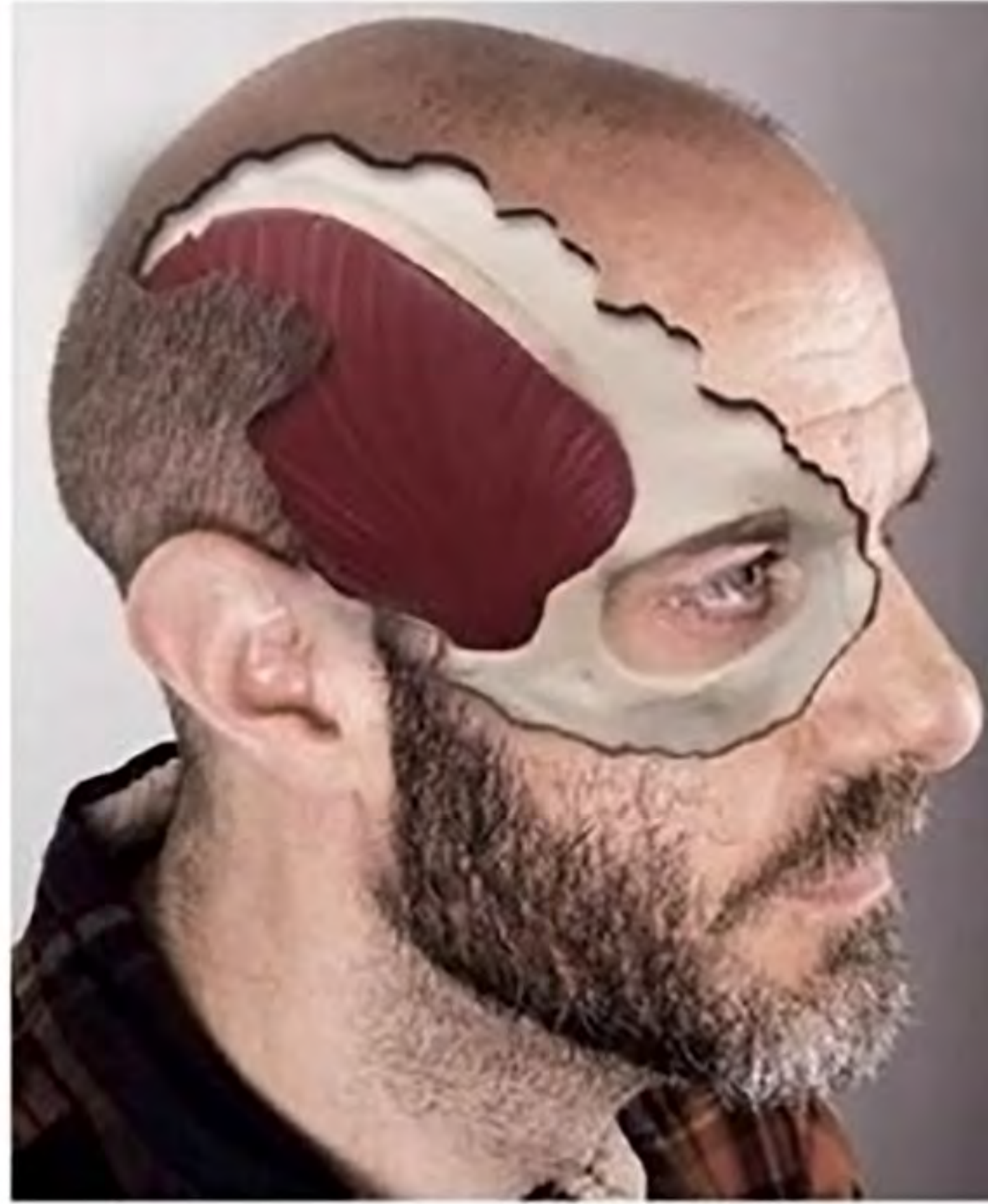

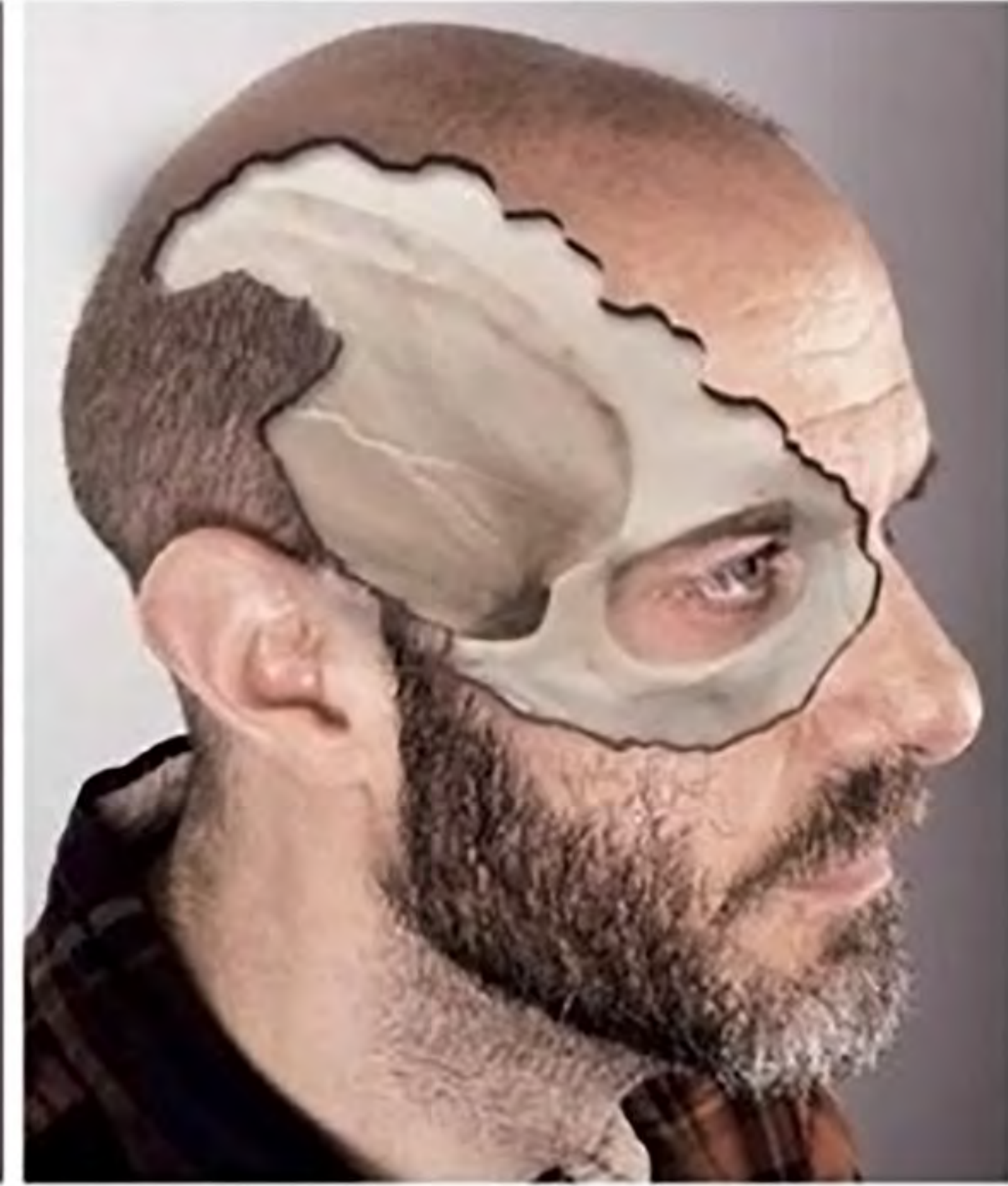

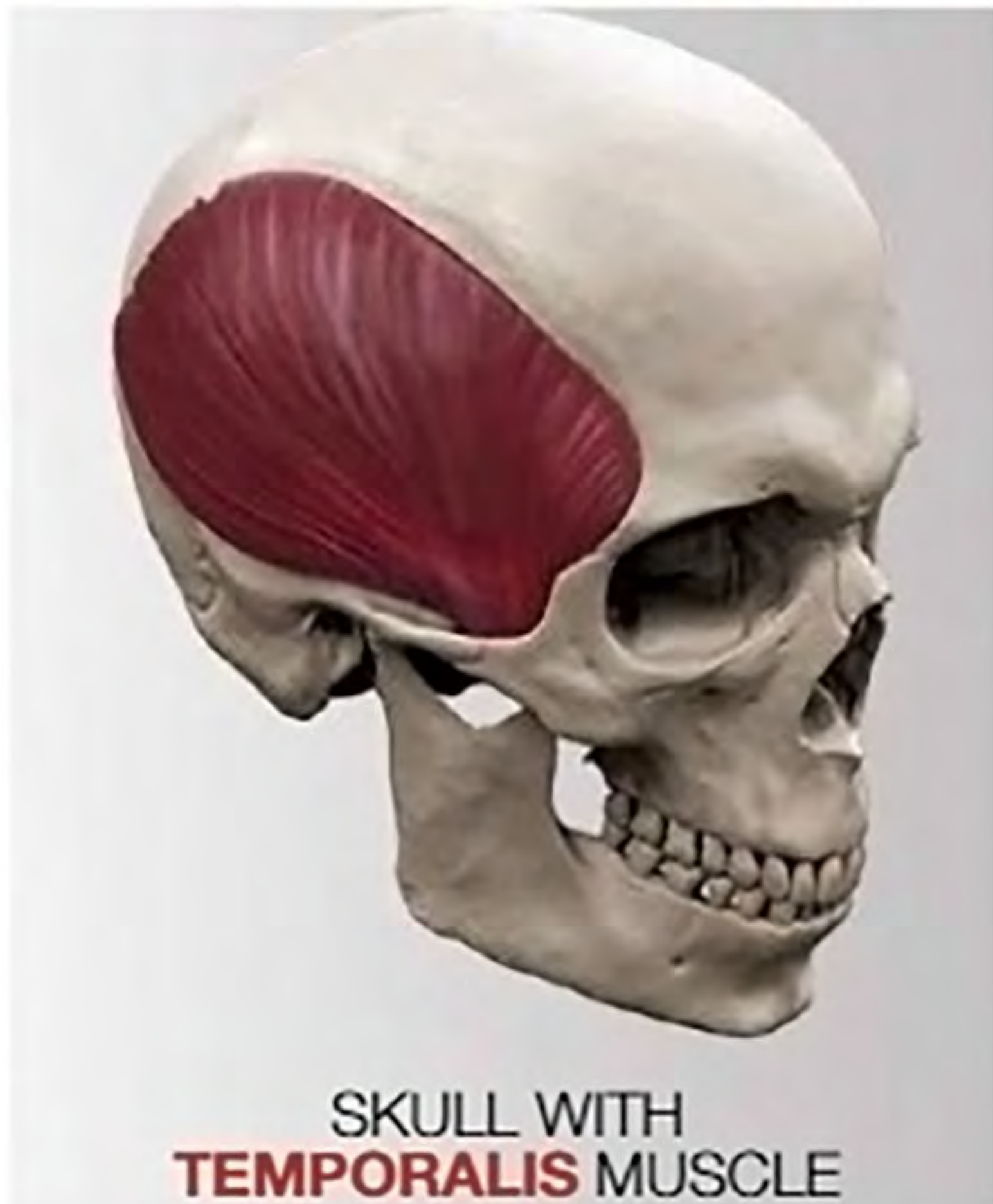

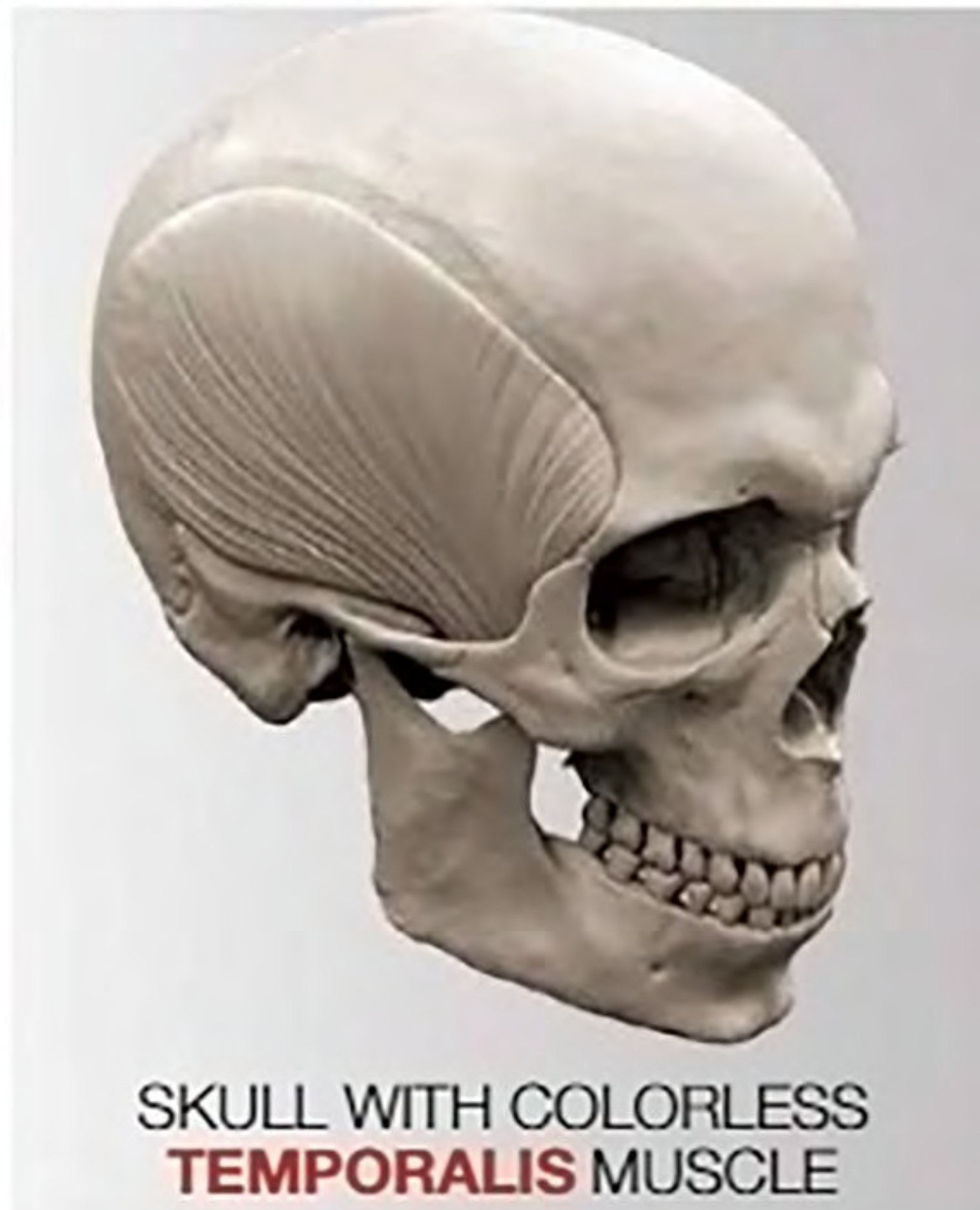

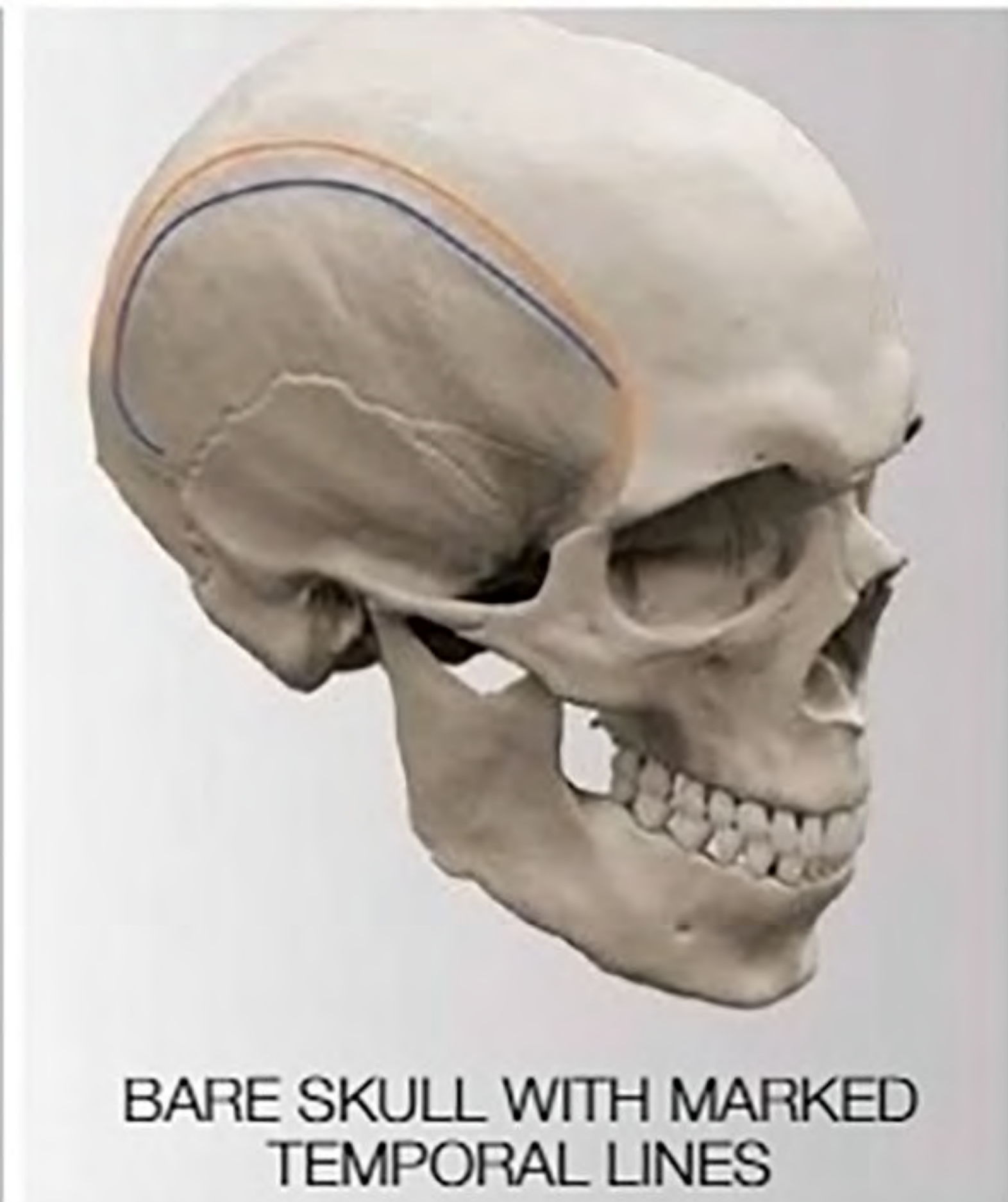

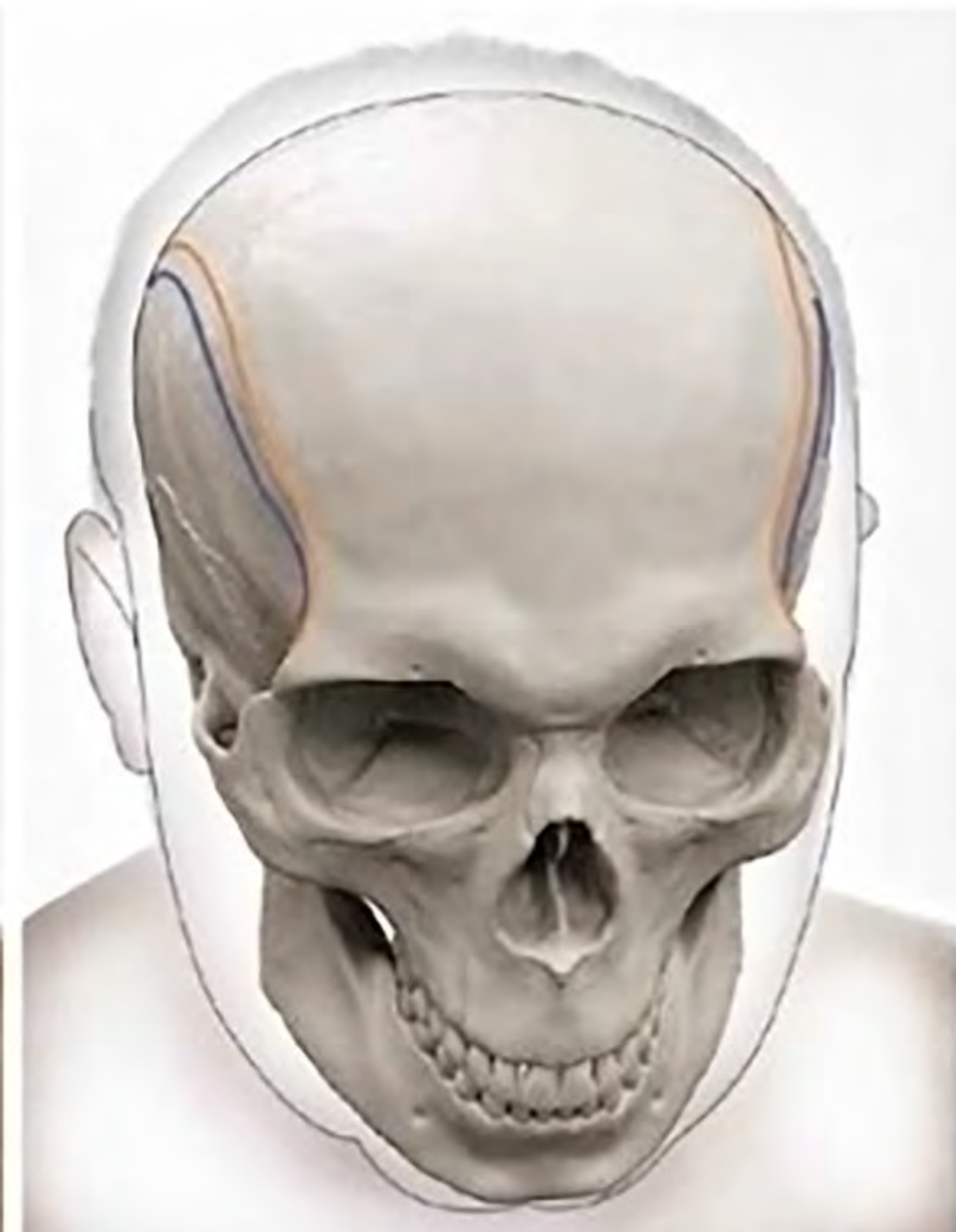

BONY LANDMARKS OF THE SKULL

NASAL BONES, NASAL APERTURE AND ANTERIOR NASAL SPINE

- (1) **NASAL BONES** ARE TWO SMALL, OBLONG BONES THAT VARY IN SIZE AND FORM IN DIFFERENT INDIVIDUALS. THESE BONES ARE MOSTLY RESPONSIBLE FOR THE SHAPE OF THE NOSE.
- (2) **ANTERIOR NASAL APERTURE (Pyriform aperture)** IS USUALLY A PEAR-SHAPED, BONY INLET OF THE NOSE, WHICH IS FORMED BY THE **NASAL** (1) AND MAXILLARY BONES.
- (3) **ANTERIOR NASAL SPINE** IS A SHARP, BONY PROCESS OF THE MAXILLA AT THE LOWER MARGIN OF THE **NASAL APERTURE** (2). IT AFFECTS THE **COLUMELLA-LABIAL ANGLE** (4) NOT THE SIZE OF THE NOSE.



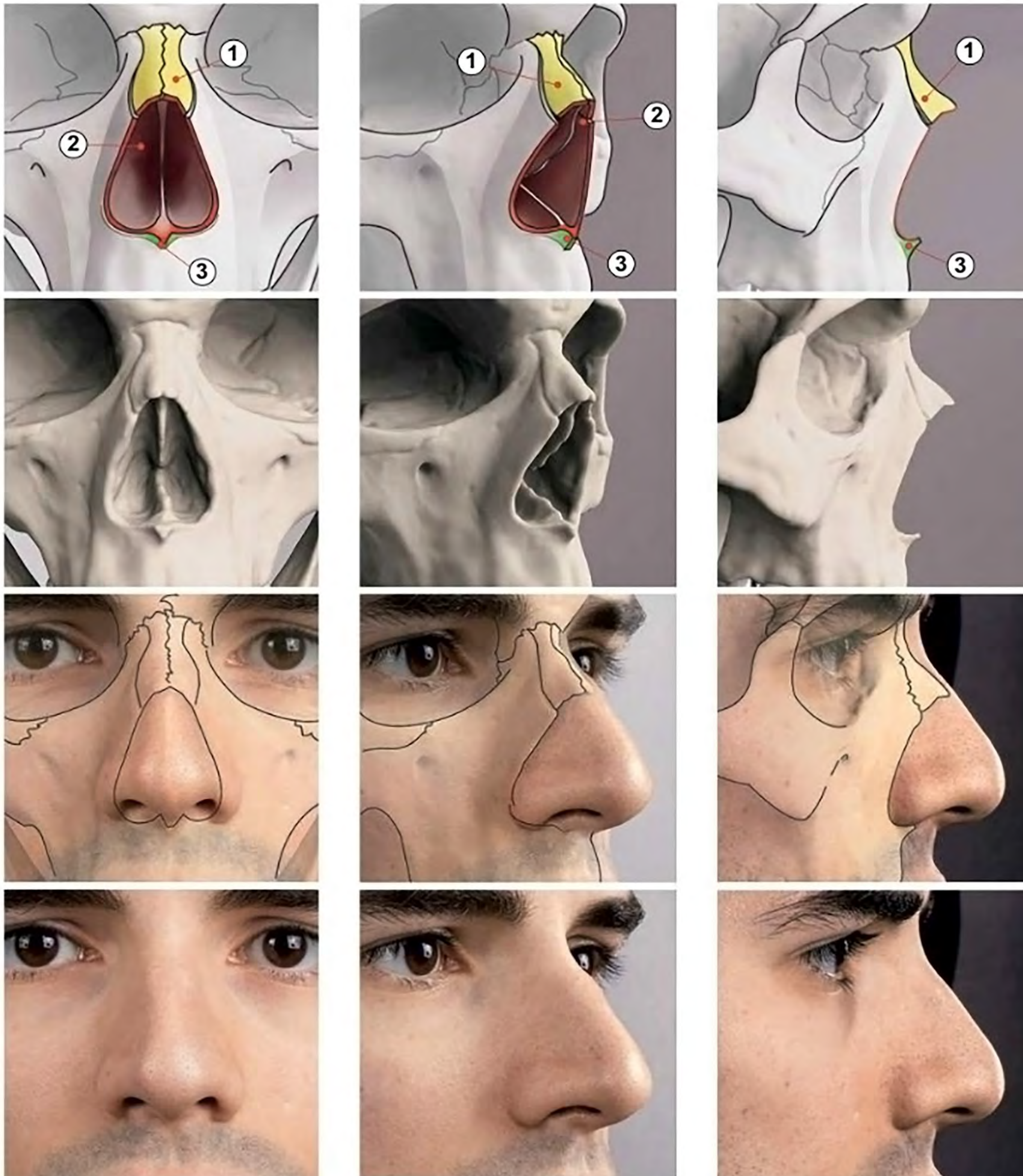

BONY LANDMARKS OF THE SKULL

NASAL BONES, NASAL APERTURE AND ANTERIOR NASAL SPINE

GENERALIZED DIFFERENCES IN SHAPES OF **NASAL APERTURES** (2) BETWEEN INDIVIDUALS OF DIFFERENT REGIONAL ANCESTRIES.



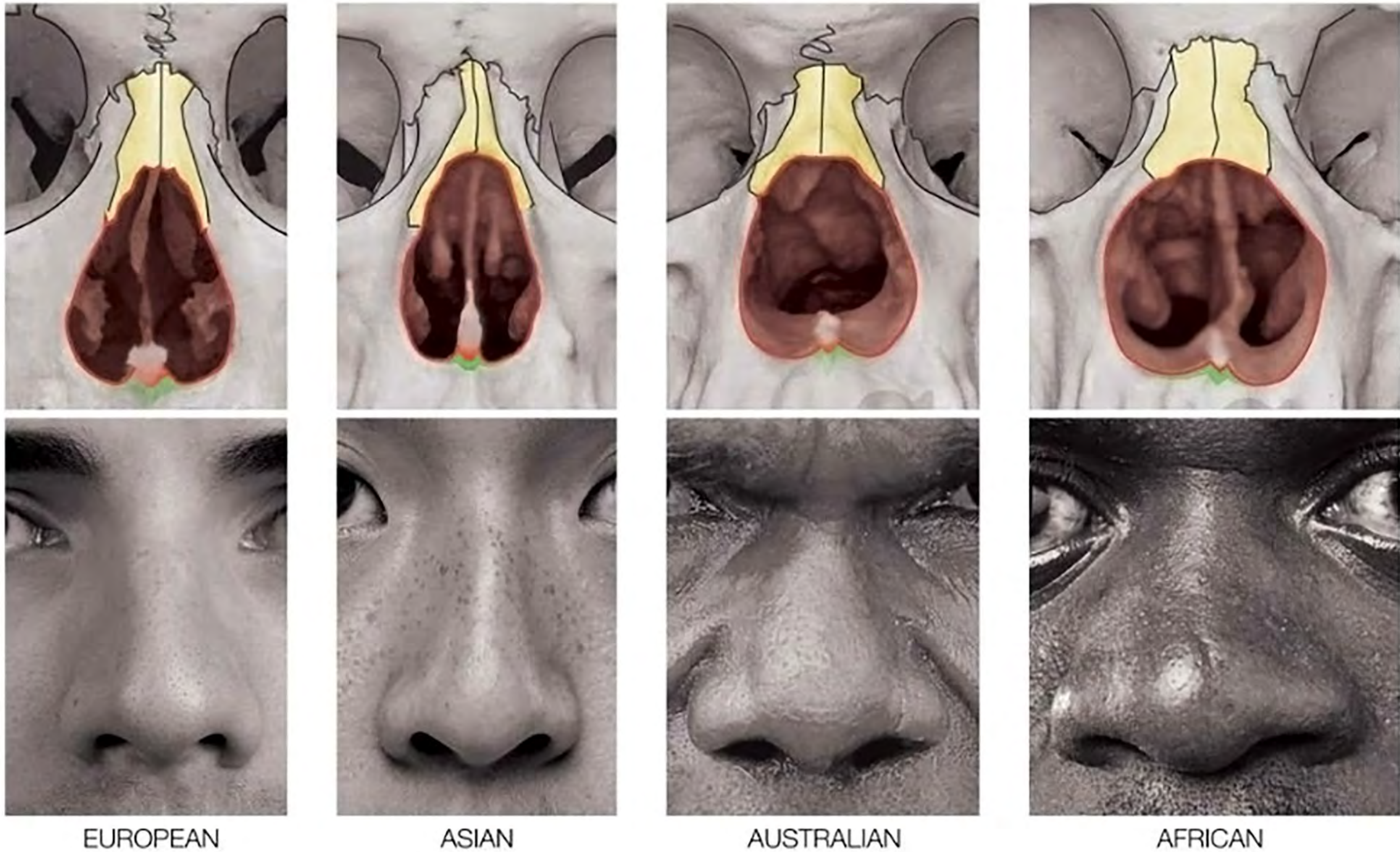

RELATIONS BETWEEN BONY STRUCTURE AND SOFT TISSUE WITHIN INDIVIDUAL MORPHOLOGICAL VARIABILITIES



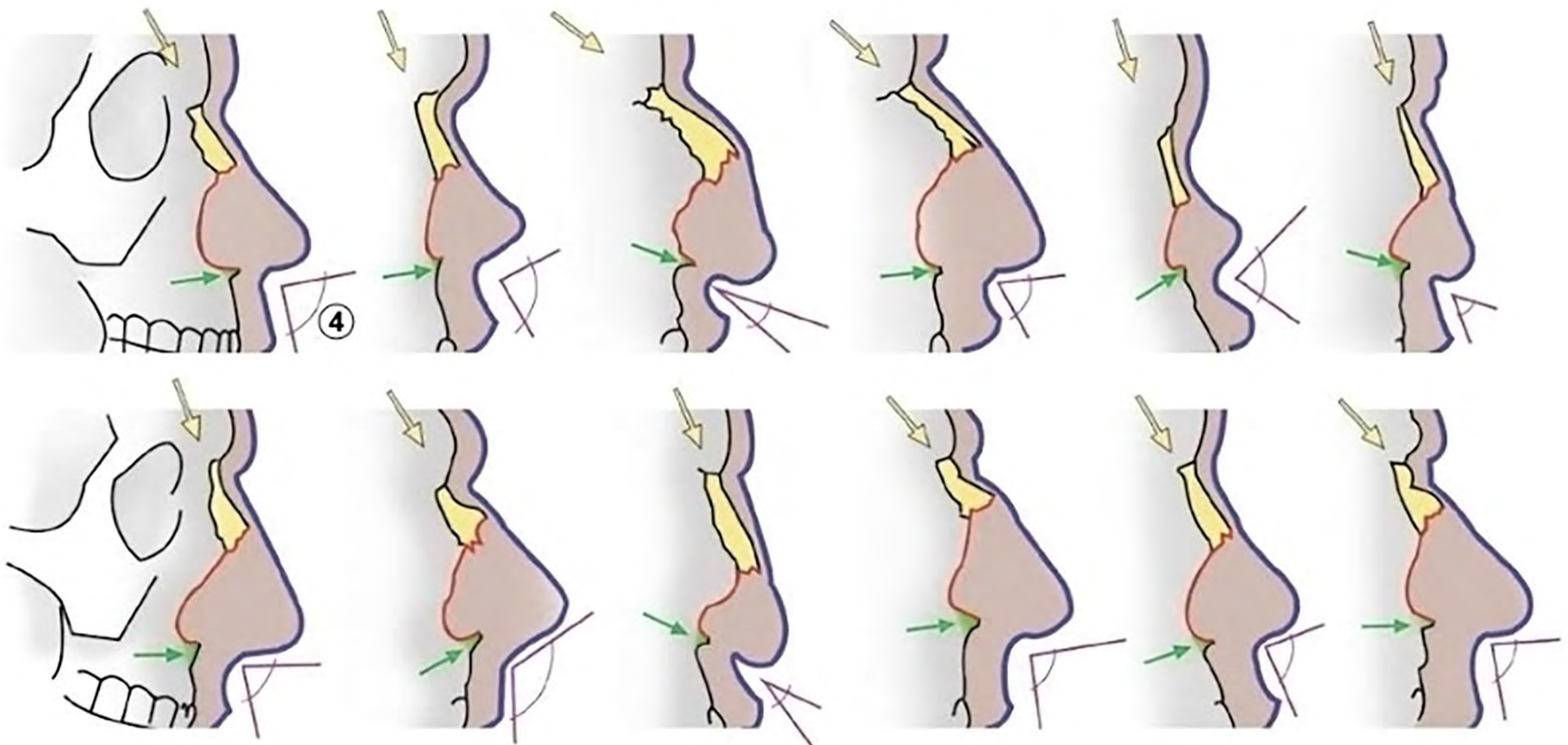

BONY LANDMARKS OF THE SKULL

GONIAL ANGLE OF THE MANDIBLE

GONIAL ANGLE IS THE ANGLE FORMED BY THE JUNCTION OF THE **POSTERIOR** AND **LOWER BORDERS** OF THE MANDIBLE



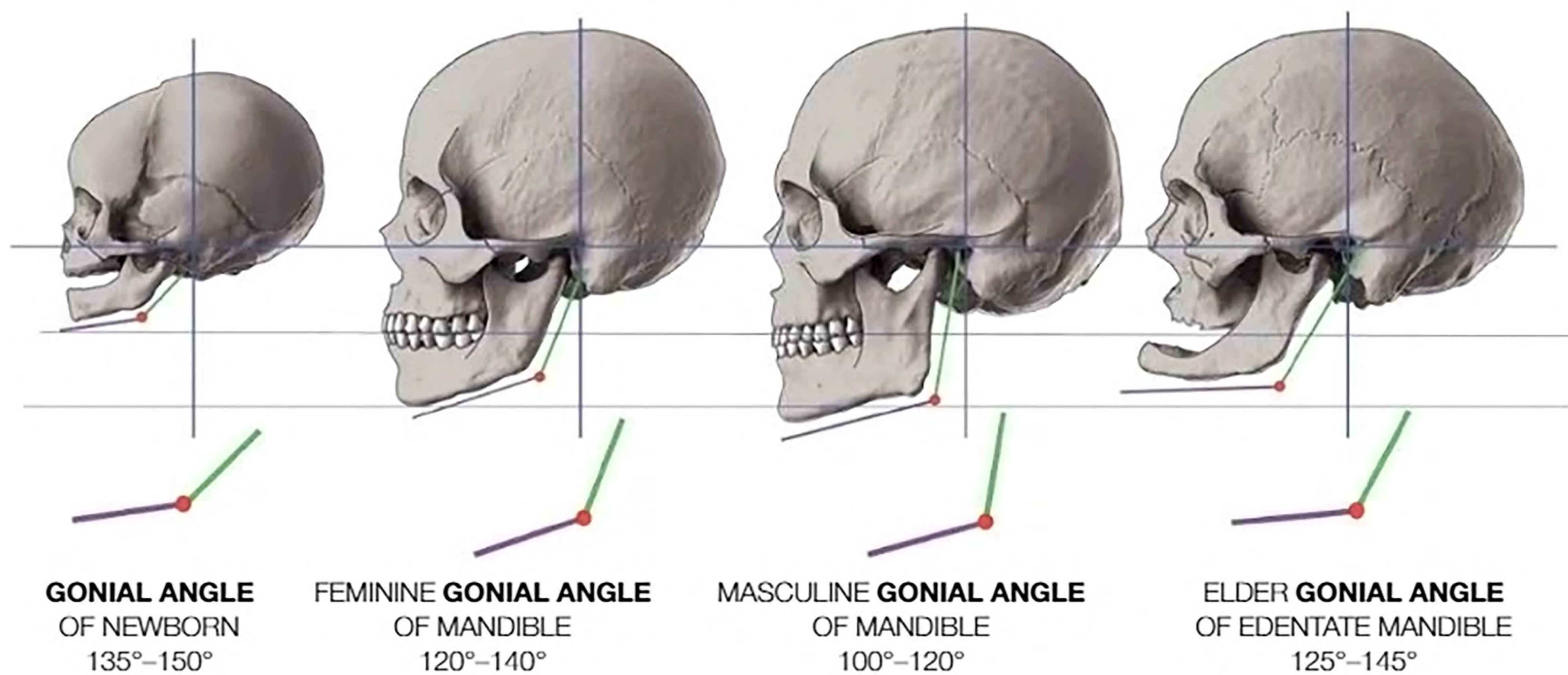

FEMININE AND MASCULINE GONIAL ANGLE



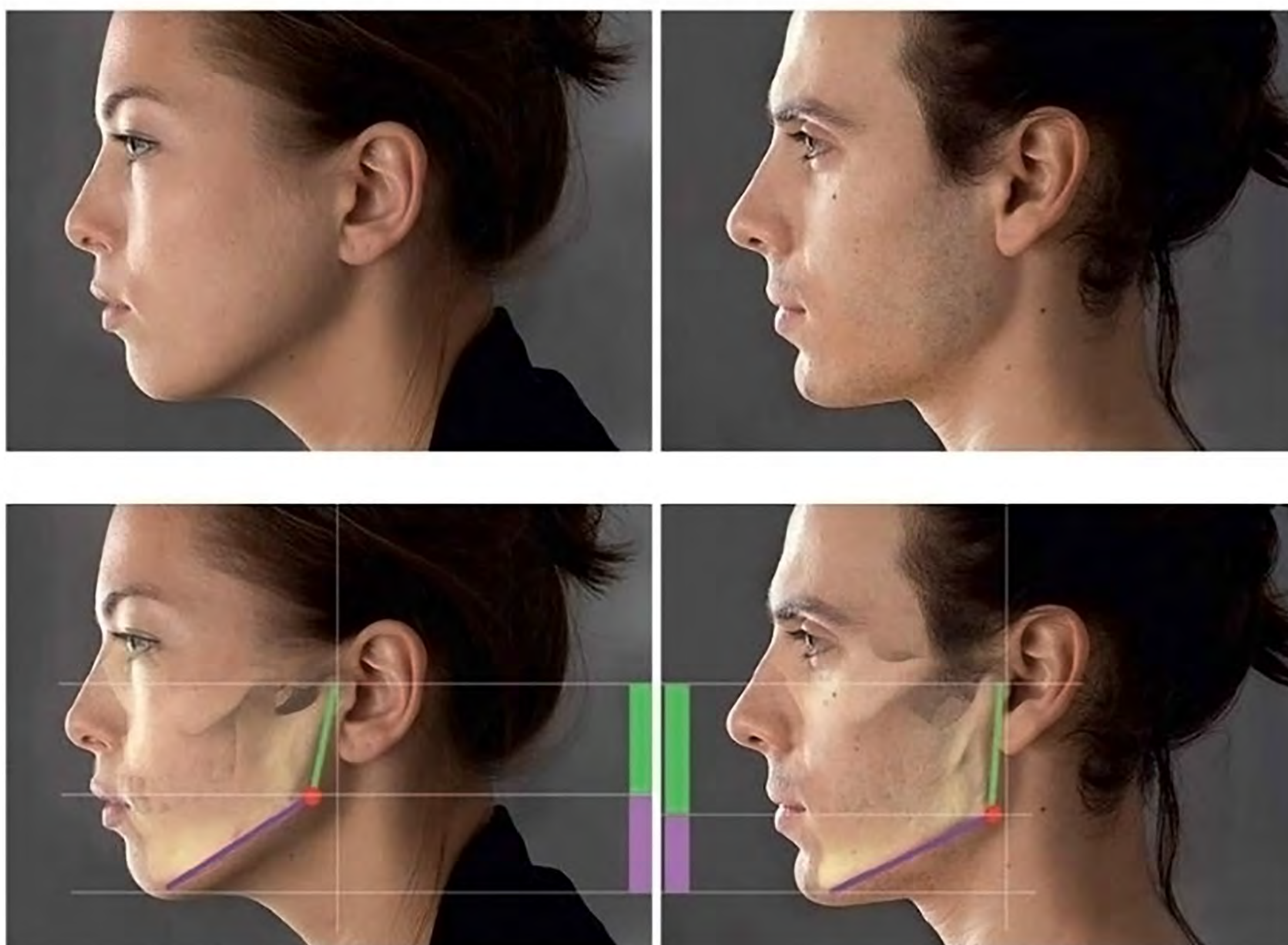

BONY LANDMARKS OF THE SKULL

GONIAL ANGLE OF THE MANDIBLE

NEWBORN



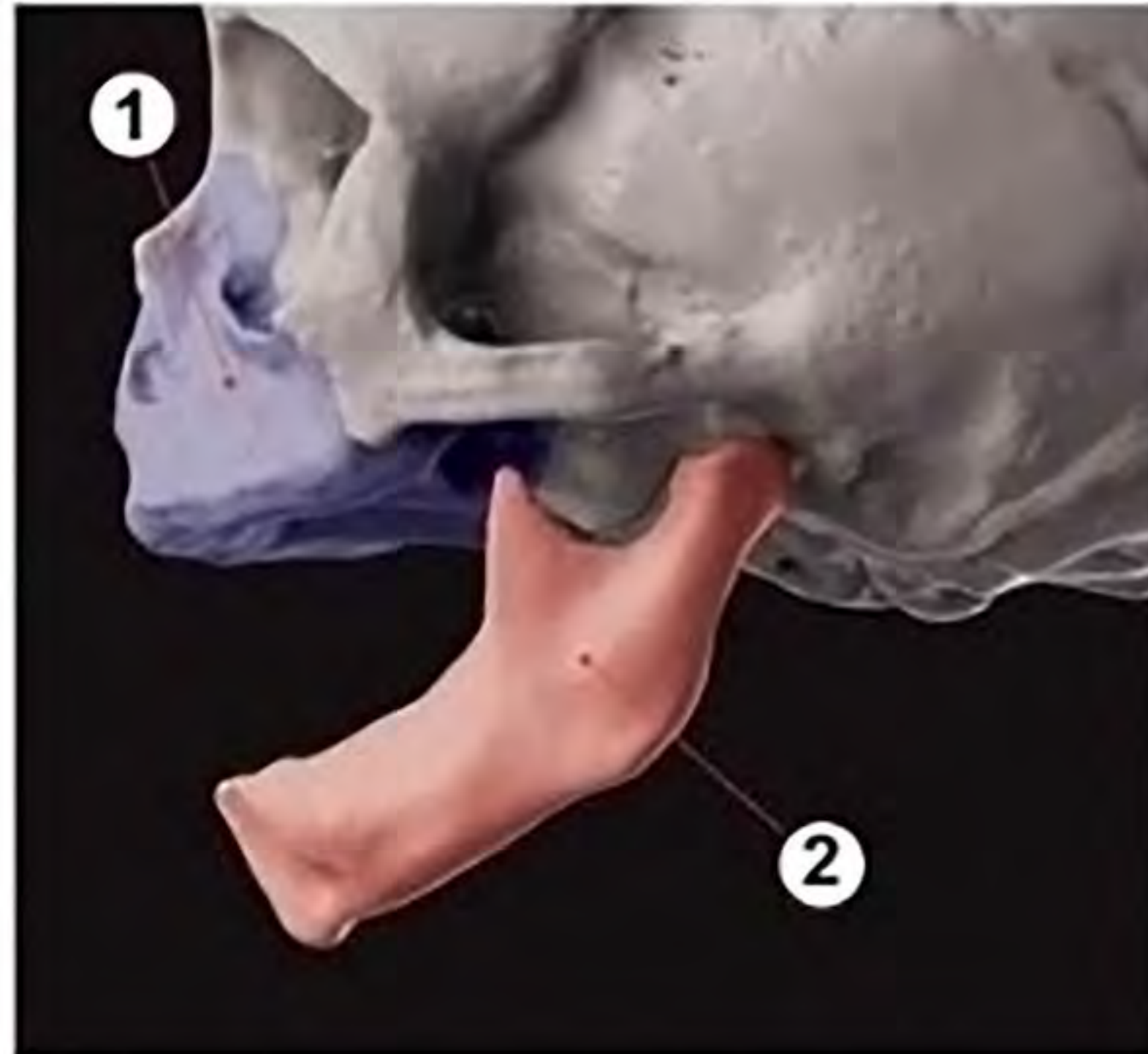

ADULT



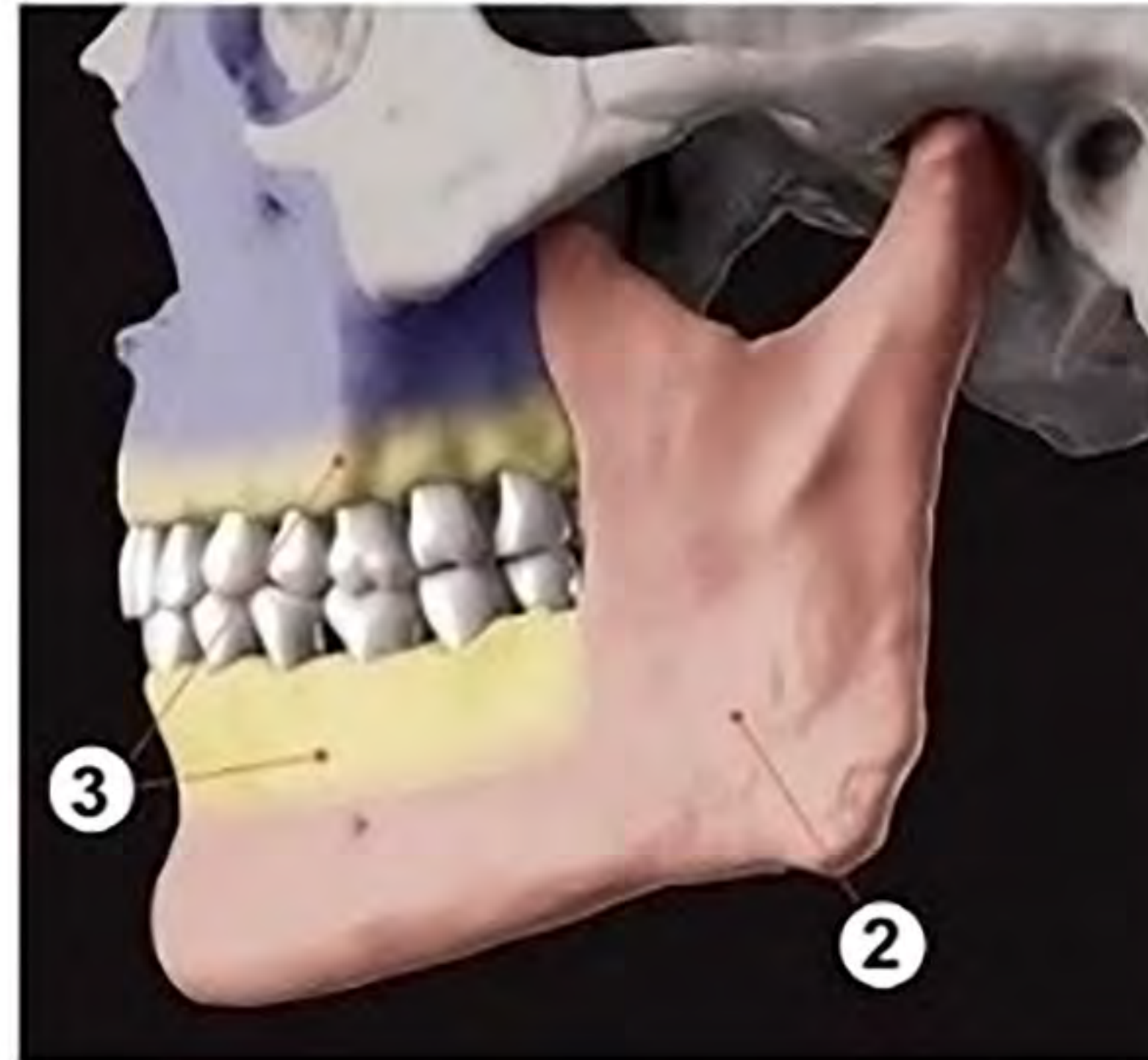

EDENTATED ELDERLY



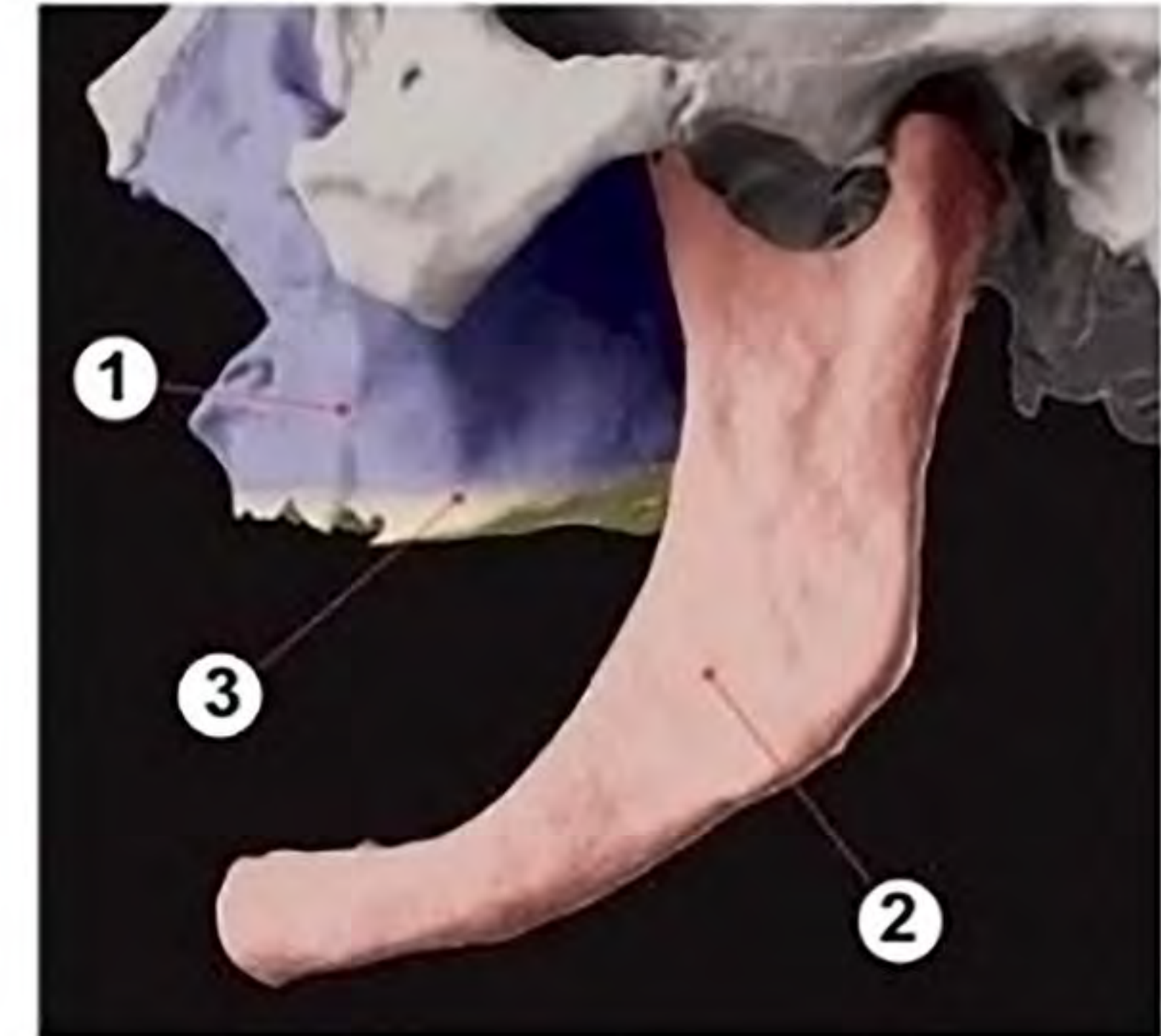

① MAXILLA

② MANDIBLE

③ ALVEOLAR PROCESSES

WHY DO ELDERLY TOOTHLESS PEOPLE HAVE PROTRUDING CHINS?

WHEN TEETH ARE LOST, THE LACK OF STIMULATION CAUSES LOSS (melting) OF ALVEOLAR PROCESSES AND AN INCREASE IN **GONIAL ANGLE**. THIS IS A WELL-RECOGNIZED FEATURE OF MANDIBULAR AGING IN THE EDENTATE PERSON. HOWEVER, THE HEIGHT OF THE **POSTERIOR BORDER (Ramus)** AND LENGTH OF **LOWER BORDERS (Body of Mandible)** REMAINS THE SAME.



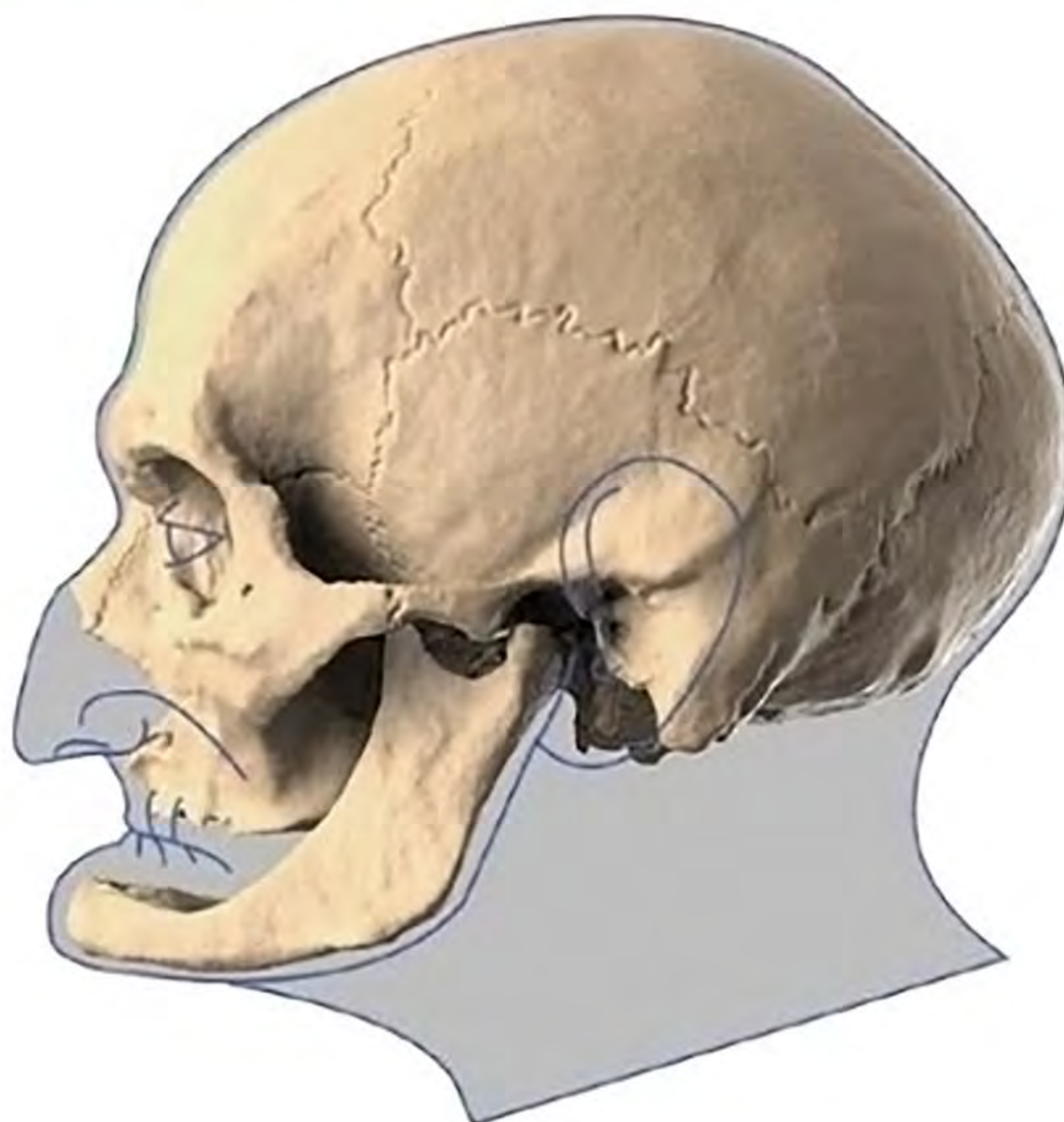

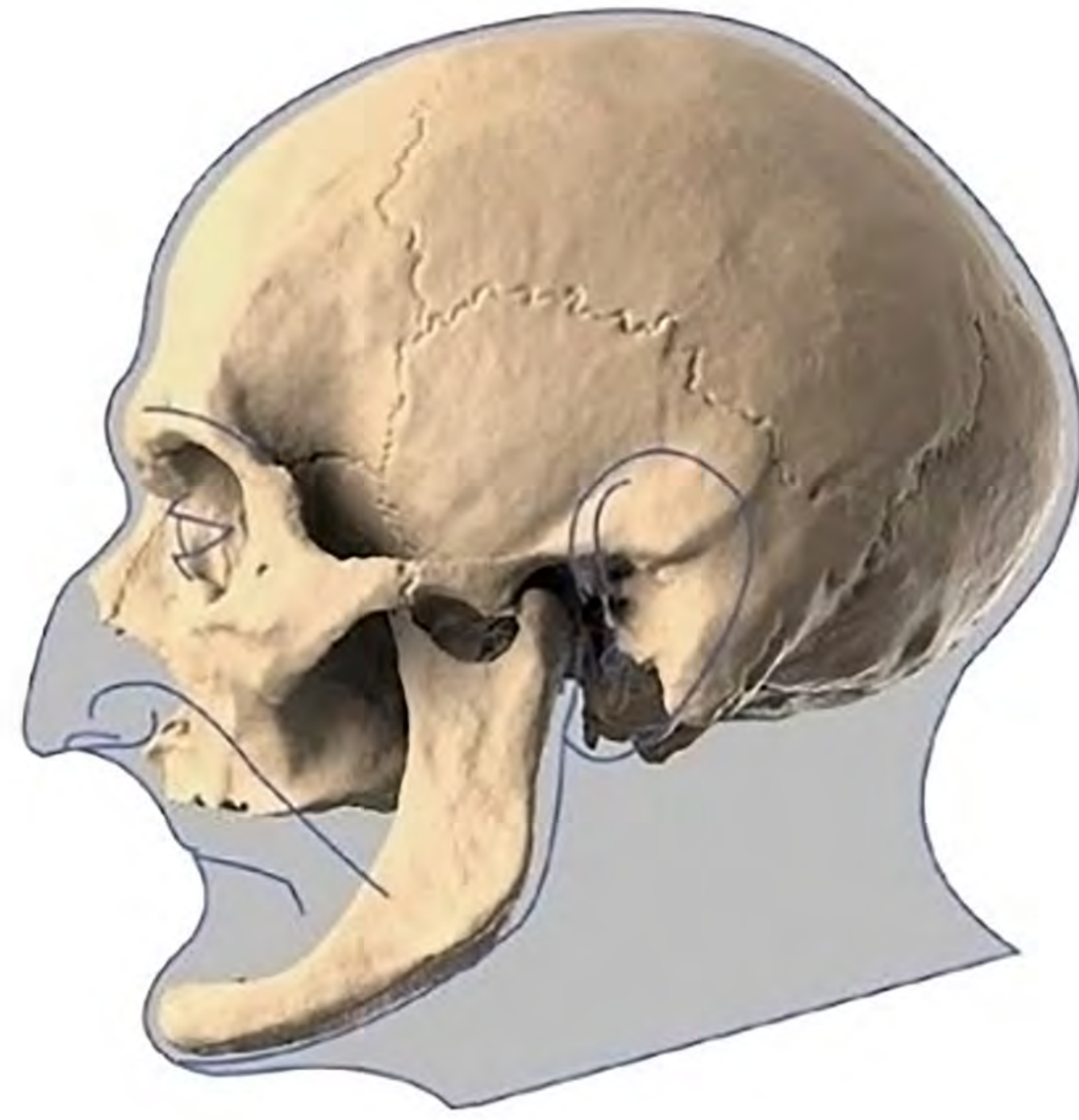

NO TOOTH LOSS



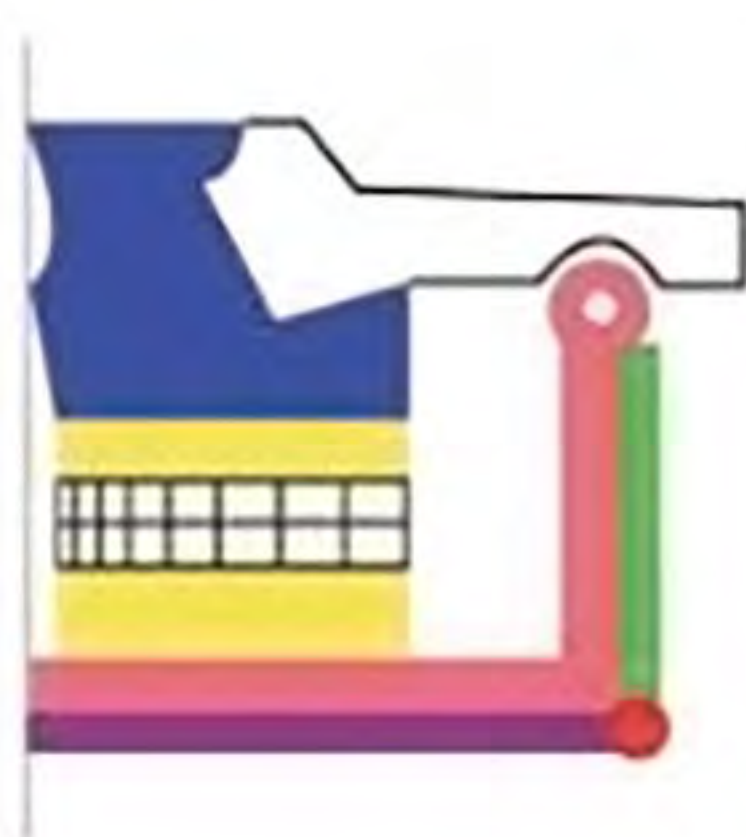

TOOTH AND BONE VOLUME LOSS



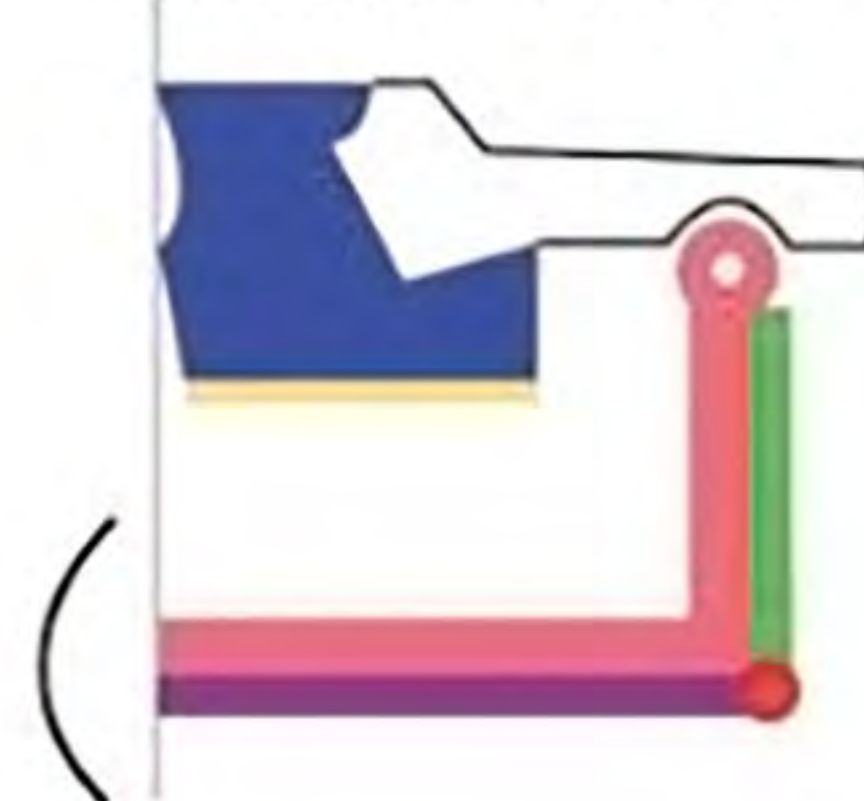

INCREASE IN THE GONIAL ANGLE

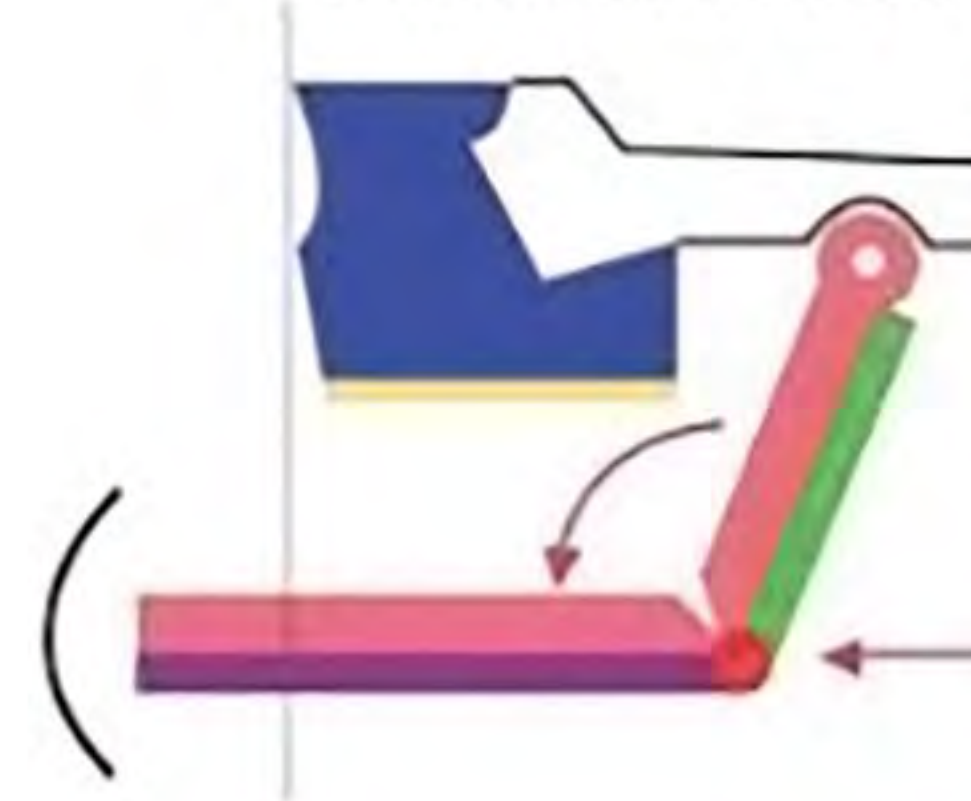

PROTRUDING CHIN



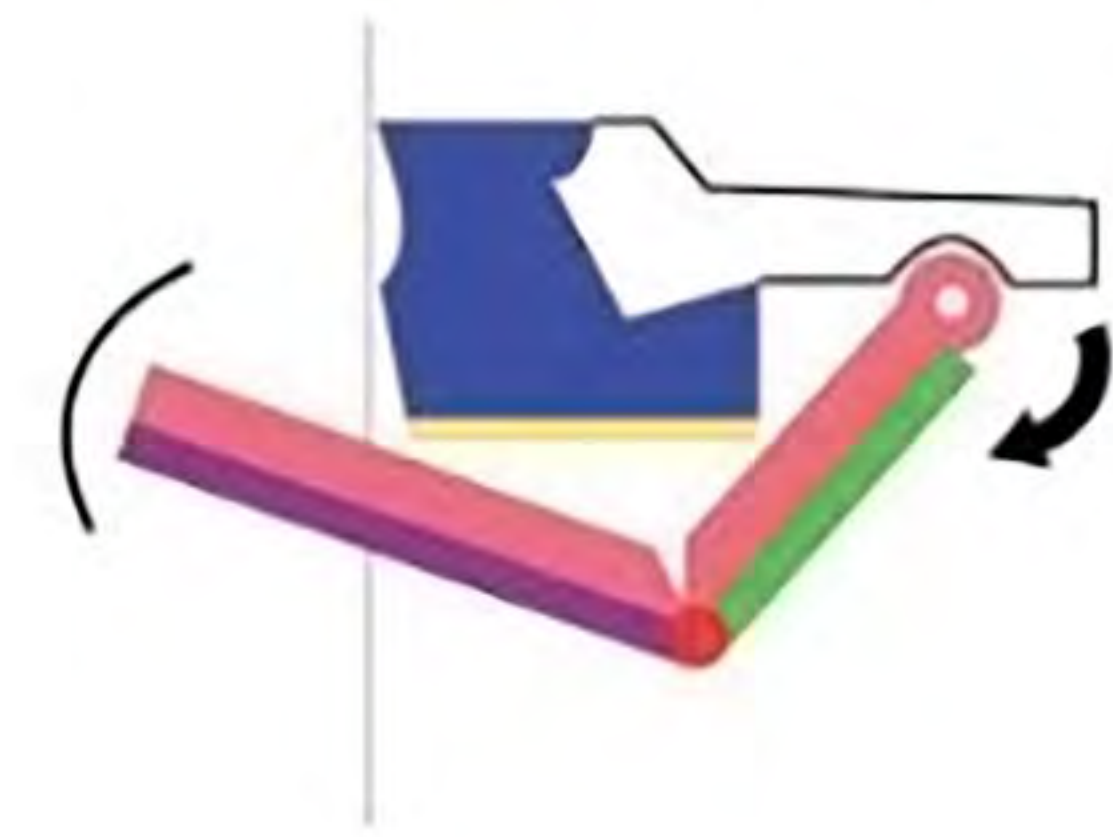

THE SKULL

MAIN DIFFERENCES BETWEEN MALE AND FEMALE SKULLS



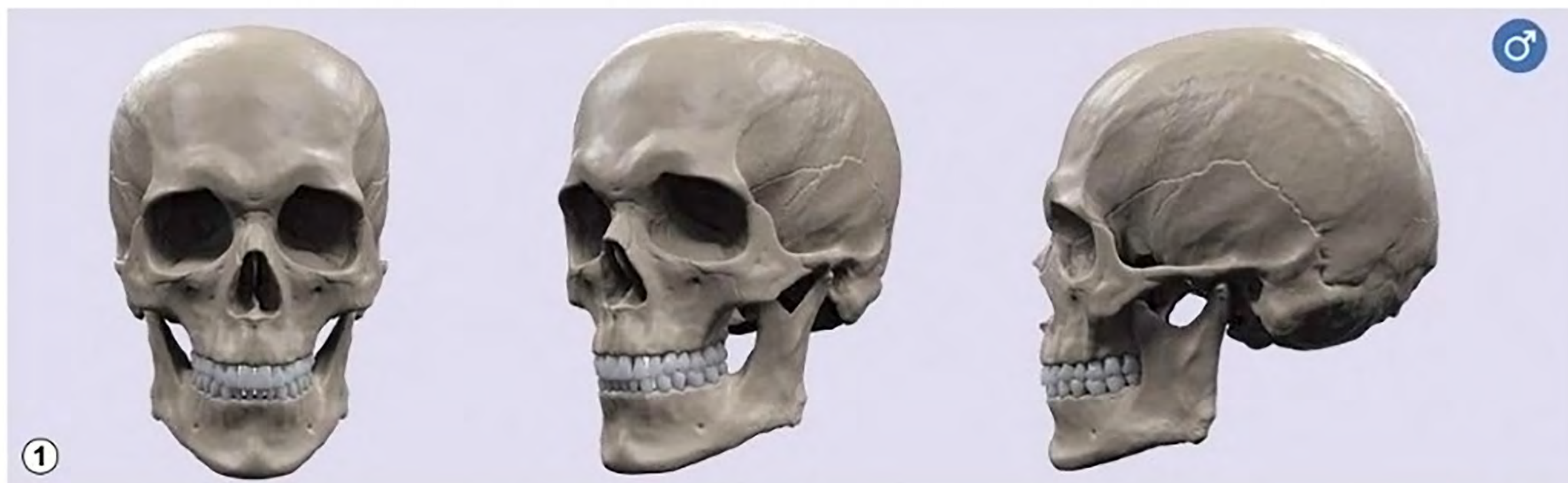

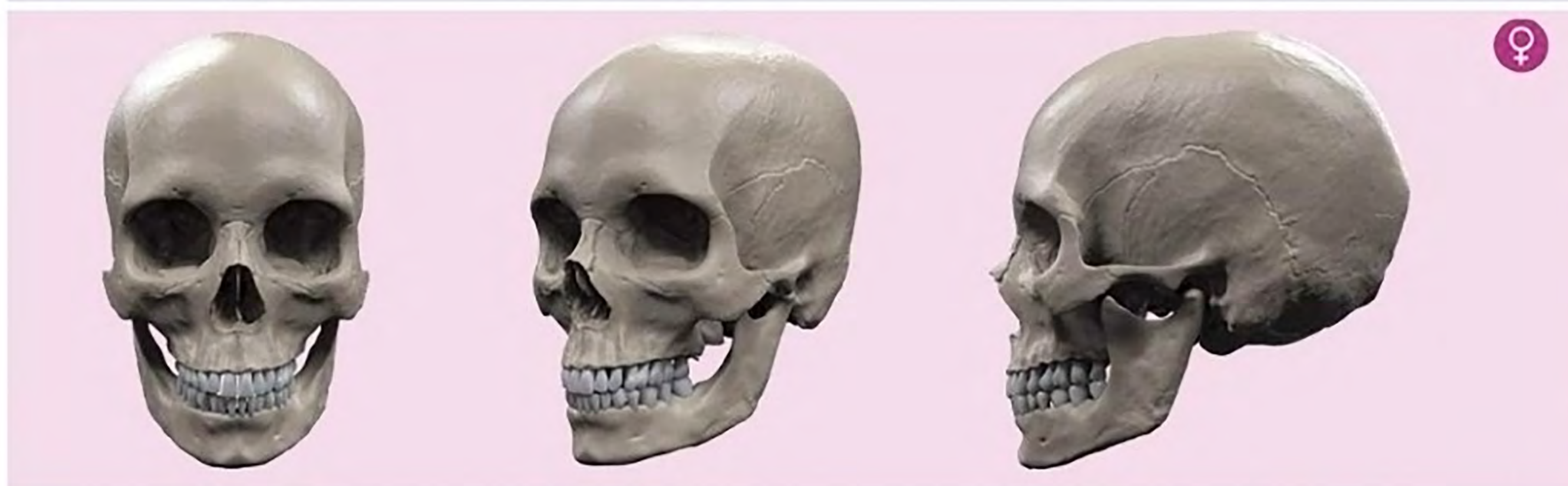

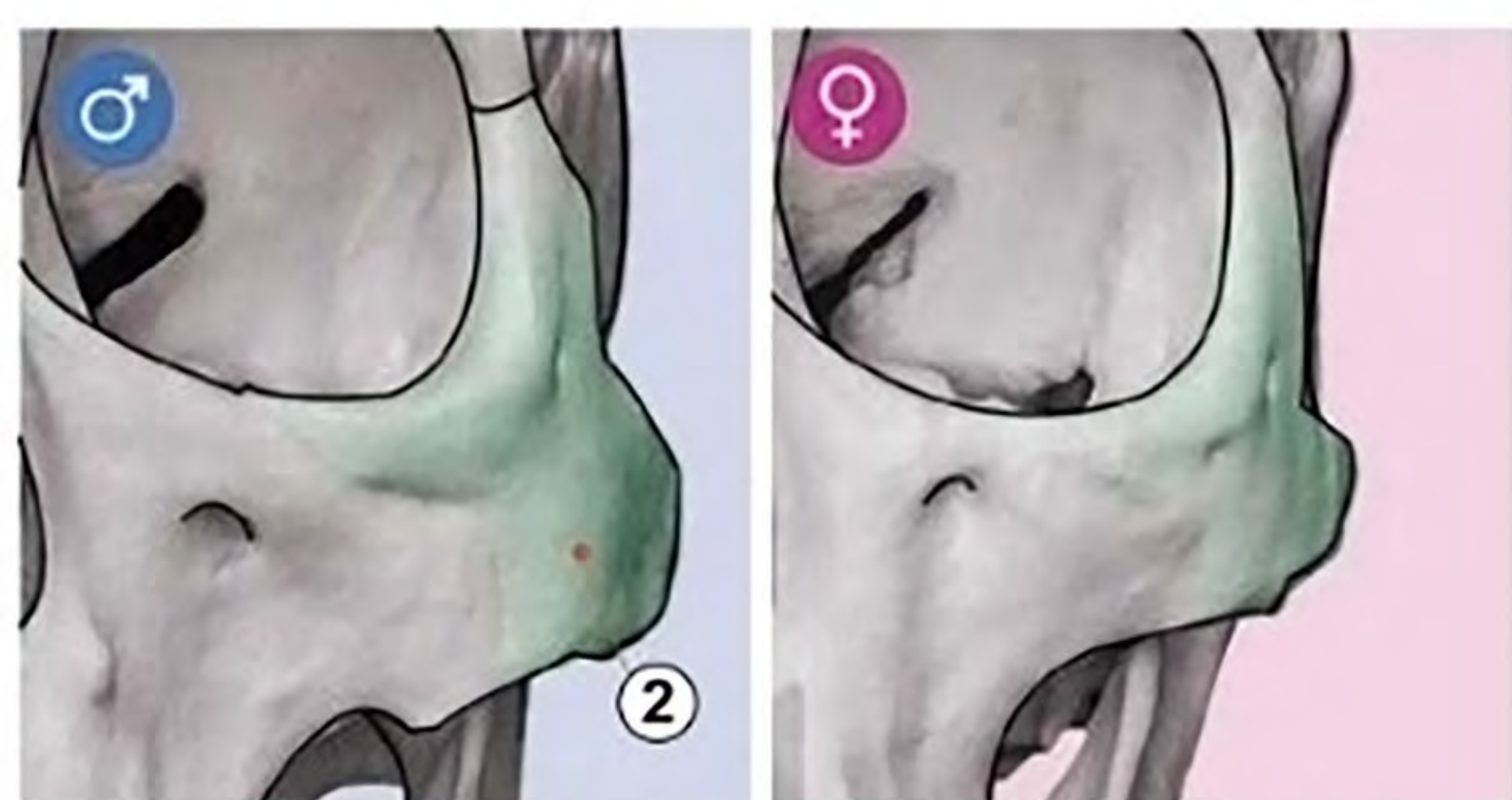

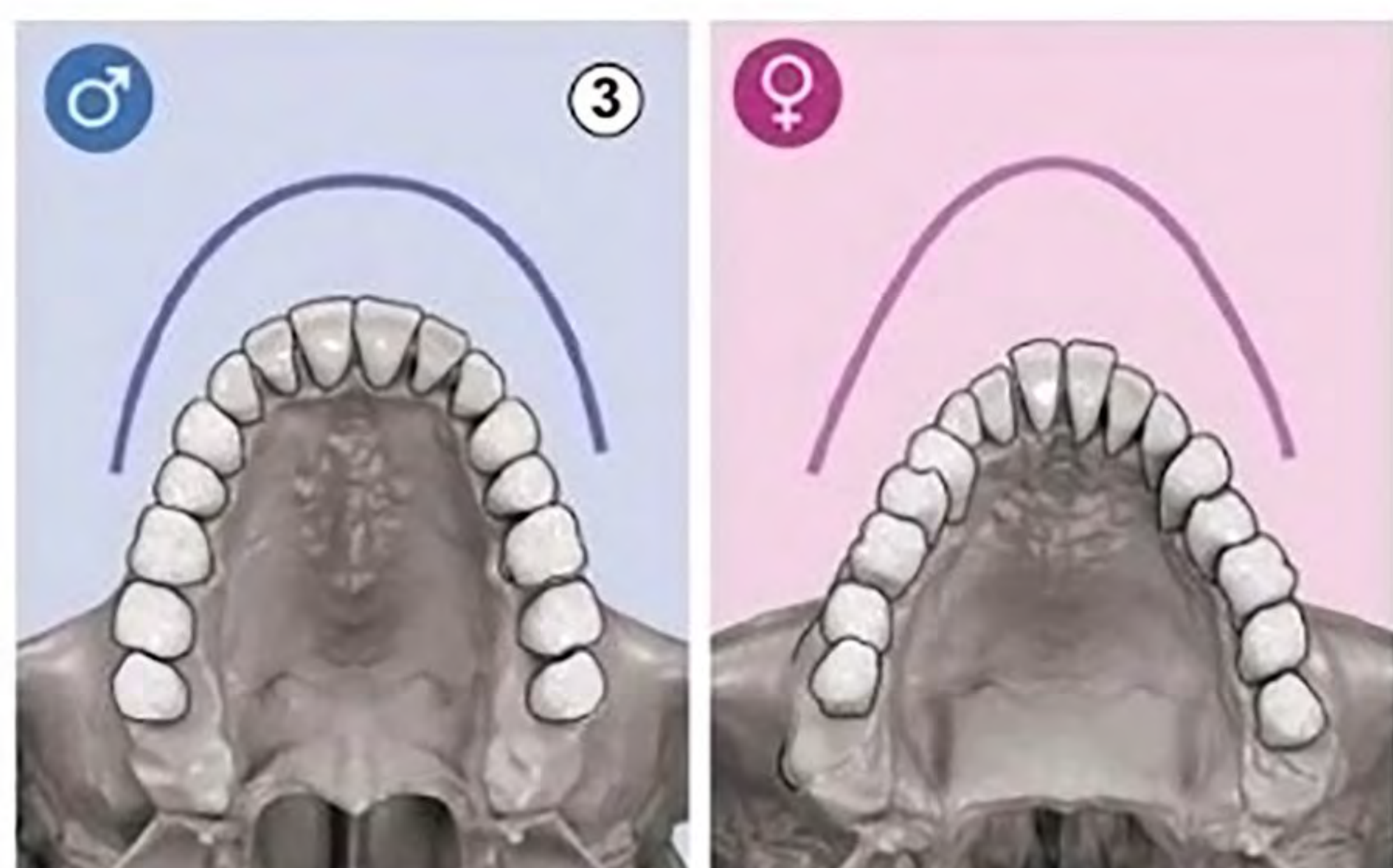

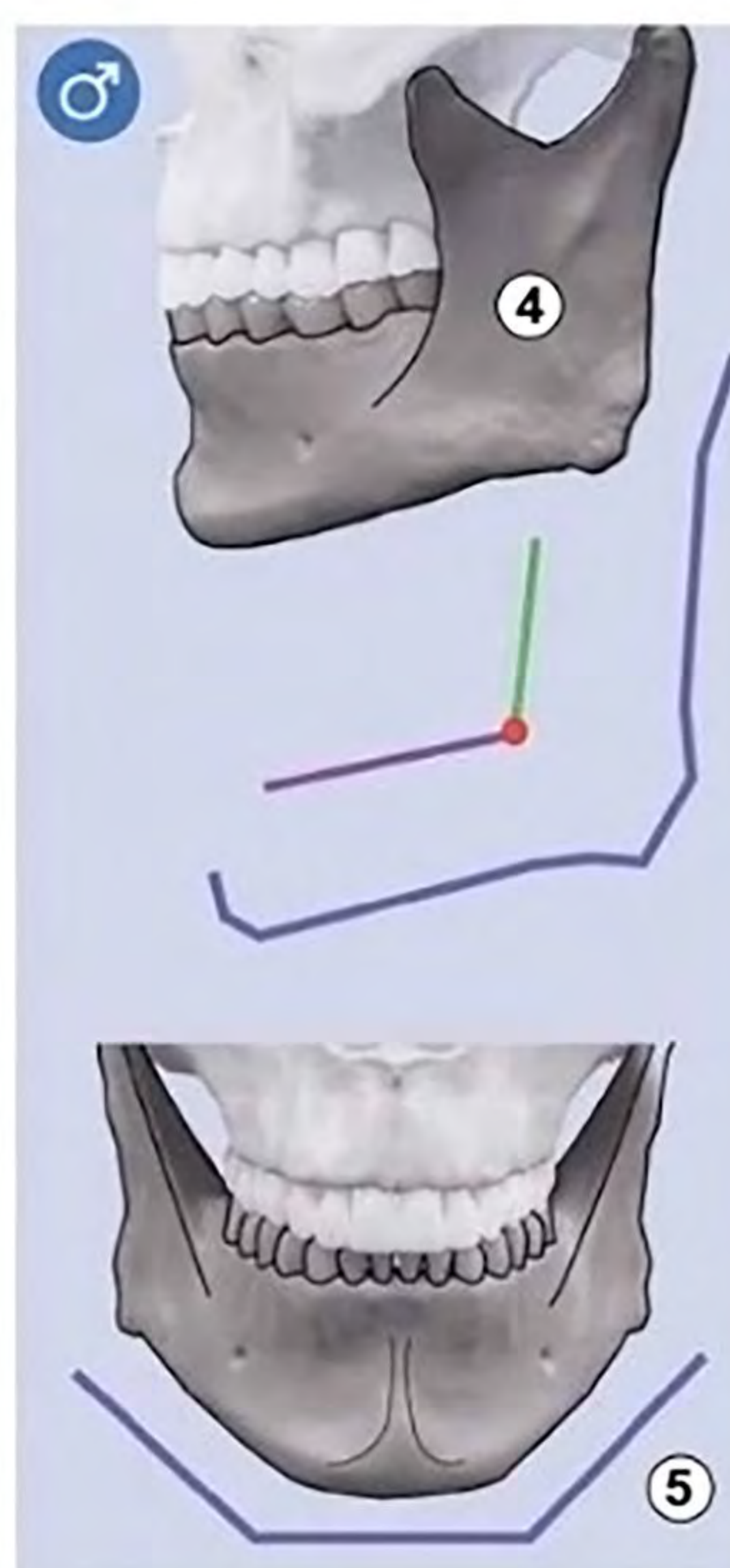

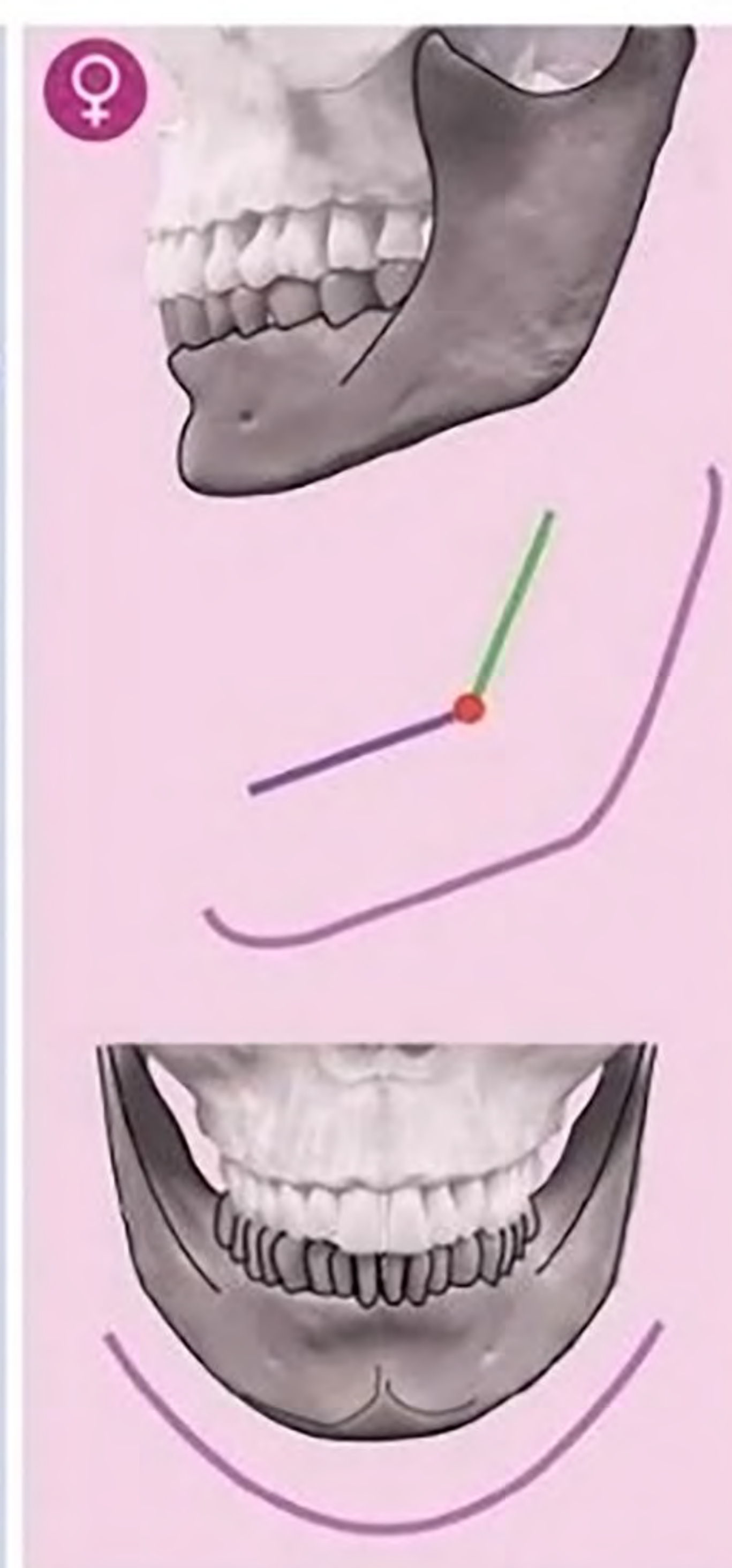

THE SKULL

MAIN DIFFERENCES BETWEEN MALE AND FEMALE SKULLS



	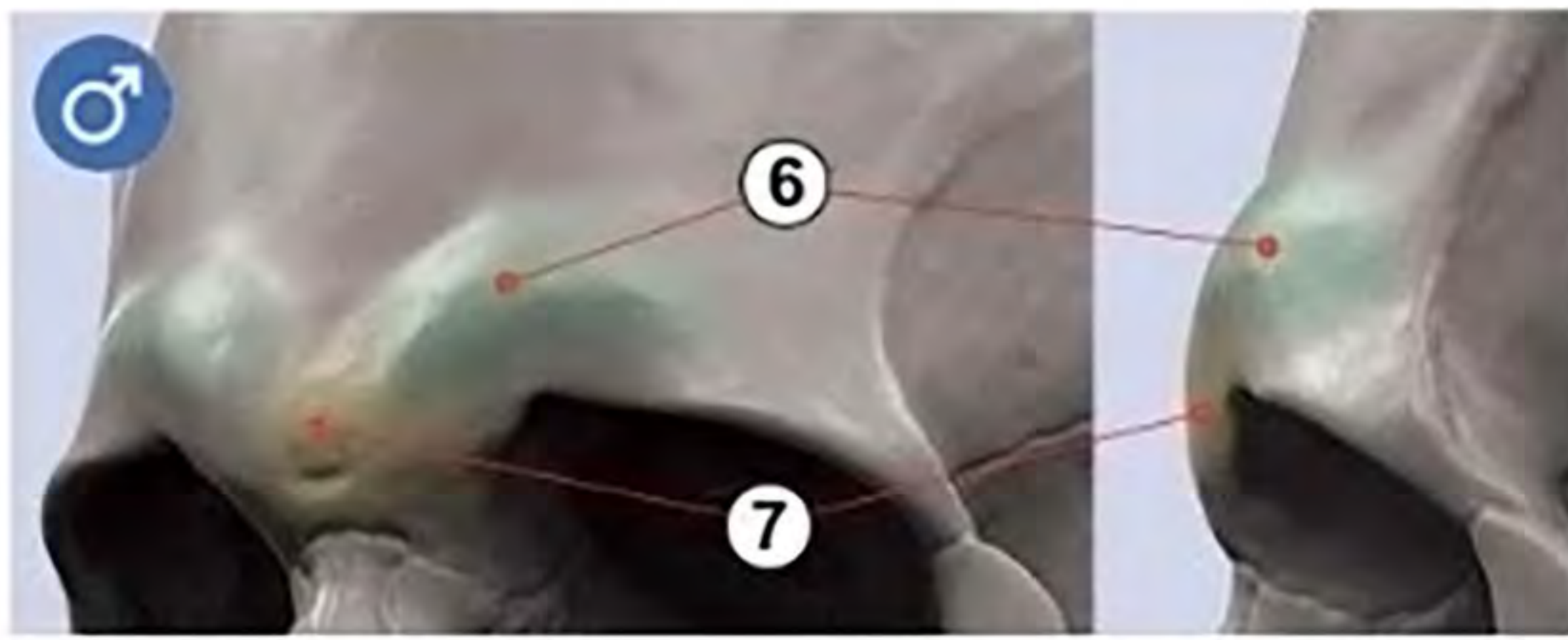 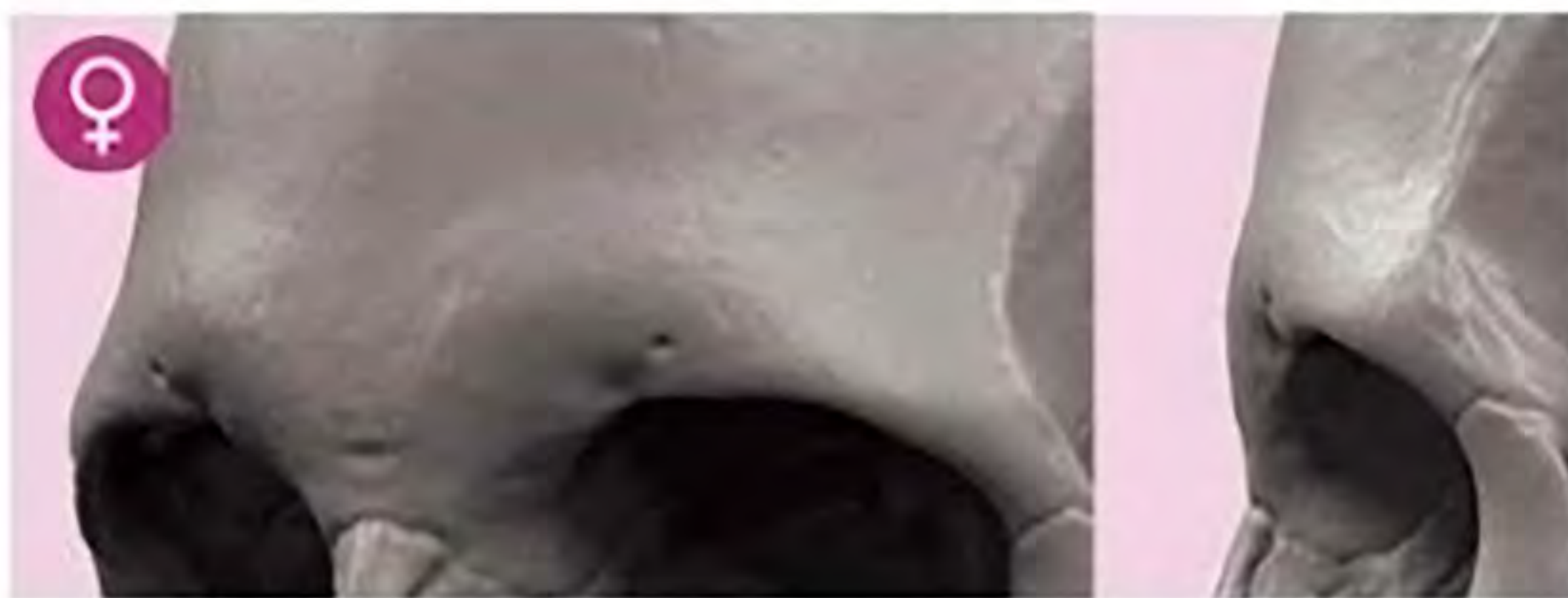 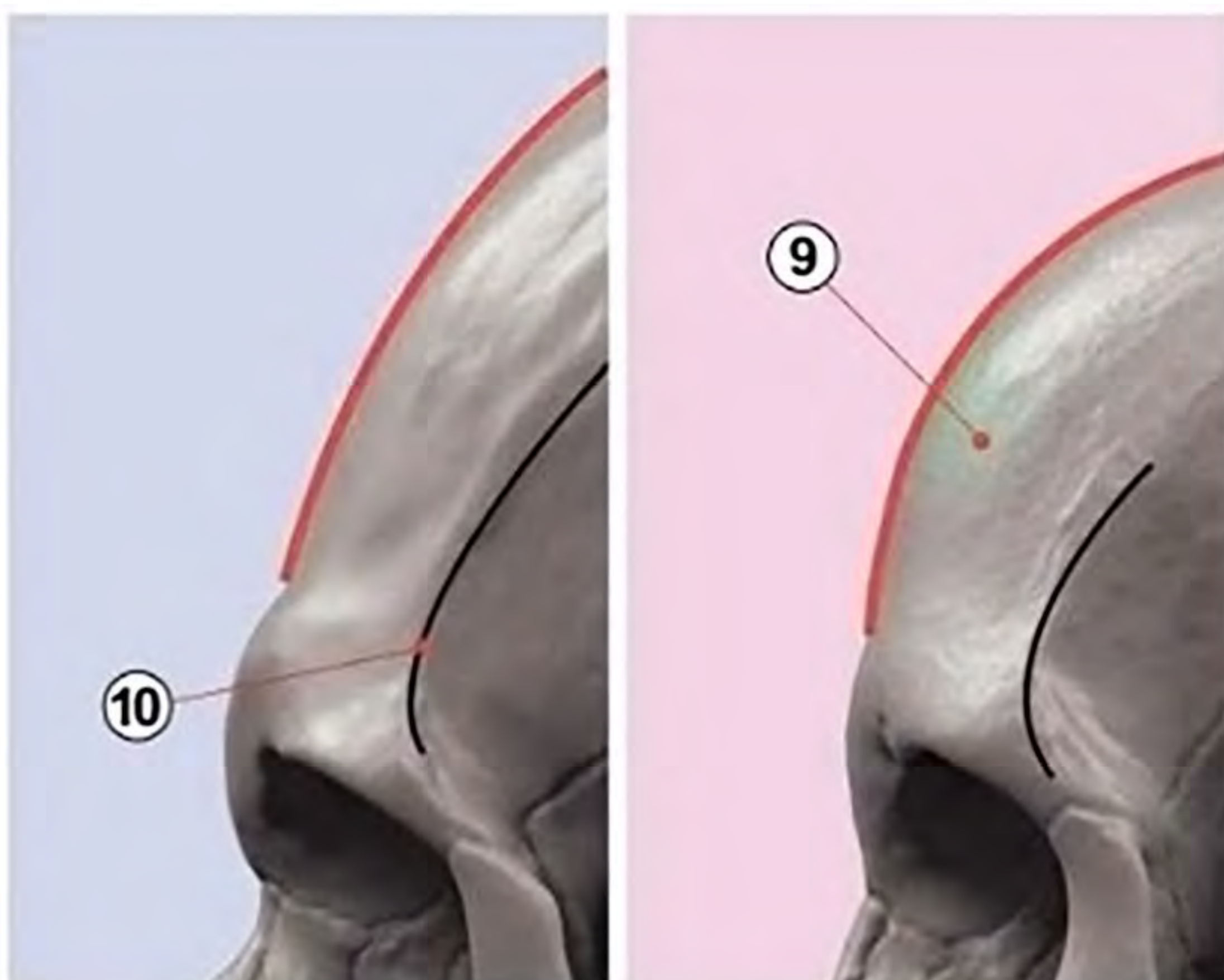  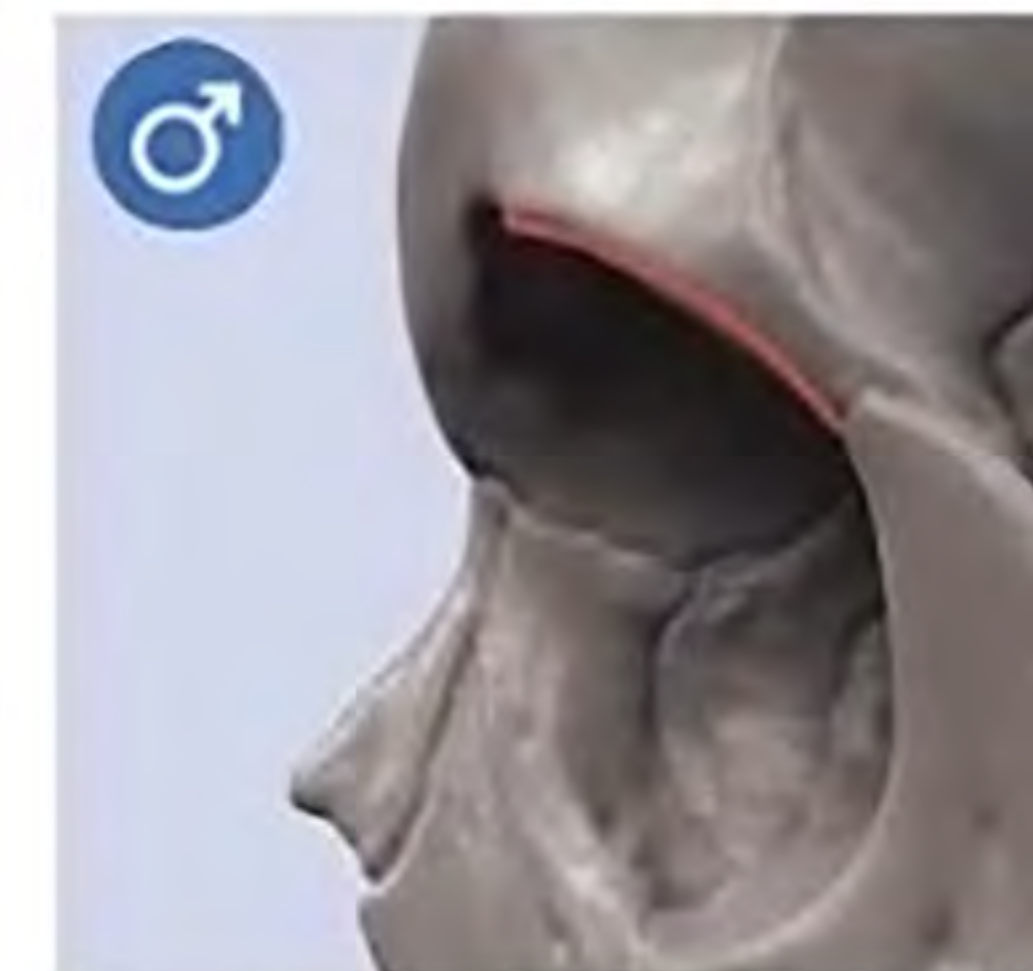 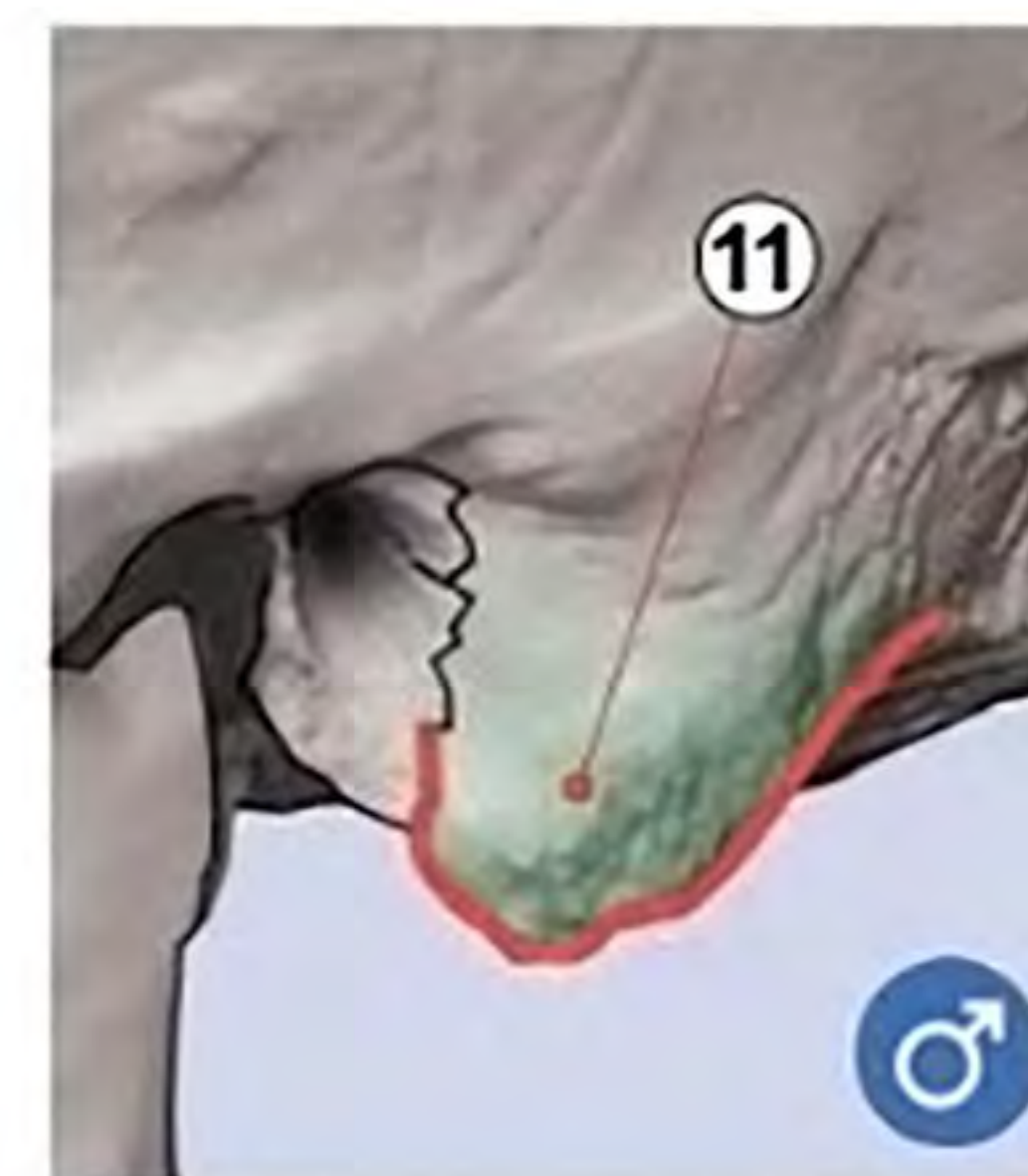 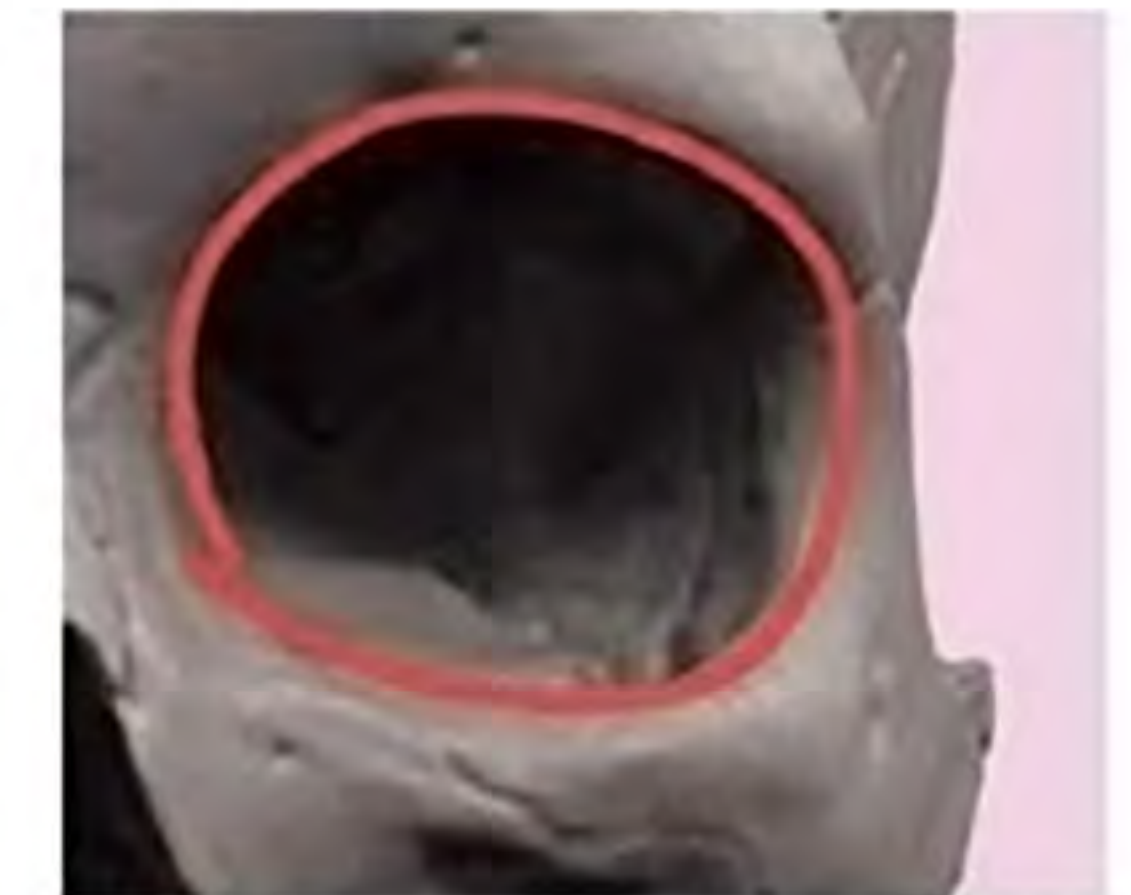 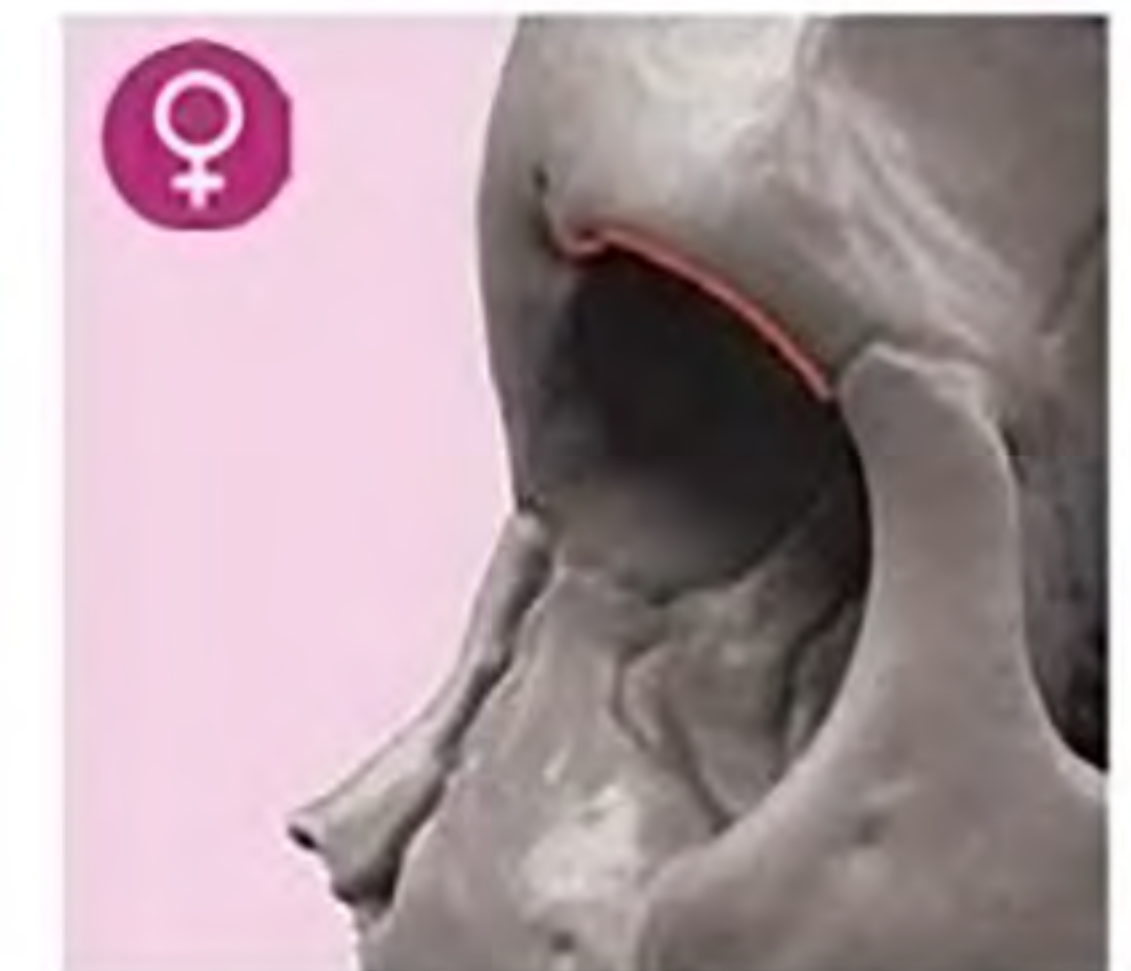 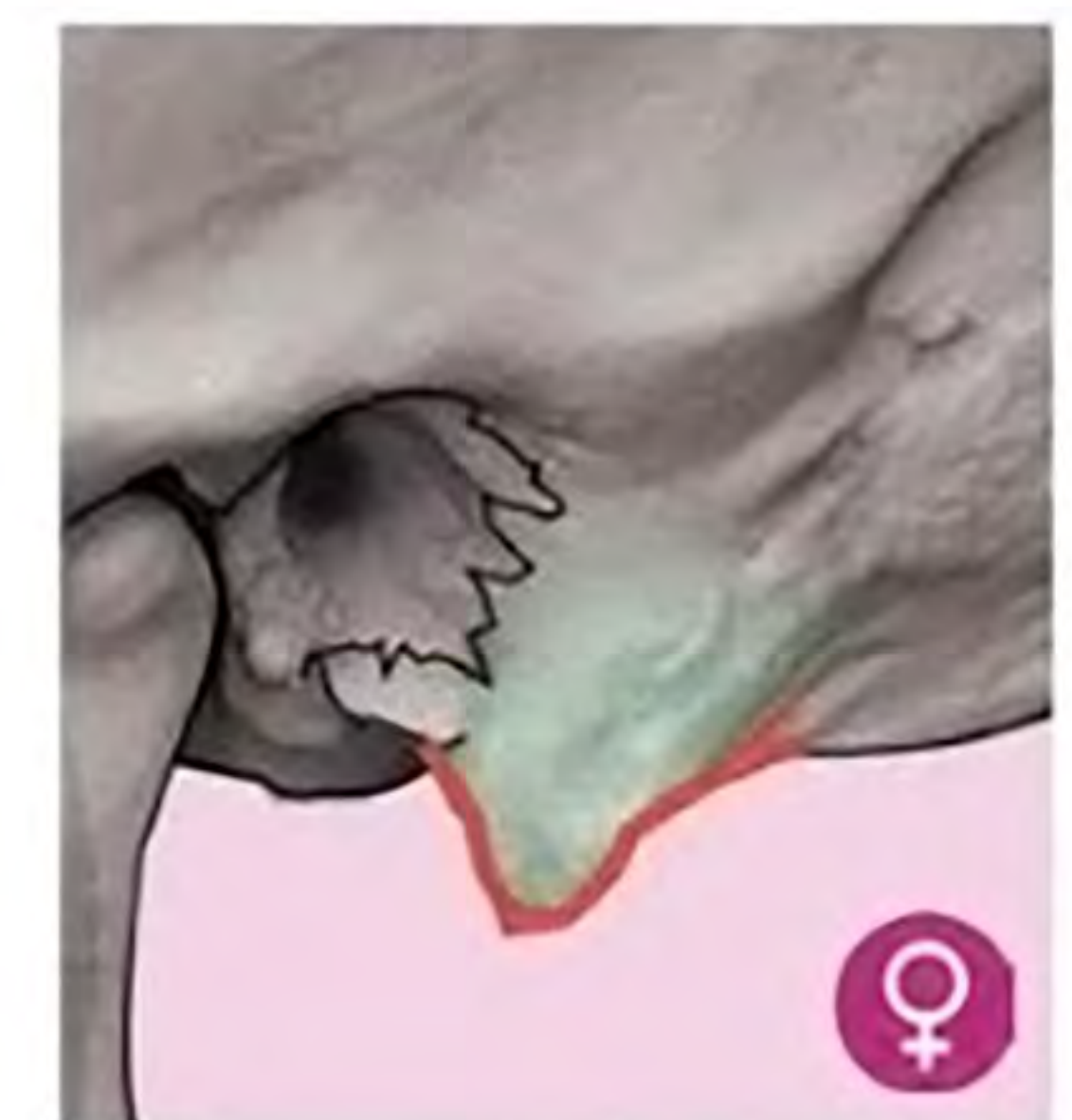 MALE	FEMALE
① SKULL IN GENERAL	LARGER, MORE RUGGED	SMALLER, SMOOTHER, MORE GRACILE
② ZYGOMATIC PROCESS	LARGER	SMALLER
③ PALATE	LARGER, BROADER, TENDS TO BE U-SHAPED	SMALL, TENDS TO BE PARABOLIC OR MORE V-SHAPED
④ RAMUS OF THE MANDIBLE	MORE VERTICAL, ANGLE CLOSE TO RIGHT ANGLE	OBTUSE ANGLE
⑤ MANDIBLE	TENDS TO HAVE A SQUARE SHAPE	TENDS TO HAVE POINTED CHIN SHAPE
⑥ SUPERCILIARY ARCHES	WELL-DEMARCATED	ABSENT / SLIGHT
⑦ GLABELLA	MORE PROMINENT	LESS PROMINENT
⑧ ORBITS	SQUARED, LOWER, BLUNT MARGINS	ROUNDED, HIGHER, SHARP MARGINS
⑨ FRONTAL EMINENCES	MORE PROMINENT	LESS PROMINENT
⑩ TEMPORAL LINES	WELL DEMARCATED	POORLY DEFINED
⑪ MASTOID PROCESS	LARGE	SMALL

THE SKULL

AGE-RELATED MORPHOLOGICAL CHANGES OF THE SKULL



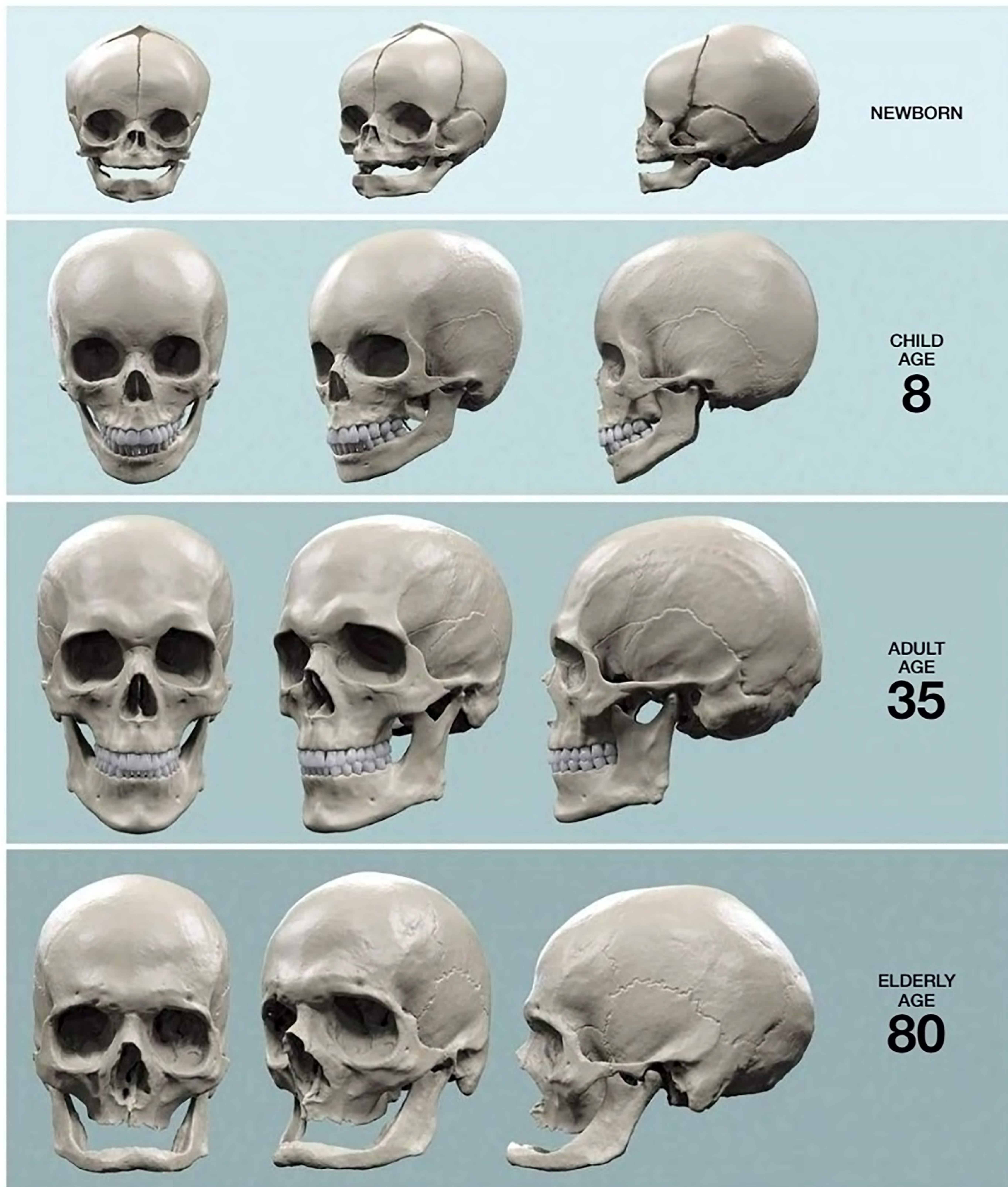

THE SKULL

AGE-RELATED MORPHOLOGICAL CHANGES OF THE SKULL

THE SKULL OF THE NEWBORN BABY HAS A DISPROPORTIONATELY LARGE **CRANIUM** RELATIVE TO THE **FACIAL SKELETON**, AS COMPARED TO AN ADULT SKULL. IN CHILDHOOD, THE GROWTH OF THE MANDIBLE AND THE ALVEOLAR PROCESSES OF THE MANDIBLE (1) AND MAXILLA, RESULTS IN A GREAT INCREASE IN THE LENGTH OF THE **FACE**.



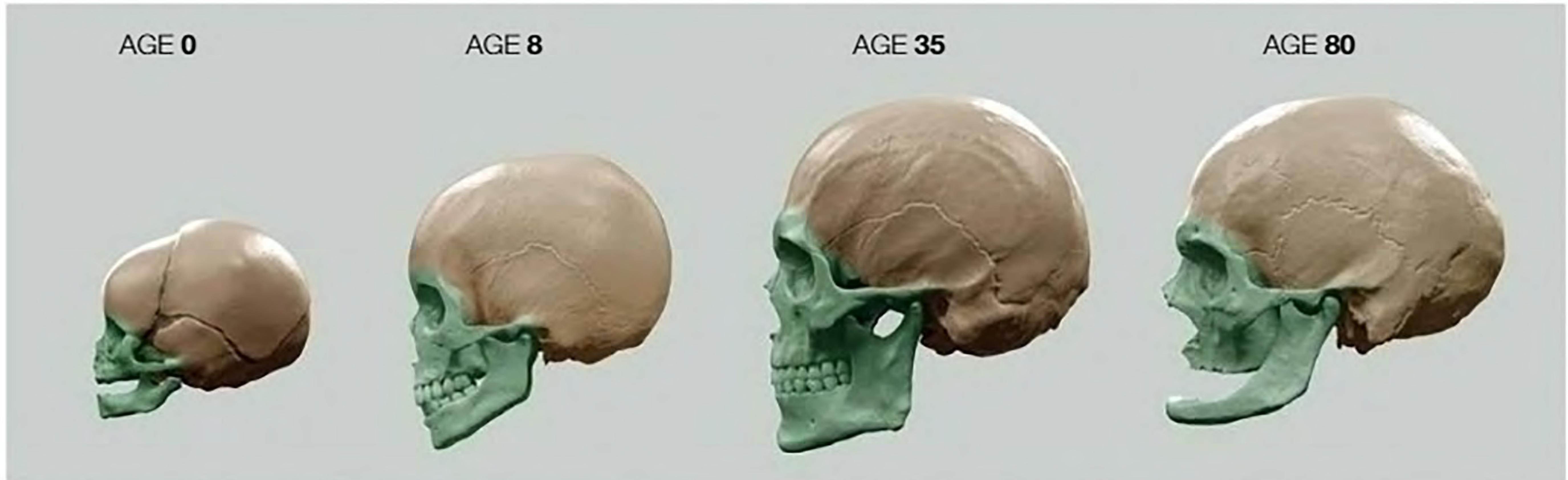

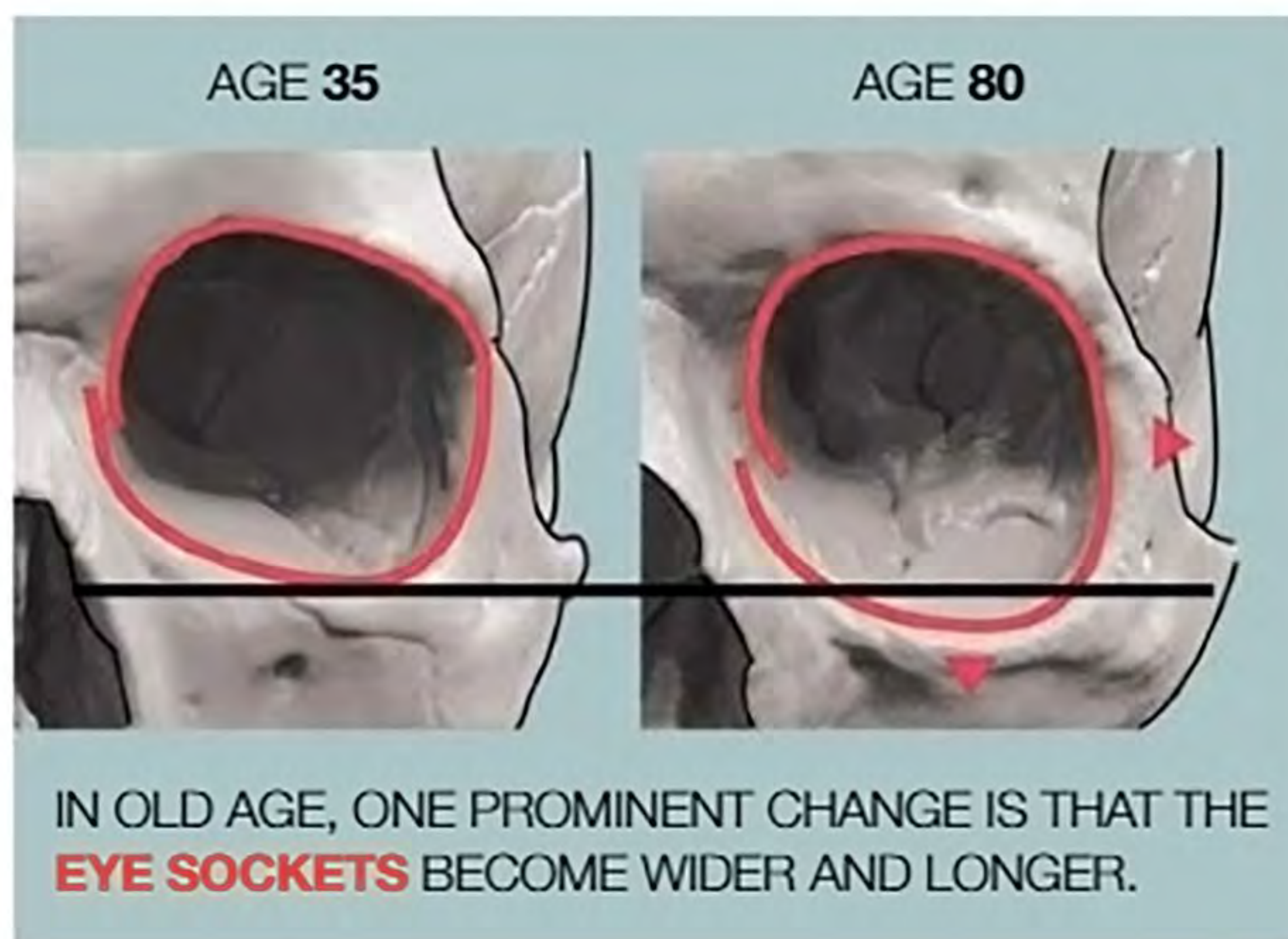

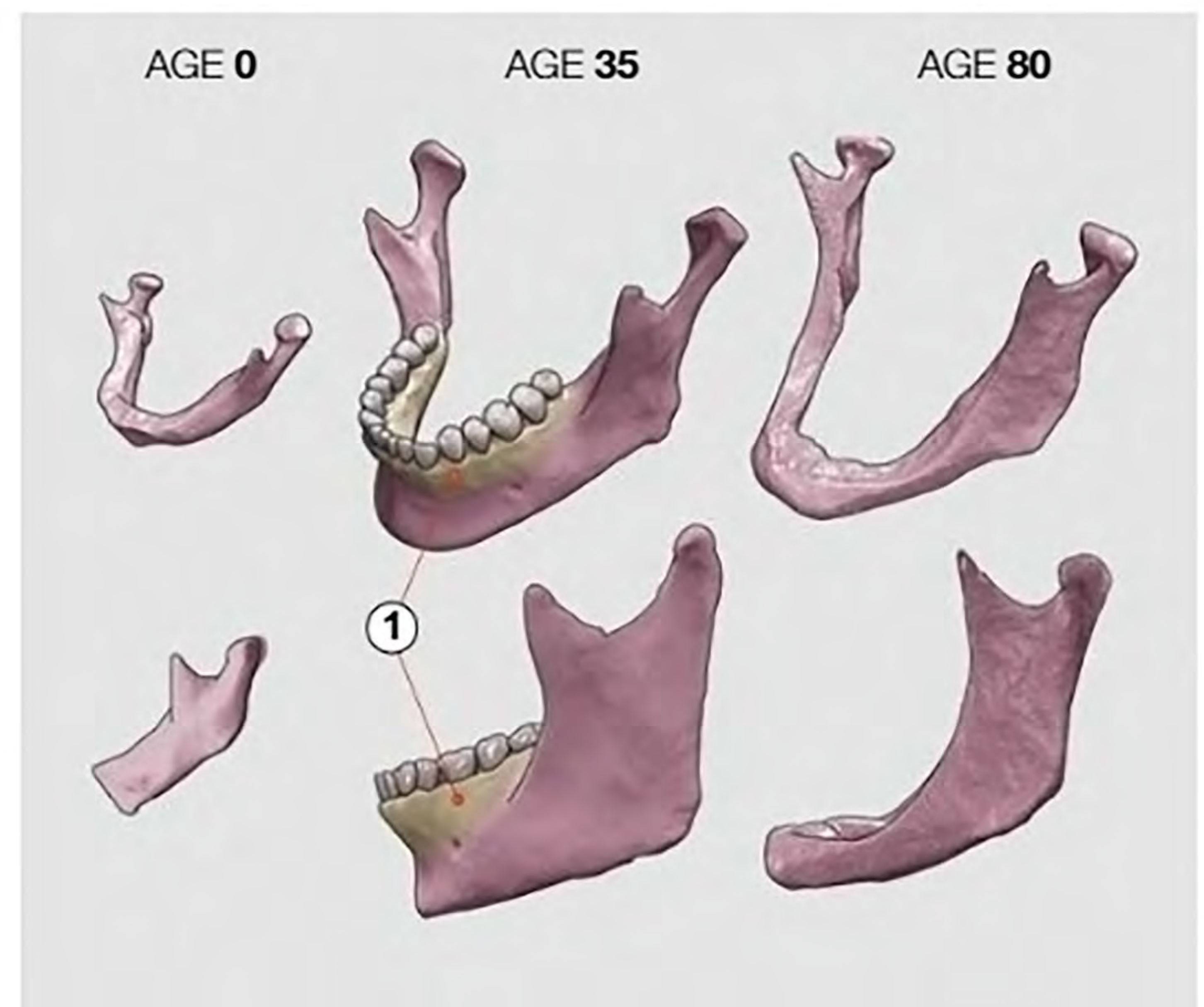

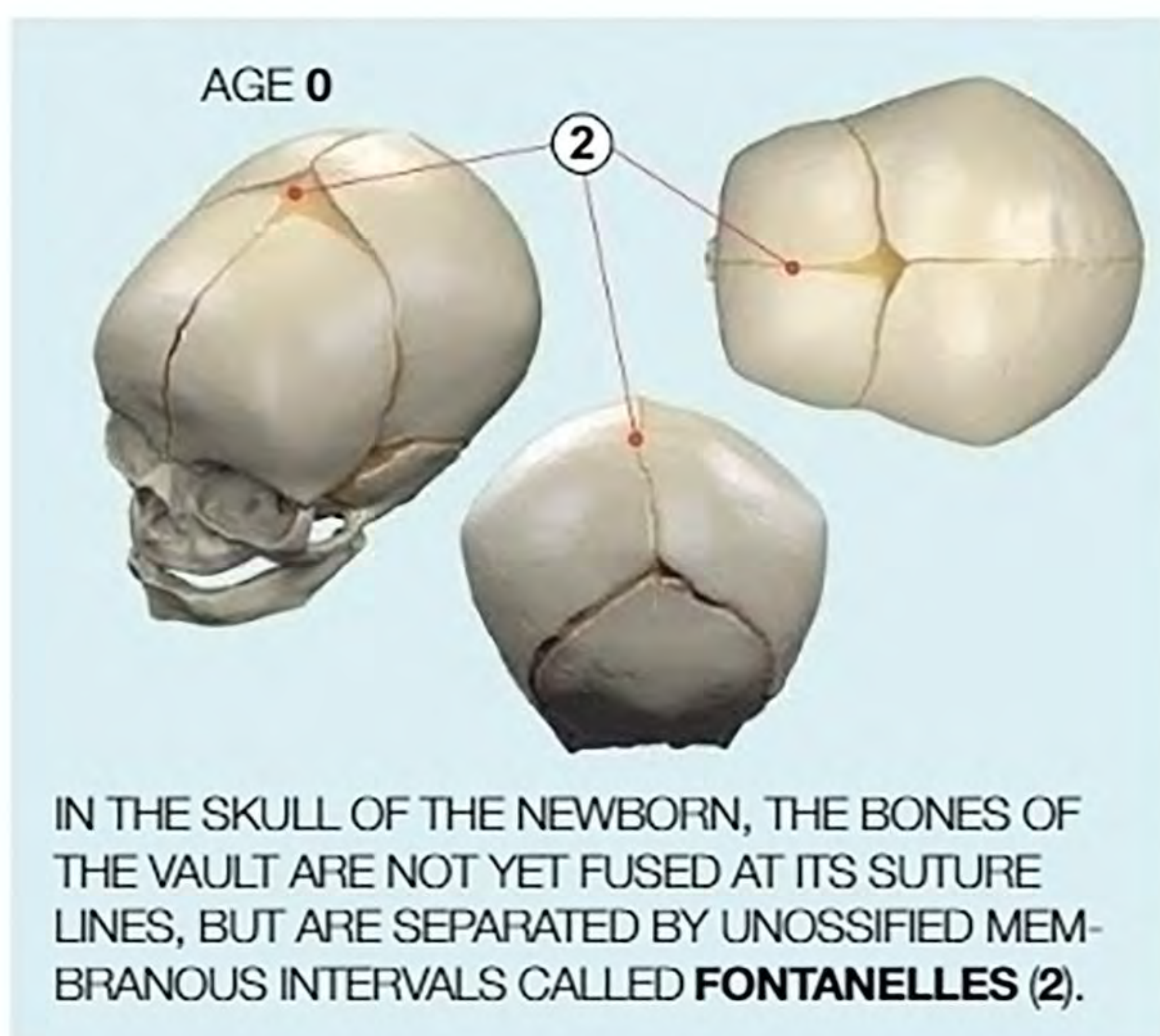

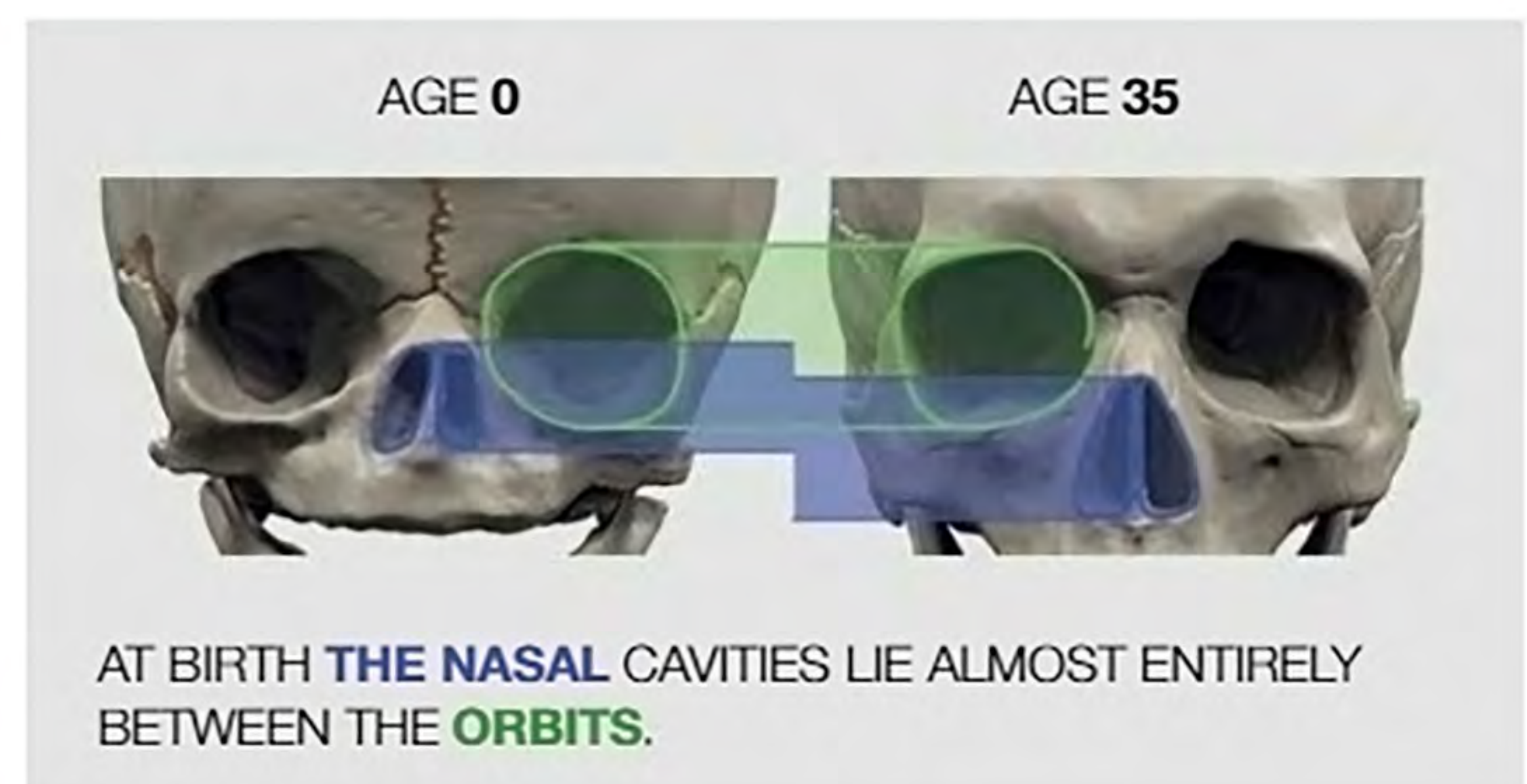

THE SKULL

SOME MORPHOLOGICAL TRAITS OF THE SKULL OF MAJOR GROUPS OF REGIONAL ANCESTRY



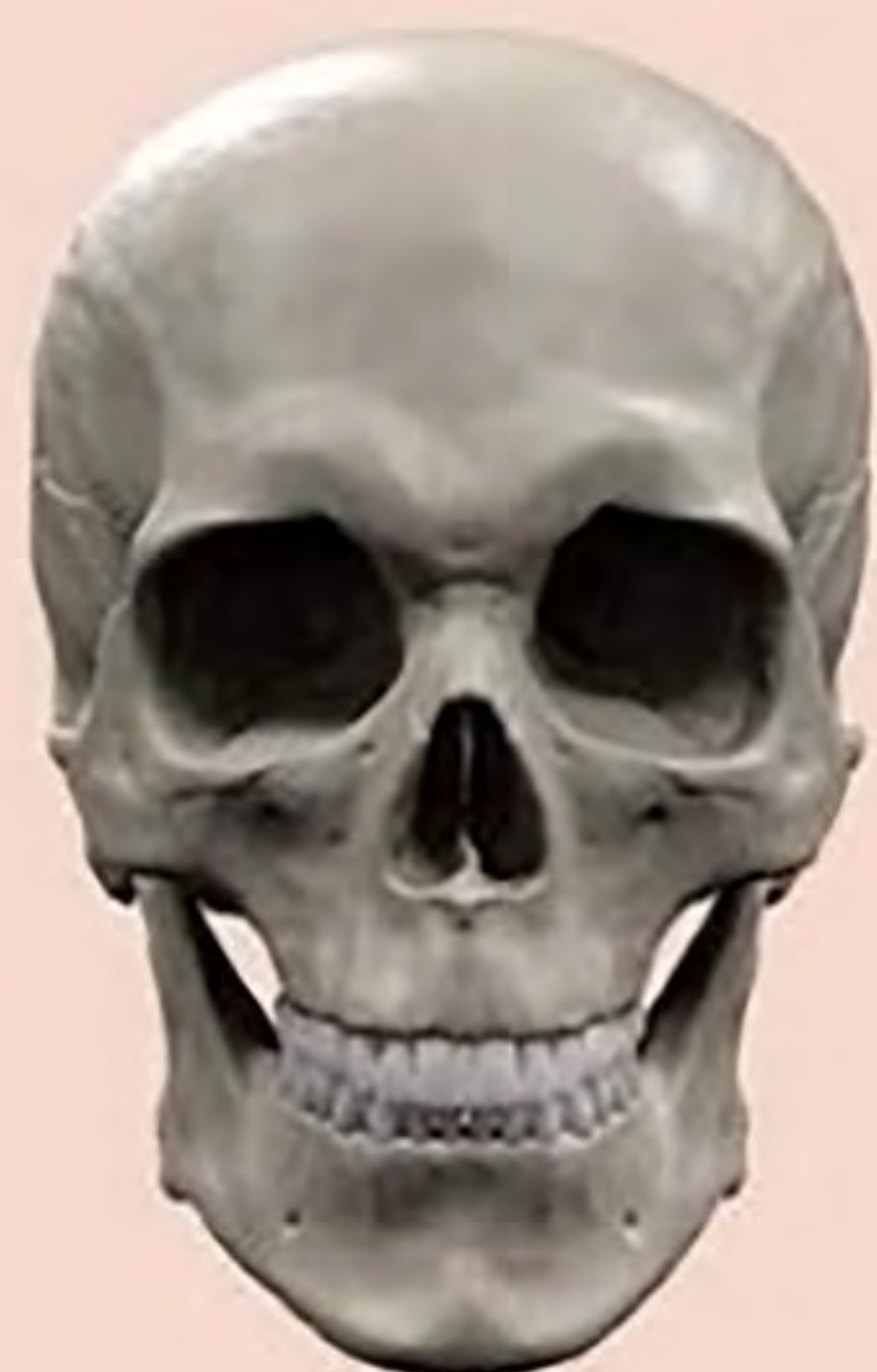

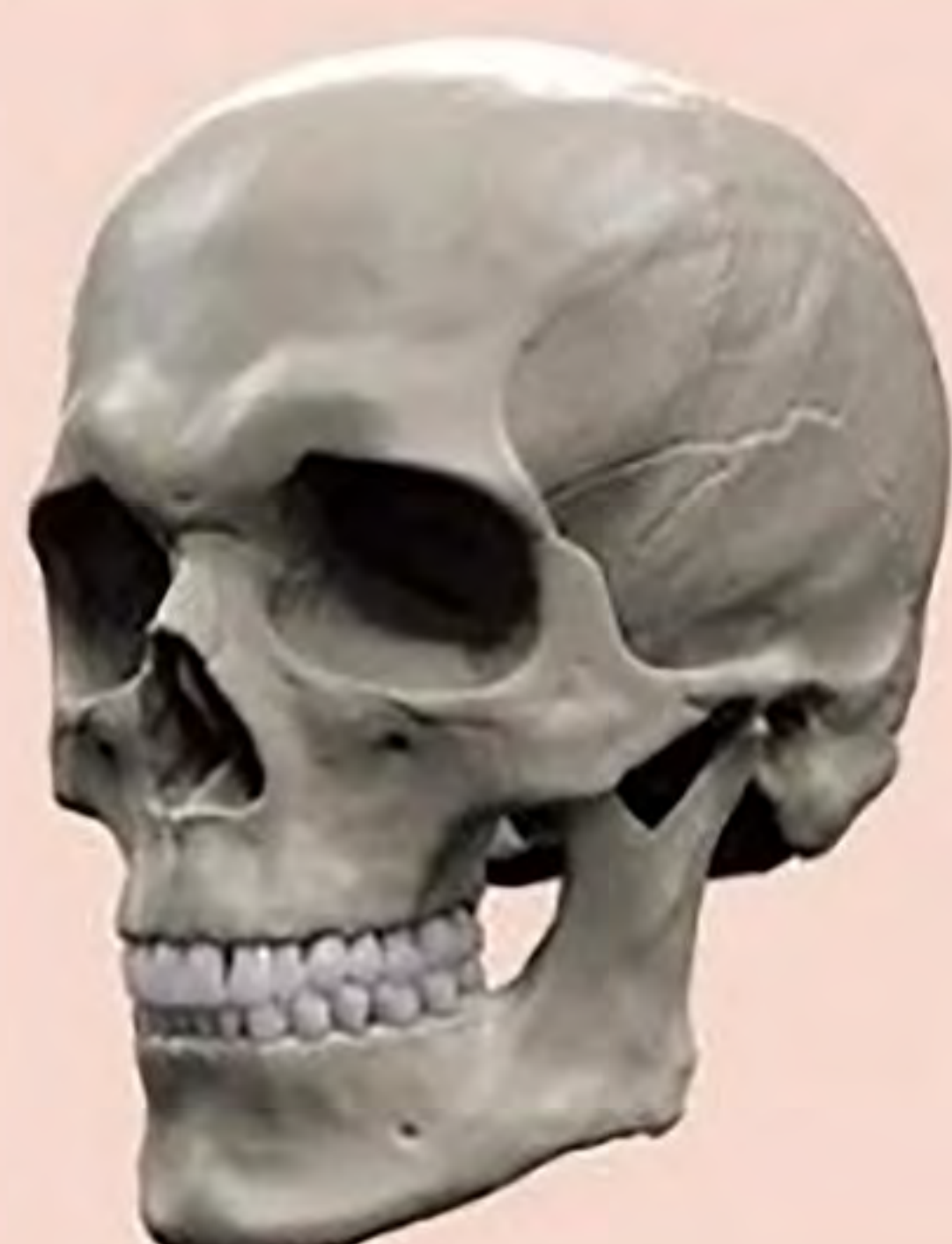

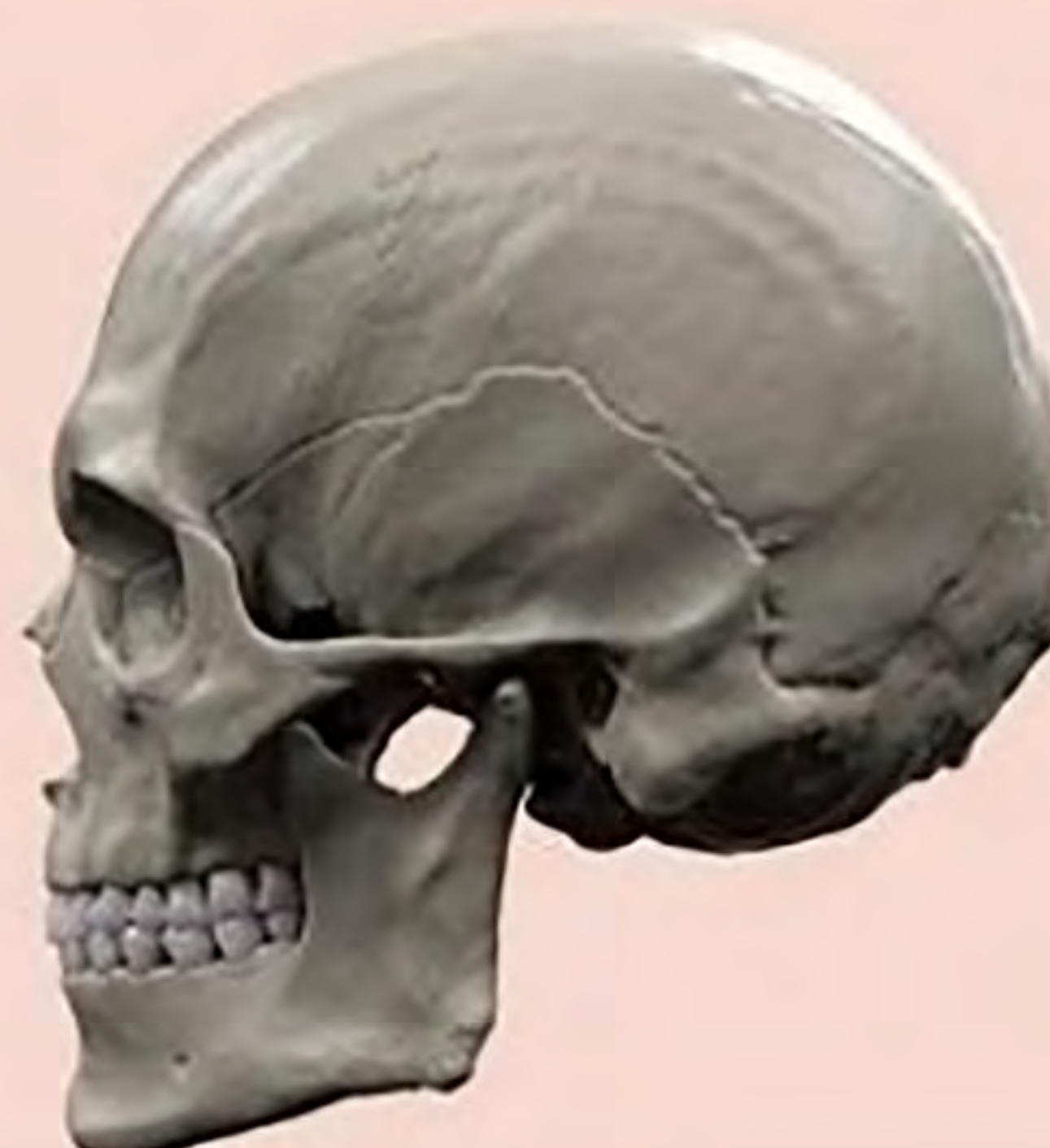

EUROPEAN
(male, age 40)



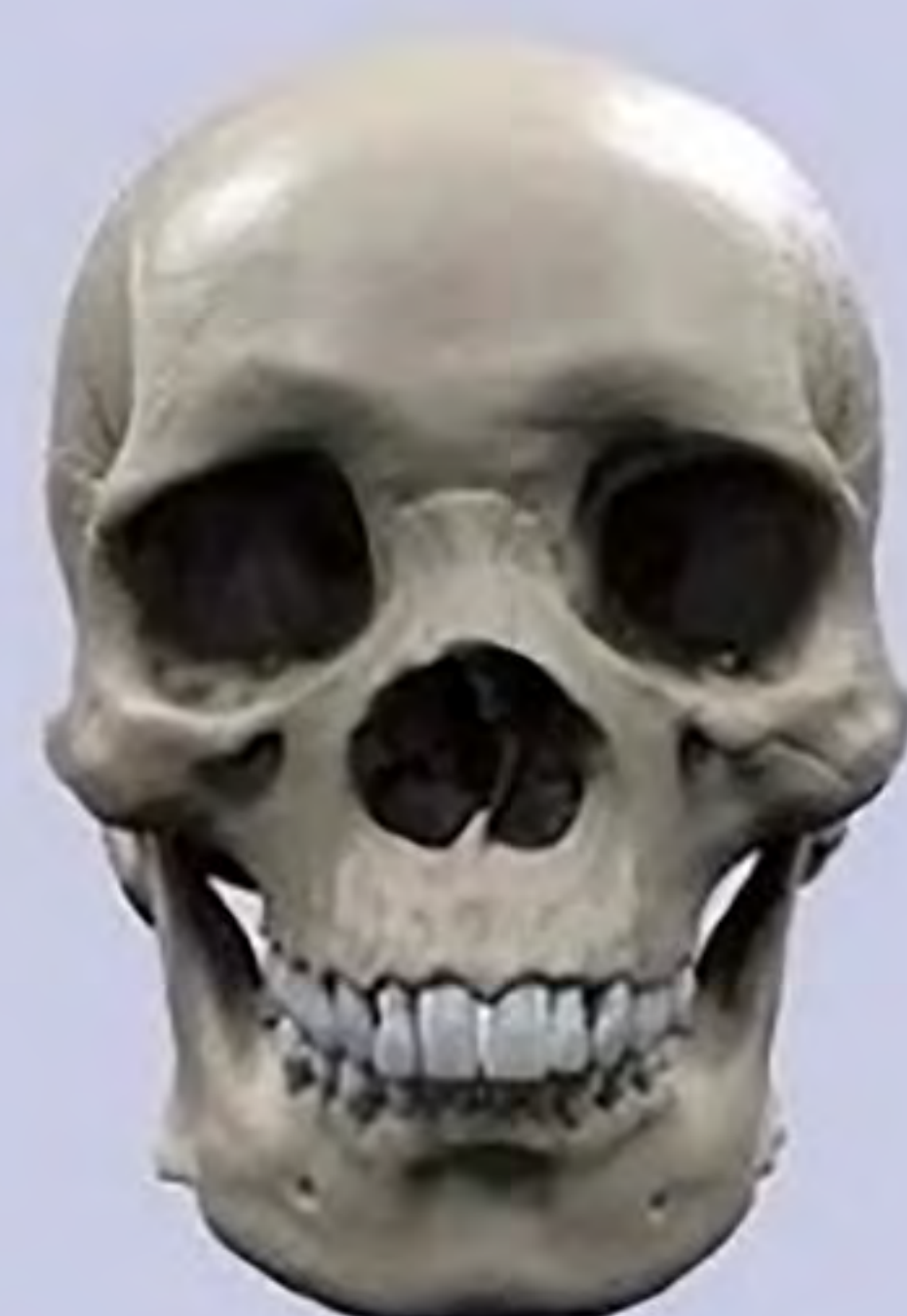

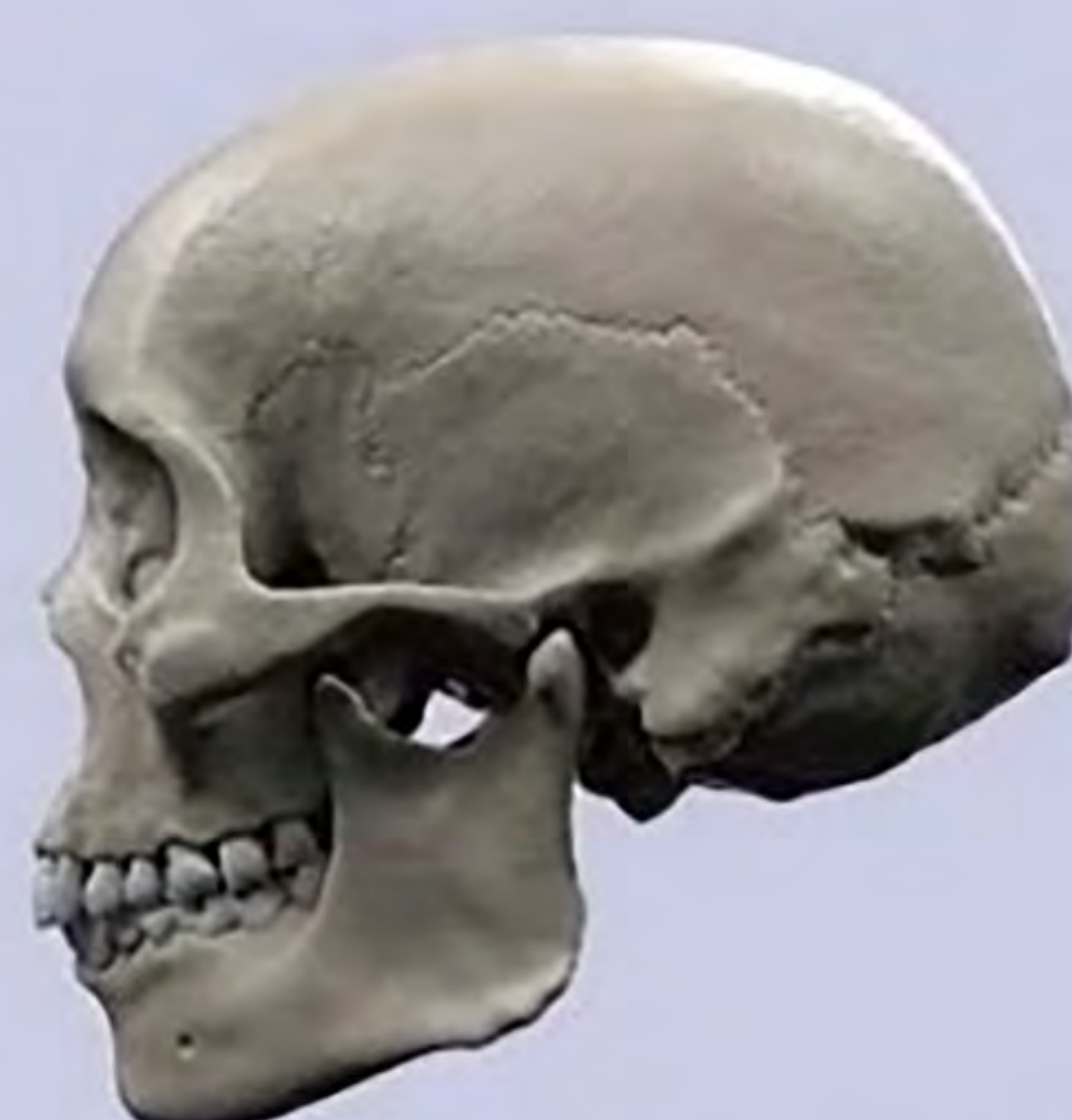

AFRICAN
(male, age 40)



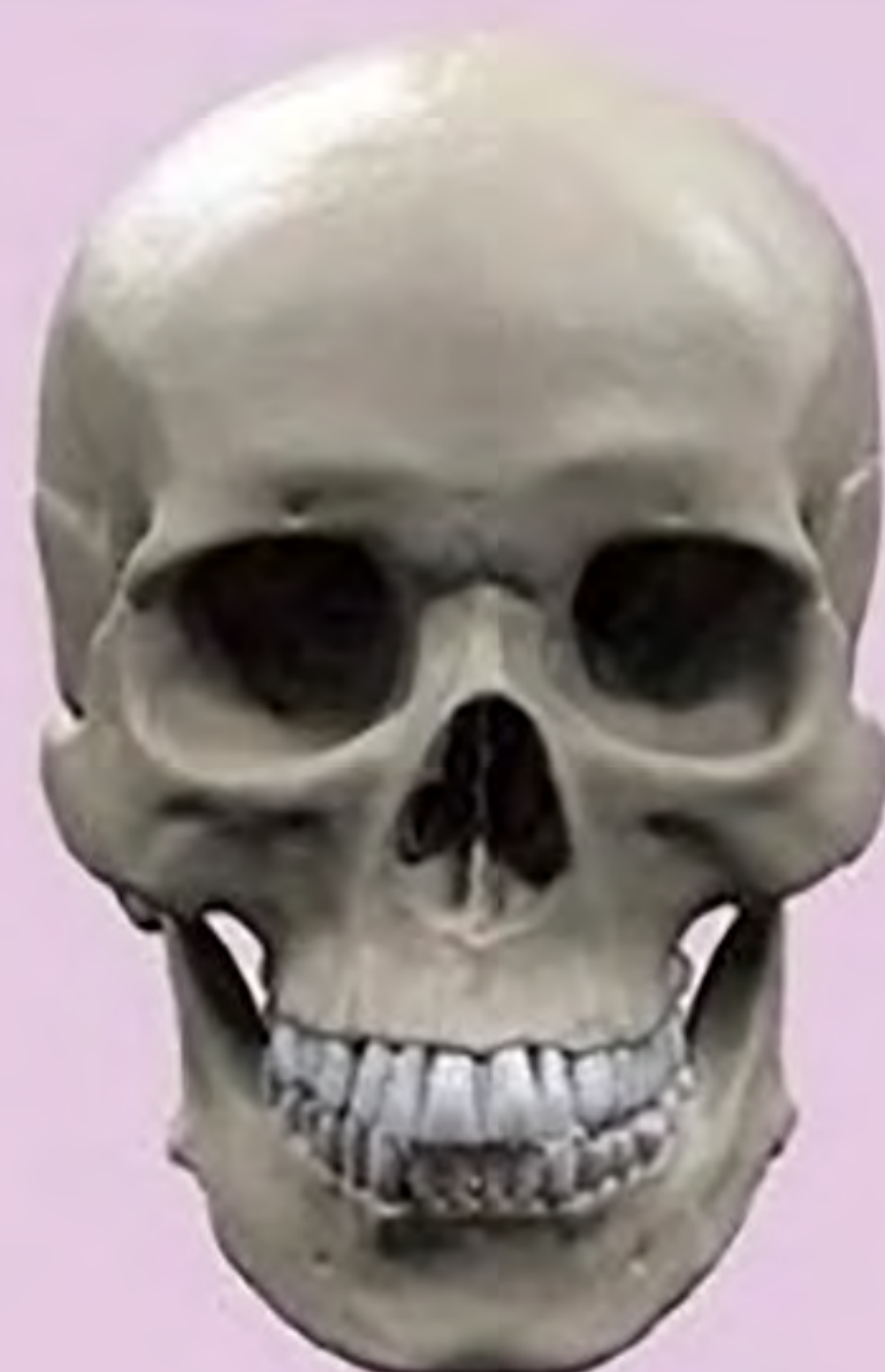

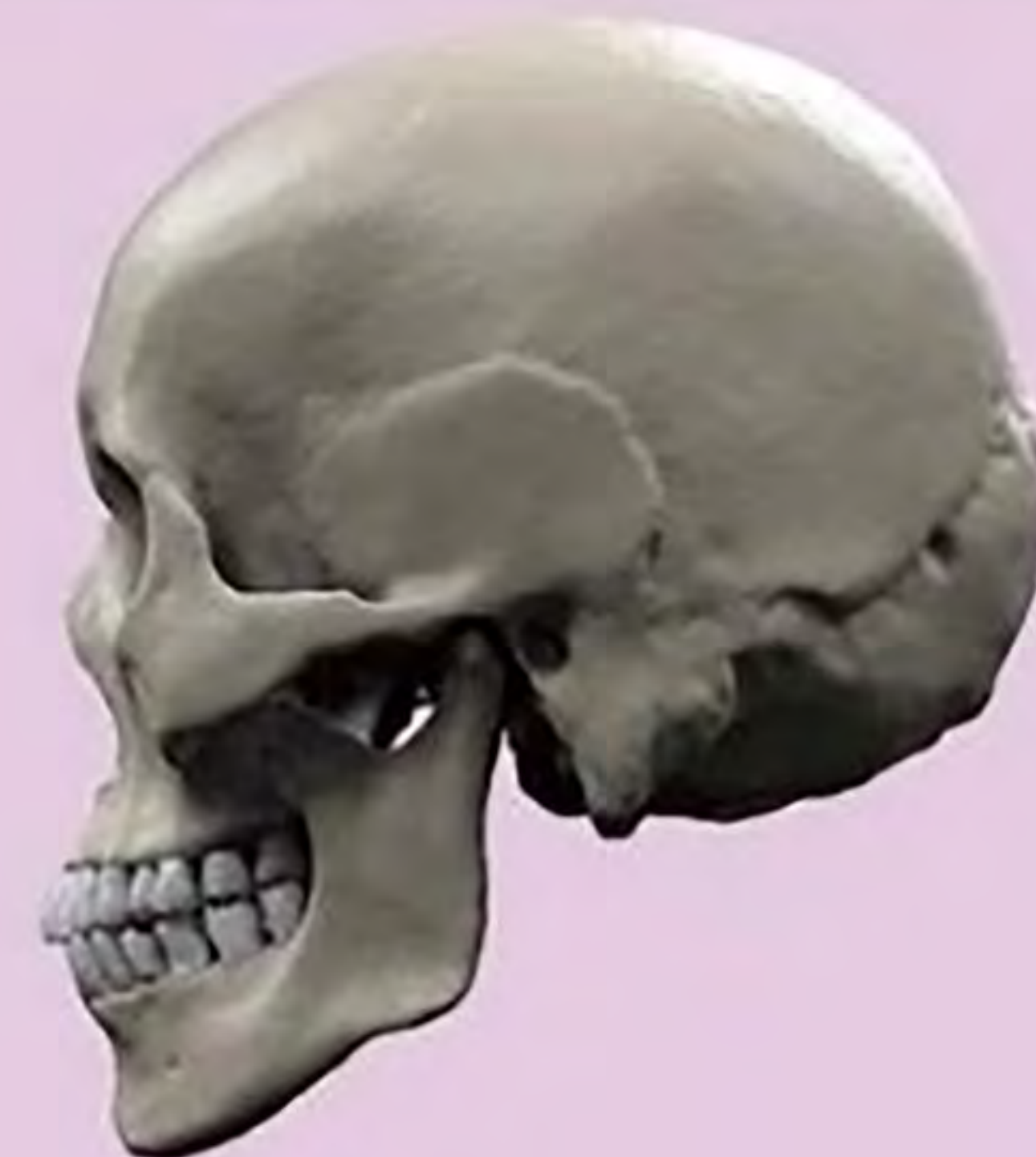

EAST ASIAN
(male, age 40)



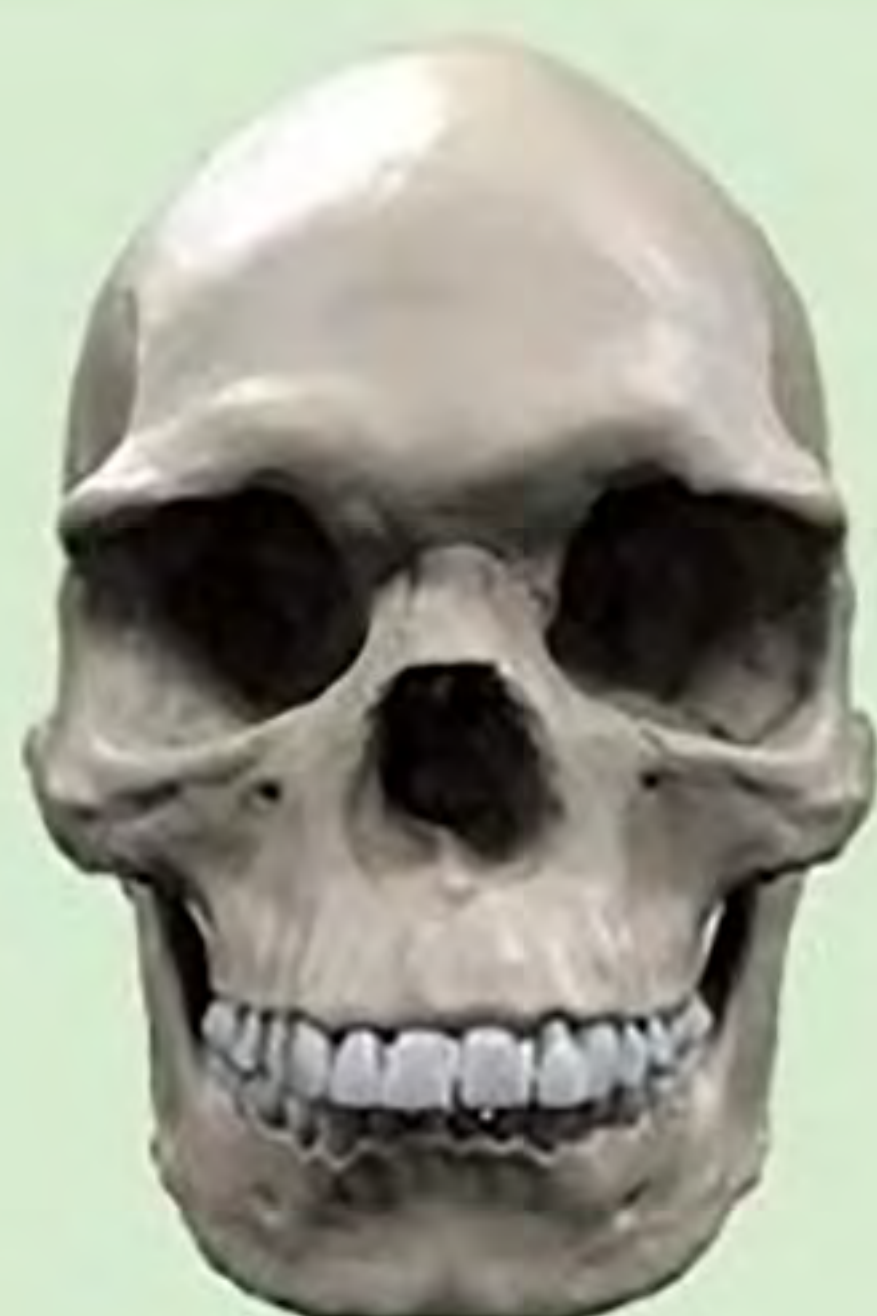

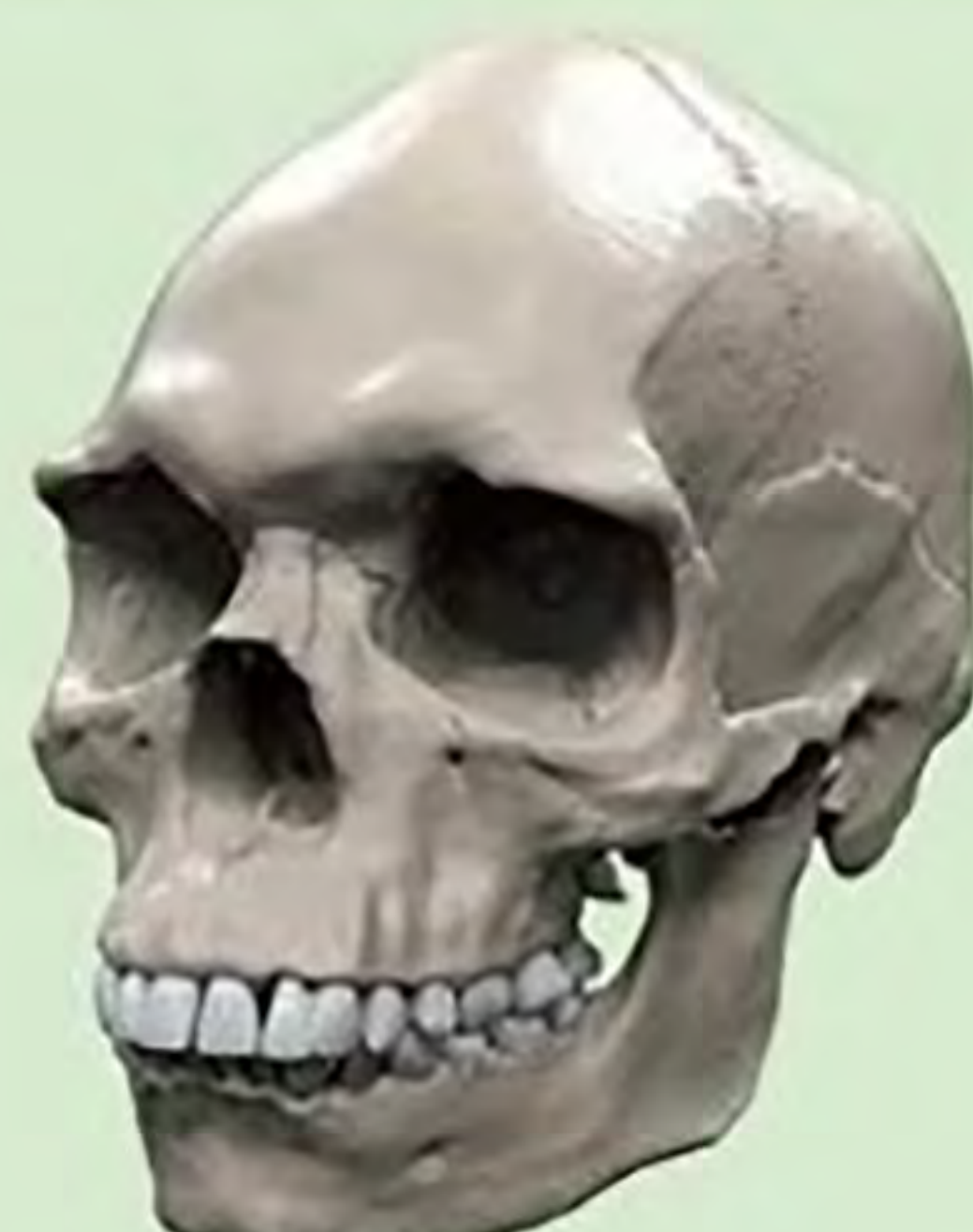

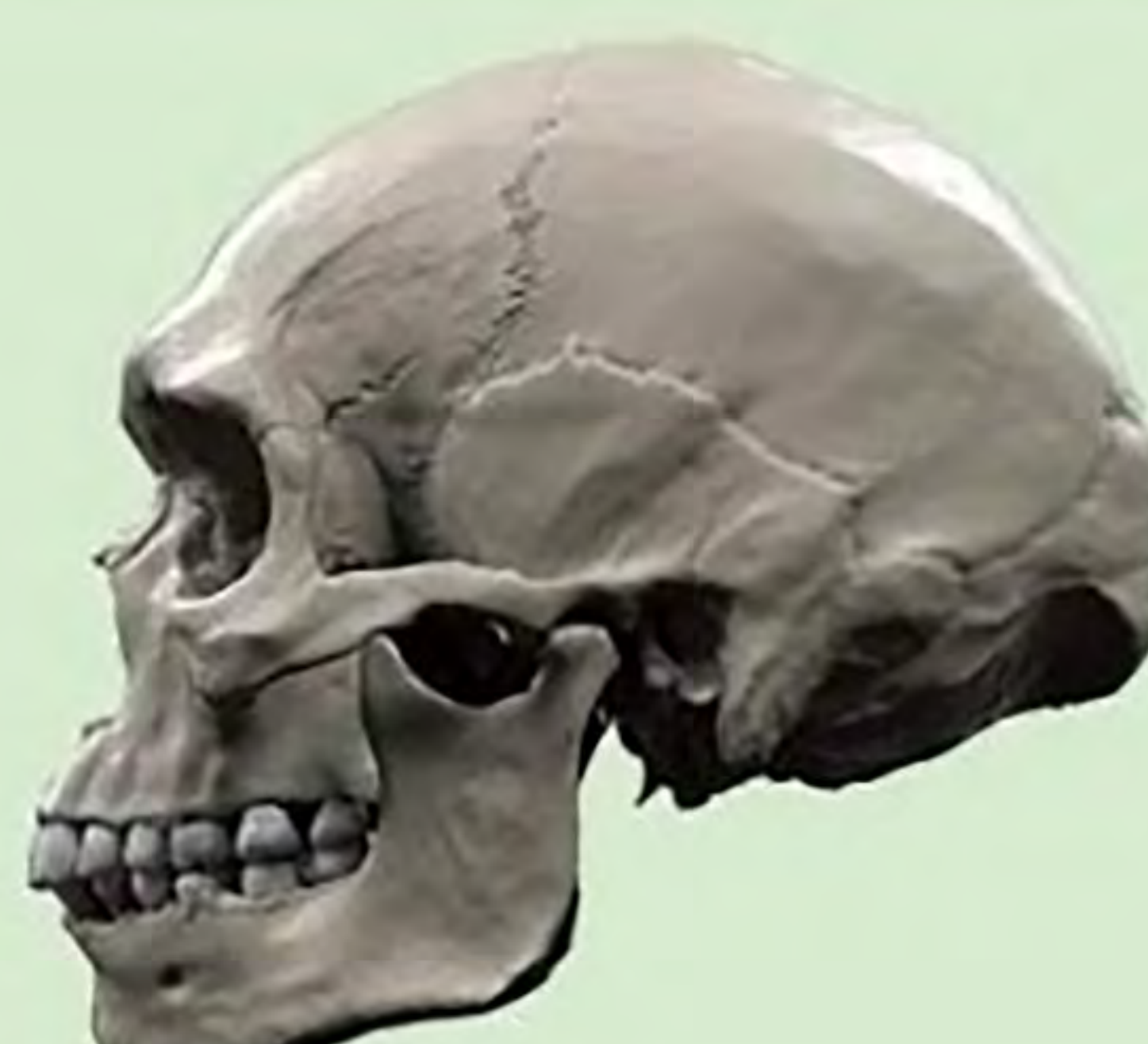

INDIGENOUS AUSTRALIAN
(male, age 40)



THE MORPHOLOGY OF THE SKULLS VARIES MORE WITHIN MAJOR RACIAL GROUPS THAN AMONG THE GROUPS THEMSELVES

THE SKULL

SOME MORPHOLOGICAL TRAITS OF THE SKULL OF MAJOR GROUPS OF REGIONAL ANCESTRY

	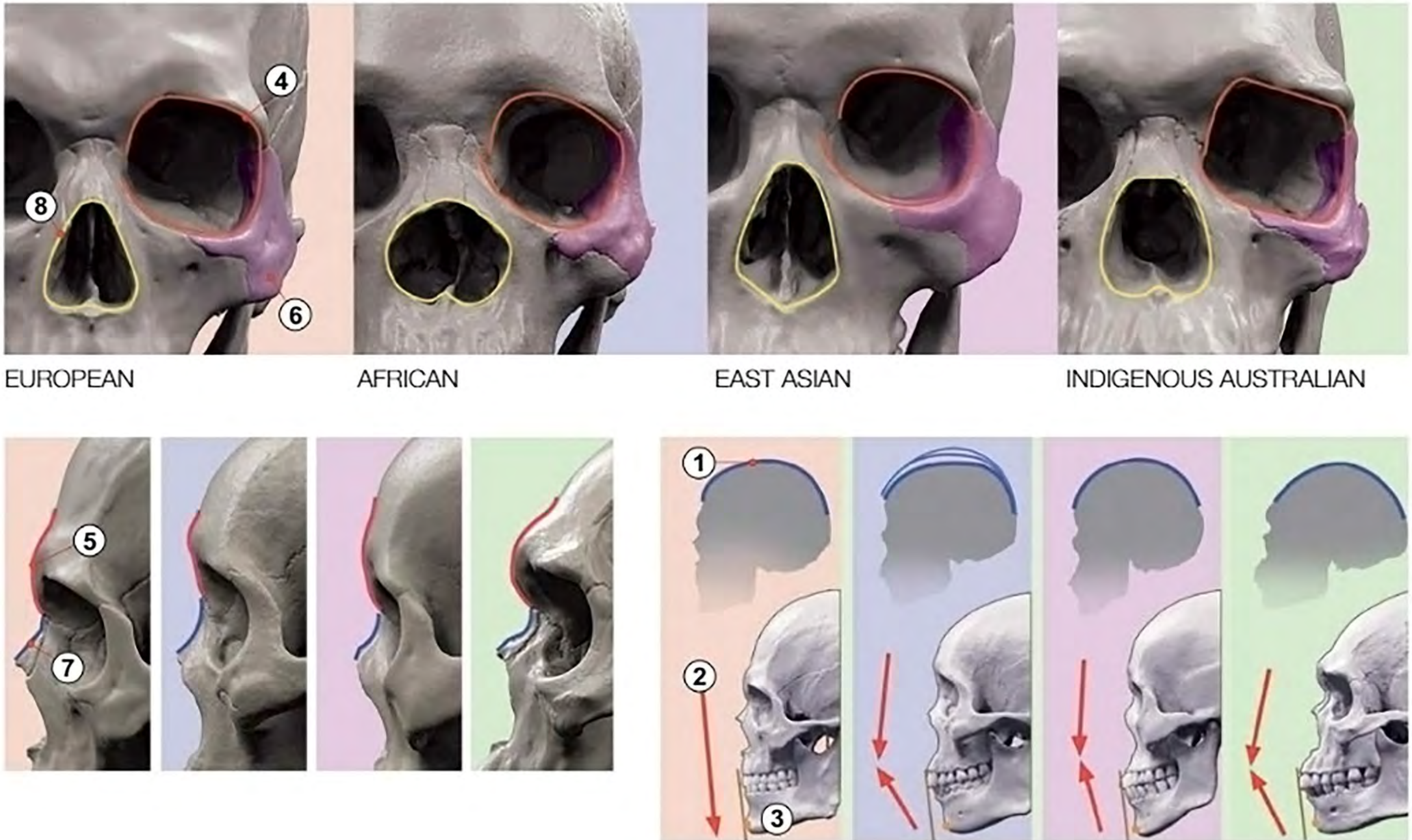 EUROPEAN	AFRICAN	EAST ASIAN	INDIGENOUS AUSTRALIAN
① SAGITTAL CONTOUR	HIGH ROUNDED	HIGHLY VARIABLE	ARCHED	PARABOLIC
② FACIAL PROFILE	ORTHOGNATIC	PROGNATHIC	MEDIUM TO FLAT	PROGNATHIC
③ CHIN PROJECTION	PROMINENT	REDUCED	MODERATE	REDUCED
④ ORBITAL FORM	ROUND TO ANGULAR	RECTANGULAR	ROUND	ANGULAR
⑤ BROW RIDGES	PROMINENT	MODERATE	REDUCED TO ABSENT	VERY PROMINENT
⑥ FORM OF THE CHEEK BONE	REDUCED	REDUCED	PROJECTING	PROJECTING
⑦ NASAL PROFILE	STRAIGHT	STRAIGHT TO CONCAVE	CONCAVE	CONCAVE
⑧ NASAL OPENING	NARROW TO MEDIUM	WIDE, ROUNDED	NARROW TO WIDE	WIDE



THE MORPHOLOGY OF THE SKULLS VARIES MORE WITHIN MAJOR RACIAL GROUPS THAN AMONG THE GROUPS THEMSELVES





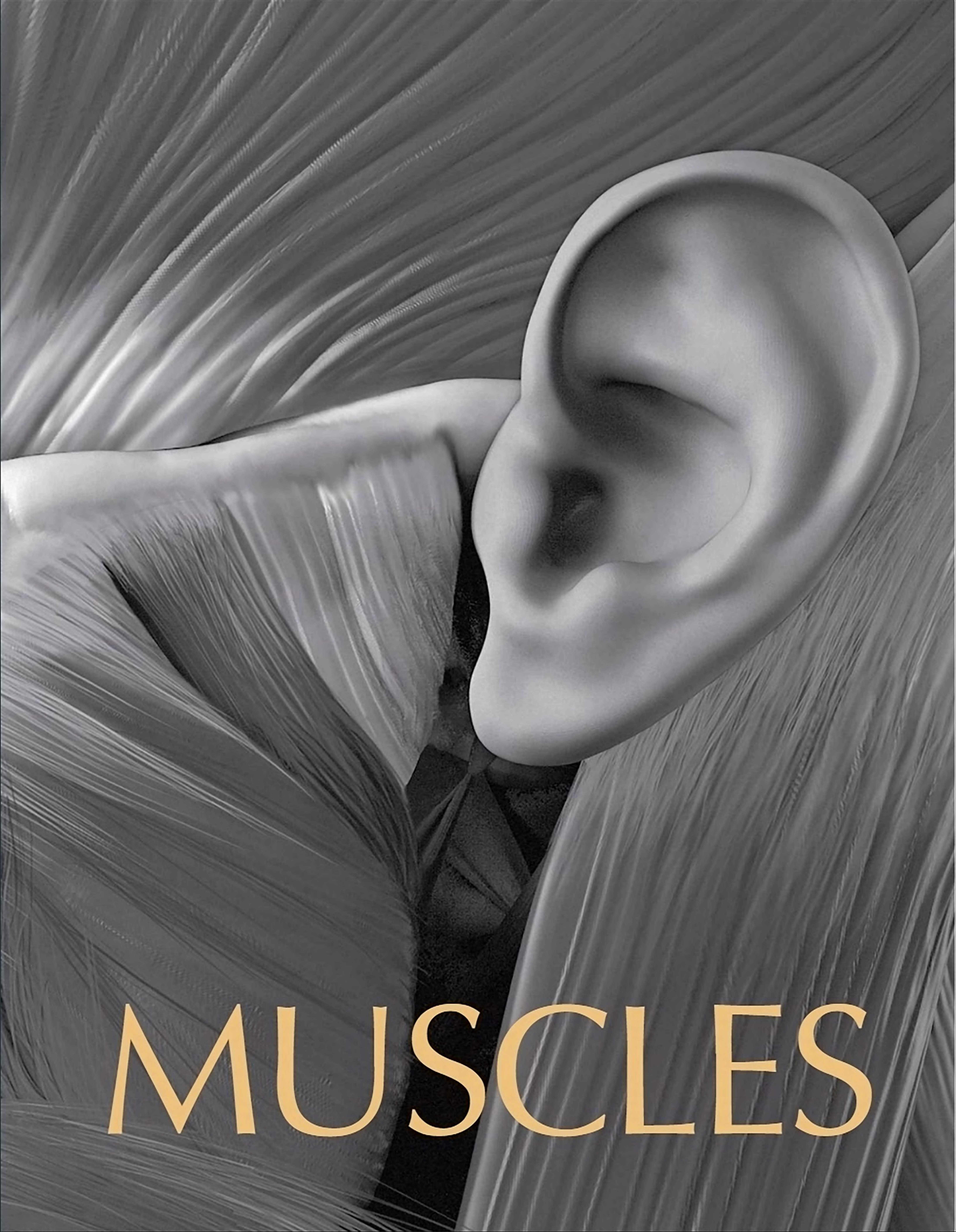

MUSCLES

MUSCLES OF THE HEAD

FRONTAL VIEW



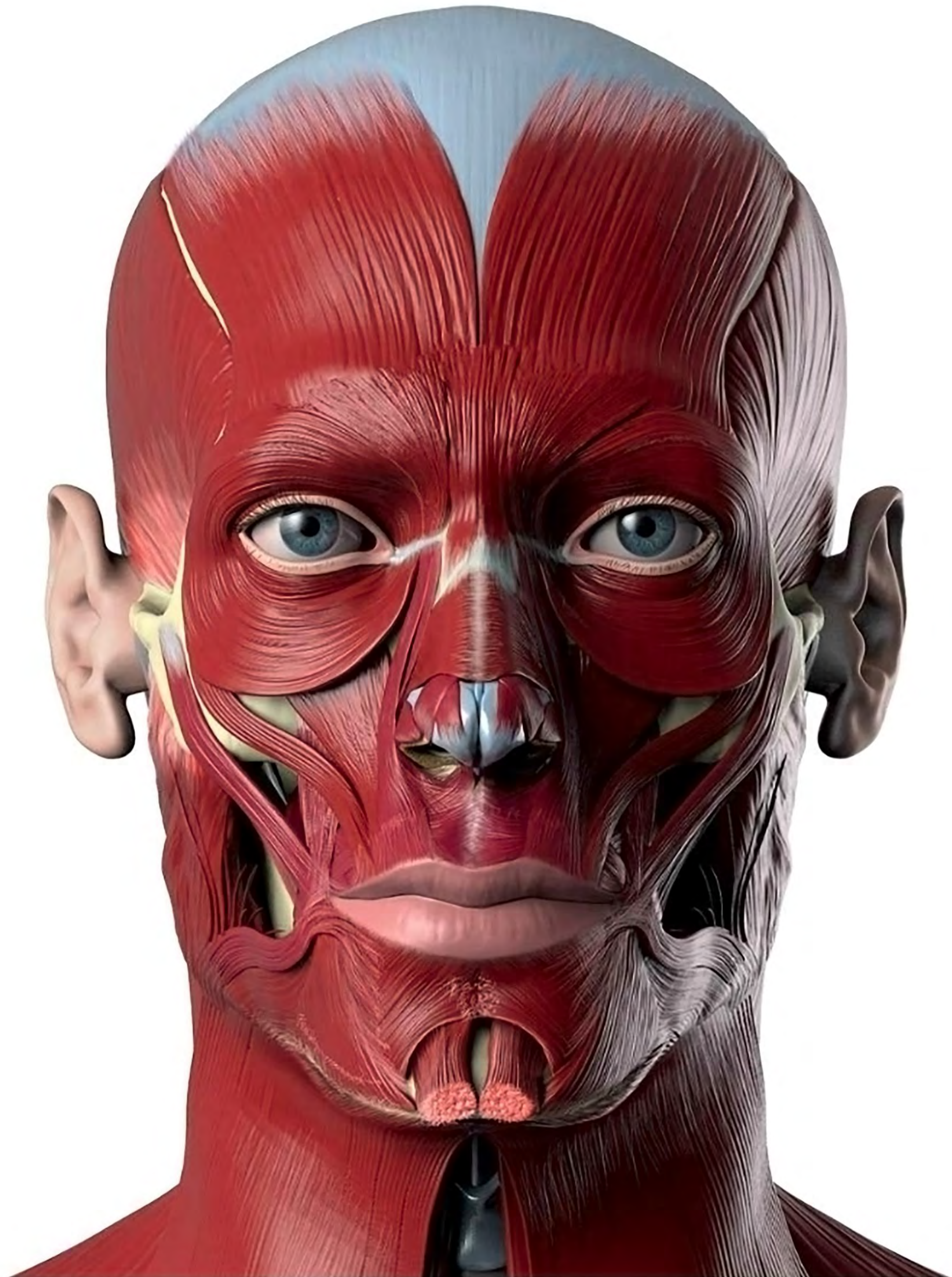

MUSCLES OF THE HEAD

3/4 FRONTAL VIEW



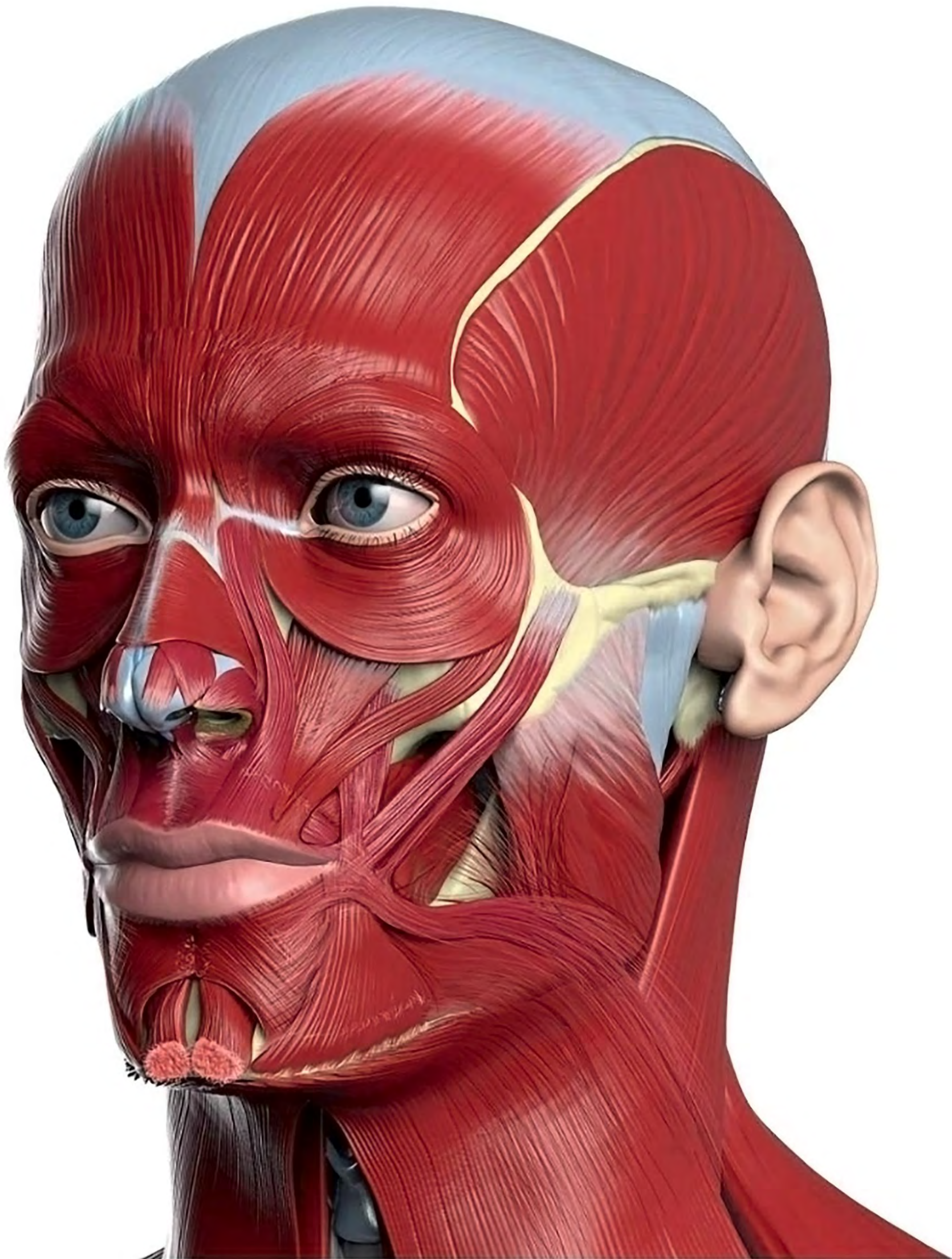

MUSCLES OF THE HEAD

PROFILE VIEW



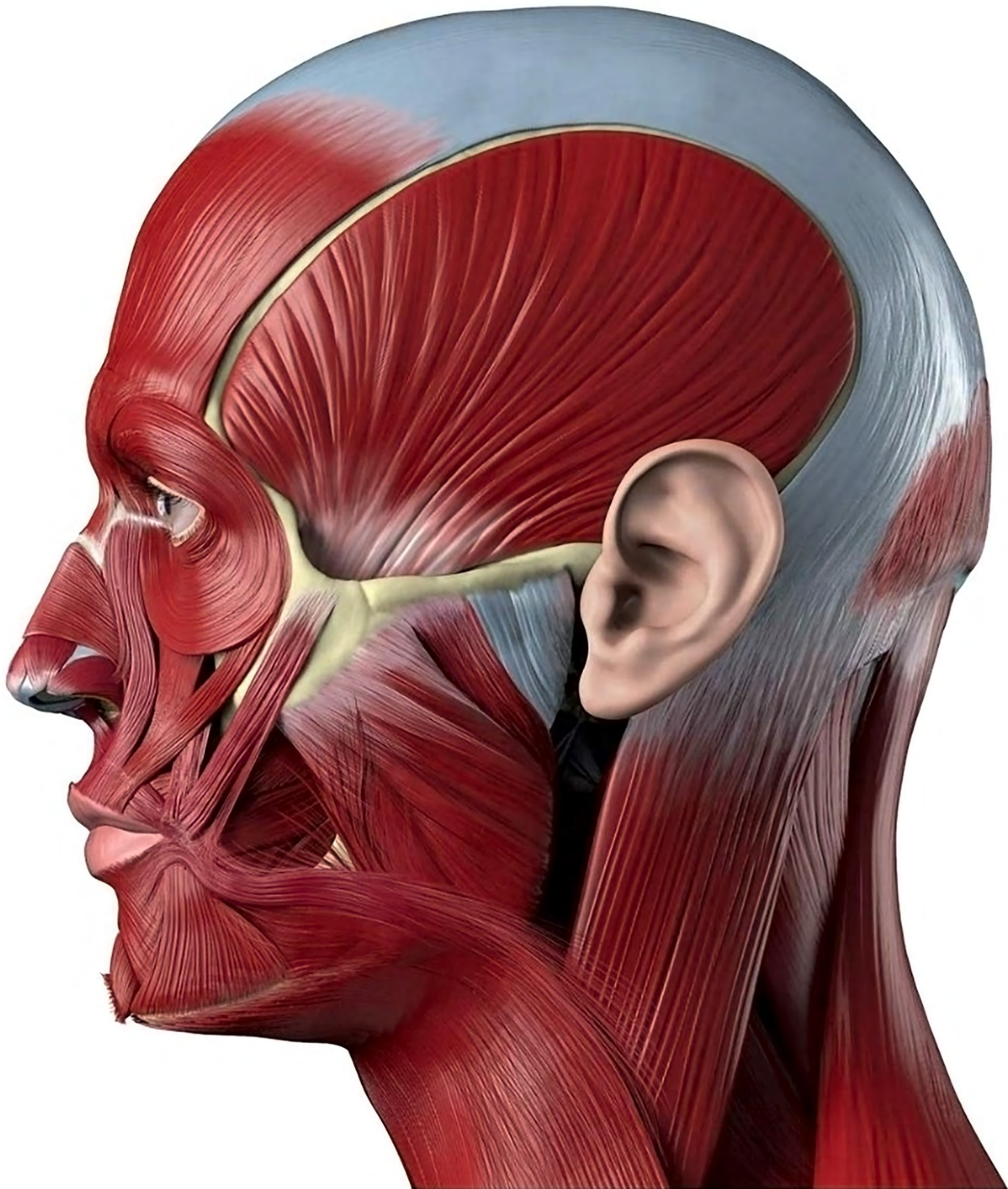

MUSCLES OF THE HEAD

3/4 BACK VIEW



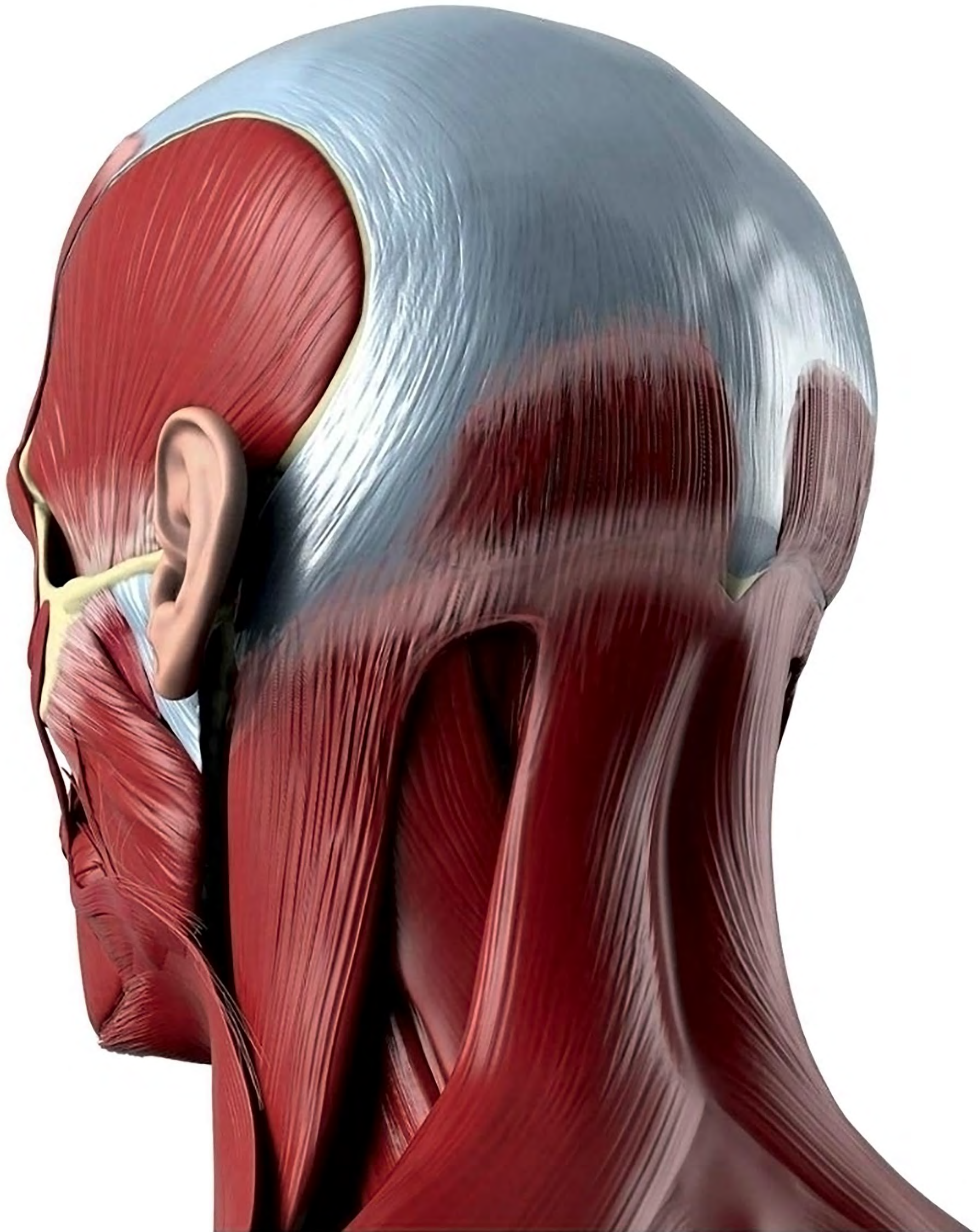

MUSCLES OF THE HEAD

BACK VIEW



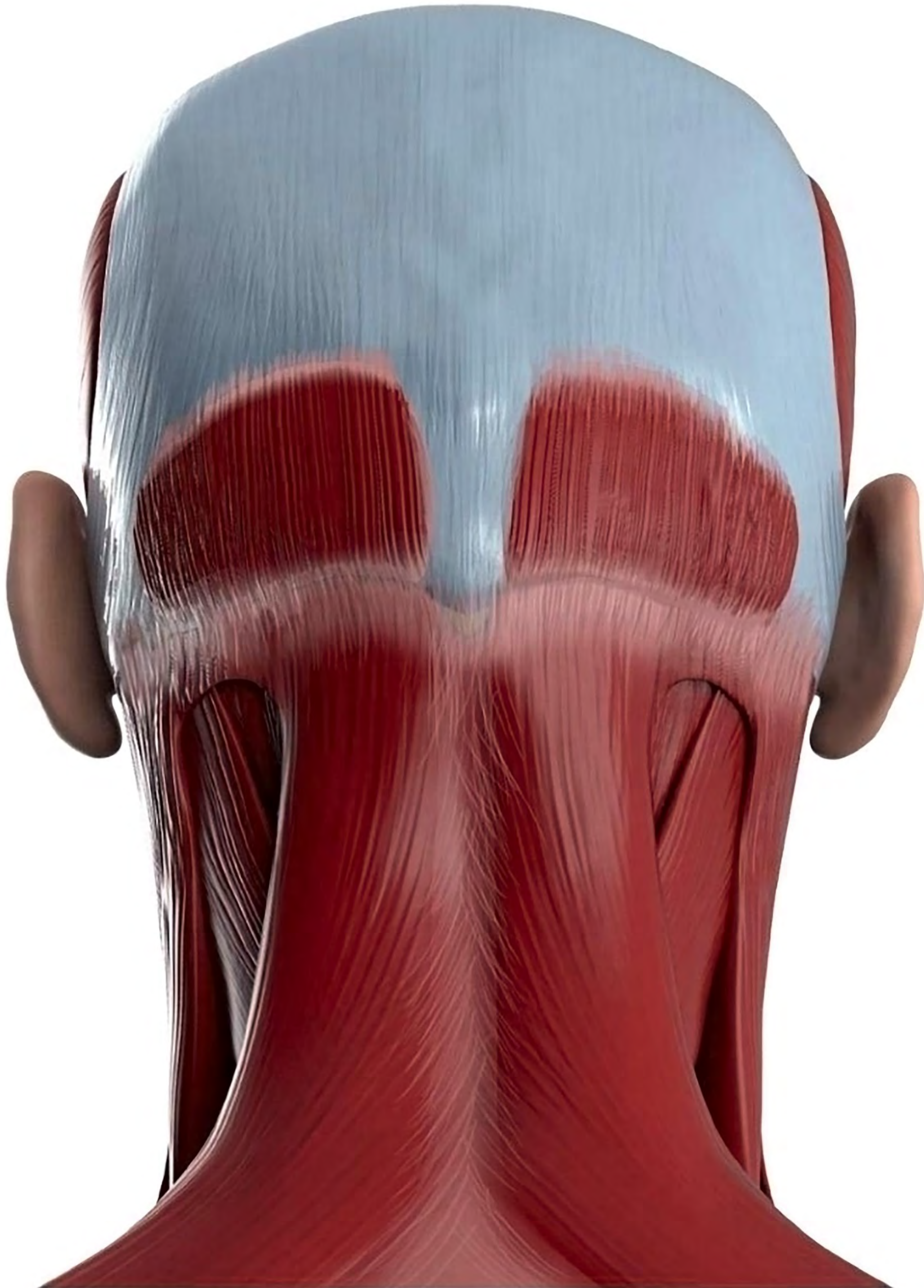

MUSCLES OF THE HEAD

TOP VIEW



MUSCLES OF THE HEAD

FRONTAL VIEW



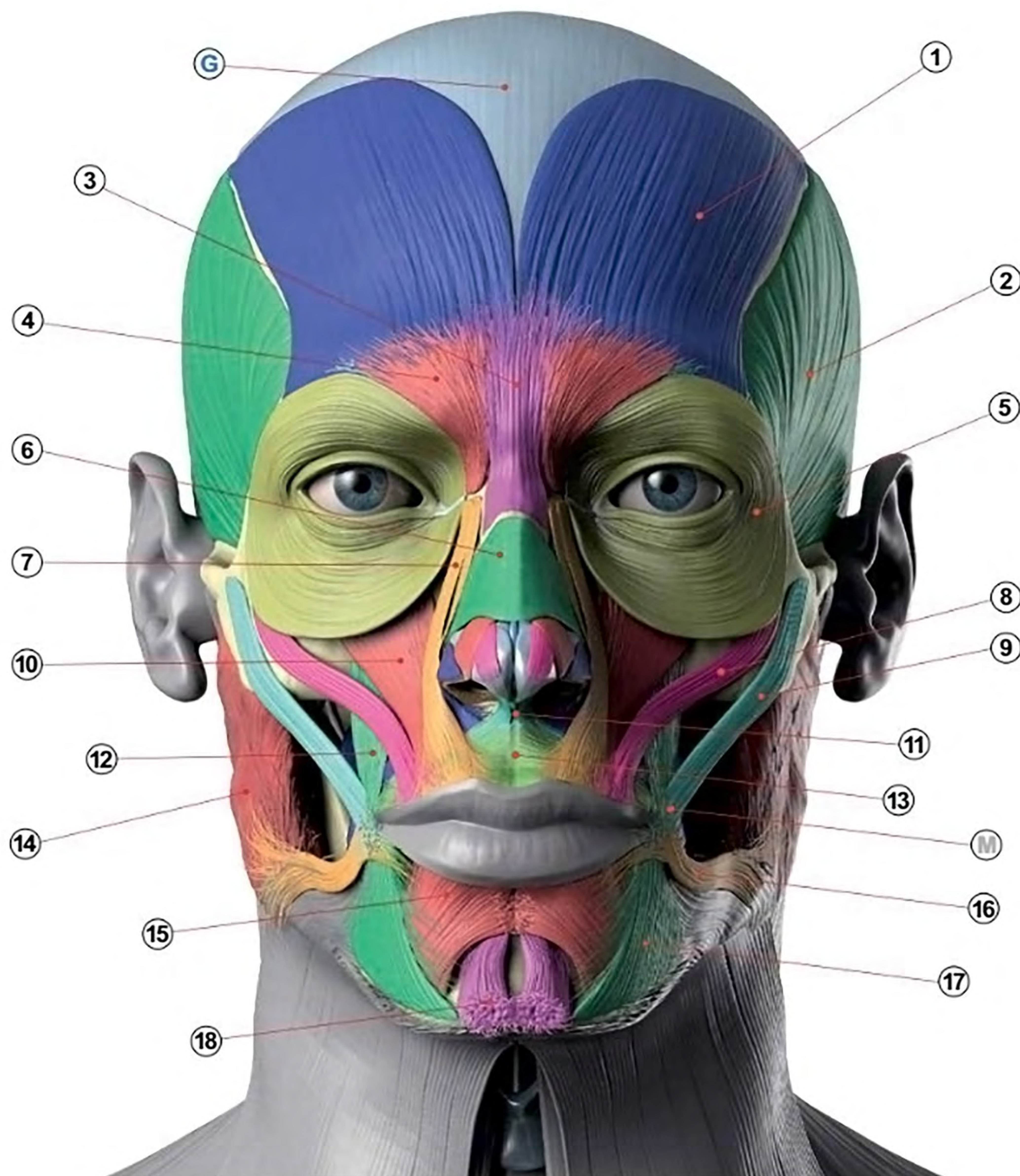

G GALEA APONEUROTICA

1 FRONTALIS

2 TEMPORALIS

3 PROCERUS

4 DEPRESSOR SUPERCILII

5 ORBICULARIS OCULI

6 NASALIS (transverse portion)

7 L.L.S.A.N*

8 ZYGOMATICUS MINOR

9 ZYGOMATICUS MAJOR

10 LEVATOR LABII SUPERIORIS

11 DEPRESSOR SEPTI NASI

* Levator labii superioris alaeque nasi muscle

MUSCLES OF THE HEAD

3/4 FRONTAL VIEW



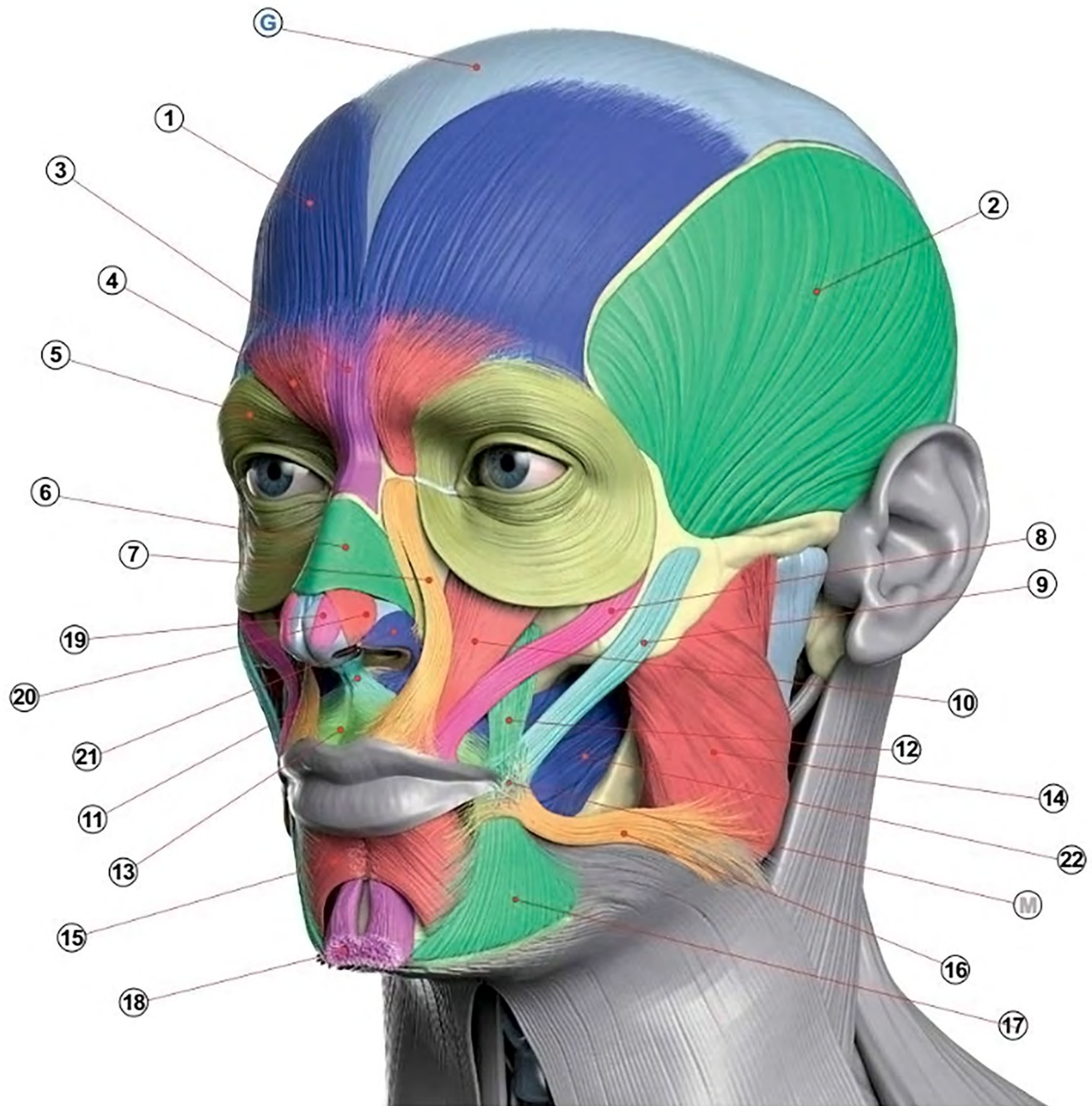

⑫ LEVATOR ANGULI ORIS

⑬ ORBICULARIS ORIS

Ⓜ MODIOLUS

⑭ MASSETER

⑮ DEPRESSOR LABII INFERIORIS

⑯ RISORius

⑰ DEPRESSOR ANGULI ORIS

⑱ MENTALIS

⑲ COMPRESSOR NARII MINOR

⑳ DILATOR NARIS ANTERIOR

㉑ NASALIS (alar portion)

㉒ BUCCINATOR

MUSCLES OF THE HEAD

PROFILE VIEW

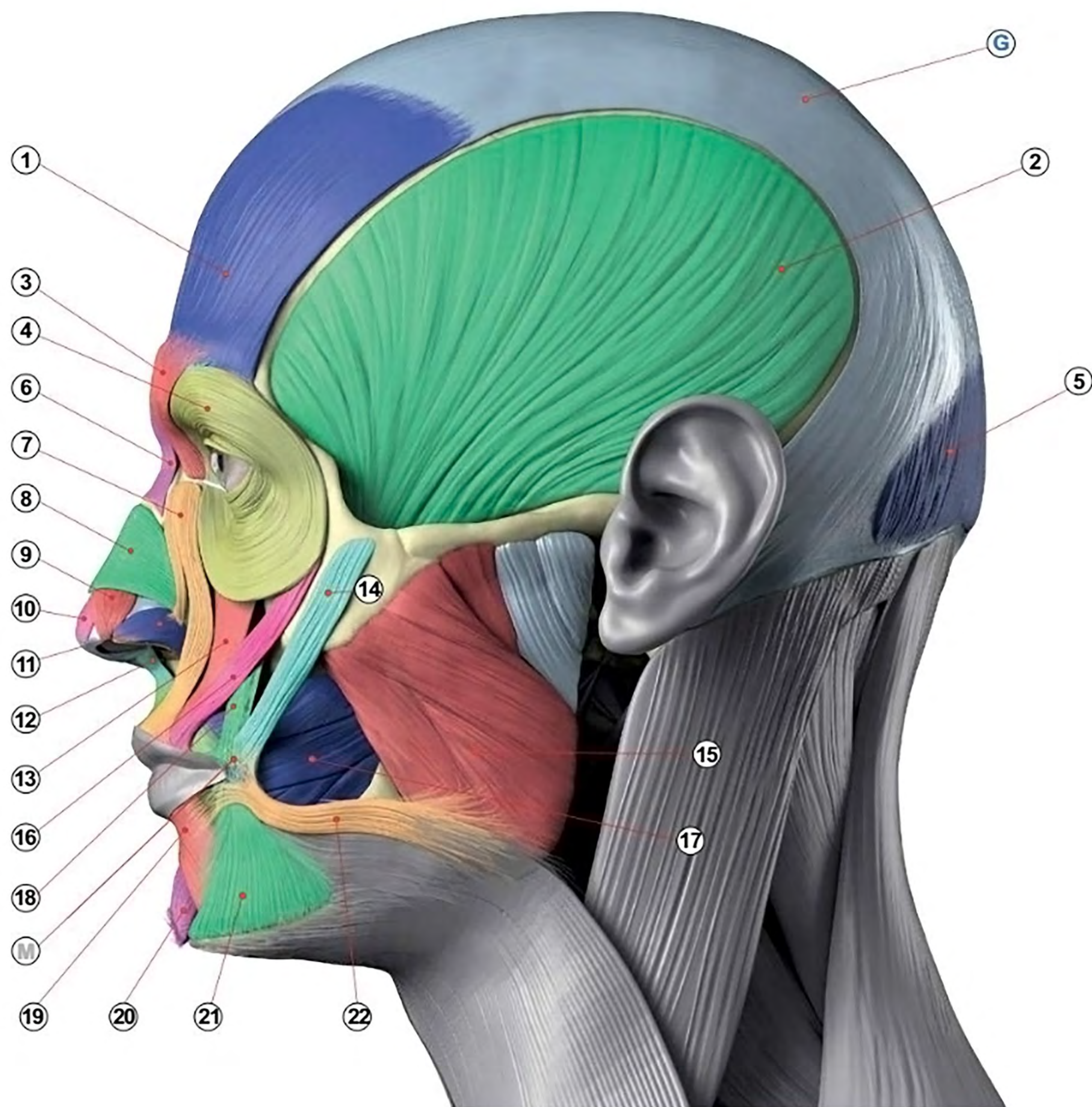

Ⓔ	GALEA APONEUROTICA	Ⓔ	PROCERUS
①	FRONTALIS	⑦	L.L.S.A.N*
②	TEMPORALIS	⑧	NASALIS
③	DEPRESSOR SUPERCILII	⑨	DILATOR NARIS ANTERIOR
④	ORBICULARIS OCULI	⑩	COMPRESSOR NARIUM MINOR
⑤	OCCIPITALIS	⑪	NASALIS (alar portion)

* Levator labii superioris alaeque nasi muscle

MUSCLES OF THE HEAD

3/4 BACK VIEW



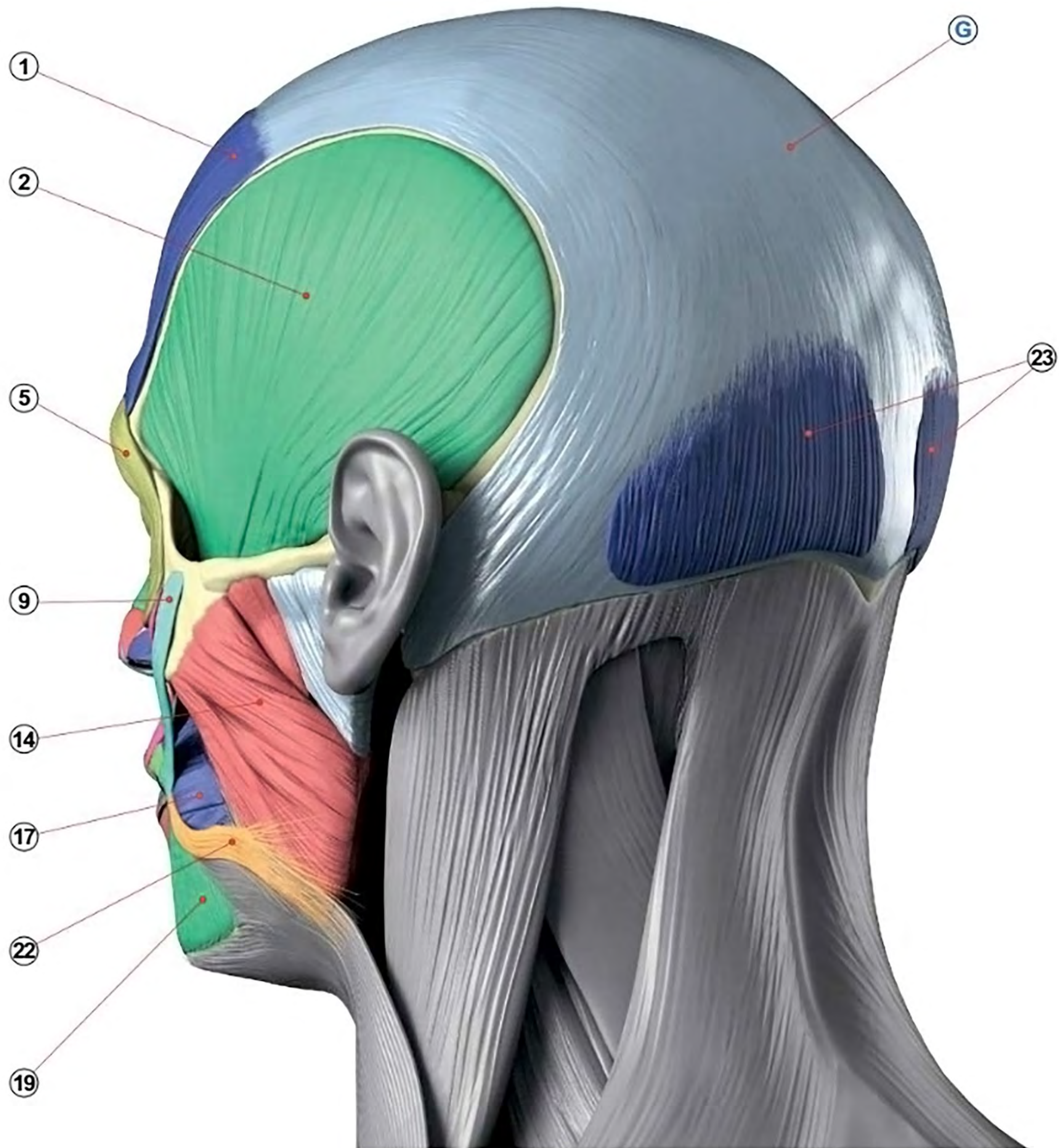

⑫ DEPRESSOR SEPTI NASI

⑬ LEVATOR LABII SUPERIORIS

Ⓜ MODIOLUS

⑭ ZYGOMATICUS MAJOR

⑮ MASSETER

⑯ ZYGOMATICUS MINOR

⑰ BUCCINATOR

⑱ LEVATOR ANGULI ORIS

⑲ DEPRESSOR LABII INFERIORIS

⑳ MENTALIS

㉑ DEPRESSOR ANGULI ORIS

㉒ RISORius

MUSCLES OF THE HEAD

BACK VIEW



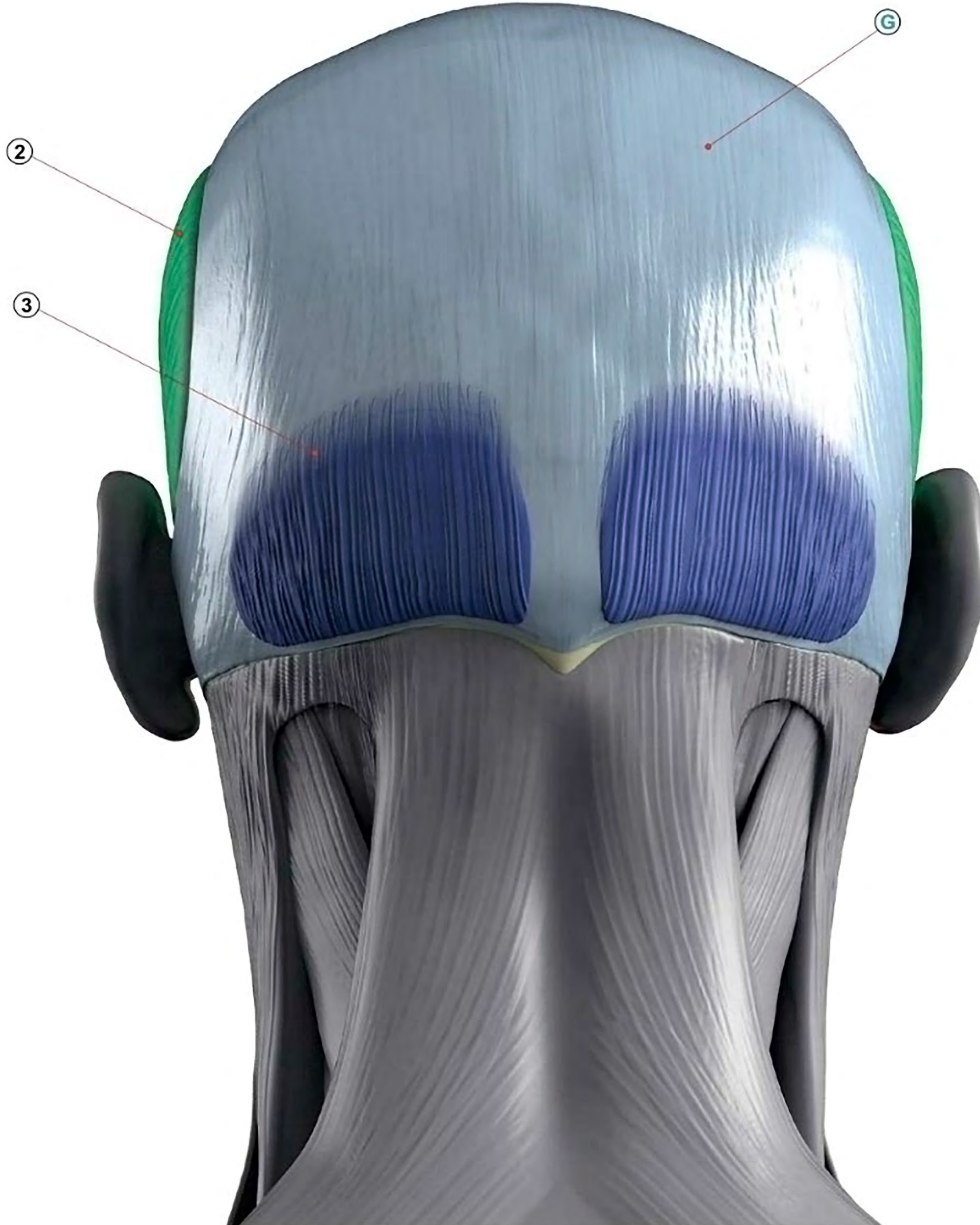

MUSCLES OF THE HEAD

TOP VIEW



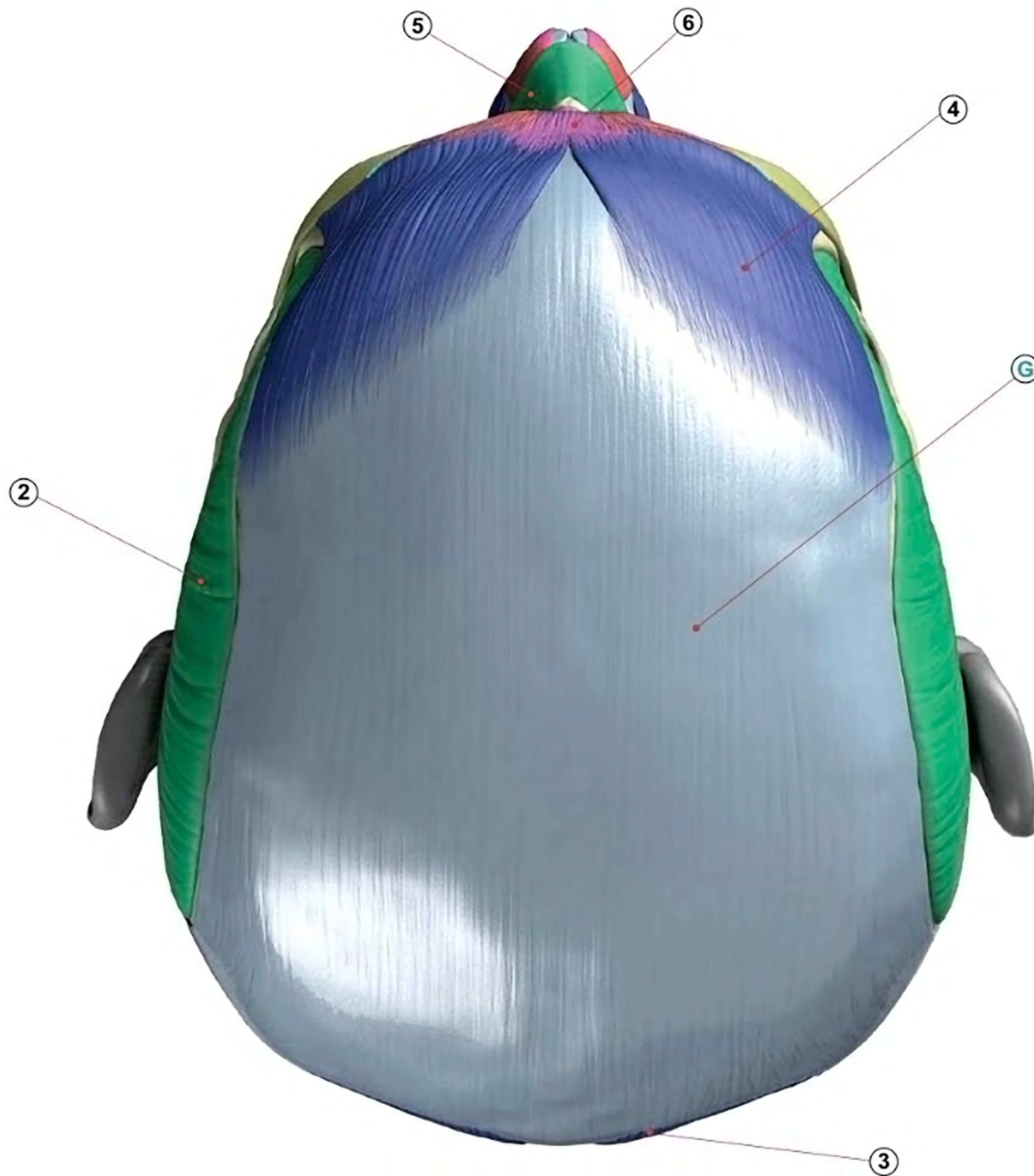

G GALEA APONEUROTICA

2 TEMPORALIS

3 OCCIPITALIS

4 FRONTALIS

5 NASALIS

6 PROCERUS

MUSCLES OF THE HEAD

MUSCLES OF MASTICATION AND FACIAL MUSCLES

THE MUSCLES OF THE HEAD CAN BE DIVIDED INTO MANY DIFFERENT MUSCLE GROUPS DIFFERING IN FUNCTIONS AND ACTIONS. WE WILL BE EXAMINING ONLY THOSE MUSCLES THAT SOMEHOW AFFECT THE FORM OF THE HEAD. THEY CAN BE DIVIDED INTO TWO MAIN GROUPS: MUSCLES OF THE FACE, WHICH ARE PRIMARILY RESPONSIBLE FOR **FACIAL EXPRESSIONS** AND THE **MUSCLES OF MASTICATION**, WHICH ARE RESPONSIBLE FOR CHEWING.



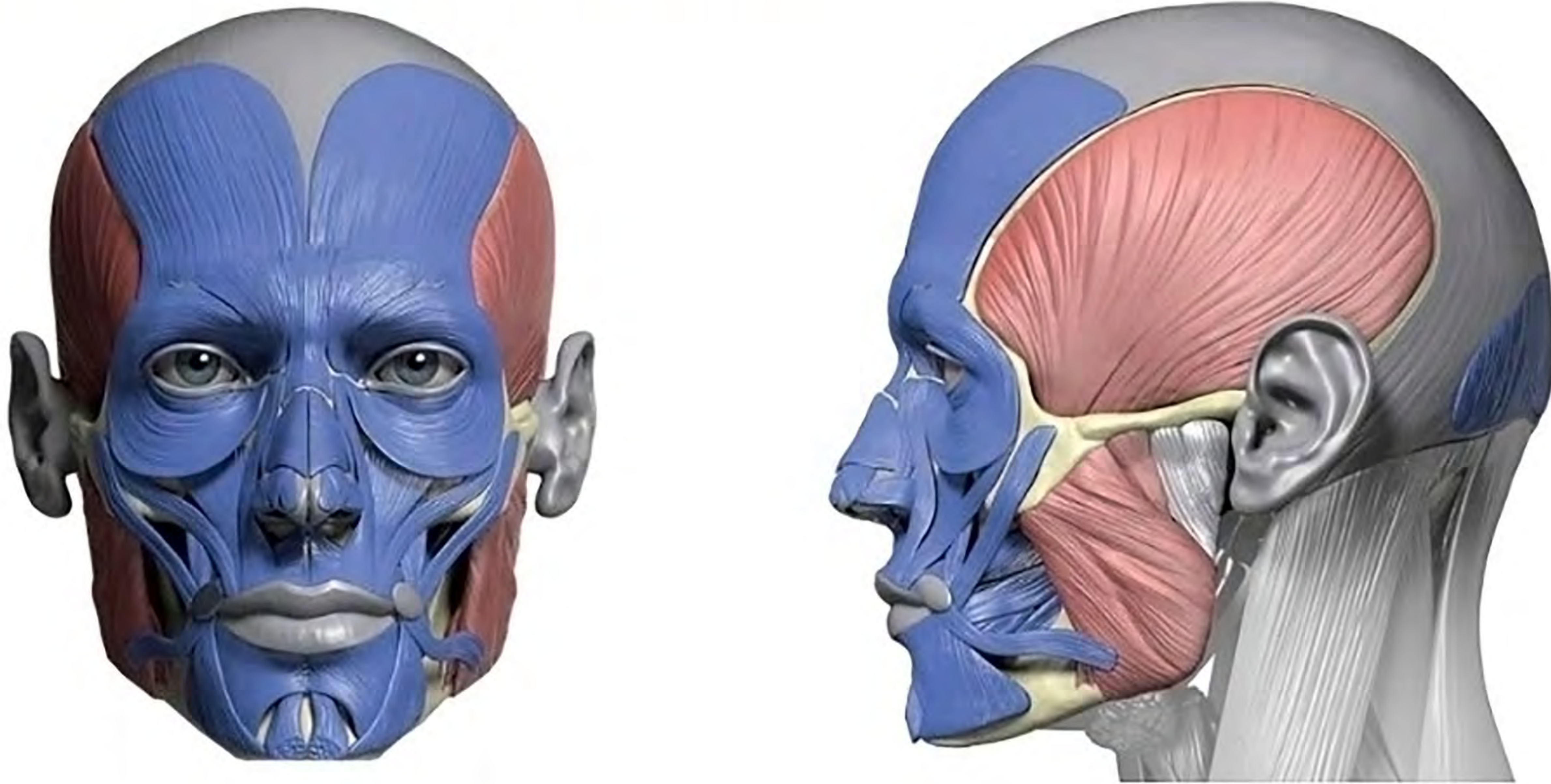

MUSCLES OF FACIAL EXPRESSION OR FACIAL MUSCLES ARE EXTREMELY IMPORTANT MUSCLES AS THEY ARE CHIEFLY RESPONSIBLE FOR NONVERBAL COMMUNICATION BETWEEN HUMANS. THESE MUSCLES ARE UNIQUE AS THEY GENERALLY ORIGINATE FROM THE SKULL, HOWEVER, UNLIKE MOST SKELETAL MUSCLES WHICH INSERT TO ANOTHER BONE, **FACIAL MUSCLES** INSERT INTO THE SUPERFICIAL FASCIA, DERMIS OF THE SKIN OR EVEN OTHER MUSCLES. AND AS A RESULT, WHEN THEY CONTRACT, THE SKIN MOVES.



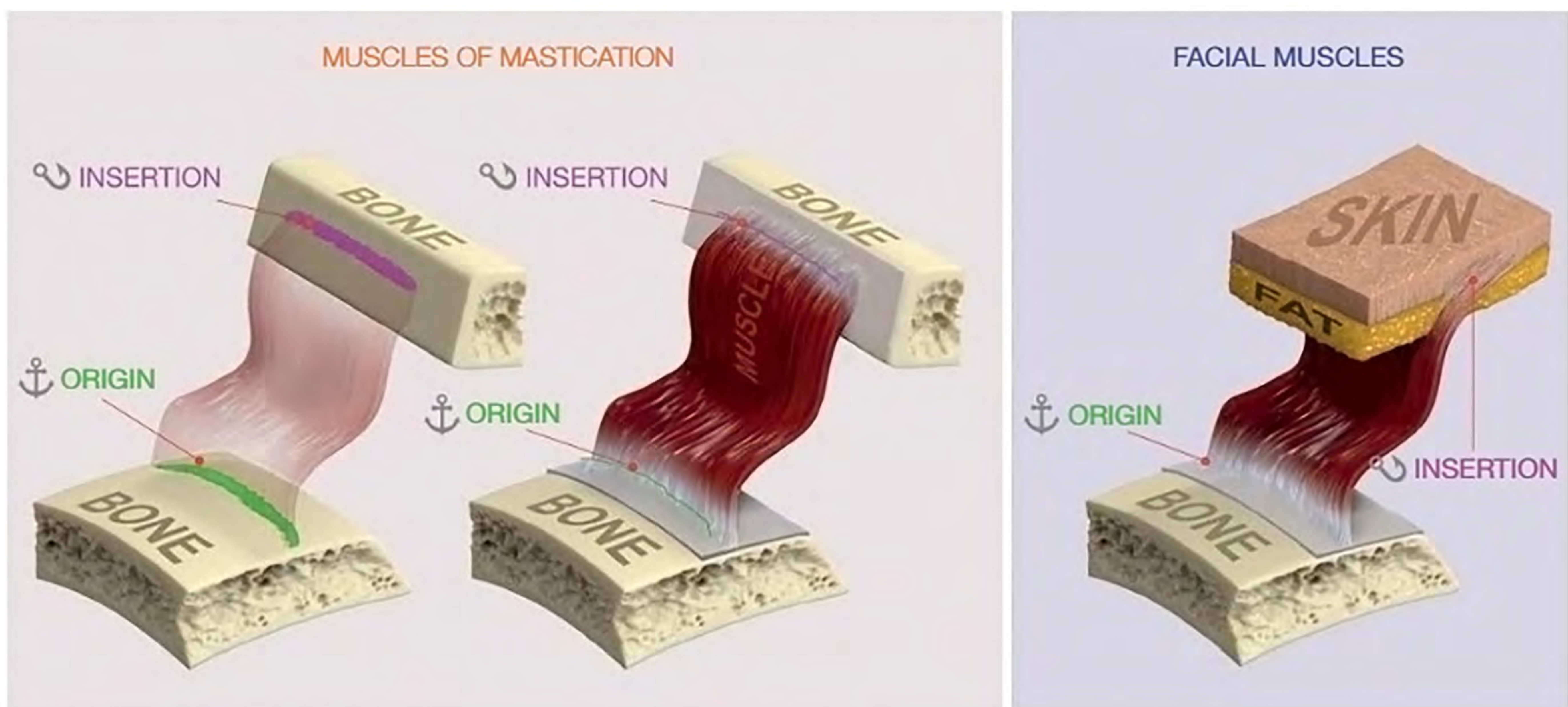

THE **ORIGIN** OF THE MUSCLE IS THE MOST STATIONARY ATTACHMENT SITE OF A MUSCLE TO A BONE, THE OPPOSITE END OF ITS **INSERTION**

MUSCLES OF THE HEAD

MUSCLES OF MASTICATION AND FACIAL MUSCLES

FACIAL MUSCLES MOVE THE SKIN RATHER THAN A JOINT WHEN THEY CONTRACT.



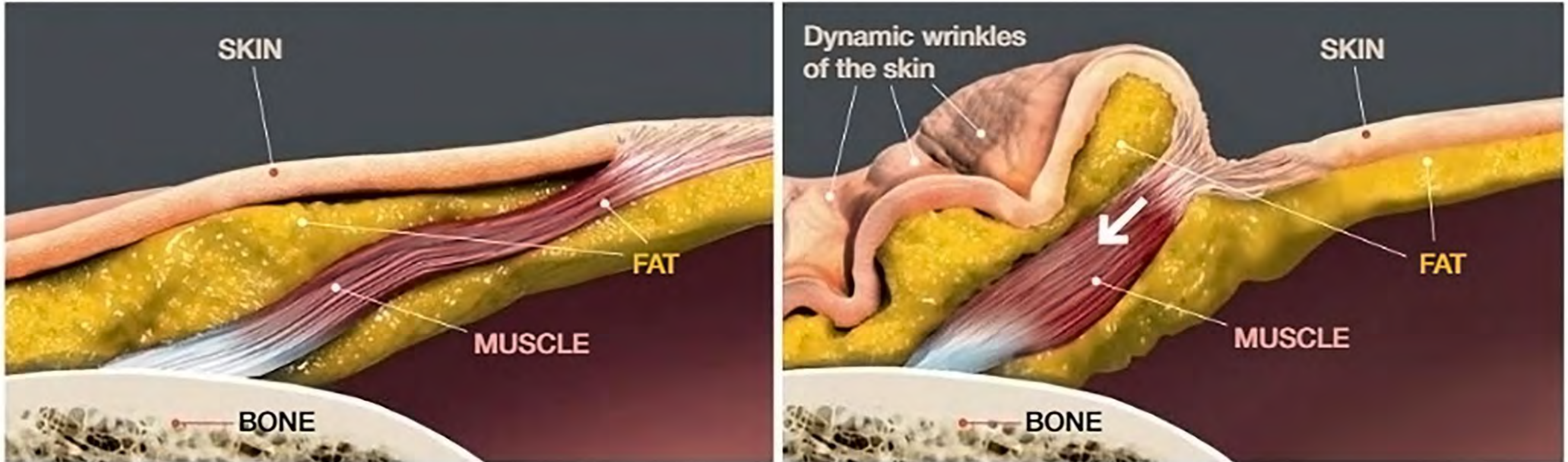

DYNAMIC WRINKLES APPEAR AS LINES IN THE **SKIN** OVERLYING THE CONTRACTED **MUSCLE**. THESE **WRINKLES** ARE ALWAYS ORIENTED IN A **PERPENDICULAR DIRECTION** RELATIVE TO THE **MUSCLE** FIBERS.



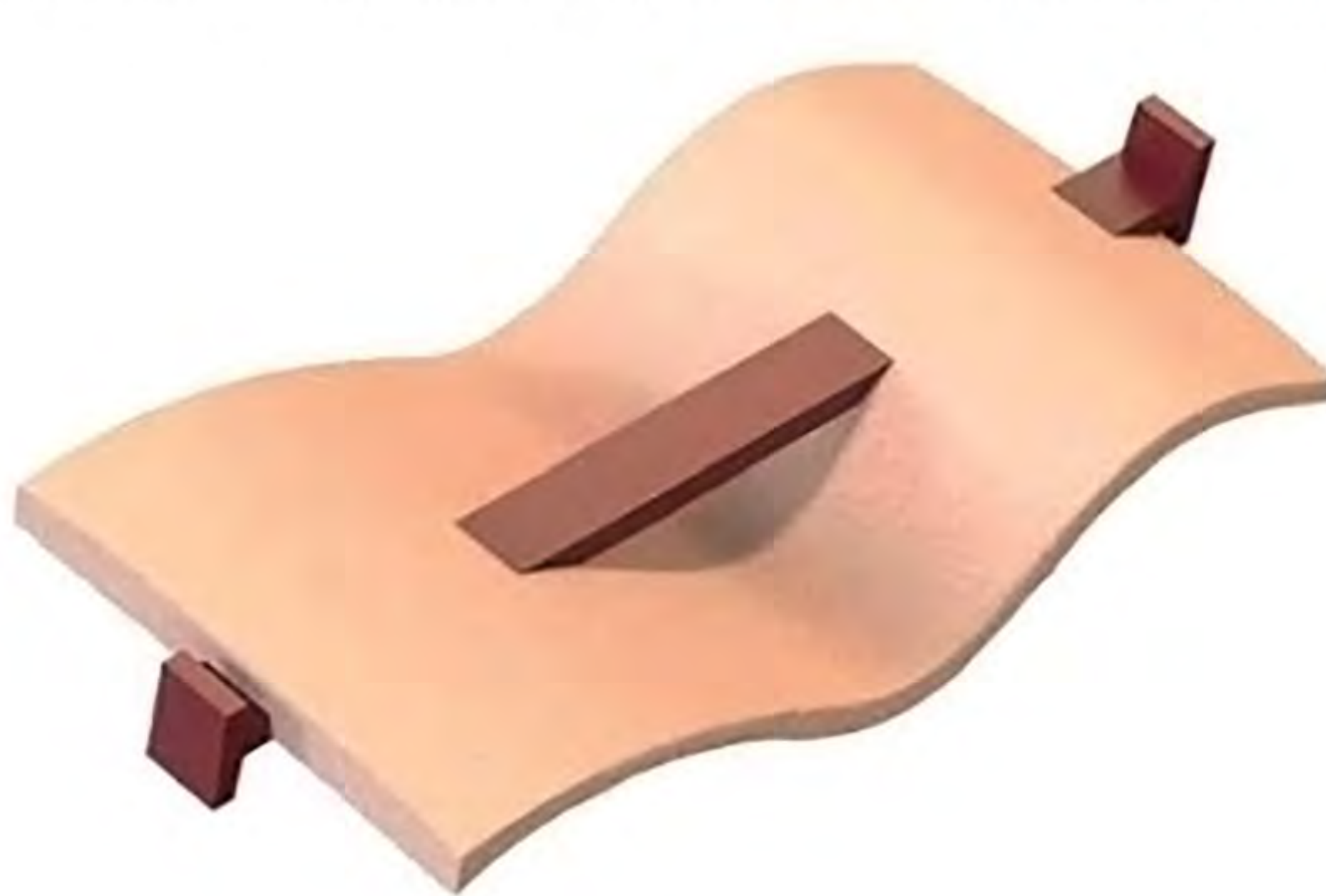

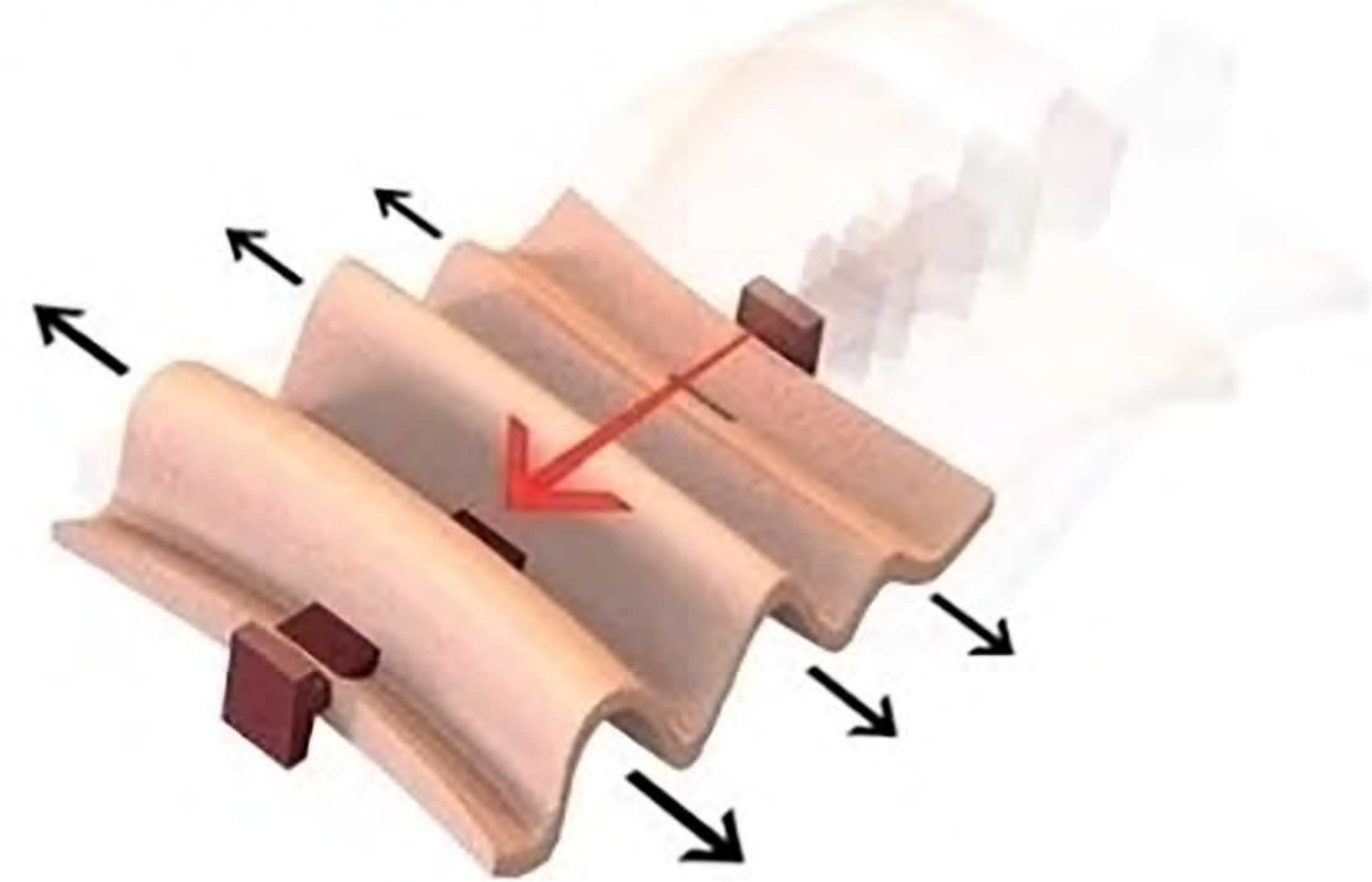

FACIAL MUSCLES, EXCEPT IF THE PERSON IS VERY LEAN, **DO NOT CREATE SURFACE DEFORMATIONS** AS EXTENSIVELY AS **SKELETAL MUSCLES**, LIKE THE **MUSCLES OF MASTICATION**. **FACIAL MUSCLES** ARE USUALLY THIN, VERY DELICATE, AND CONCEALED BY FAT. WHEN THE **FACIAL MUSCLES** CONTRACT, THEY CAN MOVE AND DISPLACE SURFACE SKIN, FAT PADS, AND EVEN OTHER **FACIAL MUSCLES**. **FACIAL MUSCLE** CONTRACTIONS CAUSE WRINKLES, FURROWS, RIDGES AND BULGES. COMBINATION OF THESE CHANGES IS WHAT WE CALL FACIAL EXPRESSIONS.

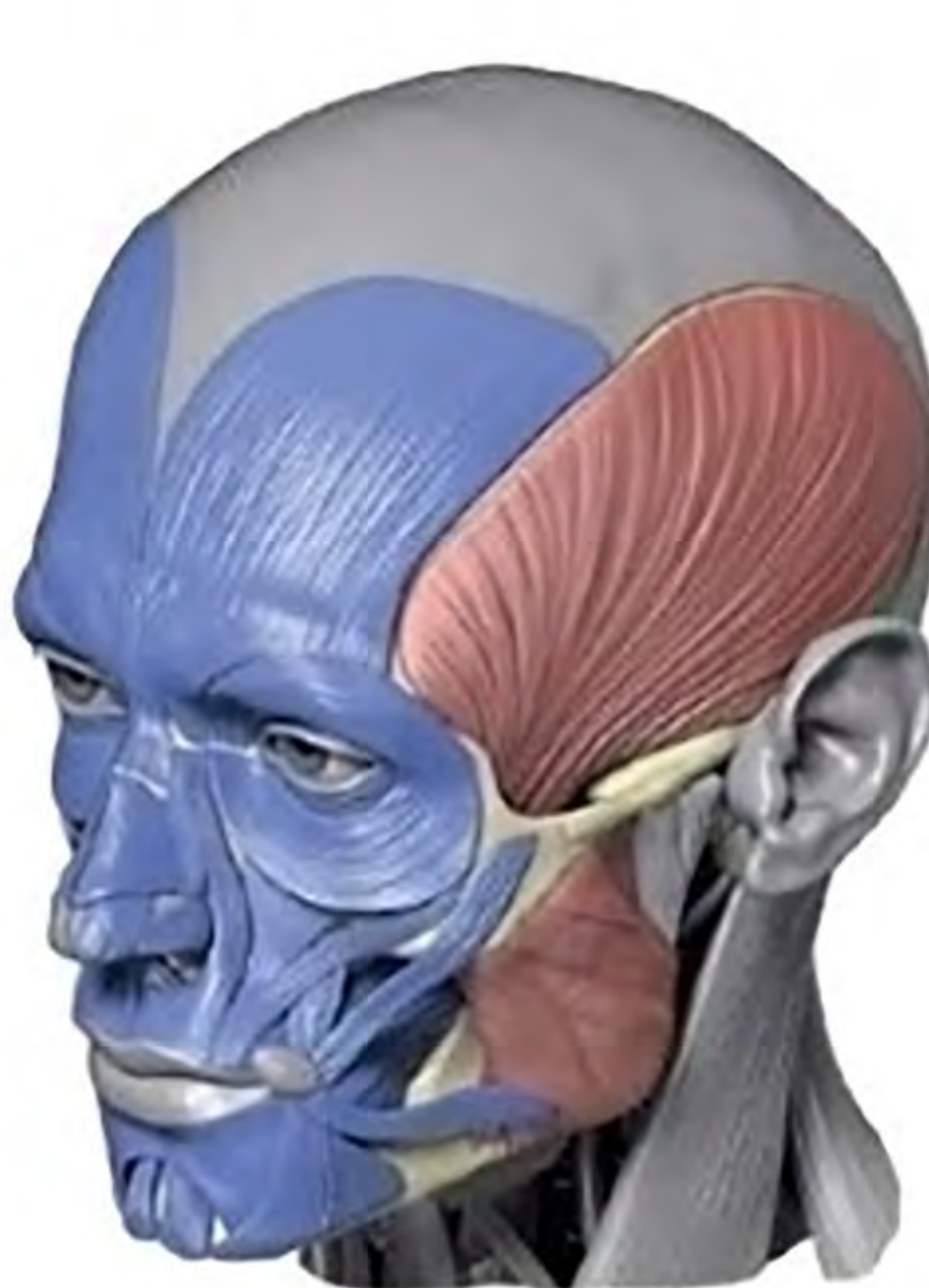

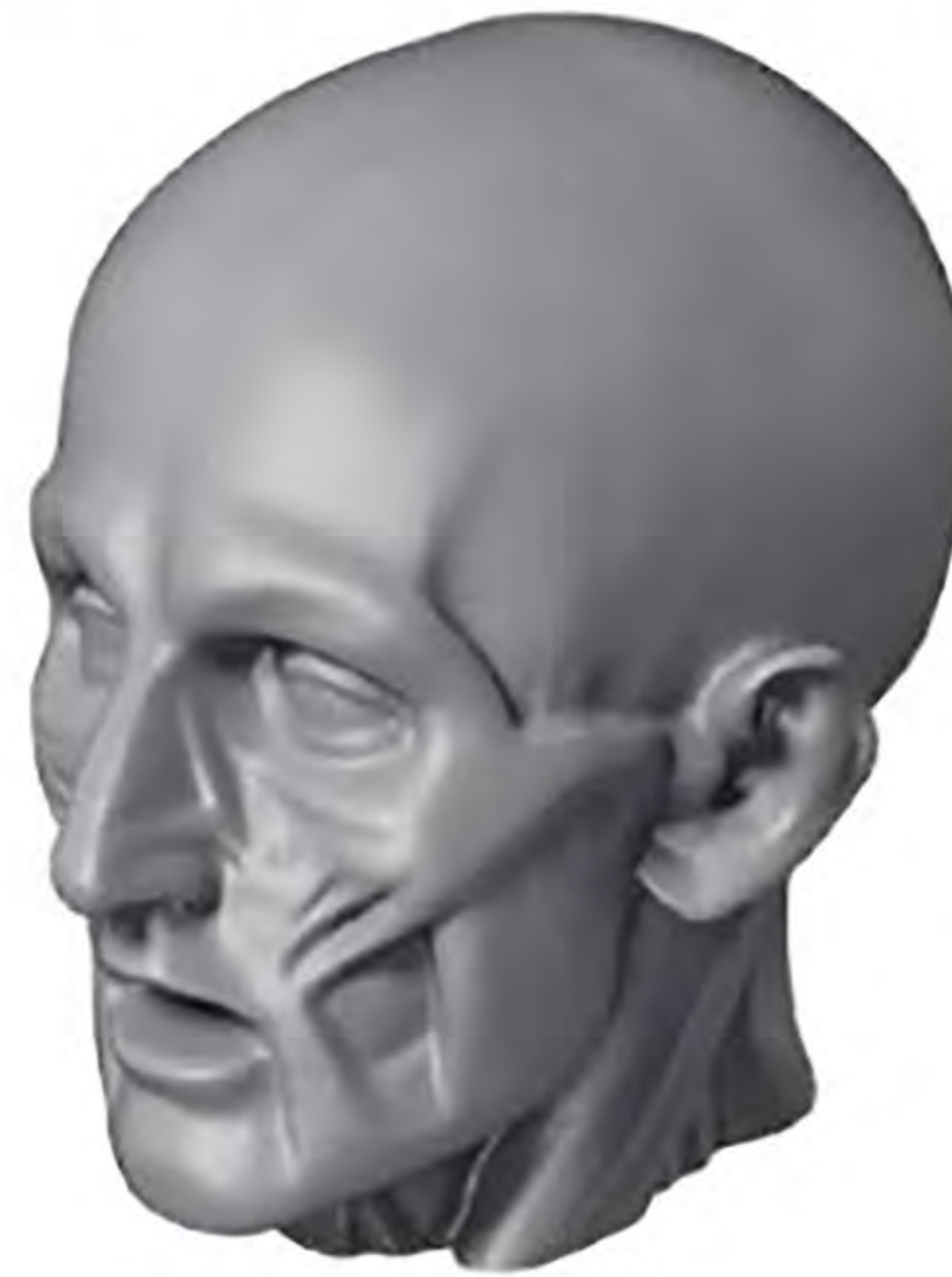

REGIONS OF THE HEAD



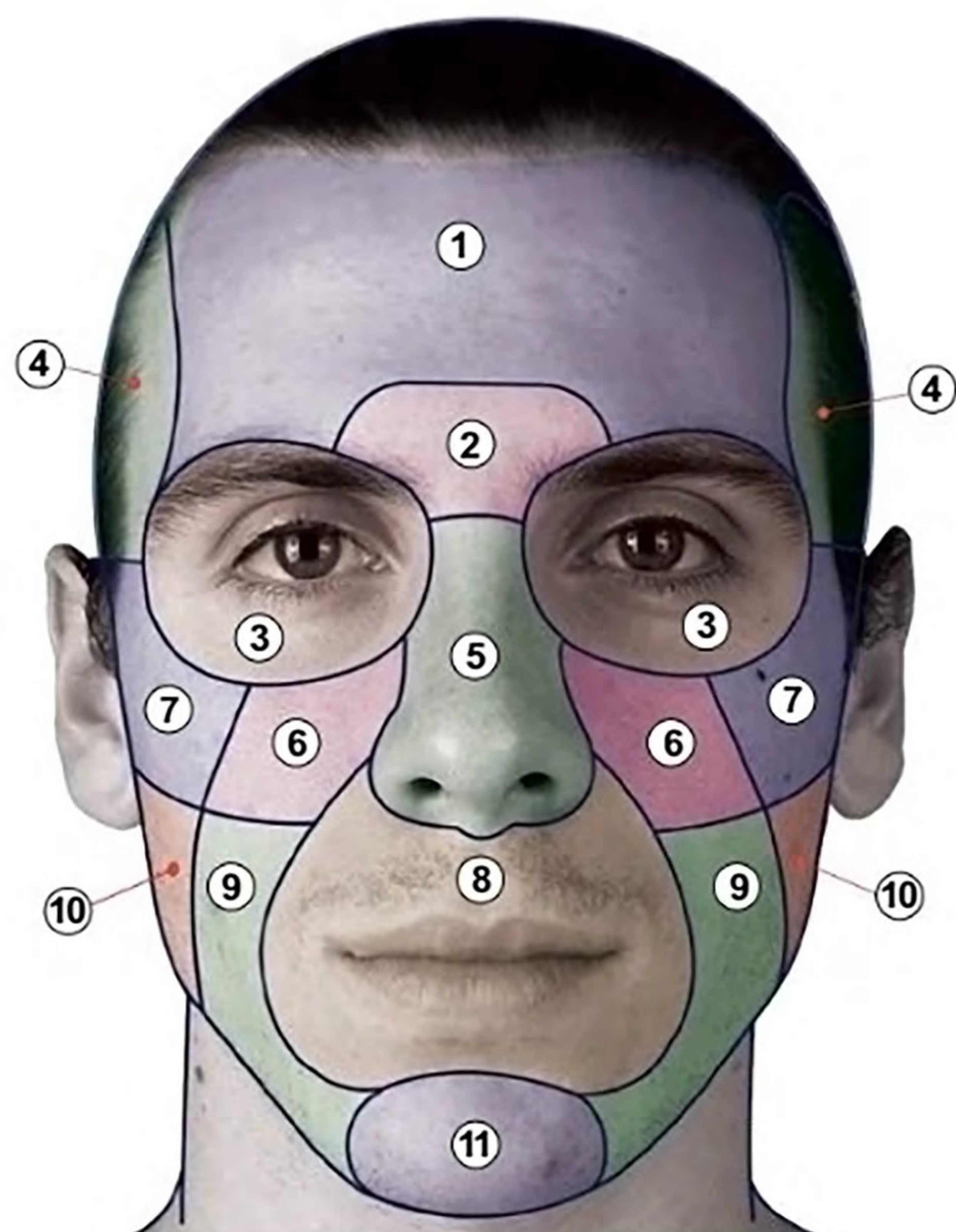

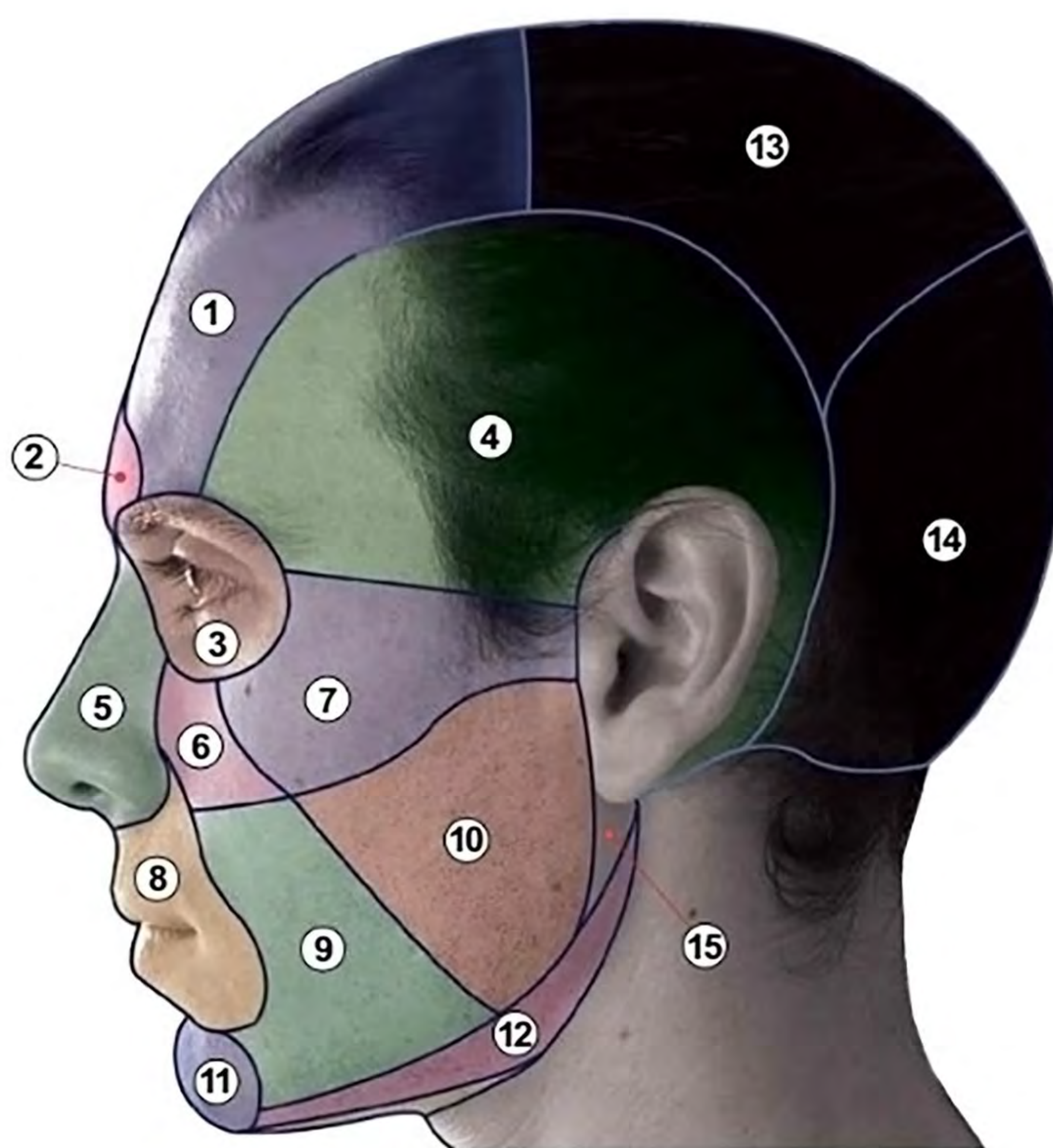

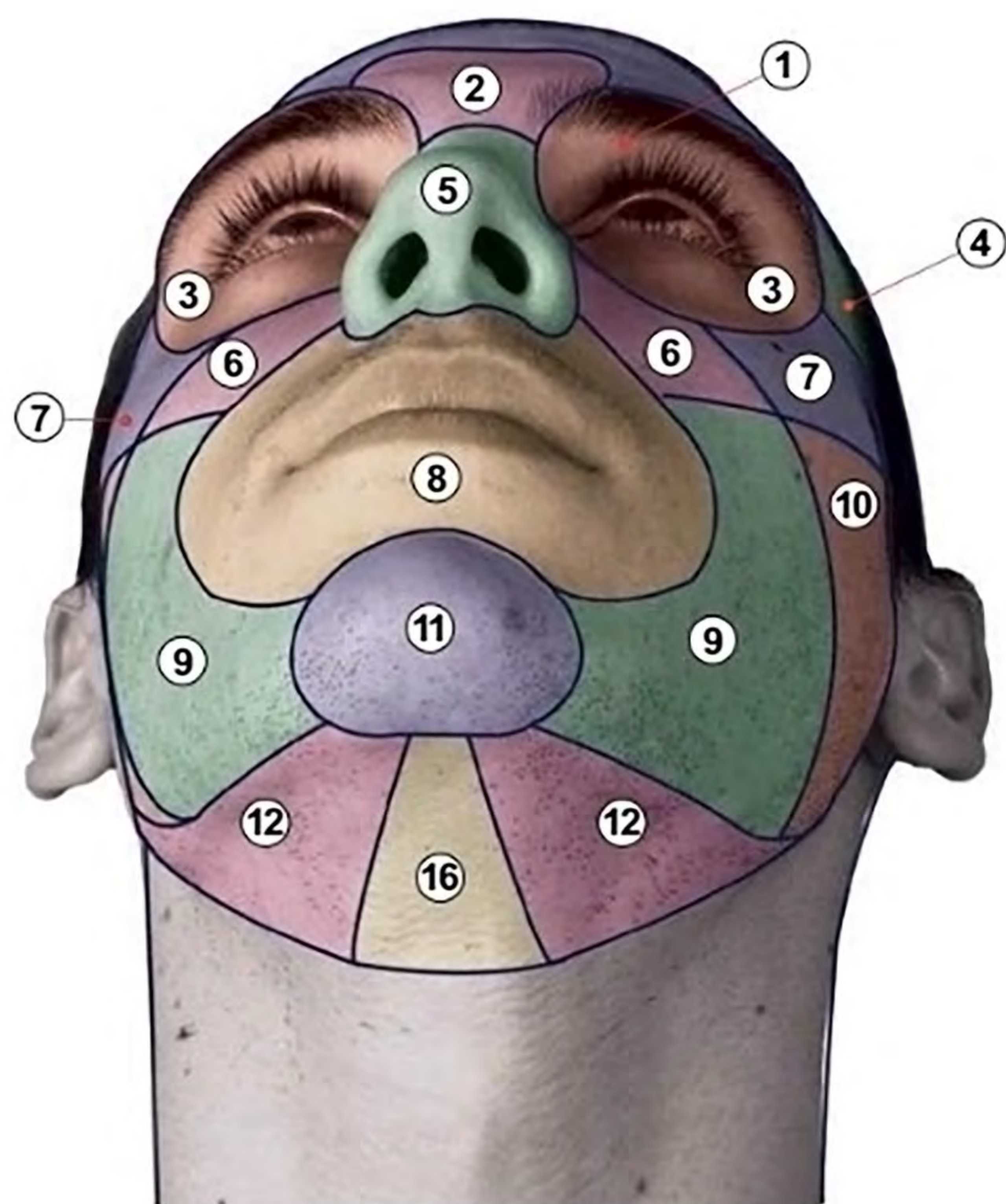

- | | |
|---|-------------------------|
| ① | FRONTAL REGION |
| ② | GLABELLAR REGION |
| ③ | ORBITAL REGION |
| ④ | TEMPORAL REGION |
| ⑤ | NASAL REGION |
| ⑥ | INFRAORBITAL REGION |
| ⑦ | ZYGOMATIC REGION |
| ⑧ | ORAL REGION |
| ⑨ | BUCCAL REGION |
| ⑩ | PAROTID-MASSETER REGION |
| ⑪ | MENTAL REGION |
| ⑫ | SUBMANDIBULAR TRIANGLE |
| ⑬ | PARIETAL REGION |
| ⑭ | OCCIPITAL REGION |
| ⑮ | RETROMANDIBULAR FOSSA |
| ⑯ | SUBMENTAL REGION |

REGIONS OF THE HEAD



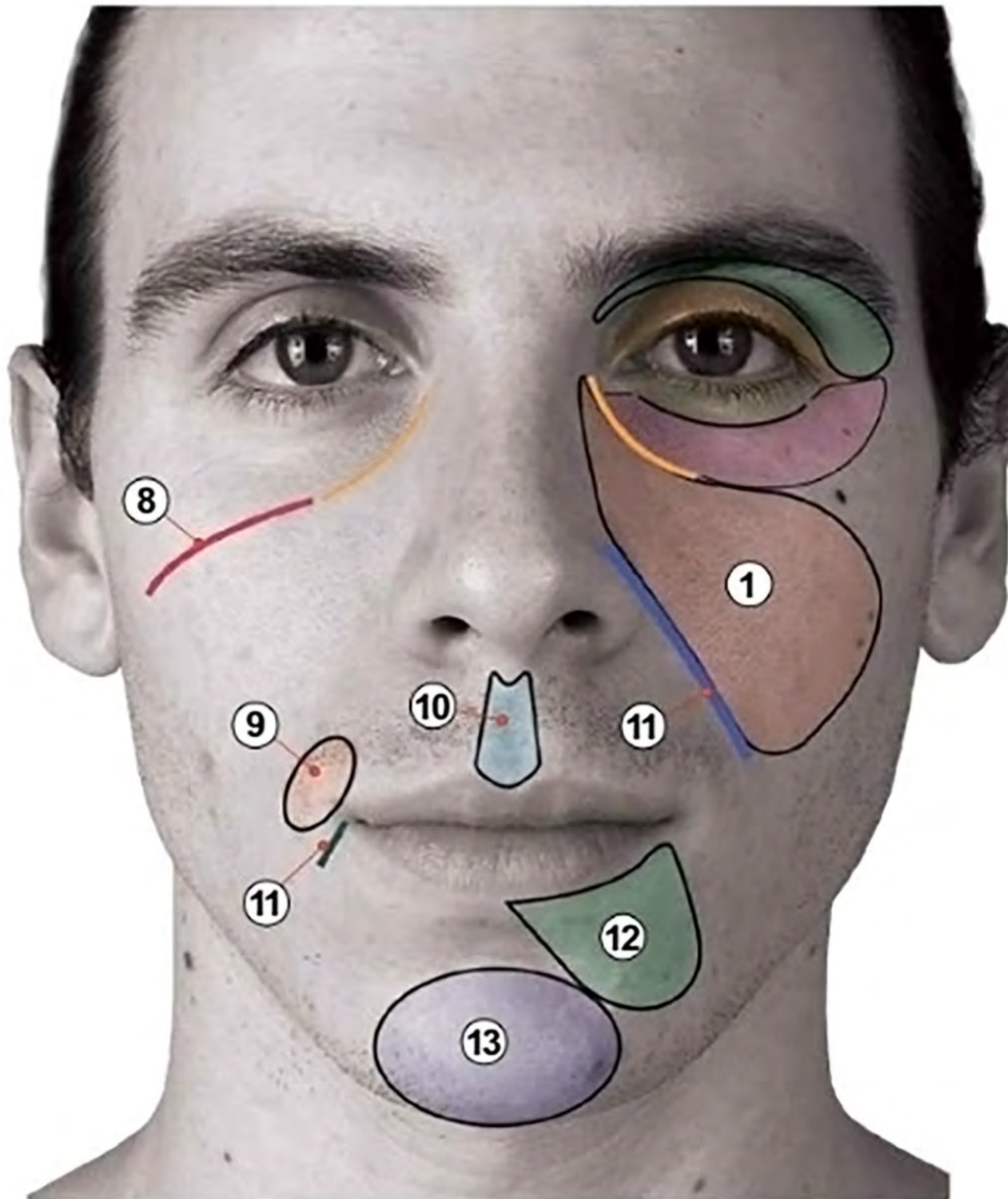

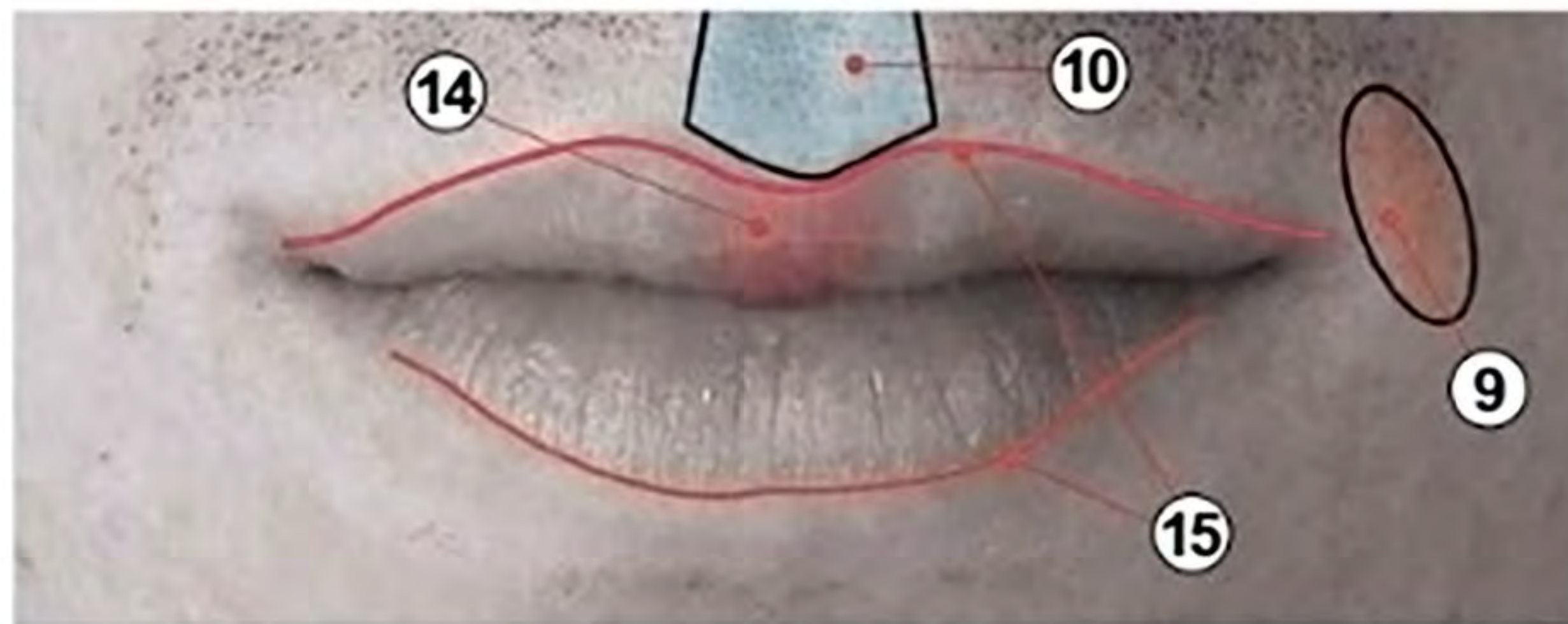

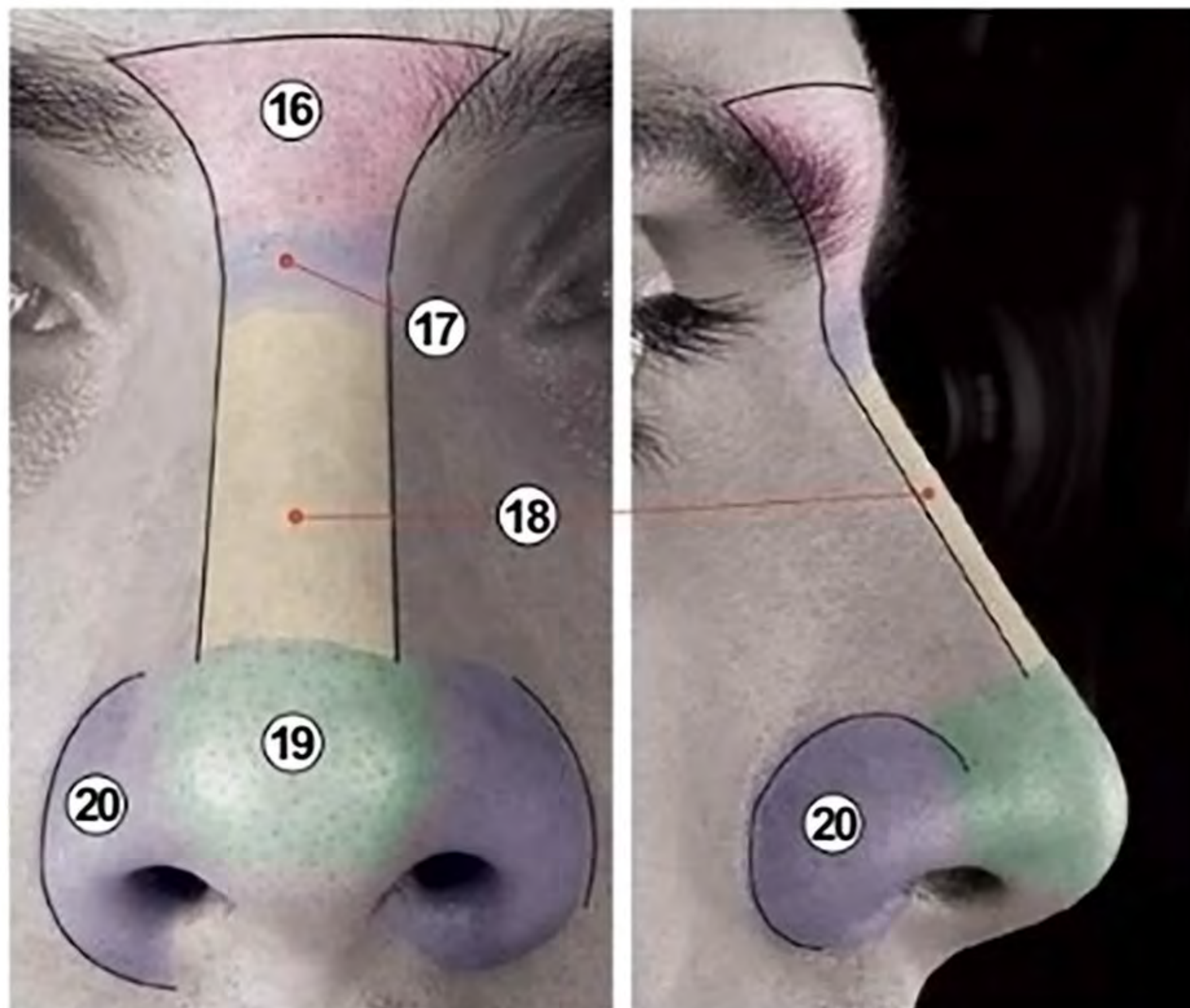

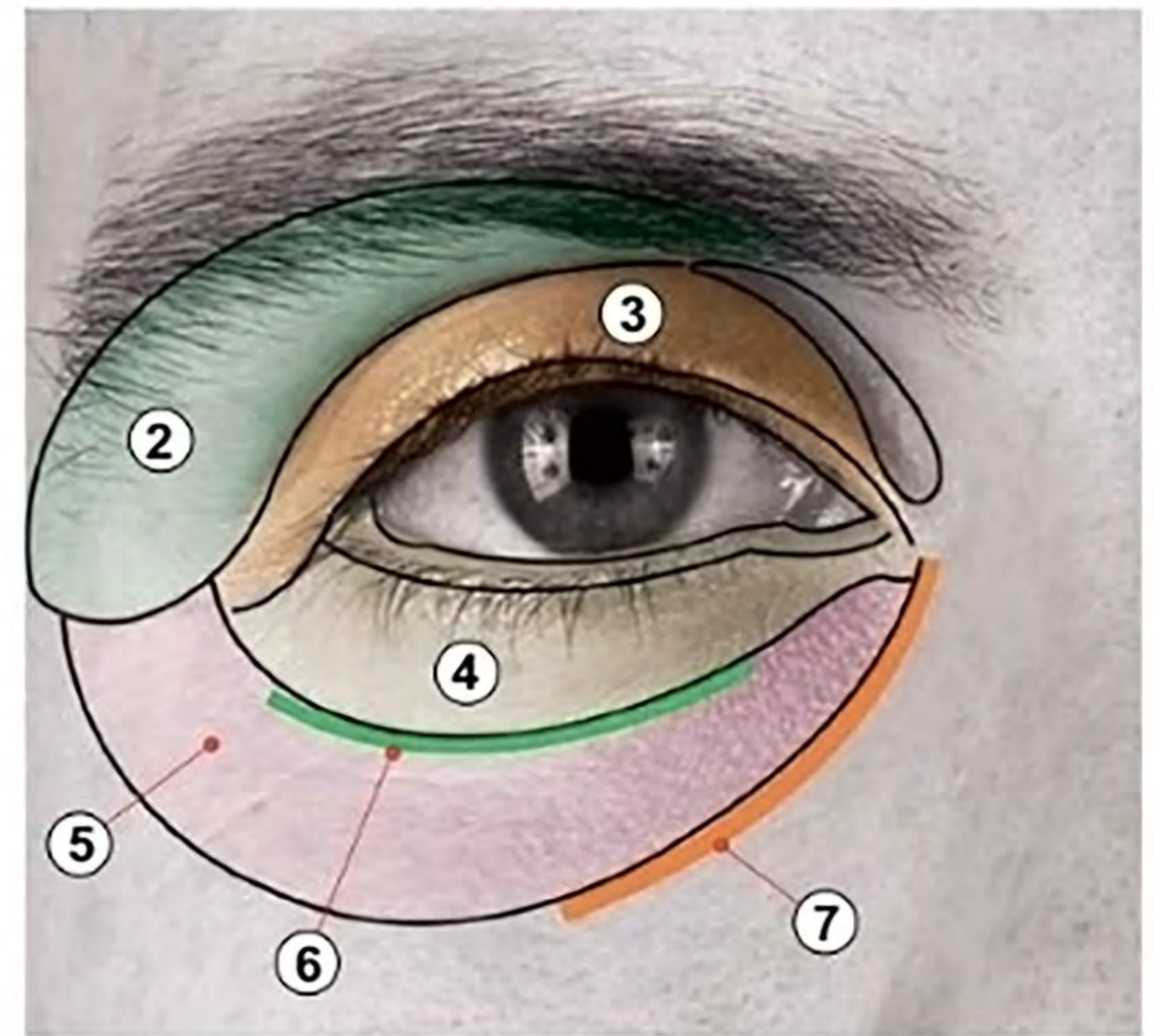

- | | |
|---|------------------------|
| ① | INFRAORBITAL TRIANGLE |
| ② | SUPRAORBITAL AREA |
| ③ | UPPER EYELID |
| ④ | LOWER EYELID |
| ⑤ | INFRAORBITAL AREA |
| ⑥ | INFRAORBITAL SULCUS |
| ⑦ | TEAR TROUGH |
| ⑧ | INFRAORBITAL FURROW |
| ⑨ | MODIOLUS |
| ⑩ | PHILTRUM |
| ⑪ | LABIAL FISSURE |
| ⑫ | SUBMANDIBULAR REGION* |
| ⑬ | CHIN |
| ⑭ | TUBERCLE |
| ⑮ | VERMILION BORDER |
| ⑯ | GLABELLA |
| ⑰ | ROOT OF THE NOSE |
| ⑱ | BRIDGE OF THE NOSE |
| ⑲ | TIP OF THE NOSE |
| ⑳ | ALA (wing of the nose) |

* Goldfinger, E. (1991). Human anatomy for artists. page 69. 1st ed. New York: Oxford University Press.

MUSCLES OF THE FRONTAL AND PARIETAL REGIONS

OCCIPITOFRONTALIS MUSCLE

THE **OCCIPITOFRONTALIS MUSCLE** CONSISTS OF 2 **OCCIPITAL BELLIES** (occipitalis) (**O**), AND 2 **FRONTAL BELLIES** (frontalis) (**F**). THE (**O**) **OCCIPITAL BELLY** TAKES ITS ORIGIN FROM THE **SUPERIOR NUCHAL LINE** (**nl**) AND THE **MASTOID PROCESS** (**M**), AND INSERTS INTO THE **GALEA APONEUROTICA** (**G**). THE FUNCTION OF THE **OCCIPITAL BELLY** IS TO PULL THE SCALP BACKWARDS. THE (**F**) **FRONTAL BELLY** ORIGINATES FROM THE **GALEA APONEUROTICA** AND INSERTS INTO THE SKIN AT THE EYEBROW AND THE ROOT OF THE NOSE, BLENDING WITH THE FIBERS OF THE **PROCERUS**, **ORBICULARIS OCULI**, AND **CORRUGATOR SUPERCILII**. THE **FRONTAL BELLY** DRAWS BACK THE SCALP WHICH AIDS IN RAISING THE EYEBROWS AND FORMING FURROWS AND WRINKLES IN THE FOREHEAD.



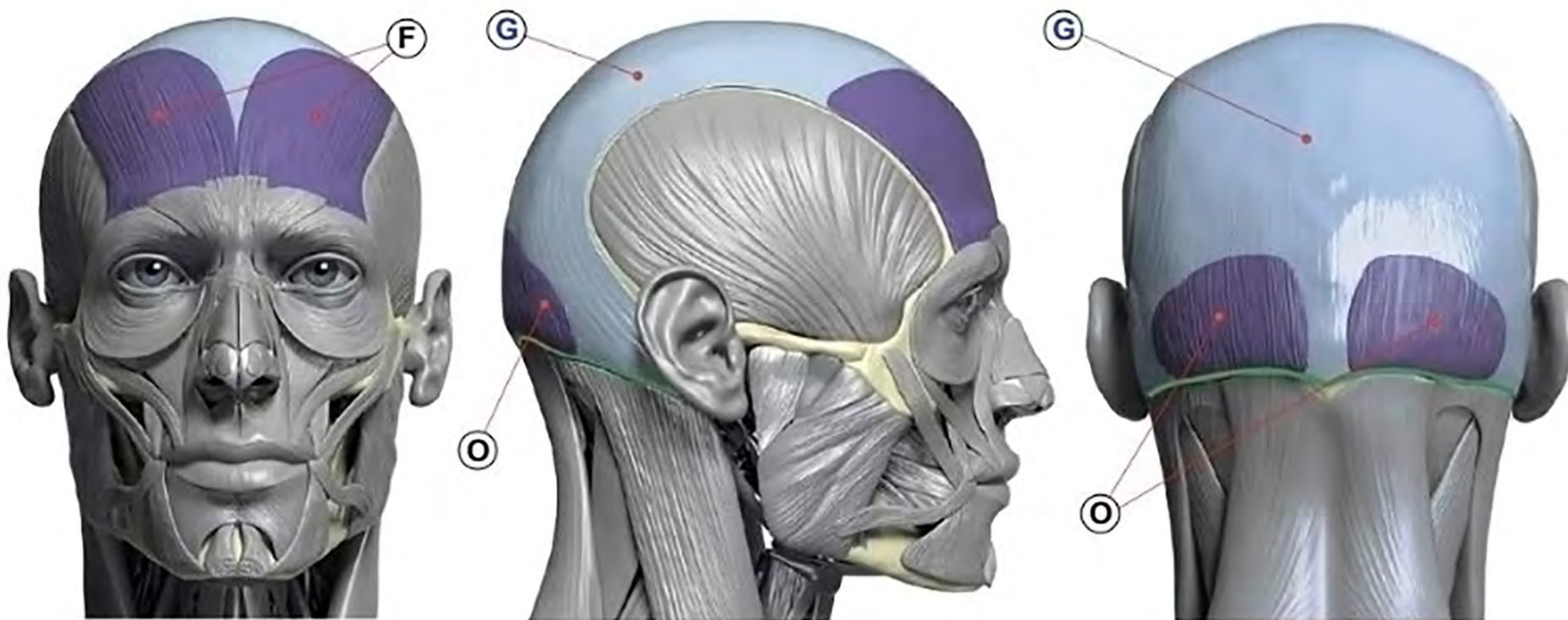

GALEA APONEUROTICA (epicranial aponeurosis) (**G**) IS A STRONG TENDINOUS SHEATH THAT EXTENDS OVER THE CRANIUM AND CONNECTS THE **OCCIPITALIS** AND **FRONTALIS**. IT IS ONLY CONNECTED TO THE BONE AT THE VERY BACK OF THE SKULL, AT THE (**nl**) **SUPERIOR NUCHAL LINE**.



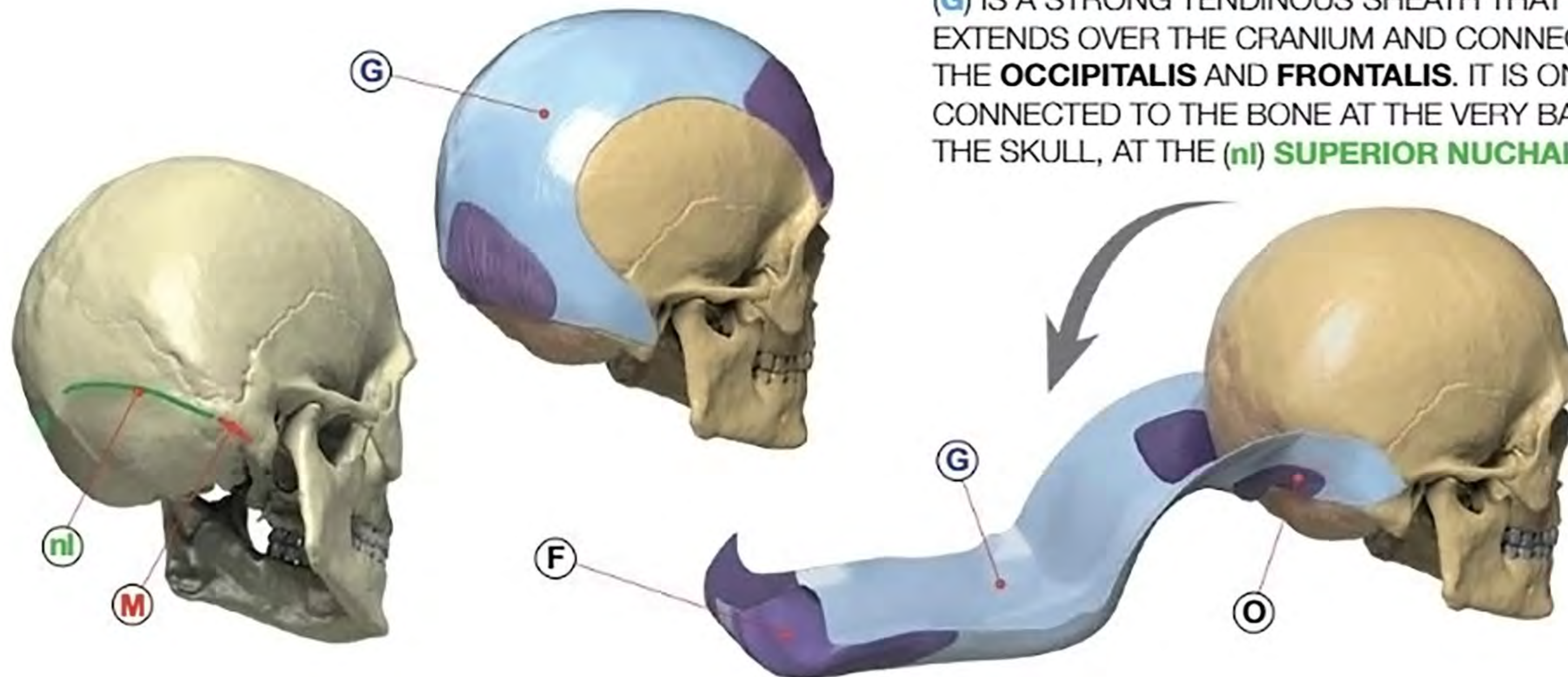

NAME:	OCCIPITAL BELLY (occipitalis) (O)
ORIGIN:	SUPERIOR NUCHAL LINE (nl), MASTOID PROCESS (M)
INSERTION:	GALEA APONEUROTICA (G)
ACTION:	MOVES THE SCALP BACK

NAME:	FRONTAL BELLY (frontalis) (F)
ORIGIN:	GALEA APONEUROTICA (G)
INSERTION:	ORBICULARIS OCULI M. , PROCERUS M. , SKIN OF EYEBROW REGION
ACTION:	RAISES EYEBROWS AND WRINKLES FOREHEAD

MUSCLES OF THE FRONTAL AND PARIETAL REGIONS

OCCIPITOFRONTALIS MUSCLE

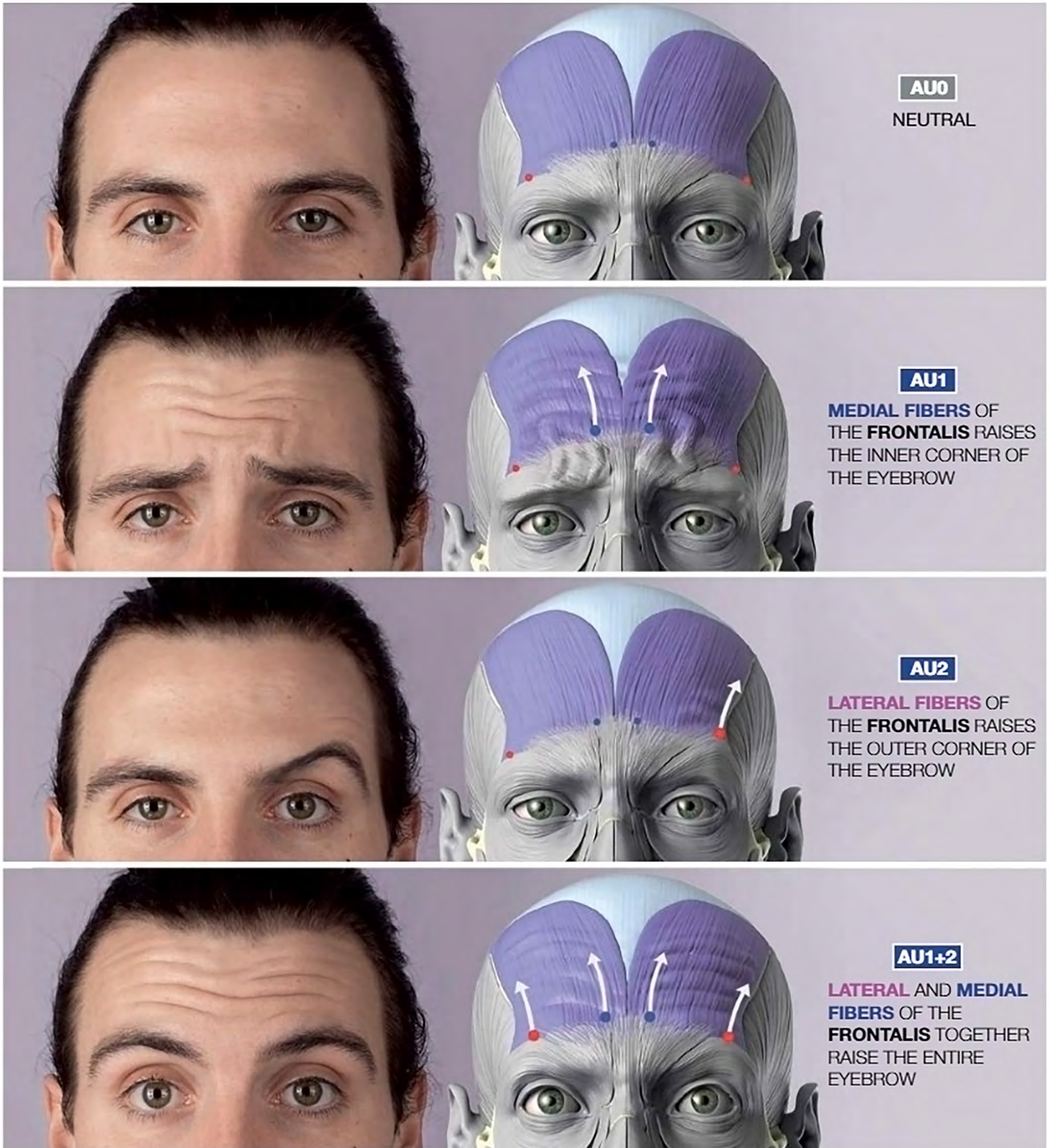

* **Action Units (AUs)** are the fundamental actions of individual muscles or groups of muscles.

** **Facial Action Coding System (FACS)** is a system to taxonomize human facial movements by their appearance on the face, based on a system originally developed by a Swedish anatomist named Carl-Herman Hjortst. It was later adopted by Paul Ekman and Wallace V. Friesen, and published in 1978.

MUSCLES OF THE GLABELLAR REGION

ACTION UNIT 4 (Brow Lowerer): **CORRUGATOR SUPERCILII**, **PROCERUS**, **DEPRESSOR SUPERCILII**



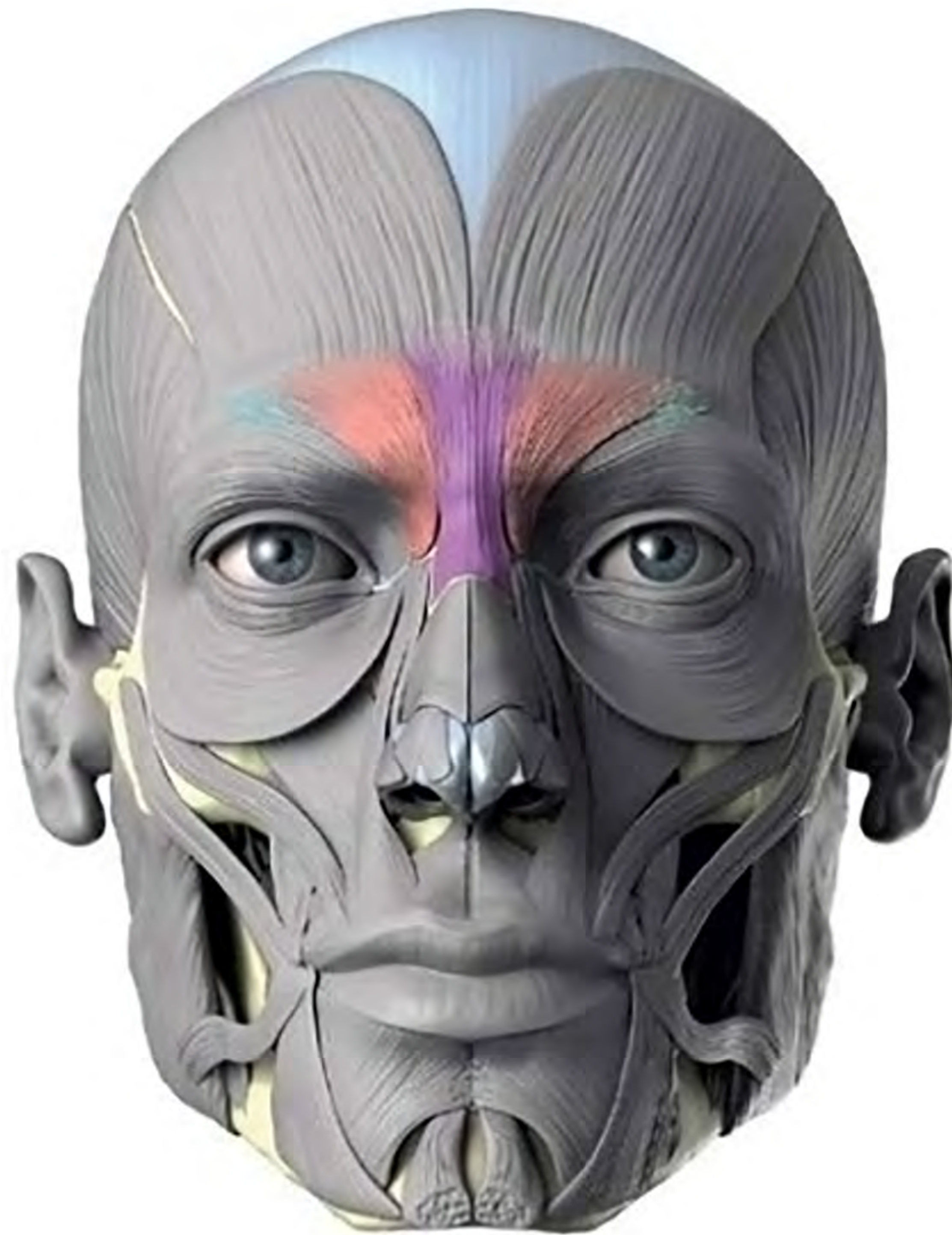

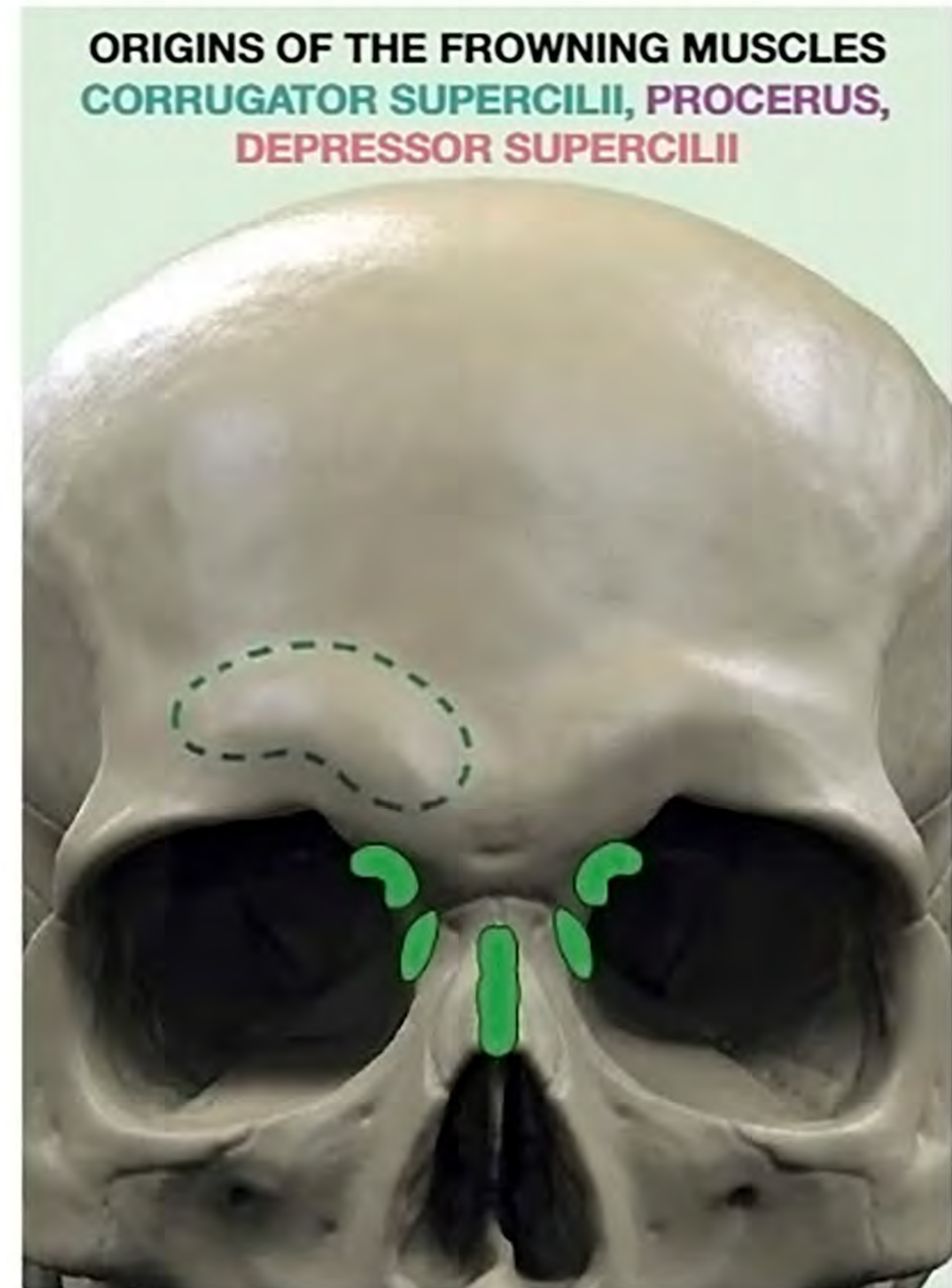

NAME:	DEPRESSOR SUPERCILII (D)
ORIGIN:	LATERALS OF THE NASAL BRIDGE
INSERTION:	FLARES OUT ACROSS THE INTERCANTAL REGION, FRONTALIS MUSCLE, AND UNDER THE SKIN ABOUT LEVEL WITH THE EYEBROWS
ACTION:	DRAWS DOWN THE EYEBROWS, ALONG WITH THE PROCERUS , THE HORIZONTAL WRINKLE AT THE BRIDGE OF THE NOSE

NAME:	PROCERUS (P)
ORIGIN:	MIDLINE OF THE NASAL BONE AND NASAL CARTILAGE
INSERTION:	THE SKIN OF THE LOWER TO MID FOREHEAD BETWEEN THE EYEBROWS, MERGING WITH FIBERS OF THE FRONTALIS MUSCLE
ACTION:	THE PROCERUS HELPS DRAW DOWN THE SKIN BETWEEN THE EYEBROWS, AND ASSISTS IN FLARING THE NOSTRILS. IT ALSO CONTRIBUTES TO AN EXPRESSION OF ANGER OR INTENSITY

NAME:	CORRUGATOR SUPERCILII (C)
ORIGIN:	MEDIAL SUPERCILIARY ARCH
INSERTION:	FOREHEAD SKIN NEAR THE EYEBROWS
ACTION:	PULLS THE EYEBROWS DOWNWARD AND TOWARD THE MIDLINE OF THE NOSE

MUSCLES OF THE GLABELLAR REGION

ACTION UNIT 4 (Brow Lowerer): **CORRUGATOR SUPERCILII**, **PROCERUS**, **DEPRESSOR SUPERCILII**



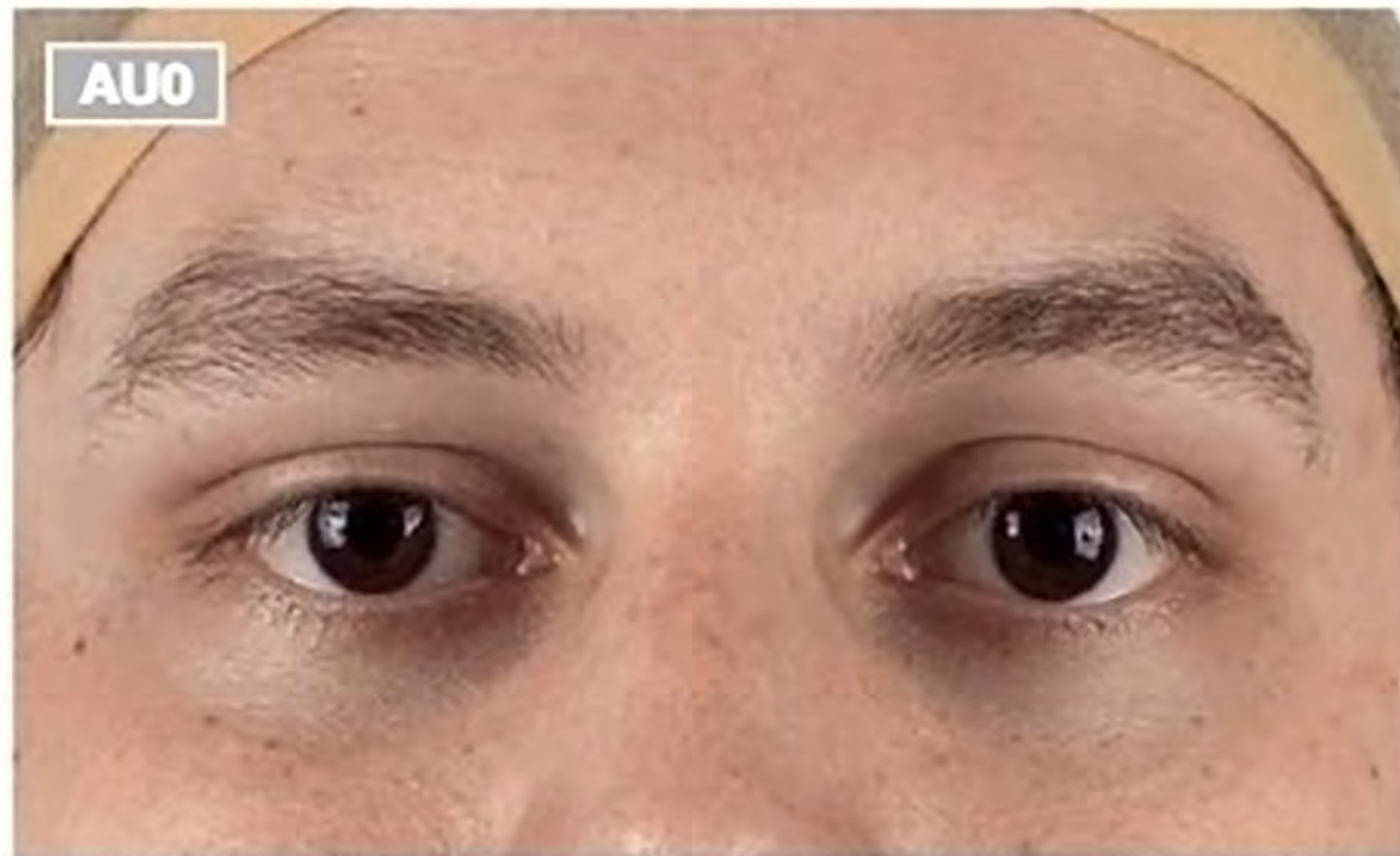

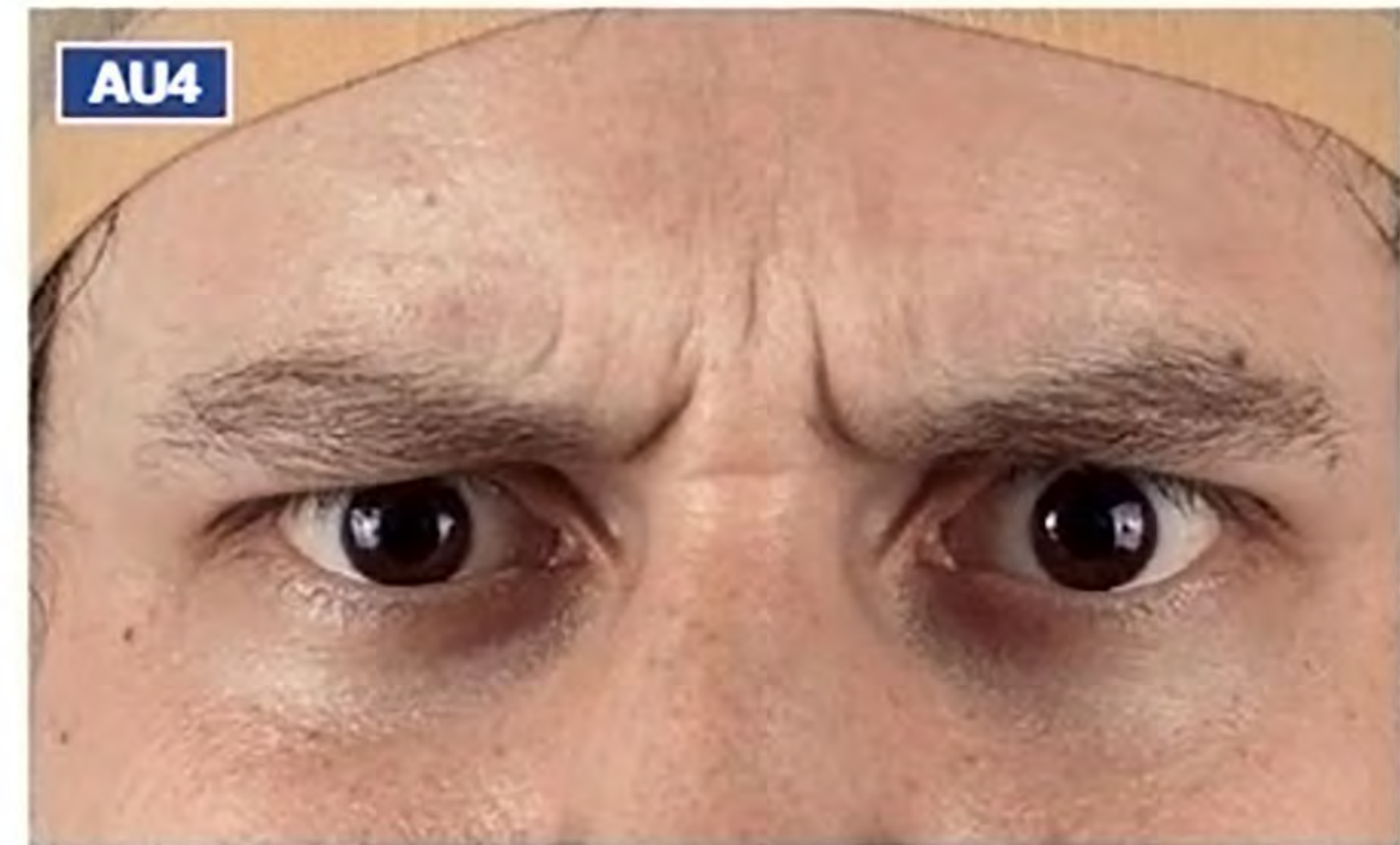

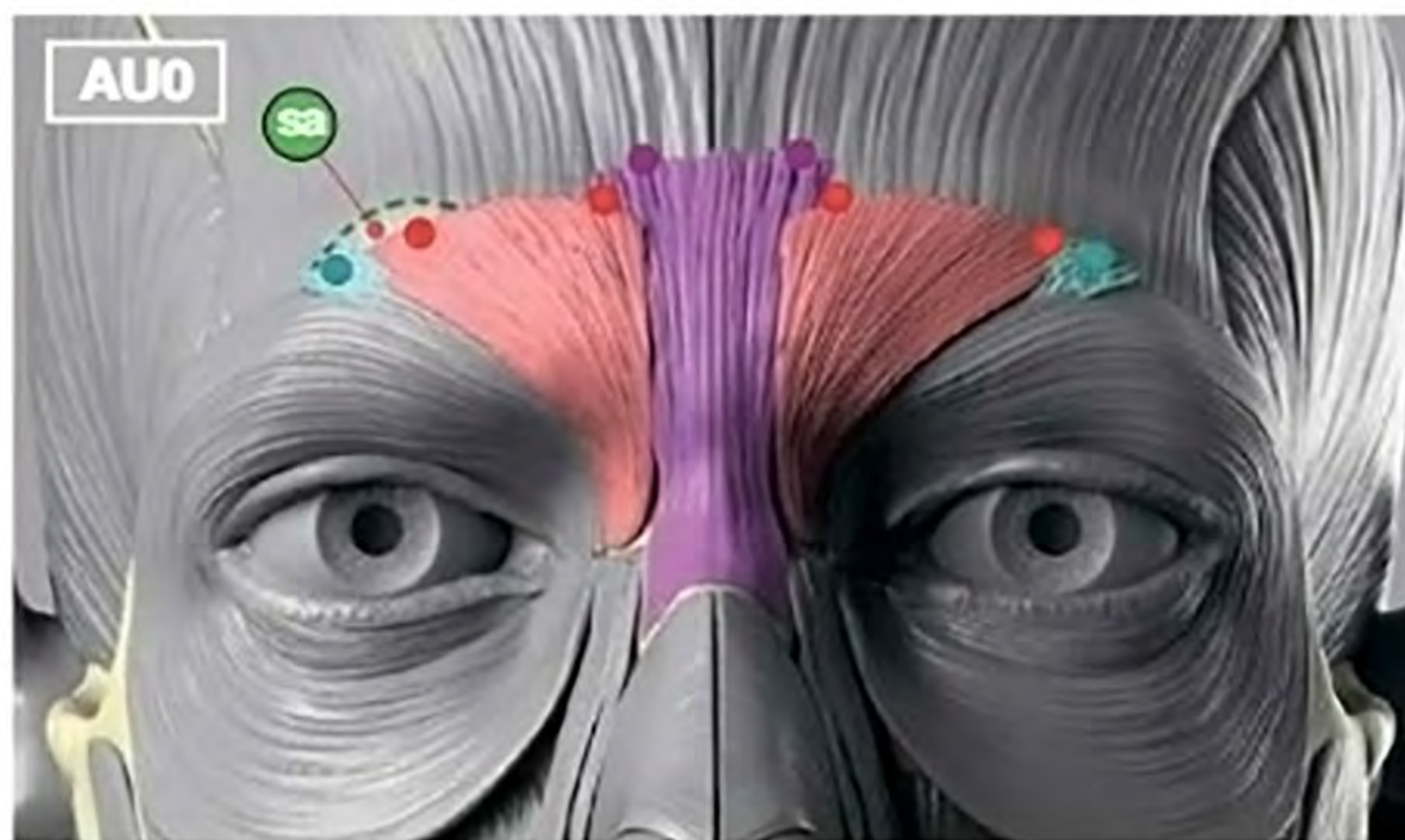

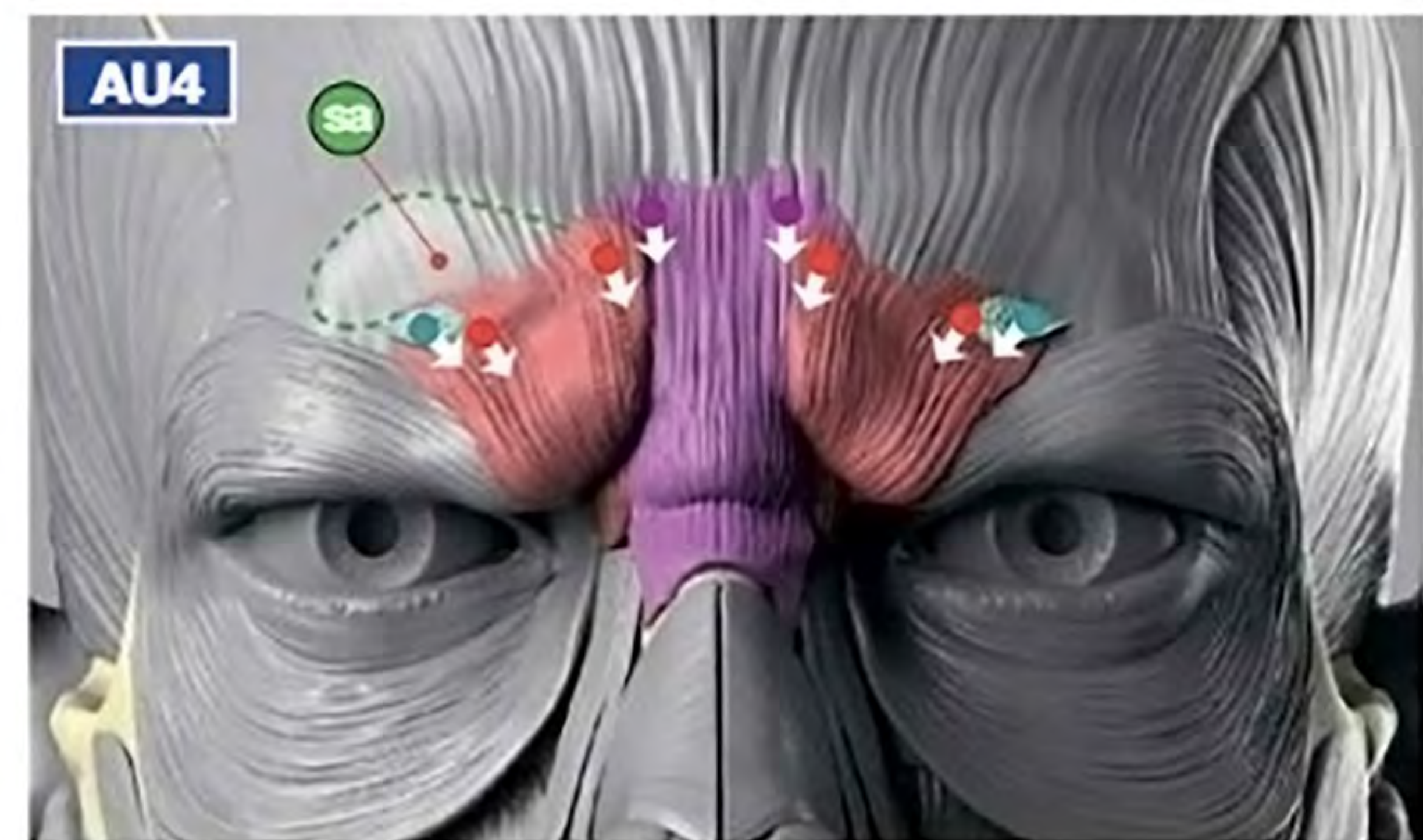

● THE **CORRUGATOR** AND **DEPRESSOR SUPERCILII** PULLS THE EYEBROWS TOGETHER AND DOWNWARDS, PARTLY COVERING THE UPPER EYELID, CREATING VERTICAL WRINKLES BETWEEN THE EYEBROWS AND BECAUSE THE EYEBROW MOVES DOWN, IT MAKES SUPERCILIARY ARCHES MORE VISIBLE (sa).

● THE **PROCERUS** PULLS THE SKIN OF THE GLABELLAR REGION DOWN AND CREATES A LINE ACROSS THE BRIDGE OF THE NOSE.



FACIAL MUSCLES

ACTION UNIT 5 (Upper Lid Raiser): **LEVATOR PALPEBRAE SUPERIORIS** AND **SUPERIOR TARSAL MUSCLES.**



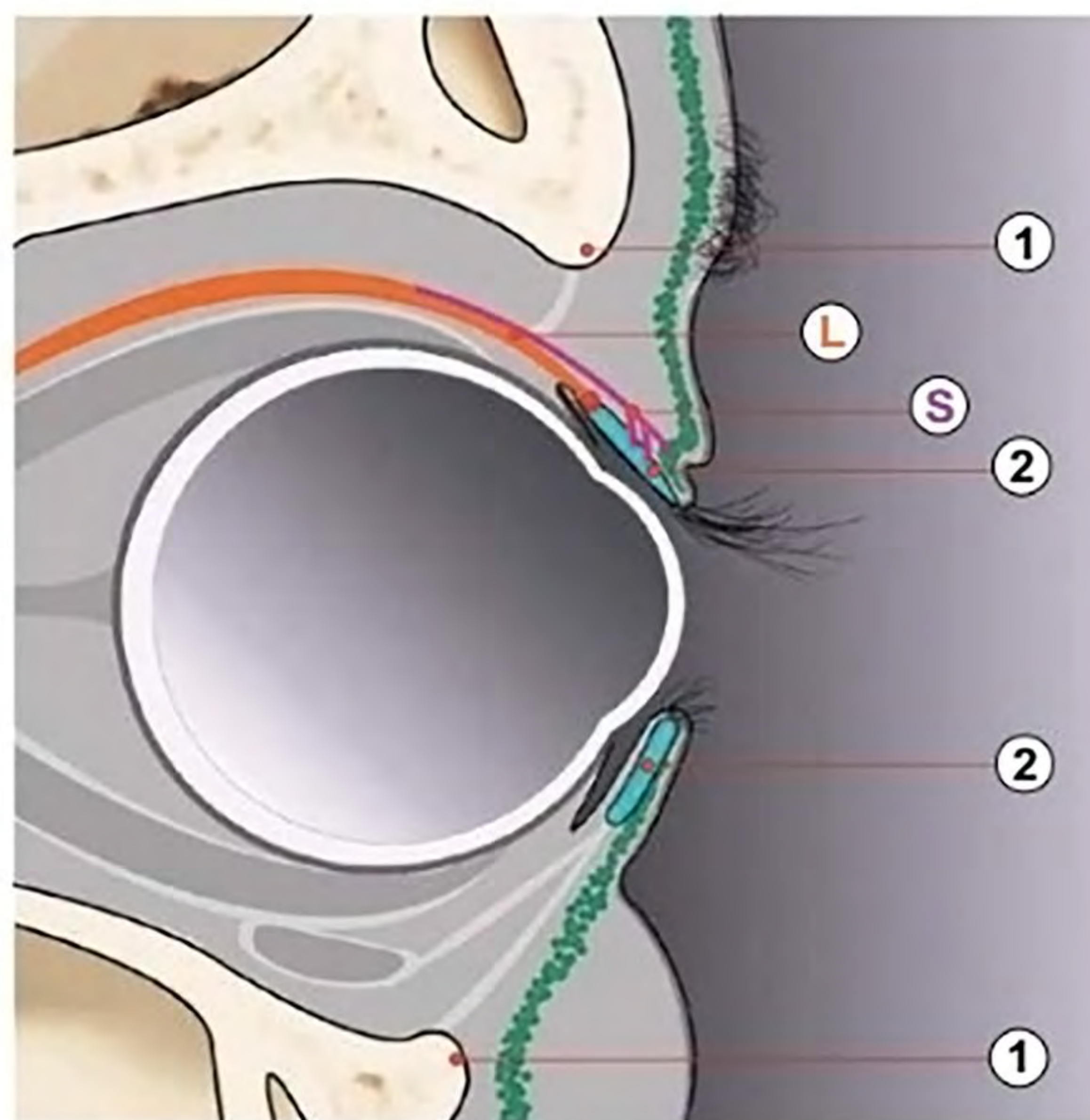

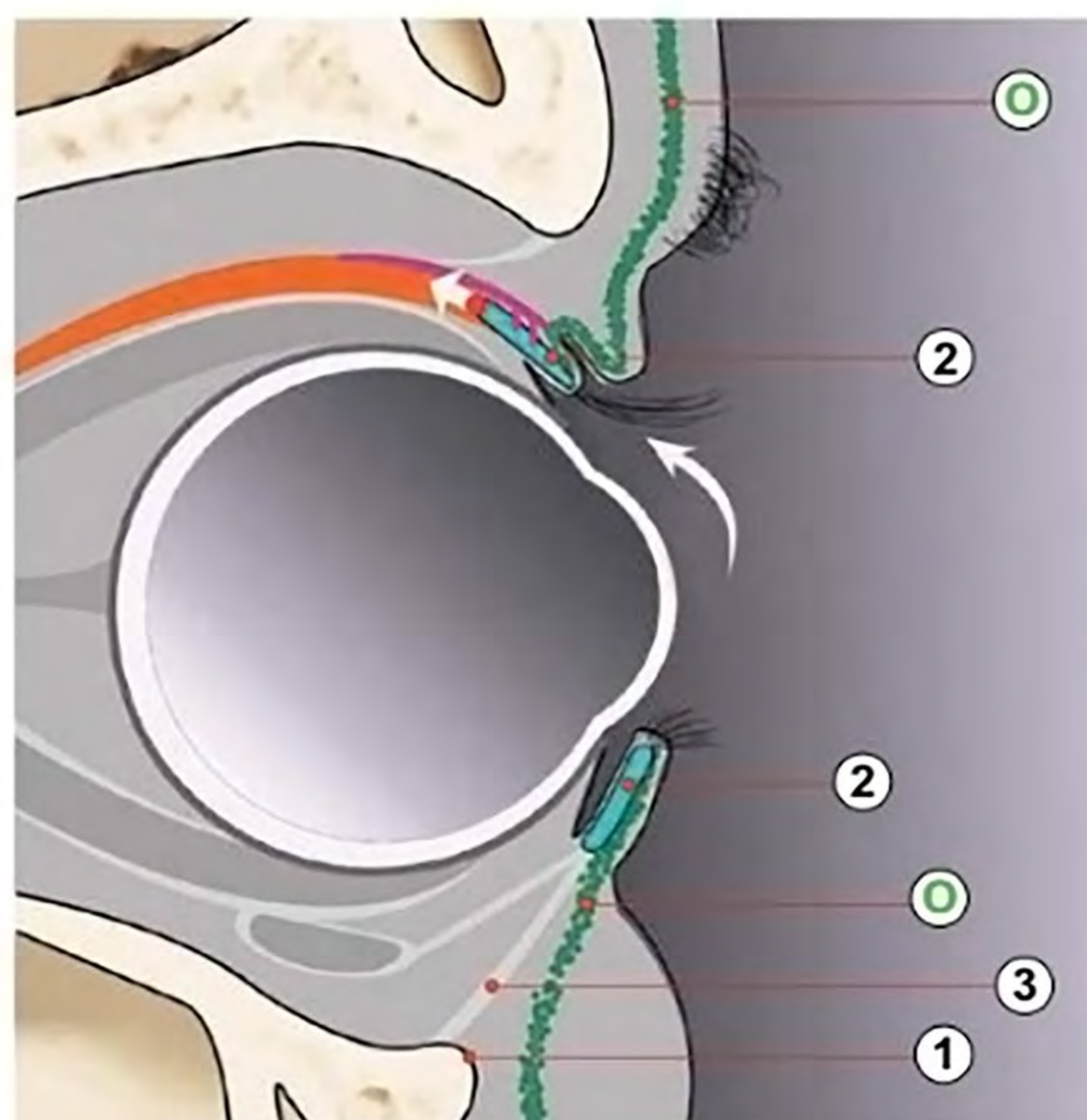

① ORBITAL MARGIN

② TARSAL PLATE

③ ORBITAL SEPTUM

④ ROOF (retro-orbicularis oculi fat)

⑤ LATERAL PALPEBRAL LIGAMENT

⑥ SOOF (Suborbicularis Oculi Fat)

⑦ MALAR FAT (infraorbital area)

⑤ **SUPERIOR TARSAL MUSCLE**

⑥ **ORBICULARIS OCULI MUSCLE**

⑦ **LEVATOR PALPEBRAE SUPERIORIS**

FACIAL MUSCLES

ACTION UNIT 5 (Upper Lid Raiser): **LEVATOR PALPEBRAE SUPERIORIS** AND **SUPERIOR TARSAL MUSCLE**.

NAME:	LEVATOR PALPEBRAE SUPERIORIS
ANCHOR ORIGIN:	SPHENOID BONE
INSERTION:	TARSAL PLATE
ACTION:	RETRACTS / ELEVATES UPPER EYELID

NAME:	SUPERIOR TARSAL MUSCLE
ANCHOR ORIGIN:	LEVATOR PALPEBRAE SUPERIORIS
INSERTION:	TARSAL PLATE
ACTION:	RETRACTS / ELEVATES UPPER EYELID



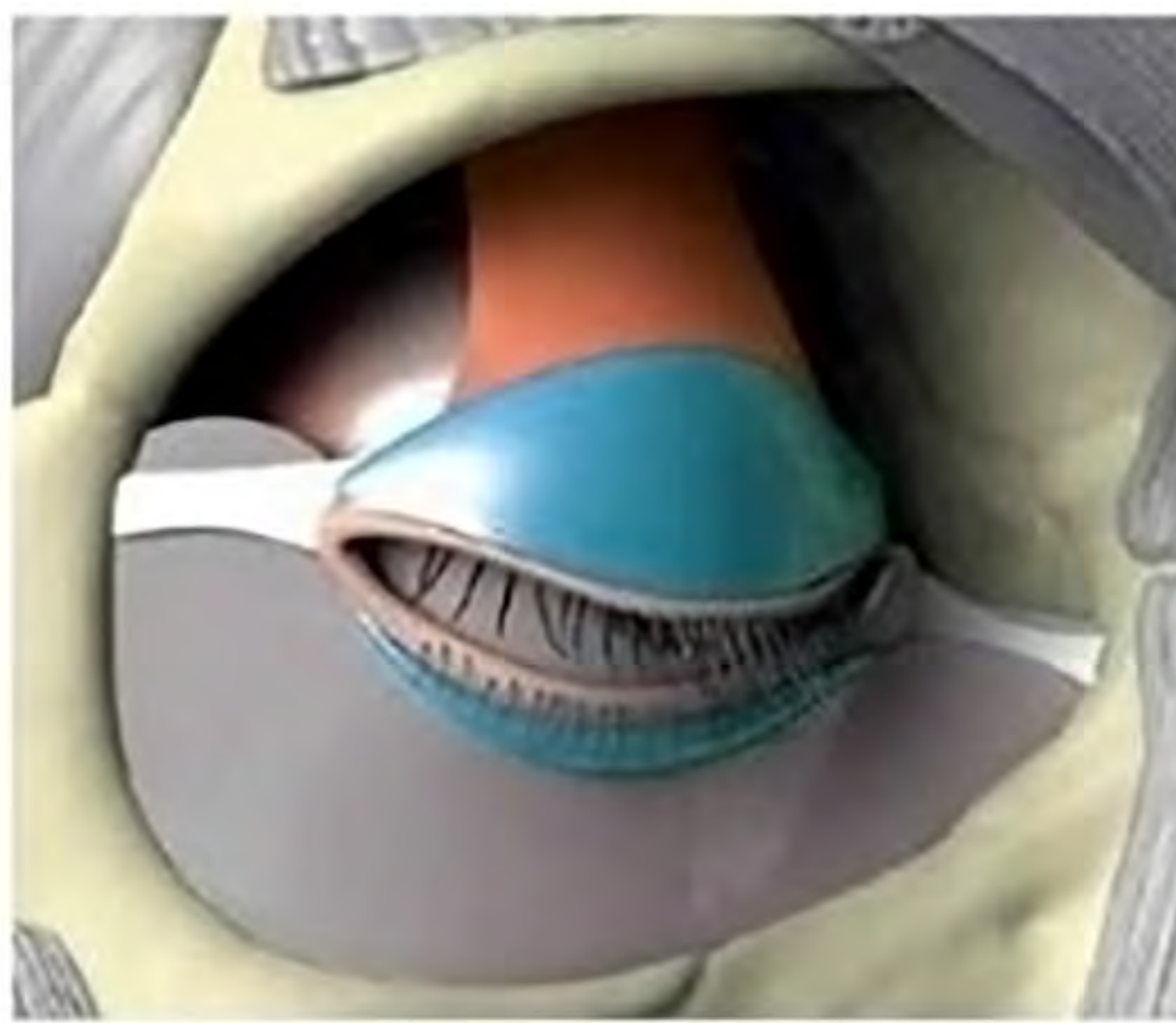

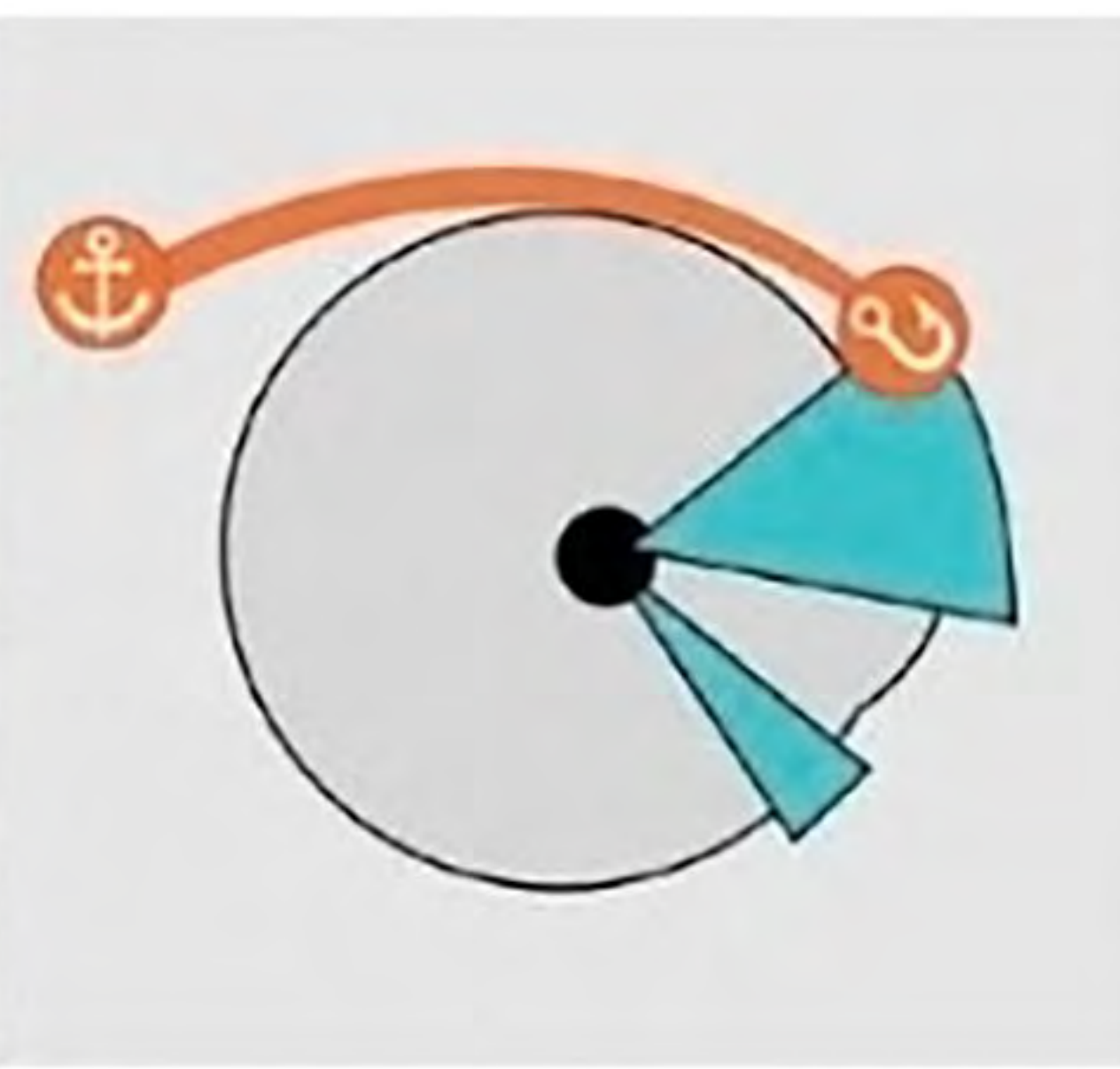

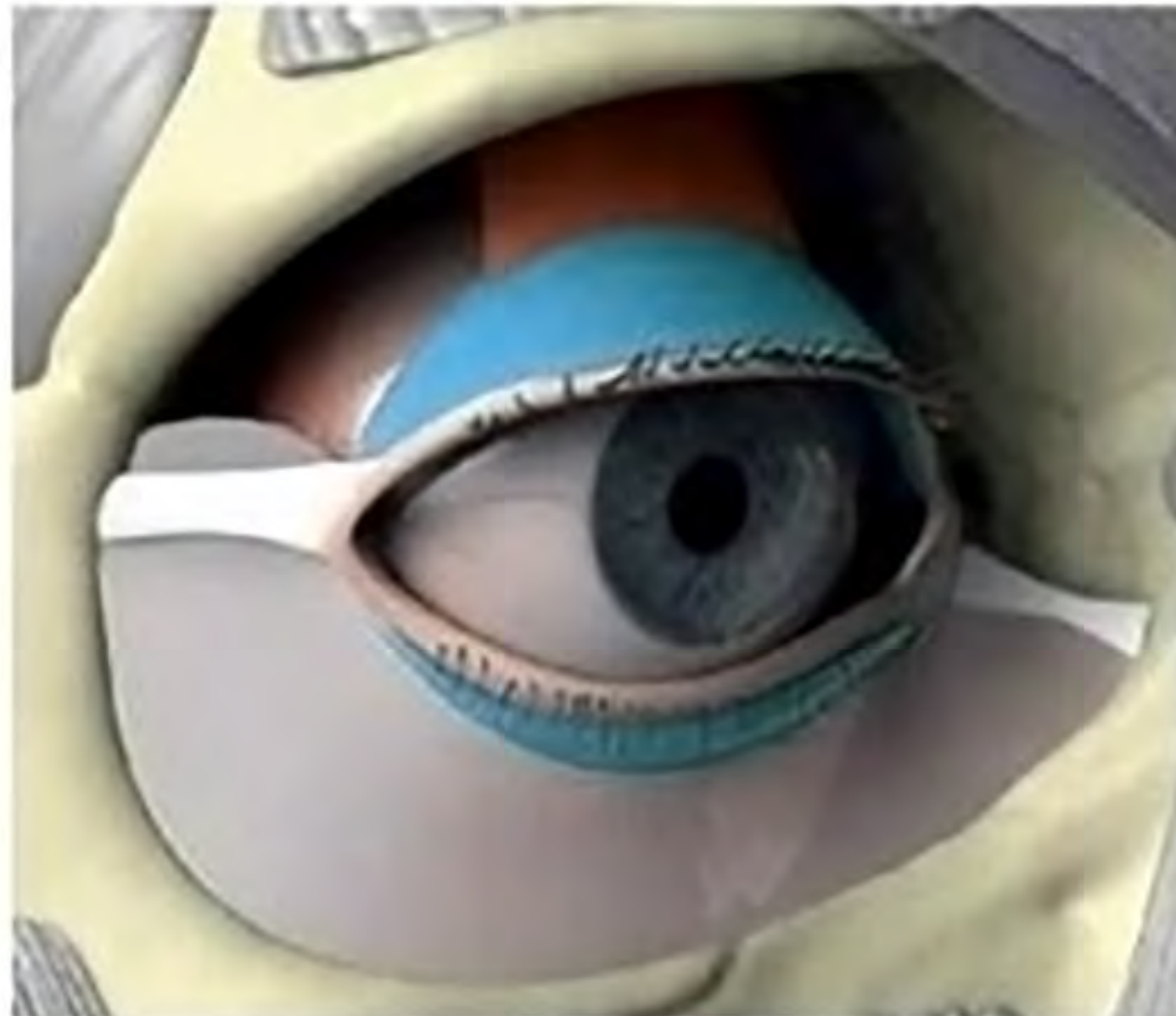

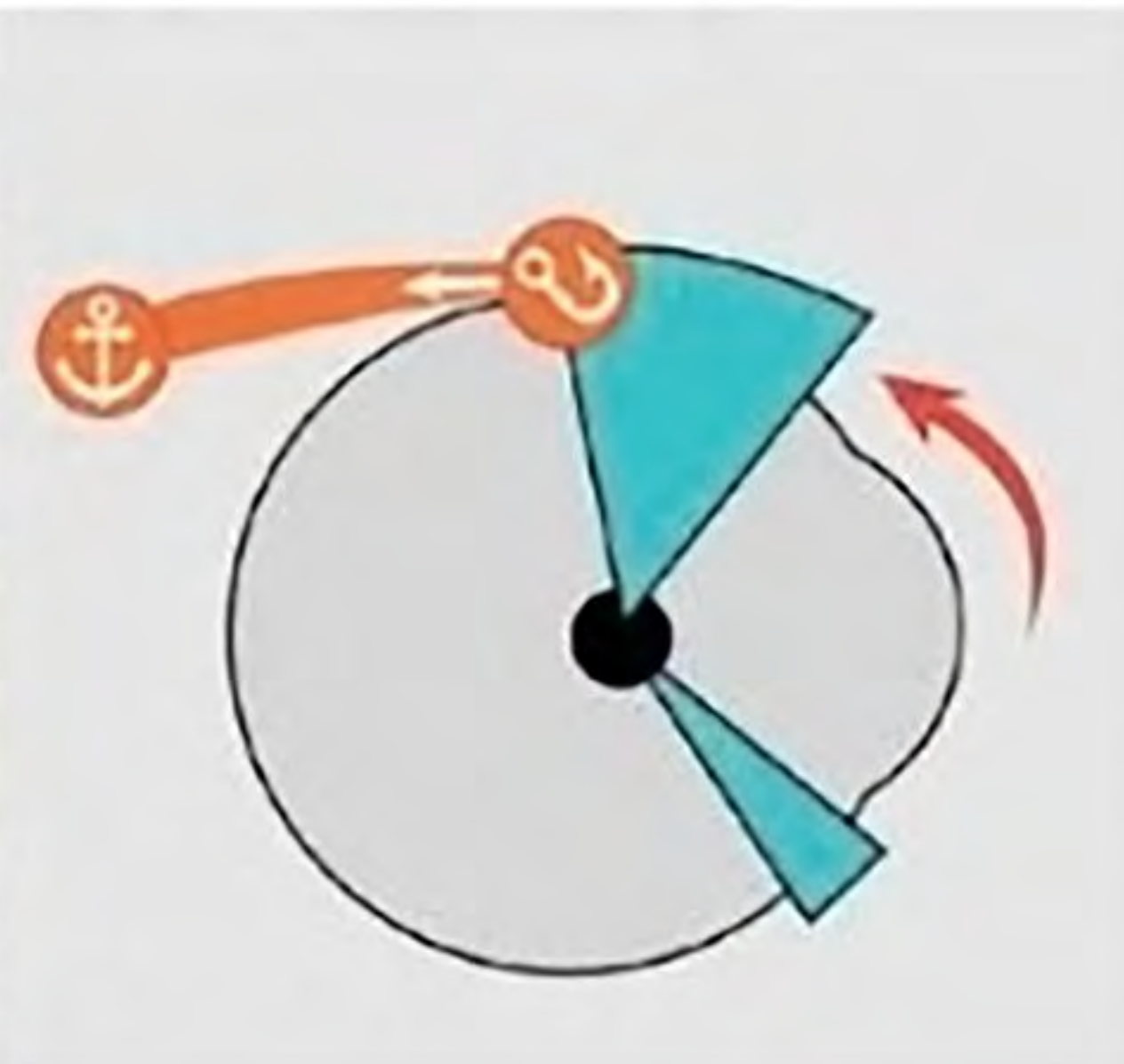

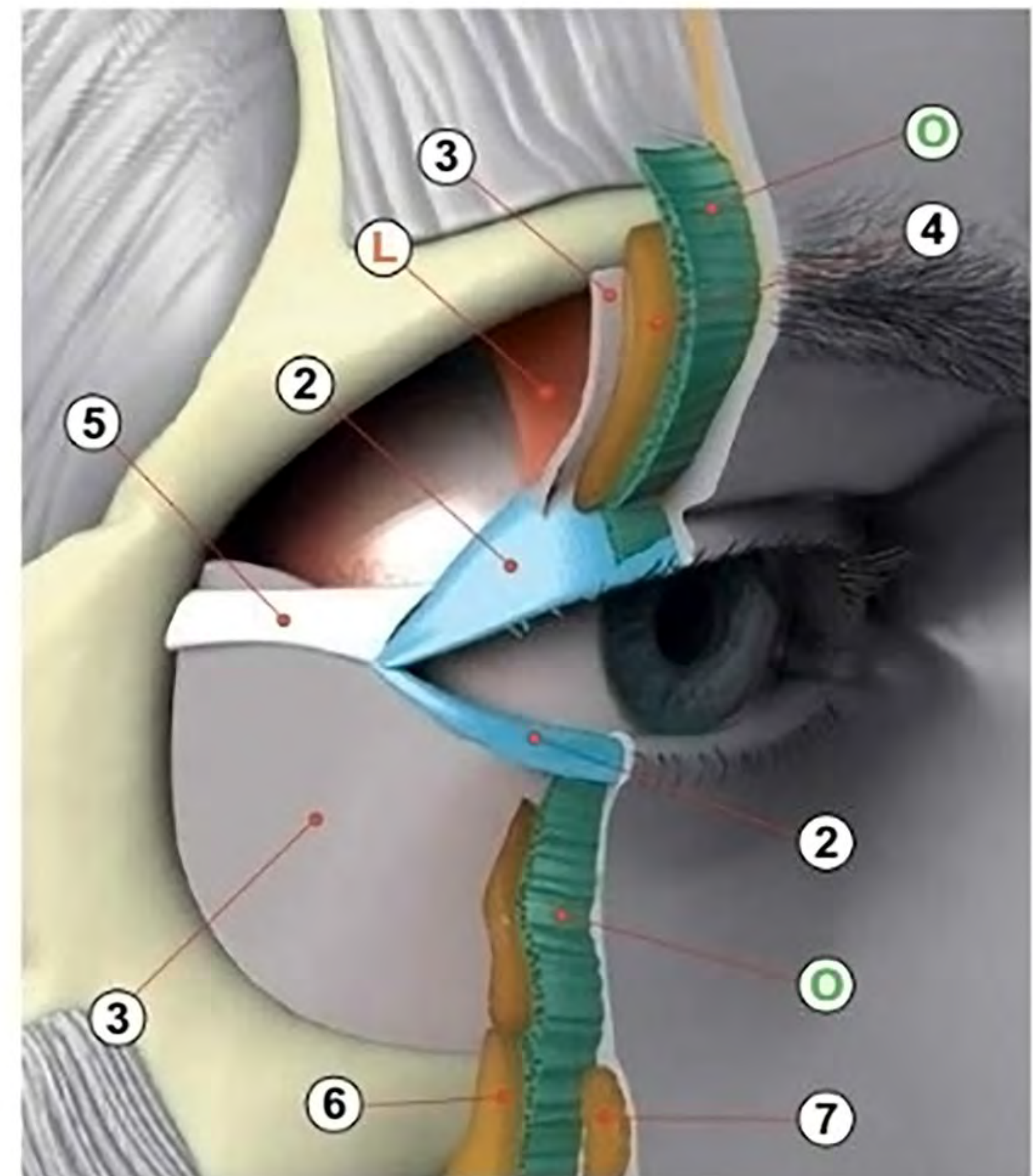

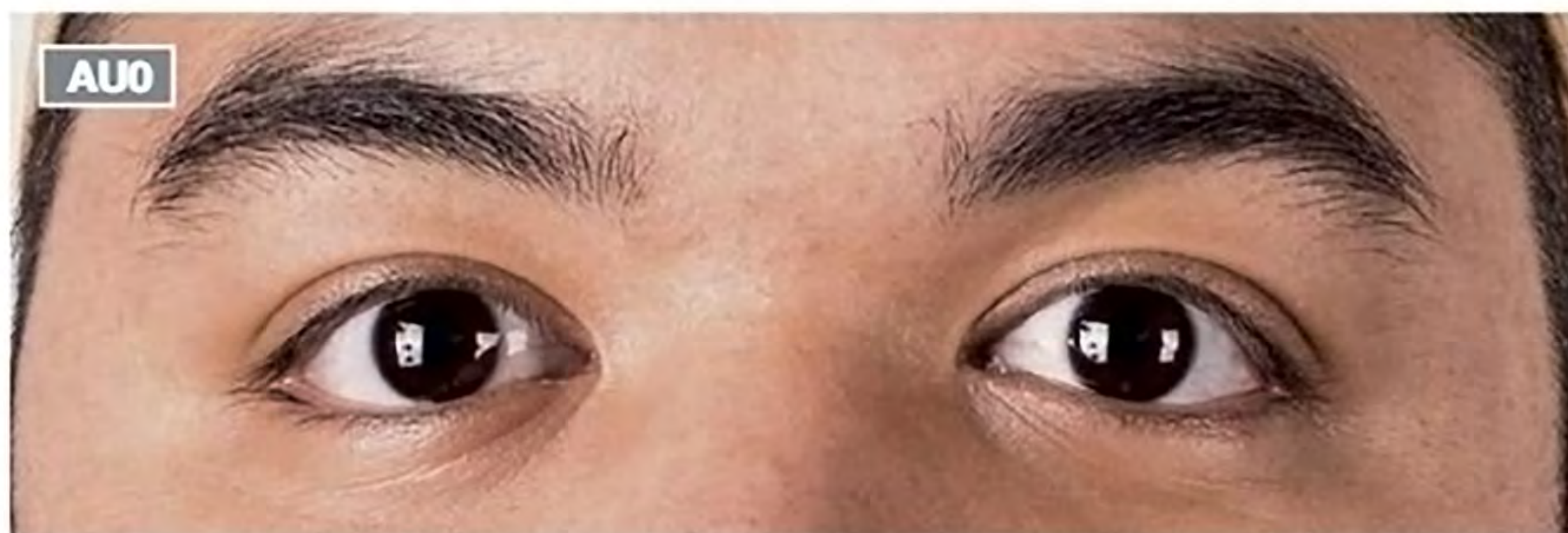

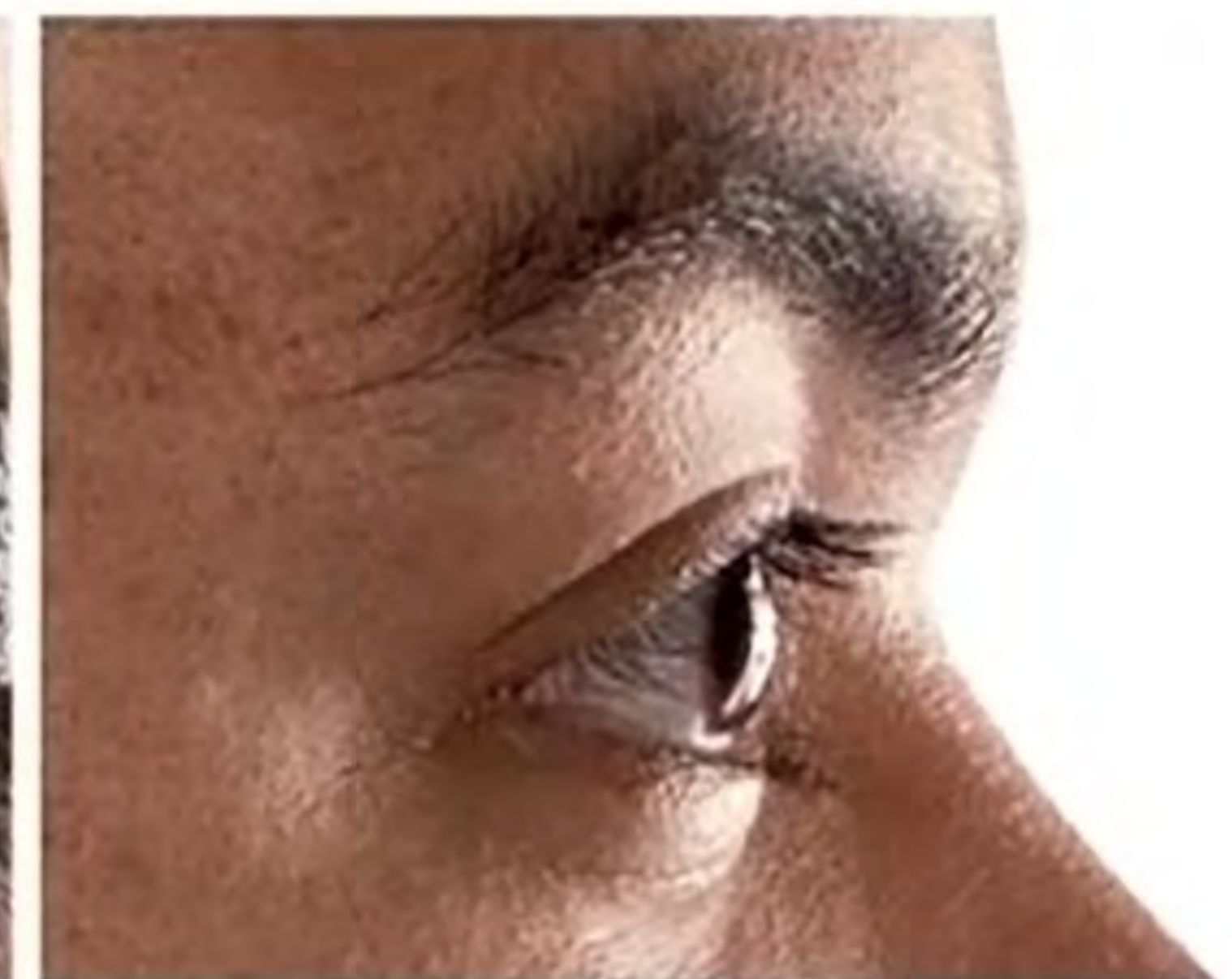

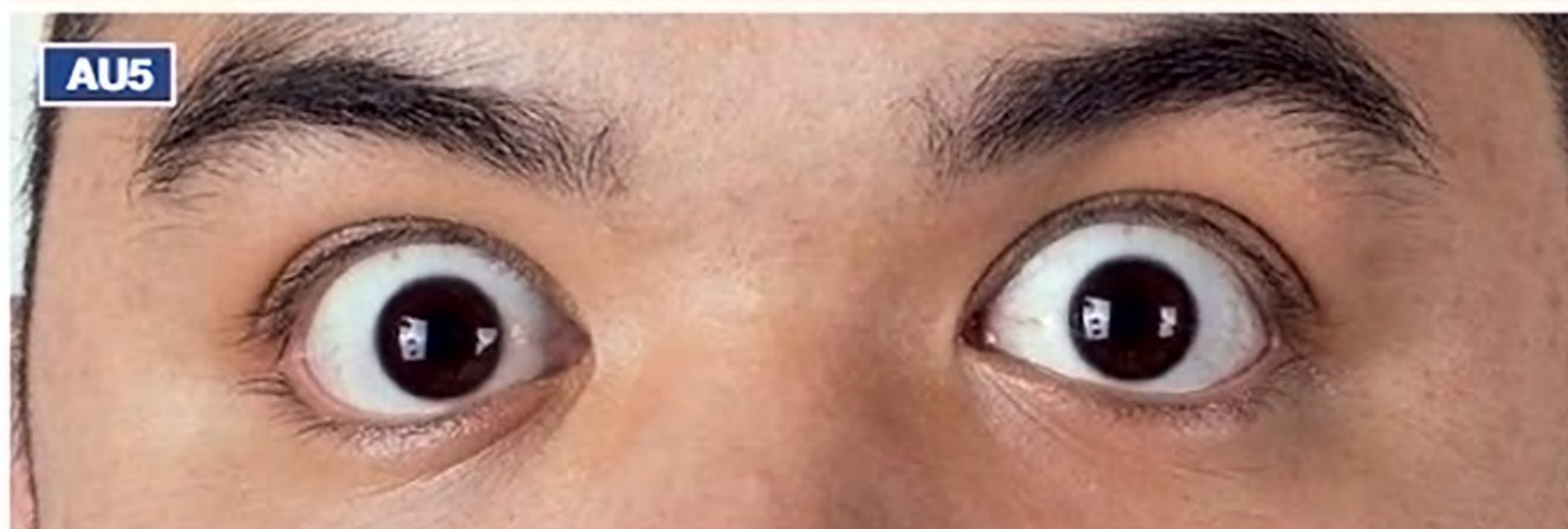

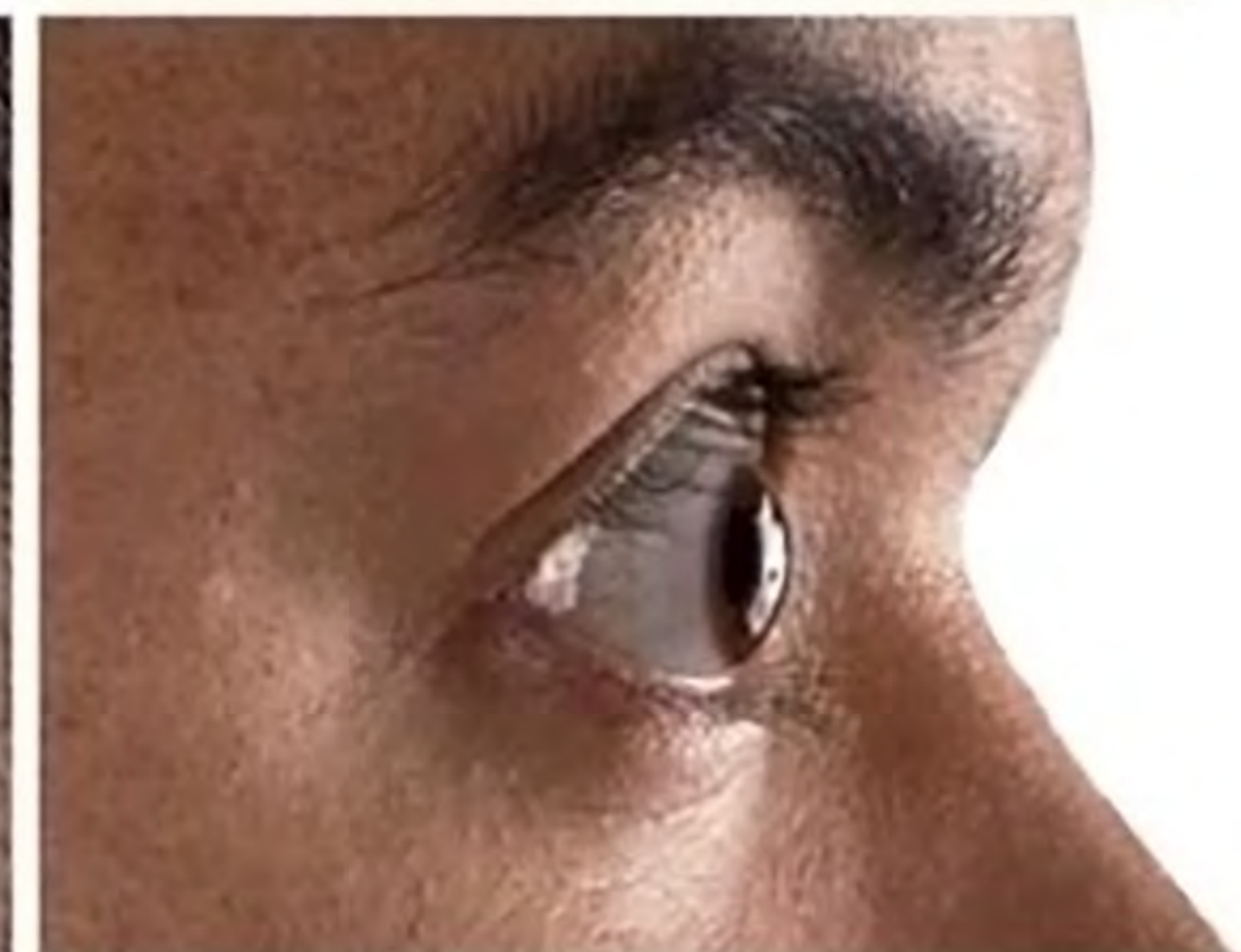

FACIAL MUSCLES

ORBICULARIS OCULI MUSCLE (O.O.)

THE **ORBICULARIS OCULI MUSCLE** IS DIVIDED INTO THREE PARTS:

- 1) THE **ORBITAL PART** (op) ENCIRCLES THE ENTIRE EYE ABOVE AND BELOW. THE **op** FIBERS FORM A COMPLETE ELLIPSE AROUND THE ORBIT WITH THE UPPER FIBERS BLENDING WITH THE **FRONTALIS** AND **CORRUGATOR** MUSCLES.
- 2) THE **PALPEBRAL PART** (pp), WITH PRETARSAL AND PRESEPTAL PORTIONS IS A THIN LAYER WHICH IS ESSENTIALLY PART OF THE EYELID. THE PALPEBRAL PART IS ALSO KNOWN AS THE TENSOR TARSII. IT IS A SMALL THIN MUSCLE SITUATED BEHIND THE MEDIAL **PALPEBRAL LIGAMENT** AND **LACRIMAL SAC**.
- 3) THE **LACRIMAL PART** PULLS THE EYELIDS, THE TARSUS OR TARSAL PLATES MEDIALLY, REGULATES THE LACRIMAL FLUID ON THE EYE, AND RESHAPES THE EYEBALL POSITION.

THE **OCULI MUSCLE** IS PRIMARILY RESPONSIBLE FOR CLOSING THE EYELIDS AND BLINKING, AND ALLOWS HUMANS TO SQUINT OR WINK THEIR EYES.

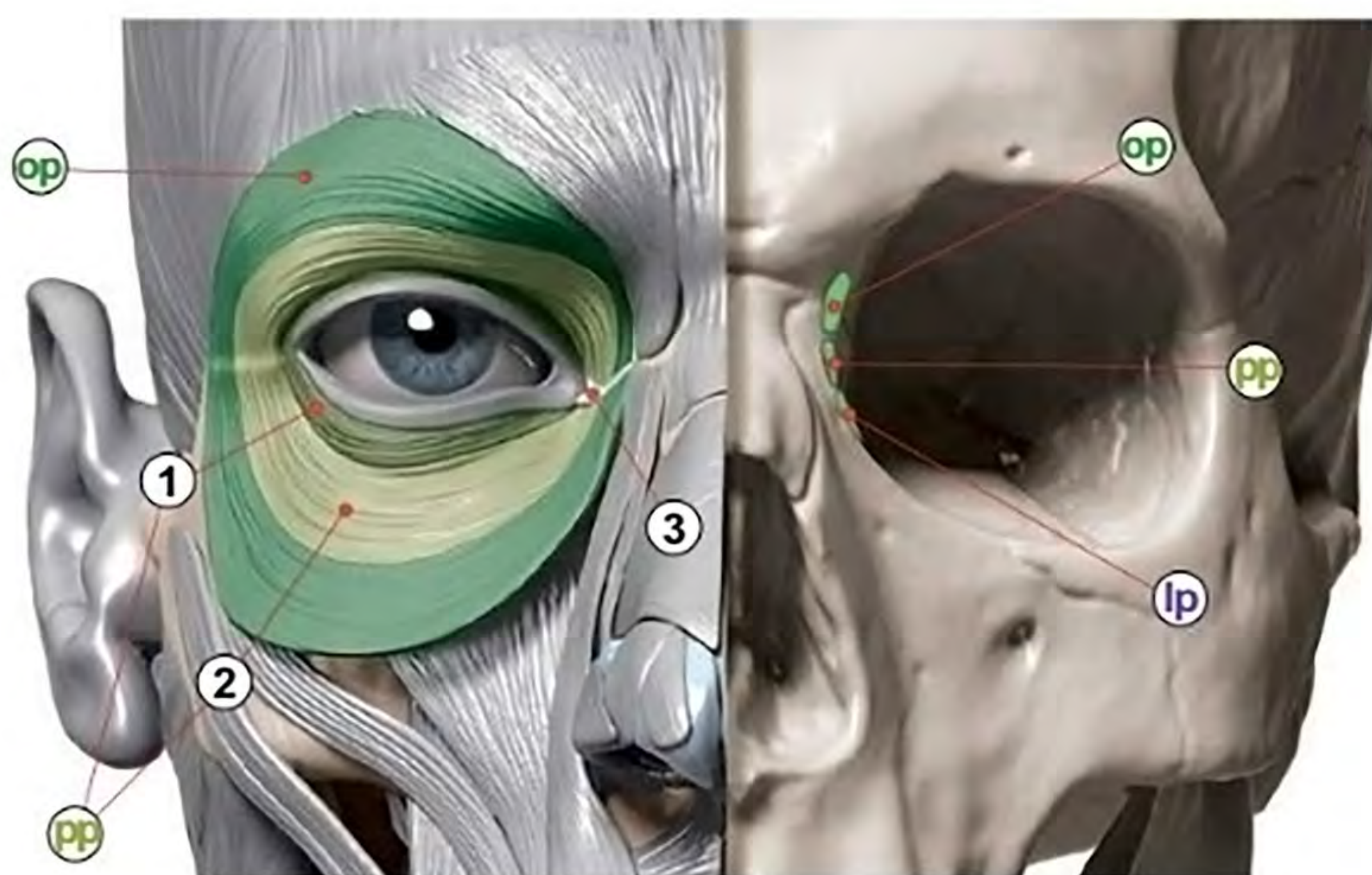

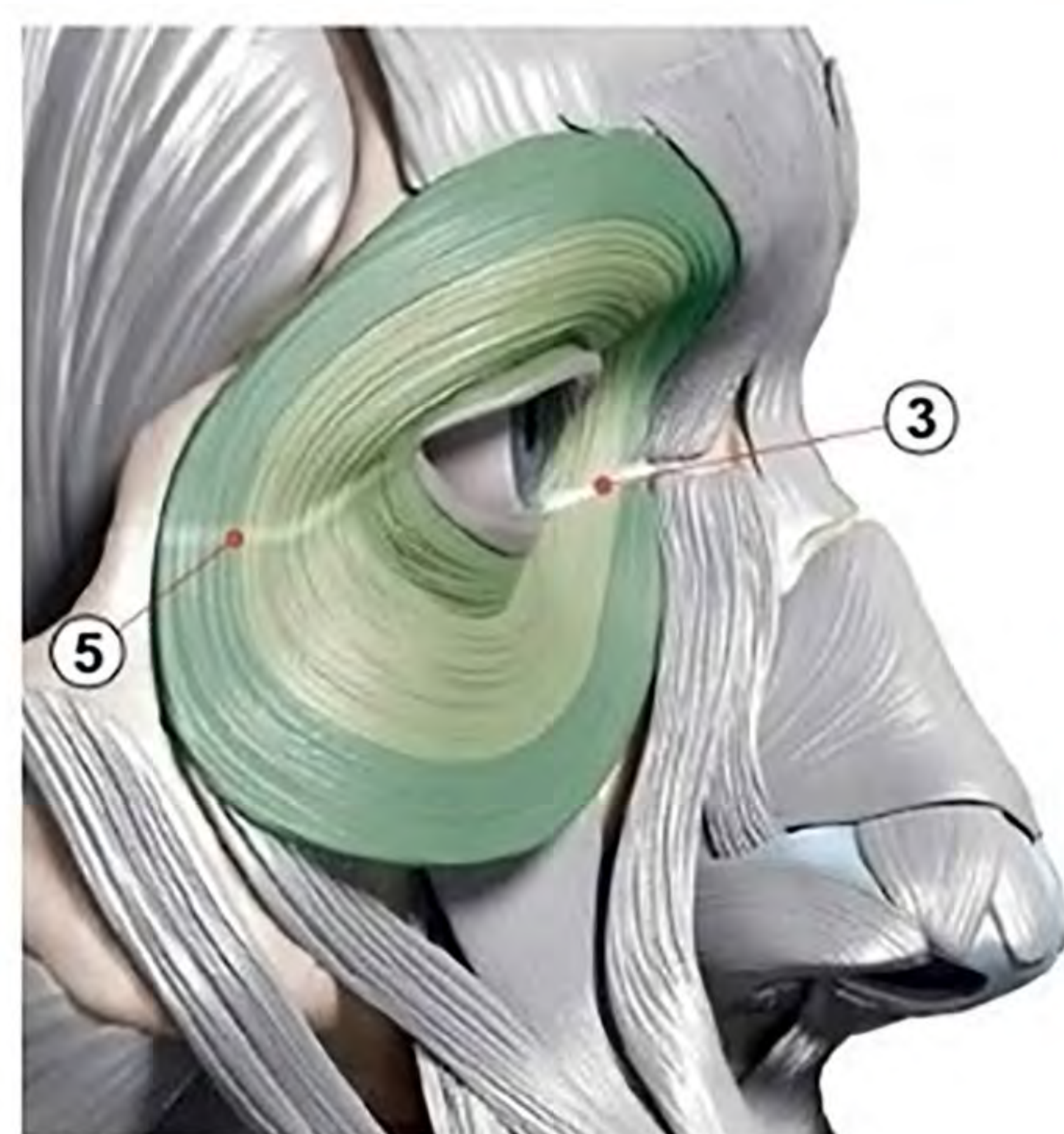

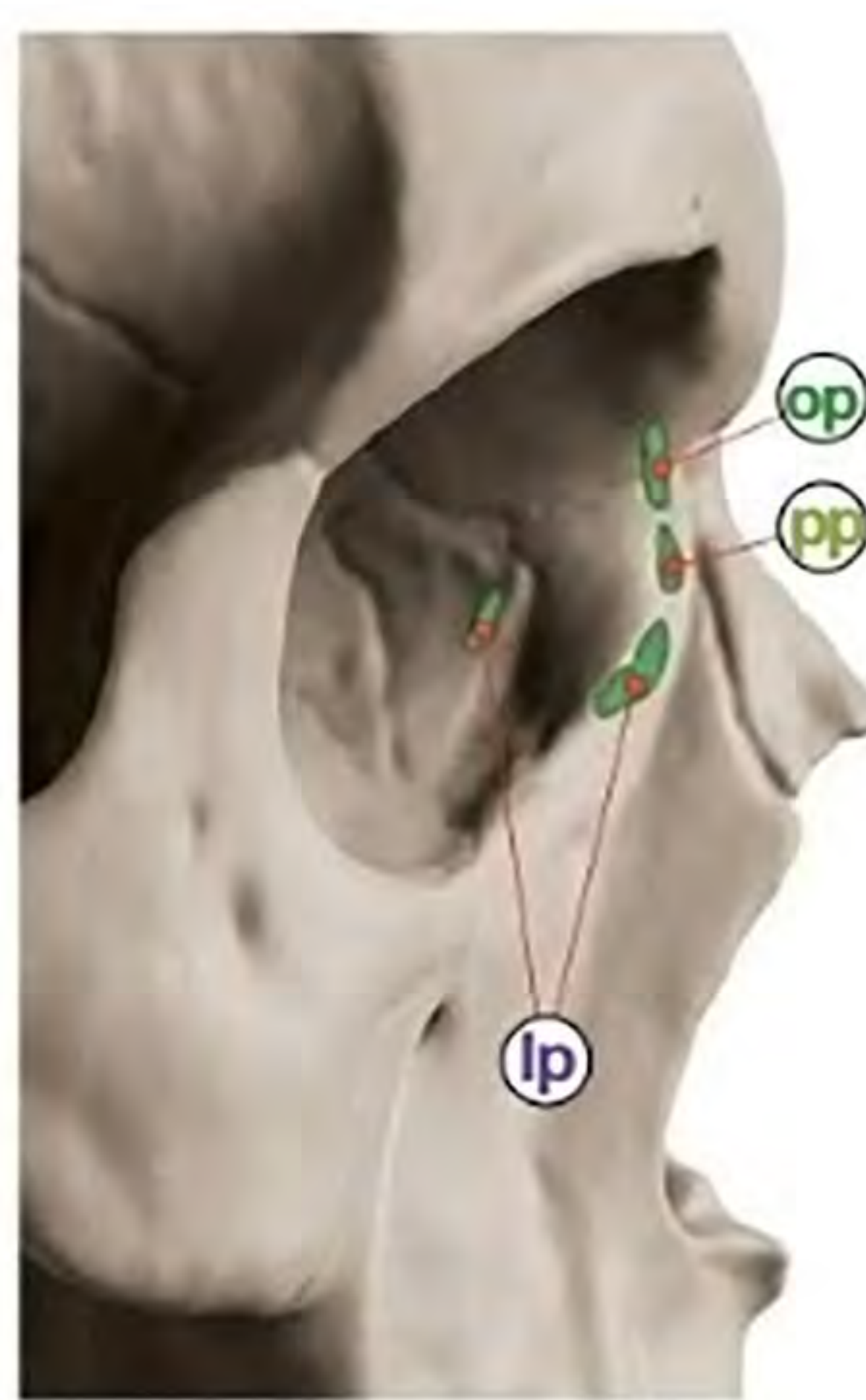

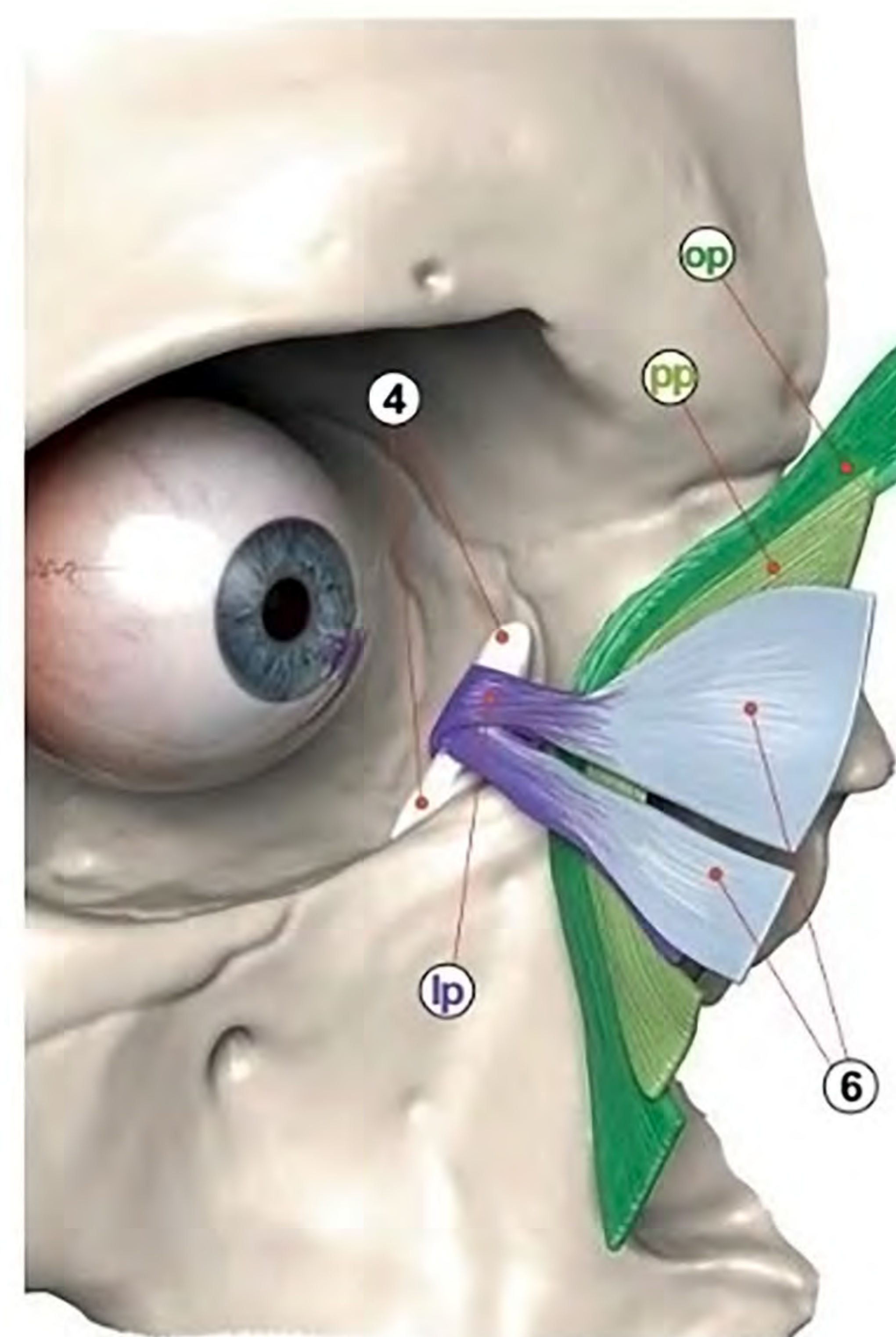

- op** ORBITAL PART
- pp** PALPEBRAL PART
- lp** LACRIMAL PART
- 1** PRETARSAL PORTION
- 2** PRESEPTAL PORTION
- 3** MEDIAL PALPEBRAL LIGAMENT
- 4** LACRIMAL SAC
- 5** LATERAL PALPEBRAL RAPHE
- 6** TARSAL PLATES

NAME:	ORBICULARIS OCULI
ORIGIN:	FRONTAL, LACRIMAL, MAXILLA BONE, MEDIAL PALPEBRAL LIGAMENT
INSERTION:	LATERAL PALPEBRAL RAPHE
ACTION:	CLOSES EYELIDS

FACIAL MUSCLES

ACTION UNIT 6 (Upper Lid Raiser): **CHEEK RAISER AND LID COMPRESSOR**
ORBICULARIS OCULI (orbital part)



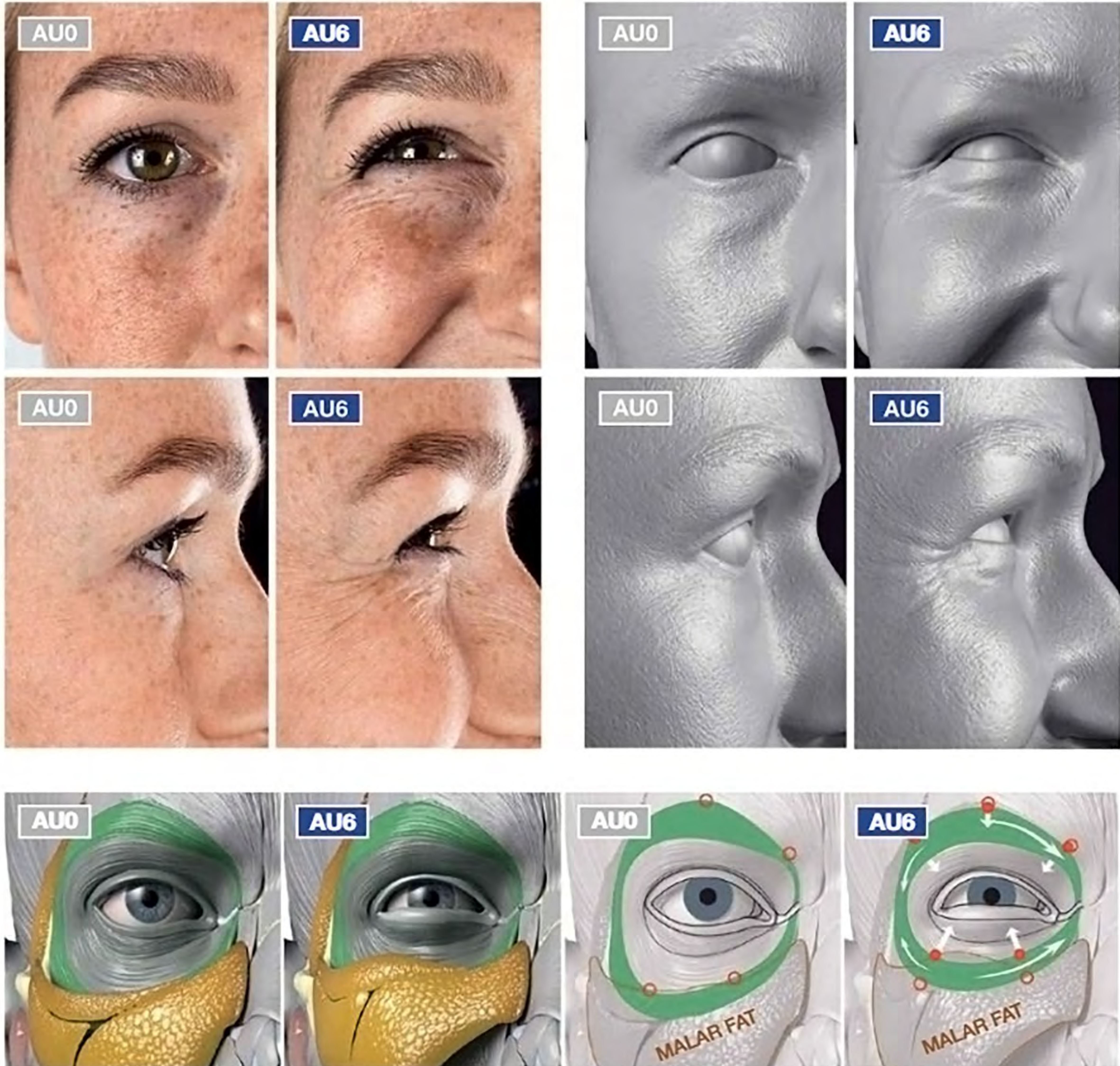

AU6 DRAWS SKIN TOWARDS THE EYE FROM THE TEMPLE AND CHEEKS. AS THE **ORBITAL PORTION** OF THE **O.O.** MUSCLE CONSTRICTS IT:

- a** - NARROWS THE EYE APERTURE
- b** - BAGS OR WRINKLES THE SKIN BELOW THE EYE
- c** - PUSHES THE EYE COVER FOLD DOWN
- d** - RAISES THE CHEEK UPWARDS
- e** - POTENTIALLY CAUSES CROW'S FEET "LAUGH LINES" OR WRINKLES



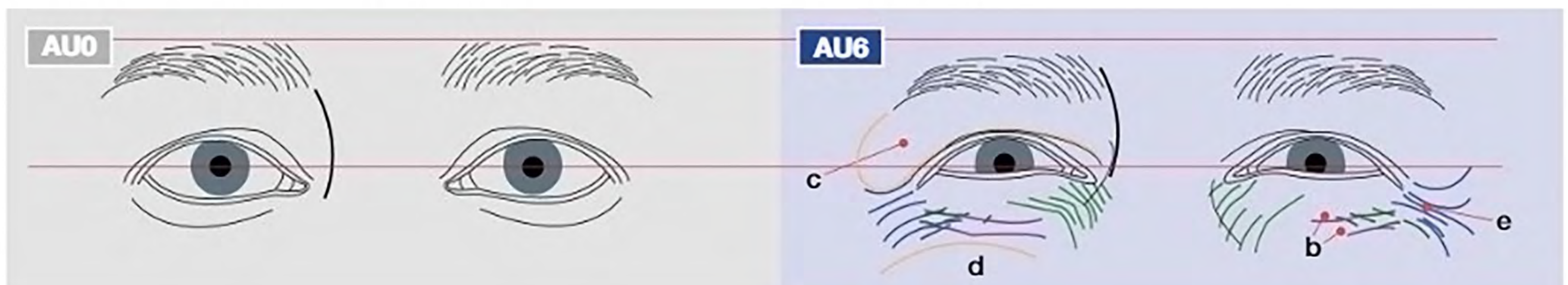

MUSCLES OF THE ORBITAL REGION

ACTION UNIT 7 (Lid Tightener): **ORBICULARIS OCULI** (palpebral part)

AU7 IS WHEN THE O.O. (palpebral part runs around and in the eyelids) CONTRACTS; AU7 PULLS BOTH THE UPPER AND LOWER EYELIDS AND SOME OF THE ADJACENT SKIN BELOW THE EYE TOGETHER AND TOWARDS THE INNER (medial) CORNER OF THE EYE.

THE APPEARANCE CHANGES DUE TO THE ACTION UNIT OF **AU7**:

- TIGHTENS EYELIDS
- NARROWS THE EYE APERTURE
- RAISES THE LOWER EYELID
- LOWER LID BECOME MORE STRAIGHT AND BULGING
- WHEN **AU7** IS MAXIMUM, THE APPEARANCE OF SQUINTING RESULTS



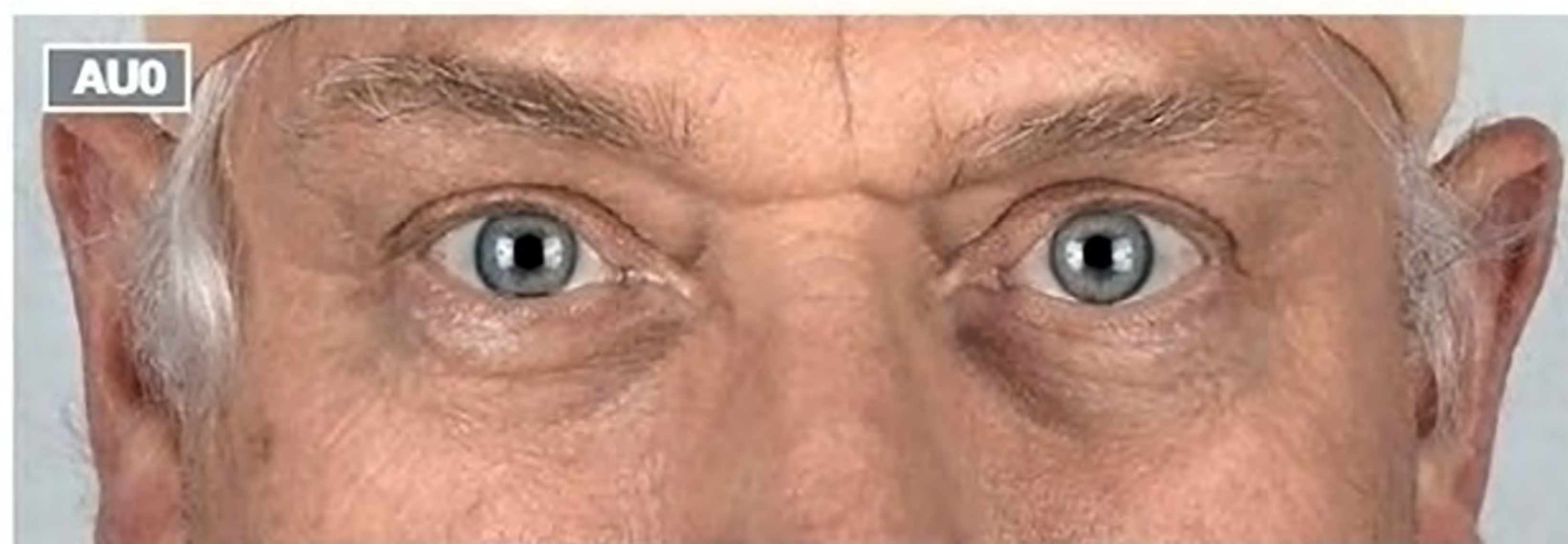

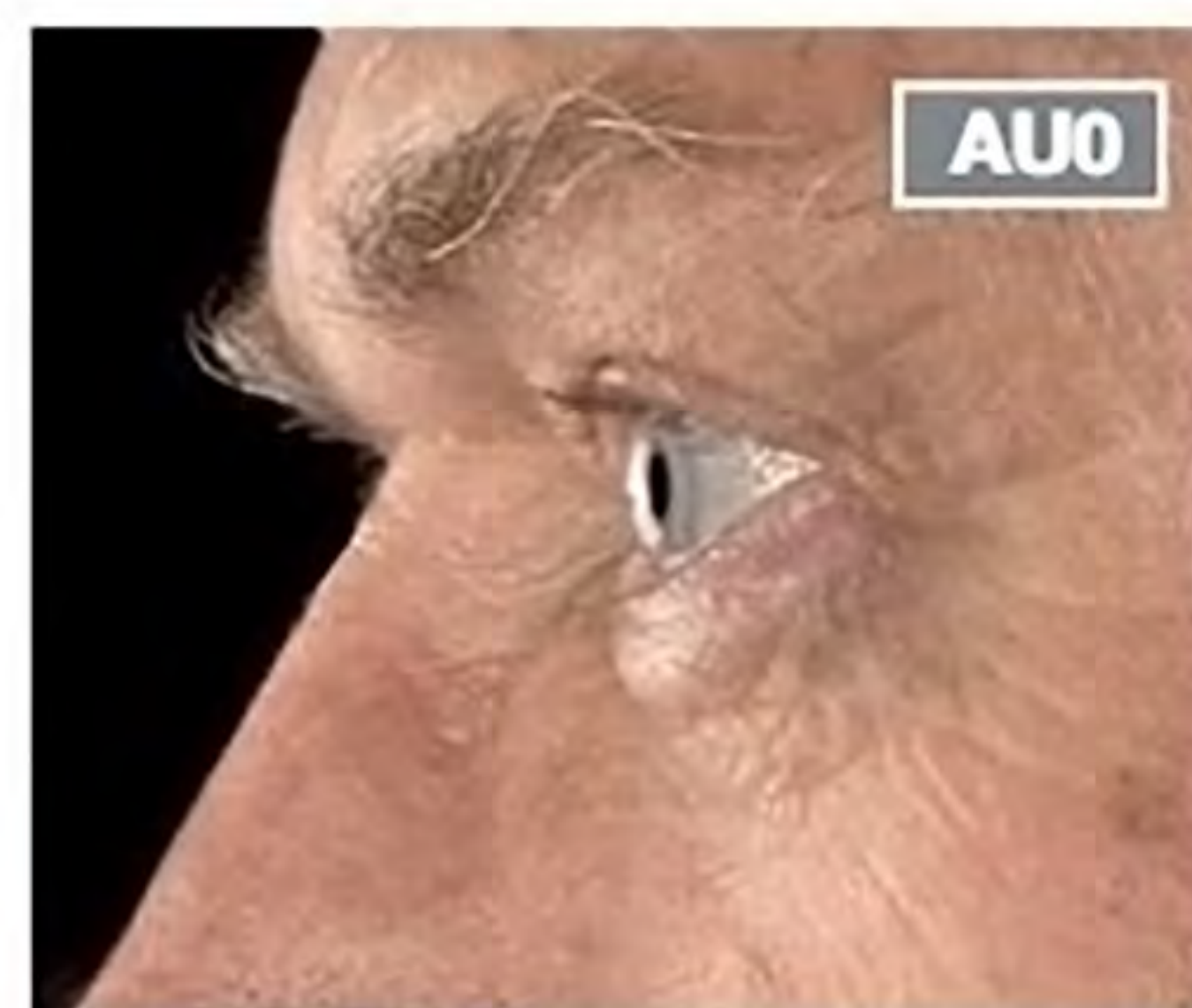

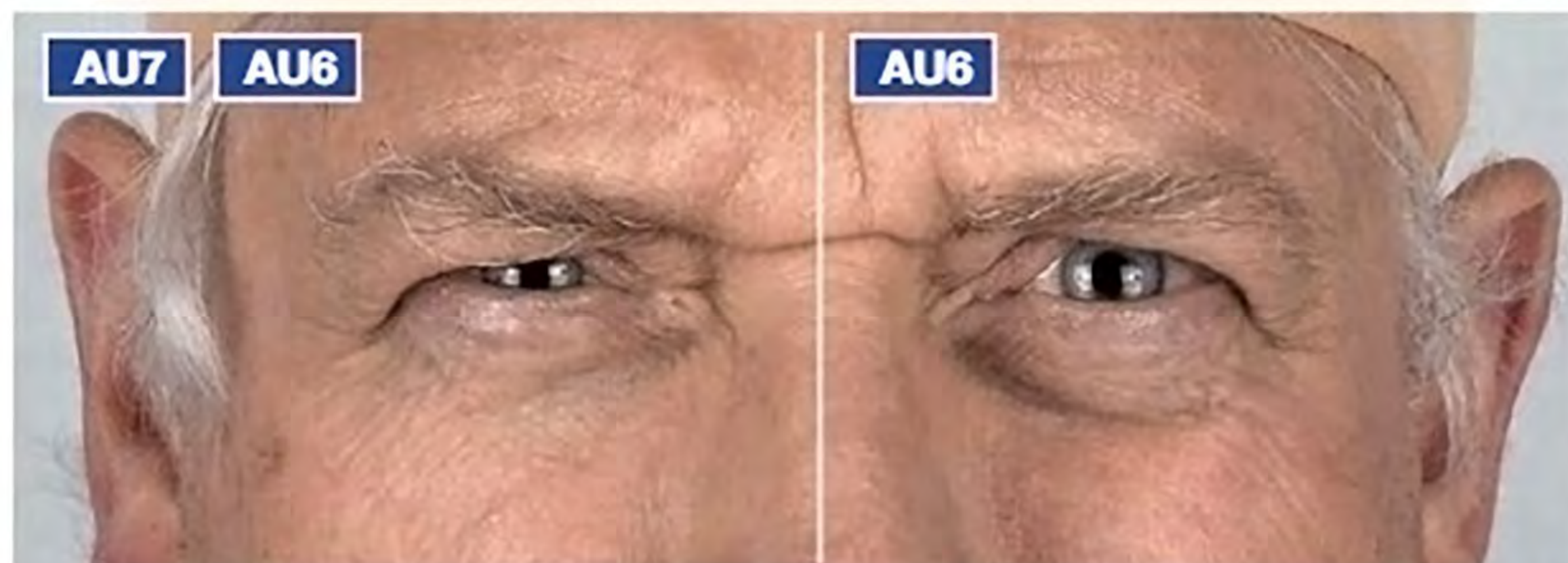

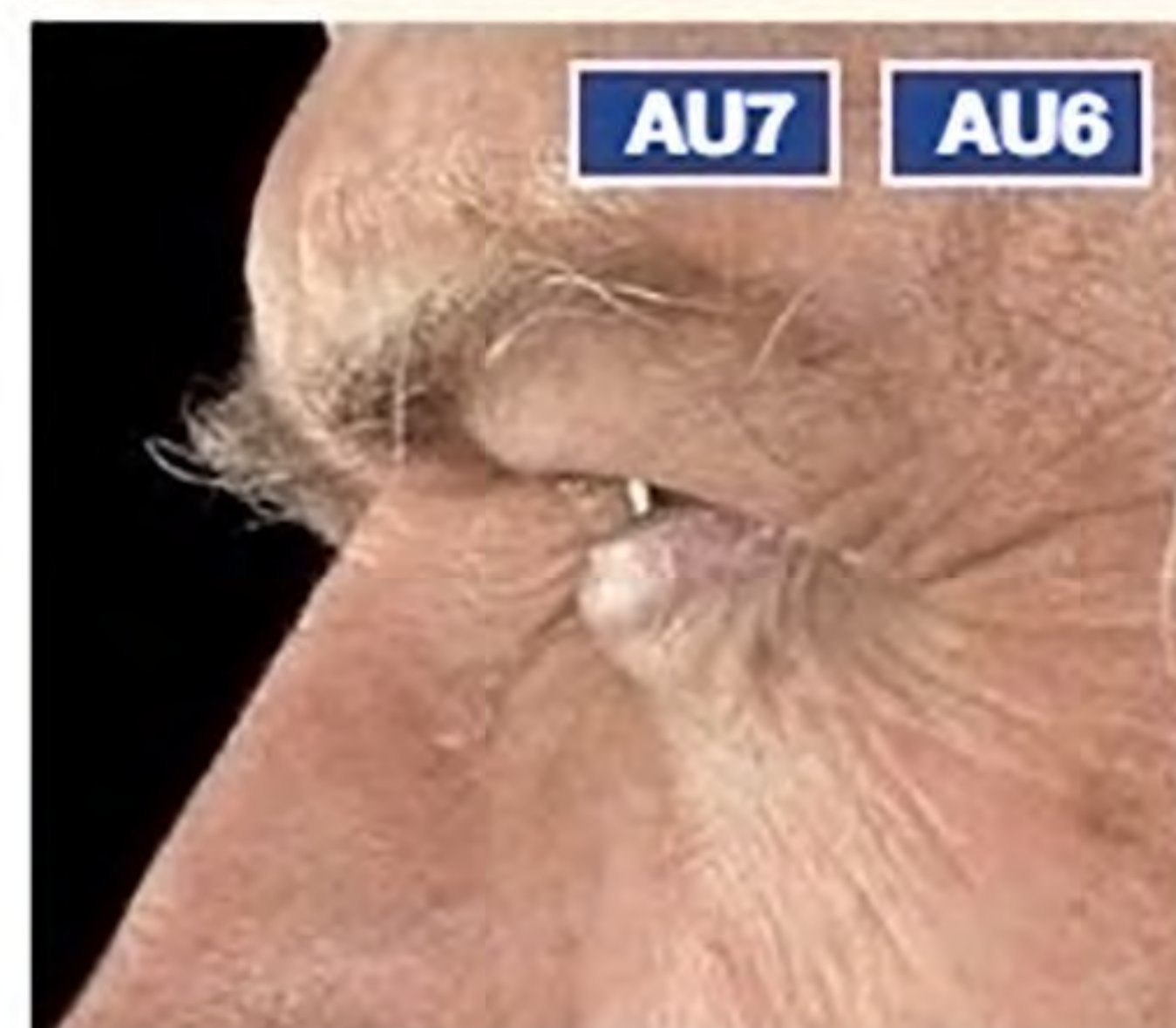

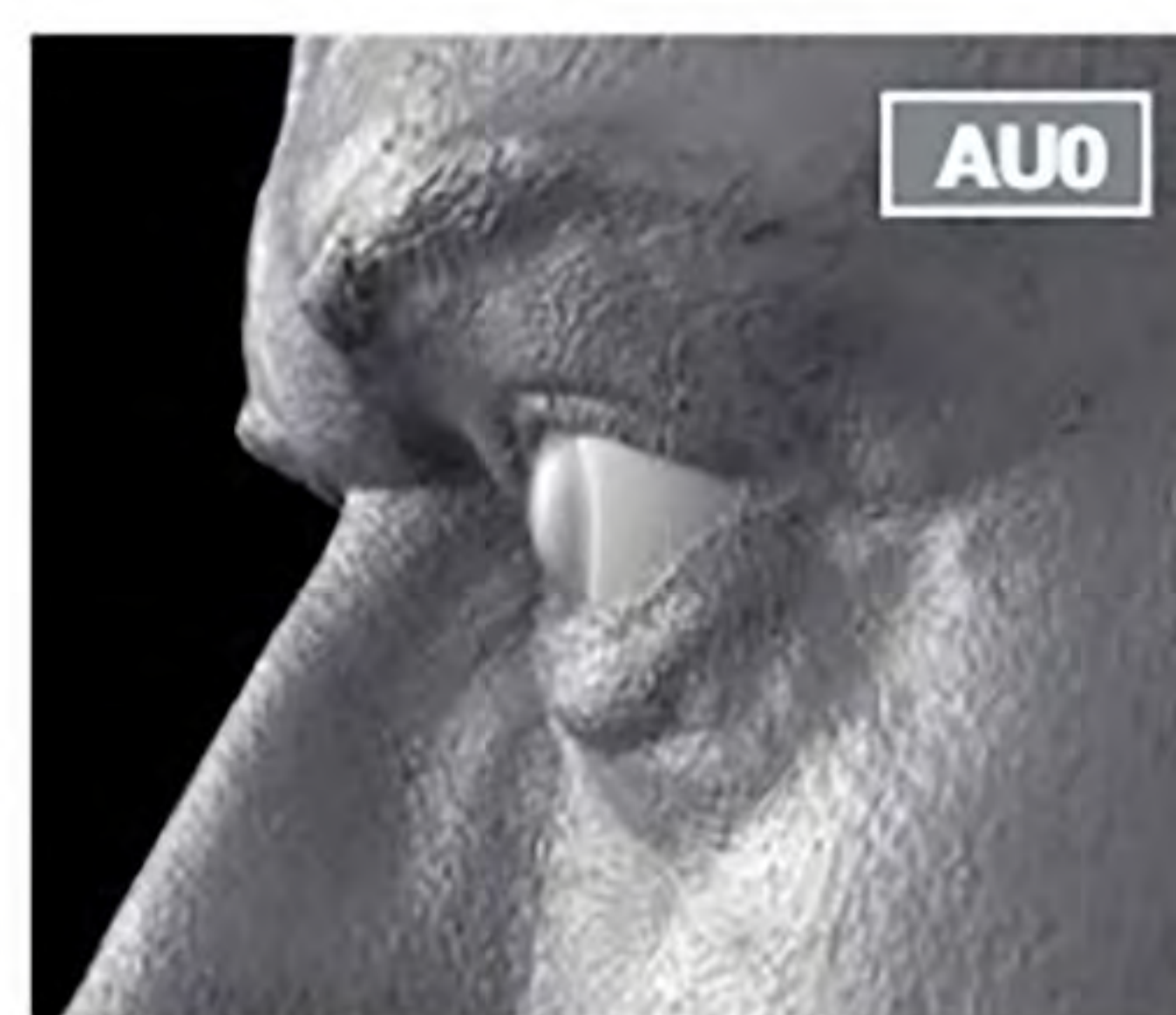

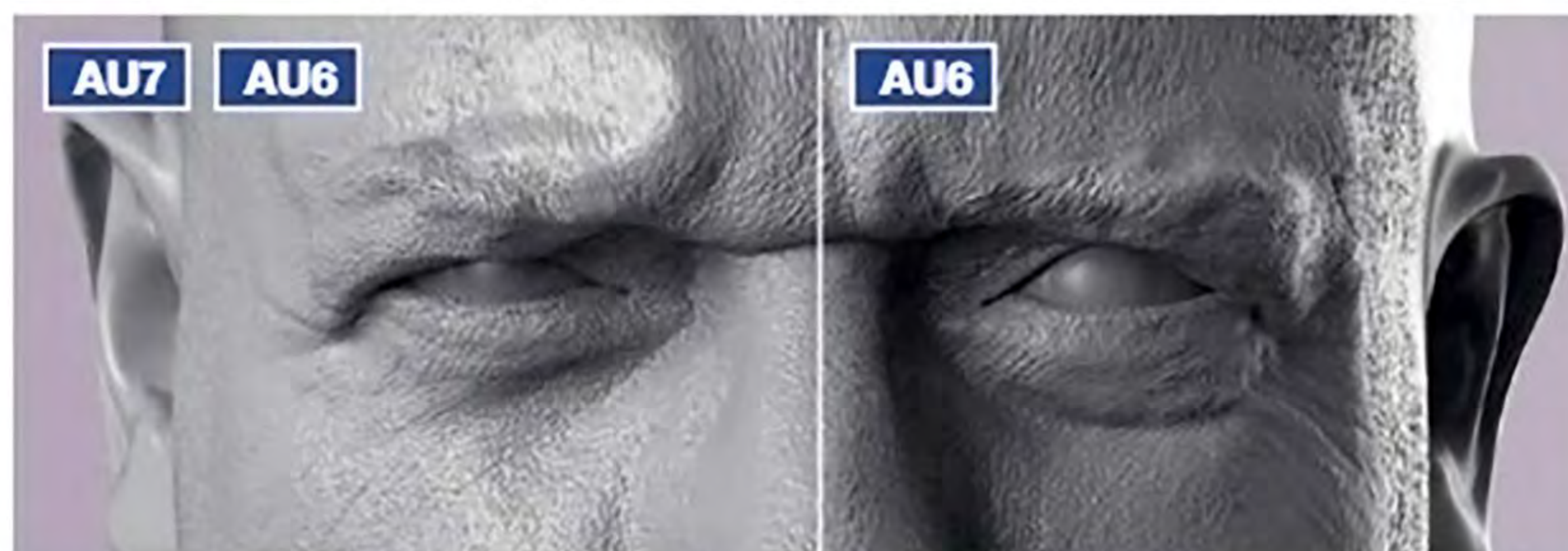

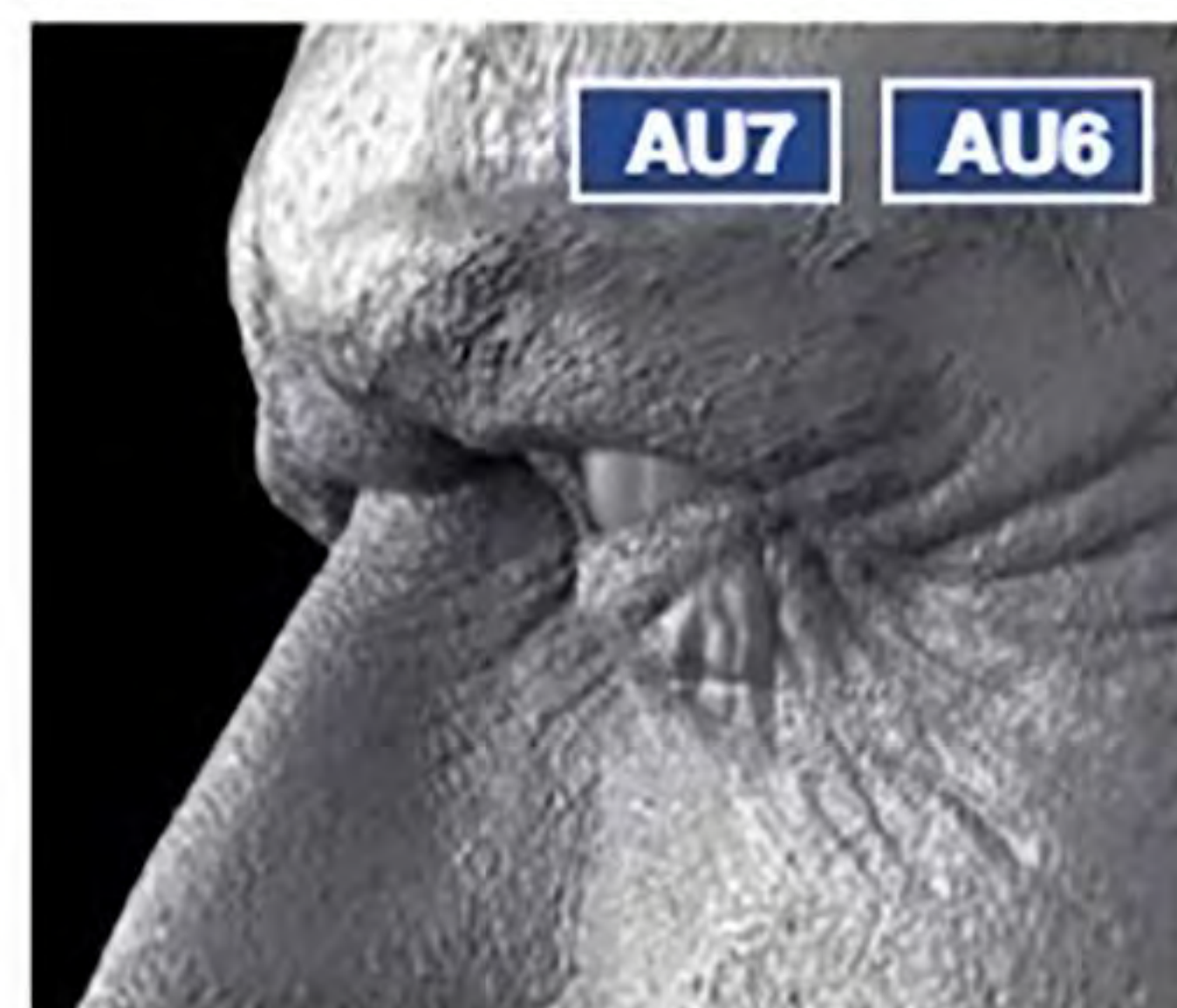

MUSCLES OF THE ORBITAL REGION

ACTION UNITS 7E, 6, 43E, and 9: **ORBICULARIS OCULI**, L. L. S. A. N.*

AU7E (Eyelid Tightener) (**ORBICULARIS OCULI** (palpebral part))

AU6 (Cheek Raiser) (**ORBICULARIS OCULI** (orbital part))

AU9 (Nose Wrinkler) (L. L. S. A. N.*)

AU43E (Eyes Closed). LETTER E STANDS FOR MAXIMUM STRENGTH OF ACTION

- SKIN AROUND A LARGER CIRCUMFERENCE IS PULLED TOWARDS THE EYE.
- SKIN BELOW THE LOWER EYELID IS PULLED TOWARDS THE ROOT OF THE NOSE.
- THE INFRAORBITAL TRIANGLE BECOMES RAISED, CROW'S FEET WRINKLES APPEAR, AND THE INFRAORBITAL FURROWS DEEPEN, ALONG WITH FURROWING, OR WRINKLING BELOW THE LOWER EYELID
- THE EYEBROWS ARE LOWERED TO A LIMITED EXTENT



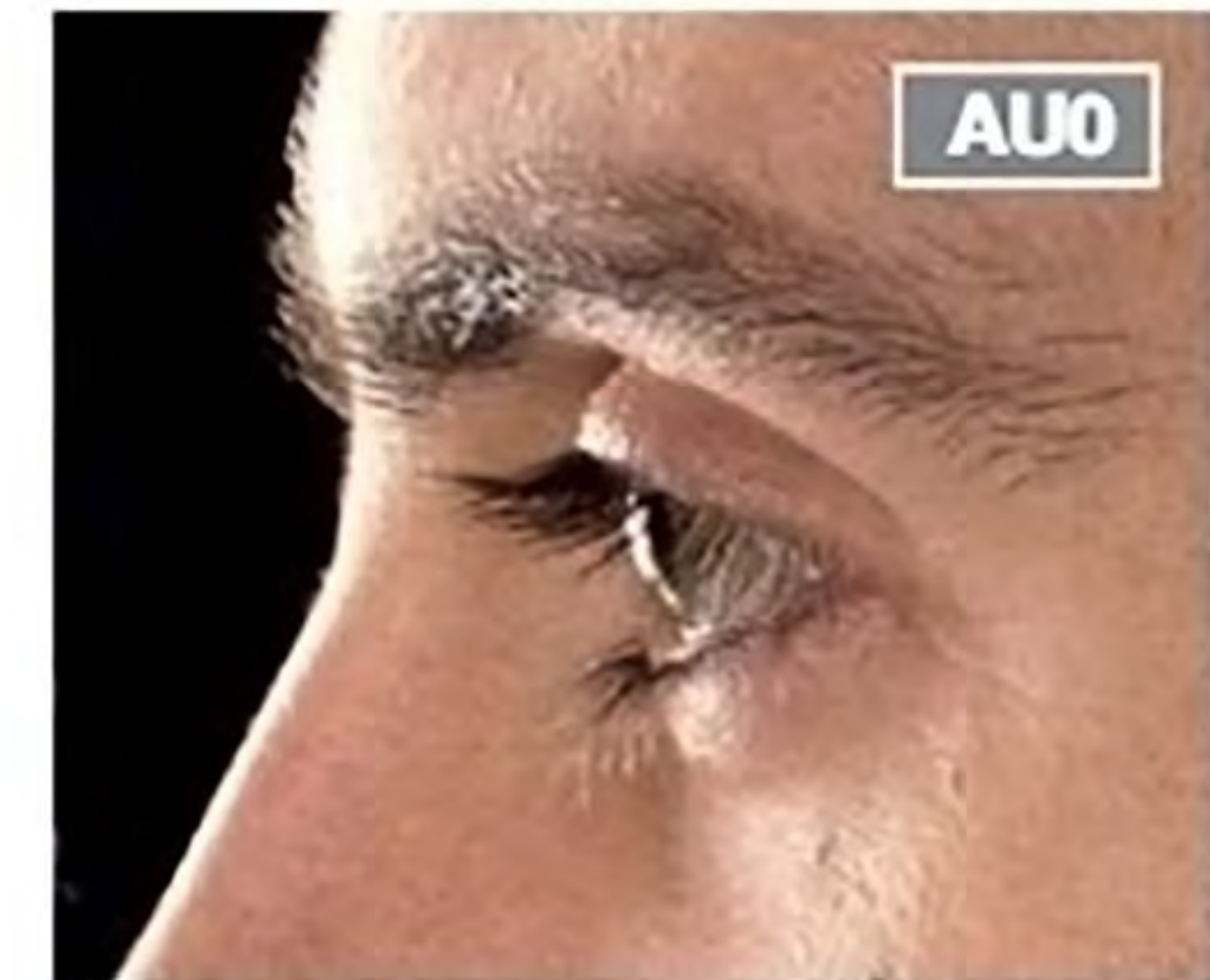

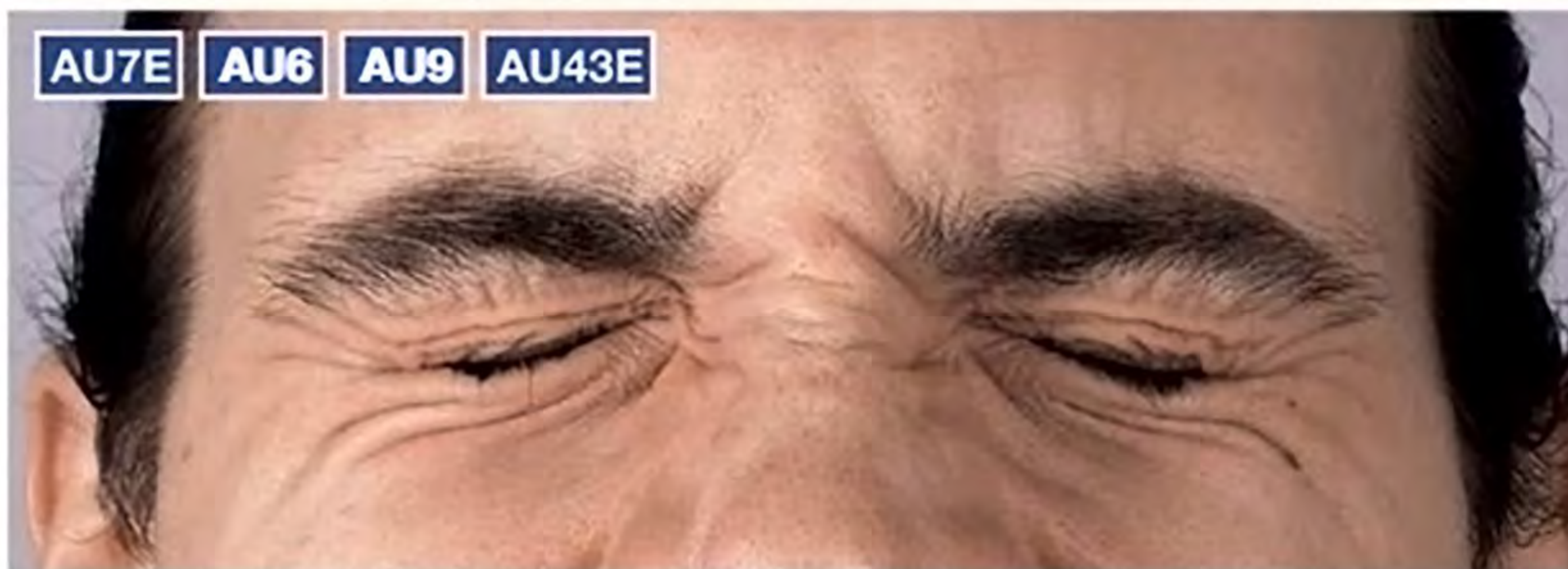

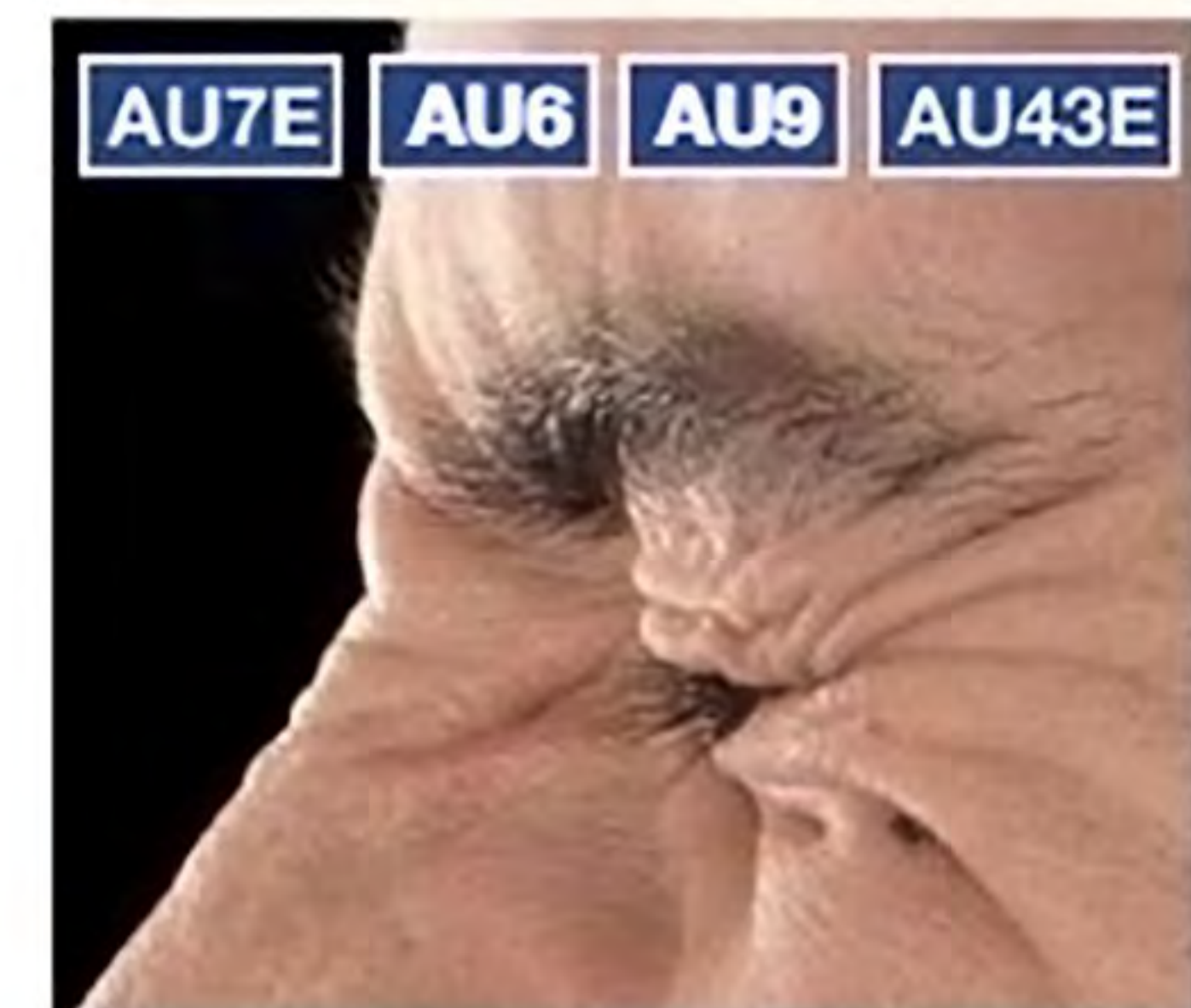

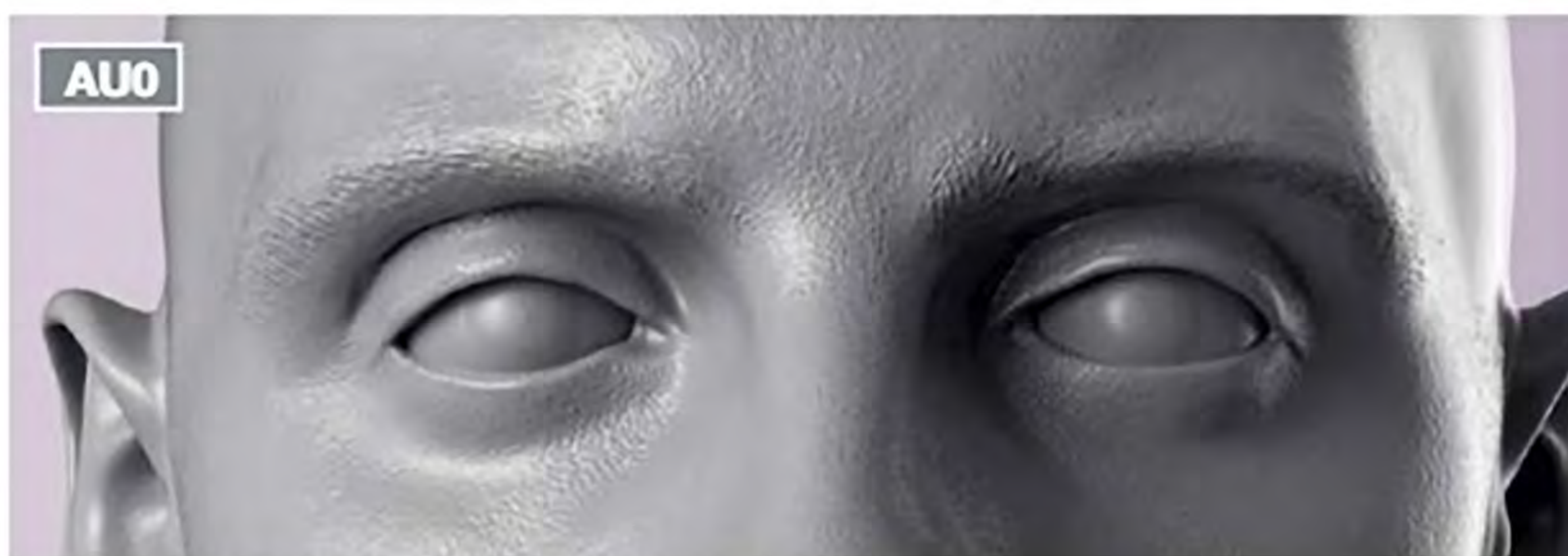

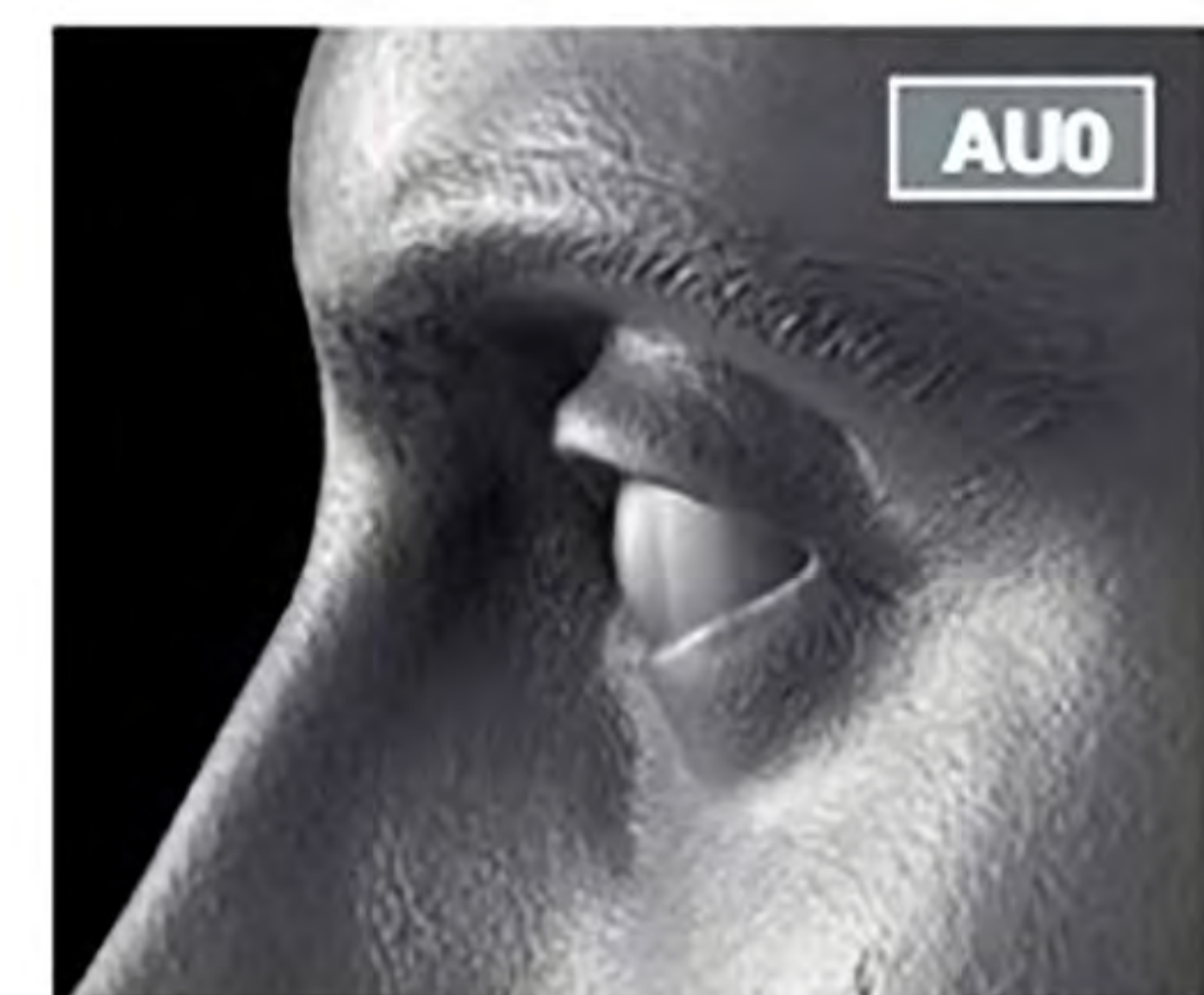

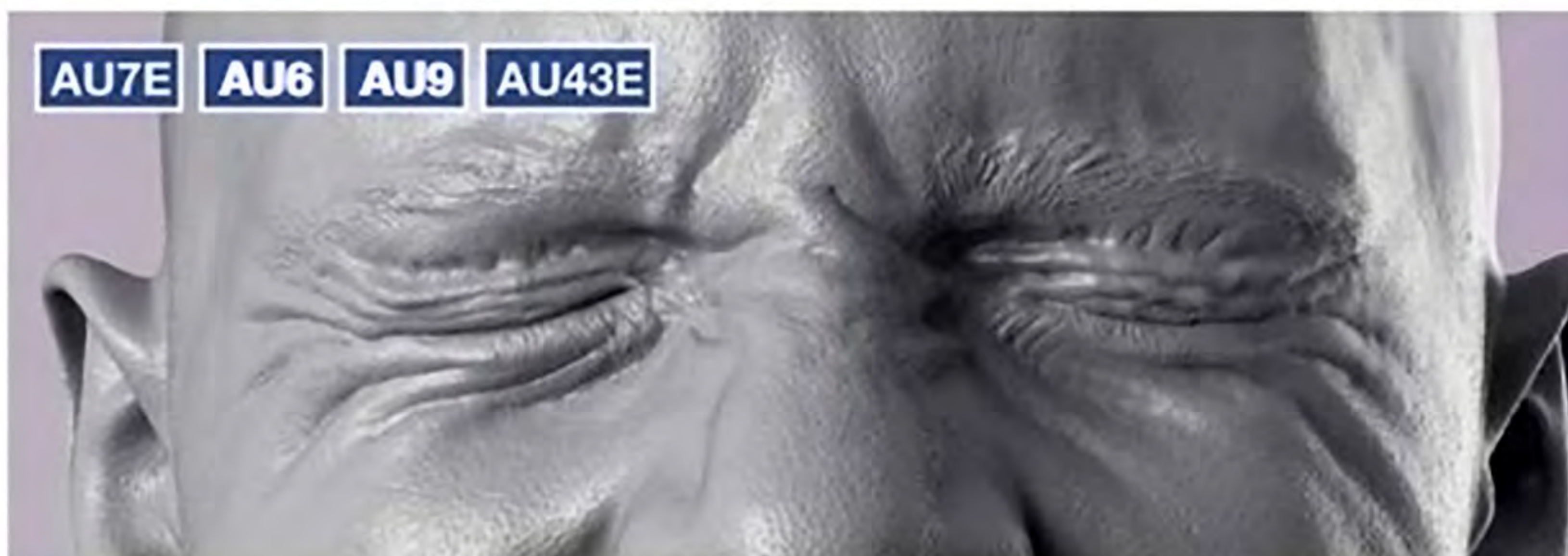

EXTRAOCULAR MUSCLES

SUPERIOR RECTUS, LATERAL RECTUS, MEDIAL RECTUS, INFERIOR RECTUS, SUPERIOR OBLIQUE, INFERIOR OBLIQUE, AND LEVATOR PALPEBRAE SUPERIORIS



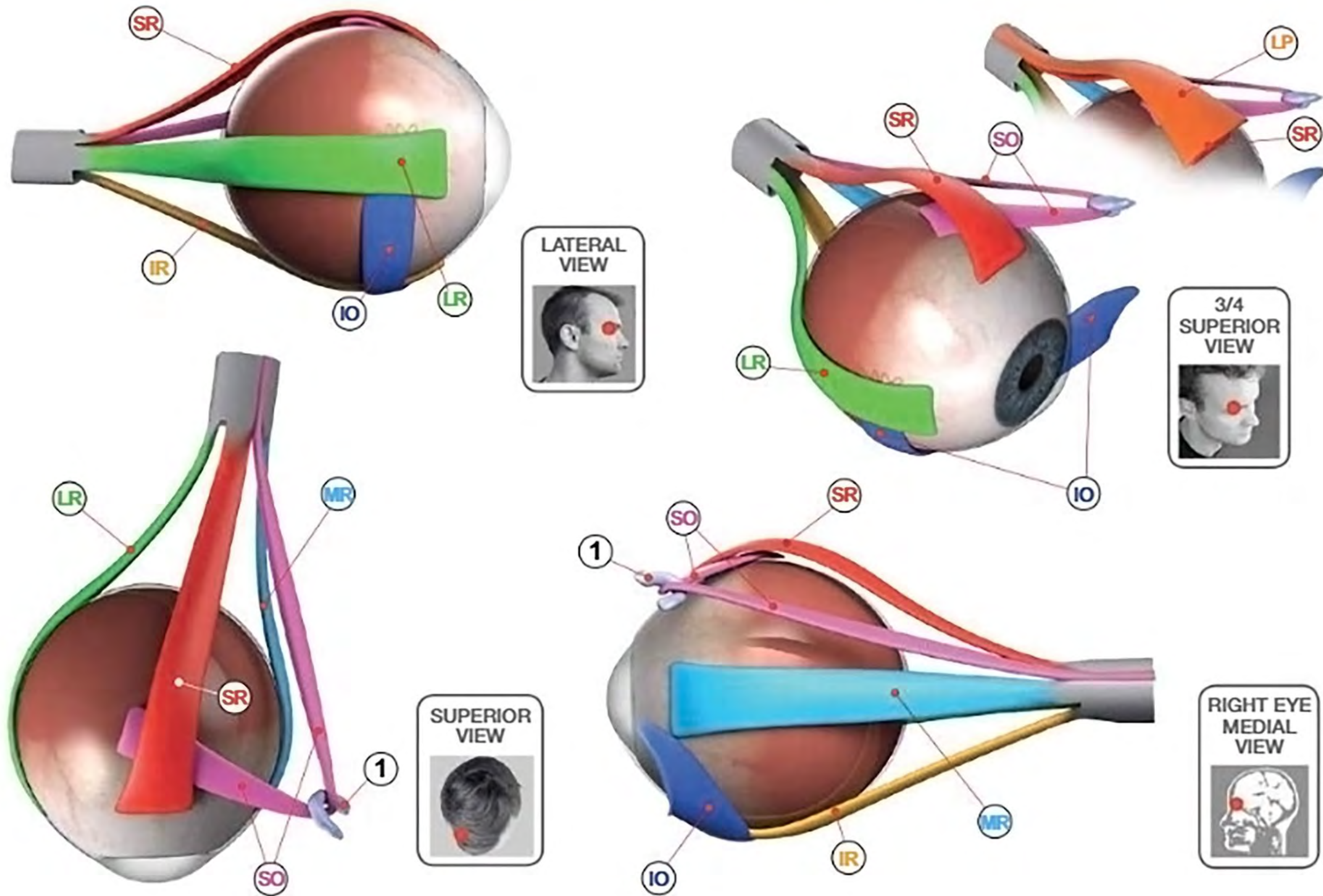

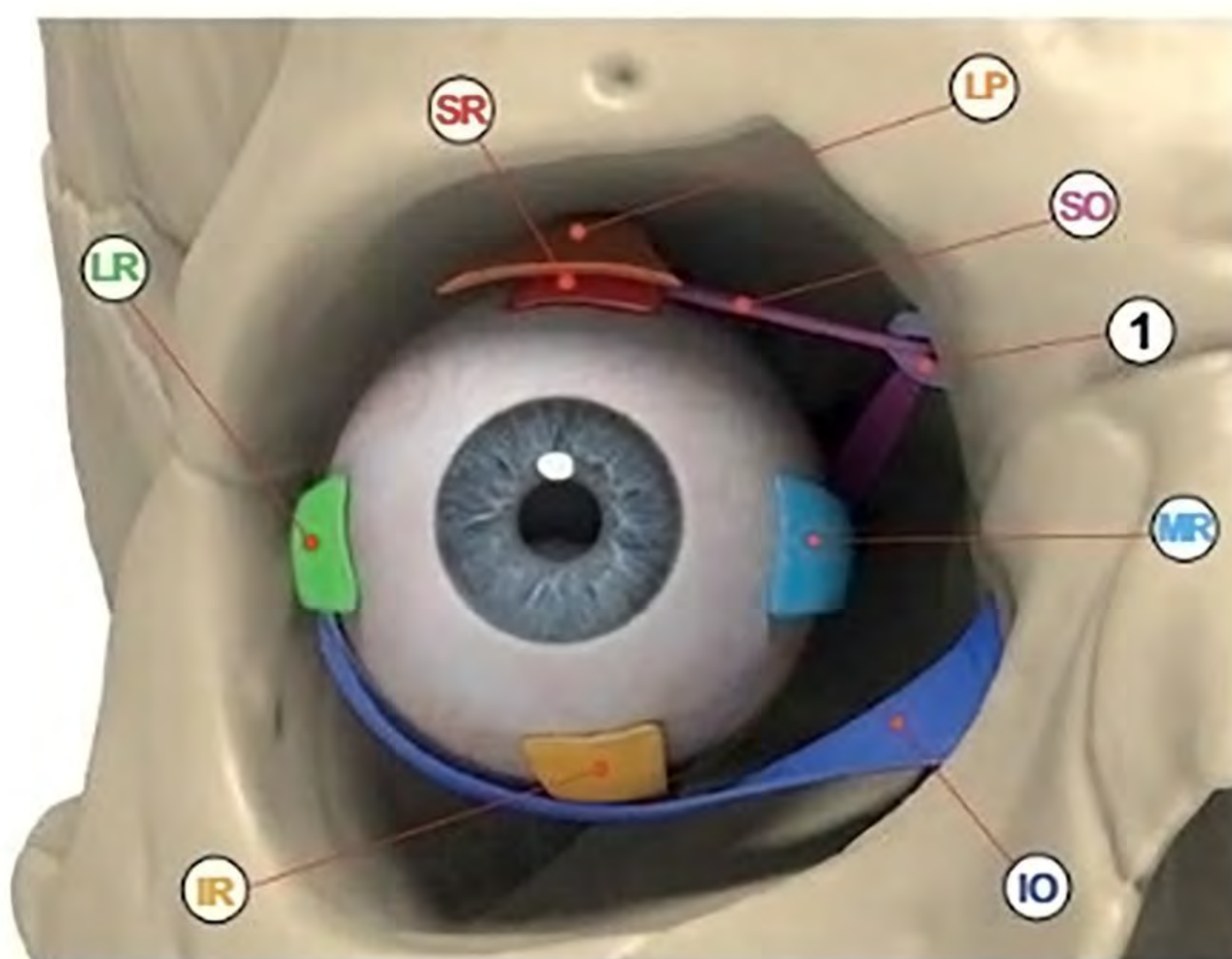

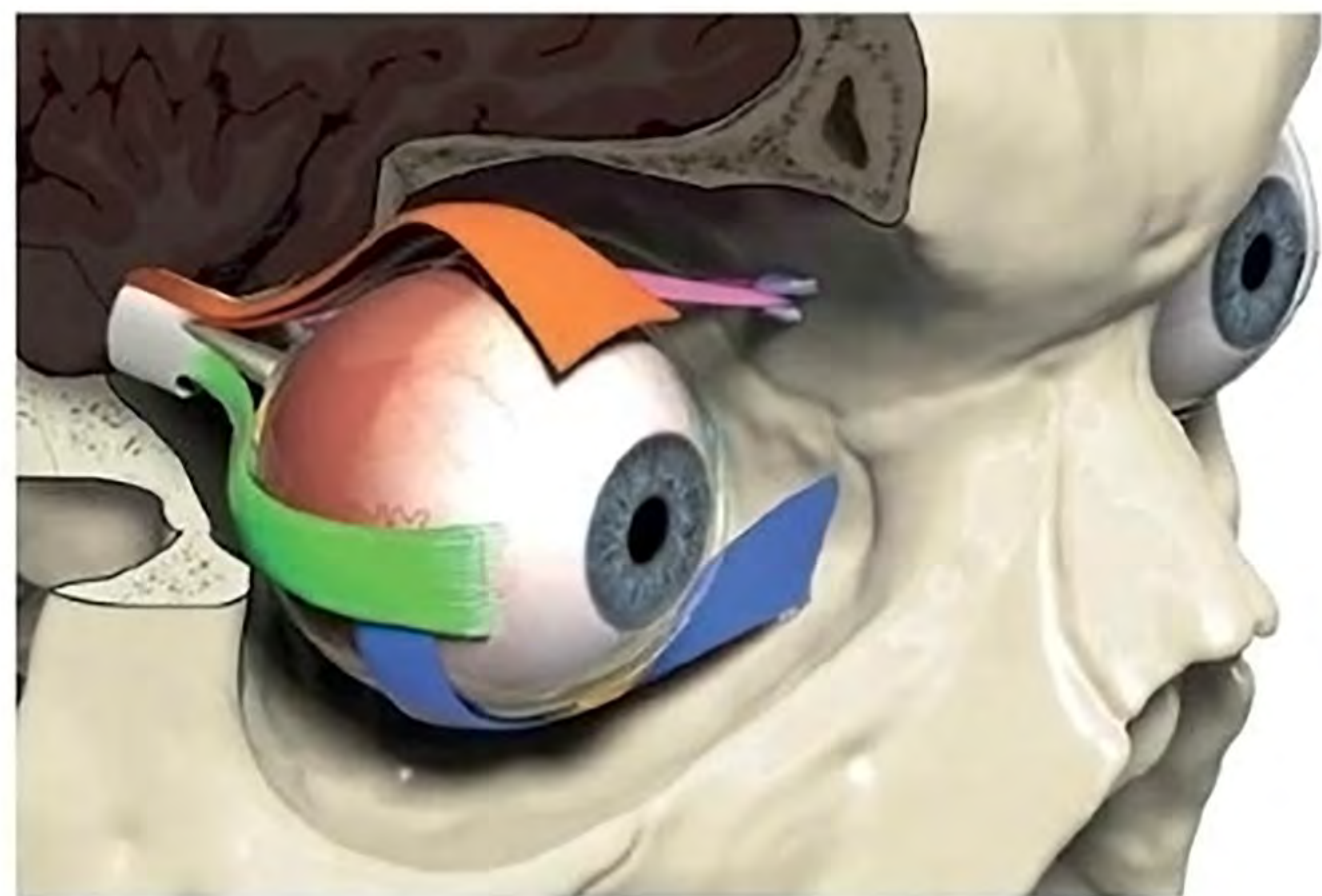

LP	LEVATOR PALPEBRAE SUPERIORIS
SR	SUPERIOR RECTUS
LR	LATERAL RECTUS
MR	MEDIAL RECTUS

IR	INFERIOR RECTUS
SO	SUPERIOR OBLIQUE
IO	INFERIOR OBLIQUE
1	TROCHLEA (pulley)

EXTRAOCULAR MUSCLES

SUPERIOR RECTUS, LATERAL RECTUS, MEDIAL RECTUS, INFERIOR RECTUS, SUPERIOR OBLIQUE, INFERIOR OBLIQUE, AND LEVATOR PALPEBRAE SUPERIORIS

THE **EXTRAOCULAR MUSCLES (EOM)** ARE THE SIX MUSCLES THAT CONTROL MOVEMENT OF THE EYE, AND ONE THAT ELEVATES THE EYELID, CALLED **LEVATOR PALPEBRAE SUPERIORIS**, THAT SITS RIGHT ON TOP OF (**SR**). THE ACTIONS OF THE SIX MUSCLES DEPEND ON THE POSITION OF THE EYE AT THE TIME OF MUSCLE CONTRACTION.



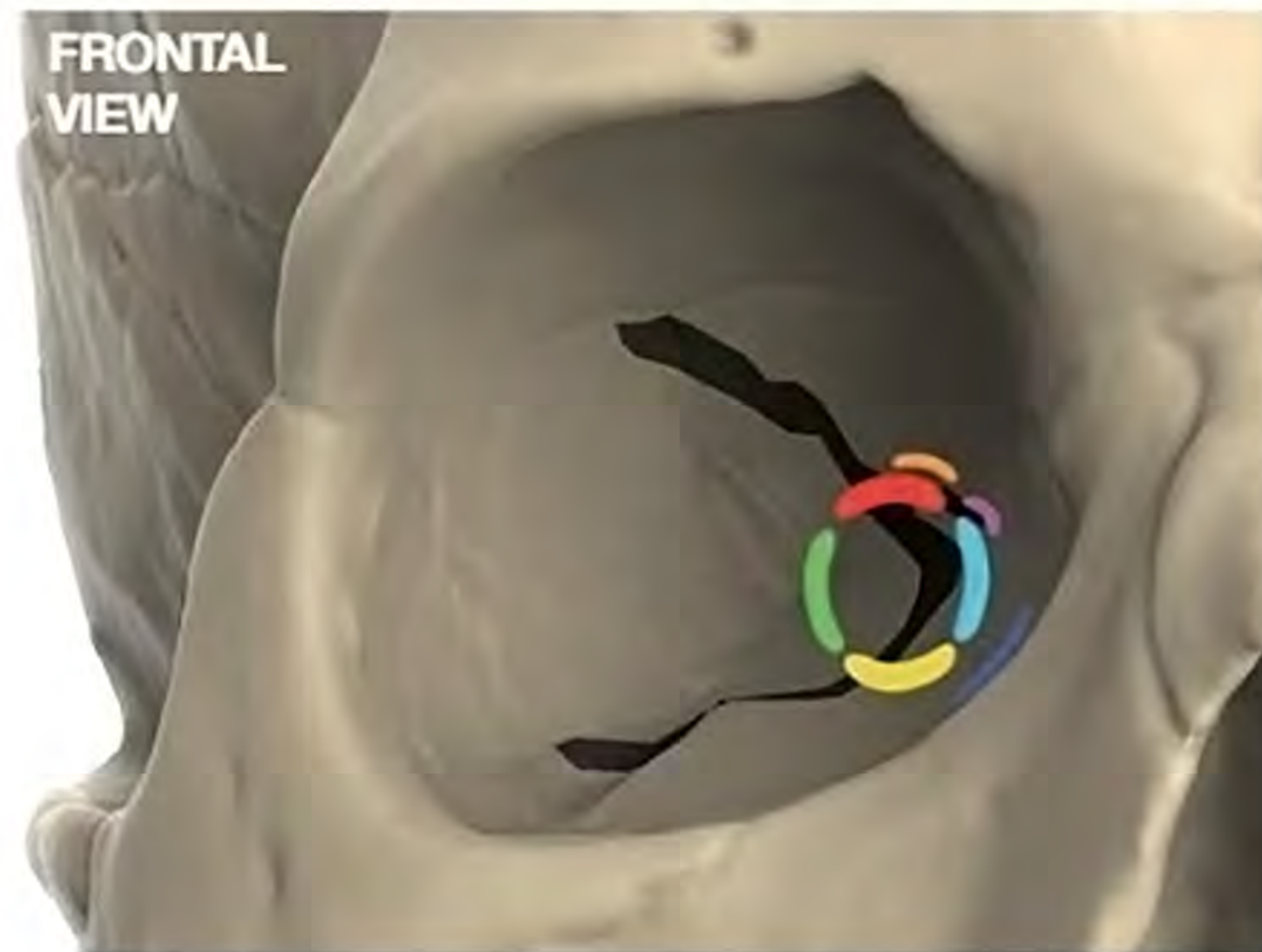

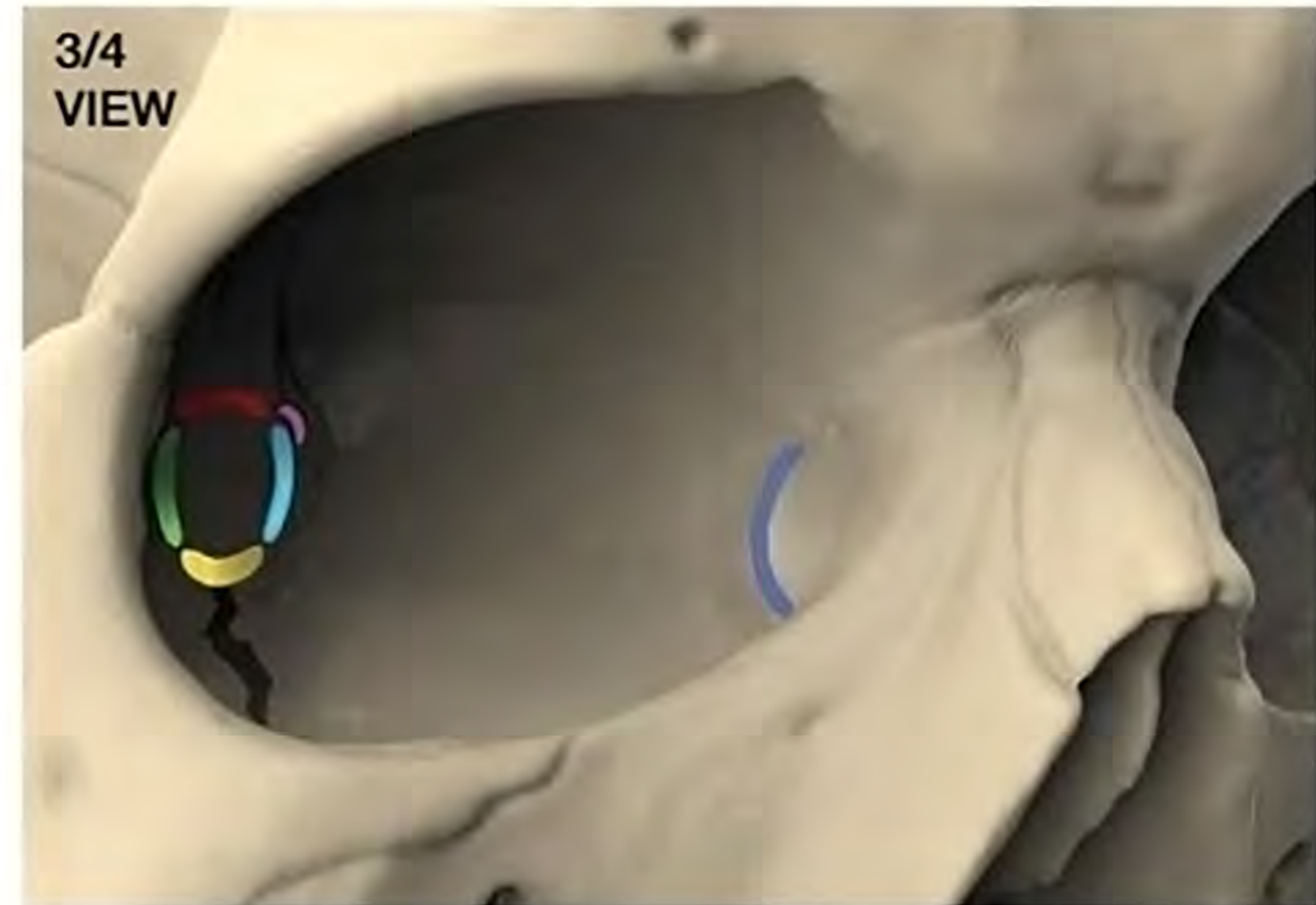

THE FOUR **RECTUS MUSCLES (SR)**, (**LR**), (**MR**), (**IR**) ORIGINATE FROM THE **COMMON TENDINOUS RING (CTR)**, WHICH SURROUNDS THE OPTIC CANAL.

TWO OBLIQUE MUSCLES – THE (**SO**) AND (**IO**) UNLIKE THE **RECTI GROUP** OF MUSCLES, DO NOT ORIGINATE FROM THE COMMON TENDINOUS RING. FROM THEIR ORIGIN, THE **OBLIQUE MUSCLES** TAKE AN ANGULAR APPROACH OF THE RECTI MUSCLES. (**SO**) ORIGINATES FROM THE BODY OF THE **SPHENOID BONE**. ITS TENDON PASSES THROUGH A **TROCHLEA**, AND THEN INSERTS INTO SCLERA.

NAME:	SUPERIOR RECTUS
ANCHOR ORIGIN:	COMMON TENDINOUS RING
WIRE INSERTION:	SCLERA
DIAMOND ACTION:	ELEVATION AND MEDIAL ROTATION OF THE EYEBALL

NAME:	LATERAL RECTUS
ANCHOR ORIGIN:	COMMON TENDINOUS RING
WIRE INSERTION:	SCLERA
DIAMOND ACTION:	ABDUCTS THE EYEBALL

NAME:	MEDIAL RECTUS
ANCHOR ORIGIN:	COMMON TENDINOUS RING
WIRE INSERTION:	SCLERA
DIAMOND ACTION:	ABDUCTS THE EYEBALL

NAME:	INFERIOR RECTUS
ANCHOR ORIGIN:	COMMON TENDINOUS RING
WIRE INSERTION:	SCLERA
DIAMOND ACTION:	DEPRESSION, ADDUCTION AND LATERAL ROTATION OF THE EYEBALL

NAME:	SUPERIOR OBLIQUE
ANCHOR ORIGIN:	SPHENOID BONE
WIRE INSERTION:	PASSES THROUGH A TROCHLEA AND THEN ATTACHES TO THE SCLERA
DIAMOND ACTION:	DEPRESSES, ABDUCTS AND MEDIALY ROTATES THE EYEBALL

NAME:	INFERIOR OBLIQUE
ANCHOR ORIGIN:	ORBITAL FLOOR OF MAXILLA (2)
WIRE INSERTION:	SCLERA
DIAMOND ACTION:	ELEVATES, ABDUCTS AND LATERALLY ROTATES THE EYEBALL

EXTRAOCULAR MUSCLES

ACTION UNIT 61 (Eyes looking left): **LATERAL RECTUS**, **MEDIAL RECTUS** MUSCLES

THE CONTROL OF EYE MOVEMENTS IS ANALOGOUS TO A HORSE OR OXEN IN A YOKE, HARNESS AND REIGNS. THE YOKE MUSCLES ARE PRIMARY MUSCLES IN EACH EYE THAT ACCOMPLISH A GIVEN ACTION. FOR EXAMPLE, IN ACTION UNIT **AU61** (*Eyes Turn Left*), THE **LATERAL RECTUS (LR)** AND THE RIGHT **MEDIAL RECTUS (MR)** MUSCLES WORK IN CONCERT. EACH EOM HAS A YOKE MUSCLE IN THE OPPOSITE EYE BALANCING EACH GAZE POSITION.



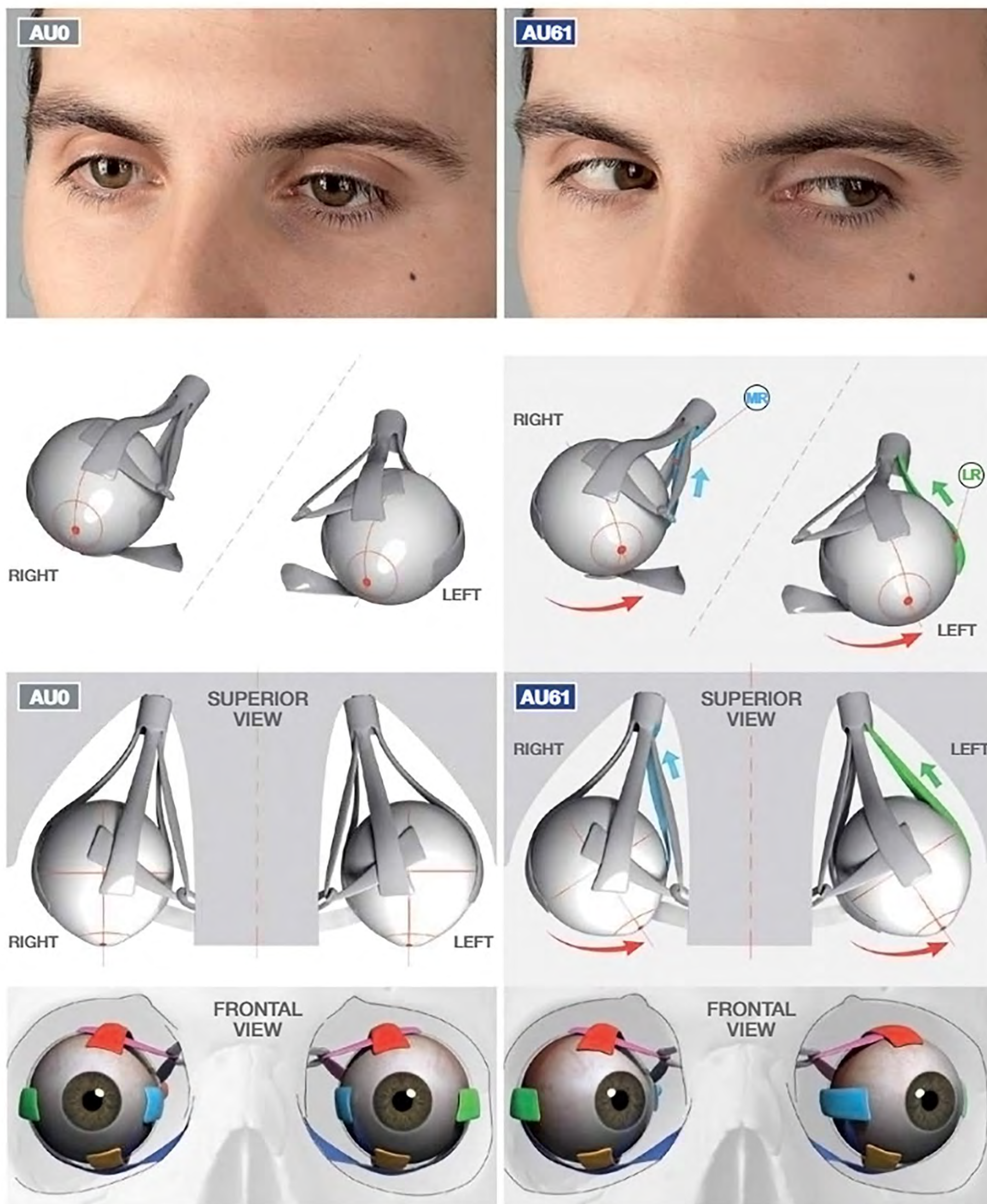

EXTRAOCULAR MUSCLES

ACTION UNIT 61 (Eyes looking left): **LATERAL RECTUS**, **MEDIAL RECTUS** MUSCLES



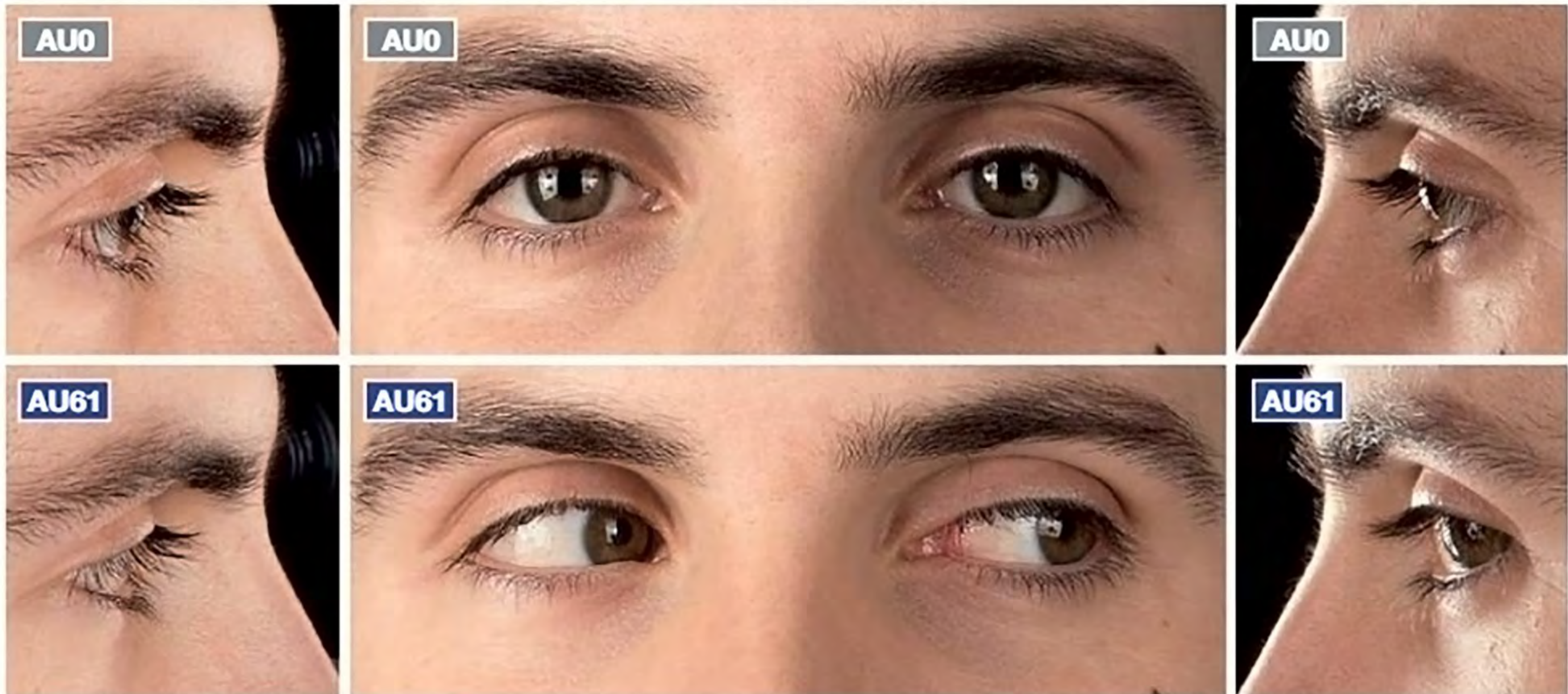

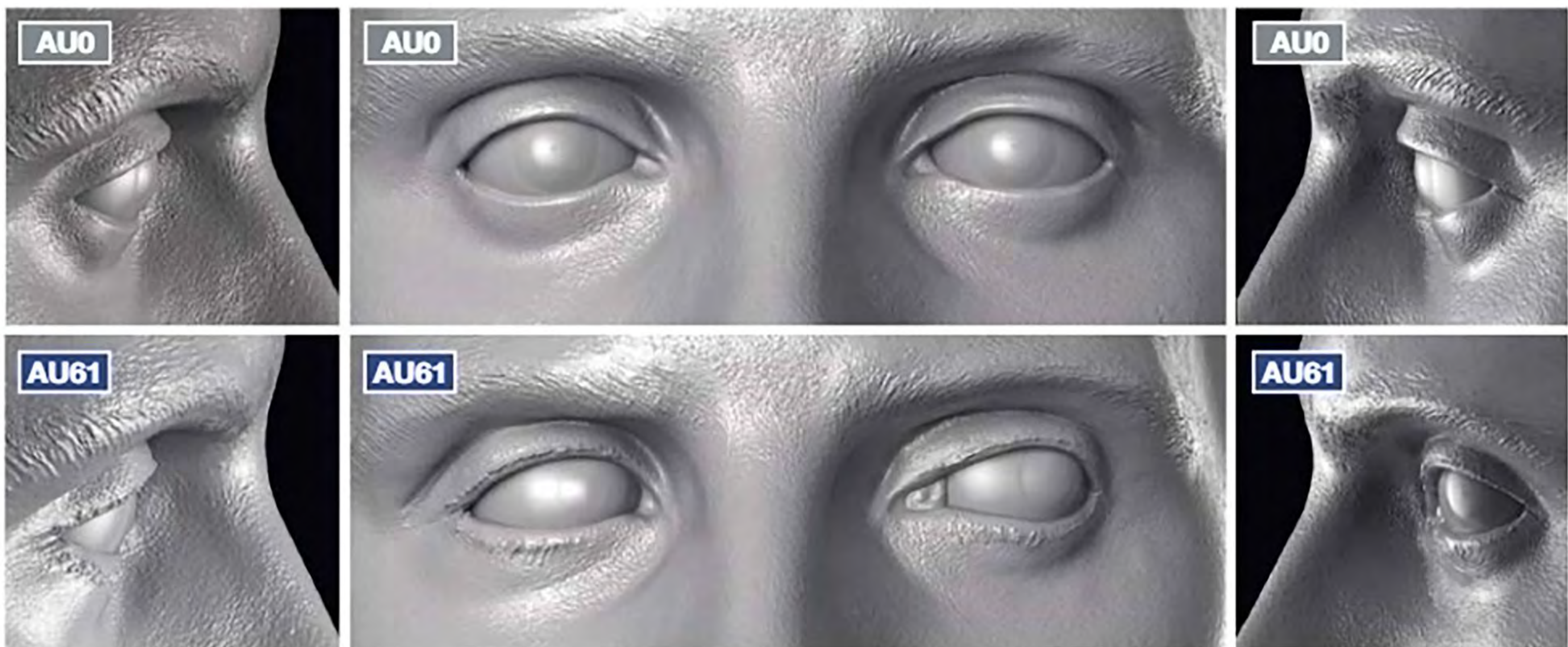

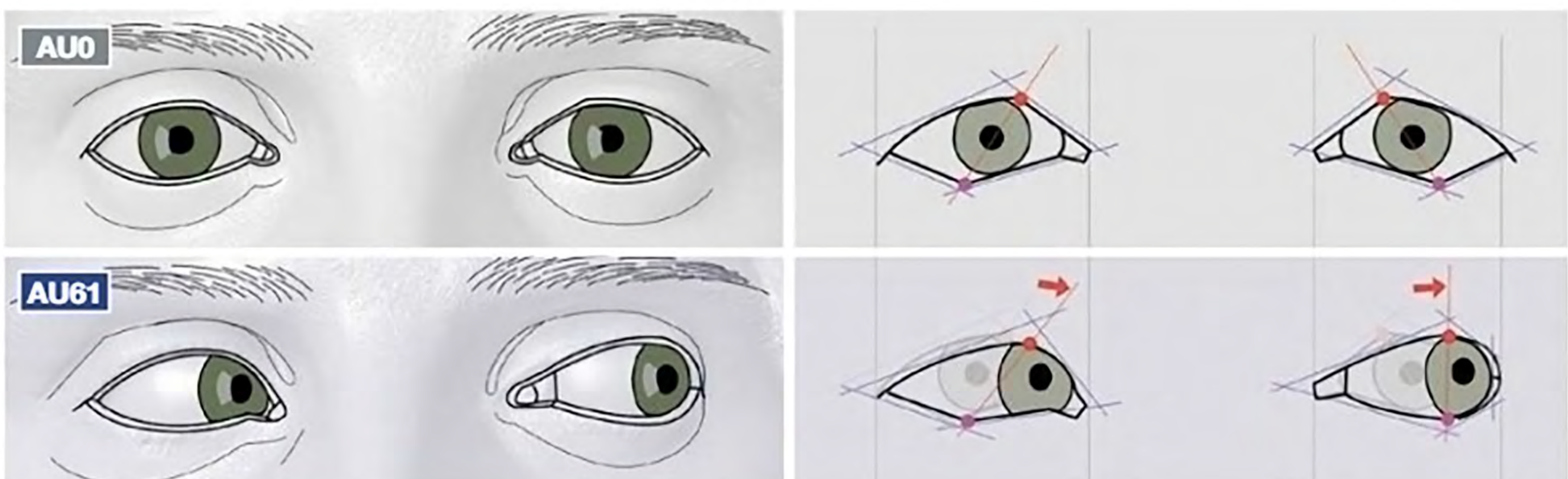

EXTRAOCULAR MUSCLES

ACTION UNIT 63 (Eyes Up): **SUPERIOR RECTUS**, **INFERIOR OBLIQUE** MUSCLES

ELEVATION IS AN UPWARD ROTATION OF THE EYE, CAUSED BY THE CONTRACTION OF THE **SUPERIOR RECTUS (SR)** AND **INFERIOR OBLIQUE (IO)** MUSCLES, WITH AN EQUAL RELAXATION OF THE **INFERIOR RECTUS (IR)** AND **SUPERIOR OBLIQUE (SO)** MUSCLES.



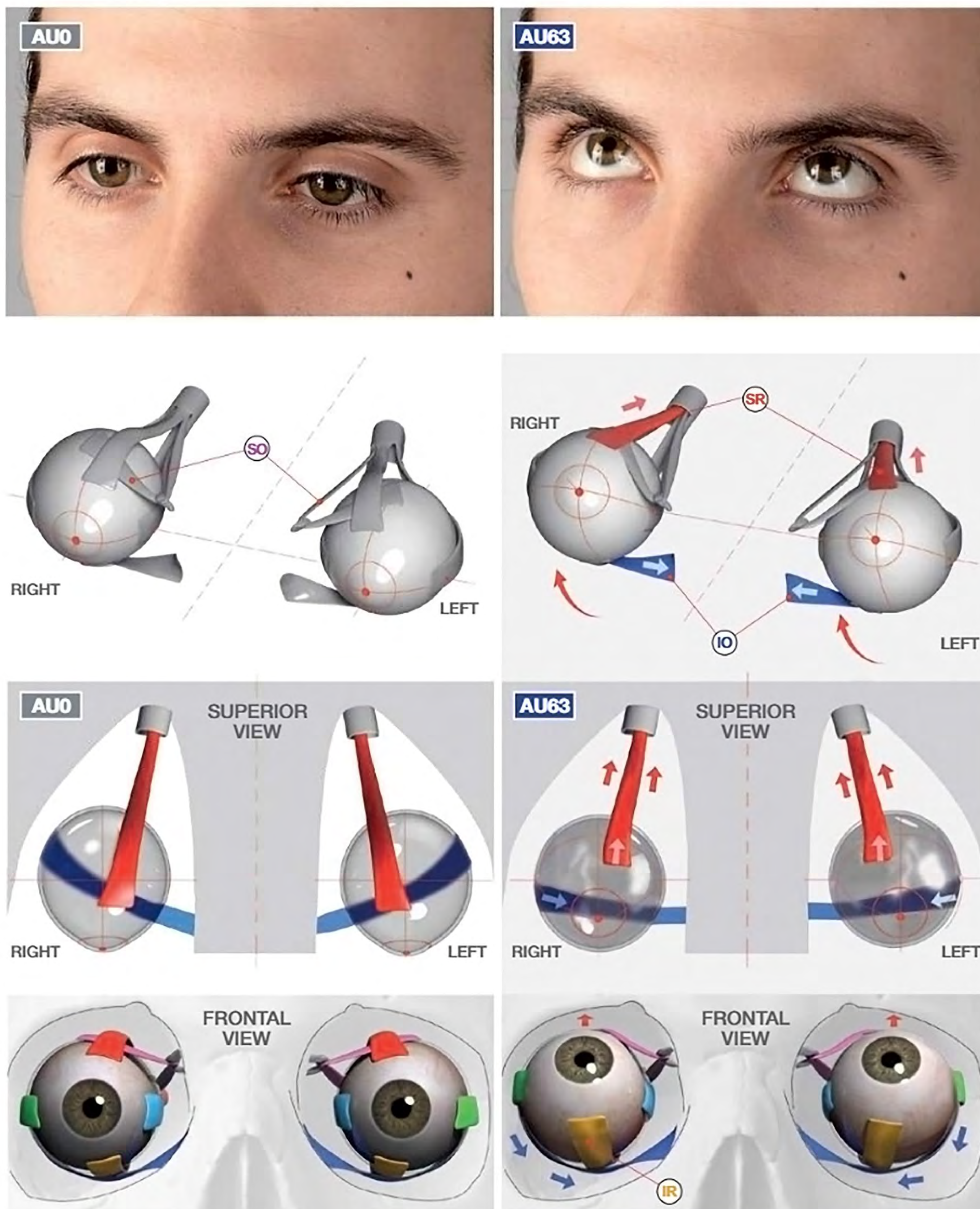

EXTRAOCULAR MUSCLES

ACTION UNIT **63** (Eyes Up): **SUPERIOR RECTUS**, **INFERIOR OBLIQUE** MUSCLES



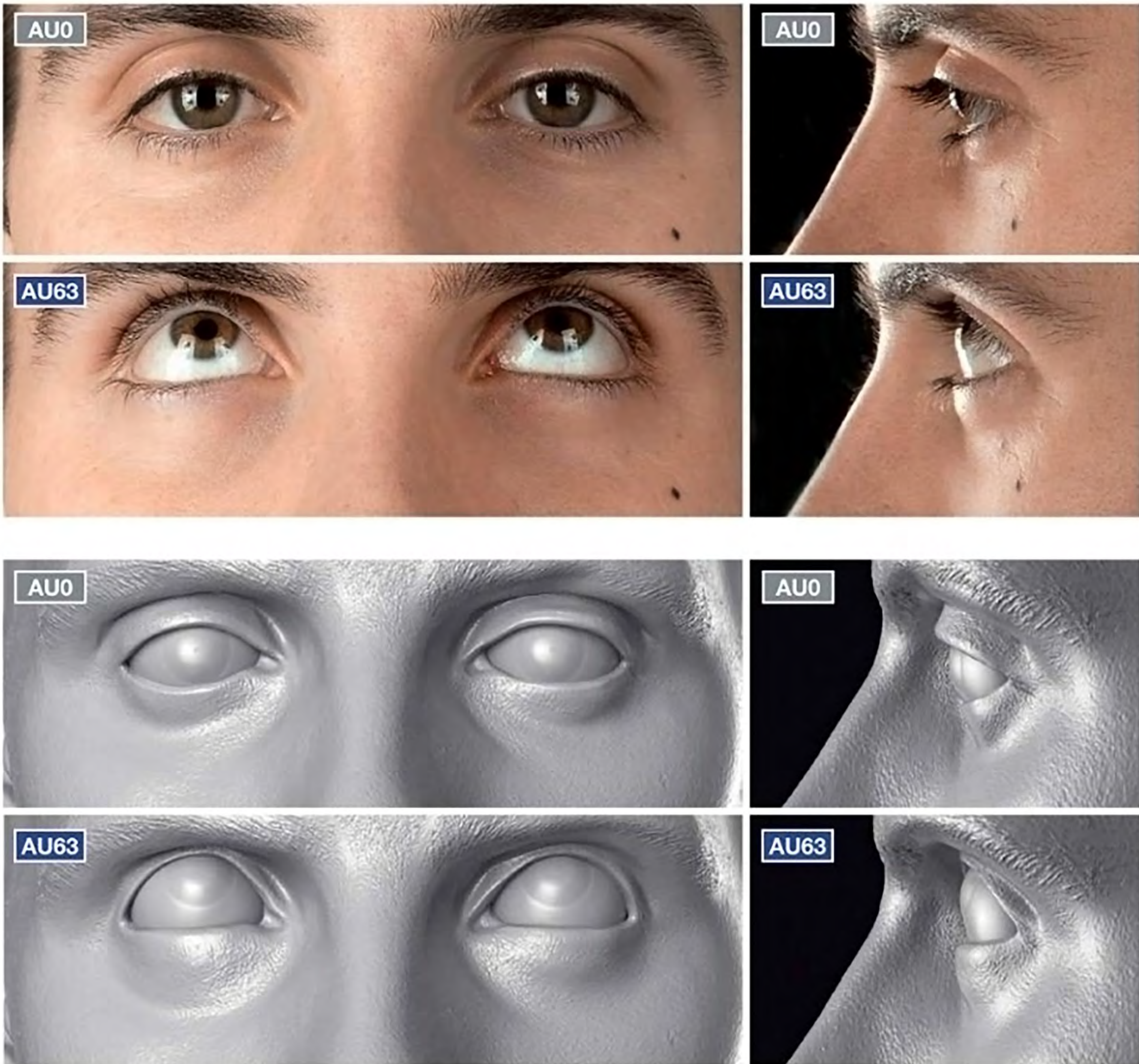

WHEN THE EYEBALL ELEVATES, THE **INFERIOR RECTUS (IR)** AND **INFERIOR OBLIQUE (IO)** MUSCLES MOVE FORWARD ALONG WITH THE EYEBALL AND ASSOCIATED **ORBITAL FAT (OF)**, RESULTING IN A FULLNESS UNDER THE EYE.

IT IS ALSO IMPORTANT TO REMEMBER THAT THE ELEVATION OF THE EYE SIMULTANEOUSLY CAUSES ELEVATION OF THE **UPPER EYELID**.



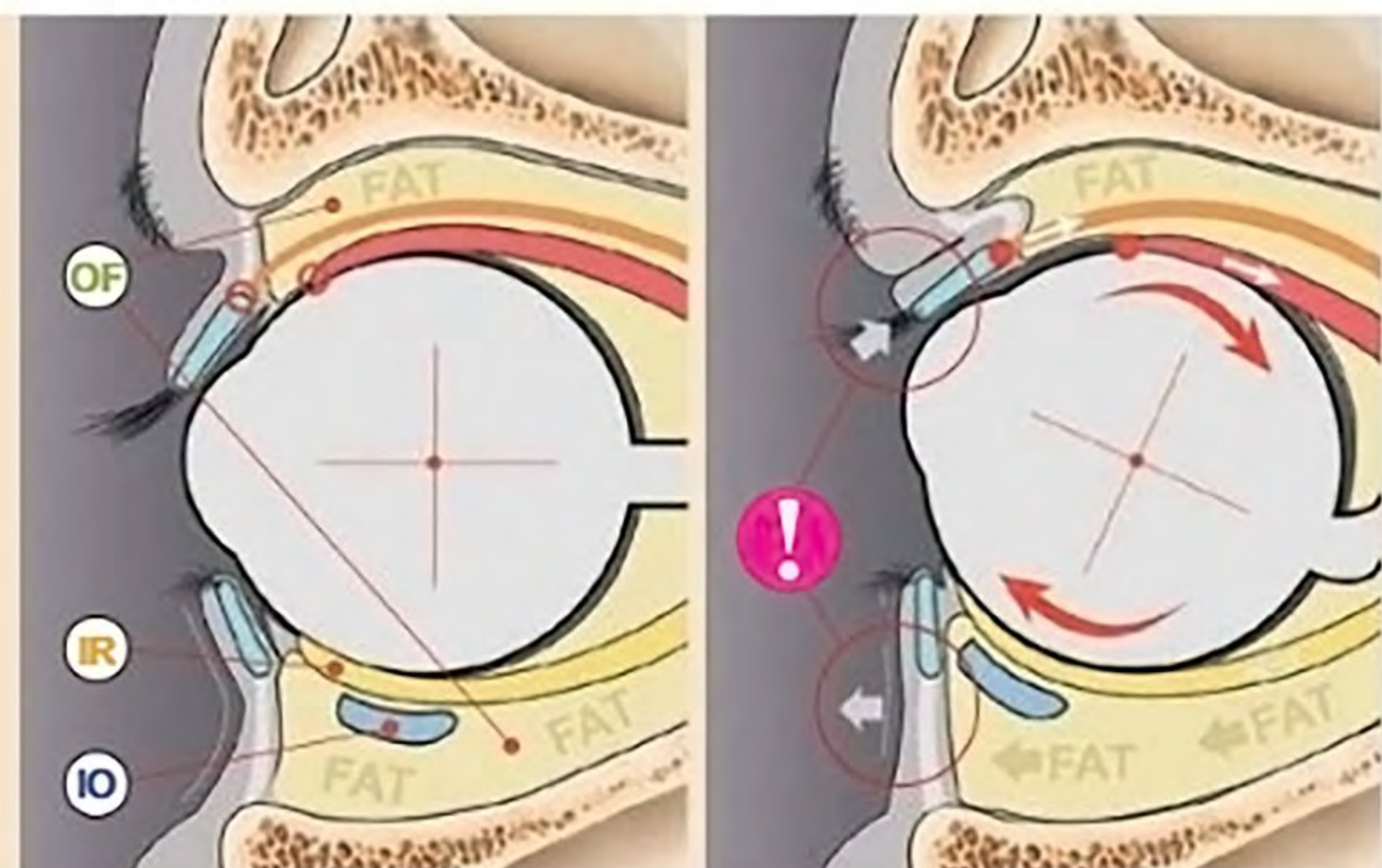

EXTRAOCULAR MUSCLES

ACTION UNIT 64 (Eyes Down): **INFERIOR RECTUS**, **SUPERIOR OBLIQUE** MUSCLES

DEPRESSION IS A VERTICAL MOVEMENT DOWNWARD, CAUSED BY THE CONTRACTION OF THE **INFERIOR RECTUS (IR)** AND **SUPERIOR OBLIQUE (SO)** MUSCLES, WITH AN EQUAL RELAXATION OF THE **SUPERIOR RECTUS (SR)** AND **INFERIOR OBLIQUE (IO)** MUSCLES.



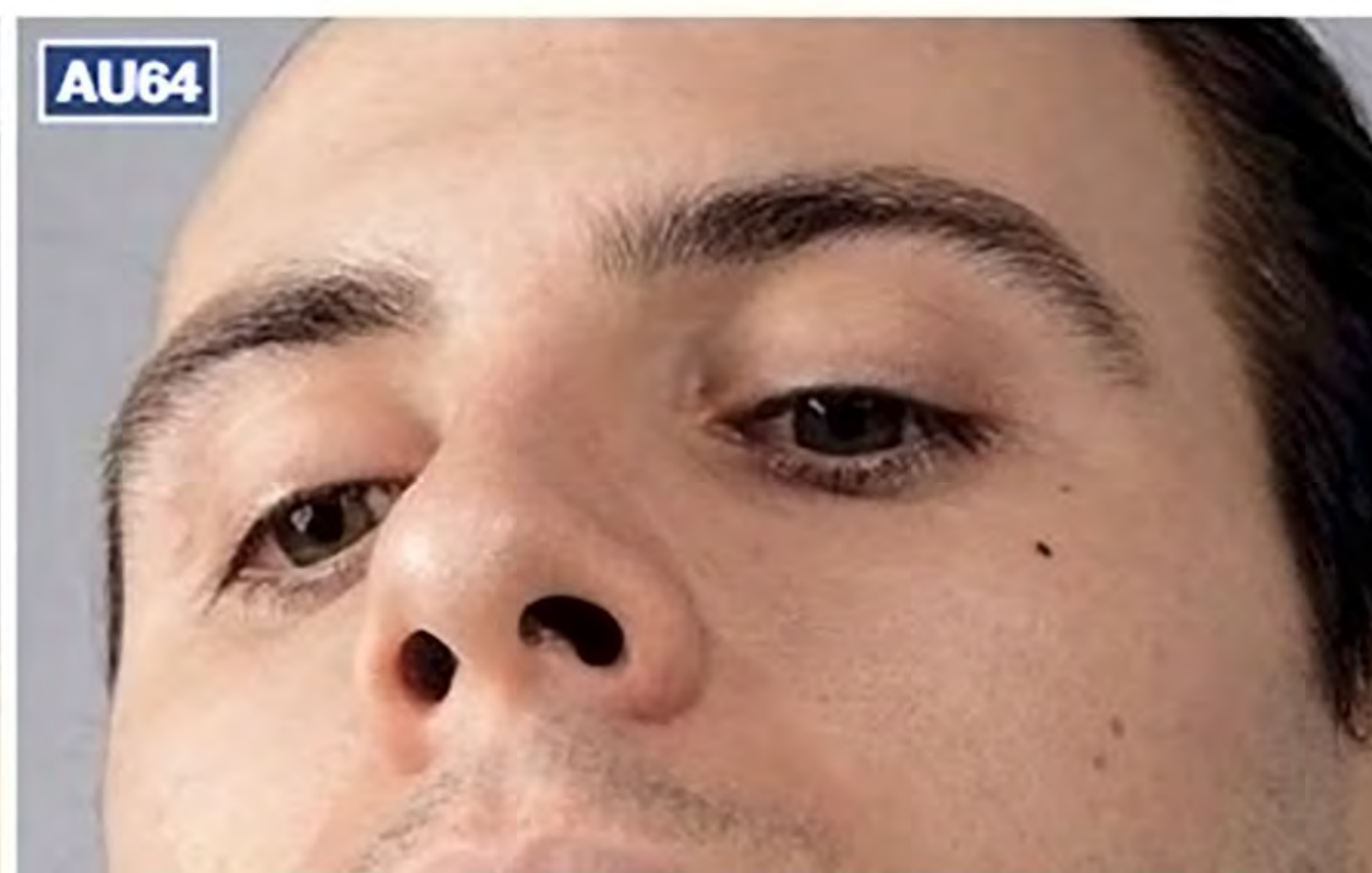

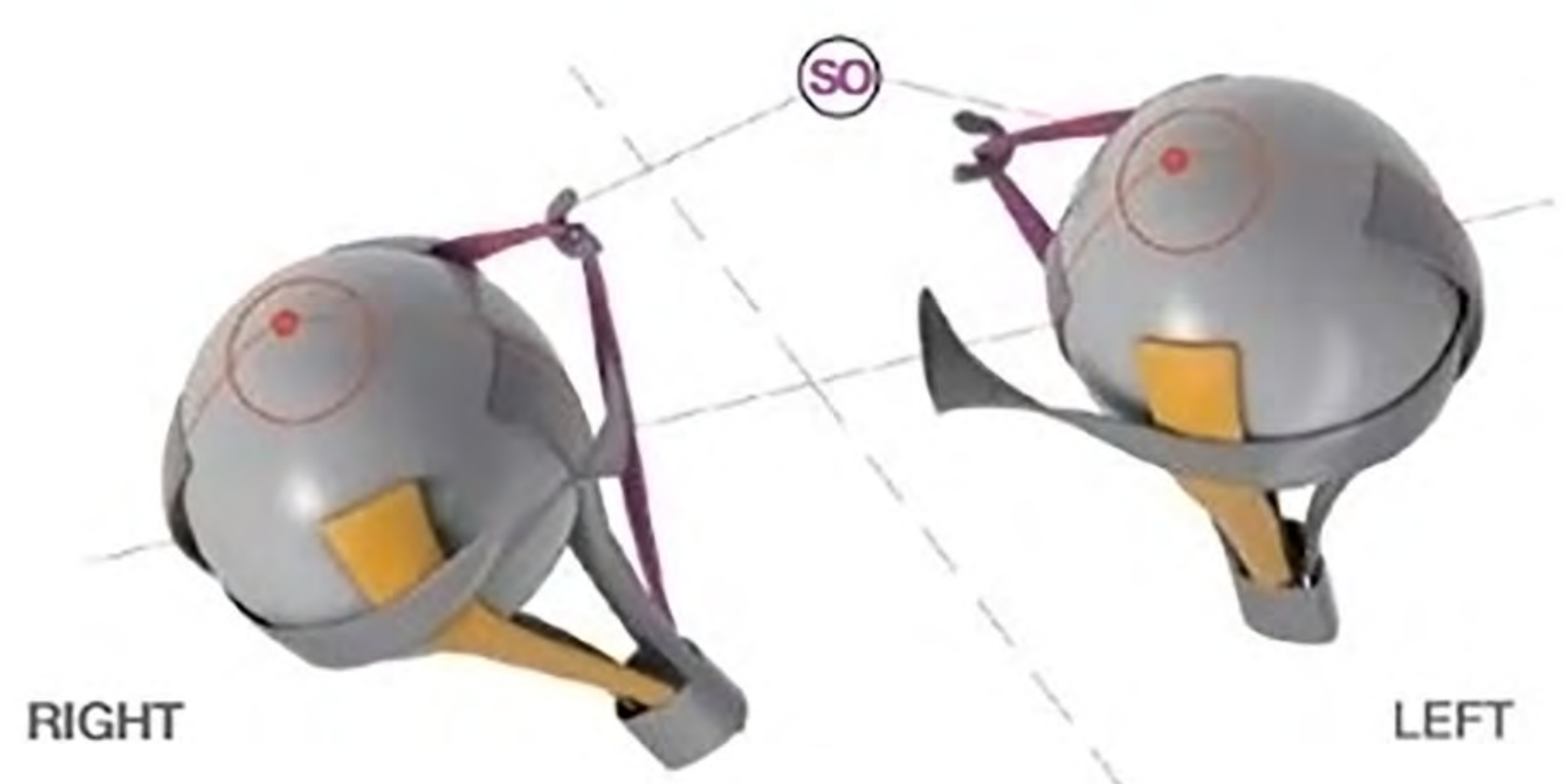

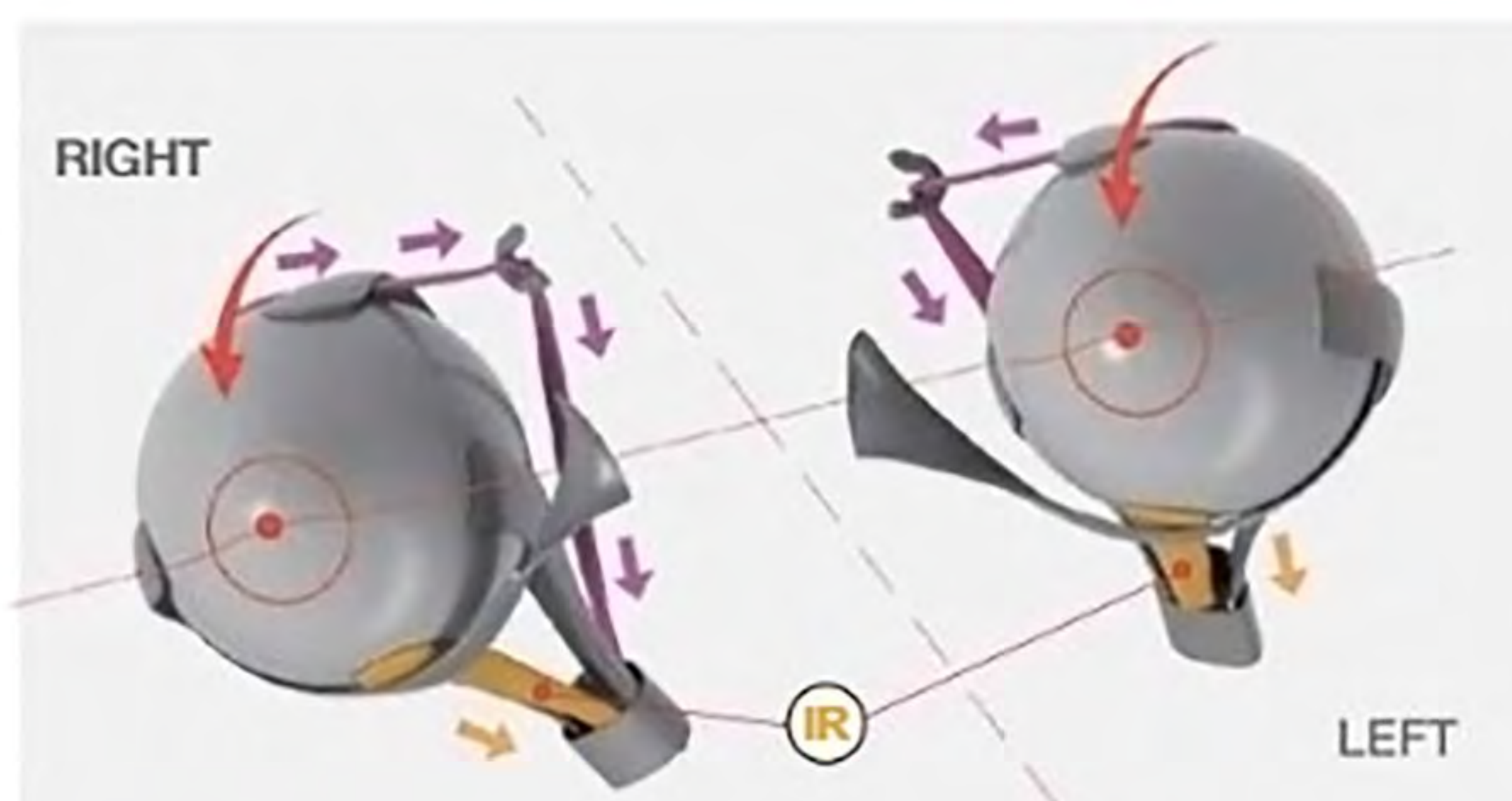

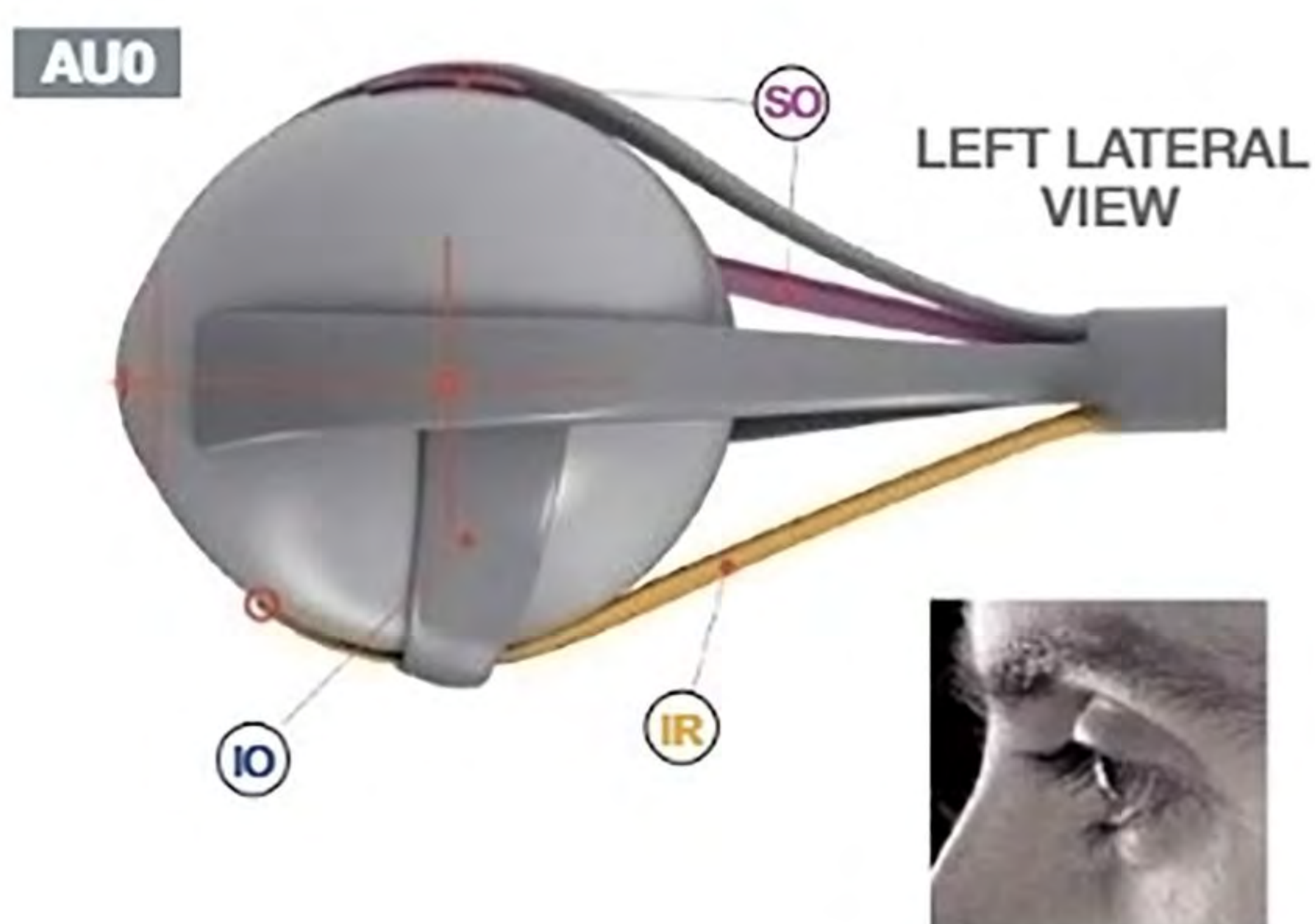

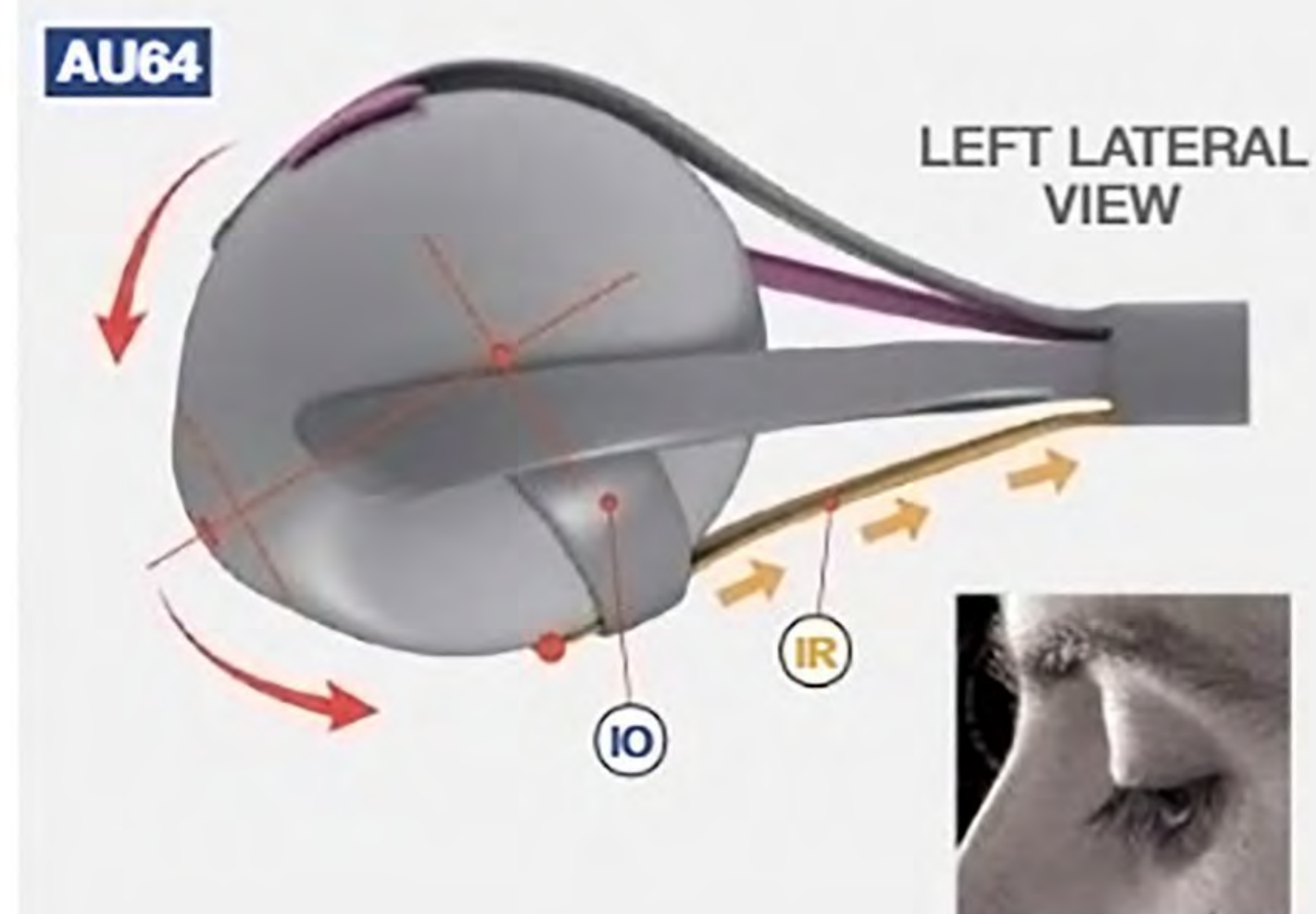

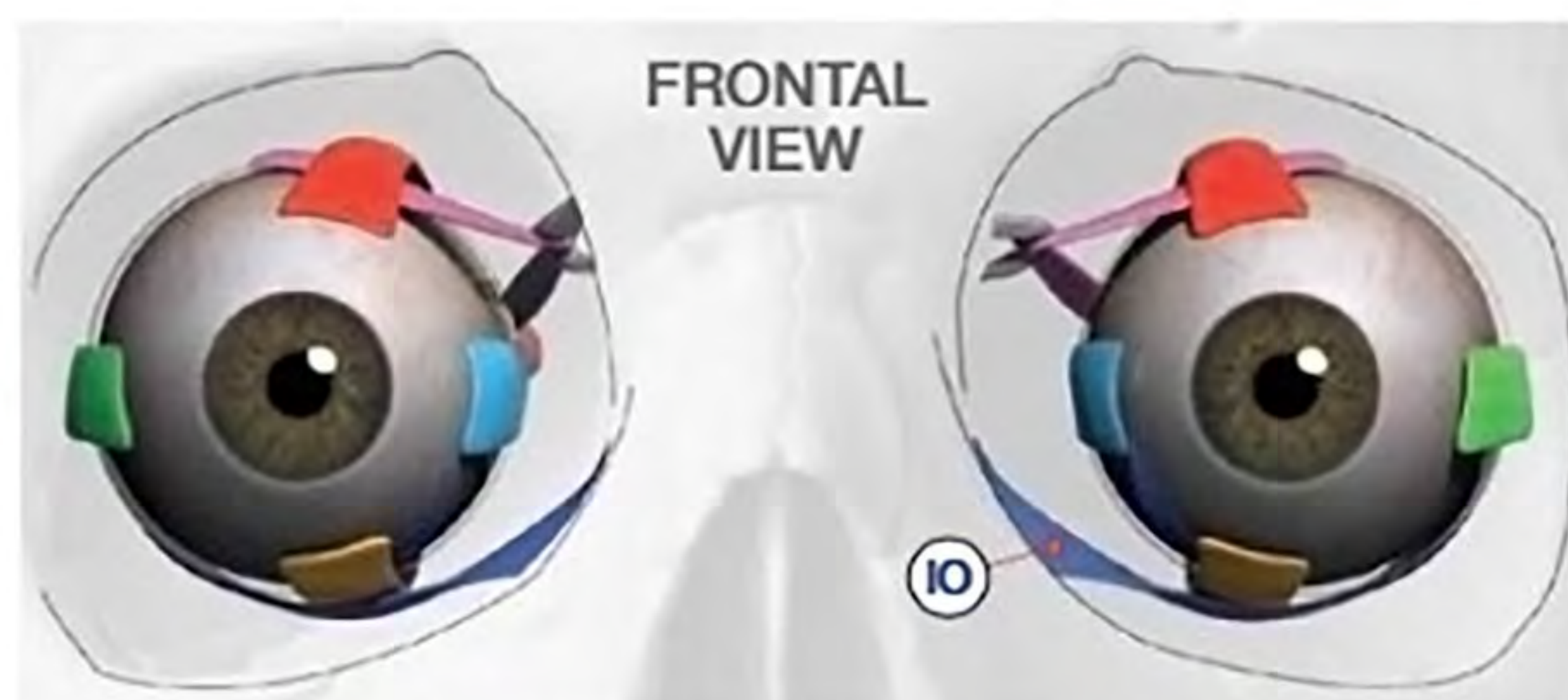

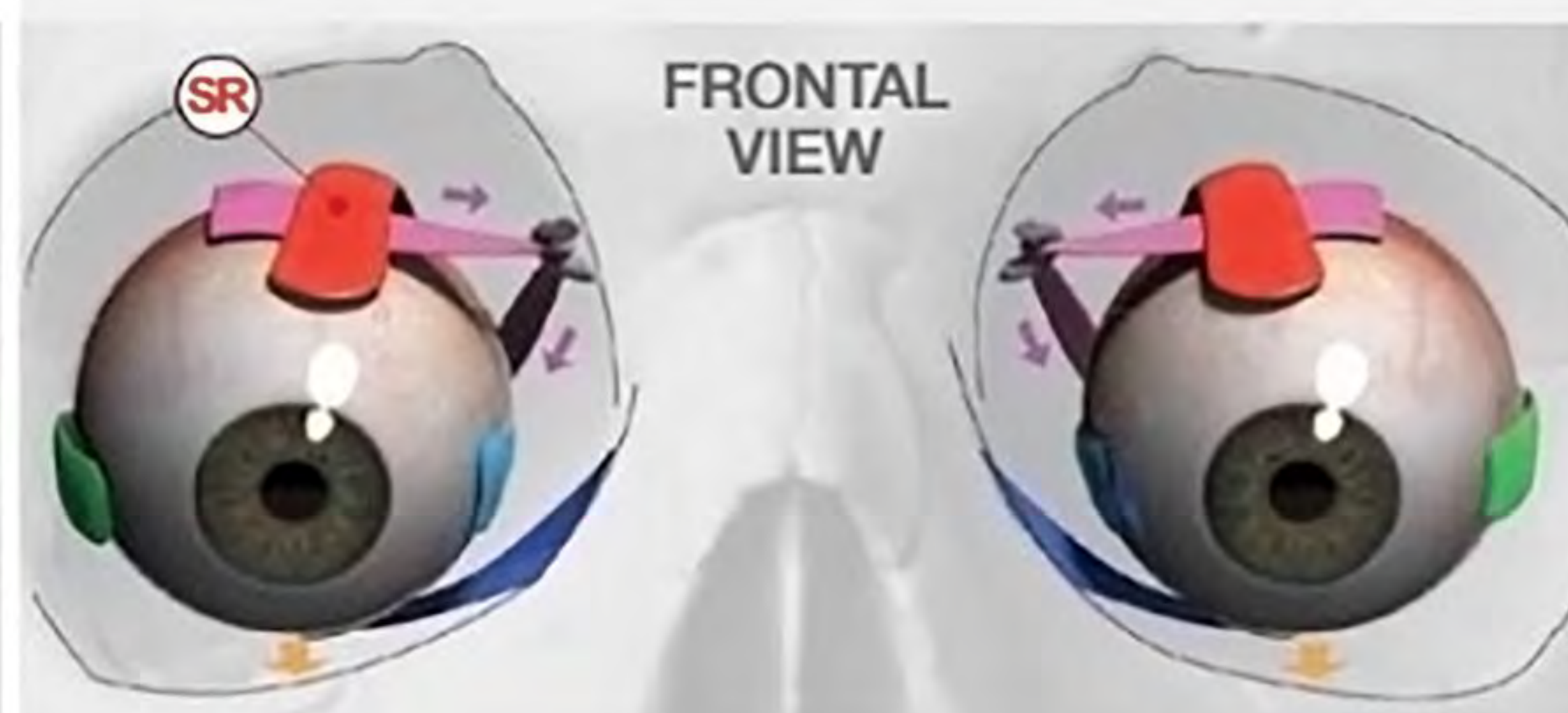

EXTRAOCULAR MUSCLES

ACTION UNIT **64** (Eyes Down): **INFERIOR RECTUS**, **SUPERIOR OBLIQUE** MUSCLES



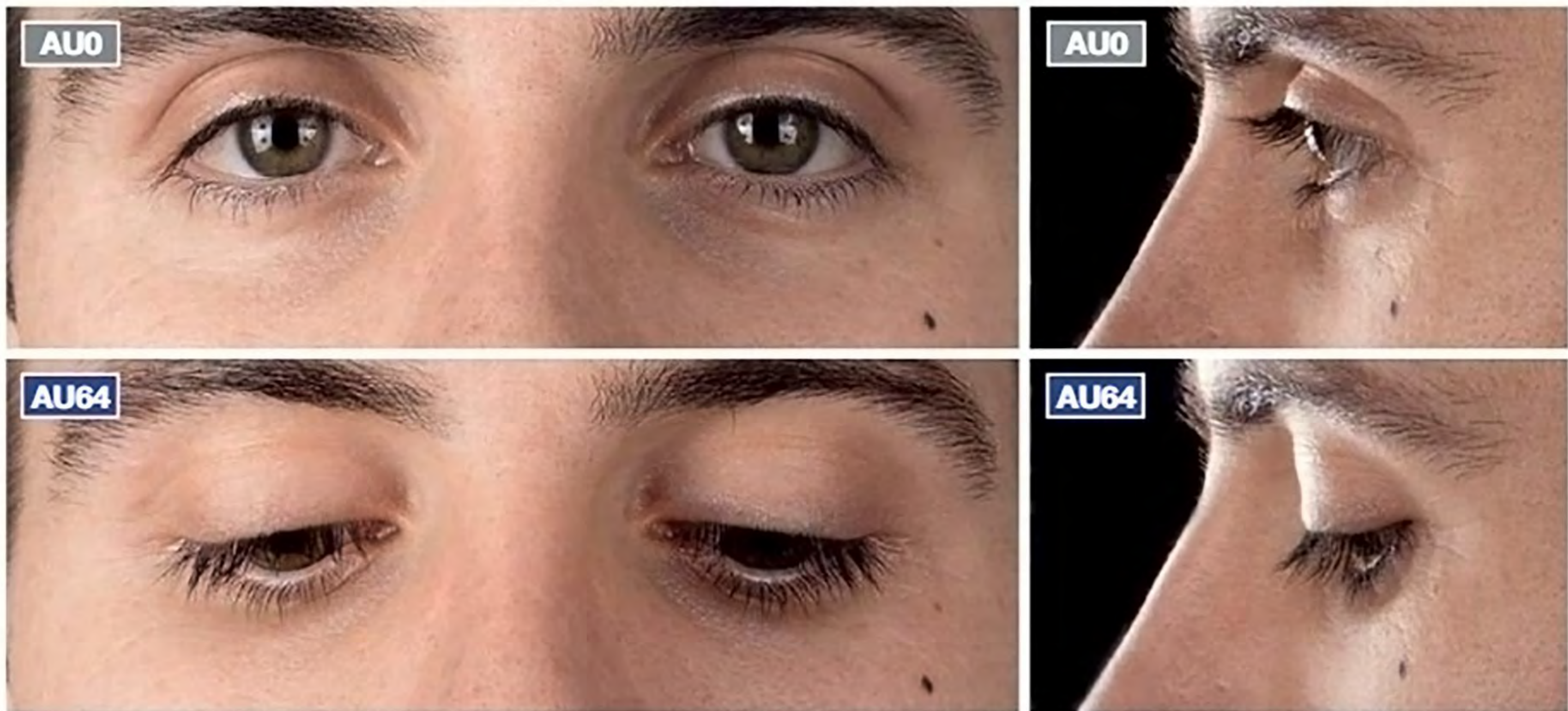

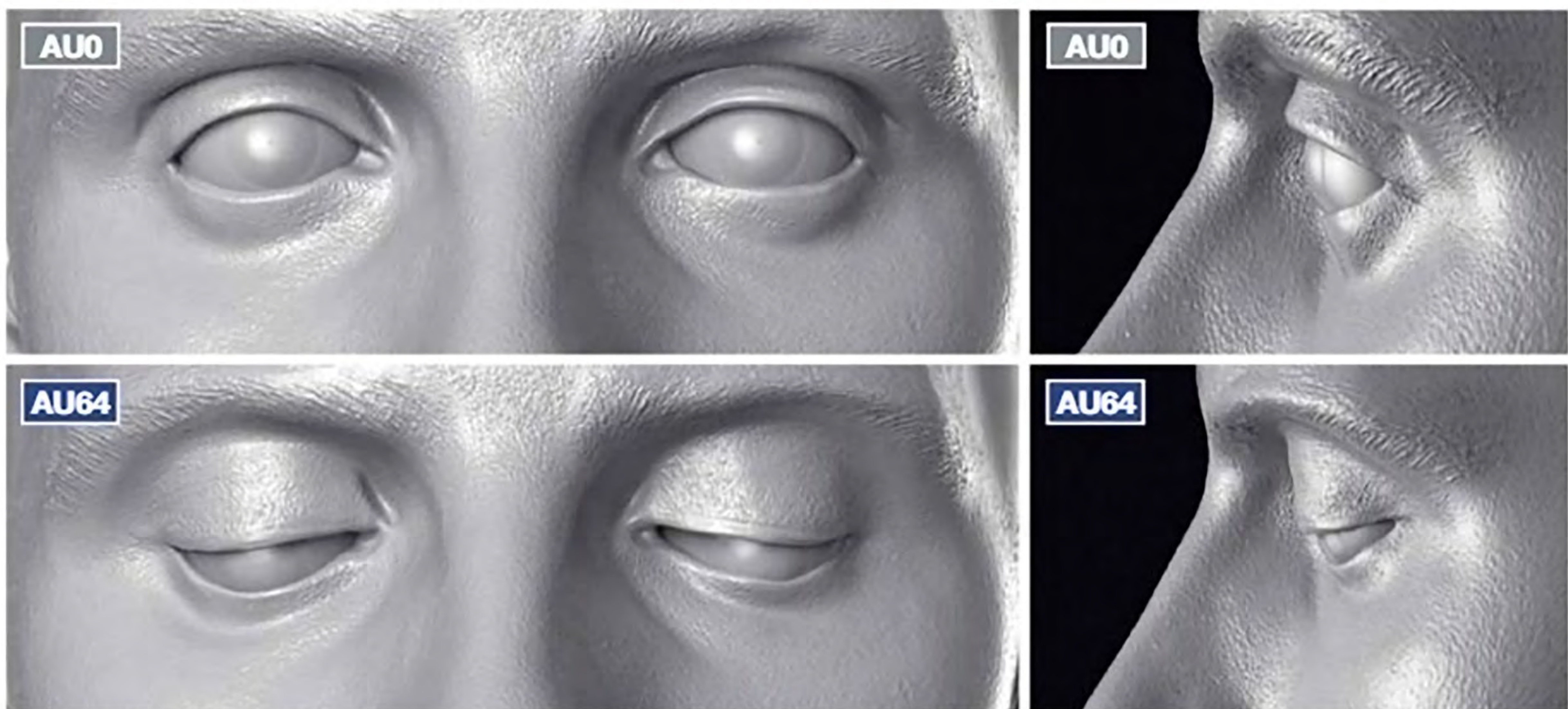

COMBINED MUSCLE ACTIONS OF THE ORBITAL REGION

ACTION UNIT **64** (Eyes Down) **AND** COMBINATION **AU64+2**

AU64 WITH ADDITIONAL **AU2**, INVOLVES THE EXTRAOCULAR MUSCLES (**INFERIOR RECTUS**, **SUPERIOR OBLIQUE**) AND RELAXATION OF THE **LEVATOR PALPEBRAE SUPERIORIS (L)** AND CONTRACTION OF THE **ORBICULARIS OCULI PALPEBRAL PART (pp)**. **AU64 + AU2** ALSO INVOLVES CONTRACTION OF THE LATERAL FIBERS OF THE **FRONTALIS (F)** THAT RAISES THE OUTER CORNERS OF **THE BROW (1)** AND MAKES THE **ORBITAL RIM (2)** MORE VISIBLE.



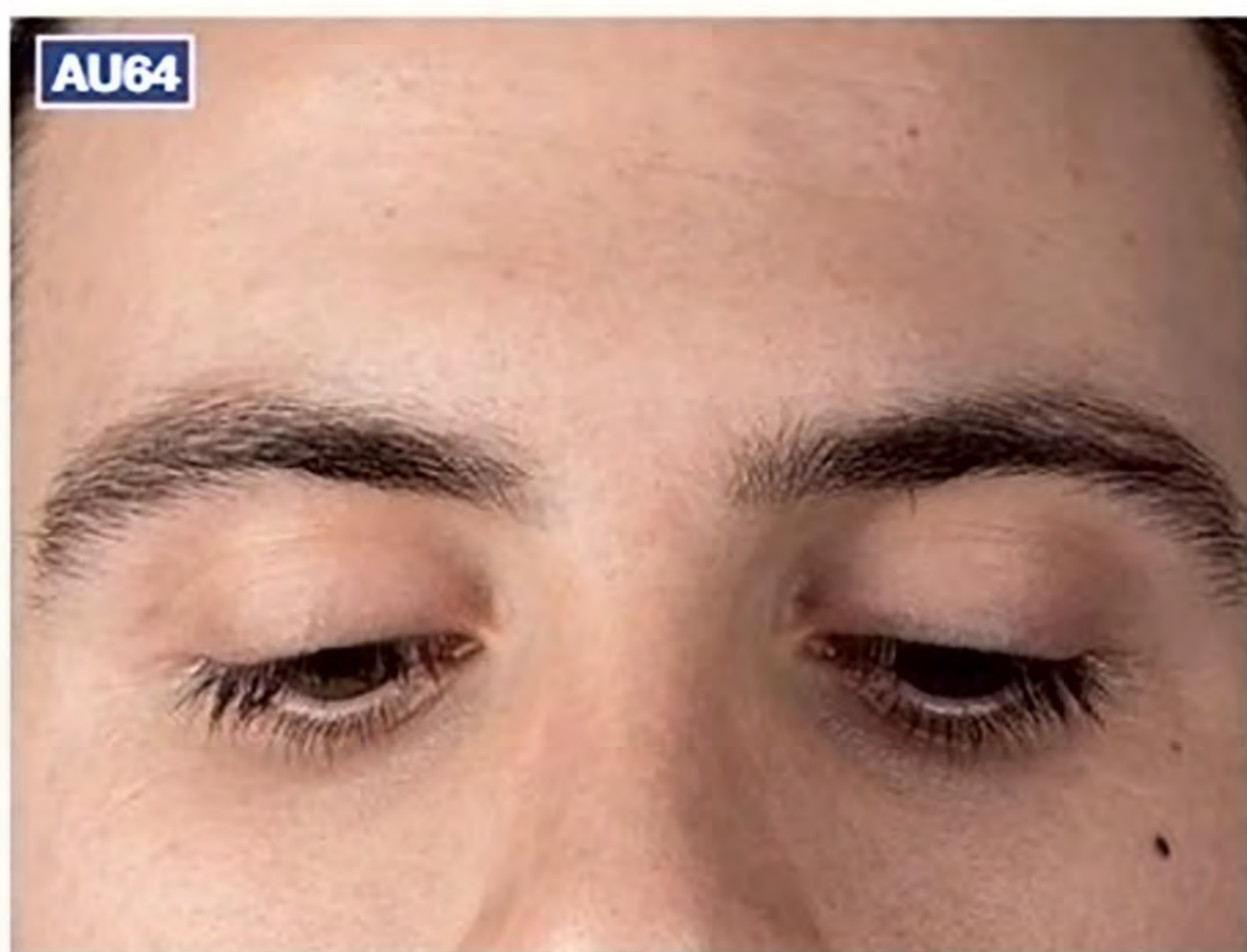

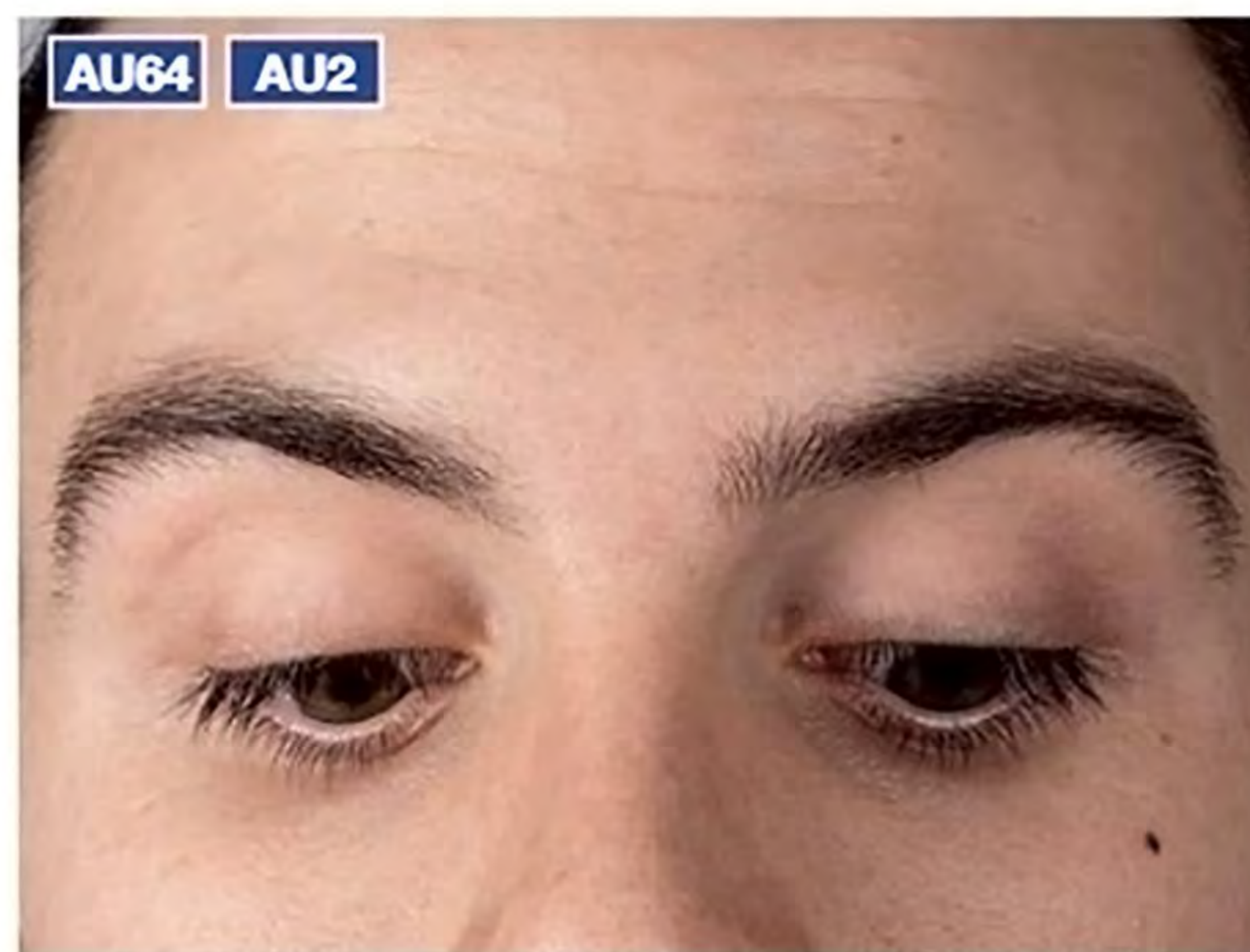

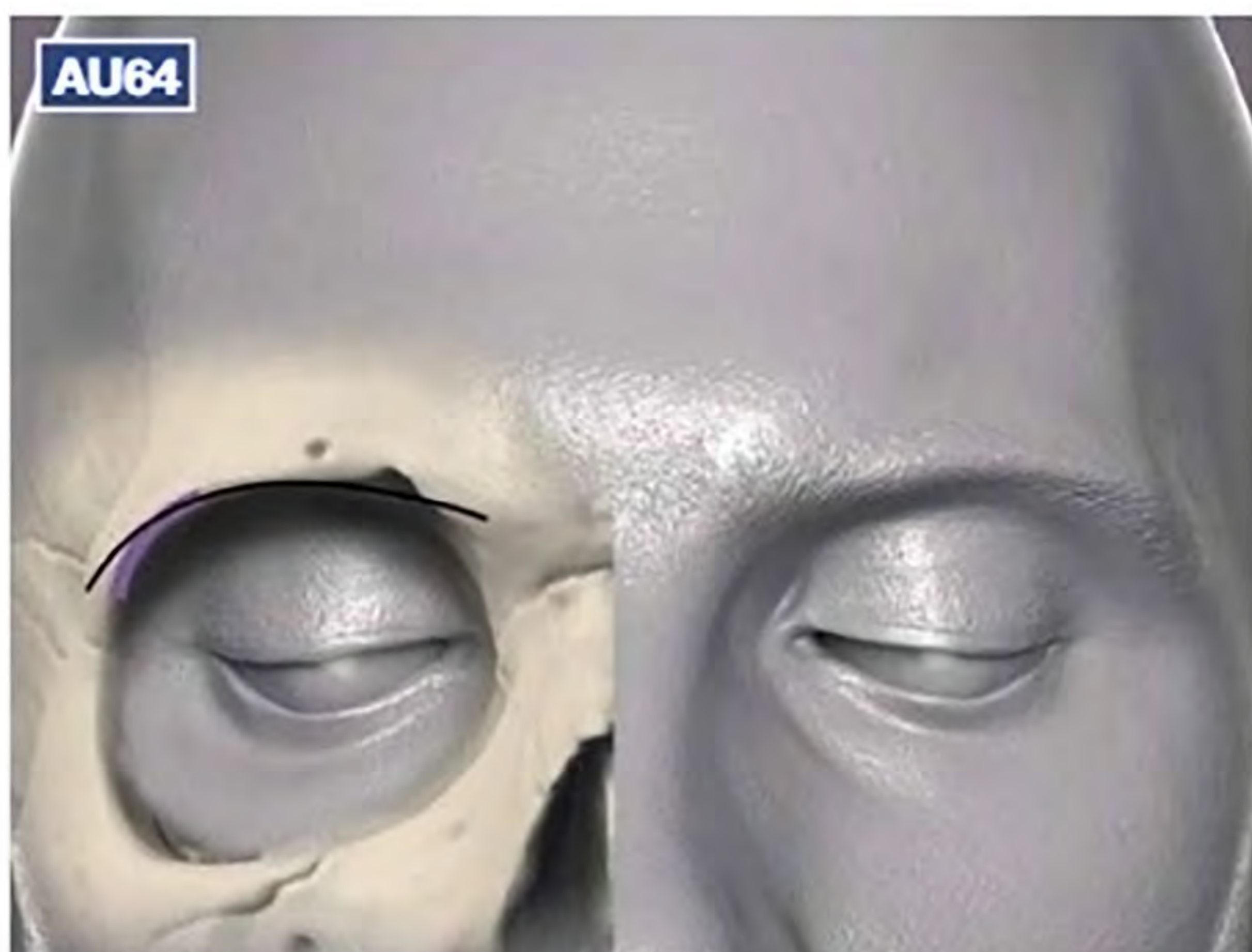

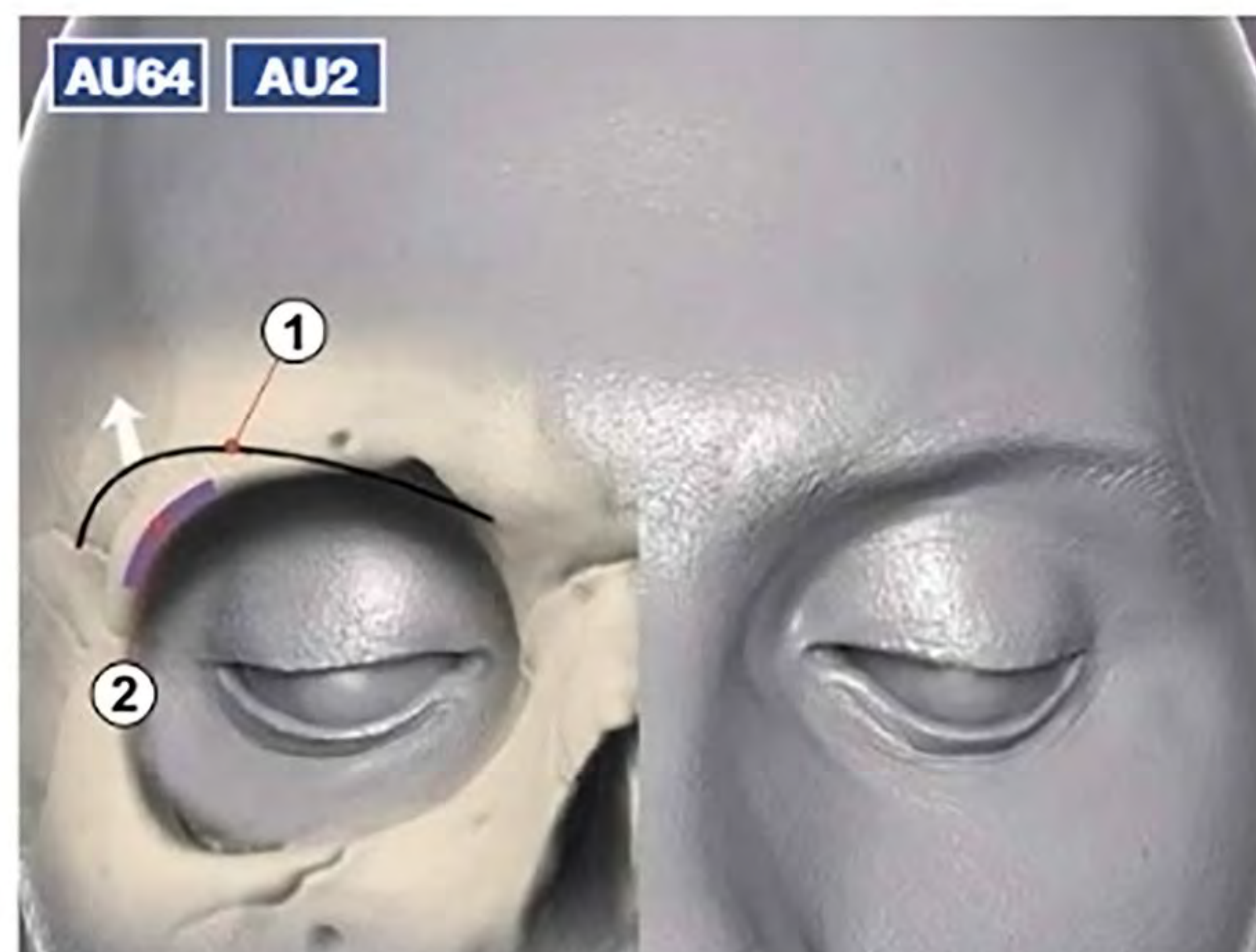

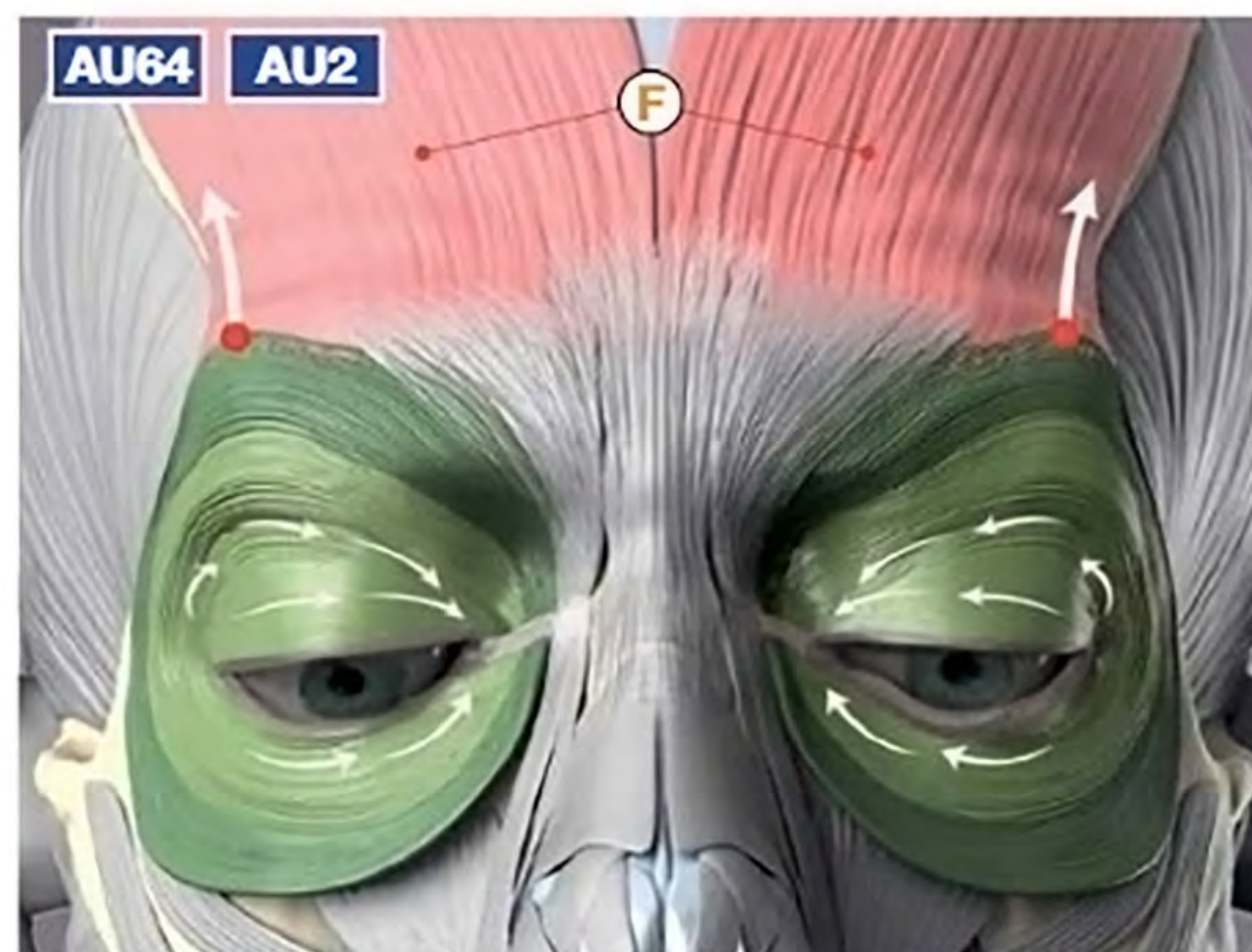

MUSCLES OF THE ORBITAL REGION

ACTION UNIT **43** (Eyes Closed): **LEVATOR PALPEBRAE SUPERIORIS**
ORBICULARIS OCULI (palpebral part) **MUSCLES**

CLOSURE OF THE EYES IS BROUGHT ABOUT BY THE CONTRACTION OF THE **ORBICULARIS OCULI** (palpebral part (PP)) IN BOTH EYELIDS AND RELAXATION OF THE **LEVATOR PALPEBRAE SUPERIORIS** (L) MUSCLES.



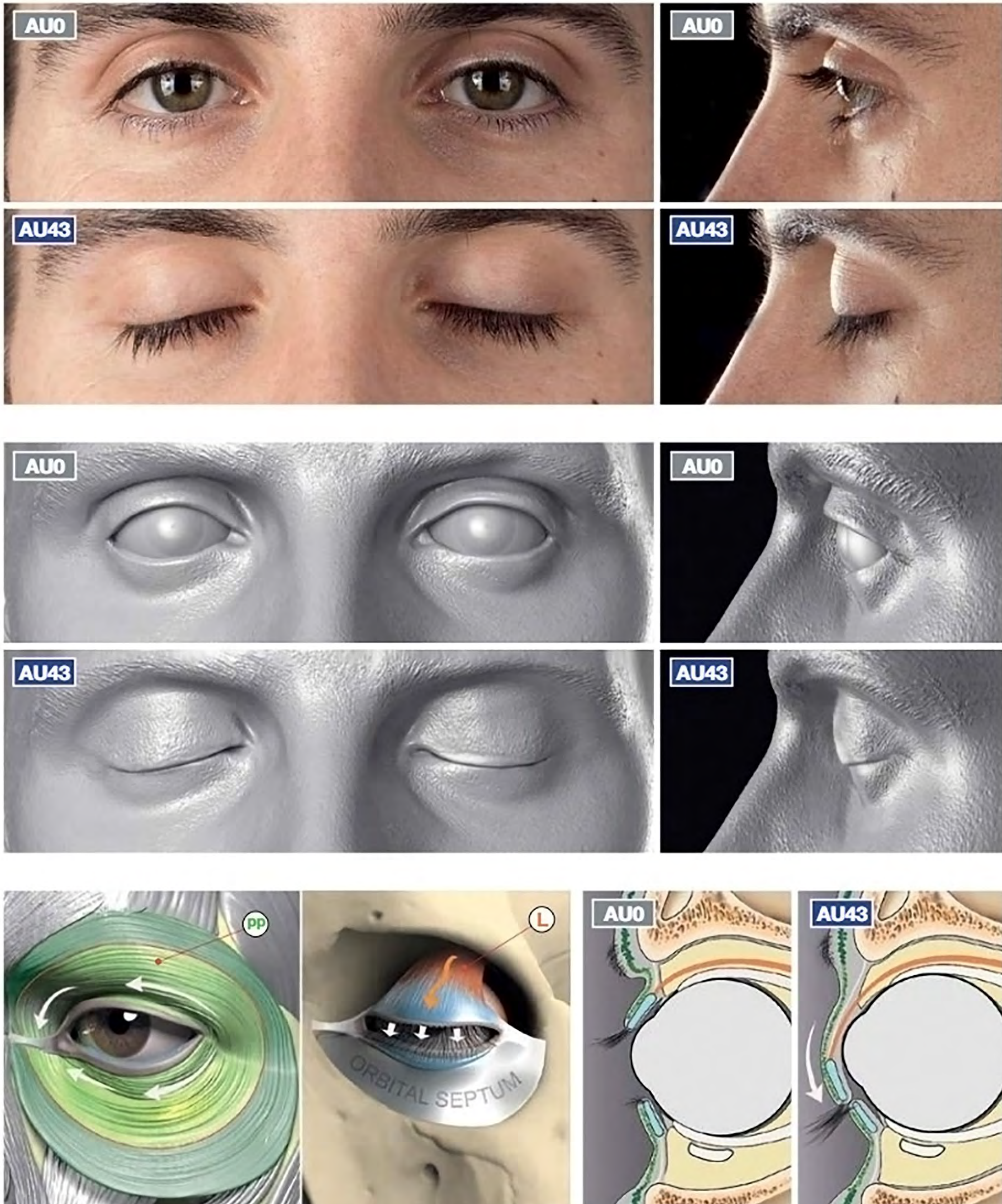

COMBINED EXTRAOCULAR MUSCLE MOVEMENTS

ACTION UNITS **64, 62** (Eyes turned down and to the right side):

INFERIOR RECTUS (right eye), **SUPERIOR OBLIQUE** (left eye)



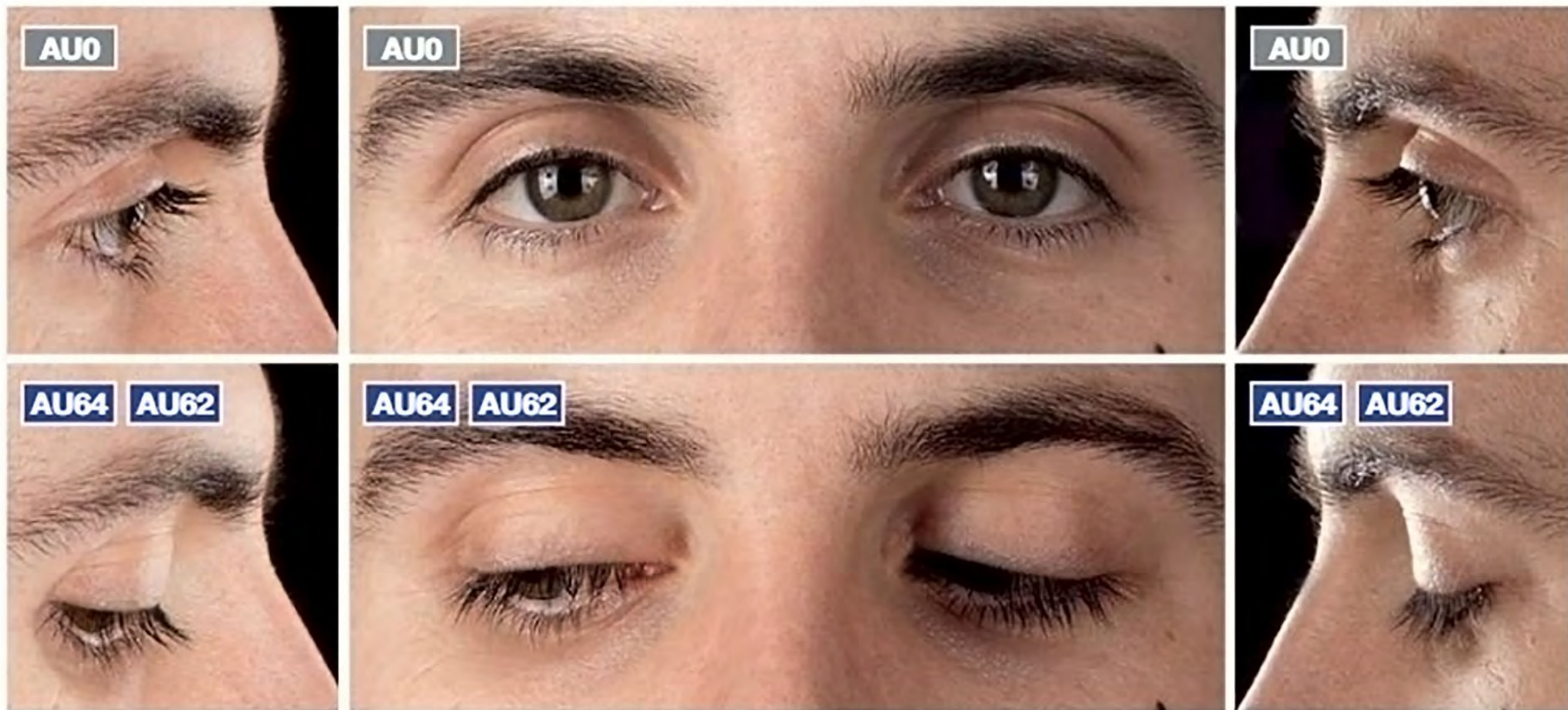

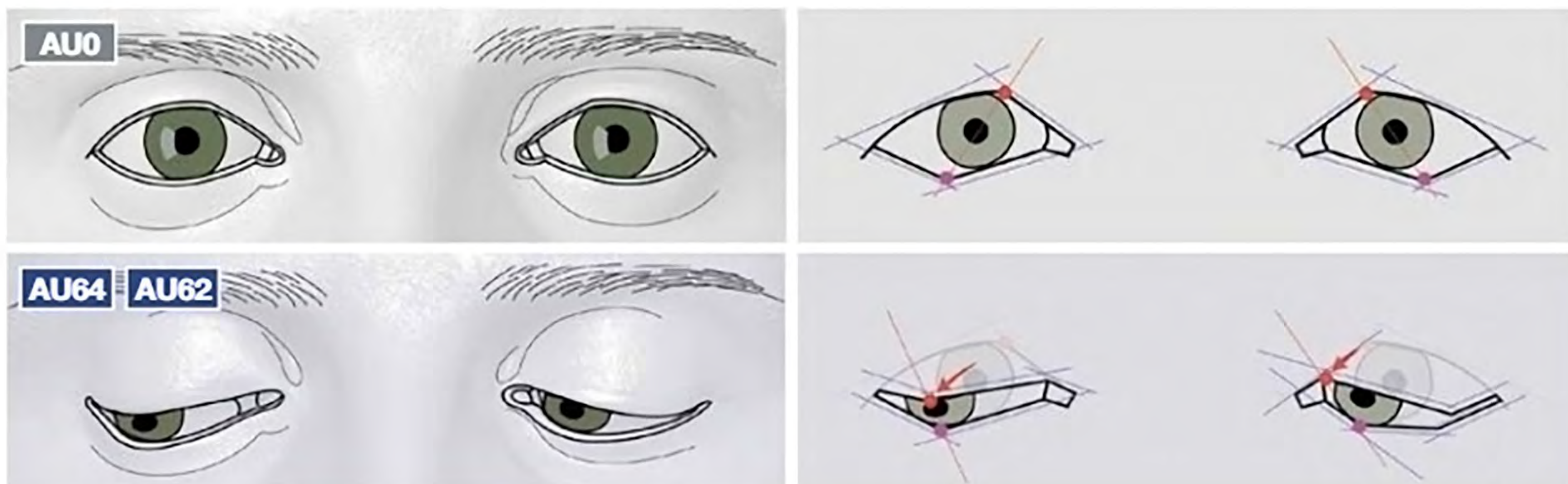

COMBINED EXTRAOCULAR MUSCLE MOVEMENTS

ACTION UNIT **M68** (Eyes turned upward to the right side):
SUPERIOR RECTUS (right eye), **INFERIOR OBLIQUE** (left eye)



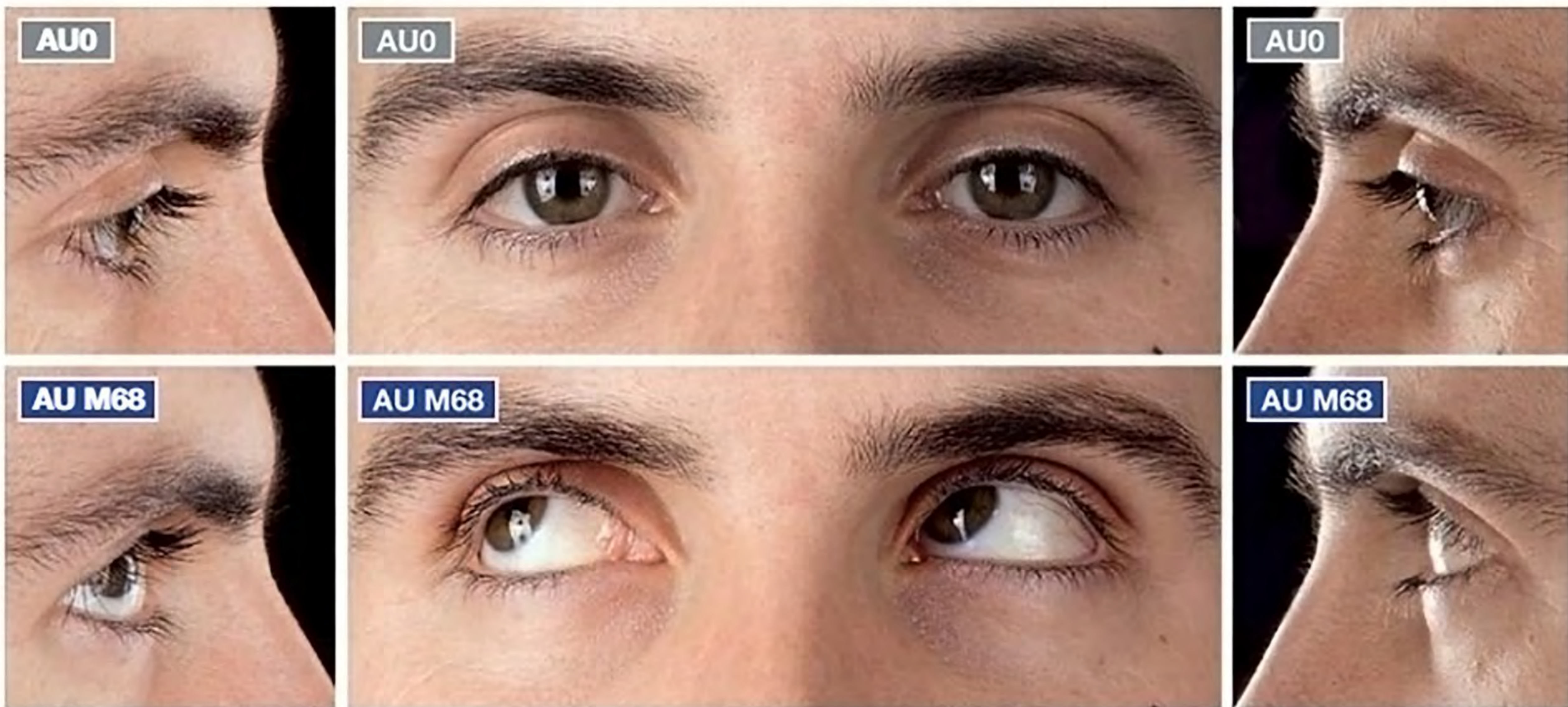

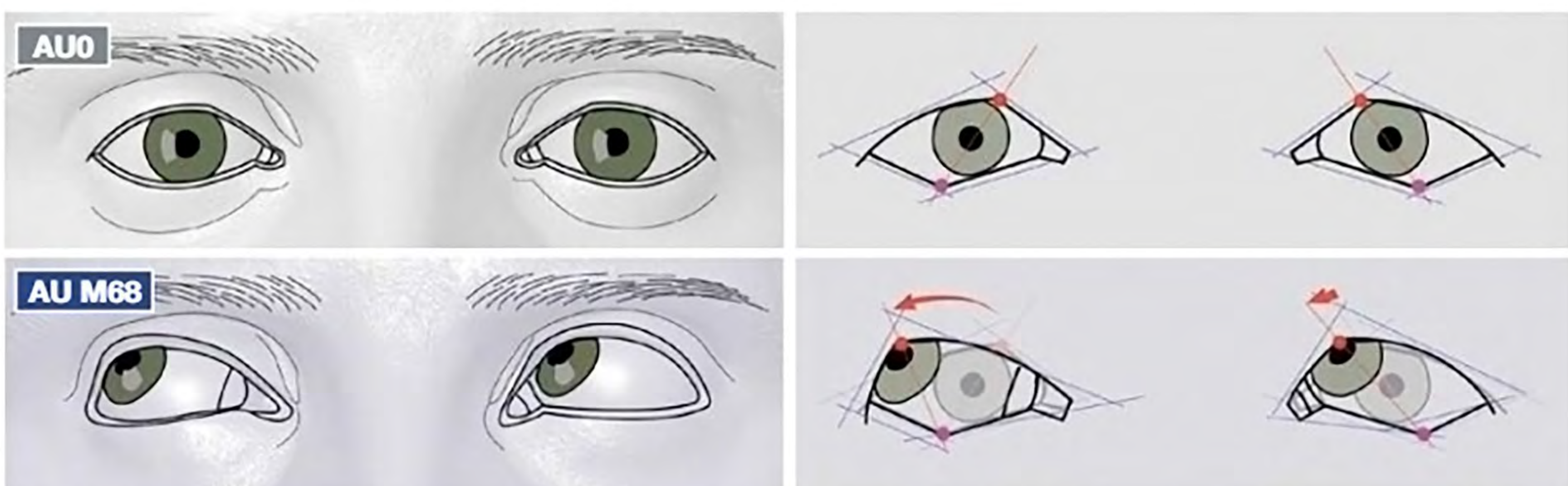

MUSCLES OF THE NASAL AND MIDFACIAL REGION

PROCERUS, **L.L.S.A.N***, **NASALIS** (transverse portion), **NASALIS** (alar portion), **DEPRESSOR SEPTI NASI**, **COMPRESSOR NARIUM MINOR**, **DILATOR NARIS ANTERIOR**

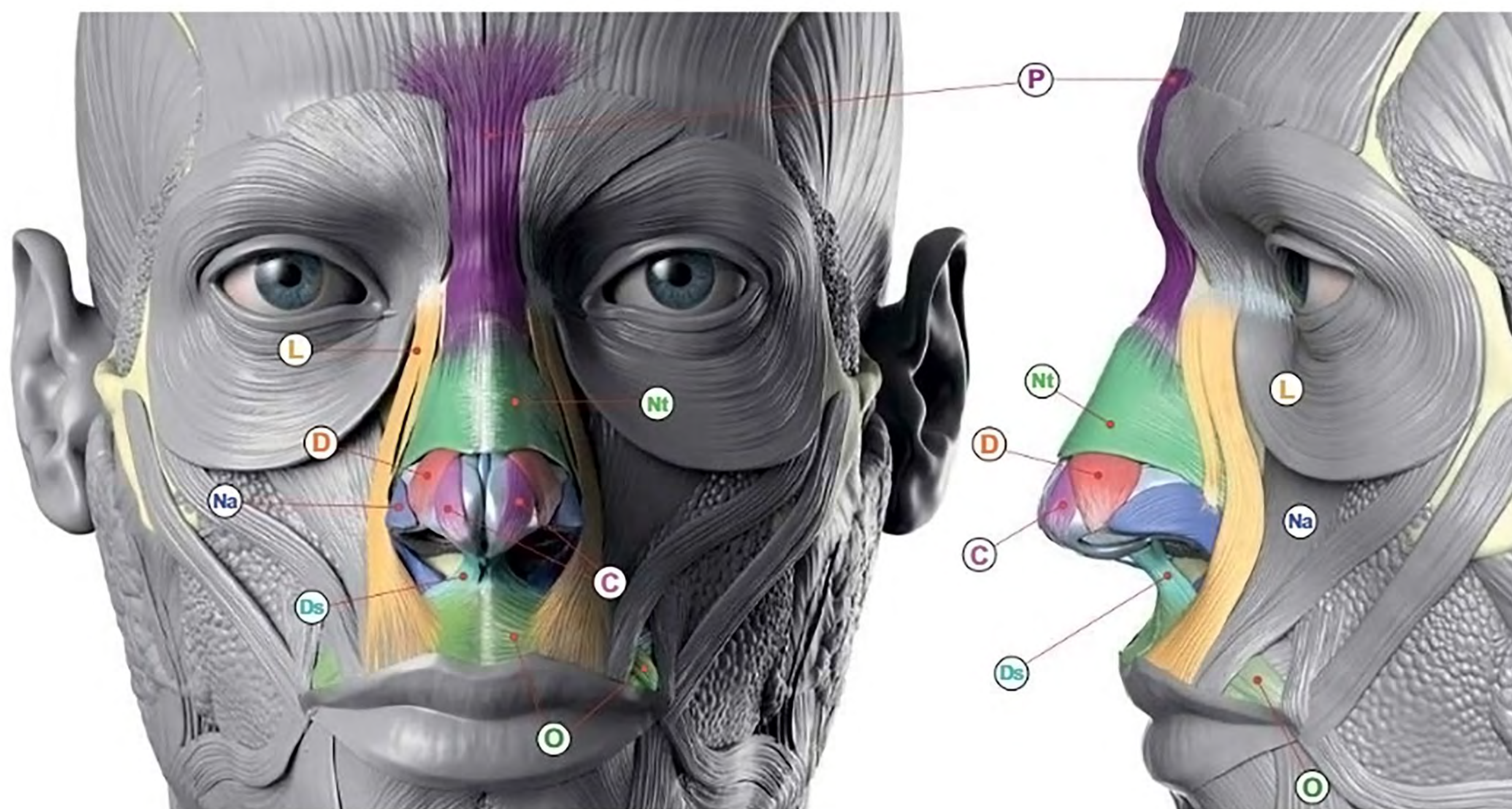

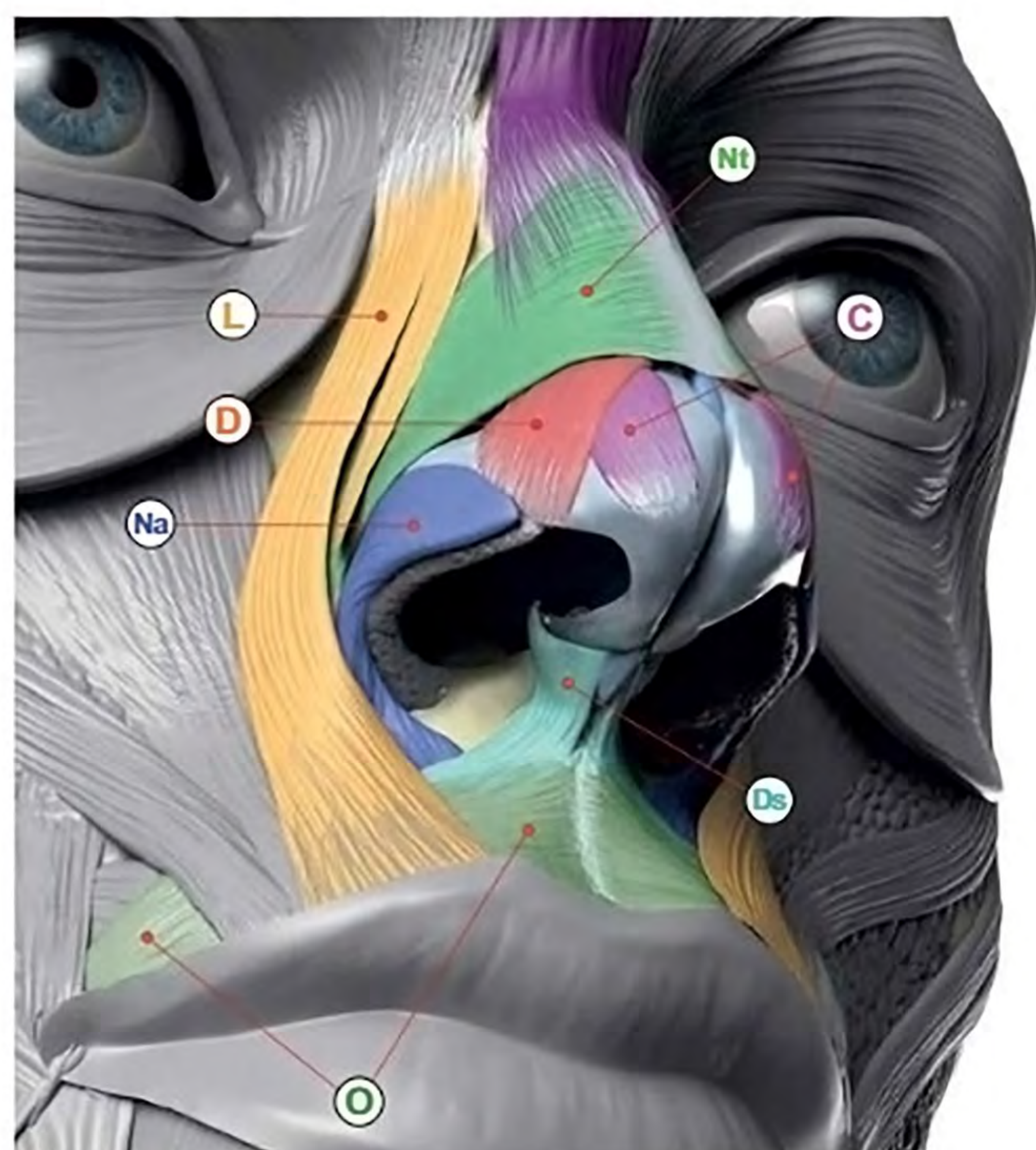

- | | |
|----|-------------------------------------|
| P | PROCERUS |
| L | L.L.S.A.N* |
| Nt | NASALIS (transverse portion) |
| Na | NASALIS (alar portion) |
| Ds | DEPRESSOR SEPTI NASI |
| C | COMPRESSOR NARIUM MINOR |
| D | DILATOR NARIS ANTERIOR |
| O | ORBICULARIS ORIS |
| 1 | UPPER LATERAL CARTILAGE |
| 2 | ALAR CARTILAGE |
| 3 | LOBULAR CONNECTIVE TISSUE |
| 4 | QUADRANGULAR CARTILAGE |

***L.L.S.A.N** – Levator labii superioris alaeque nasi muscle

MUSCLES OF THE NASAL AND MIDFACIAL REGION

ORIGINS OF MUSCLES **L.L.S.A.N***, **NASALIS** (transverse portion), **NASALIS** (alar portion), **DEPRESSOR SEPTI NASI**, **COMPRESSOR NARIUM MINOR**, **DILATOR NARIS ANTERIOR**



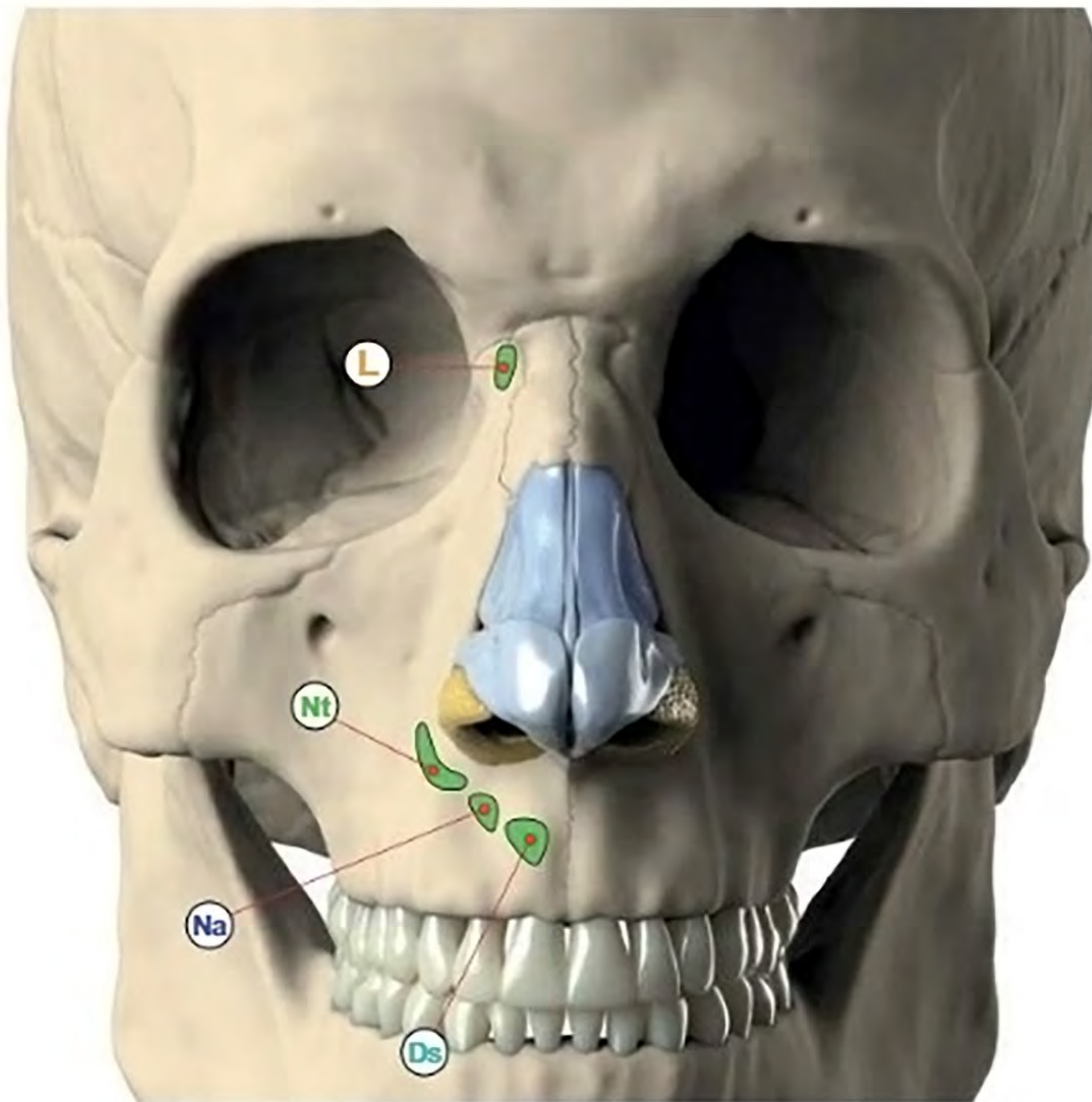

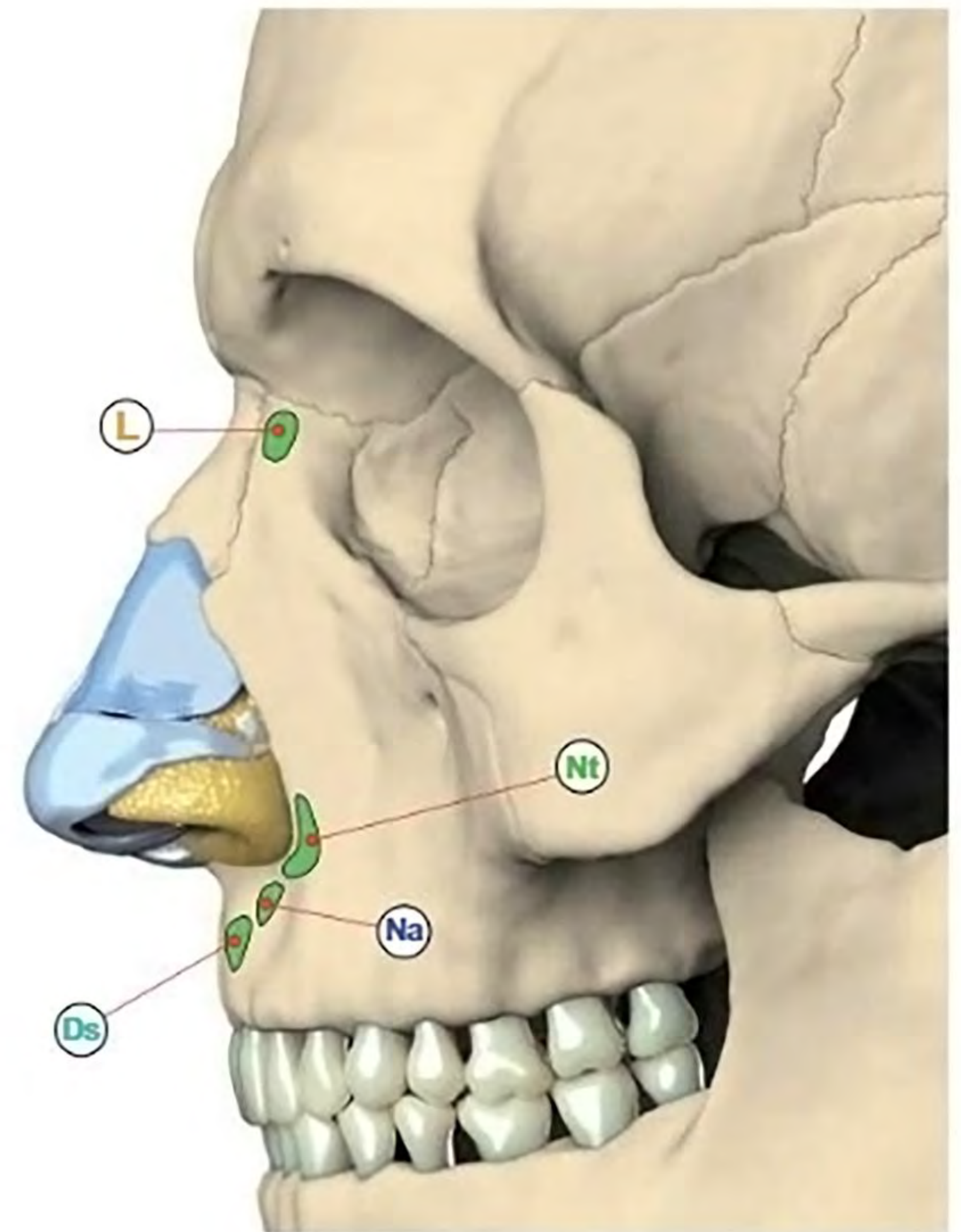

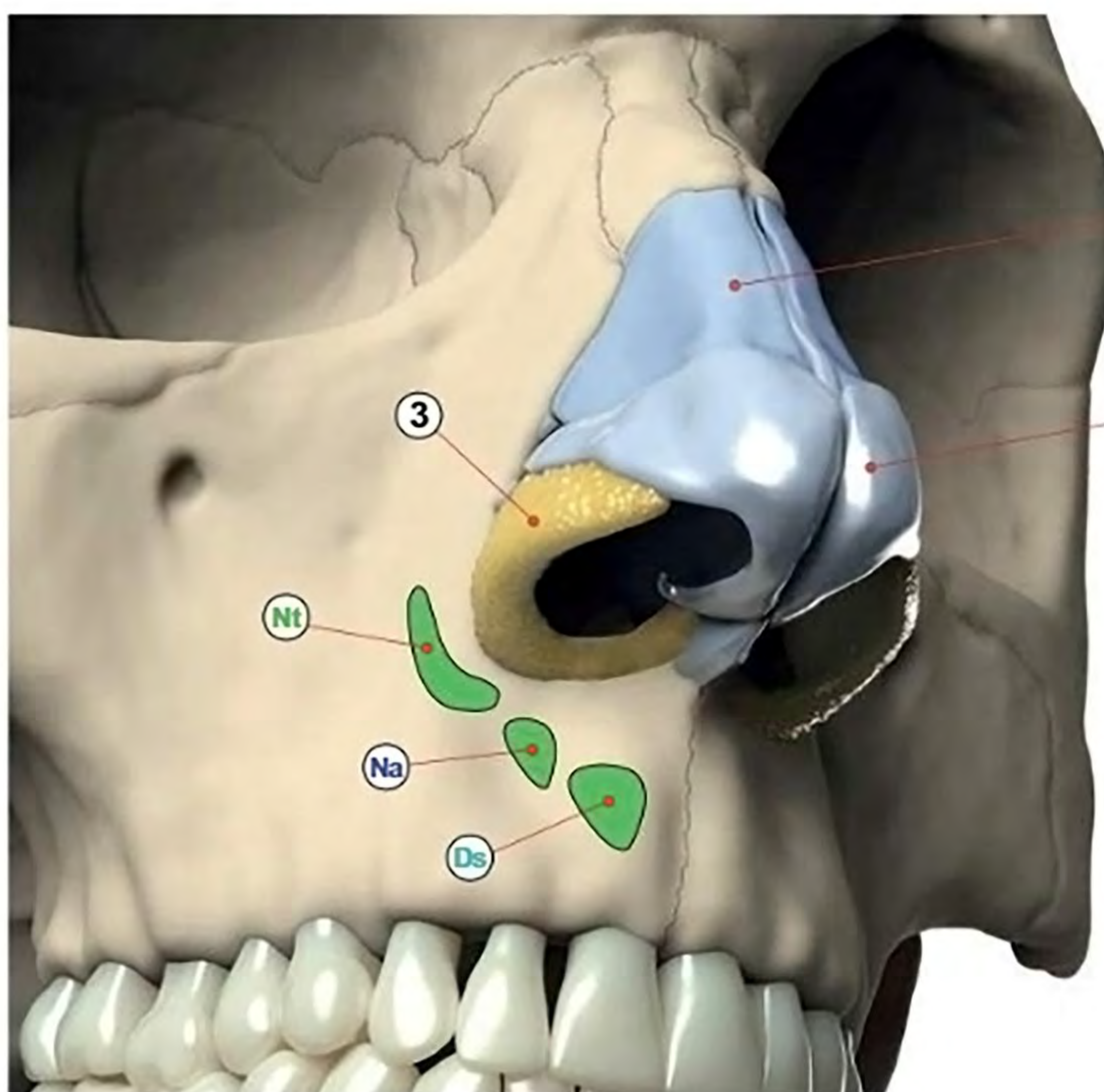

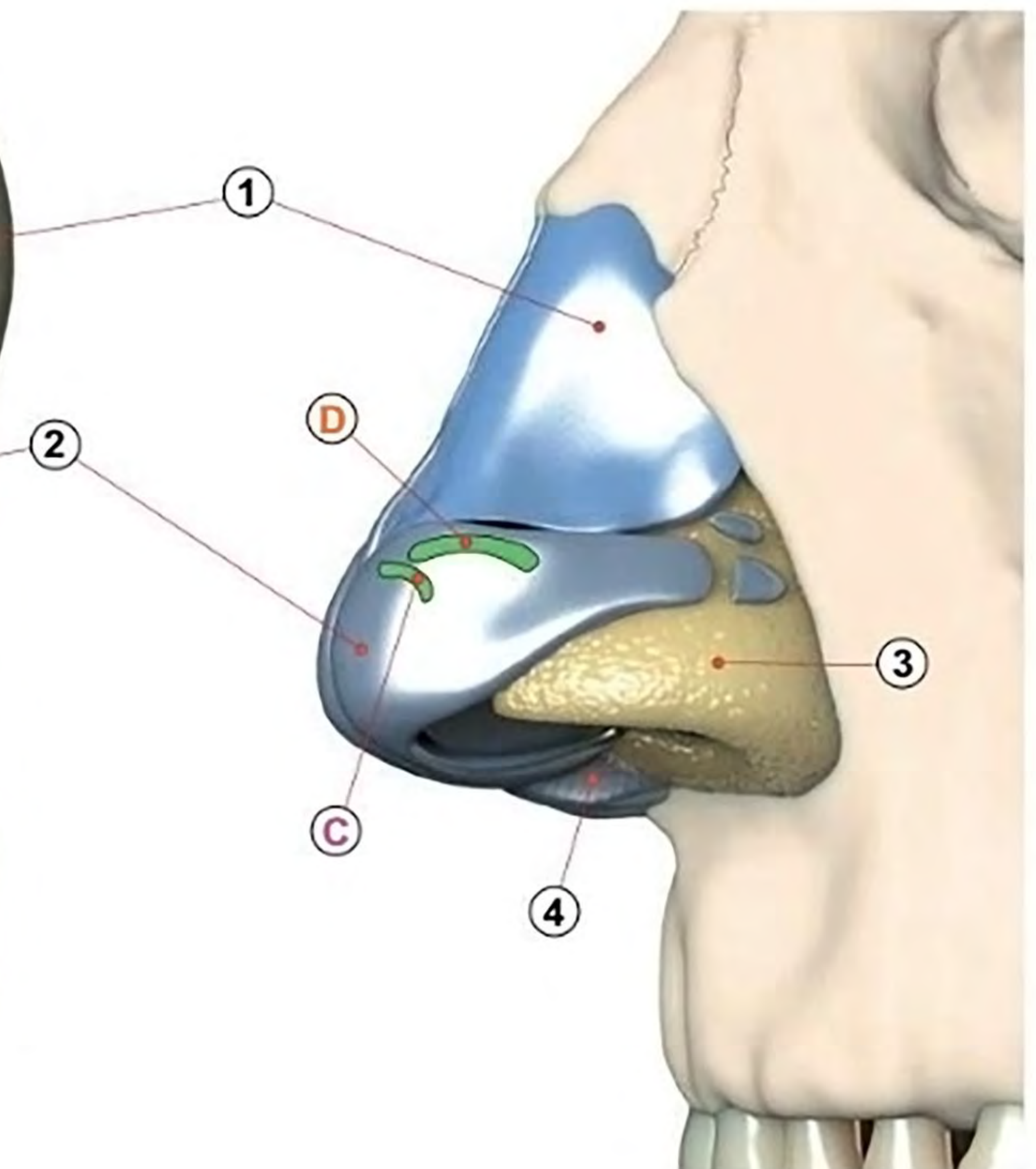

MUSCLES OF THE NASAL AND MIDFACIAL REGION

LEVATOR LABII SUPERIORIS ALAEQUE NASI (L.L.S.A.N)

THE LEVATOR LABII SUPERIORIS ALAEQUE NASI (2) IS A MUSCLE THAT ORIGINATES FROM THE AREA NEAR THE ROOF OF THE NOSE. IT DIVIDES OR BIFURCATES INTO TWO PARTS: ONE PART INSERTING INTO THE NOSTRIL WINGS AND THE SECOND PART INSERTING AT THE UPPER LATERAL MARGIN OF THE UPPER LIP.

WHEN CONTRACTED, THIS MUSCLE PULLS SKIN FROM THE AREA BELOW THE NOSTRIL WINGS UPWARDS TOWARDS THE ROOT OF THE NOSE, DILATING THE NOSTRIL, AND THE SECOND PART RAISES THE UPPER LIP.

THIS ACTION ENABLES A “**SNARL**” FACIAL ACTION UNIT **AU9 (Nose Wrinkler)**.

AU9 USUALLY ACTS TOGETHER WITH **AU4 (Brow Lowerer)**.

AU9, (BY THE **L.L.S.A.N.**) WAS MADE FAMOUS BY ELVIS PRESLEY, EARNING IT THE NICKNAME “**THE ELVIS MUSCLE**”.

LEVATOR LABII SUPERIORIS ALAEQUE NASI (L.L.S.A.N) TRANSLATED FROM LATIN MEANS “LIFTER OF BOTH THE UPPER LIP AND OF THE WING OF THE NOSE”. IT IS A THE LONGEST NAME GIVEN TO ANY MUSCLE IN THE HUMAN BODY. PROFESSIONALS OFTEN SHORTEN THE NAME TO **ALAEQUE NASI**.

NAME:	LEVATOR LABII SUPERIORIS ALAEQUE NASI
ORIGIN:	UPPER FRONTAL PROCESS OF MAXILLA (2)
INSERTION:	ALAR CARTILAGE (1), SKIN OF LATERAL NOSTRIL AND UPPER LIP
ACTION:	DILATES THE NOSTRIL AND ELEVATES THE LATERAL UPPER LIP AND WING OF THE NOSE



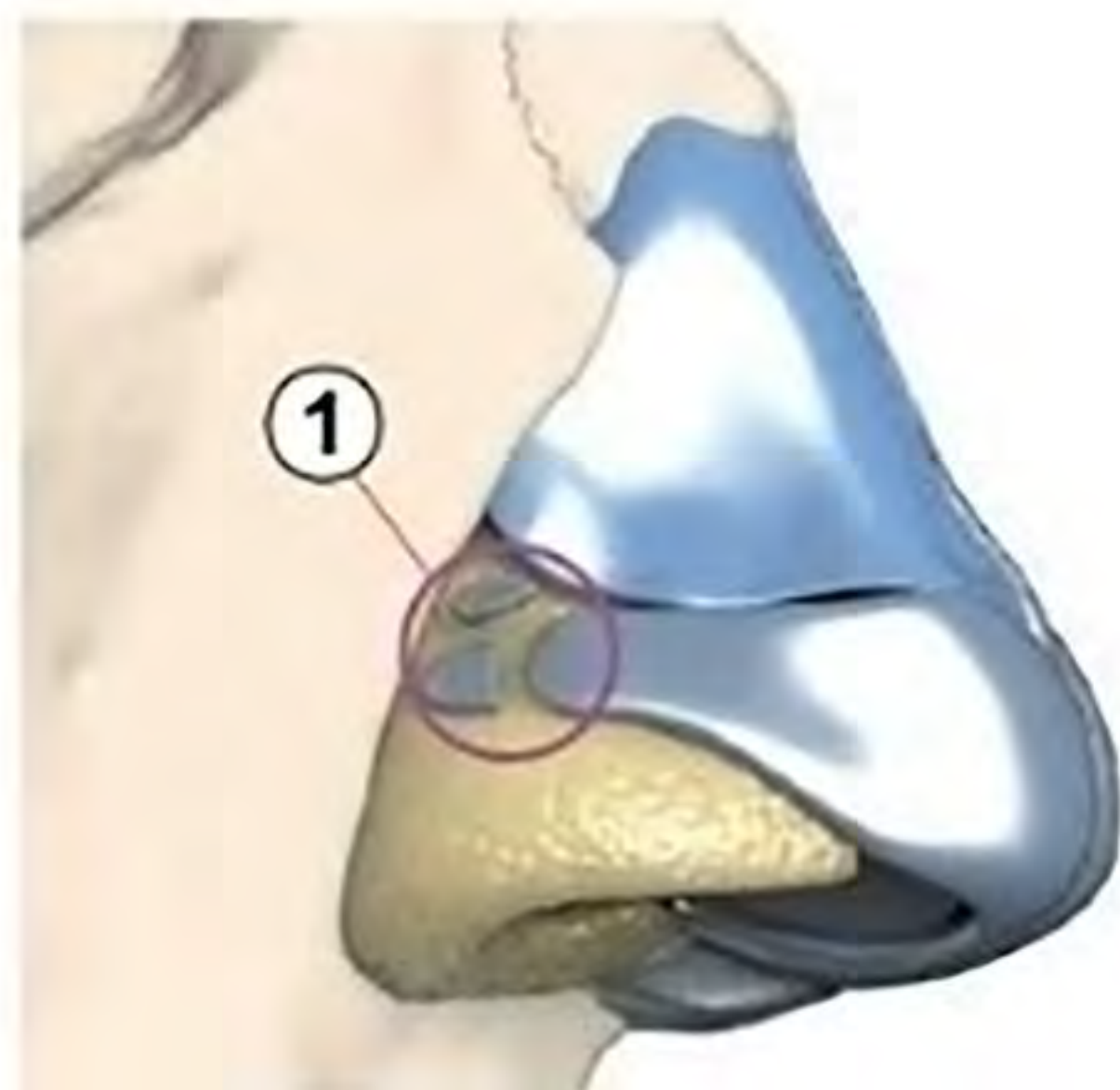

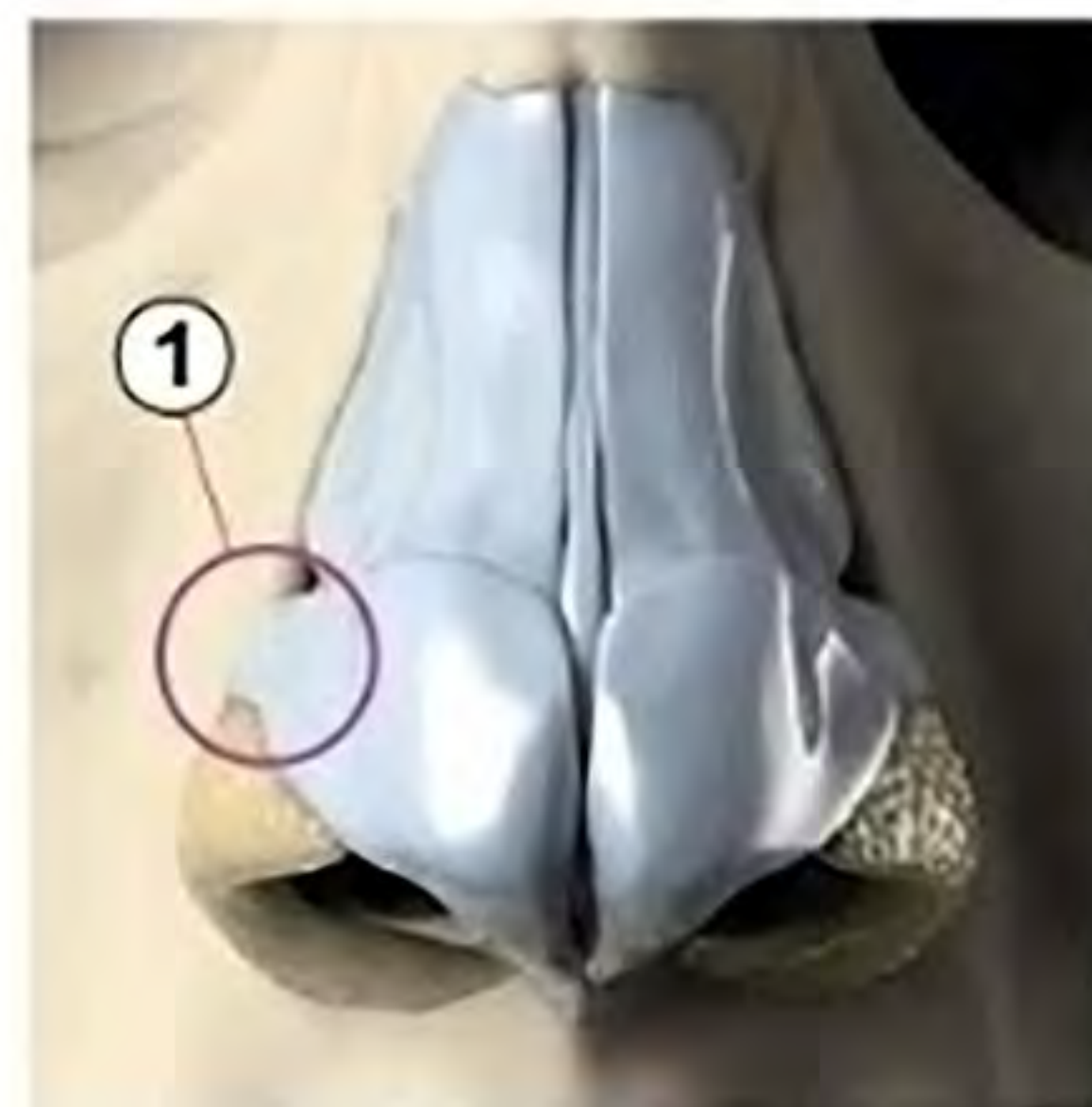

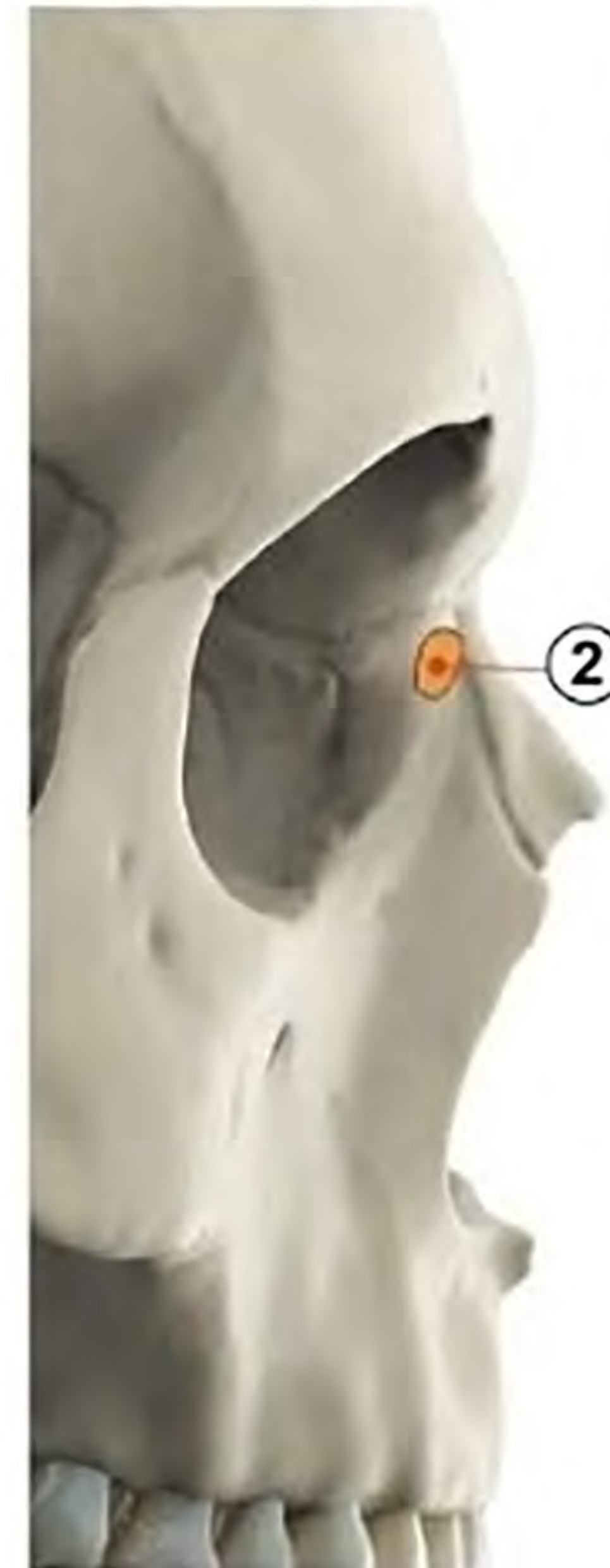

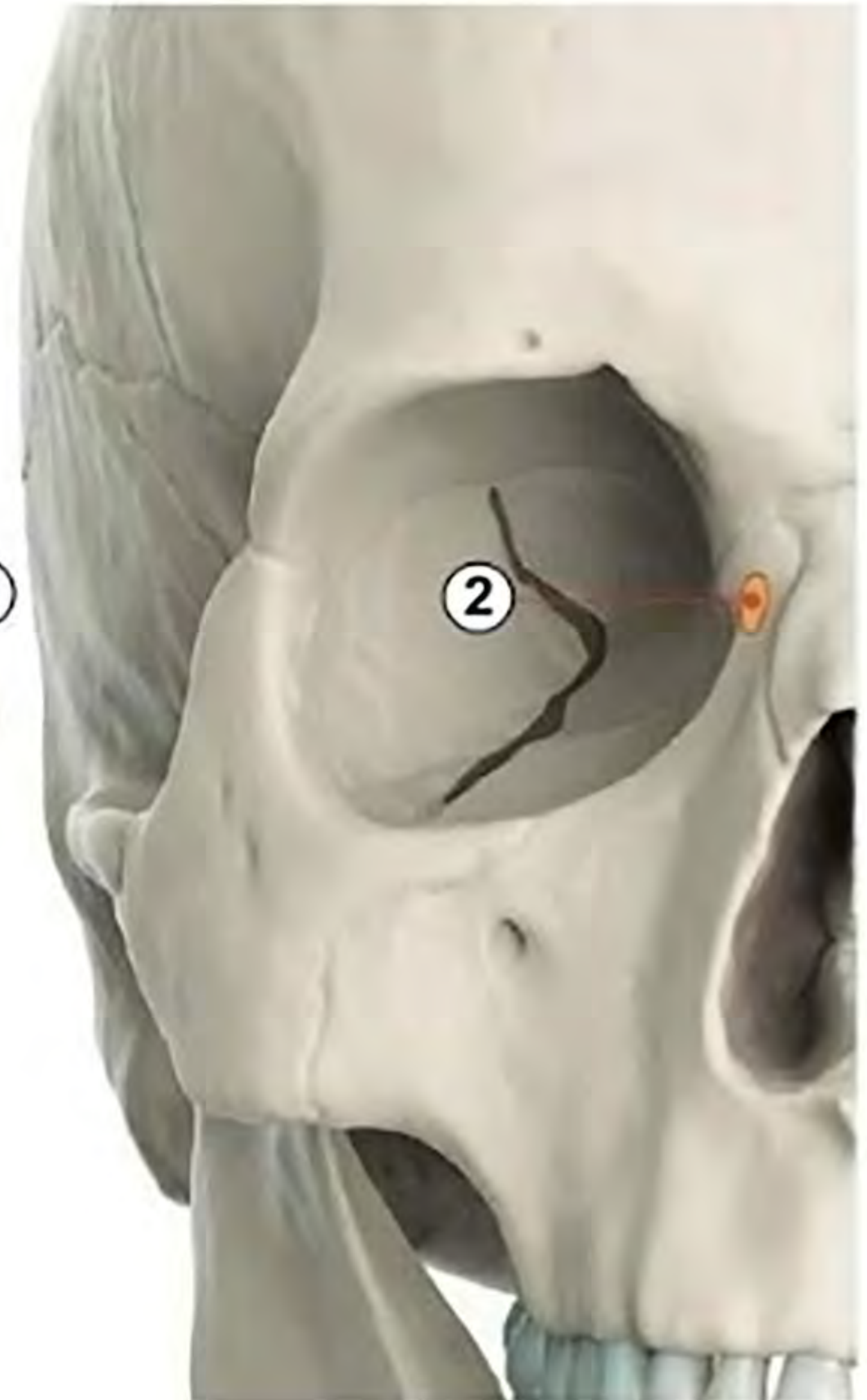

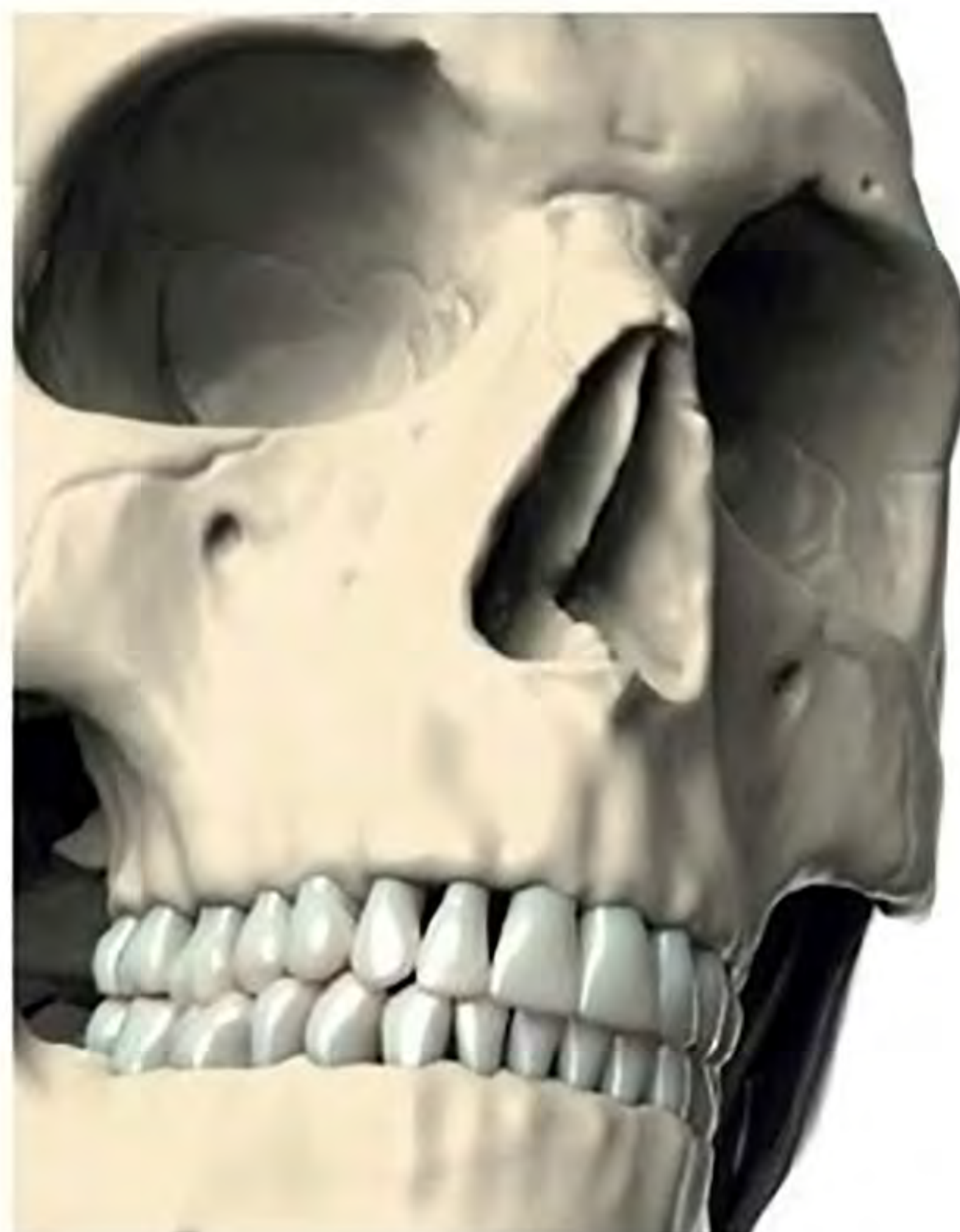

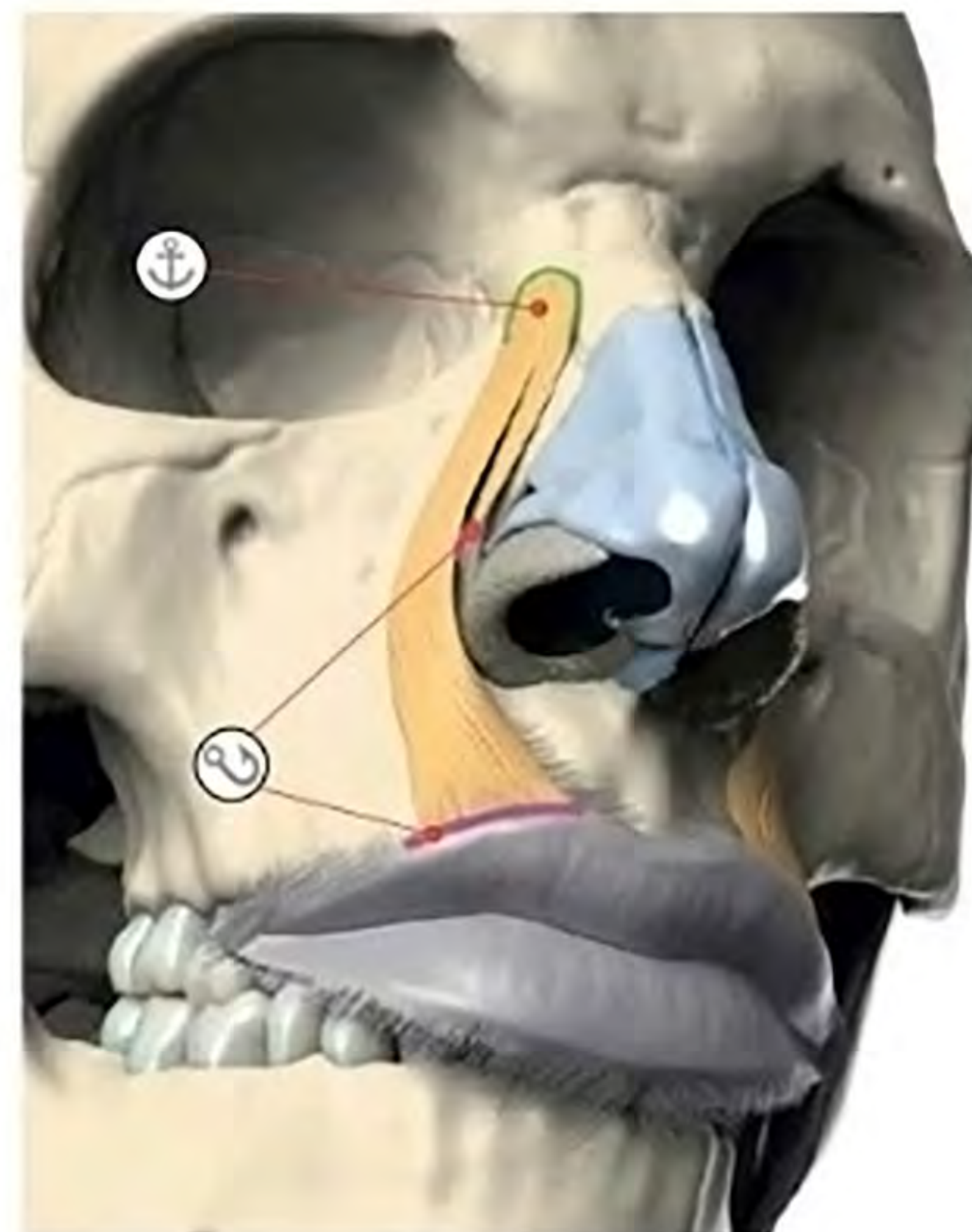

MUSCLES OF THE NASAL AND MIDFACIAL REGION

LEVATOR LABII SUPERIORIS ALAEQUE NASI (L.L.S.A.N)



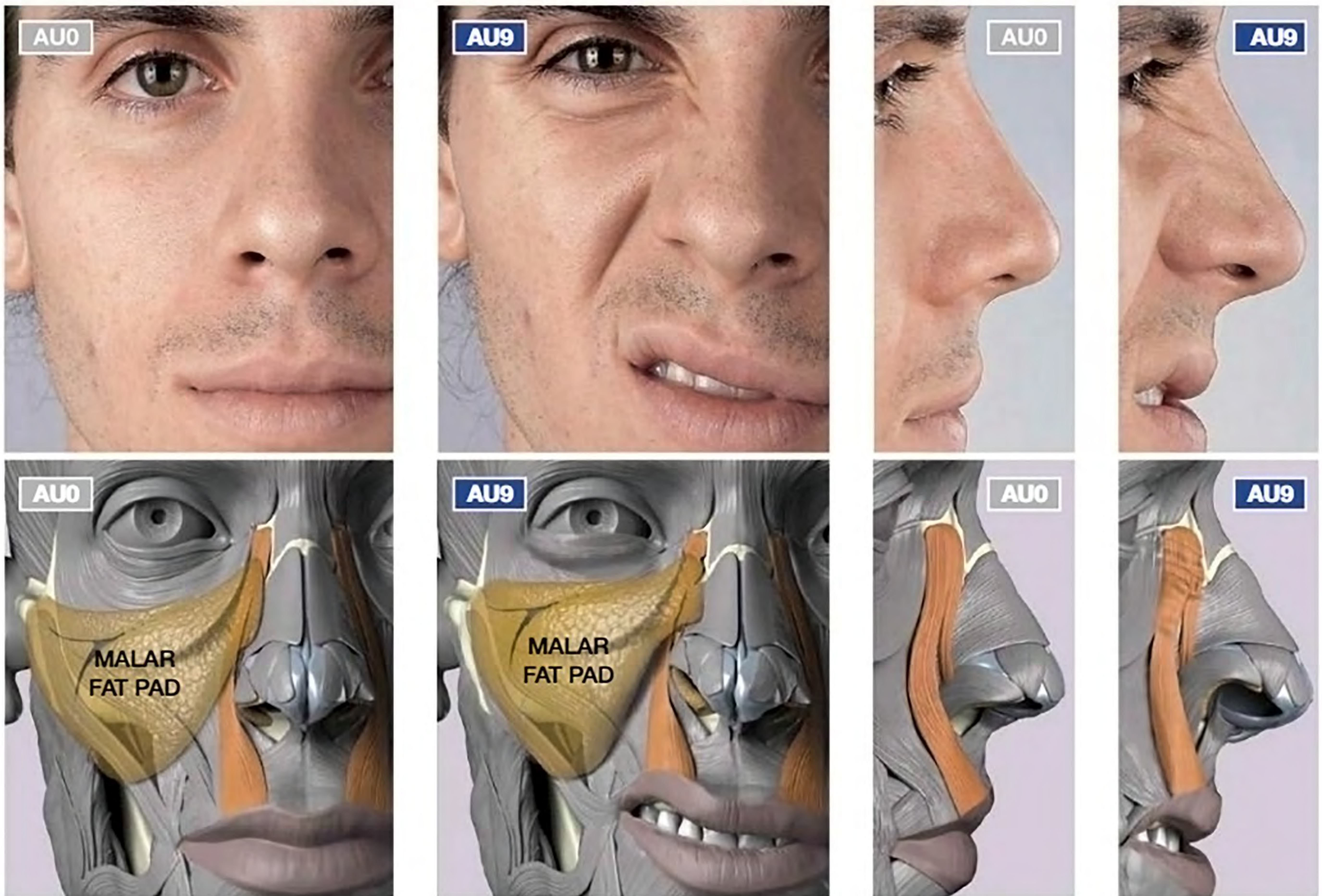

APPEARANCE CHANGES DUE TO AU9

- a – **TRANSVERSE WRINKLES** ALONG THE SIDES OF THE NOSE
- b – MEDIAL PORTION OF THE EYEBROWS LOWERED
- c – PULLS THE **INFRAORBITAL TRIANGLE** UPWARDS
- d – EYE APERTURE NARROWED
- e – CENTER OF THE UPPER LIP PULLED UP
- f – MAY WIDEN AND RAISE THE NOSTRIL WINGS
- g – MAY DEEPEN THE **NASOLABIAL FURROW**



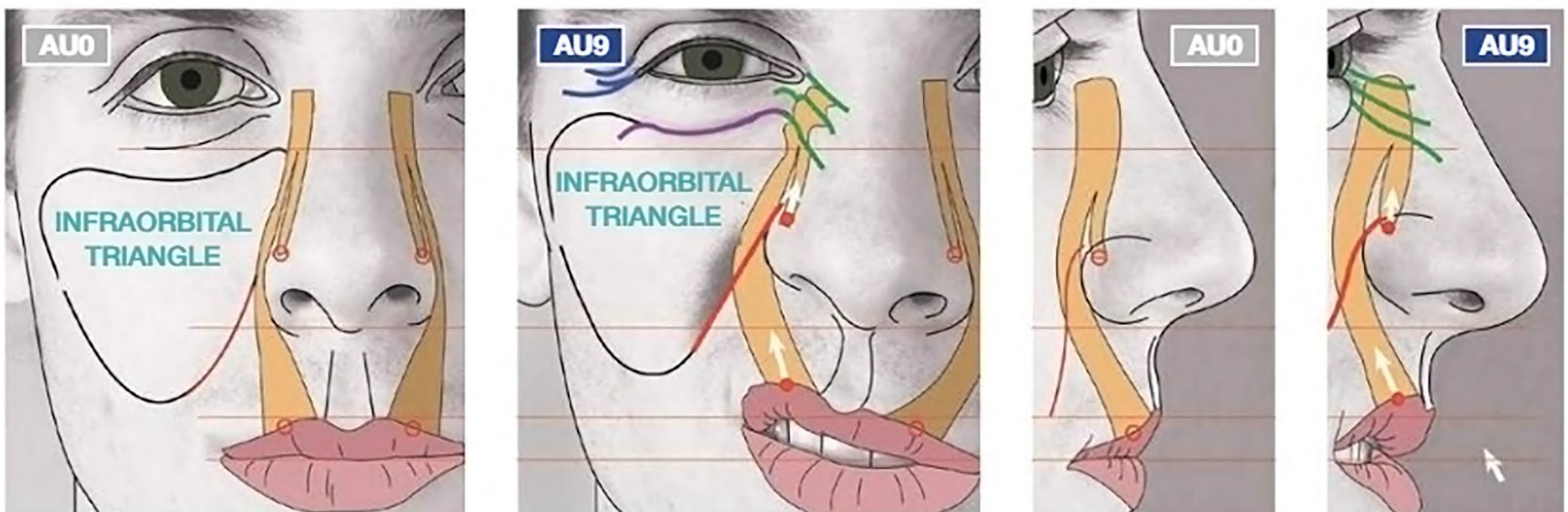

NASAL DILATOR MUSCLES

ACTION UNITS **38** (Nostril Dilator): **DILATOR NARIS ANTERIOR**, **NASALIS** (alar portion), **DEPRESSOR SEPTI NASI**

DYNAMIC DILATION AND FLARING OF THE NOSTRILS IS CAUSED BY CONTRACTION OF THE ALAR PART OF THE **NASALIS** (ALSO KNOWN AS **DILATOR NASALIS**) (**Na**) THAT ORIGINATES ON THE UPPER JAW (MAXILLA) AND INSERTS ON THE LOWER PART OF THE ALAR CARTILAGE (**1**), THE **DILATOR NARIS ANTERIOR** (**D**), AND THE **DEPRESSOR SEPTI NASI** (**Ds**), A SMALL MUSCLE LYING AT THE BASE OF THE NOSE THAT COUNTERACTS THE ACTION OF OTHER MUSCLES OF THE NOSE. THE **DEPRESSOR SEPTI NASI** DRAWS THE ALA OR NARES DOWNWARD, THEREBY CONSTRICTING THE APERTURE OF THE NOSTRILS.



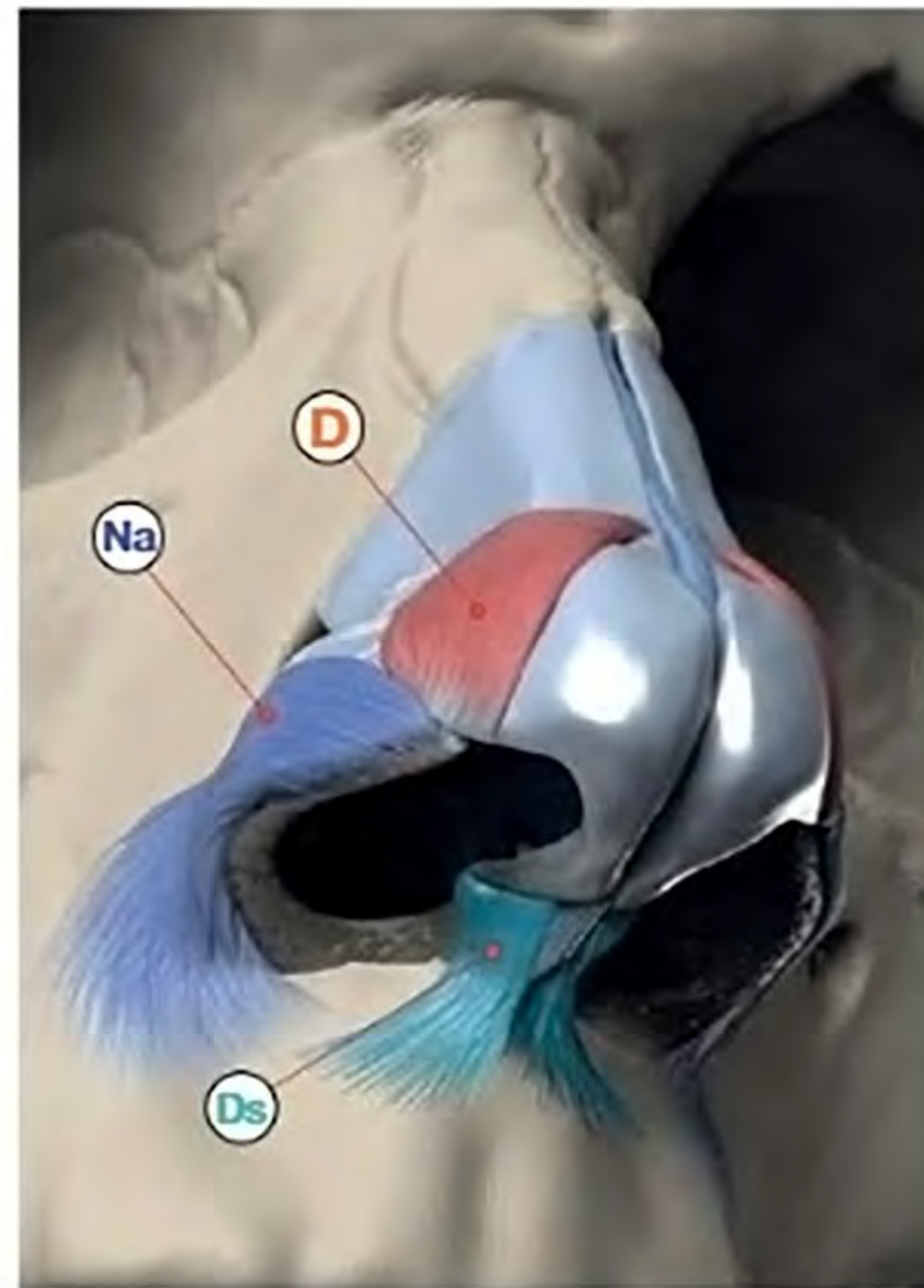

NAME:	NASALIS (alar portion)
ORIGIN:	MAXILLA OVER THE LATERAL INCISOR (2)
INSERTION:	LATERAL CRUS OF THE GREATER ALAR CARTILAGE
ACTION:	DILATE NARIS AND PREVENT COLLAPSE DURING BREATHING

NAME:	DEPRESSOR SEPTI NASI
ORIGIN:	ORBICULARIS ORIS MUSCLE AND/OR INCISIVE FOSSA OF THE MAXILLA (3)
INSERTION:	MEDIAL CRURAL CARTILAGE (1)
ACTION:	DEPRESSION OF NASAL SEPTUM

NAME:	DILATOR NARIS ANTERIOR
ORIGIN:	GREATER ALAR CARTILAGE
INSERTION:	INTEGUMENT NEAR THE MARGIN OF THE NOSTRIL
ACTION:	DILATE THE NARIS.

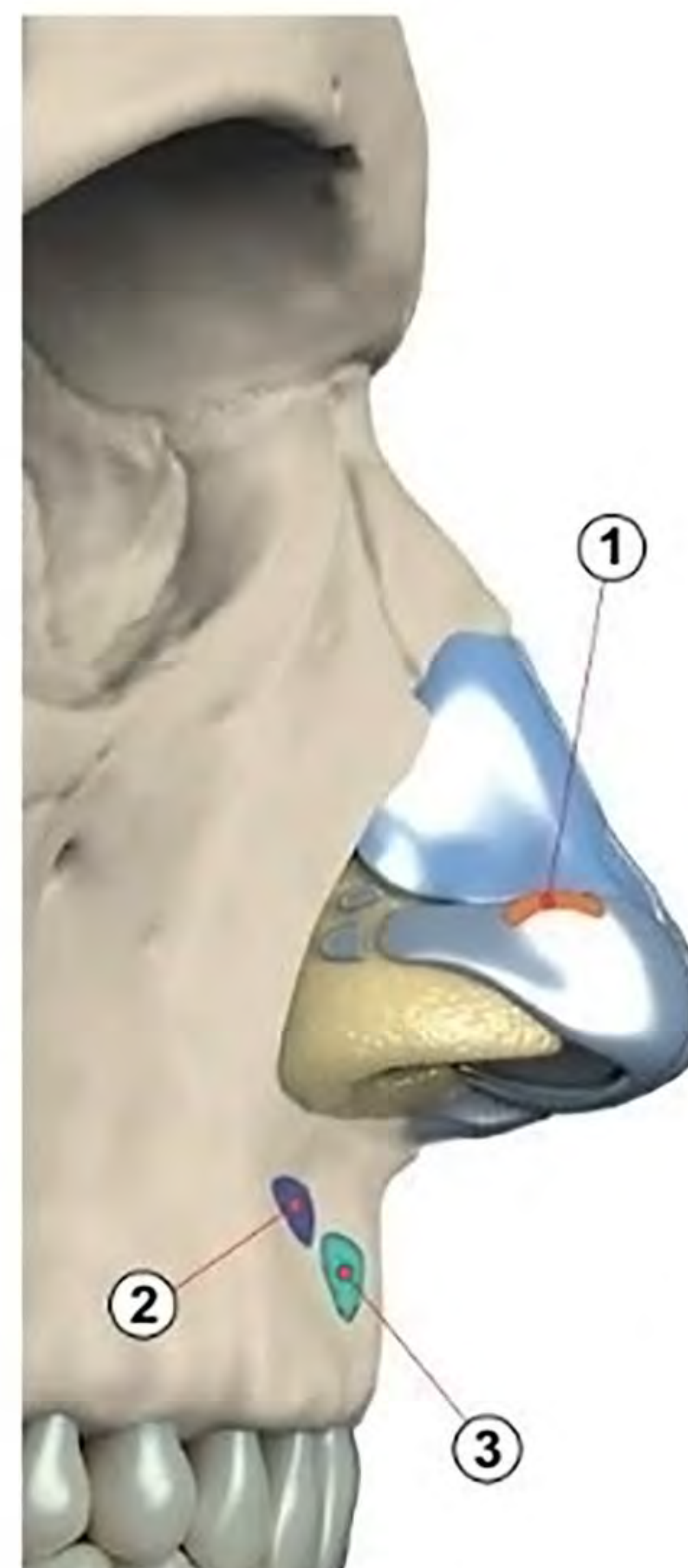

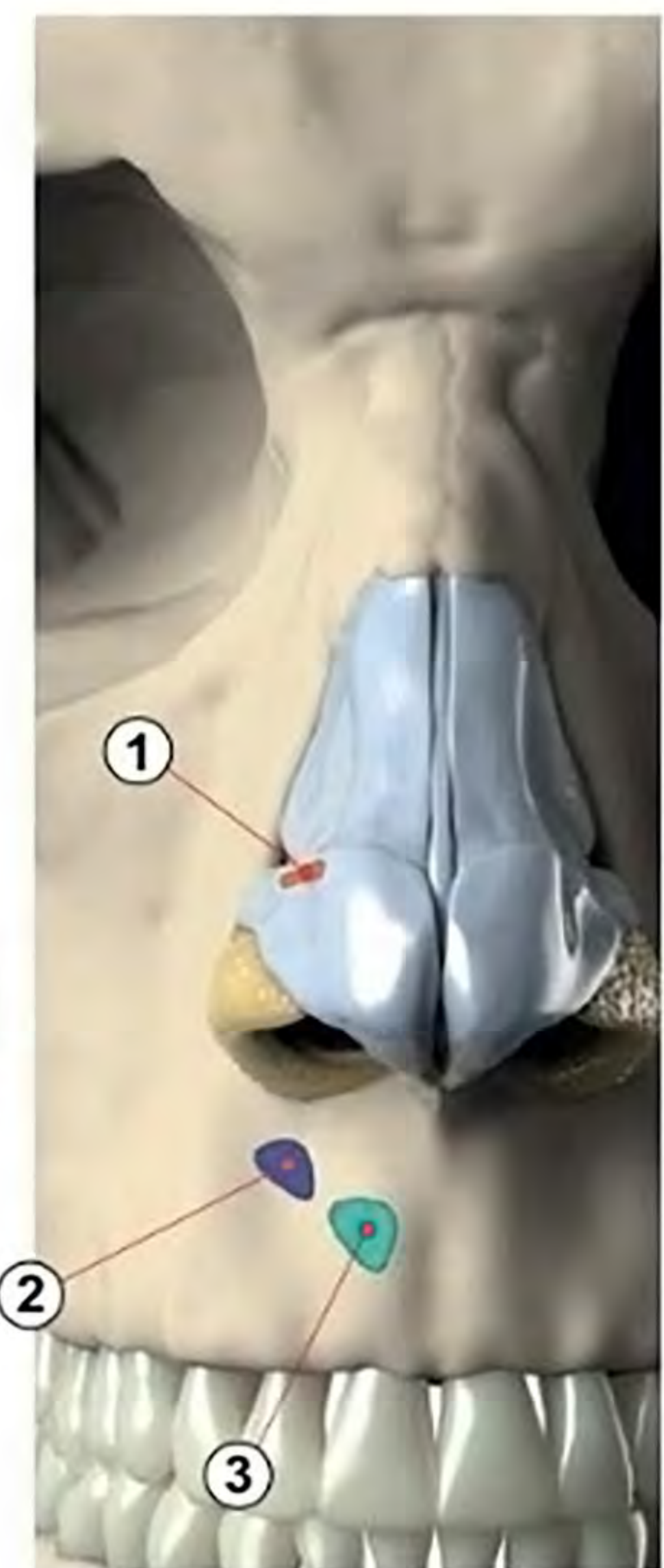

NASAL DILATOR MUSCLES

ACTION UNITS **38** (Nostril Dilator): **DILATOR NARIS ANTERIOR**, **NASALIS** (alar portion), **DEPRESSOR SEPTI NASI**

APPEARANCE CHANGES DUE TO **AU38** (Nostril dilator):

- a – FLARES OUT THE NOSTRIL WINGS
- b – CHANGES THE SHAPE OF THE NOSTRIL OPENING
- c – MAY BULGE THE NOSTRIL WING ITSELF



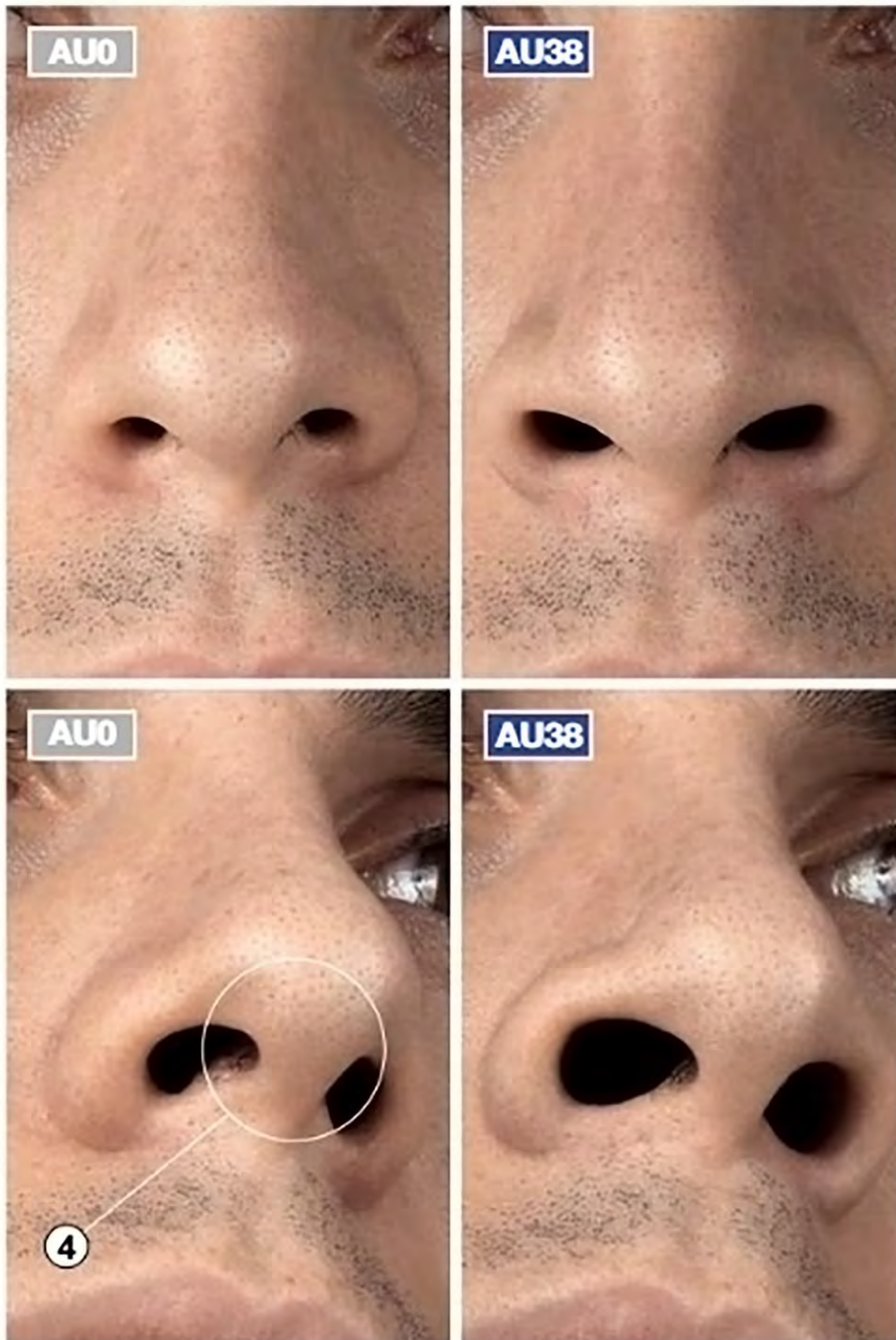

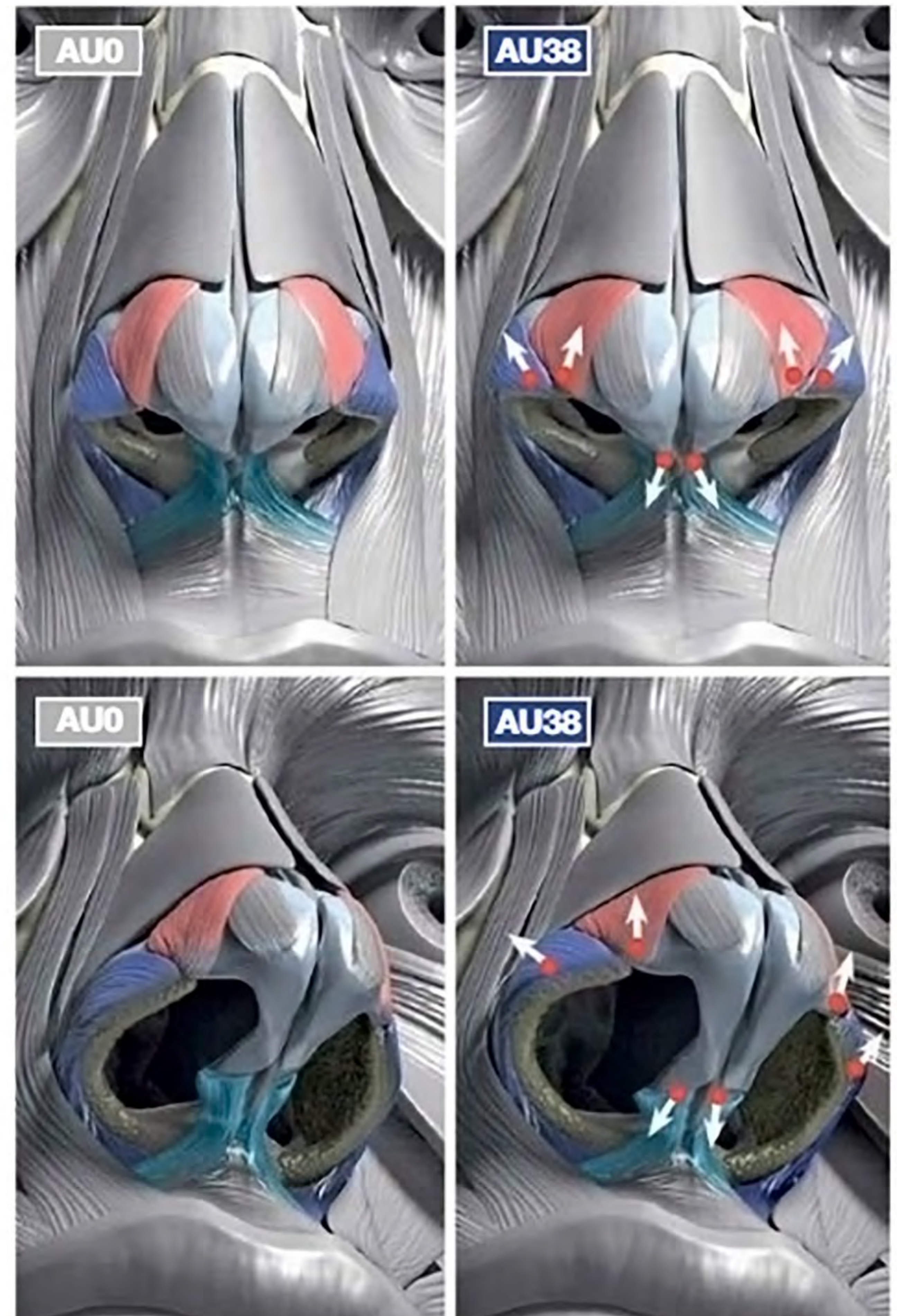

AU38 INVOLVES THE ACTION OF THE **DILATOR NARIS ANTERIOR** (D), THE **DILATOR NASALIS** (Na), AND THE **DEPRESSOR SEPTI NASI** (Ds).



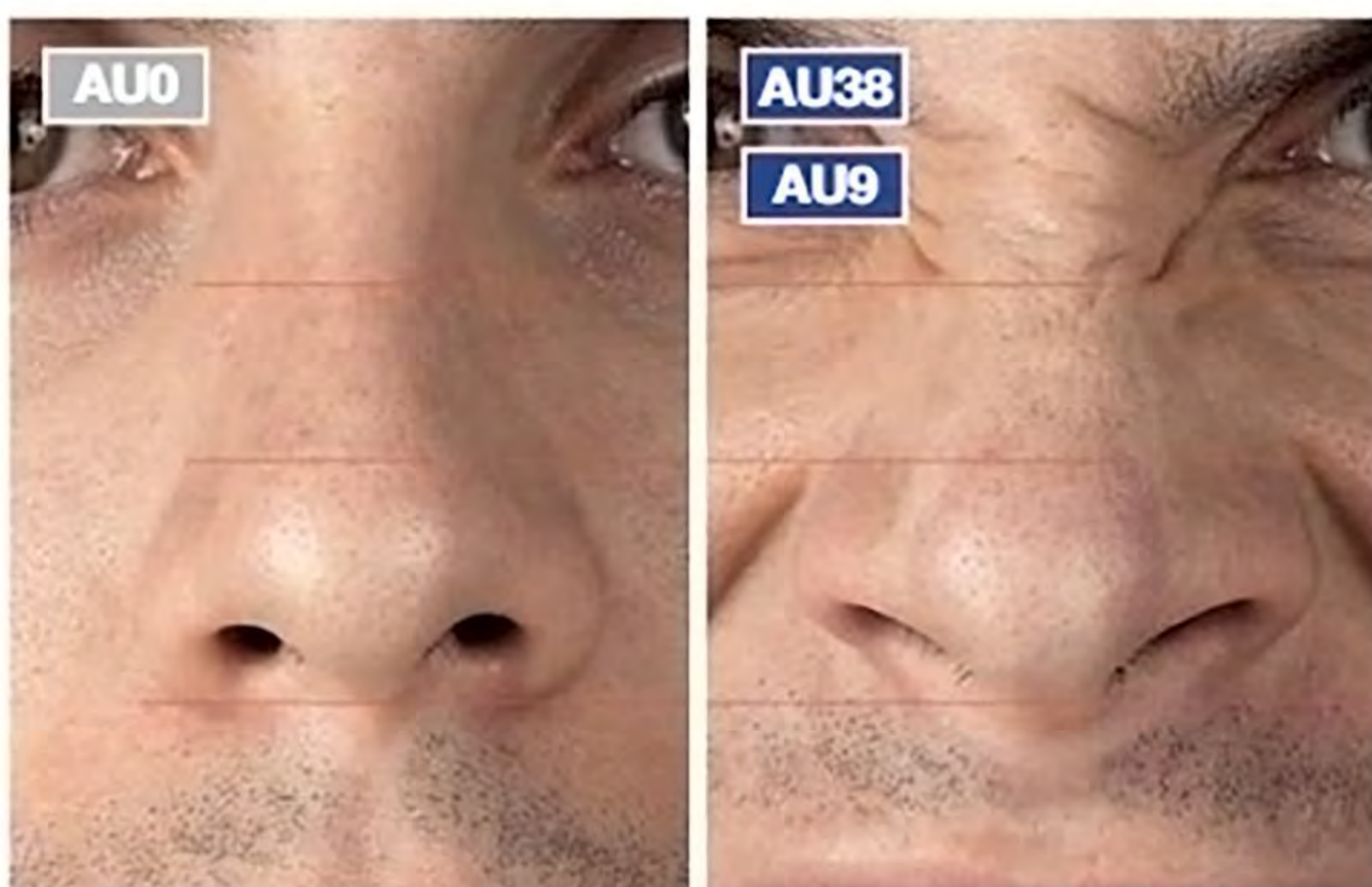

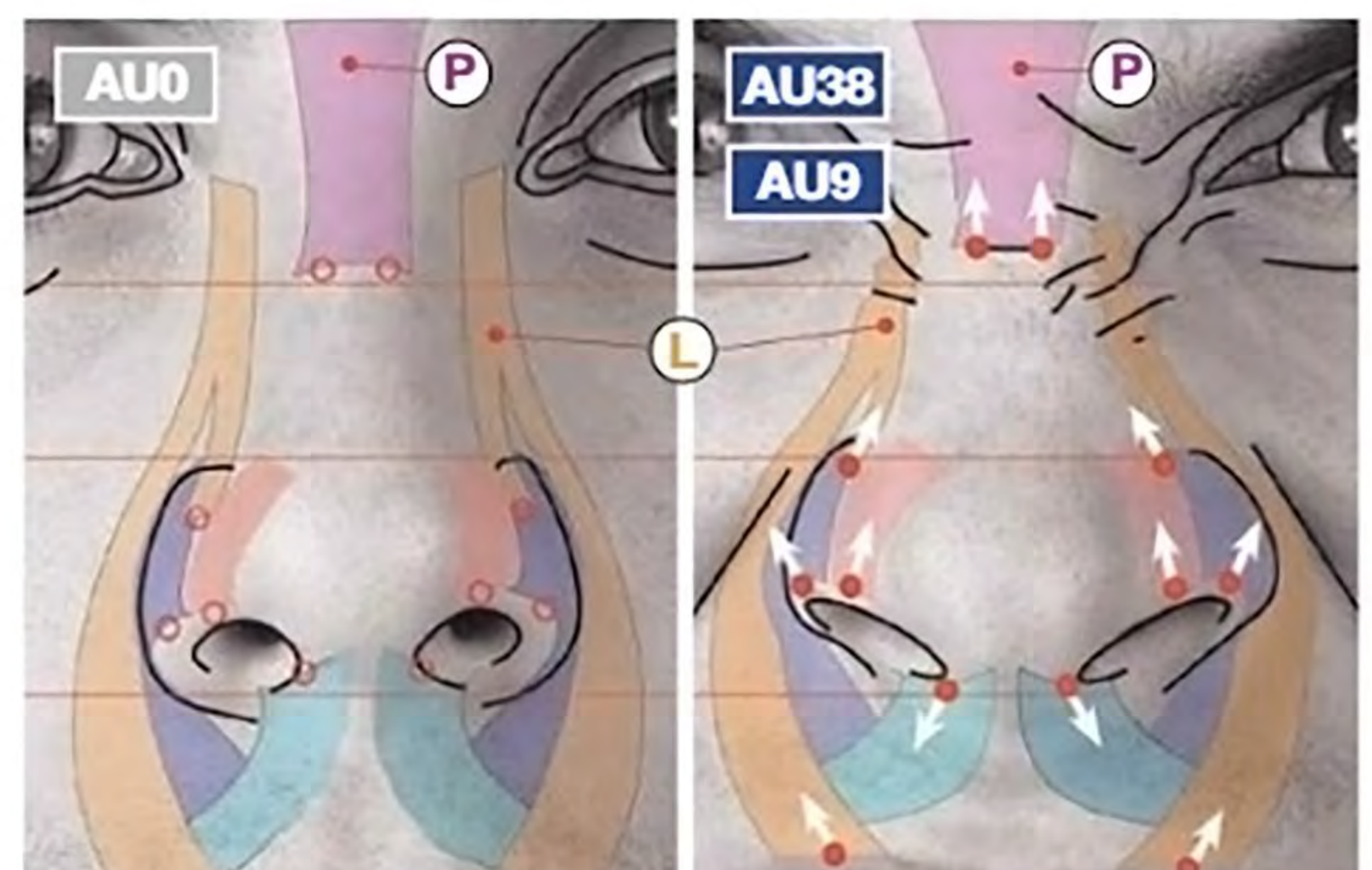

WHEN FLARING BECOMES MORE INTENSE, THE ELEVATOR MUSCLES, **PRO CERUS** (P) AND **L.L.S.A.N.** (L), CONTRACT AND RESULT IN THE ADDITIONAL ACTION UNIT.

NASAL COMPRESSOR MUSCLES

ACTION UNITS **39** (Nostril Compressor): **NASALIS (transverse part)**,
COMPRESSOR NARIUM MINOR

THE COMPRESSOR MUSCLES OF THE NOSE NARROW THE NOSTRILS. THESE MUSCLES INCLUDE THE TRANSVERSE PORTION OF **NASALIS** (also known as **compressor naris**). THE NASALIS IS A FLAT, TRIANGULAR MUSCLE THAT ORIGINATES FROM THE UPPER JAW AT A POINT SUPERIOR AND LATERAL TO THE **INCISIVE FOSSA** (1) AND LATERAL TO ITS **ALAR PART** (2). AS MUSCLE FIBERS REACH THE BRIDGE OF THE NOSE, THEY EXPAND INTO A THIN **APONEUROTIC SHEET** (3) THAT IS CONTINUOUS OVER THE BRIDGE OF THE NOSE WITH THE APONEUROSIS OF THE OPPOSITE MUSCLE.

THE SECOND COMPRESSOR MUSCLE IS THE **COMPRESSOR NARIUM MINOR**. IT IS A SMALL, NOT ALWAYS OBSERVED MUSCLE. IT ARISES FROM THE ANTERIOR PART OF THE **LOWER LATERAL CARTILAGE** (4) AND INSERTS INTO THE SKIN NEAR THE MARGINS OF THE NARES. IT IS PRESENT IN SLIGHTLY MORE THAN HALF OF ALL INDIVIDUALS AND SEEMS TO PLAY A ROLE IN DECREASING THE NASAL APERTURE.



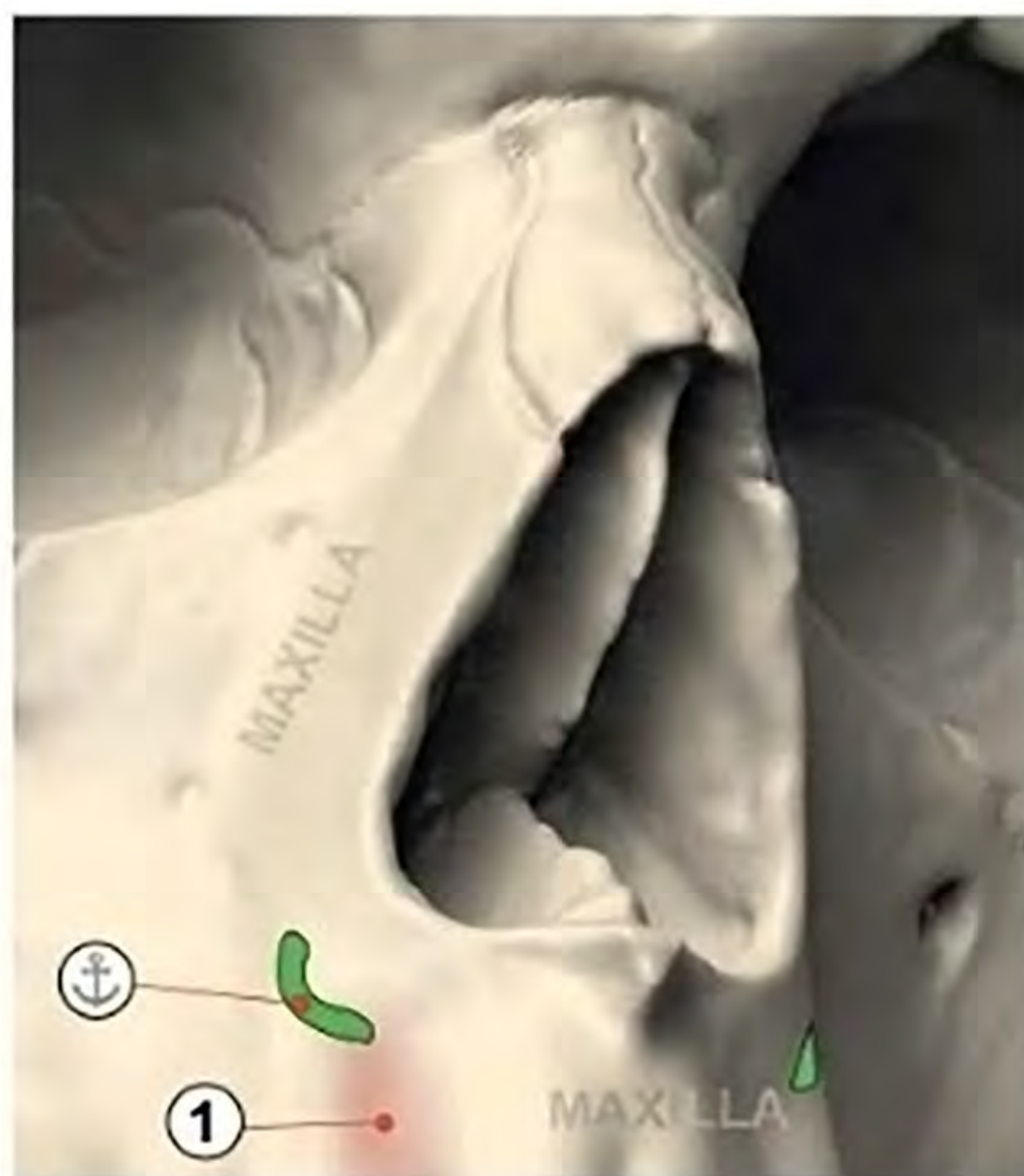

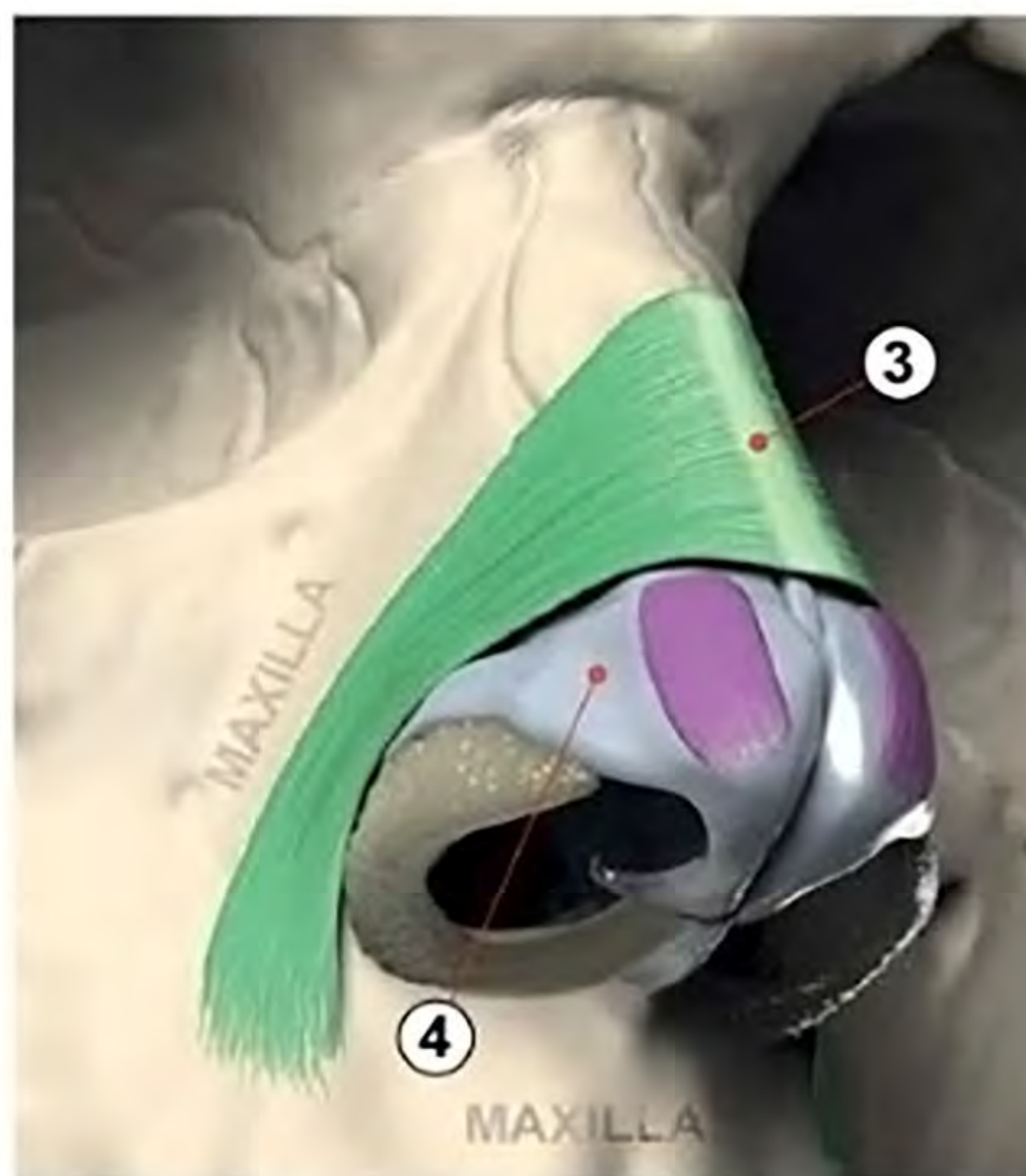

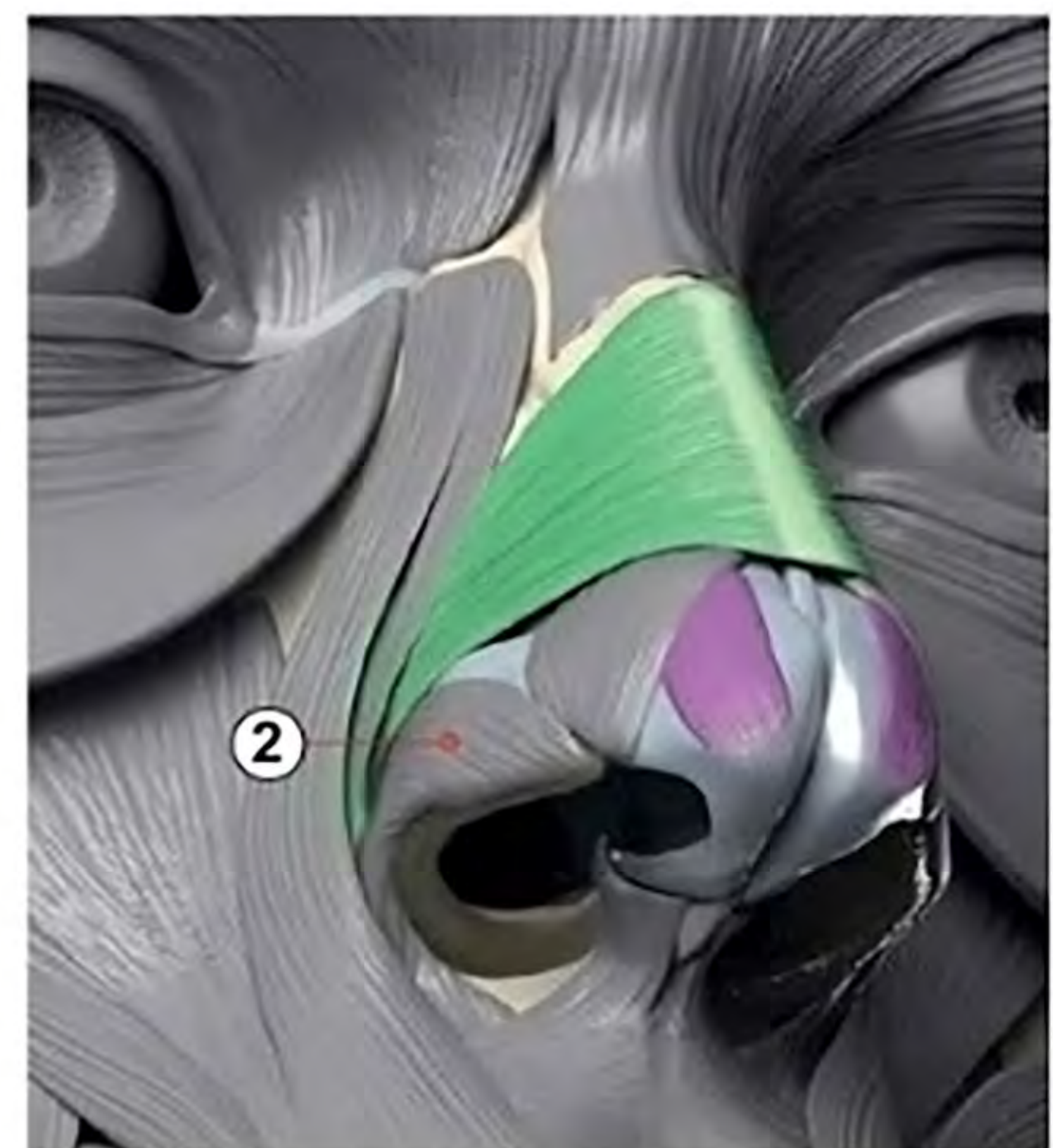

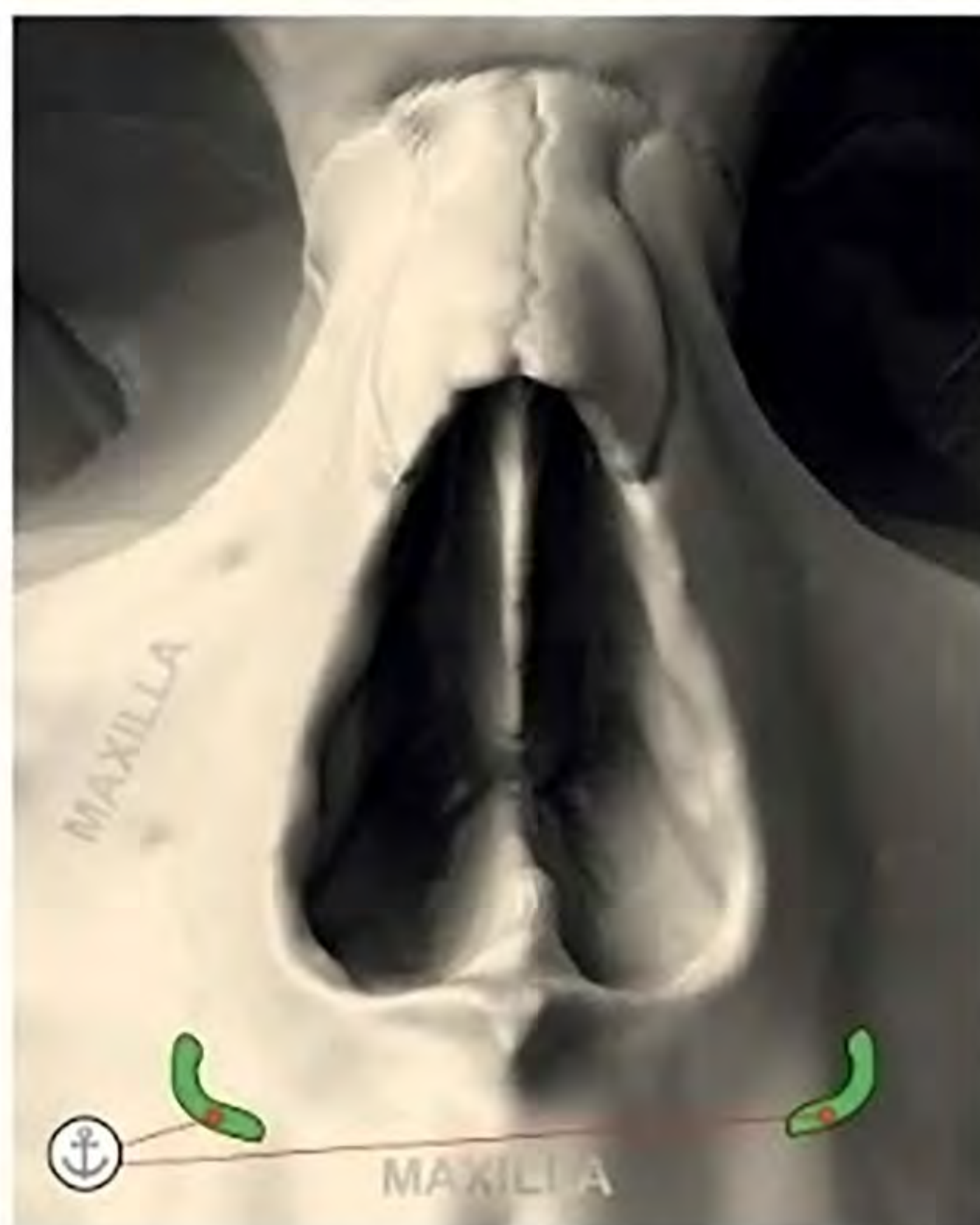

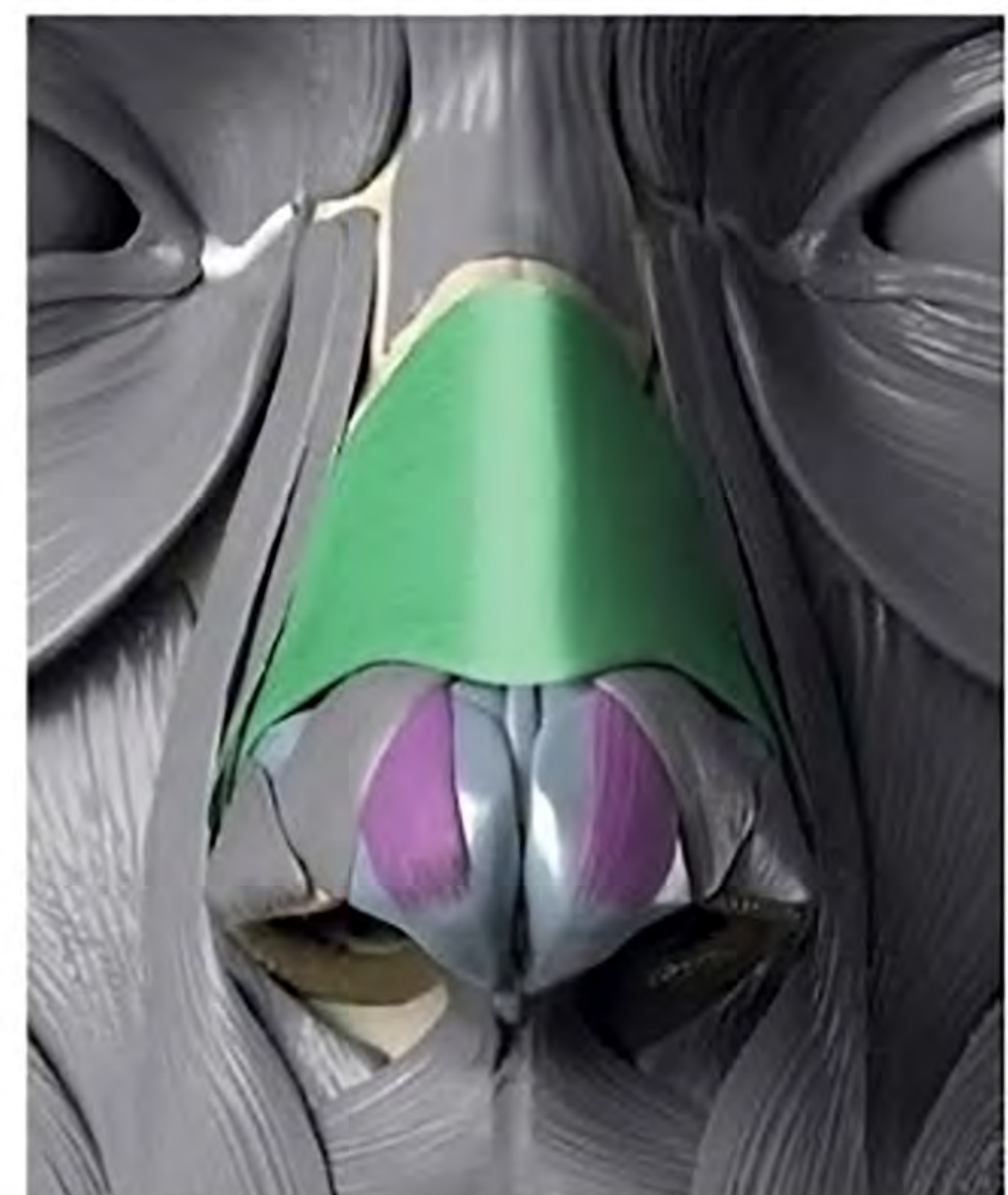

NAME:	NASALIS (transverse part)
ORIGIN:	MAXILLA, LATERAL TO INCESIVE FOSSA
INSERTION:	APONEUROSIS OF THE BRIDGE OF THE NOSE
ACTION:	COMPRESSES THE NOSTRILS AND MAY COMPLETELY CLOSE THEM

NAME:	COMPRESSOR NARIUM MINOR
ORIGIN:	ANTERIOR PART OF THE ALAR CARTILAGE (Lower lateral cartilage)
INSERTION:	SKIN NEAR THE MARGINS OF THE NARES
ACTION:	DECREASES NASAL APERTURE

NASAL COMPRESSOR MUSCLES

ACTION UNITS **39** (Nostril Compressor): **NASALIS (transverse part),**
COMPRESSOR NARIUM MINOR

APPEARANCE CHANGES DUE TO **AU39** (nostril compressor):

- a** - COMPRESSES THE NOSTRIL WINGS, FLATTENING THEM AND PULLS THE NOSTRIL WINGS DOWNWARD
- b** - NOSTRIL OPENINGS NARROW
- c** - NARROWING OF THE NOSE DORSUM/ TRANSVERSE SURFACE



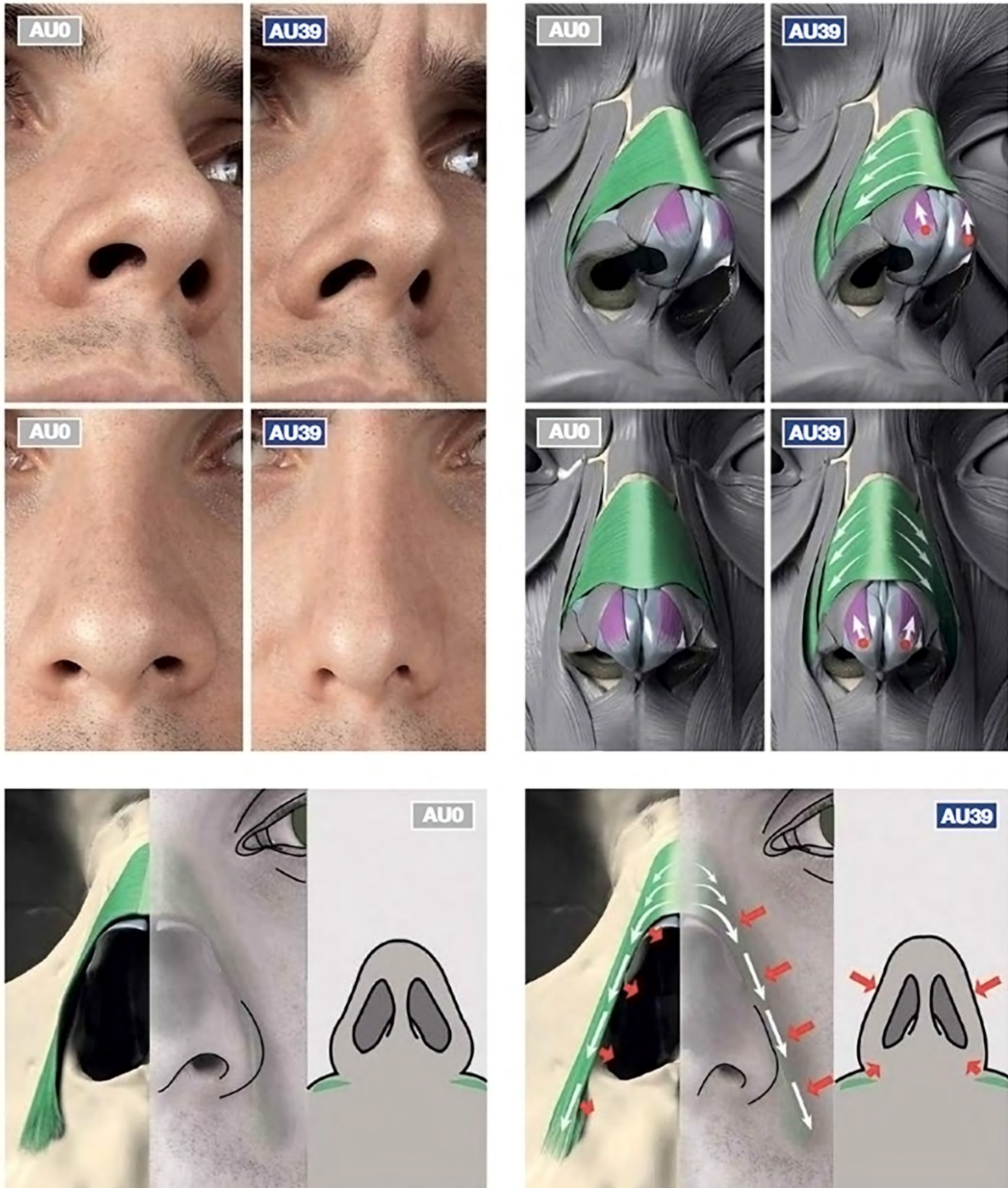

MUSCLES OF THE ORAL REGION

ORBICULARIS ORIS, L.L.S.A.N*, LEVATOR LABII SUPERIORIS, ZYGOMATICUS MINOR, ZYGOMATICUS MAJOR, LEVATOR ANGULI ORIS, BUCCINATOR, RISORIIUS, DEPRESSOR ANGULI ORIS, DEPRESSOR LABII INFERIORIS, MENTALIS

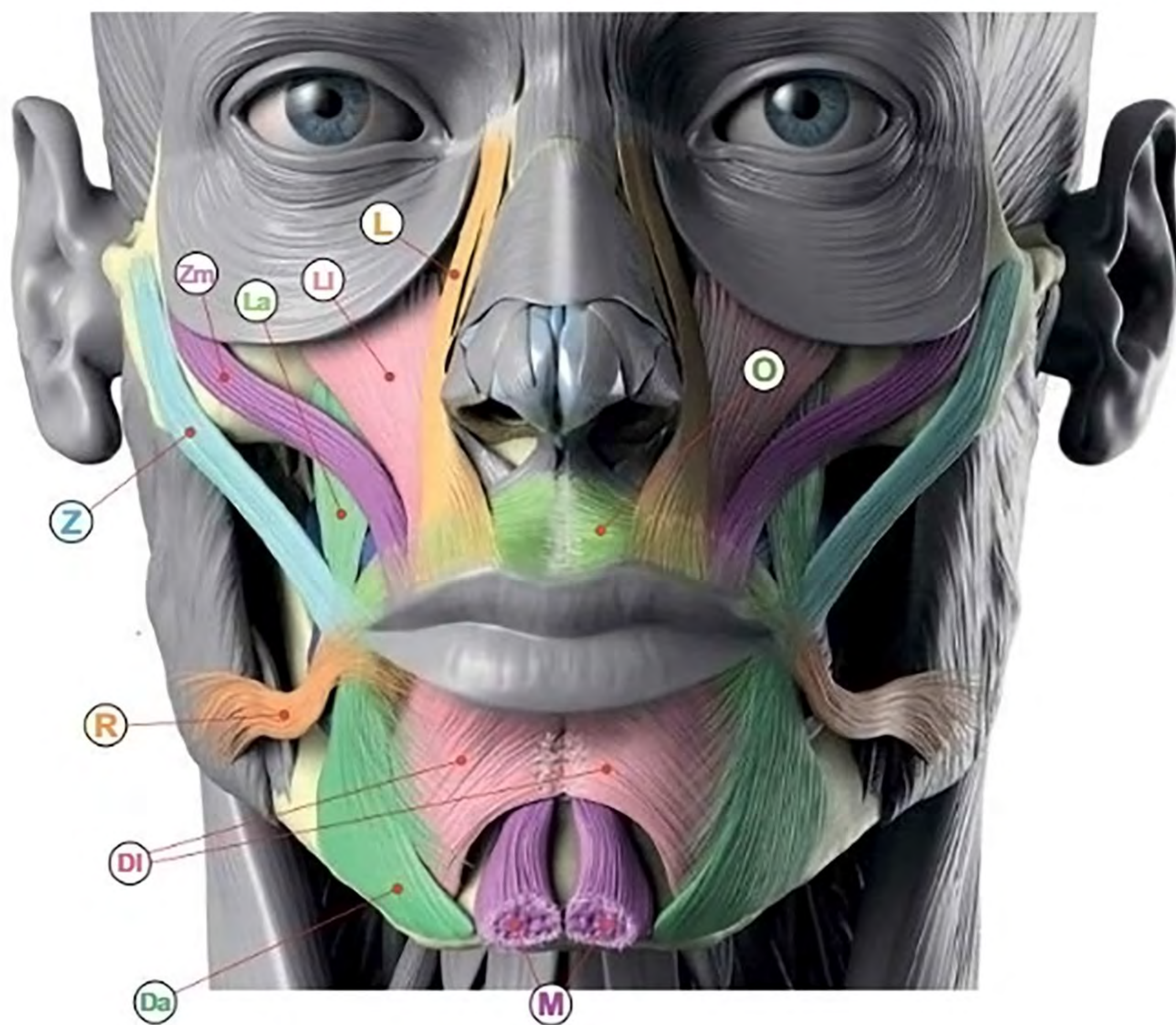

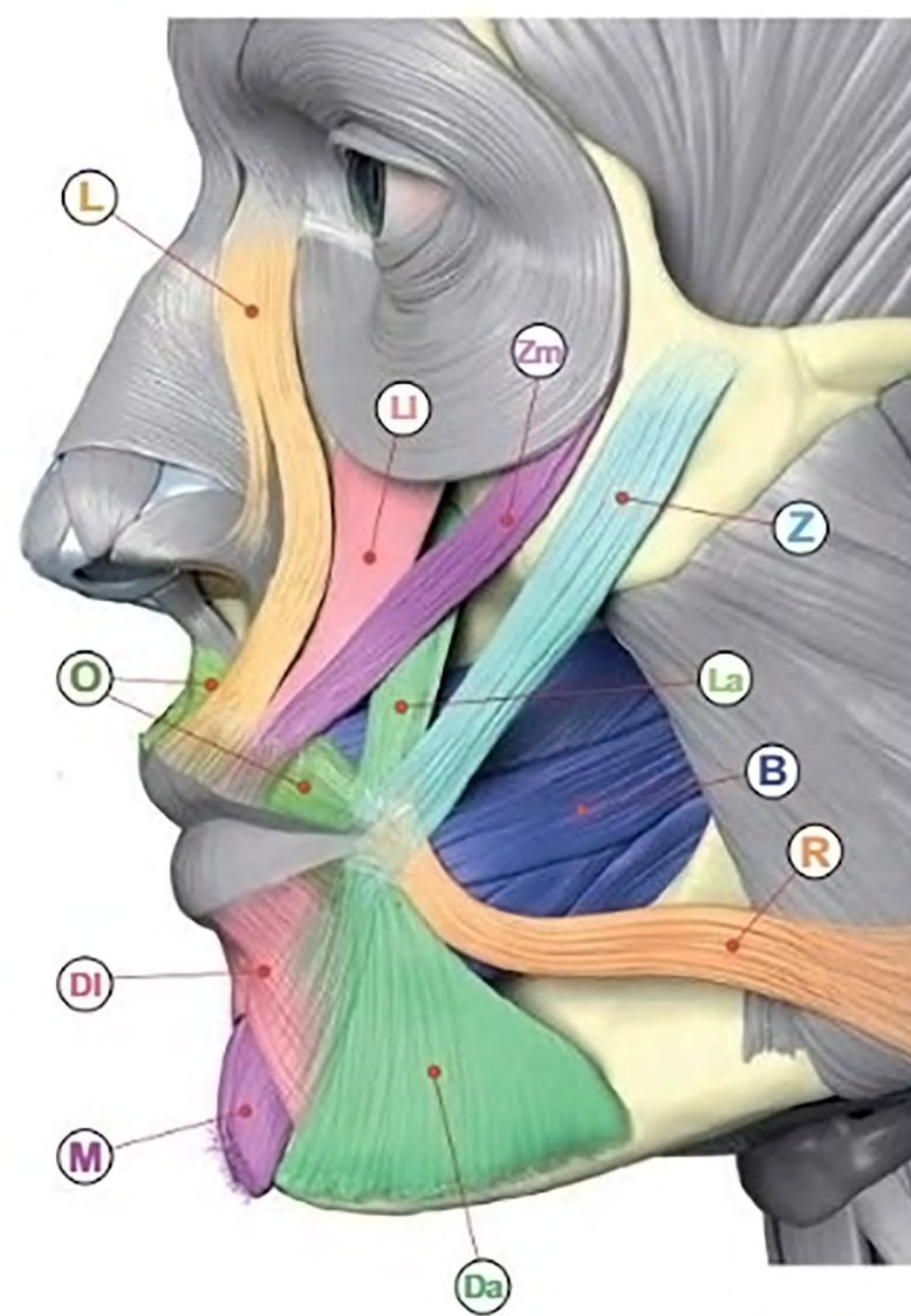

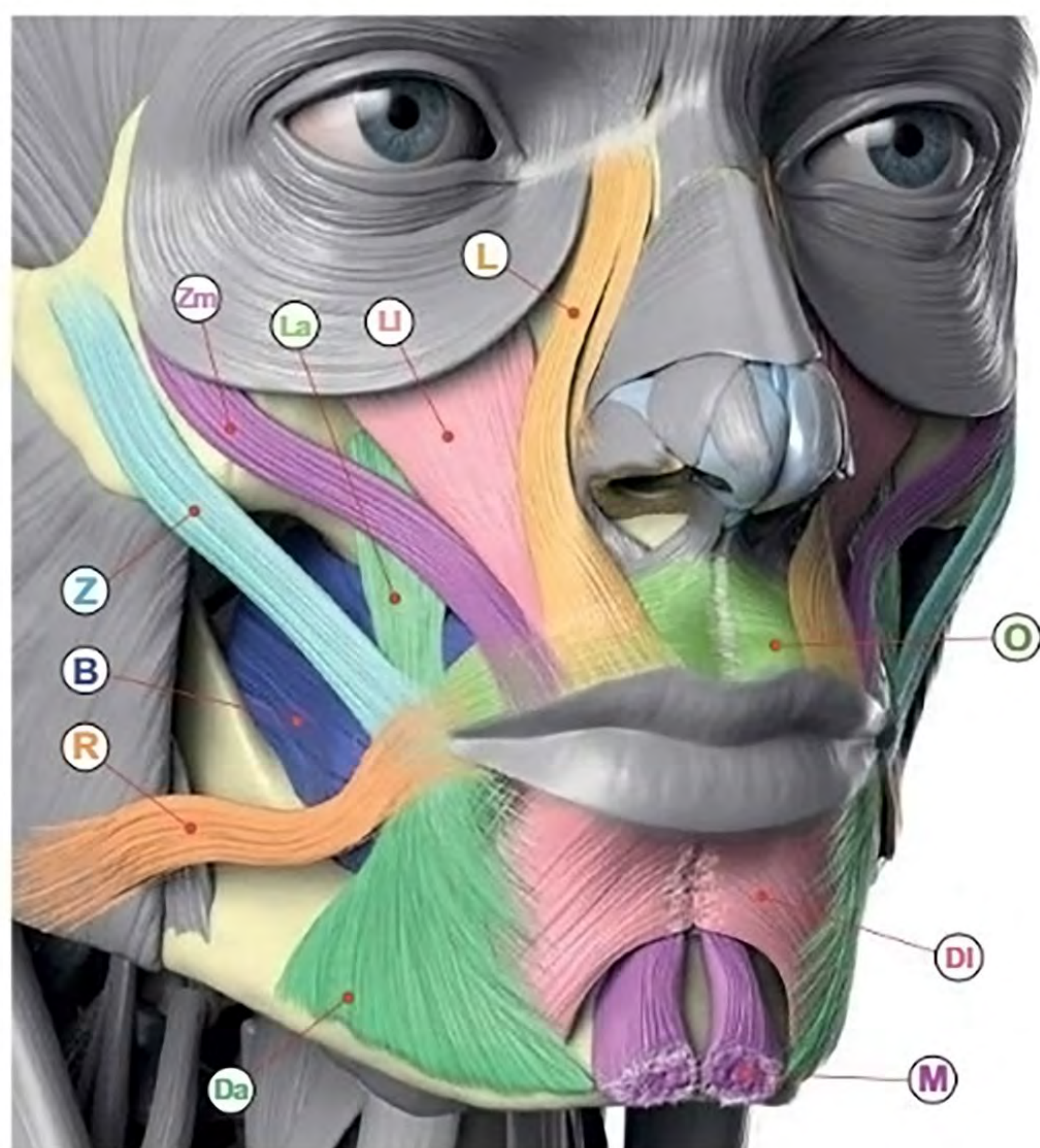

O	ORBICULARIS ORIS
L	L.L.S.A.N*
Li	LEVATOR LABII SUPERIORIS
Zm	ZYGOMATIC MINOR
Z	ZYGOMATIC MAJOR
La	LEVATOR ANGULI ORIS
B	BUCCINATOR
R	RISORIIUS
Da	DEPRESSOR ANGULI ORIS
Di	DEPRESSOR LABII INFERIORIS
M	MENTALIS

*L.L.S.A.N – Levator labii superioris alaeque nasi muscle

MUSCLES OF THE ORAL REGION

ORBICULARIS ORIS, **L.L.S.A.N***, LEVATOR LABII SUPERIORIS, ZYGOMATICUS MINOR, ZYGOMATICUS MAJOR, LEVATOR ANGULI ORIS, BUCCINATOR, RISORIIUS, DEPRESSOR ANGULI ORIS, DEPRESSOR LABII INFERIORIS, MENTALIS



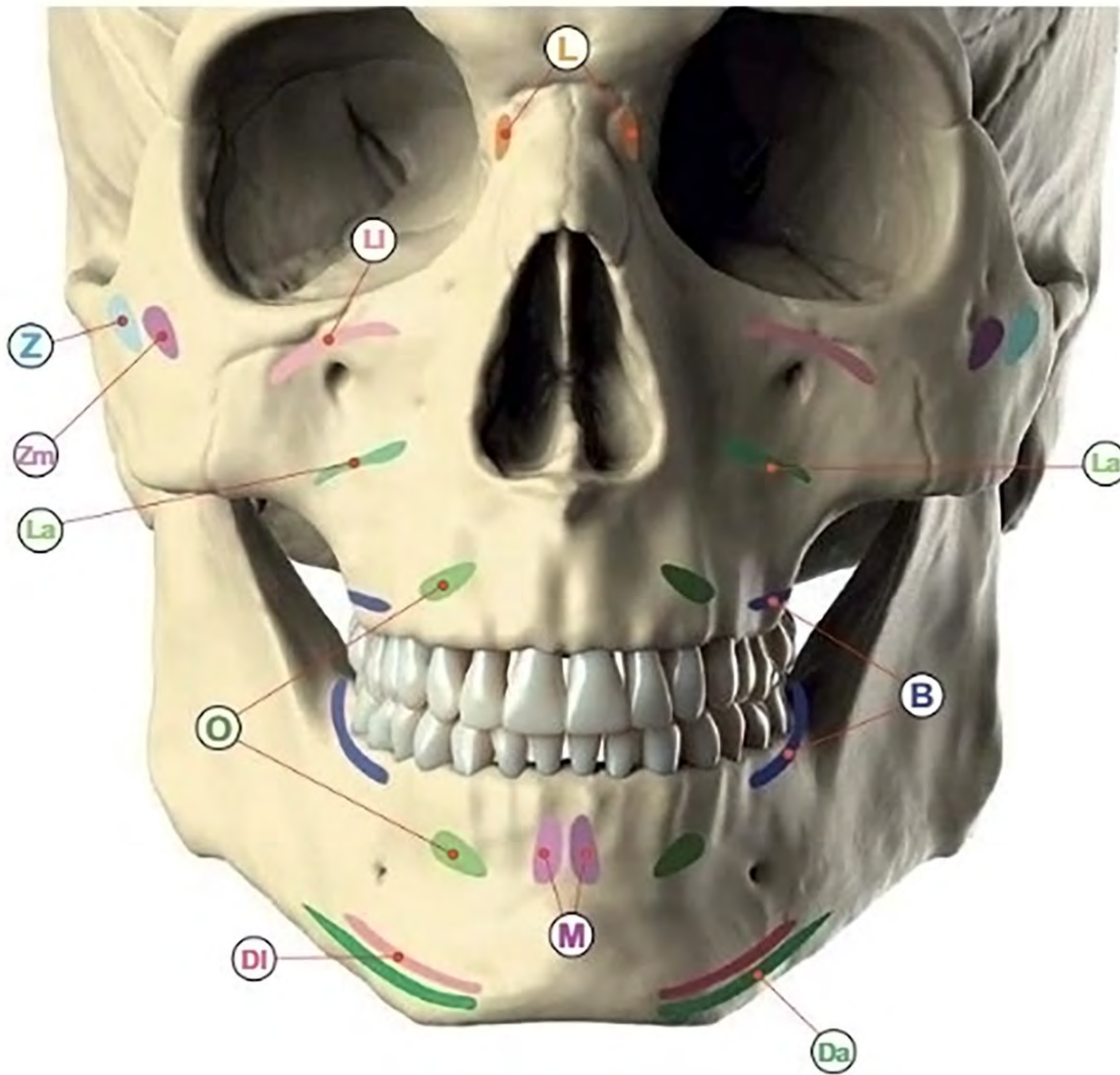

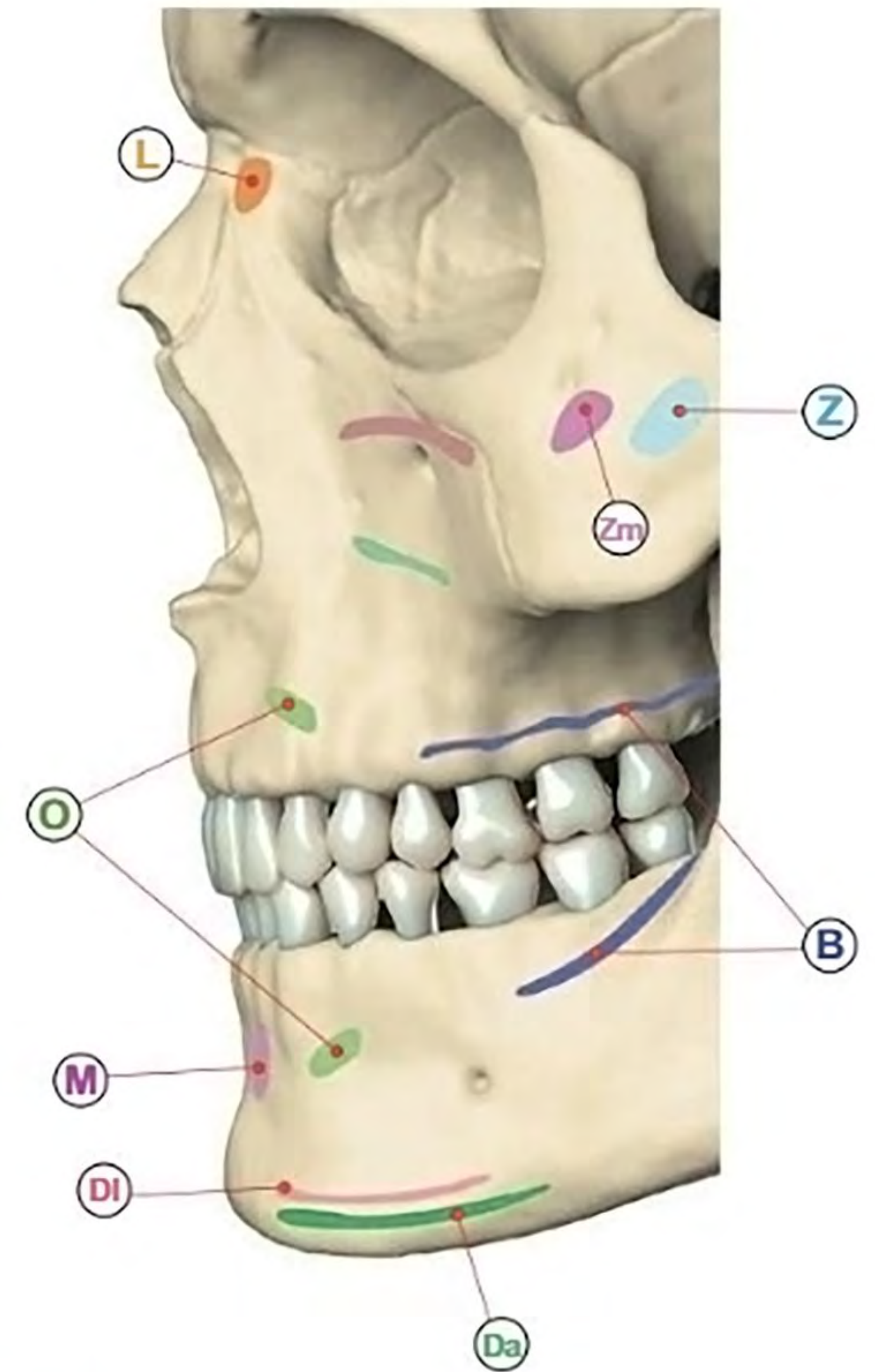

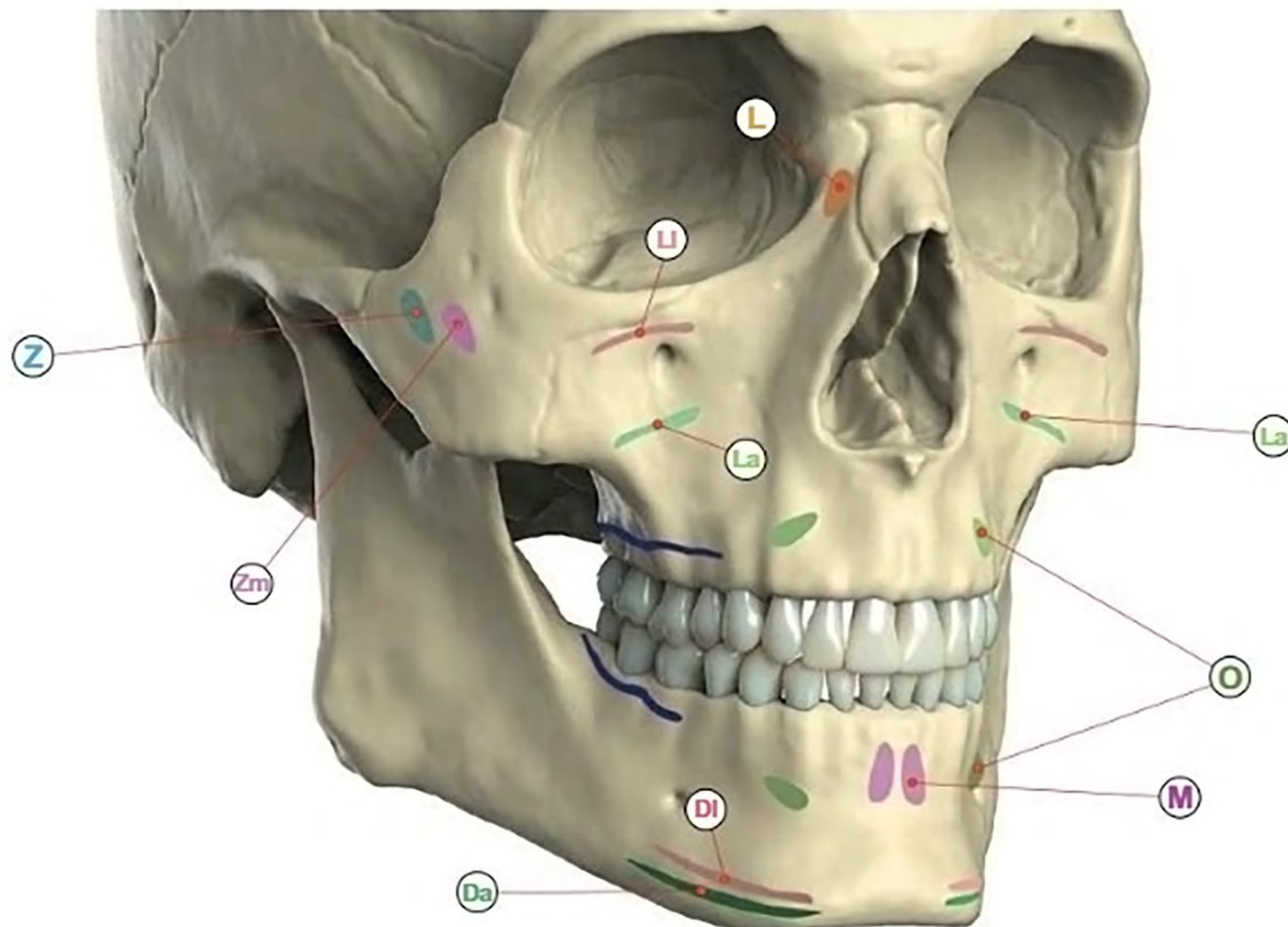

MUSCLES OF THE ORAL GROUP

ORBICULARIS ORIS, **BUCCINATOR** AND **MENTALIS** MUSCLES



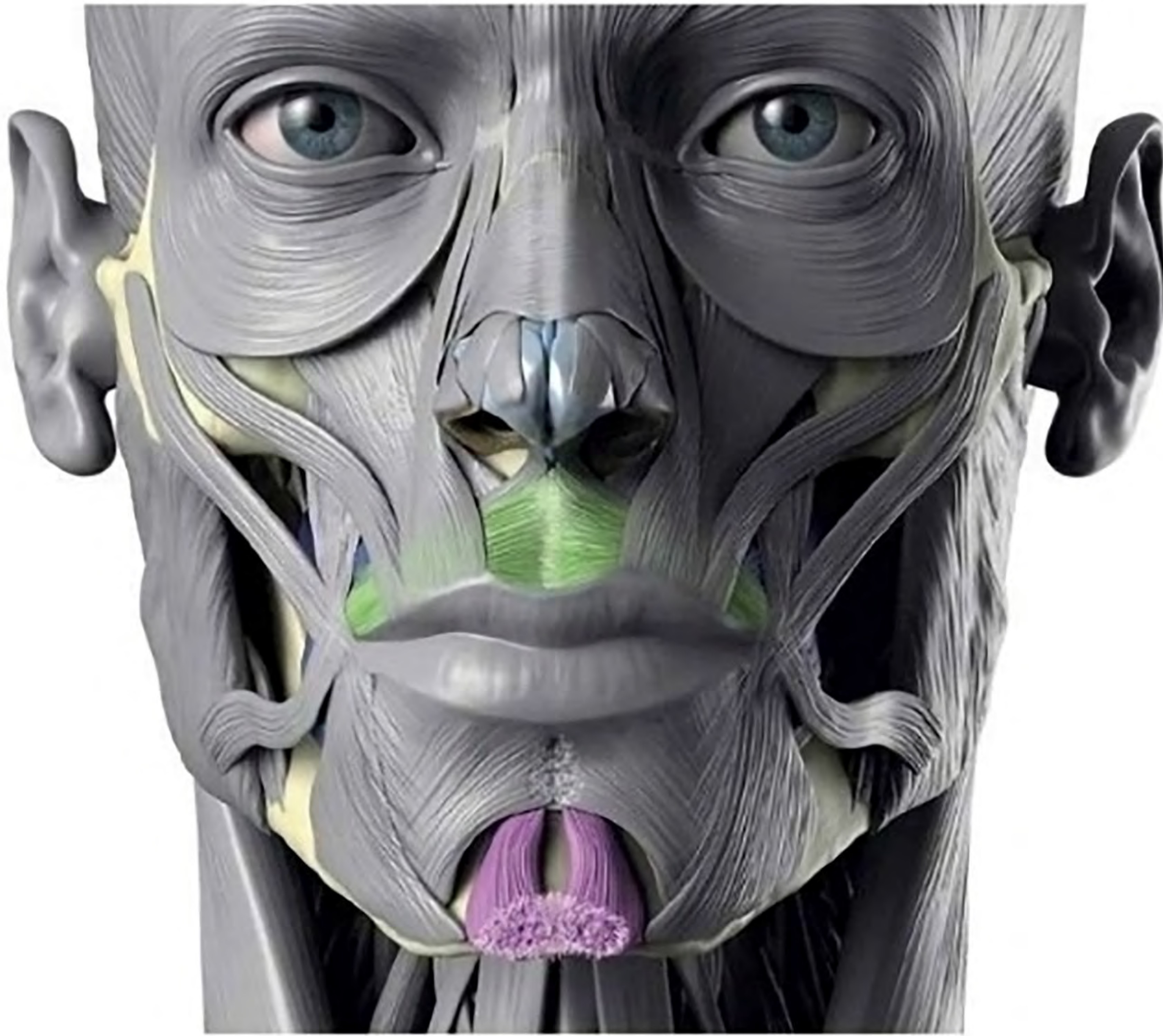

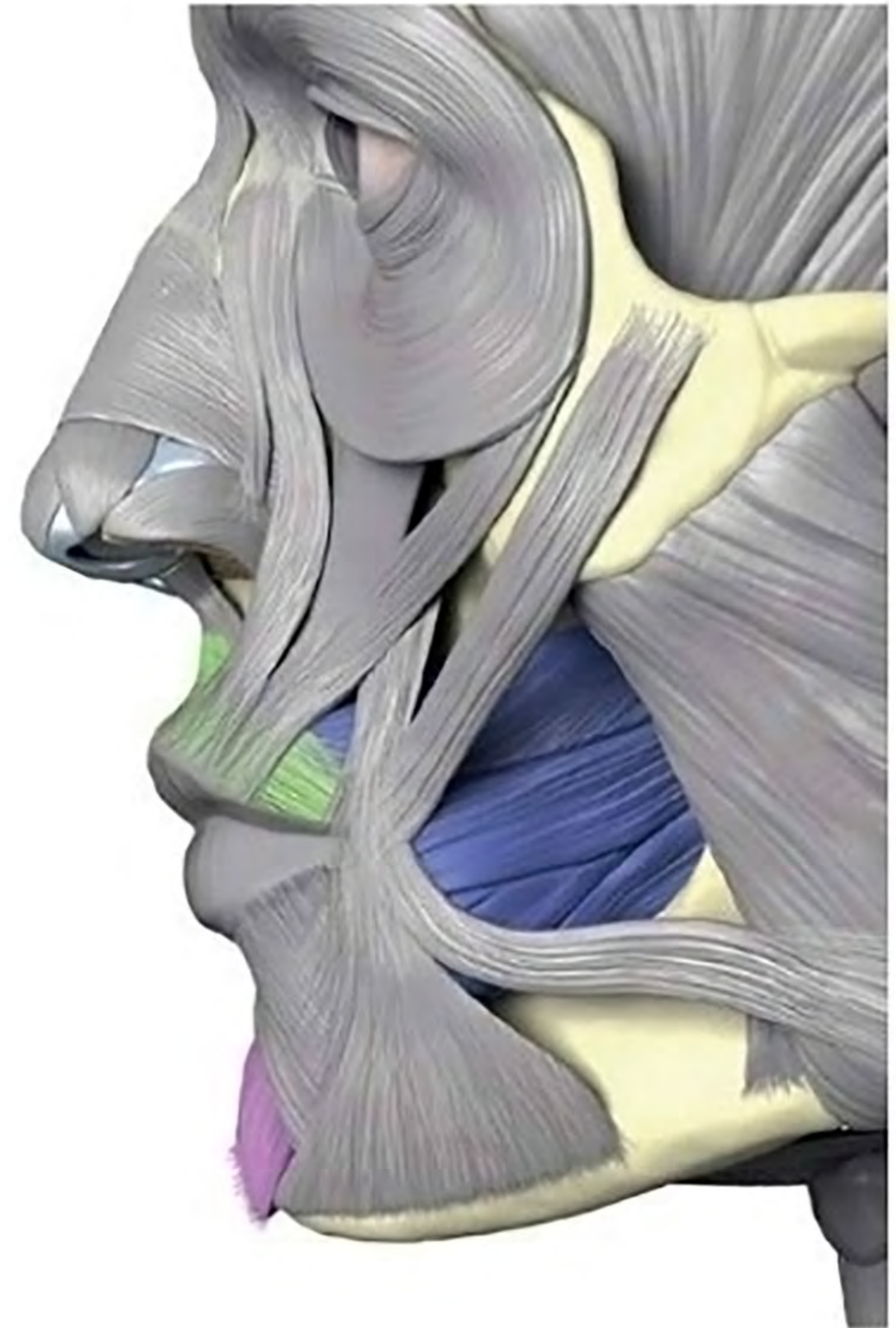

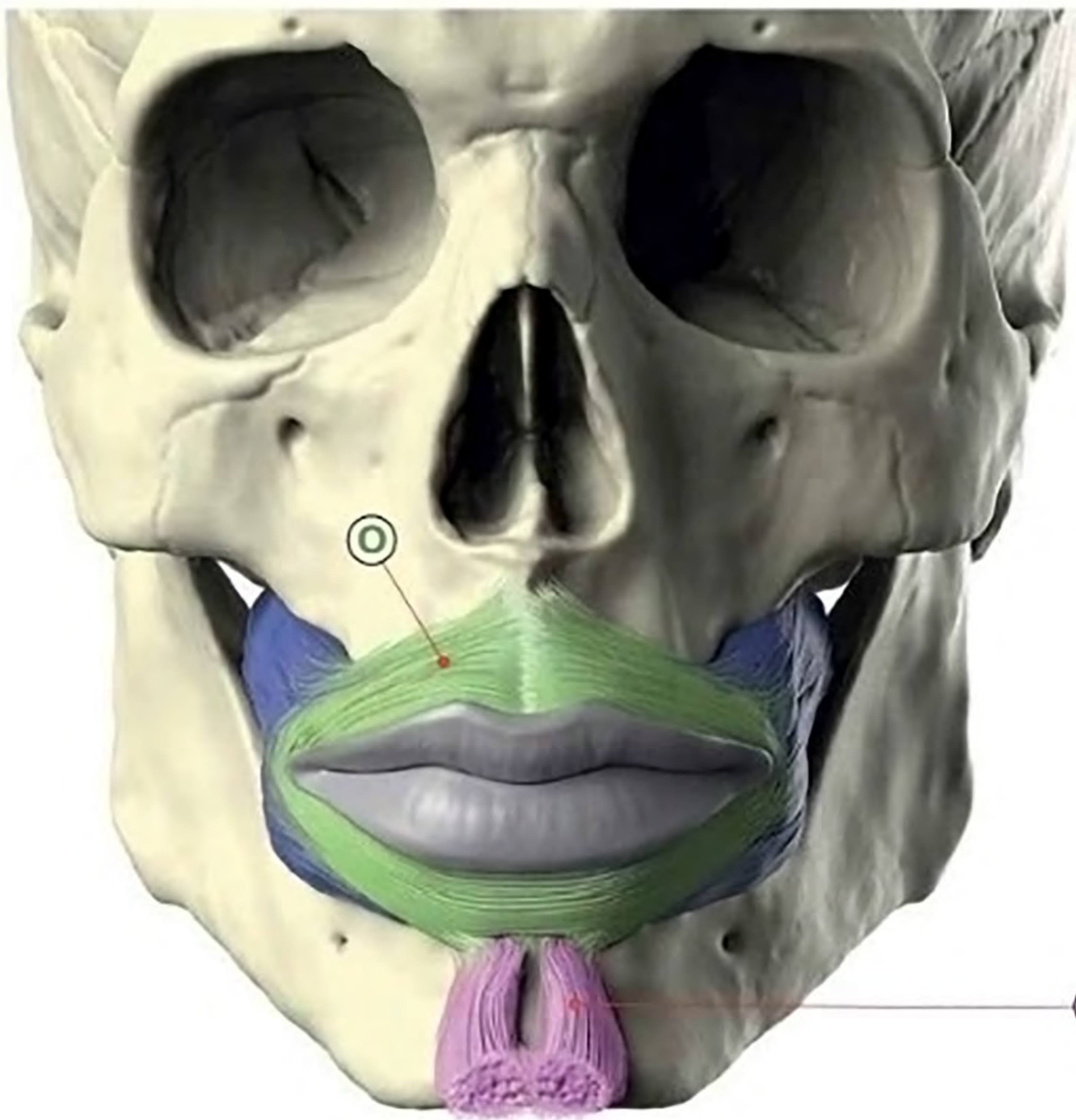

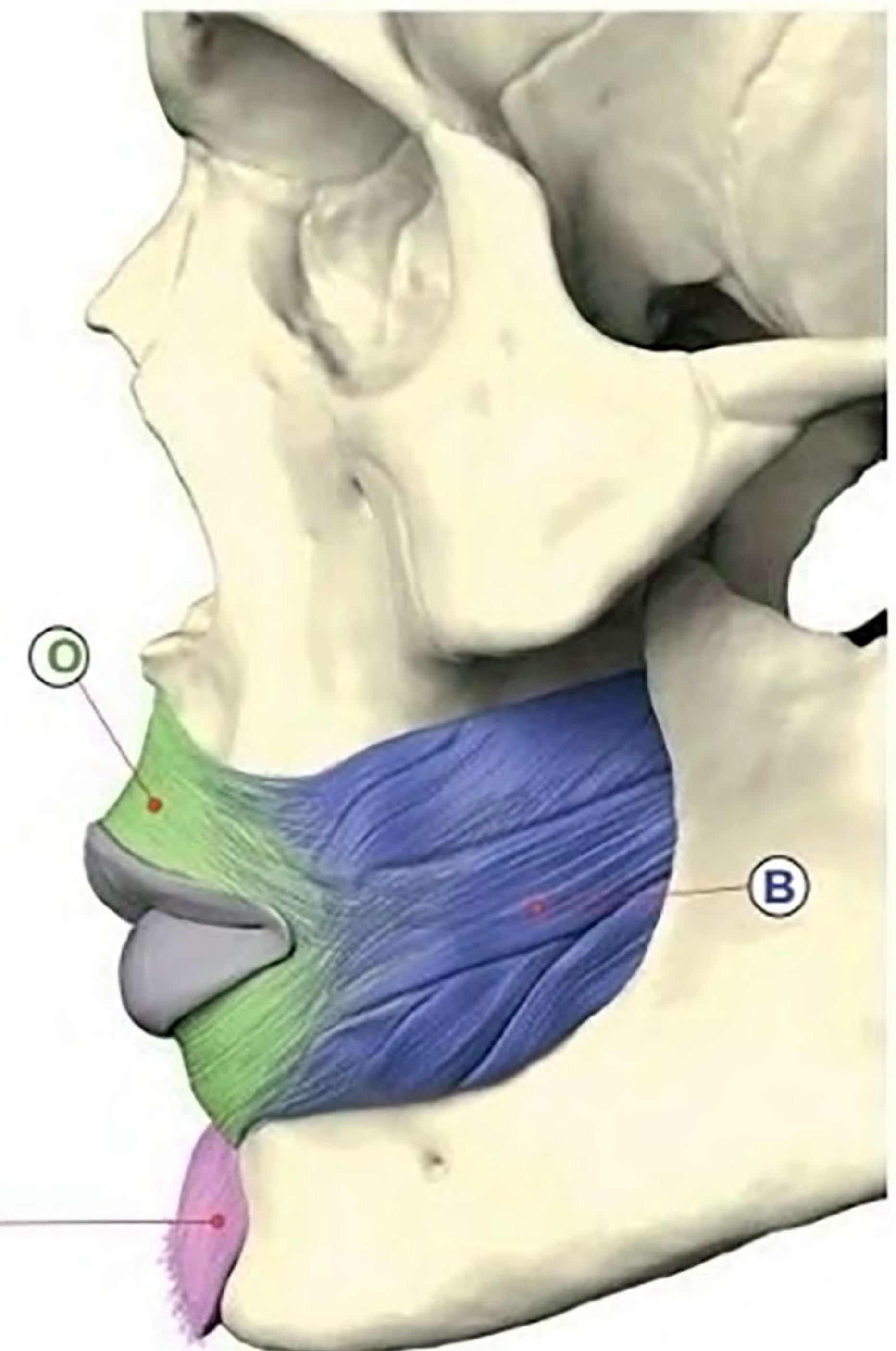

MUSCLES OF THE ORAL GROUP

ORBICULARIS ORIS, BUCCINATOR AND MENTALIS MUSCLES



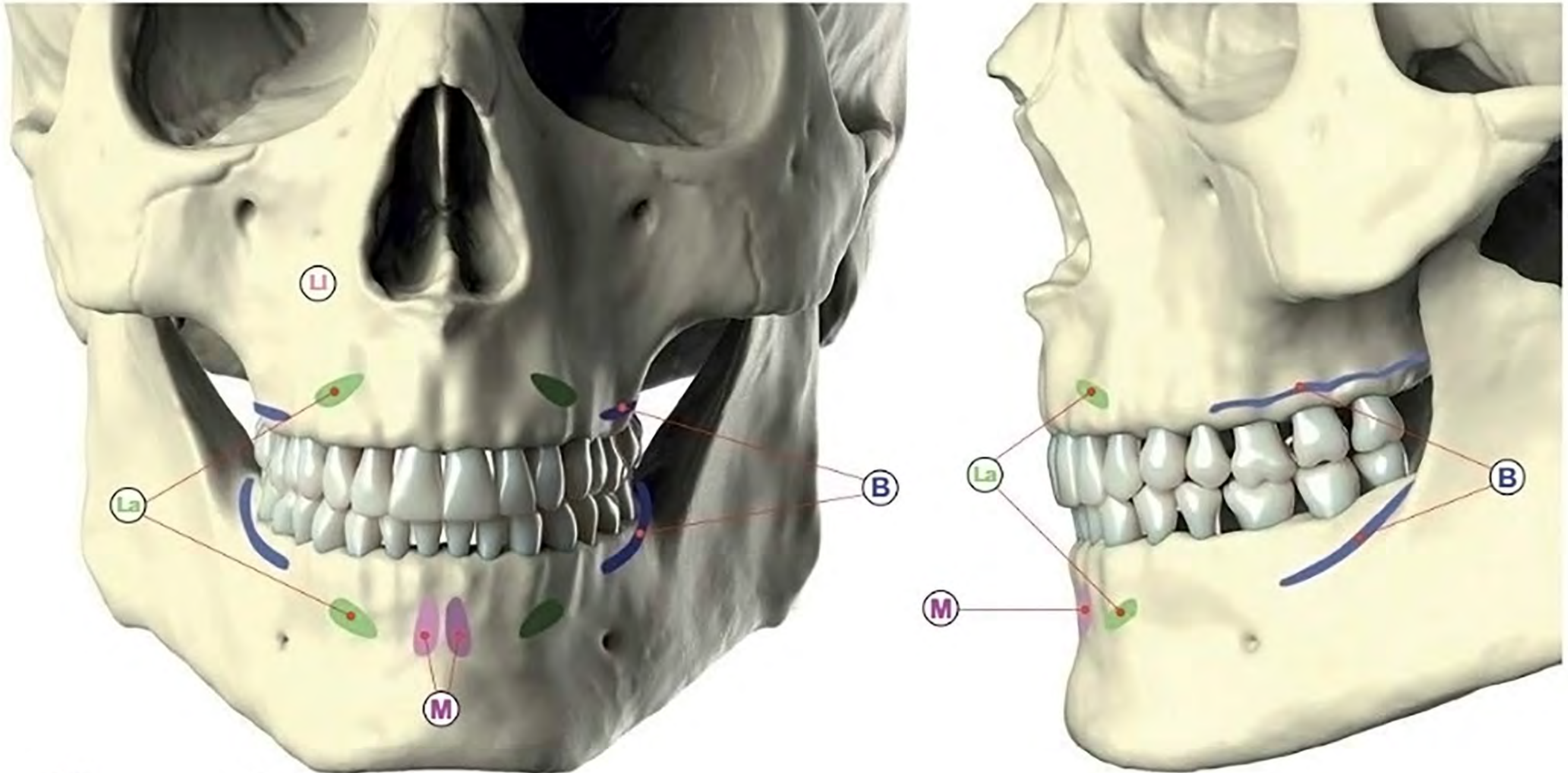

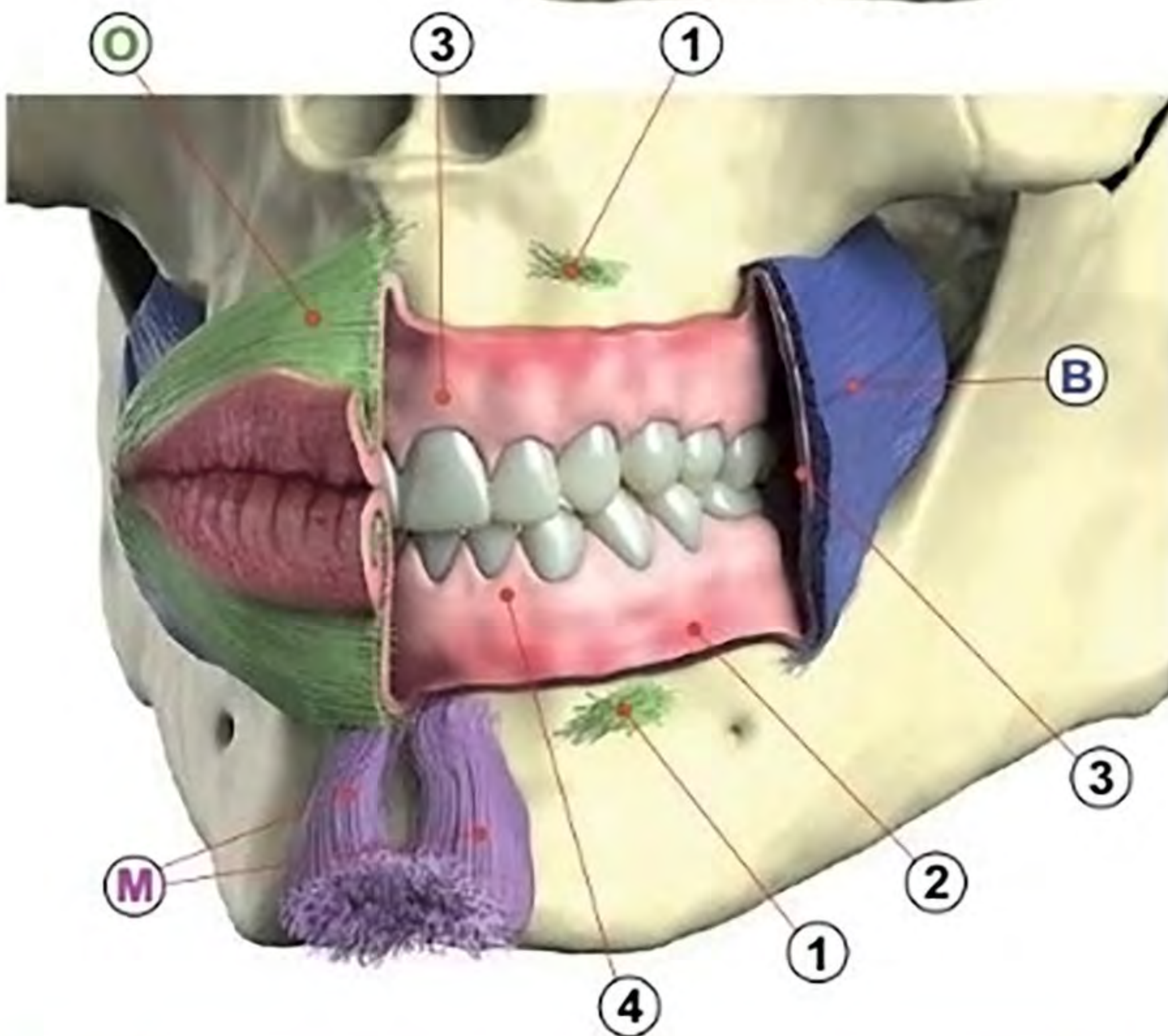

- O** ORBICULARIS ORIS
- B** BUCCINATOR
- M** MENTALIS
- 1** ORIGINS OF ORBICULARIS ORIS
- 2** ALVEOLAR MUCOSA
- 3** ALVEOLAR MUCOSA
- 4** GINGIVA

NAME: **ORBICULARIS ORIS**

ANCHOR ORIGIN: MAXILLA, MANDIBLE

WIRE INSERTION: IN THE LIPS

DIRECTION ACTION: KISSING, PUCKERING AND PRESSING LIPS AGAINST THE TEETH, CLOSING THE MOUTH

NAME: **MENTALIS**

ANCHOR ORIGIN: INCISOR FOSSA OF MANDIBLE

WIRE INSERTION: SKIN OF THE CHIN

DIRECTION ACTION: RAISES AND WRINKLES THE SKIN OF THE CHIN, THUS ELEVATING THE LOWER LIP

NAME: **BUCCINATOR**

ANCHOR ORIGIN: ALVEOLAR PROCESSES OF THE MAXILLA AND MANDIBLE

WIRE INSERTION: ORBICULARIS ORIS

DIRECTION ACTION: COMPRESSES THE CHEEKS AGAINST THE TEETH, USED IN BLOWING, SUCKING, ASSISTING IN MASTICATION

MUSCLES OF THE ORAL GROUP

ORBICULARIS ORIS

ORBICULARIS ORIS (O) MUSCLE CONTROLS MOVEMENTS OF THE MOUTH AND LIPS. SPECIFICALLY IT ENCIRCLES THE MOUTH, ORIGINATING FROM THE MAXILLA (upper jaw (1)) AND MANDIBLE (lower jaw (2)) THE MUSCLE INSERTS DIRECTLY INTO THE LIPS.



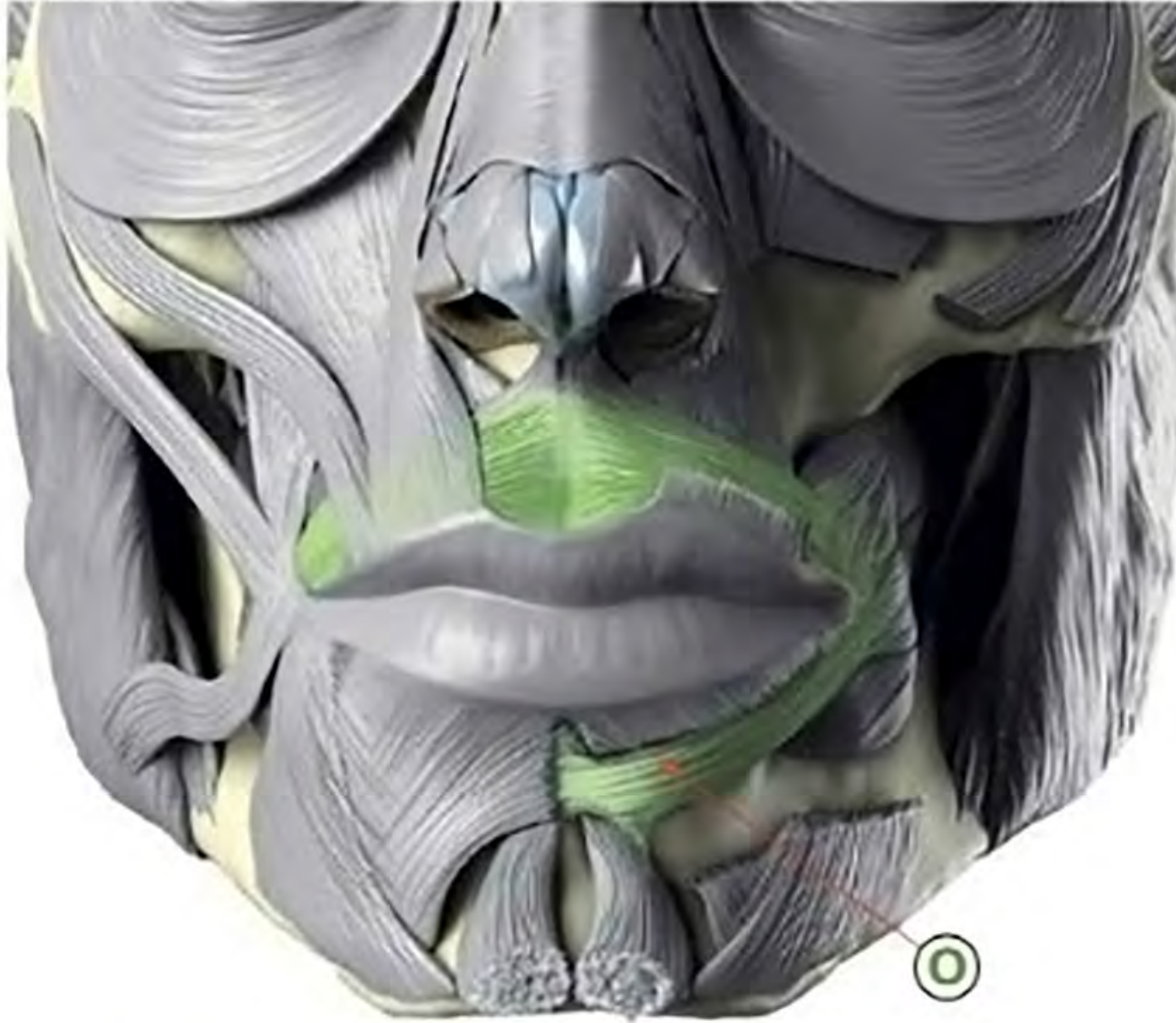

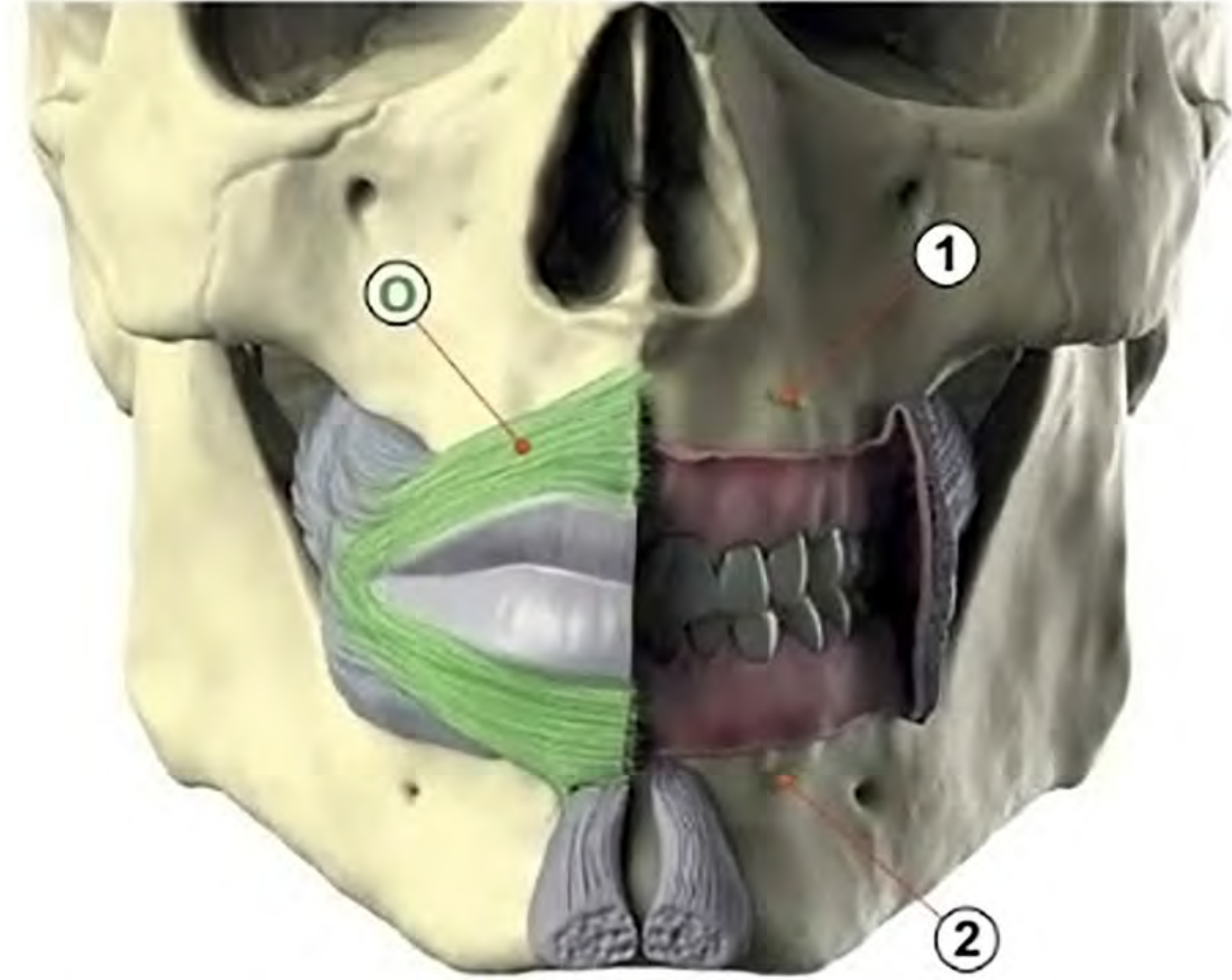

THE **ORBICULARIS ORIS (O)** IS A CIRCULAR MUSCLE AROUND THE MOUTH THAT CLOSES AND COMPRESSES THE LIPS. IT IS NOT A SPHINCTER MUSCLE, ALTHOUGH IT GIVES THE APPEARANCE OF ONE. IT IS MADE OF MULTIPLE STRATA OF MULTIPLE AXES OF MUSCULAR FIBERS SURROUNDING THE ORIFICE OF THE MOUTH. A CONSIDERABLE NUMBER OF ITS FIBERS INTERMINGLE WITH **BUCCINATOR (B)** MUSCLE FIBERS AND FORM THE DEEPER STRATUM OF THE **ORBICULARIS ORIS (O)**.

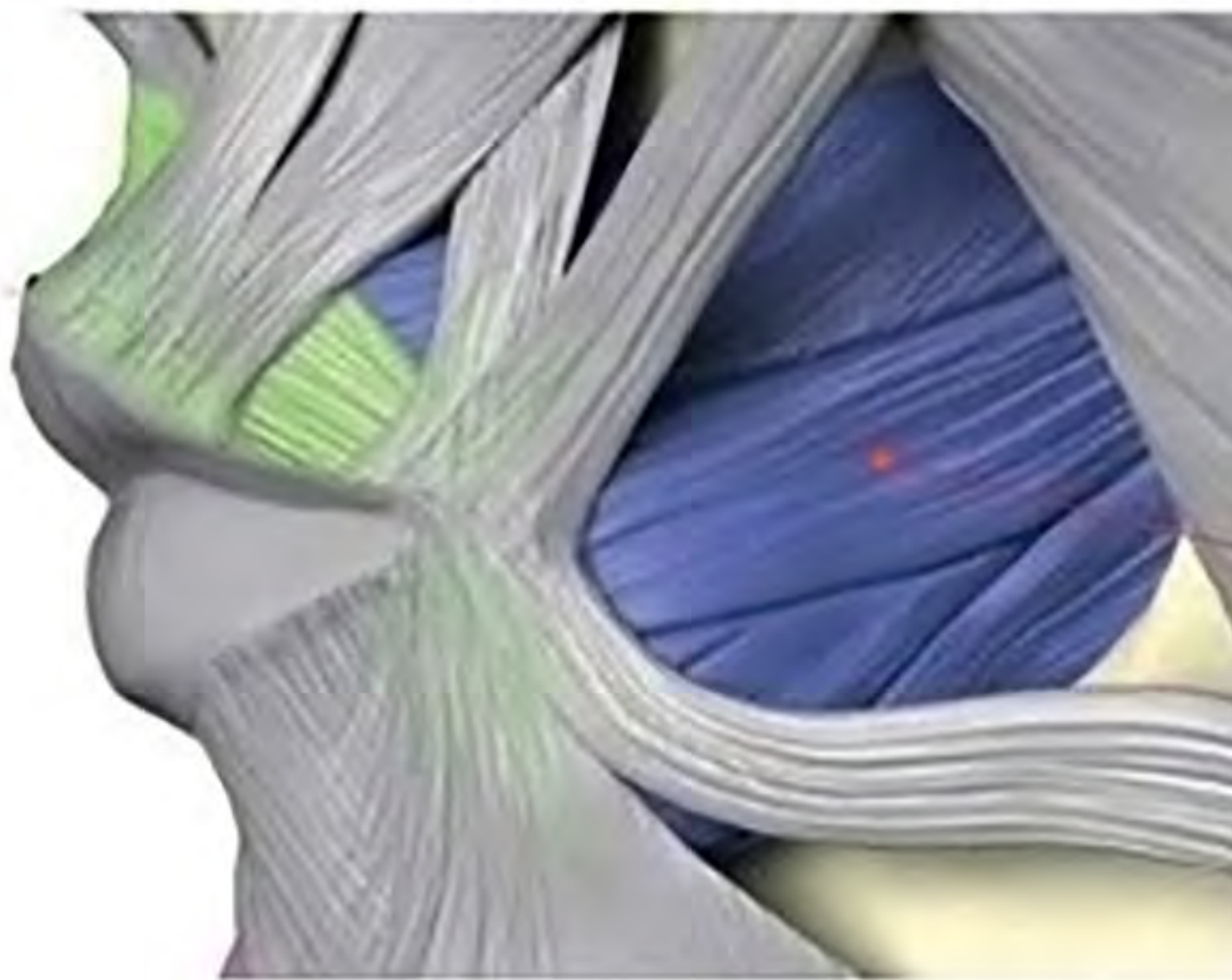

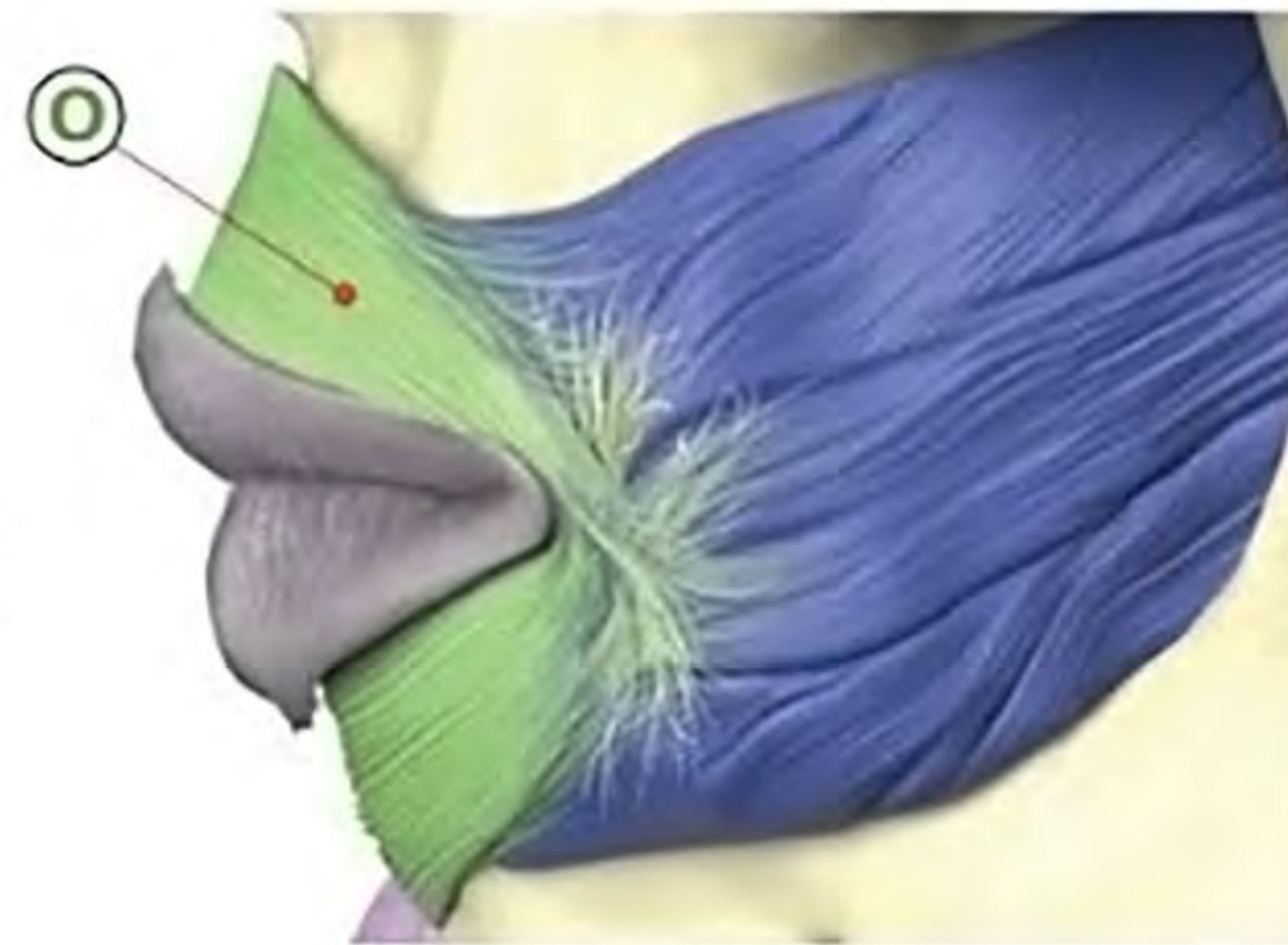

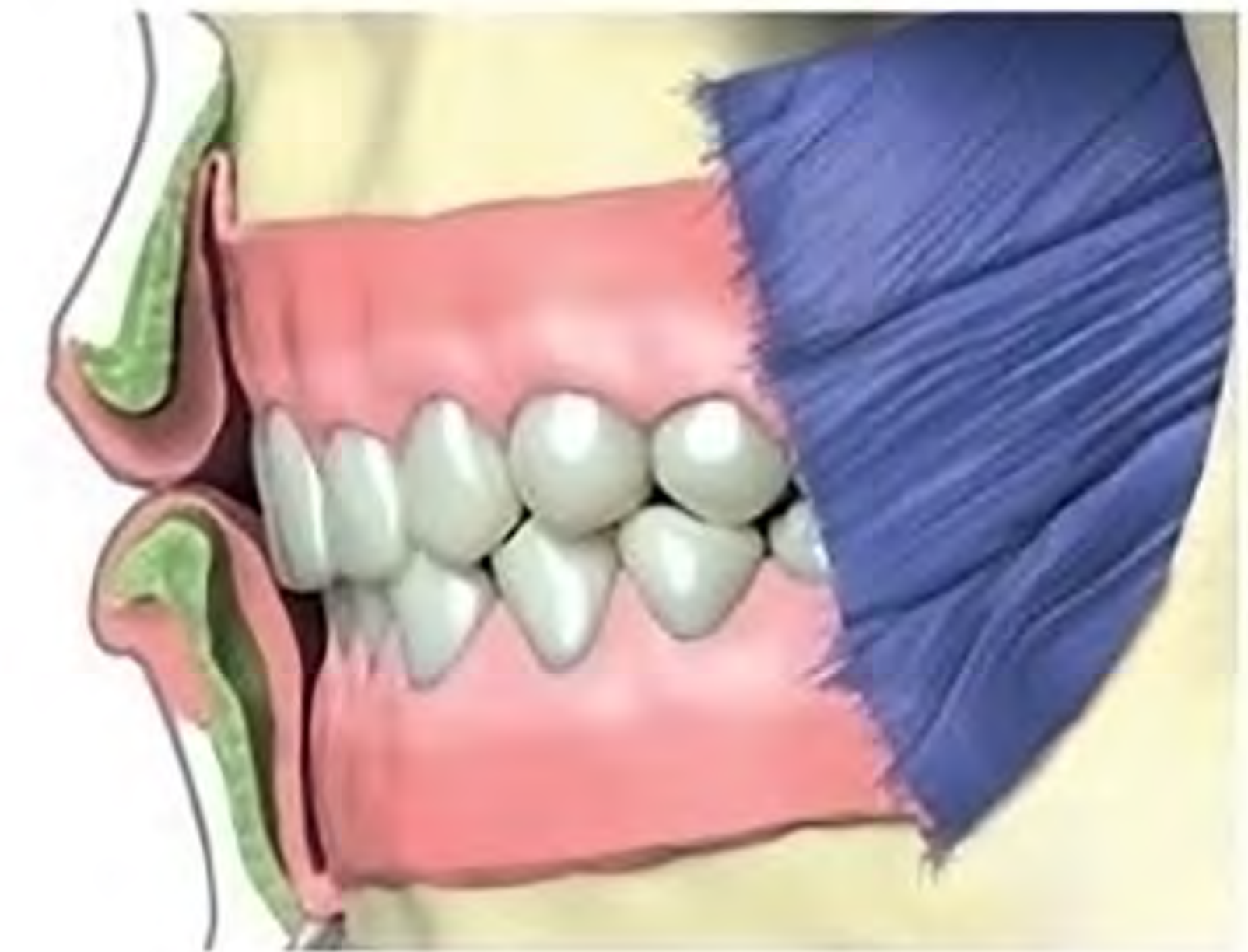

THE **ORBICULARIS ORIS** MUSCLE IS ONE OF THE MIMETIC, OR FACIAL EXPRESSION, MUSCLES THAT ARE FOUND IN ALL MAMMALS. IN HUMANS IT IS A COMPLEX, MULTI-LAYERED MUSCLE THAT ATTACHES VIA A THIN, SUPERFICIAL MUSCULOAPONEUROTIC SYSTEM TO THE DERMIS OF THE UPPER AND LOWER LIPS, AND SERVES AS AN ATTACHMENT FOR MANY **OTHER** MUSCLES OF THE ORAL REGION.

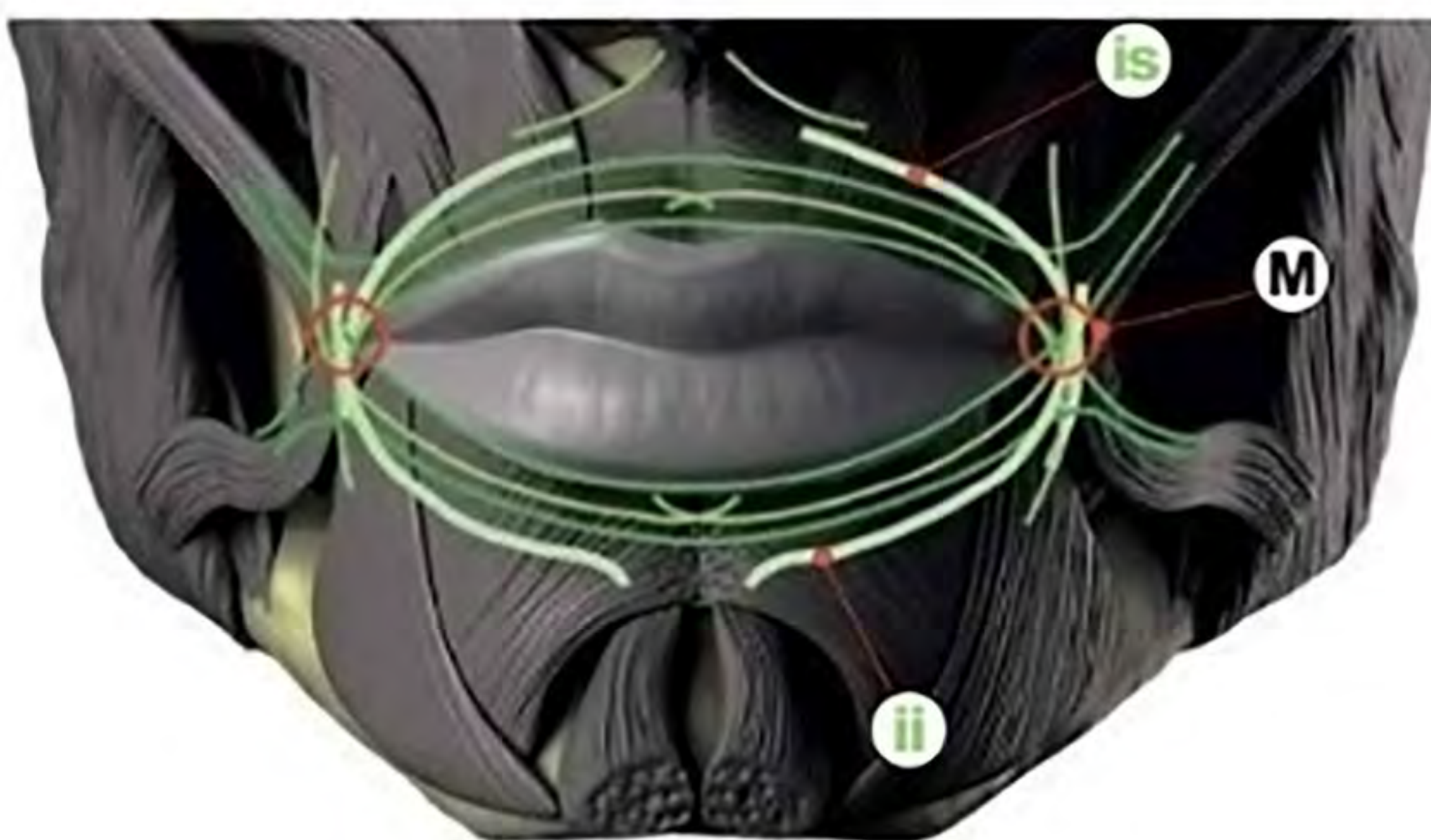

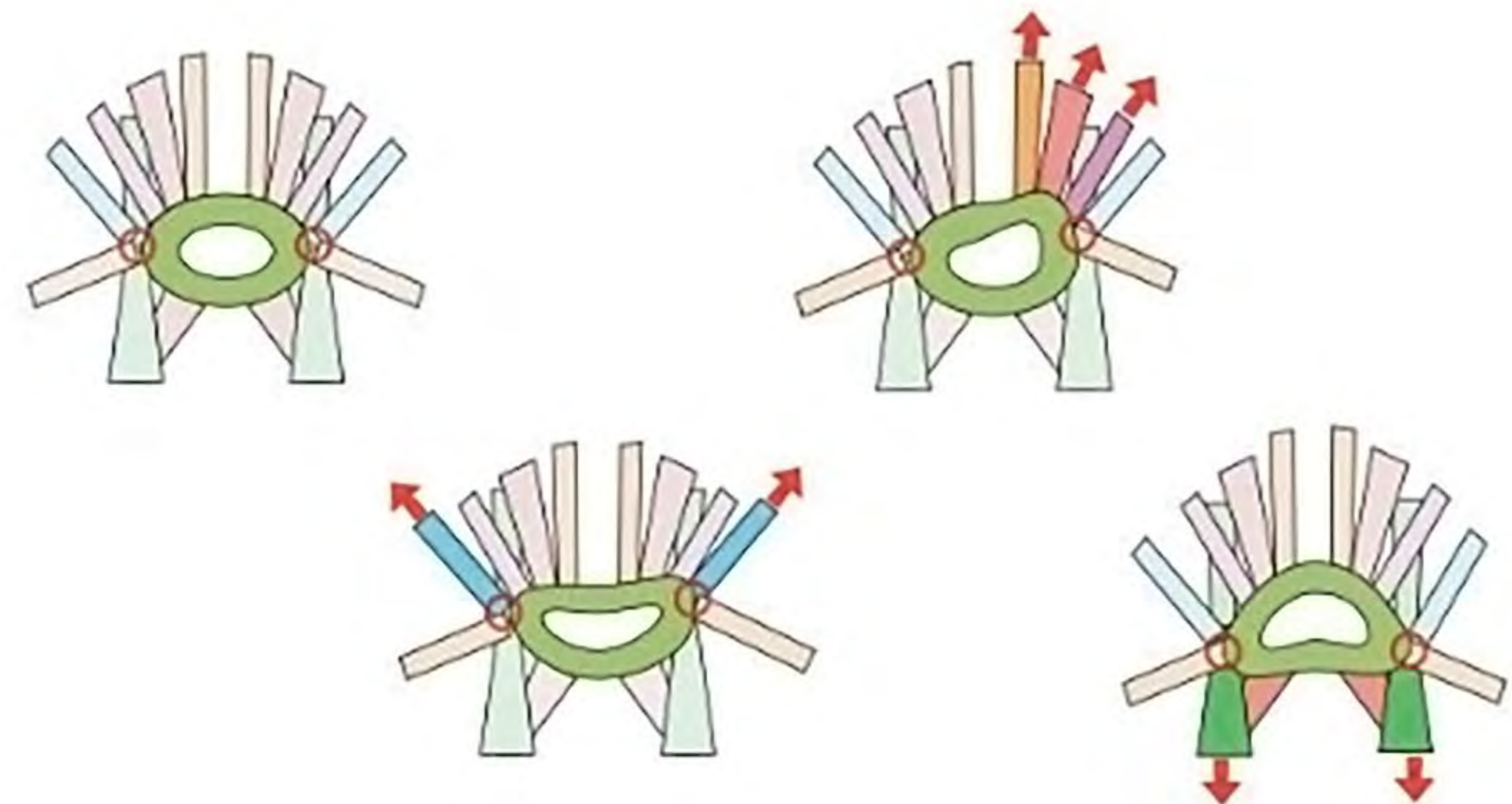

MUSCLES OF THE ORAL GROUP

ACTION UNIT 18 (Lip Pucker): **ORBICULARIS ORIS** AND **MENTALIS** MUSCLES

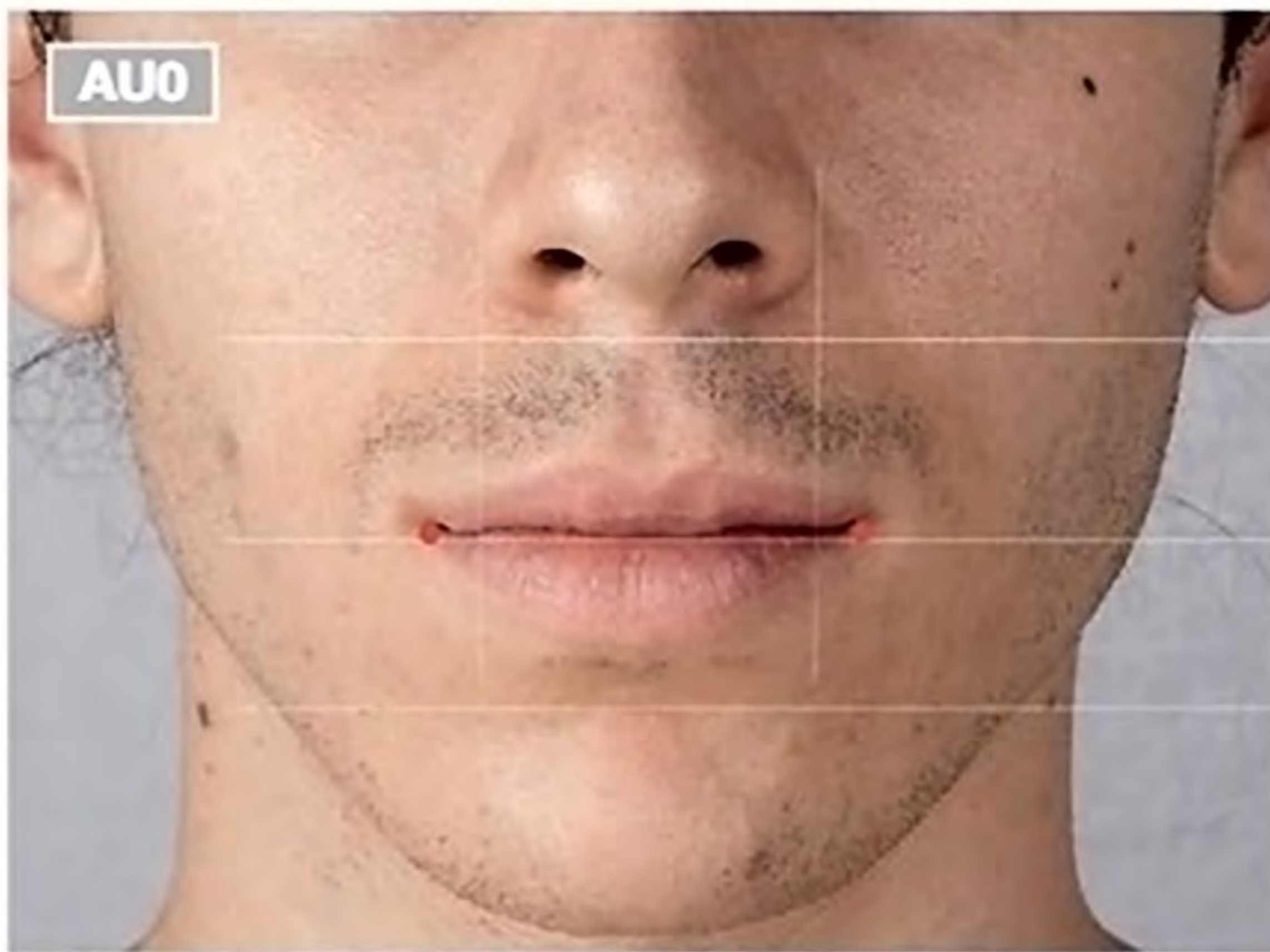

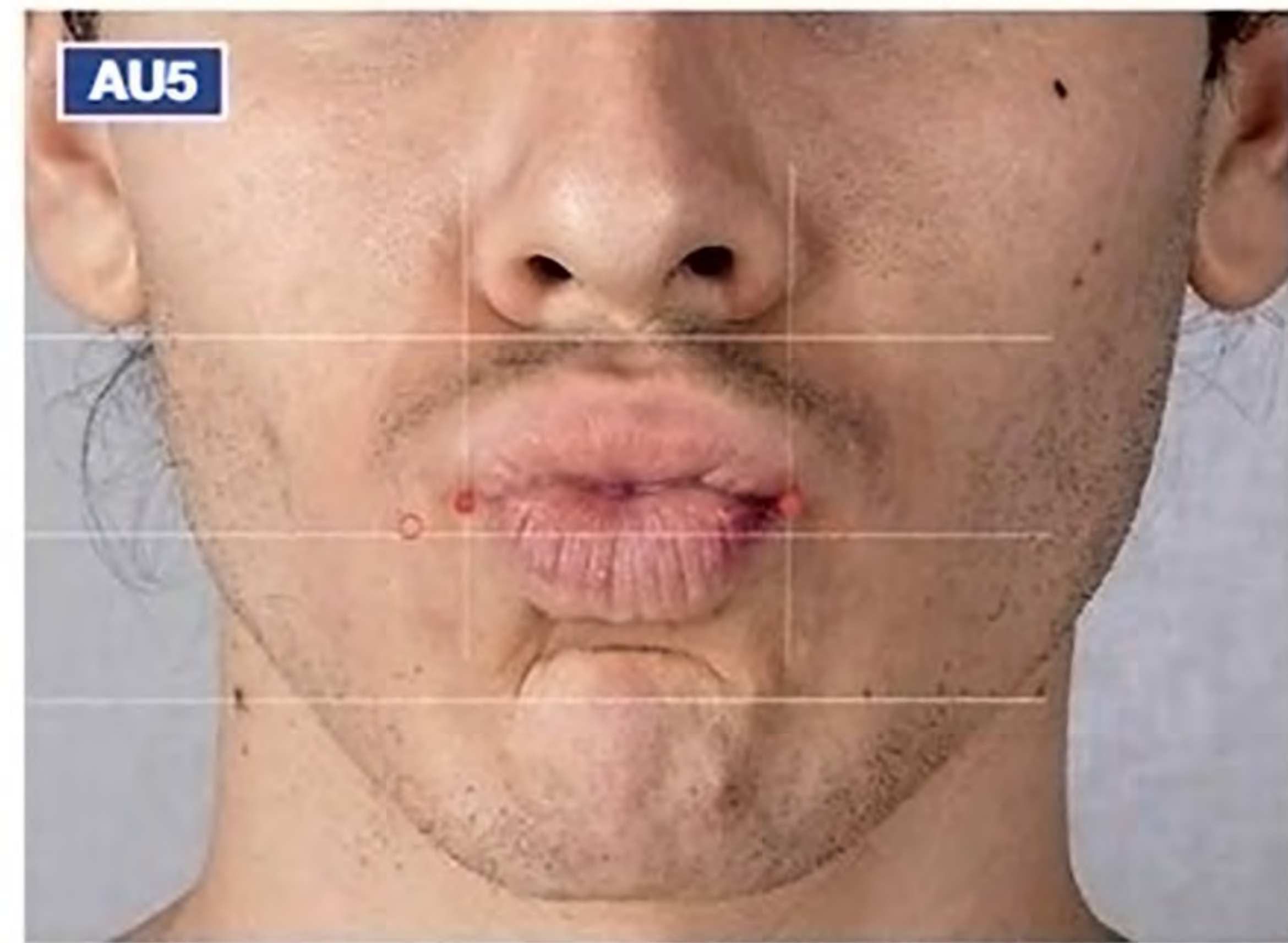

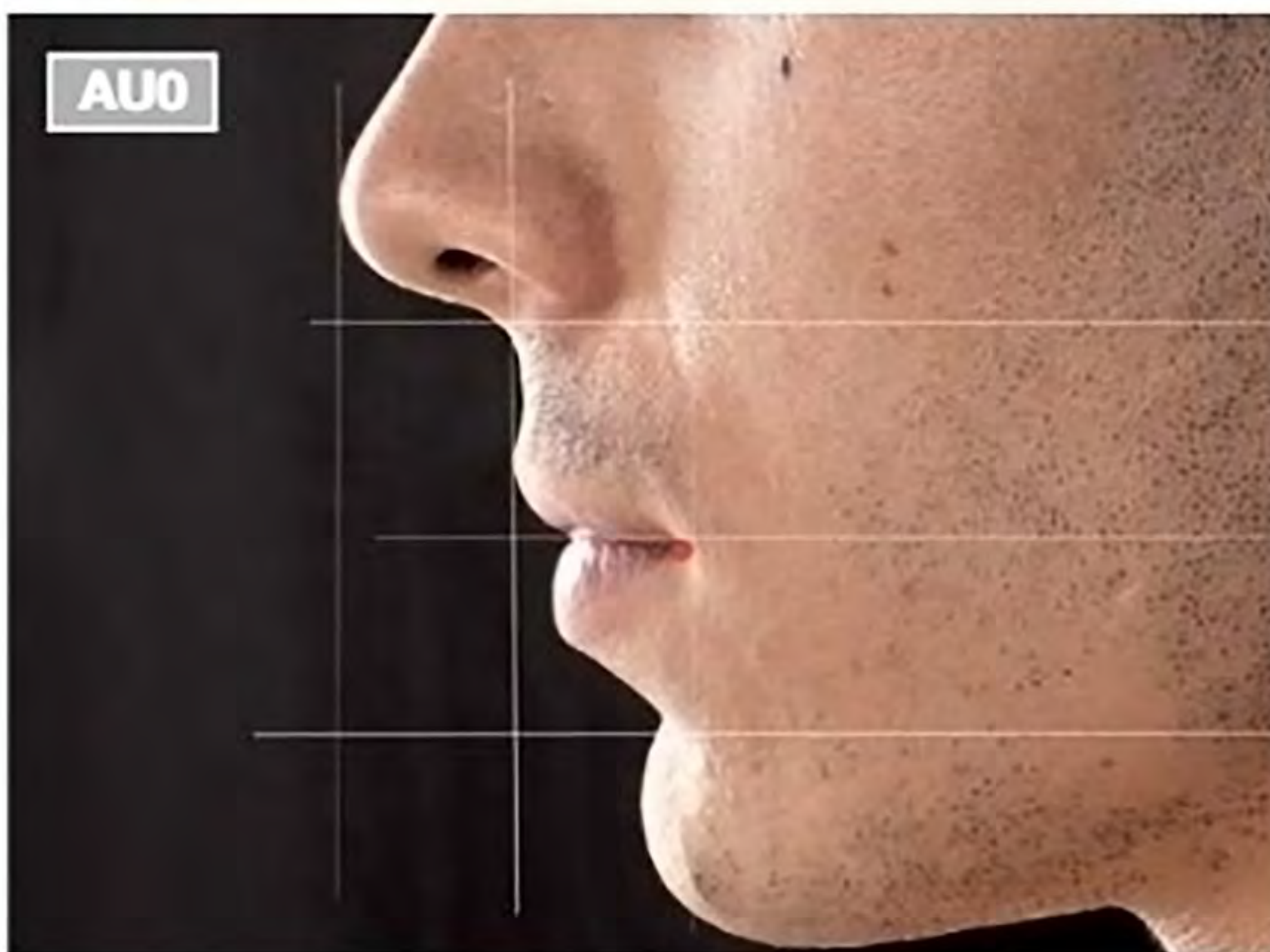

MUSCLE FIBERS THAT PUCKERS THE LIPS ARE CALLED **INCISIVUS LABII SUPERIORIS** (is) AND **INFERIORIS** (ii) THEY CAN ACT INDEPENDENTLY. (is) IS PULLING THE MODIOLUS OBLIQUELY UPWARD AND MEDIALY AND (ii) AND PULLS IT DOWNWARD AND MEDIALY. USUALLY, ALL FOUR PARTS WORK TOGETHER TO PULL BOTH THE **MODIOLUS (M)** MUSCLES MEDIALY (toward each other), WHICH ROUNDS OUT THE MOUTH AND PUCKERS THE LIPS FOR KISSING OR WHISTLING.



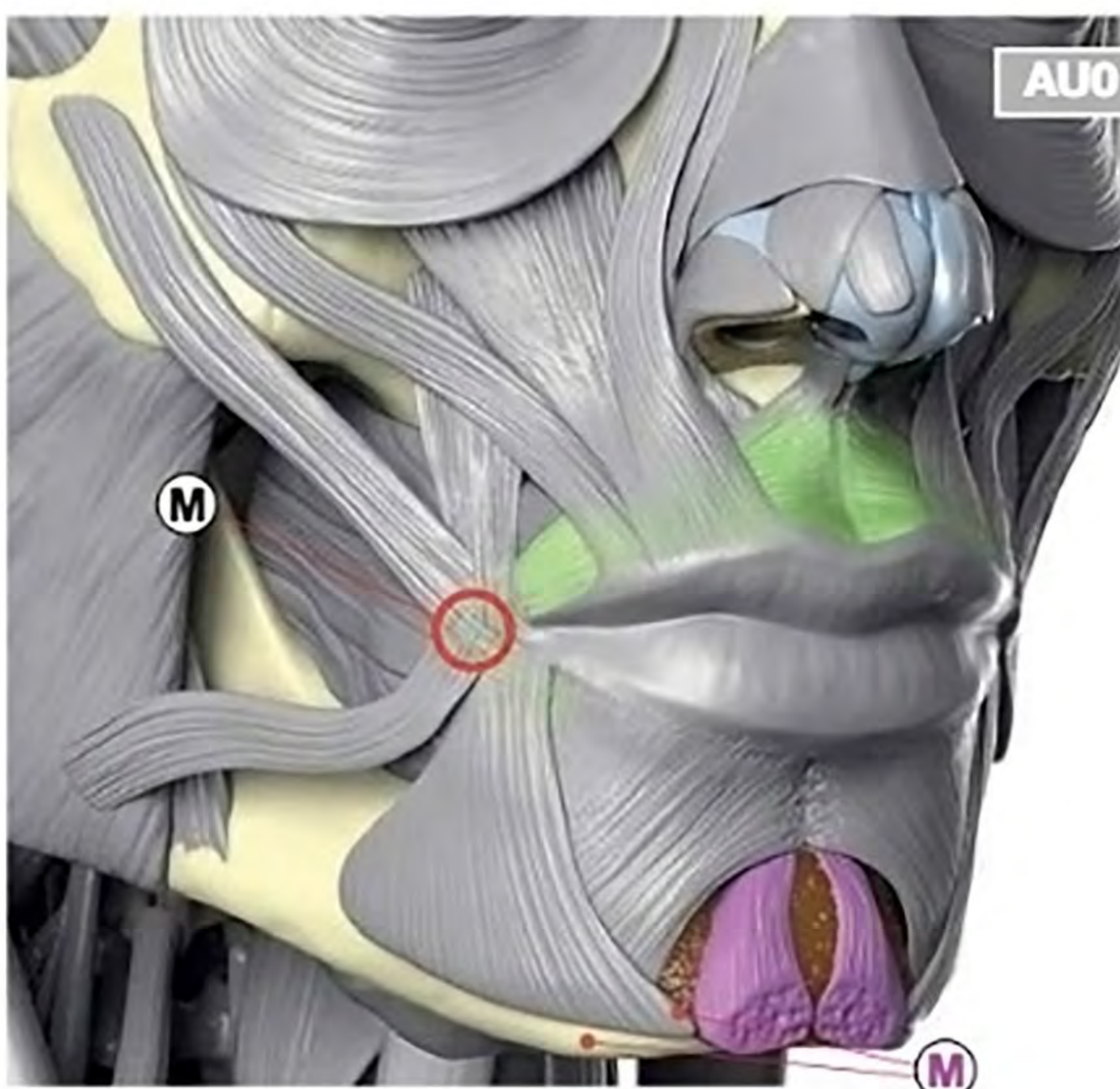

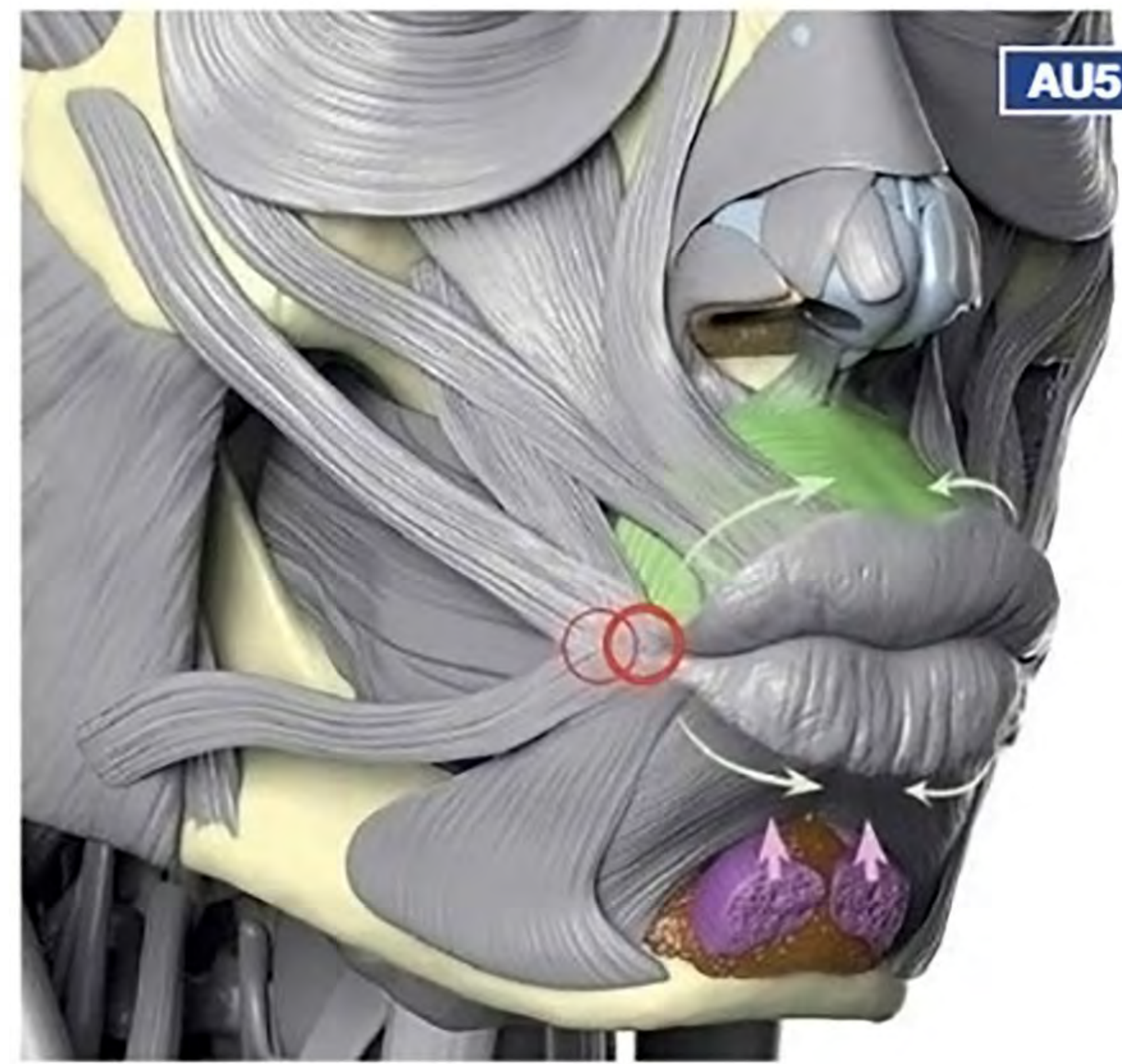

MUSCLES OF THE ORAL GROUP

ACTION UNIT **23** (Lip Tightener): **ORBICULARIS ORIS** AND **MENTALIS** MUSCLES



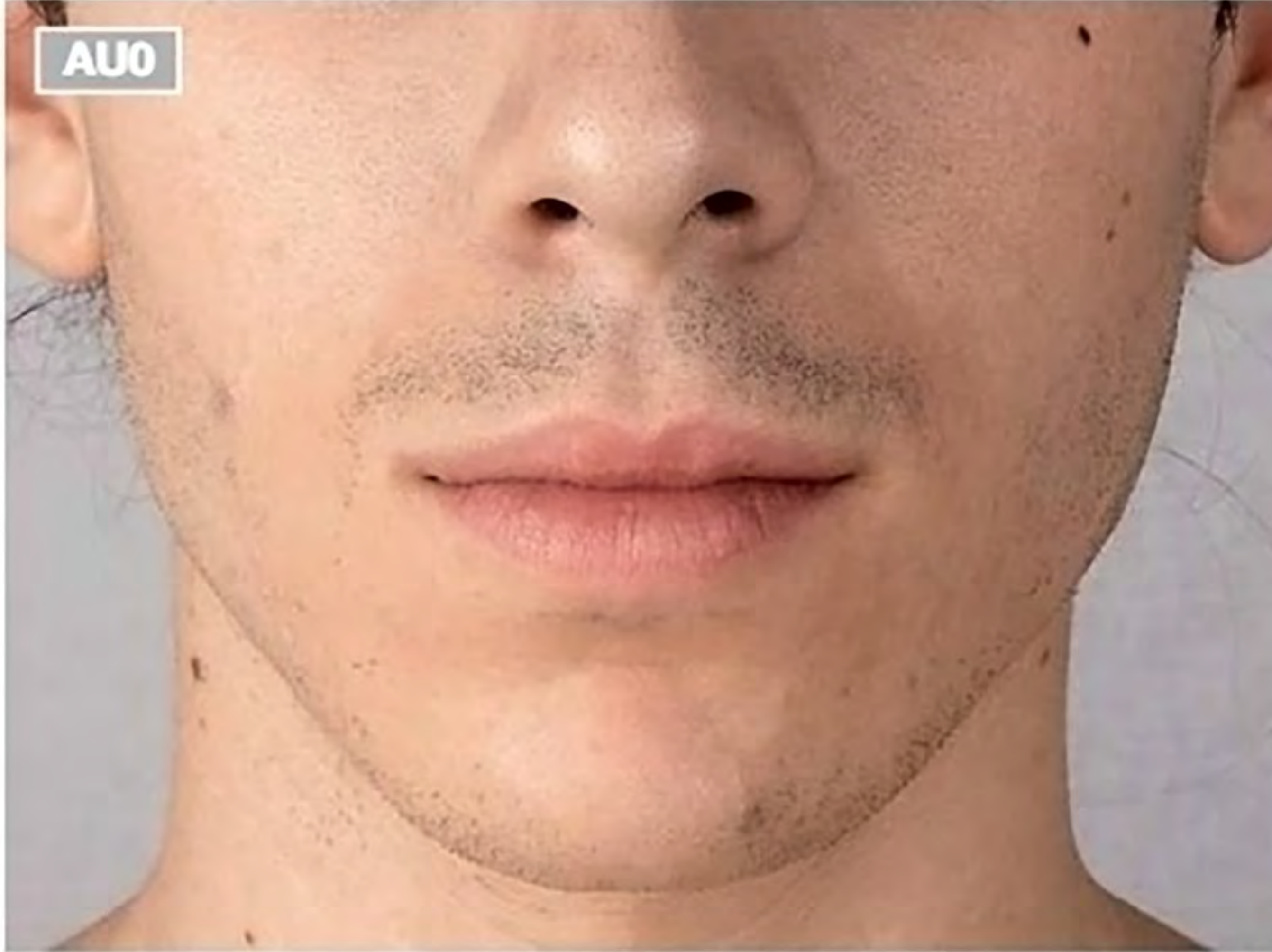

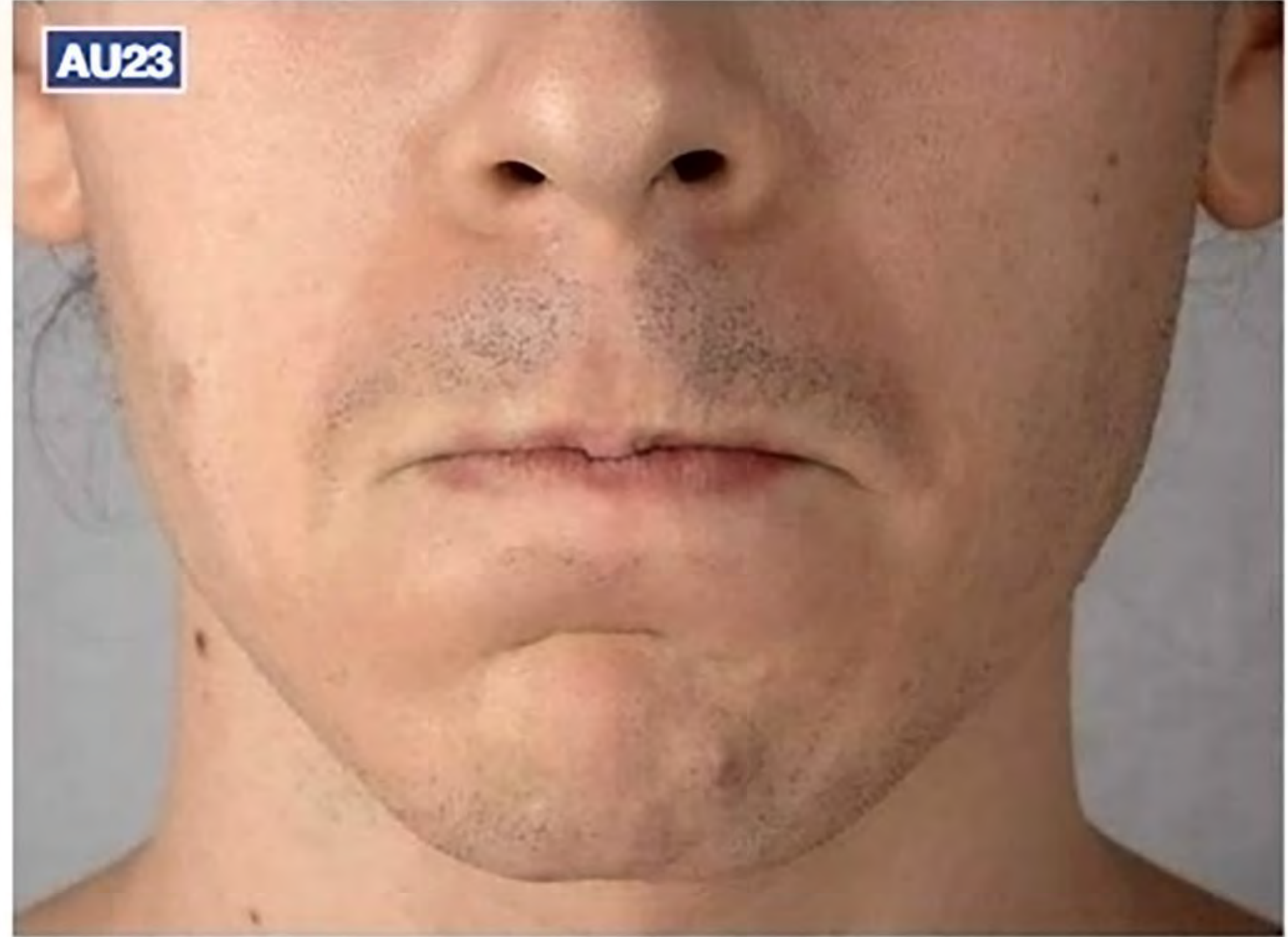

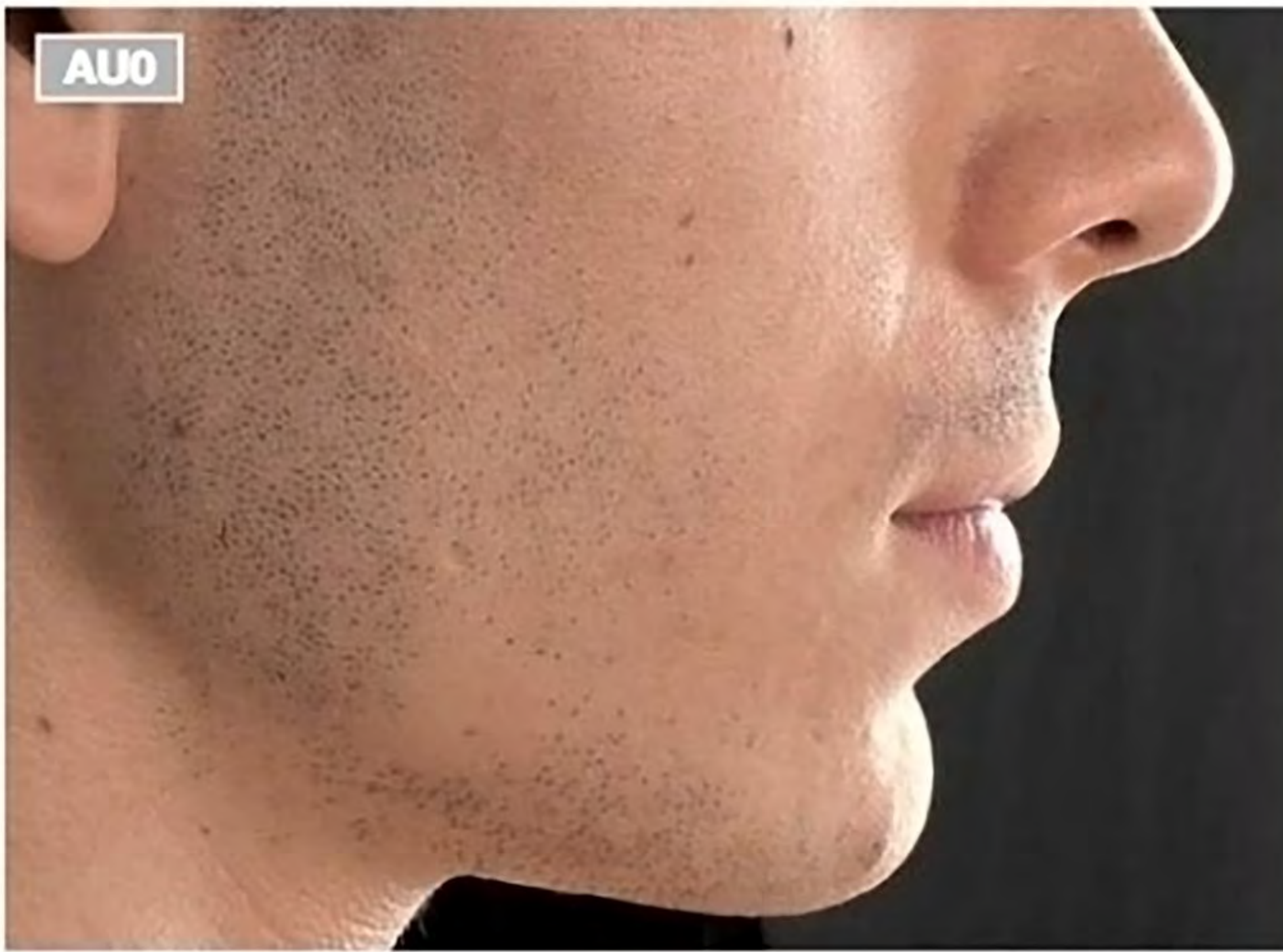

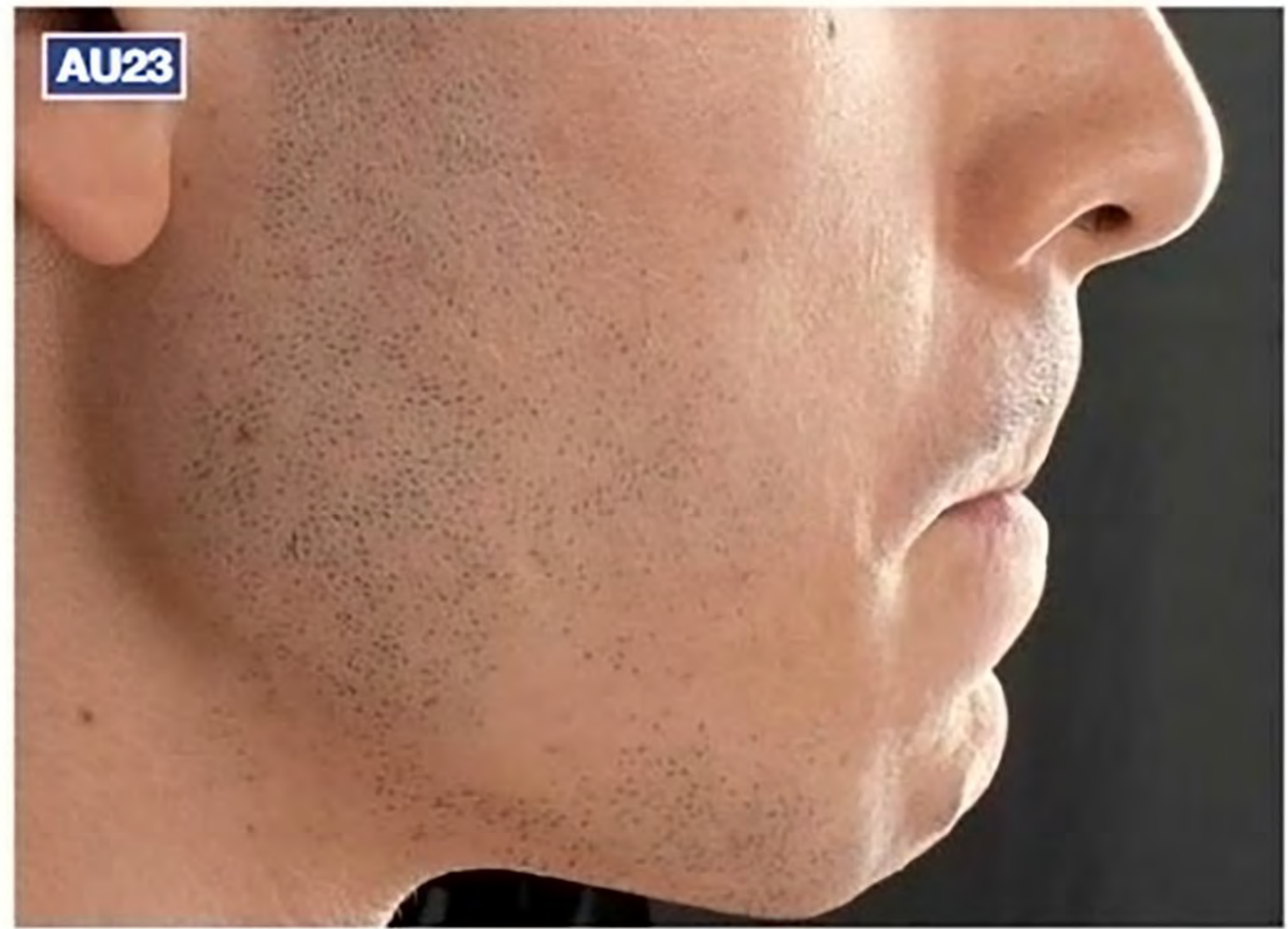

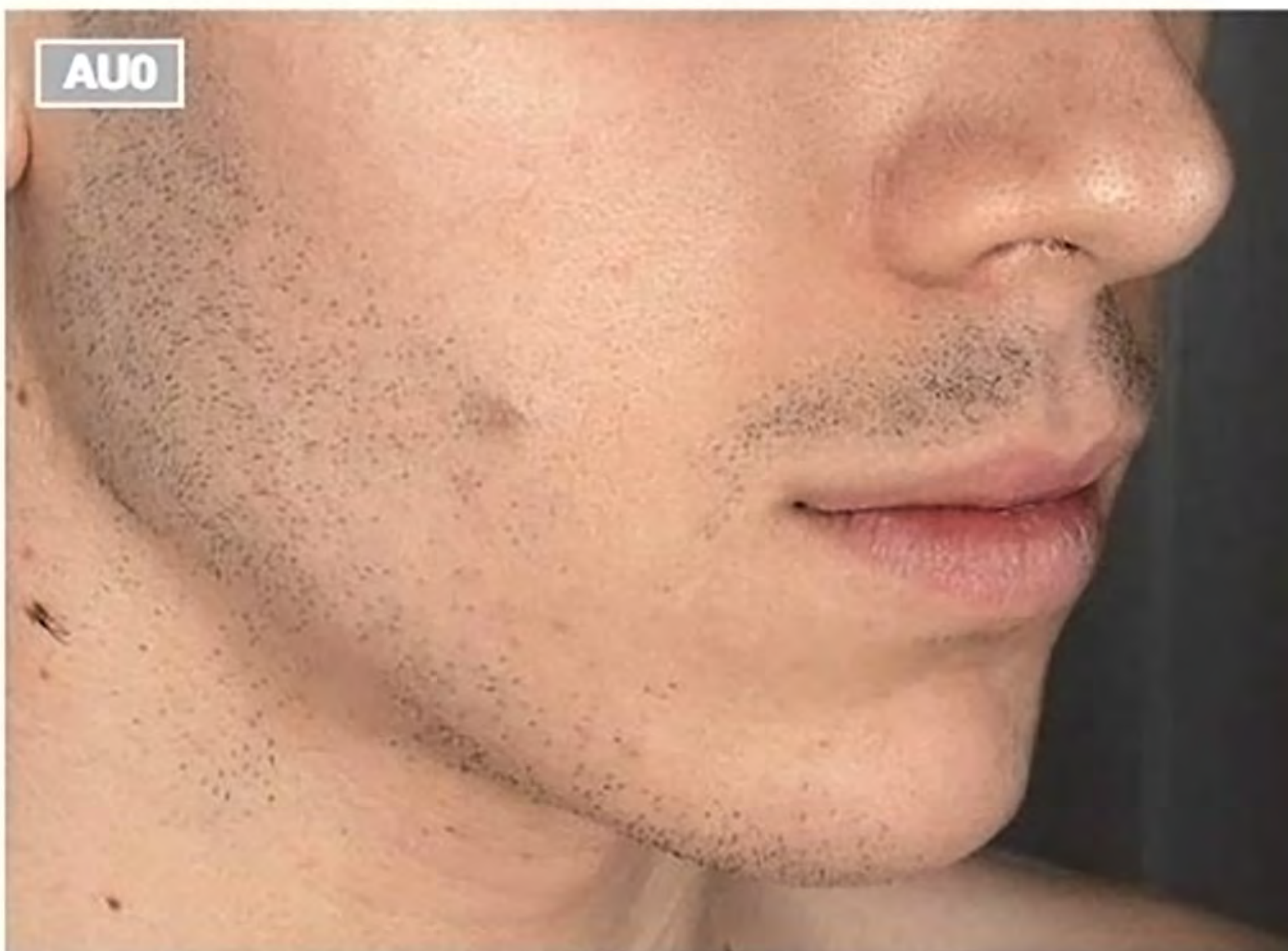

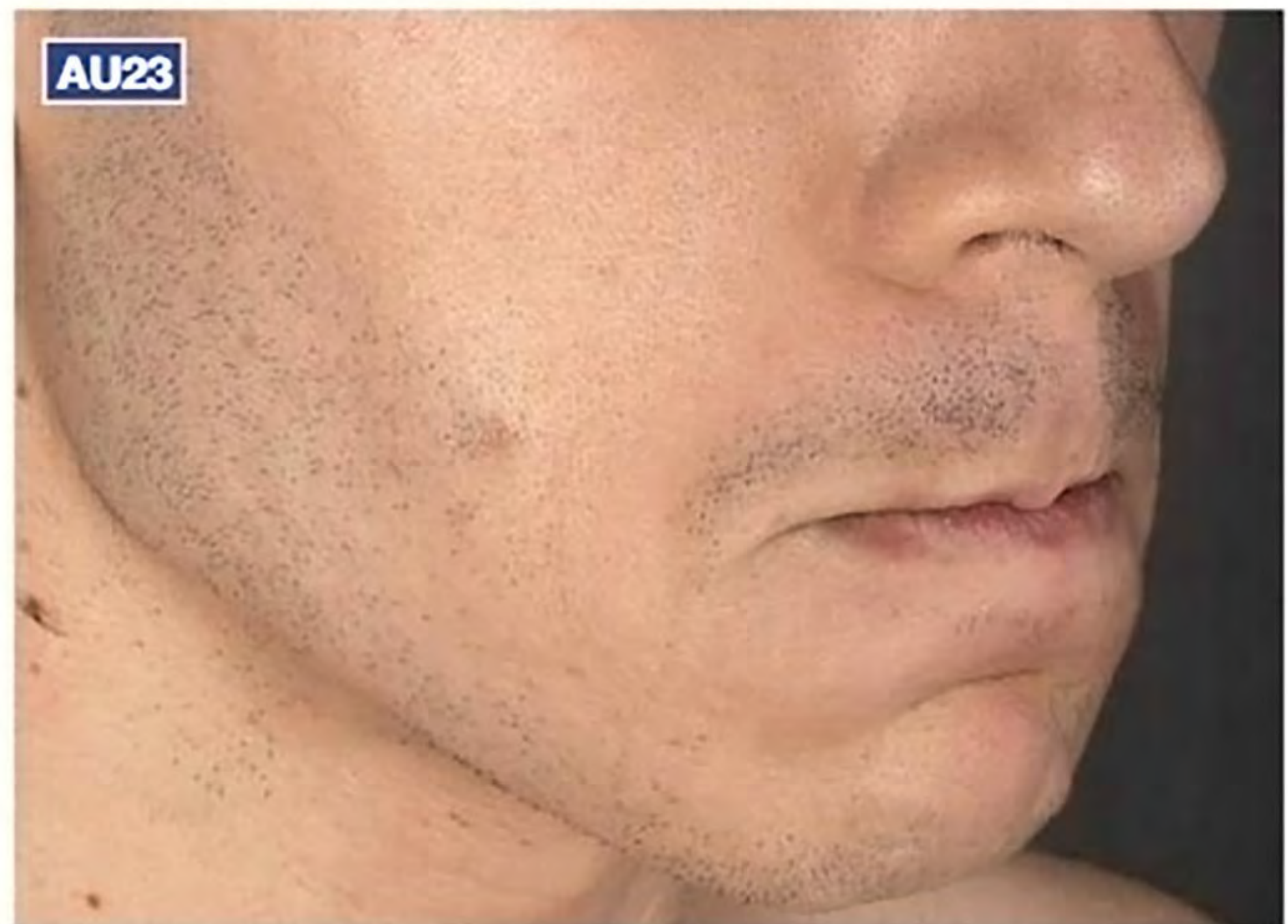

MUSCLES OF THE ORAL GROUP

ACTION UNIT 23 (Lip Tightener): **ORBICULARIS ORIS** AND **MENTALIS** MUSCLES

THE **LIP TIGHTENER** INVOLVES THE DISAPPEARANCE OF MUCH OF THE **RED MARGIN** (1) (VERMILLION BORDER), WHEN BOTH LIPS TIGHTEN WITH THE MOUTH CLOSED. THERE IS ALSO A VARIABLE BULGING-OUT FROM AROUND THE LIPS AS THOUGH WE WERE TRYING TO HOLD IN A MOUTHFUL OF AIR OR PLAYING A TRUMPET OR HORN. WHEN WE TENSE AND PRESS OUR LIPS IN SADNESS OR ANGER, THE LIPS NARROW, BUT THE MOUTH DOES NOT SHORTEN.



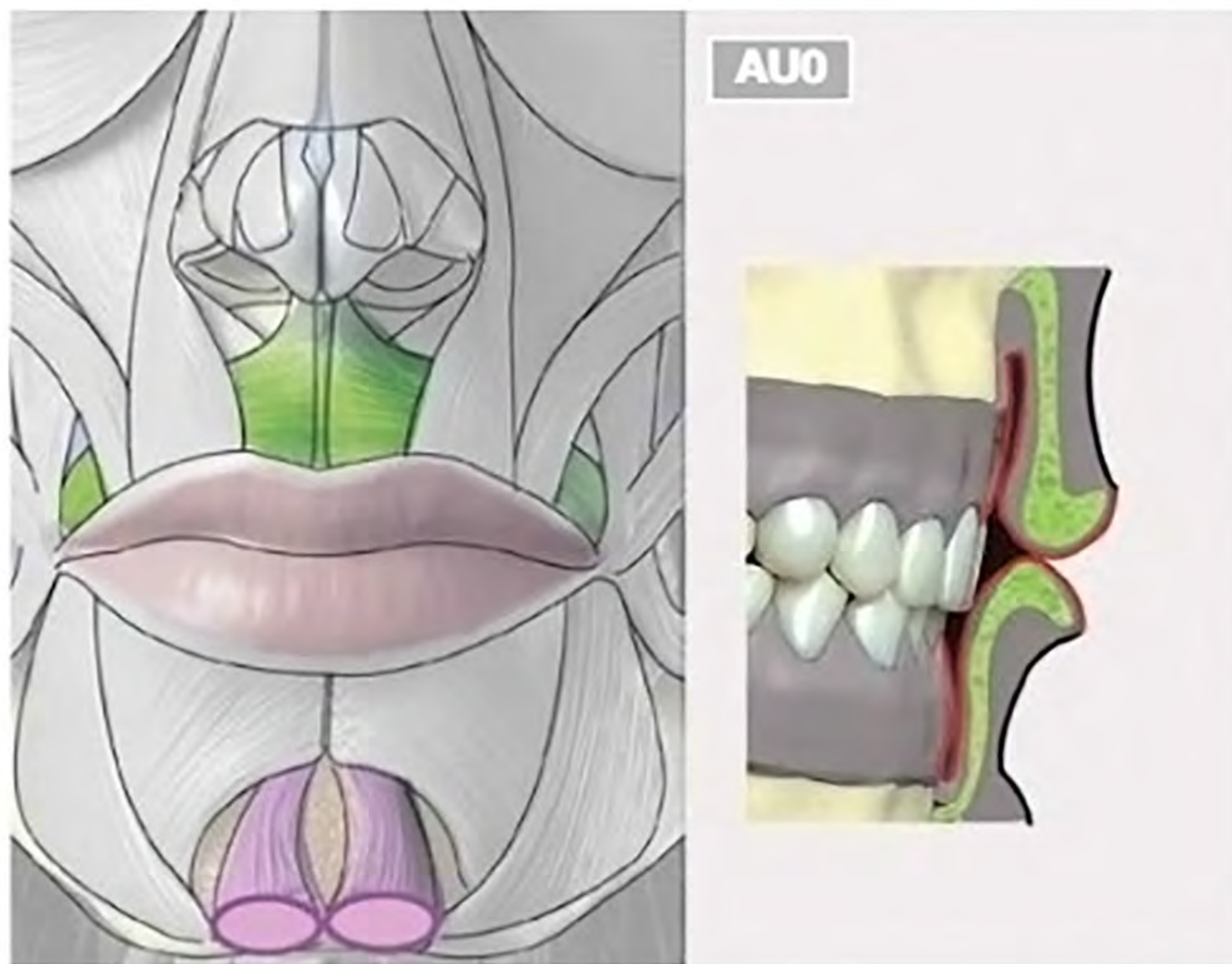

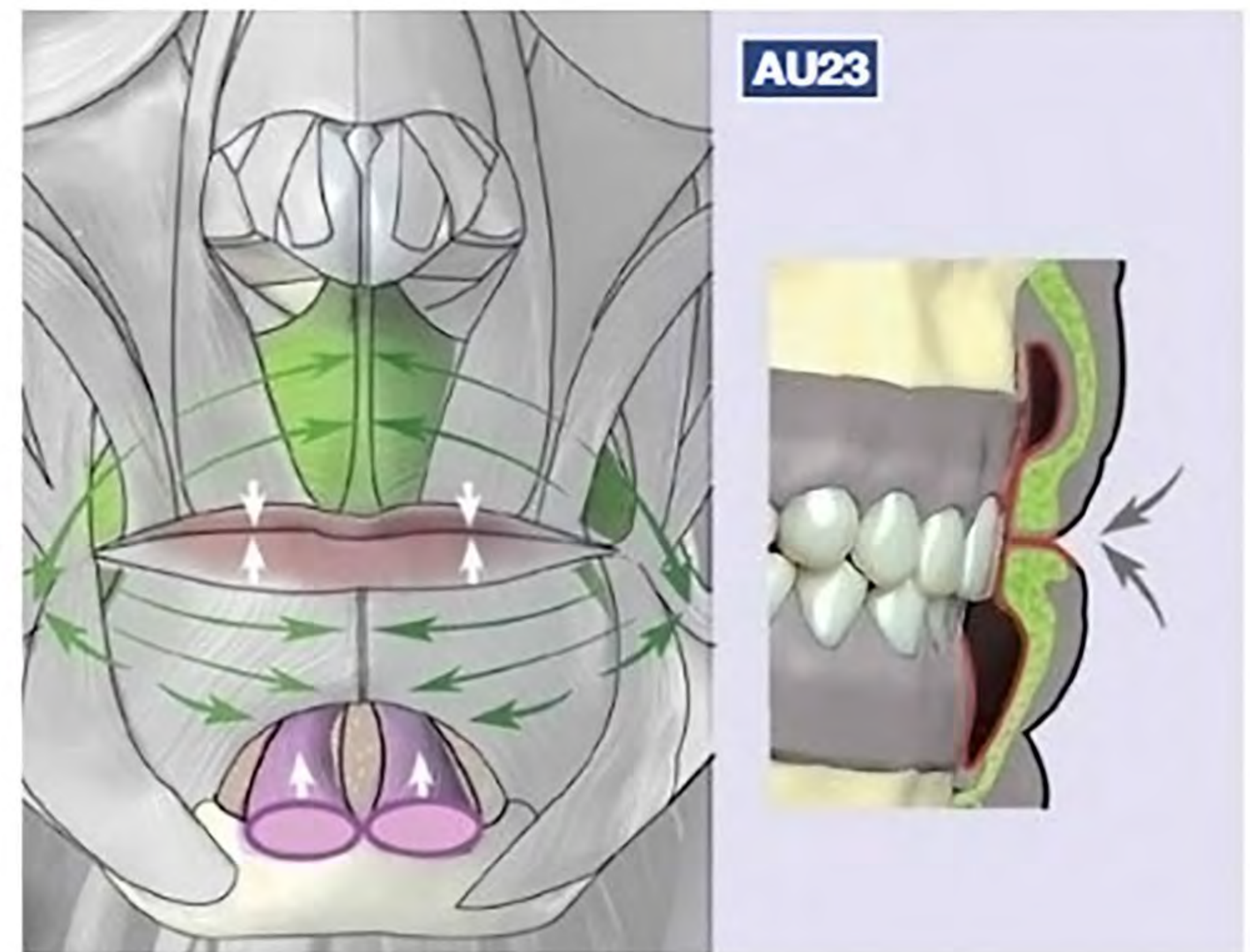

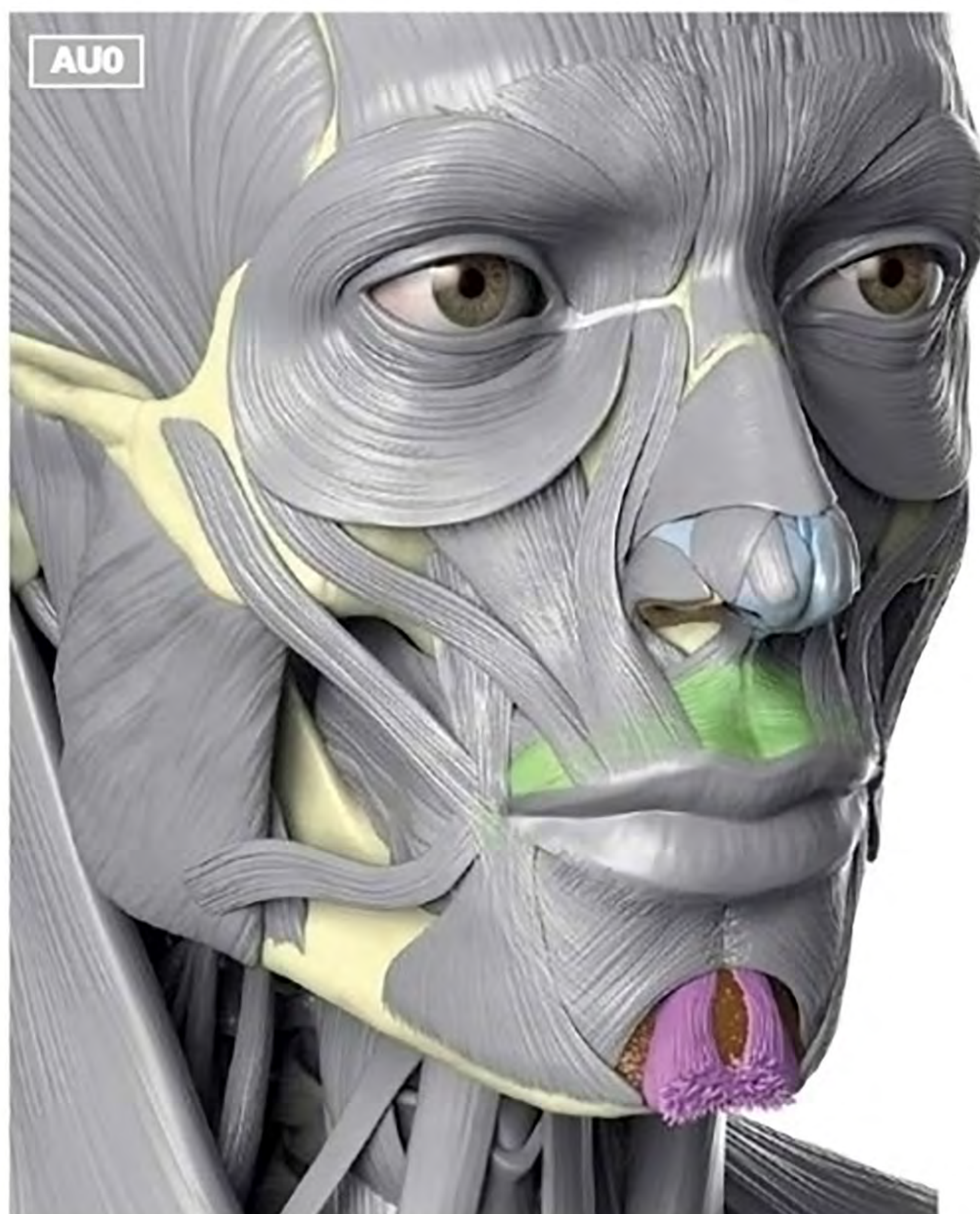

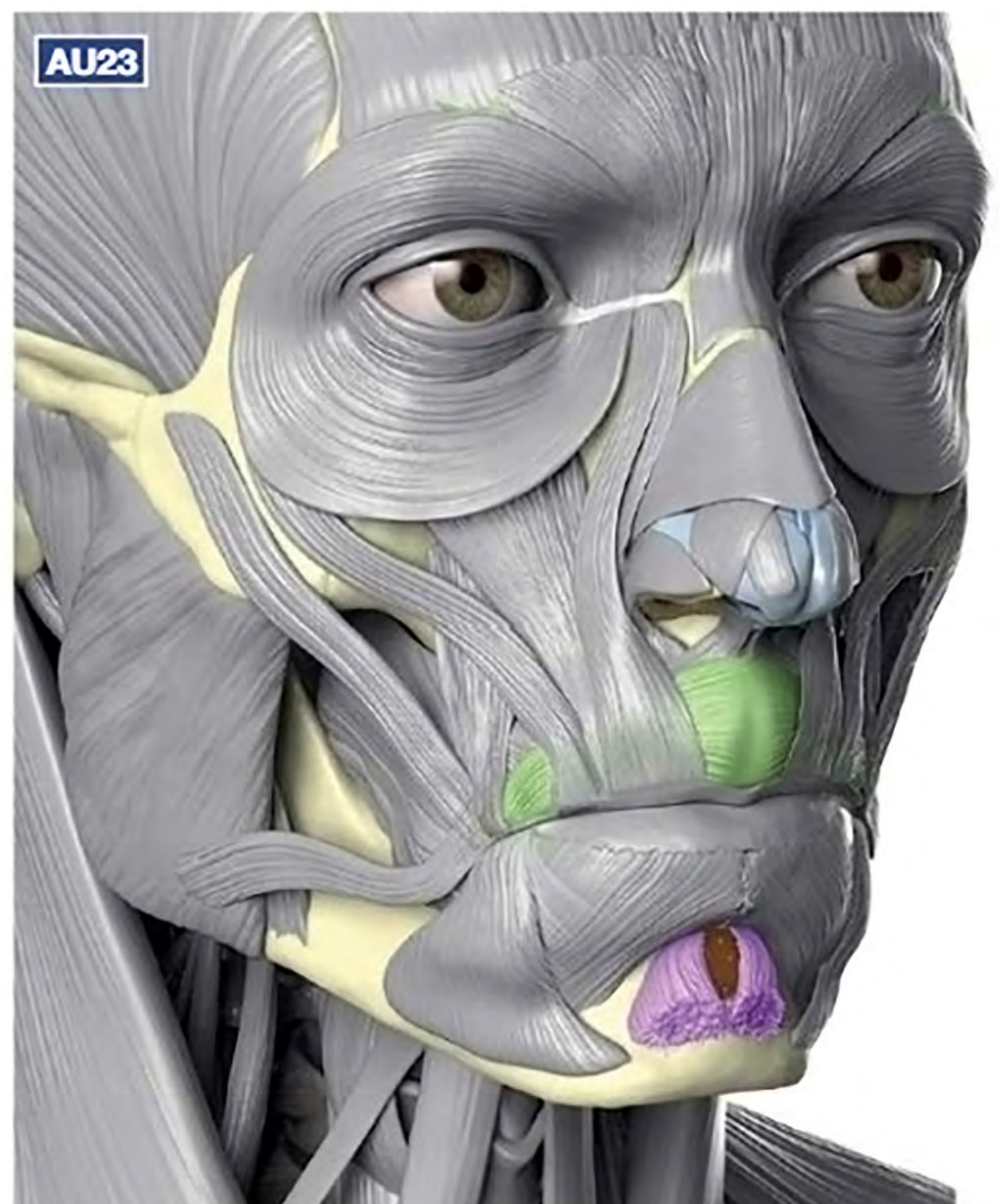

MUSCLES OF THE ORAL GROUP

ACTION UNIT **22** (Lip Funneler), **25** (Lips Part), **9** (Nose Wrinkler):
ORBICULARIS ORIS AND **L.L.S.A.N** MUSCLES



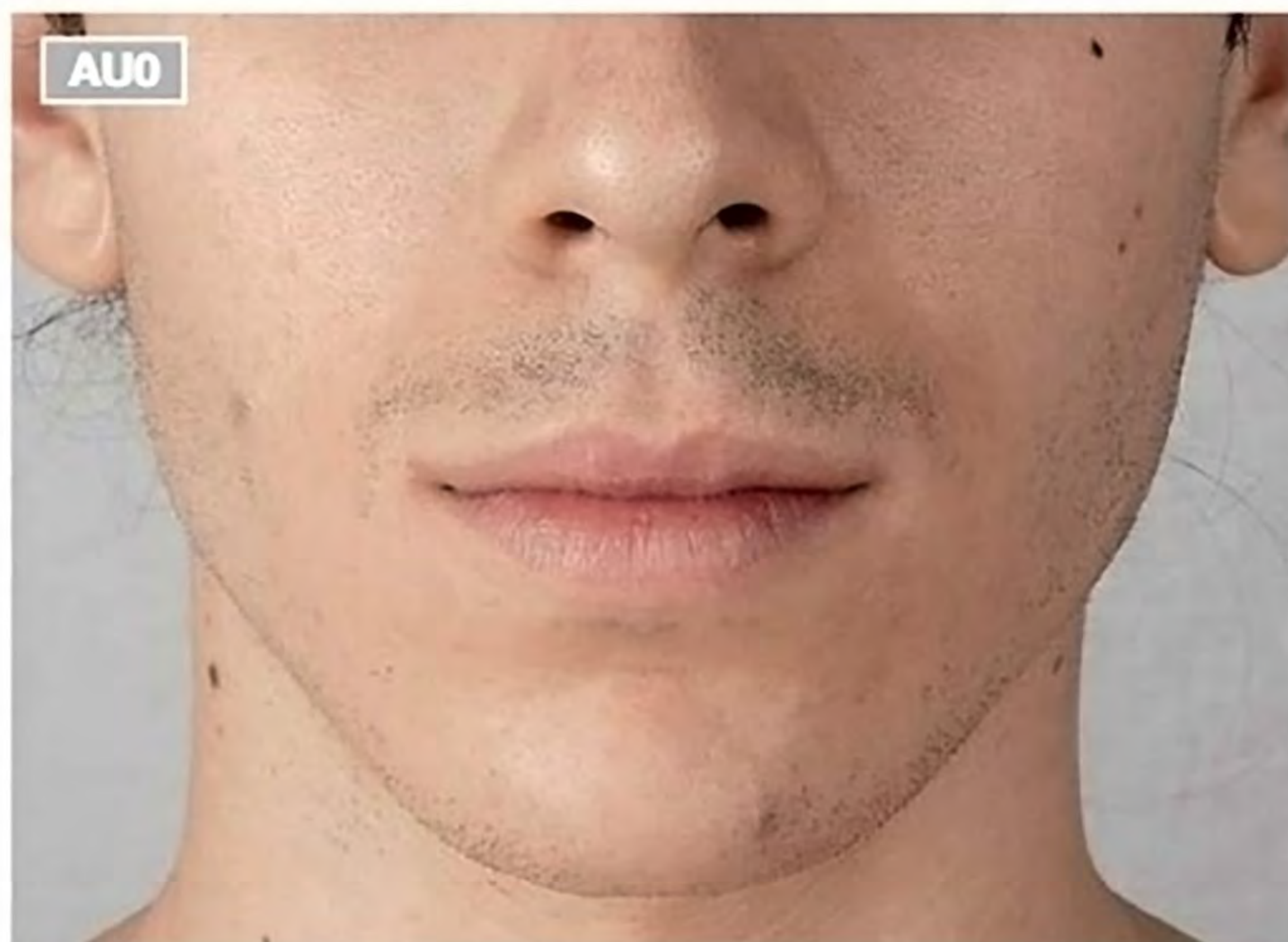

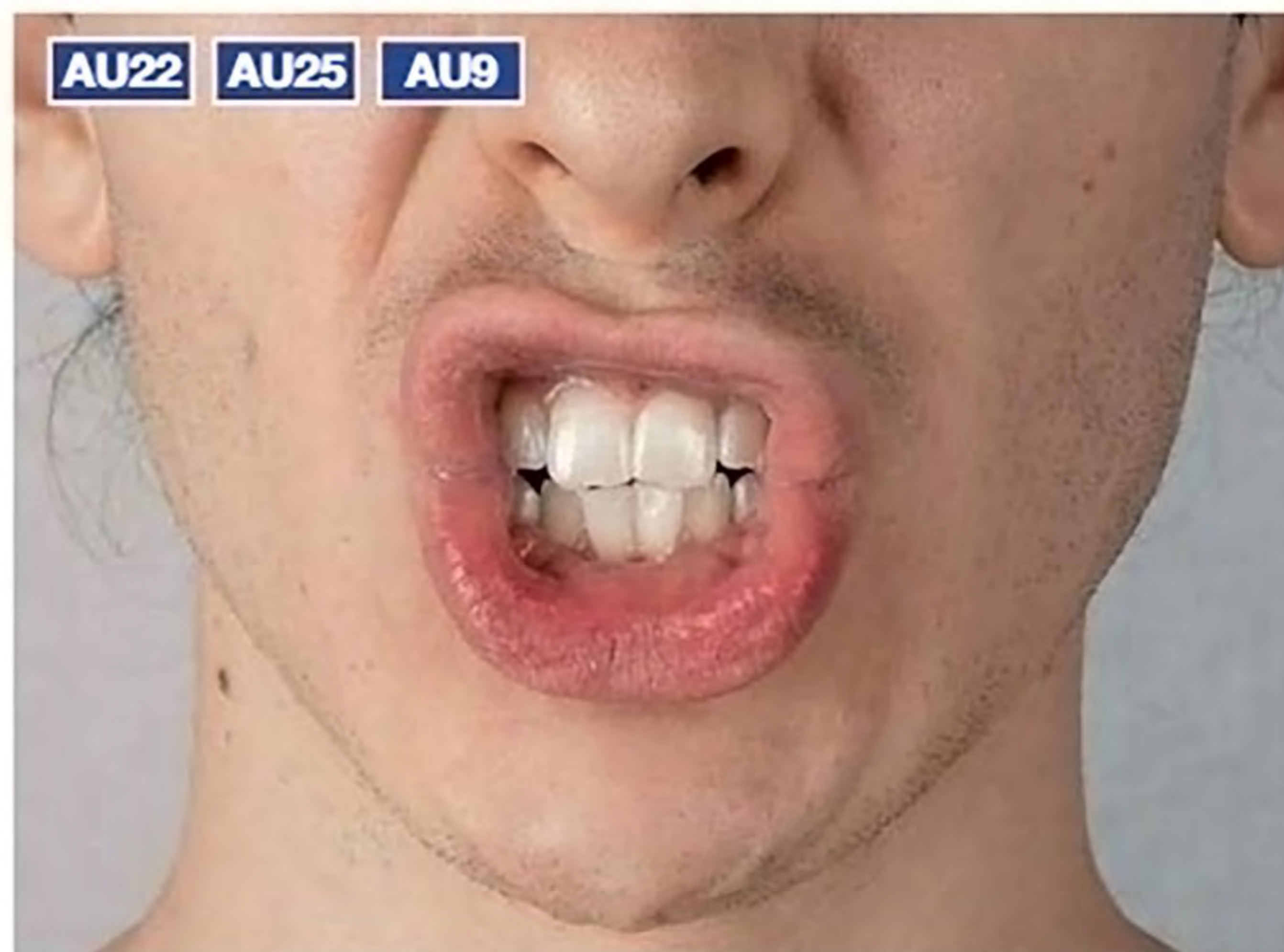

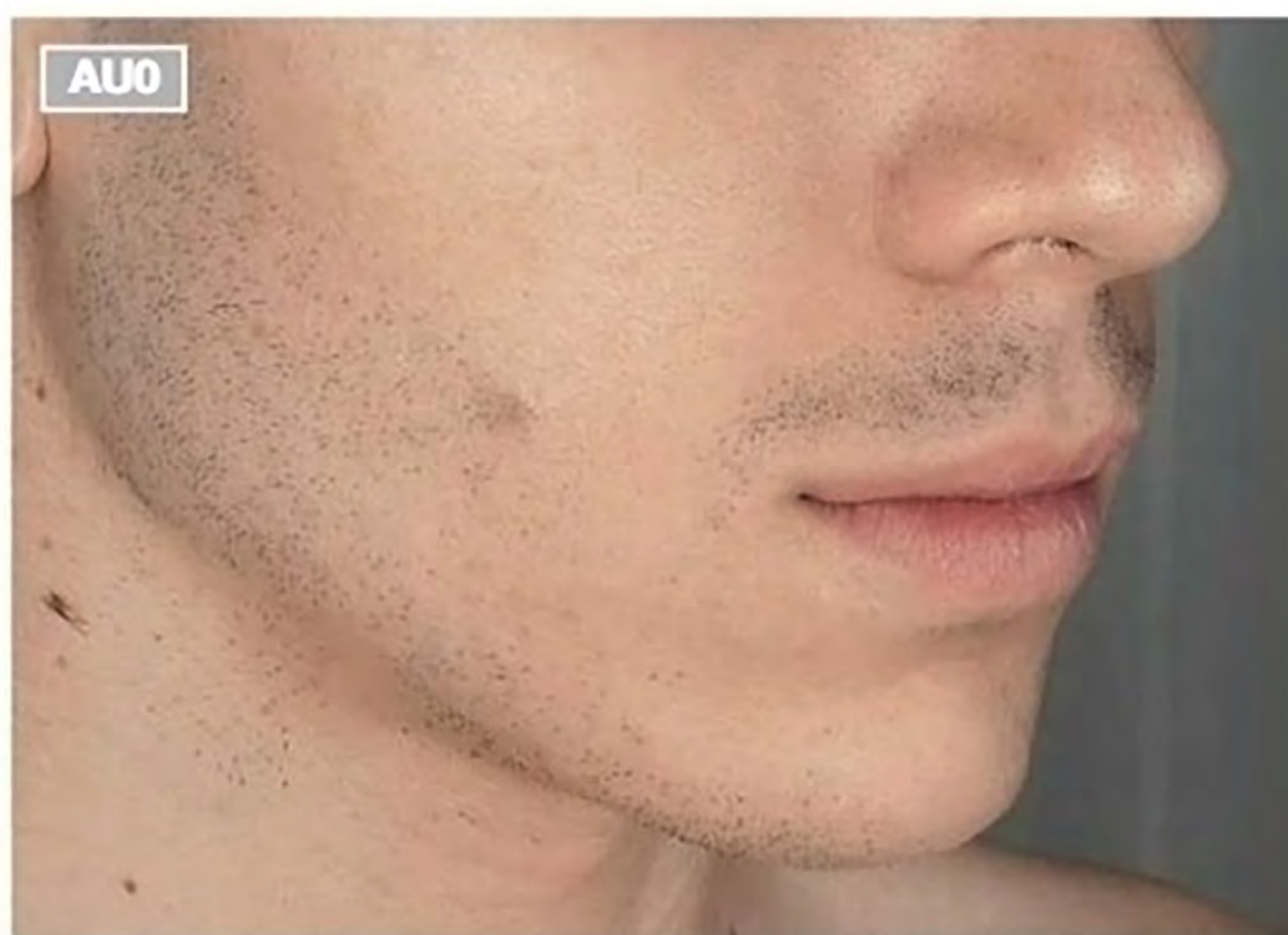

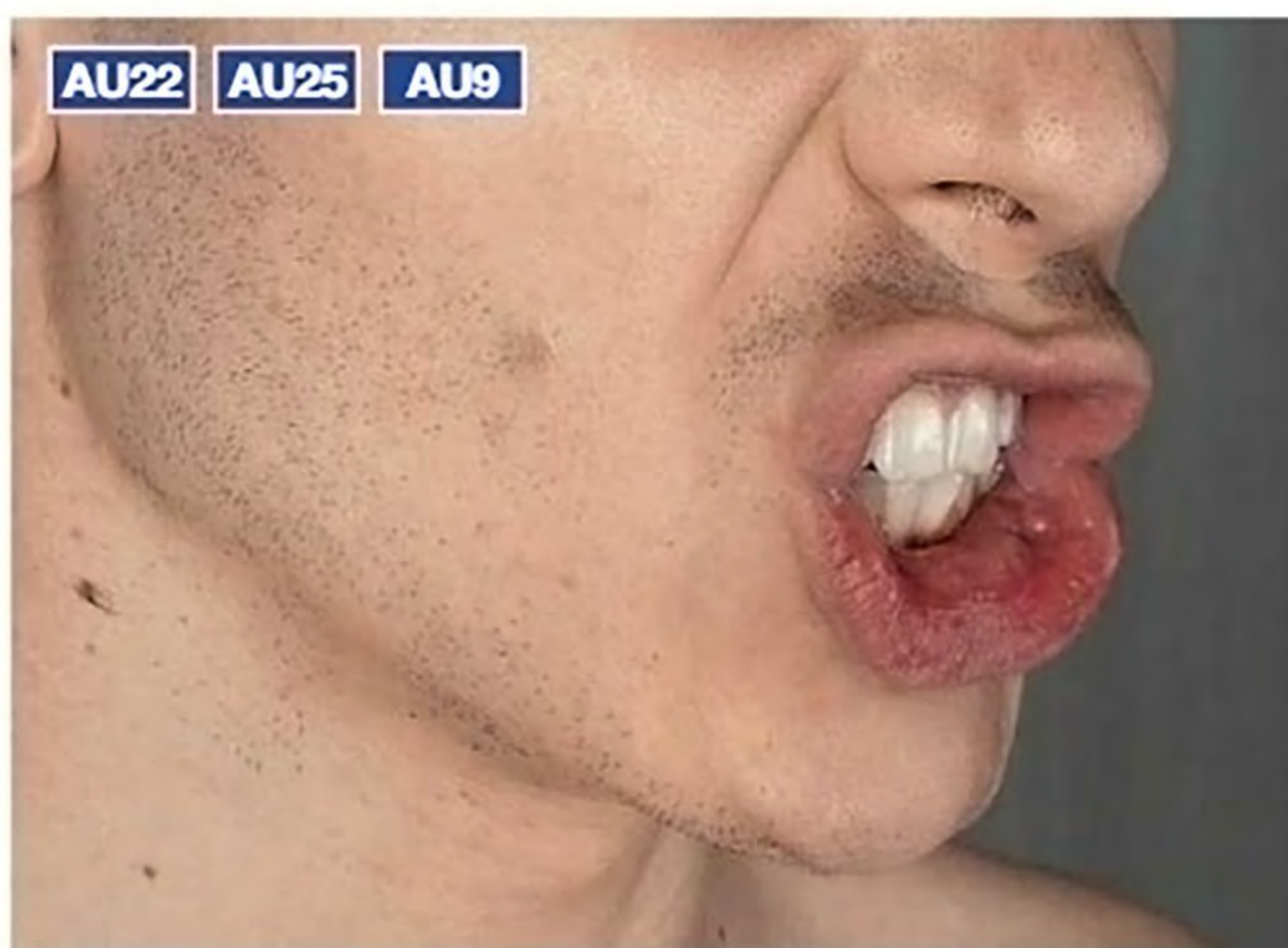

MUSCLES OF THE ORAL GROUP

ACTION UNIT **22** (Lip Funneler), **25** (Lips Part), **9** (Nose Wrinkler):
ORBICULARIS ORIS AND L.L.S.A.N MUSCLES

AU22 IS BASED ON THE **OUTER STRANDS** OF THE **ORBICULARIS ORIS (O)**. IN **AU 22+25** THE DIRECTION OF THE MOVEMENTS IS TO TIGHTEN THE SKIN SURROUNDING THE LIPS.

APPEARANCE CHANGES DUE TO AUs 22+25:

- a** – LIPS FUNNEL OUTWARDS TAKING ON THE SHAPE AS THOUGH THE PERSON WERE SAYING THE WORD “FLIRT”
- b** – PULLS IN MEDIALY ON THE LIP CORNERS
- c** – EXPOSES THE TEETH AND MAY EXPOSE GUMS, OFTEN IN THE LOWER LIP MORE THAN THE UPPER
- d** – EXPOSES MORE OF THE RED PARTS OF THE LIPS AS THE LIPS MAY TURN OUT, OFTEN IN THE LOWER LIP MORE THAN THE UPPER
- e** – FLATTENS OR WRINKLES CHIN BOSS (this change is small)
- f** – IT IS POSSIBLE, ALTHOUGH NOT COMMON, FOR **AU22** TO AFFECT ONLY ONE LIP

APPEARANCE CHANGES DUE TO **AU9** INCLUDES ACTIVATION OF **L.L.S.A.N** MUSCLE AND IS DESCRIBED ON PAGE 74.

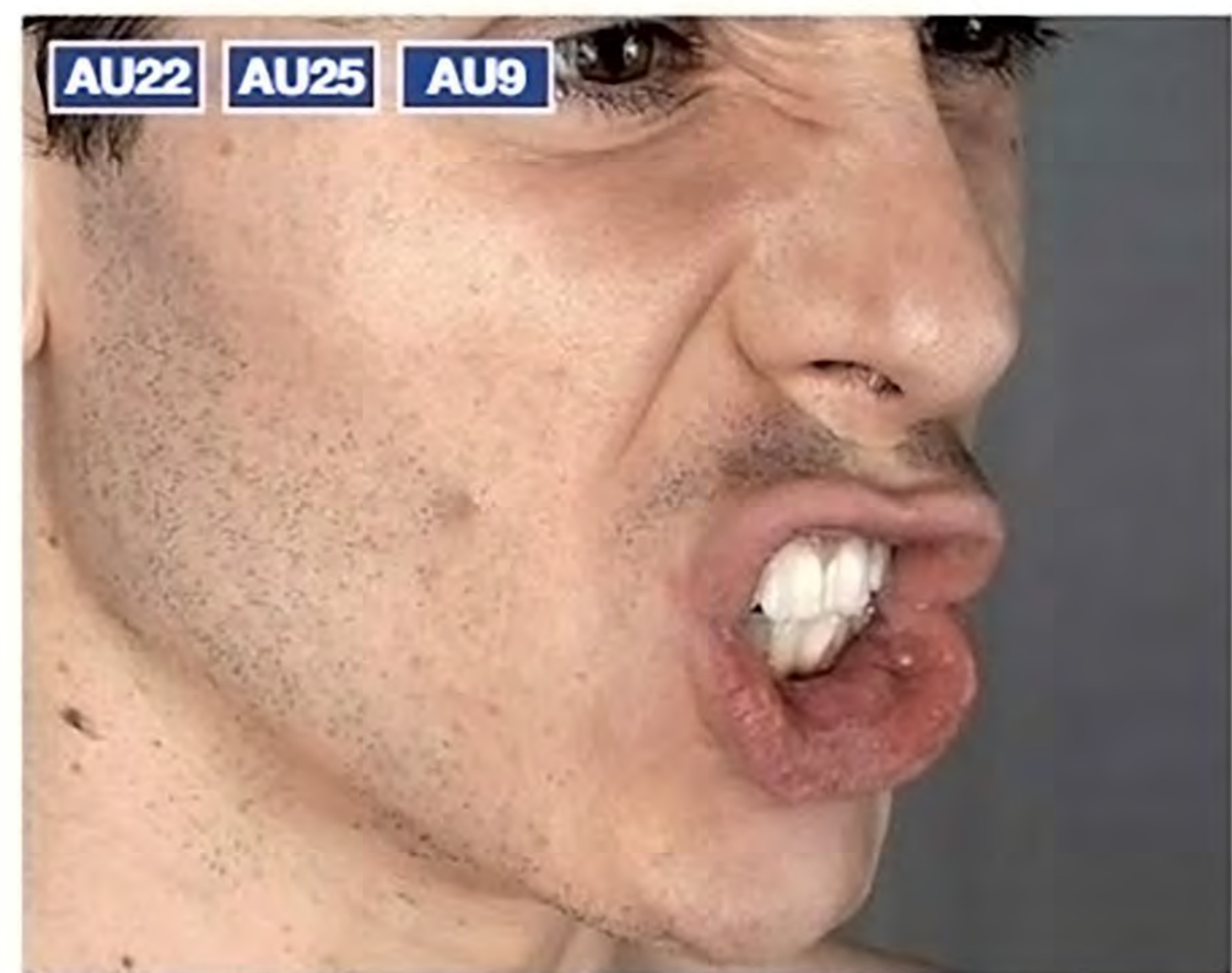

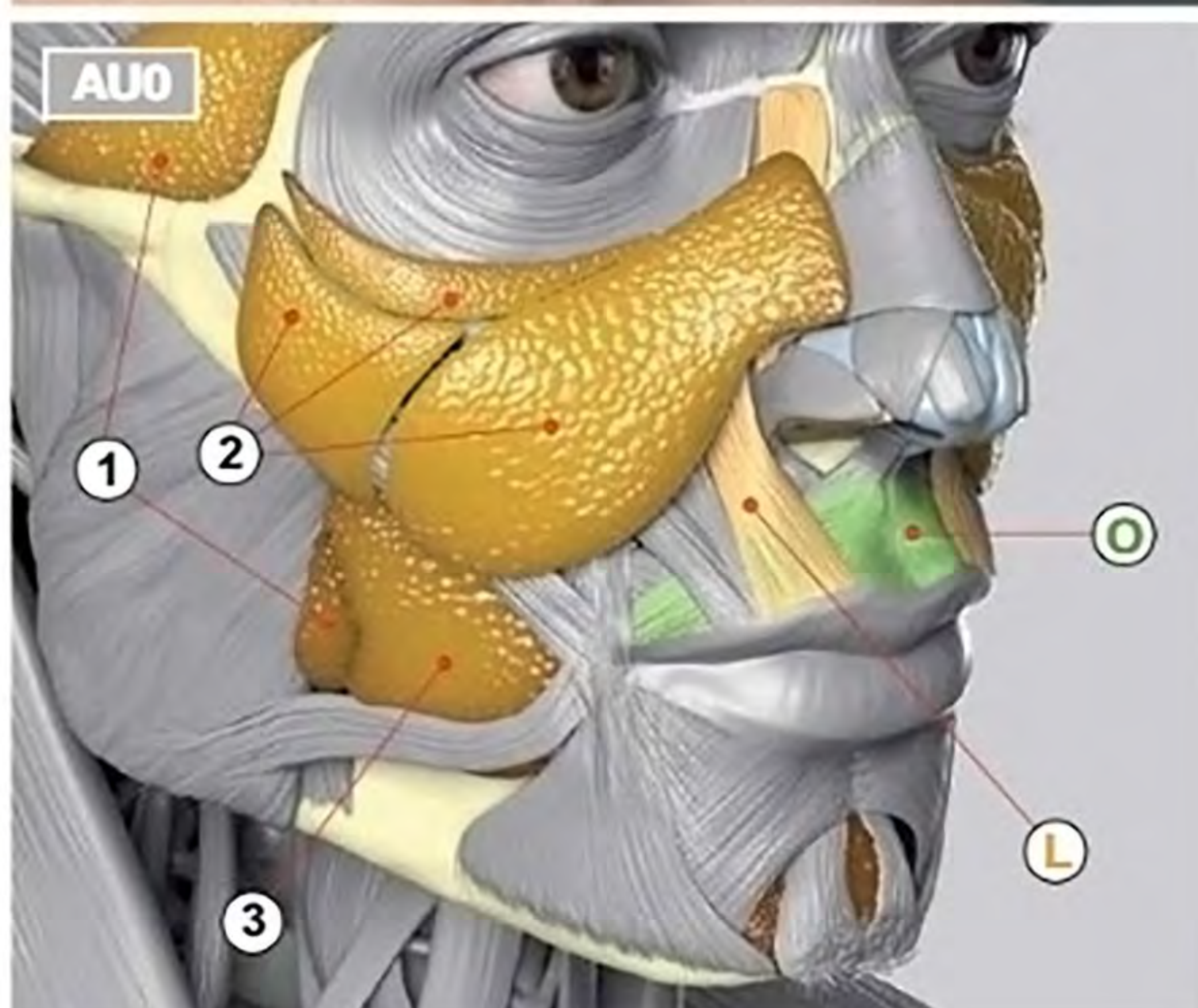

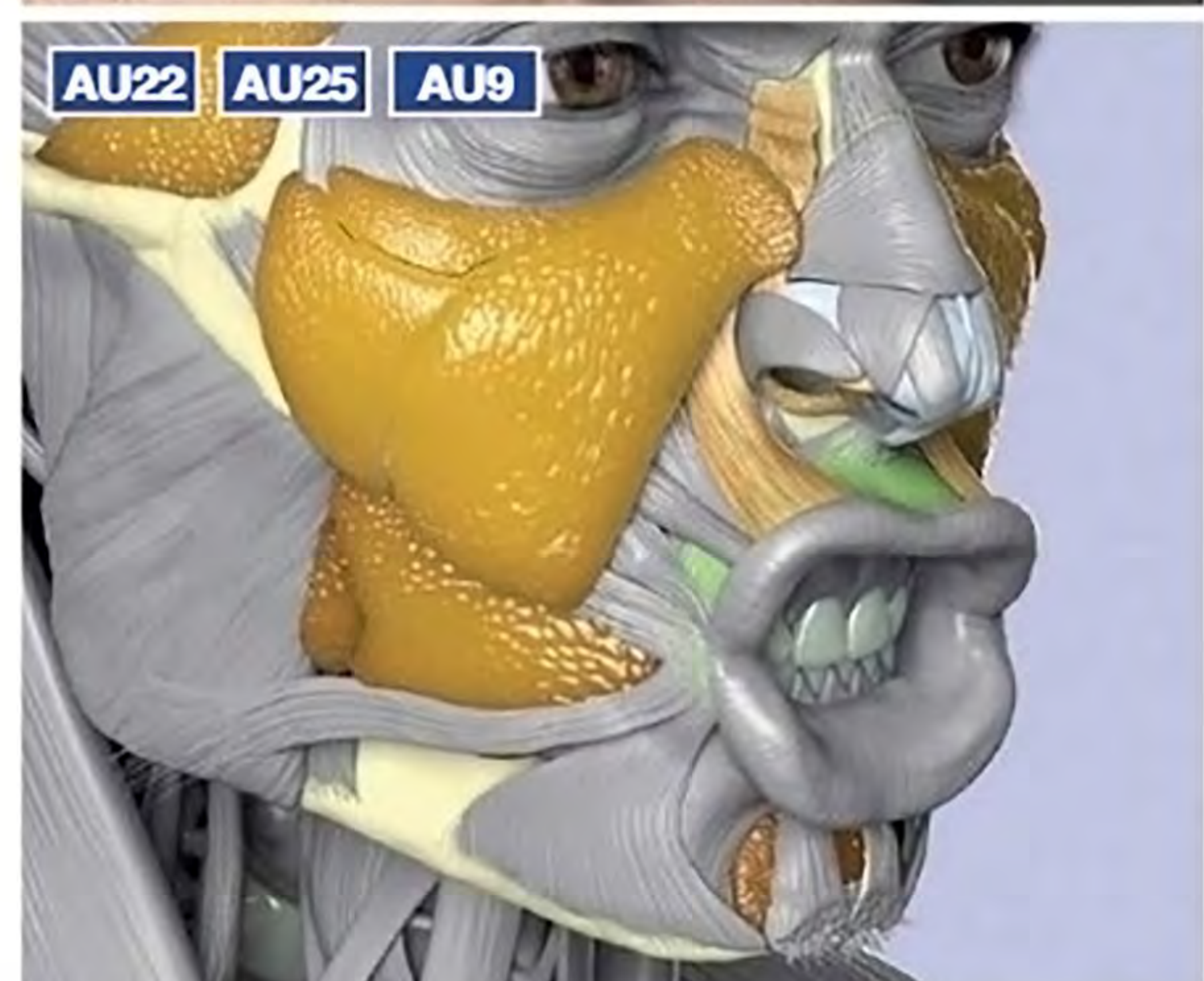

- ① BUCCAL FAT PAD
- ② MALAR FAT PAD
- ③ DEEP CHEEK FAT PAD

- ⓪ **ORBICULARIS ORIS**
- Ⓛ **L.L.S.A.N**

MUSCLES OF THE ORAL GROUP

MIXED ACTION UNITS **22** (Lip Funneler) **AND** **23** (Lip Tightener):
ORBICULARIS ORIS MUSCLES



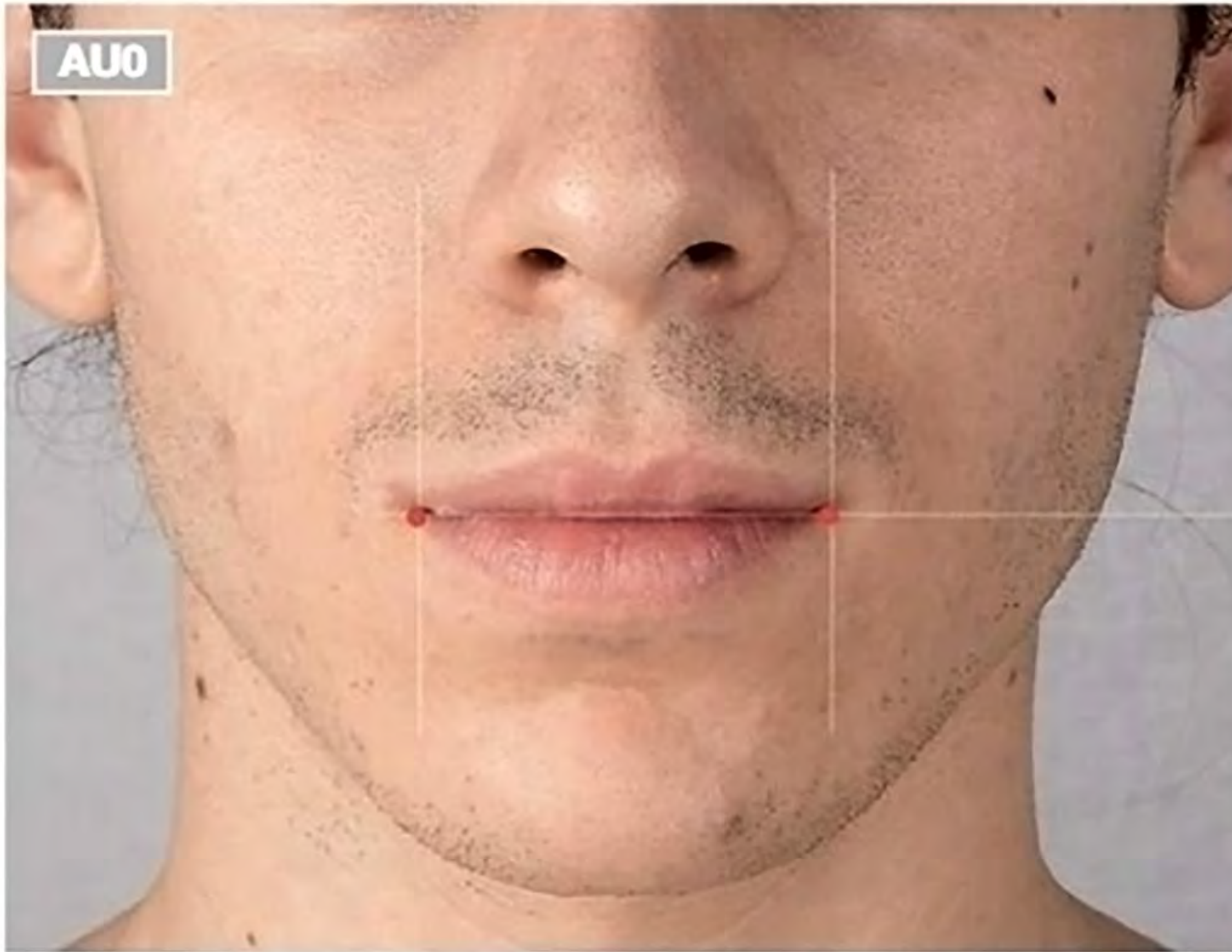

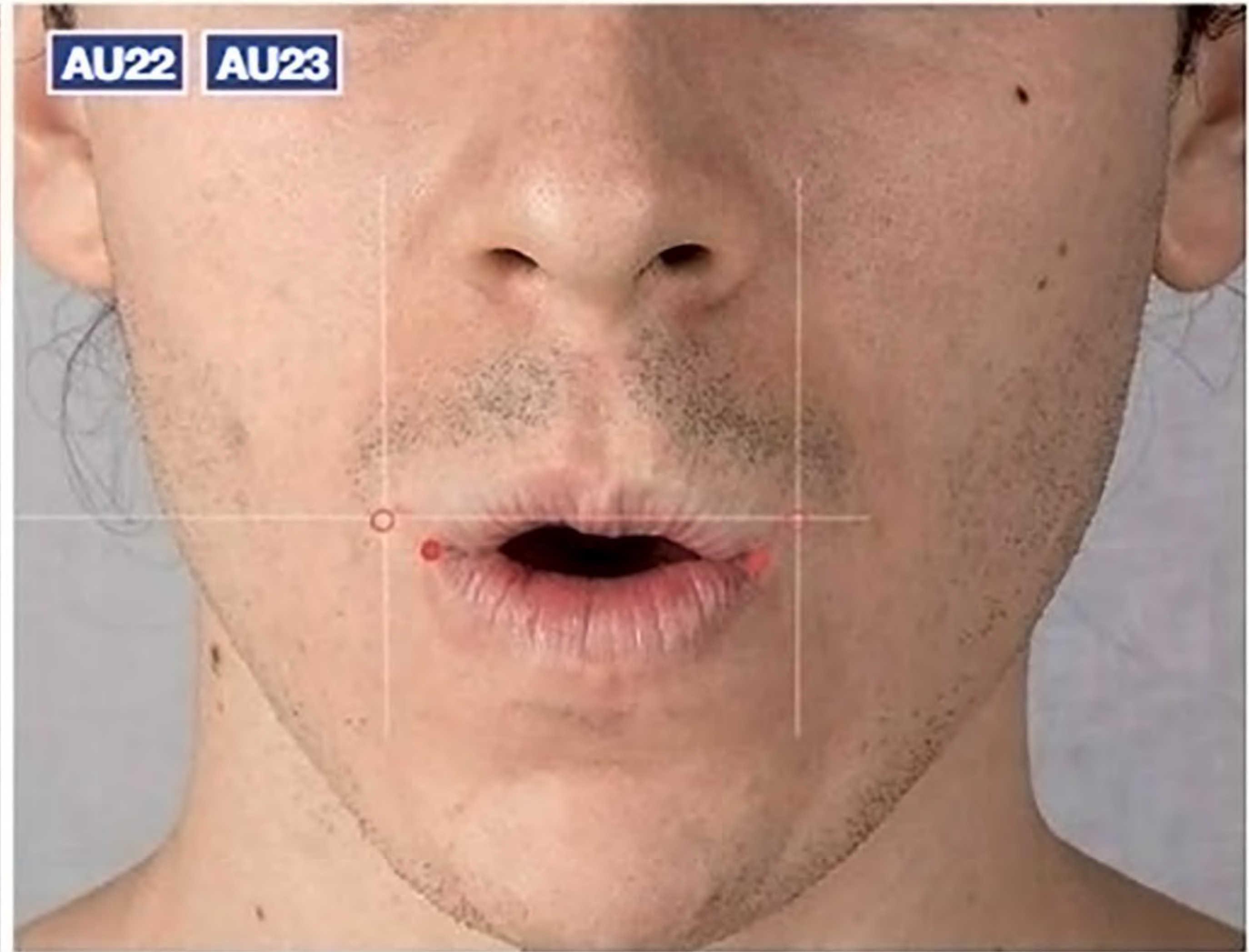

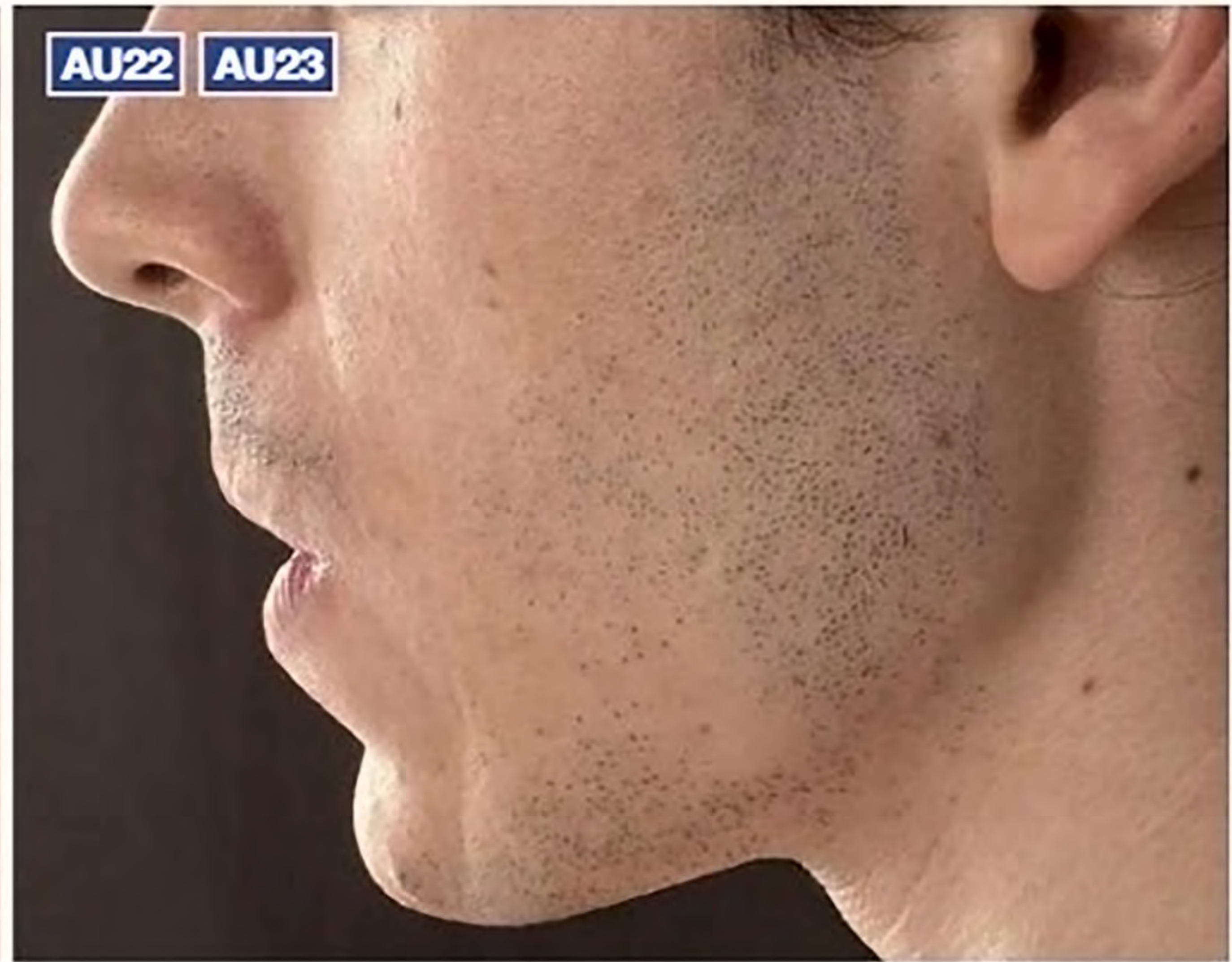

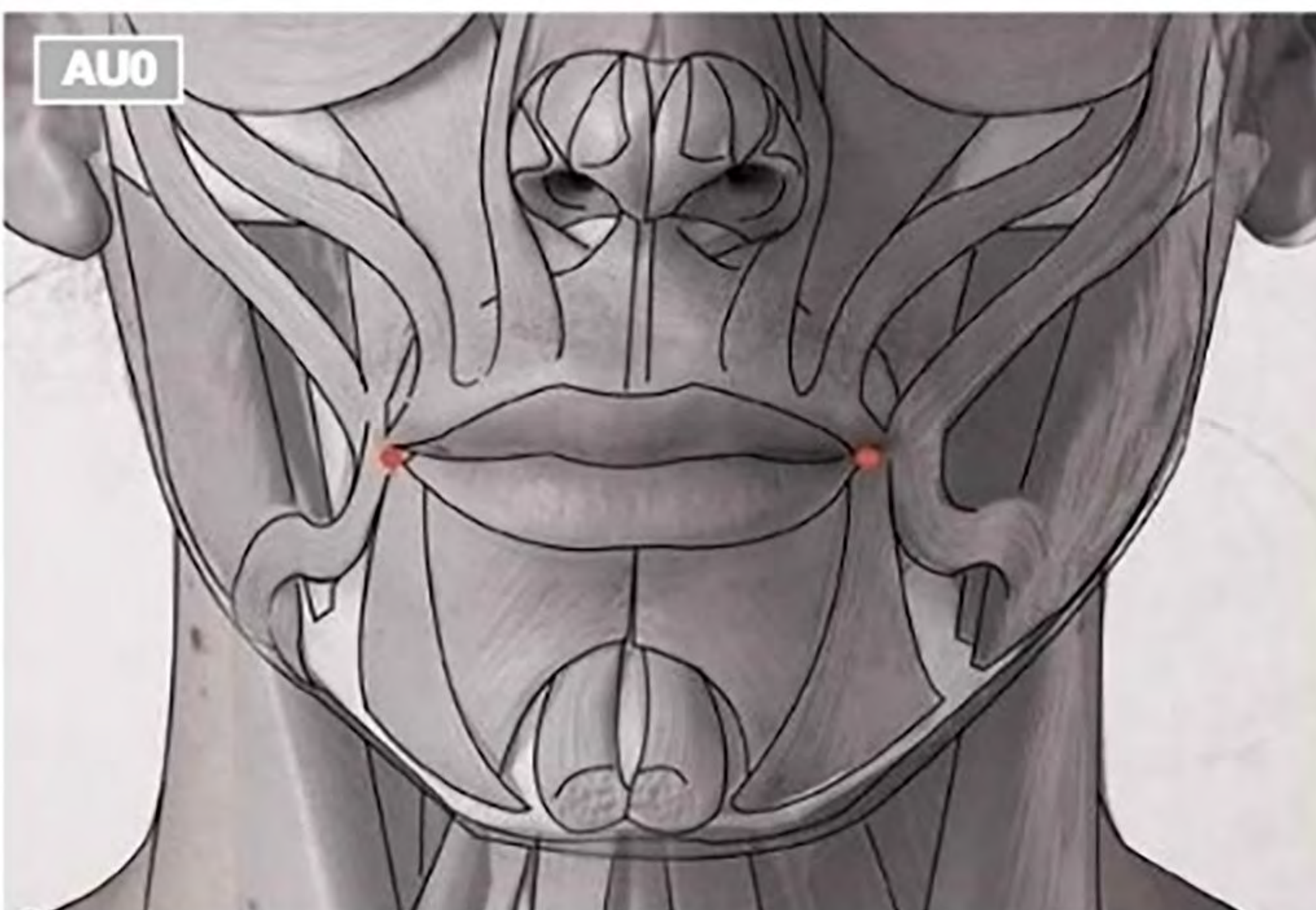

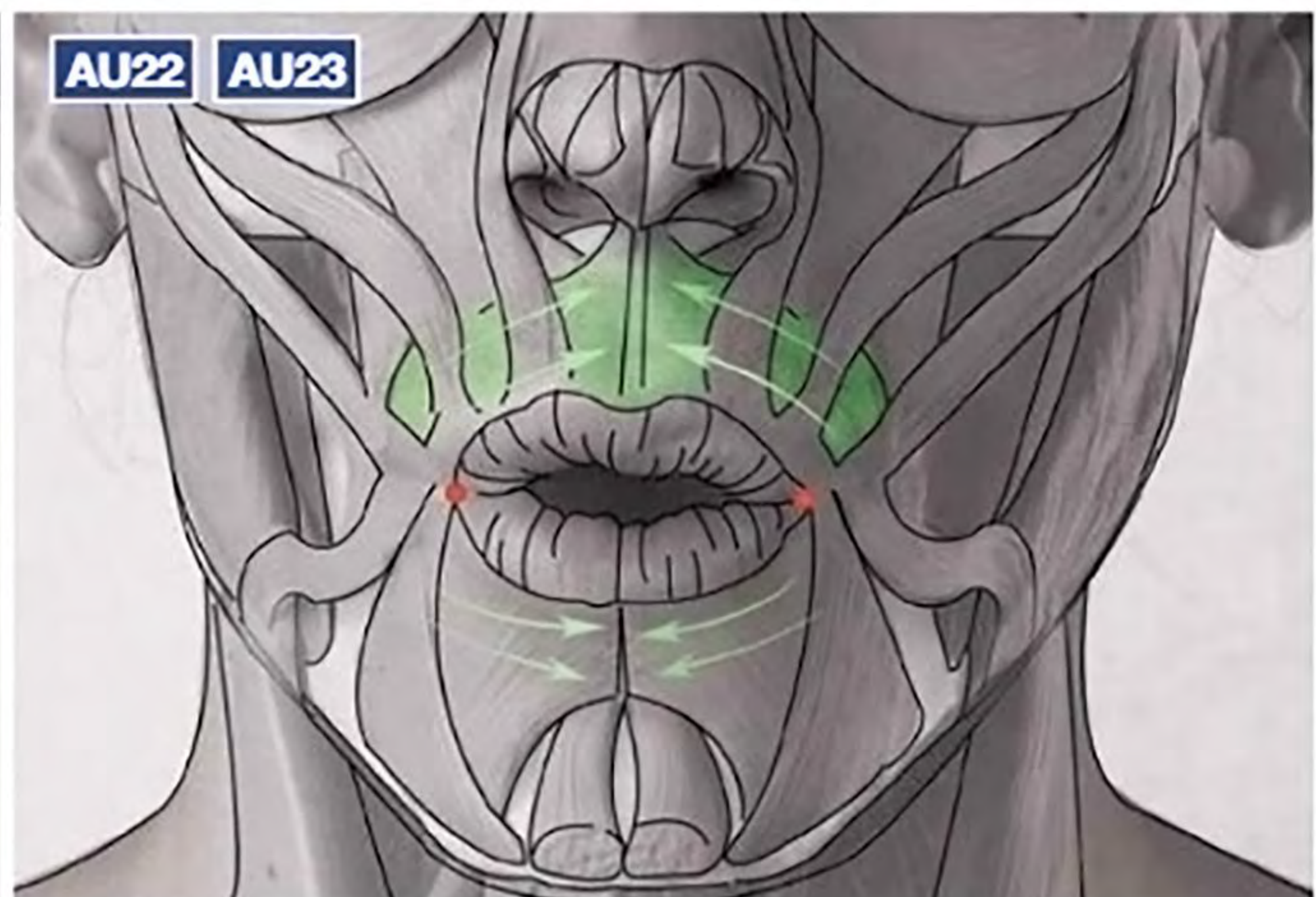

MUSCLES OF THE ORAL GROUP

MIXED ACTION UNITS **18** (Lip Pucker) **AND 25** (Lips Part):
DEPRESSOR LABII INFERIORIS ORBICULARIS ORIS MUSCLES



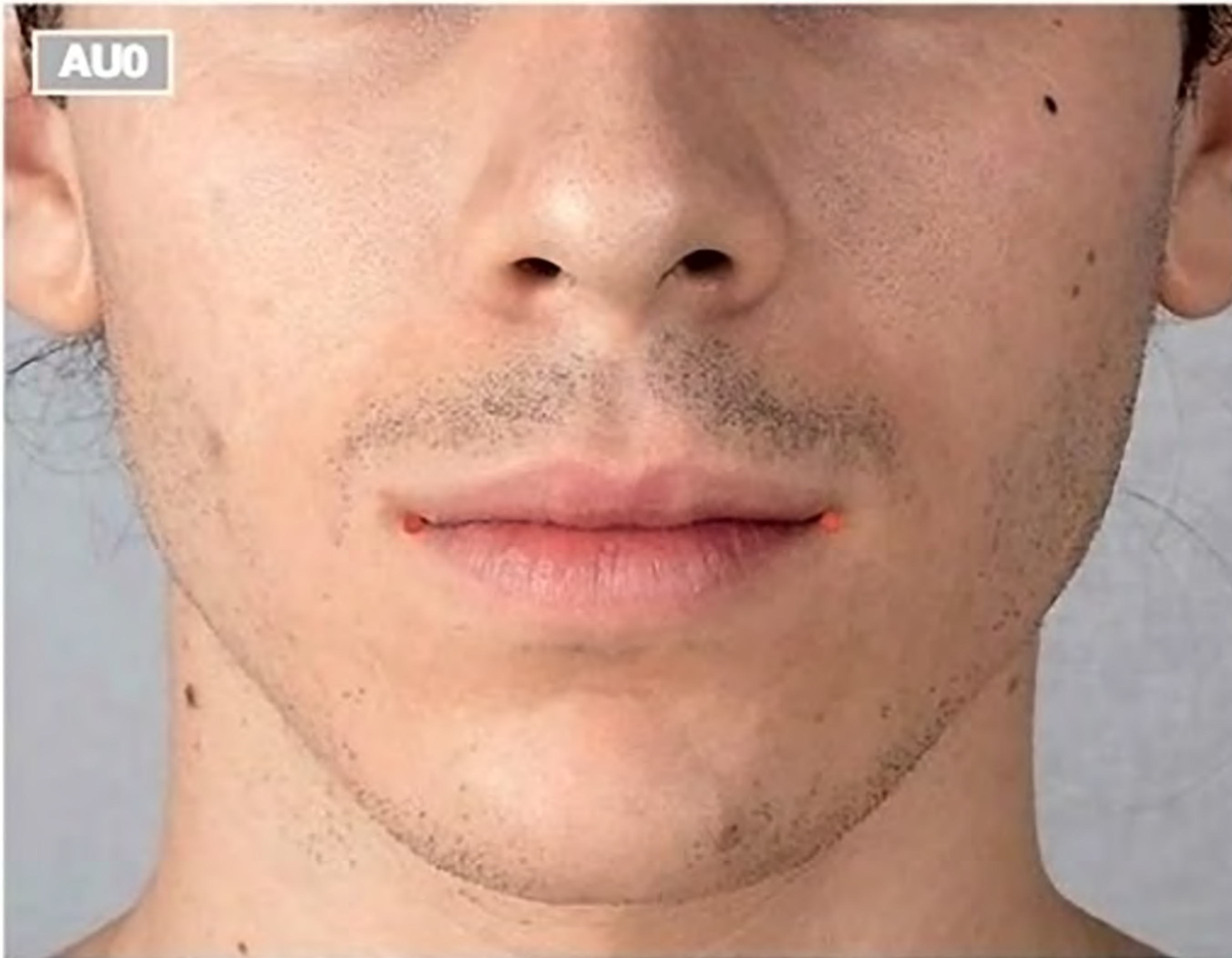

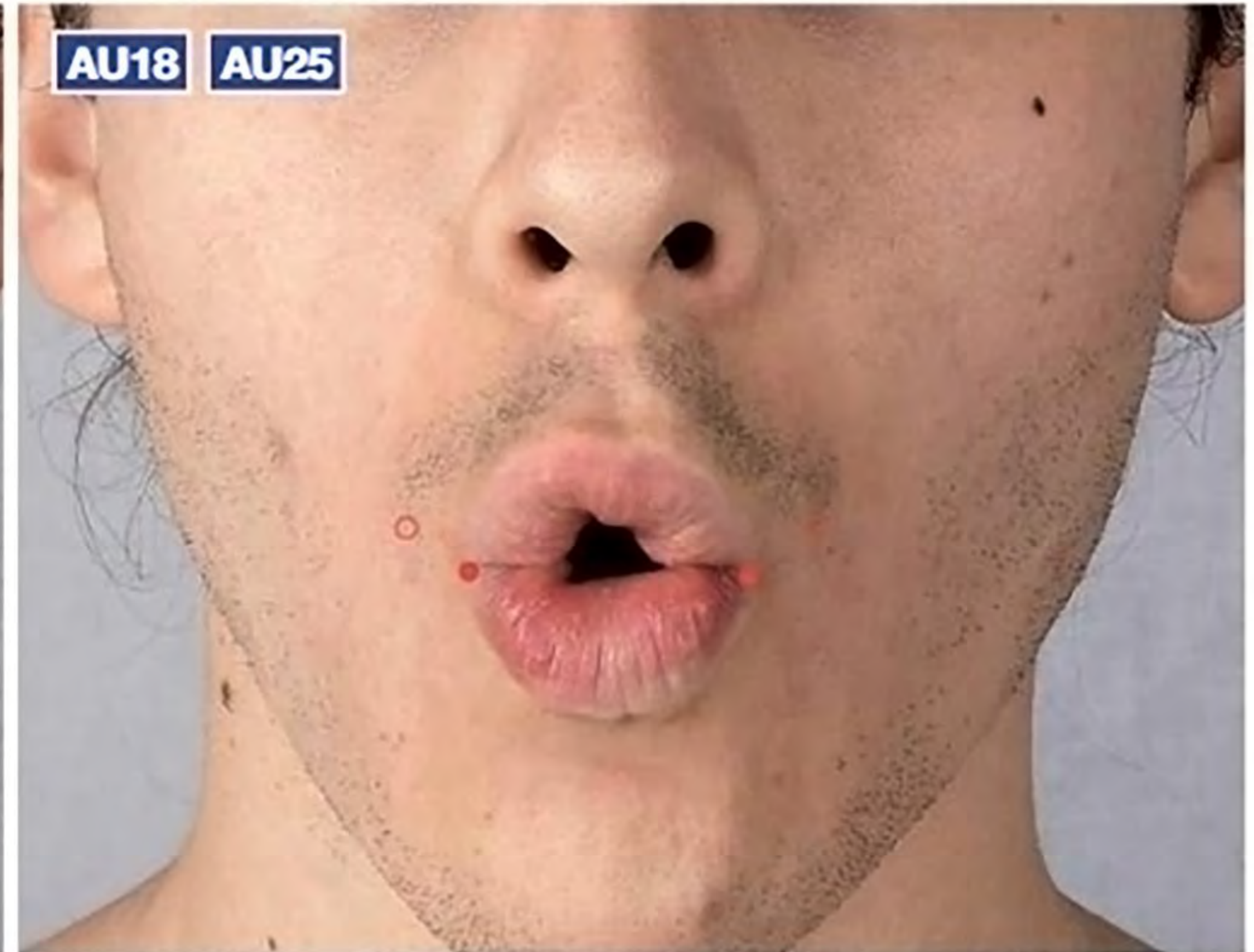

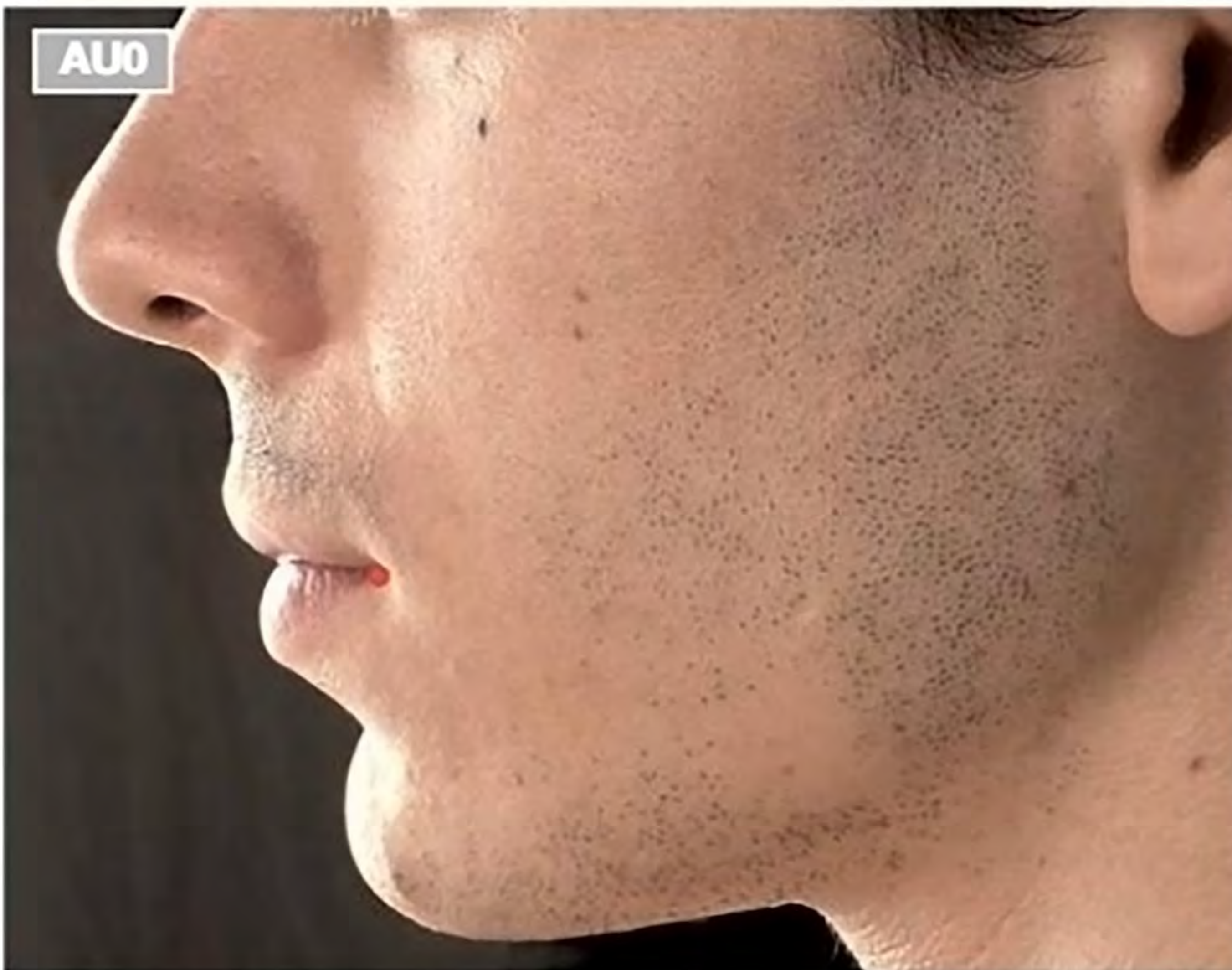

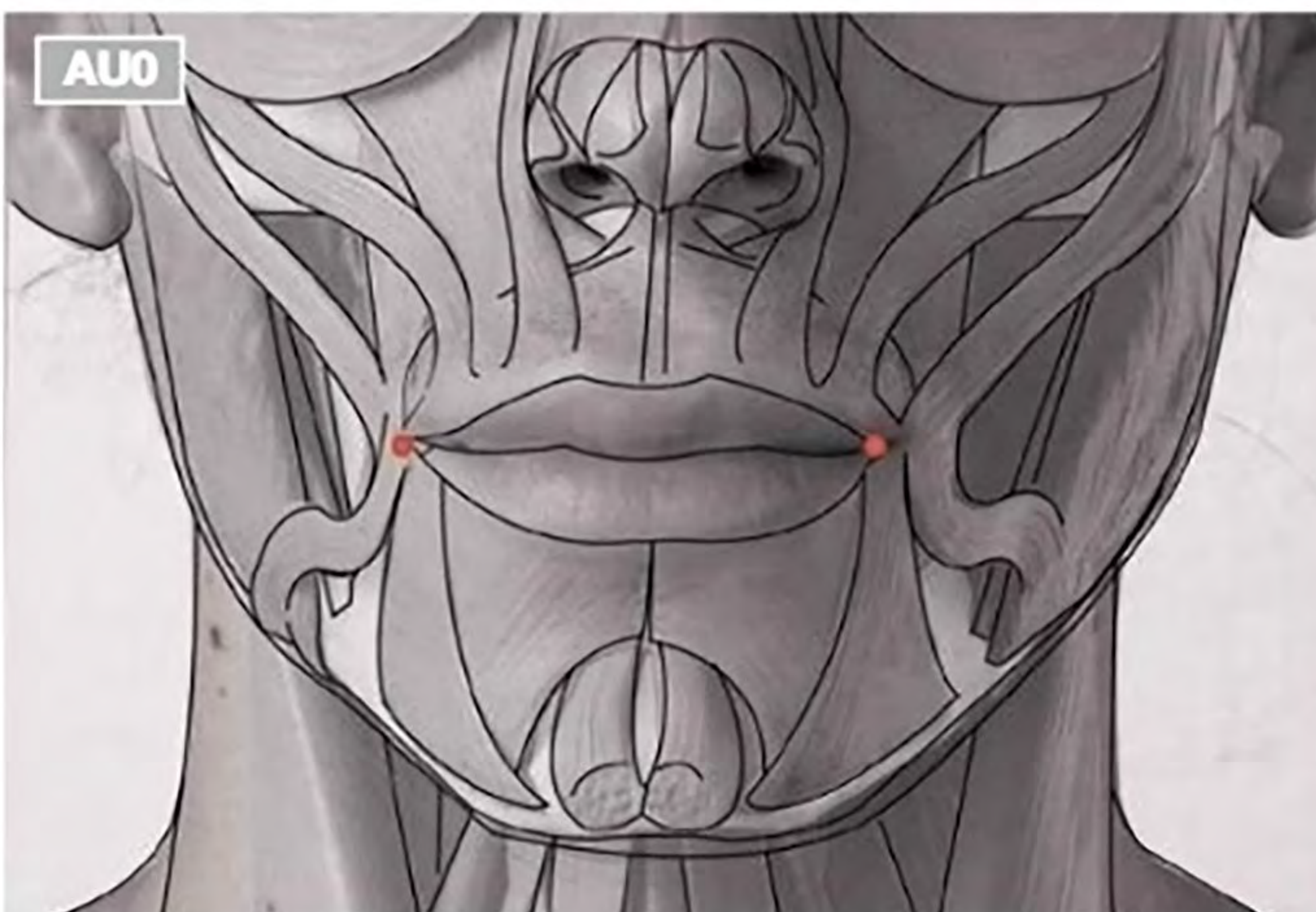

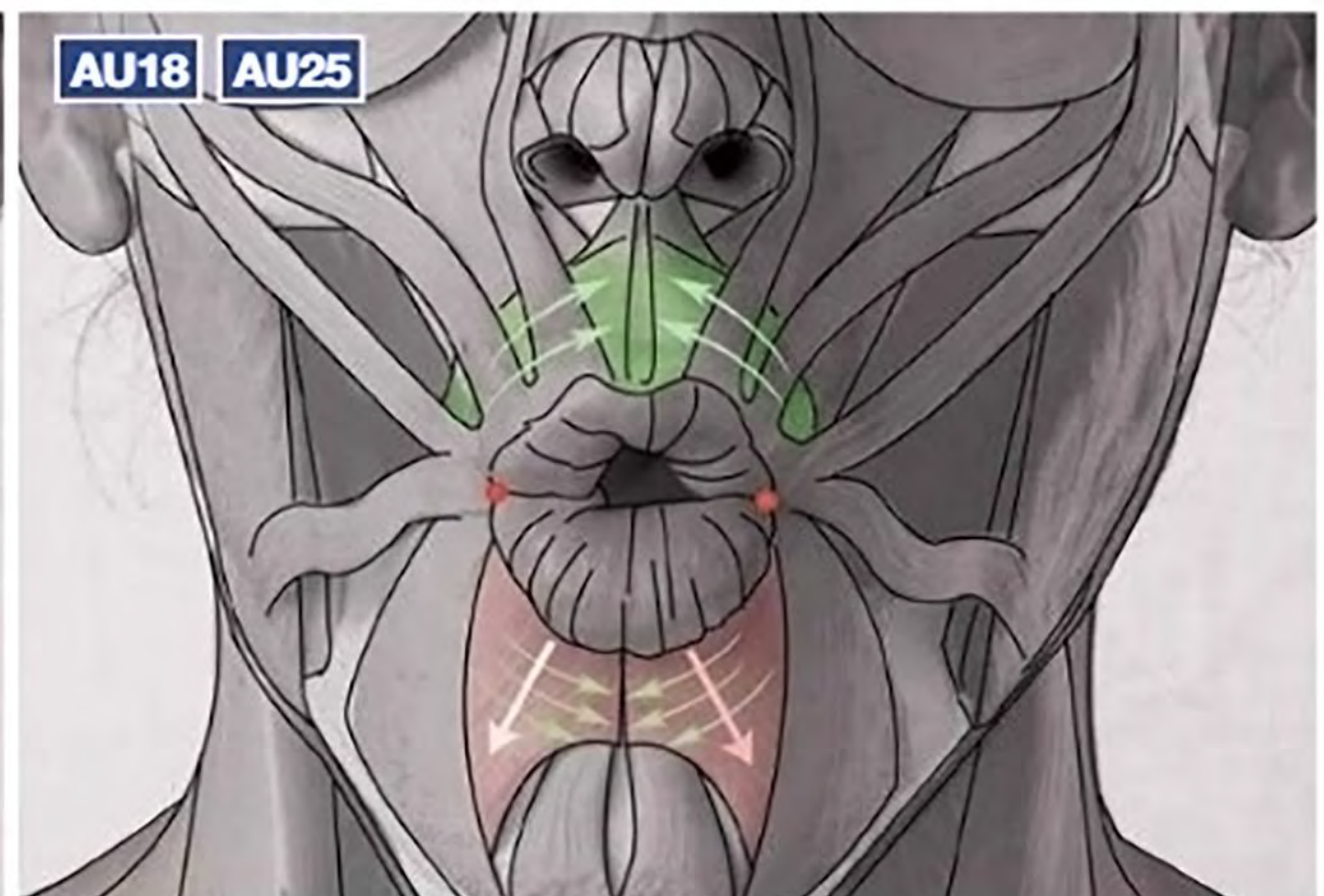

MUSCLES OF THE ORAL GROUP

ACTION UNIT 14 (Dimpler): **BUCCINATOR MUSCLE**

THE **BUCCINATOR (B)** FORMS THE MUSCLE LAYER OF THE CHEEK. IT ARISES FROM THE **OUTER ALVEOLAR MARGINS** OF BOTH **THE UPPER (1)** AND THE **LOWER JAWS (2)** IN THE REGION OF THE MOLAR TEETH AND PASSES TO THE ANGLE OF THE MOUTH, WHERE IT BLENDS WITH THE **ORBICULARIS ORIS (O)**.



BY ITS ACTION OF RETRACTING THE ANGLE OF THE MOUTH AND FLATTENING THE CHEEK, IT COMPRESSES THE CHEEK SO THAT, IN COMBINATION WITH THE TONGUE, FOOD IS PUSHED ONTO AND MAINTAINED ON THE MOLAR SURFACES OF THE TEETH WHEN CHEWING. COMPRESSION OF THE CHEEK AGAINST THE GUMS PREVENTS CHEWED FOOD FROM BECOMING LODGED THERE. THE **BUCCINATOR (B)** ALSO AIDS IN THE ACT OF BLOWING AND WHISTLING.

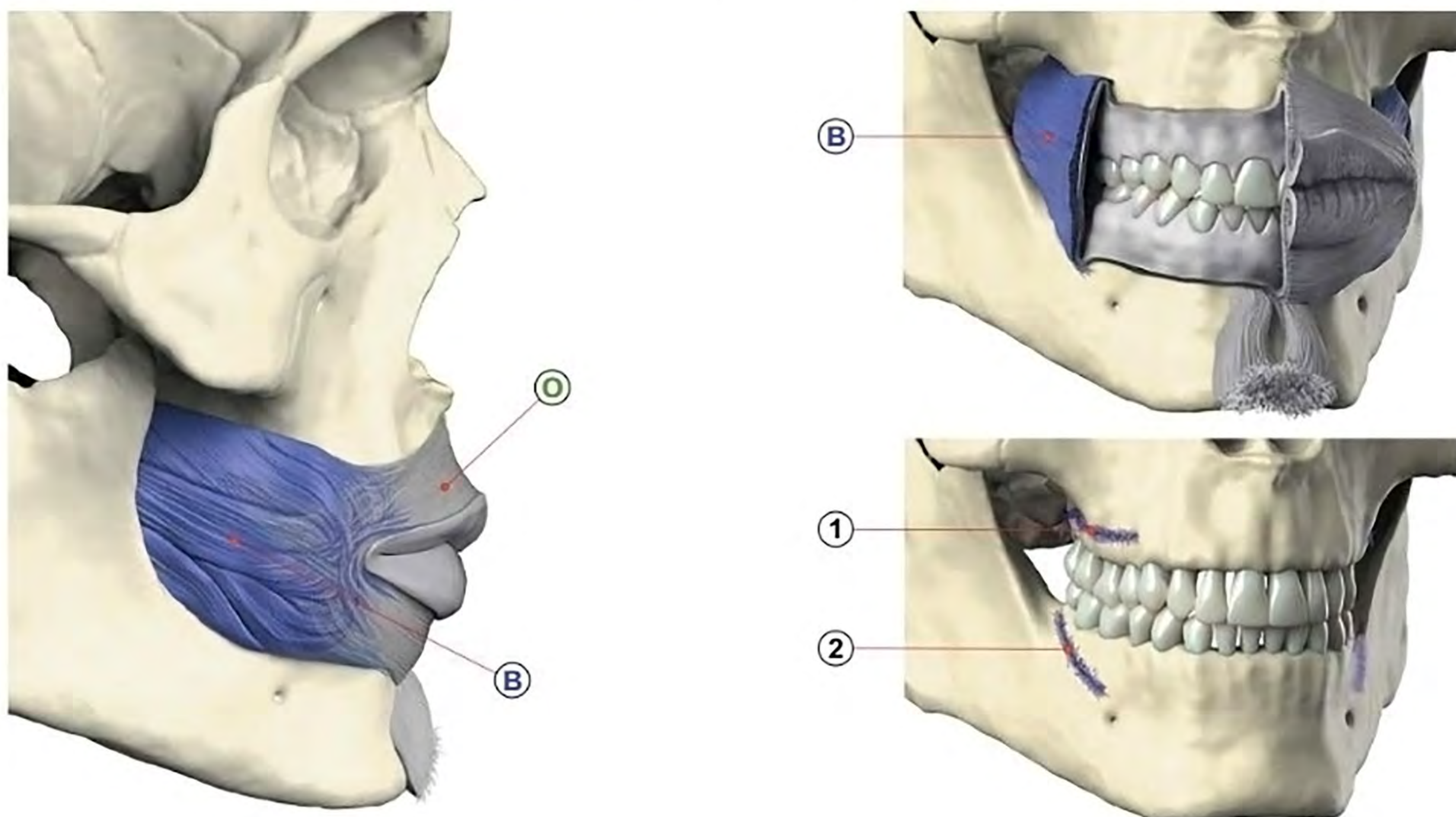

MUSCLES OF THE ORAL GROUP

ACTION UNIT 14 (Dimpler): **BUCCINATOR MUSCLE**

APPEARANCE CHANGES DUE TO AU14:

- a** – TIGHTENS THE CORNERS OF THE MOUTH PULLING THE CORNERS SOMEWHAT INWARDS, AND NARROWING THE LIP CORNERS
- b** – PRODUCES THE WRINKLES AND/OR BULGE AT THE LIP CORNER
- c** – MAY CAUSE DIMPLE-LIKE WRINKLE BEYOND THE LIP CORNER
- d** – STRETCHES LIPS LATERALLY AND TO A LIMITED EXTENT, FLATTENS THEM
- e** – MAY DEEPEN NASOLABIAL FURROW
- f** – PULLS THE SKIN BELOW THE LIP CORNERS AND THE CHIN BOSS UP, FATTENING AND STRETCHING THE CHIN
- g** – MAY CAUSE A SHORT BULGE OR WRINKLE AT THE LIP CORNERS WHICH EXTENDS THE LINE BETWEEN THE LIPS DOWN TOWARDS THE CHIN



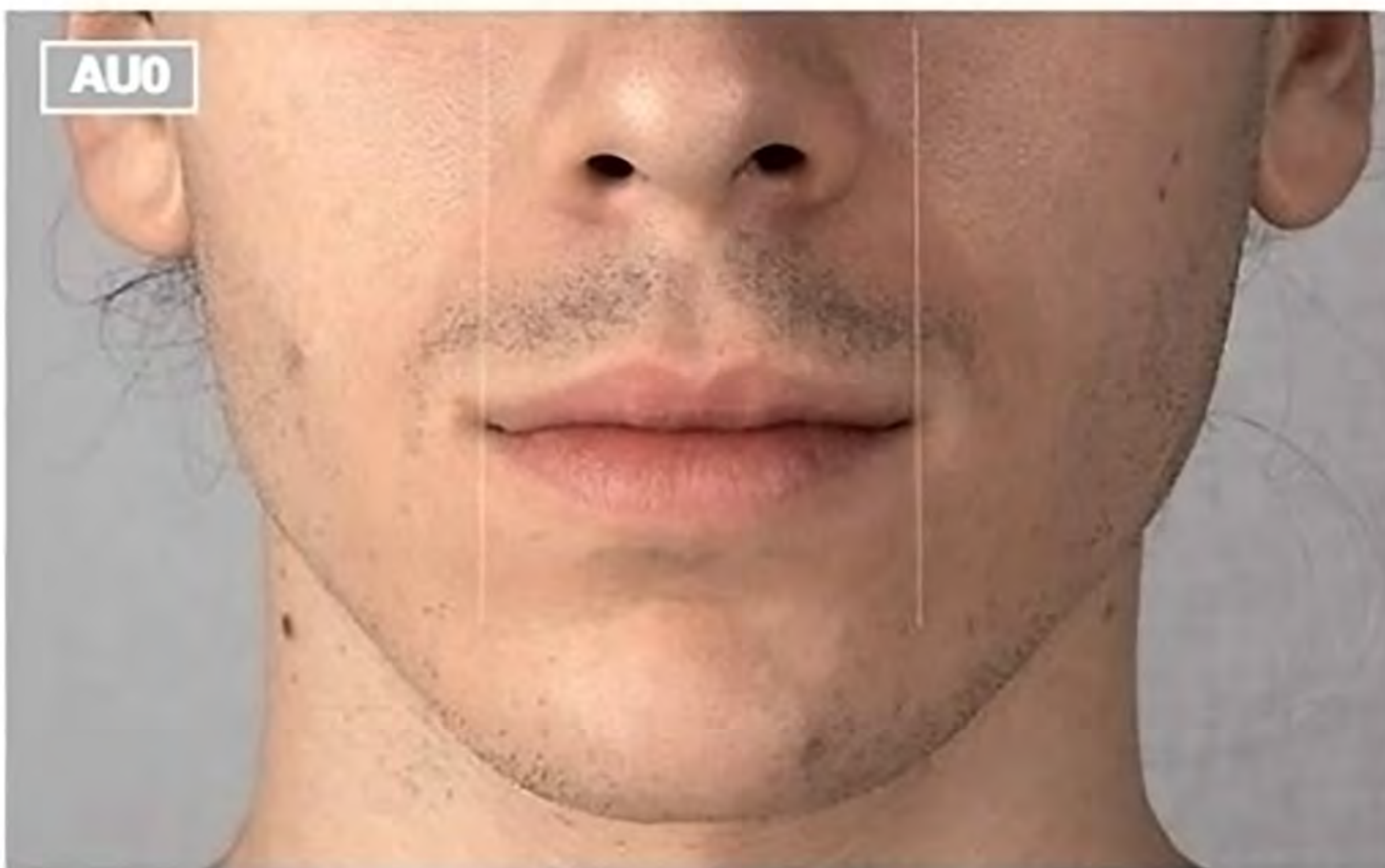

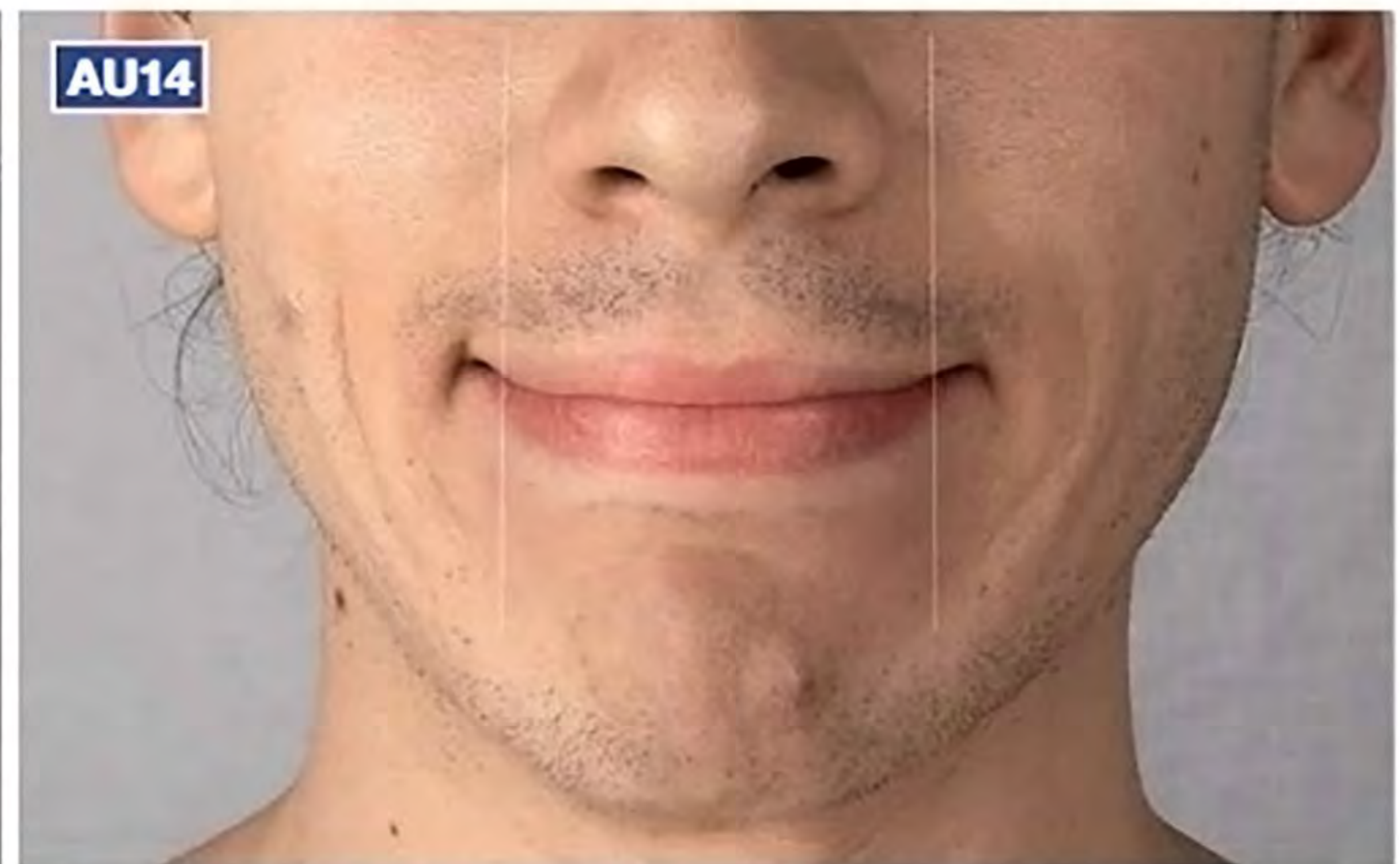

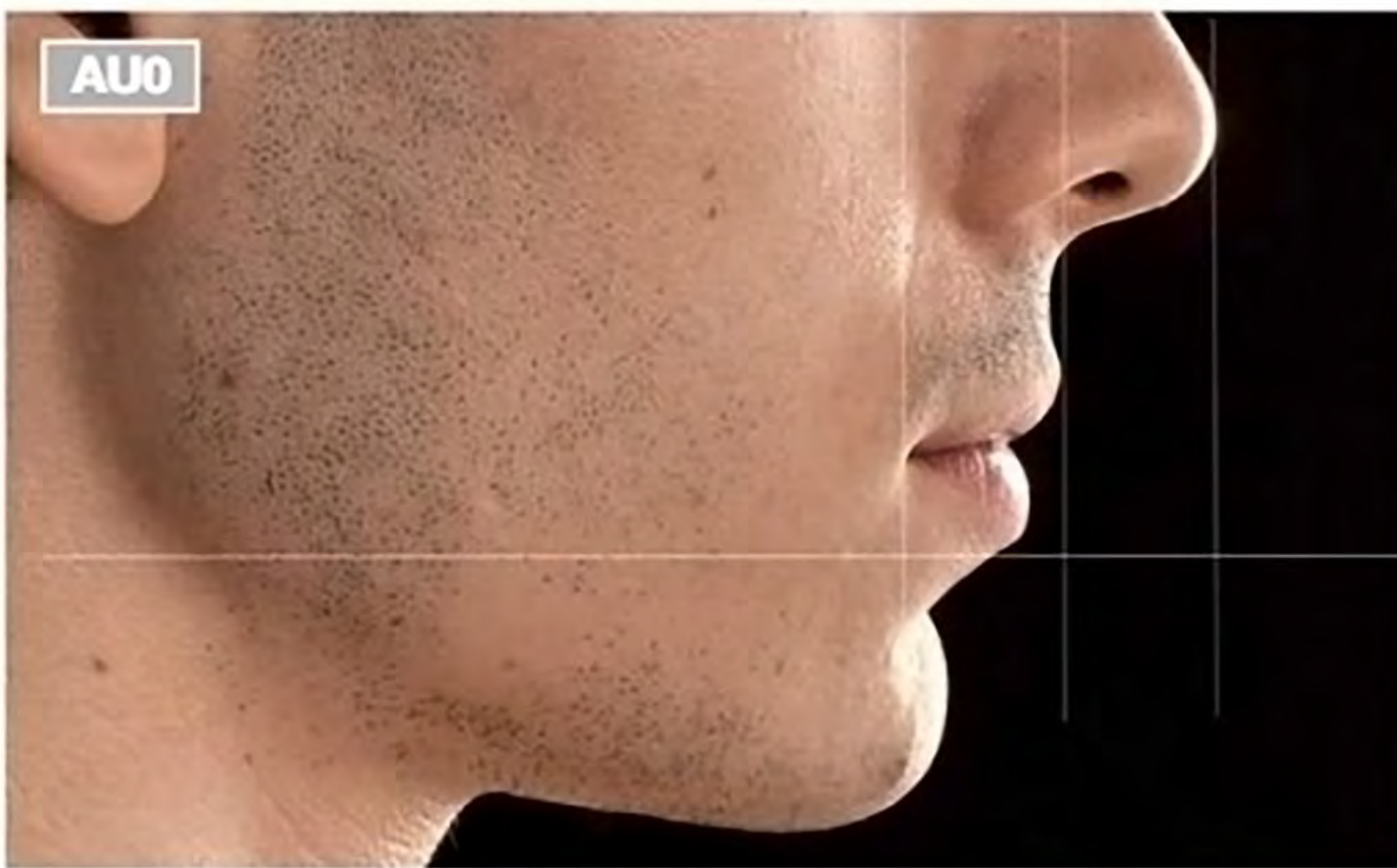

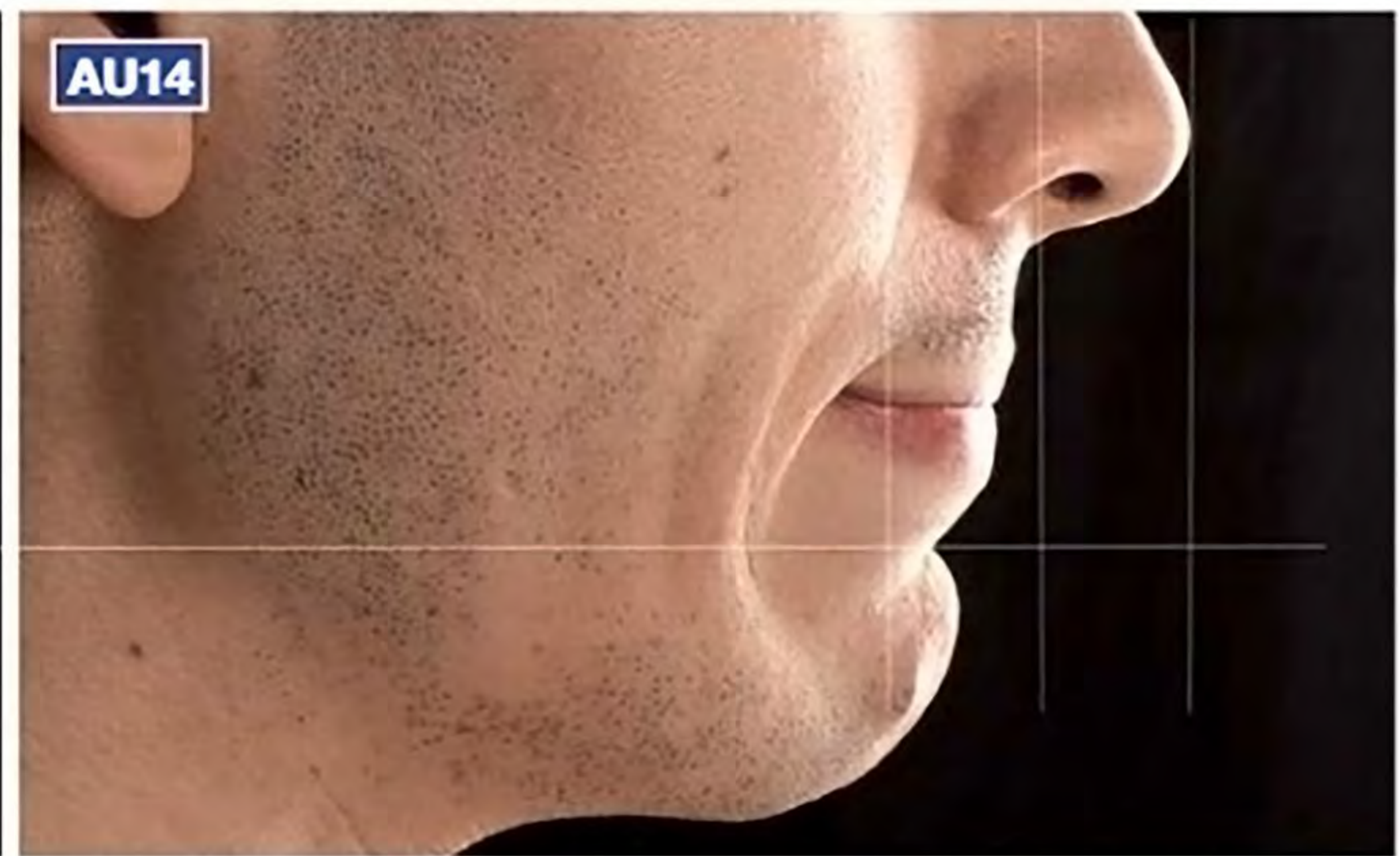

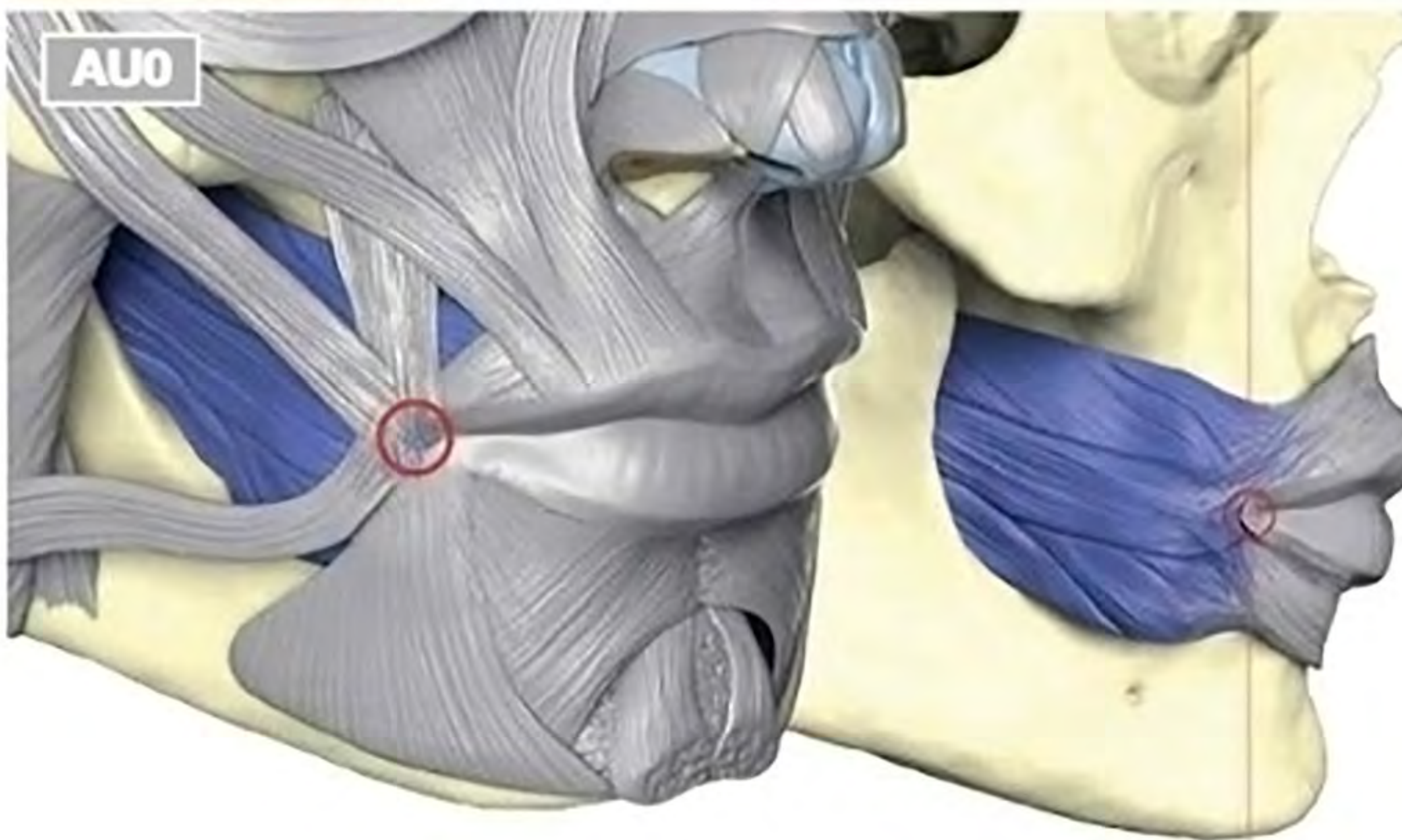

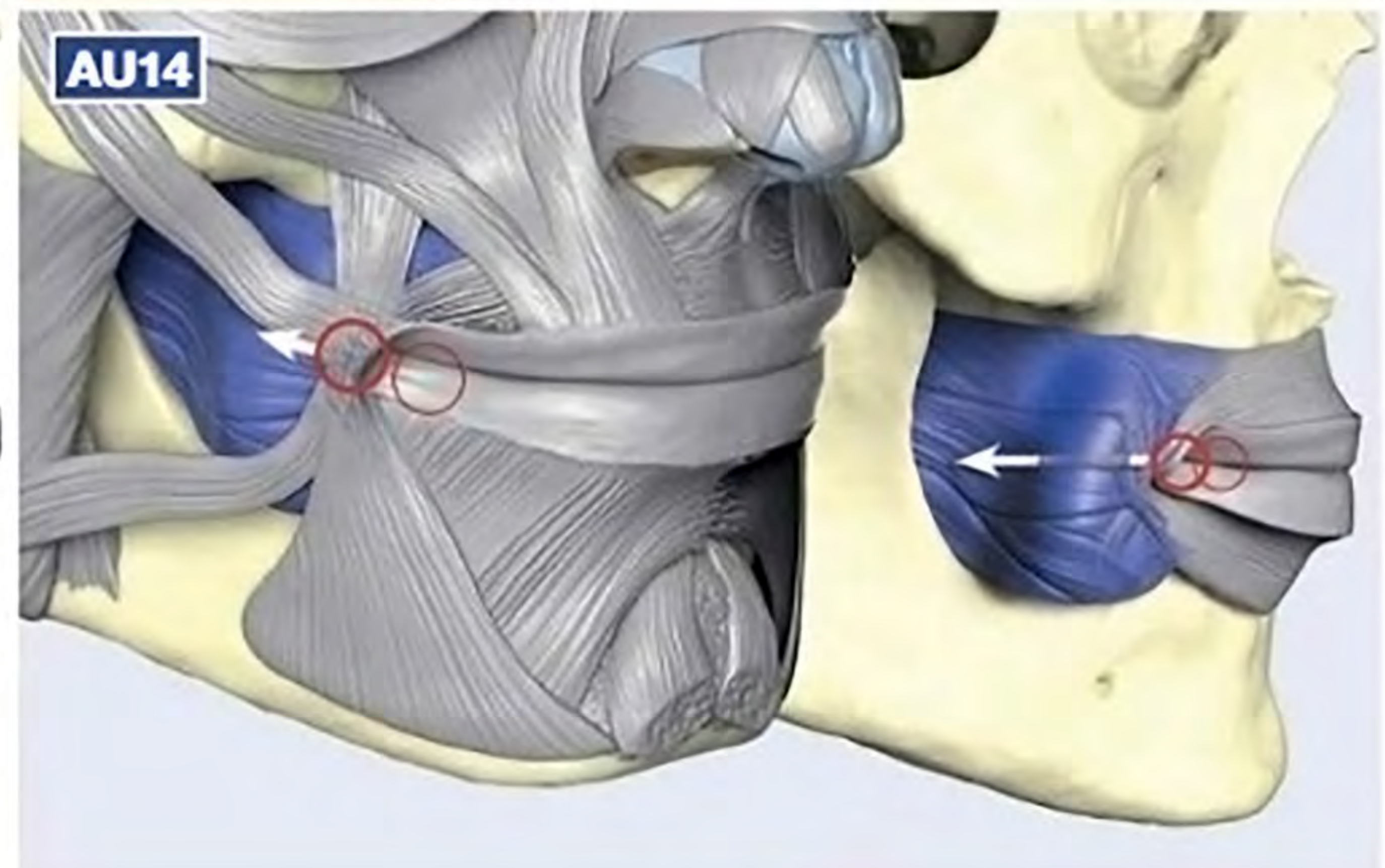

MUSCLES OF THE ORAL GROUP

ACTION UNIT **33** (Cheek blow)



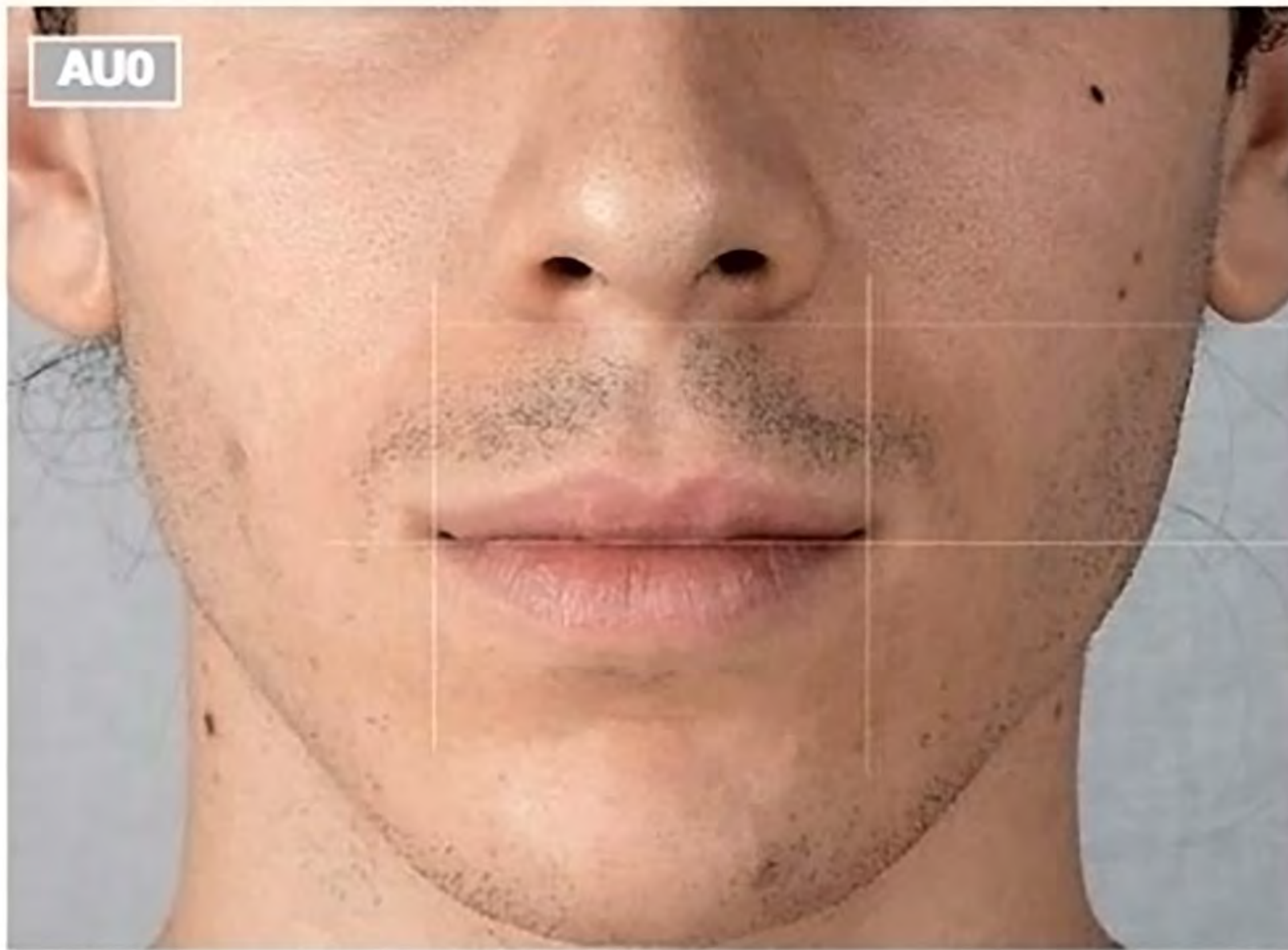

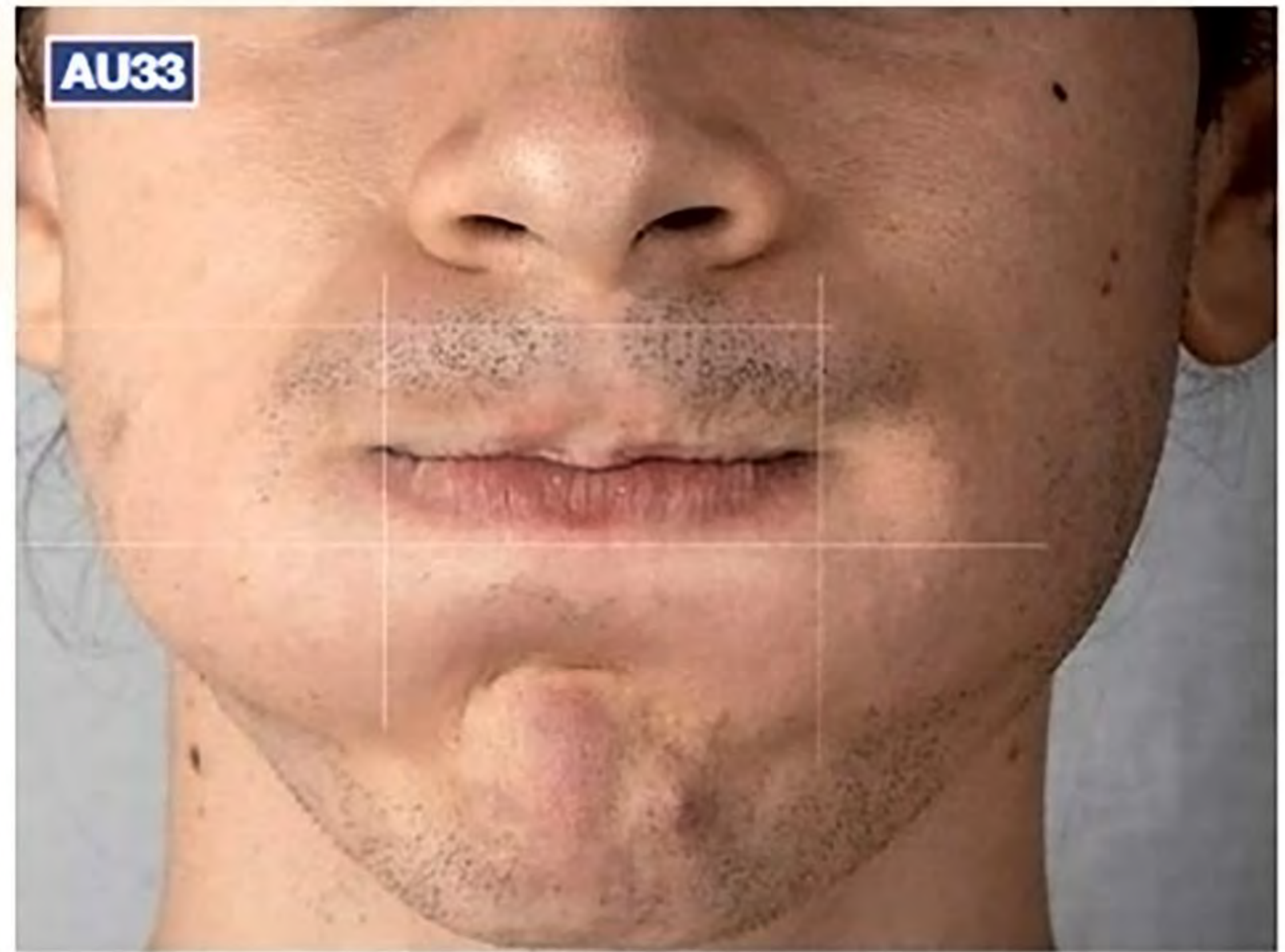

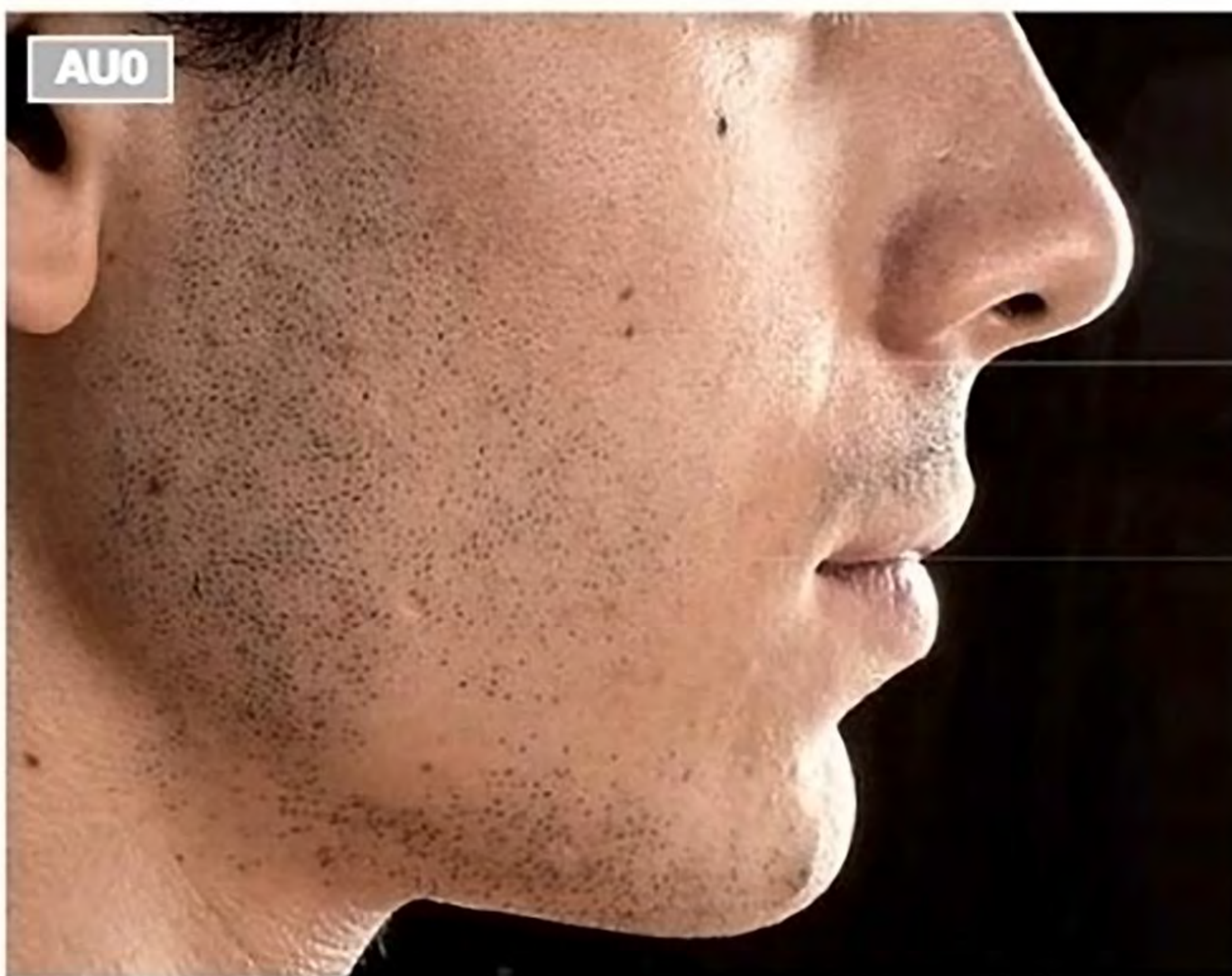

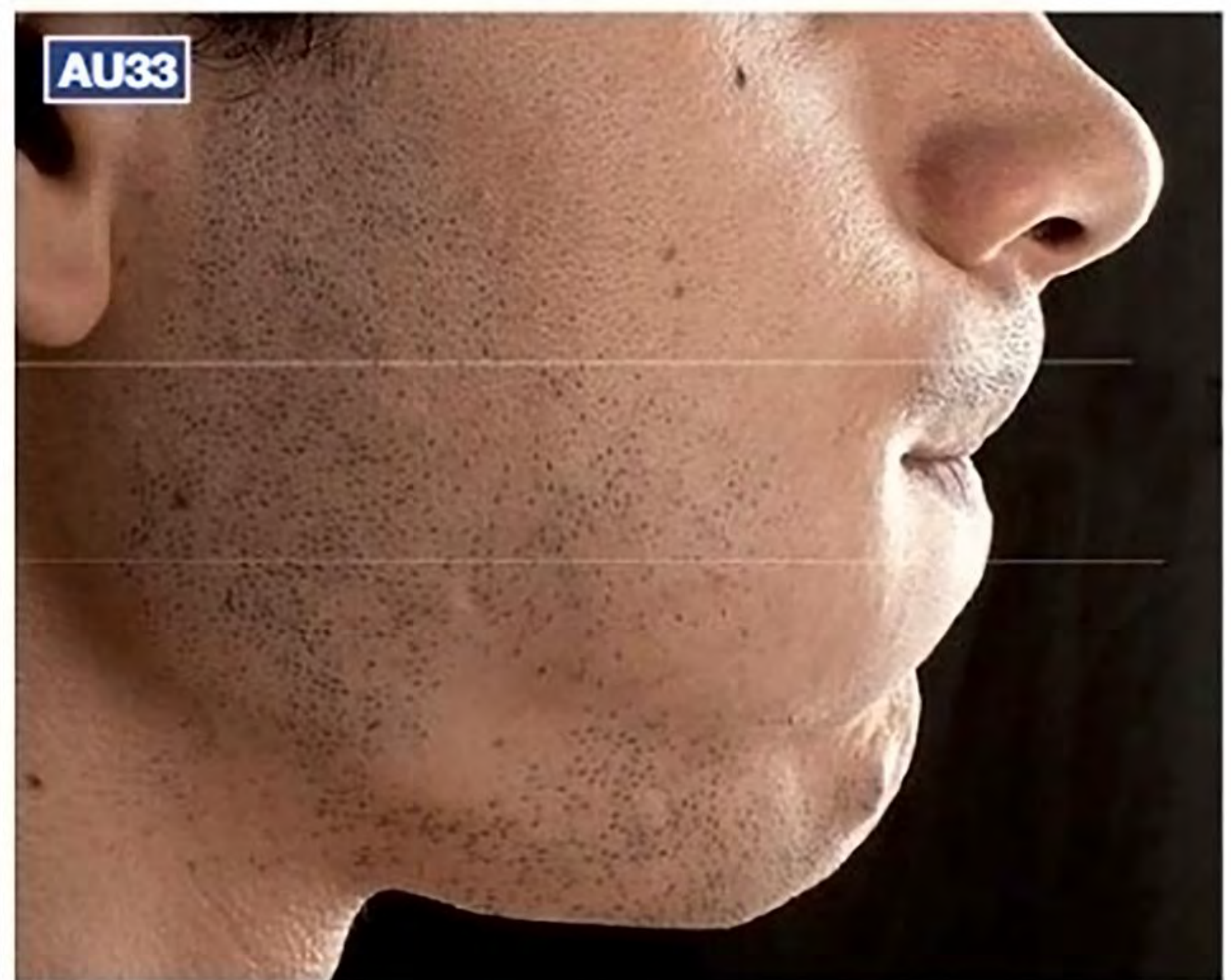

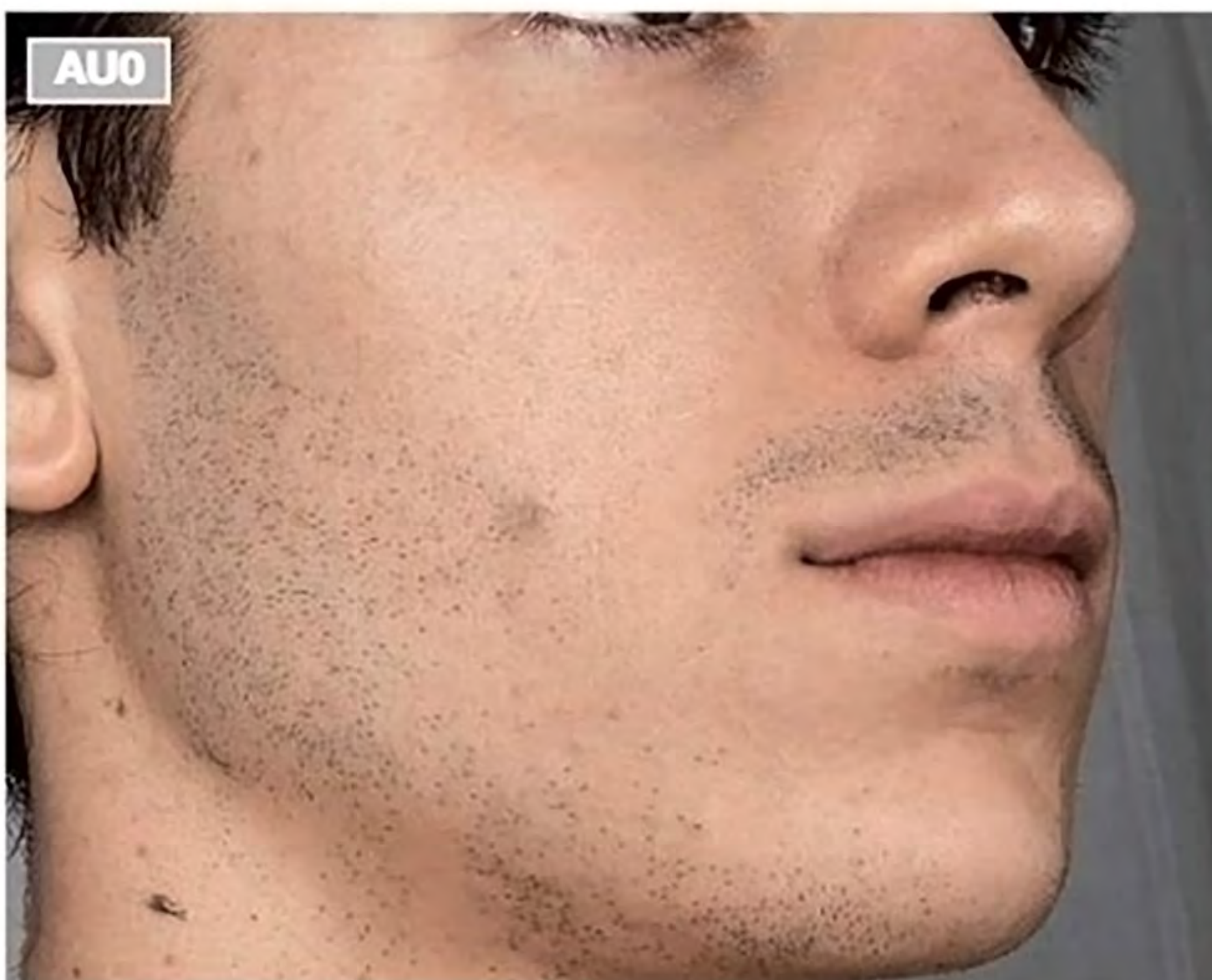

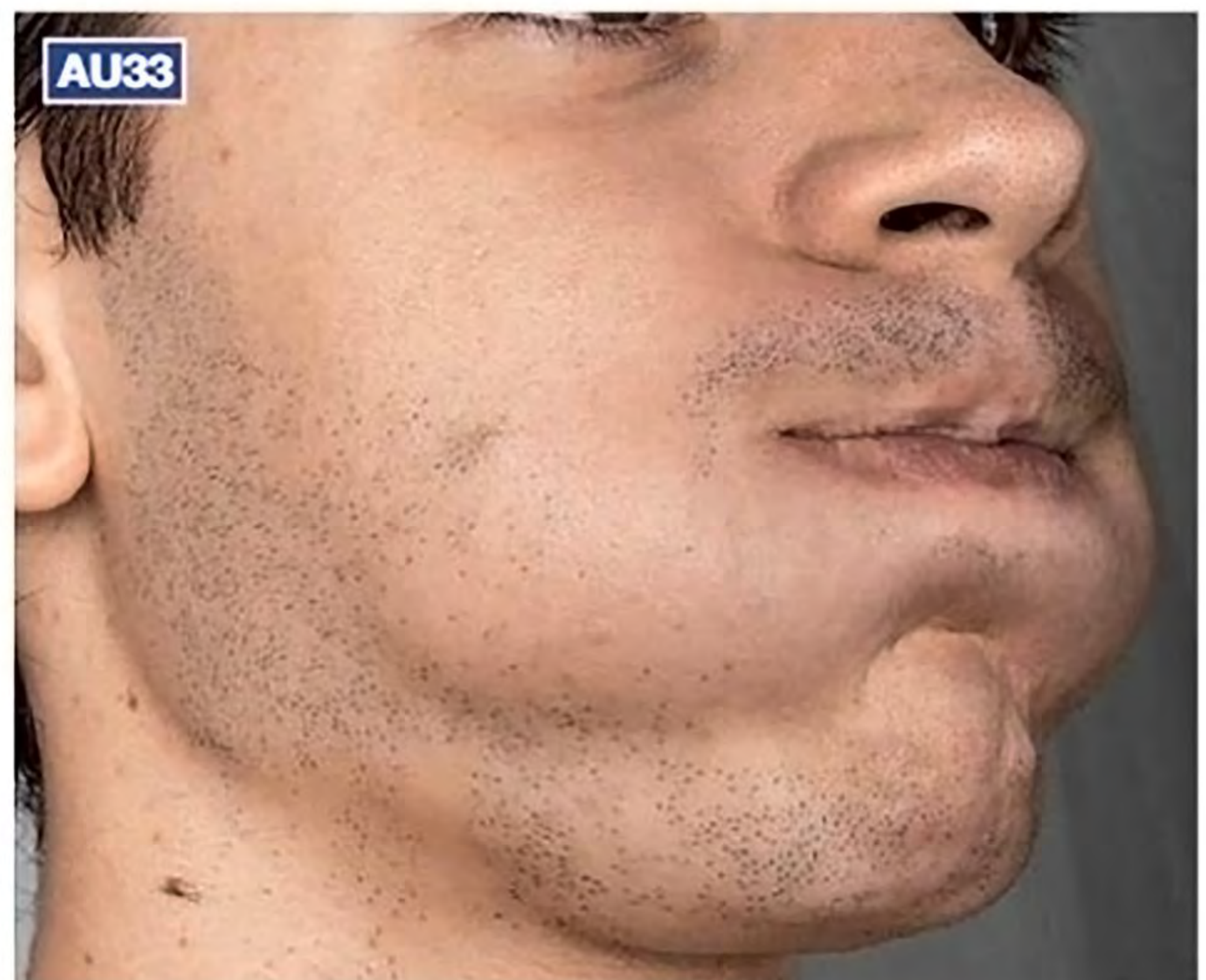

MUSCLES OF THE ORAL GROUP

ACTION UNIT **33** (Cheek blow)

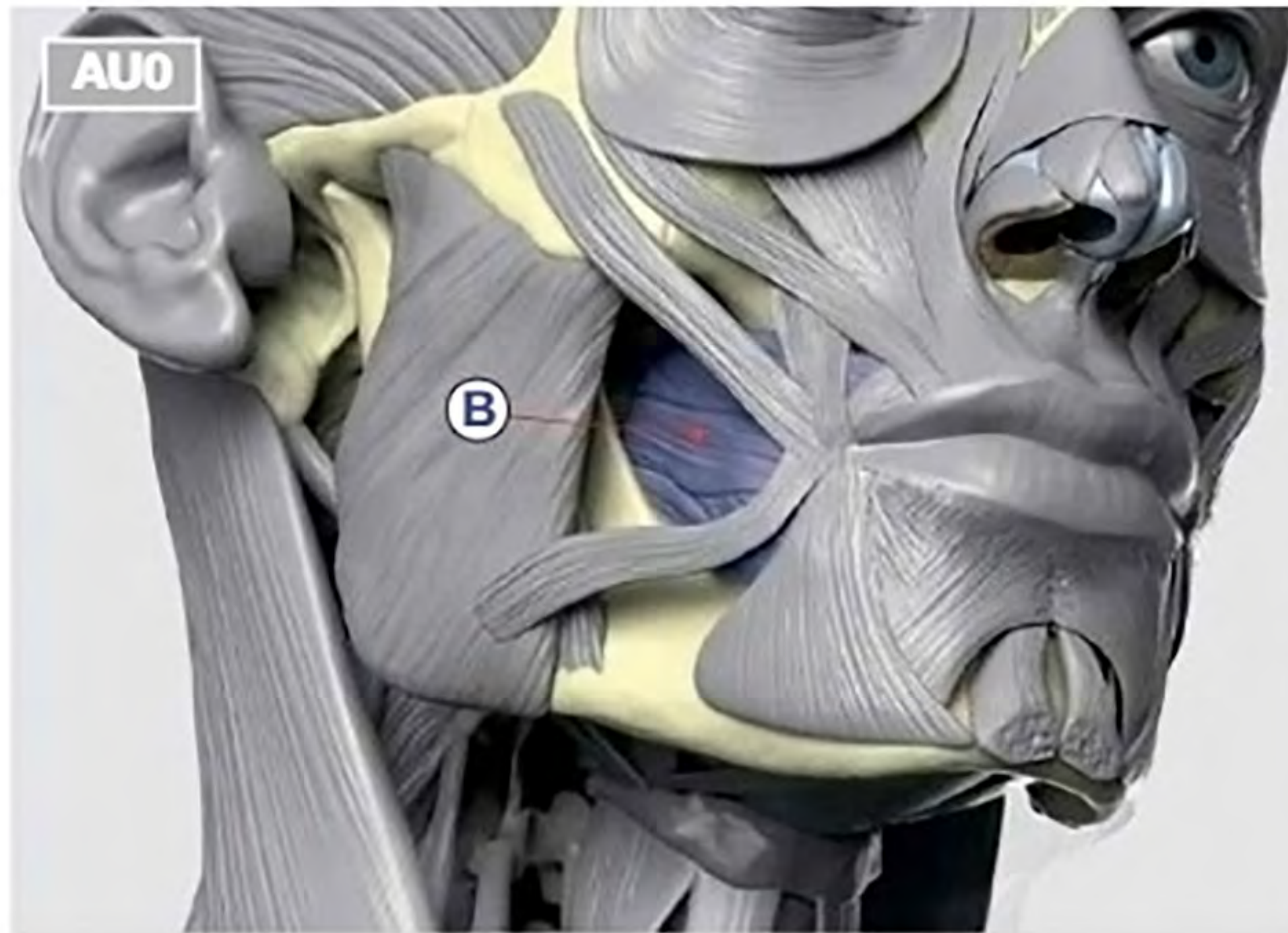

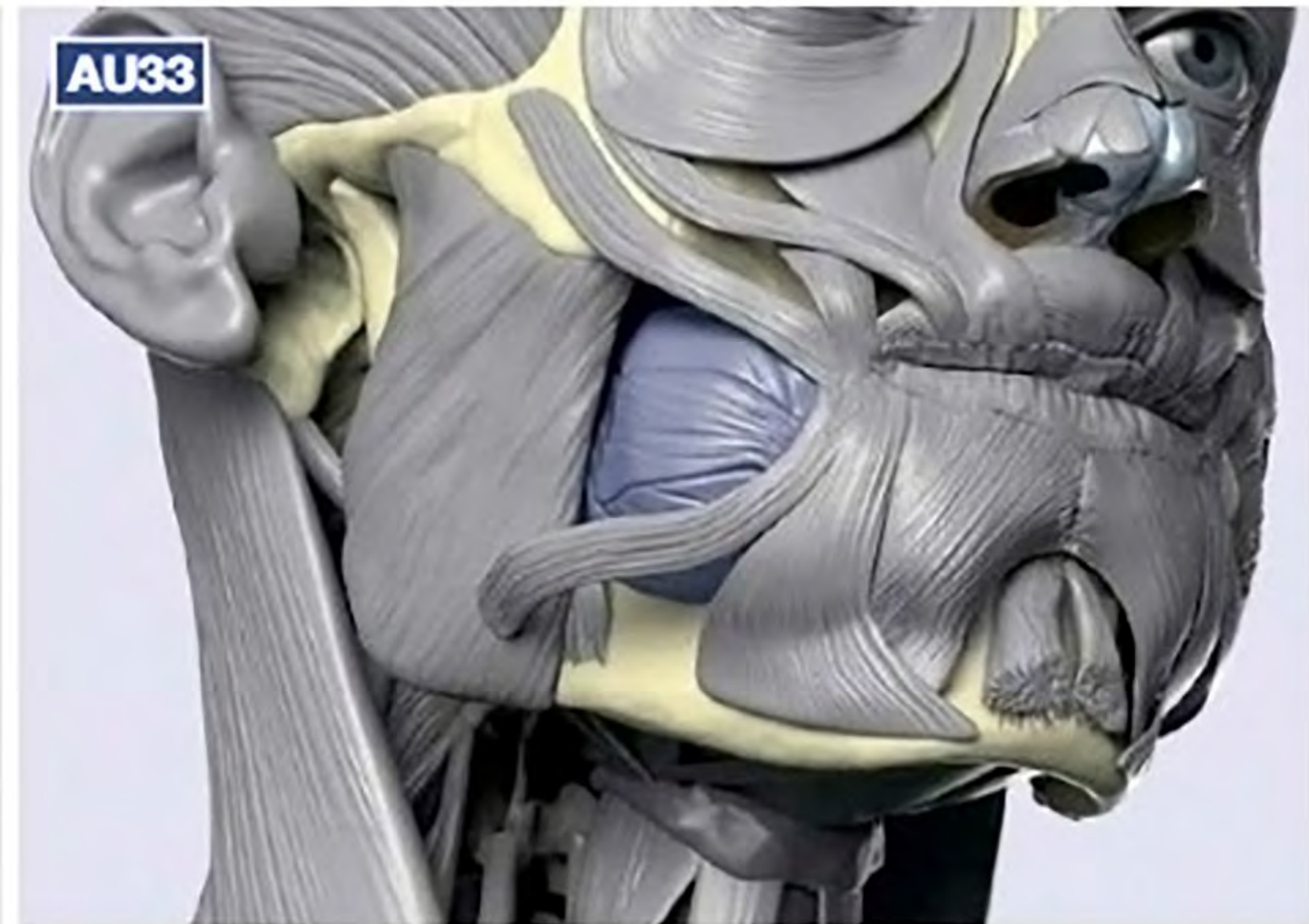

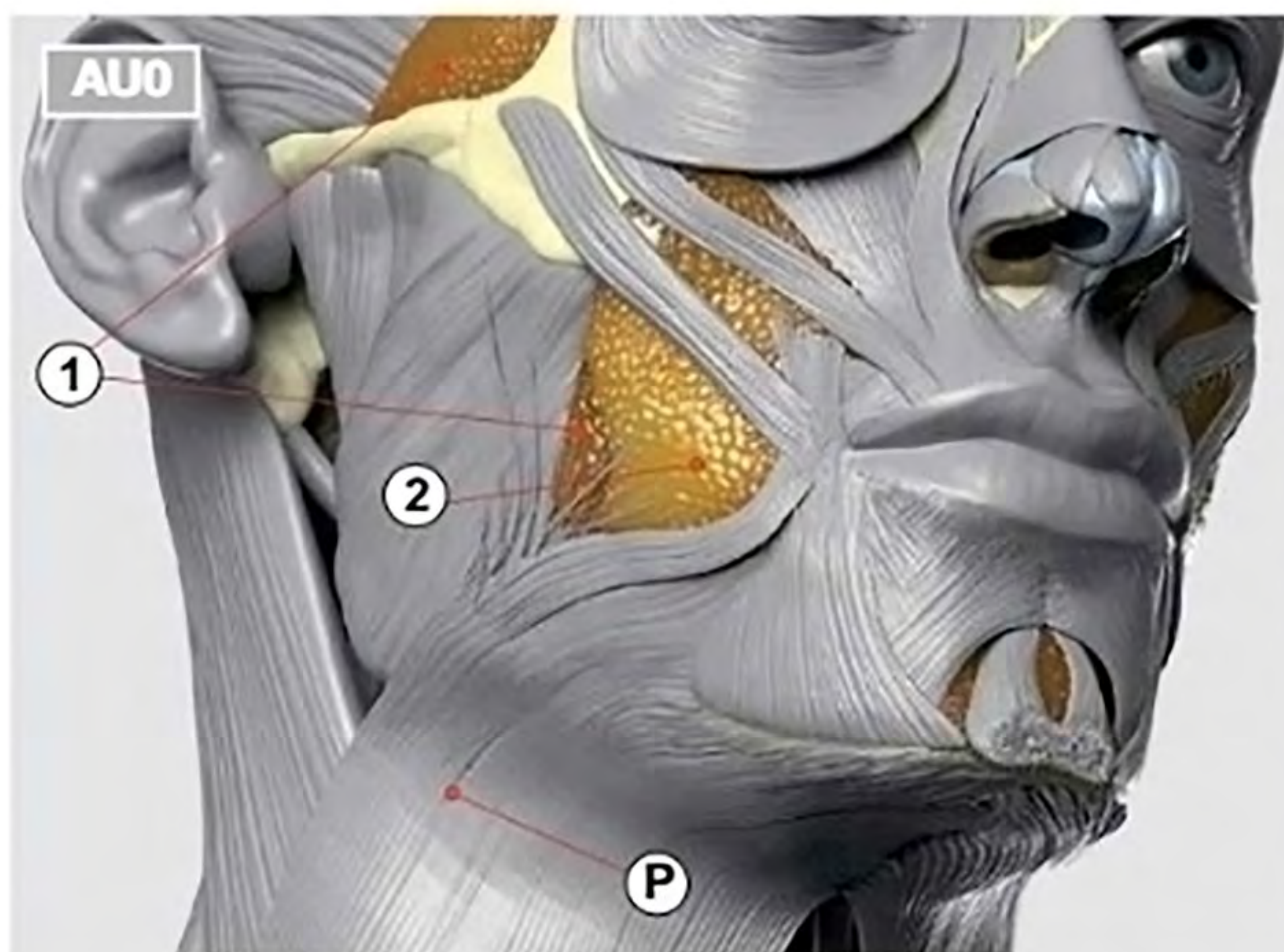

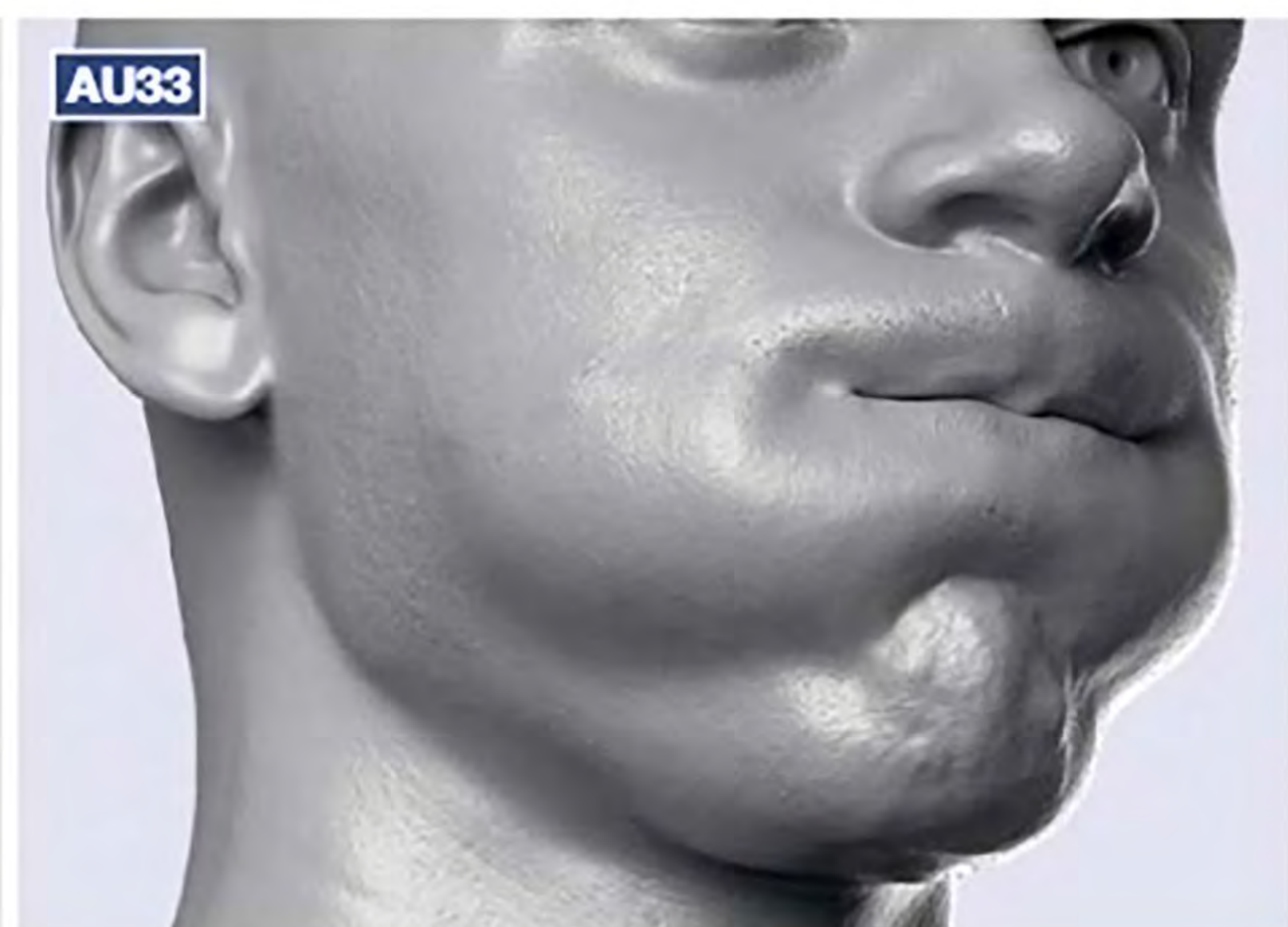

- ① BUCCAL FAT PAD
- ② MALAR FAT PAD

- Ⓑ BUCCINATOR
- Ⓟ PLATYSMA

MUSCLES OF THE ORAL GROUP

MENTALIS



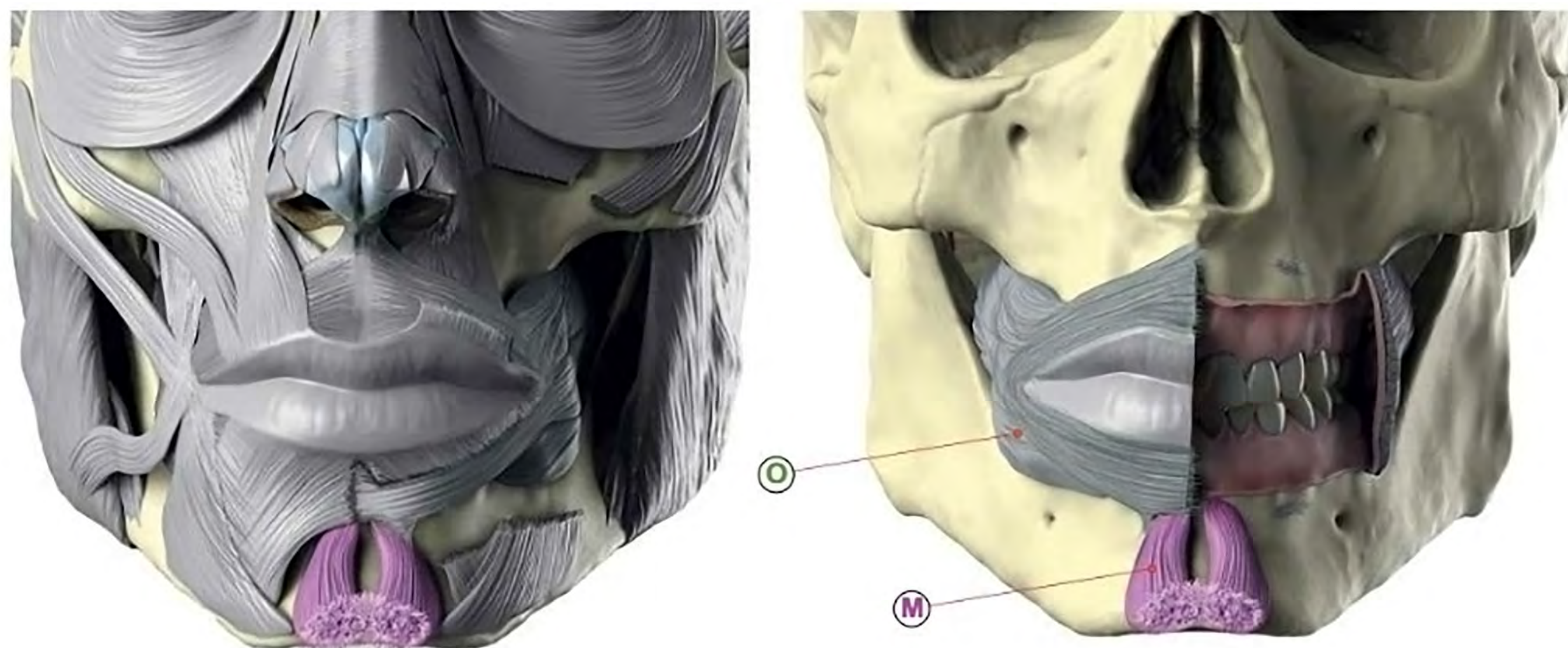

MENTALIS (M) IS A PAIRED CENTRAL MUSCLE, SITUATED AT THE TIP OF THE CHIN. IT ORIGINATES FROM THE **ANTERIOR PART OF THE MANDIBLE** DIRECTLY BELOW THE LOWER LIP NEAR THE ROOTS OF THE SECOND INCISORS (a) AND INSERTS INTO THE SOFT TISSUE OF THE CHIN. IT IS RESPONSIBLE FOR RAISING THE CENTRAL PORTION OF THE LOWER LIP AND CHIN. SINCE IT WORKS TO WRINKLE THE CHIN, THE MENTALIS, TOGETHER WITH **ORBICULARIS ORIS (O)**, PUSHES THE LOWER LIP OUT AND THUS IS OFTEN CALLED THE **'POUTING MUSCLE'**. SOMEONE WHO EXAGGERATES HIS OR HER EXPRESSION OF DISPLEASURE OR SADNESS WILL MOST LIKELY USE THIS MUSCLE.



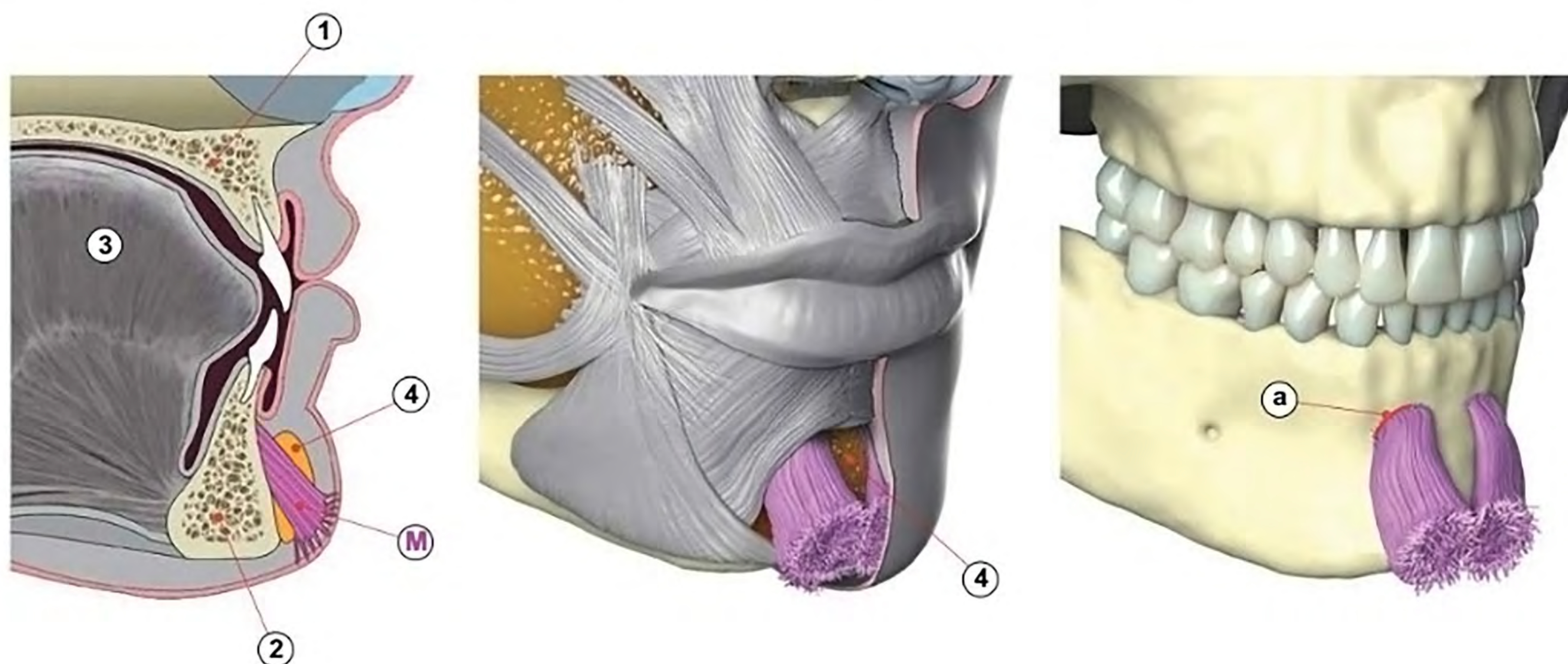

① MAXILLA

② MANDIBLE

③ TONGUE

④ MENTAL FAT PAD


M MENTALIS

MUSCLES OF THE ORAL GROUP

ACTION UNIT 17 (Chin raiser): **MENTALIS MUSCLE**



APPEARANCE CHANGES DUE TO AU17:

- a – PUSHES THE CHIN BELOW UPWARD
- b – PUSHES THE LOWER LIP UPWARD
- c – MAY CAUSE WRINKLES TO APPEAR ON THE CHIN BOSS AS SKIN IS DRAWN INWARD AND UPWARD, AND MAY PRODUCE A DEPRESSION CALLED **MENTAL CREASE (mc)** MIDLINE UNDER THE LOWER LIP
- d – CAUSES THE APPEARANCE OF AN  OR ARCH SHAPE OF THE MOUTH AND MENTAL CREASE
- e – IF THE ACTION IS STRONG, THE LOWER LIP MAY PROTRUDE

A PEBBLE CHIN IS CAUSED BY OVER ACTIVITY OF THE **MENTALIS** MUSCLE AND CAN RESULT IN PITTED AND “**ORANGE PEEL TEXTURE**”, AND DEEP TRANSVERSE **MENTAL CREASE (mc)** AS **MENTALIS** FIBERS INSERT ON THE SKIN.



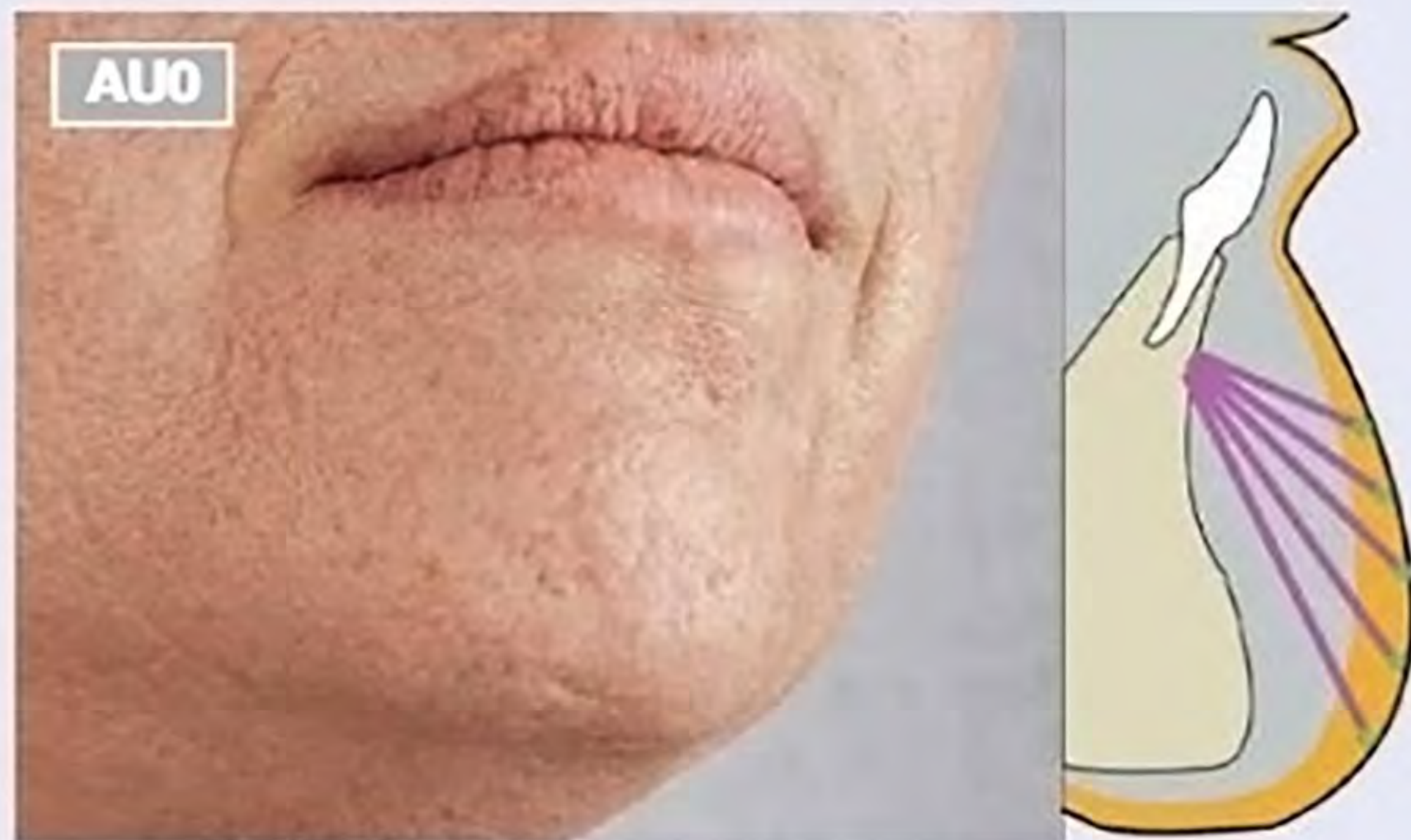

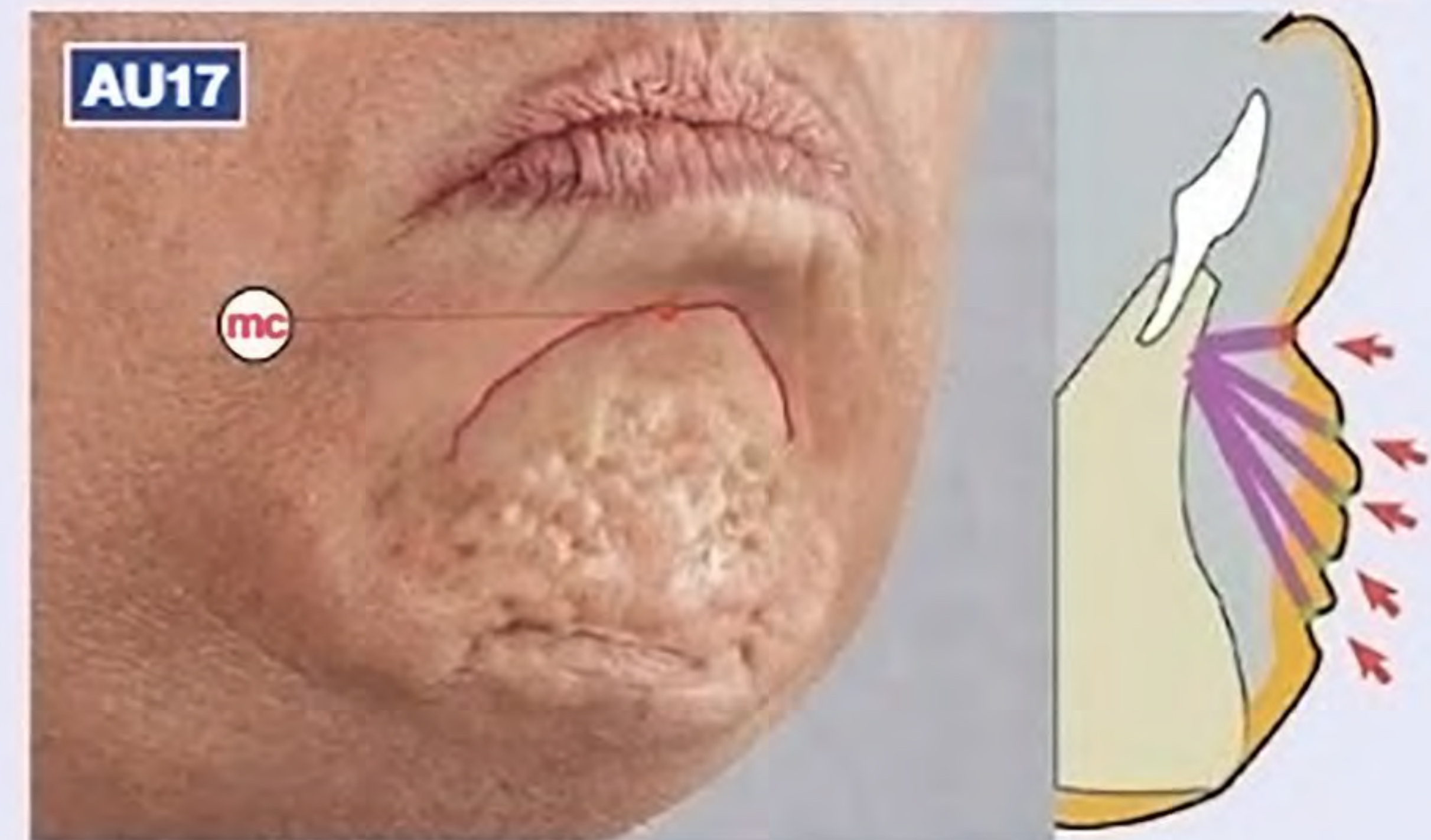

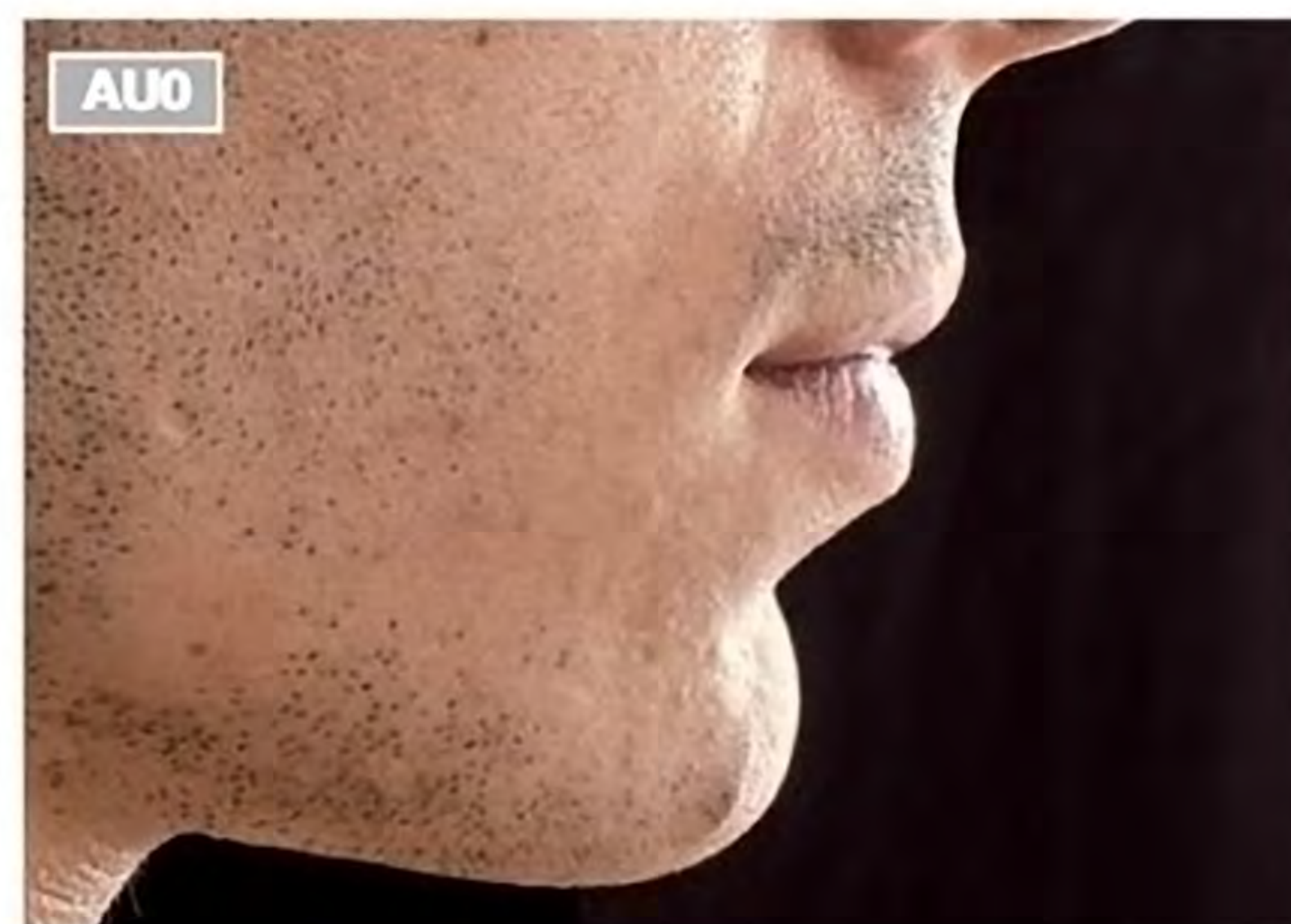

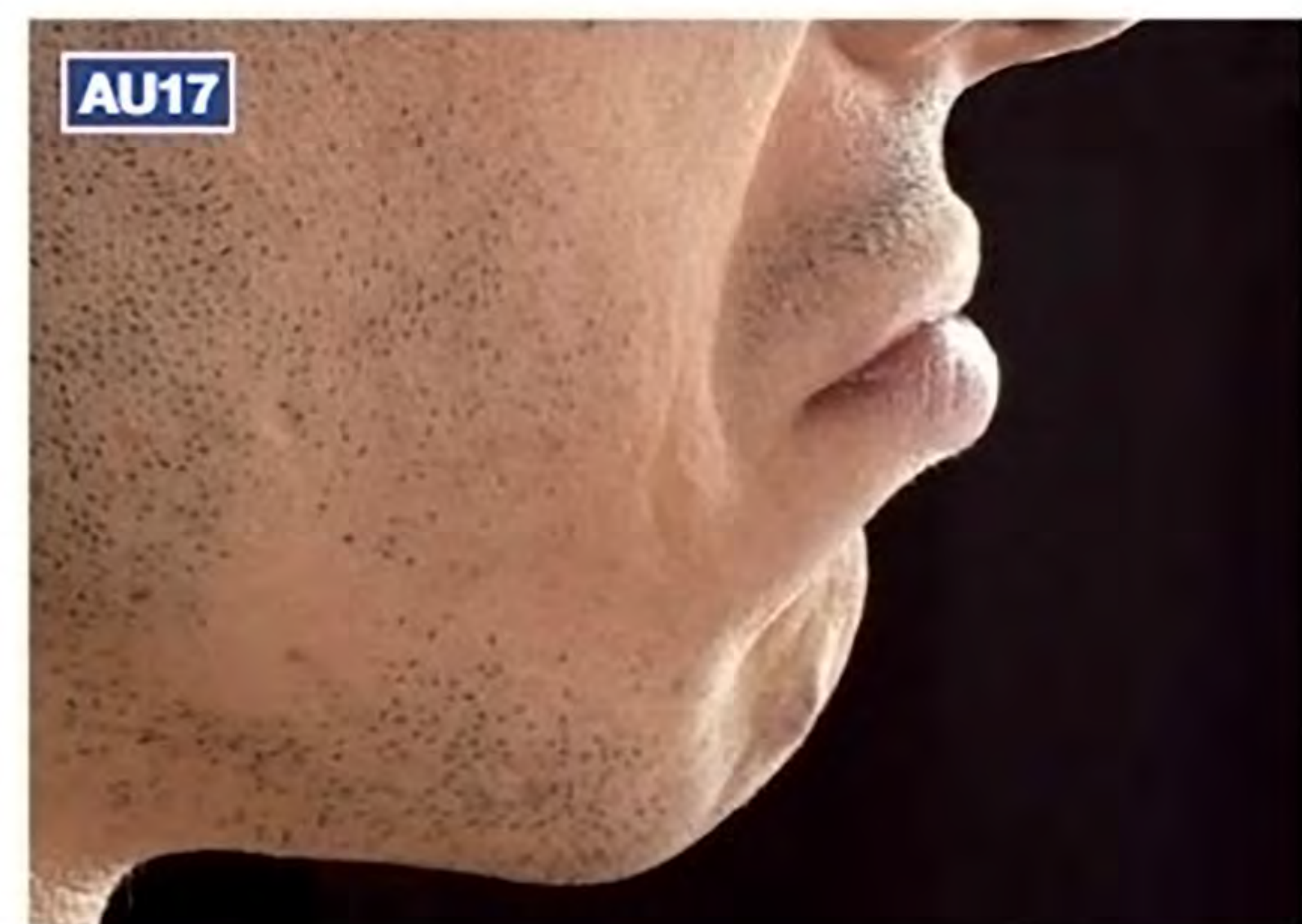

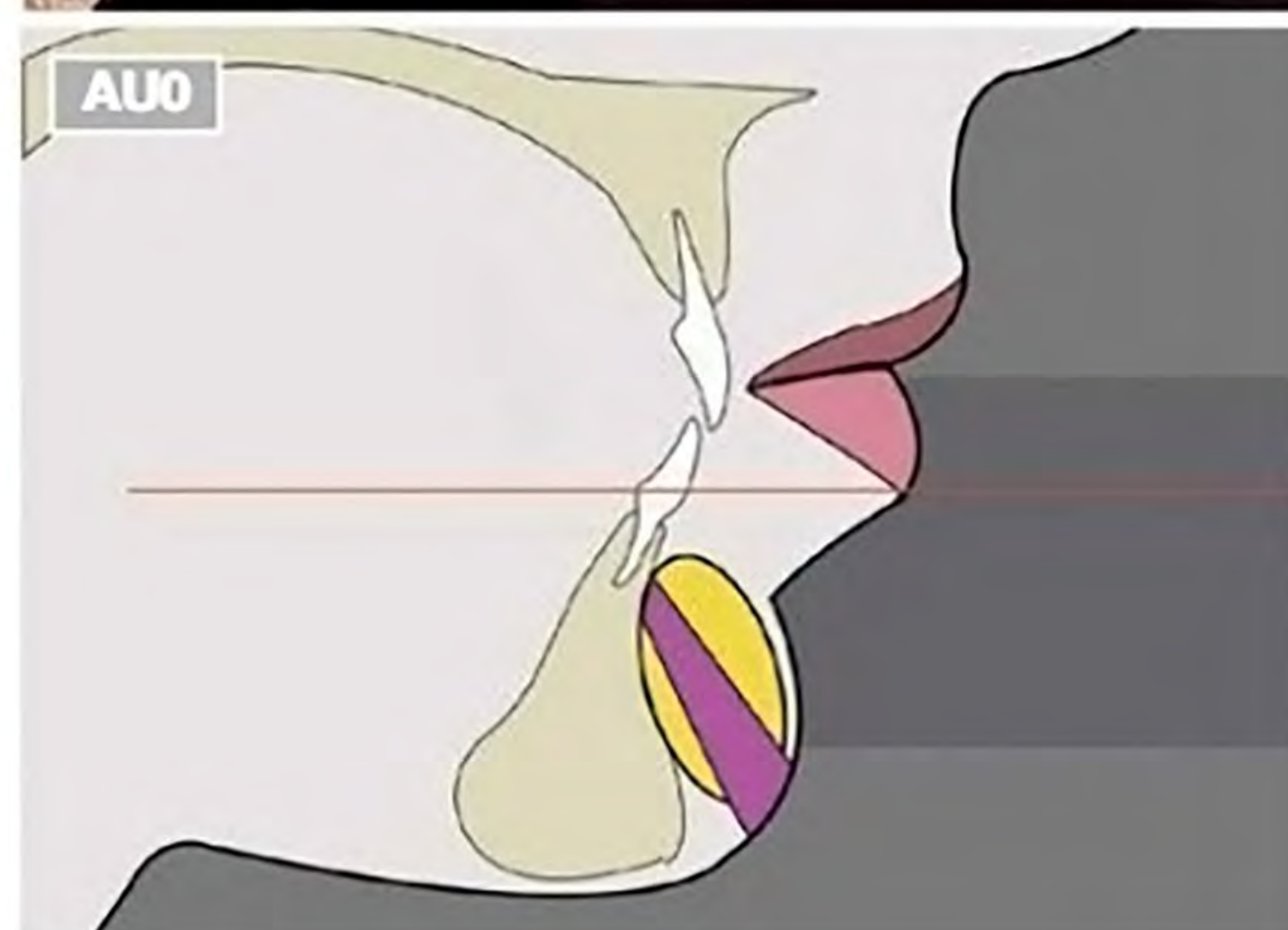

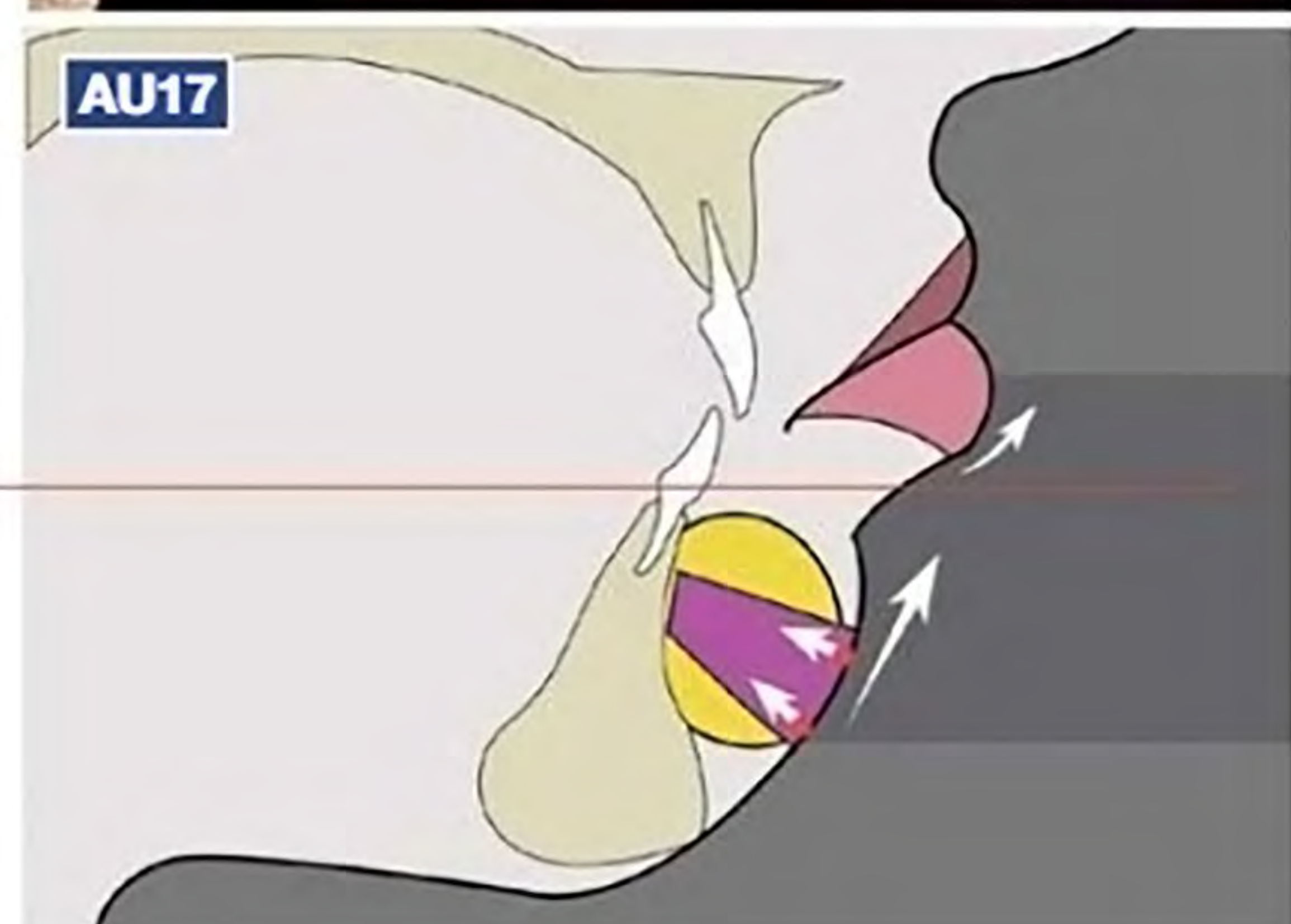

MUSCLES OF THE ORAL GROUP

DEPRESSOR ANGULI ORIS



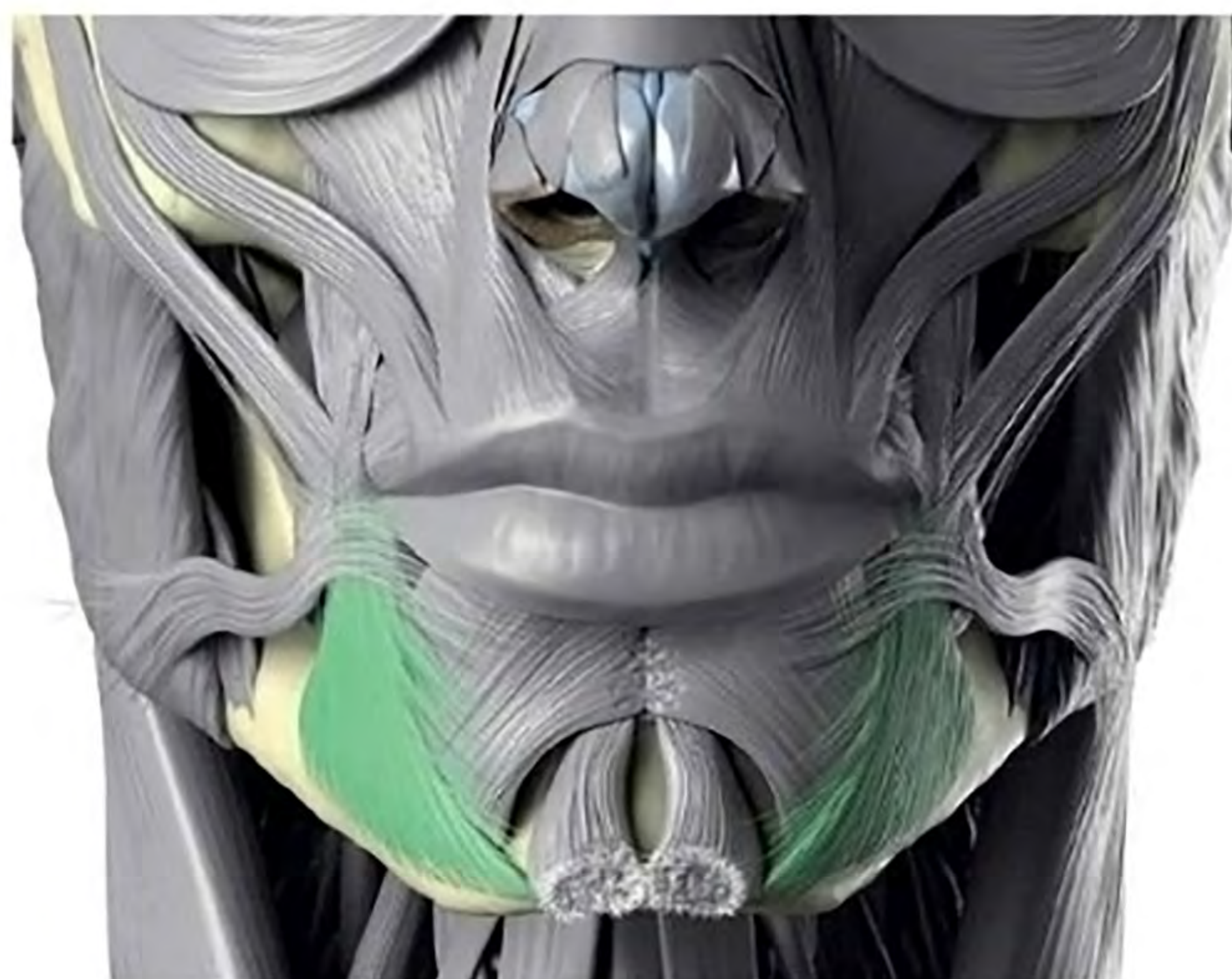

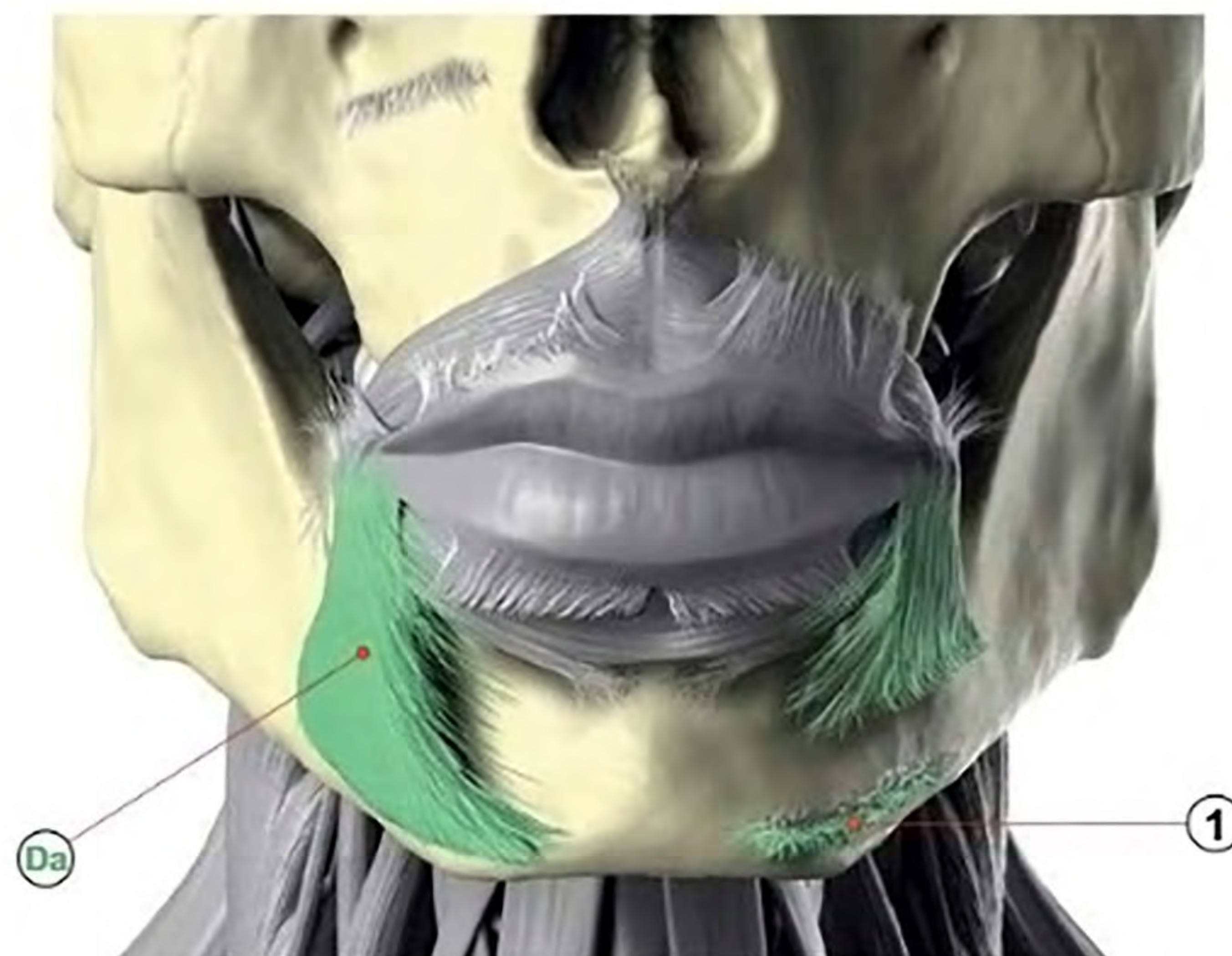

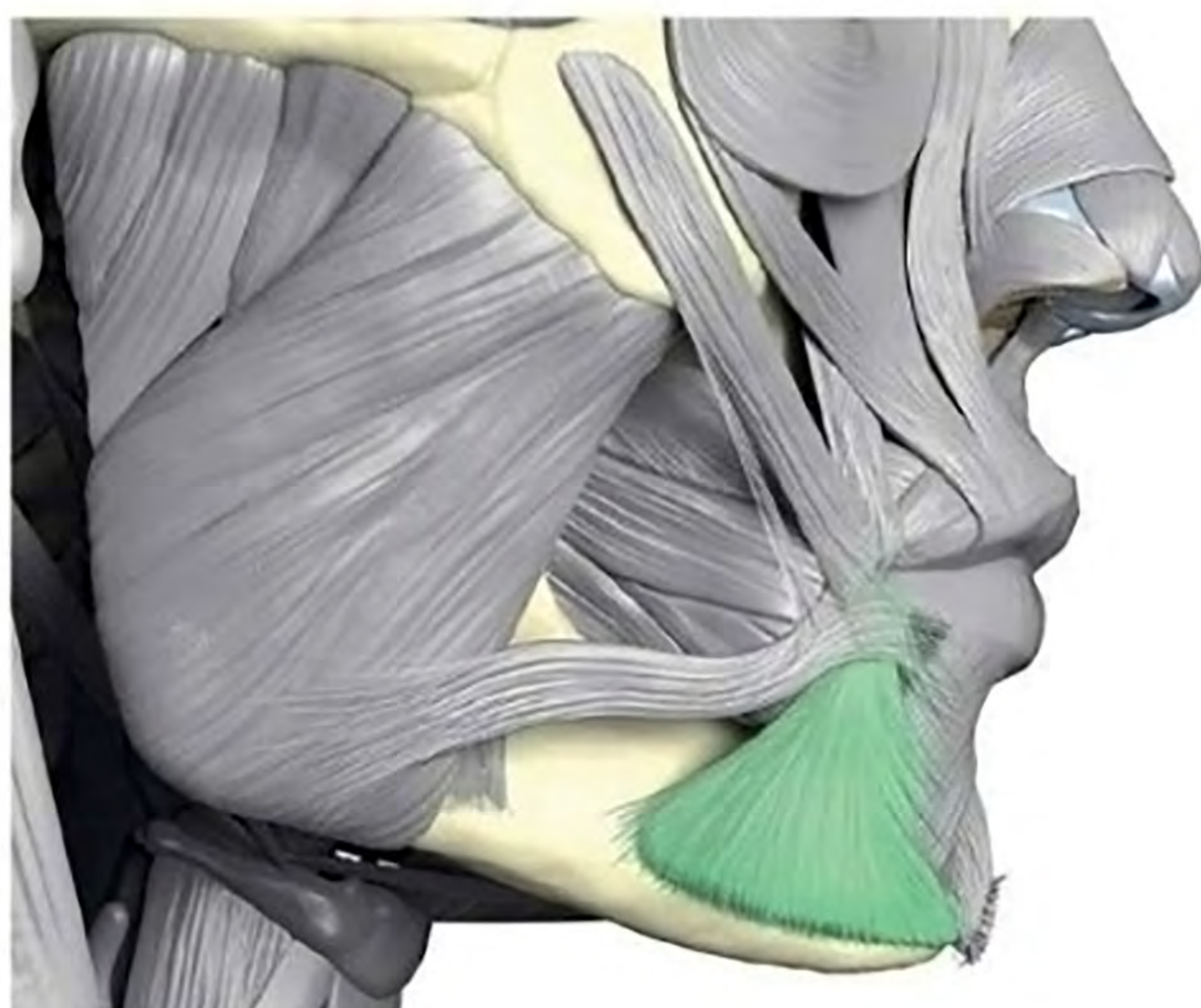

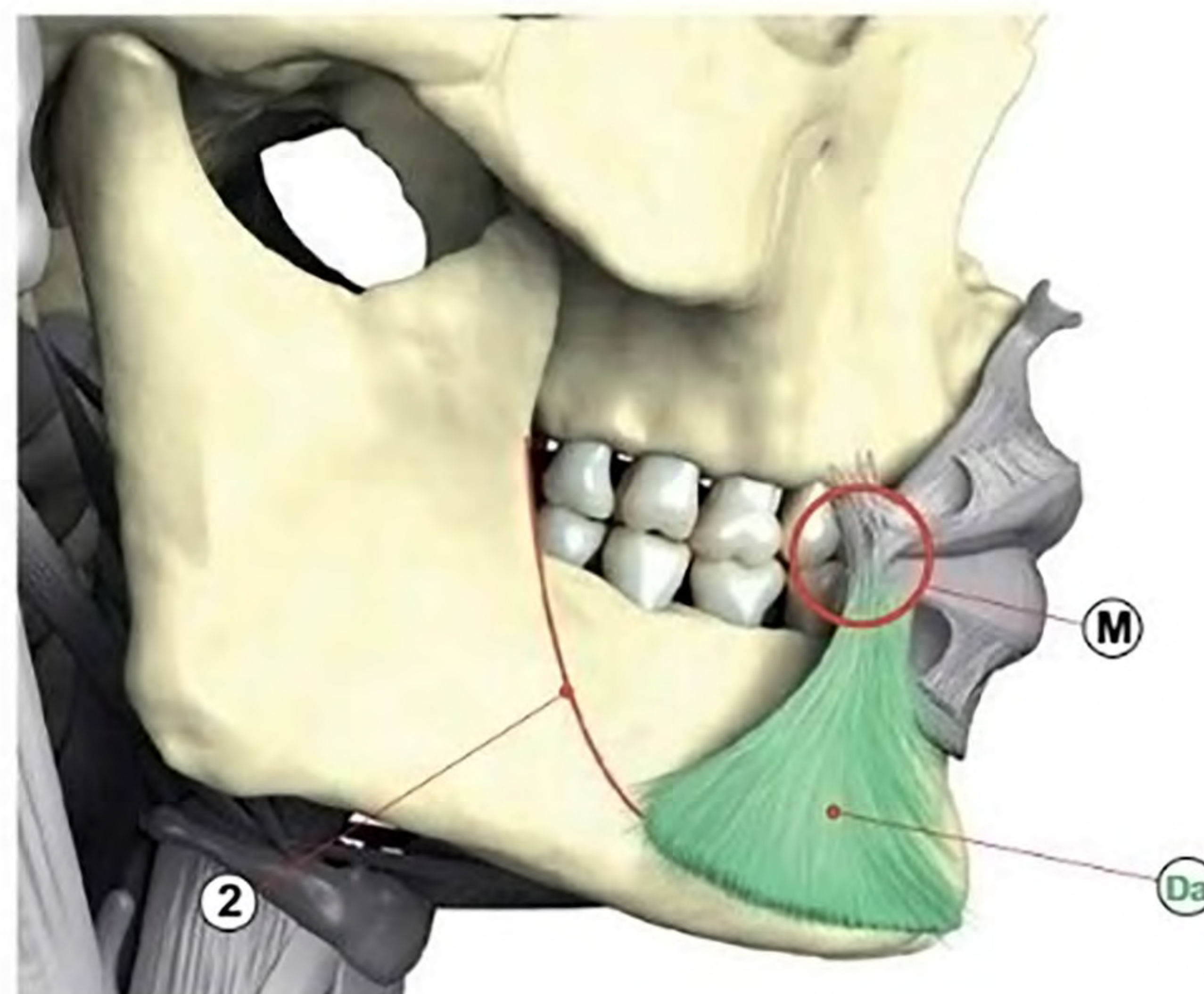

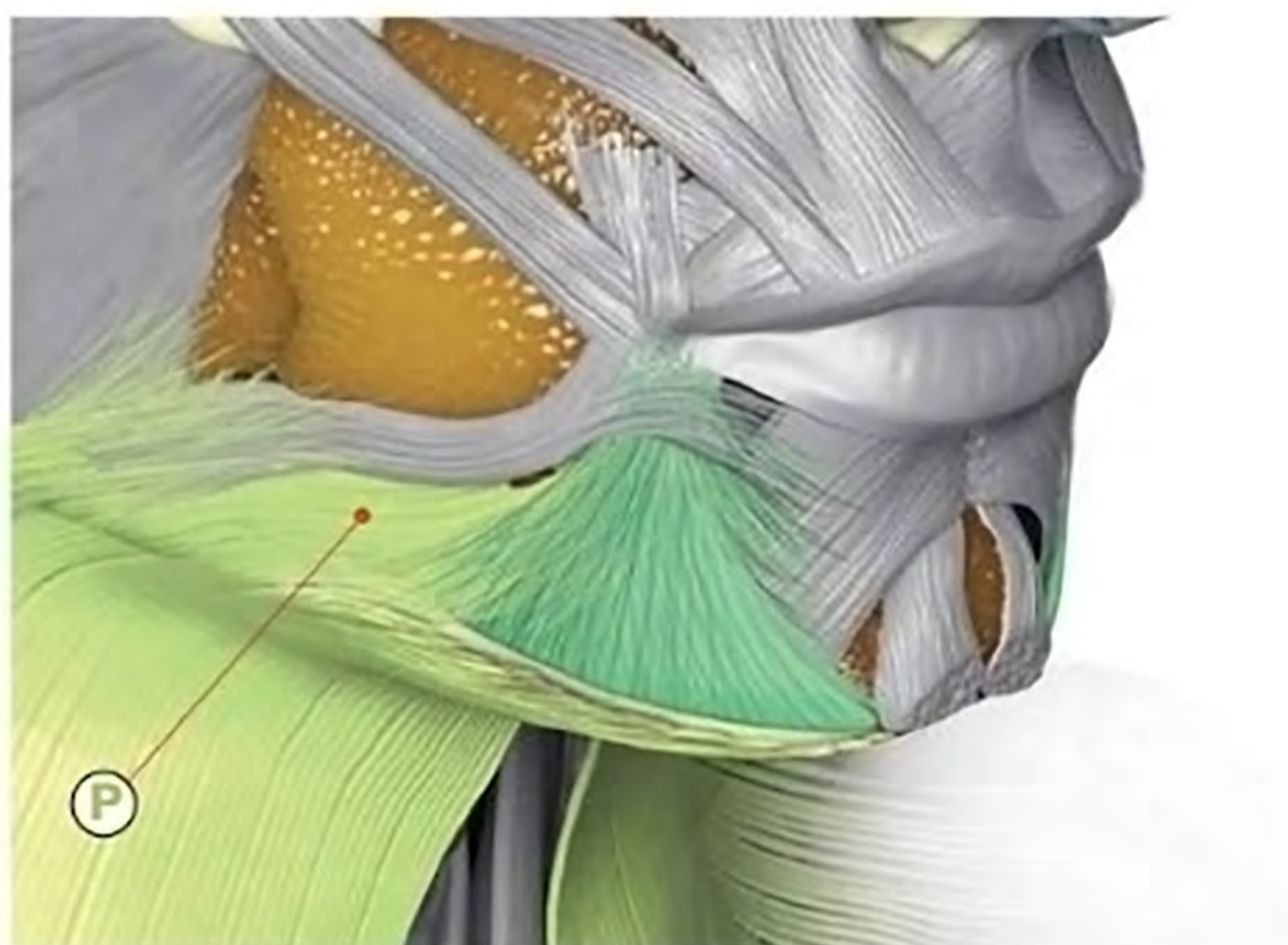

DEPRESSOR ANGULI ORIS (Da) IS A FACIAL MUSCLE ASSOCIATED WITH **FROWNING**.

IT ORIGINATES FROM THE **LATERAL SURFACE OF THE MANDIBLE (1)** POSTERIOR TO THE **OBLIQUE LINE (2)** AND INSERTS INTO THE **MODIOLUS (M)** AT THE ANGLE OF THE MOUTH.

ITS ACTION IS TO DEPRESS AND LATERALLY DISPLACE THE ANGLE OF THE MOUTH.

THIS ACTION MAY BE ASSISTED BY POSTERIOR FIBERS OF THE **PLATYSMA (P)**.

MUSCLES OF THE ORAL GROUP

ACTION UNIT **15** (Lip corner depressor) **AND** ACTION UNIT **17** (Chin raiser):
DEPRESSOR ANGULI ORIS, PLATYSMA AND MENTALIS MUSCLES



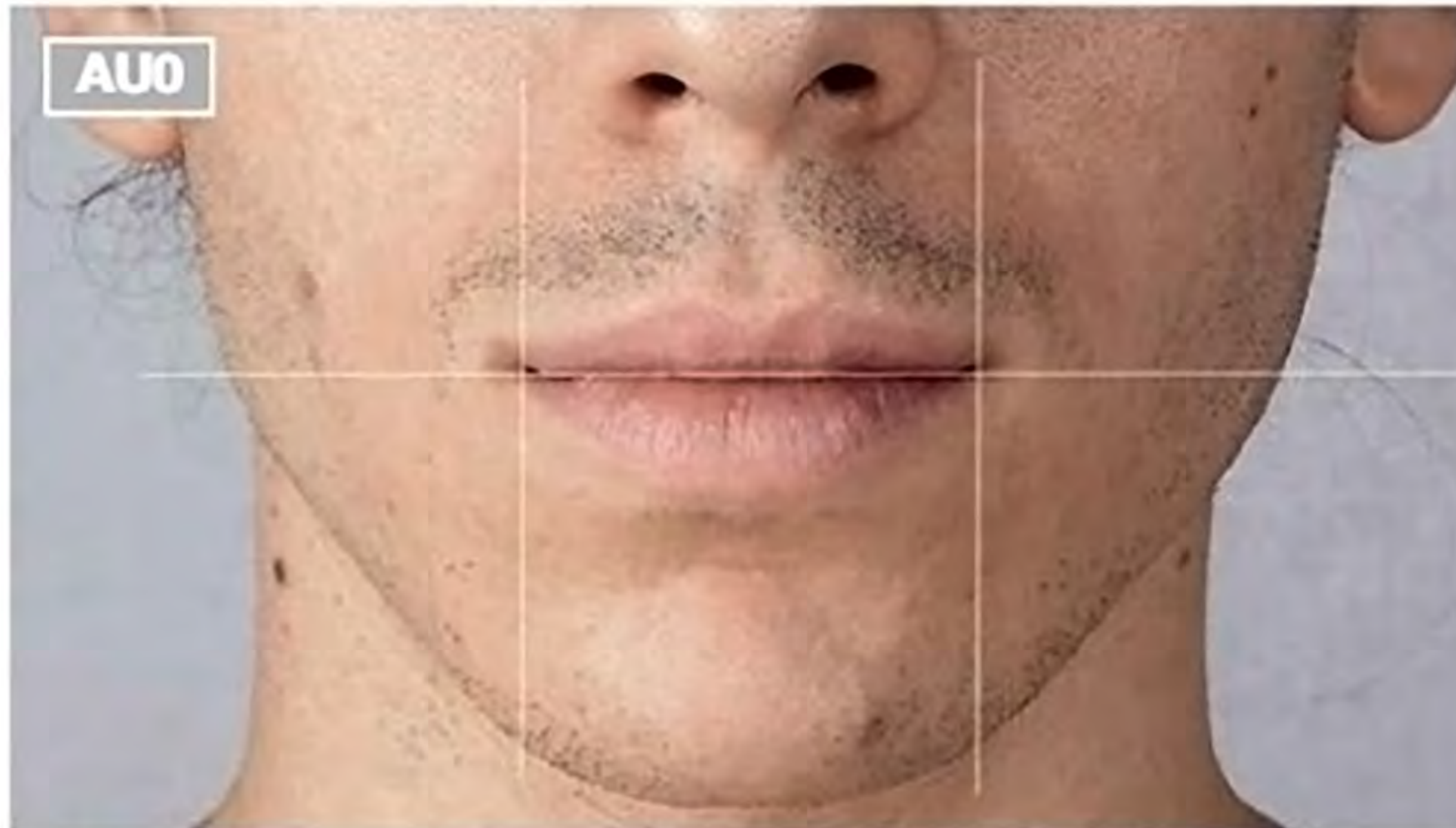

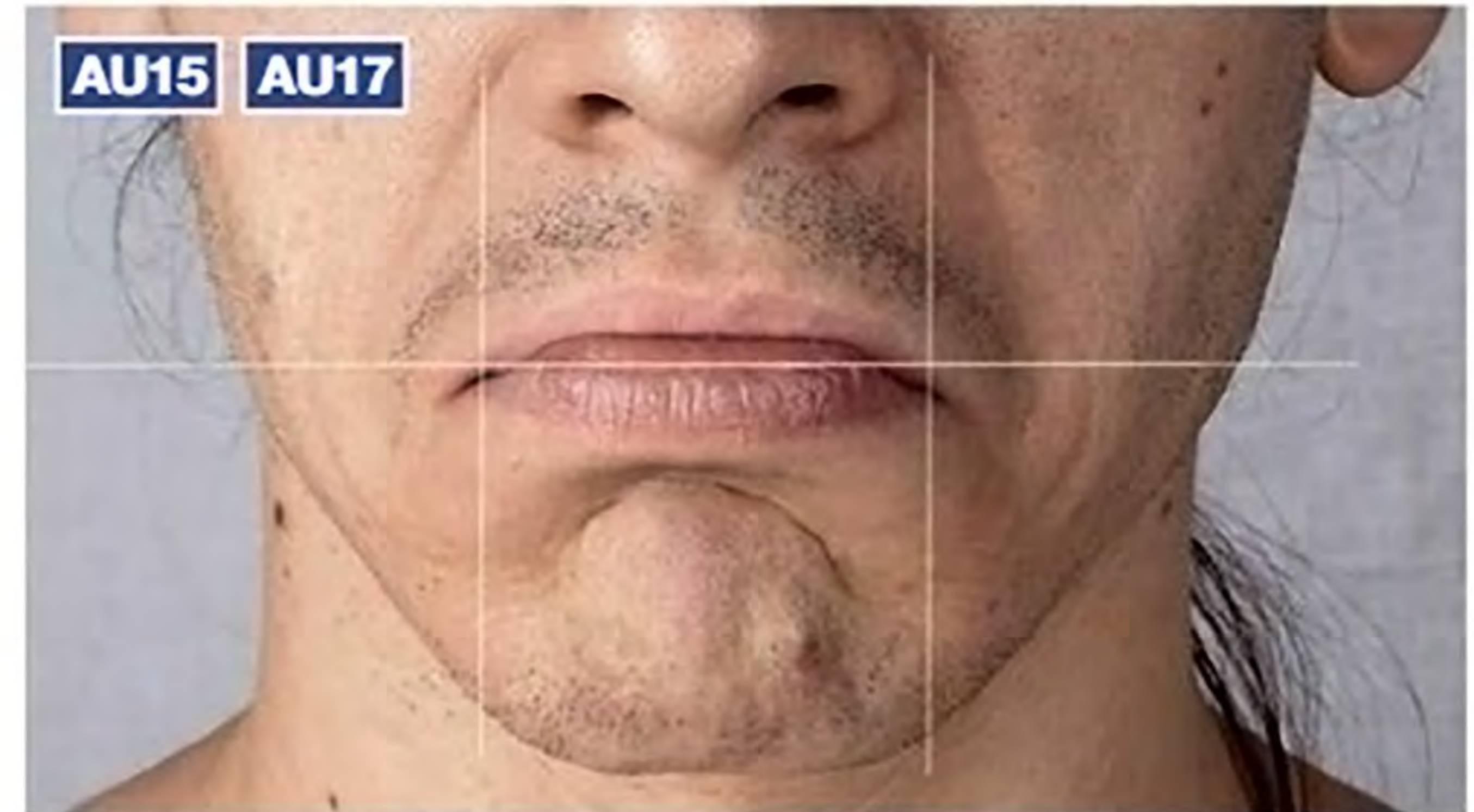

i **APPEARANCE CHANGES DUE TO AU15:**

- a** – PULLS THE CORNERS OF THE LIPS DOWN
- b** – CHANGES THE SHAPE OF THE LIPS SO THEY ARE ANGLED DOWN AT THE CORNERS AND USUALLY SOMEWHAT STRETCHED HORIZONTALLY
- c** – PRODUCES SOME POUCHING, BAGGING, OR WRINKLING OF THE SKIN BELOW THE LIP CORNERS, WHICH MAY NOT BE APPARENT UNLESS THE ACTION IS STRONG
- d** – MAY FLATTEN OR CAUSE BULGES TO APPEAR ON THE CHIN BOSS, MAY PRODUCE A DEPRESSION MEDIANLY UNDER THE LOWER LIP
- e** – IF THE NASOLABIAL FURROW IS PERMANENTLY ETCHED, IT DEEPENS AND MAY APPEAR PULLED DOWN OR LENGTHENED



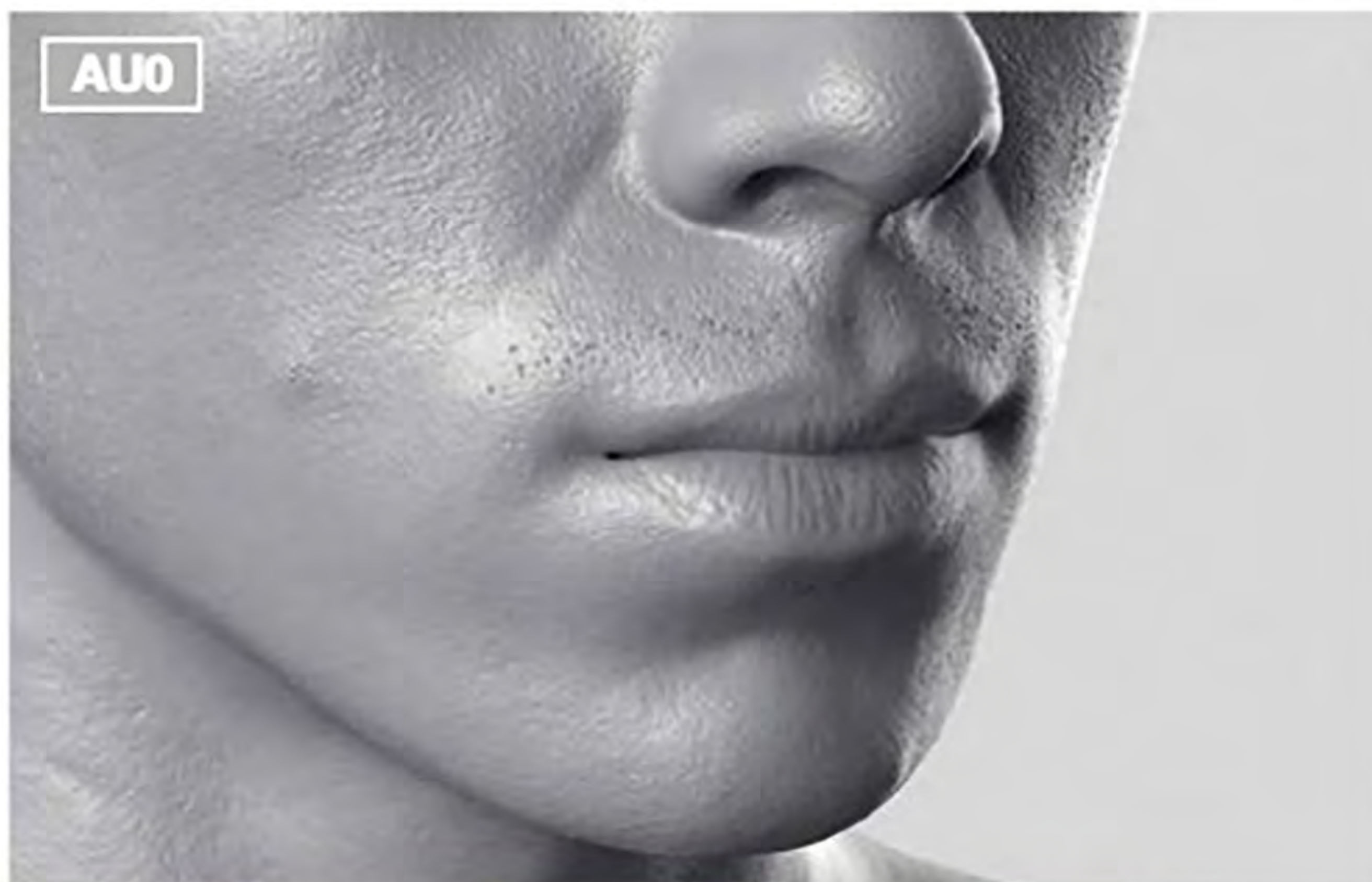

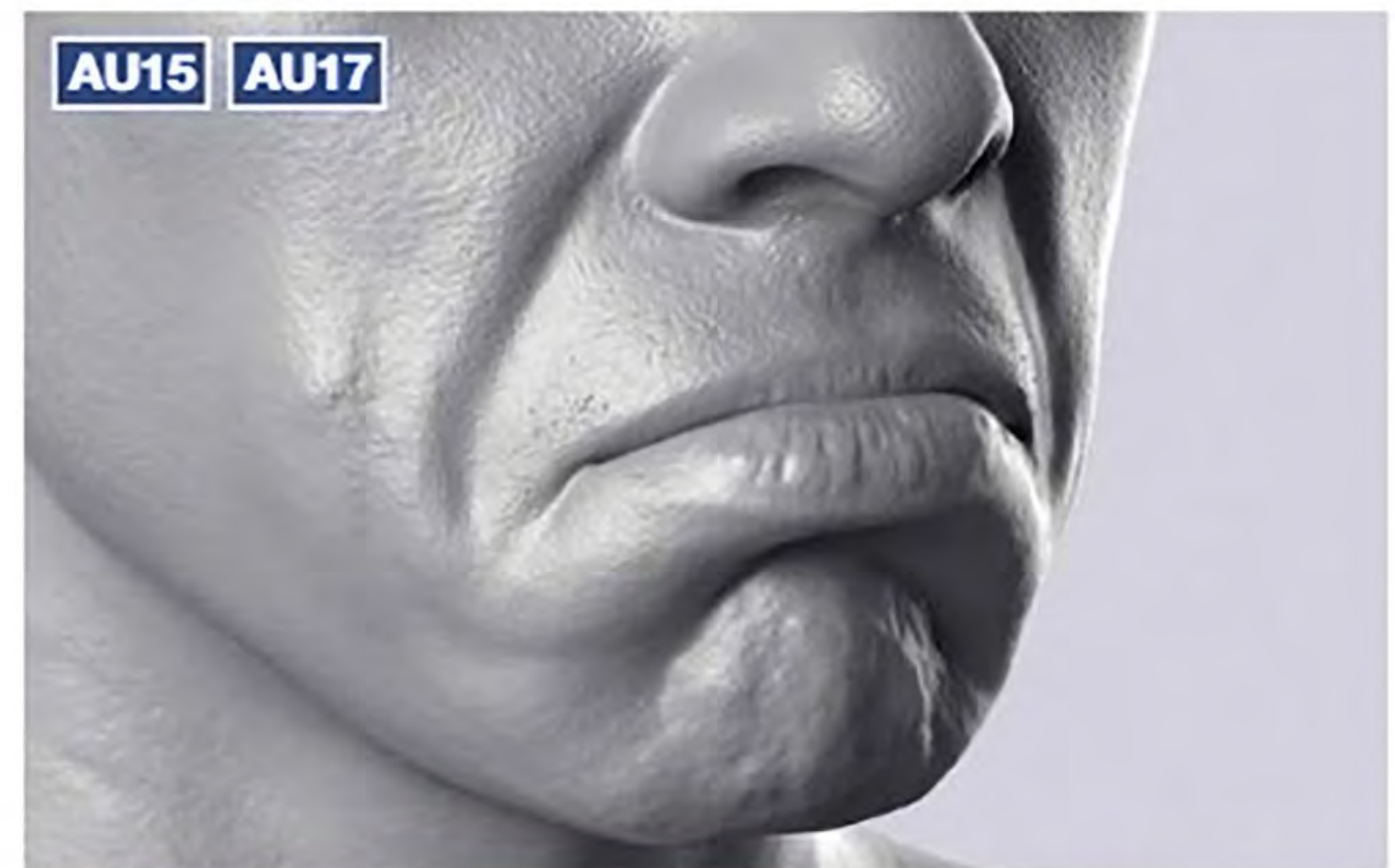

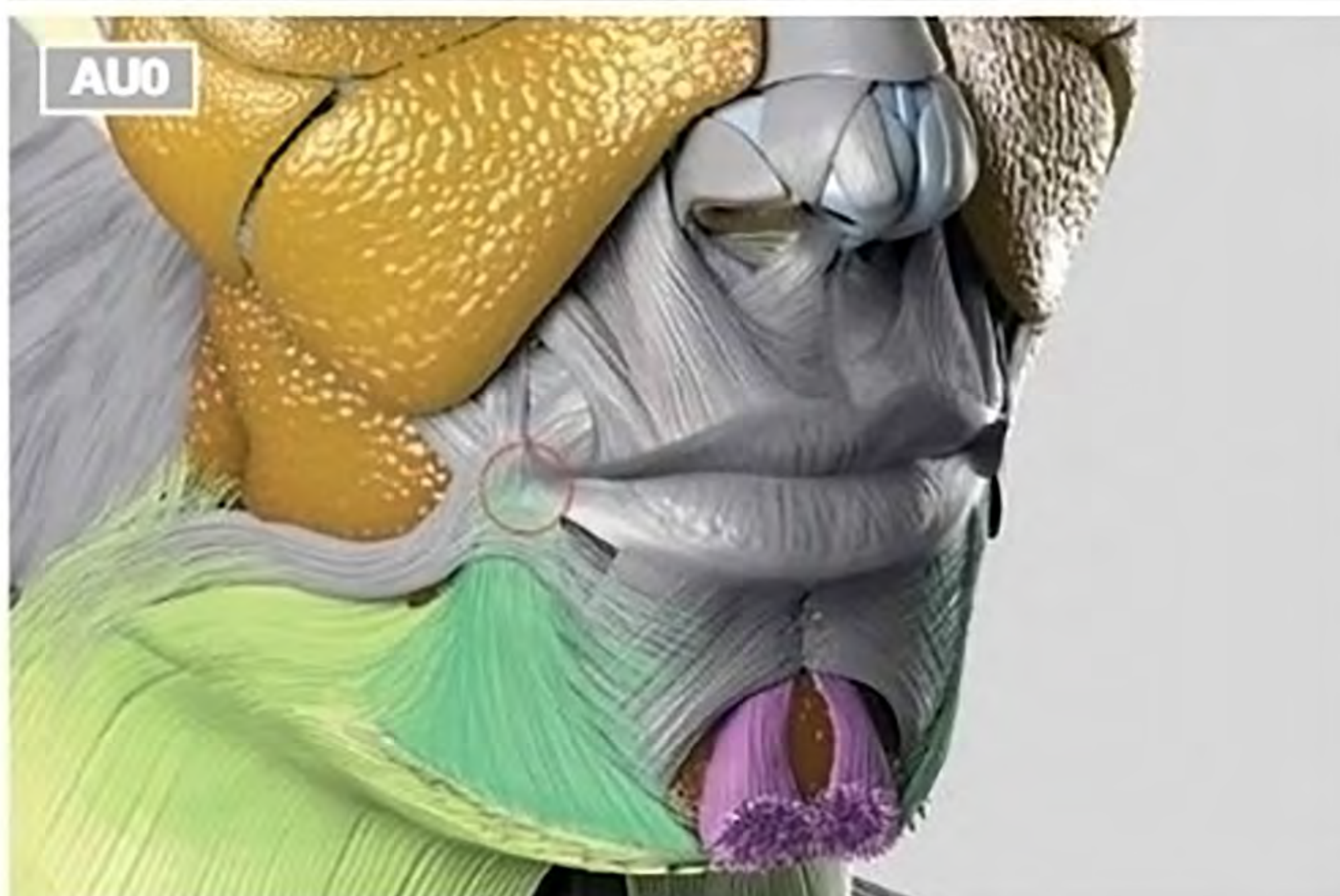

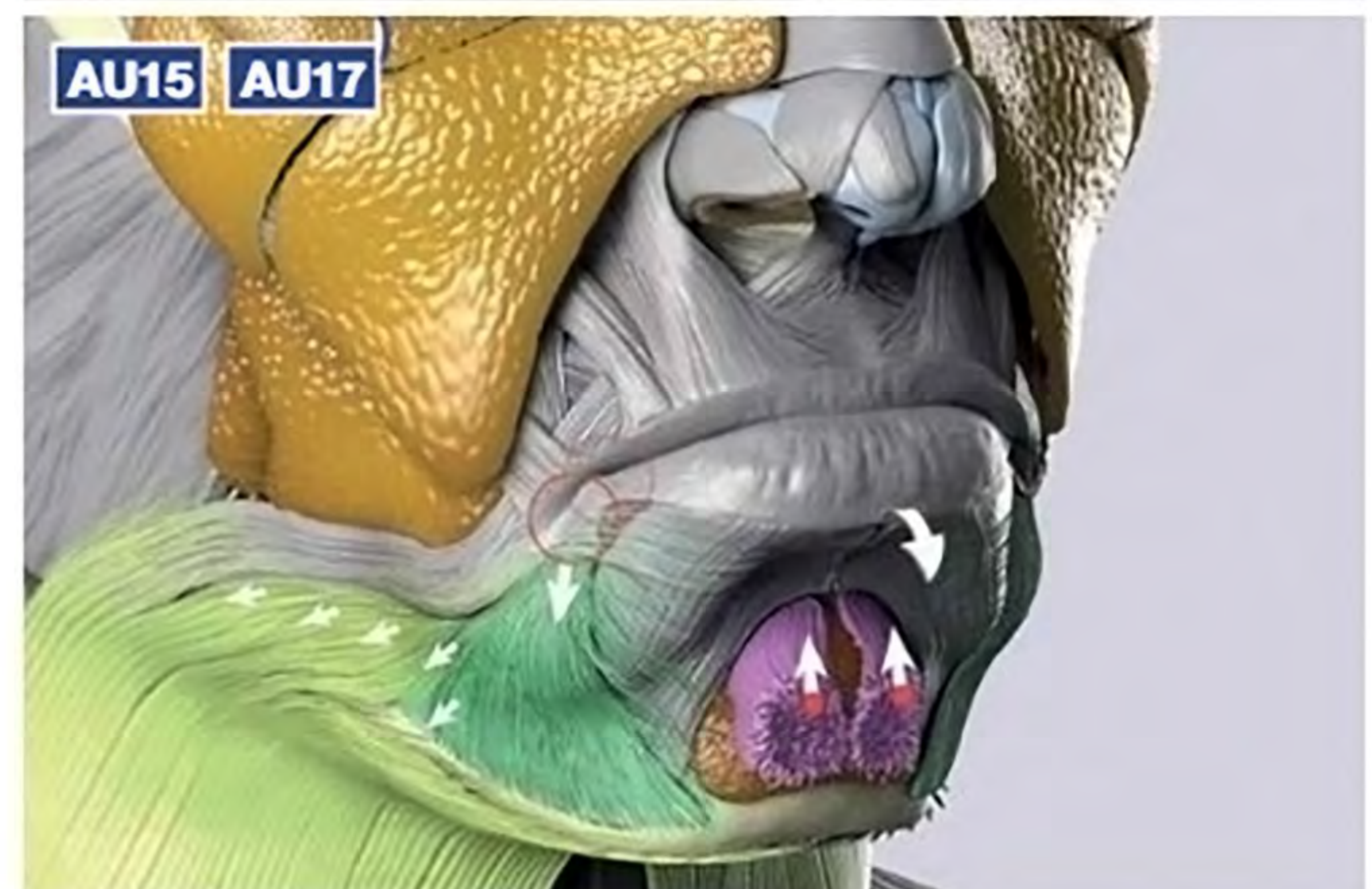

MUSCLES OF THE ORAL GROUP

ZYGOMATICUS MAJOR



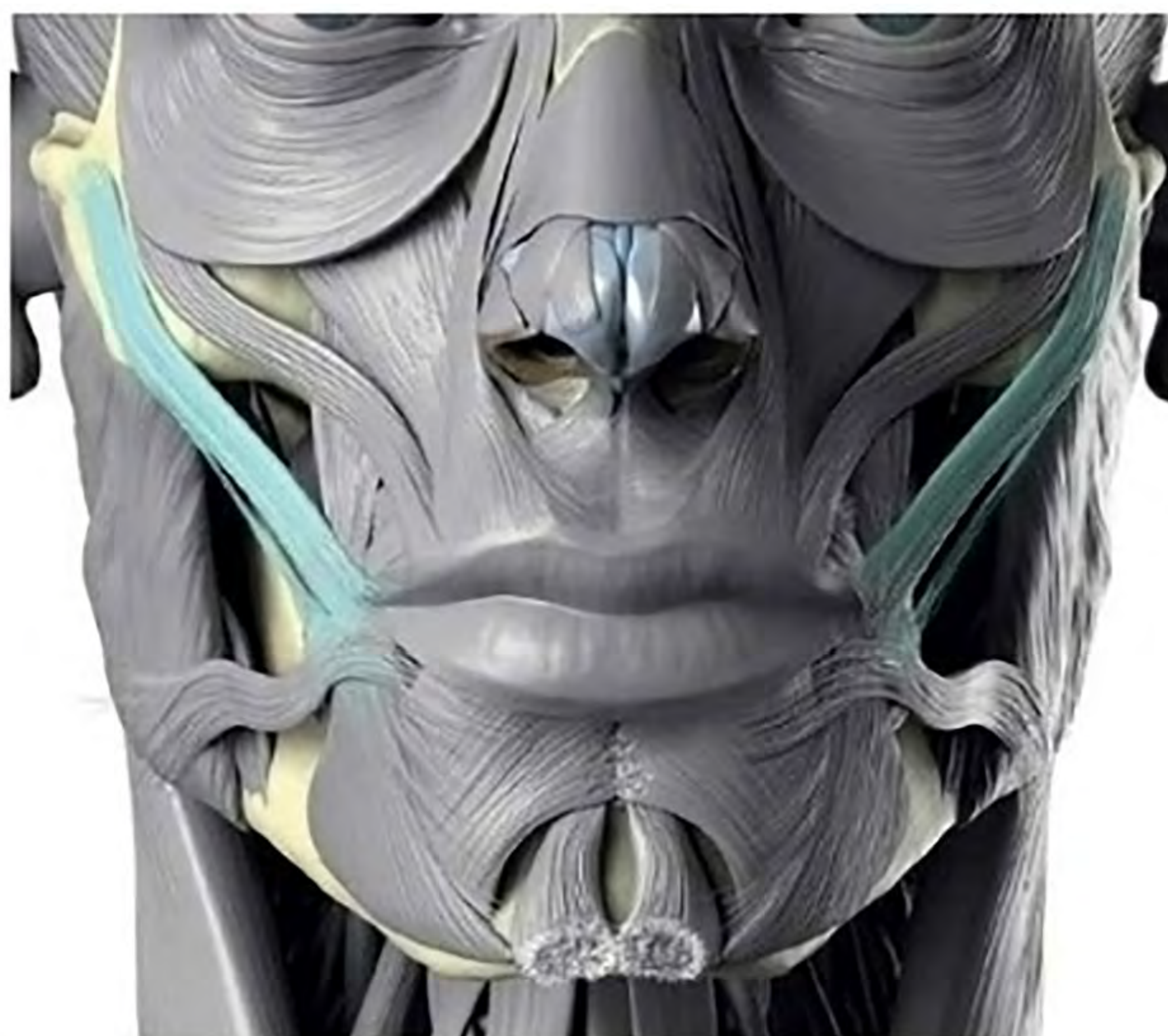

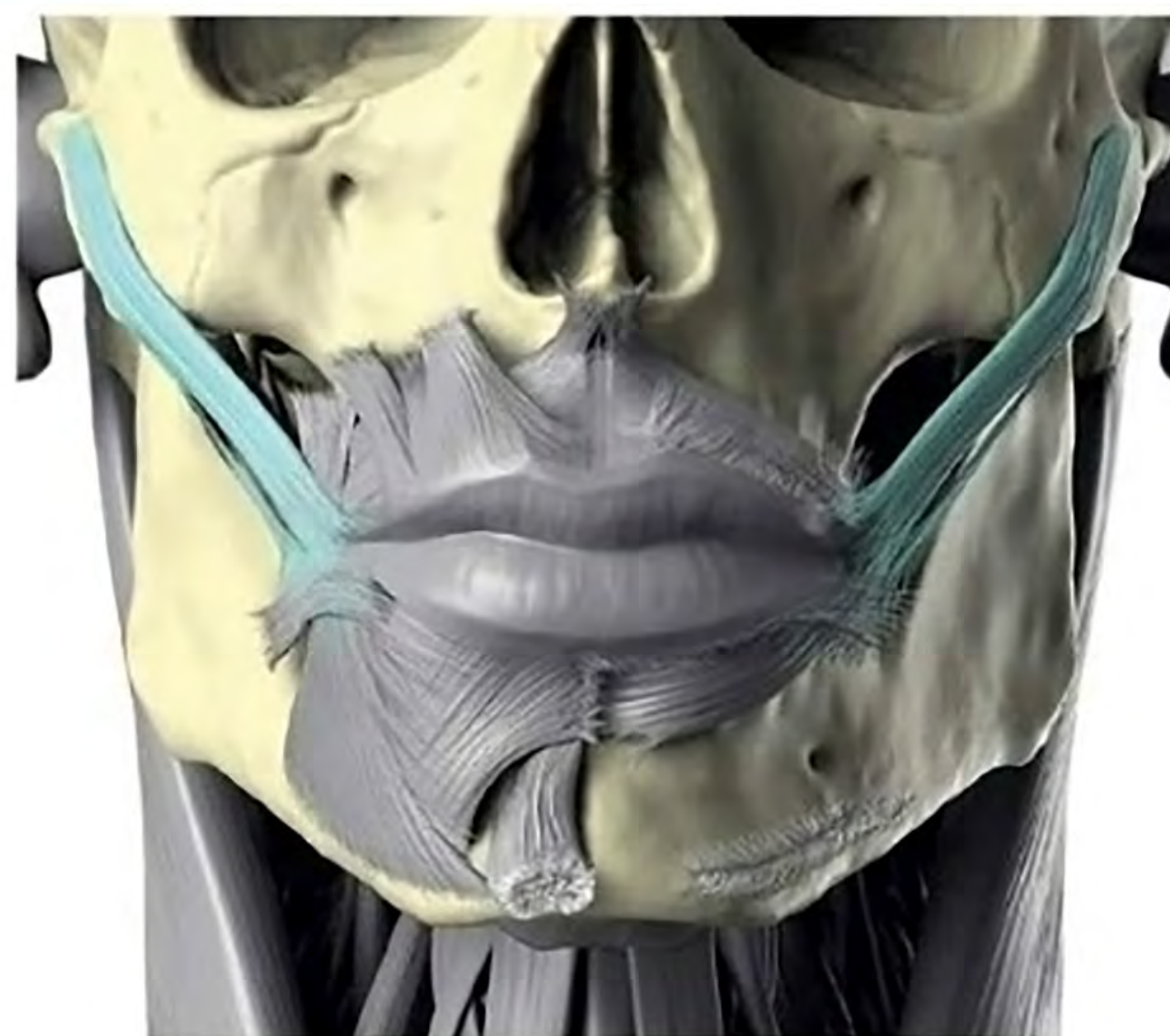

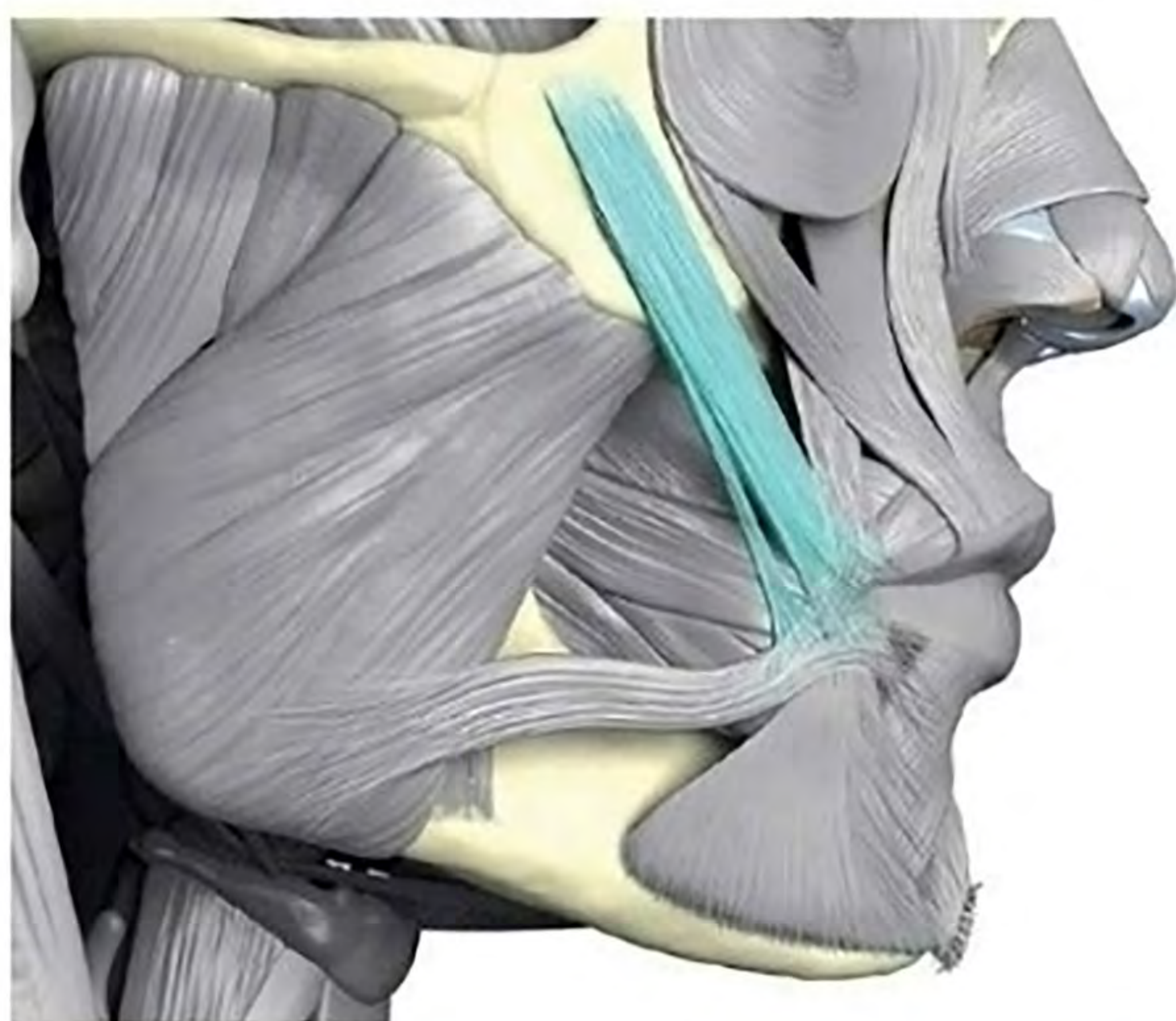

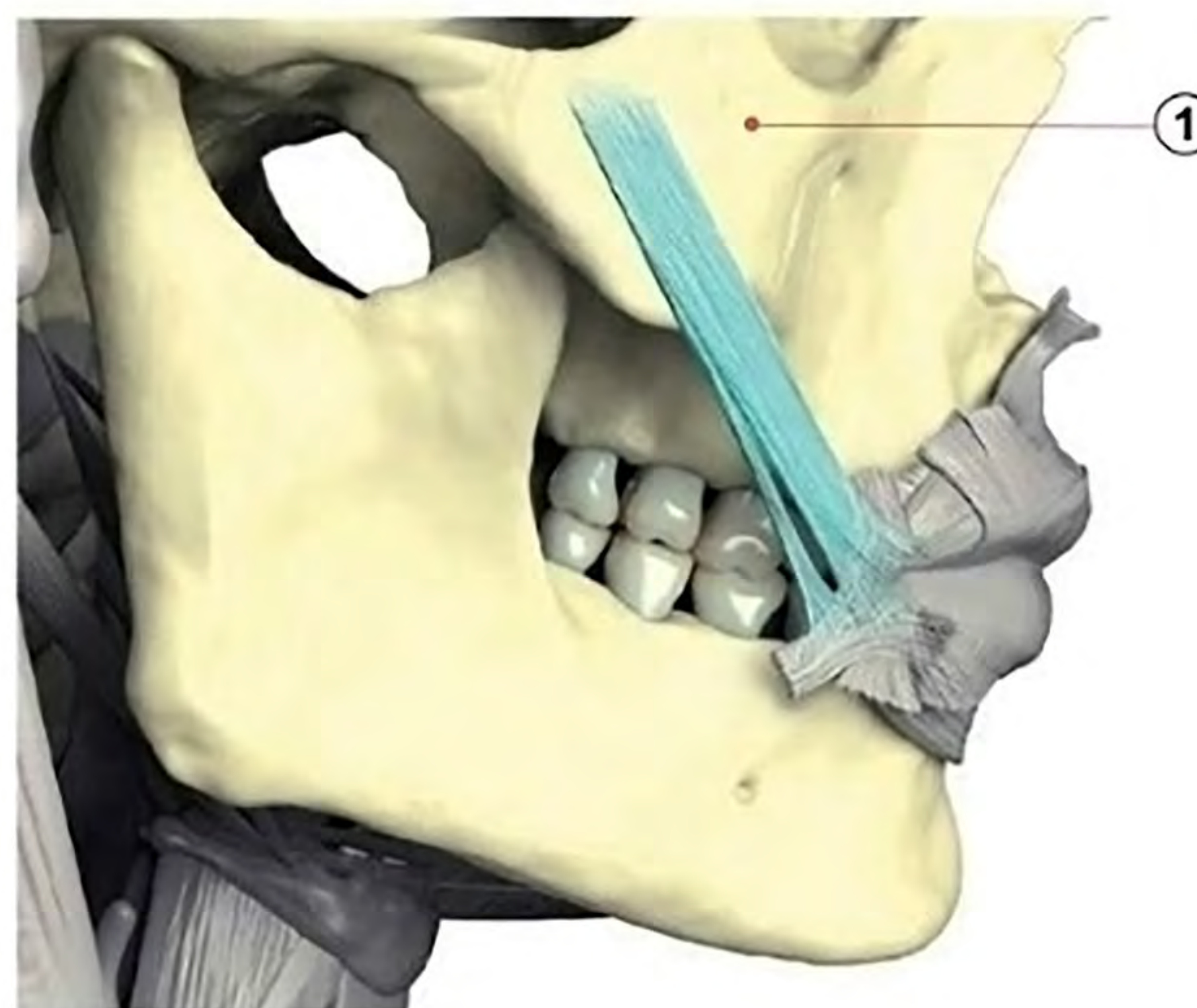

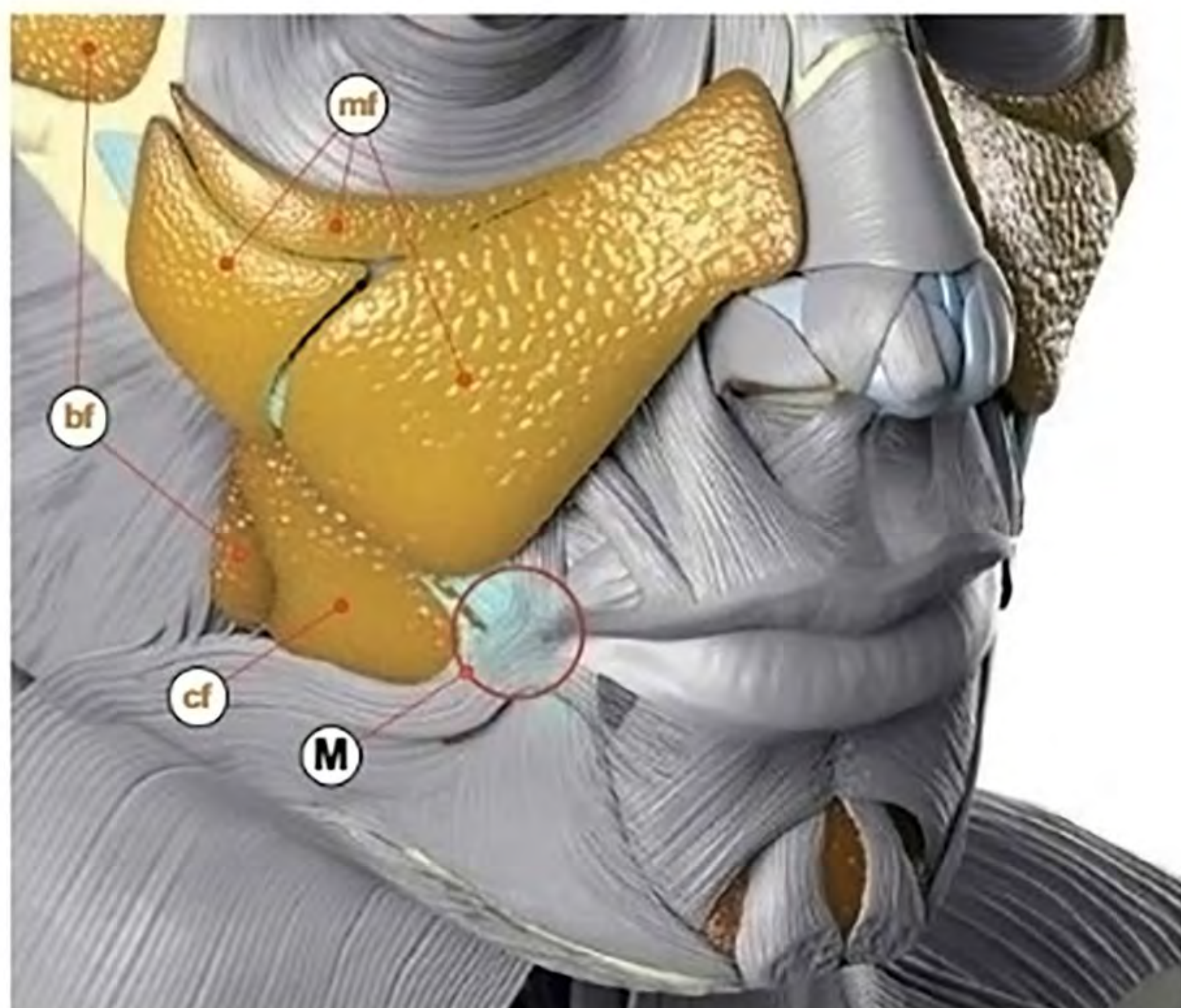

THE **ZYGOMATICUS MAJOR (Z)** MUSCLE ARISES FROM THE ZYGOMATIC BONE AND INSERTS INTO THE MODIOLUS (M) AT THE ANGLE OF THE MOUTH. THE **ZYGOMATICUS MAJOR (Z)** IS A MUSCLE OF FACIAL EXPRESSION WHICH PULLS THE ANGLE OF THE MOUTH UPWARD, OUTWARD AND BACKWARD WHEN SMILING OR LAUGHING. VARIATIONS OF ZYGOMATICUS MAJOR MAY CAUSE CHEEK DIMPLES.

① ZYGOMATIC BONE

Ⓜ MODIOLUS

mf MALAR FAT PAD

cf DEEP CHEEK PAD

bf BUCCAL FAT PAD

MUSCLES OF THE ORAL GROUP

ACTION UNIT 12: ZYGOMATICUS MAJOR

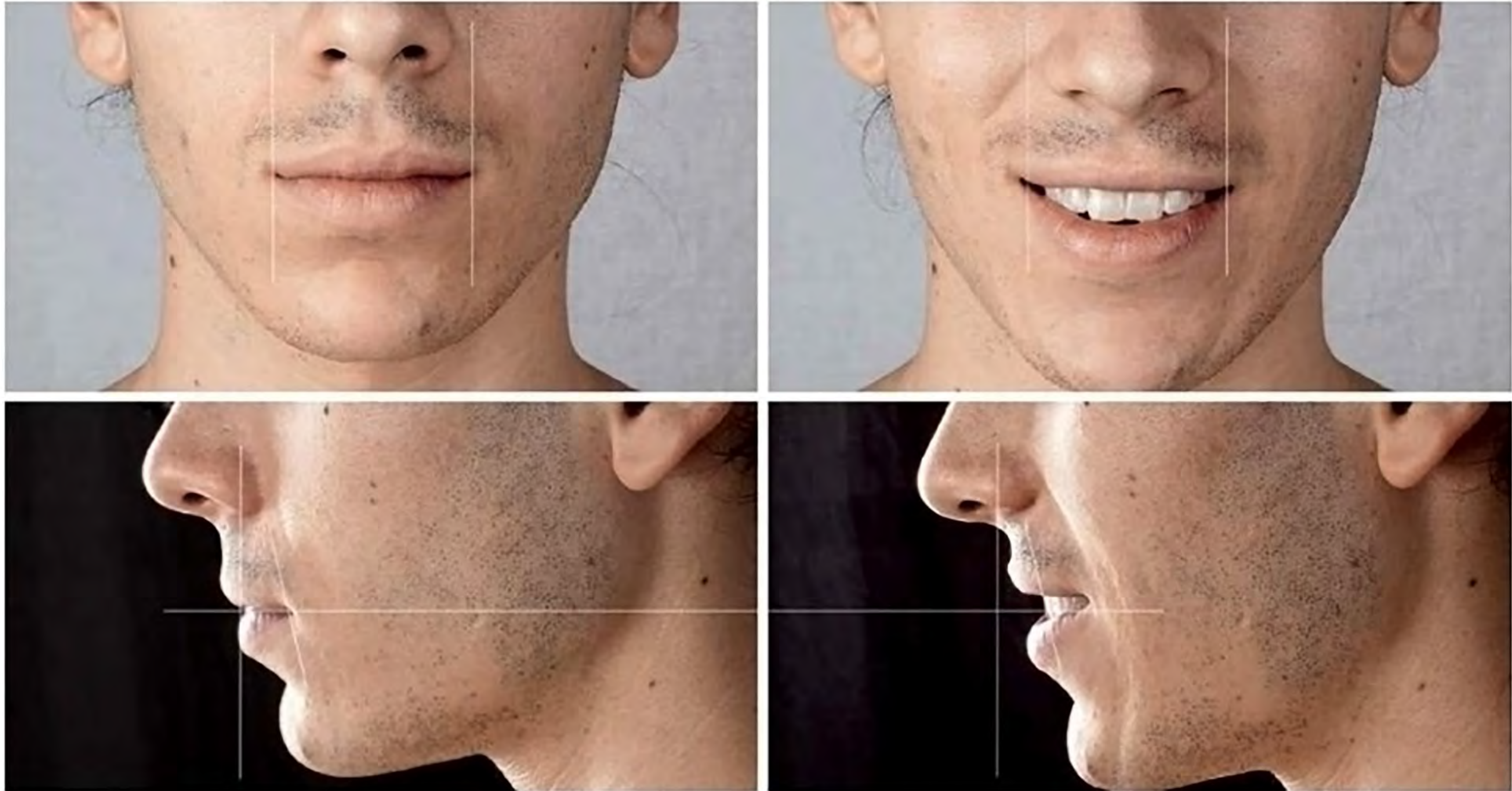

APPEARANCE CHANGES DUE TO AU12:

- a – PULLS THE CORNERS OF THE LIPS UP, BACKWARD AND OUTWARD
- b – DEEPENS THE NASOLABIAL FURROW, PULLING IT Laterally AND UP
- c – **MALAR FAT PAD (mf)** PUSH UPWARDS, BECOMES MORE EVIDENT (rounded)
- d – BAGS THE SKIN BELOW THE LOWER EYELID
- e – NARROWS THE EYE APERTURE BY PUSHING UP THE MALAR FAT (mf) AND SKIN BELOW THE LOWER EYELID
- f – PRODUCES CROW'S FEET AT THE CORNERS OF THE EYES
- g – MAY FLATTEN AND STRETCH THE SKIN ON THE CHIN BOSS
- h – MAY RAISE AND WIDEN THE NOSTRILS

AU6 WIDENS AND SLIGHTLY ELONGATES THE OPENING OF THE MOUTH, THE IDEA OF A "WIDE SMILE".



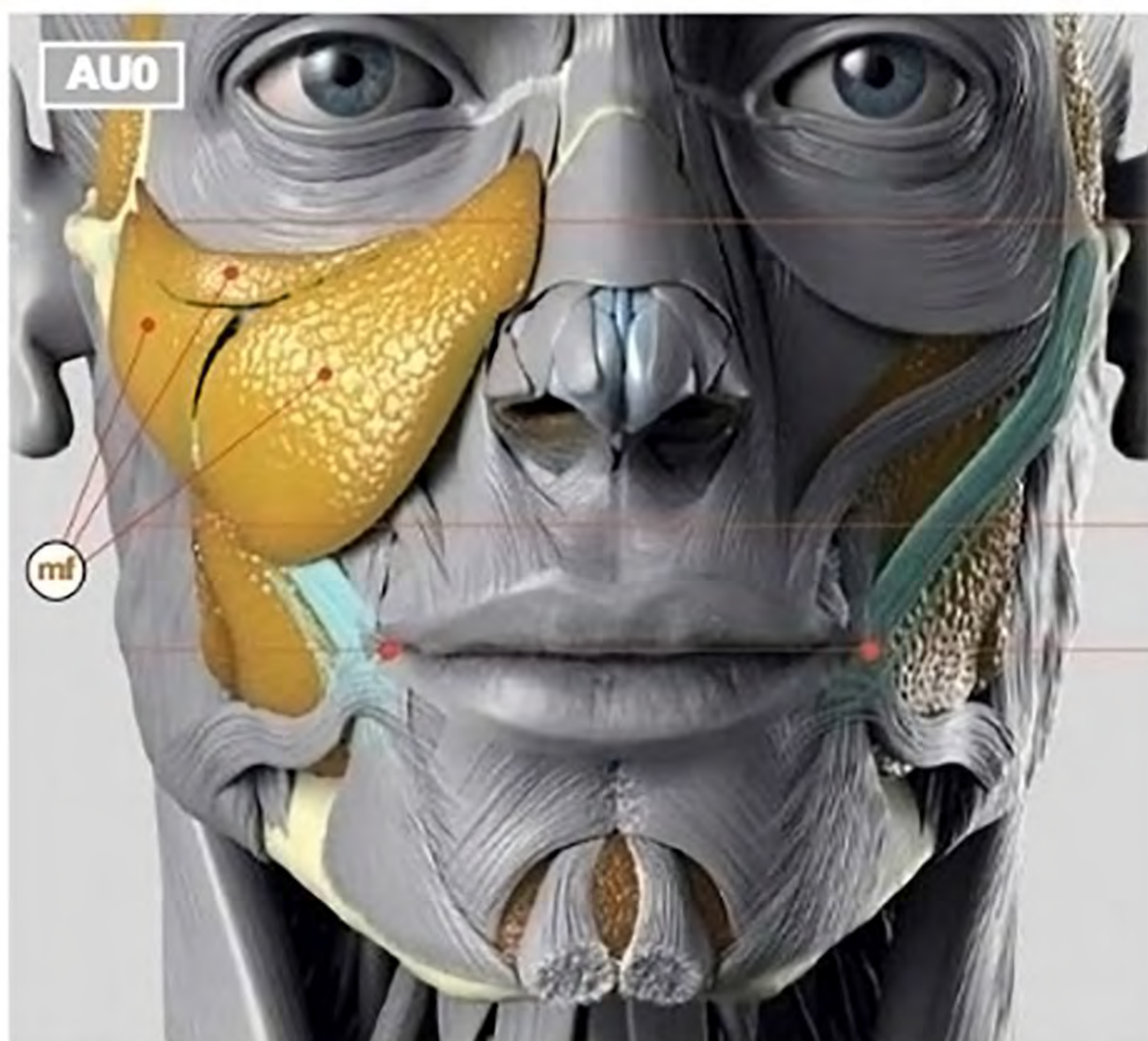

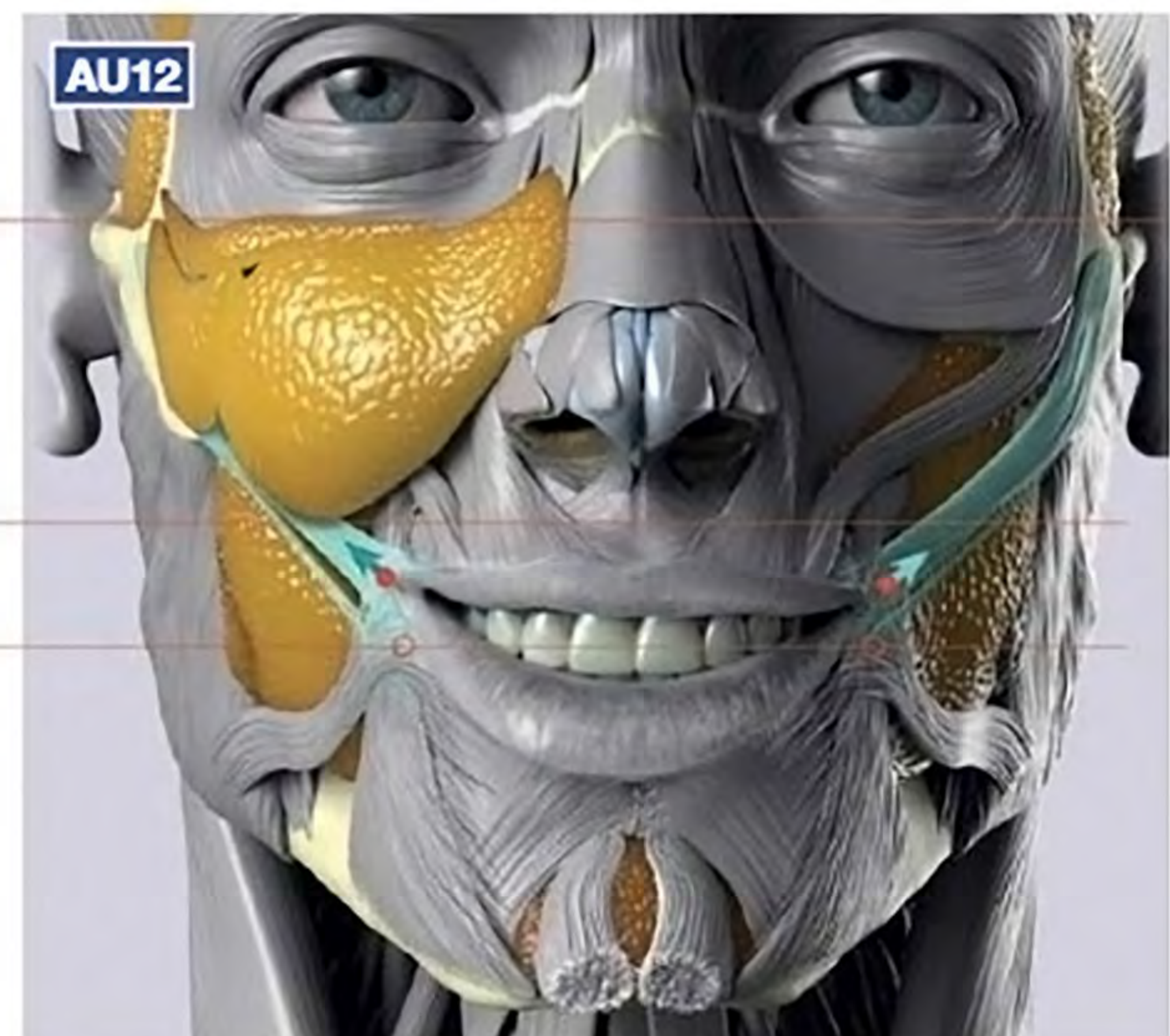

MUSCLES OF THE ORAL GROUP

ZYGOMATICUS MINOR



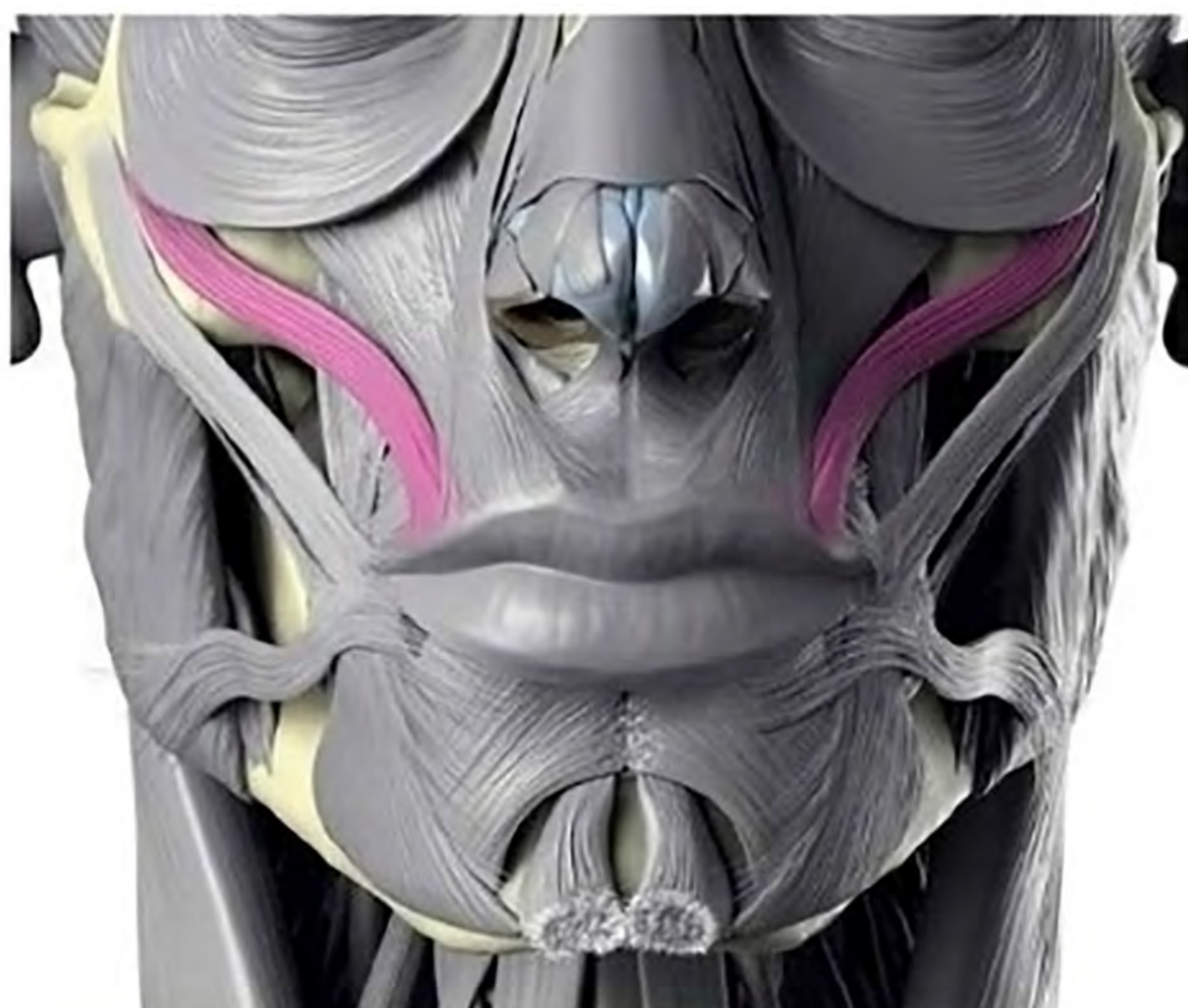

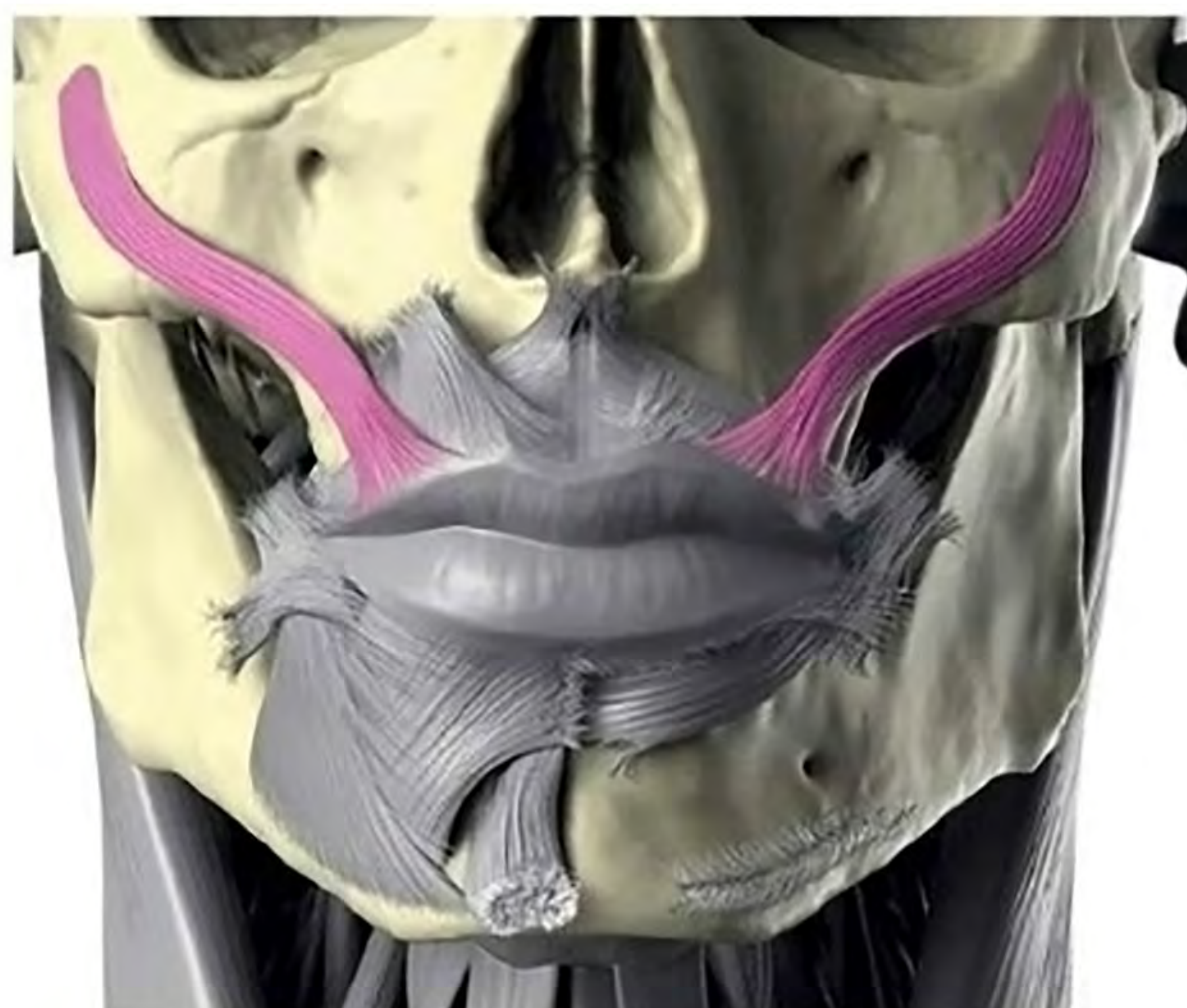

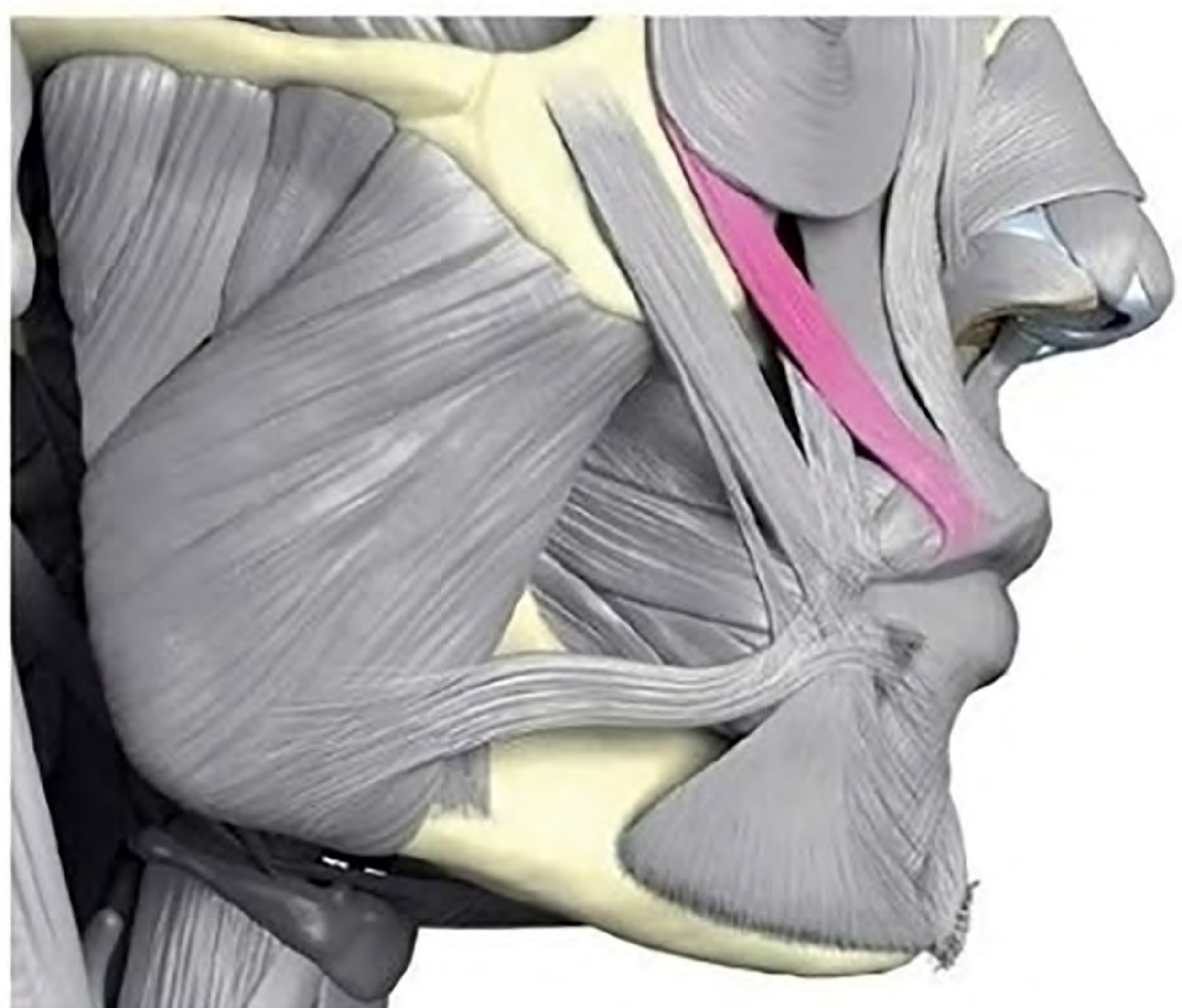

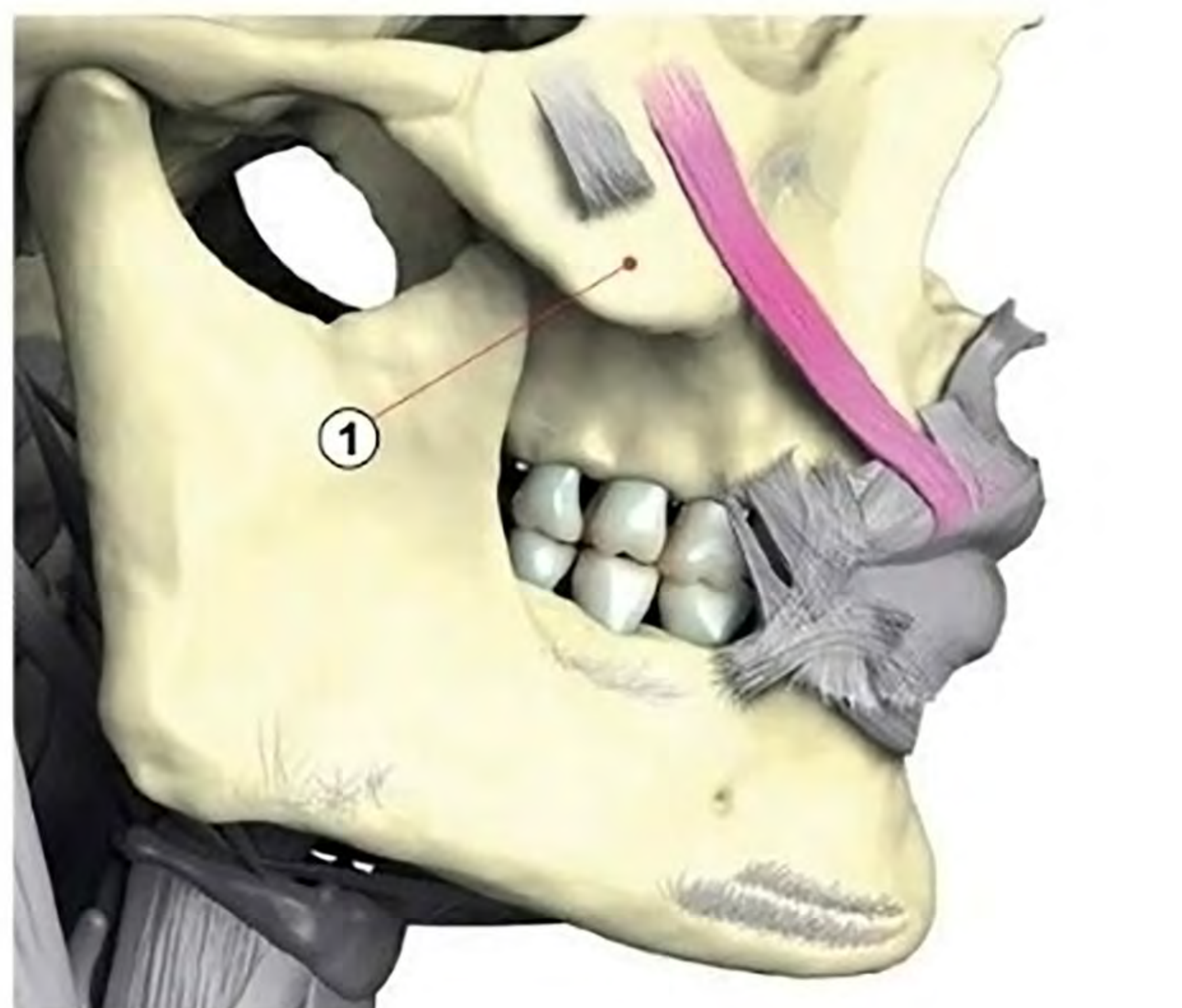

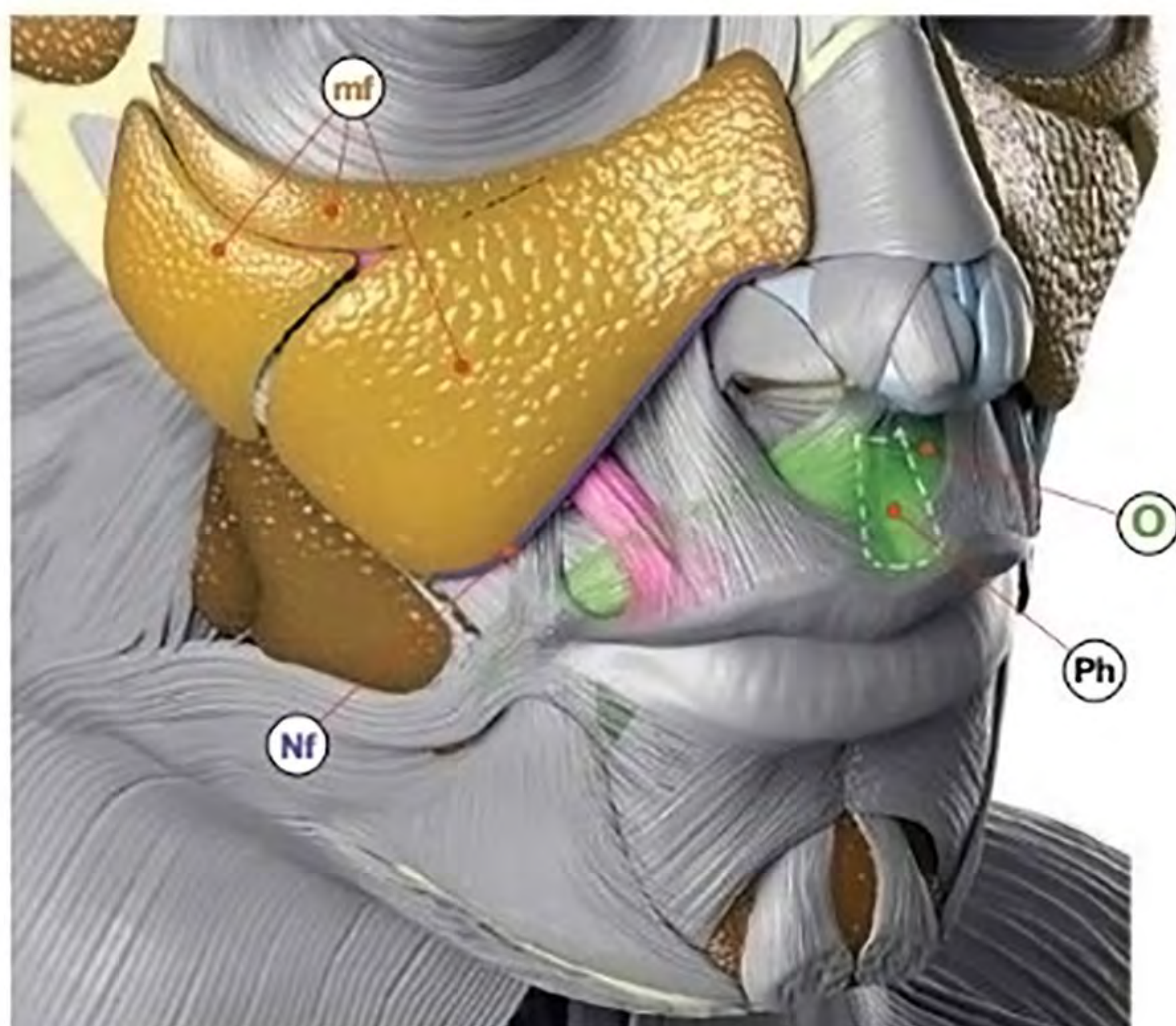

THE **ZYGOMATICUS MINOR (Z)** MUSCLE ARISES FROM THE **ZYGOMATIC BONE (1)**, AND AS IT TRAVELS DOWNWARD, IT HAS MULTIPLE INSERTIONS INTO THE SKIN OF THE MIDDLE SECTION OF THE **NASOLABIAL FURROW (nf)**, THE **MALAR FAT PAD (mf)**, THE SUPERIOR FIBERS OF **ORBICULARIS ORIS**, WITH THE MAJORITY OF FIBERS TERMINATING AT THE LATERAL VERMILLION BORDER OF THE UPPER LIP.

ZYGOMATICUS MINOR PULLS THE MIDDLE SECTION OF THE **NASOLABIAL FURROW (nf)** AND MIDDLE PORTION OF ONE SIDE OF THE UPPER LIP OUTWARD AND SLIGHTLY UPWARD.

① **ZYGOMATIC BONE**

Nf **NASALOBIAL FURROW**

mf **MALAR FAT PAD**

○ **ORBICULARIS ORIS**

Ph **PHILTRUM**

MUSCLES OF THE ORAL GROUP

ACTION UNIT 11 (Nasolabial Deepener): **ZYGOMATICUS MINOR**



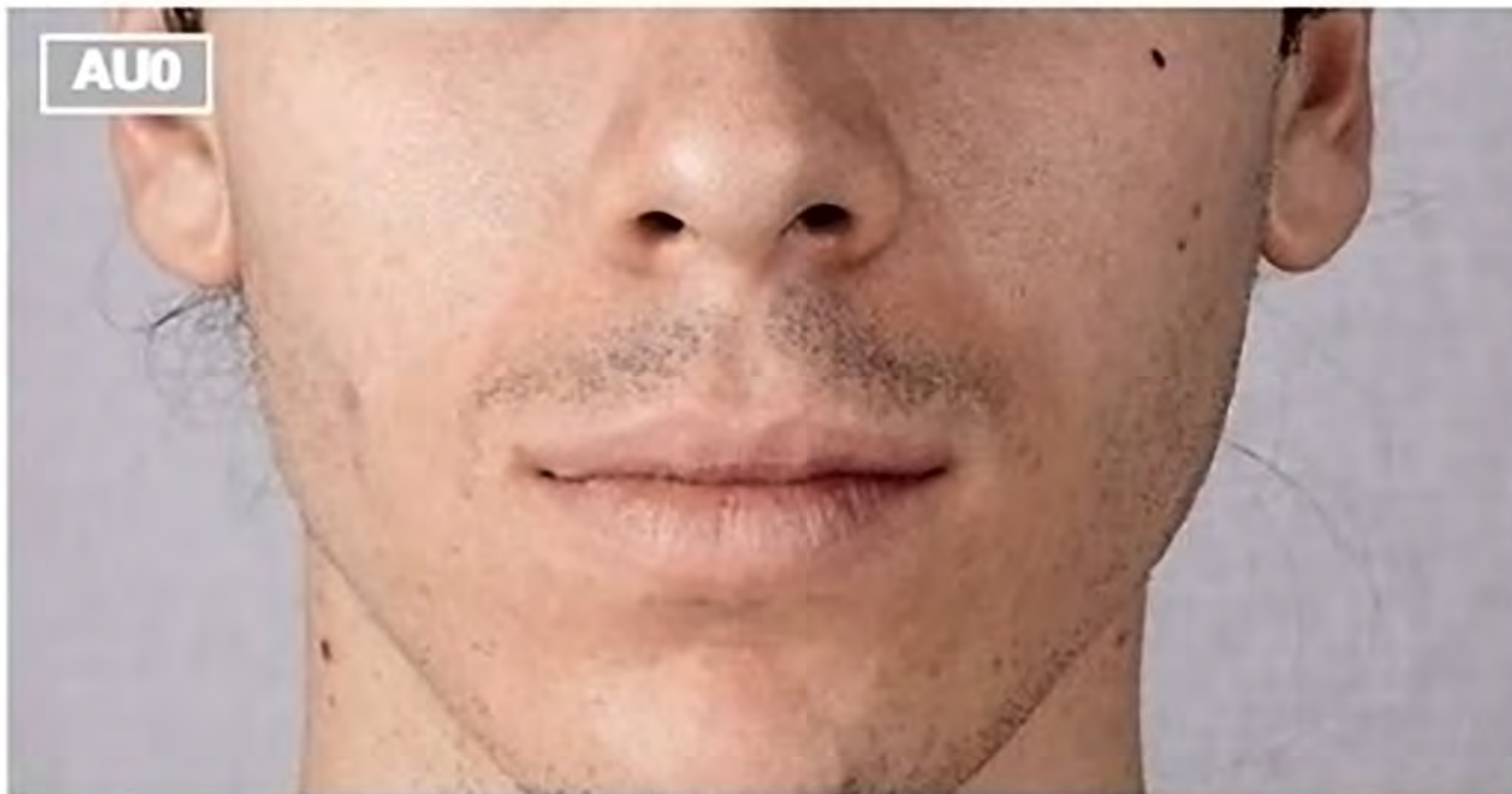

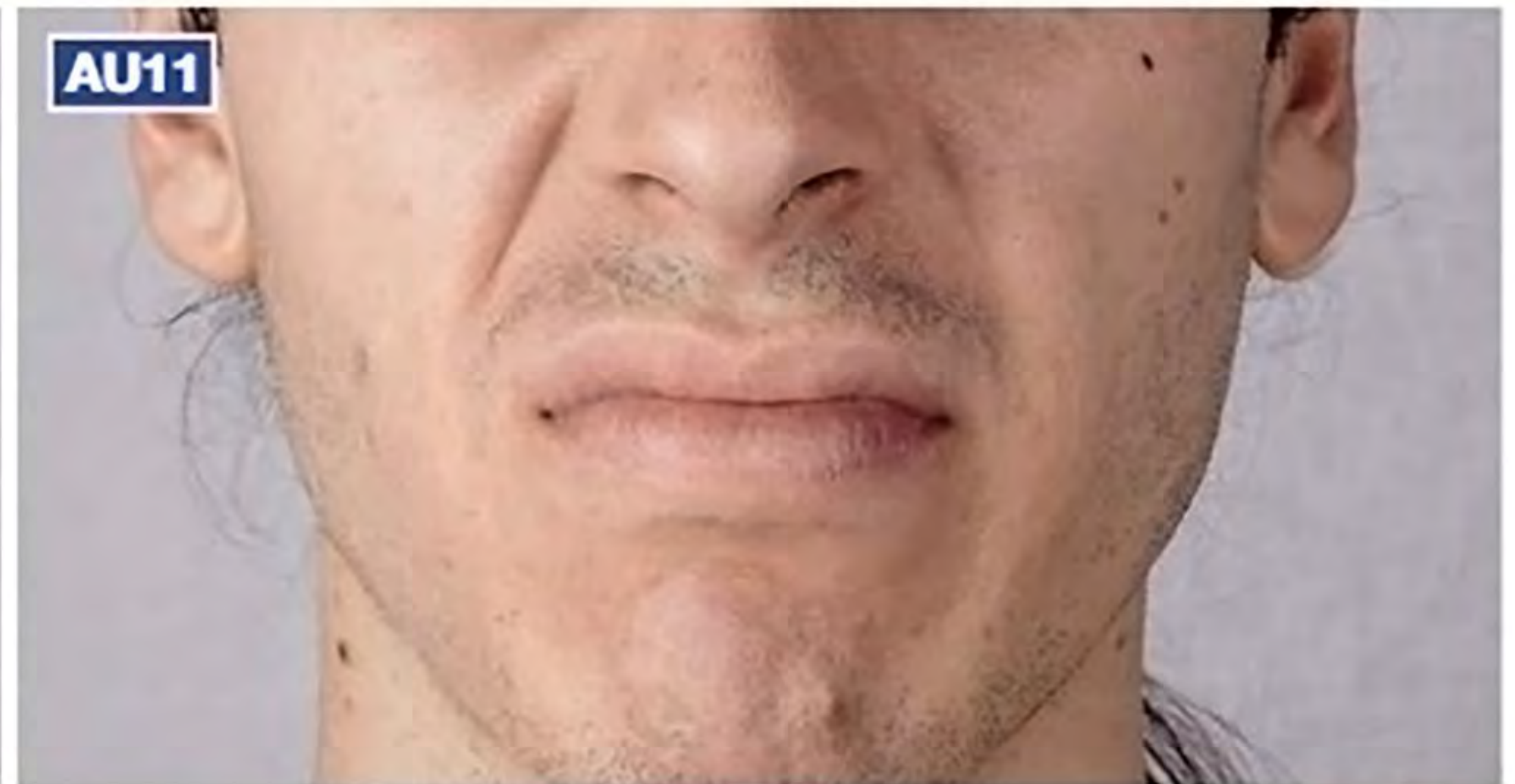

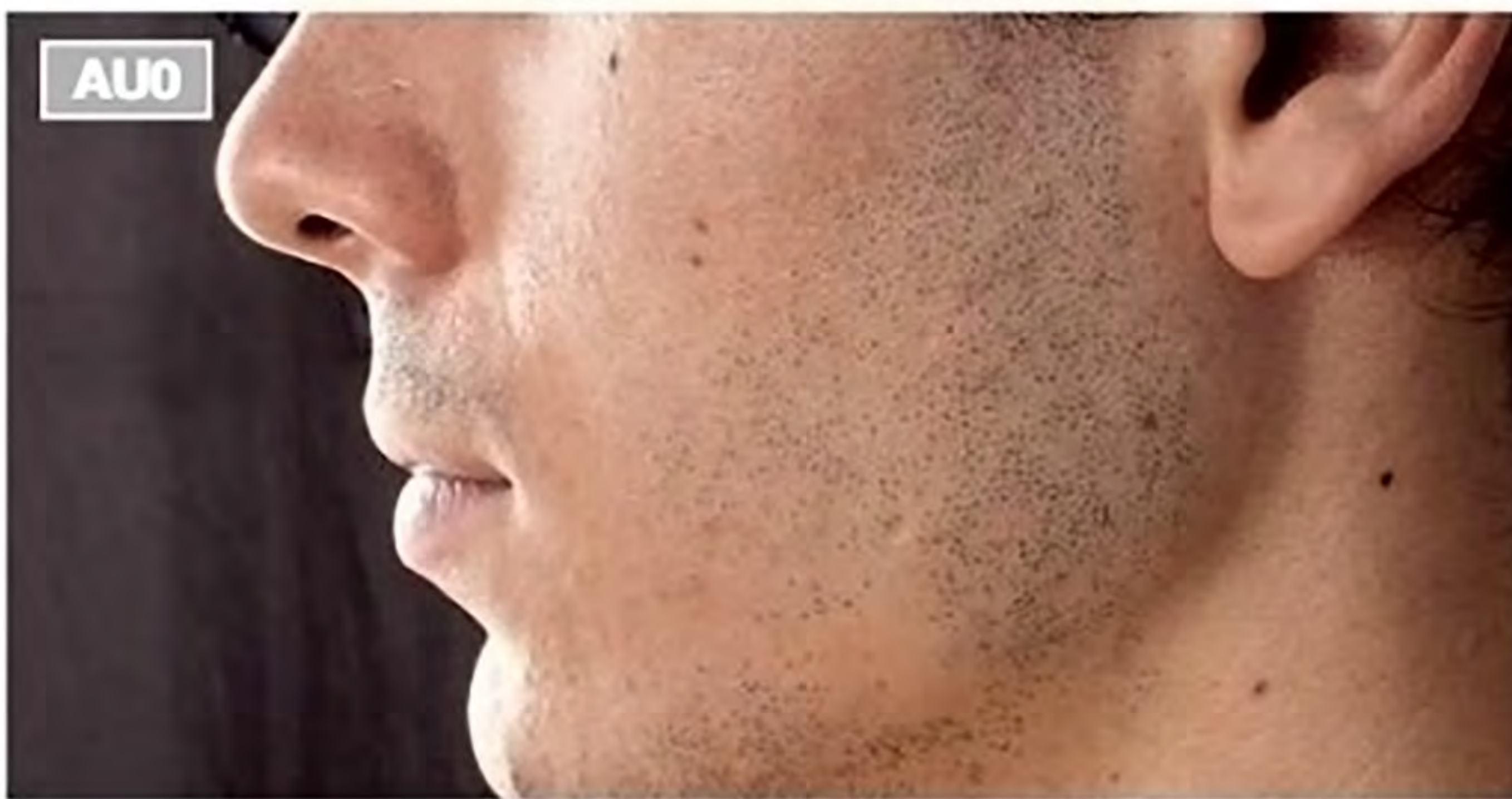

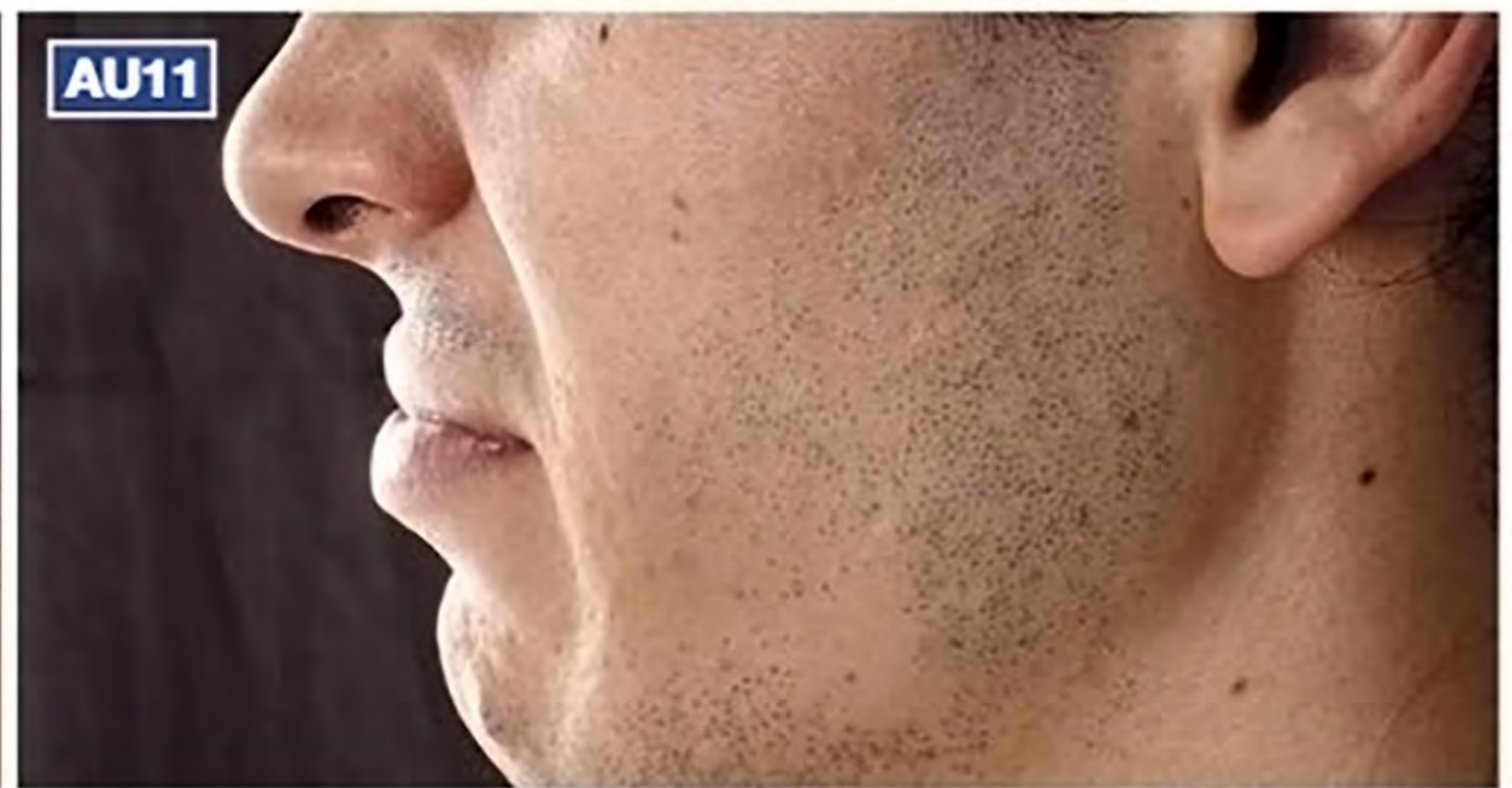

i APPEARANCE CHANGES DUE TO AU11:

- a – PULLS THE LIP UPWARD AND laterally TO A SMALL EXTENT AT THE MIDPOINT BETWEEN THE **PHILTRUM (Ph)** AND OUTER LIP CORNERS. IT GIVES THE SO-CALLED “**STALLONE’S SNEER**” TO THE LIPS
- b – PULLS THE SKIN BELOW THE UPPER PORTION OF THE **NASOLABIAL FURROW (Nf)**, OBLIQUELY UPWARDS

- c – DEEPENS THE UPPER MIDDLE PORTION OF THE **NASOLABIAL FURROW (Nf)**
- d – RAISES AND PUFFS THE UPPER MEDIAL PORTION OF THE **MALAR FAT (mf)**
- e – IN A STRONG ACTION IT MAY DEEPEN THE UPPER MEDIAL PORTION OF THE **INFRAORBITAL FURROW (If)**



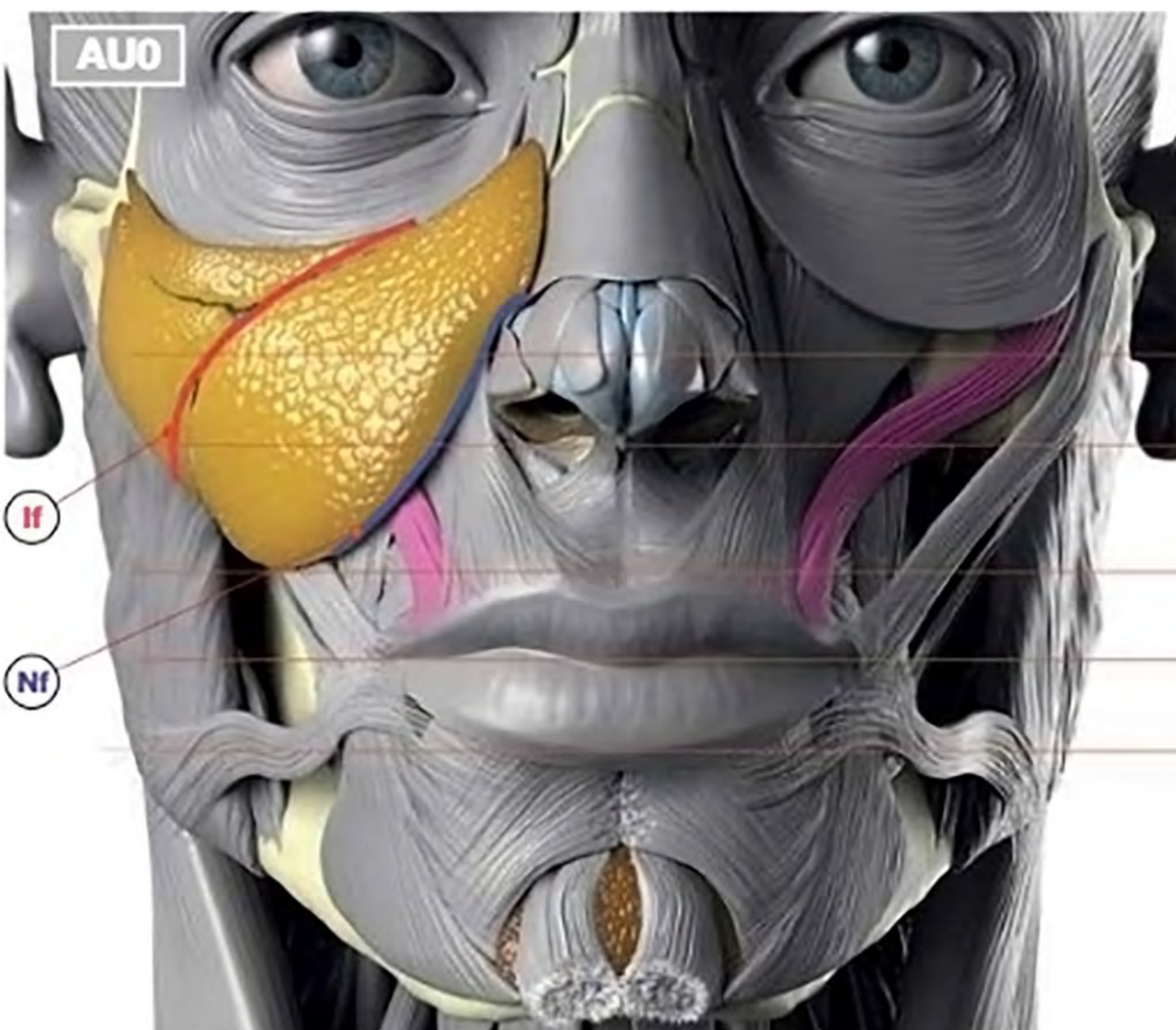

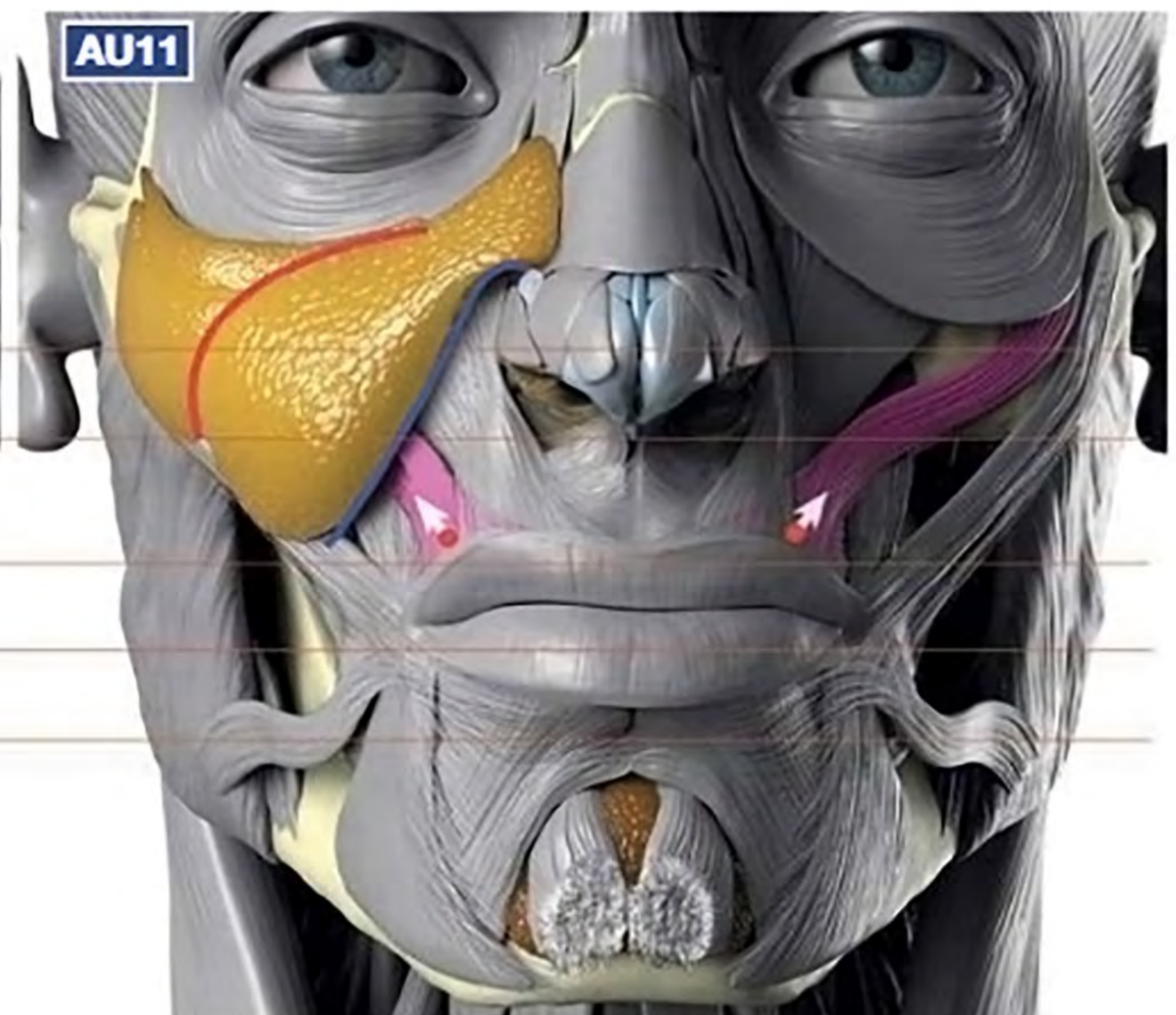

MUSCLES OF THE ORAL GROUP

DEPRESSOR LABII INFERIORIS

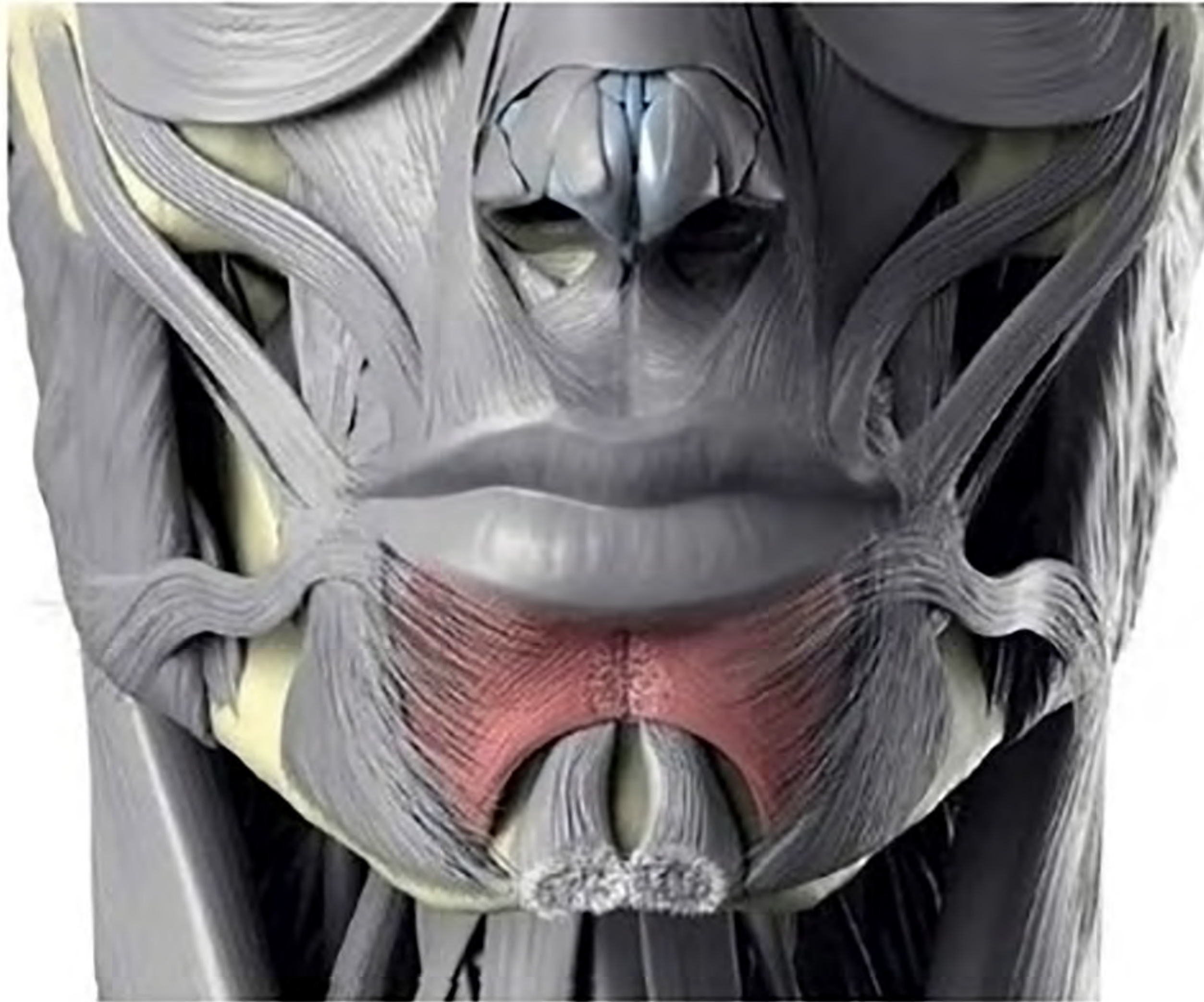

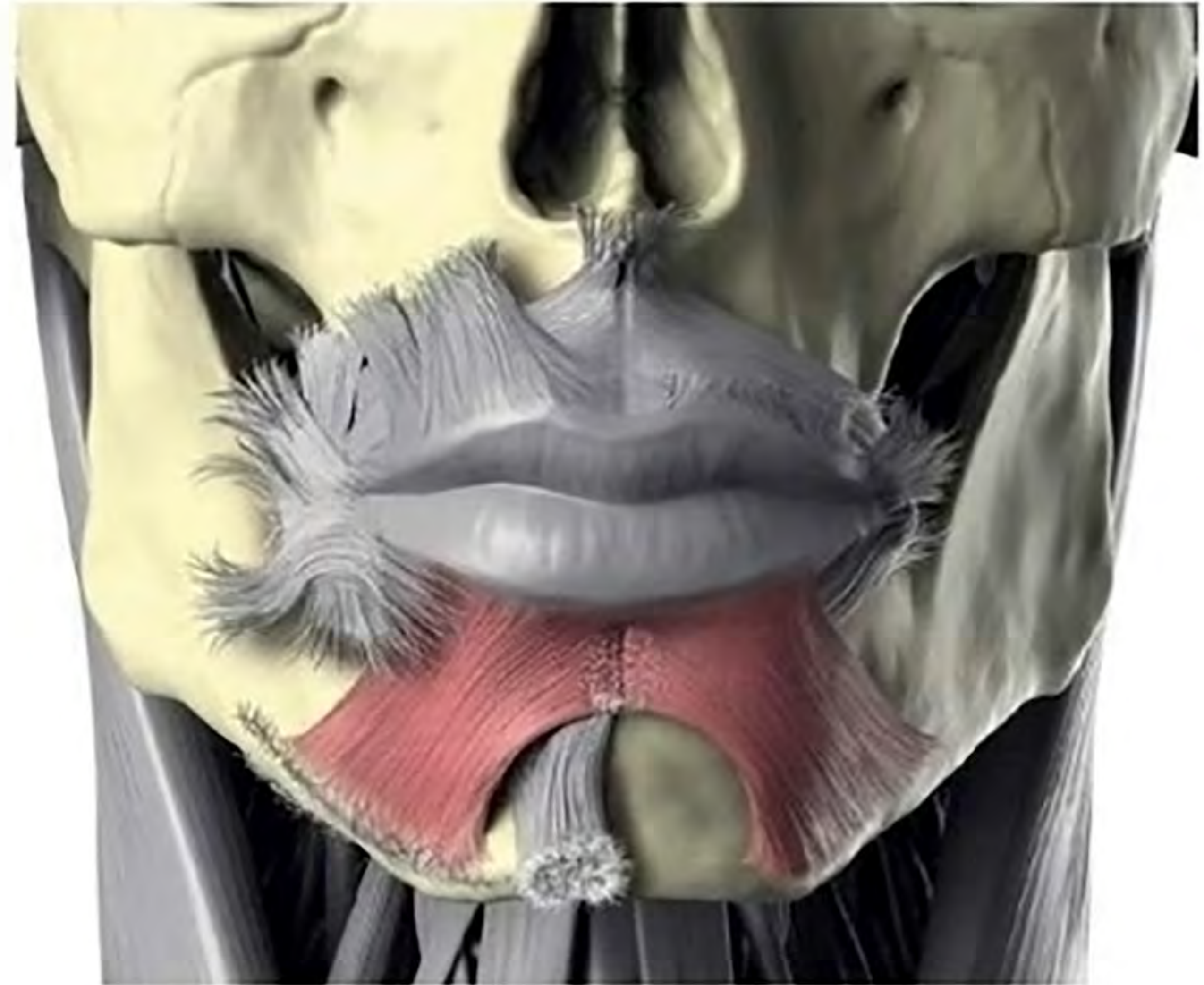

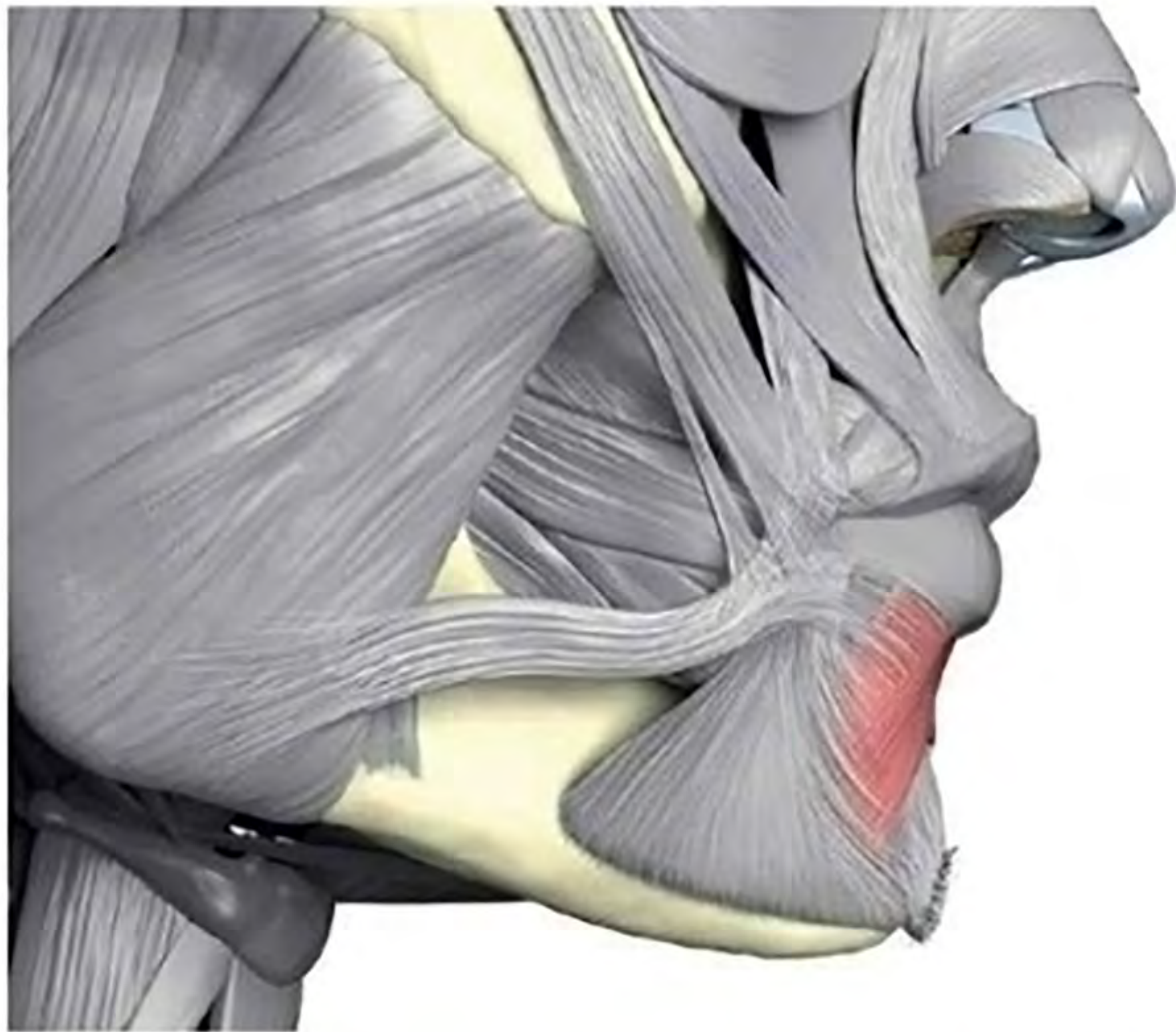

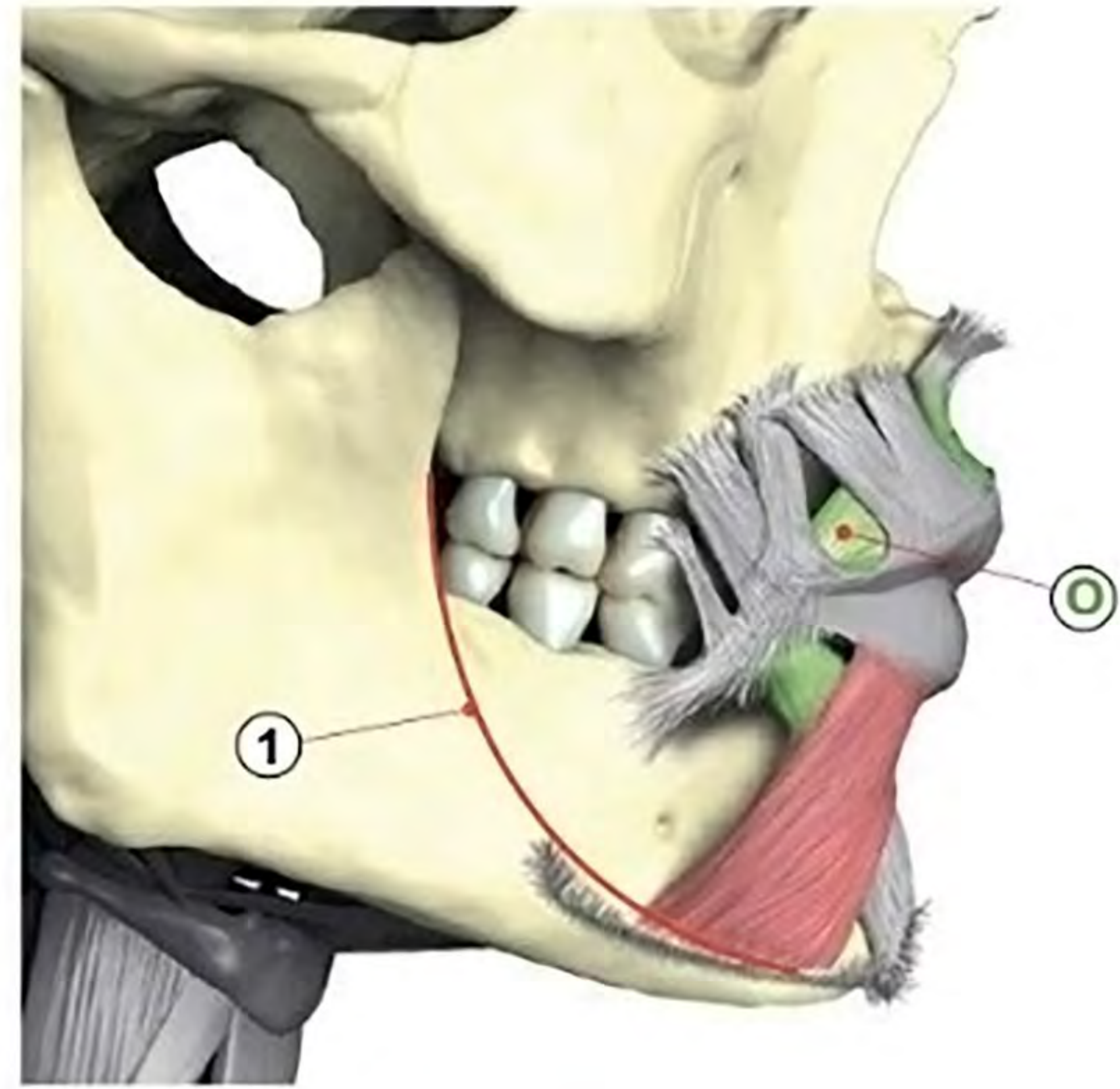

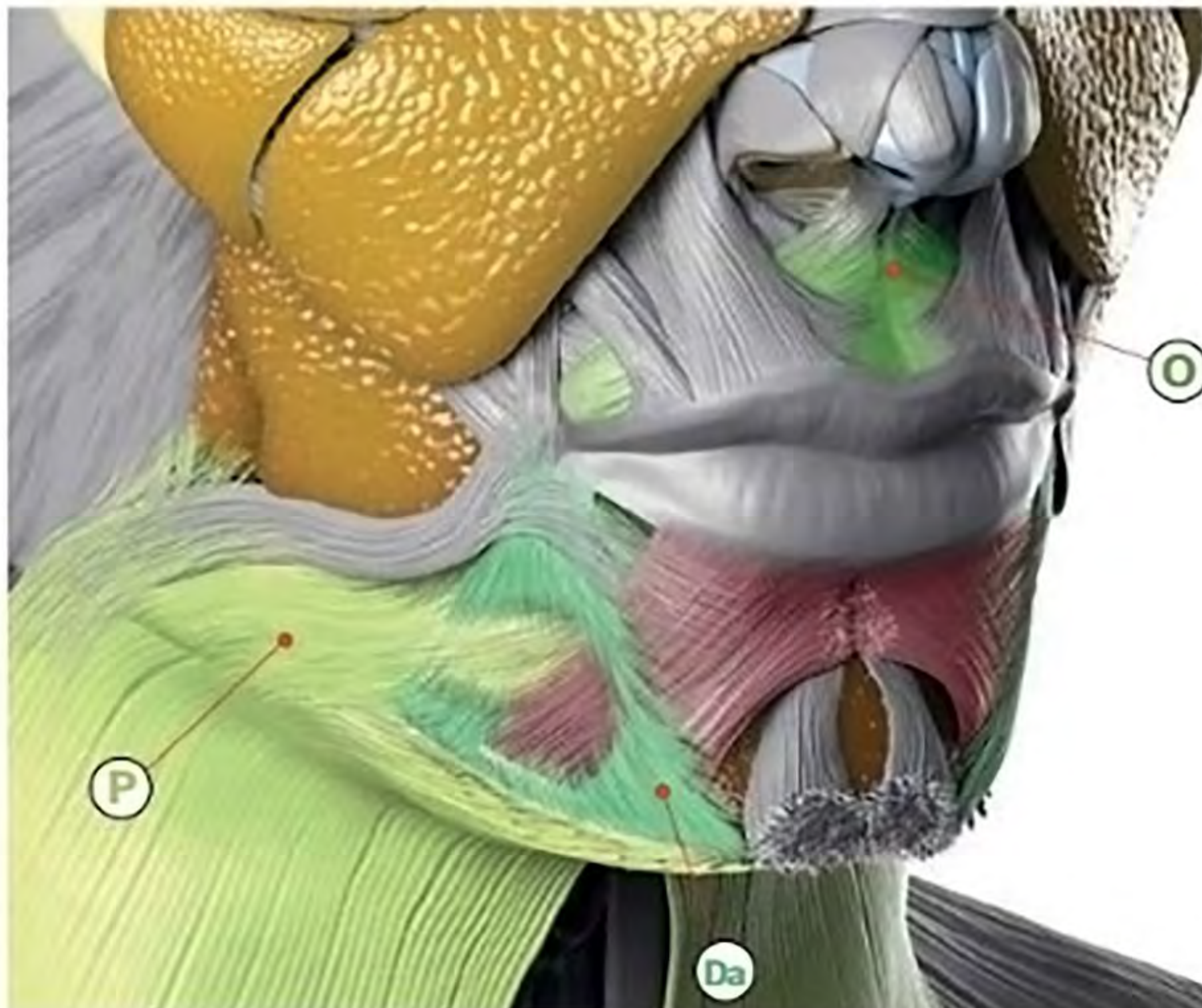

DEPRESSOR LABII INFERIORIS ORIGINATES FROM THE **OBLIQUE LINE (1)** ON THE OUTSIDE OF THE BODY OF THE MANDIBLE, JUST SUPERIOR TO THE ORIGIN OF THE **DEPRESSOR ANGULI ORIS (Da)** AND INSERTS INTO THE SKIN OF THE MEDIAL PORTION OF EACH HALF OF THE LOWER LIP, ALMOST UP TO THE VERMILLION BORDER AND INTO THE **ORBICULARIS ORIS (O)**. THE FIBERS OF THESE MUSCLES ON EACH SIDE OF THE FACE BLEND AT THE MIDLINE JUST BELOW THE **LOWER LIP**.

BOTH **DEPRESSOR LABII INFERIORIS** MUSCLES CONTRACT TOGETHER TO PULL THE MIDDLE THIRD OF THE ENTIRE LOWER LIP STRAIGHT DOWNWARD. THE LOWER LATERAL PORTION LIES DEEP TO FIBERS OF THE DEPRESSOR ANGULI ORIS AND THE LABIAL **PLATYSMA (P)**.

MUSCLES OF THE ORAL GROUP

ACTION UNITS **16** (Lower Lip Depressor), **25** (Lips Part): **DEPRESSOR LABII INFERIORIS**



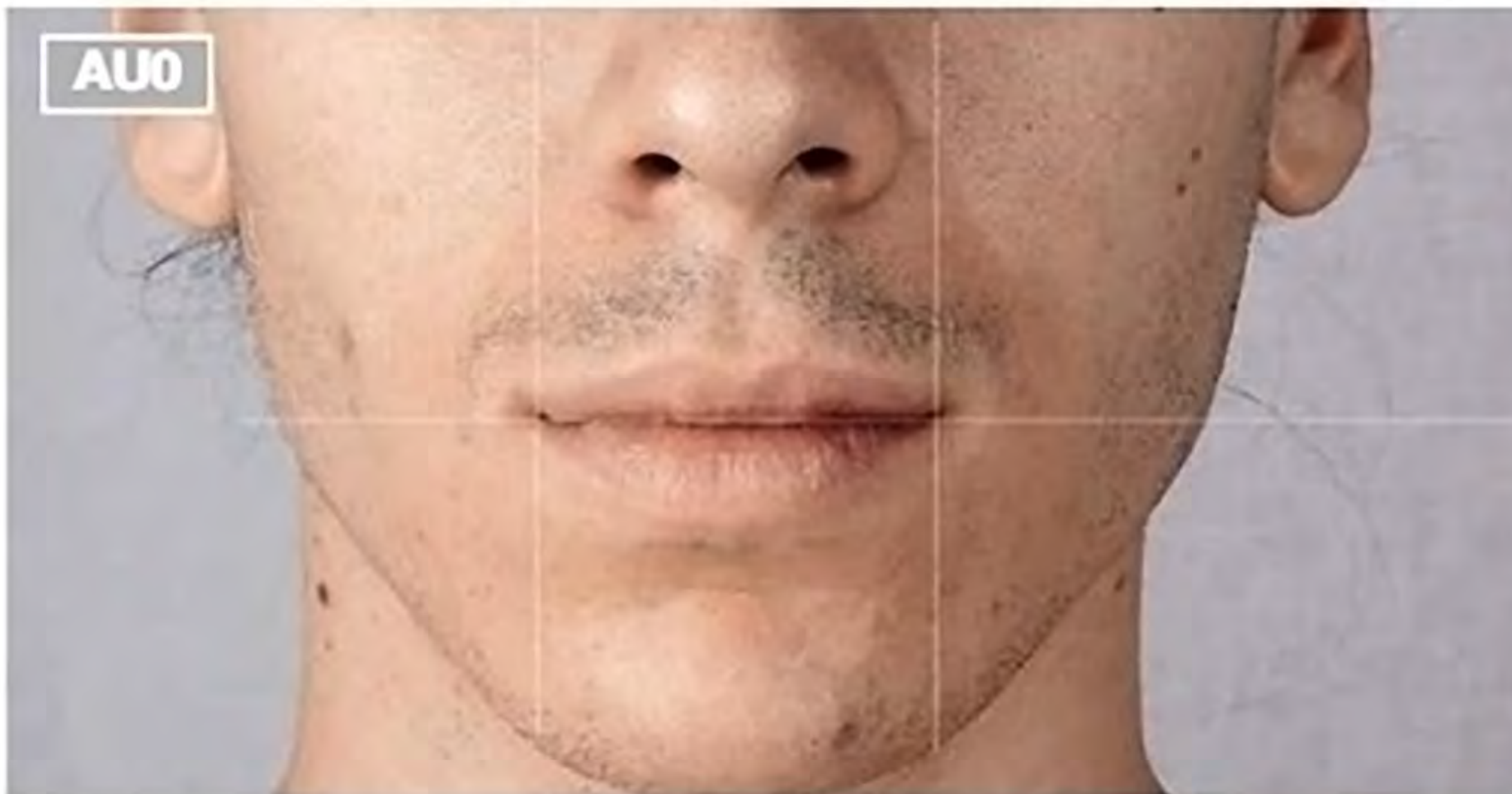

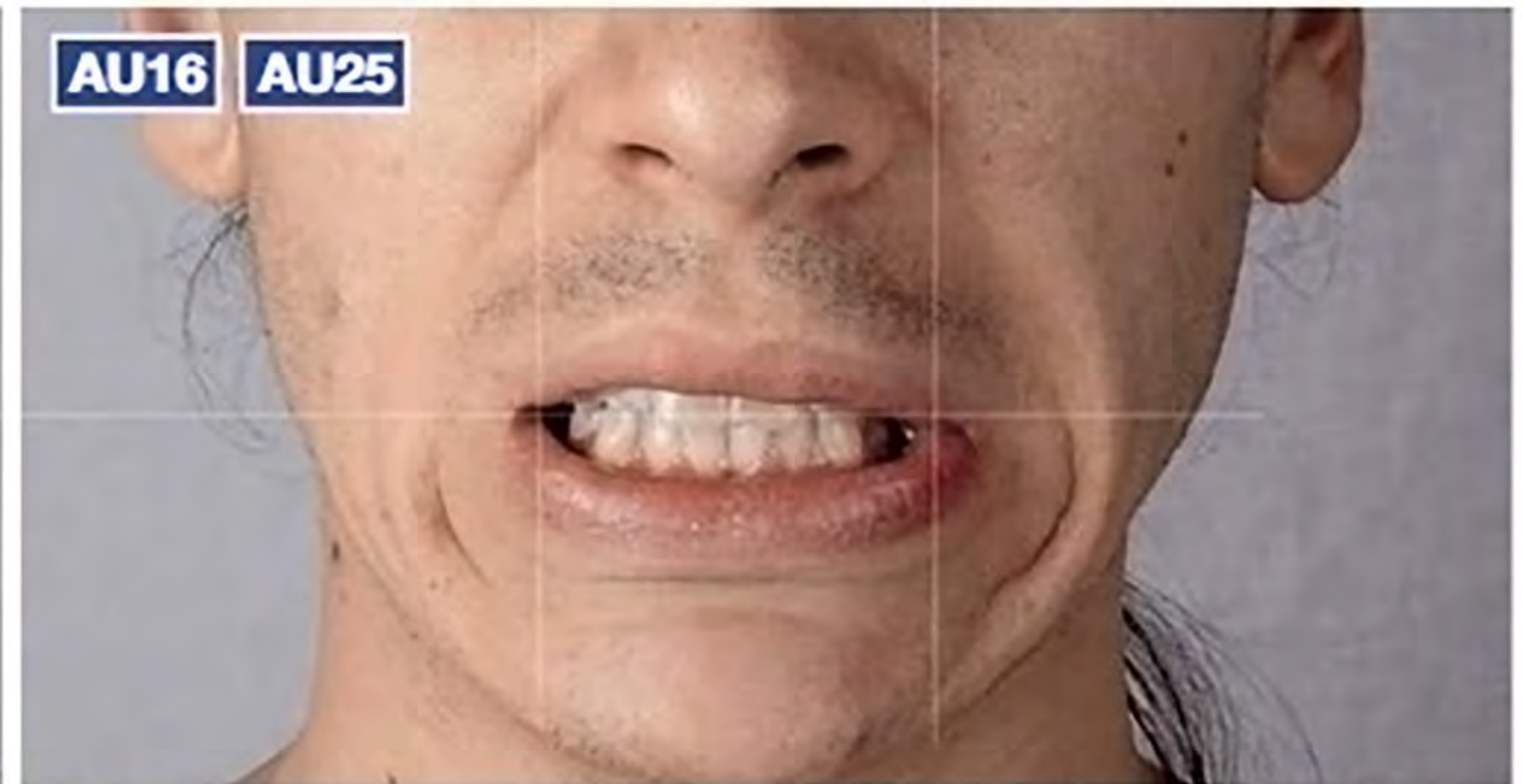

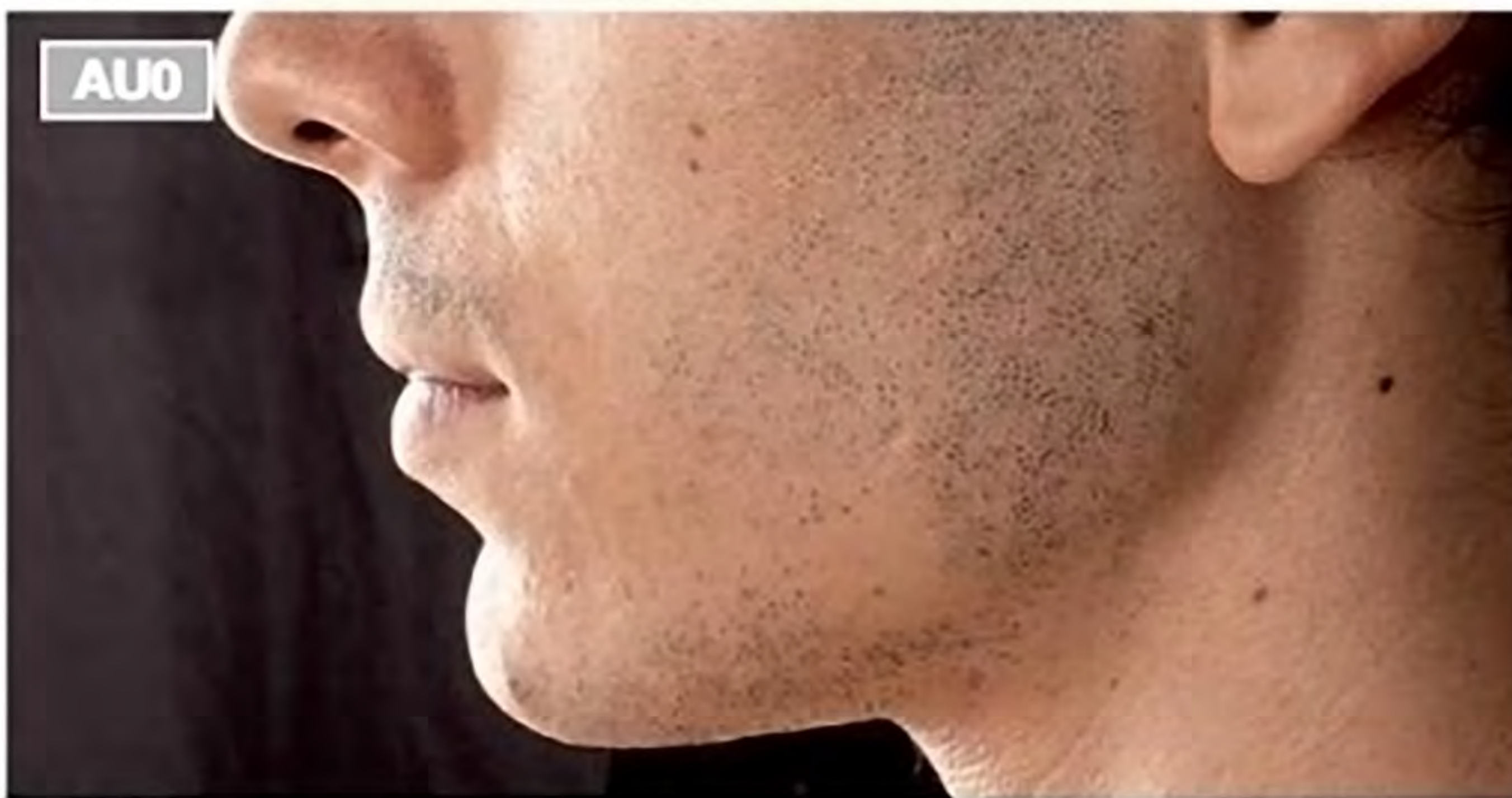

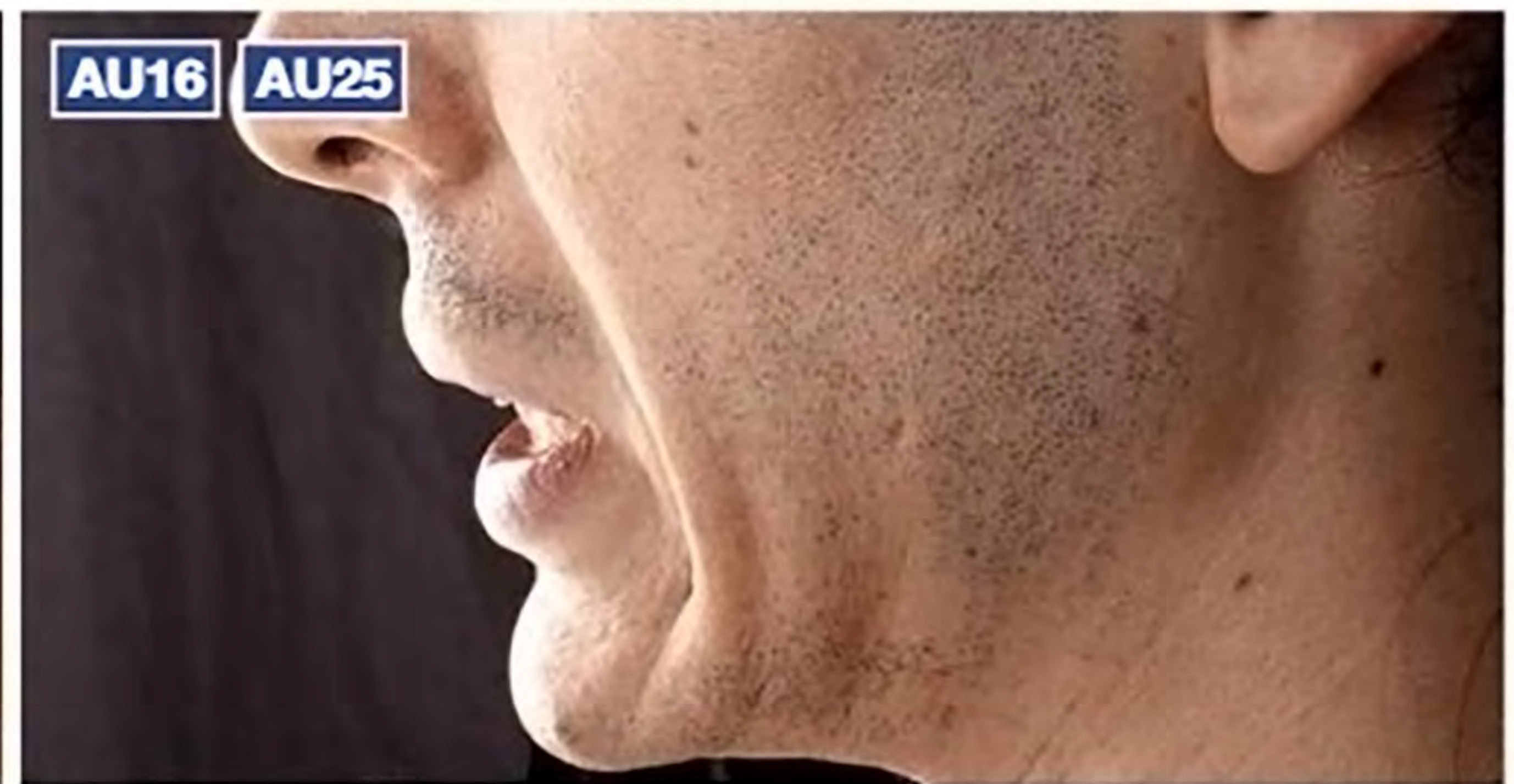

i APPEARANCE CHANGES DUE TO AU16:

- a** – PULLS THE LOWER LIP DOWN
- b** – STRETCHES THE LOWER LIP AND PULLS IT SOMEWHAT Laterally
- c** – MAY CAUSE THE LOWER LIP TO PROTRUDE OR FLATTEN
- d** – USUALLY PARTS THE LIPS (SCORED **AU16+AU25**) EXPOSING MORE OF THE LOWER TEETH AND IN A STRONG ACTION THE LOWER GUM IS EXPOSED AS WELL. SOMETIMES AU-16 DOES NOT PART THE LIPS AND IS SCORED **AU16** ALONE
- e** – STRETCHES THE CHIN BOSS Laterally AND DOWN, FLATTENING THE SKIN OVER THE CHIN BOSS, AND SOMETIMES CAUSING WRINKLES TO APPEAR OVER THE CHIN BOSS
- f** – IN SOME PEOPLE, IT MAY CAUSE WRINKLES TO APPEAR DIRECTLY BELOW THE LOWER LIP



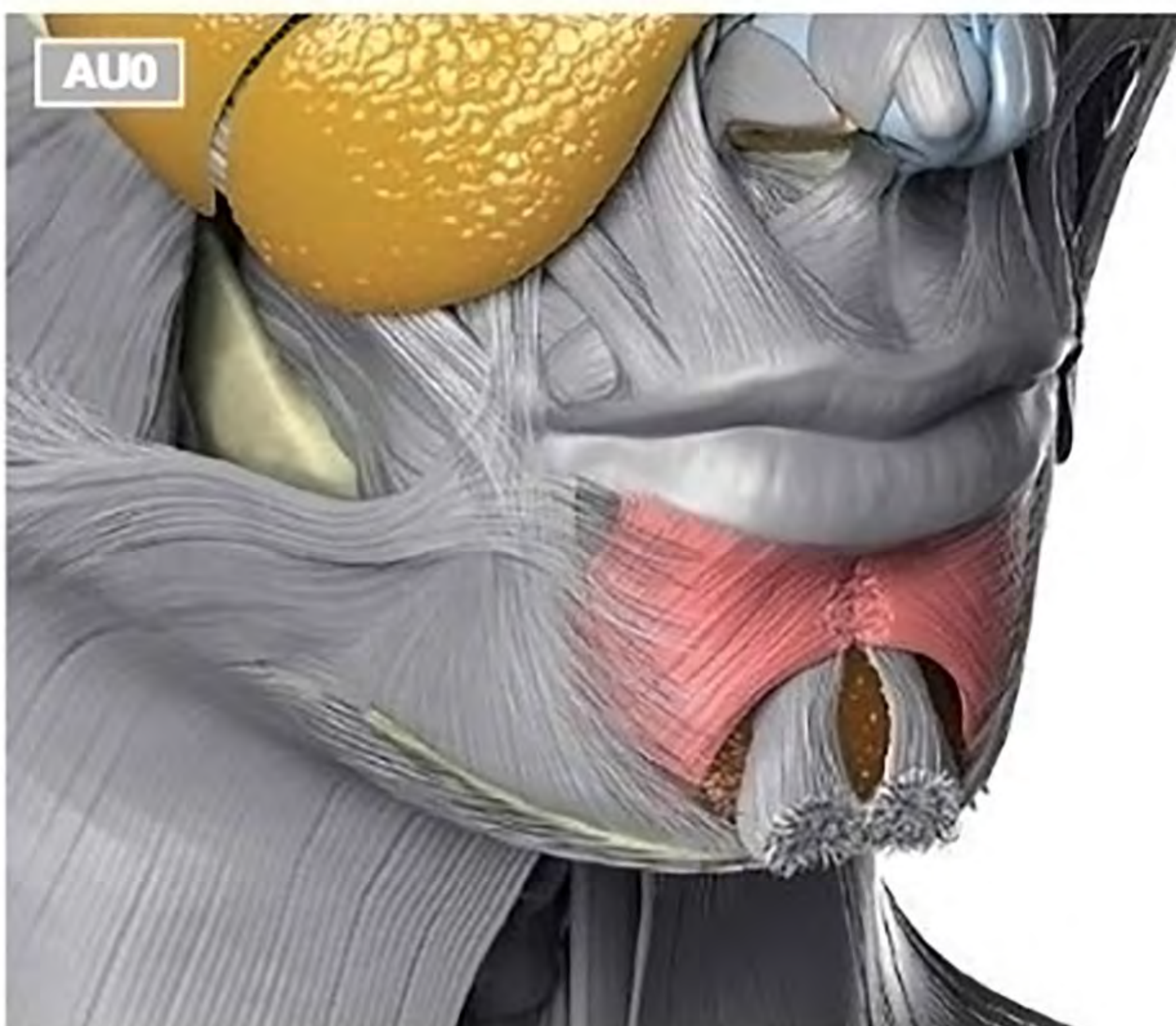

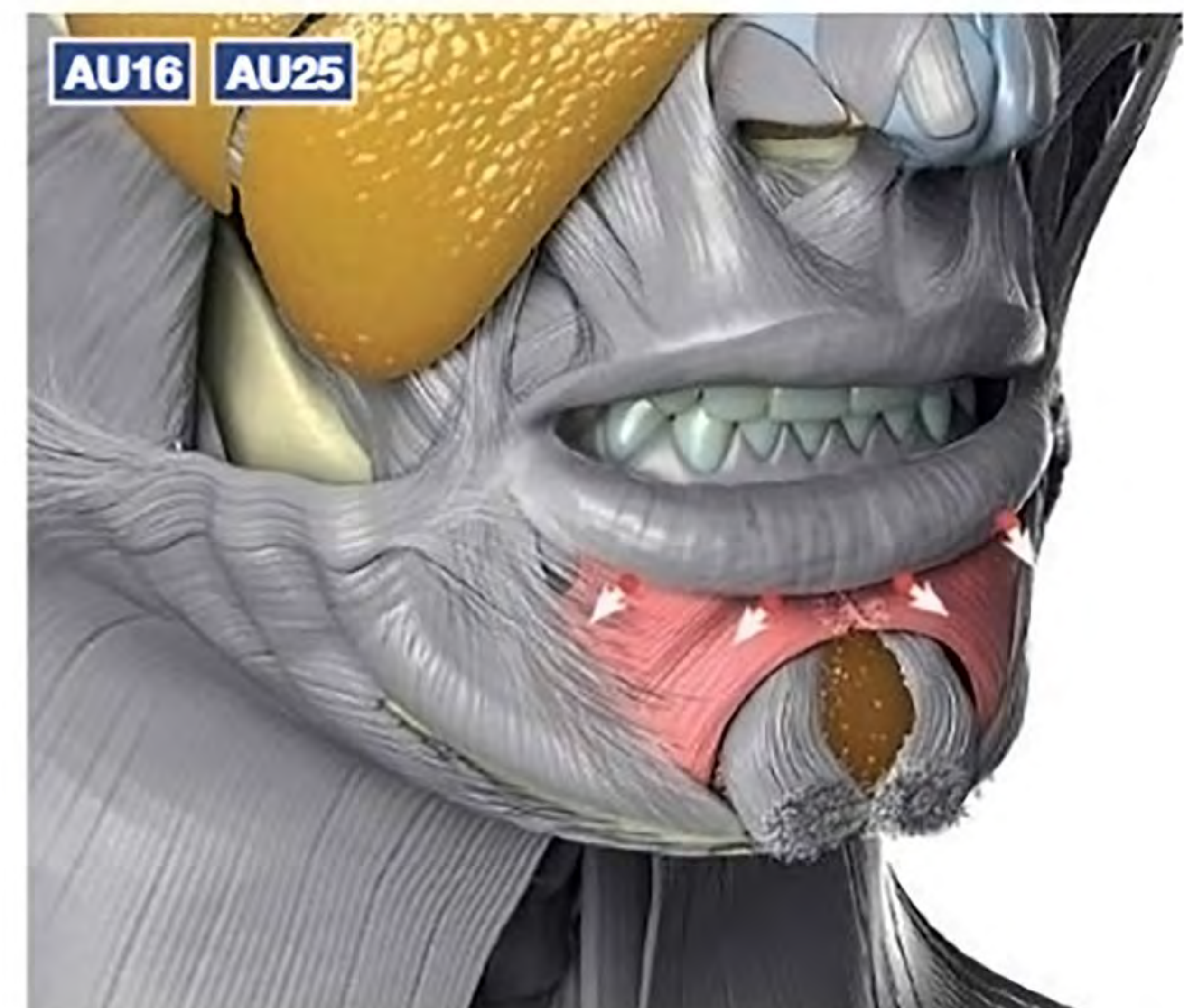

MUSCLES OF THE ORAL GROUP

LEVATOR ANGULI ORIS

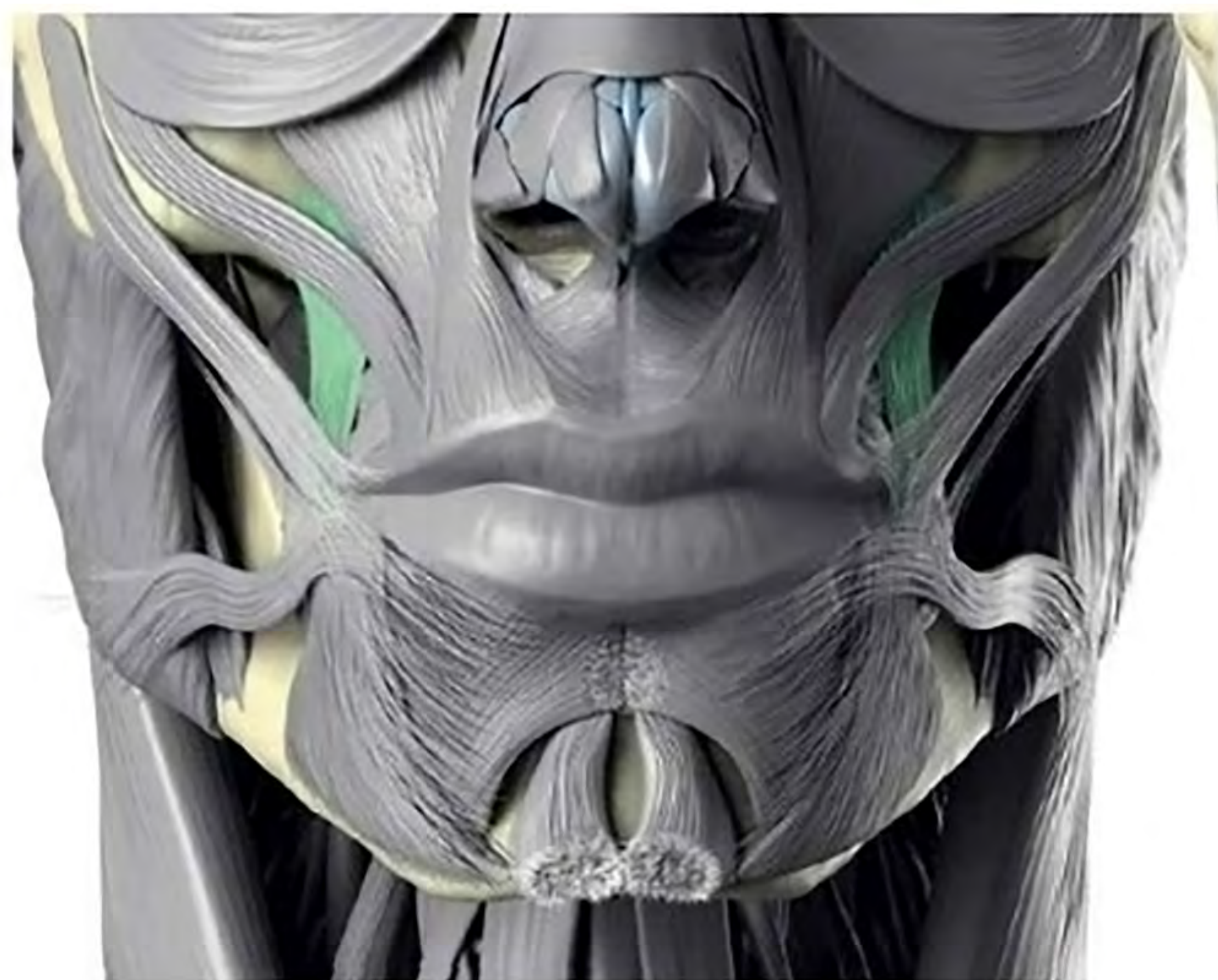

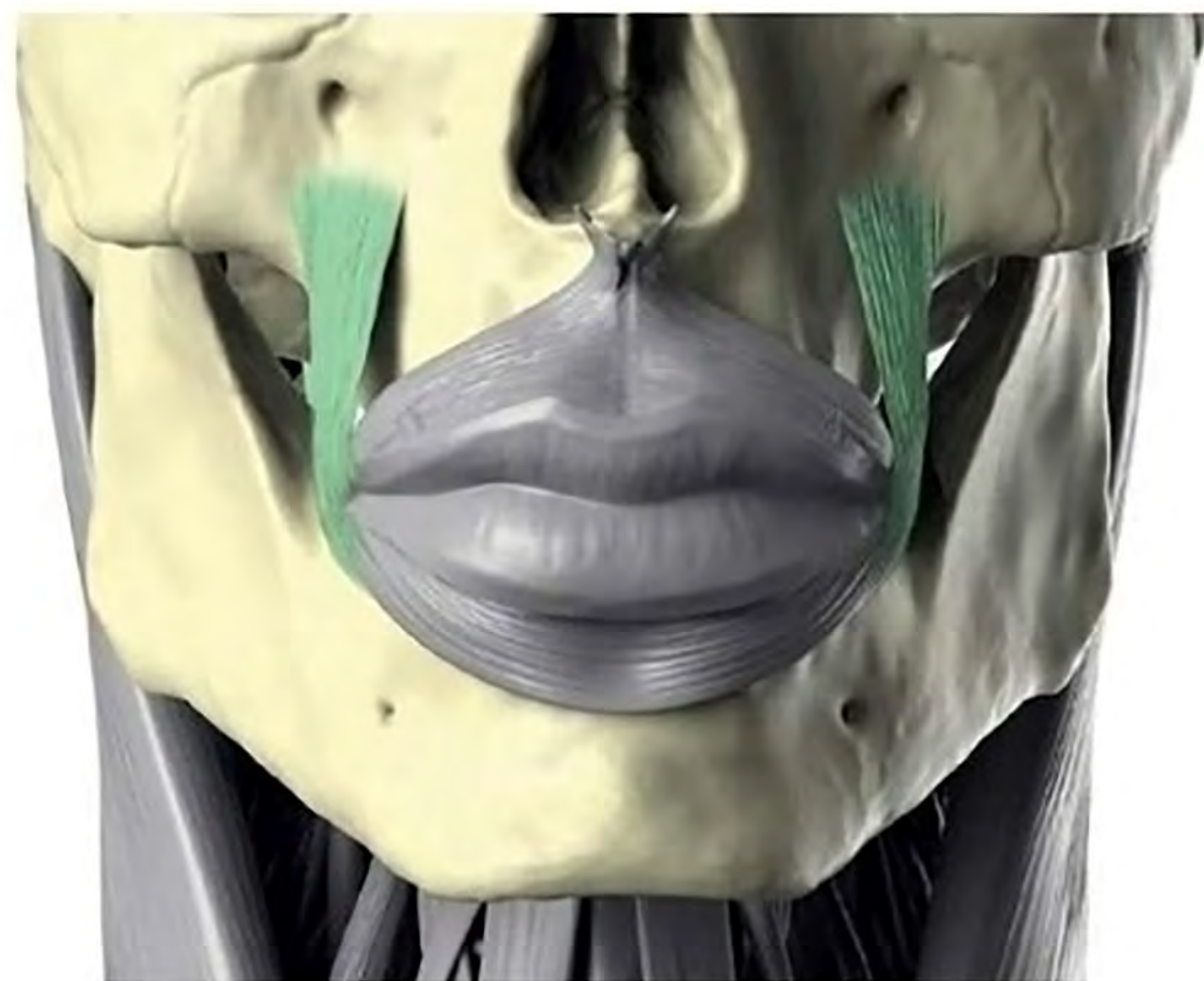

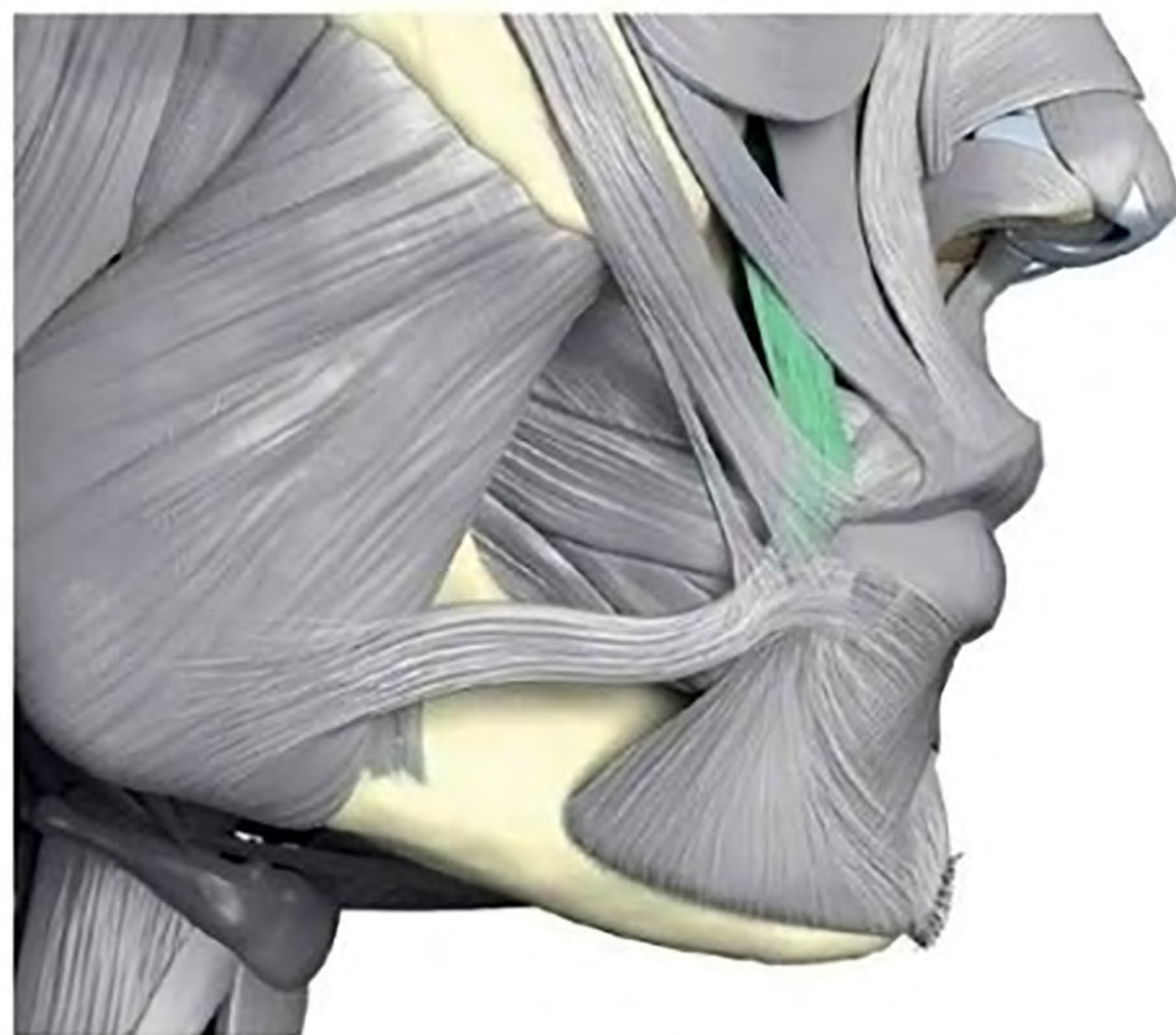

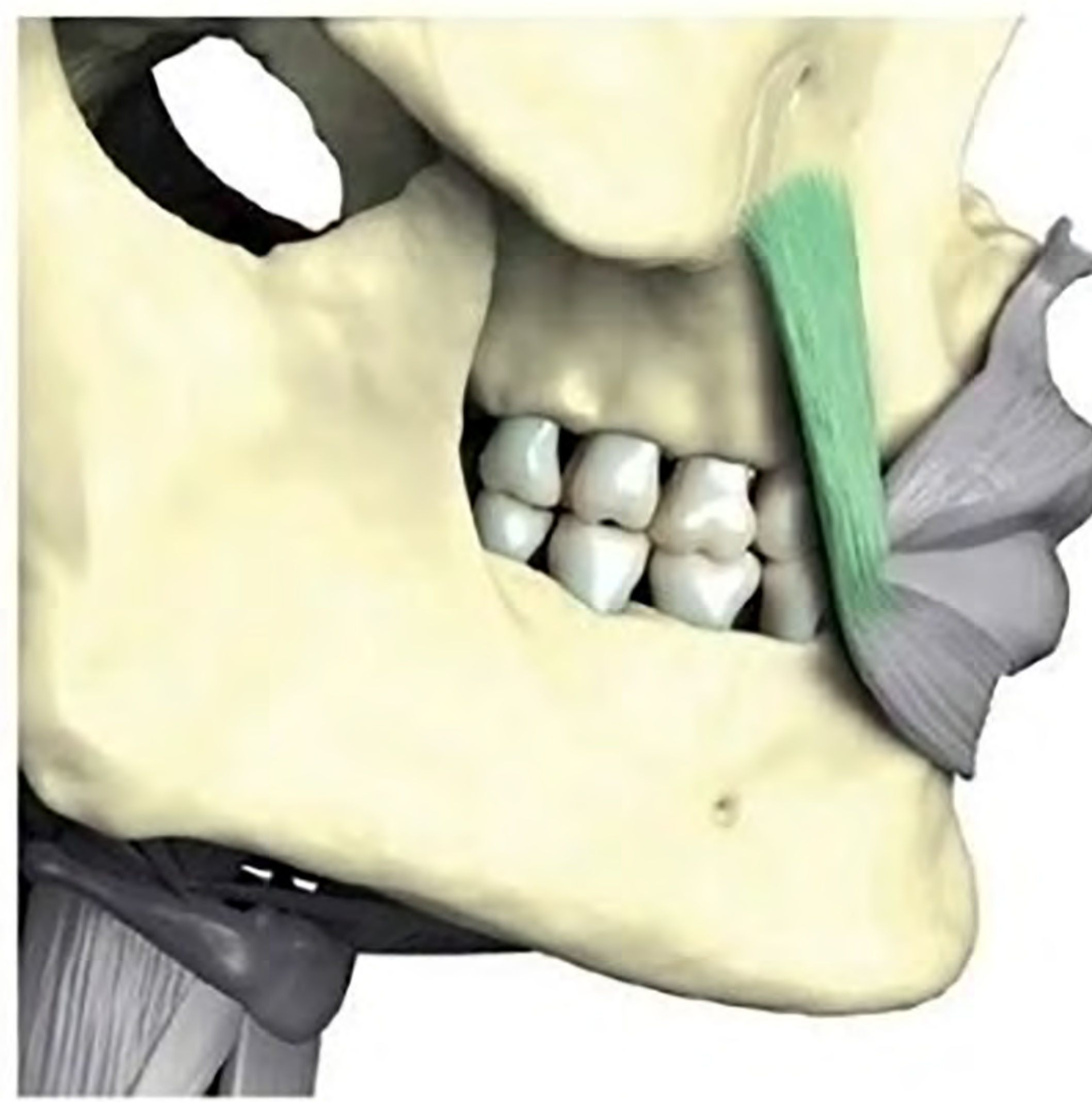

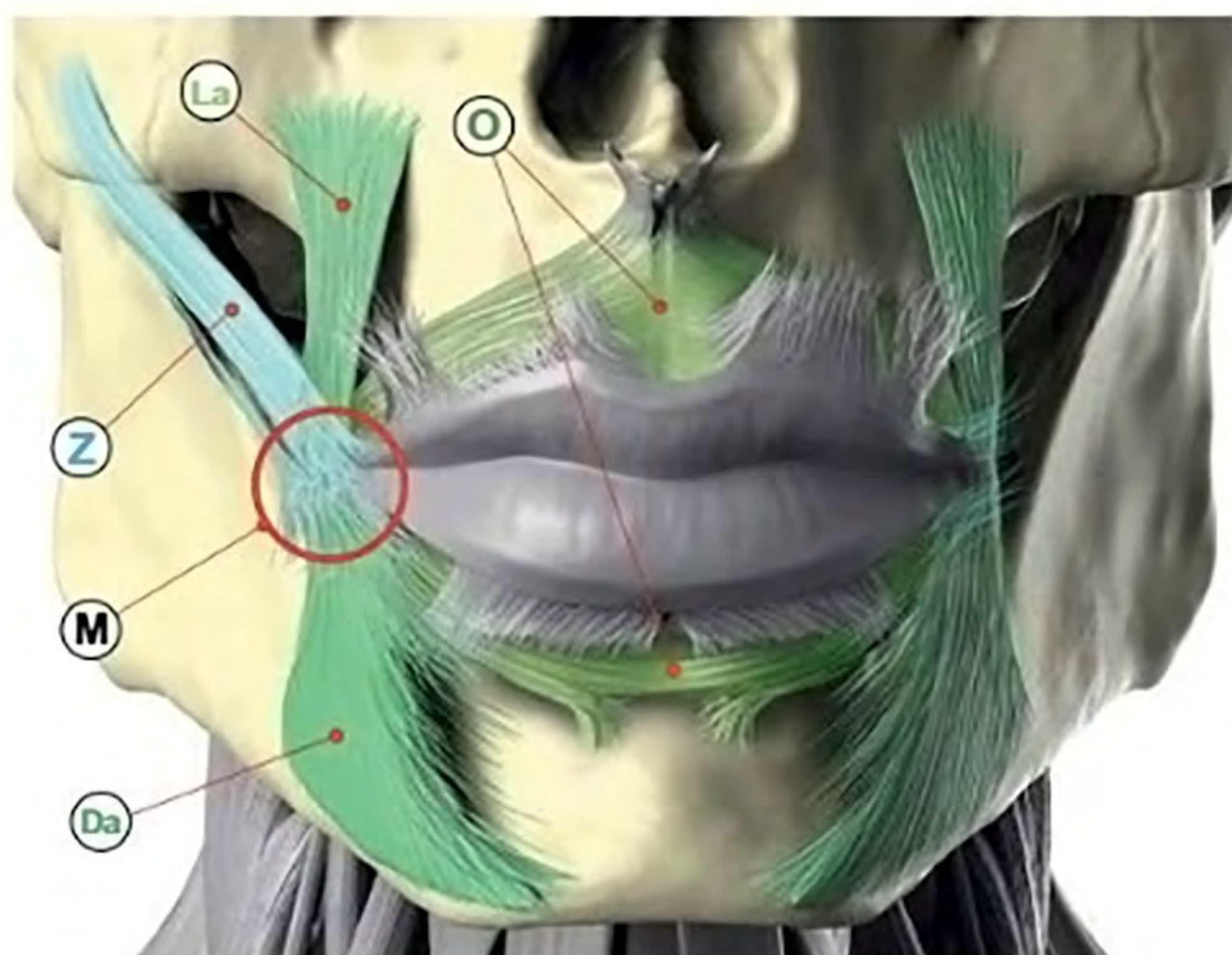

LEVATOR ANGULI ORIS (**La**) IS A MUSCLE DEEPLY SEATED IN THE ORAL GROUP. IT ARISES FROM THE CANINE FOSSA OF THE MAXILLA AND INSERTS IN THE **MODIOLUS** (**M**) AT THE ANGLE OF THE MOUTH, INTERMINGLING WITH THE FIBERS OF THE **ZYGOMATICUS MAJOR** (**Z**), THE **DEPRESSOR ANGULI** (**Da**), AND THE **ORBICULARIS ORIS** (**O**) MUSCLES.

THE **LEVATOR ANGULI ORIS** (**La**) PULLS THE ANGLE OF THE MOUTH STRAIGHT UP, AND CURVES THE MOUTH LINE UPWARD AT ITS ENDS. (**La**) ALSO STRETCHES THE LIPS. LEVATOR ANGULI ORIS FOR THE MOST PART IS NOT USED IN EXPRESSING THE BASIC EMOTIONS, RATHER IT PRIMARILY STABILIZES THE **MODIOLUS** (**M**).

MUSCLES OF THE ORAL GROUP

ACTION UNITS **13** (Sharp Lip Puller): **LEVATOR ANGULI ORIS**



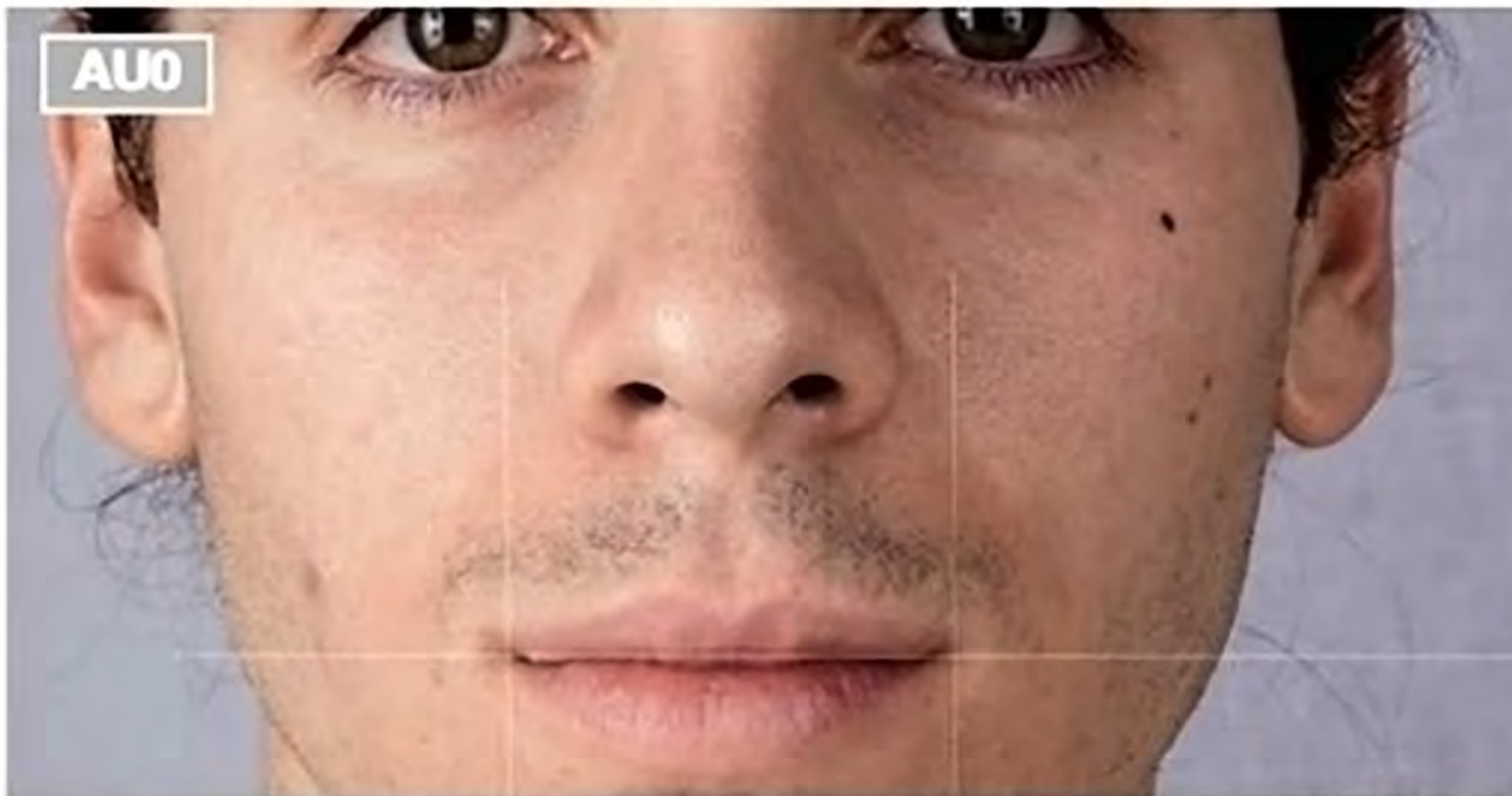

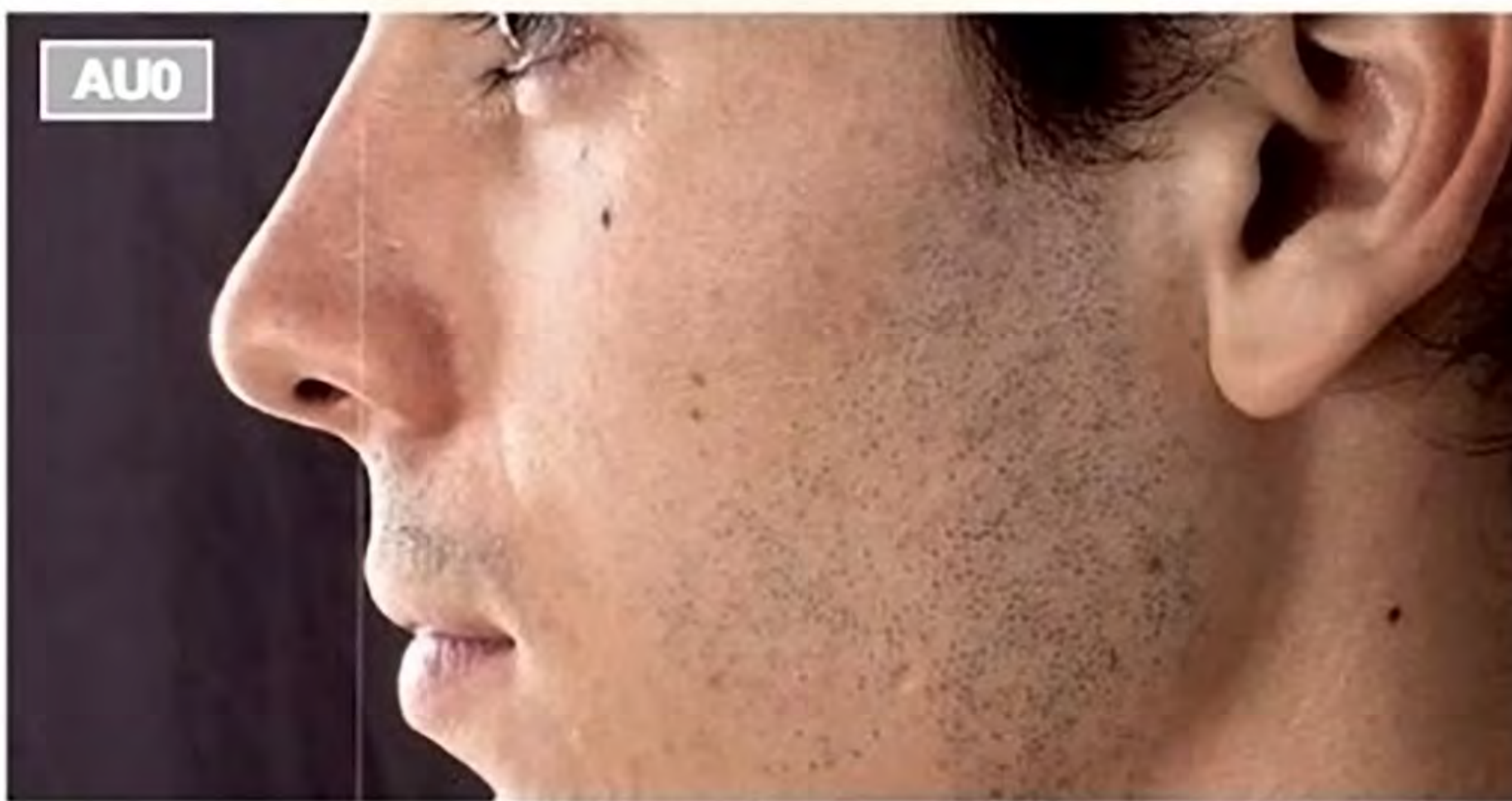

i APPEARANCE CHANGES DUE TO AU13:

- a** – CAUSES THE CHEEKS AND THE **MALAR FAT PAD (mf)** TO BECOME VERY EVIDENT, PUFFING OUT, AS IT IS LIFTED PRIMARILY UP, MORE THAN OBLIQUELY
- b** – PULLS THE CORNERS OF THE MOUTH UP BUT AT A SHARPER ANGLE THAN **AU12**
- c** – WHILE THE CORNERS OF THE LIPS ARE PULLED UP, THE VERMILION BORDER OR RED OF THE LIPS DOES NOT MOVE UP WITH THE LIP CORNERS
- d** – THE LIP CORNERS APPEAR TO BE TIGHTENED, NARROWED, AND SHARPLY RAISED
- e** – MAY CAUSE THE UPPER AND/OR MIDDLE PORTION OF THE **NASOLABIAL FURROW (Nf)** TO DEEPEN
- f** – MAY CAUSE THE UPPER LIP TO APPEAR TAUT OR FLAT
- g** – WHEN THE ACTION IS STRONG, CROW'S FEET WRINKLING, BAGGING AND FURROWING BELOW THE LOWER EYELIDS APPEAR



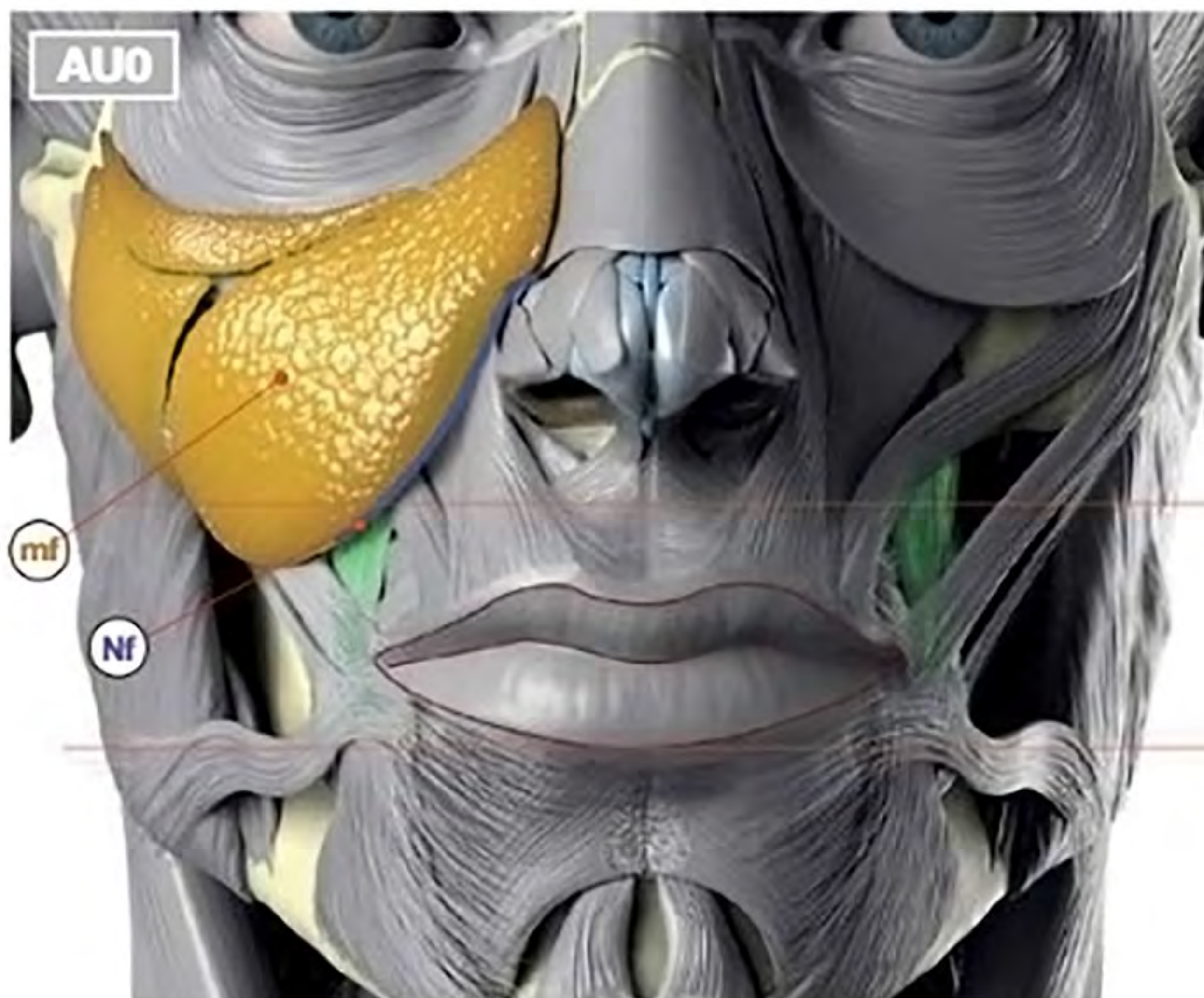

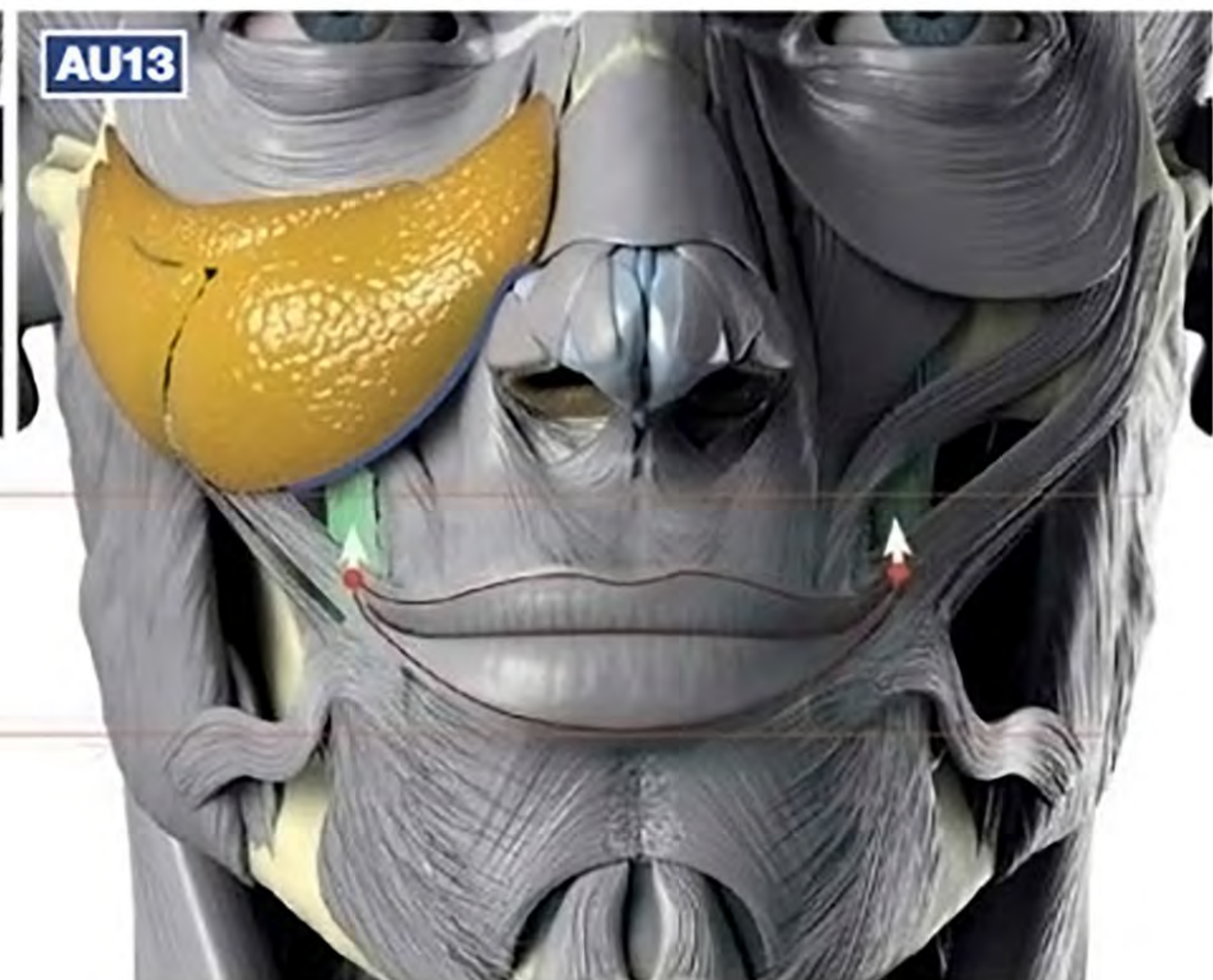

MUSCLES OF THE ORAL GROUP

LEVATOR LABII SUPERIORIS



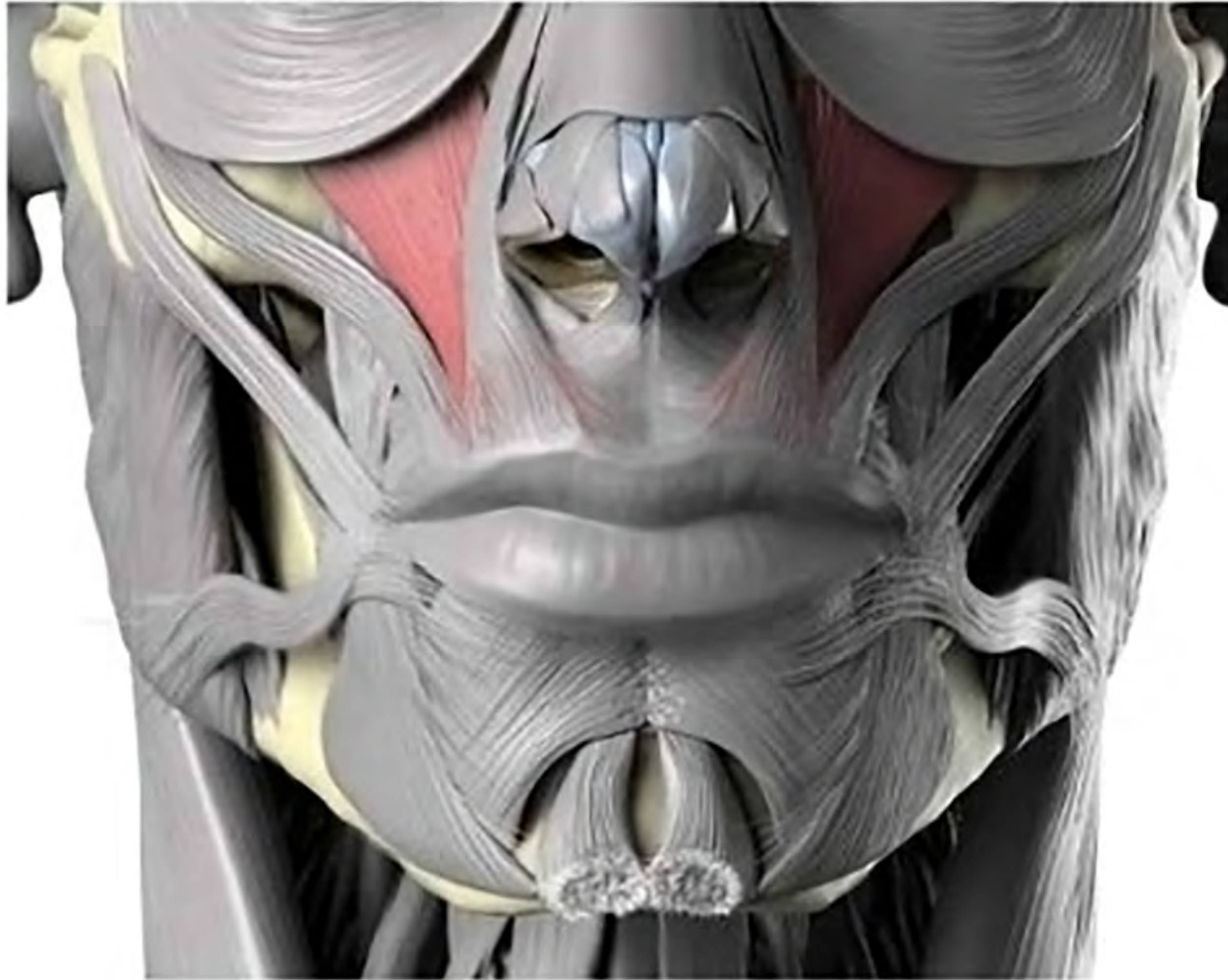

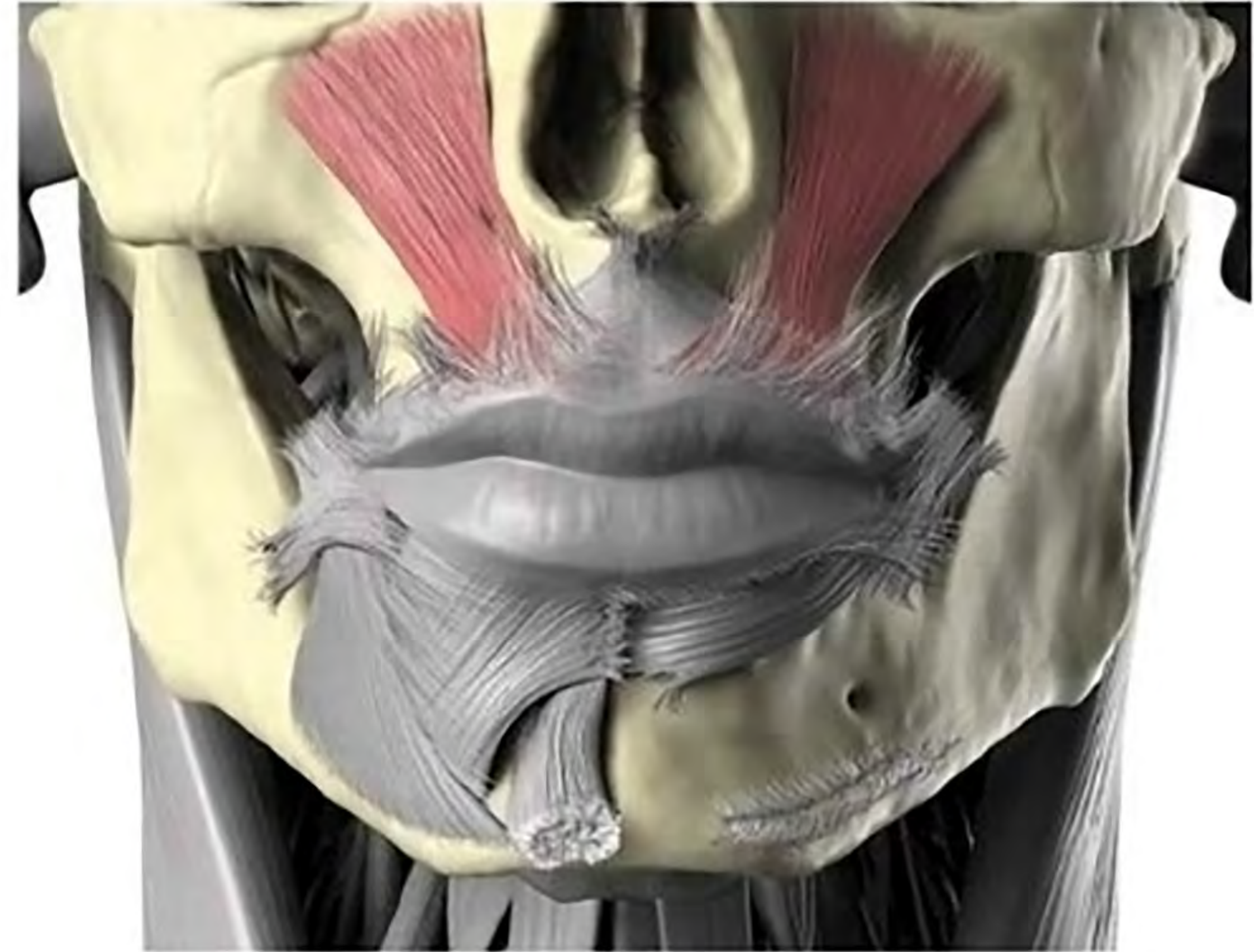

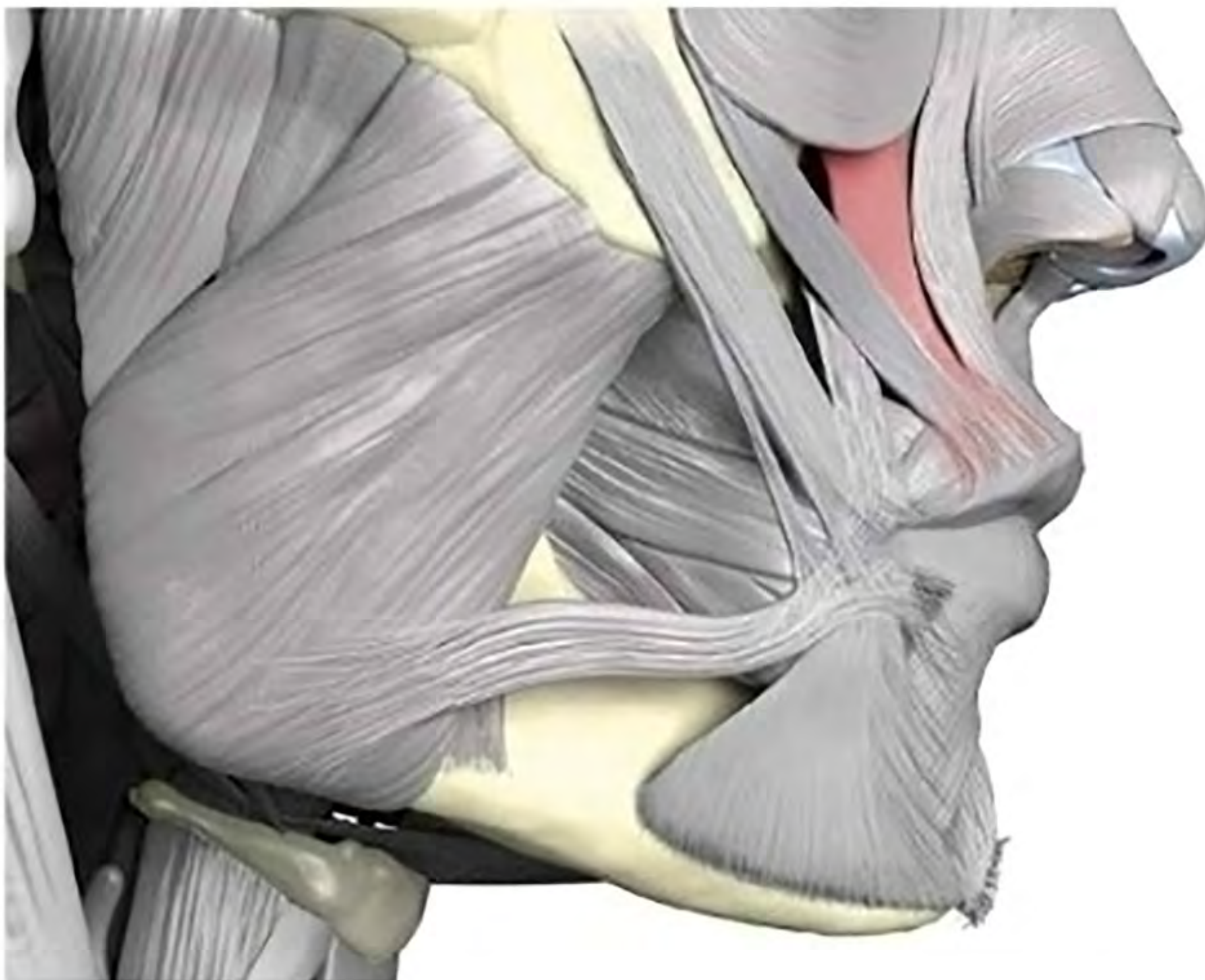

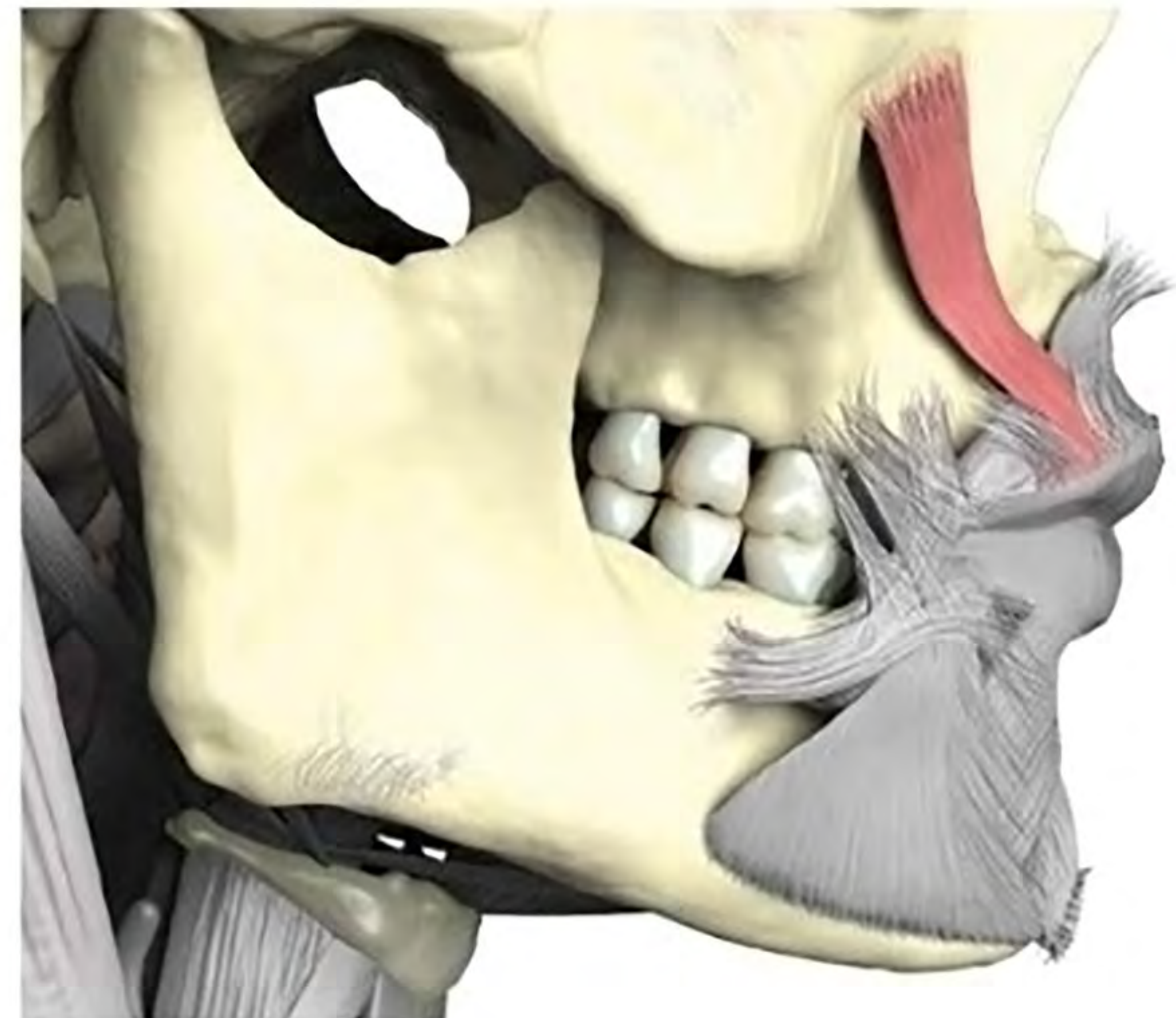

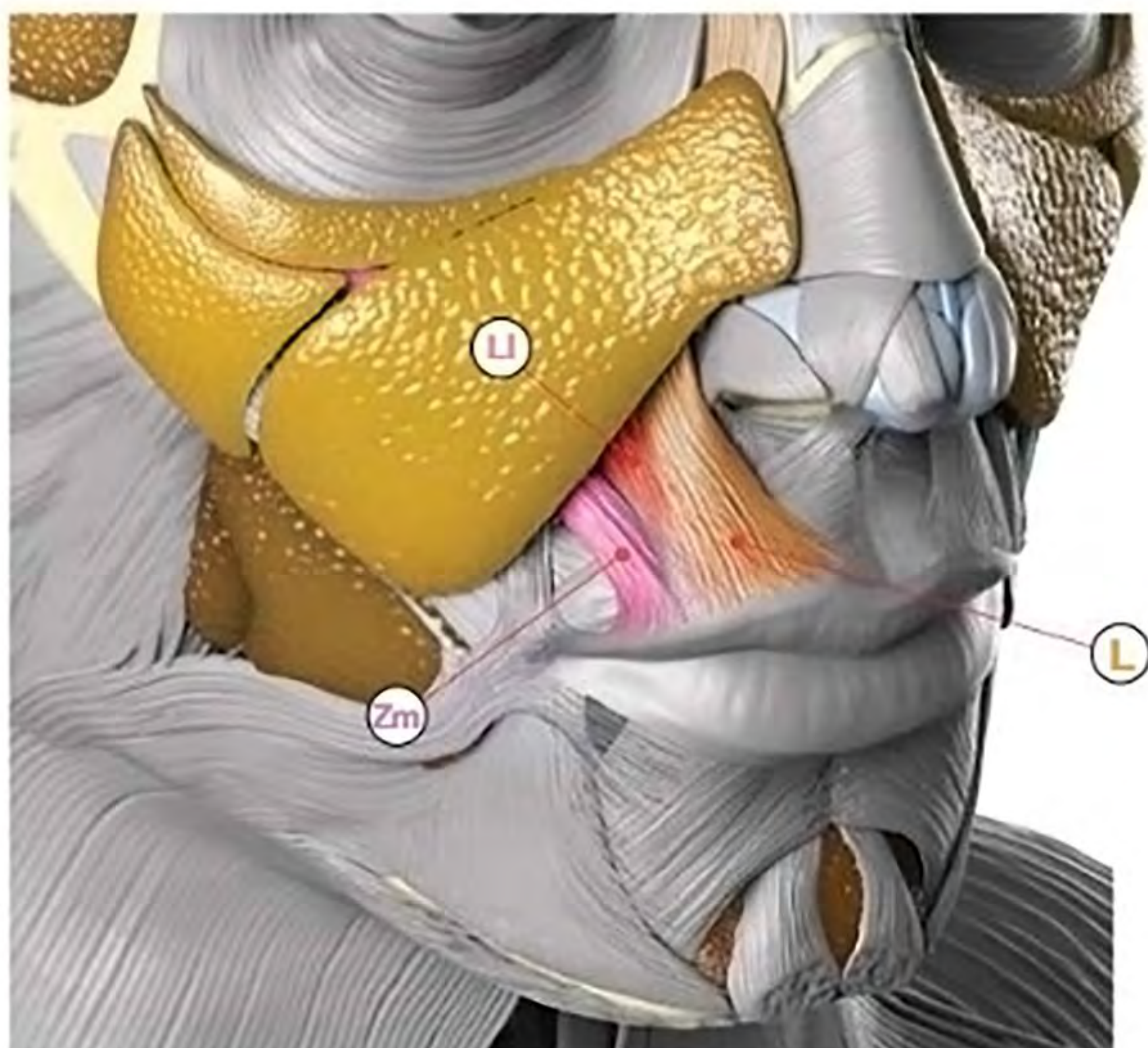

LEVATOR LABII SUPERIORIS (LI) MUST NOT BE CONFUSED WITH ANOTHER MUSCLE, **LEVATOR LABII SUPERIORIS ALAEQUE NASI L.L.S.A.N. (L)**.

LEVATOR LABII SUPERIORIS (LI) IS A WIDE FLAT MUSCLE THAT ORIGINATES FROM THE **INFERIOR ORBITAL MARGIN (1)**, THEN PASSES INFERIORLY AND ITS FIBERS CONVERGE INTO THE MUSCULAR SUBSTANCE OF THE MID-LATERAL PORTION OF THE UPPER LIP BETWEEN THE LATERAL SLIP OF **L.L.S.A.N. (L)** AND **ZYGOMATICUS MINOR (Zm)**.

LEVATOR LABII SUPERIORIS (LI) INSERTS INTO THE MID-LATERAL PORTION OF THE SKIN OF THE UPPER LIP.

LEVATOR LABII SUPERIORIS (LI) ELEVATES AND EVERTS THE UPPER LIP.

MUSCLES OF THE ORAL GROUP

ACTION UNITS **10** (Upper Lip Raiser): **LEVATOR LABII SUPERIORIS**



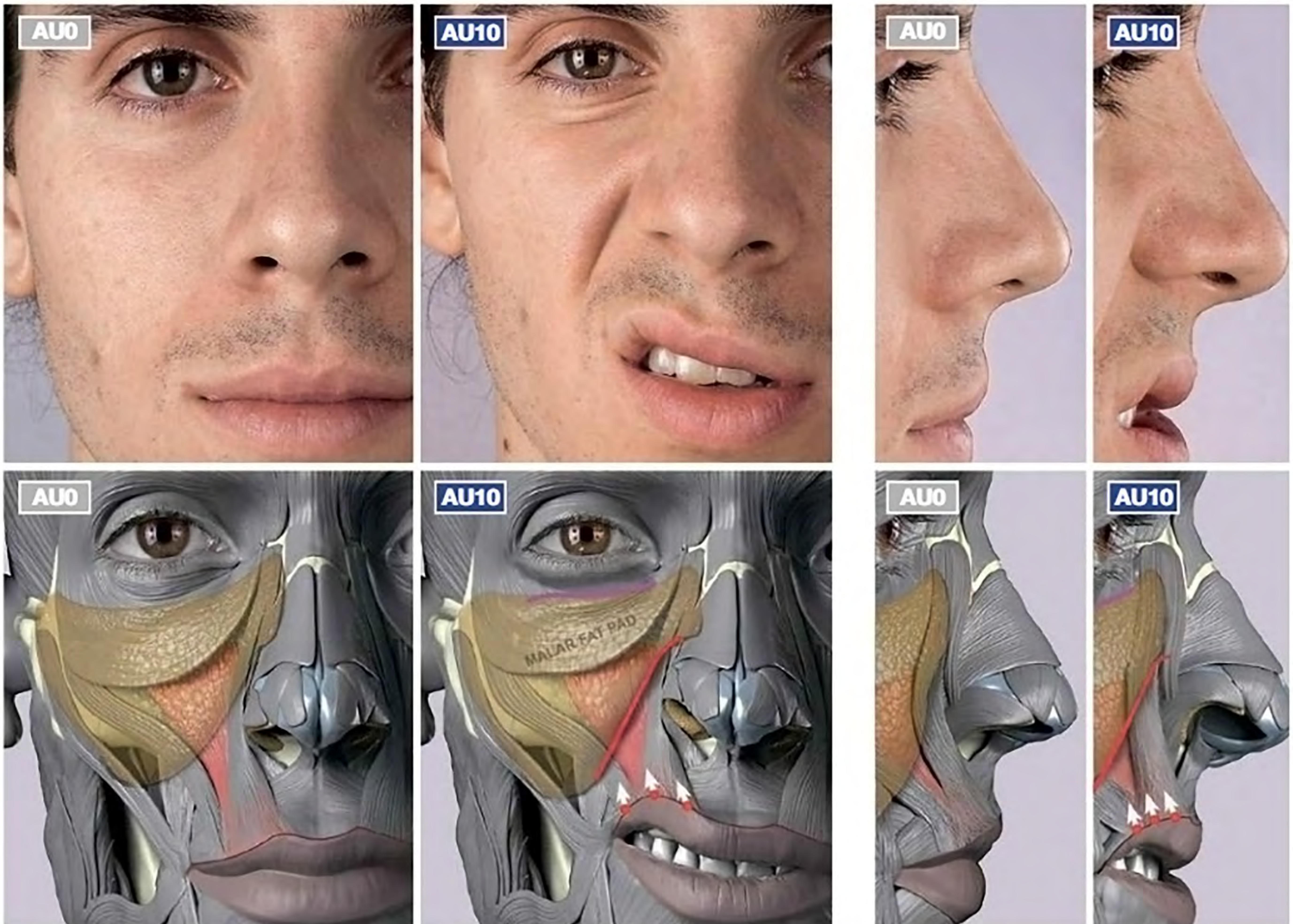

MAIN DIFFERENCE BETWEEN **AU10** AND **AU9** IS THE APPEARANCE OF WRINKLES IN **AU9** CALLED "**BUNNY LINES**"

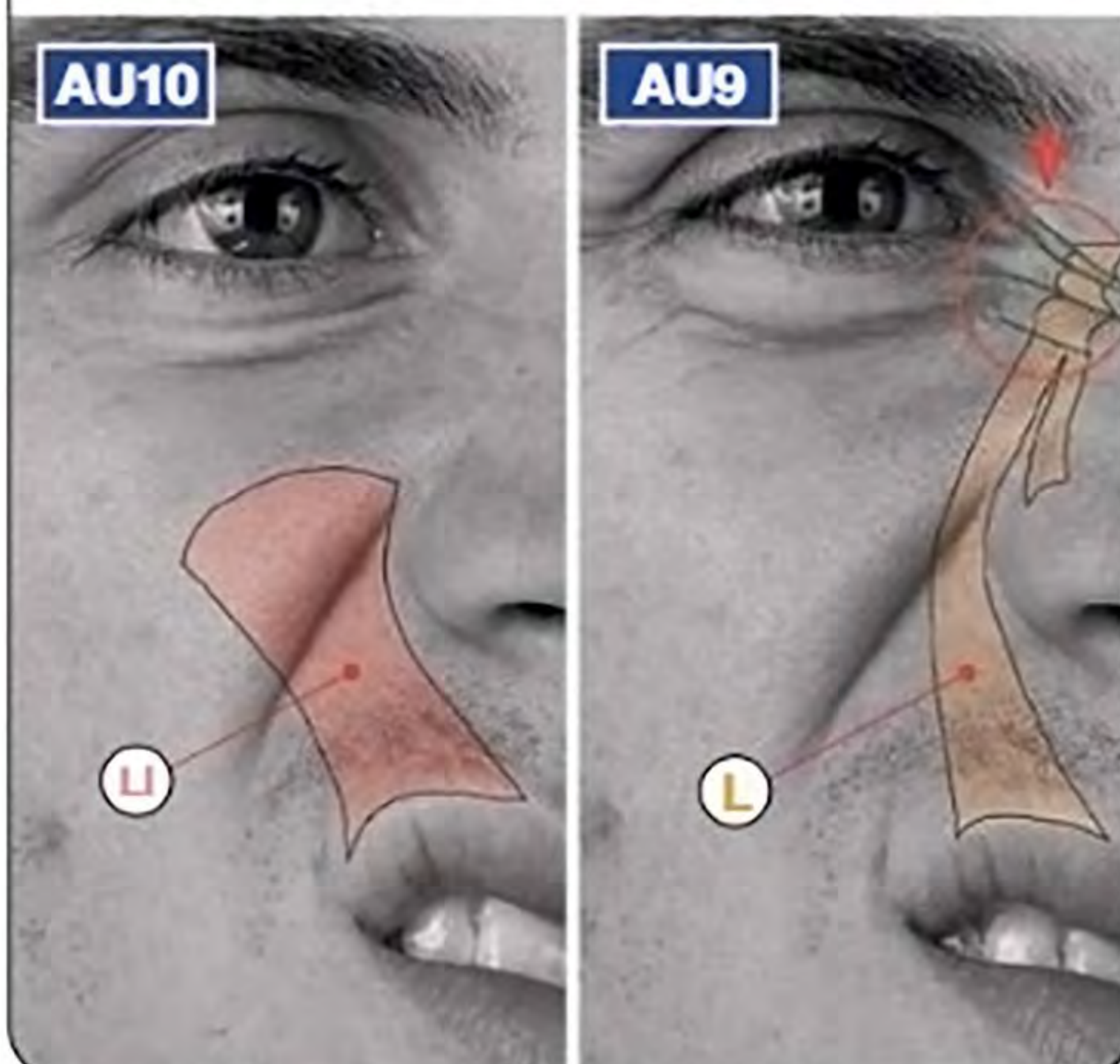

APPEARANCE CHANGES DUE TO **AU10**:

- a** – RAISES THE UPPER LIP. CENTER OF THE UPPER LIP IS DRAWN STRAIGHT UP, THE OUTER PORTIONS OF UPPER LIP ARE DRAWN UP, BUT NOT AS HIGH AS THE CENTER
- b** – CAUSES AN ANGULAR BEND IN THE SHAPE OF THE UPPER LIP
- c** – PUSHES THE **MALAR FAT PAD** UP, AND MAY CAUSE THE **INFRAORBITAL FURROW** TO WRINKLE, OR DEEPEN IF ALREADY EVIDENT IN THE NEUTRAL POSITION
- d** – DEEPENS THE **NASOLABIAL FURROW** AND RAISES THE UPPER PART OF IT
- e** – WIDENS AND RAISES THE NOSTRIL WINGS
- f** – WHEN THE ACTION IS STRONG, THE LIPS PART

MUSCLES OF THE ORAL GROUP

RISORIIUS



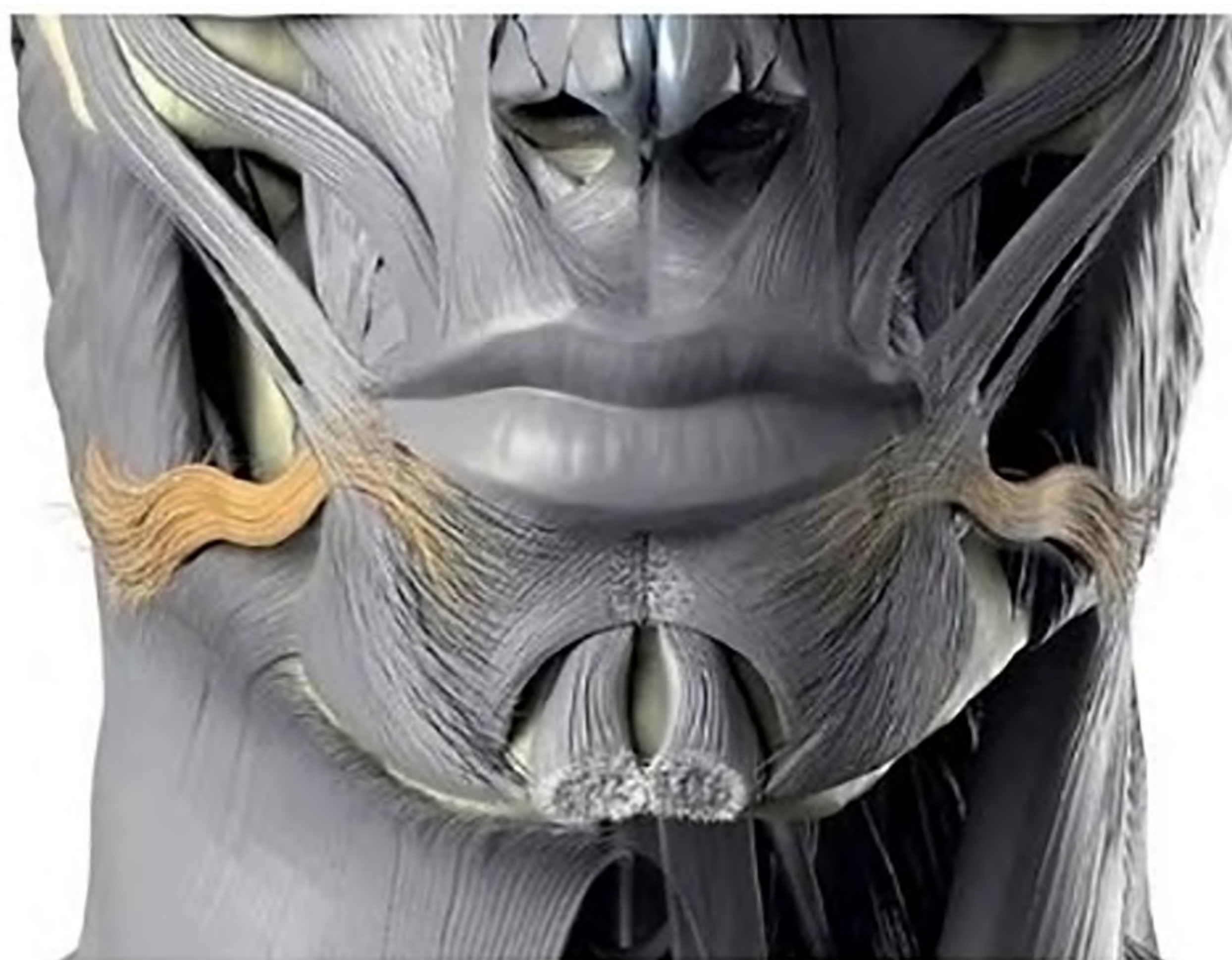

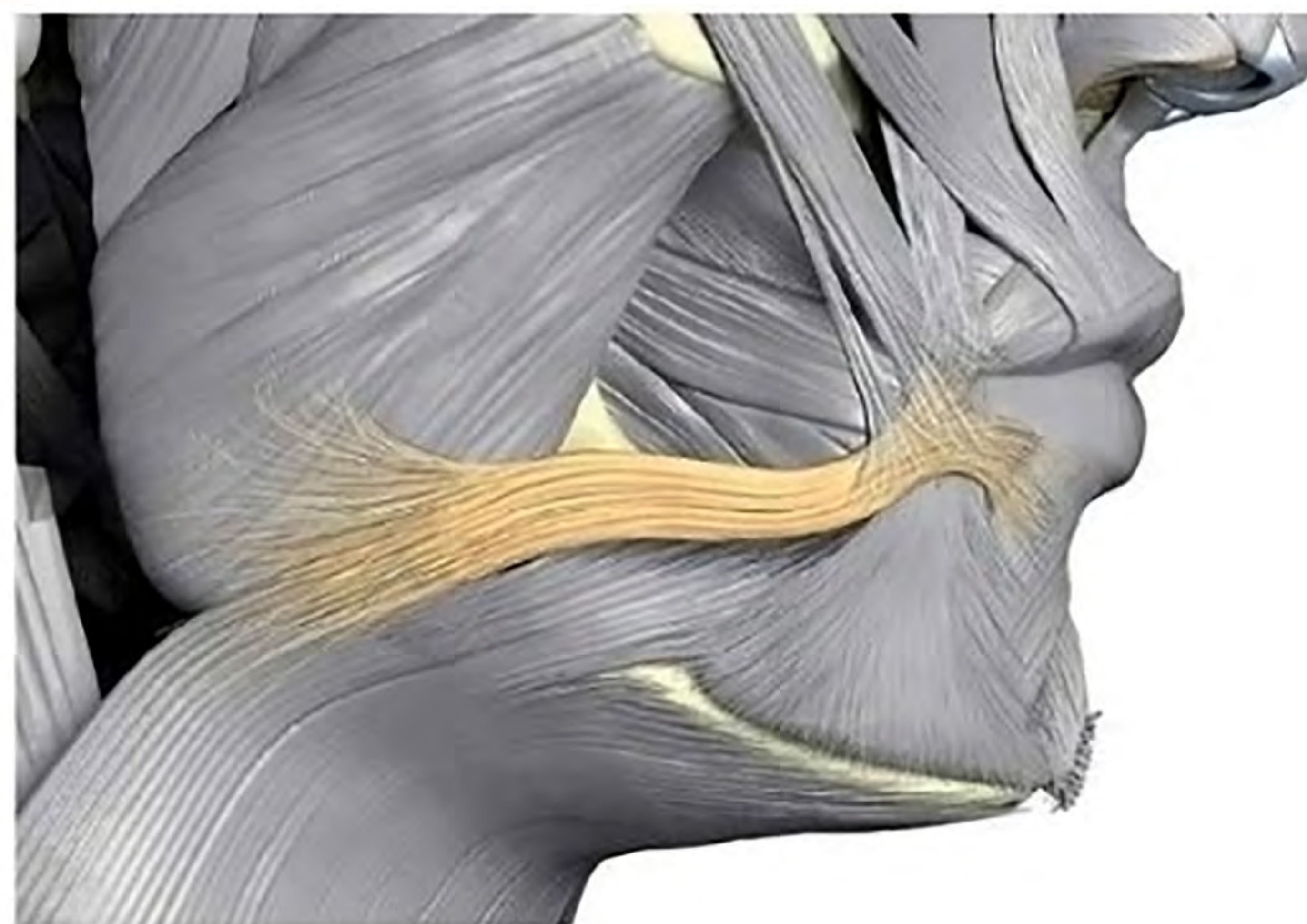

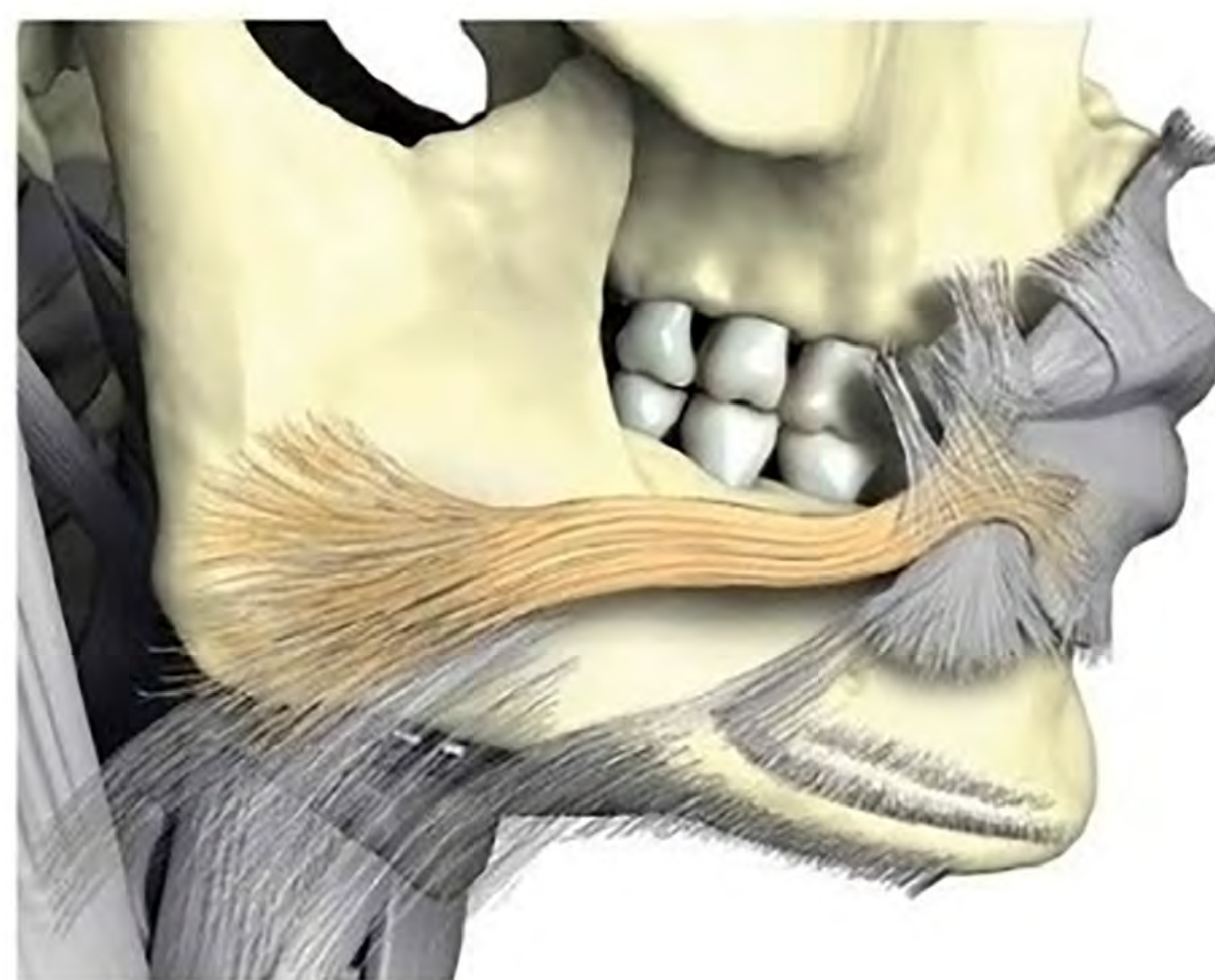

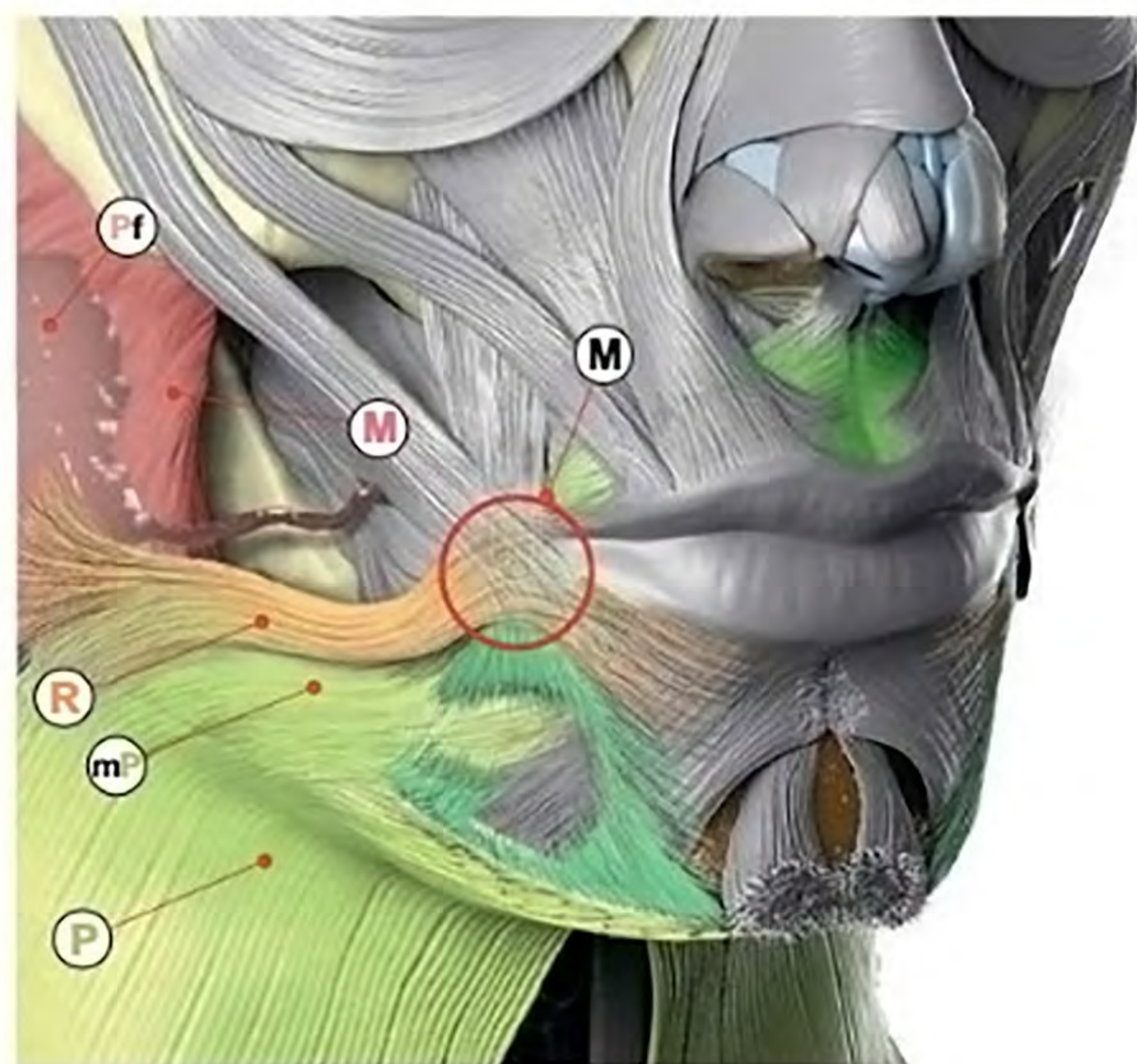

COMPRESSION OF THE CHEEK AGAINST THE GUMS PREVENTS CHEWED FOOD FROM BECOMING LODGED THERE. THE BUCCINATOR (B) ALSO AIDS IN THE ACT OF BLOWING AND WHISTLING, AS DOES THE **MASSETER (M)**, THE **FASCIA ENCLOSED MODIOLAR PORTION (mP)** OF THE **PLATYSMA (P)**, AND EVEN THE **FASCIA OVER THE MASTOID PROCESS**.

RISORIIUS (R) INSERTS INTO THE **MUSCULAR MODIOLUS (M)** AT THE ANGLE OF THE MOUTH.

RISORIIUS (R) PULLS THE MODIOLUS, THEREFORE THE ANGLE OF THE MOUTH, BACKWARD AND OUTWARD. THIS IS A VERY WEAK ACTION AND PROBABLY USED FOR CREATING SUBTLE MOVEMENTS DURING SPEECH. STRONG RETRACTION OF THE ANGLE OF THE MOUTH IS MORE PRODUCED BY THE **MODIOLAR PORTION (mP)** OF THE **PLATYSMA (P)**.

MUSCLES OF THE ORAL GROUP

ACTION UNITS 20 (Lip Stretcher): **RISORIUS**, **PLATYSMA**



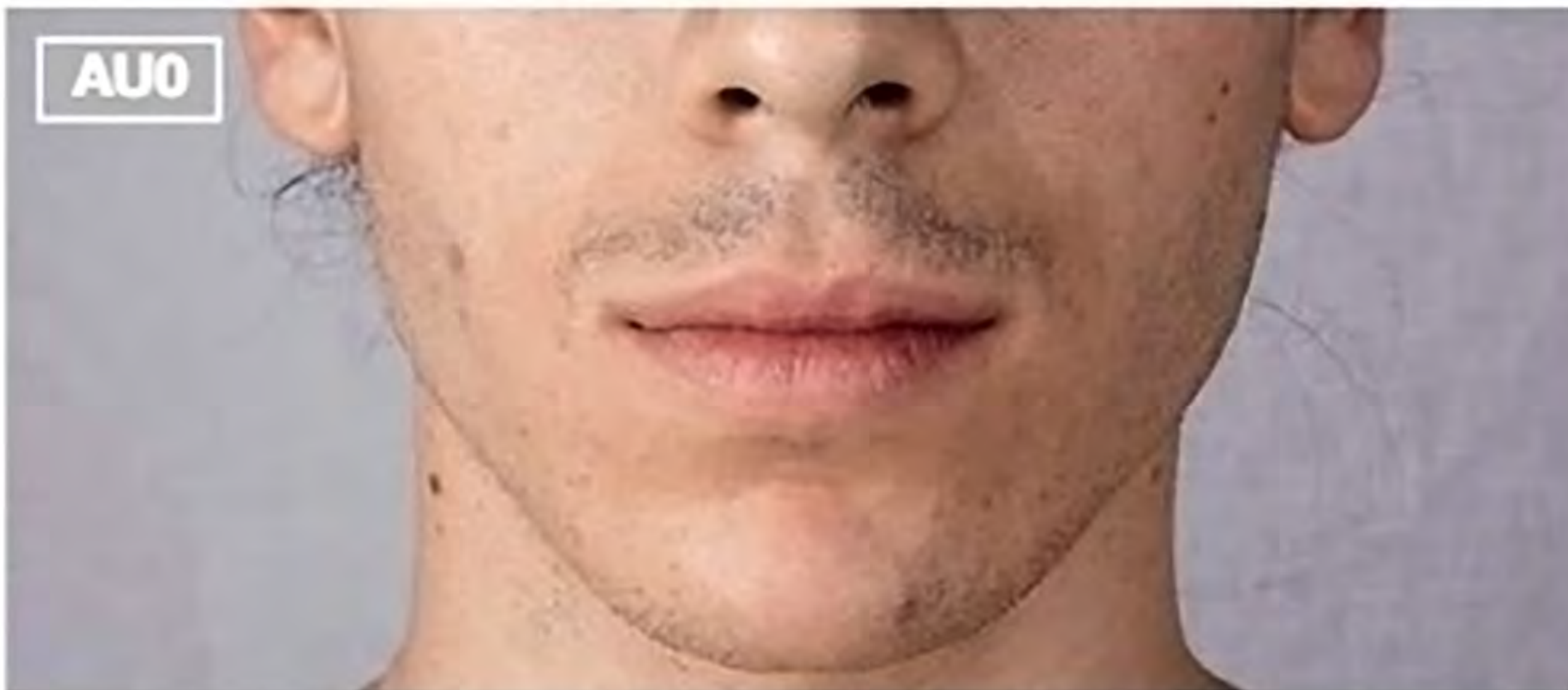

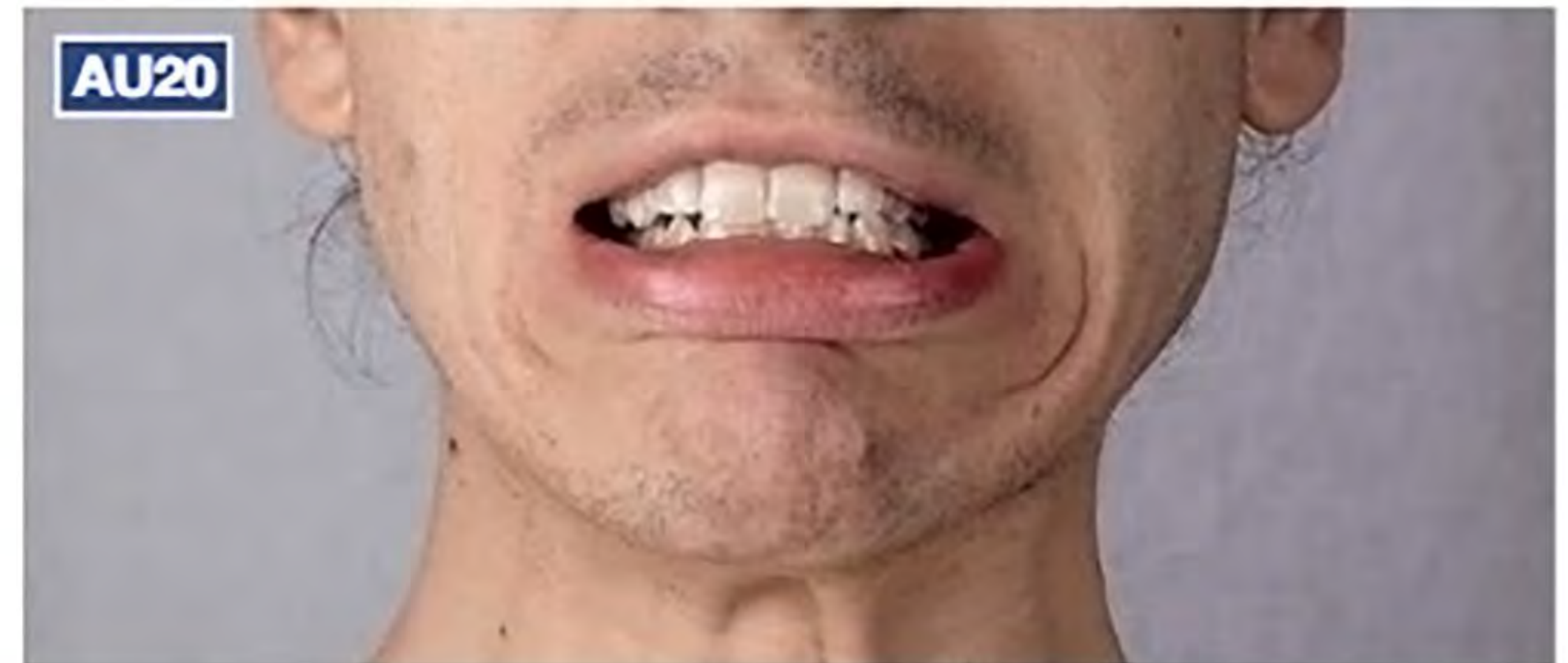

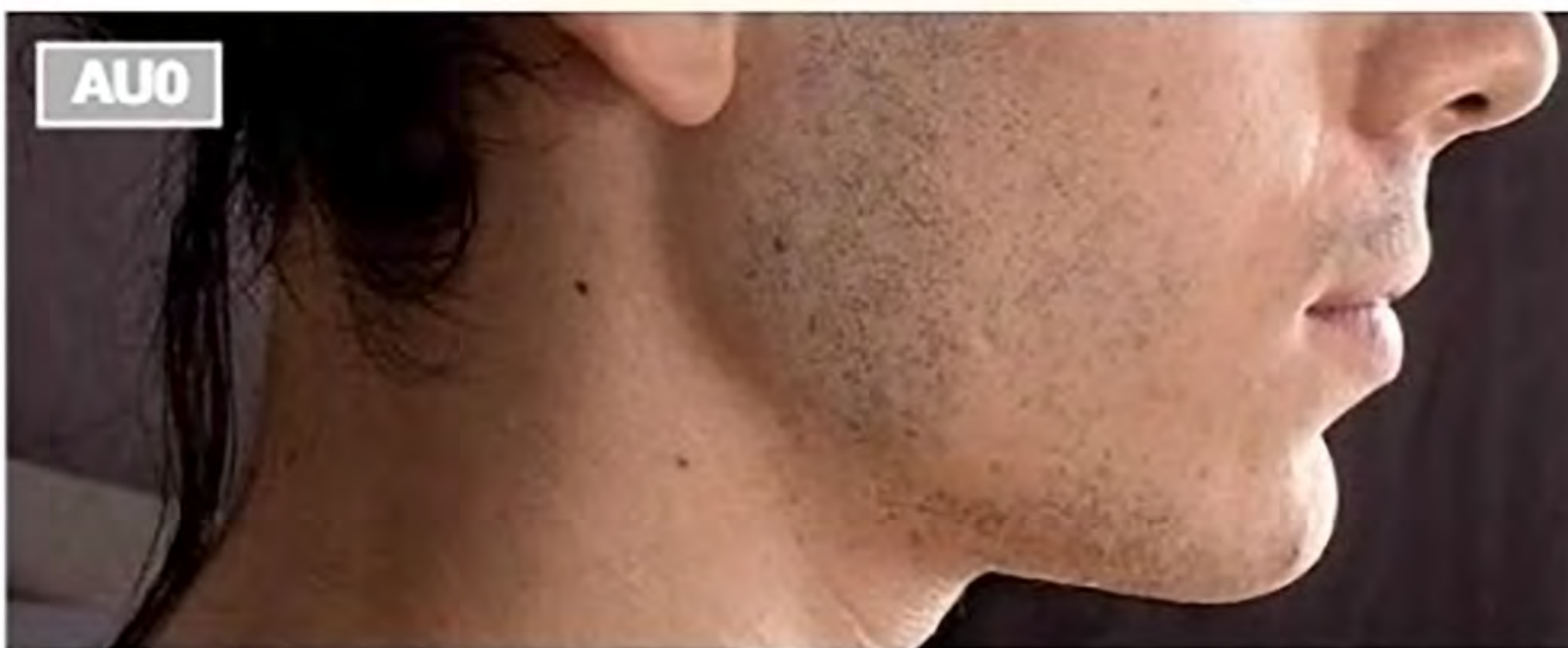

i APPEARANCE CHANGES DUE TO AU20:

- a** – PULLS THE LIPS BACK AND laterally, THE LIP CORNERS MAY BE RAISED OR LOWERED, BUT THE MAIN MOMENT IS HORIZONTAL
- b** – ELONGATES THE MOUTH
- c** – THE LIPS BECOME FLATTENED AND STRETCHED BY THE LATERAL PULL
- d** – PULLS THE SKIN BEYOND THE LIP CORNERS laterally

- e** – WRINKLES MAY APPEAR AT THE LIP CORNERS OR BEYOND THE LIP CORNERS
- f** – PULLS THE LOWER PORTION OF THE **NASOLABIAL FURROW (Nf)**
- g** – STRETCHES THE SKIN OVER THE CHIN BOSS laterally. MAY CAUSE THE CHIN TO APPEAR FLATTENED AND/OR WRINKLED
- h** – CAN STRETCH NOSTRIL WINGS laterally TO ELONGATE THE NOSTRIL OPENINGS



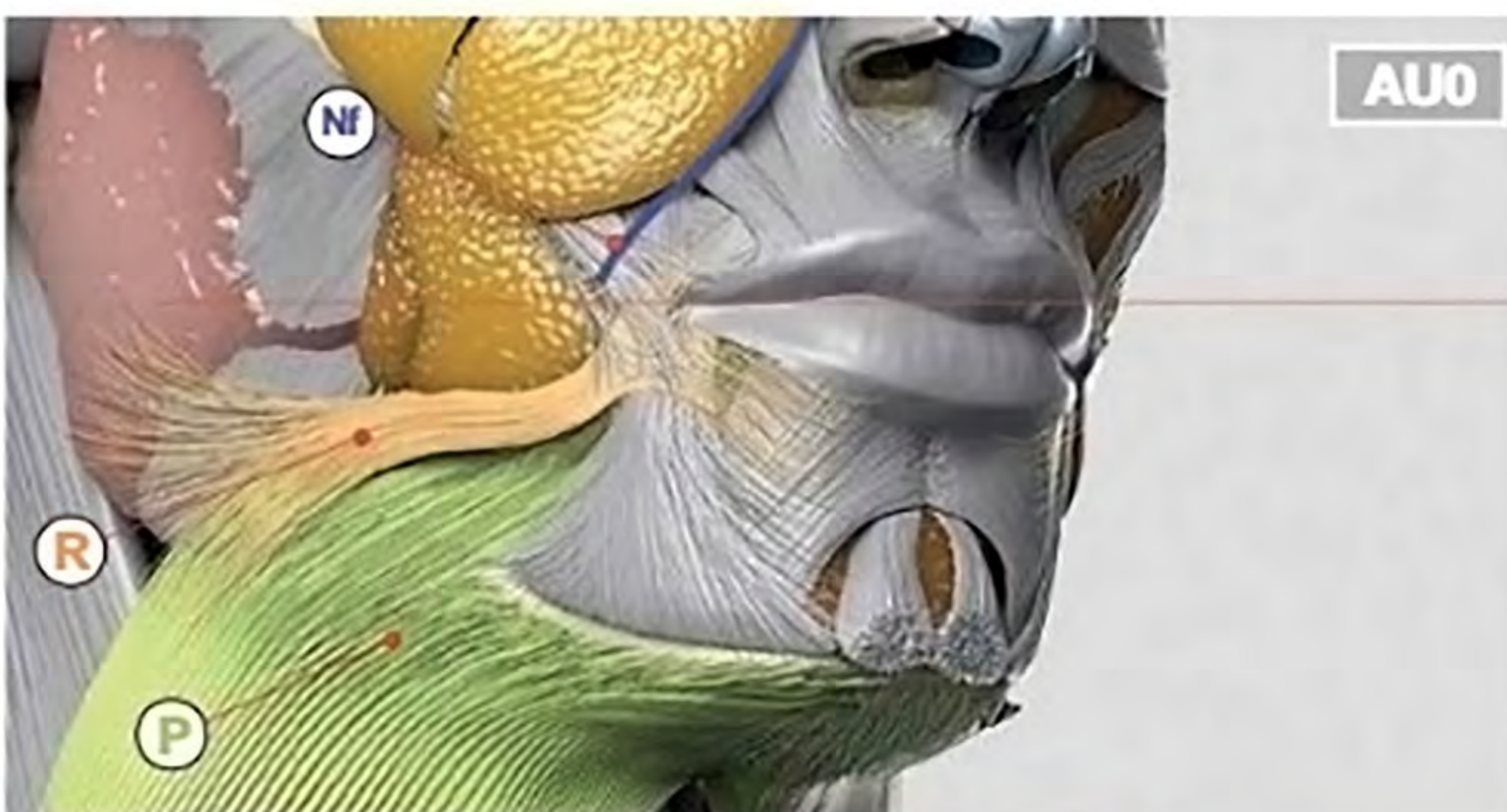

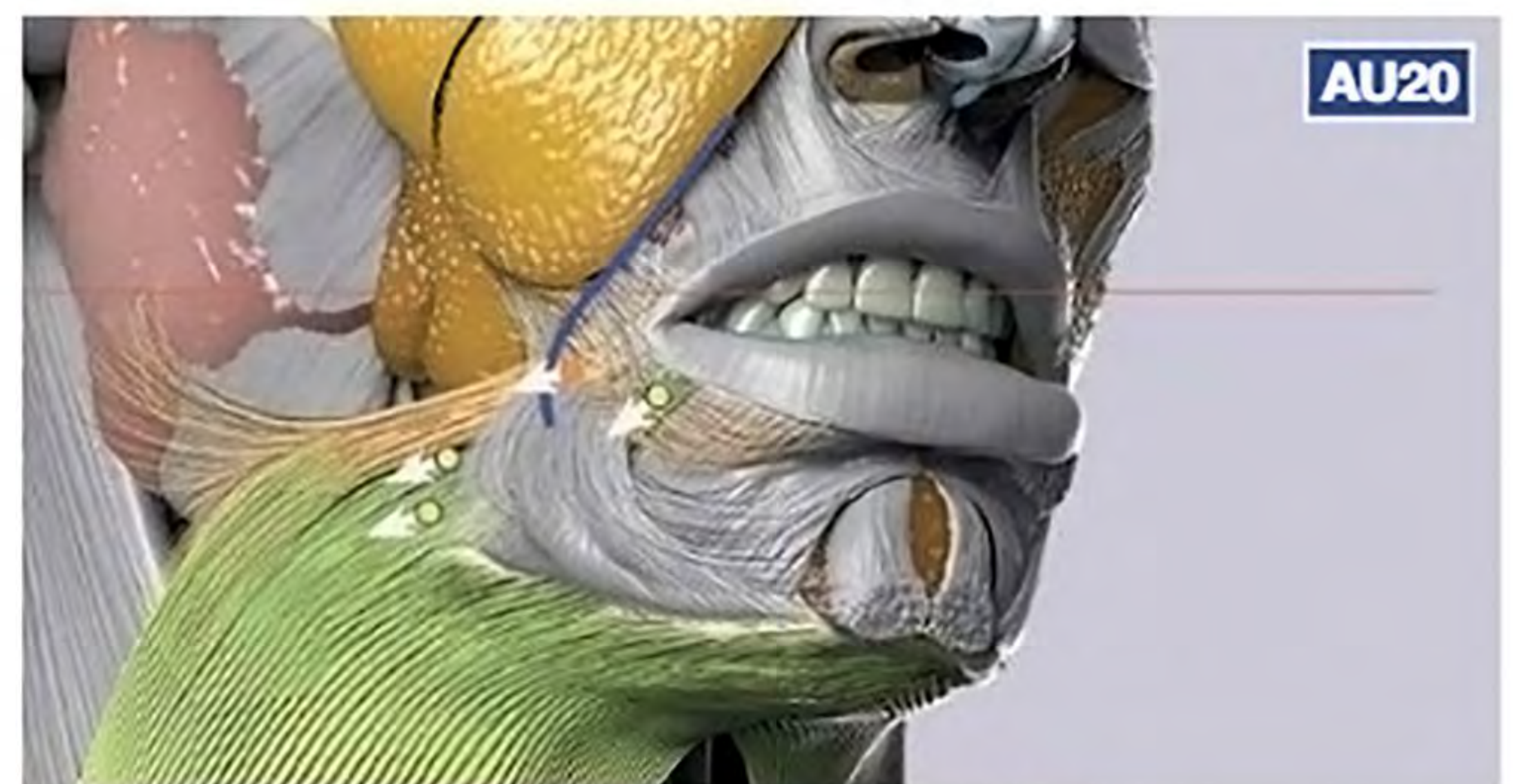

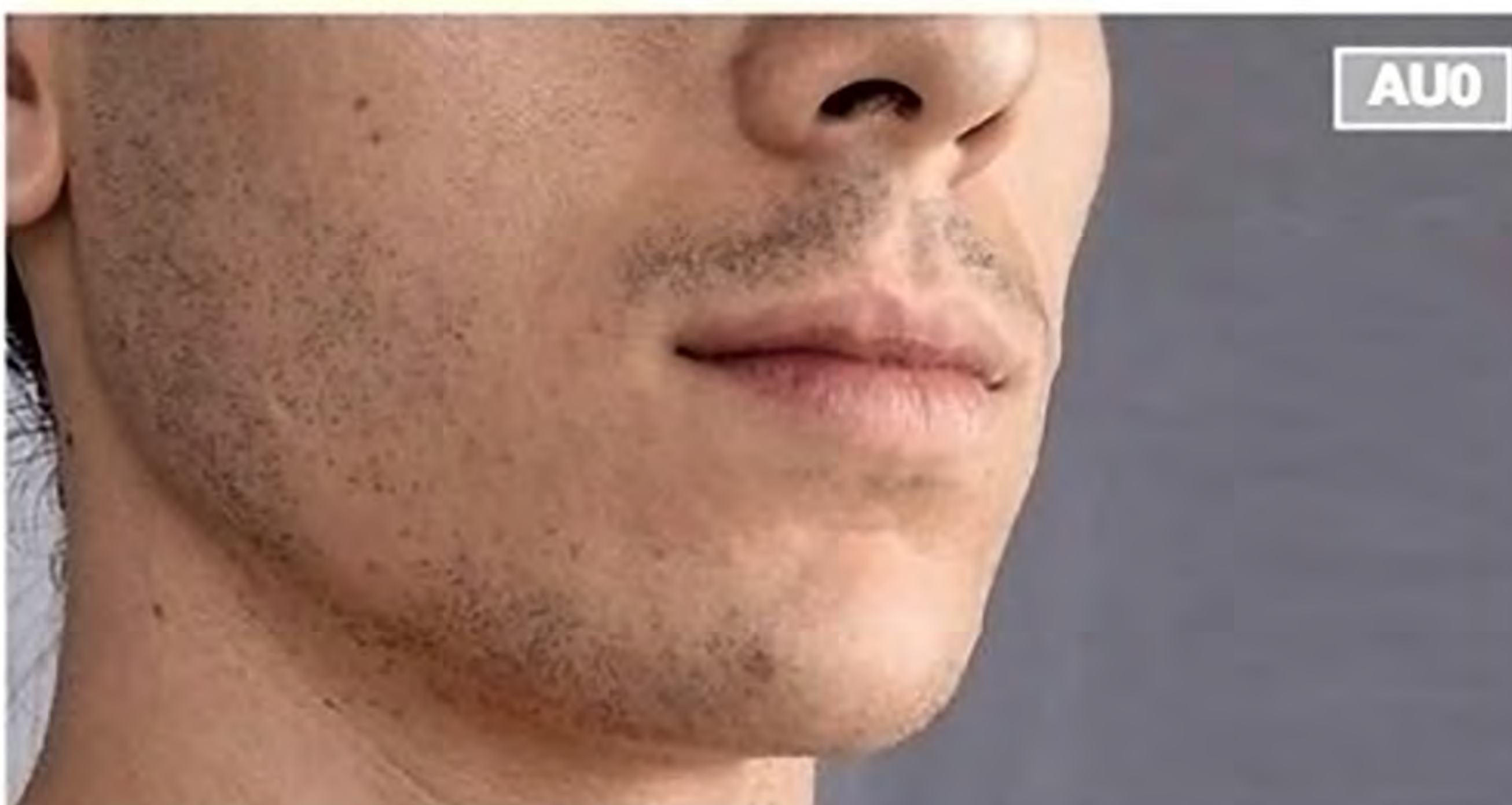

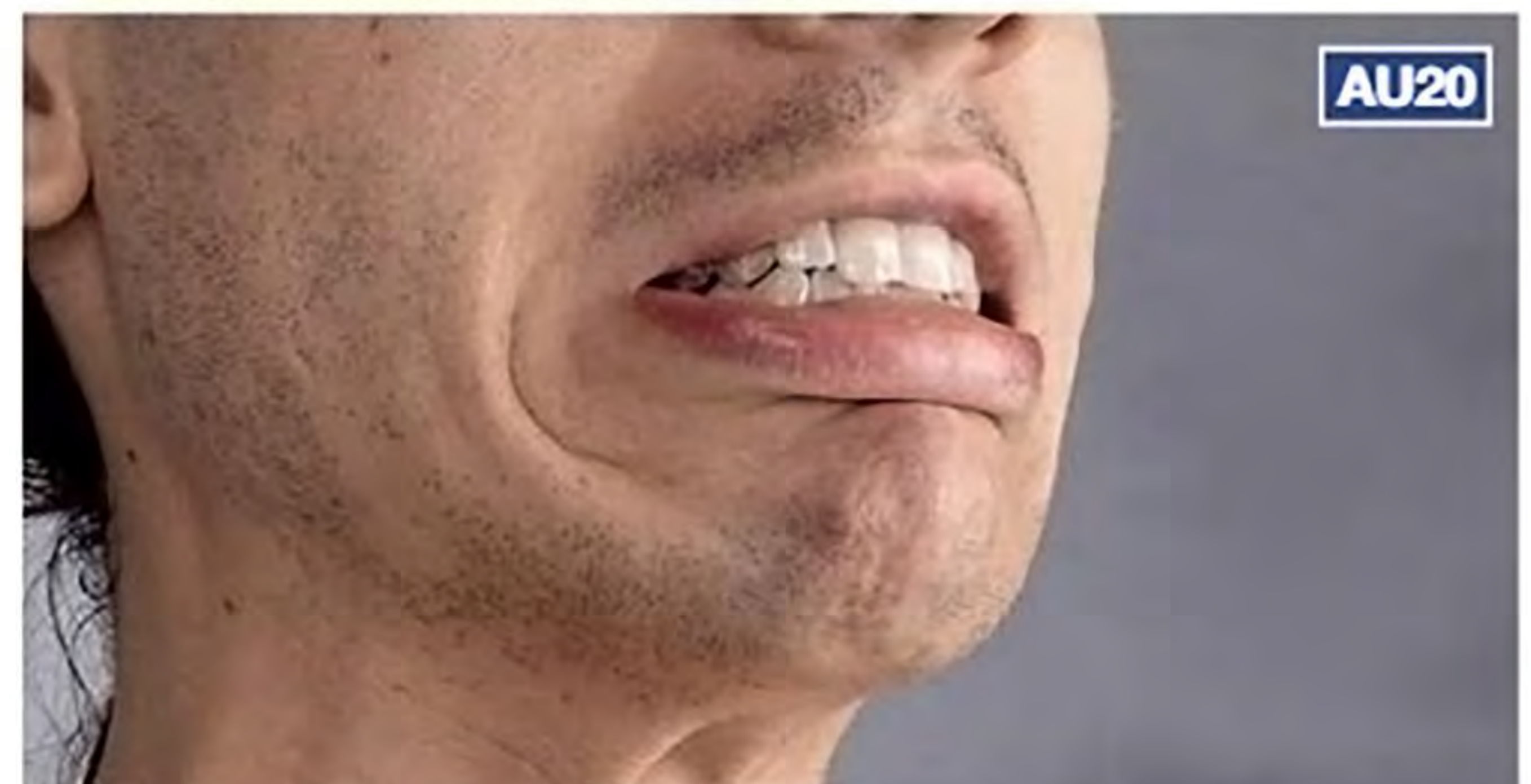

MUSCLES OF THE NECK

PLATYSMA



THE **PLATYSMA (P)** IS A THIN, SUPERFICIAL MUSCLE ON EACH SIDE OF THE NECK ARISING FROM THE UPPER PART OF THE SHOULDERS, PARTLY COVERING THE **PECTORALIS MAJOR (1)** AND THE **DELTOID (2)** MUSCLES AND INSERTS INTO THE MOUTH AND CHIN AREA. IN THE MOUTH AREA THE PLATYSMA DIVIDES INTO THE **MANDIBULAR (3)**, **LABIAL (4)** AND **MODIOLAR (nodular) (5)** PARTS. THE **MANDIBULAR PART (3)** ATTACHES TO THE LOWER BORDER OF THE MANDIBLE. POSTERIOR TO THIS ATTACHMENT, A SUBSTANTIAL FLATTENED BUNDLE SEPARATES AND PASSES SUPEROMEDIANALLY TO THE LATERAL BORDER OF **DEPRESSOR ANGULI ORIS (Da)**, WHERE A FEW FIBERS JOIN IT. THE REMAINDER CALLED THE **LABIAL PART (4)**, CONTINUES WITHIN THE TISSUE OF THE LATERAL HALF OF THE LOWER LIP, AS A DIRECT LABIAL TRACTOR. THE **LABIAL PART** OF THE TRACTOR FILLS UP THE SPACE BETWEEN THE **DEPRESSOR ANGULI ORIS (Da)** AND **DEPRESSOR LABII INFERIORIS (DI)** AND IS ON THE SAME PLANE AS THESE MUSCLES. THE **MODIOLAR PART (5)** OF THE **PLATYSMA** MUSCLE IS POSTEROLATERAL TO THE **DEPRESSOR ANGULI ORIS (Da)** AND PASSES SUPEROMEDIANALLY, DEEP TO THE **RISORIIUS (R)**.

THE **PLATYSMA** PULLS THE LOWER LIP AND CORNER OF THE MOUTH SIDWAYS AND DOWNWARDS. WHEN ALL THE MUSCLE FIBERS OF THE PLATYSMA WORK TO THEIR MAXIMUM, THIS MUSCLE EFFECTIVELY INCREASES THE DIAMETER OF THE NECK AS MIGHT BE SEEN DURING INTENSE BREATHING OF AN ATHLETE SPRINTING.



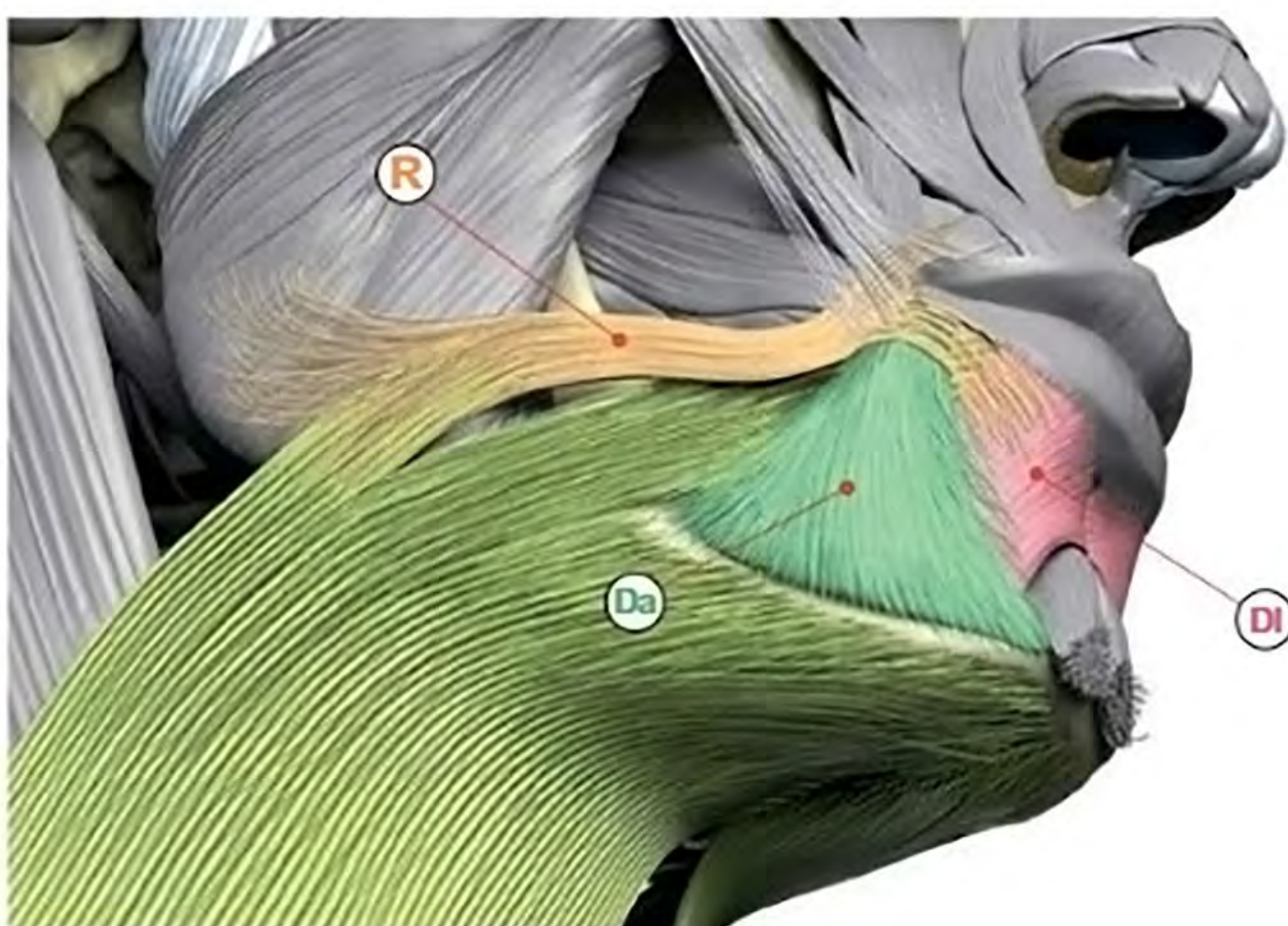

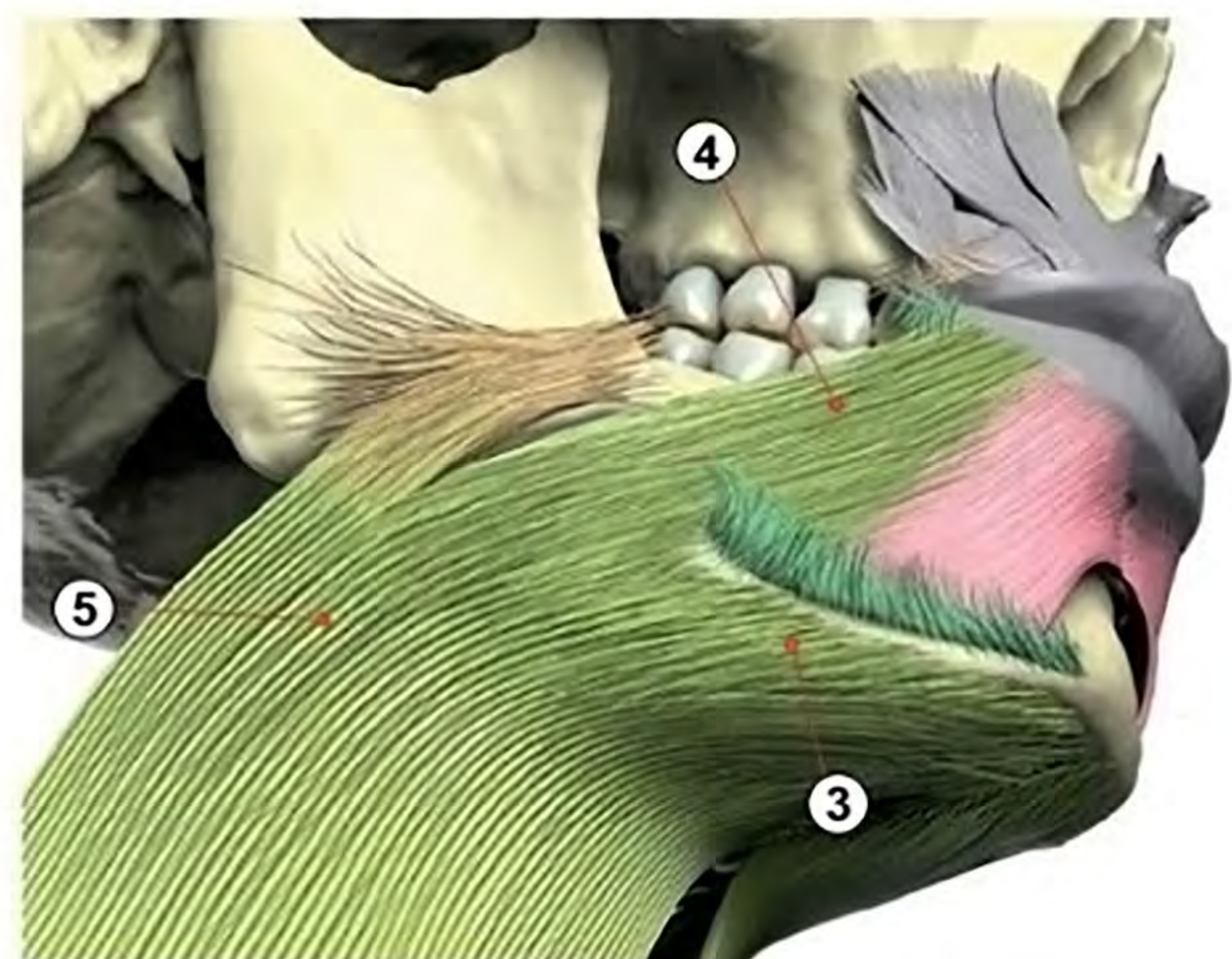

MUSCLES OF THE NECK

ACTION UNITS **20** (Lip Stretcher), **25** (Lips Part): **RISORIUUS**, **PLATYSMA**



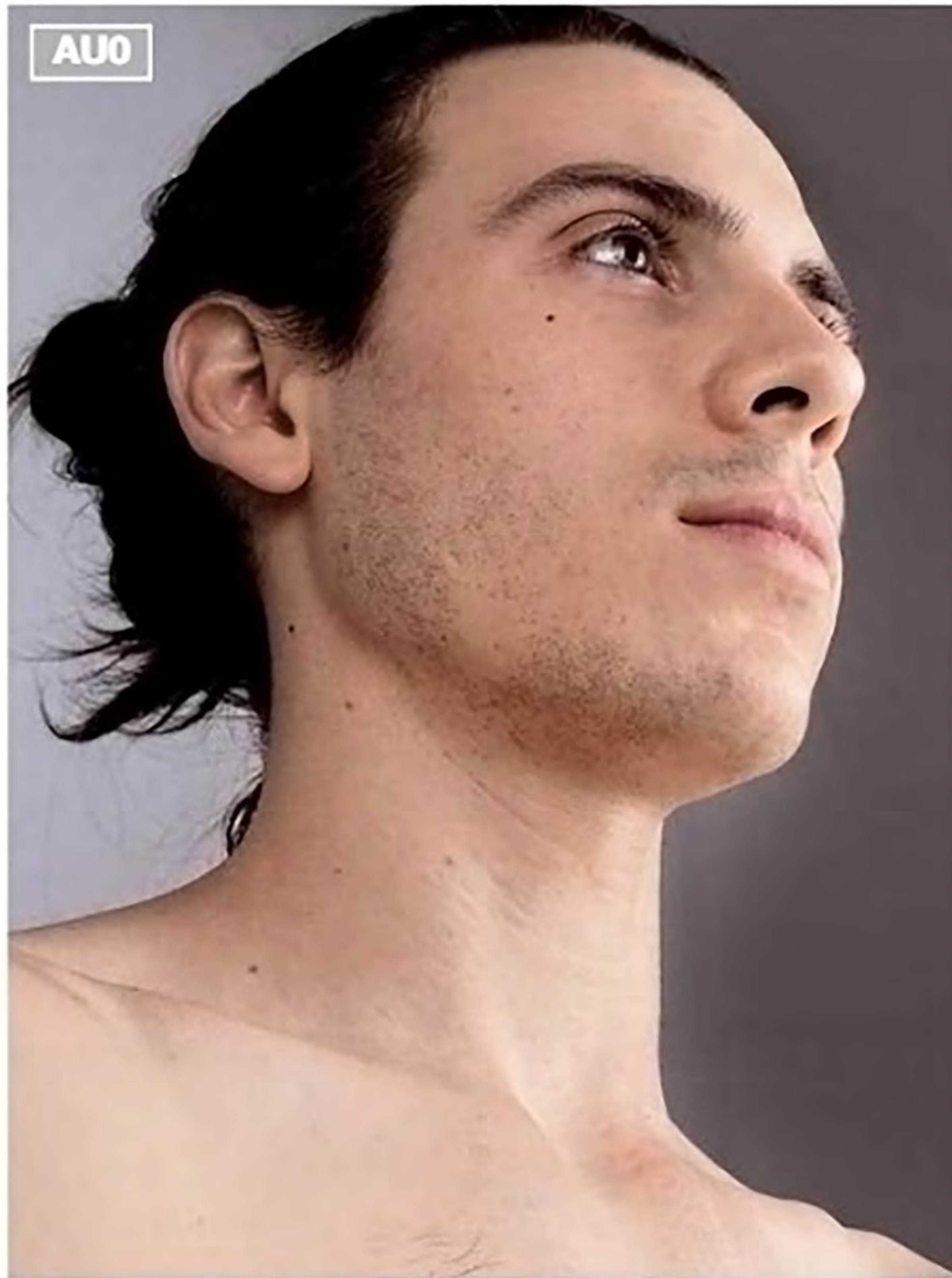

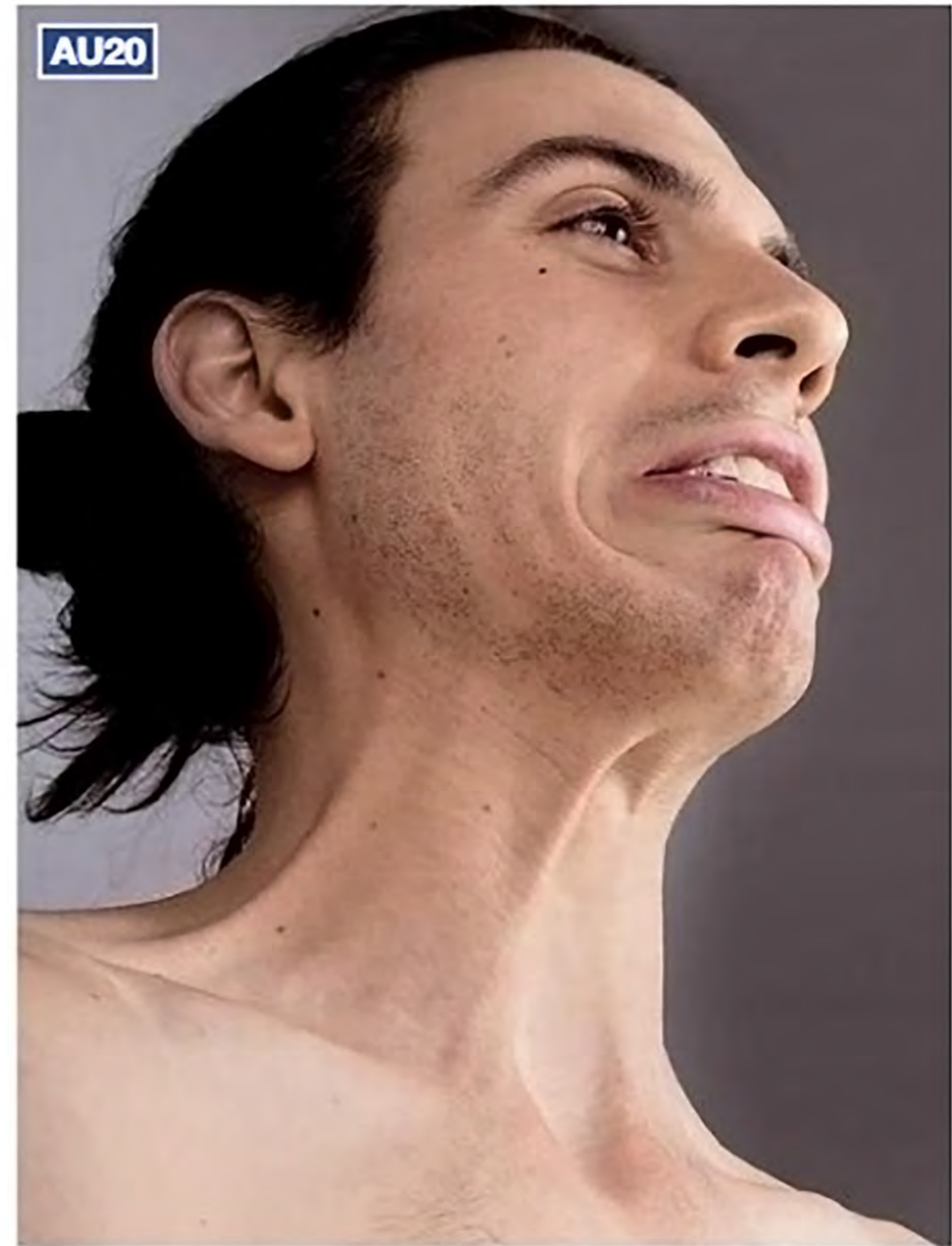

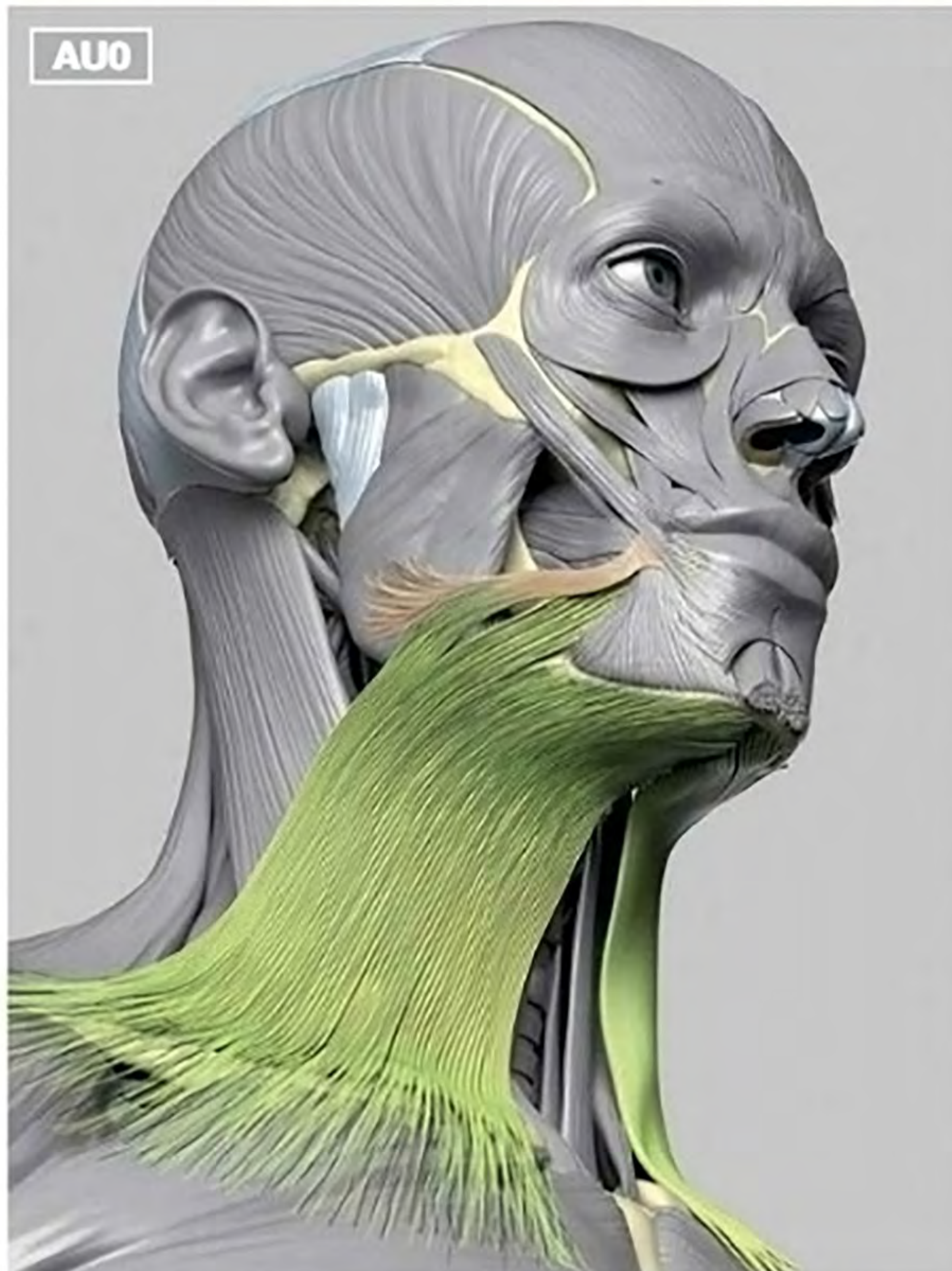

PRIMARY MUSCLES OF MASTICATION

MASSETER, TEMPORALIS, MEDIAL PTERYGOID, LATERAL PTERYGOID



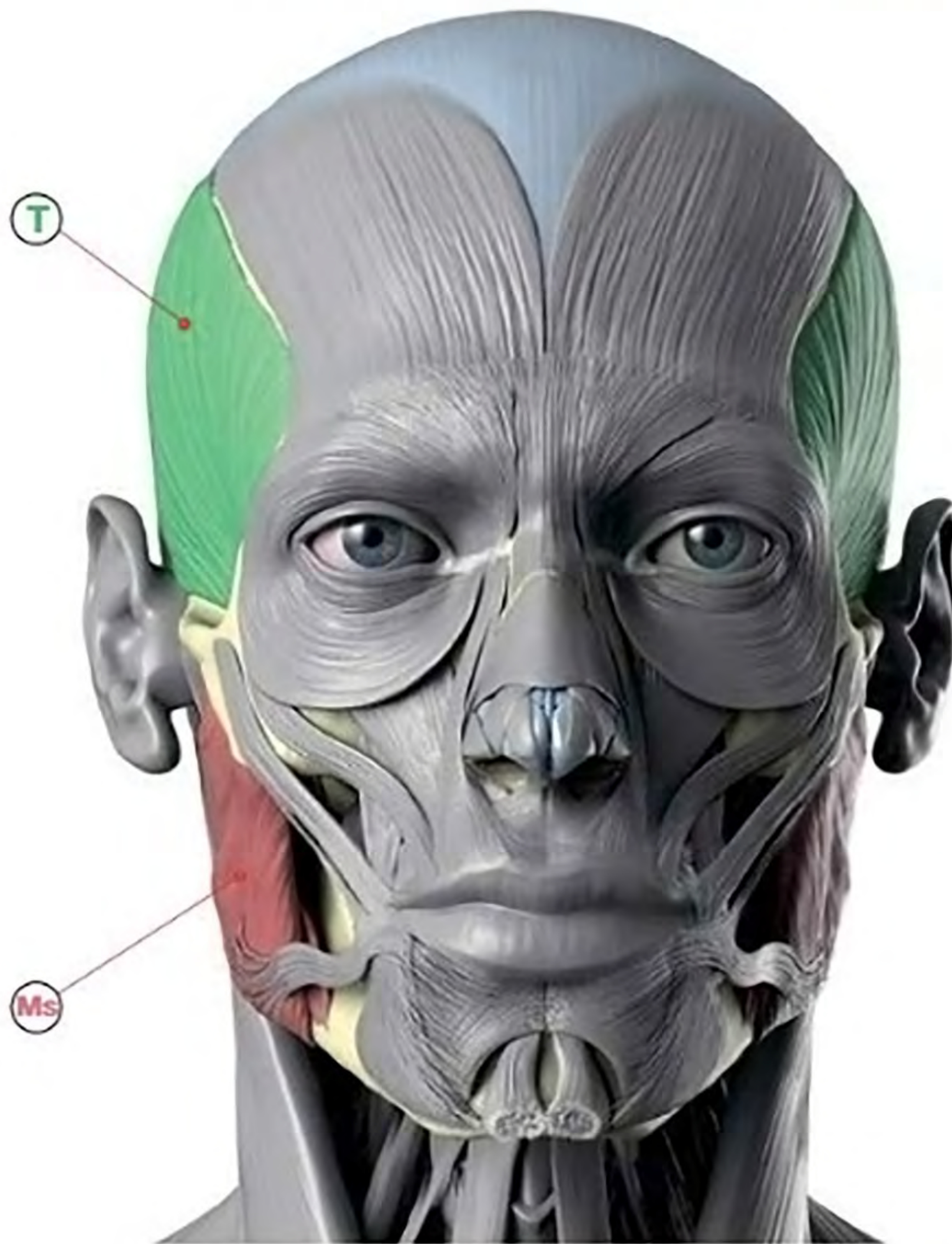

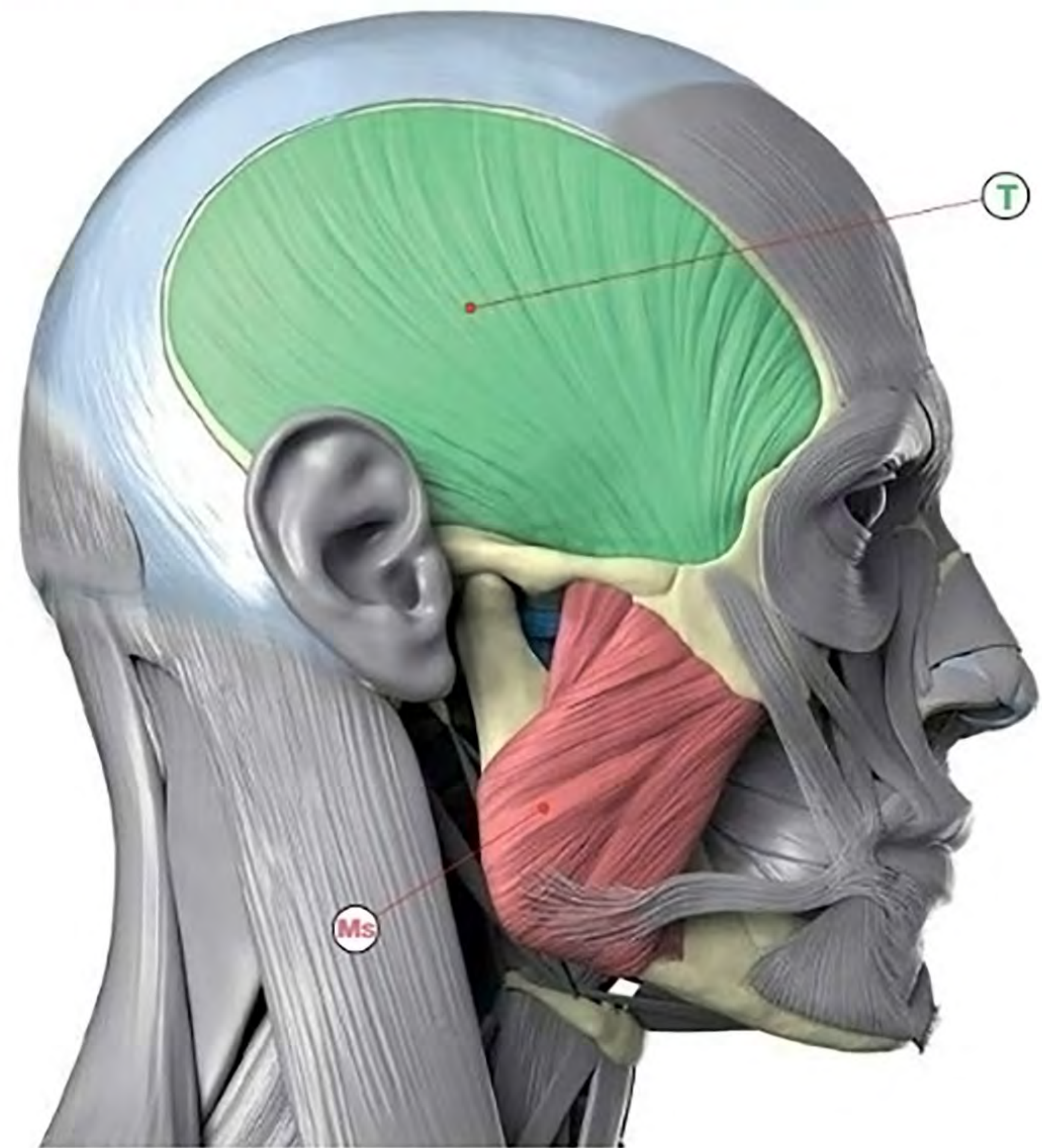

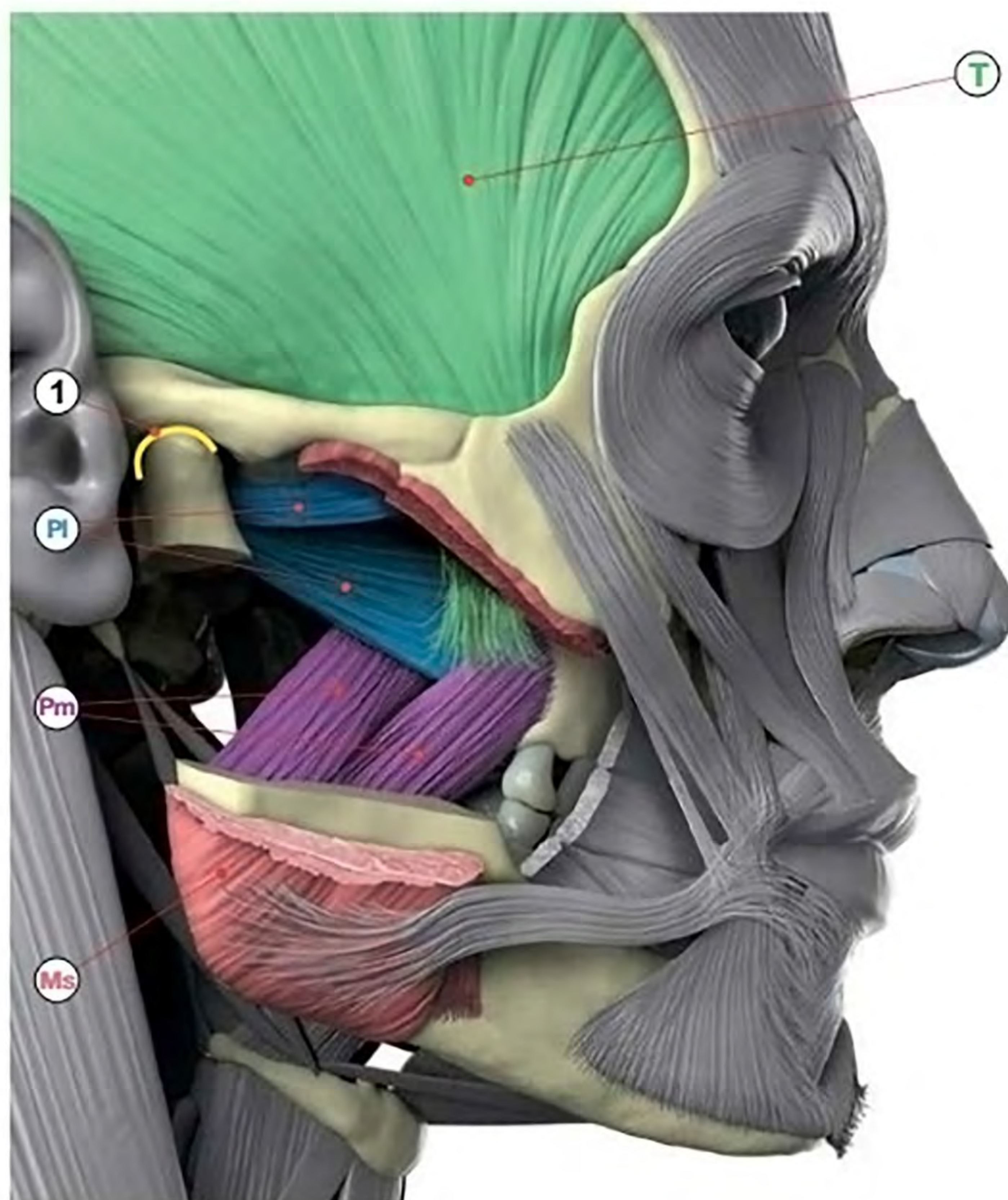

MASTICATION IS THE PROCESS OF CHEWING, TEATING, AND GRINDING FOOD WITH TEETH. THIS PROCESS INVOLVES THE MUSCLES OF MASTICATION, THE TEETH, THE TONGUE, AND A PAIR OF **TEMPOROMANDIBULAR JOINTS (1)**.

DURING MASTICATION, THE 3 PAIRS OF THE **PRIMARY MUSCLES OF MASTICATION**, THE **MASSETER**, THE **TEMPORALIS**, AND THE **MEDIAL PTERYGOID**, ARE RESPONSIBLE FOR ADDUCTION OF THE JAW (closing the mouth) WHILE THE PRIMARY ACTION OF THE **LATERAL PTERYGOID** IS TO OPEN THE JAW.

- (T)** TEMPORALIS
- (Ms)** MASSETER
- (Pm)** MEDIAL PTERYGOID
- (Pl)** LATERAL PTERYGOID
- (1)** TEMPOROMANDIBULAR JOINT (TMJ)

PRIMARY MUSCLES OF MASTICATION

MASSETER, TEMPORALIS, MEDIAL PTERYGOID, LATERAL PTERYGOID
ORIGINS AND INSERTIONS



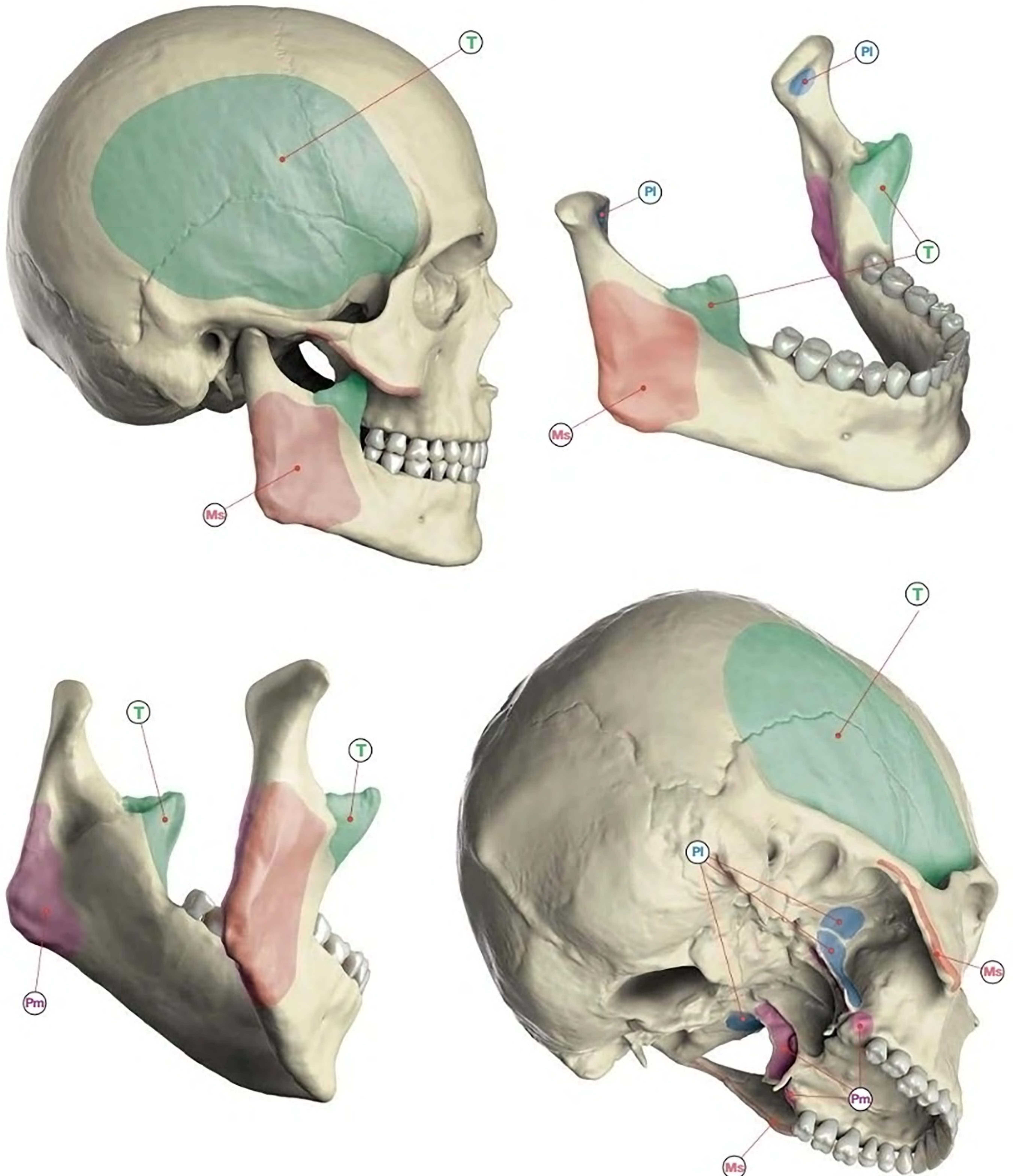

PRIMARY MUSCLES OF MASTICATION

TEMPORALIS



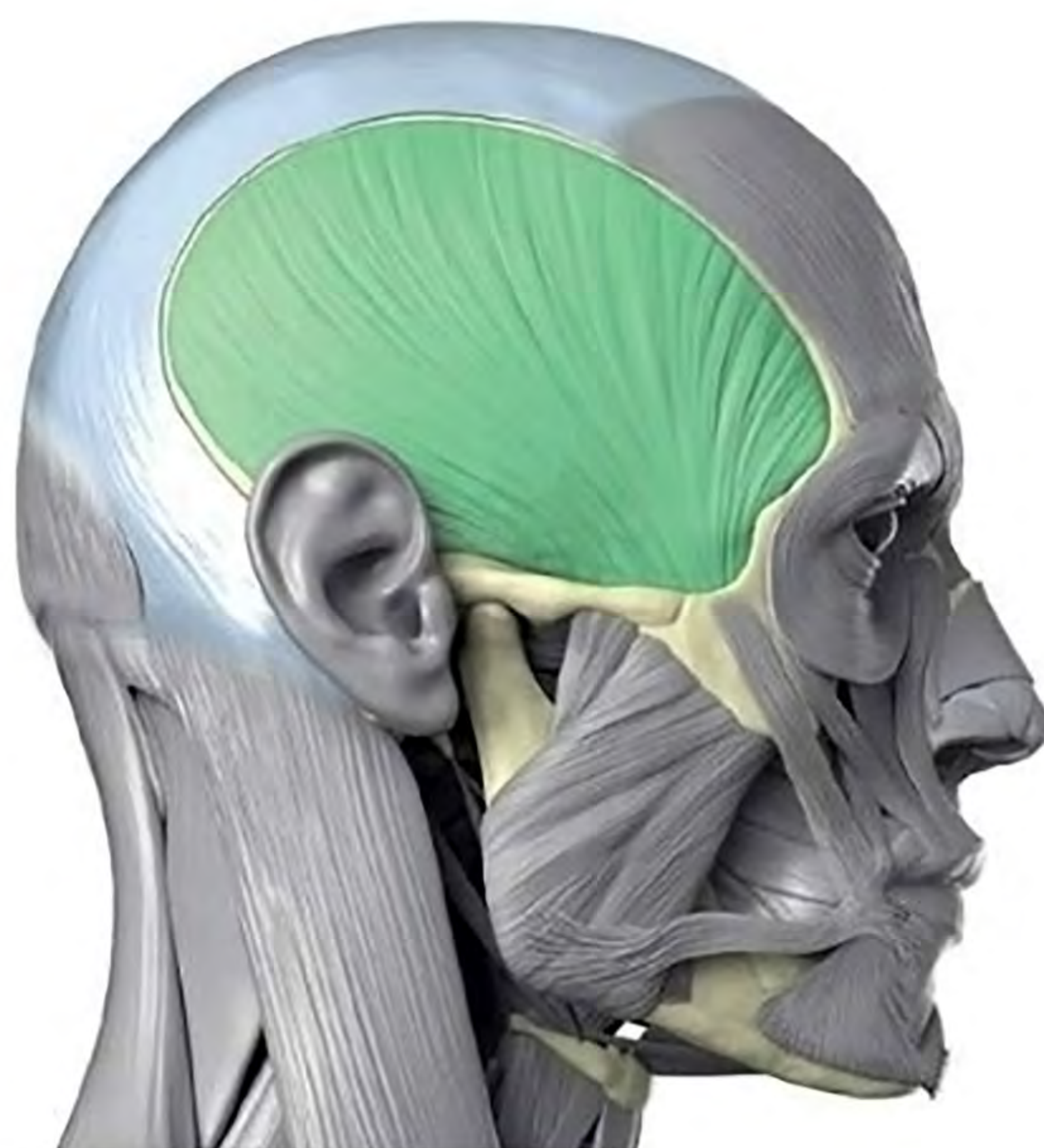

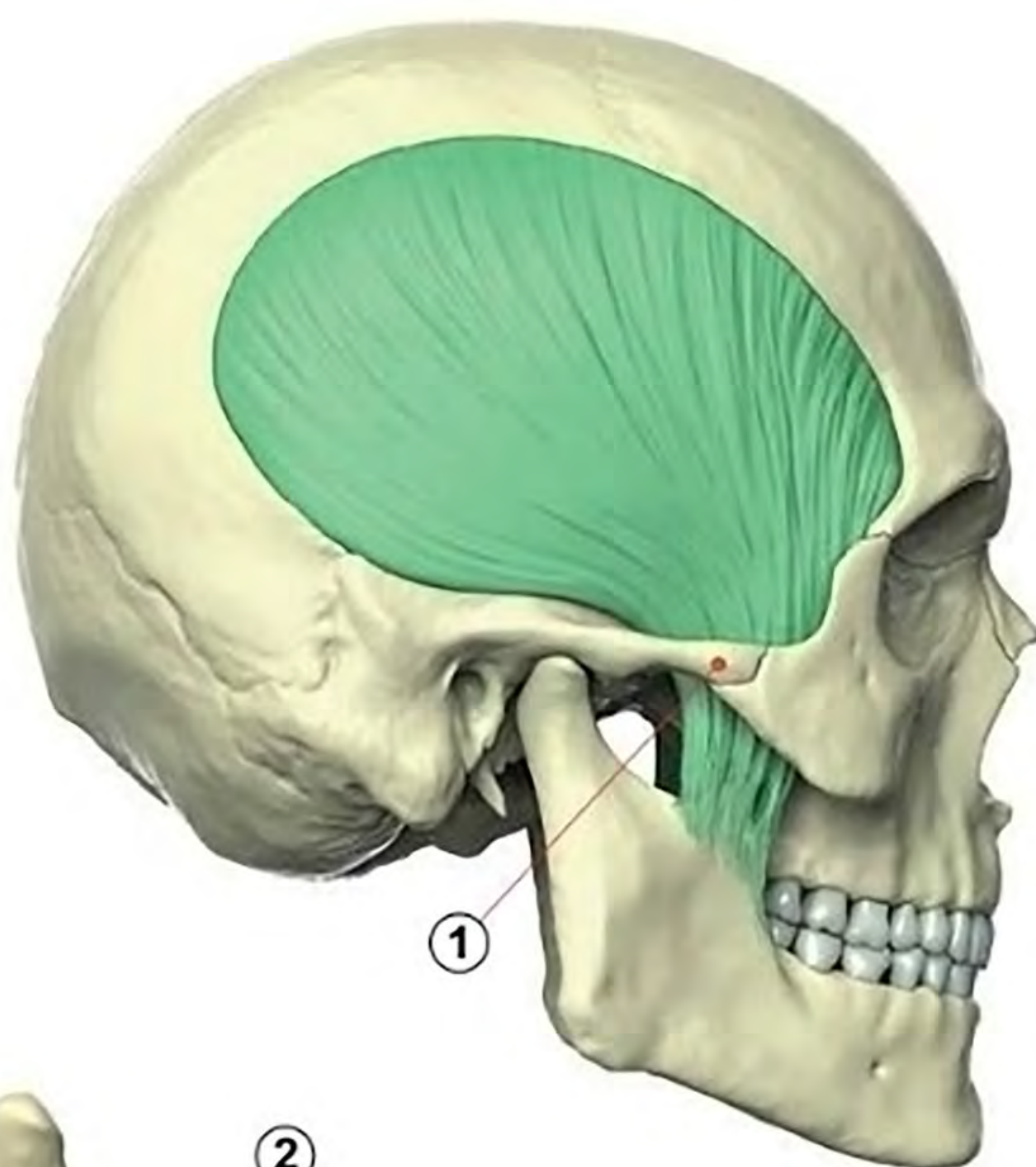

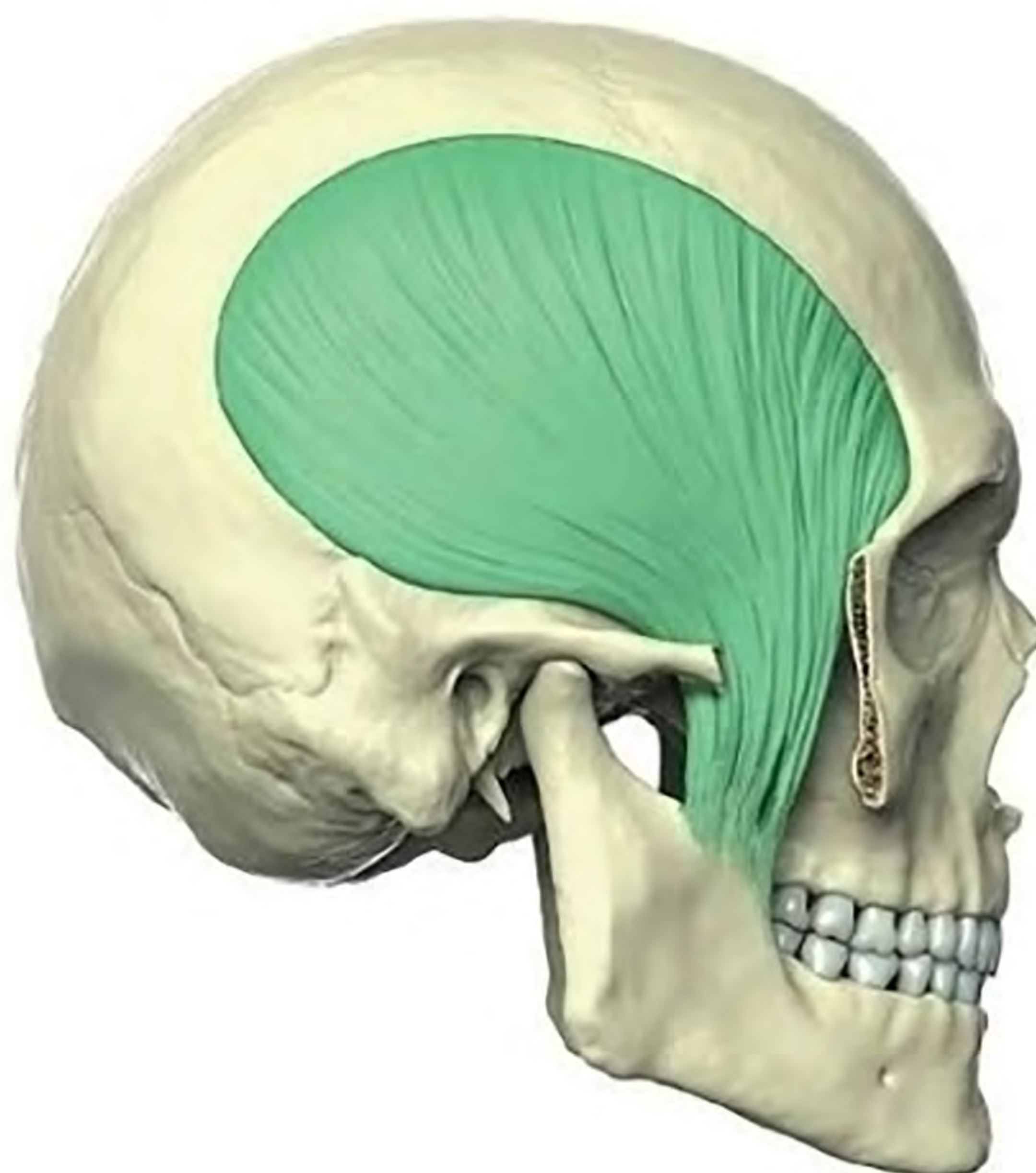

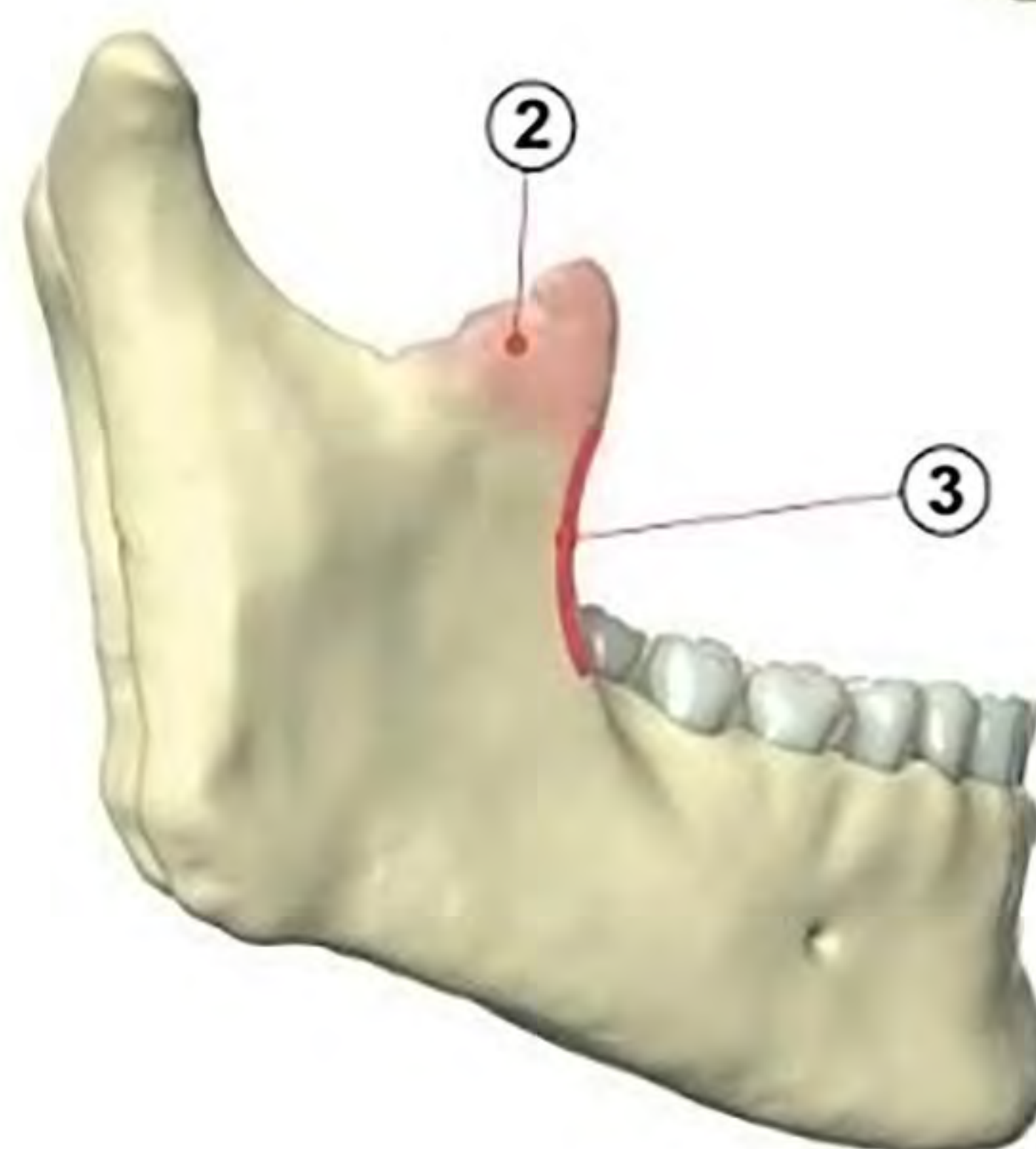

THE **TEMPORALIS** MUSCLE IS A FLAT, FAN-SHAPED MUSCLE THAT FILLS MUCH OF THE CONCAVITY OF THE **TEMPORAL FOSSA** OF THE SKULL. FROM ITS TEMPORAL LINE ATTACHMENT, THE MUSCLE FORMS A BROAD SHEATH THAT NARROWS DISTALLY AS IT PASSES THROUGH A SPACE FORMED BETWEEN THE **ZYGOMATIC ARCH** (1) AND THE LATERAL SIDE OF THE SKULL. THE MUSCLE INSERTS ON THE **CORONOID PROCESS** (2) AND THE **ANTERIOR EDGE AND MEDIAL SURFACE OF THE RAMUS** (3) OF THE MANDIBLE.

CONTRACTION OF THE **TEMPORALIS** ELEVATES THE MANDIBLE. THE MORE OBLIQUE POSTERIOR FIBERS ACT TO ELEVATE AND RETRACT THE MANDIBLE.

PRIMARY MUSCLES OF MASTICATION

TEMPORALIS

RELAXED



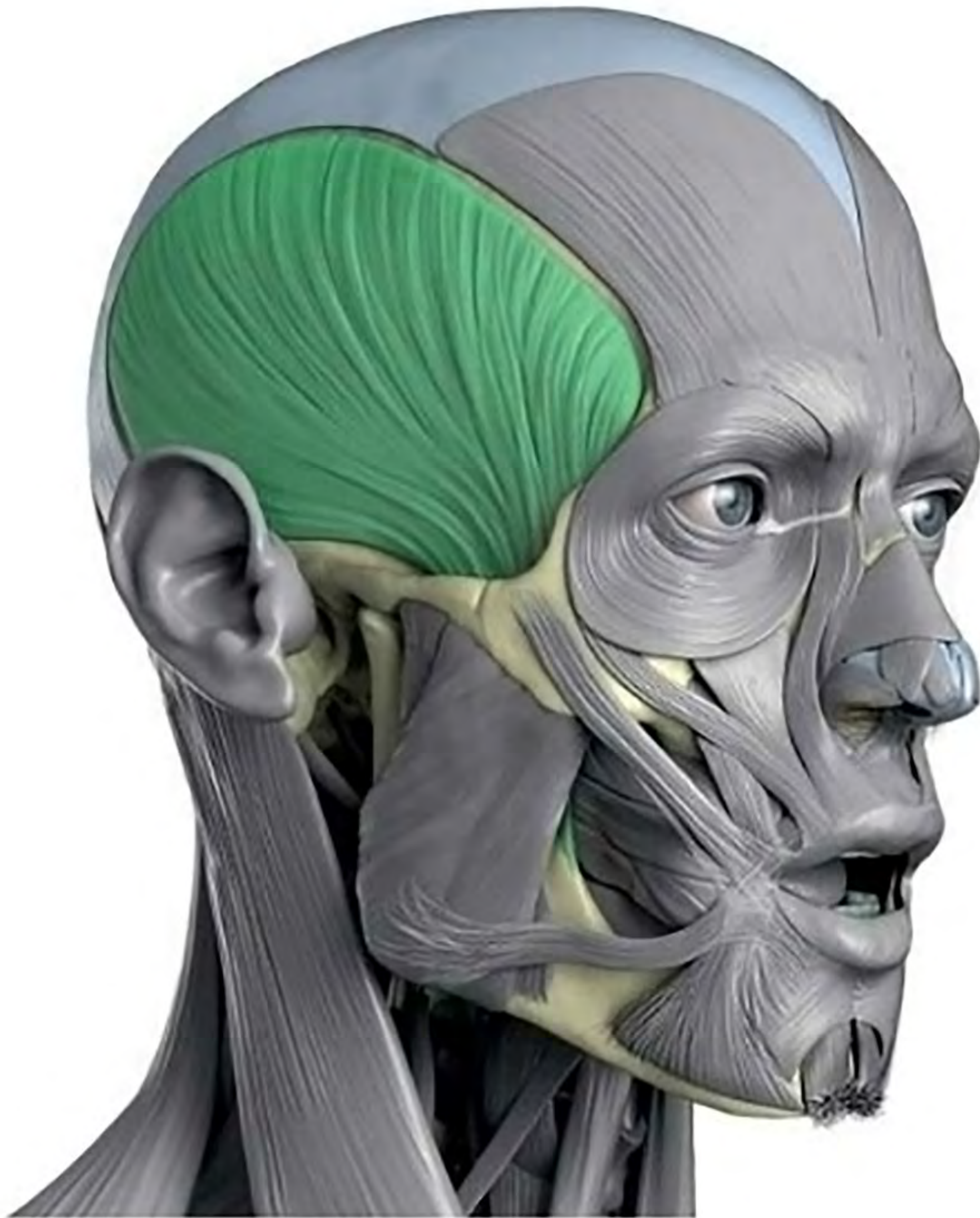

CONTRACTED



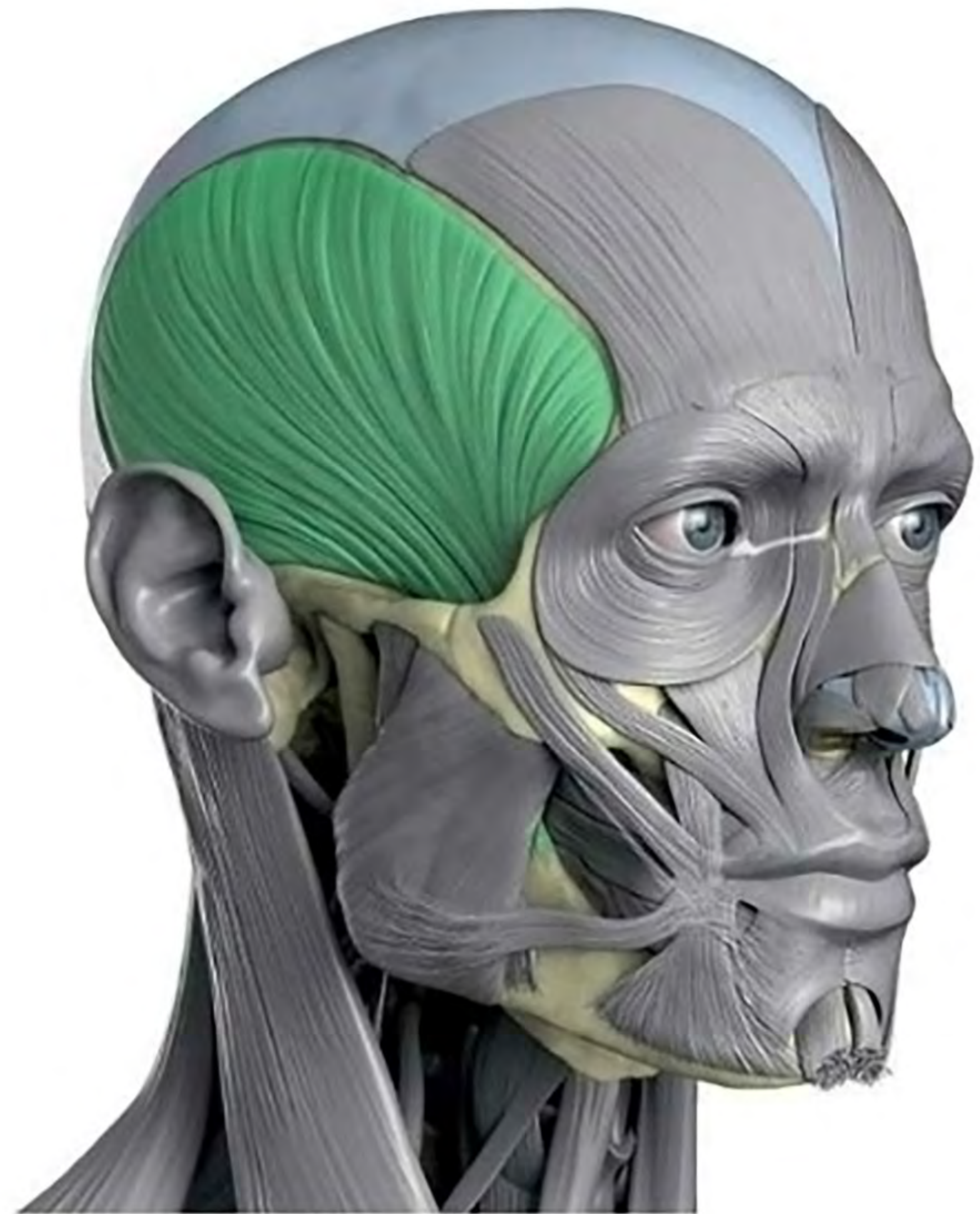

RELAXED

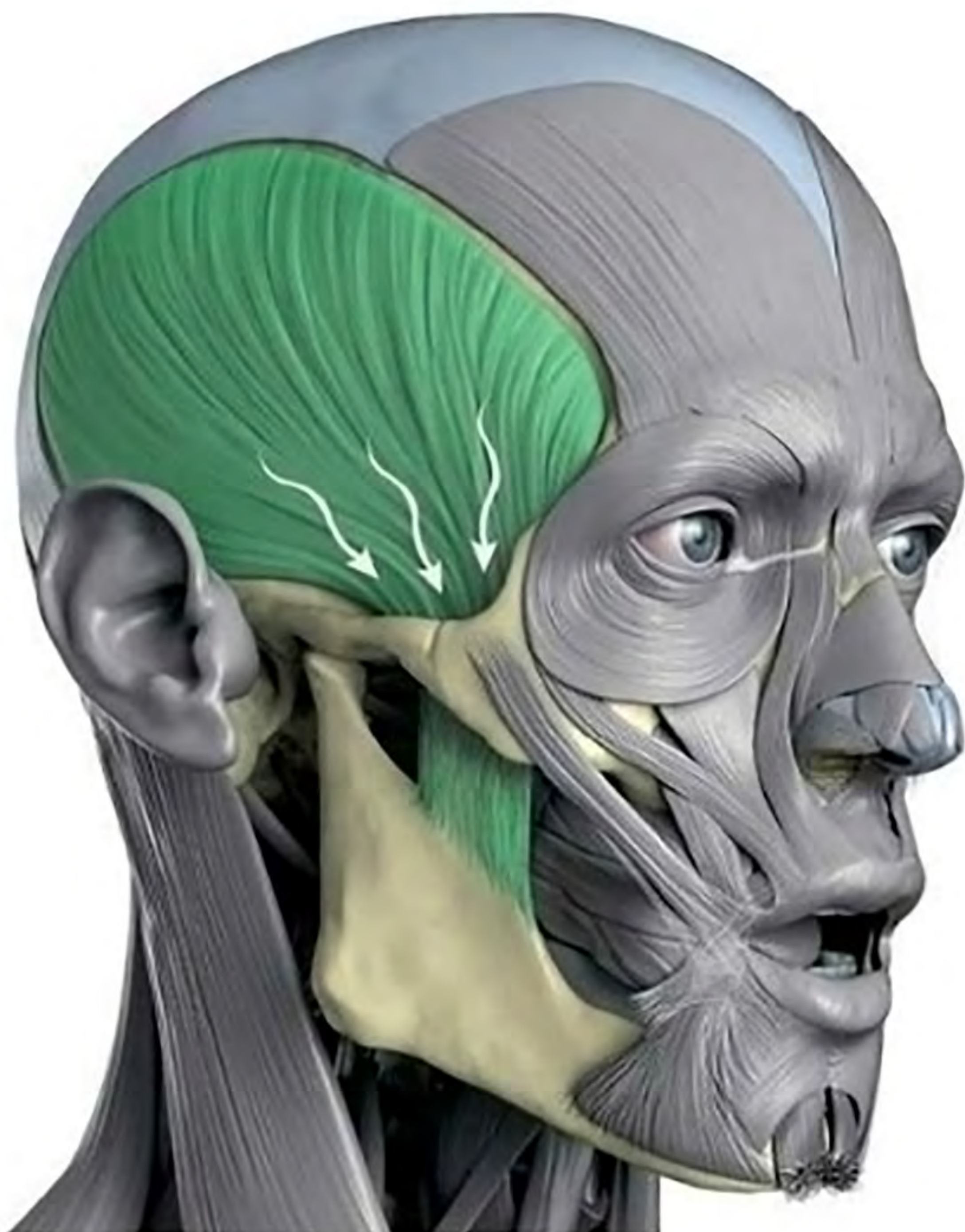

CONTRACTED



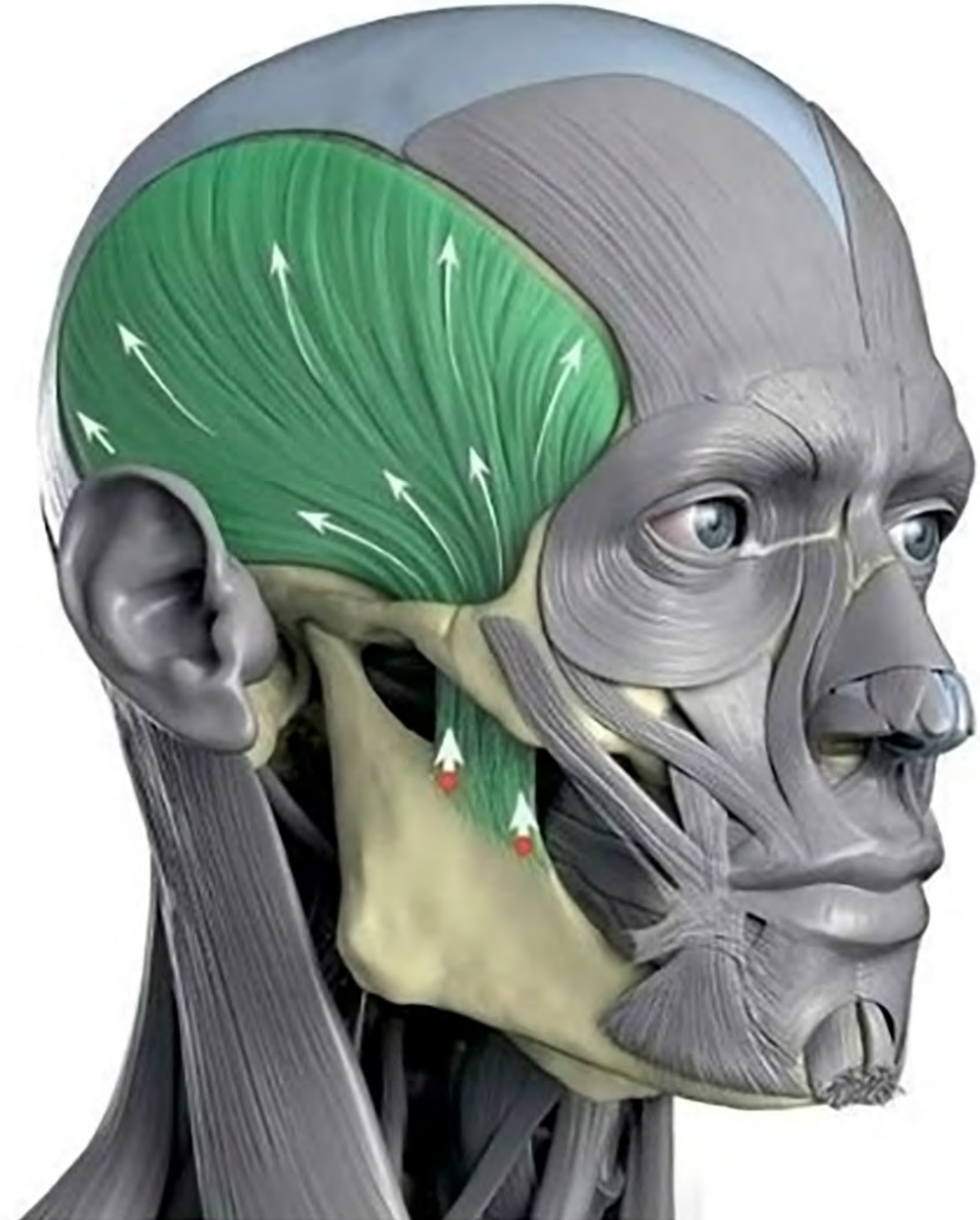

PRIMARY MUSCLES OF MASTICATION

MASSETER



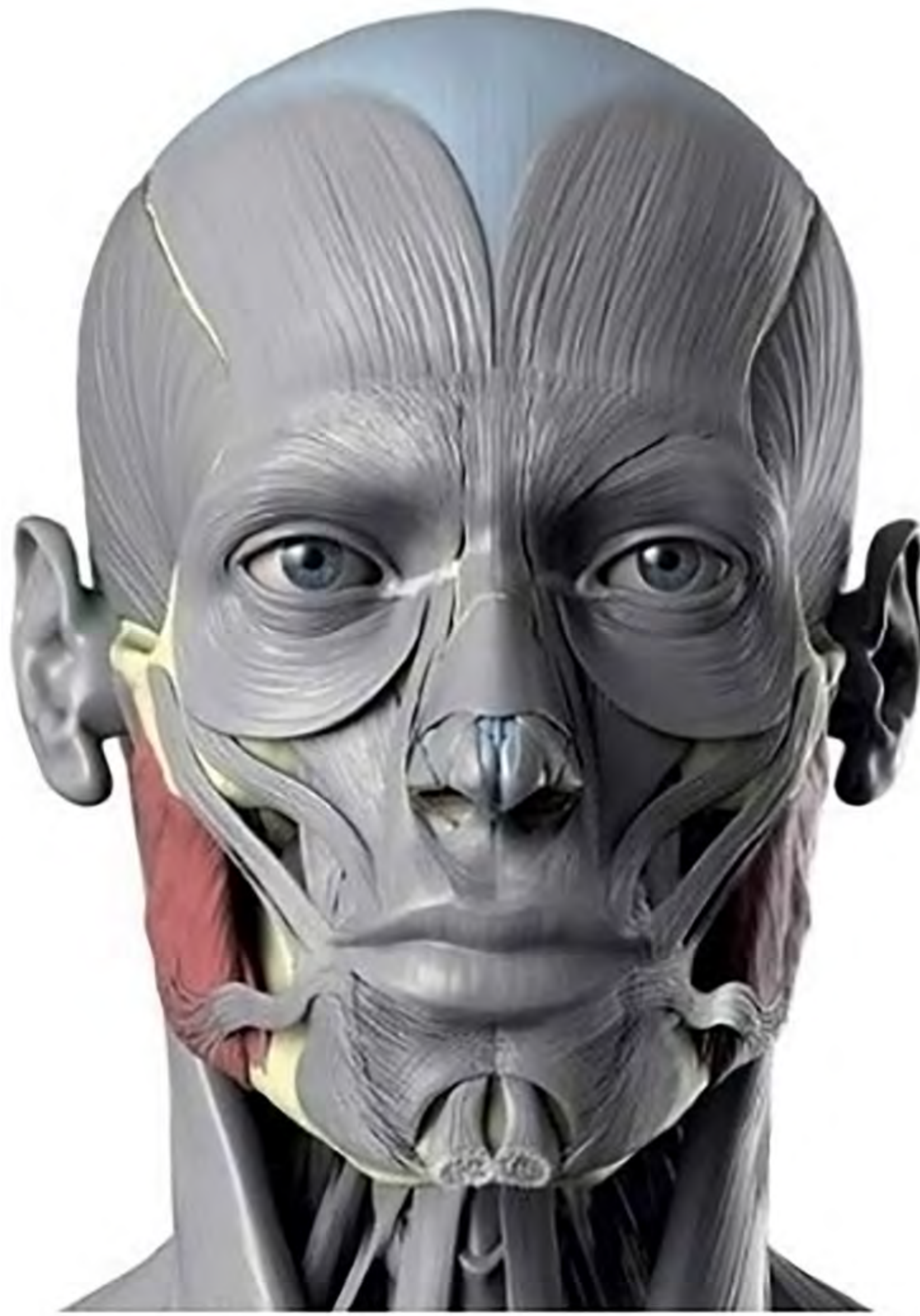

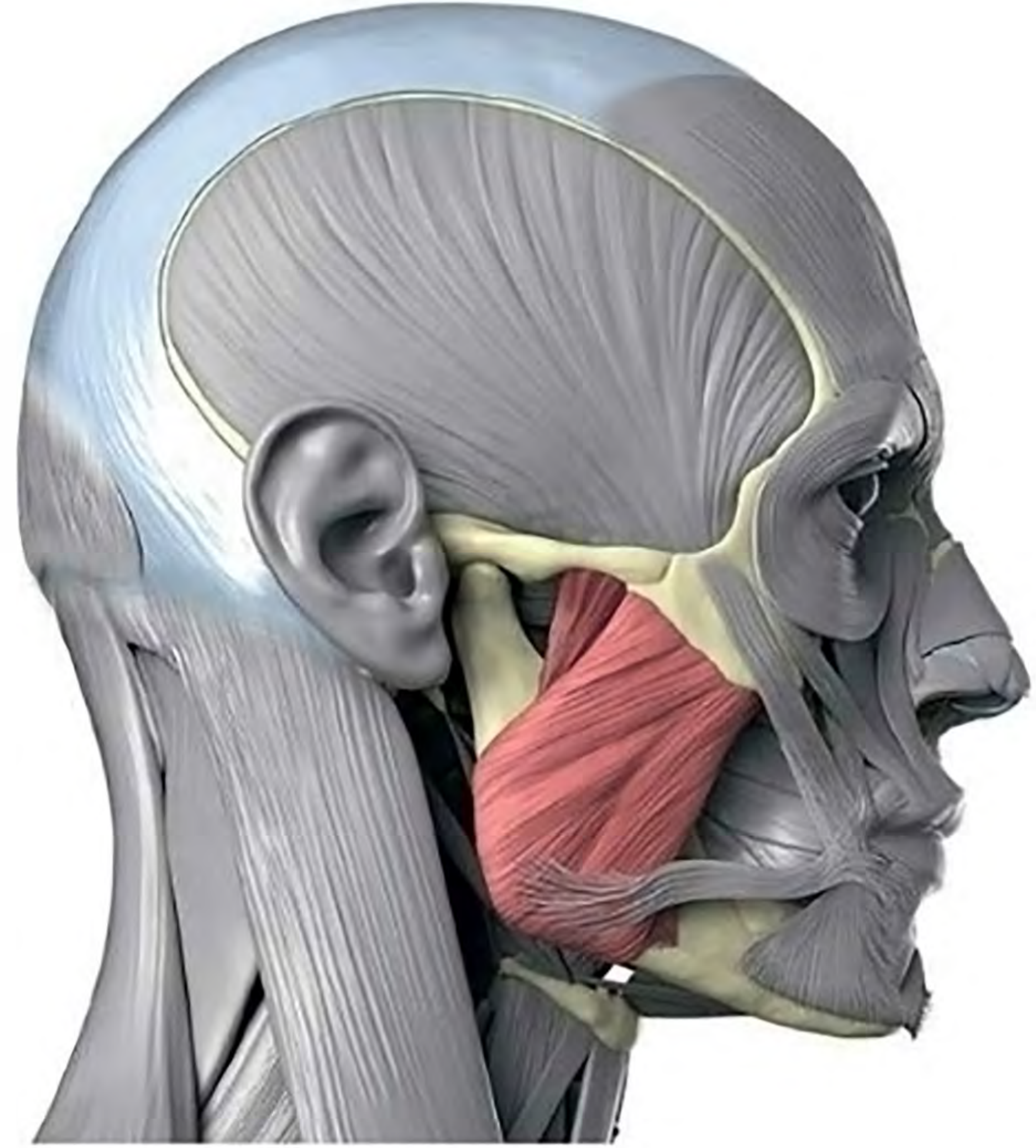

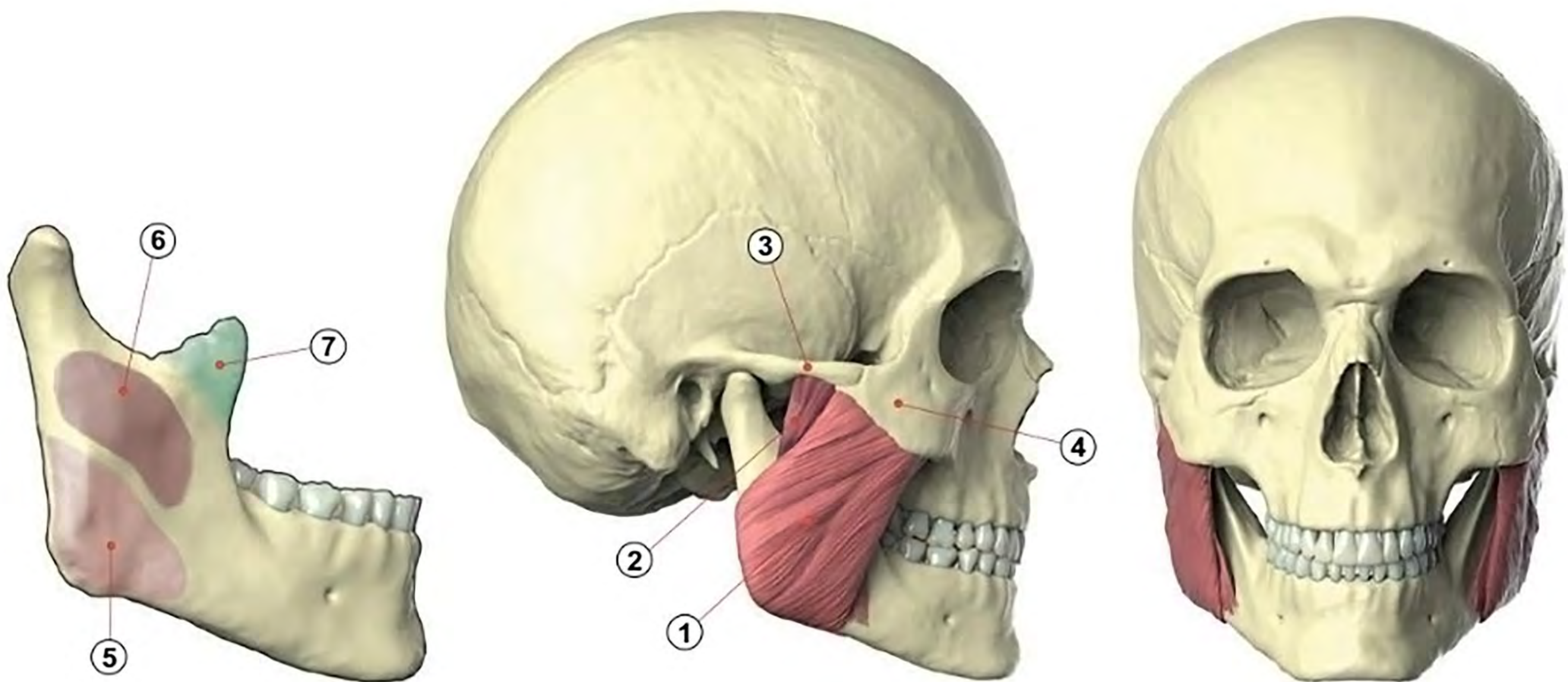

THE **MASSETER** IS A THICK, STRONG MUSCLE. IT HAS **SUPERFICIAL (1)** AND **DEEP (2) HEADS**. THE FIBERS OF THE LARGER MORE **SUPERFICIAL HEAD (1)** ORIGINATE FROM THE **ZYGOMATIC ARCH (3)** AND THE **ZYGOMATIC BONE (4)** WHICH RUNS INFERIORLY AND POSTERIORLY AND INSERTS NEAR THE **ANGLE OF THE MANDIBLE (5)**.

THE **DEEPER HEAD (2)** IS MUCH SMALLER. IT ARISES FROM THE POSTERIOR THIRD OF THE LOWER BORDER FROM THE WHOLE OF THE MEDIAL SURFACE OF THE **ZYGOMATIC ARCH (3)** AND ITS FIBERS PASS DOWNWARD AND FORWARD AND INSERT INTO THE **UPPER HALF OF THE RAMUS (6)** AS HIGH AS THE **CORONOID PROCESS (7)** OF THE MANDIBLE.

PRIMARY MUSCLES OF MASTICATION

MASSETER

RELAXED



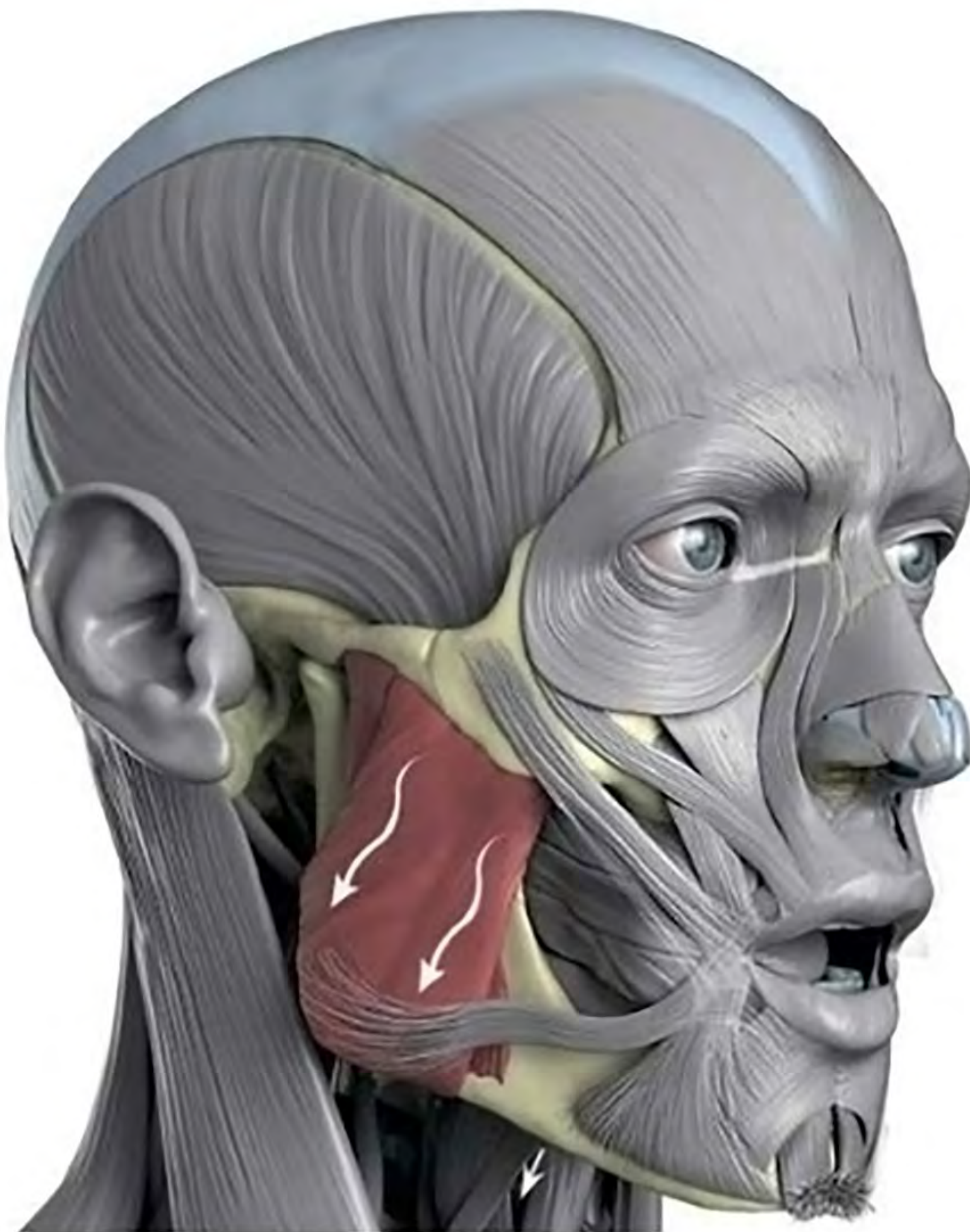

CONTRACTED



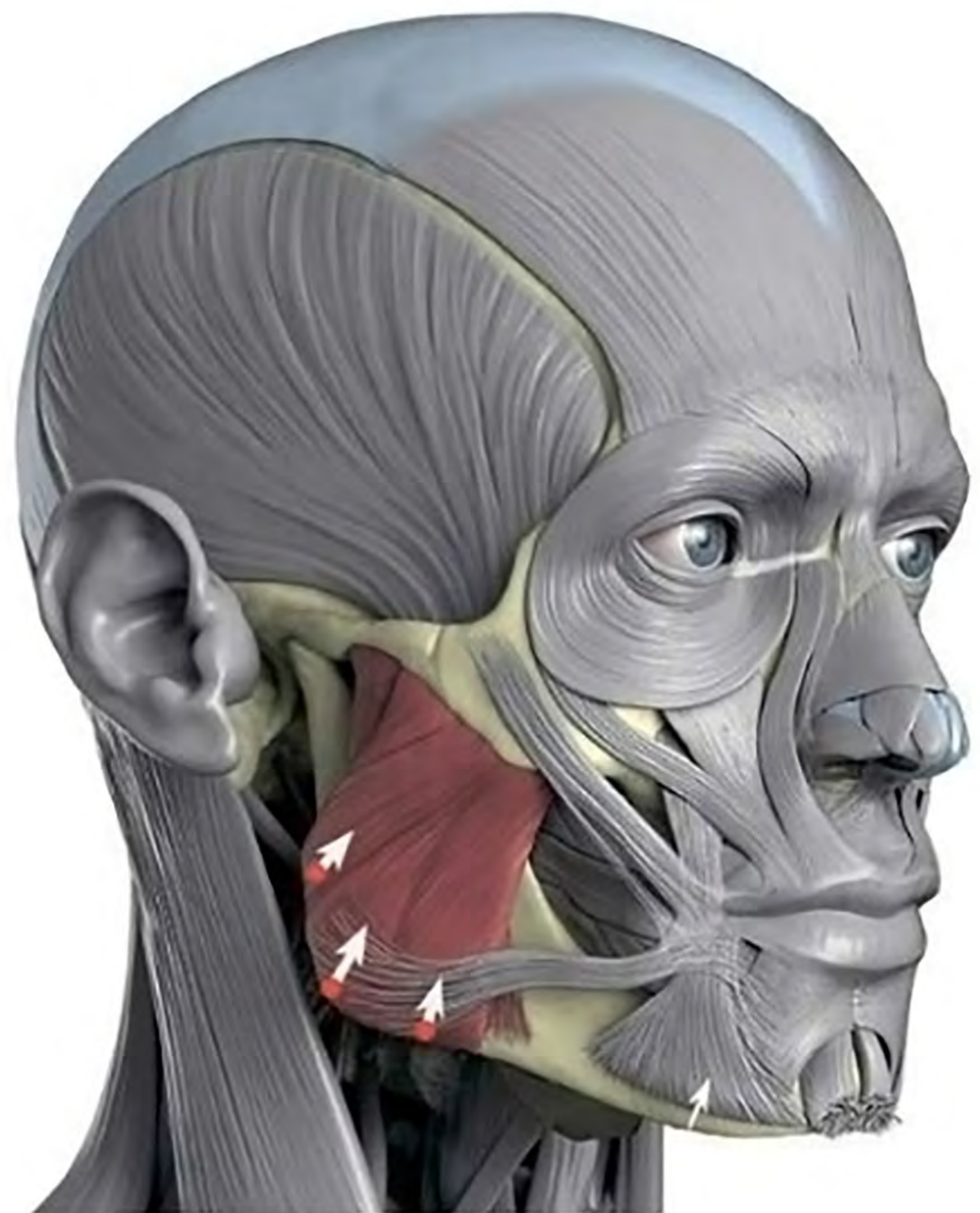

ACTION UNITS **31** (Jaw Clencher): **MASSETER**

IN **AU31**, THE JAW IS CLOSED, LIFTING THE MANDIBLE. WHEN THE **MASSETER** IS RELAXED, IT ALLOWS **AU26** (Jaw Drop) TO OCCUR.



APPEARANCE CHANGES DUE TO **AU31**:

- a** – A BULGE APPEARS FAR BACK ALONG THE MANDIBLE WHERE IT IS HINGED
- b** – THE CHEEK ADJACENT TO THIS BULGE MAY BECOME MORE CONCAVE



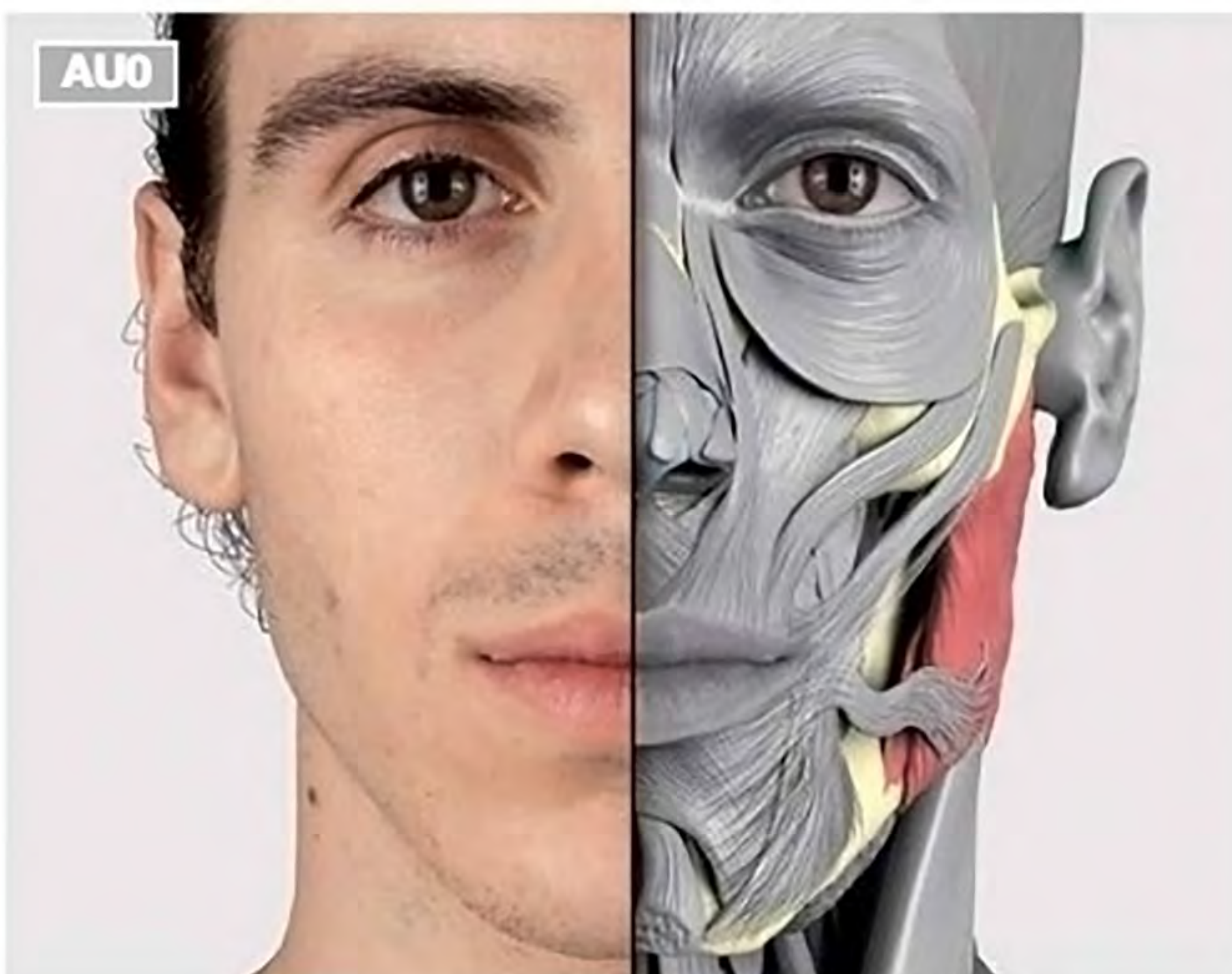

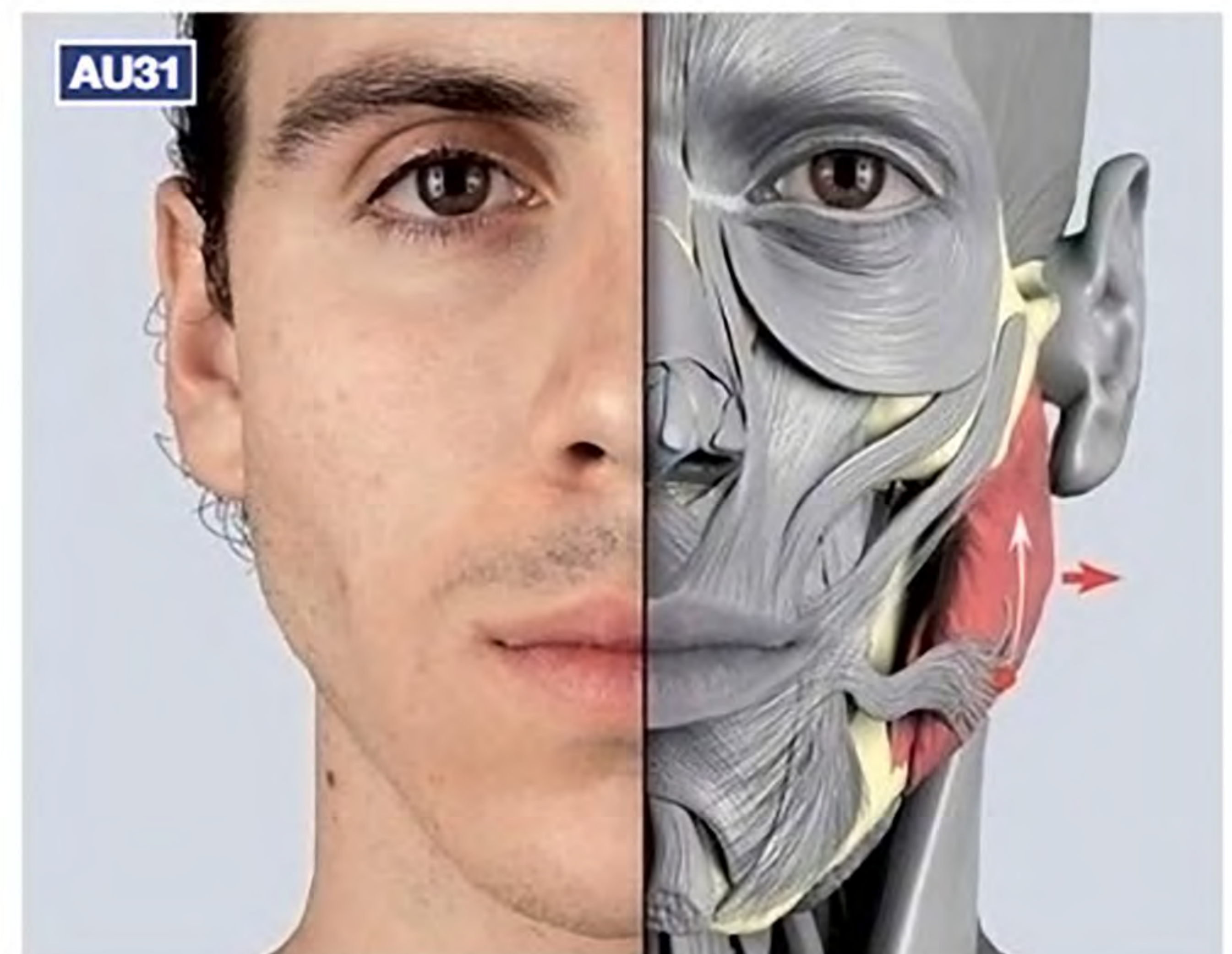

PRIMARY MUSCLES OF MASTICATION

MEDIAL PTERYGOID

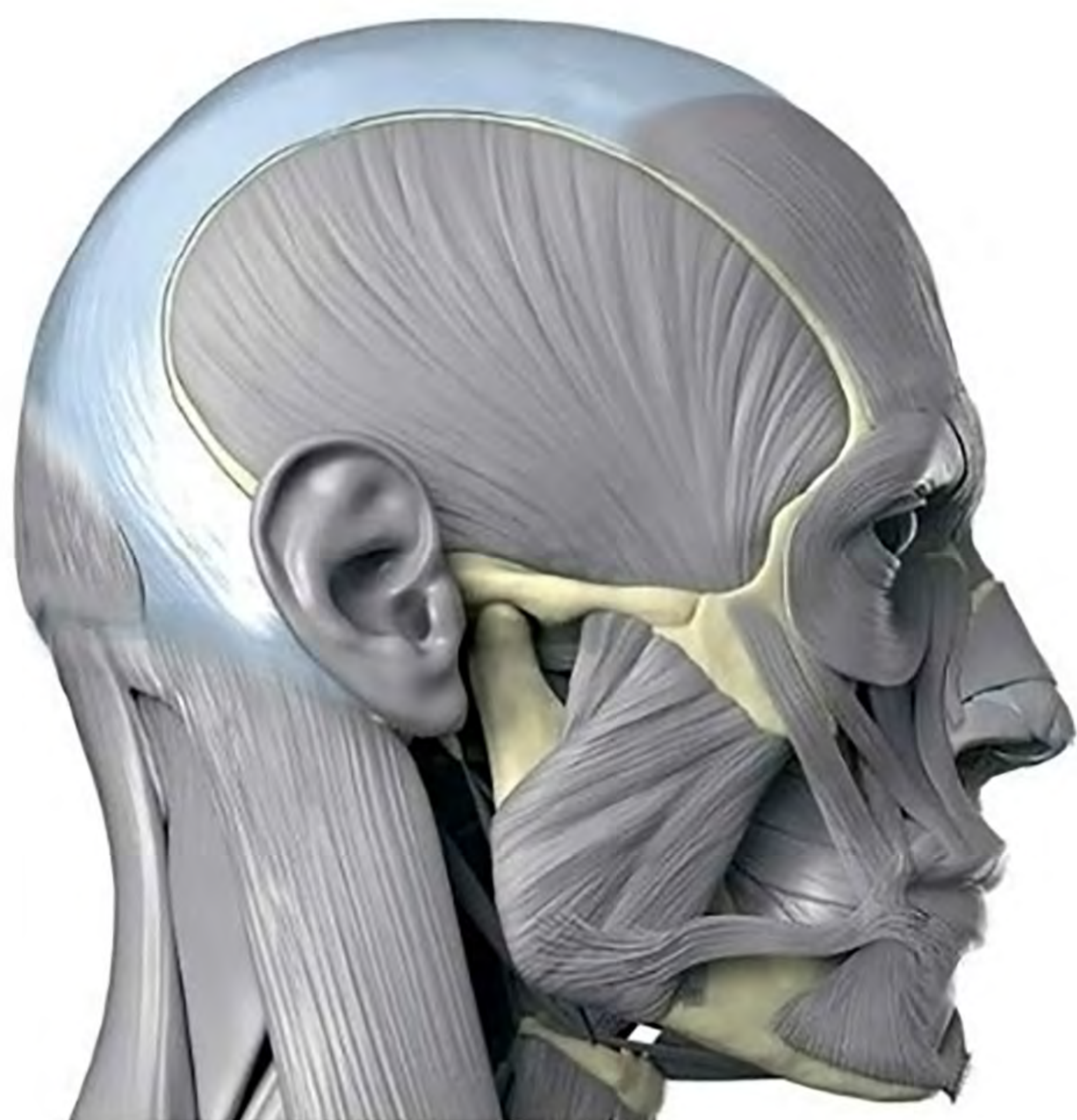

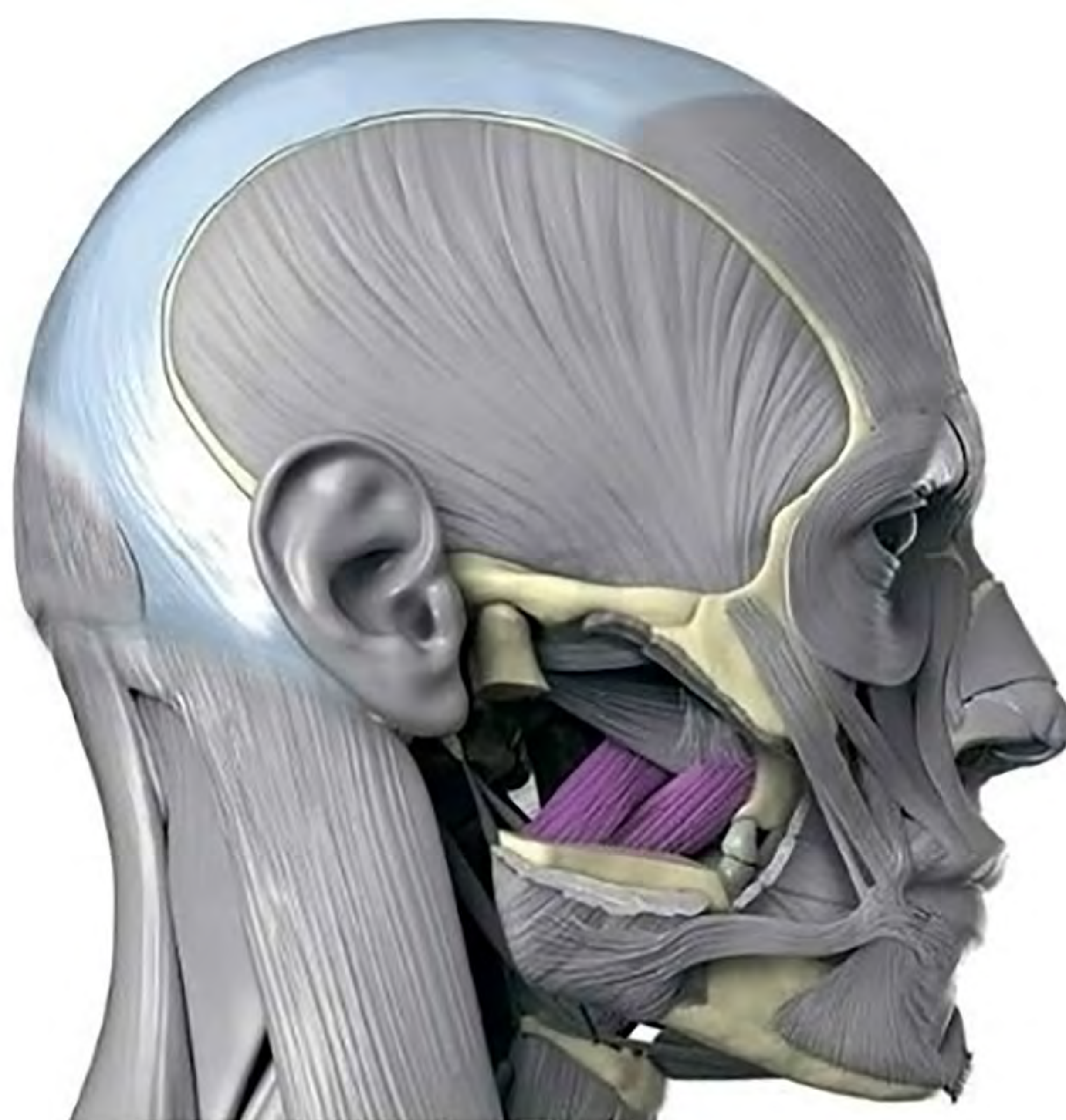

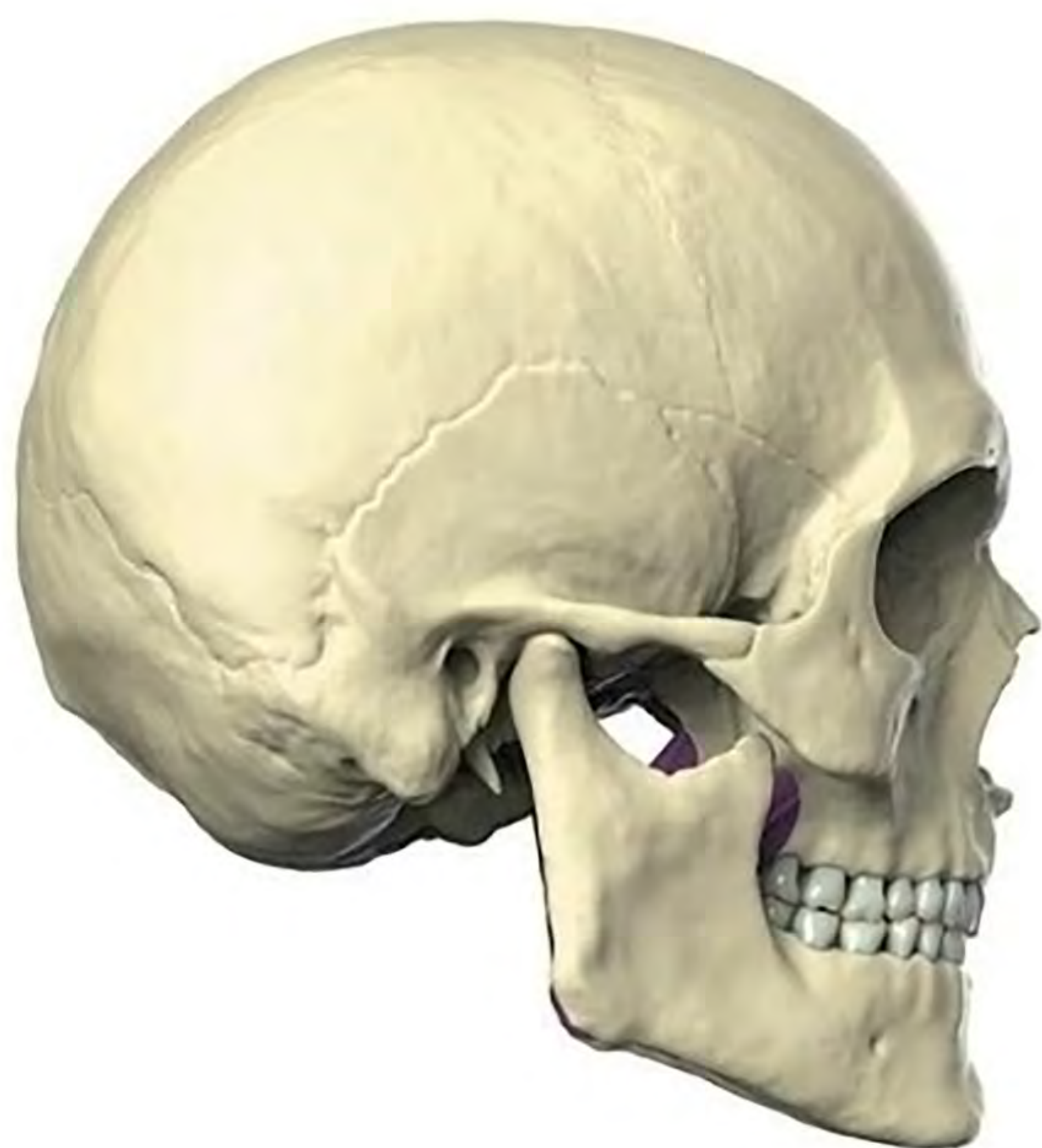

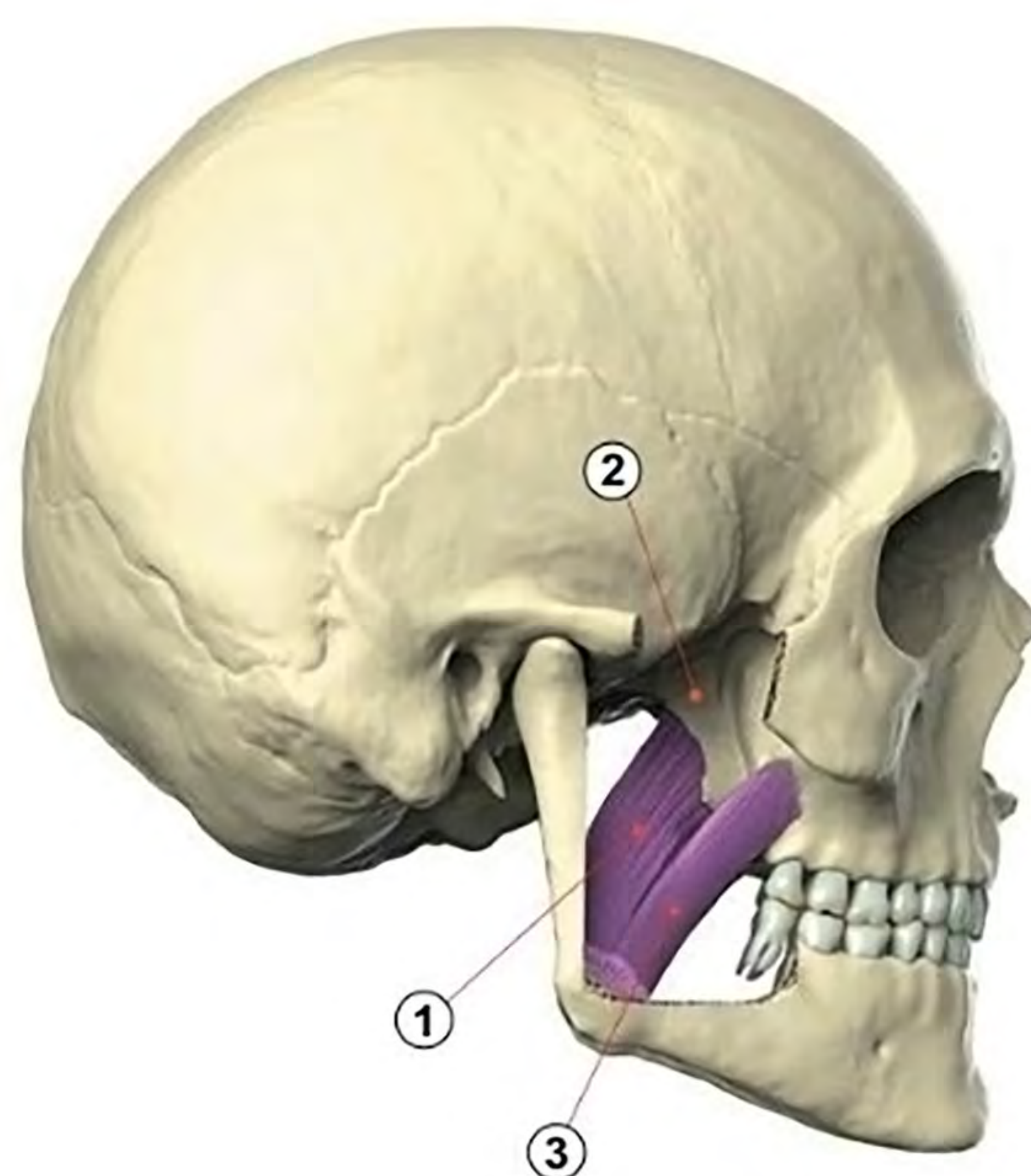

THE **MEDIAL PTERYGOID** IS A THICK QUADRILATERAL MUSCLE OF MASTICATION. THE BULK OF MUSCLE ARISES AS A **DEEP HEAD** (1) FROM JUST ABOVE THE MEDIAL SURFACE OF THE LATERAL **PTERYGOID PLATE** (2). THE SMALLER **SUPERFICIAL HEAD** (3) ORIGINATES FROM THE **MAXILLARY TUBEROSITY** (4) AND THE **PYRAMIDAL PROCESS** OF THE PALATINE BONE.

ITS FIBERS PASS DOWNWARD, LATERAL, AND POSTERIOR, AND INSERTS INTO THE LOWER AND BACK PART OF THE **MEDIAL SURFACE OF THE RAMUS AND ANGLE OF THE MANDIBLE**. THE INSERTION JOINS THE **MASSETER** MUSCLE TO FORM A **COMMON TENDINOUS SLING** (5) WHICH ALLOWS THE **MEDIAL PTERYGOID** AND **MASSETER** TO BE POWERFUL ELEVATORS OF THE JAW.

PRIMARY MUSCLES OF MASTICATION

MEDIAL PTERYGOID



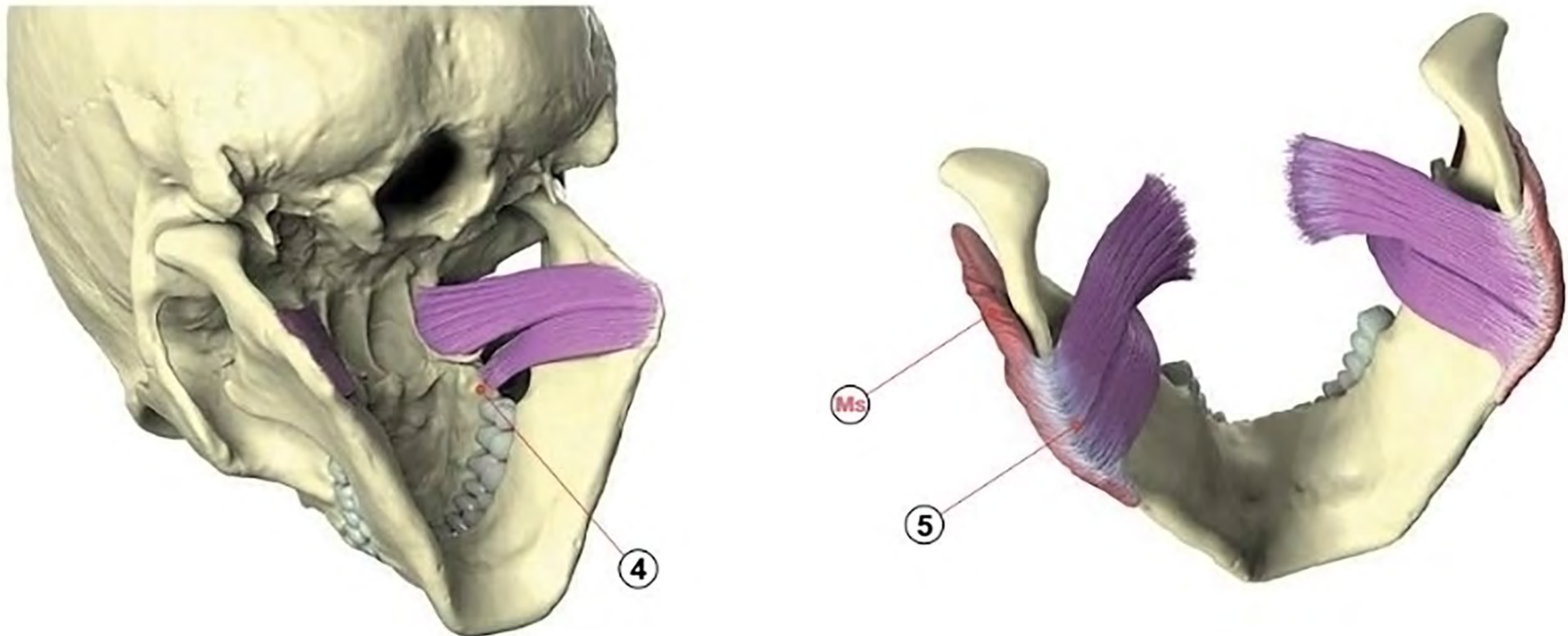

RELAXED

CONTRACTED

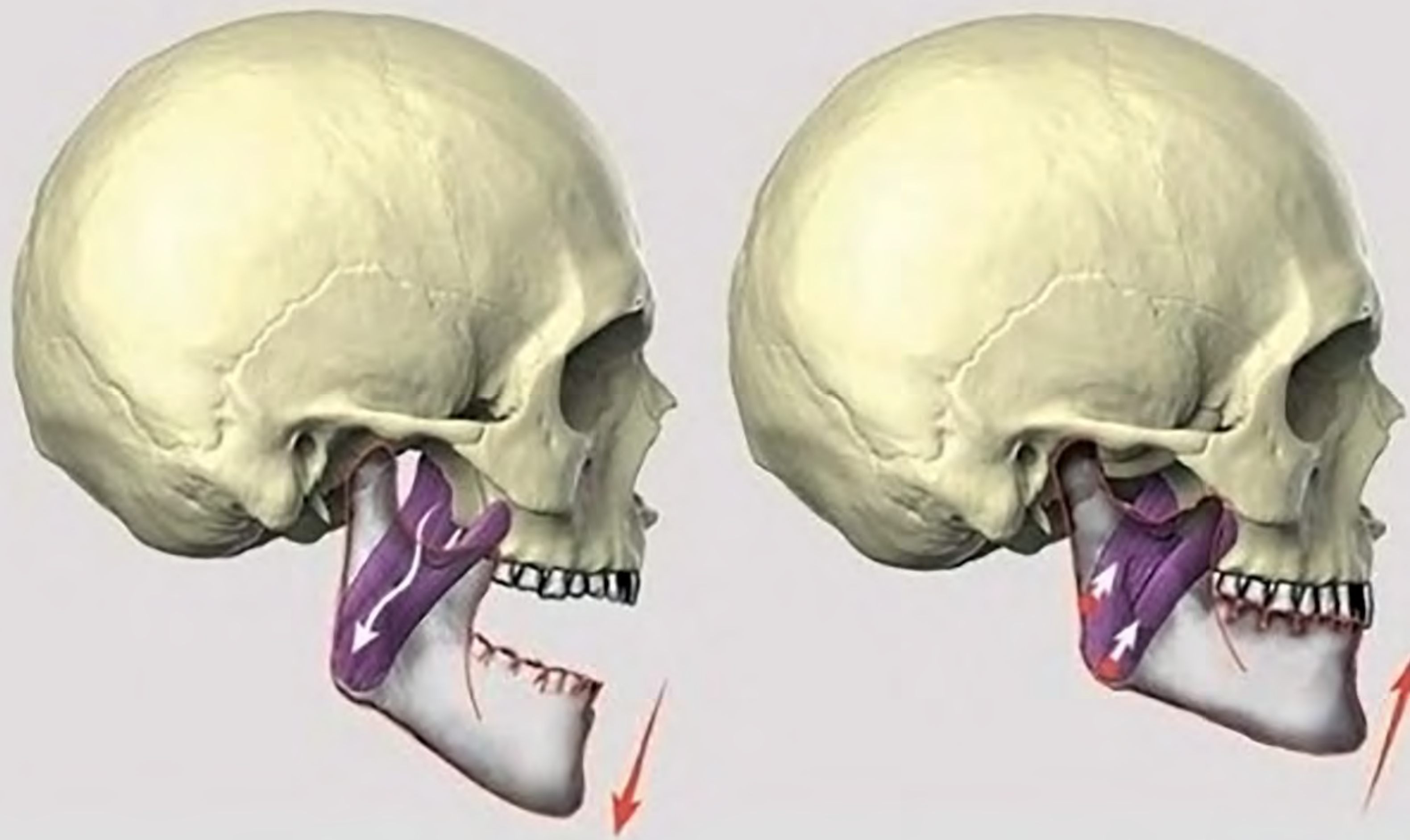

ELEVATION

THE **MEDIAL PTERYGOID** MUSCLES WITH BILATERAL CONTRACTION ALONG WITH THE **MASSETER (Ms)** AND **TEMPORALIS (T)** MUSCLES ASSIST IN ELEVATION OF THE MANDIBLE.

LATERAL EXCURSION OF MANDIBLE

THE MUSCLES THAT SWING THE MANDIBLE TO THE LEFT ARE THE LEFT **MASSETER (Ms)**, LEFT **TEMPORALIS (T)**, AND THE RIGHT **MEDIAL PTERYGOID** AND LEFT LATERAL PTERYGOID.



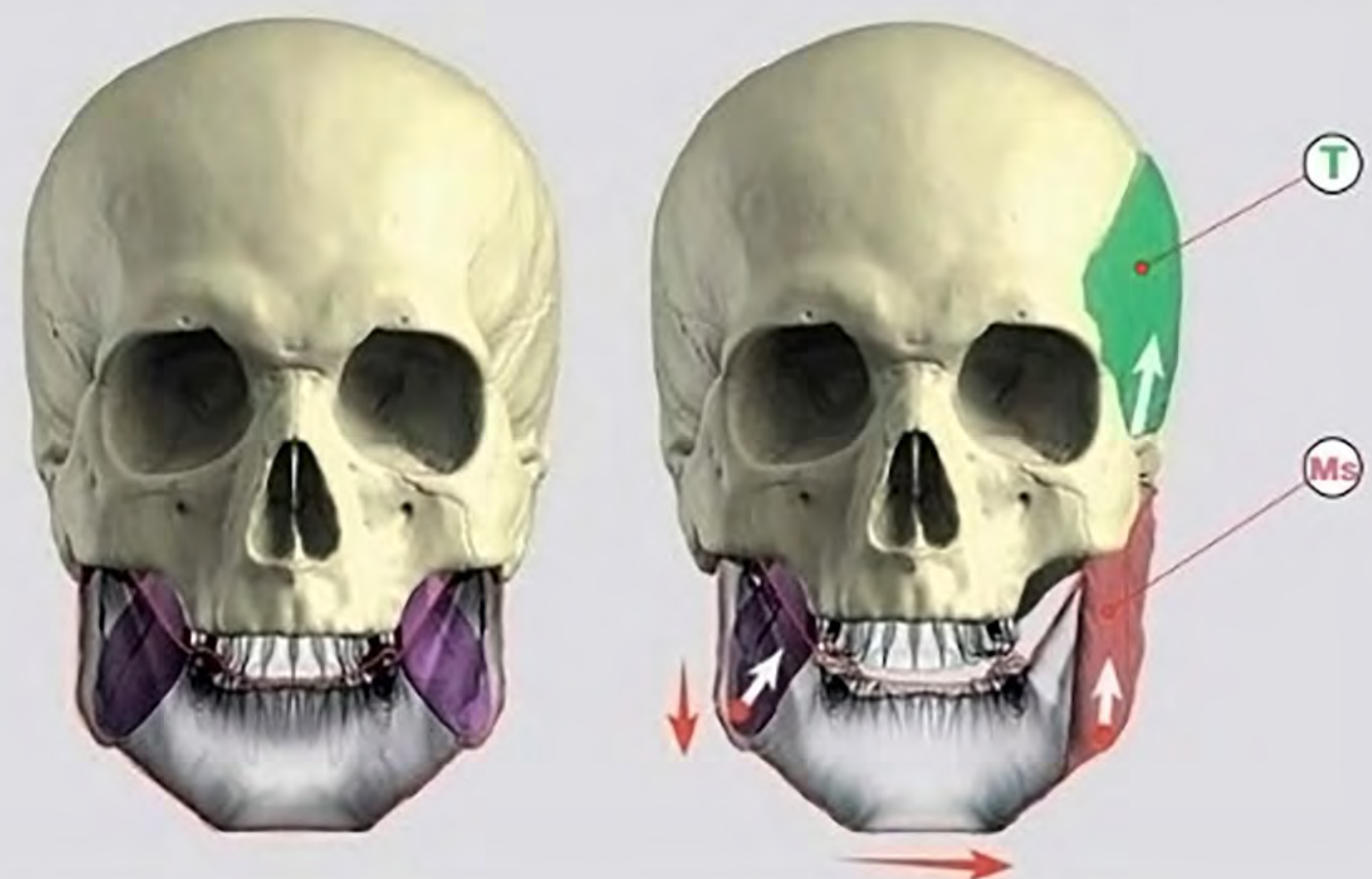

PRIMARY MUSCLES OF MASTICATION

LATERAL PTERYGOID

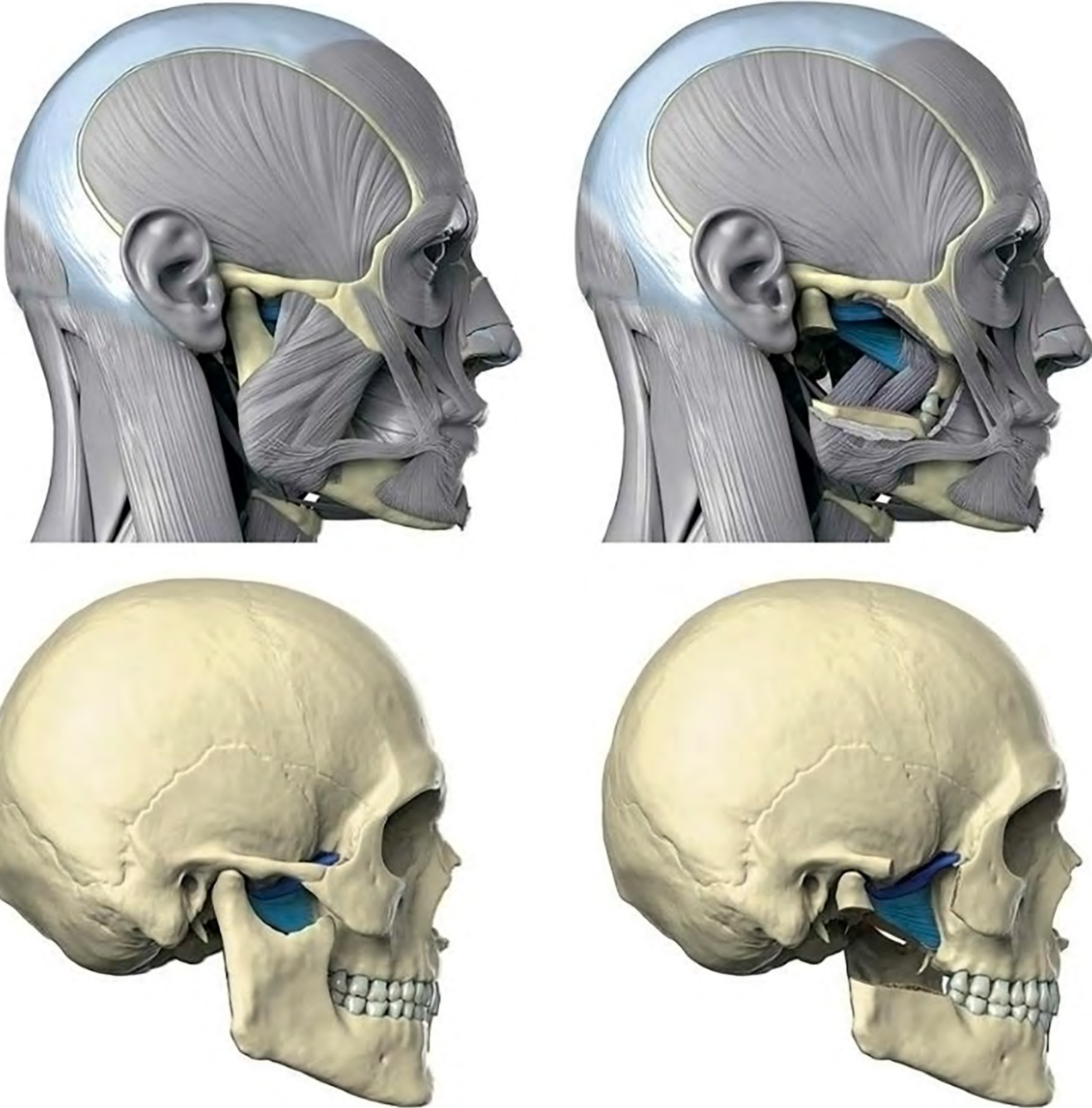

THE **LATERAL PTERYGOID** IS A MASTICATION MUSCLE WITH TWO HEADS: **SUPERIOR (Sh)** AND **INFERIOR HEAD (Ih)**. THE **SUPERIOR HEAD (Sh)** ORIGINATES FROM THE INFRATEMPORAL SURFACE OF THE **SPHENOID BONE (1)** AND INSERTS INTO THE **CAPSULE** AND **ARTICULAR DISC (Ad)** OF THE **TEMPOROMANDIBULAR JOINT (2)**. THE REMAINING PART OF THE **SUPERIOR HEAD (Sh)** IS ATTACHED TO THE **CONDYLE PROCESS (3)** OF THE MANDIBLE. THE **SUPERIOR HEAD'S (Sh)** PRIMARY FUNCTION IS TO CONTROL AND STABILIZE THE **ARTICULAR DISC (Ad)** DURING MASTICATION. ALSO, THE **SUPERIOR HEAD (Sh)** IS INVOLVED IN CLENCHING, PROTRUSIVE, RETRUSIVE, AND OPEN-CLOSE JAW MOVEMENTS. THE **INFERIOR HEAD (Ih)** ORIGINATES FROM THE LATERAL SURFACE OF THE **LATERAL PTERYGOID PLATE (4)** AND INSERTS INTO THE **PTERYGOID FOVEA (5)** BELOW THE **CONDYLE PROCESS (3)** OF THE MANDIBLE. THE **INFERIOR HEAD (Ih)** DEPRESSES AND PROTRACTS THE MANDIBLE TO OPEN THE MOUTH. BOTH HEADS PULL DOWN AND FORWARD AT THE **CONDYLE PROCESSES (3)** DURING THE OPENING OF THE MOUTH.

PRIMARY MUSCLES OF MASTICATION

LATERAL PTERYGOID







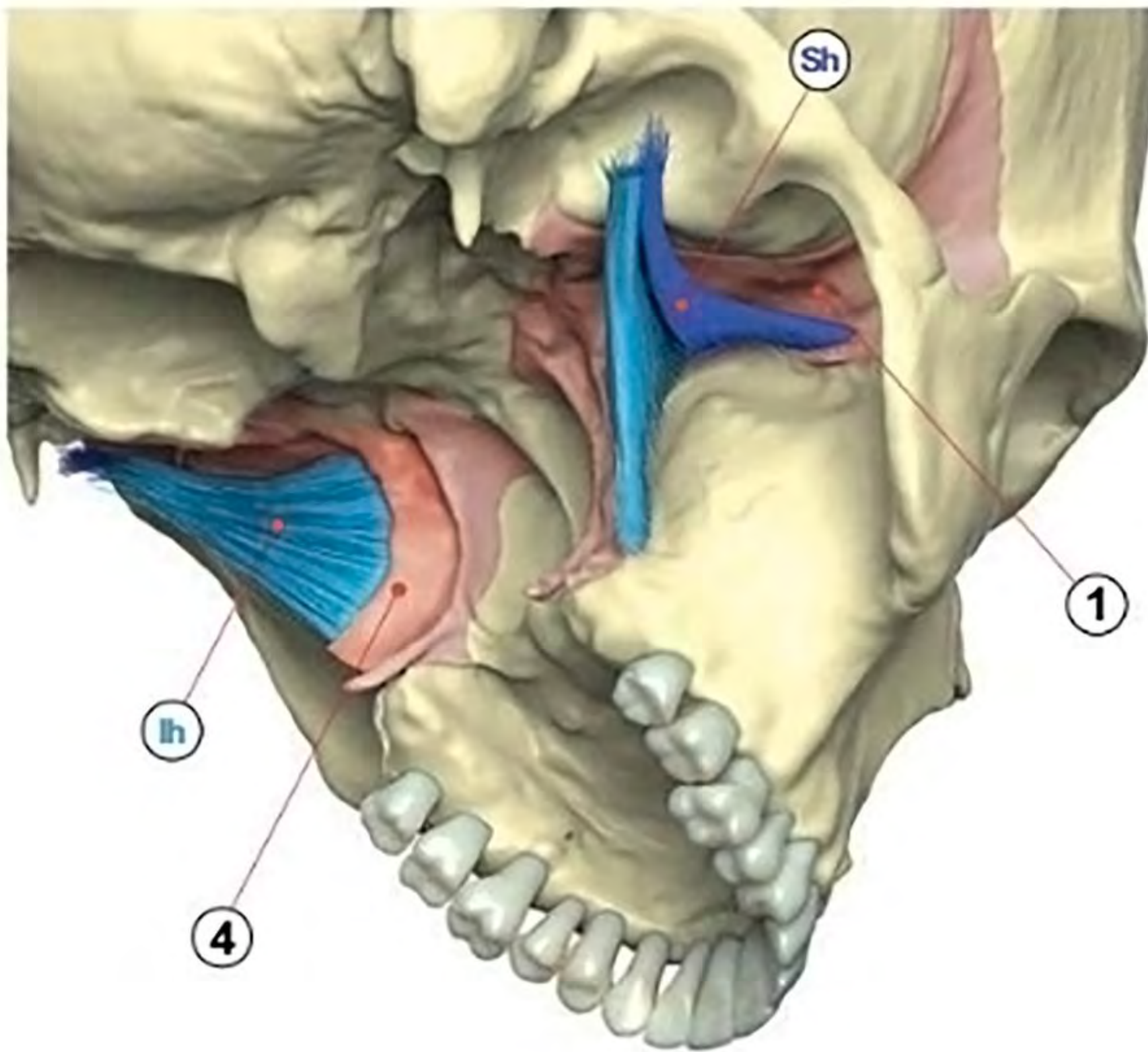

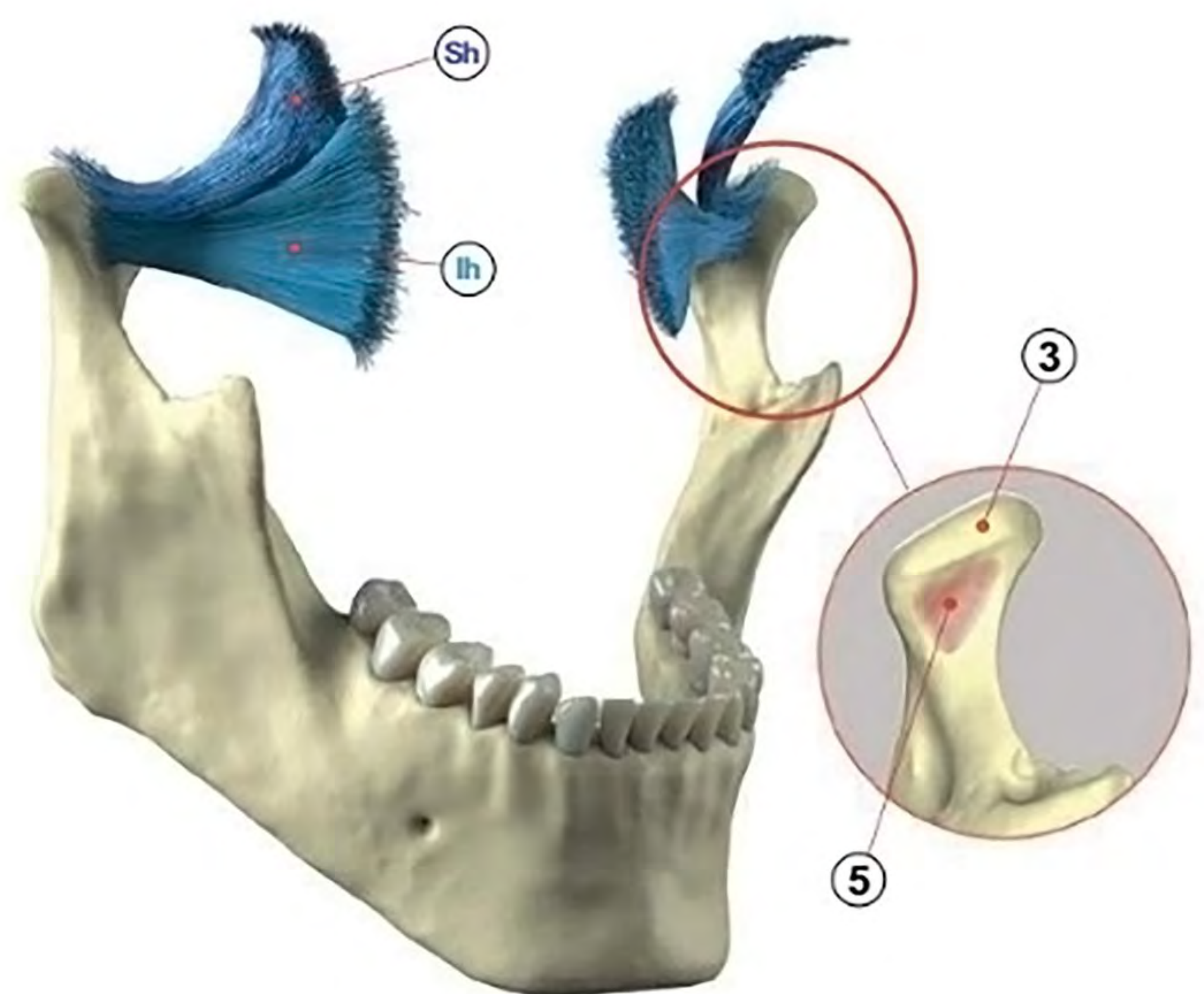

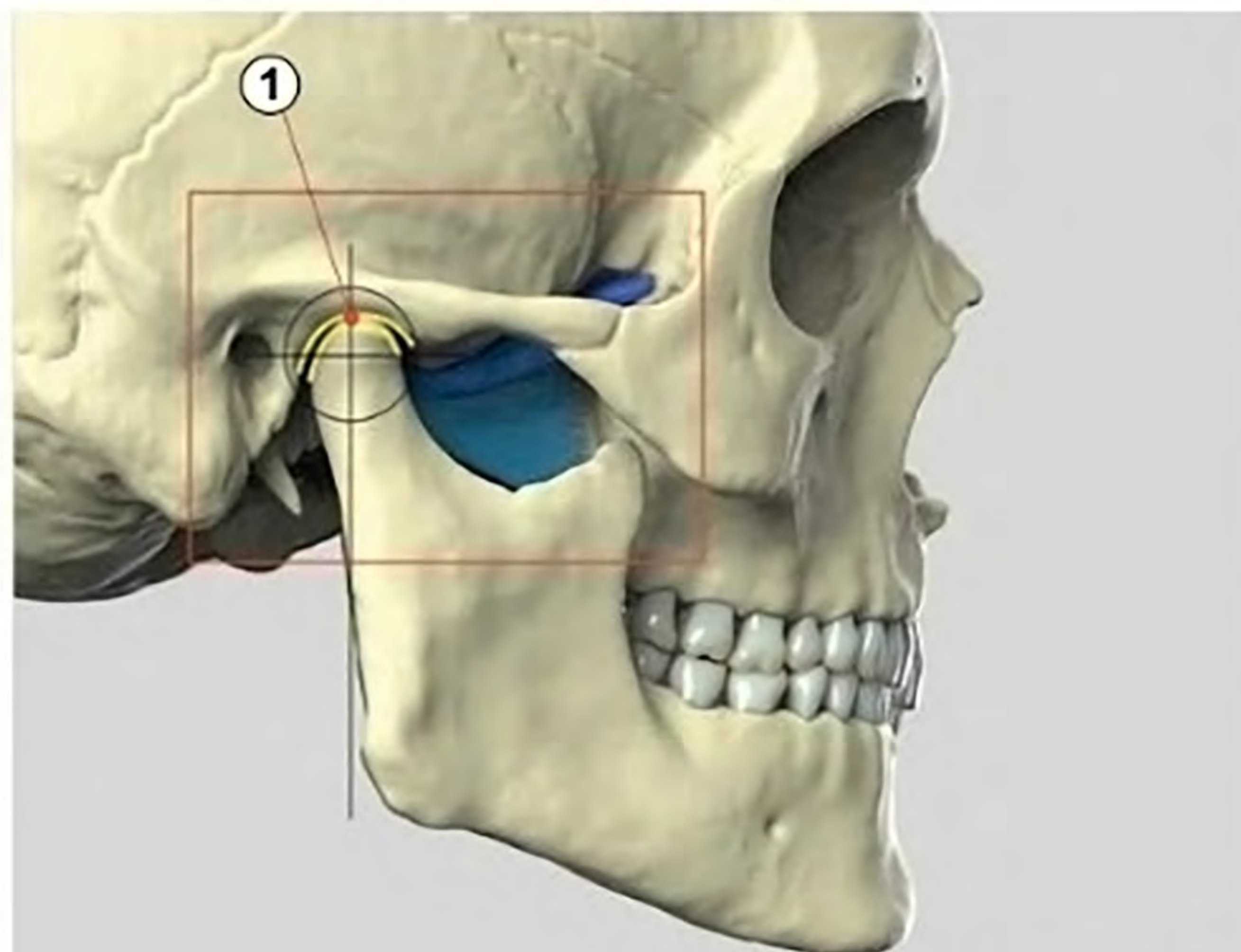

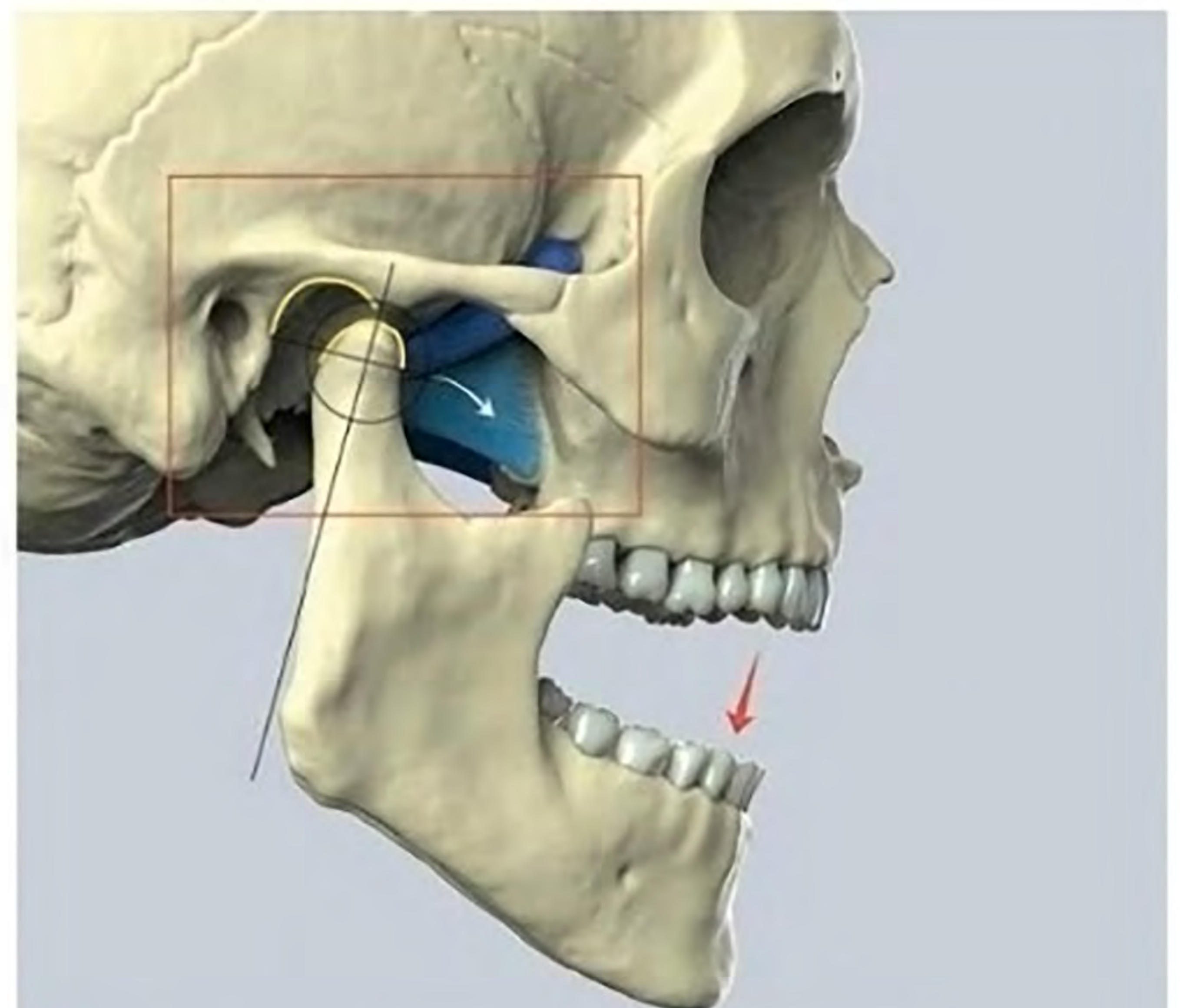

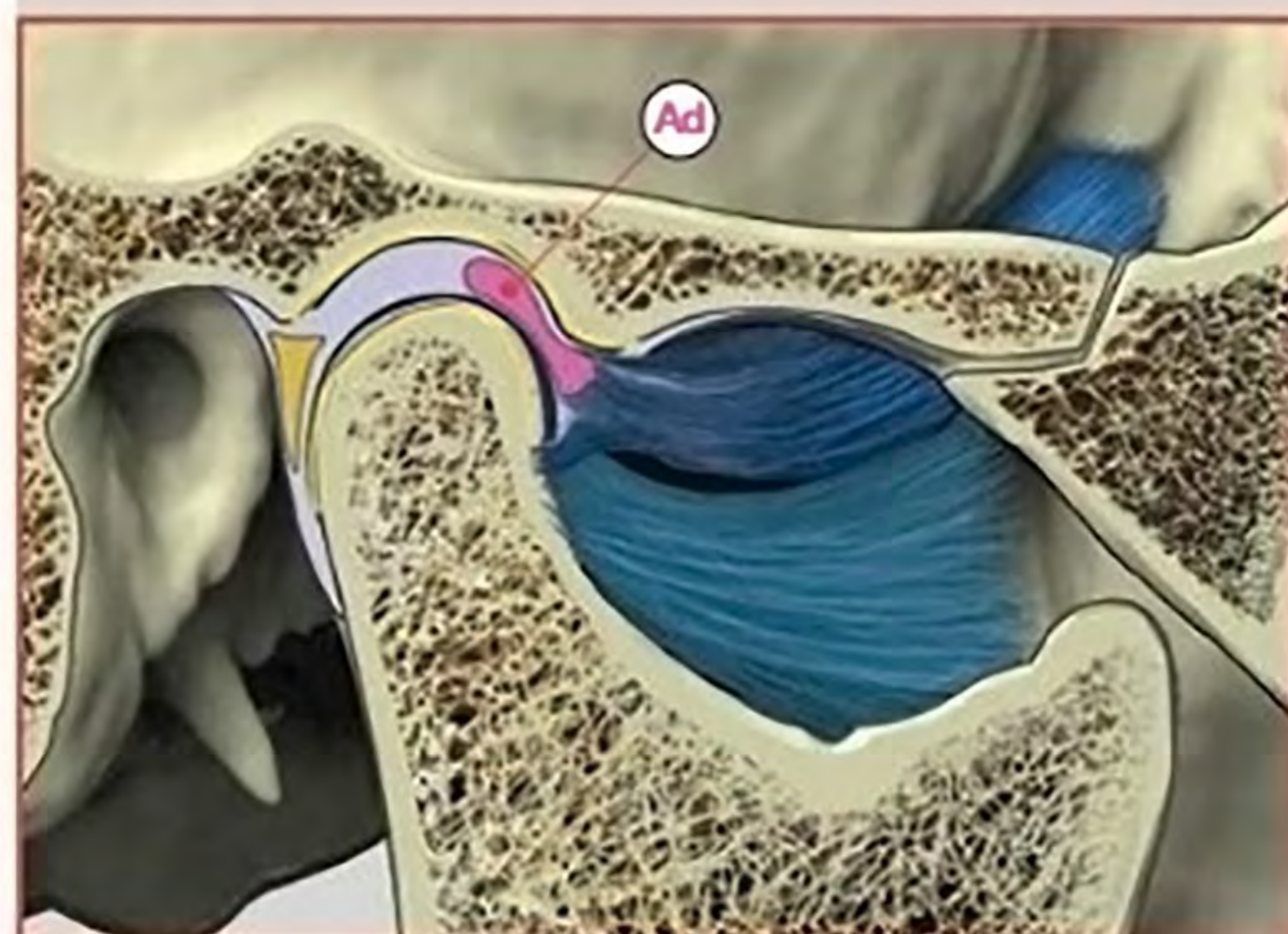

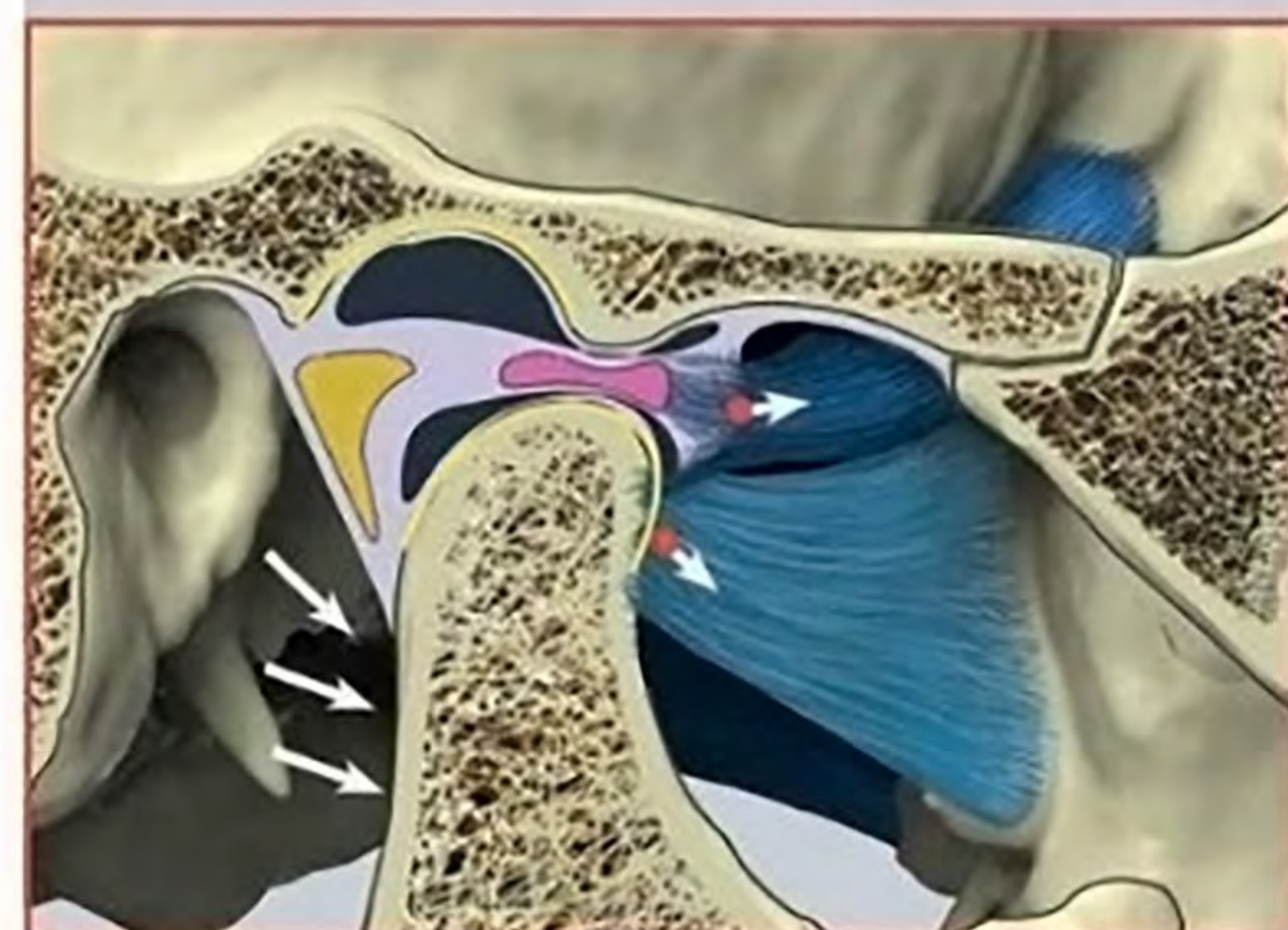

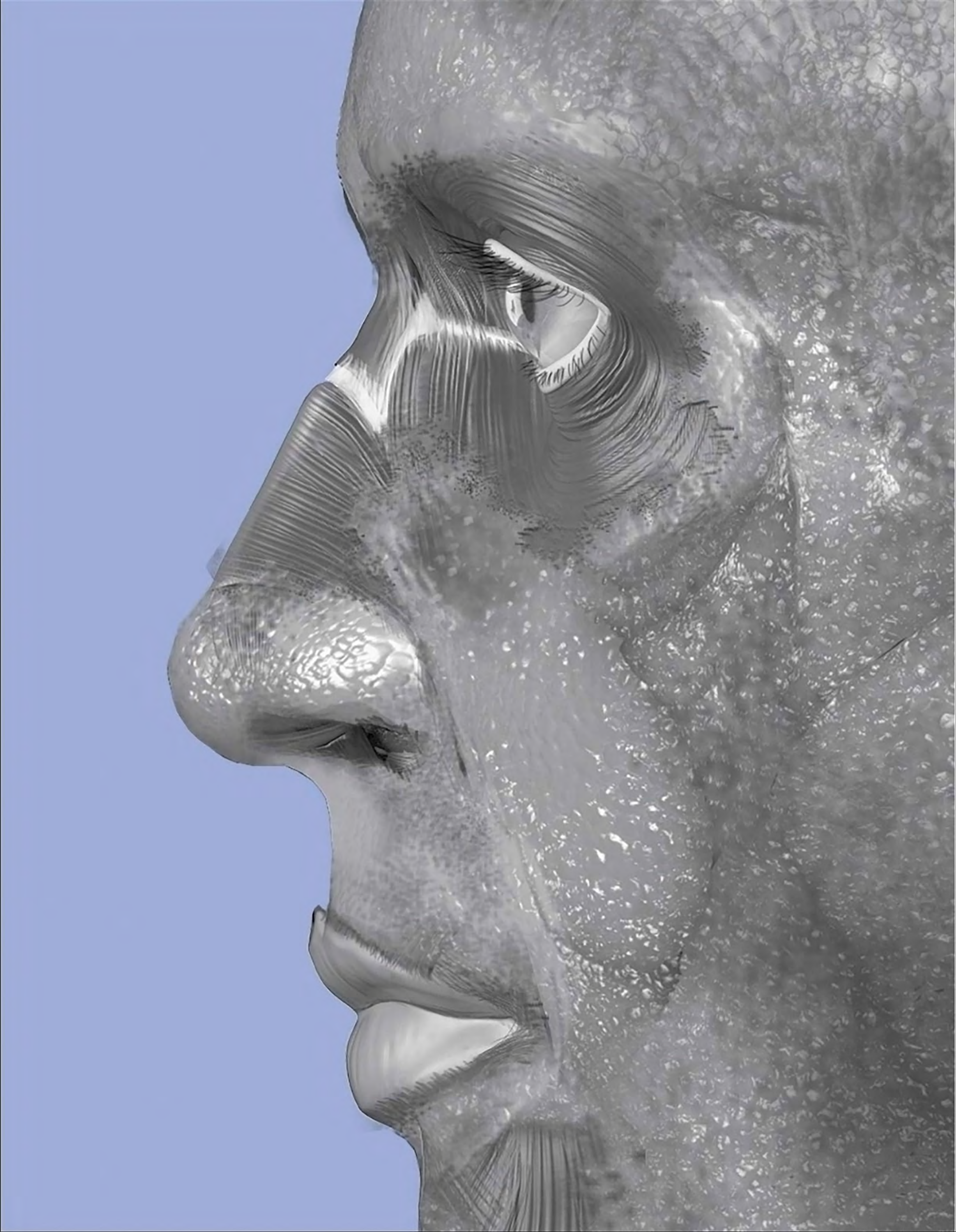

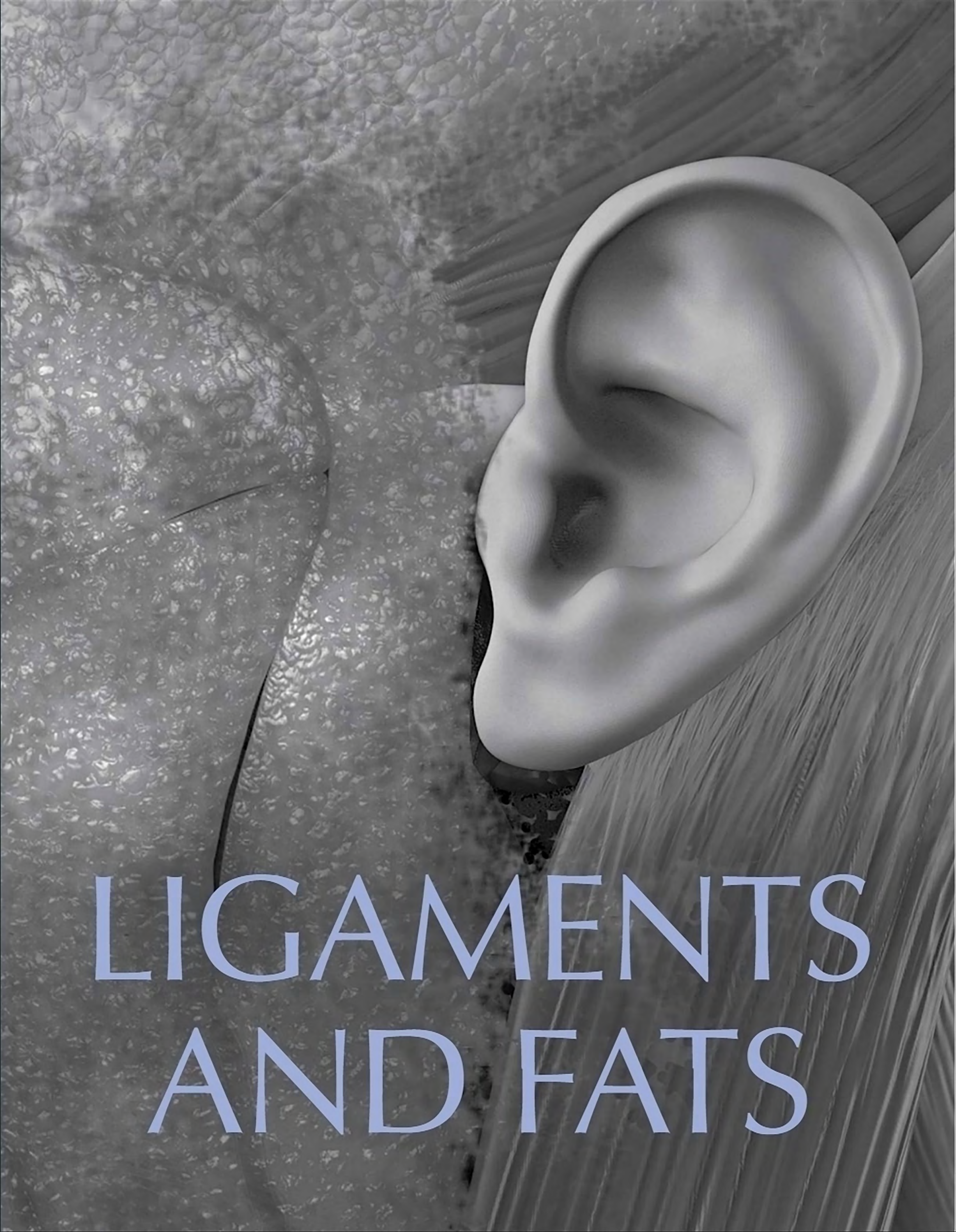

LIGAMENTS AND FATS

SOFT TISSUES OF THE FACE

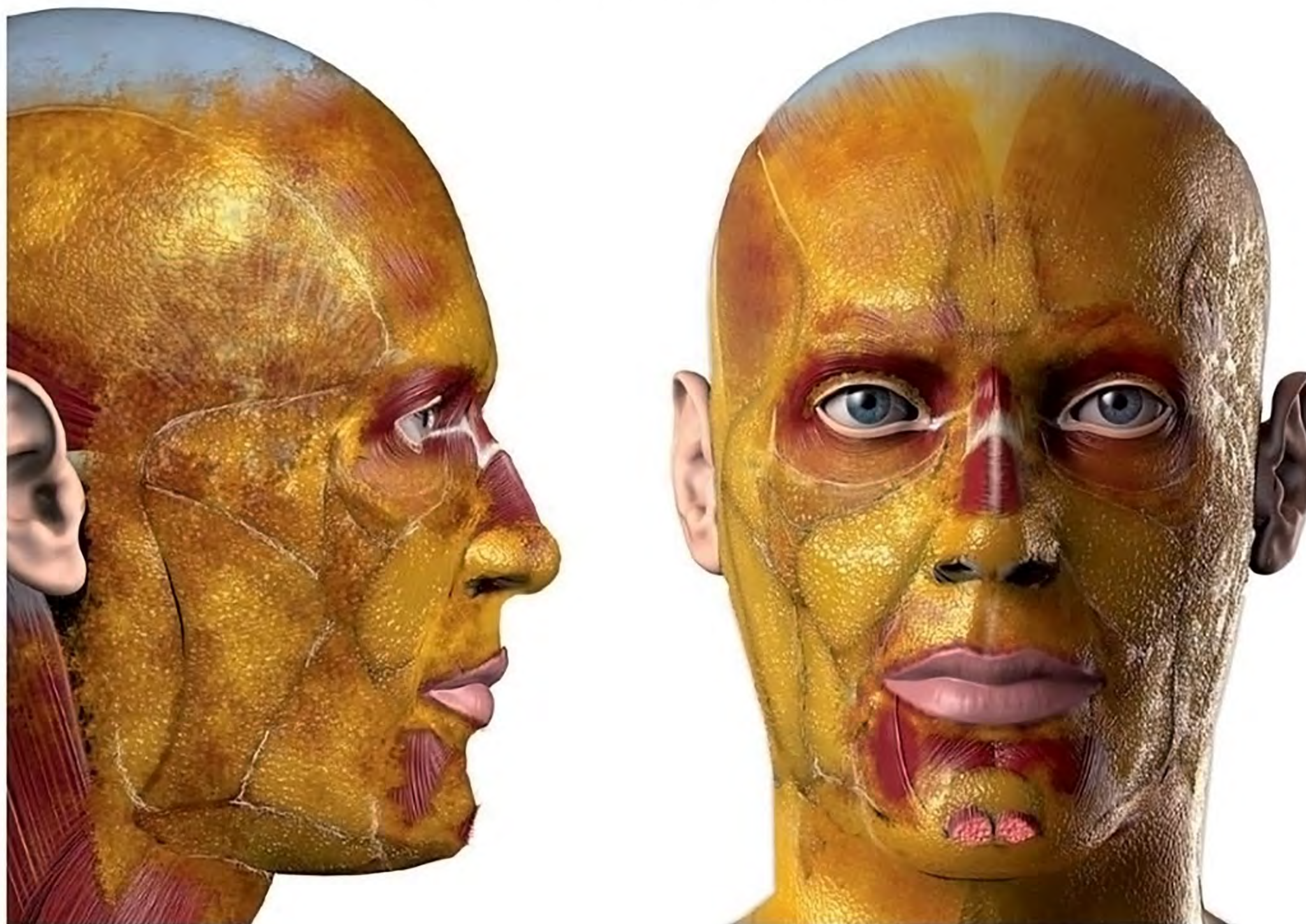

THE SOFT TISSUES OF THE FACE ARE ARRANGED IN A SERIES OF LAYERS: **SKIN (1)**, **SUBCUTANEOUS FAT (2)**, **SUPERFICIAL FASCIA**, INCLUDING **PLATYSMA** AND **SUPERFICIAL MUSCULOAPONEUROTIC SYSTEM (SMAS) (3)**, **DEEP FASCIA**, **FACIAL MIMETIC MUSCULATURE (4)**, **DEEP MUSCLE (5)**, **DEEP FAT (6)**, AND **BONE (7)**.

THE **RETAINING LIGAMENTS (8)** OF THE FACE ARE IMPORTANT IN UNDERSTANDING OF THE ARCHITECTURE AND CONTOURS OF FACIAL EXPRESSION, WHERE DYNAMIC WRINKLING AND THE PROCESS OF FACIAL AGING OCCURS. THEY ARE LOCATED IN FIXED ANATOMIC LOCATIONS WHERE THEY SEPARATE FACIAL SPACES AND FAT. THE **SUPERFICIAL EXTENSIONS (9)** FORM SUBCUTANEOUS SEPTAE THAT DELINEATE AND SEPARATE THESE FACIAL FAT COMPARTMENTS OR "FAT PADS". THE DESCRIPTION OF RETAINING LIGAMENTS ARE VARIABLE IN THE LITERATURE DUE TO DIFFERENT INTERPRETATIONS OF ANATOMY, INDIVIDUAL GENETIC FACTORS, SEVERAL CLASSIFICATIONS OF WHAT CONSTITUTES A RETAINING LIGAMENT, AND THEIR LOCATION.

FACIAL FAT

TRADITIONALLY, FACIAL FAT IS BROADLY DIVIDED INTO **SUPERFICIAL** AND **DEEP LAYERS** RELATIVE TO THE **SUPERFICIAL MUSCULOAPONEUROTIC SYSTEM (SMAS) (3)** AND **MIMETIC MUSCLES (4)**.



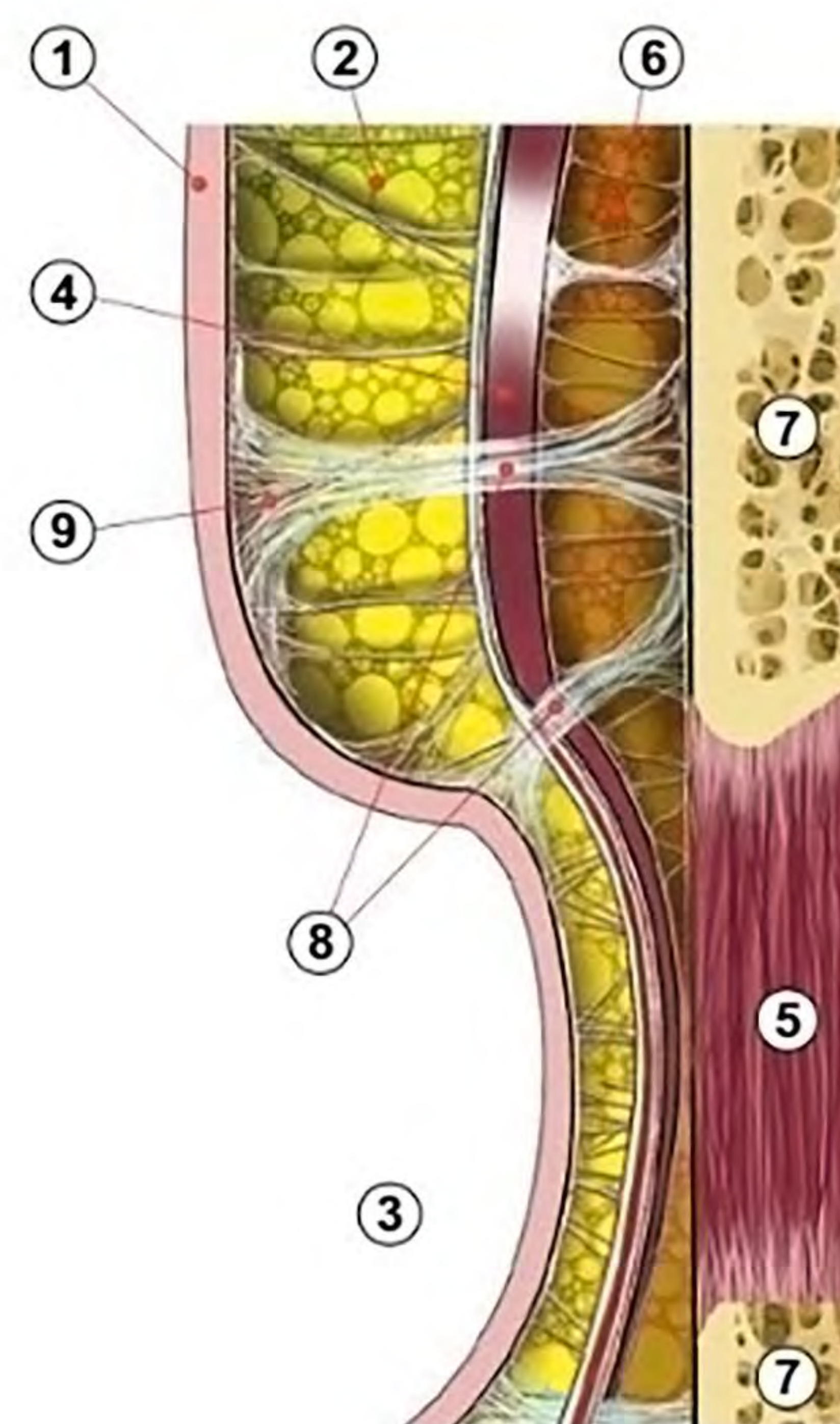

SOFT TISSUES OF THE FACE

MAJOR SUBCUTANEOUS FAT COMPARTMENTS OF THE FACE



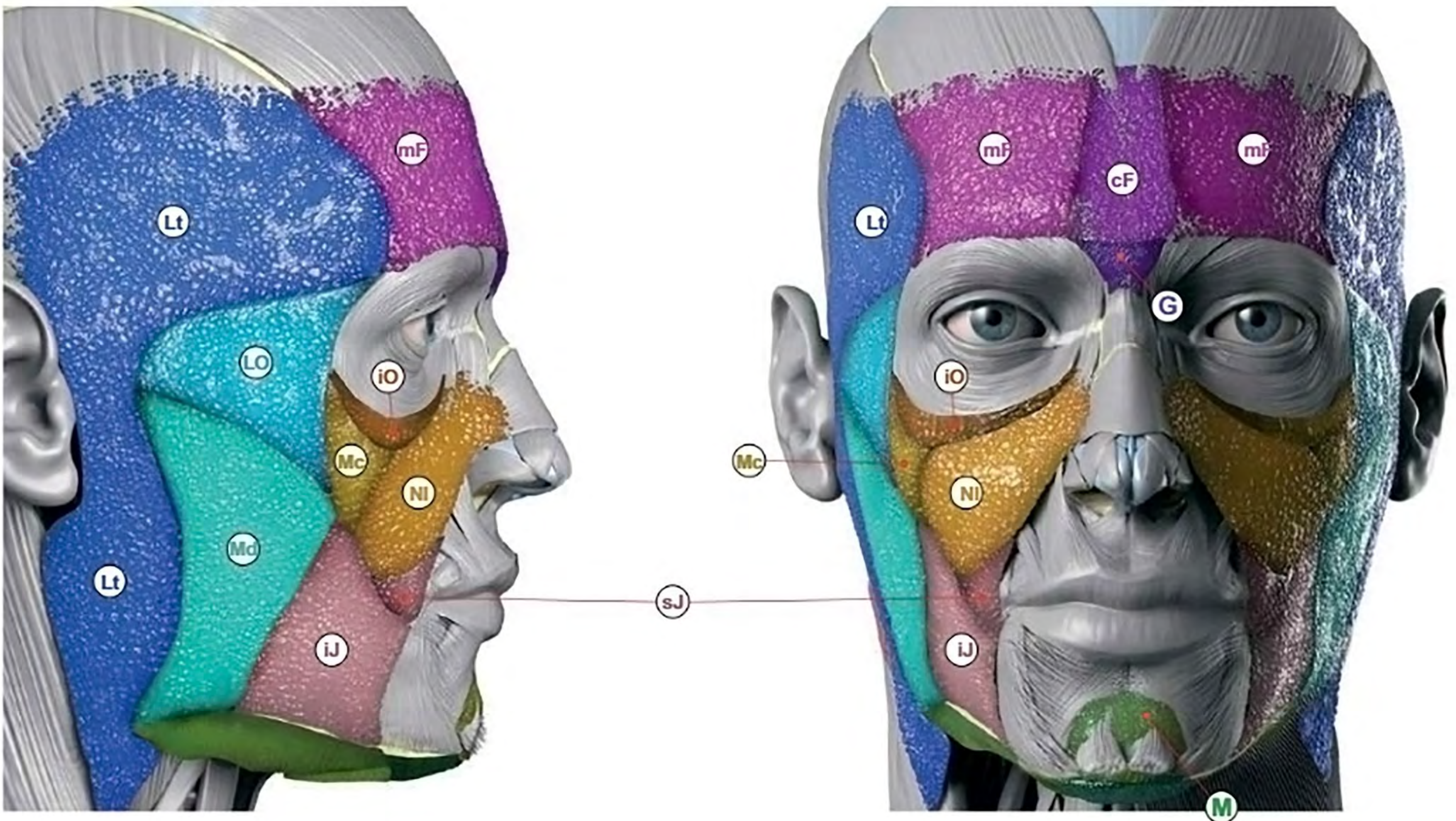

mF	MIDDLE FOREHEAD
cF	CENTRAL FOREHEAD
G	GLABELLA
iO	INFRAORBITAL
Mc	MEDIAL CHEEK
NI	NASOLABIAL
Lt	LATERAL TEMPORAL
LO	LATERAL ORBITAL
Md	MIDDLE CHEEK
sJ	SUPERIOR JOWL
iJ	INFERIOR JOWL
mJ	SUBMANDIBULAR JOWL
M	MENTAL
iM	INFERIOR MENTAL
sM	SUBMENTAL

SOFT TISSUES OF THE FACE

DEEP FAT COMPARTMENTS OF THE FACE



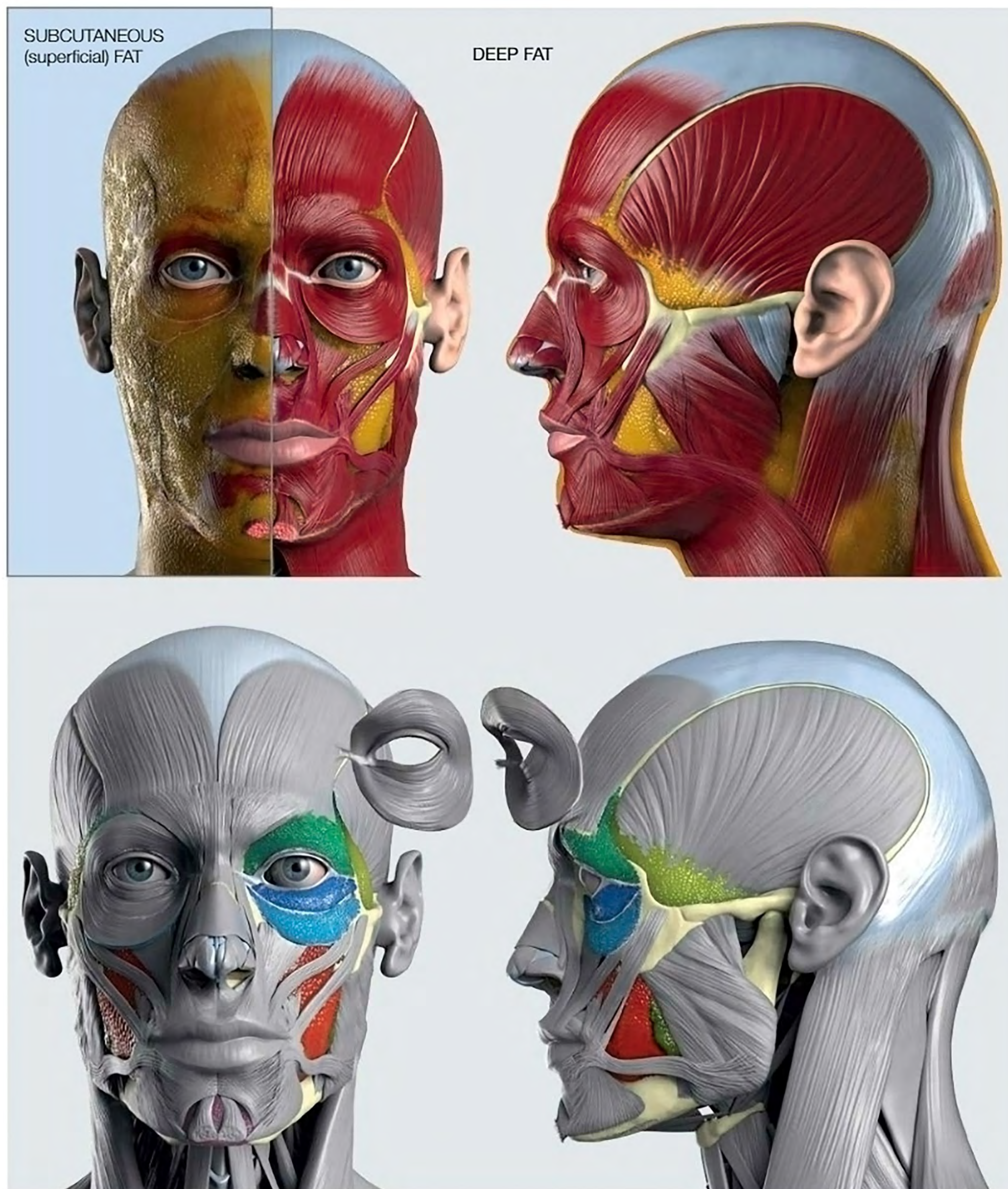

SOFT TISSUES OF THE FACE

DEEP FAT COMPARTMENTS OF THE FACE



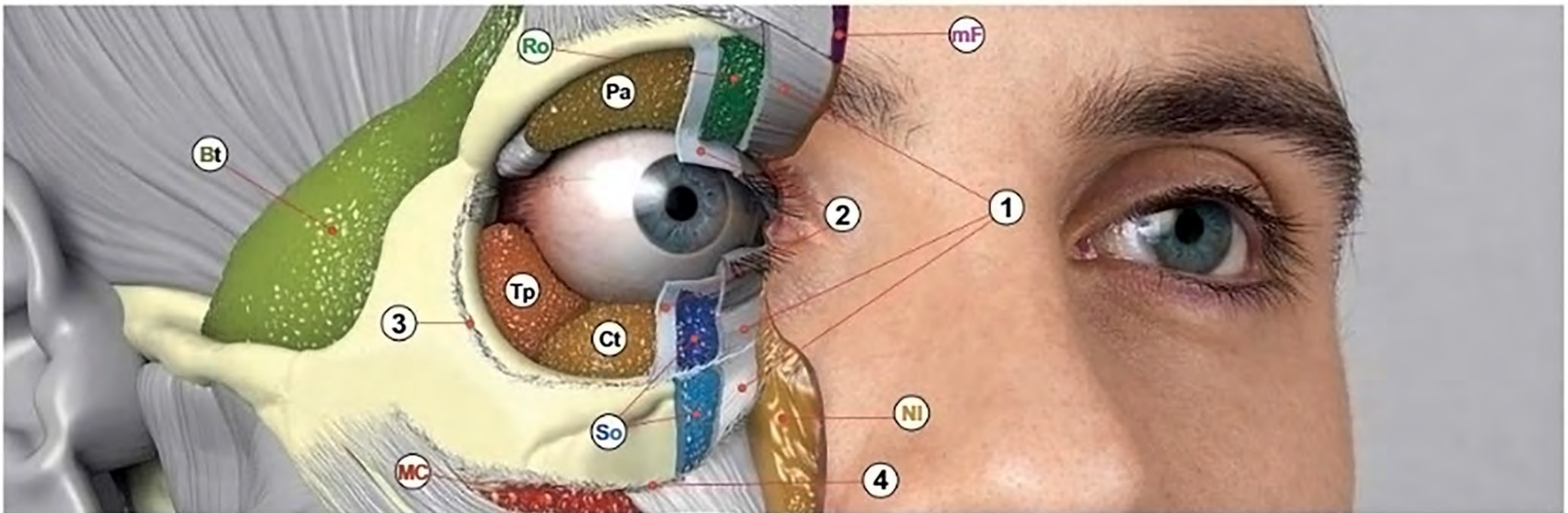

SUBCUTANEOUS FACIAL FAT

- NI** NASOLABIAL fat pad
- mF** MIDDLE FOREHEAD

DEEP FACIAL FAT

- Ro** RETRO-ORBICULARIS OCULI FAT PAD (ROOF)
- So** SUB-ORBICULARIS FAT PADS (SOOF)
- Bt** BUCCAL FAT PAD (temporal extension)
- Bb** BUCCAL FAT PAD (buccal extension)
- MC** MIDDLE CHEEK FAT PAD
- dM** DEEP MENTAL FAT PAD

DEEP ORBITAL FAT

- Pa** PREAPONEUROTIC FAT PAD
- Tp** CENTRAL FAT PAD
- Ct** TEMPORAL FAT PAD

COMPARTMENT BOUNDARIES AND LAYERS

- 1** ORBICULARIS OCULI MUSCLE
- 2** ORBITAL SEPTUM
- 3** ORBITOMALAR LIGAMENT
- 4** ZYGOMATIC-CUTANEOUS LIGAMENT



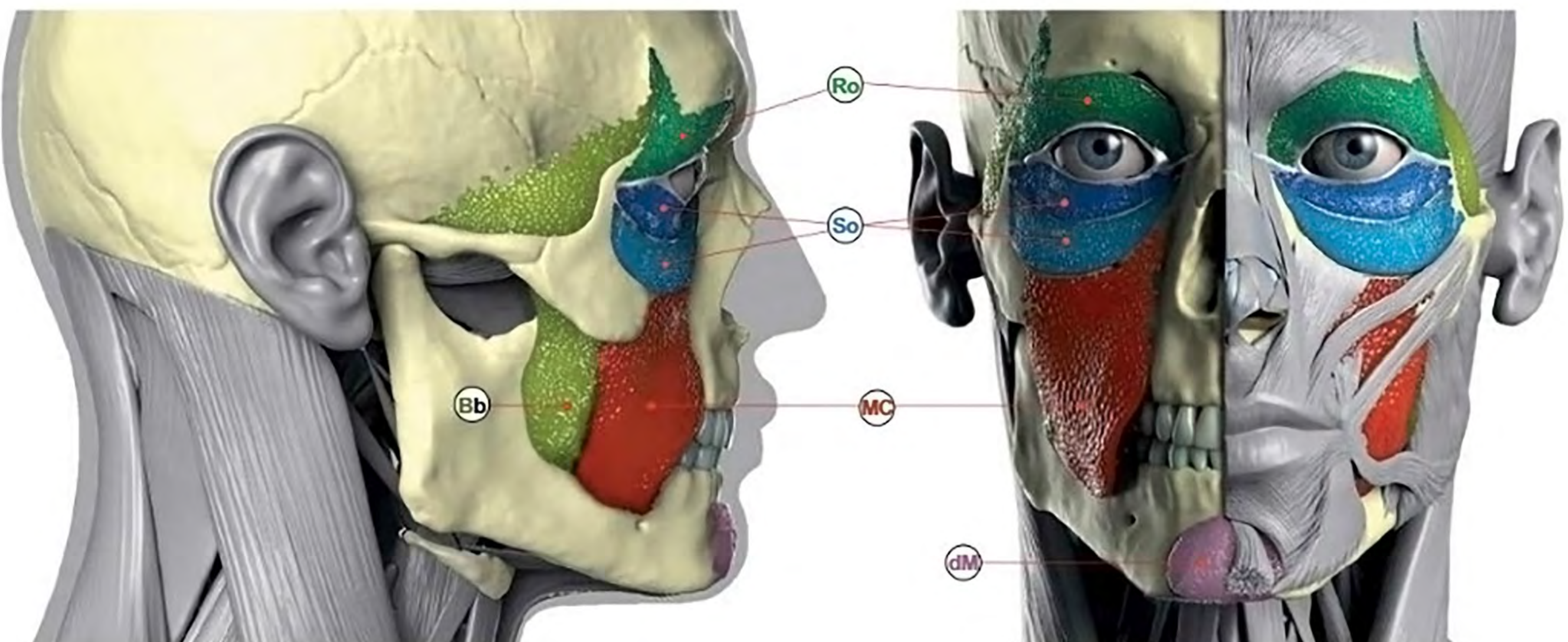

CONNECTIVE TISSUES OF THE FACE



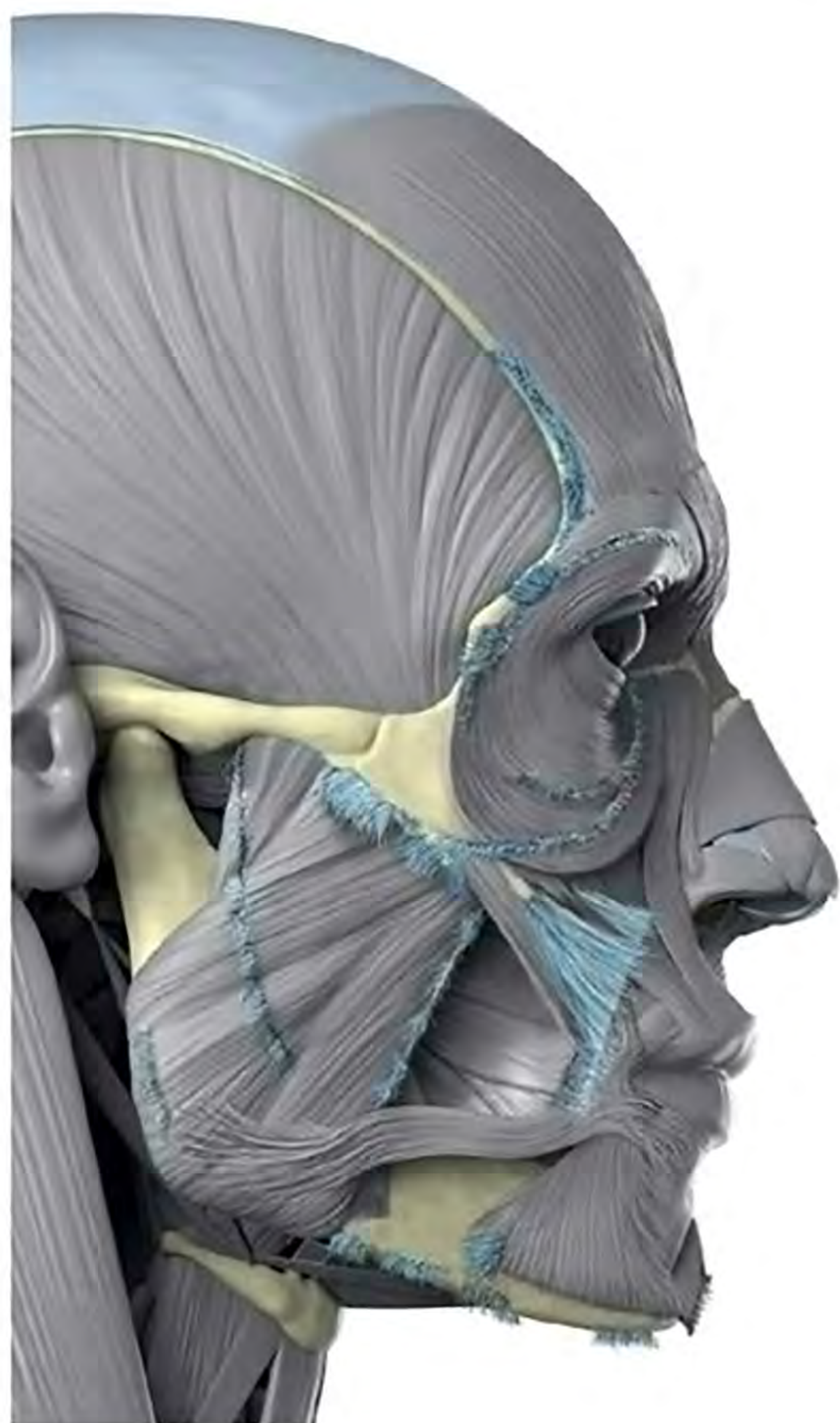

CONNECTIVE TISSUE SERVES TO SUPPORT OTHER TISSUES OF THE BODY AND APPEARS IN THE FORM OF THE **SUPERFICIAL MUSCULAR APONEUROTIC SYSTEM (SMAS)** AND THE RETAINING LIGAMENTS. THERE ARE TWO TYPES OF LIGAMENTS – **TRUE LIGAMENTS** AND **FALSE LIGAMENTS**.

TRUE LIGAMENTS ARE EASILY IDENTIFIABLE STRUCTURES THAT CONNECT THE SKIN TO THE UNDERLYING PERIOSTEUM (membrane that covers the outer surface of the bone).

FALSE RETAINING LIGAMENTS ARE MORE DIFFUSE CONDENSATIONS OF FIBROUS TISSUE THAT CONNECT SUPERFICIAL AND DEEP FACIAL FASCIA AND SKIN.

THE **ZYGOMATIC LIGAMENT (3)** IS A **TRUE LIGAMENT** THAT CONNECTS THE **INFERIOR BORDER OF THE ZYGOMATIC ARCH** TO THE SKIN AND IS FOUND JUST POSTERIOR TO THE ORIGINS OF THE **ZYGOMATIC MUSCLES**. OTHER IMPORTANT **TRUE LIGAMENTS** INCLUDE THE **ORBICULARIS RETAINING LIGAMENT (1)** WHICH, WHEN THICKENED, RESULTS IN A **LATERAL ORBITAL THICKENING (ot)**. THE **ORBITAL RETAINING LIGAMENTS (1)** ARISE FROM THE INFRA- AND SUPRAORBITAL MARGINS AND PENETRATE THE **ORBICULARIS OCULI MUSCLE**. THE **MANDIBULAR RETAINING LIGAMENT (5)**, WHICH CONNECTS THE MANDIBLE TO THE OVERLYING SKIN, CAN ALSO THICKEN, GIVING RISE TO THE **LABIOMANDIBULAR**

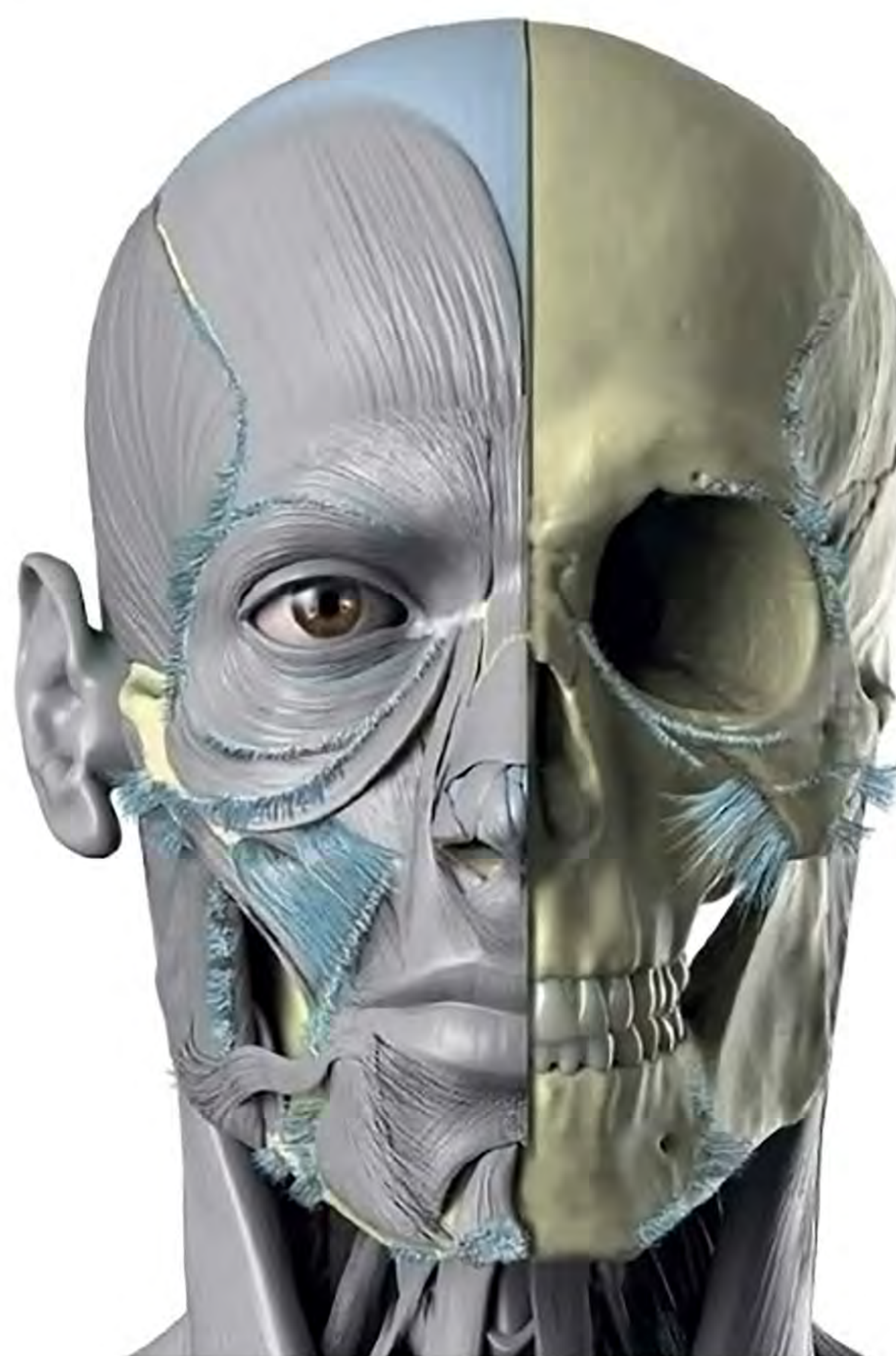

FOLD (Lf) JUST ANTERIOR TO THE CHEEK JOWL. ATTRITION OF THE MASSETERIC LIGAMENTS, SAGGING OF THE BUCCAL AND MIDDLE CHEEK FAT PAD, AND EXPANSION OF THE CONNECTIVE TISSUE SPACE ANTERIOR TO THE MASSETER MUSCLE CONTRIBUTES TO A FULLNESS OF THE Lf WITH AGE.

THE **MASSETER-CUTANEOUS LIGAMENT (ml)** IS AN EXAMPLE OF A FALSE LIGAMENT. IT ARISES FROM THE ANTERIOR BORDER OF THE **MASSETER MUSCLE** AND INSERTS INTO THE **SMAS** AND OVERLAYING SKIN OF THE CHEEK.

THE **MAXILLARY PORTION (4)** OF THE **BUCCOMAXILLARY LIGAMENTS** ORIGINATES FROM THE **ZYGOMATIC-MAXILLARY SUTURE** AND INSERTS INTO THE SKIN OF THE **NASOLABIAL FOLD (nf)**. AMONG THE FALSE LIGAMENTS IS ALSO THE **PLATYSMA-AURICULAR LIGAMENT**, WHICH ARISES FROM THE **SMAS** AND THE **PAROTID-MASSETERIC FASCIA**. THE **SUBCUTANEOUS PAROTID-MASSETERIC SEPTUM (ps)** ORIGINATES FROM THE **SMAS** AND RUNS INTO THE SKIN OF THE CHEEK. THE **BUCCAL PORTION** OF THE **BUCCOMAXILLARY LIGAMENTS (b)** ORIGINATES FROM THE **BUCCAL MUCOSSA**, PENETRATES THE **BUCCINATOR MUSCLE**, AND INSERTS INTO THE SKIN OF THE **NASOLABIAL FOLD (Nf)**.

CONNECTIVE TISSUES OF THE FACE



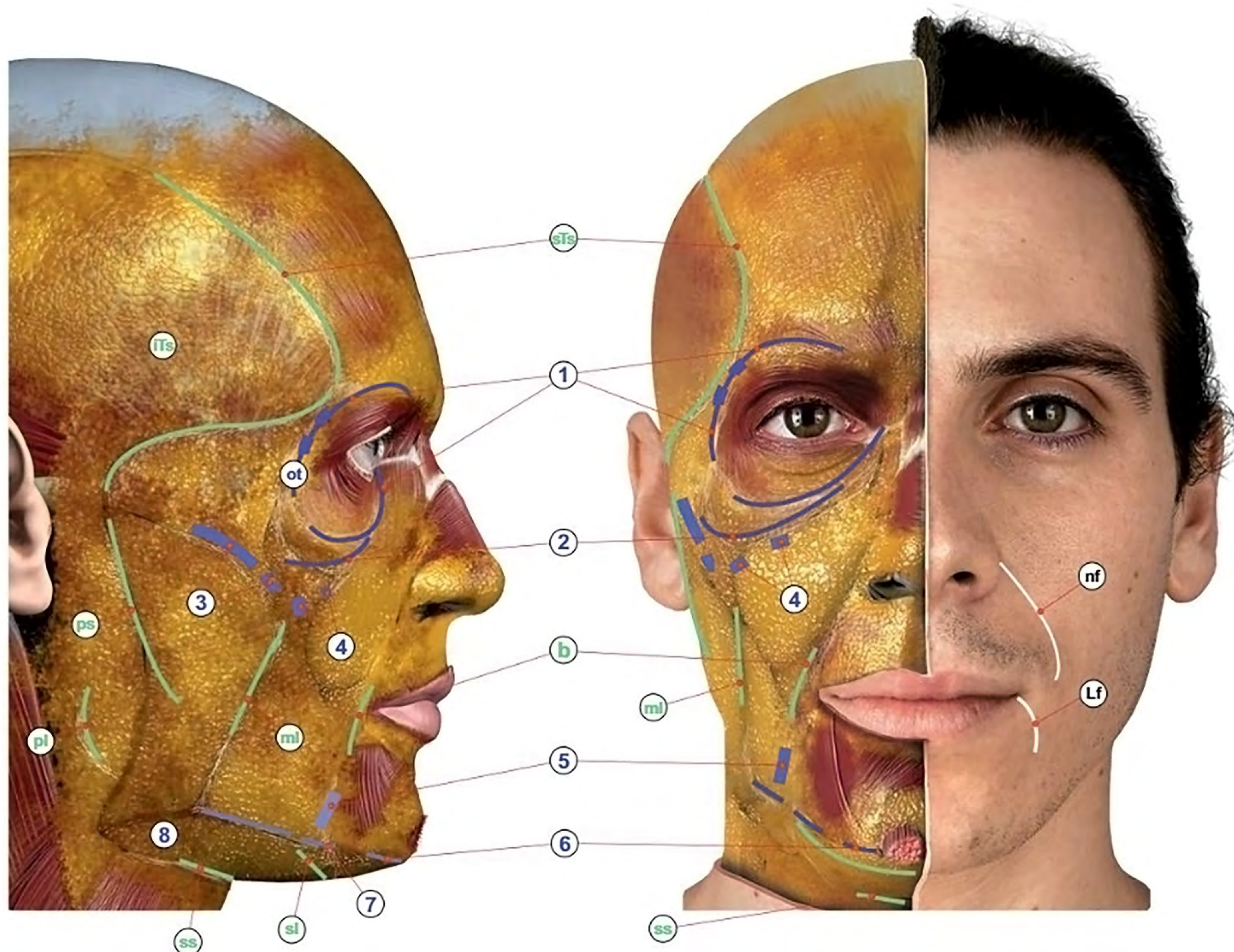

- ① ORBITAL RETAINING LIGAMENT
- ② ZYGOMATIC CUTANEOUS LIGAMENT
- ③ ZYGOMATIC LIGAMENTS
- ④ MAXILLARY PORTION OF THE BUCCOMAXILLARY LIGAMENTS
- ⑤ MANDIBULAR RETAINING LIGAMENT
- ⑥ MENTAL LIGAMENT
- ⑦ MEDIAL MANDIBULAR LIGAMENT
- ⑧ PLATYSMA MANDIBULAR LIGAMENT
- ot LATERAL ORBITAL THICKENING

nf NASOLABIAL FOLD

- sts SUPERIOR TEMPORAL SEPTUM
- its INFERIOR TEMPORAL SEPTUM
- ml MASSETER-CUTANEOUS LIGAMENTS
- b BUCCAL PORTION OF THE BUCCOMAXILLARY LIGAMENTS
- ps PAROTIDOMASSETERIC SUBCUTANEOUS SEPTUM
- pl PLATYSMA-AURICULAR LIGAMENT
- sl SUBMENTAL LIGAMENT
- ss SUPRAHYOID SEPTUM

Lf LABIOMANDIBULAR FOLD





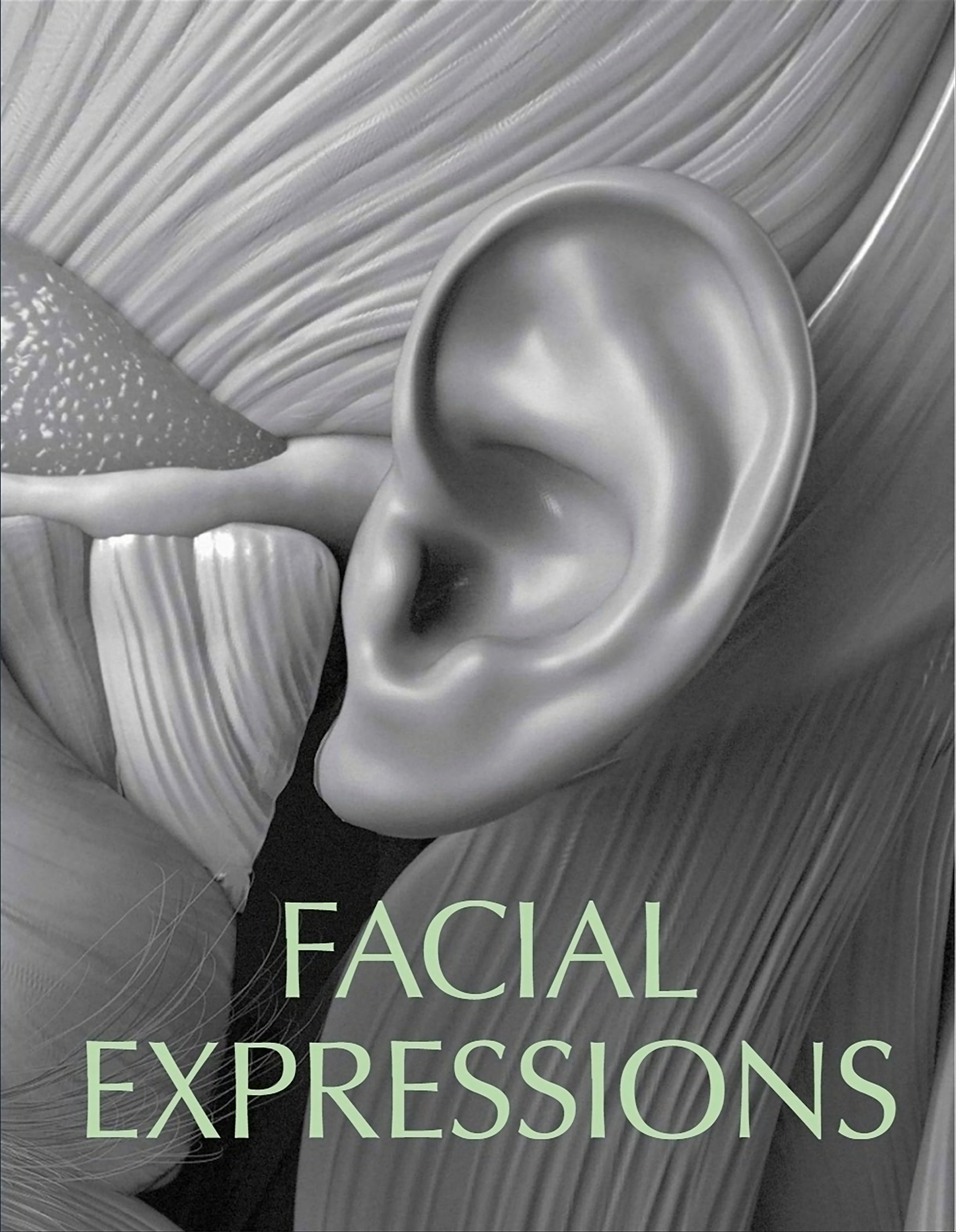

FACIAL EXPRESSIONS

FACIAL EXPRESSIONS

SMILE: ACTION UNITS 6+12+25

ZYGOMATICUS MAJOR, **ORBICULARIS OCULI** (orbital portion),
DEPRESSOR LABII INFERIORIS, **ORBICULARIS ORIS**



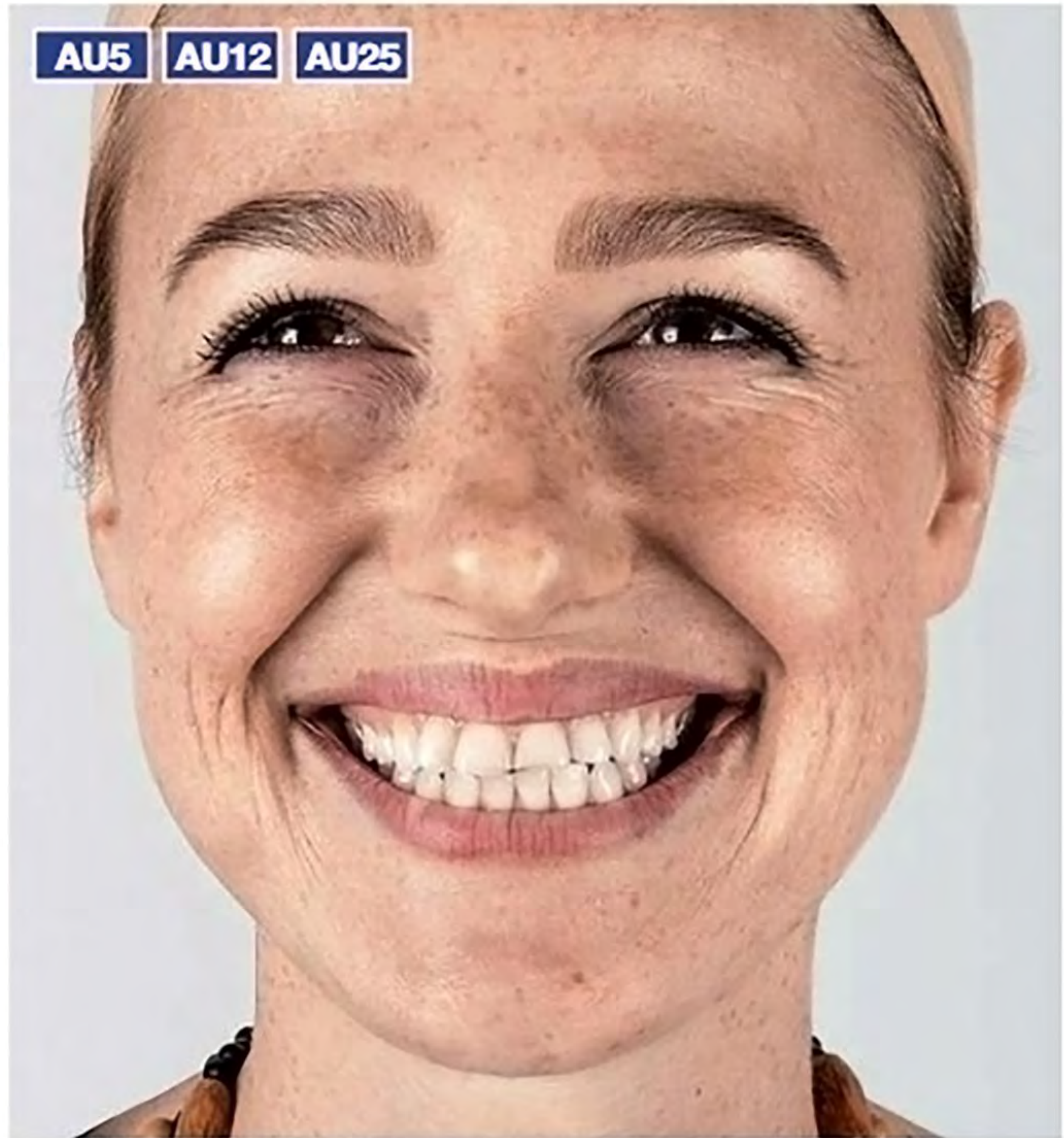

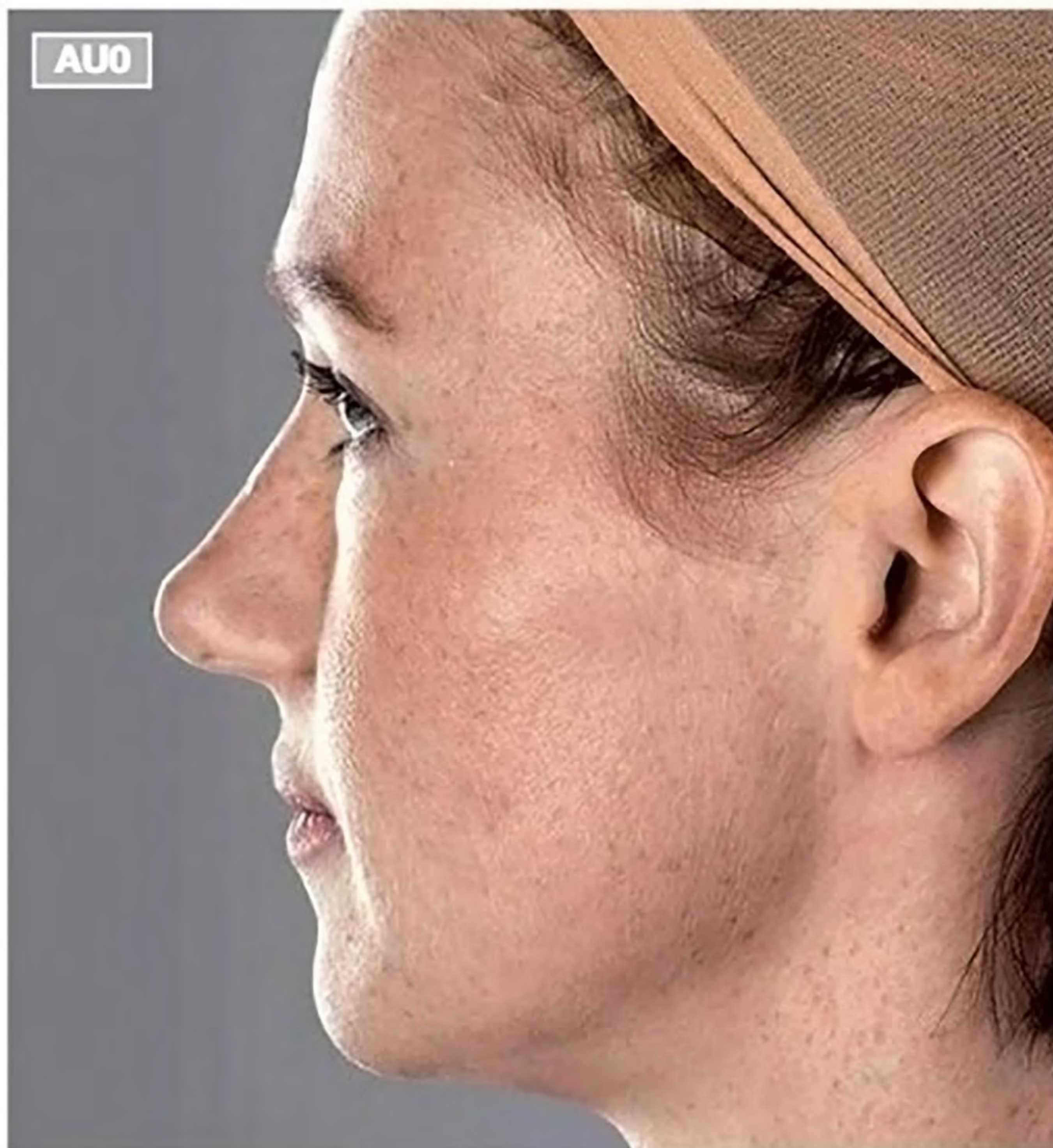

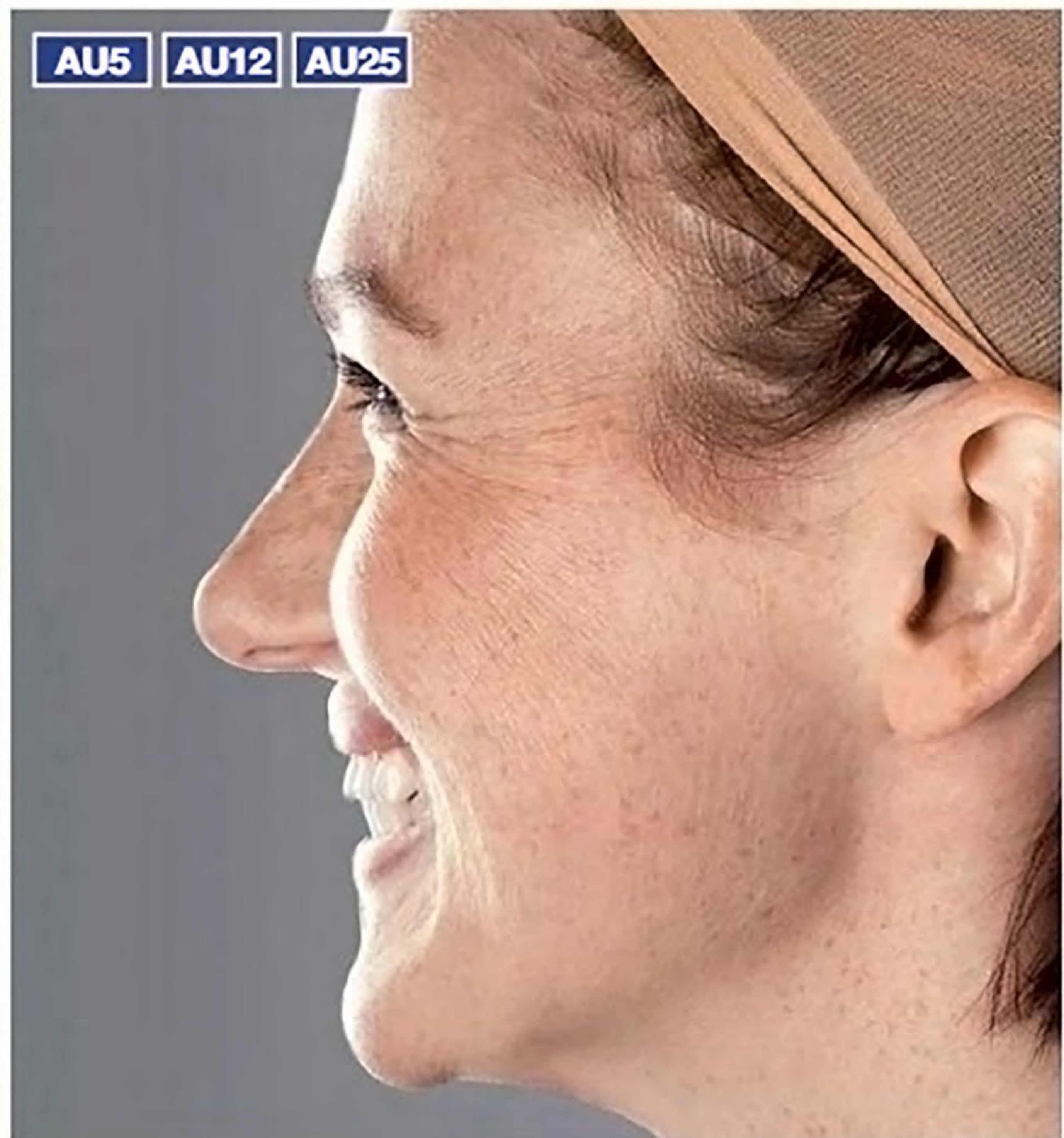

FACIAL EXPRESSIONS

SMILE: ACTION UNITS 6+12+25

ZYGOMATICUS MAJOR, **ORBICULARIS OCULI** (orbital portion),
DEPRESSOR LABII INFERIORIS, **ORBICULARIS ORIS**



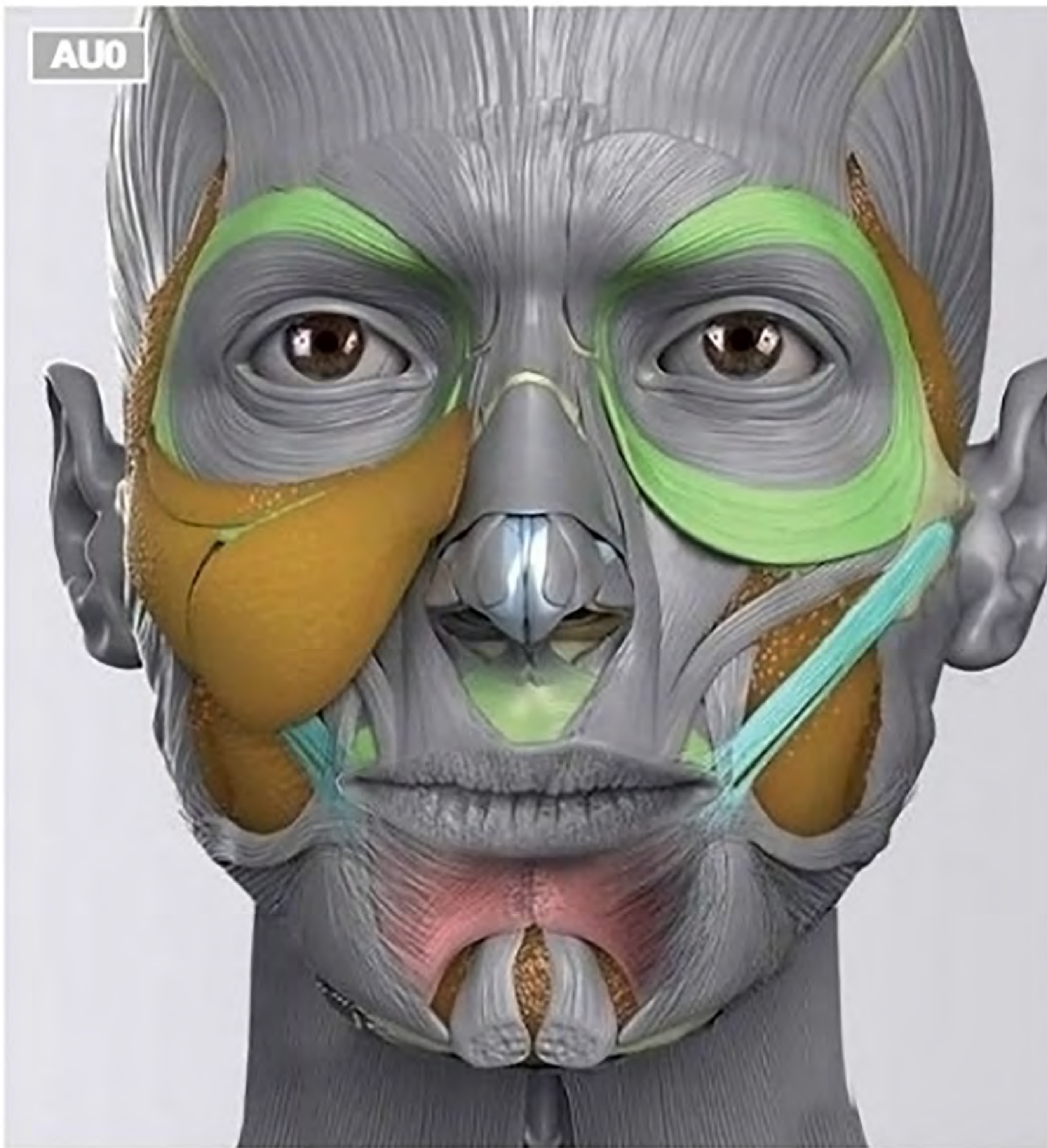

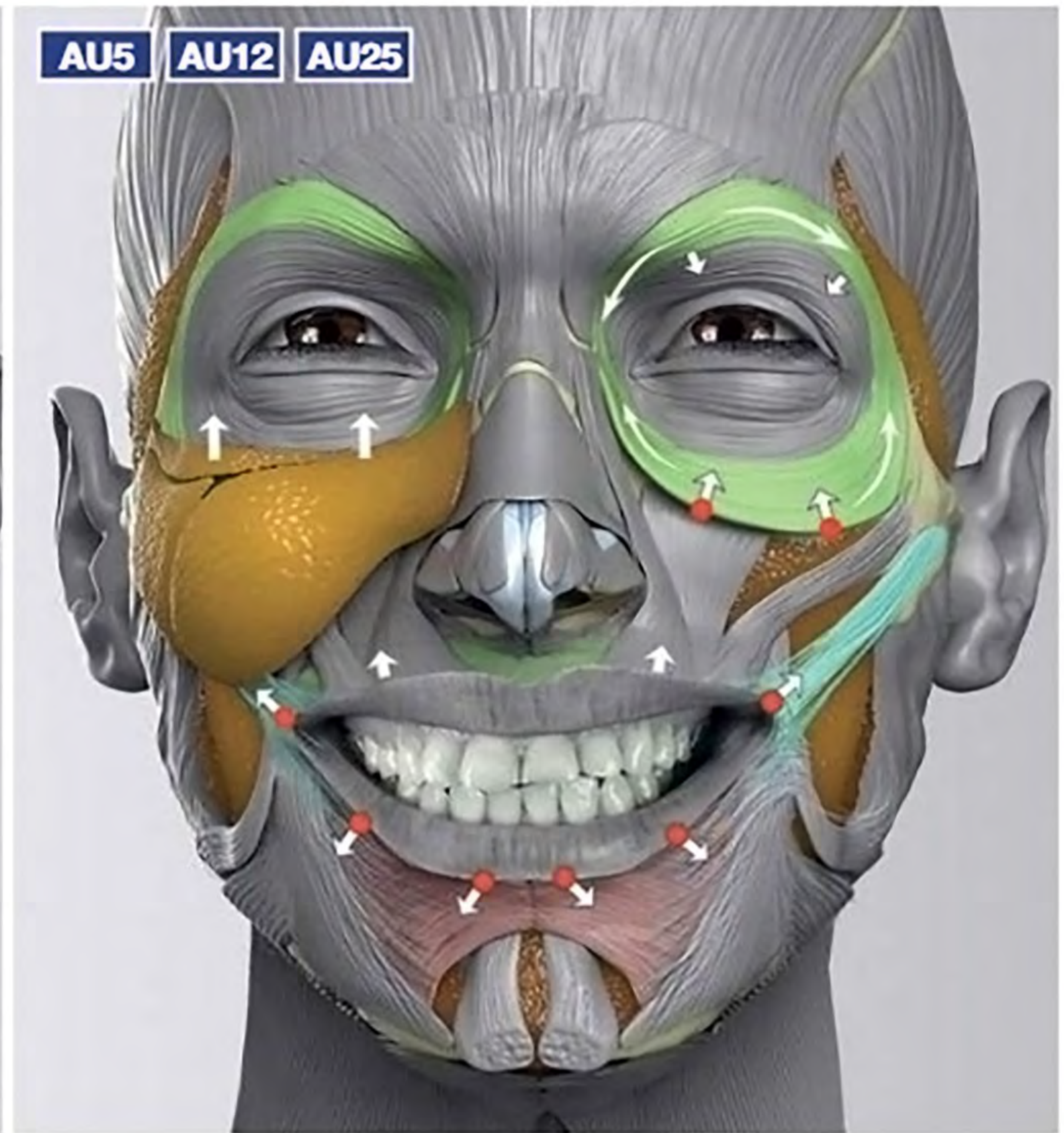

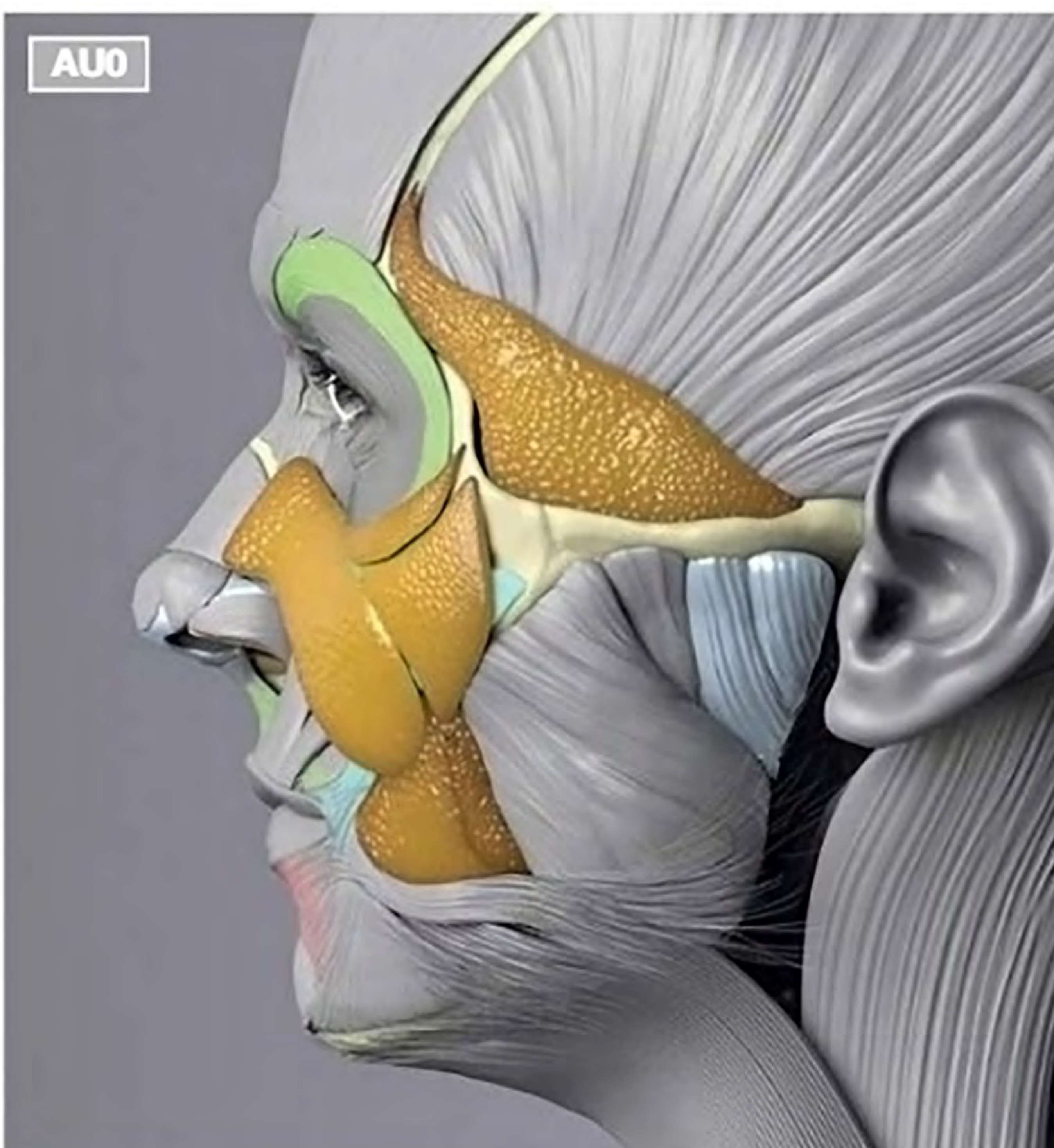

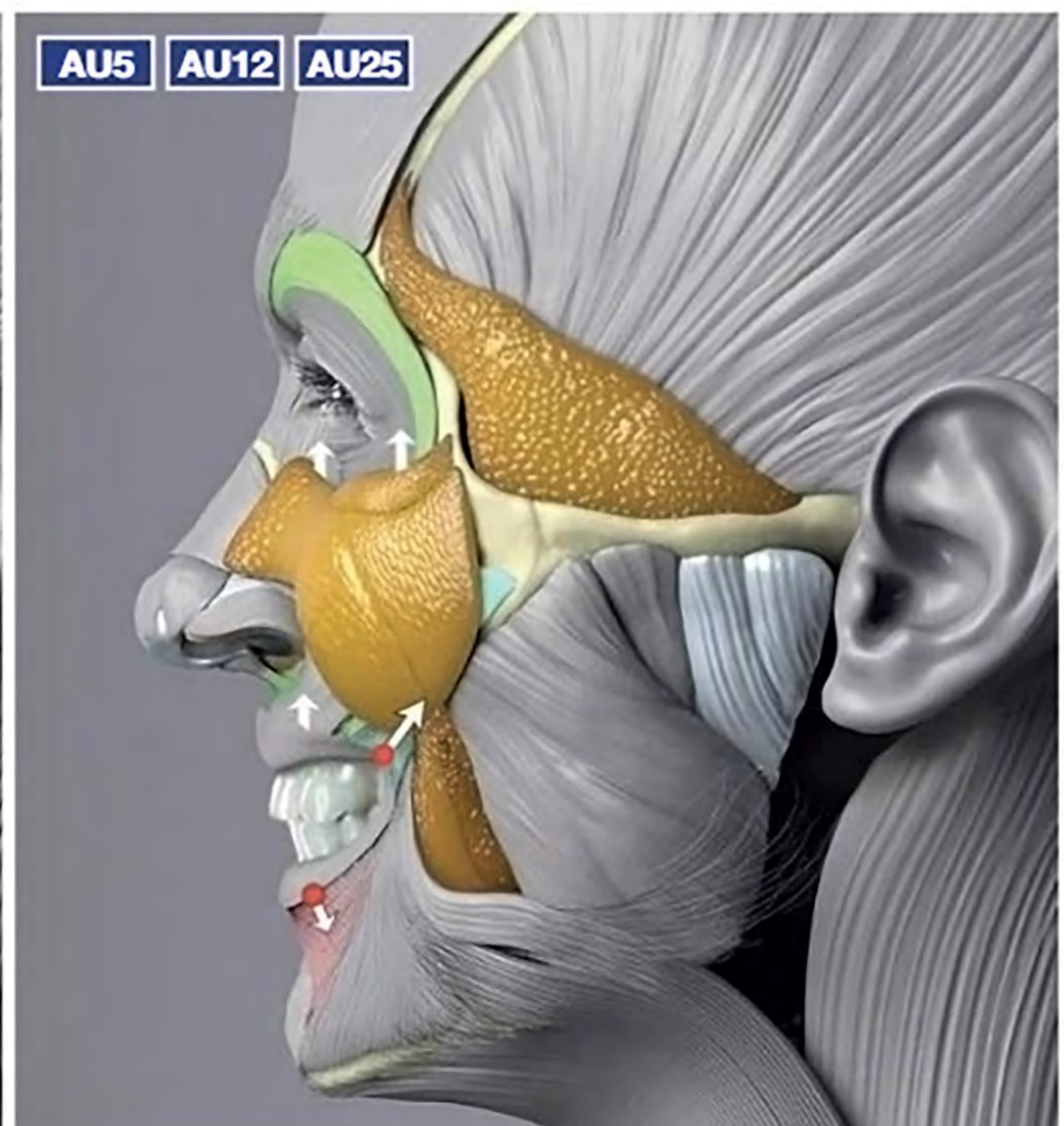

FACIAL EXPRESSIONS

SMILE

AU6 AU12



AU6 AU12 AU25 AU26



FACIAL EXPRESSIONS

SMILE

AU6 AU12



AU6 AU12 AU25



FACIAL EXPRESSIONS

SMILE

AU6 AU12 AU25 AU26



AU6 AU12 AU25



FACIAL EXPRESSIONS

SMILE

AU6 AU12 AU25



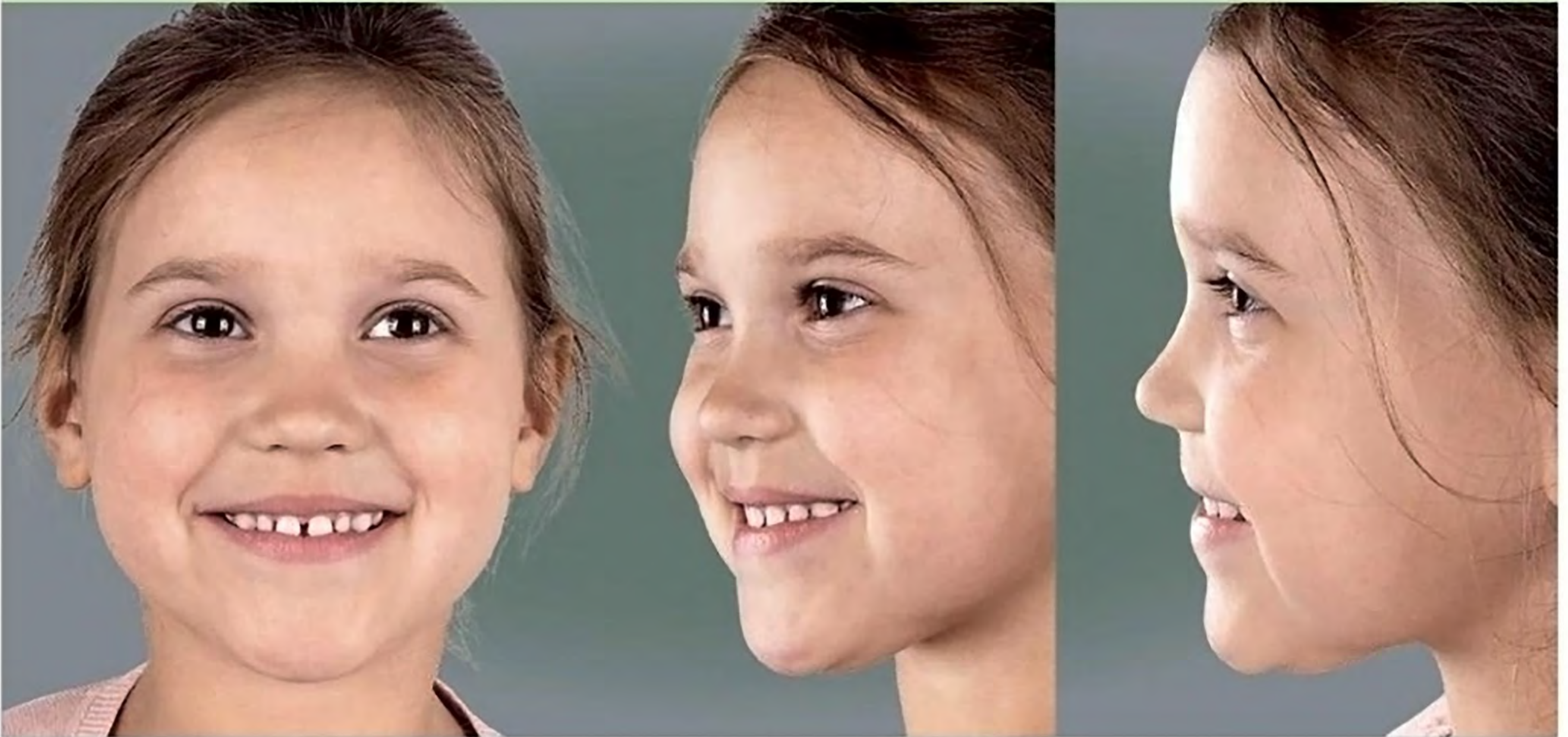

AU6 AU12



FACIAL EXPRESSIONS

SMILE

AU6 AU12 AU25 AU26



AU6 AU12 AU25



FACIAL EXPRESSIONS

SMILE

AU12 AU25



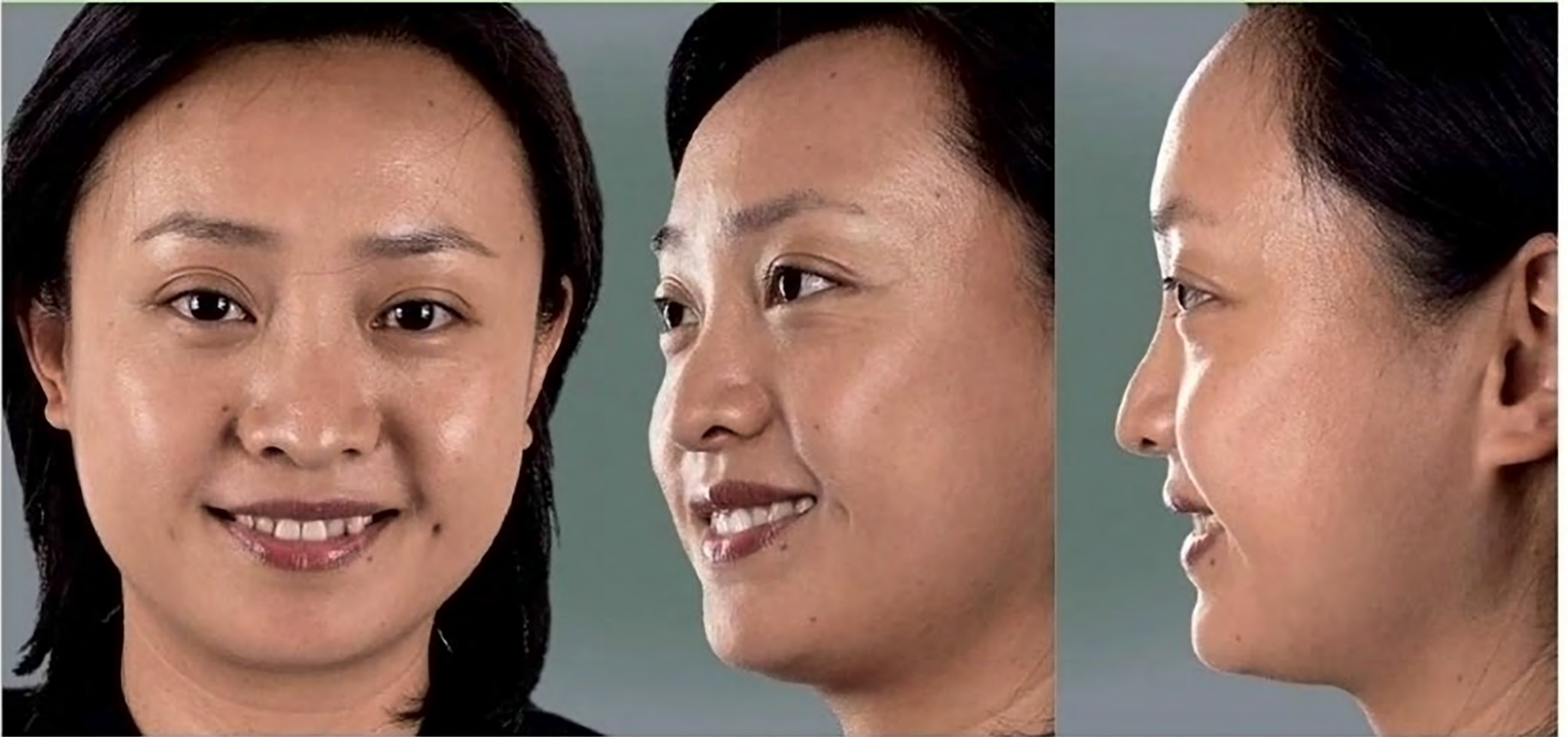

AU6 AU12 AU25



FACIAL EXPRESSIONS

SMILE

AU6 AU12 AU25



AU6 AU12 AU25 AU26



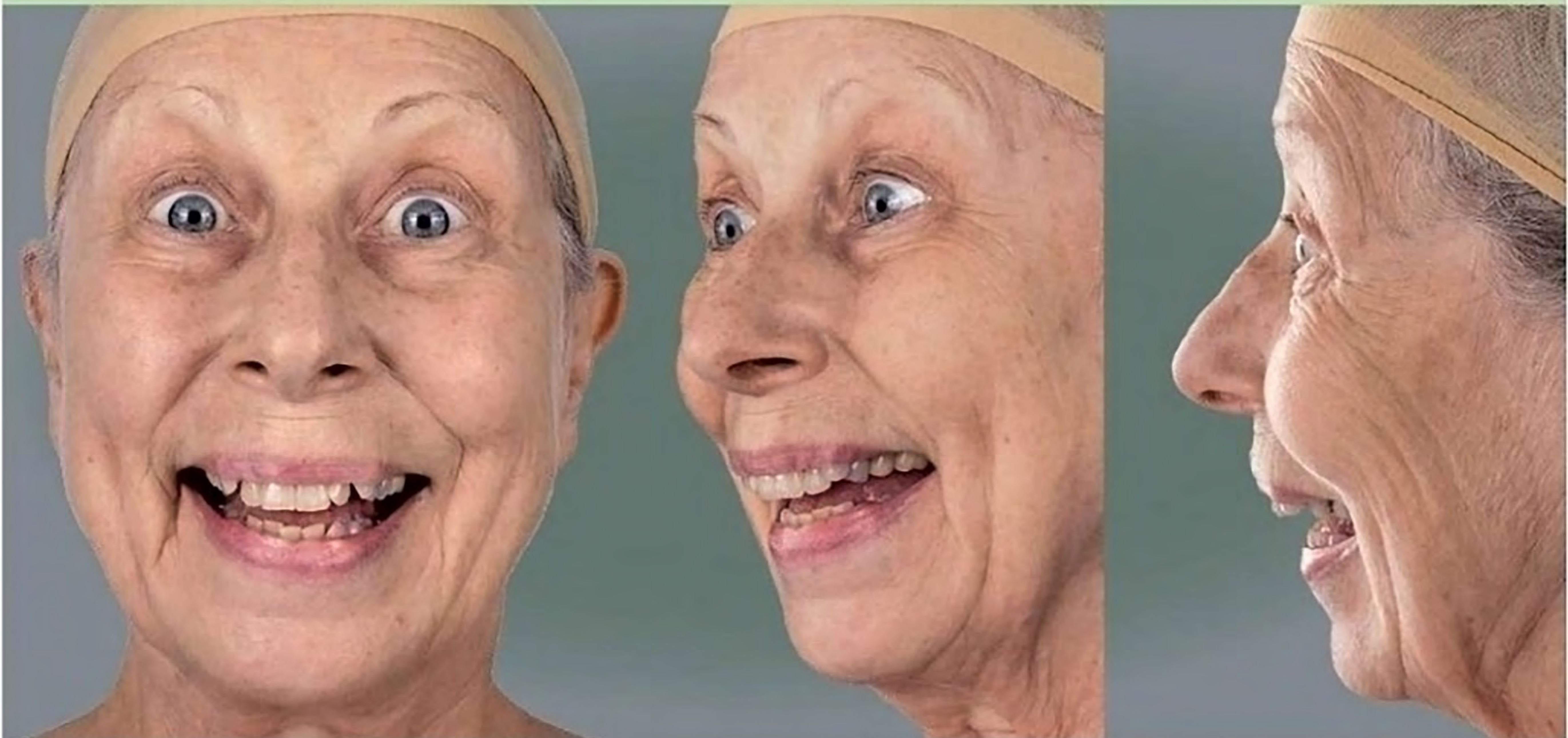

FACIAL EXPRESSIONS

SMILE

AU6 AU12 AU25



AU6 AU12

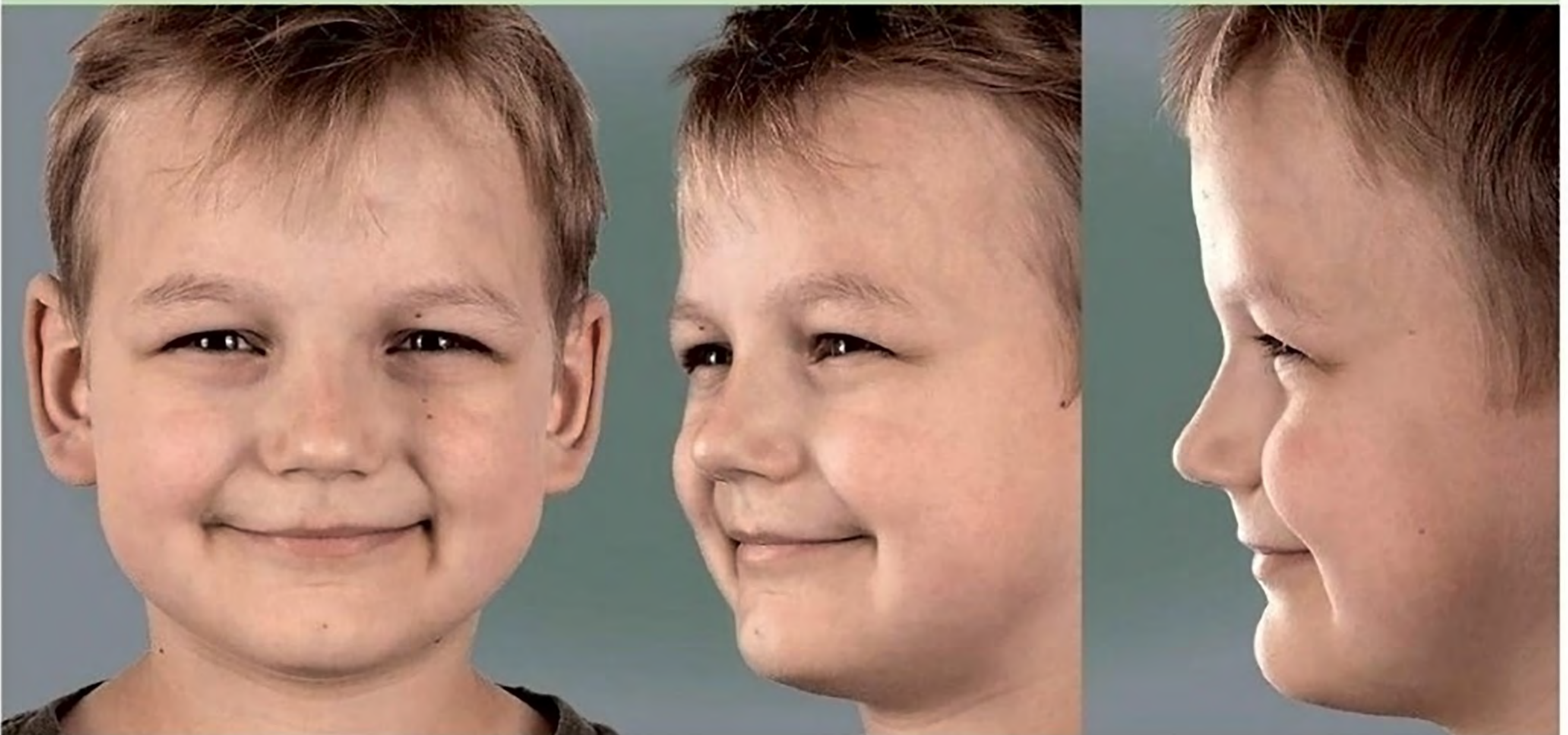

FACIAL EXPRESSIONS

RAGE: ACTION UNITS 9+6+4+25+26

CONTRACTED: **LEVATOR LABII SUPERIORIS ALAEQUE NASI**, **CORRUGATOR SUPERCILII**, **PROCERUS**, **DEPRESSOR SUPERCILII**, **ORBICULARIS OCULI (ORBITAL PORTION)**, **DEPRESSOR LABII INFERIORIS**, **LATERAL PTERYGOID**

RELAXED: TEMPORALIS, MASSETER, MEDIAL PTERYGOID MUSCLES AND ORBICULARIS ORIS

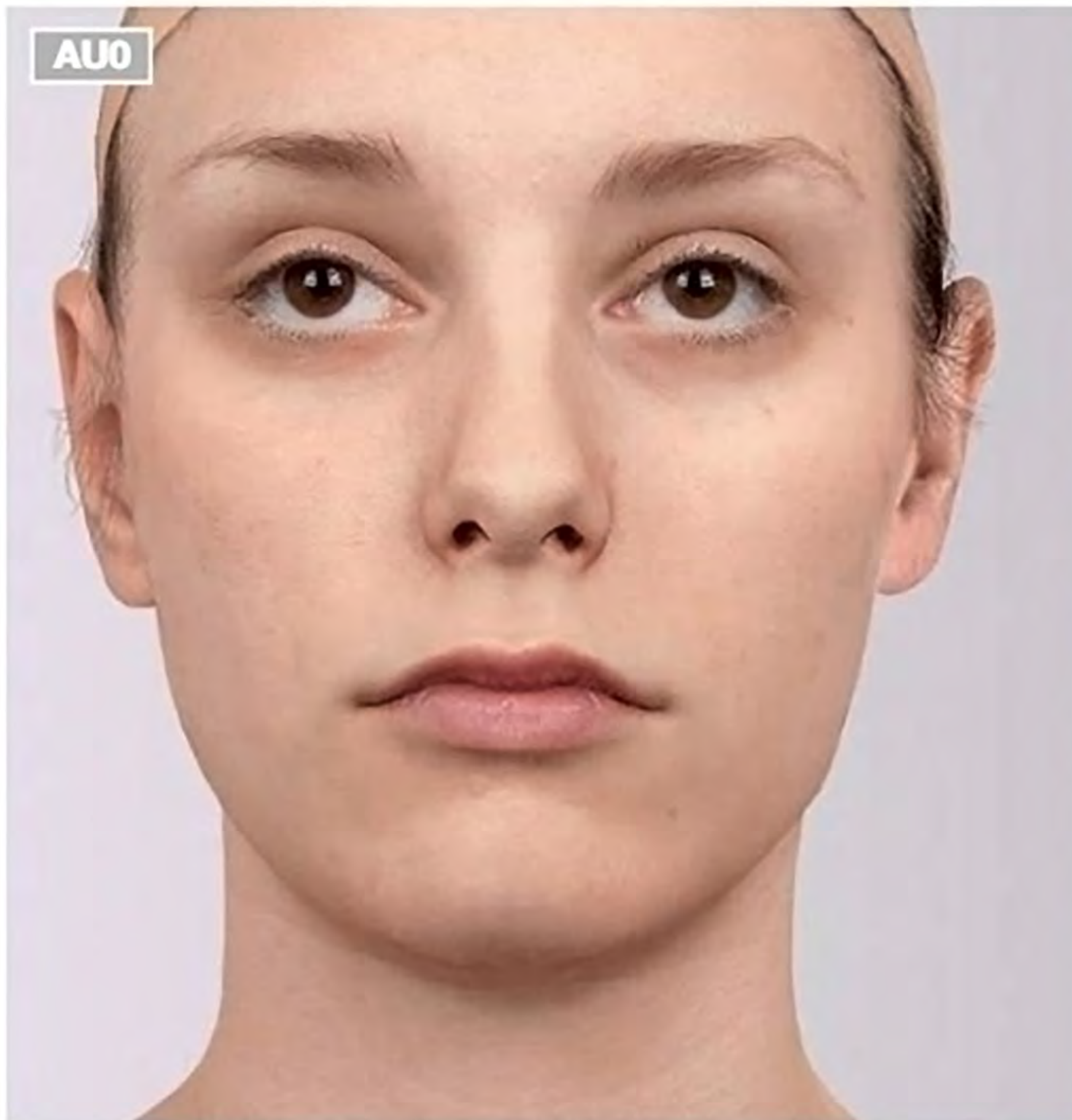

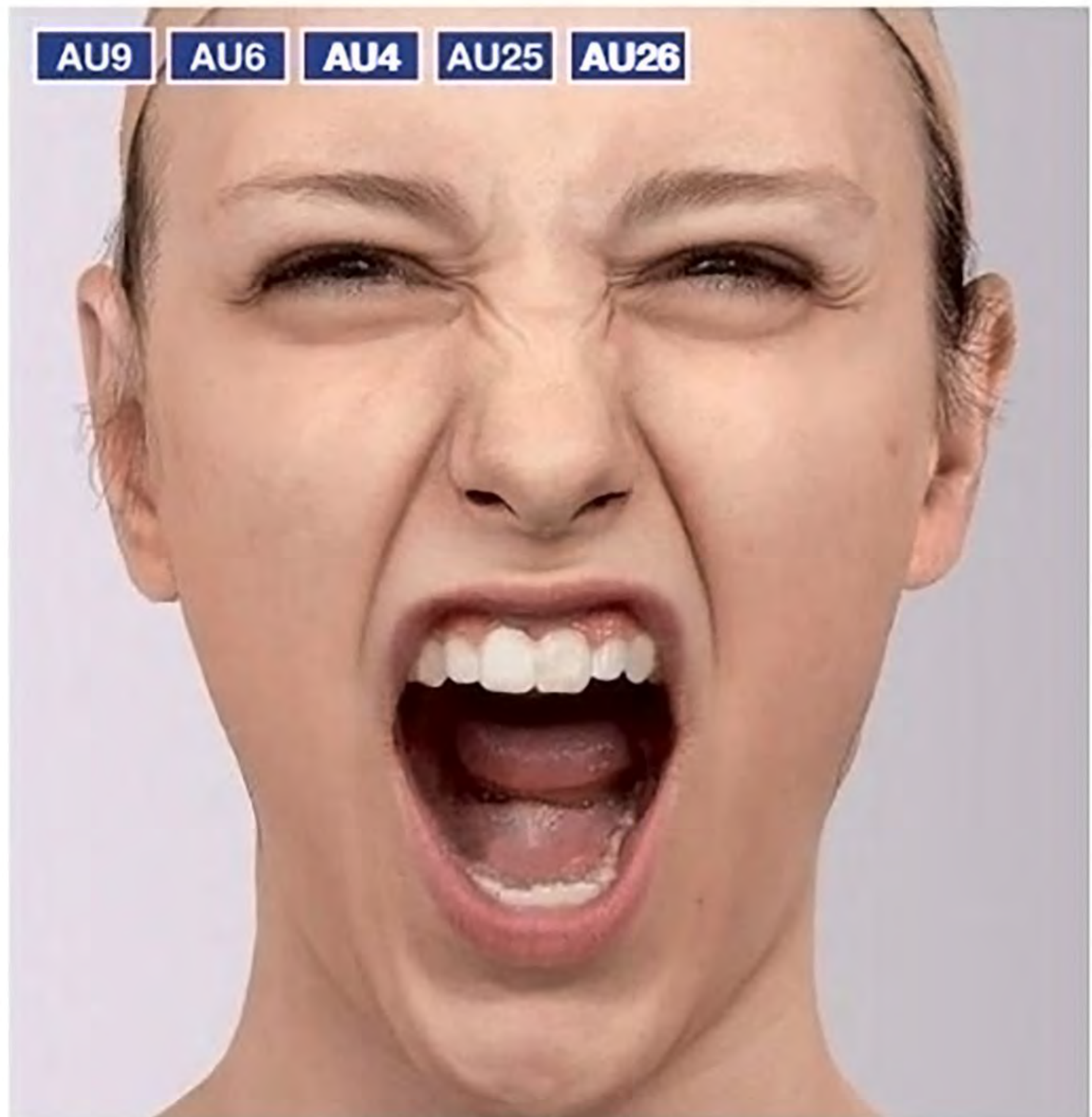

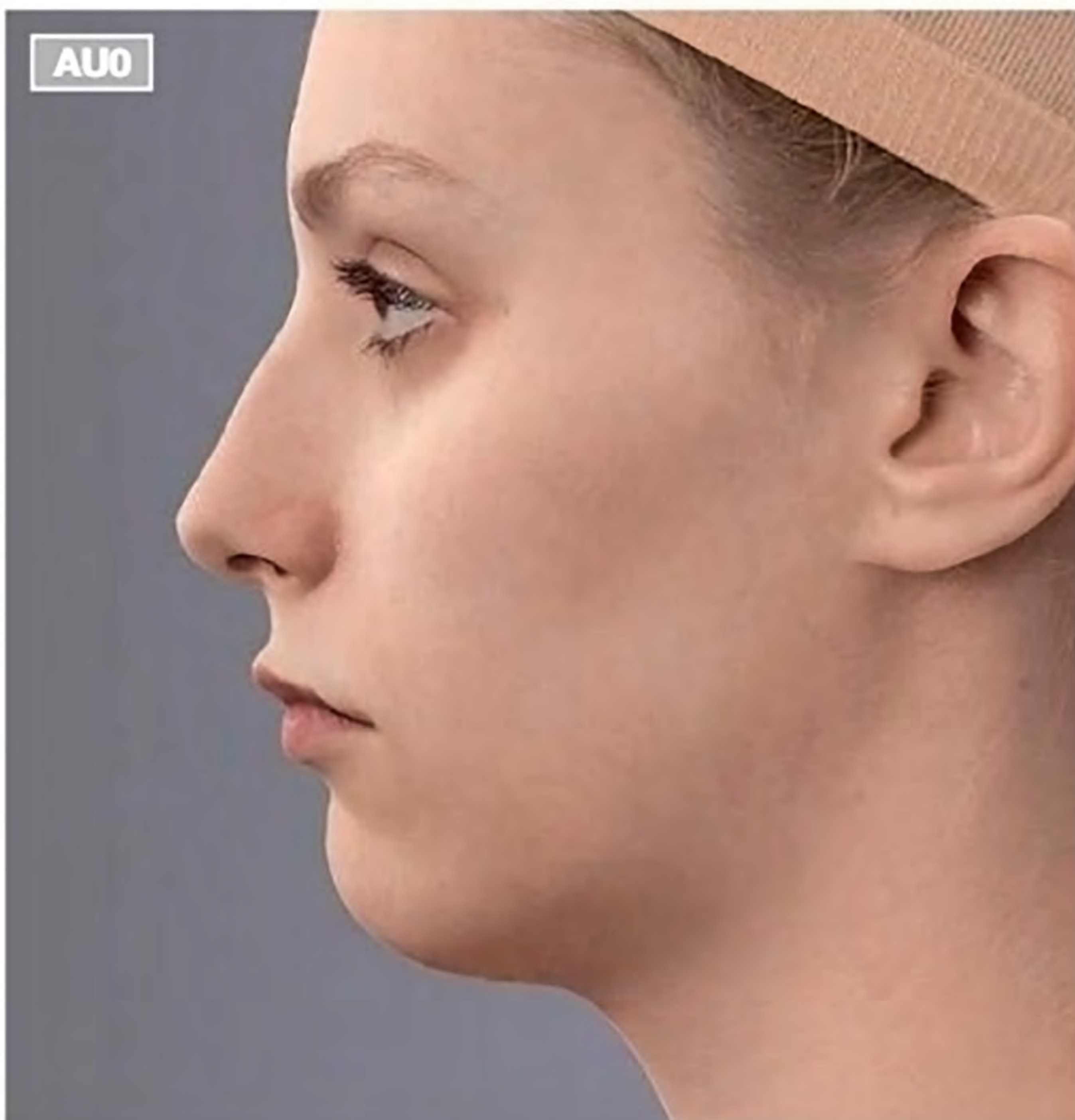

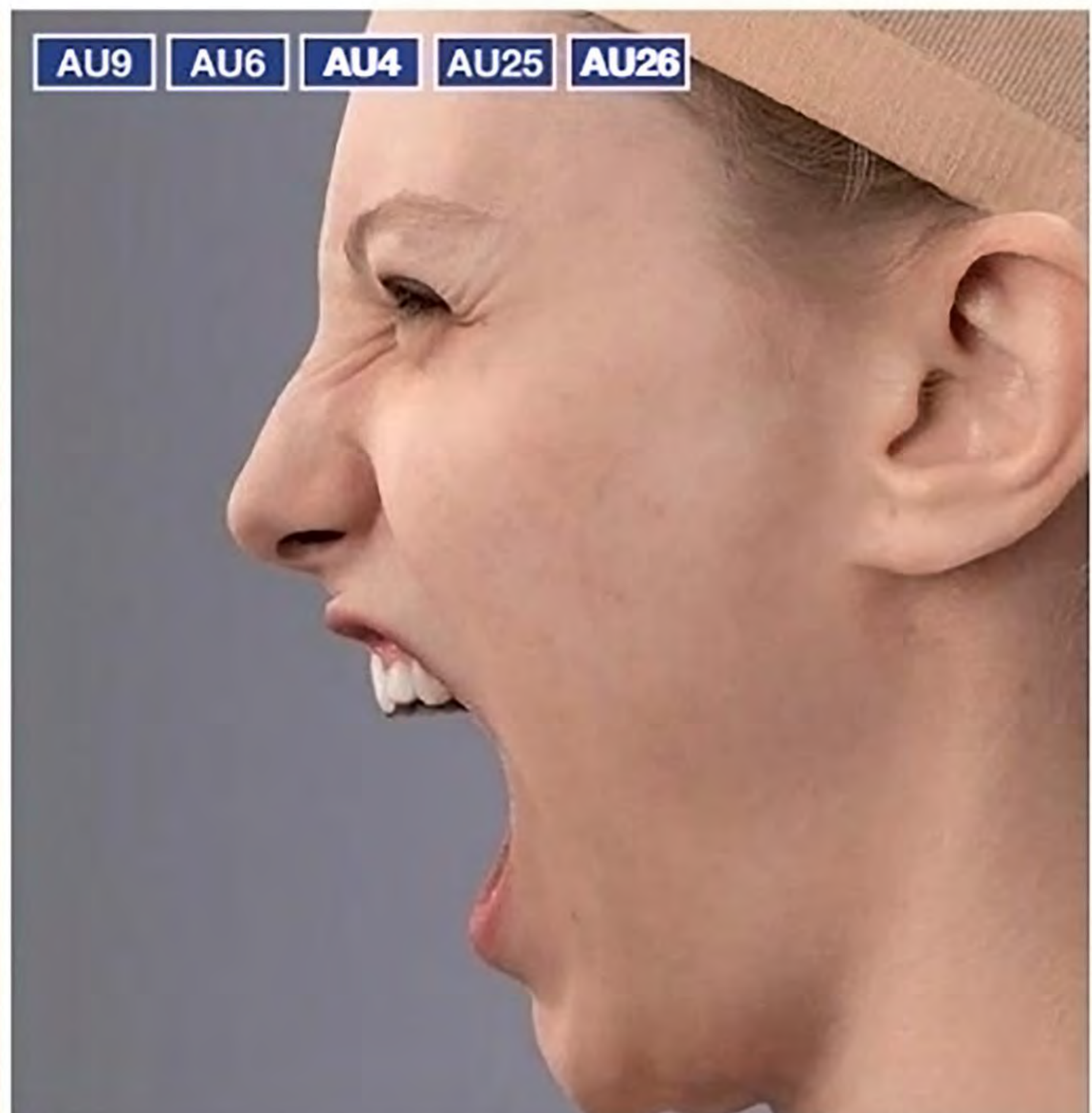

FACIAL EXPRESSIONS

RAGE: ACTION UNITS 9+6+4+25+26

CONTRACTED: **LEVATOR LABII SUPERIORIS ALAEQUE NASI**, **CORRUGATOR SUPERCILII**, **PROCERUS**, **DEPRESSOR SUPERCILII**, **ORBICULARIS OCULI (ORBITAL PORTION)**, **DEPRESSOR LABII INFERIORIS**, **LATERAL PTERYGOID**

RELAXED: TEMPORALIS, MASSETER, MEDIAL PTERYGOID MUSCLES AND ORBICULARIS ORIS



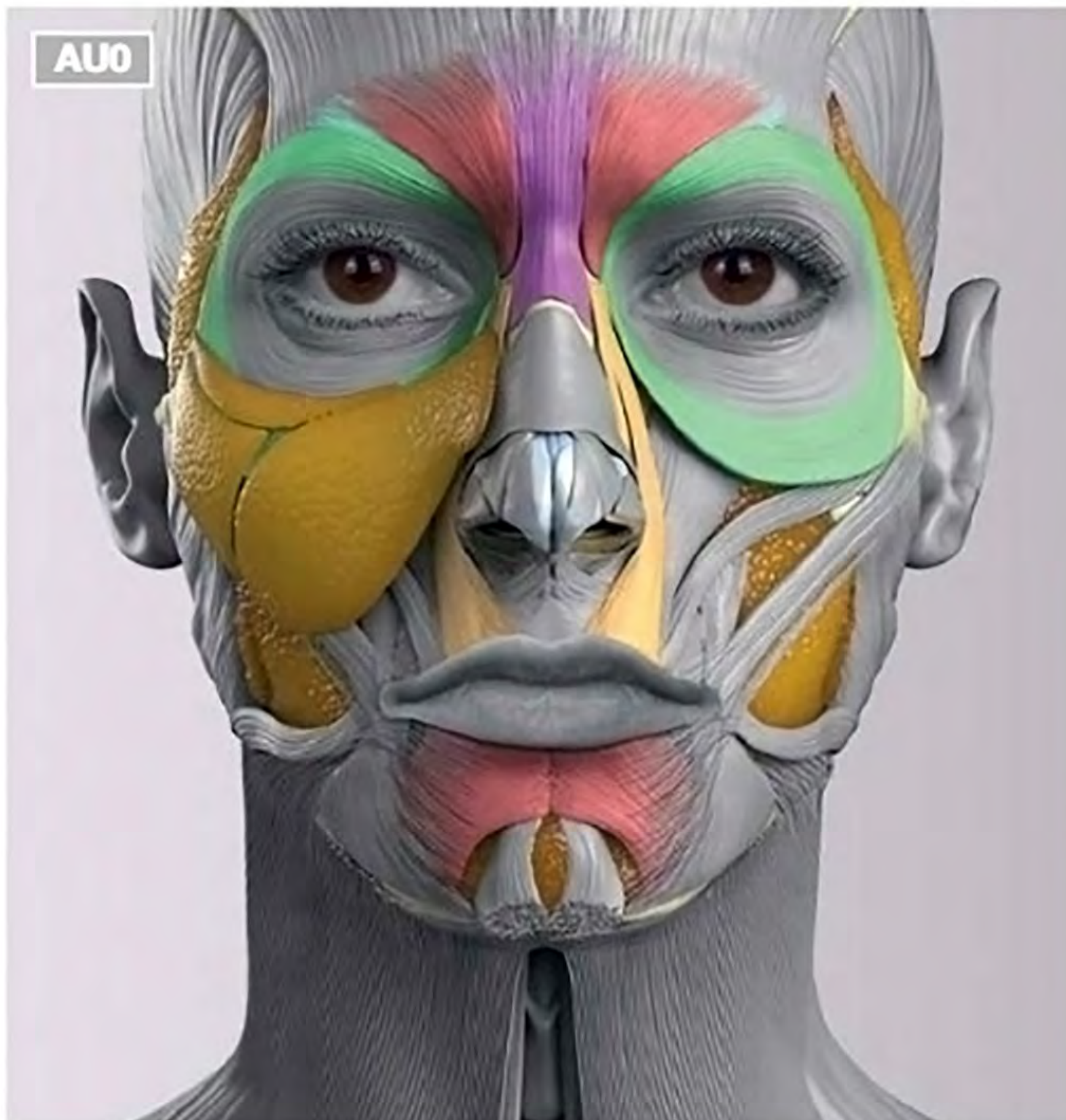

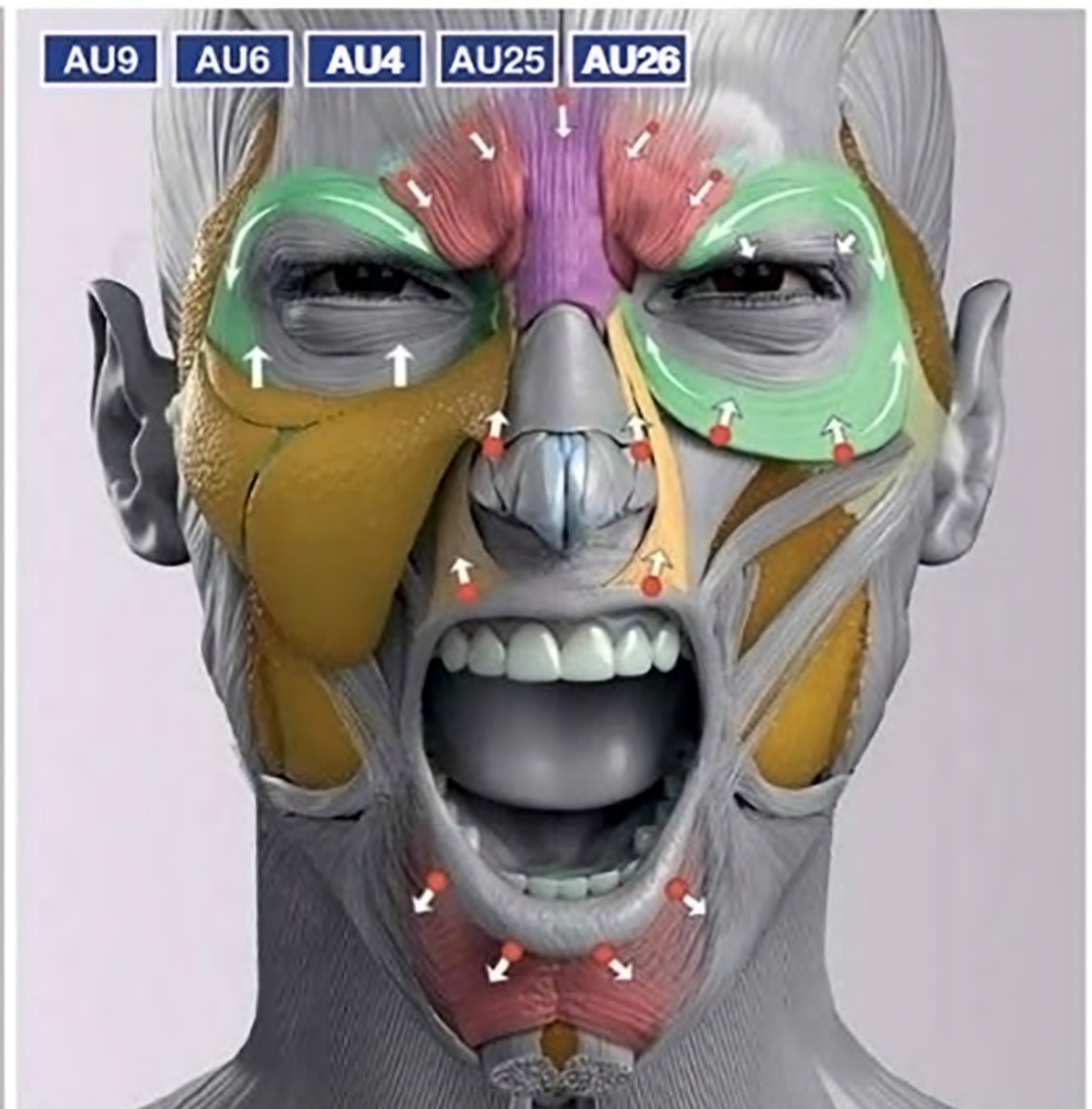

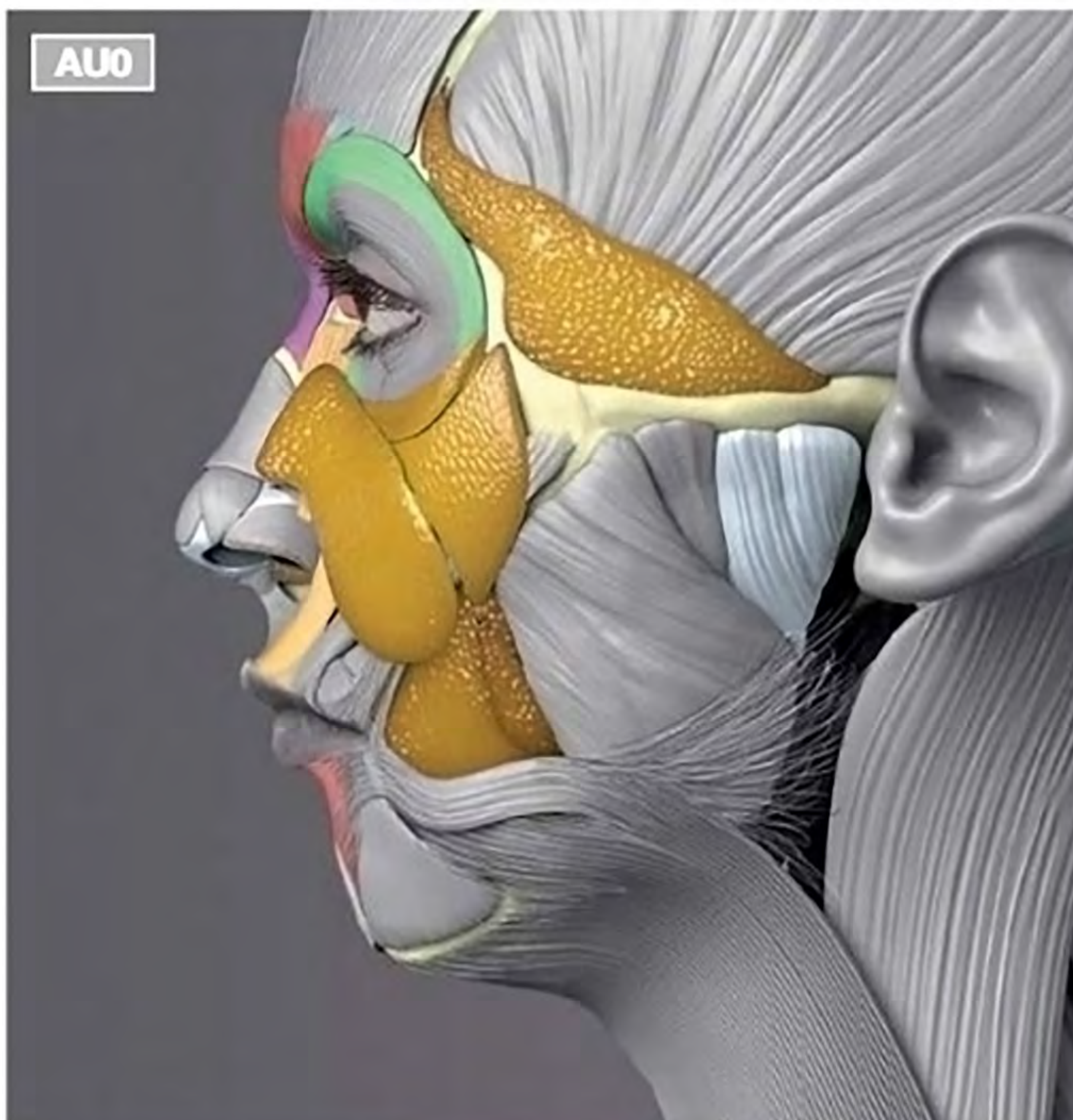

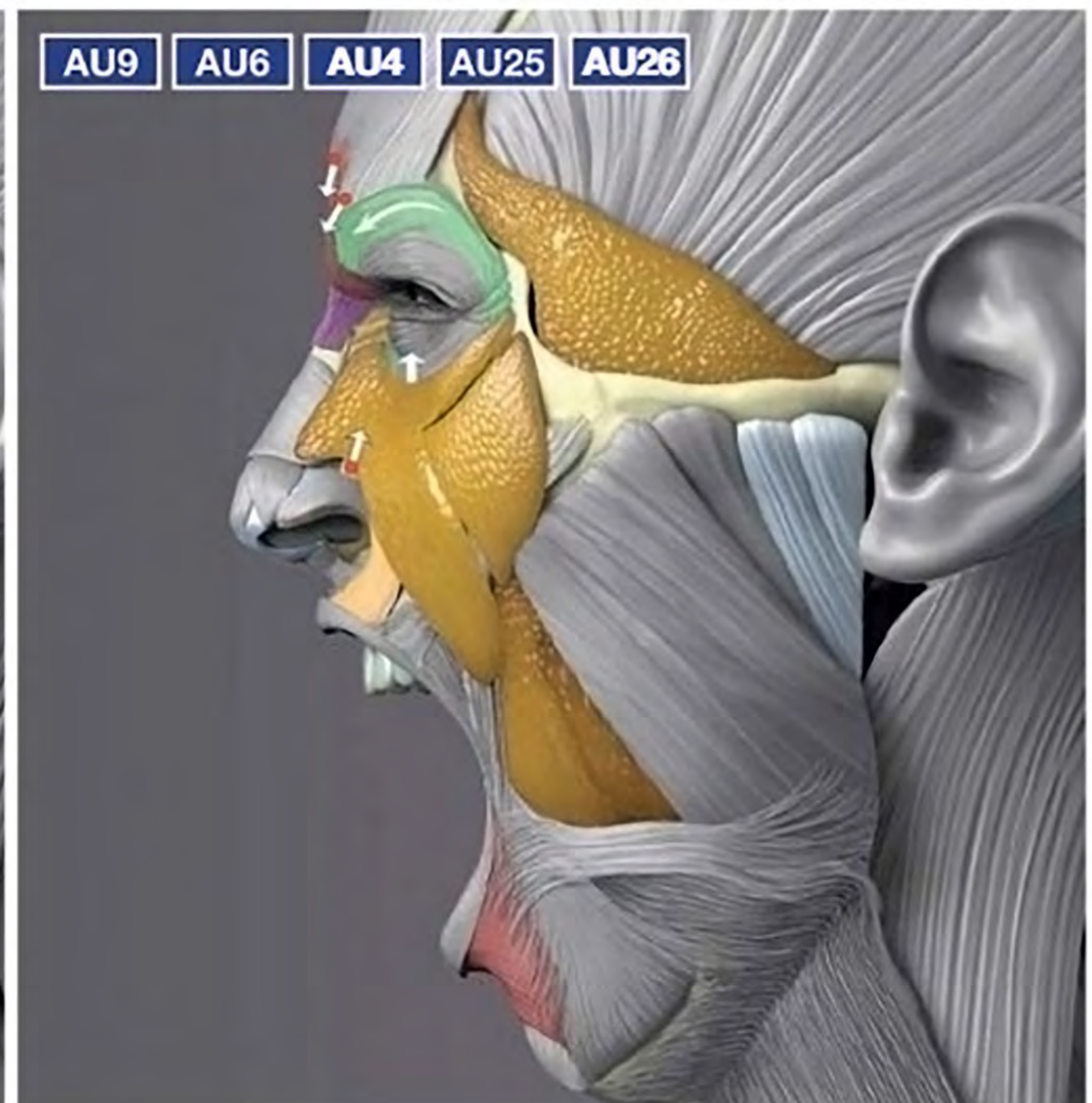

FACIAL EXPRESSIONS

RAGE

AU5 AU9 AU25 AU26



AU9 AU6 AU4 AU25 AU26



FACIAL EXPRESSIONS

RAGE

AU9 AU6 AU4 AU25 AU26



AU6 AU12



FACIAL EXPRESSIONS

RAGE

AU2 AU4 AU9 AU25 AU26



AU9 AU25 AU26



FACIAL EXPRESSIONS

RAGE

AU9 AU6 AU4 AU25 AU26



AU9 AU4 AU20 AU25 AU26



FACIAL EXPRESSIONS

RAGE

AU1+2 AU5 AU9 AU25 AU26



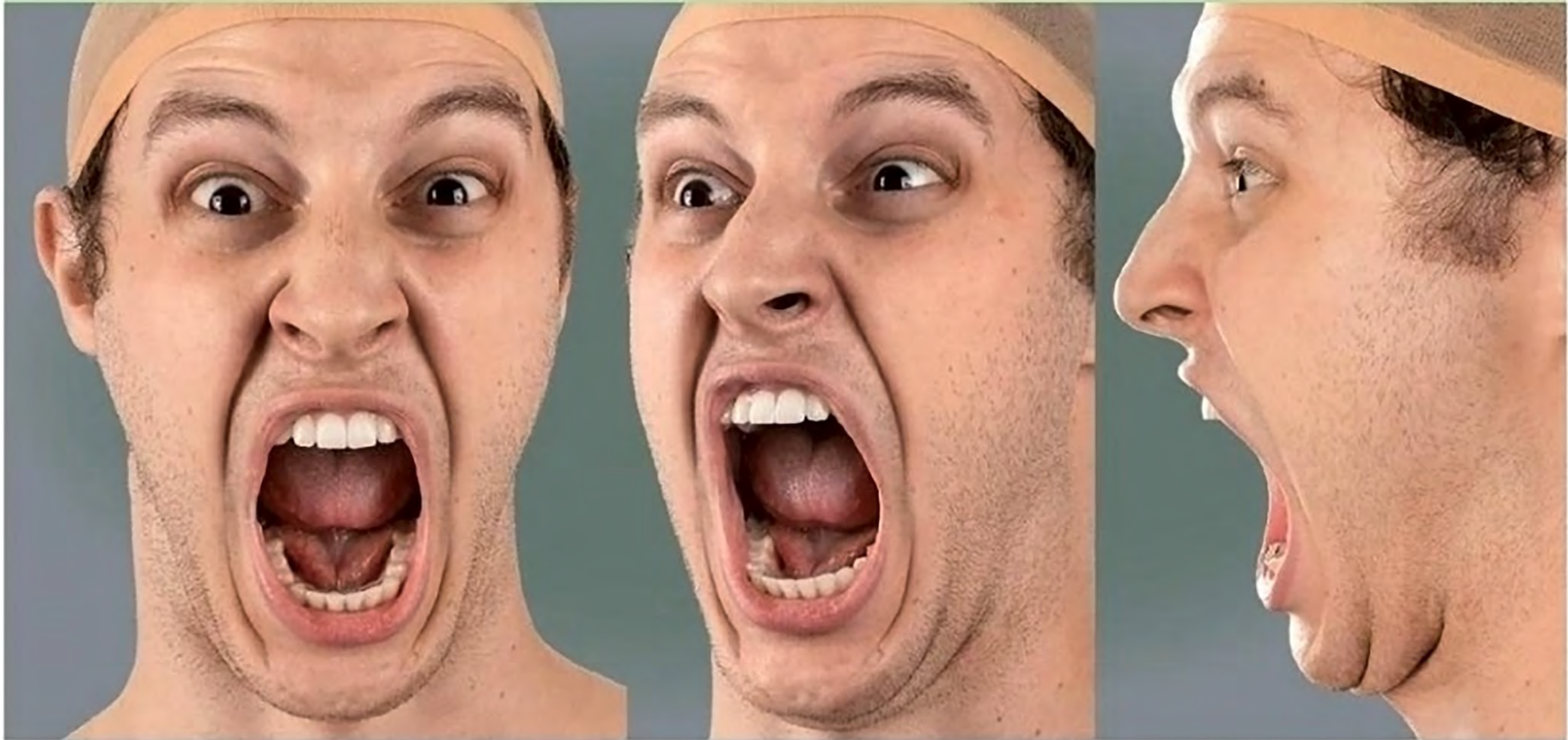

AU9 AU4 AU25 AU26



FACIAL EXPRESSIONS

RAGE

AU9 AU6 AU4 AU25 AU26



AU9 AU20 AU25 AU26

FACIAL EXPRESSIONS

SURPRISE: ACTION UNITS 1+2+5+25+26

CONTRACTED: **FRONTALIS**, **DEPRESSOR LABII INFERIORIS**; DEEP MUSCLES: **LEVATOR PALPEBRAE SUPERIORIS**, **SUPERIOR TARSAL** AND **LATERAL PTERYGOID MUSCLES**

RELAXED: TEMPORALIS, MASSETER, MEDIAL PTERYGOID AND ORBICULARIS ORIS MUSCLES

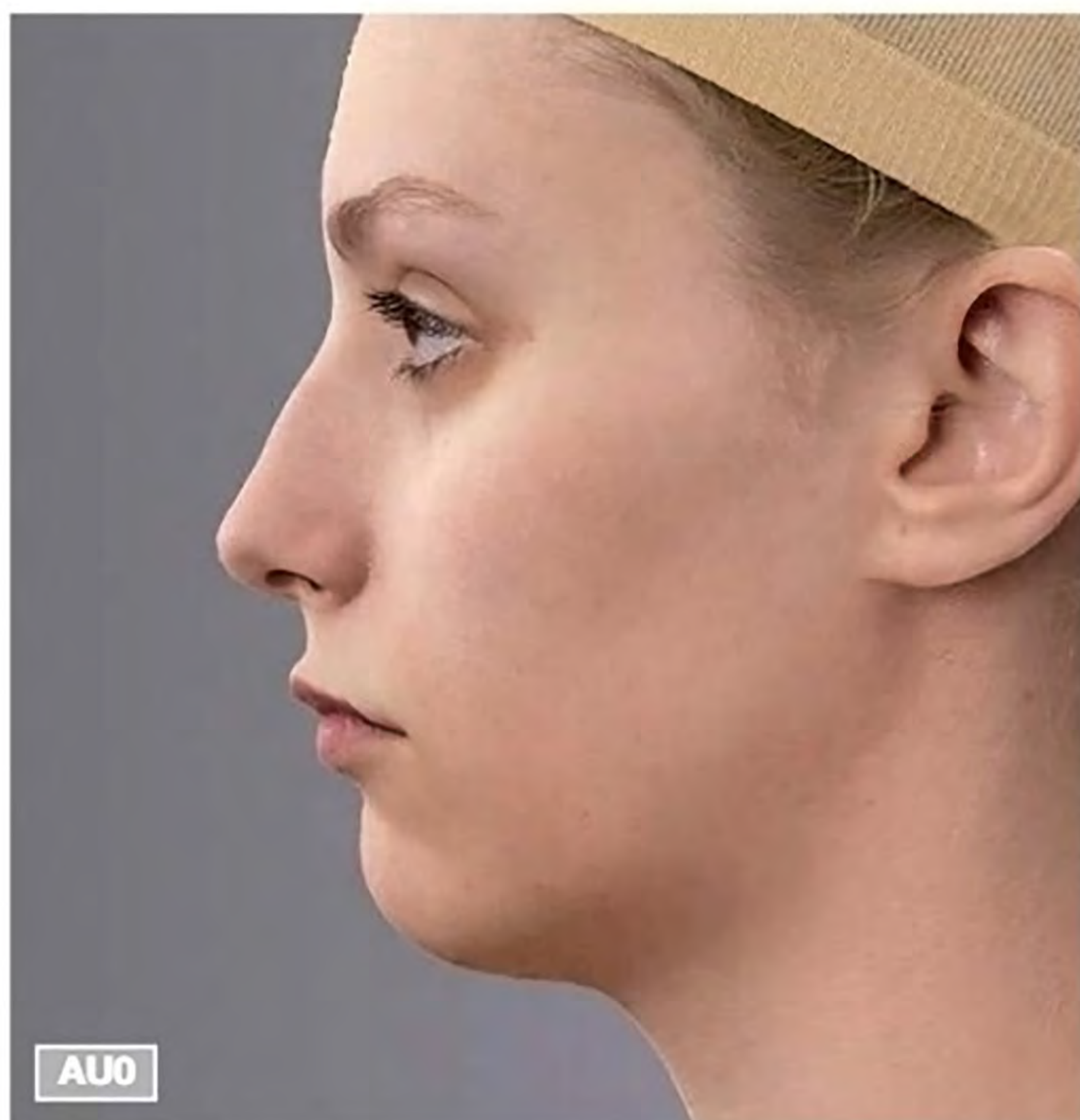

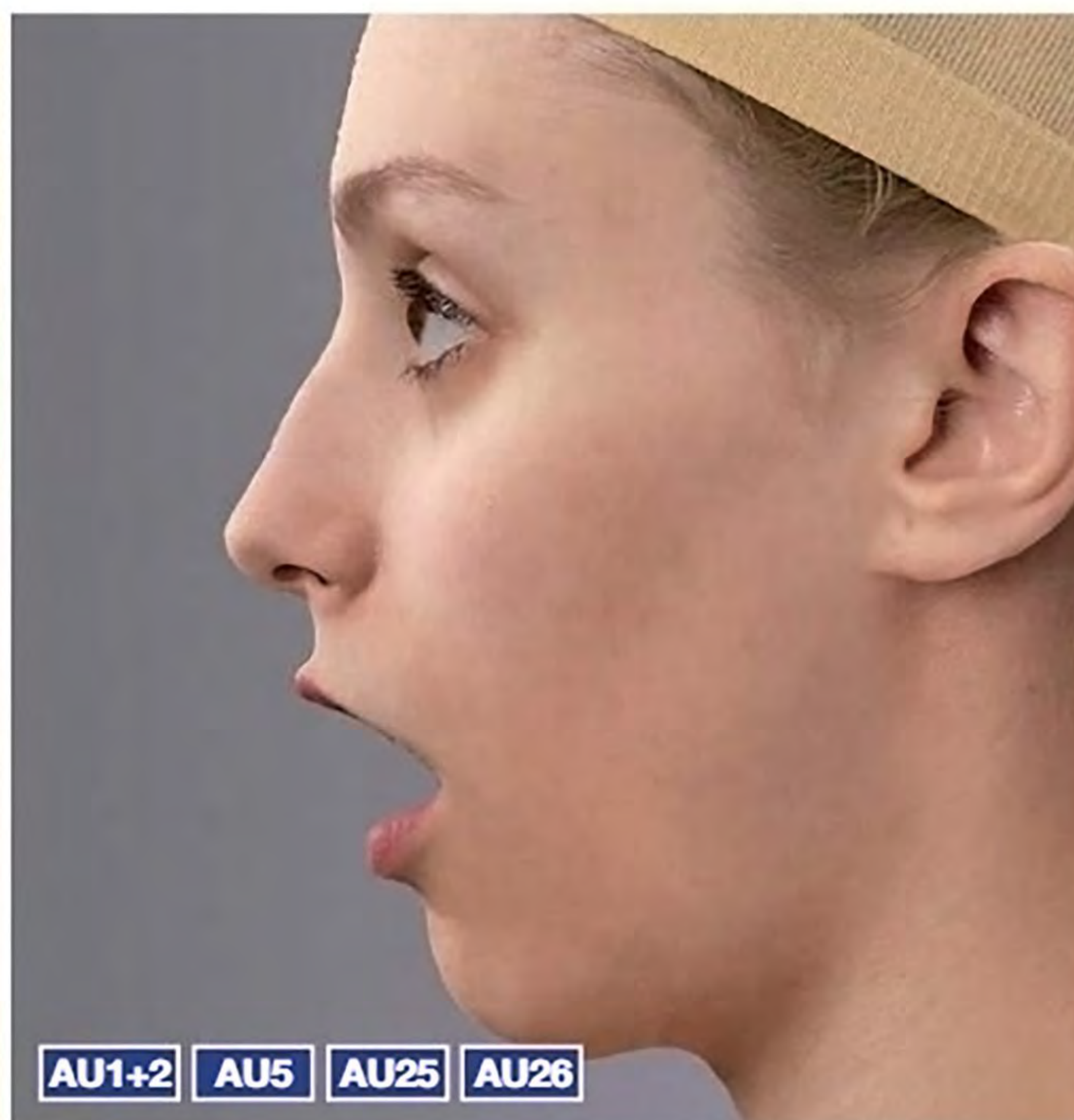

FACIAL EXPRESSIONS

SURPRISE: ACTION UNITS 1+2+5+25+26

CONTRACTED: **FRONTALIS**, **DEPRESSOR LABII INFERIORIS**; DEEP MUSCLES: **LEVATOR PALPEBRAE SUPERIORIS**, **SUPERIOR TARSAL** AND **LATERAL PTERYGOID MUSCLES**

RELAXED: TEMPORALIS, MASSETER, MEDIAL PTERYGOID AND ORBICULARIS ORIS MUSCLES



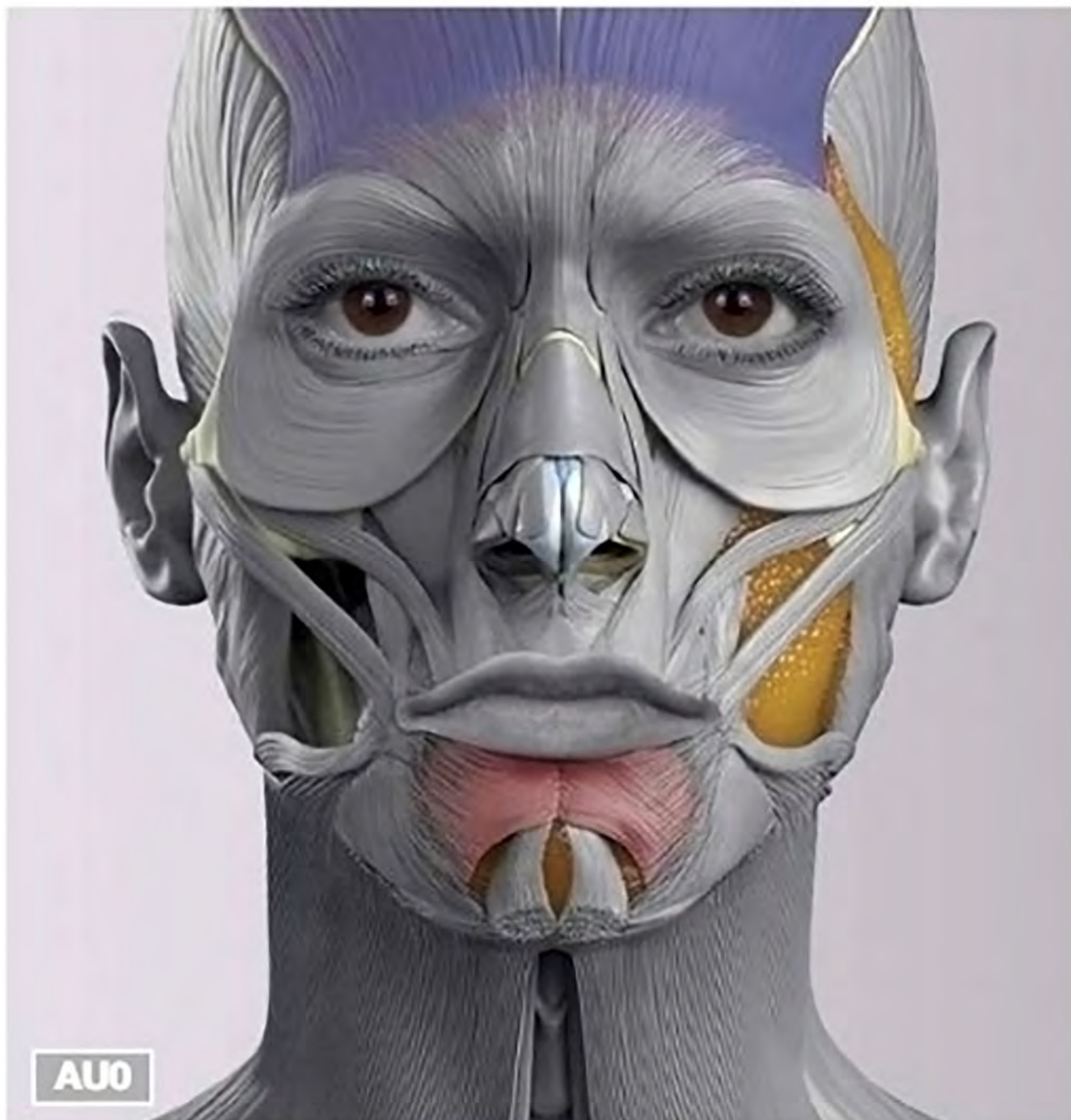

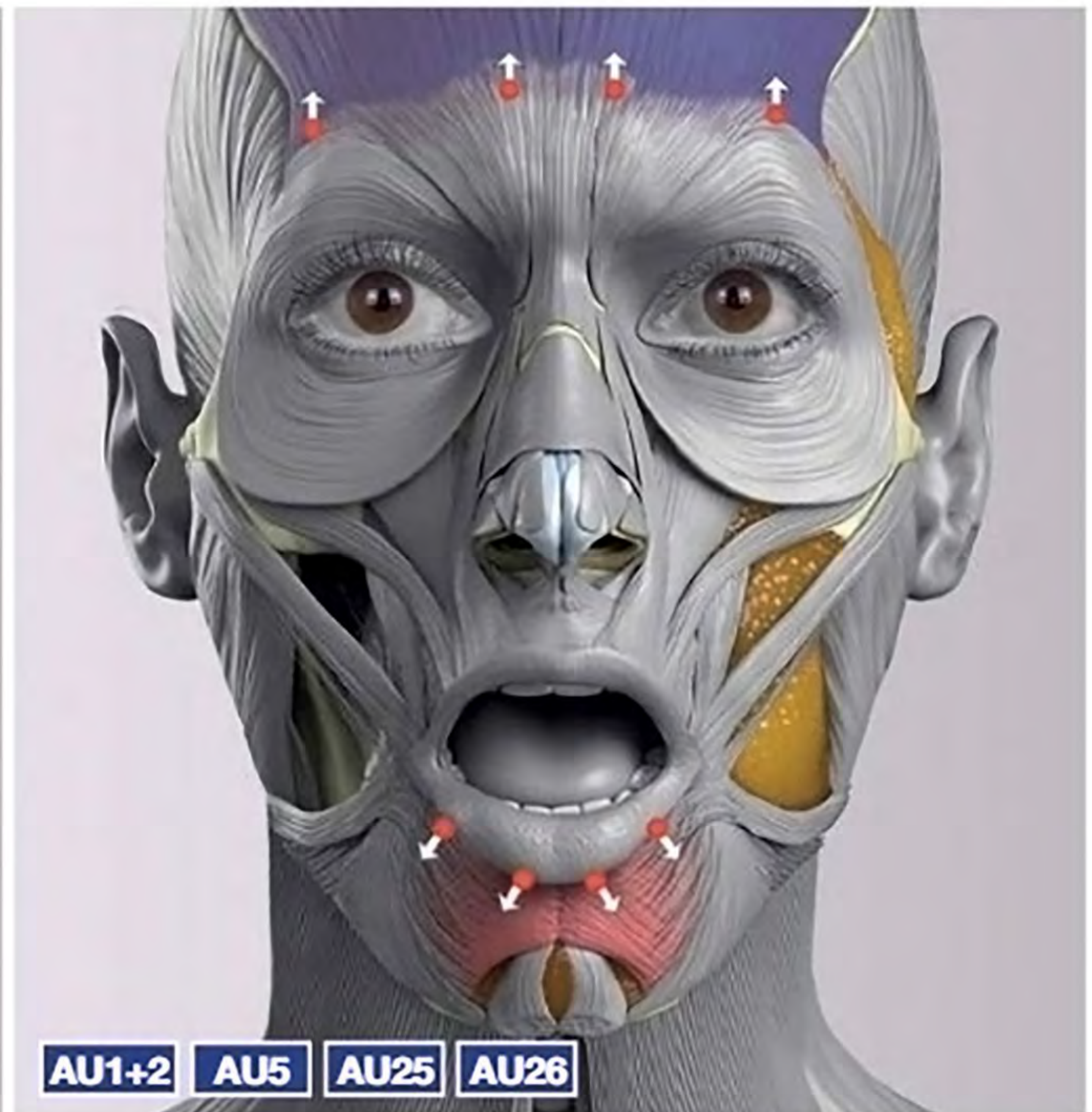

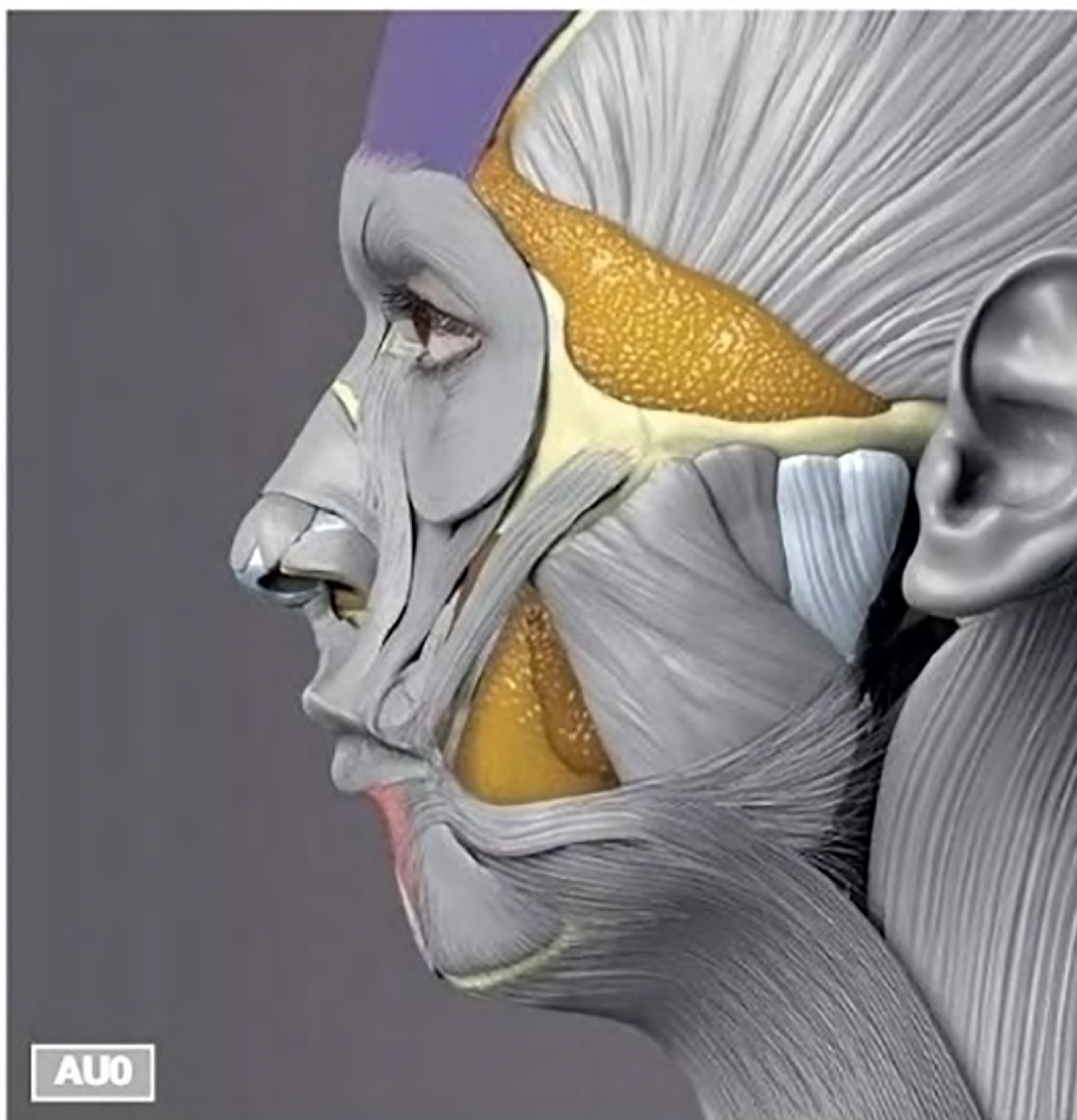

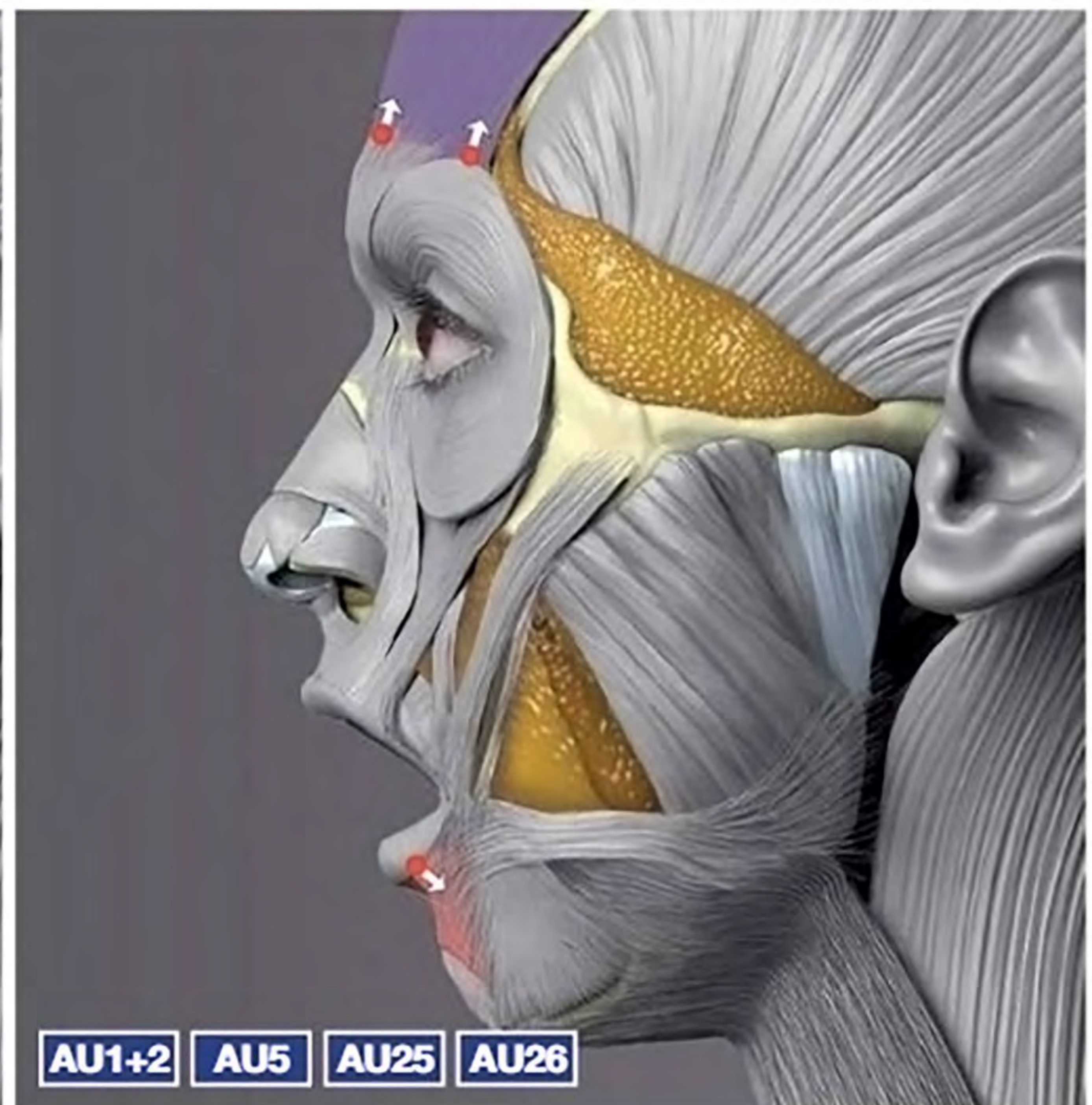

FACIAL EXPRESSIONS

SURPRISE

AU1+2 AU5 AU25 AU26



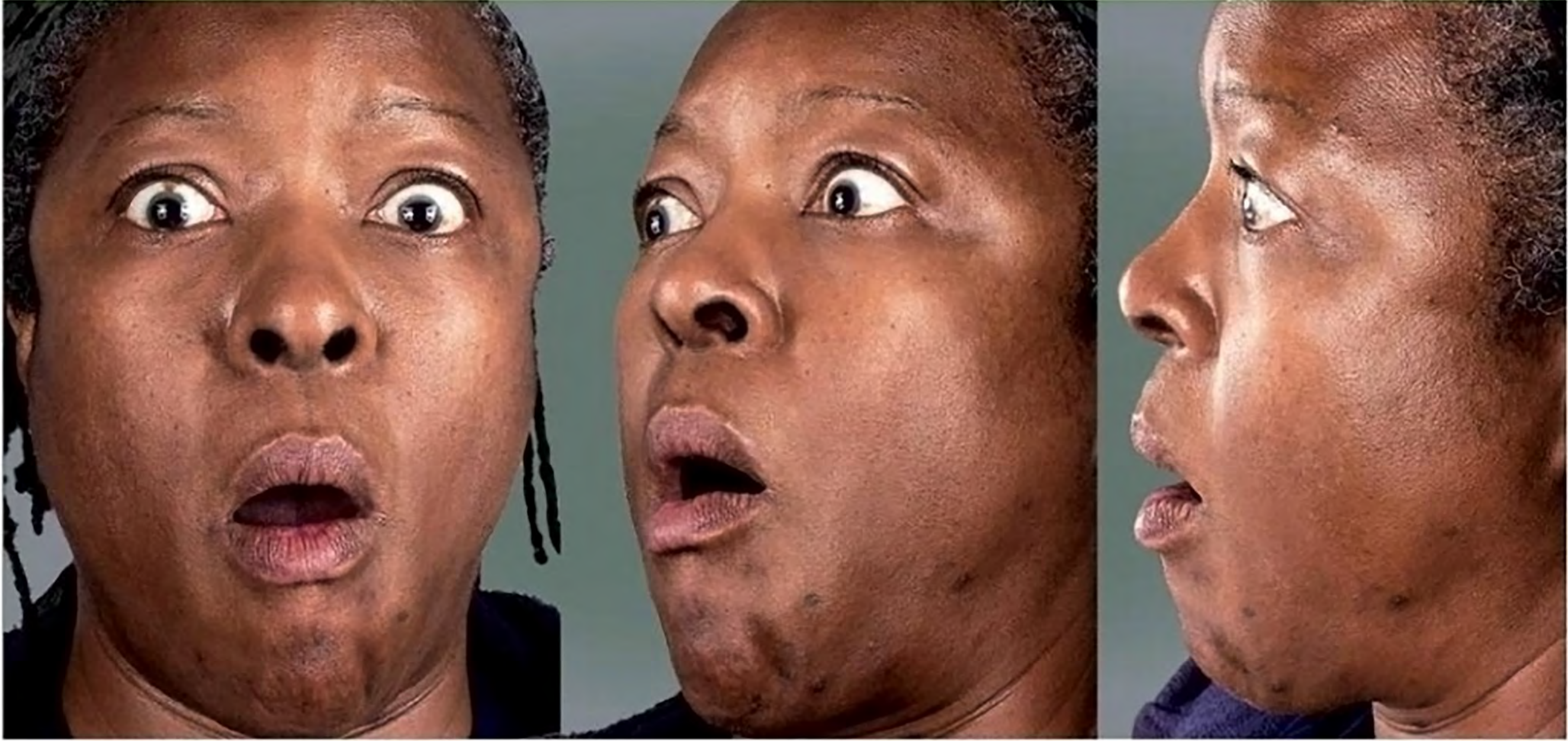

AU1+2 AU5 AU25 AU26



FACIAL EXPRESSIONS

SURPRISE

AU5 AU6 AU12 AU25 AU26



AU5 AU6 AU12 AU25 AU26



FACIAL EXPRESSIONS

SURPRISE

AU5 AU25 AU26



AU1+2 AU5 AU25 AU26



FACIAL EXPRESSIONS

SURPRISE

AU1+2 AU5 AU25 AU26



AU1+2 AU5 AU25 AU26



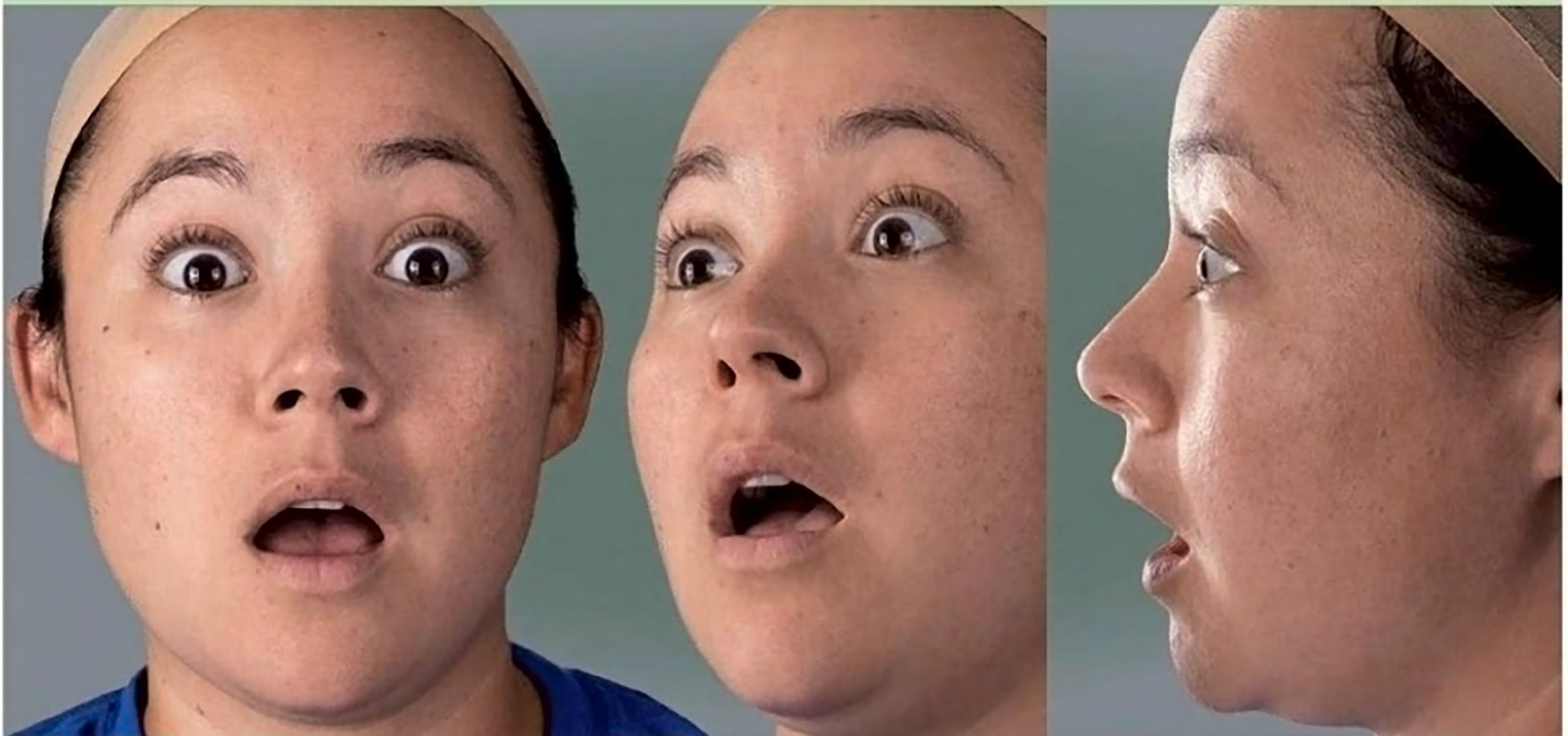

FACIAL EXPRESSIONS

SURPRISE

AU1+2 AU5 AU25 AU26



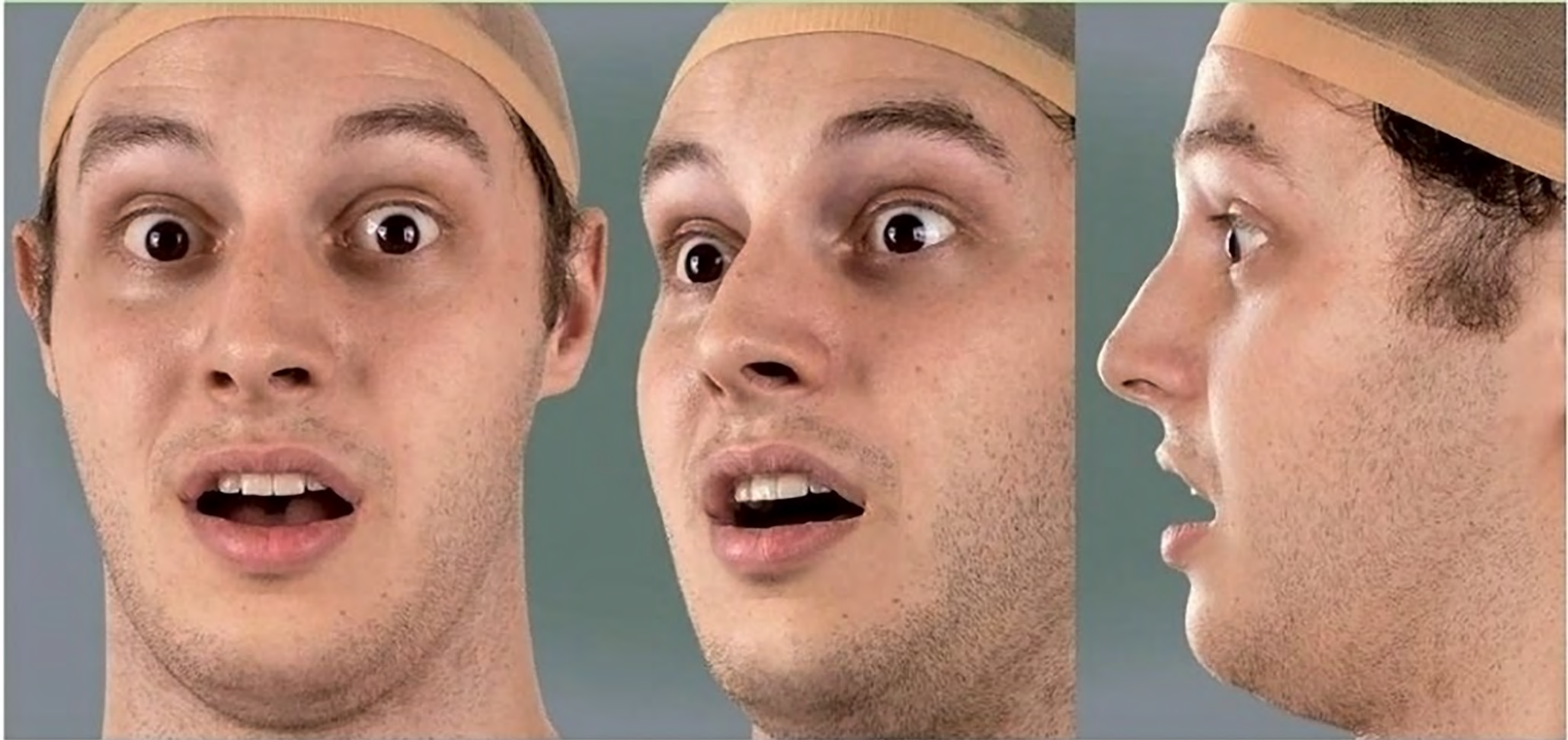

AU1+2 AU5 AU25 AU26



FACIAL EXPRESSIONS

SURPRISE

AU5 AU25 AU26



AU1+2 AU5 AU25 AU26



FACIAL EXPRESSIONS

FEAR: ACTION UNITS 1+5+11+20+25+26

CONTRACTED: **FRONTALIS**, **CORRUGATOR SUPERCILII**, **ZYGOMATIC MINOR**, **DEPRESSOR LABII INFERIORIS**, **RISORIIUS**, **PLATYSMA**; DEEP MUSCLES: **LEVATOR PALPEBRAE SUPERIORIS**, **SUPERIOR TARSAL AND LATERAL PTERYGOID MUSCLES**
RELAXED: TEMPORALIS, MASSETER, MEDIAL PTERYGOID AND ORBICULARIS ORIS MUSCLES



FACIAL EXPRESSIONS

FEAR: ACTION UNITS 1+5+11+20+25+26

CONTRACTED: FRONTALIS, CORRUGATOR SUPERCILII, ZYGOMATIC MINOR, DEPRESSOR LABII INFERIORIS, RISORIUS, PLATYSMA; DEEP MUSCLES: LEVATOR PALPEBRAE SUPERIORIS, SUPERIOR TARSAL AND LATERAL PTERYGOID MUSCLES
RELAXED: TEMPORALIS, MASSETER, MEDIAL PTERYGOID AND ORBICULARIS ORIS MUSCLES



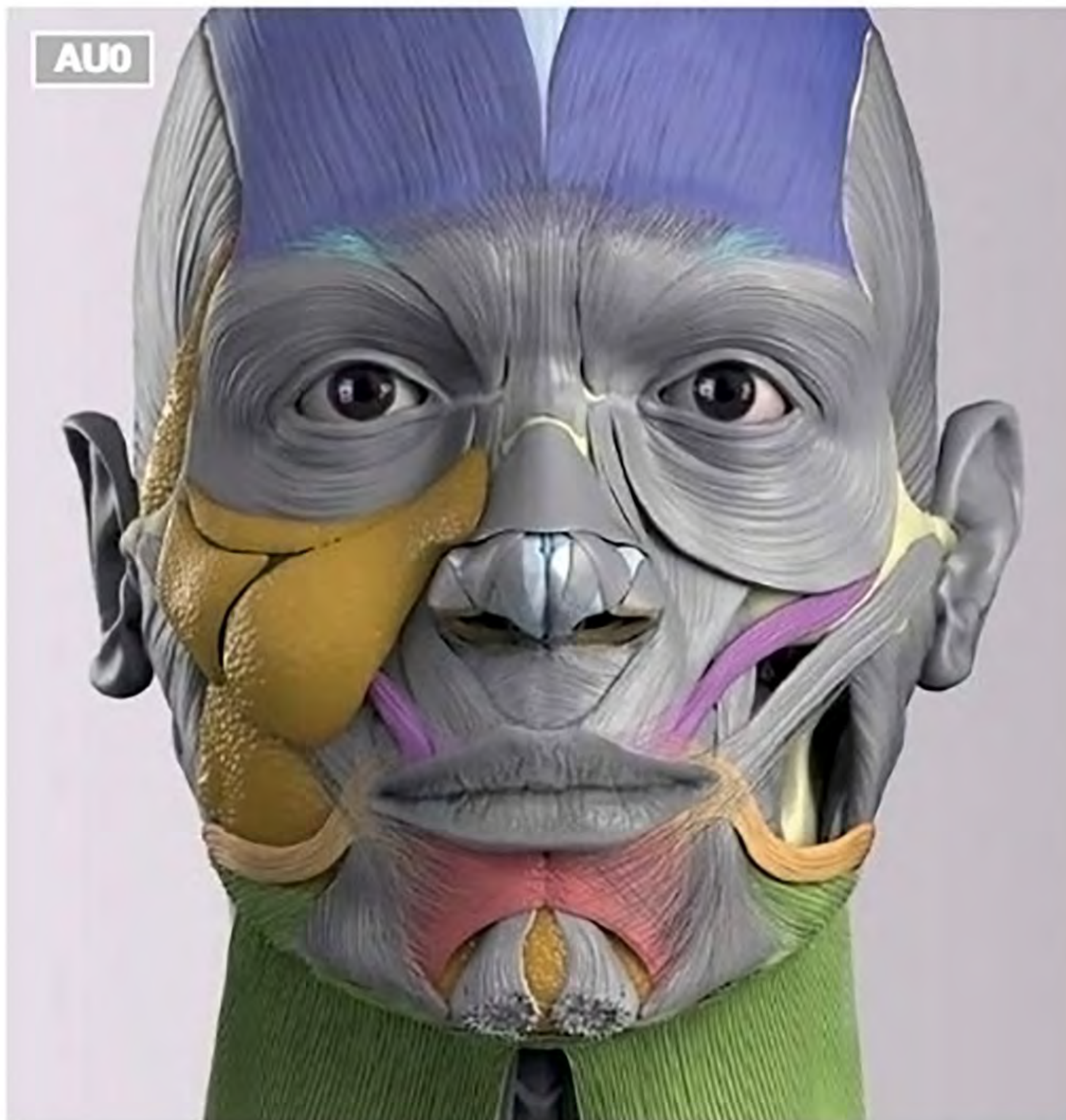

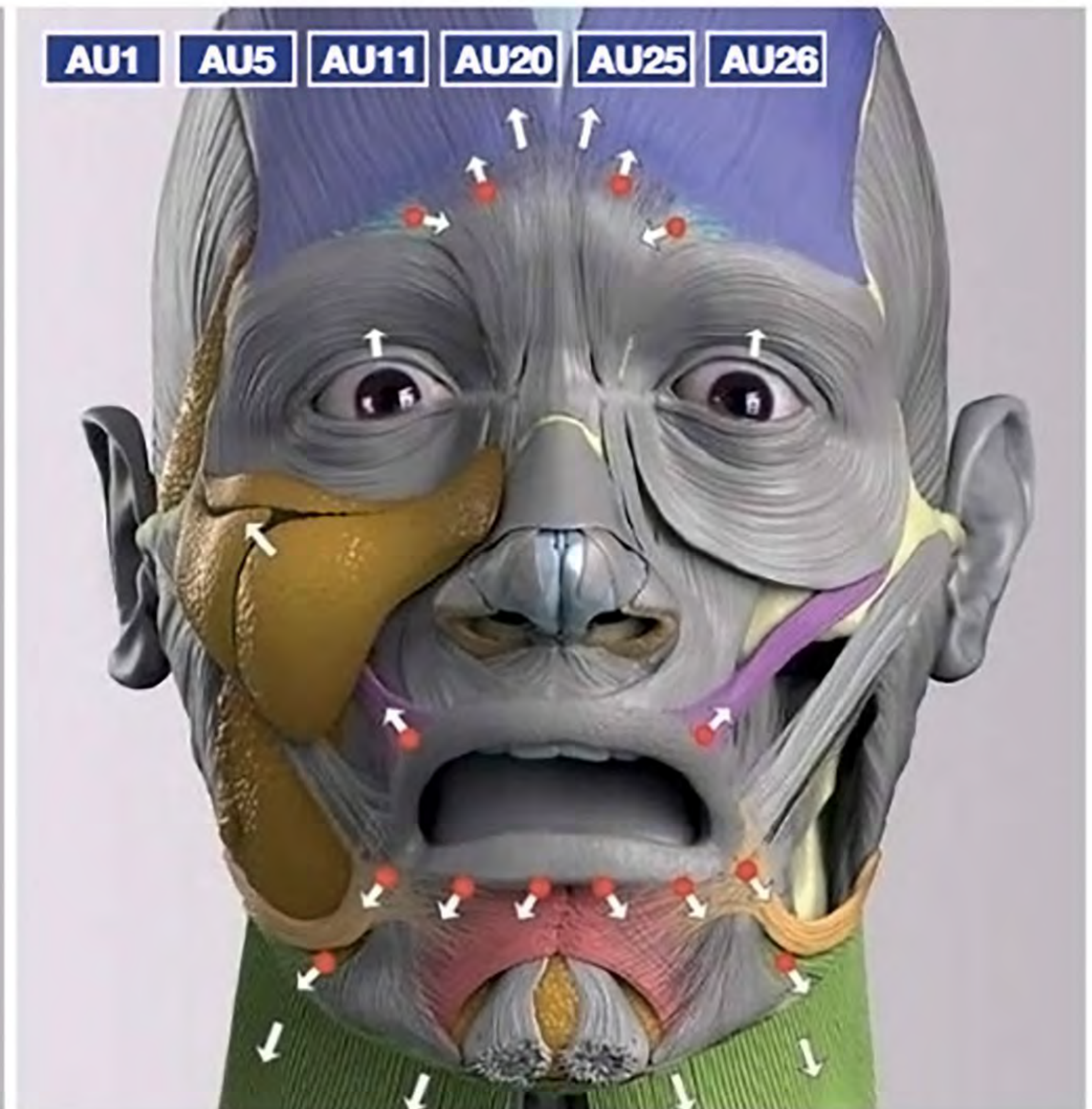

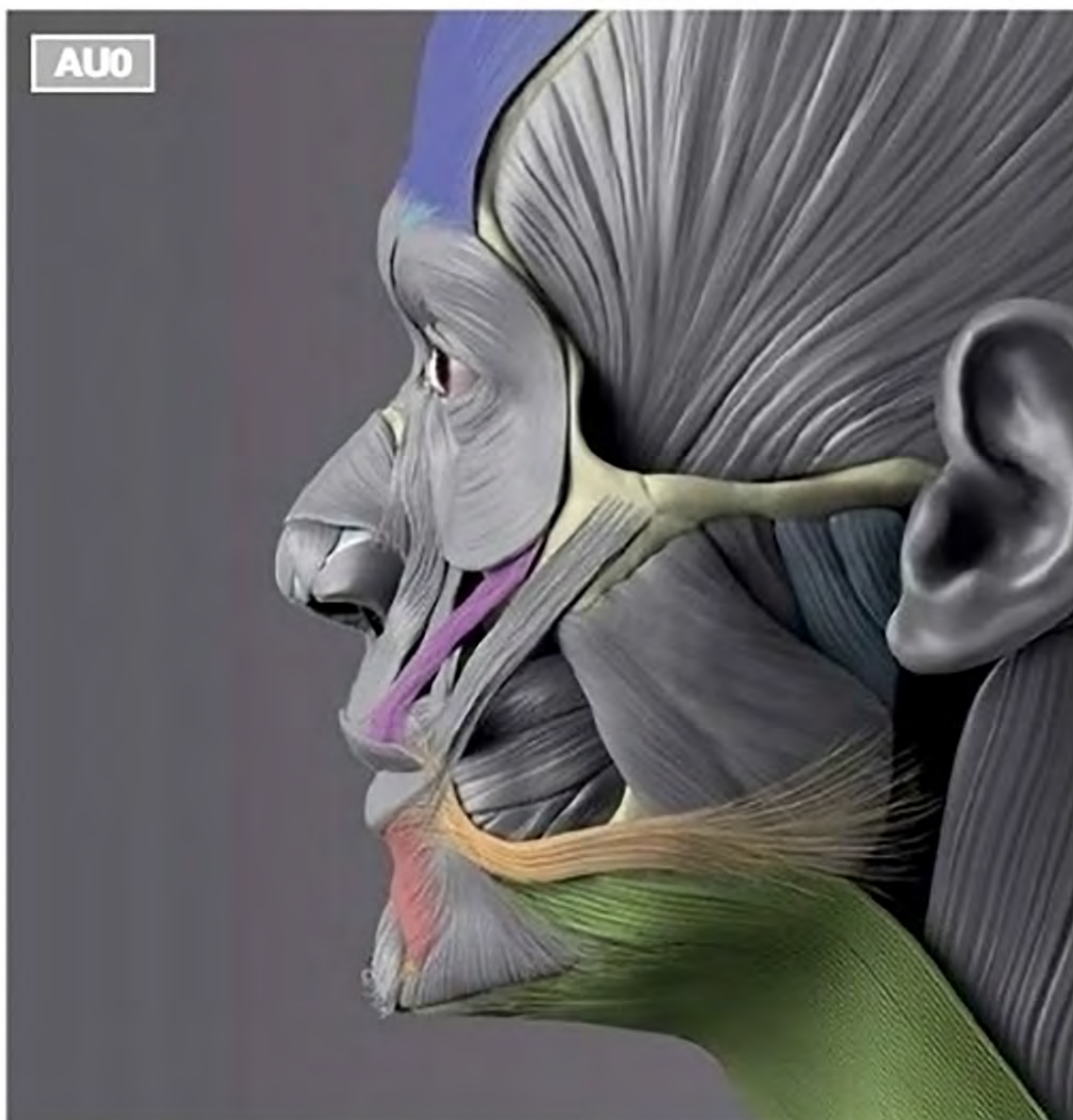

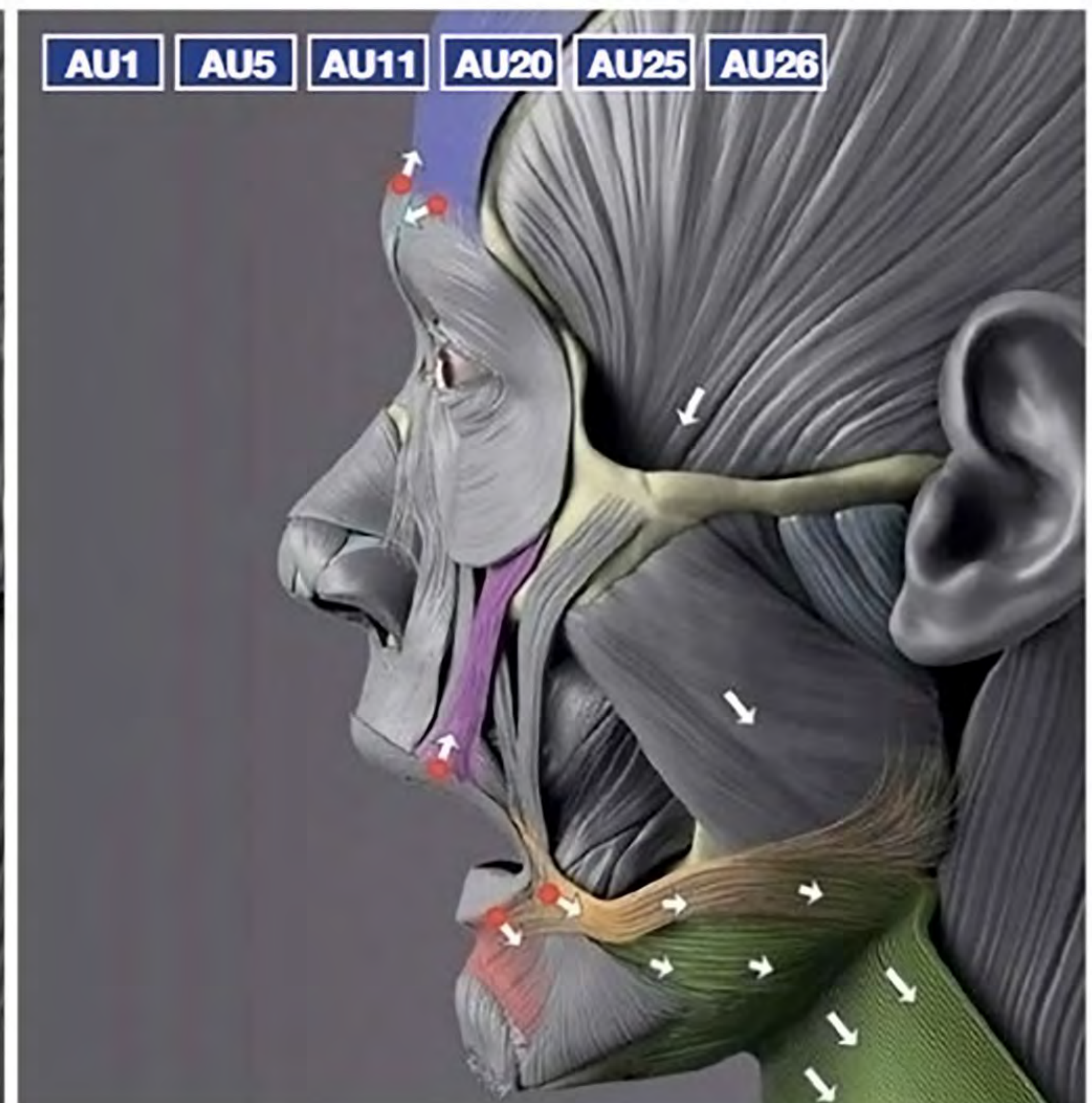

FACIAL EXPRESSIONS

FEAR

AU1+2 AU5



AU1+2 AU5 AU25 AU26



FACIAL EXPRESSIONS

FEAR

AU5 AU25 AU26



AU1+2 AU5 AU11 AU20 AU25 AU26



FACIAL EXPRESSIONS

FEAR

AU1+2 AU5 AU25 AU26



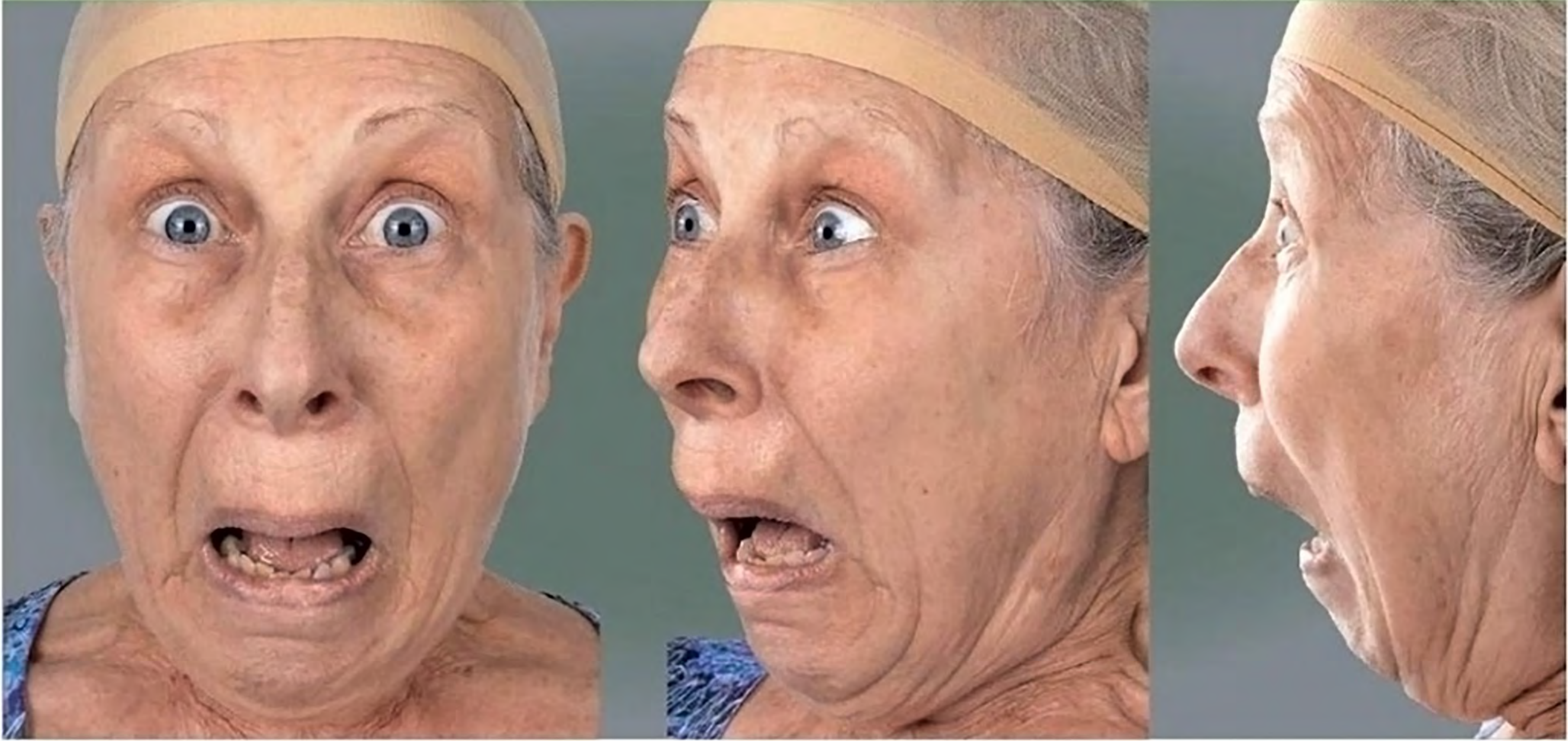

AU1 AU5 AU20 AU25 AU26



FACIAL EXPRESSIONS

FEAR

AU1 AU5 AU25 AU26



AU5 AU25 AU26



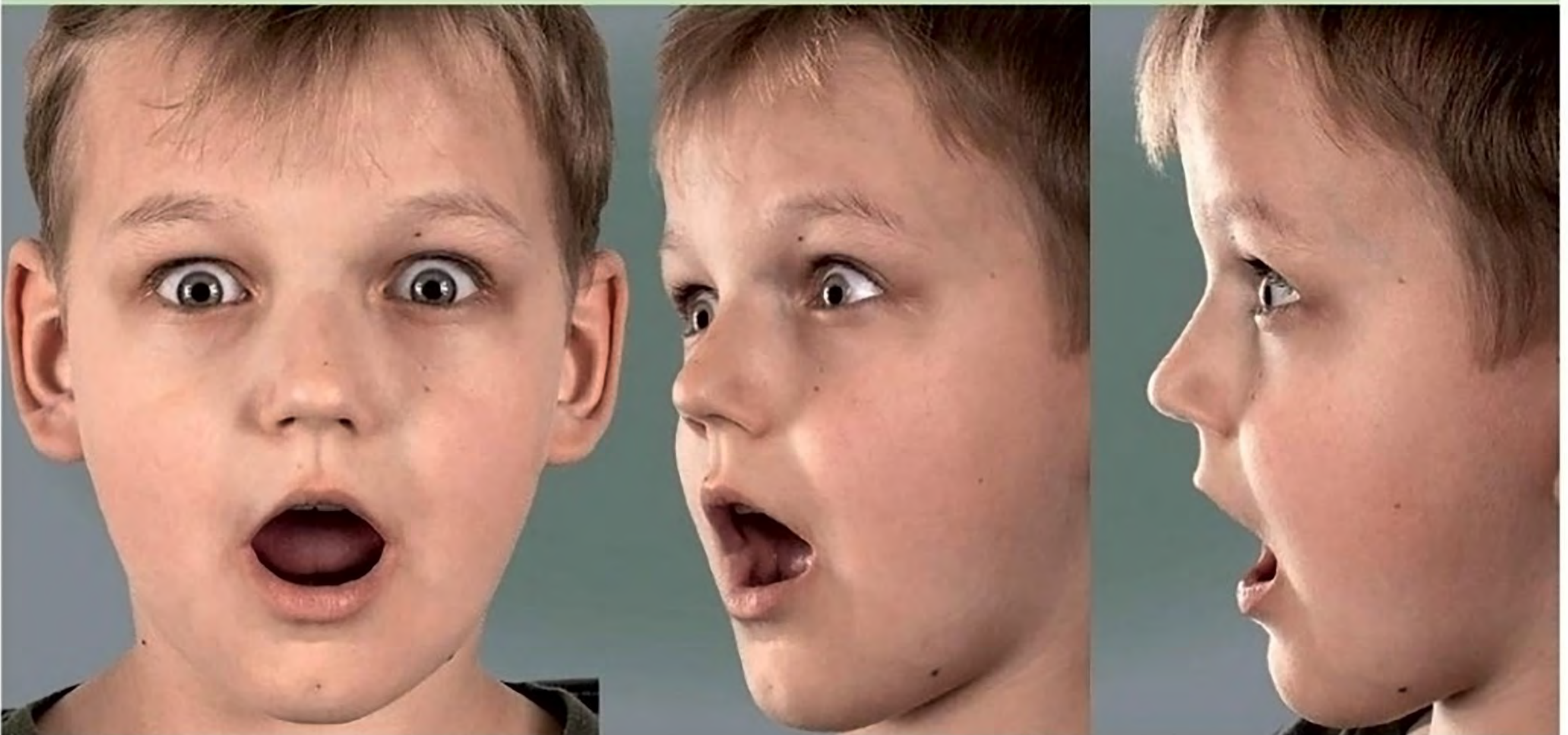

FACIAL EXPRESSIONS

FEAR

AU1 AU5 AU25 AU26



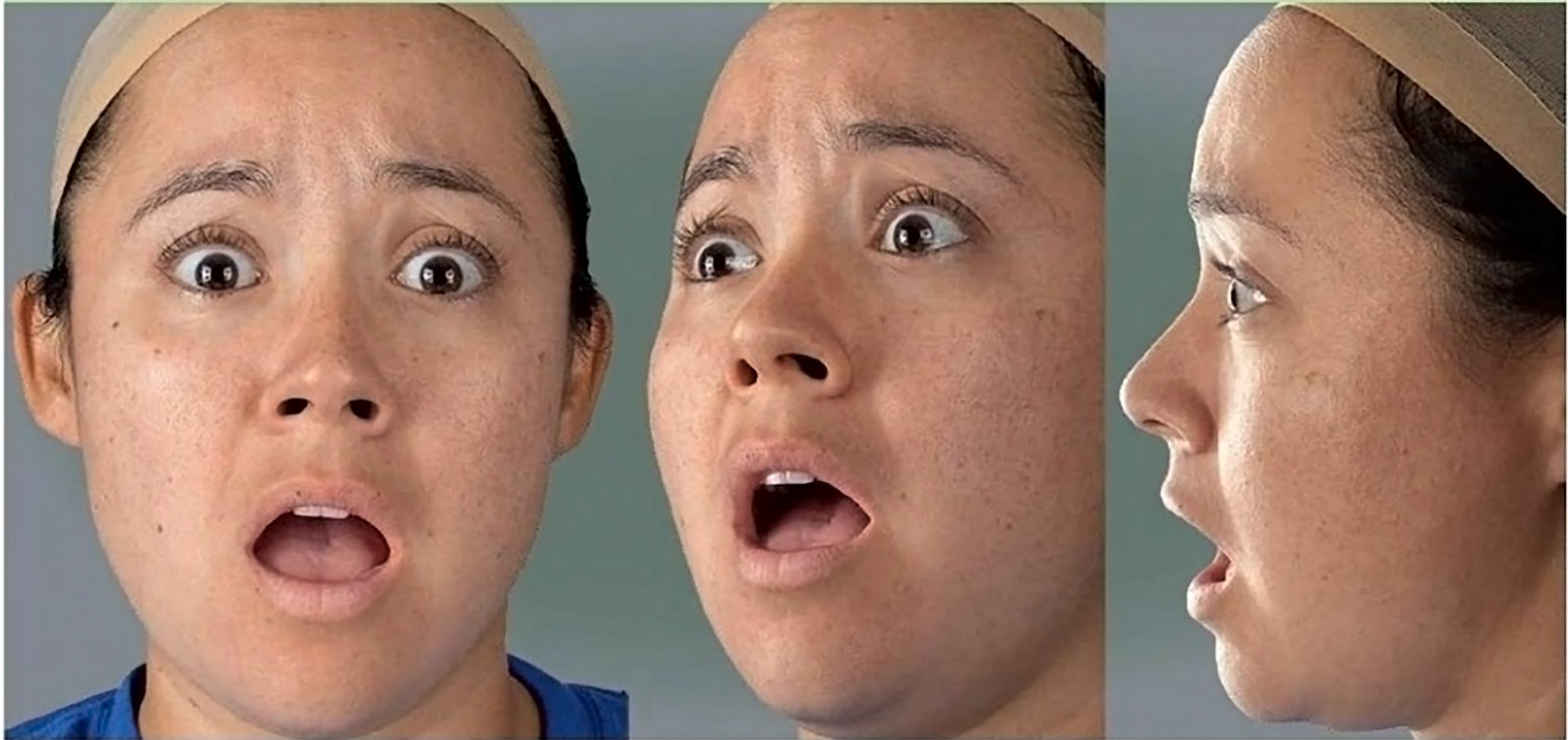

AU1+2 AU5 AU20 AU25 AU26



FACIAL EXPRESSIONS

FEAR

AU5 AU20 AU25



AU1 AU5 AU20 AU25 AU26



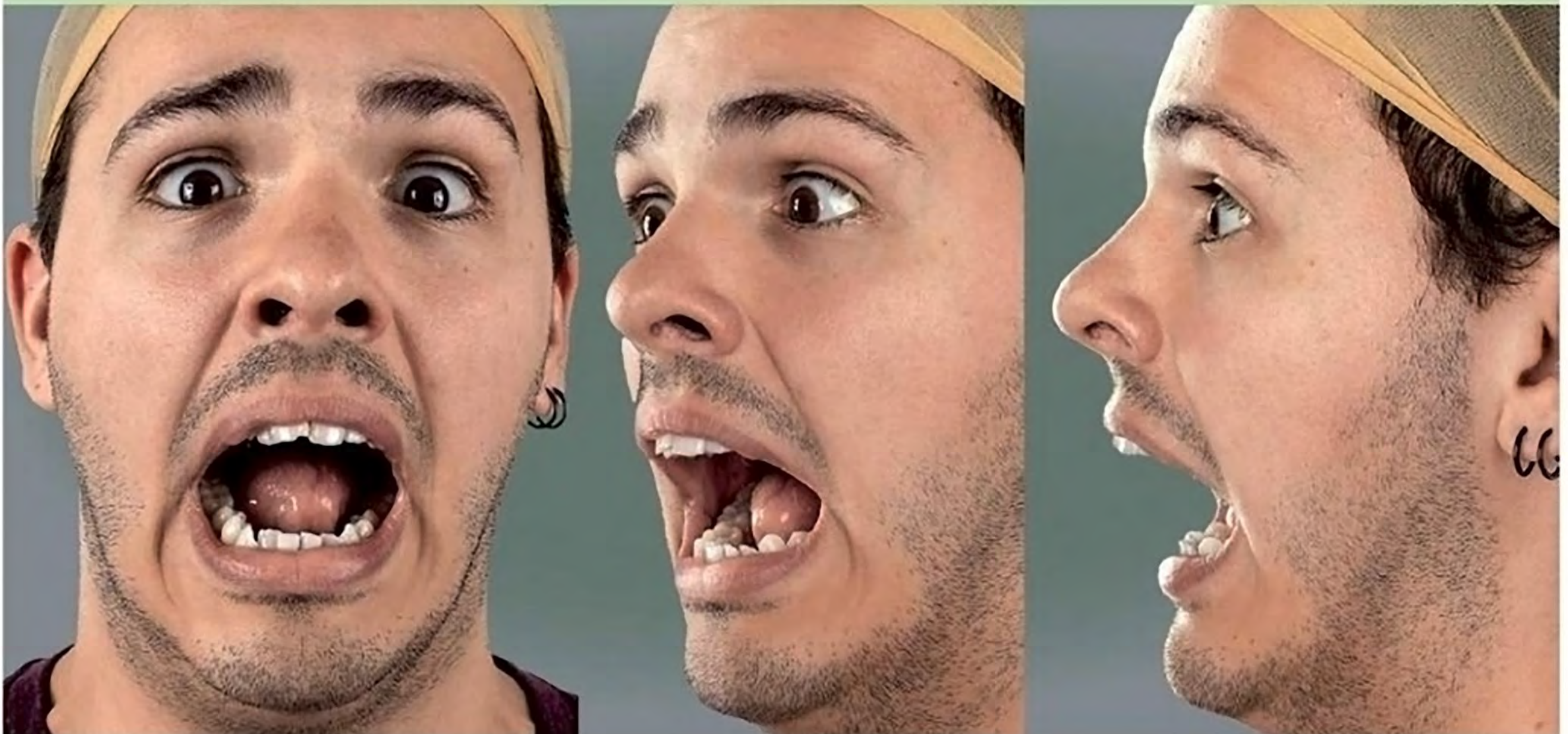

FACIAL EXPRESSIONS

DISGUST: ACTION UNITS 4+6+9+11+15+17

CORRUGATOR SUPERCILII, **PRO CERUS**, **DEPRESSOR SUPERCILII**,
ZYGOMATIC MINOR, **LEVATOR LABII SUPERIORIS ALAEQUE NASI**, **ORBICULARIS OCULI**
(orbital portion), **DEPRESSOR ANGULI ORIS** AND **MENTALIS** MUSCLES



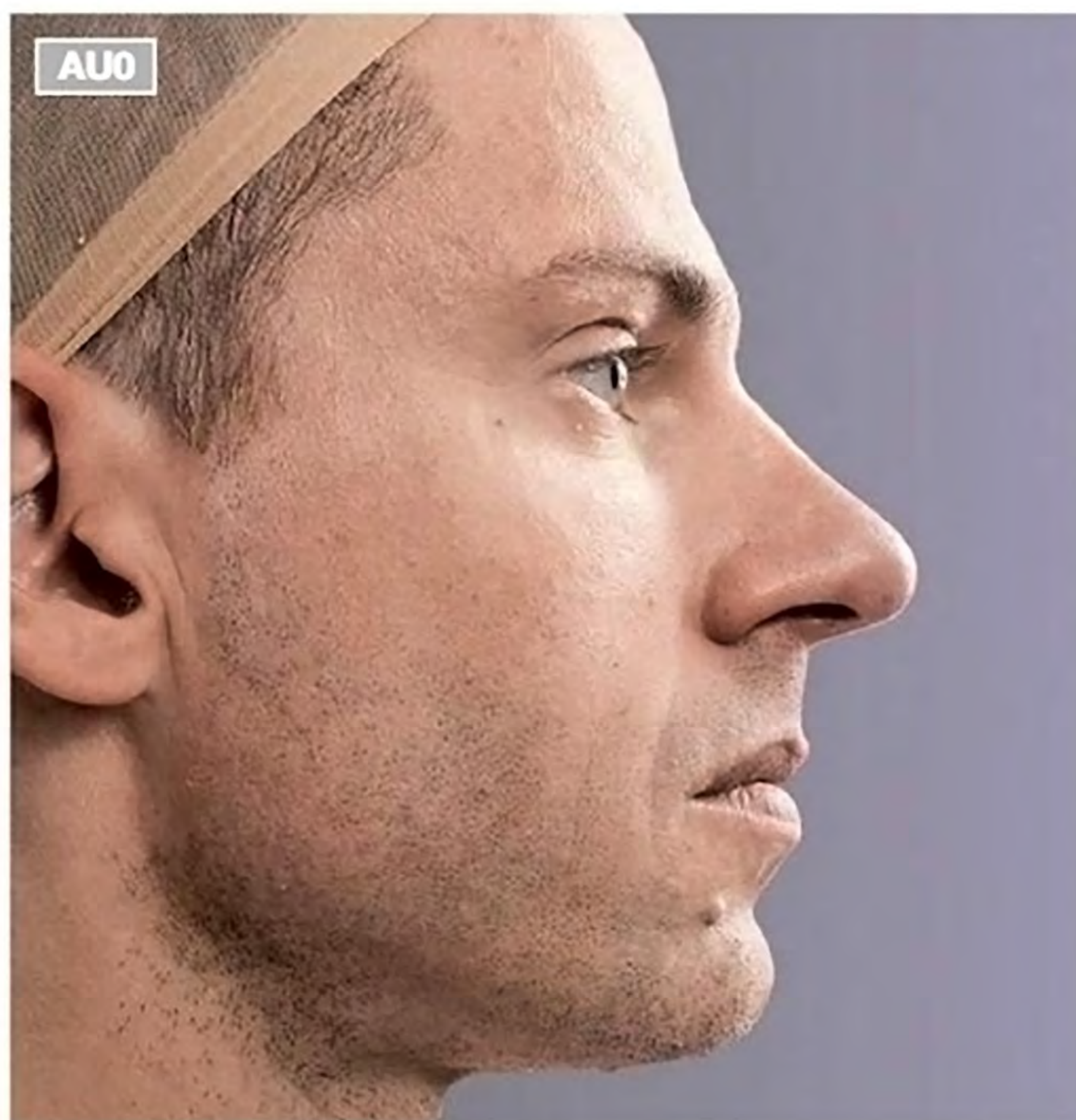

FACIAL EXPRESSIONS

DISGUST: ACTION UNITS 4+6+9+11+15+17

CORRUGATOR SUPERCILII, **PRO CERUS**, **DEPRESSOR SUPERCILII**,
ZYGOMATIC MINOR, **LEVATOR LABII SUPERIORIS ALAEQUE NASI**, **ORBICULARIS OCULI**
 (orbital portion), **DEPRESSOR ANGULI ORIS** AND **MENTALIS** MUSCLES



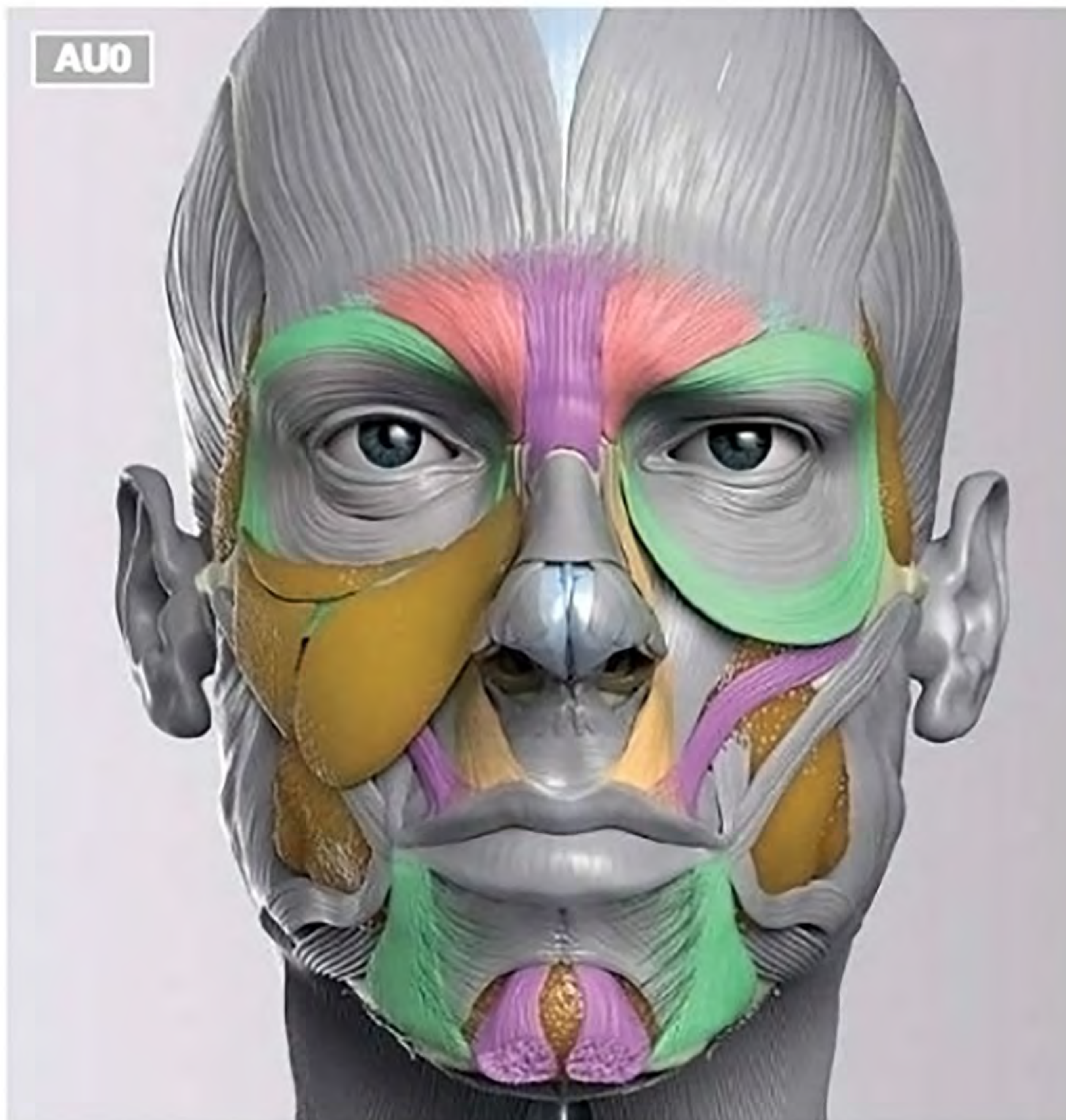

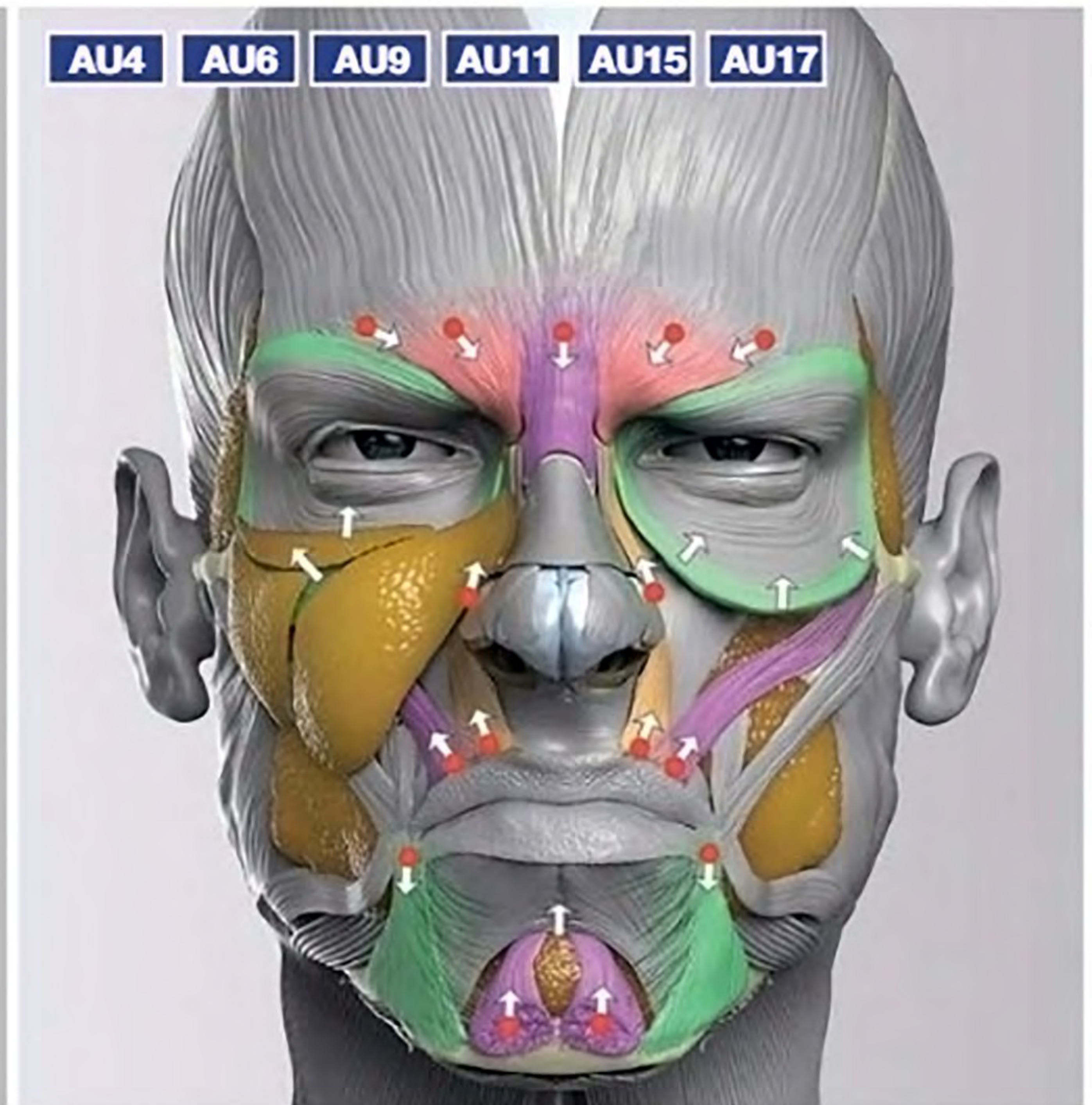

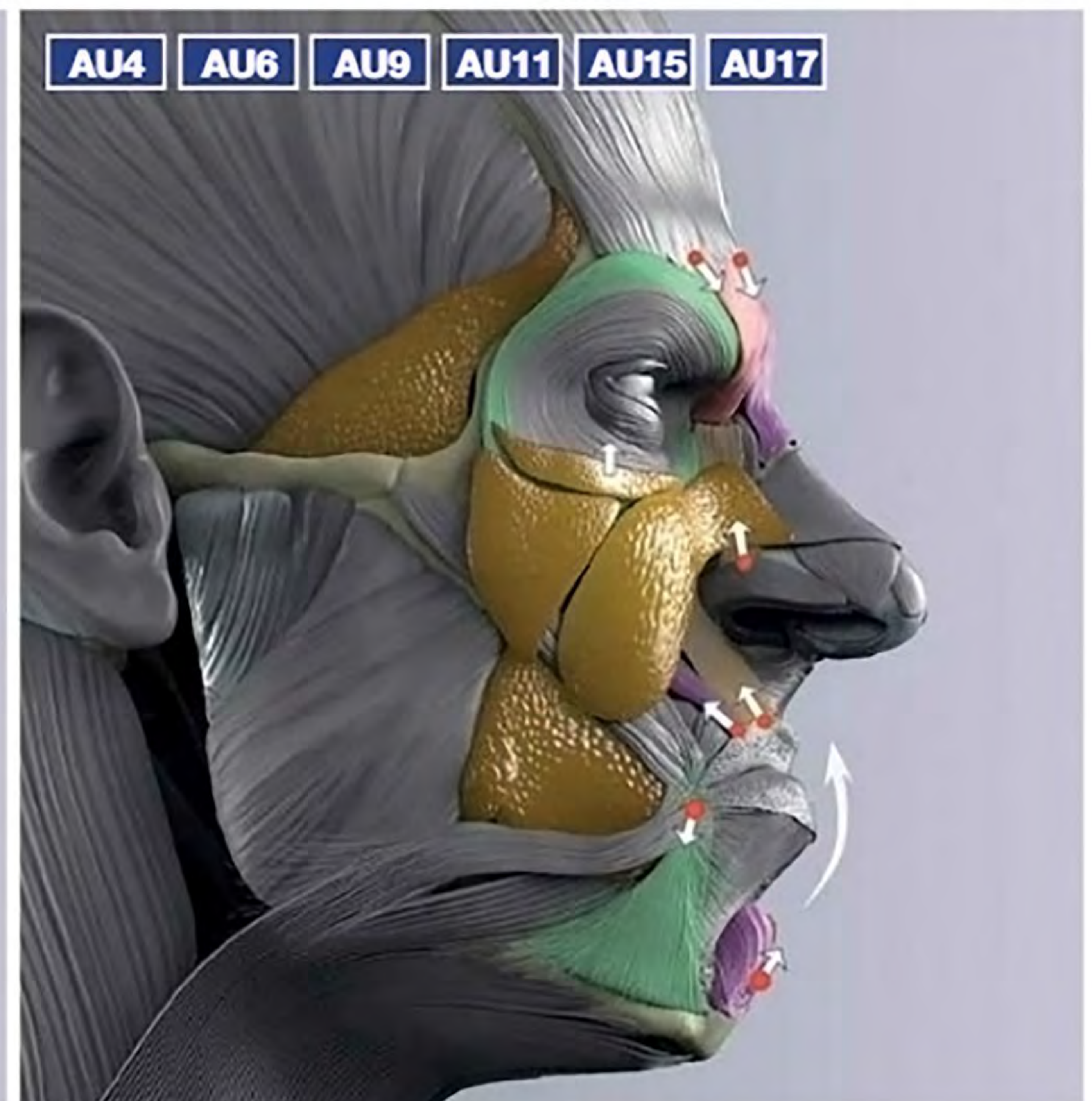

FACIAL EXPRESSIONS

DISGUST

AU4 AU9 AU7 AU17



AU9 AU15



FACIAL EXPRESSIONS

DISGUST

AU4 AU9 AU25



AU4 AU6 AU9 AU25 AU26



FACIAL EXPRESSIONS

DISGUST

AU4 AU9 AU25



AU4 AU7 AU9 AU15 AU43



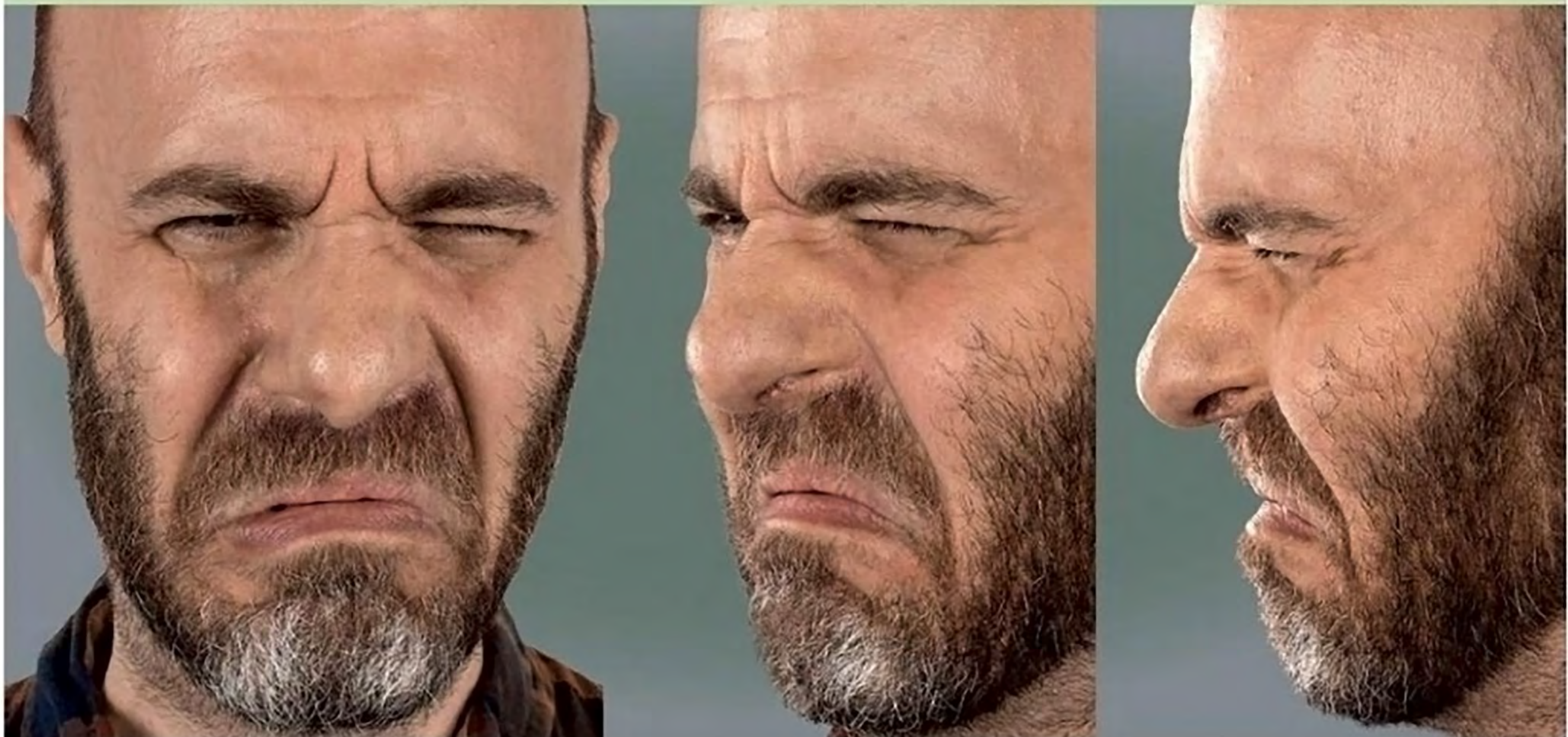

FACIAL EXPRESSIONS

DISGUST

AU1+2 AU7 AU9 AU11 AU25



AU4 AU9 AU25



FACIAL EXPRESSIONS

DISGUST

AU4 AU11



AU9 AU15 AU19 AU25 AU26



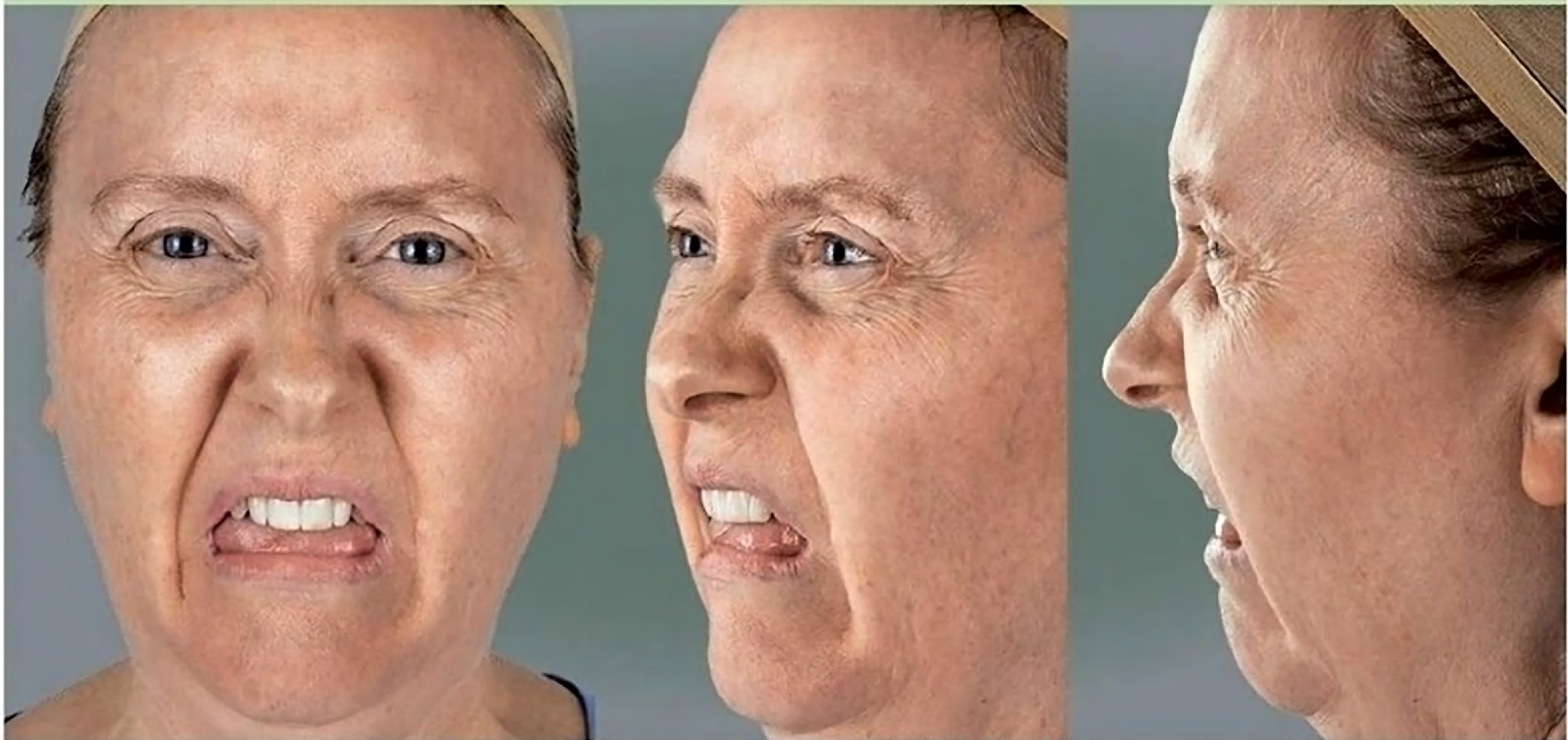

FACIAL EXPRESSIONS

DISGUST

AU4 AU9 AU15



AU4 AU9 AU15 AU25



FACIAL EXPRESSIONS

SADNESS: ACTION UNITS 1+4+15

FRONTALIS, CORRUGATOR SUPERCILII, DEPRESSOR SUPERCILII, AND DEPRESSOR ANGULI ORIS MUSCLES



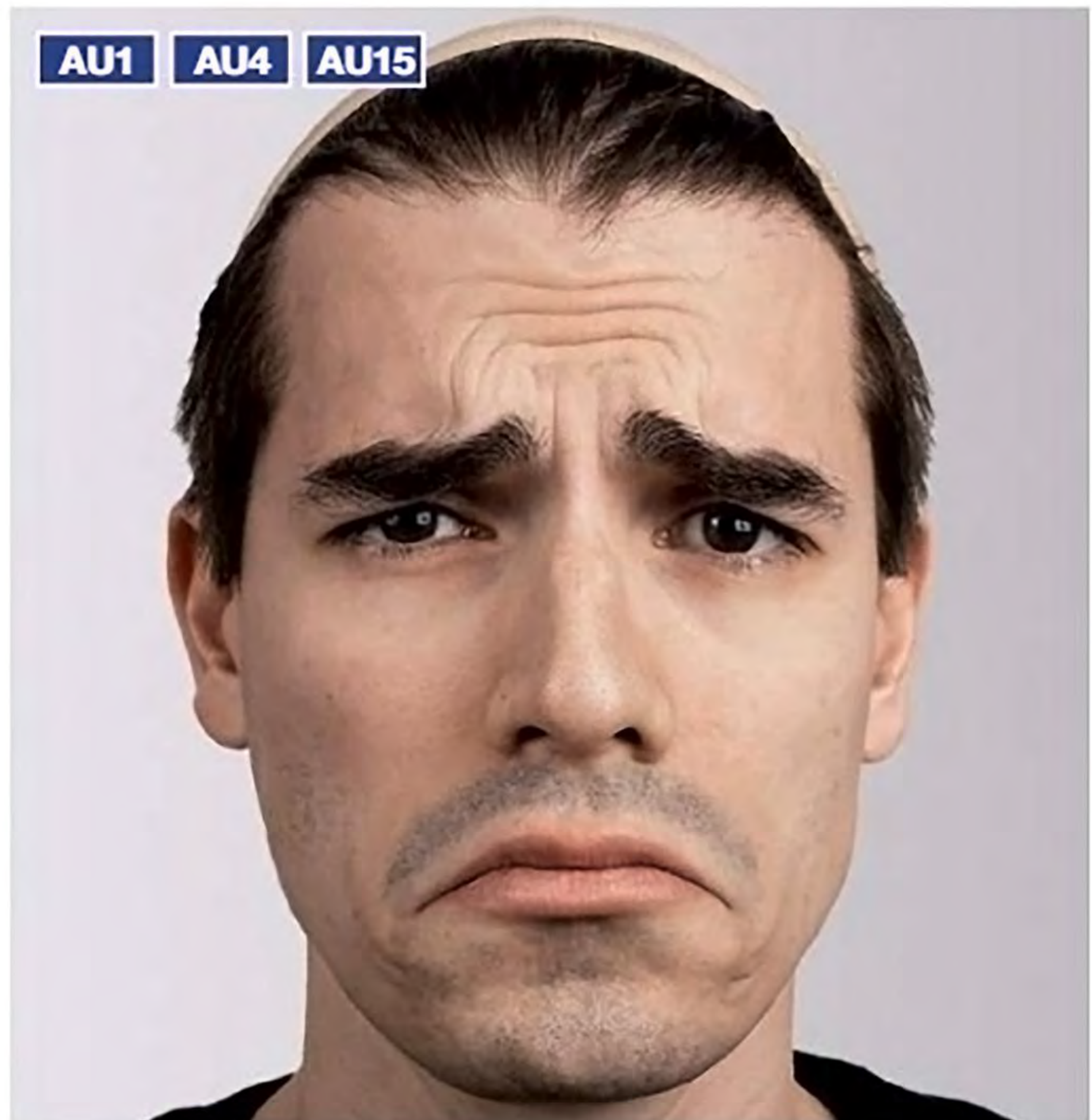

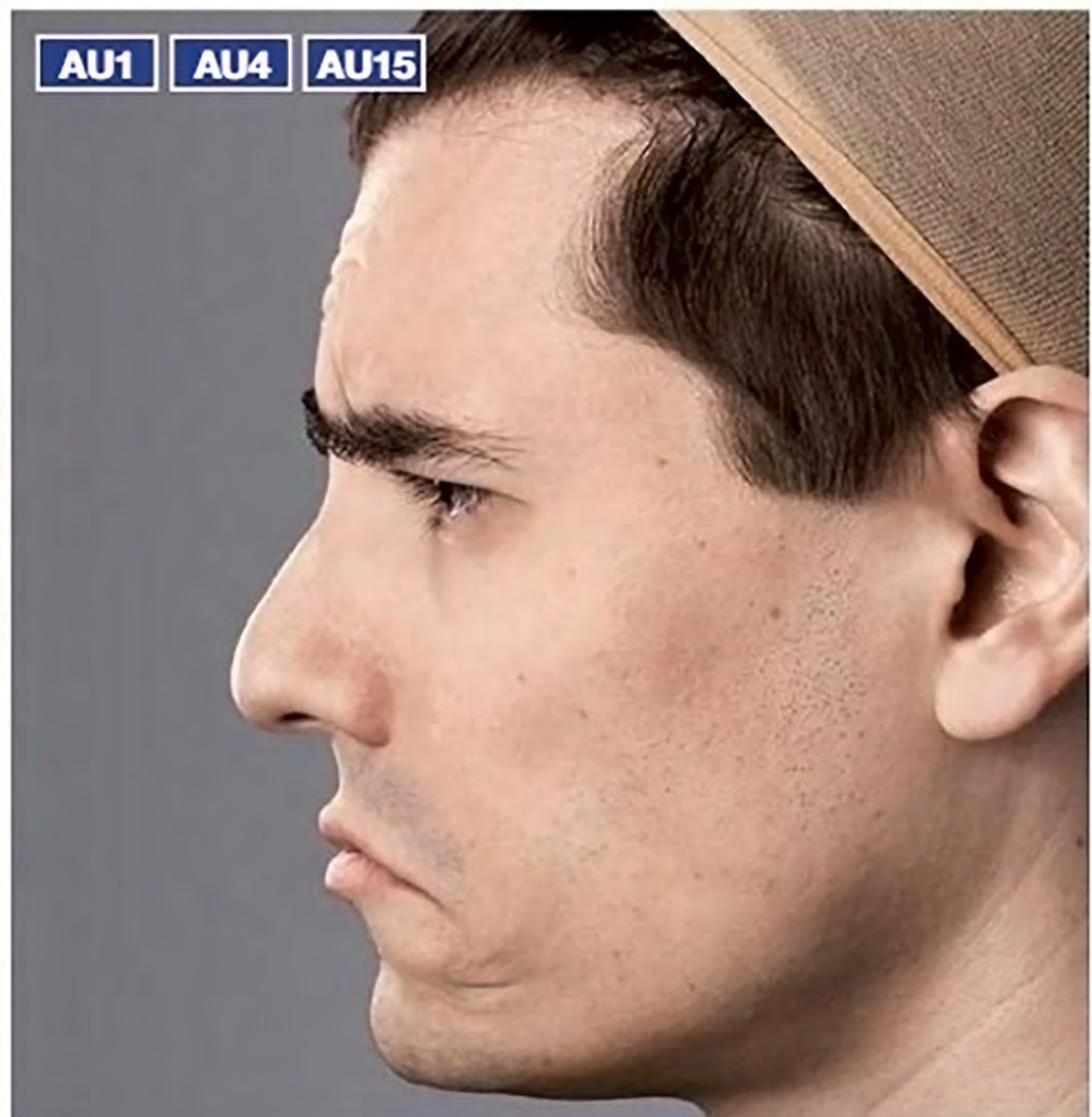

FACIAL EXPRESSIONS

SADNESS: ACTION UNITS 1+4+15

FRONTALIS, CORRUGATOR SUPERCILII, DEPRESSOR SUPERCILII, AND DEPRESSOR ANGULI ORIS MUSCLES



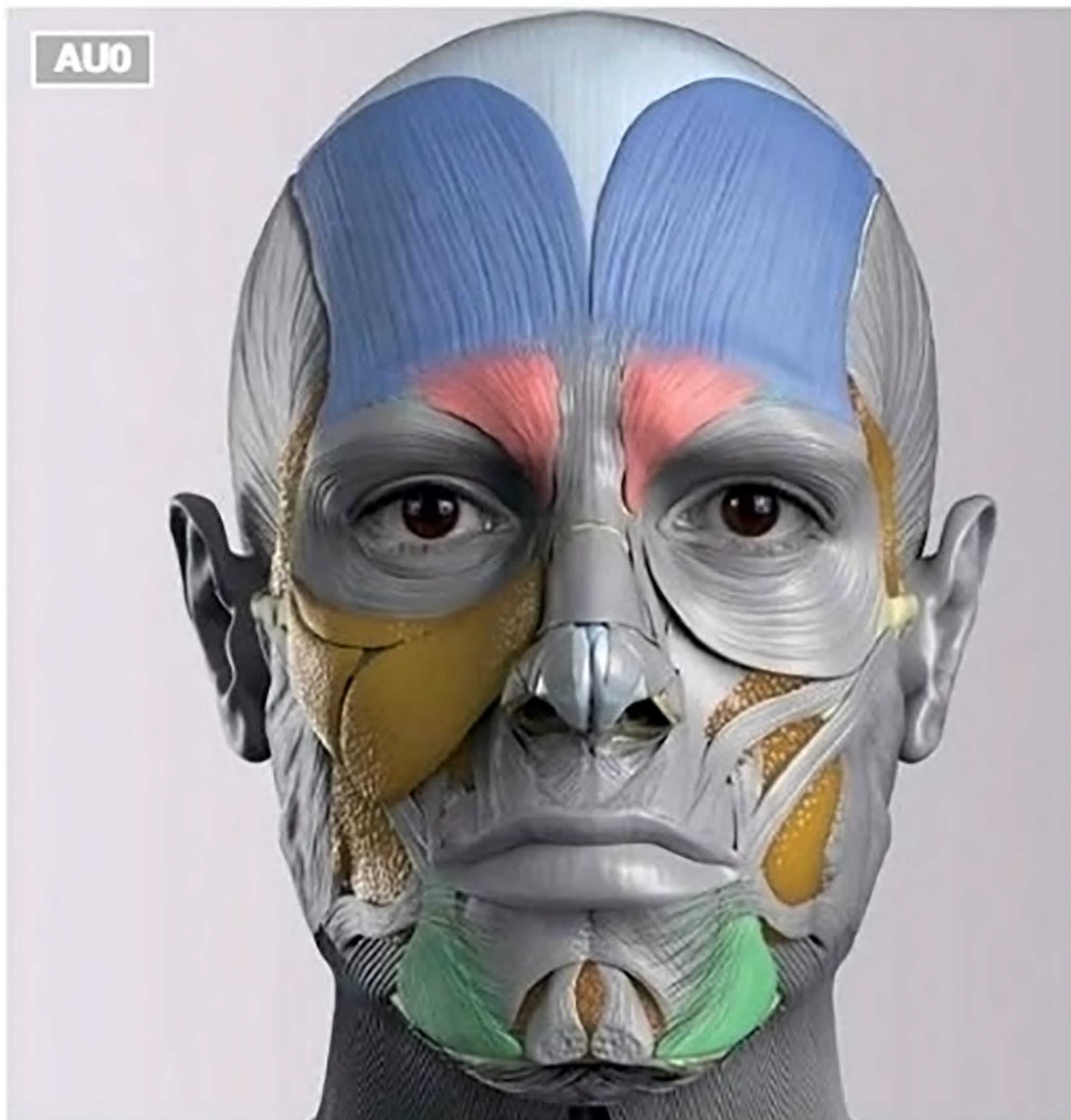

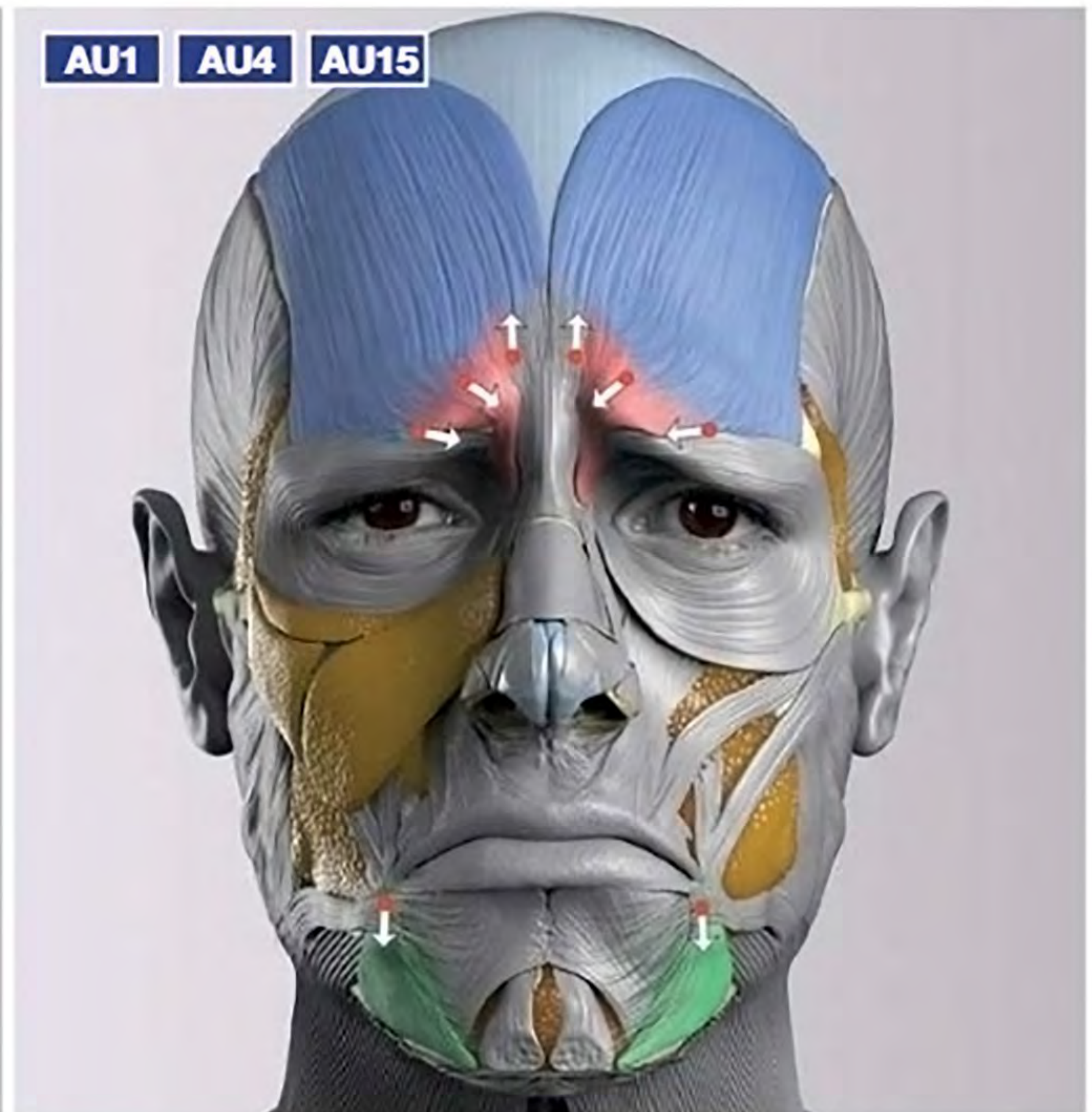

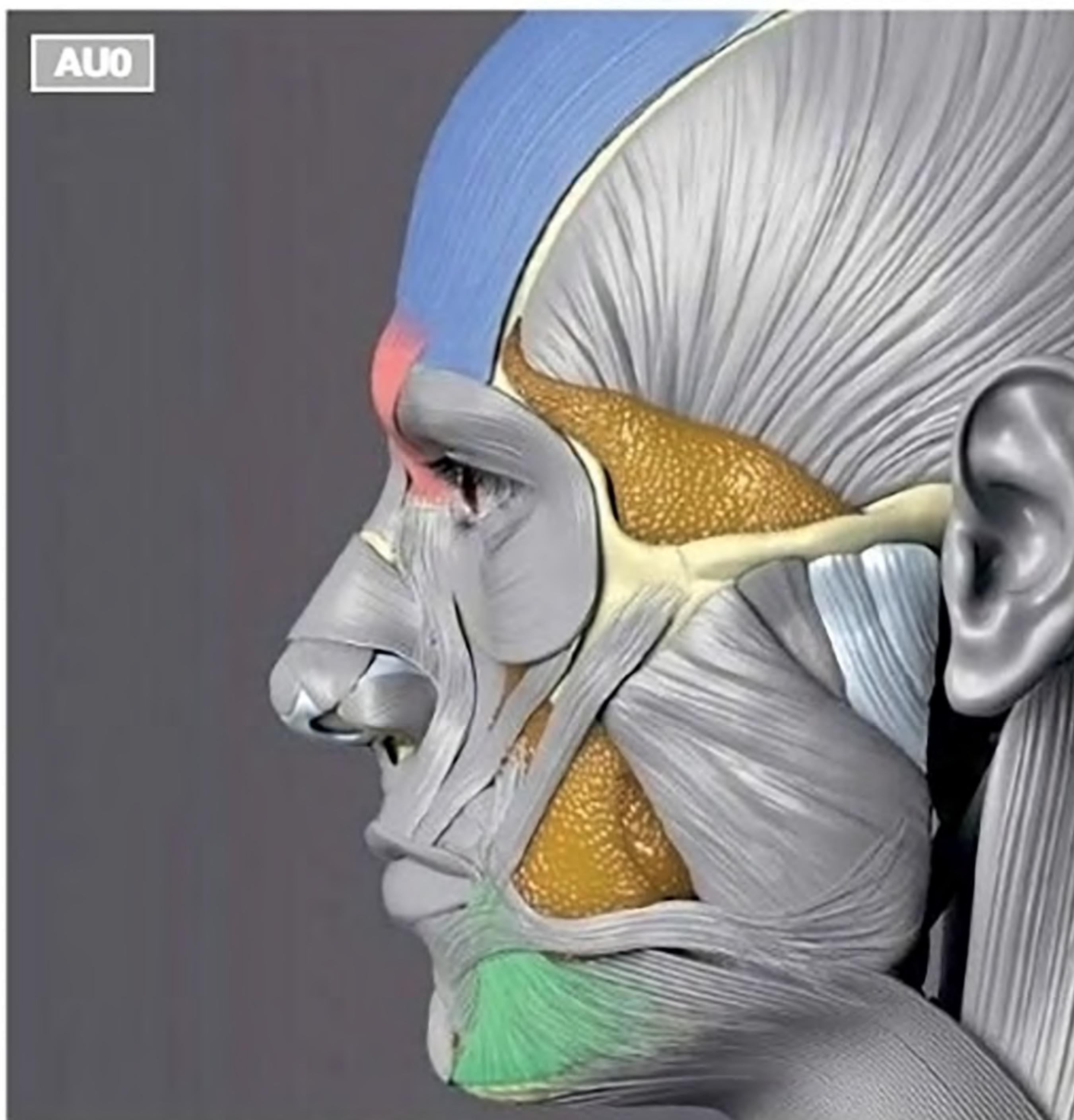

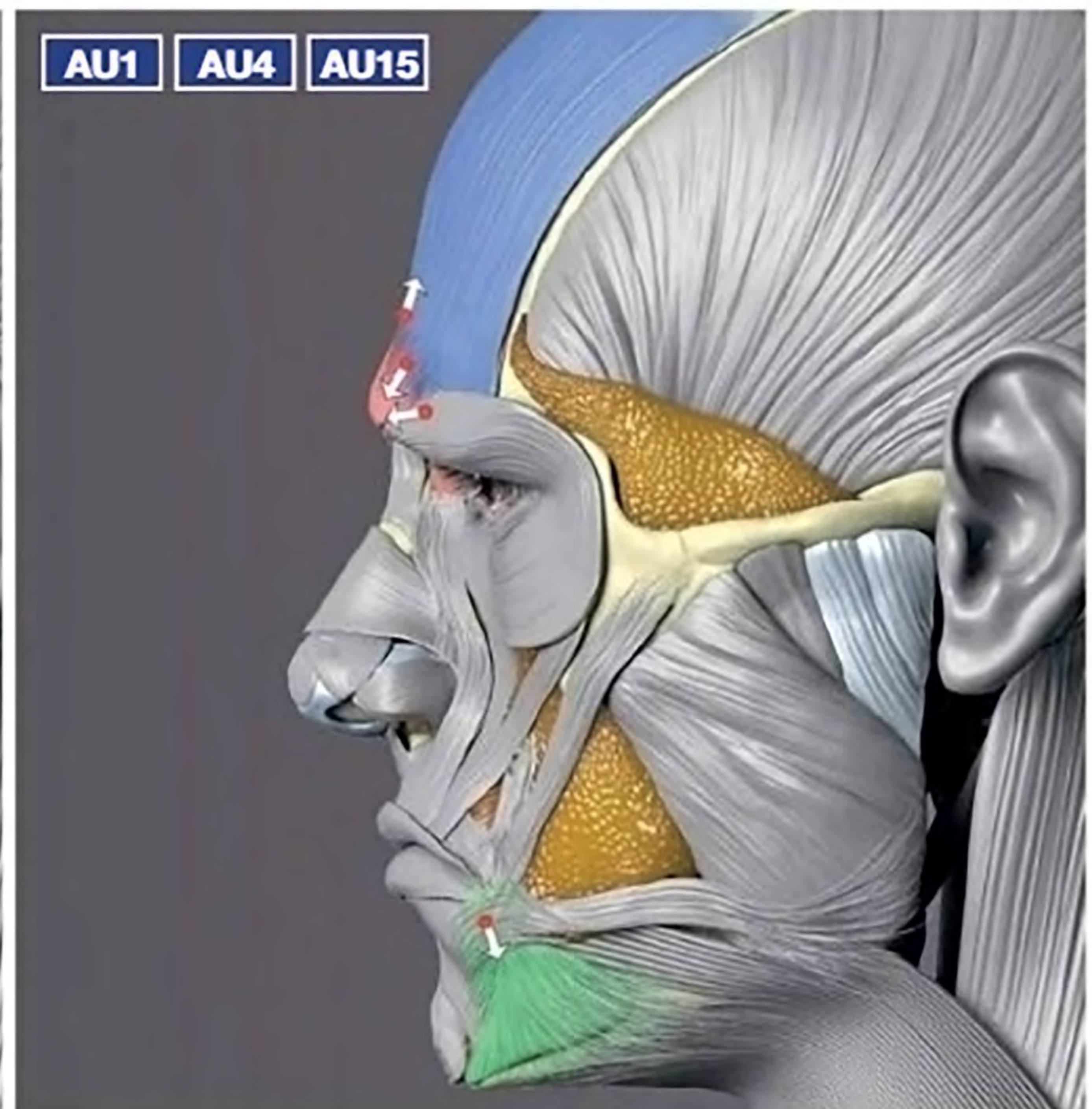

FACIAL EXPRESSIONS

SADNESS

AU1+2 AU15 AU17



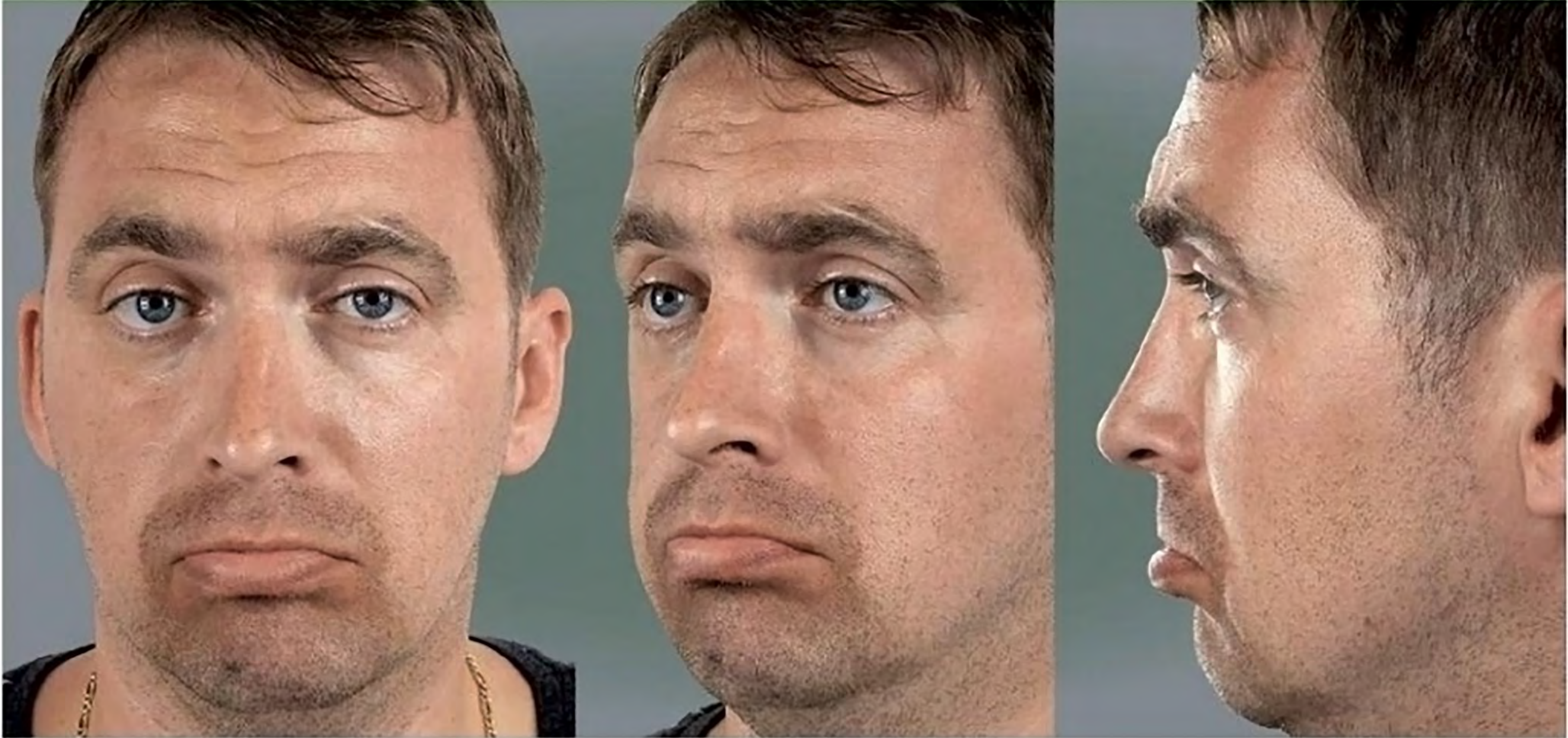

AU1 AU11 AU15



FACIAL EXPRESSIONS

SADNESS

AU1 AU15



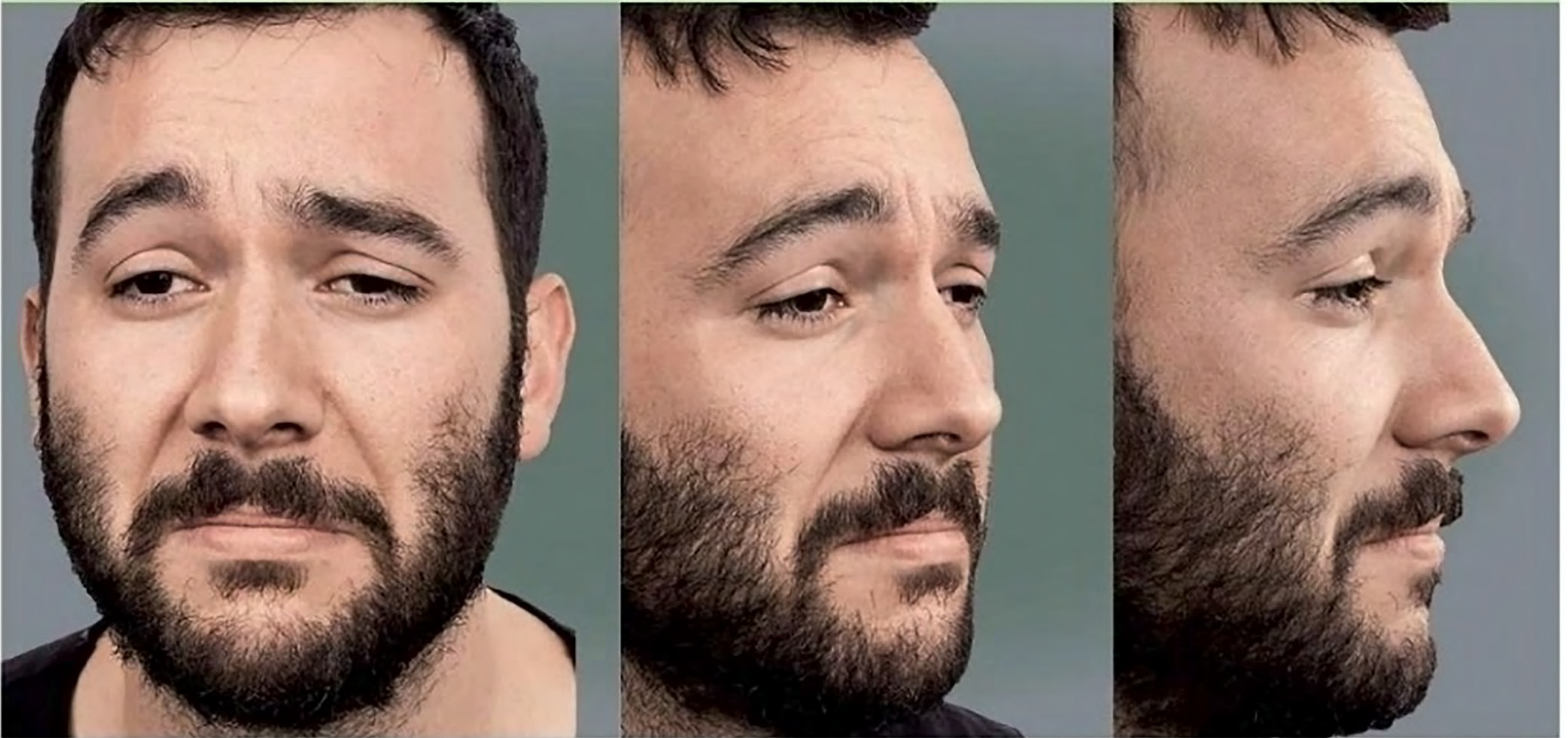

AU1 AU15



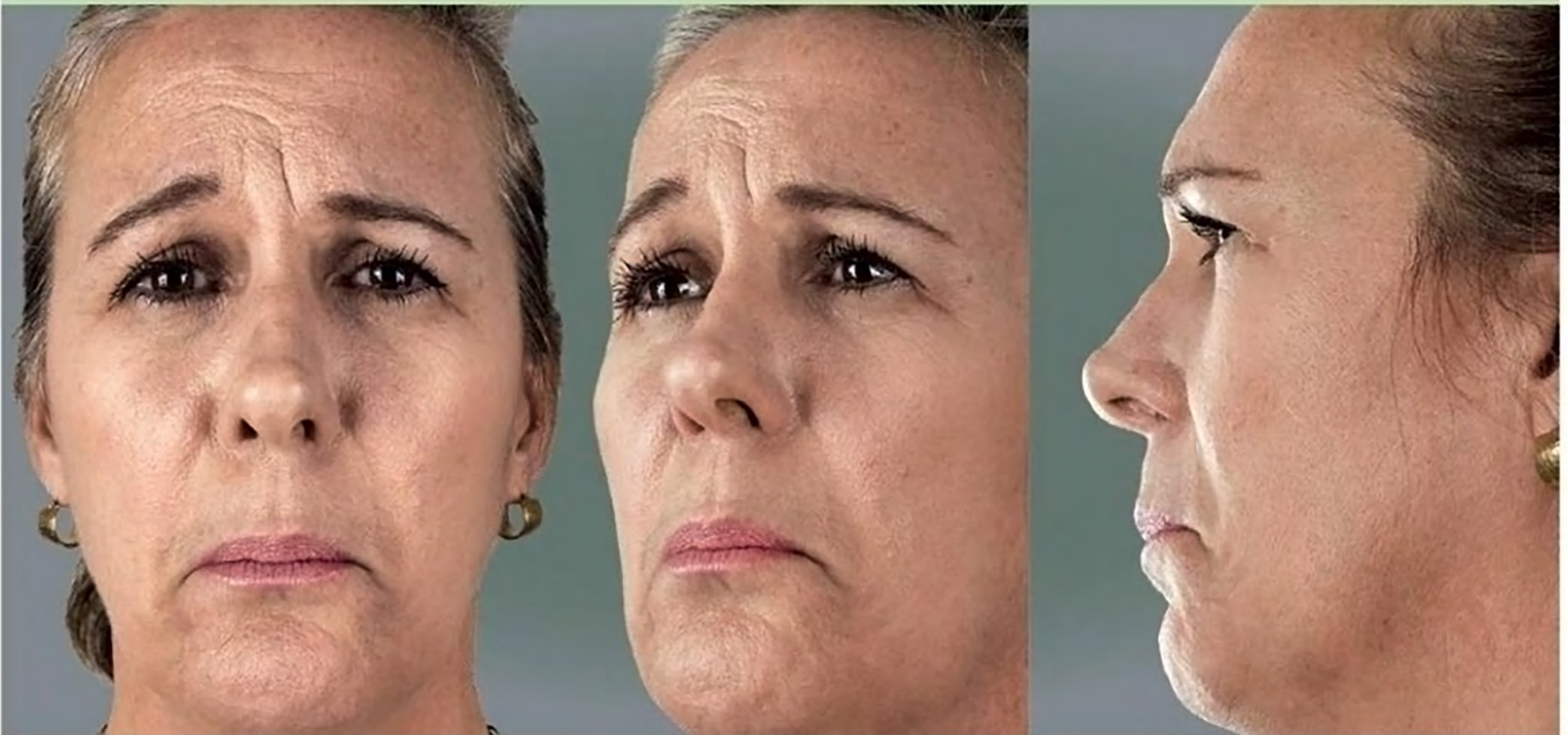

FACIAL EXPRESSIONS

SADNESS

AU1



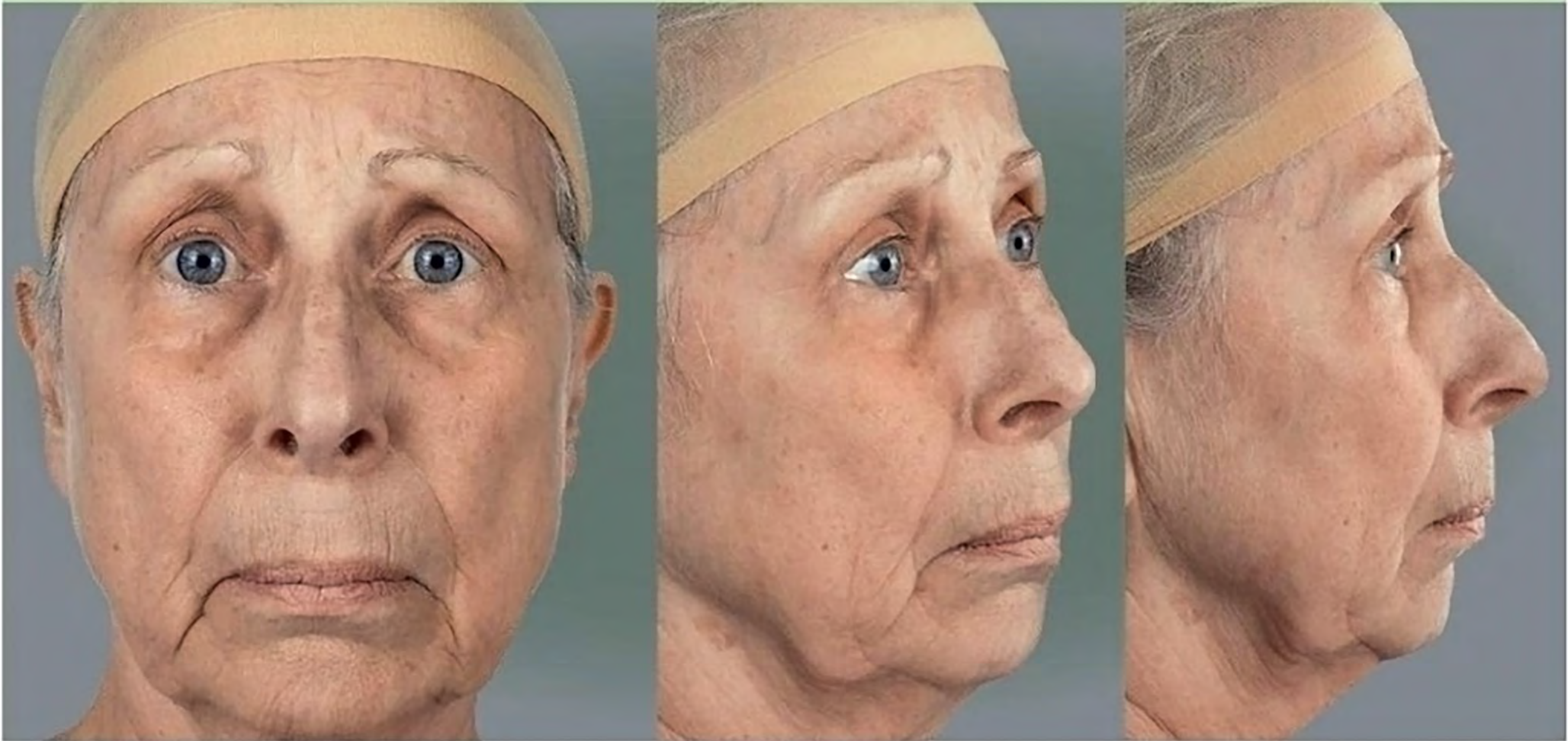

AU1 AU11 AU15 AU17



FACIAL EXPRESSIONS

SADNESS

AU11



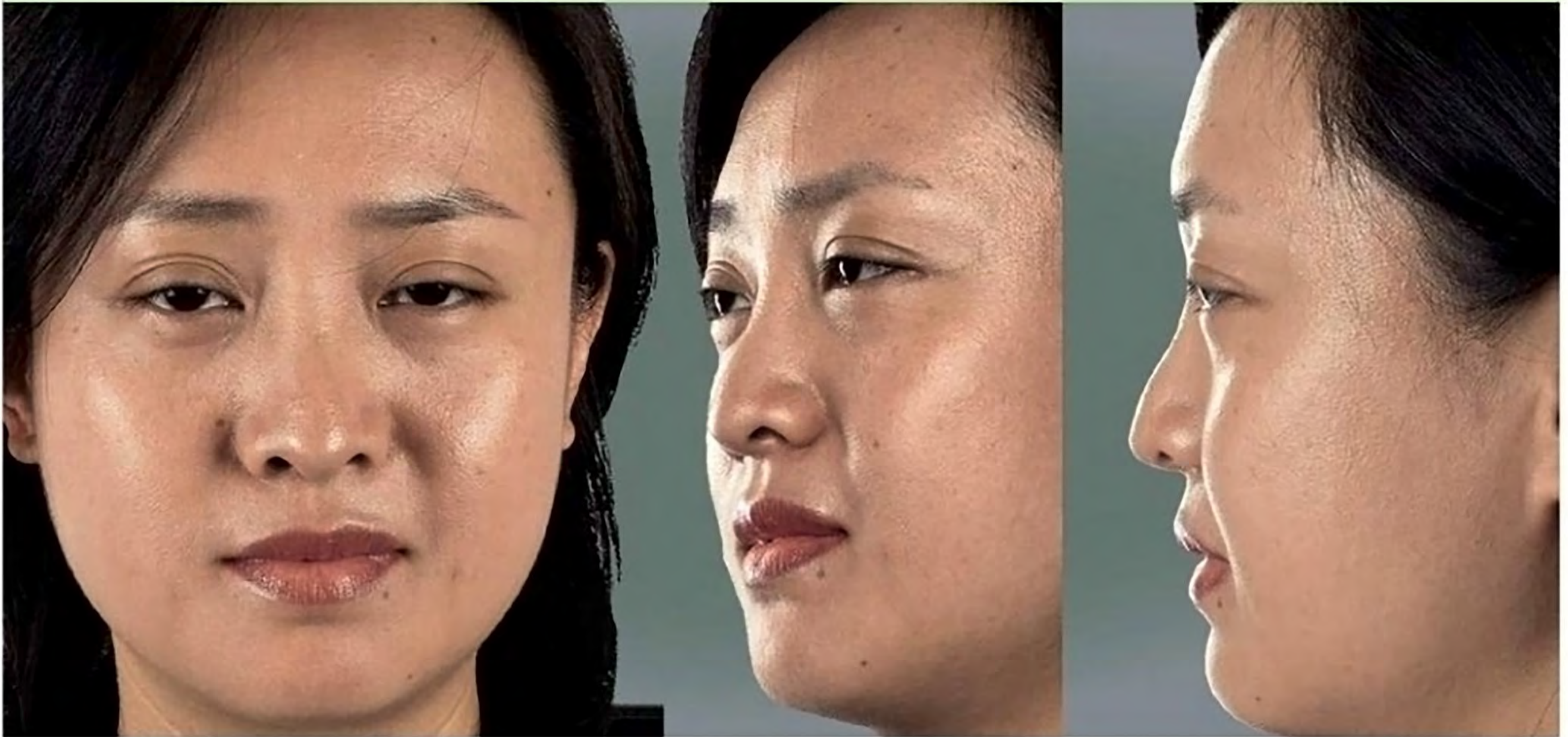

AU1 AU15 AU43 AU44



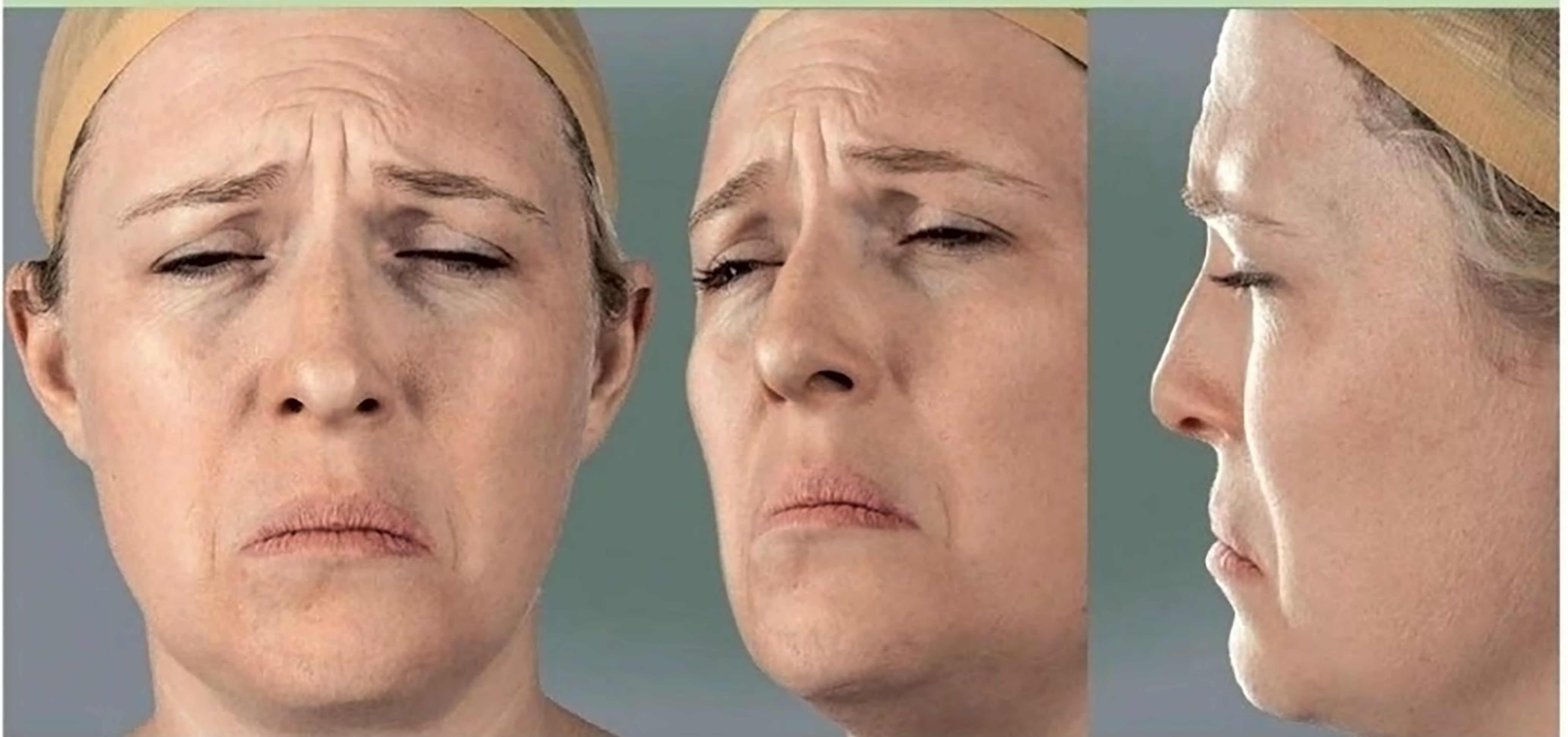

FACIAL EXPRESSIONS

SADNESS

AU1 AU15



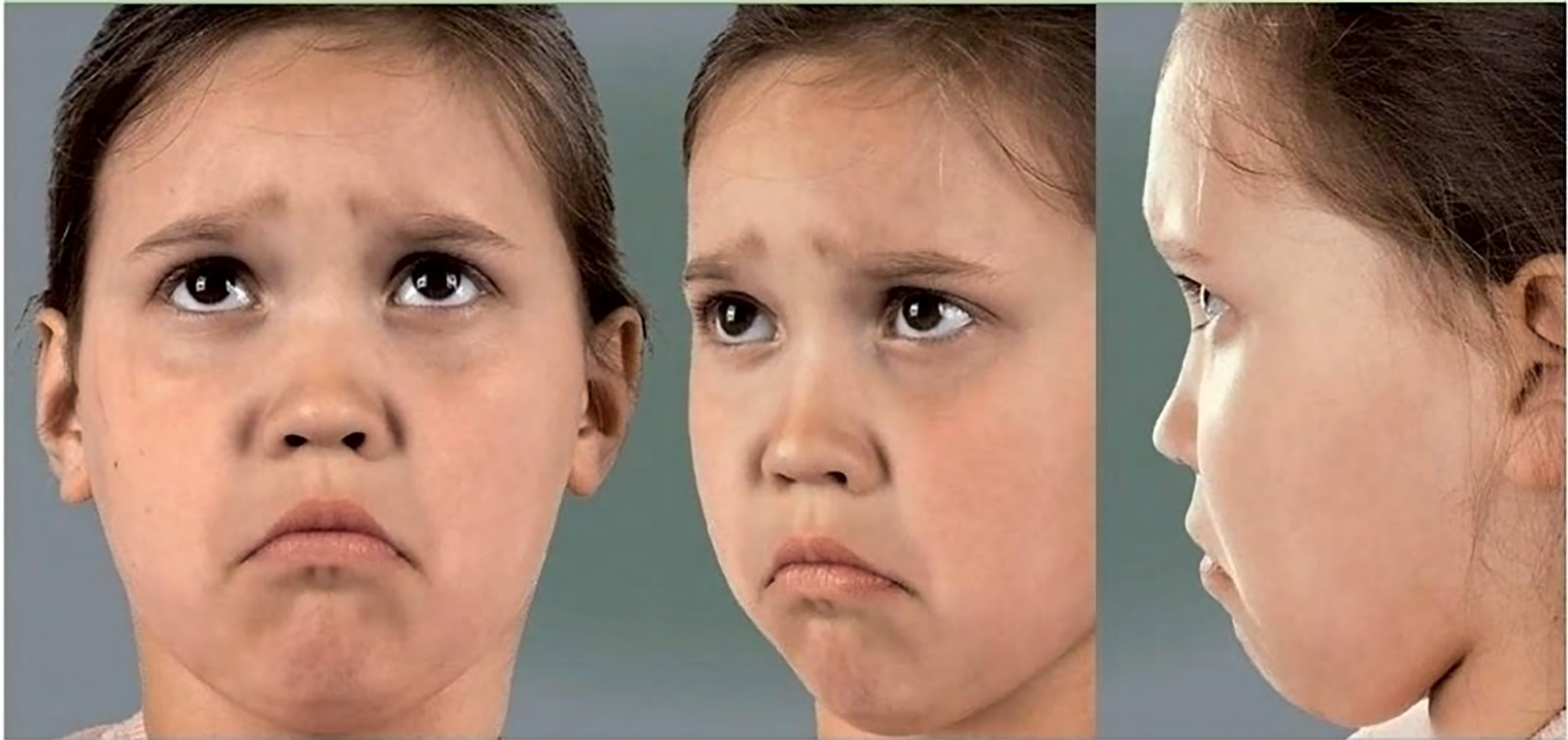

AU15 AU44



FACIAL EXPRESSIONS

SADNESS

AU23 AU44



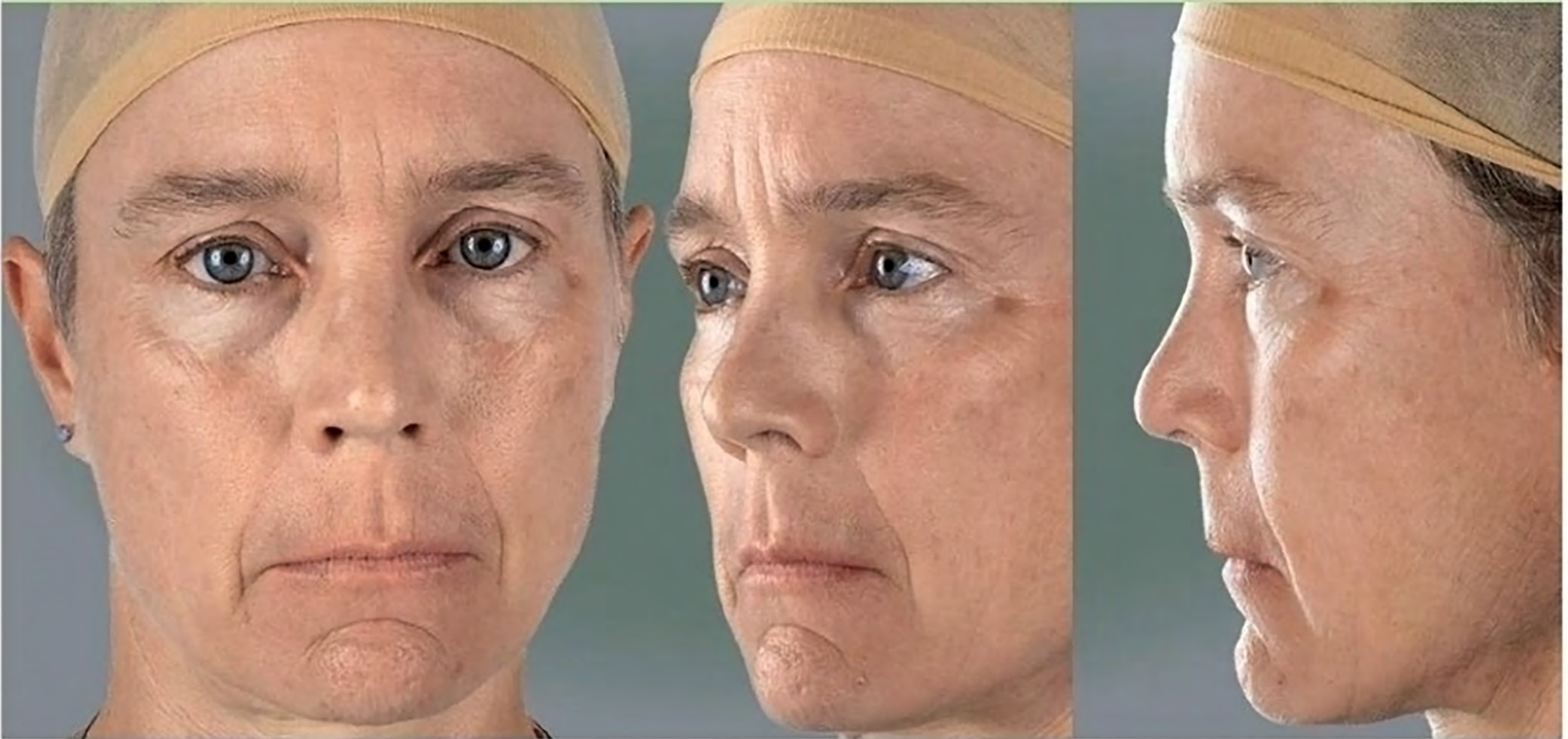

AU1 AU15 AU17 AU44



FACIAL EXPRESSIONS

CONTEMPT: ACTION UNITS 6+12+14
BUCCINATOR, **ZYGOMATICUS MAJOR**,
ORBICULARIS OCULI (orbital portion)



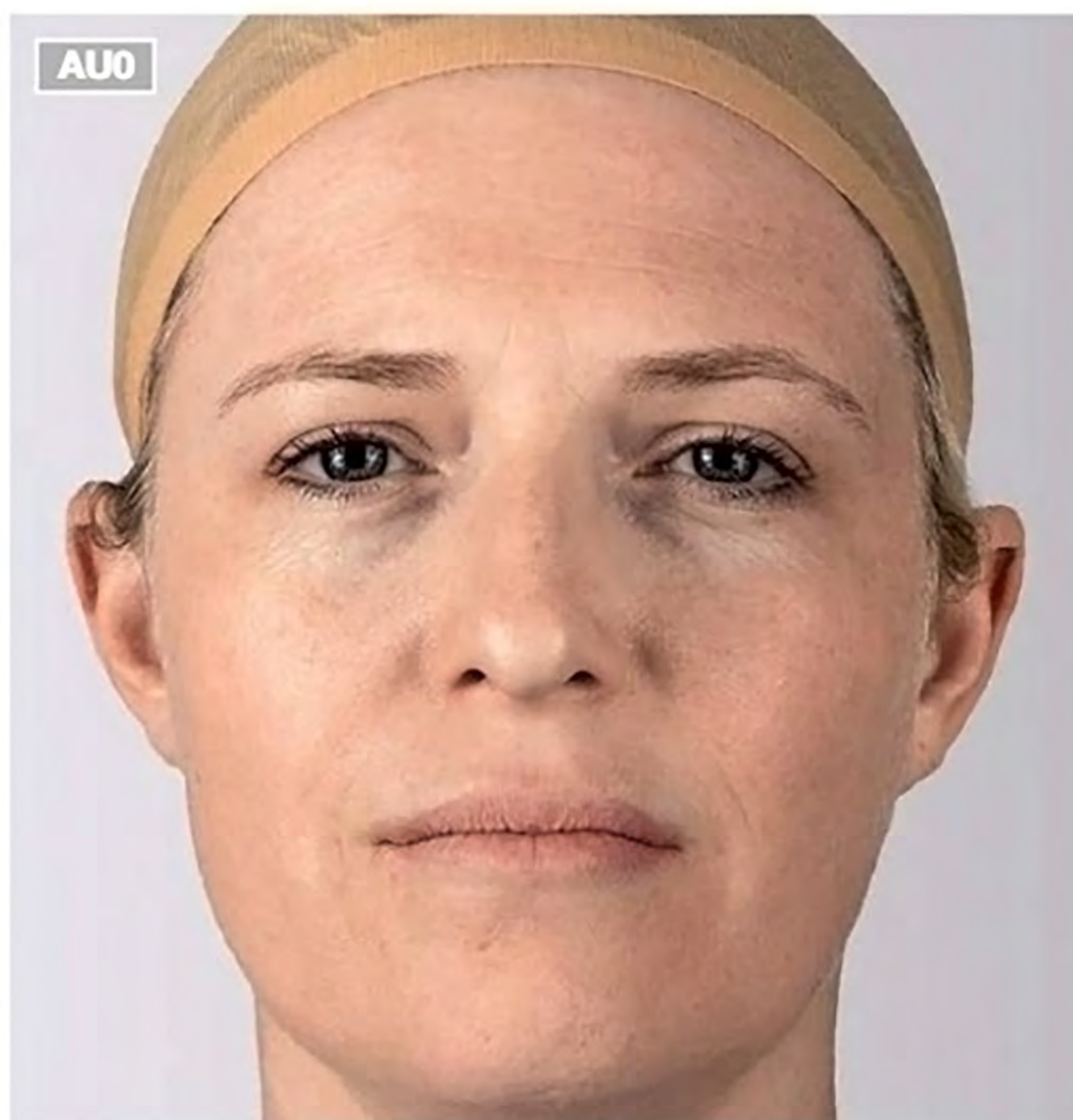

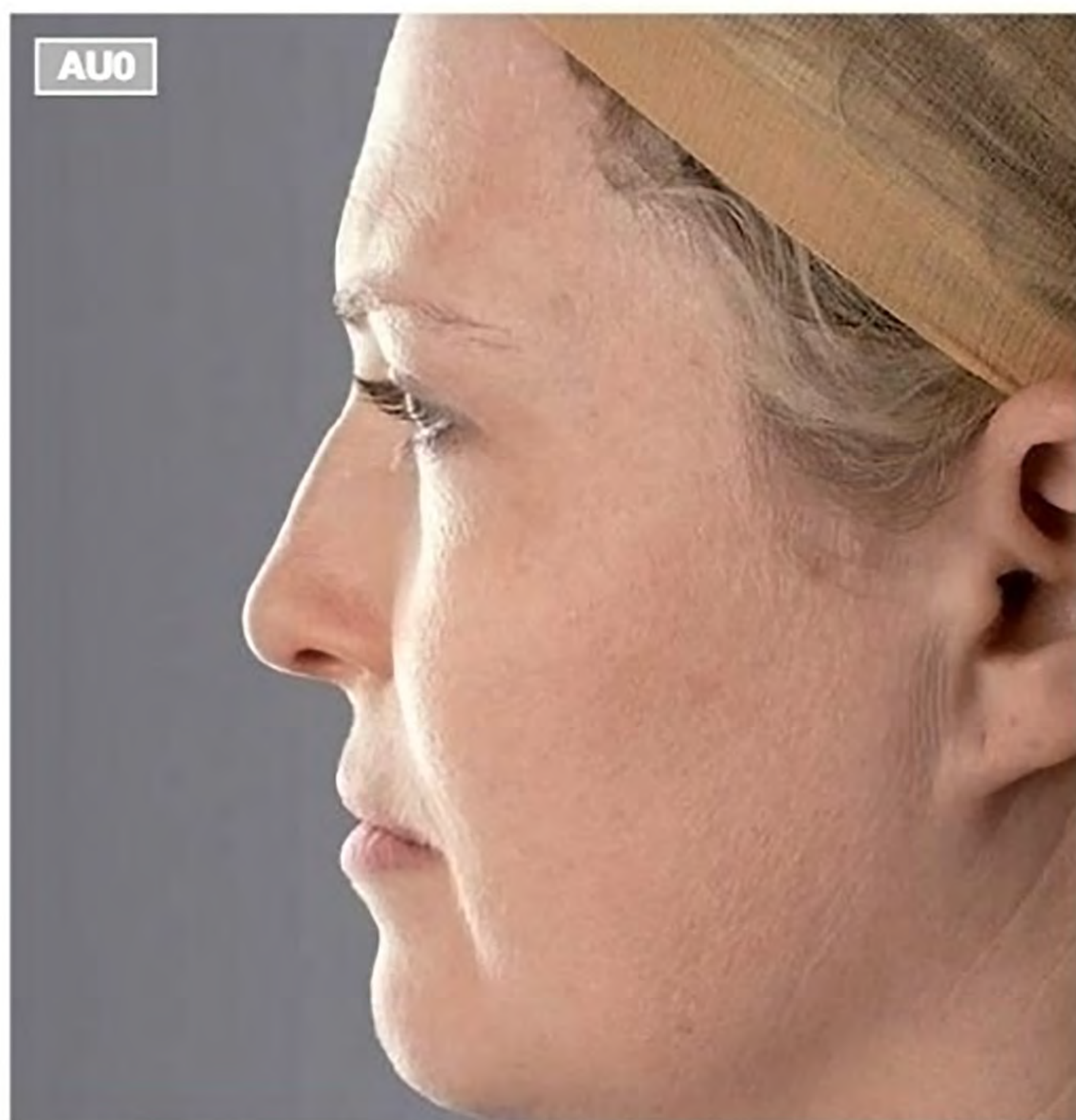

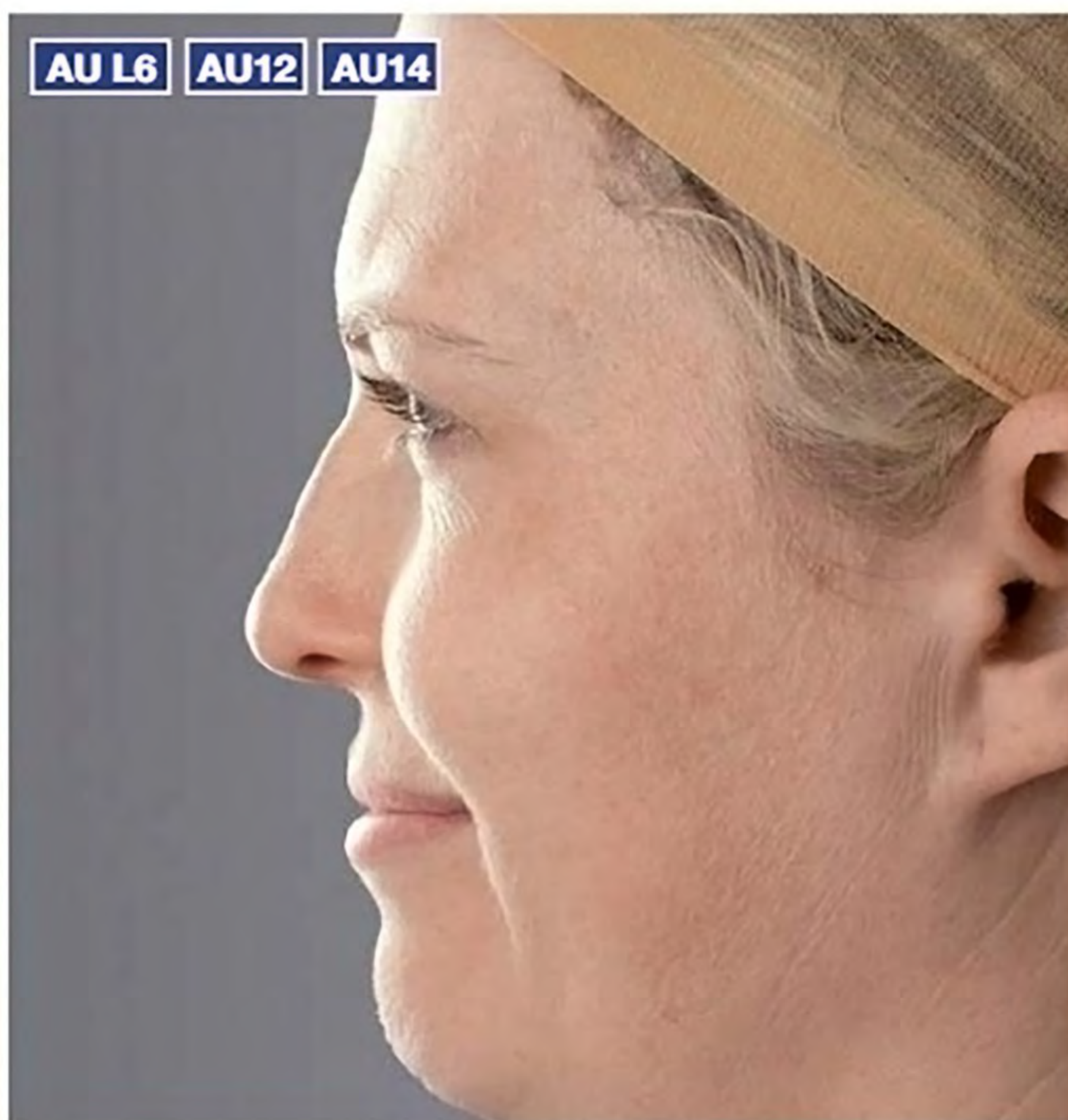

FACIAL EXPRESSIONS

CONTEMPT: ACTION UNITS 6+12+14
BUCCINATOR, **ZYGOMATICUS MAJOR**,
ORBICULARIS OCULI (orbital portion)



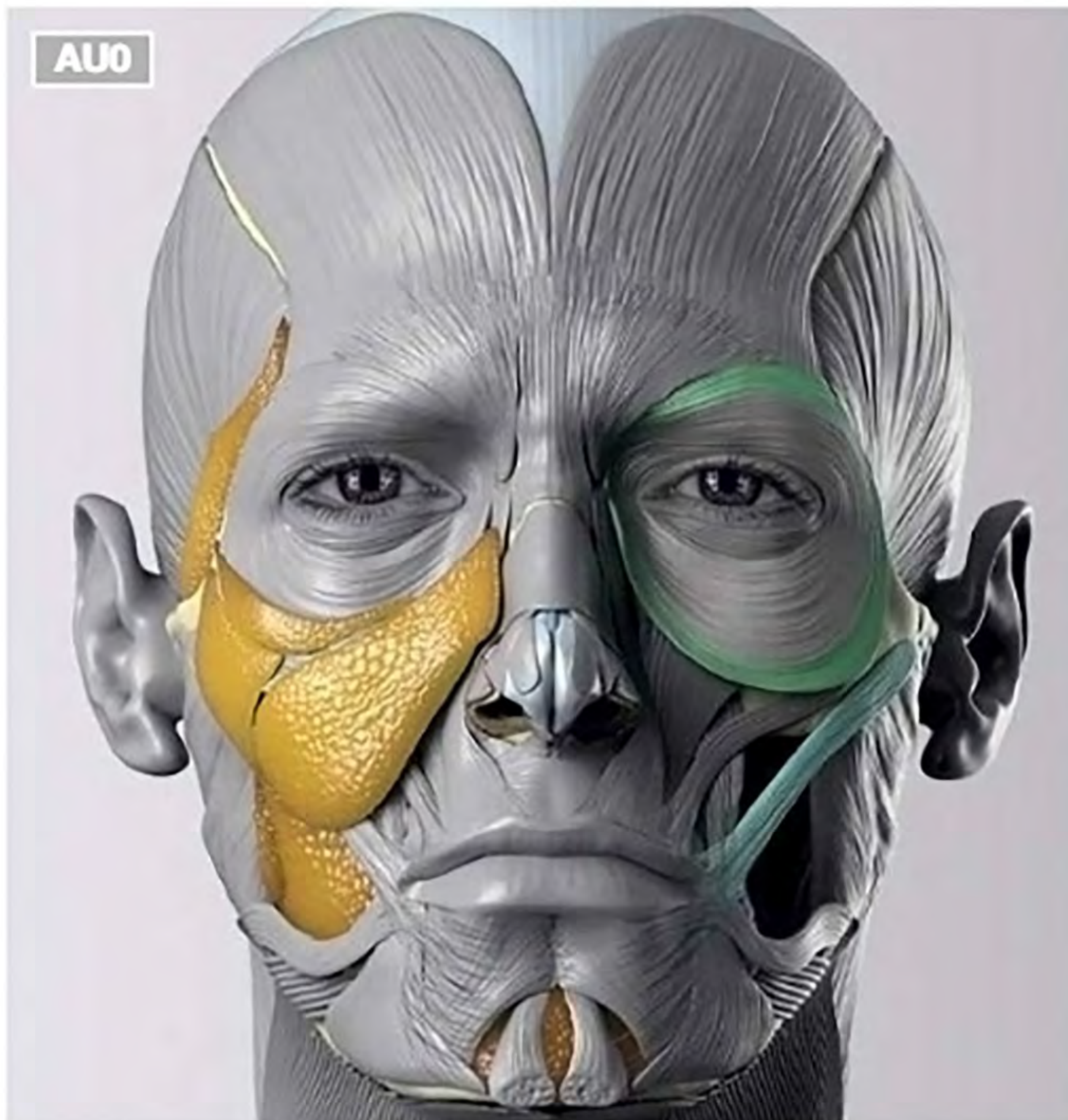

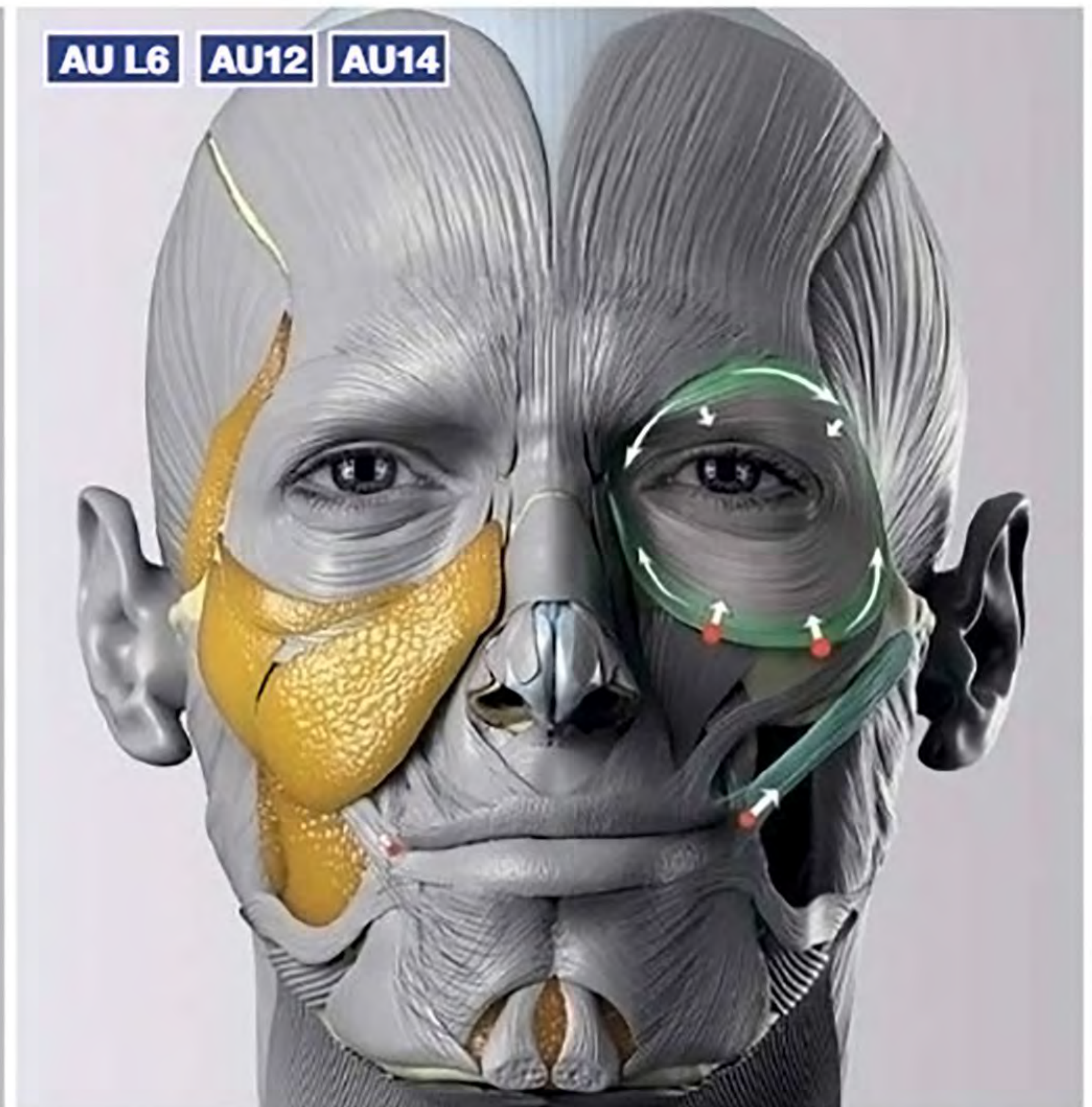

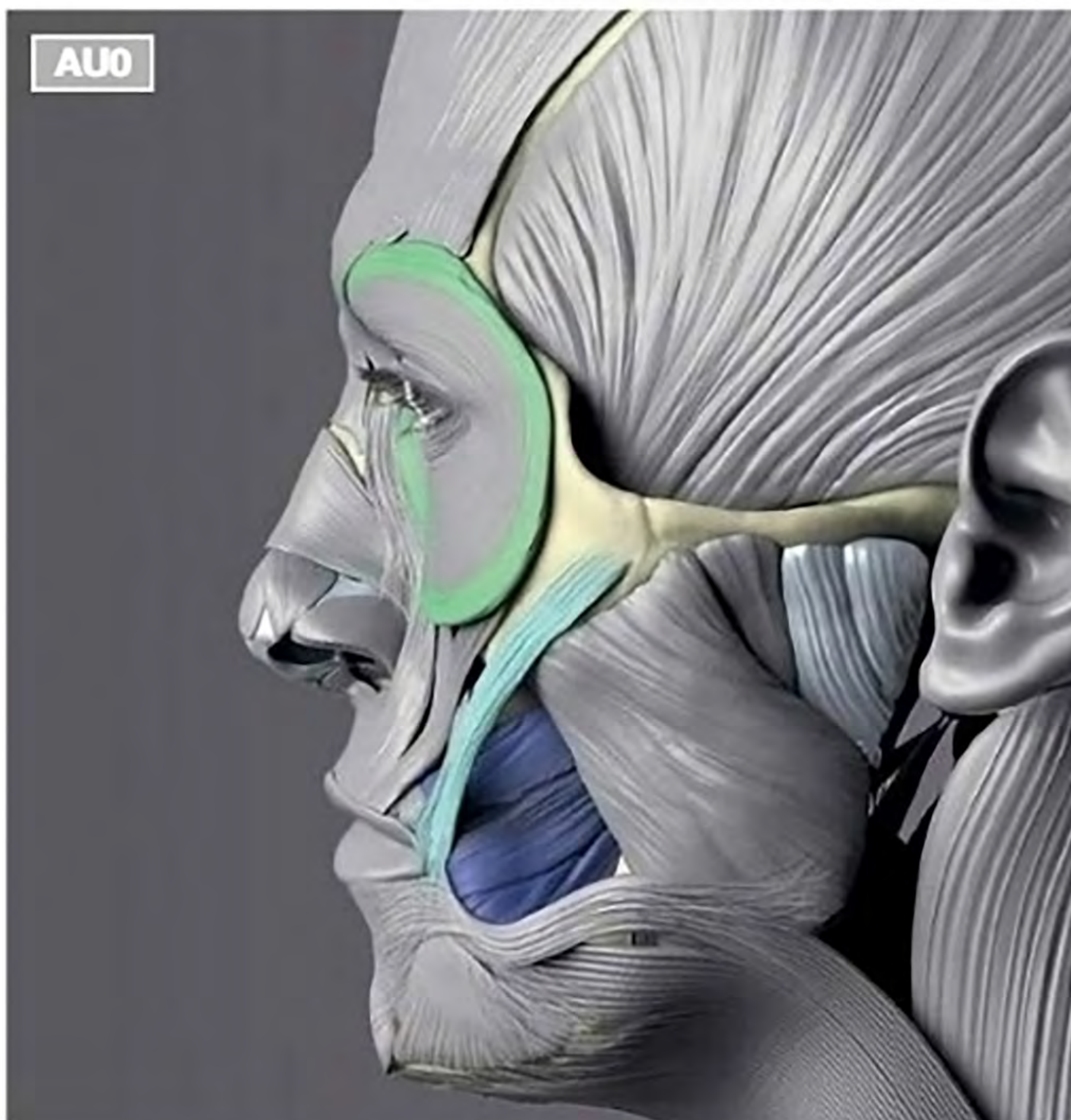

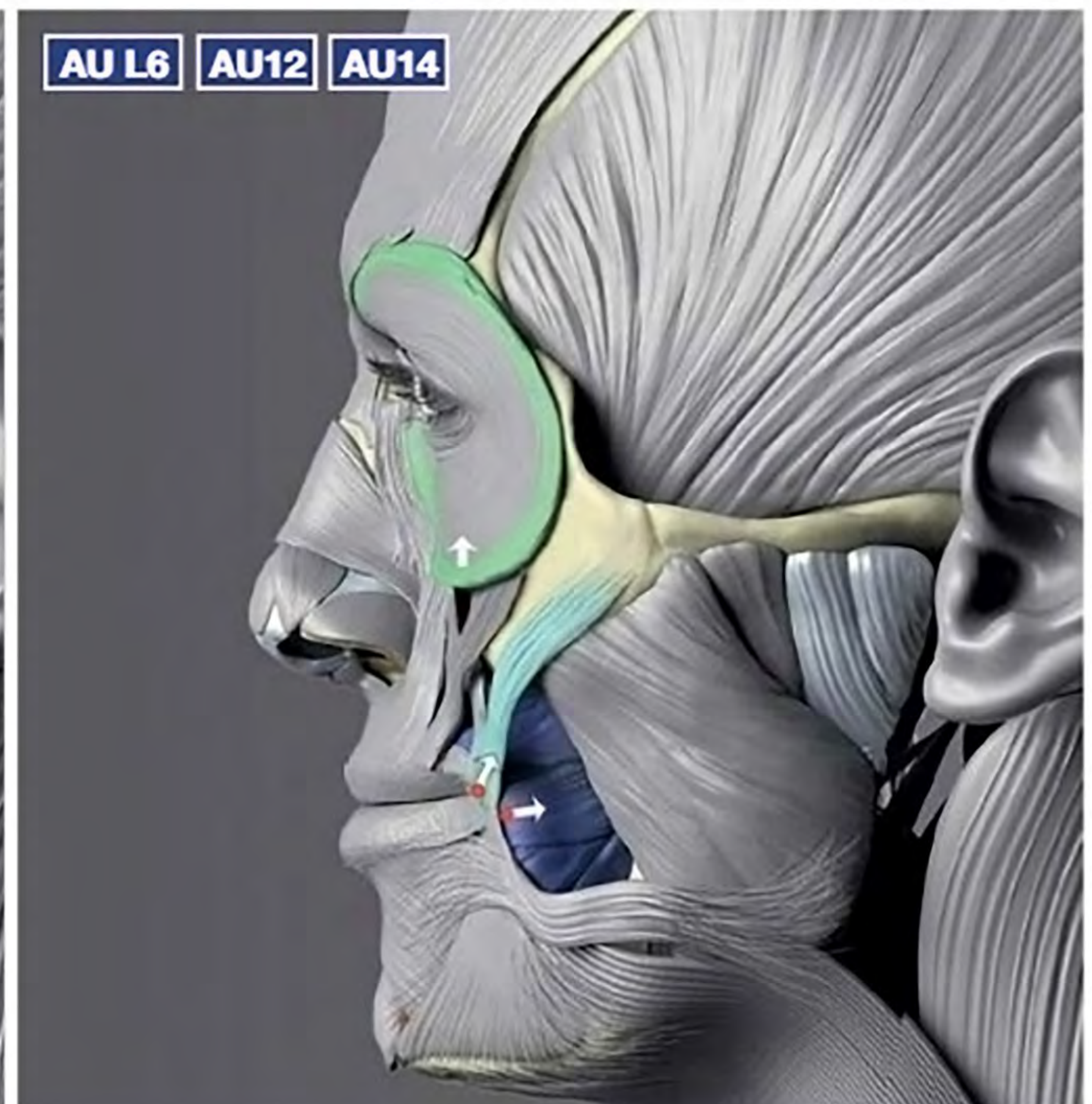

FACIAL EXPRESSIONS

CONTEMPT

AU R12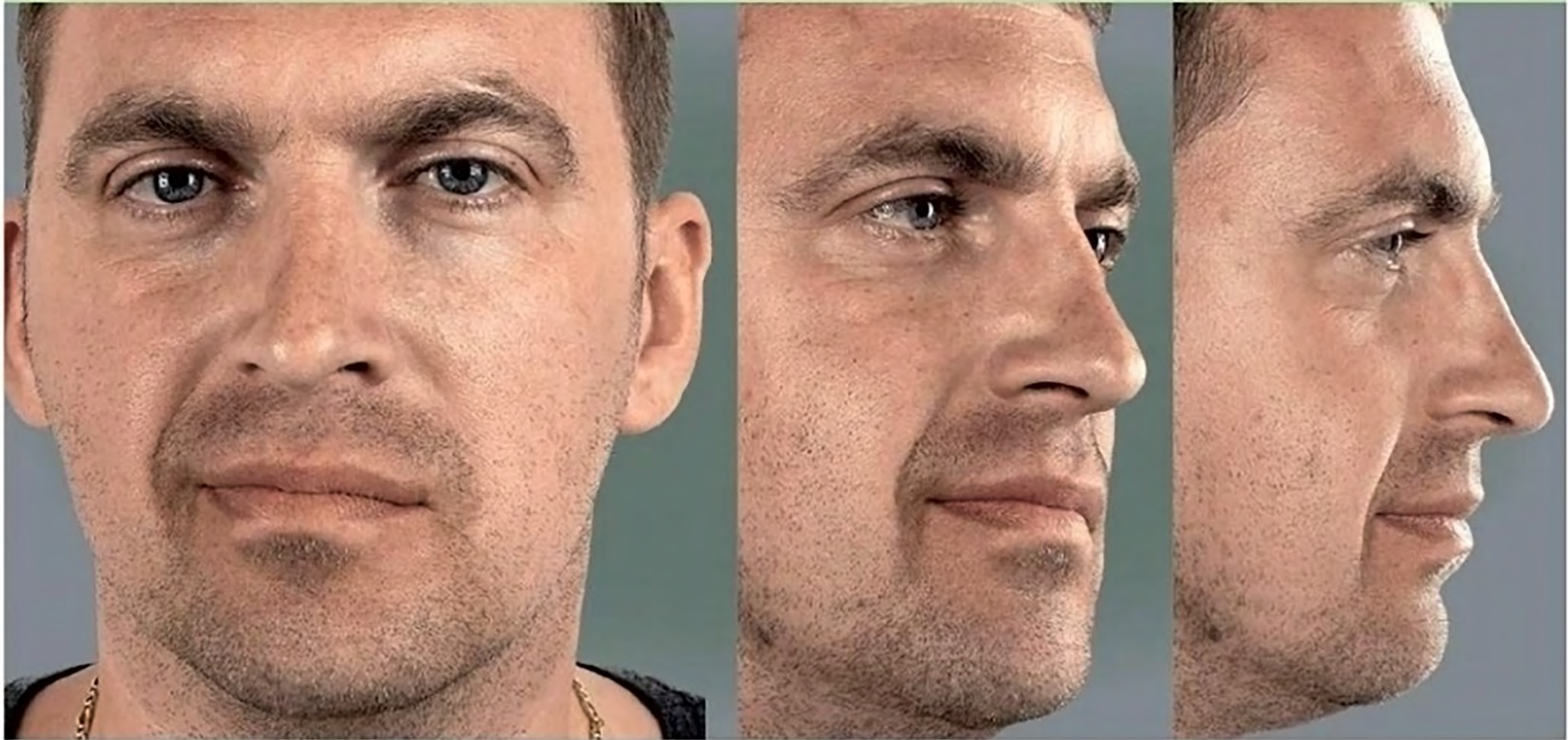 **AU11 AU63**

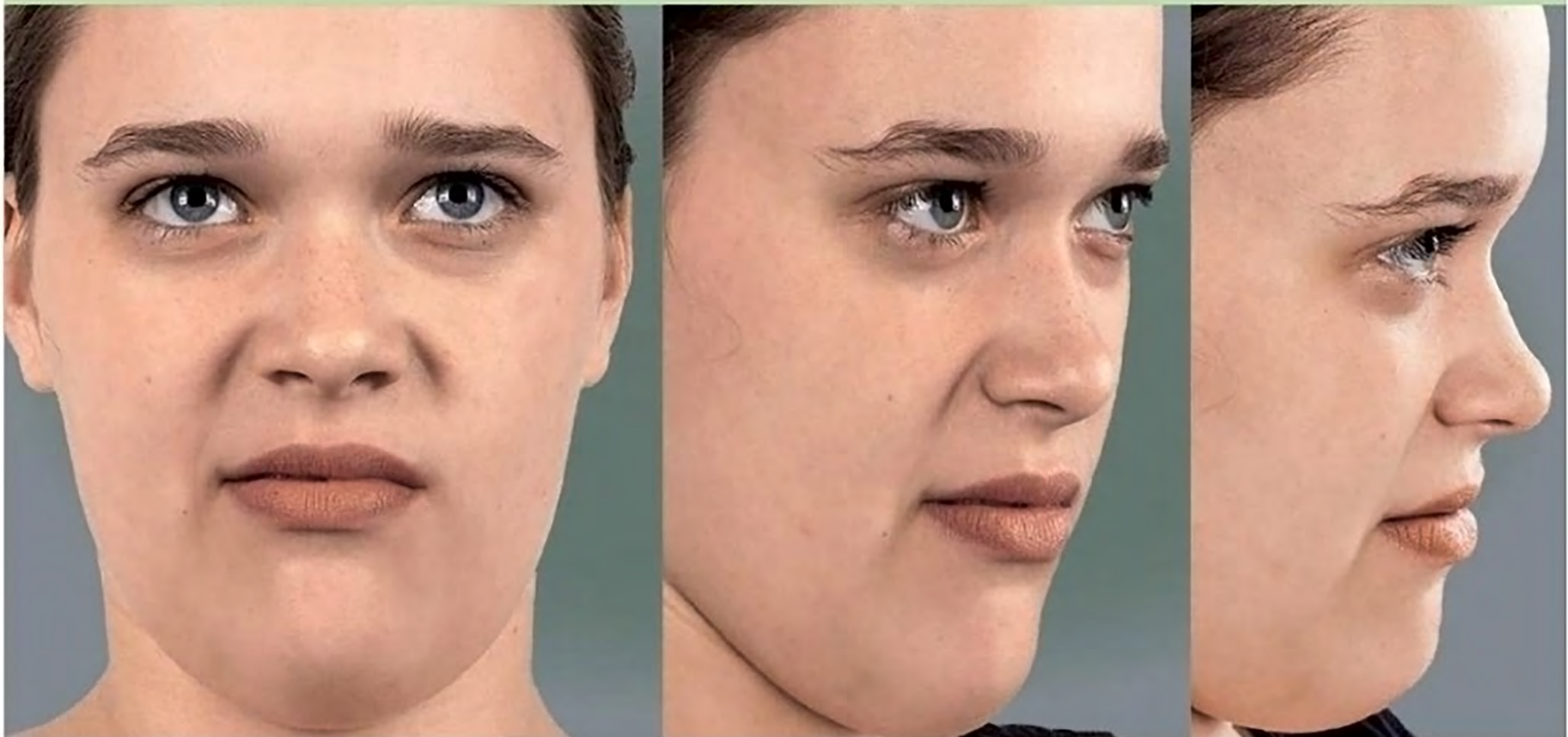

FACIAL EXPRESSIONS

CONTEMPT

AU6 AU L12



AU6 AU L12



FACIAL EXPRESSIONS

CONTEMPT

AU L6 AU L9



AU L12



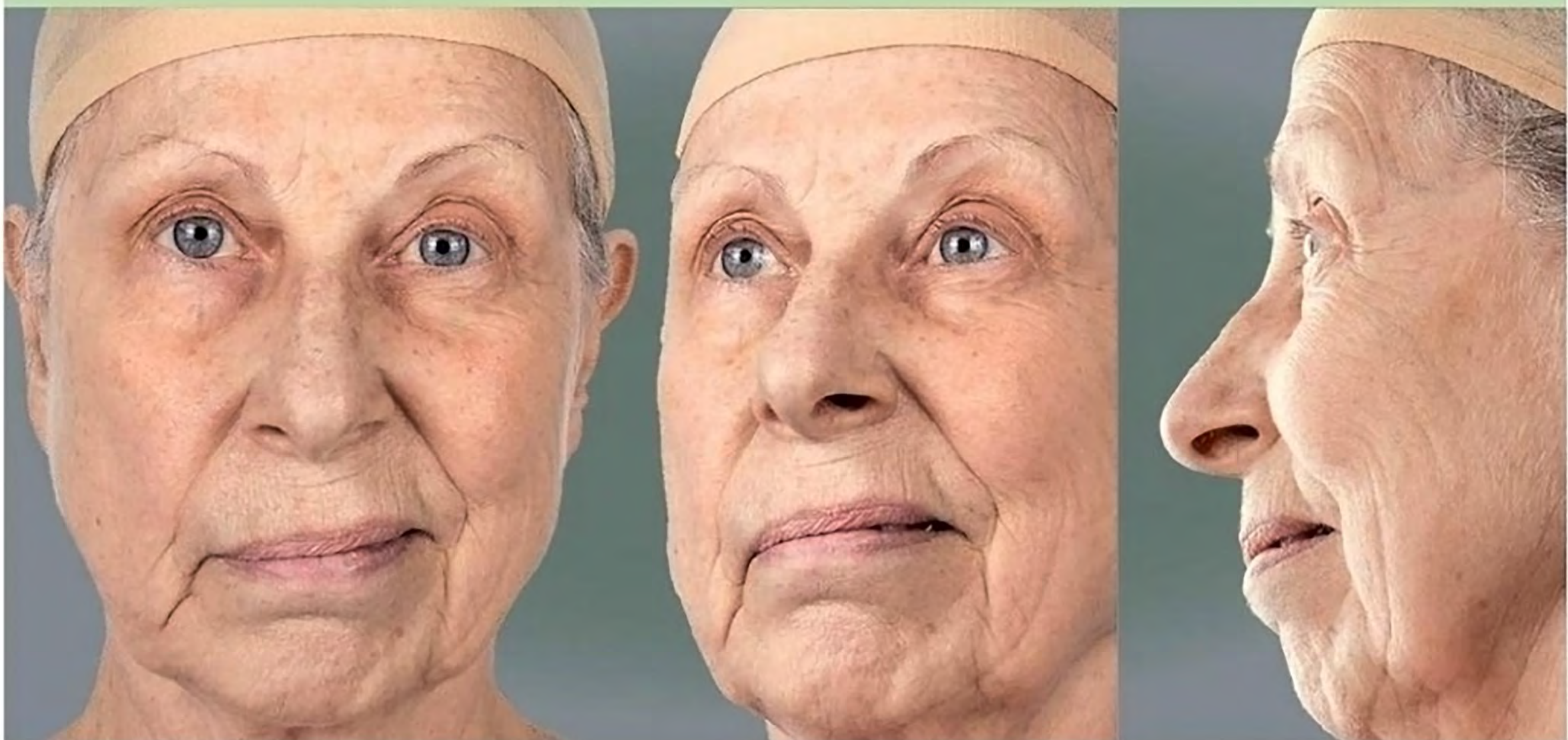

FACIAL EXPRESSIONS

CONTEMPT

AU R6 AU R12



AU R9



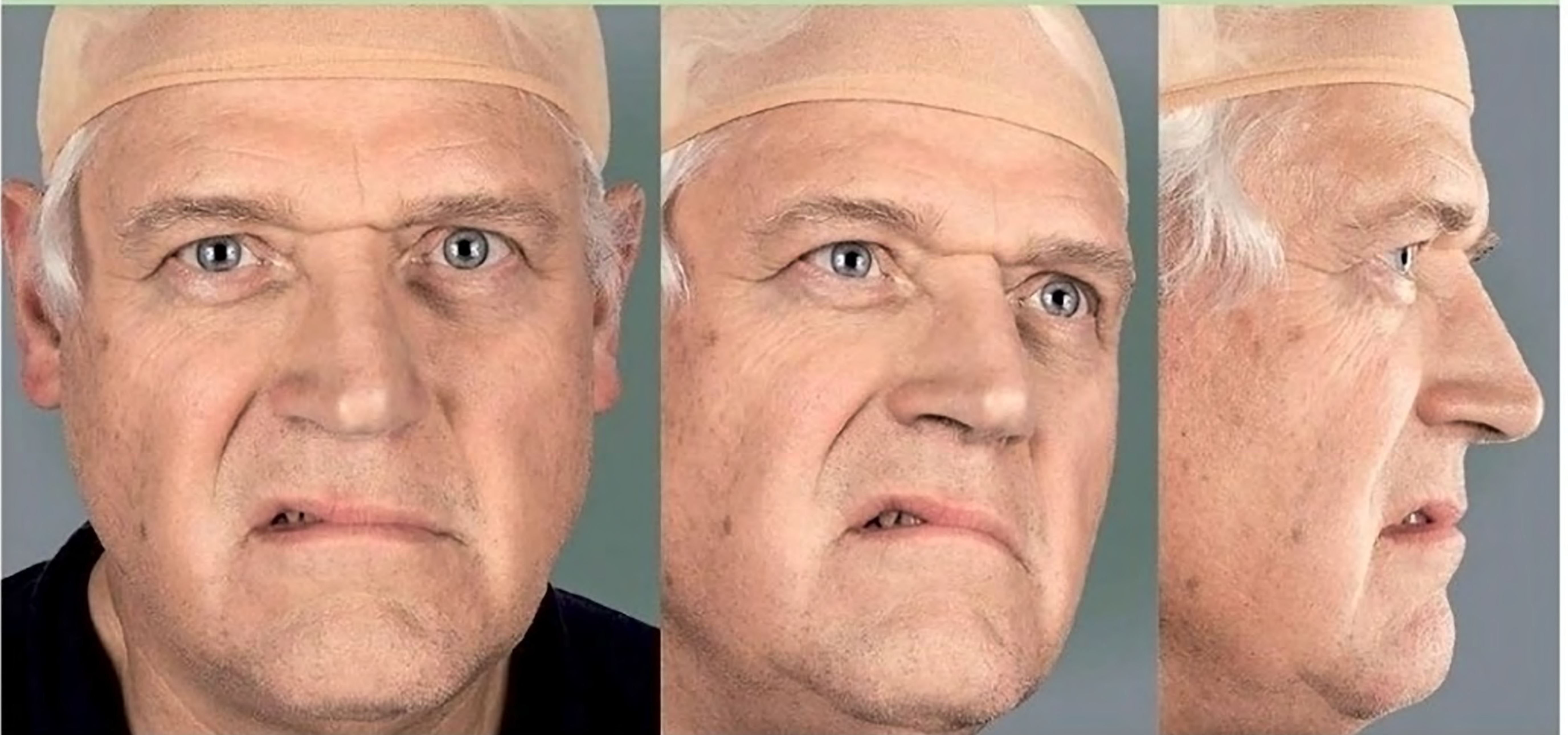

FACIAL EXPRESSIONS

CONTEMPT

AU R12 AU R14



AU R6 AU R12



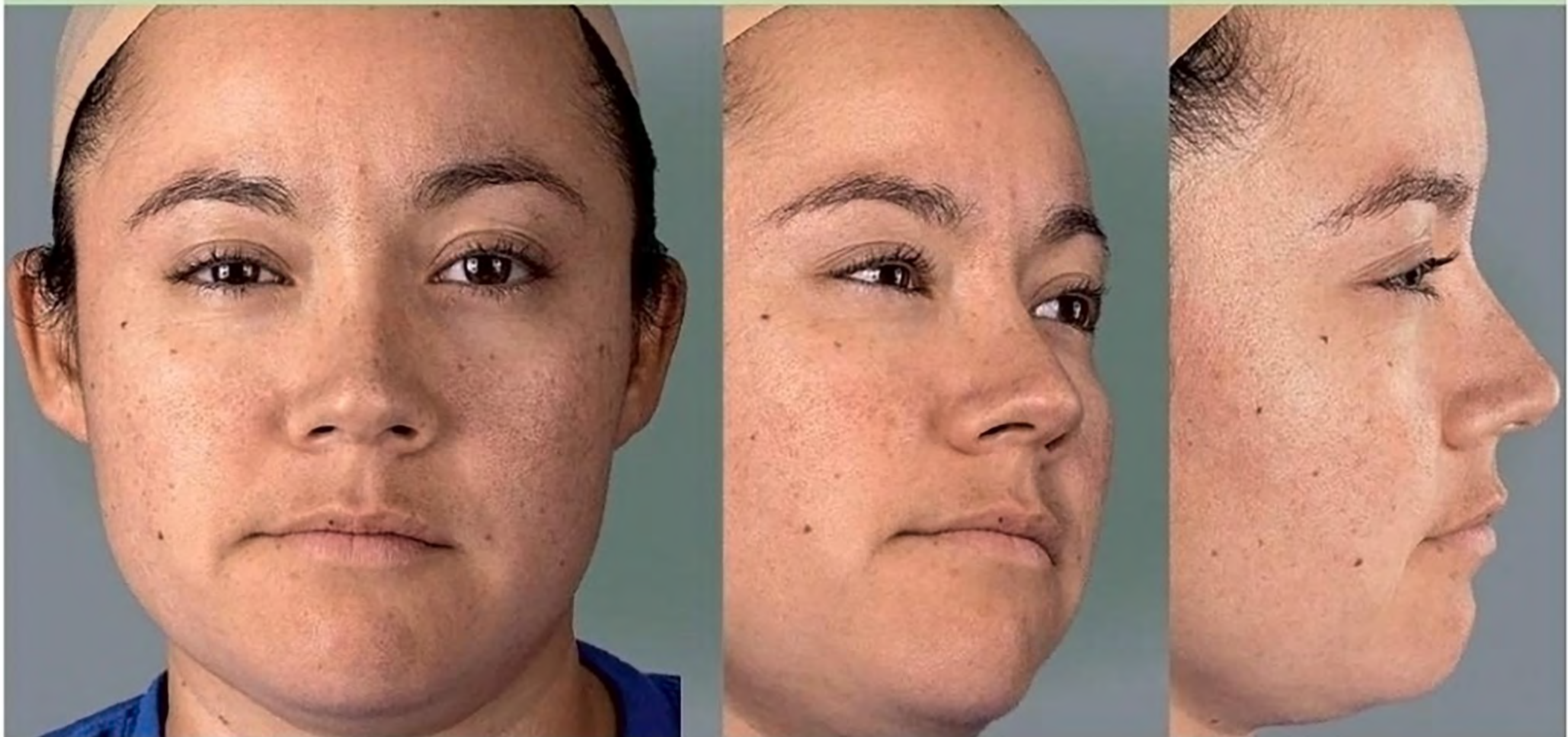

FACIAL EXPRESSIONS

CONTEMPT

AU R6 AU R12



AU6 AU12



FACIAL EXPRESSIONS

ANGER: ACTION UNITS 4+5+23+38

CORRUGATOR SUPERCILII, **PRO CERUS**, **DEPRESSOR SUPERCILII**,
LEVATOR PALPEBRAE SUPERIORIS, **SUPERIOR TARSAL**, **NASALIS** (alar portion),
ORBICULARIS ORIS, **MENTALIS**, **DILATOR NARIS ANTERIOR**,
AND **DEPRESSOR SEPTI NASI** MUSCLES



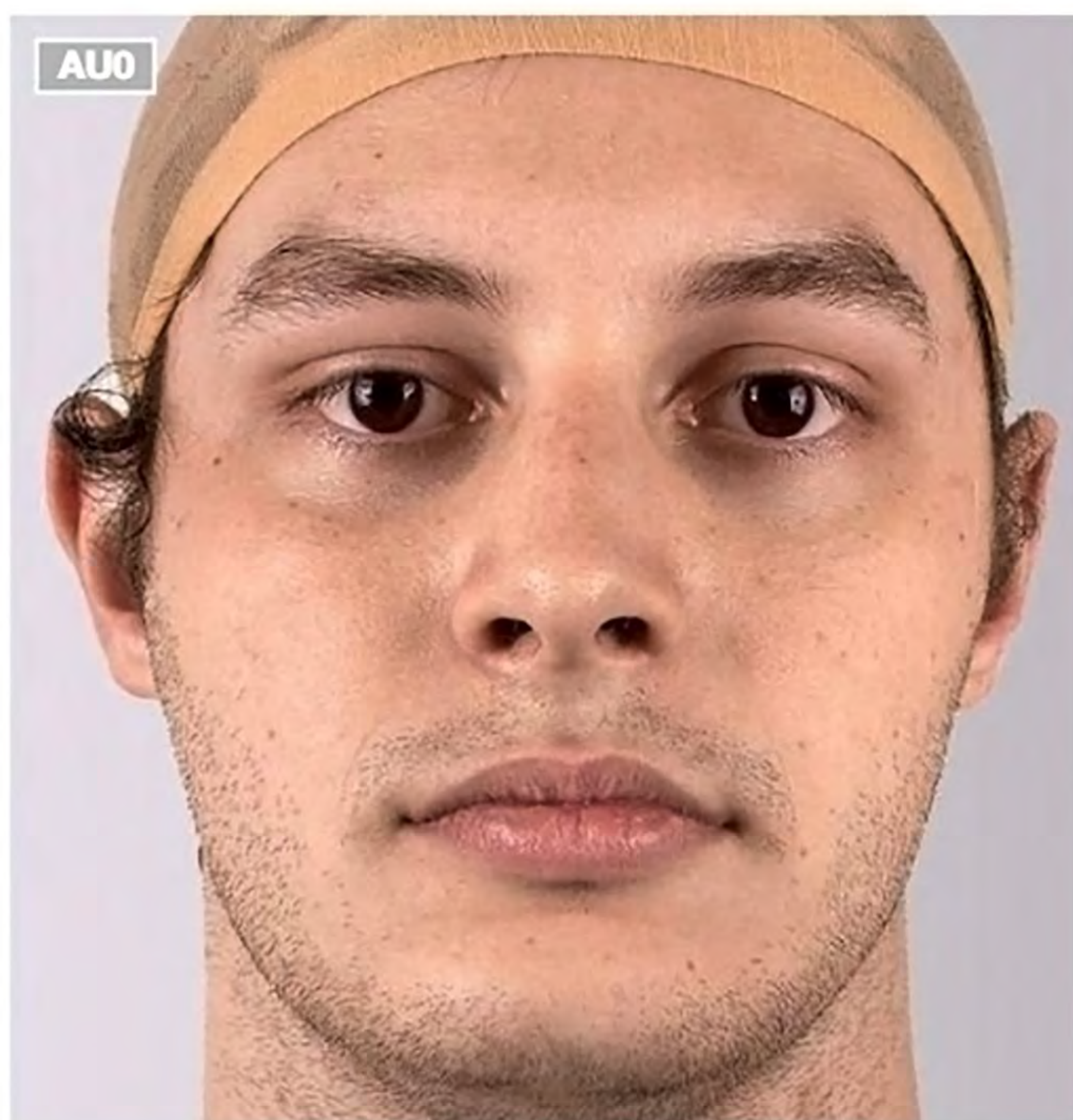

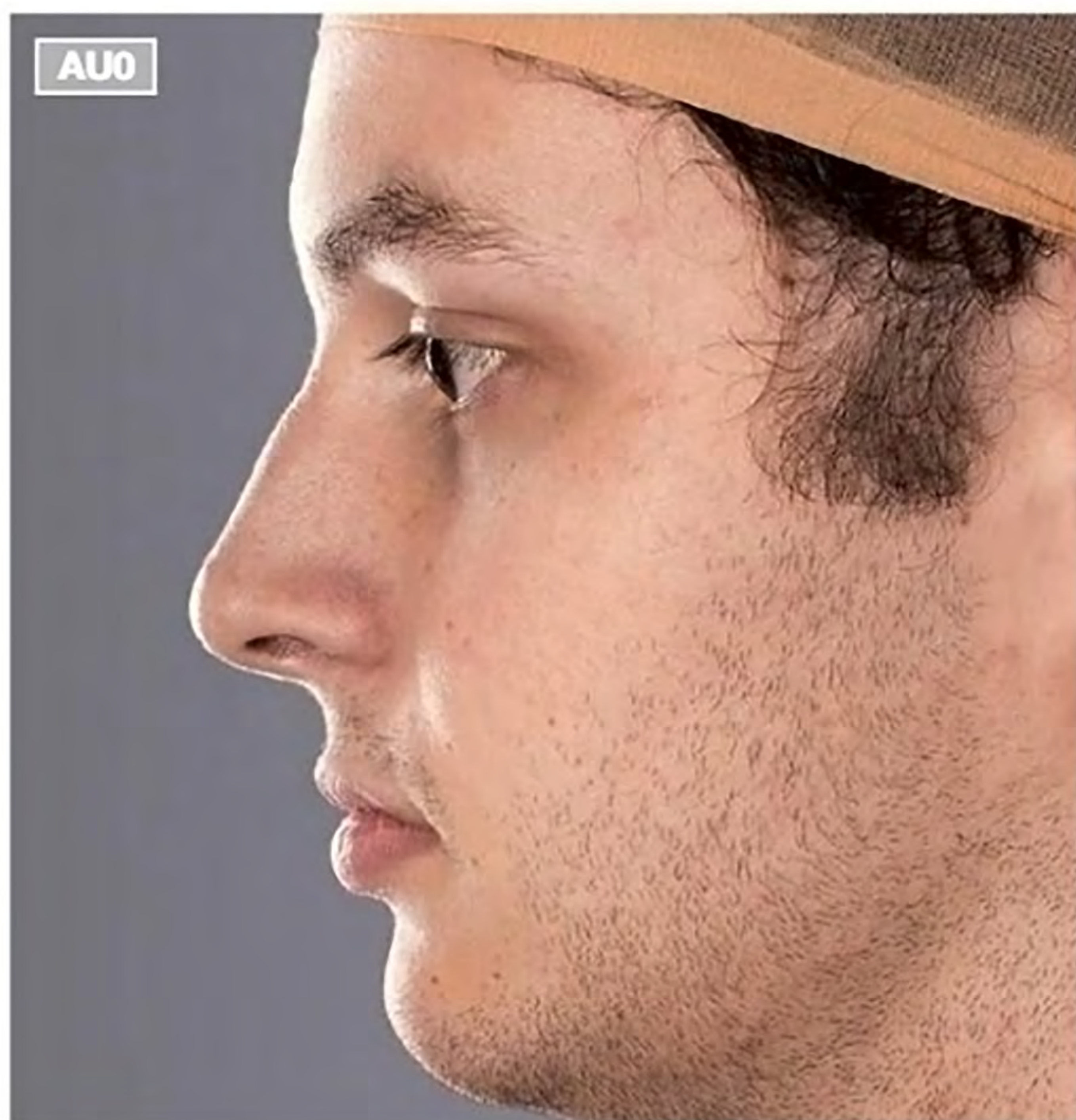

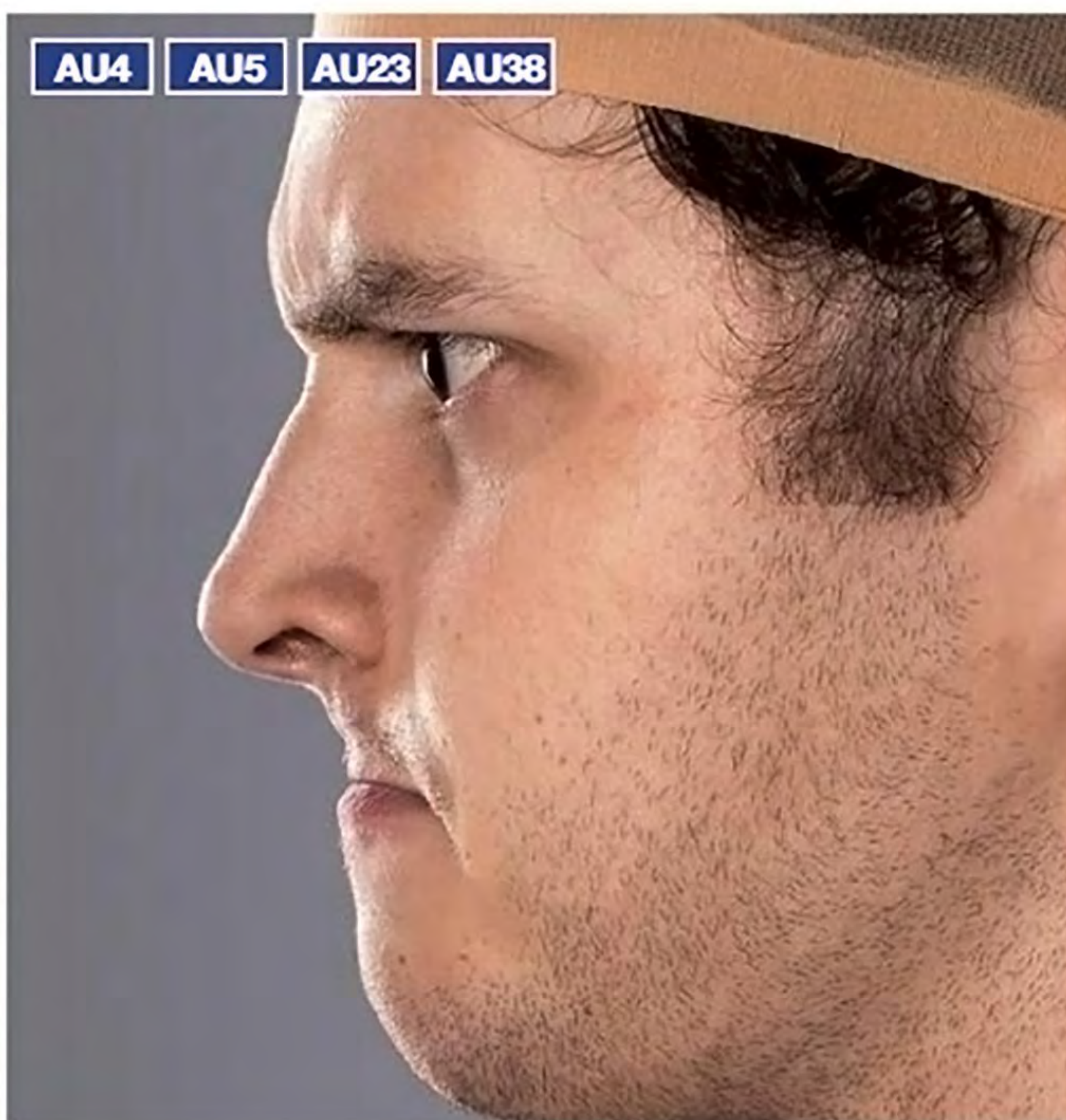

FACIAL EXPRESSIONS

ANGER: ACTION UNITS 4+5+23+38

CORRUGATOR SUPERCILII, **PRO CERUS**, **DEPRESSOR SUPERCILII**,
LEVATOR PALPEBRAE SUPERIORIS, **SUPERIOR TARSAL**, **NASALIS** (alar portion),
ORBICULARIS ORIS, **MENTALIS**, **DILATOR NARIS ANTERIOR**,
 AND **DEPRESSOR SEPTI NASI** MUSCLES



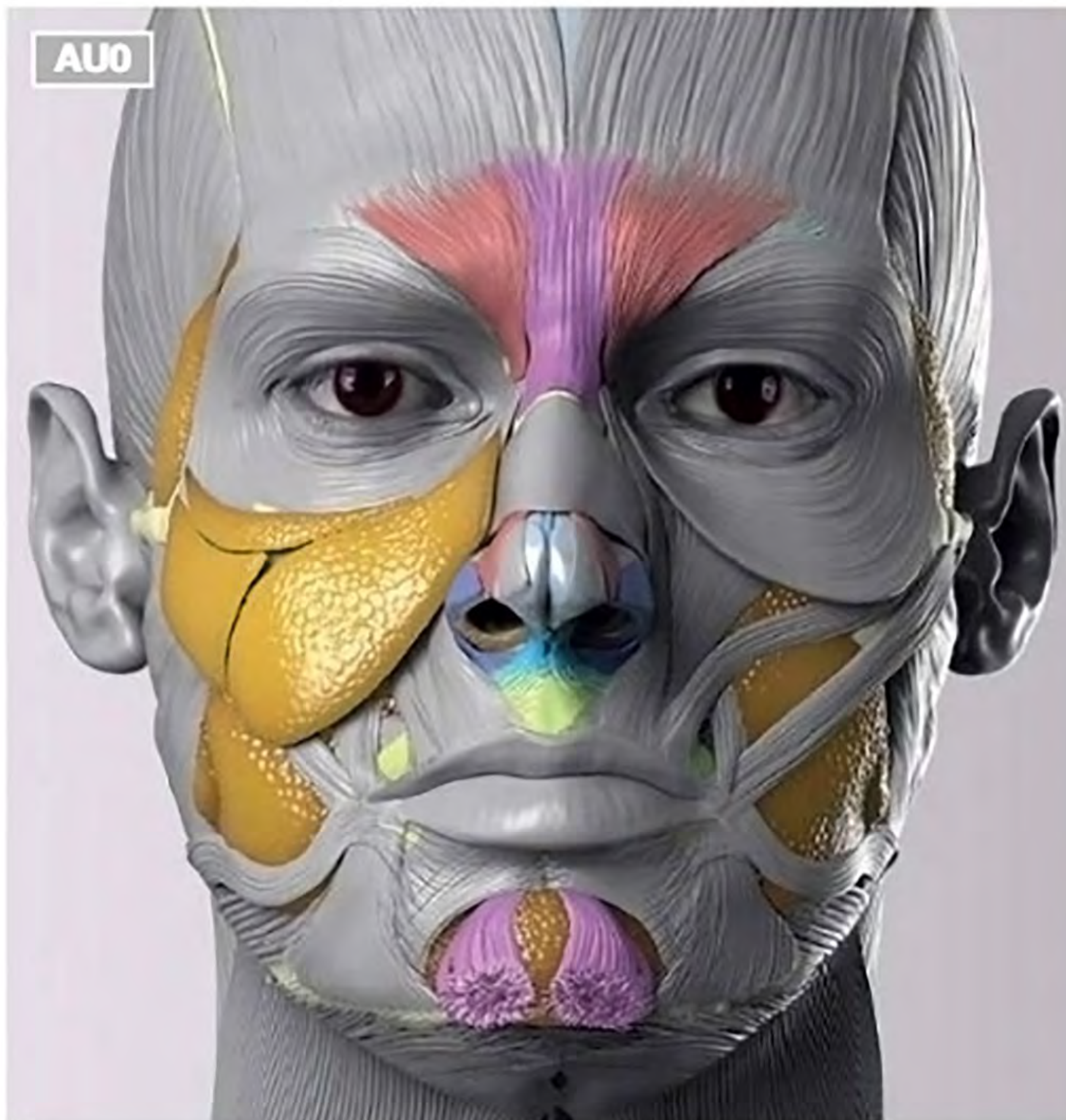

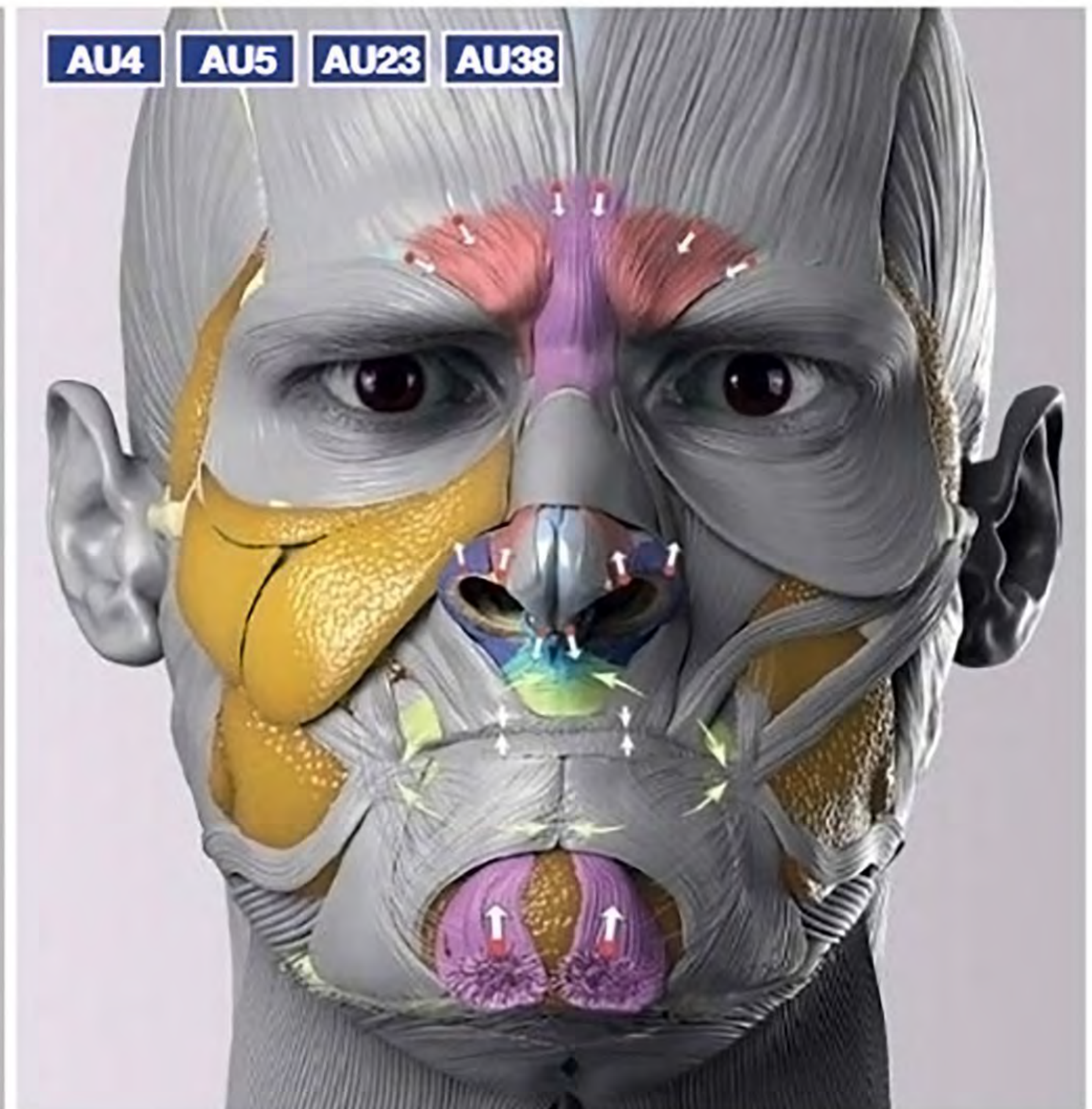

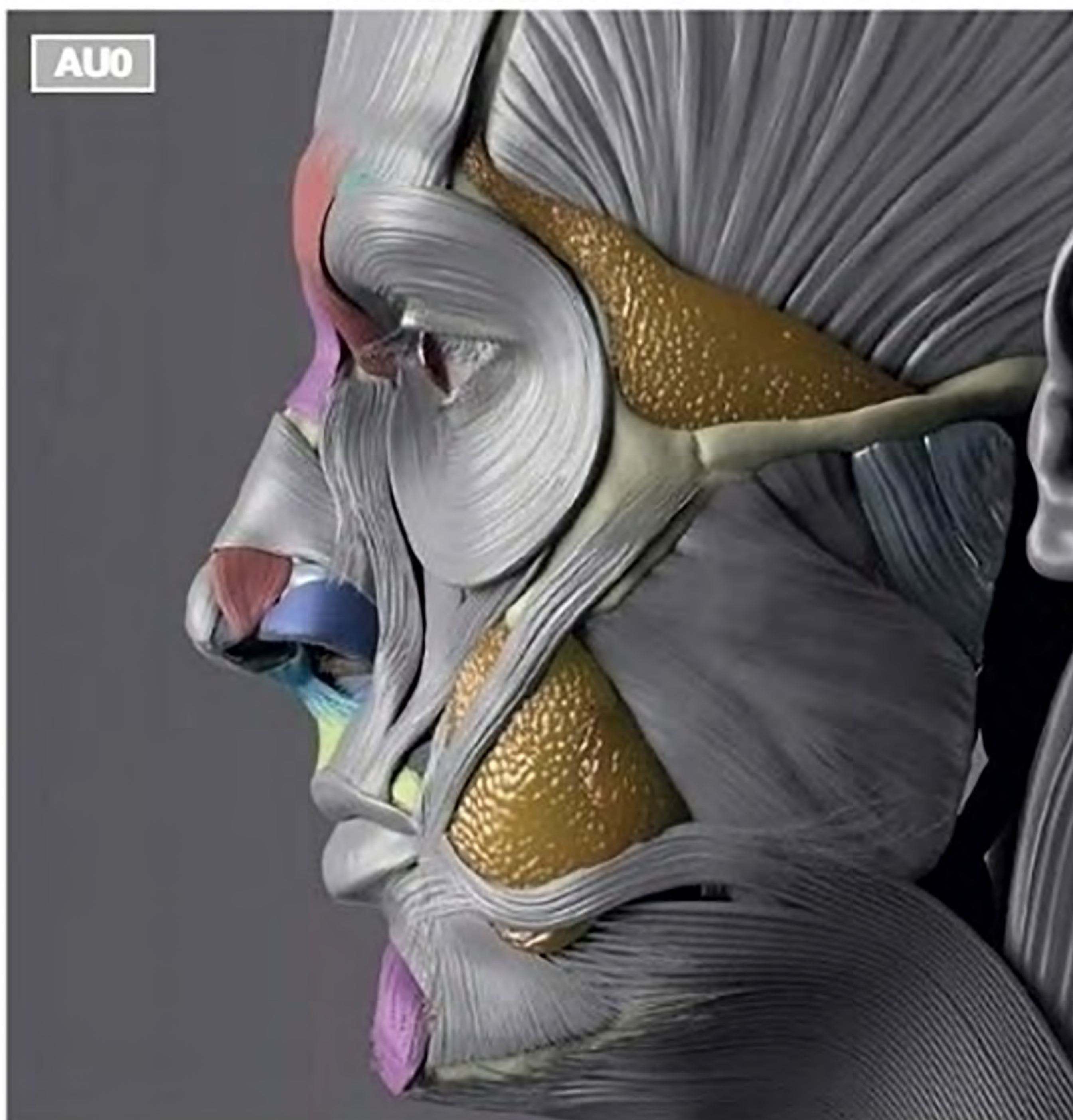

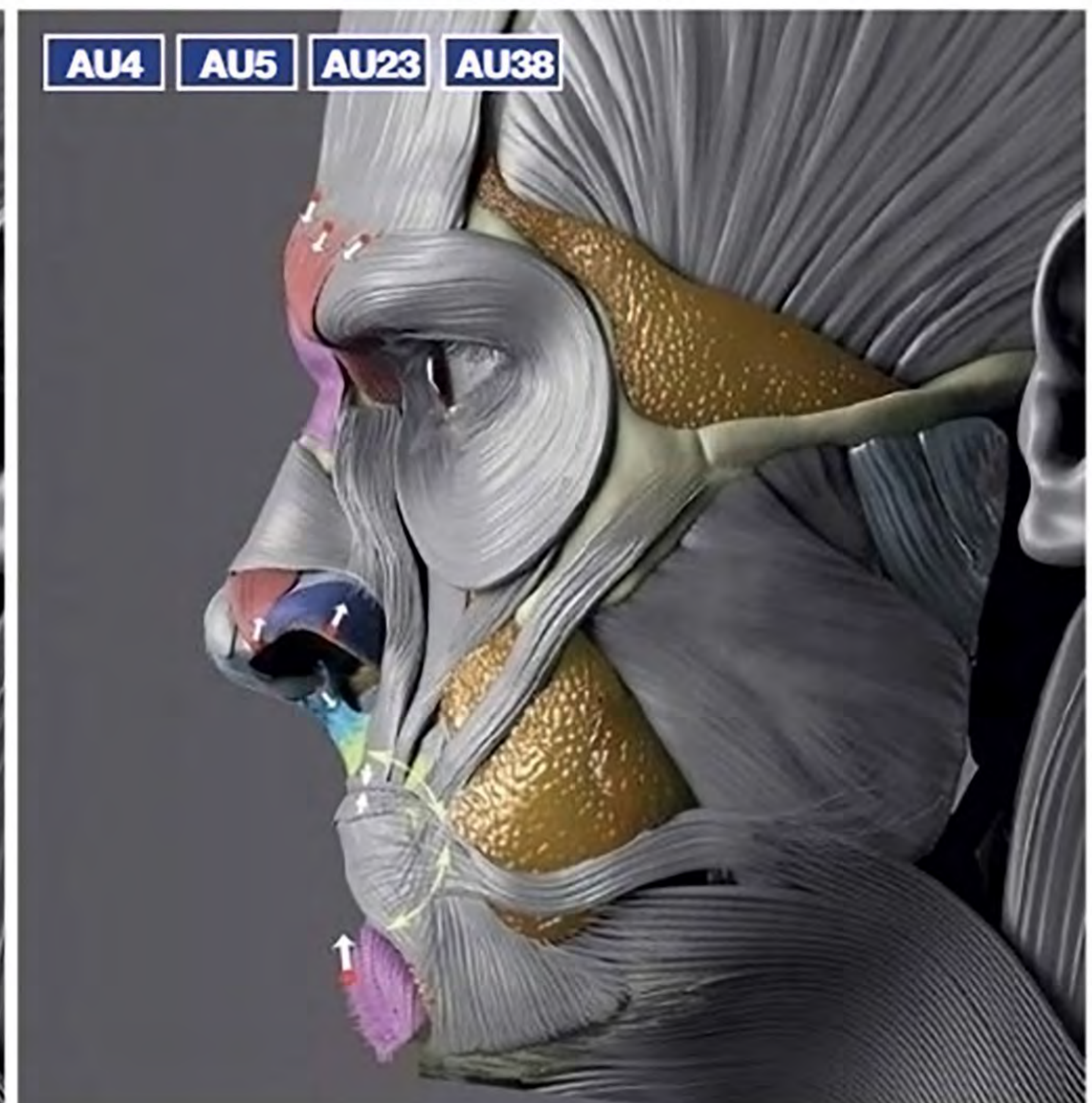

FACIAL EXPRESSIONS

ANGER

AU5 AU23



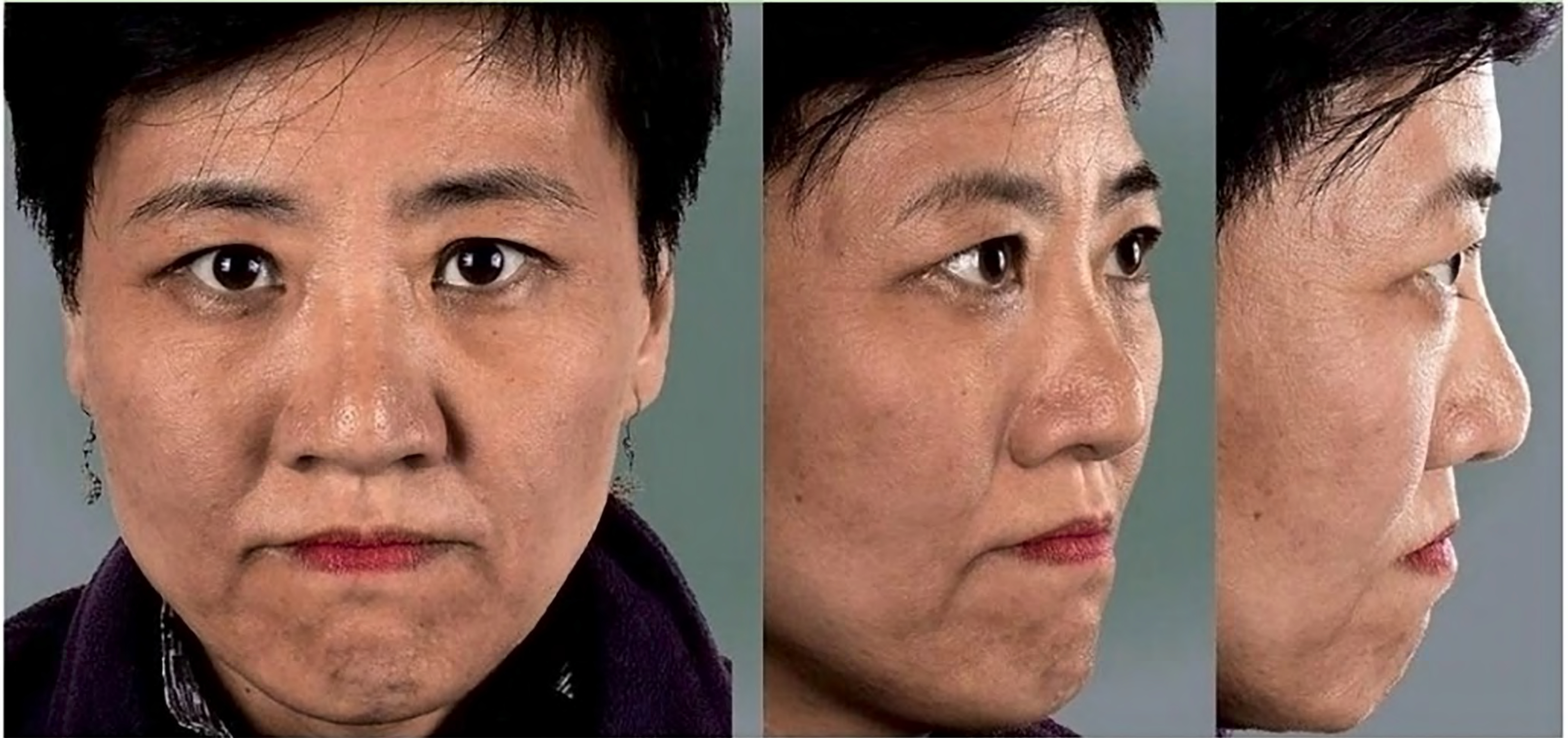

AU4 AU6 AU23



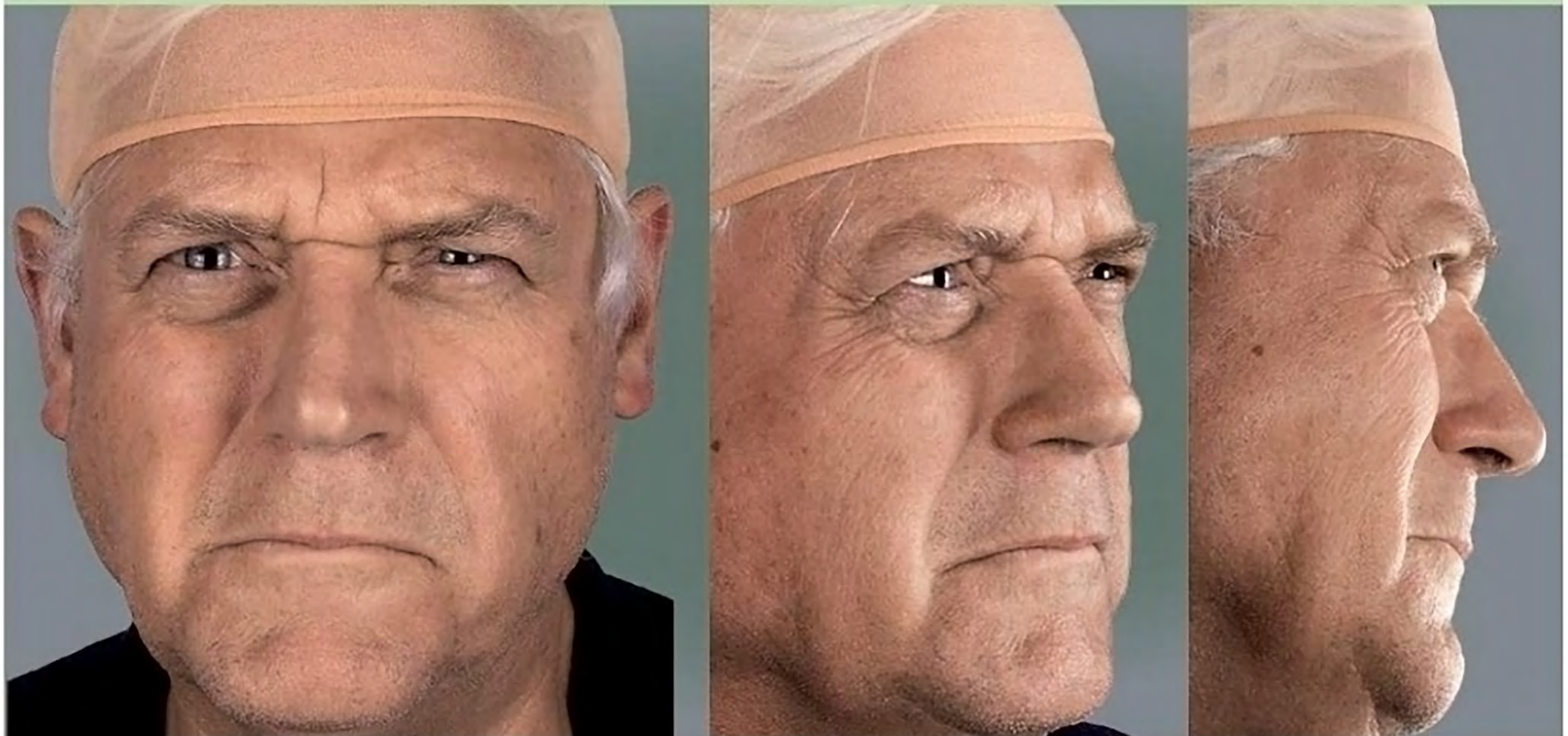

FACIAL EXPRESSIONS

ANGER

AU2 AU4 AU9 AU16 AU25



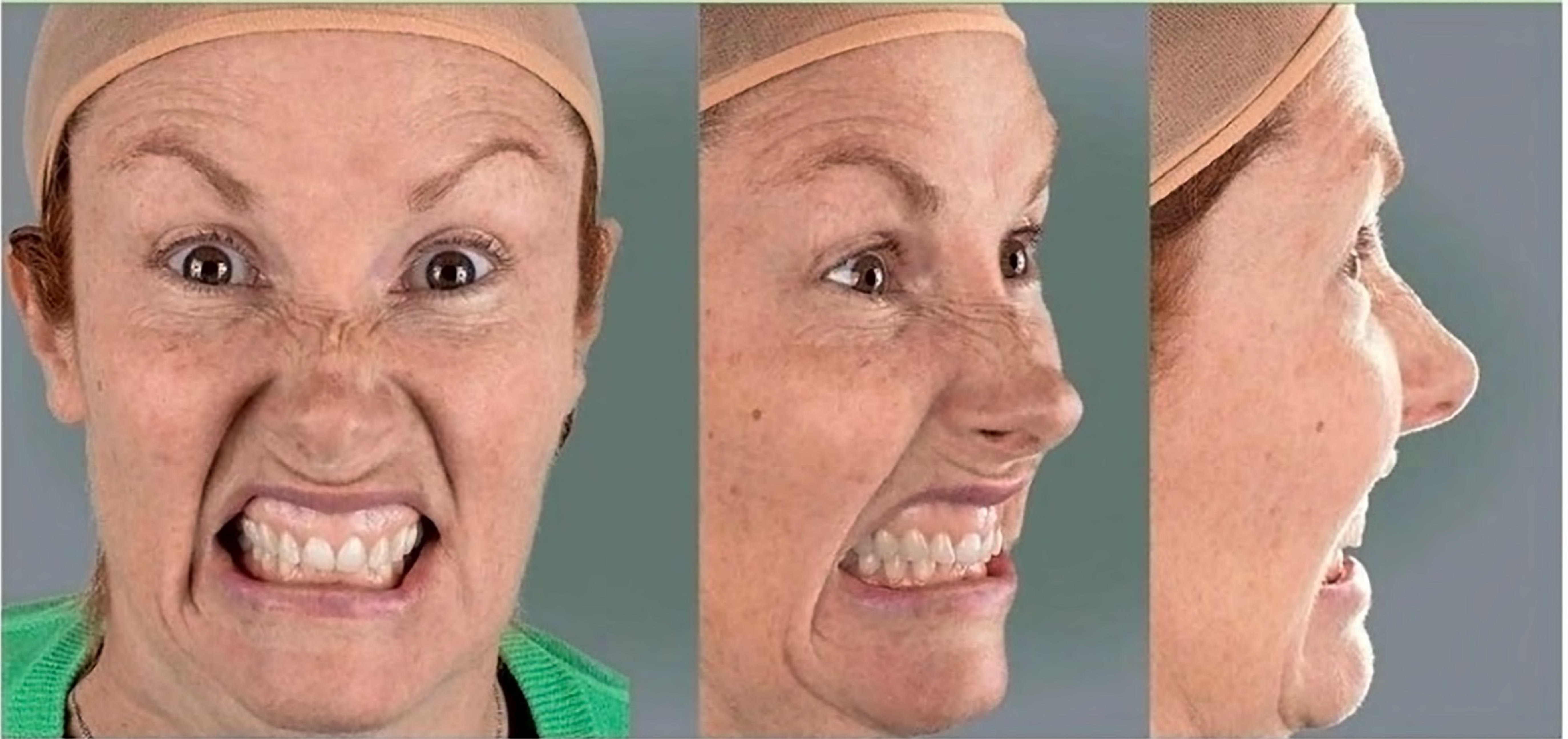

AU4 AU9 AU25



FACIAL EXPRESSIONS

ANGER

AU5 AU23



AU2 AU4 AU9 AU23



FACIAL EXPRESSIONS

ANGER

AU4 AU9 AU16 AU25



AU4 AU9 AU16 AU25



FACIAL EXPRESSIONS

ANGER

AU4 AU11



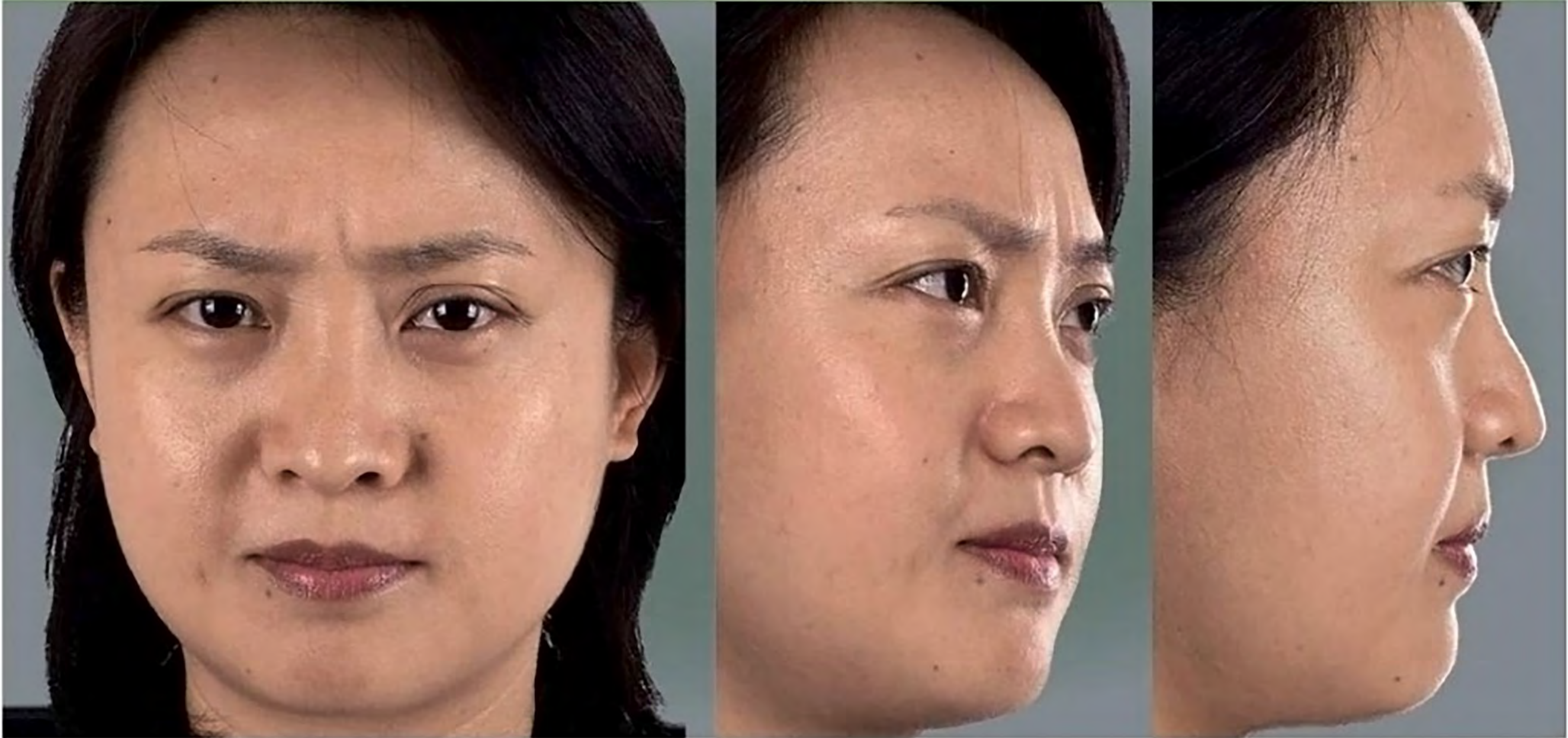

AU2 AU4 AU9 AU16 AU25



FACIAL EXPRESSIONS

ANGER

AU2 AU4 AU23

AU4 AU17 AU R9













FACS

FACIAL ACTION
CODING SYSTEM












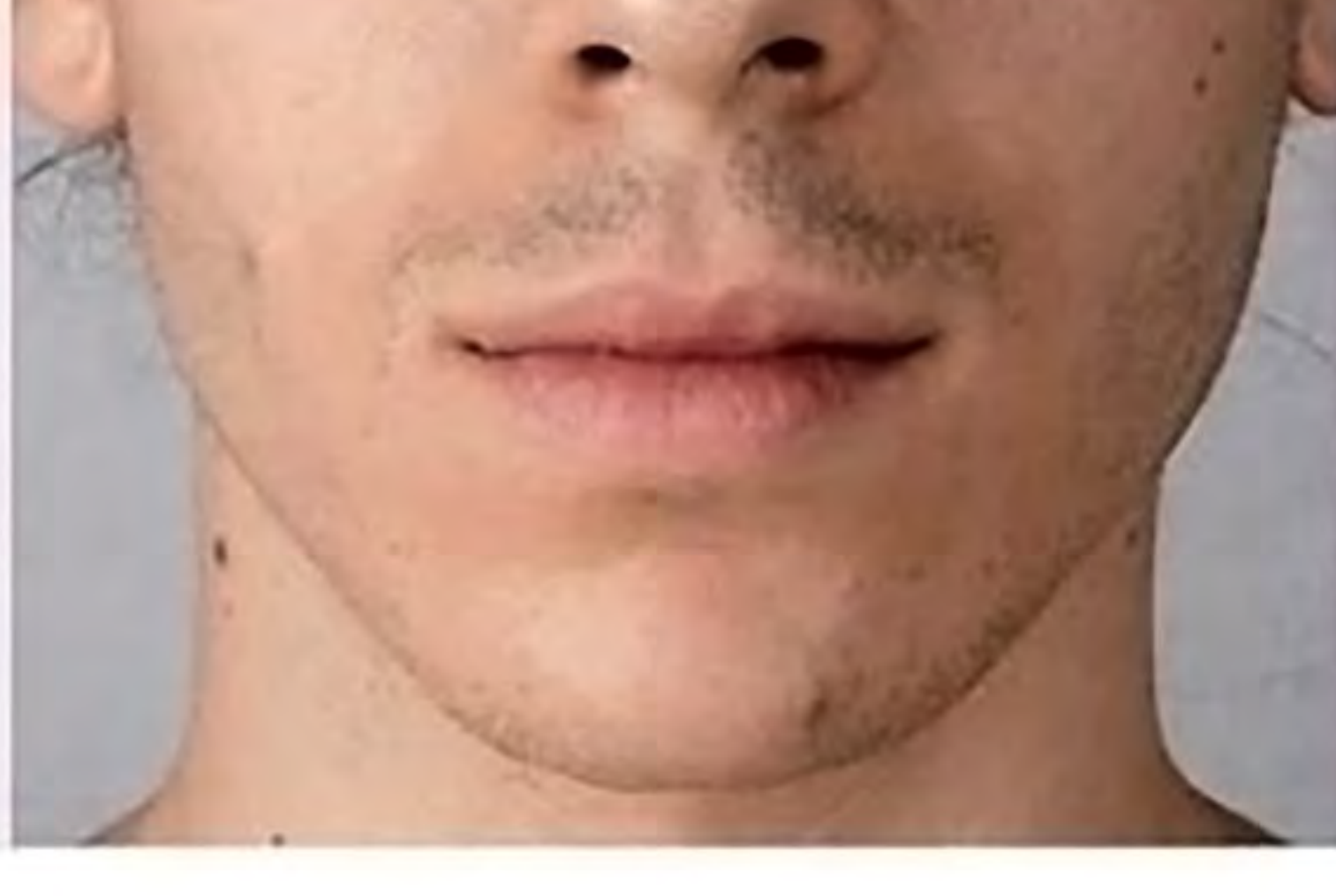


FACIAL ACTION CODING SYSTEM










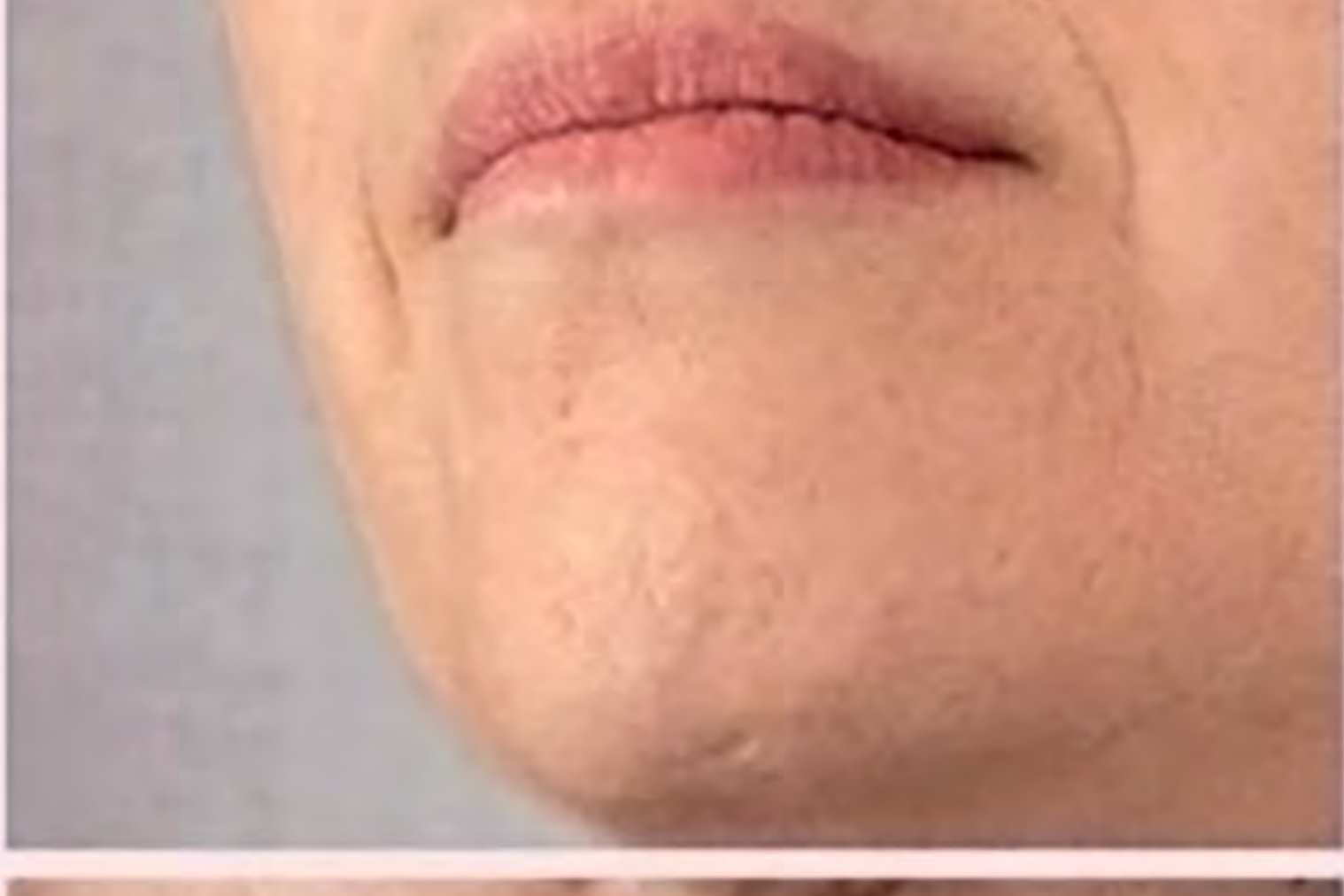


FACIAL ACTION CODING SYSTEM (FACS) REFERS TO A SET OF FACIAL MUSCLE MOVEMENTS THAT CORRESPOND TO A DISPLAYED EMOTION. ORIGINALLY CREATED BY CARL-HERMAN HJORTSJÖ WITH 23 FACIAL MOTION UNITS IN 1970, IT WAS SUBSEQUENTLY DEVELOPED FURTHER BY PAUL EKMAN, AND WALLACE FRIESEN. THE FACS AS WE KNOW IT TODAY WAS FIRST PUBLISHED IN 1978, BUT WAS SUBSTANTIALLY UPDATED IN 2002.

AU NUMBER	FACS NAME	PRACTICE IMAGES	NEUTRALS FOR PRACTICE IMAGES	MUSCULAR BASIS
AU0	NEUTRAL			
AU6	INNER BROW RAISER			FRONTALIS (medial part)
AU2	OUTER BROW RAISER			FRONTALIS (lateral part)
AU4	BROW LOWERER			PROCERUS DEPRESSOR SUPERCILII CORRUGATOR SUPERCILII
AU5	UPPER LID RAISER			LEVATOR PALPEBRAE SUPERIORIS SUPERIOR TARSAL MUSCLE
AU6	CHEEK RAISER			ORBICULARIS OCULI (orbital part)













FACIAL ACTION CODING SYSTEM

AU NUMBER	FACS NAME	PRACTICE IMAGES	NEUTRALS FOR PRACTICE IMAGES	MUSCULAR BASIS
AU7	LID TIGHTENER			ORBICULARIS OCULI (palpebral part)
AU8	LIPS TOWARD EACH OTHER			ORBICULARIS ORIS
AU9	NOSE WRINKLER			LEVATOR LABII SUPERIORIS ALAEQUE NASI
AU10	UPPER LIP RAISER			LEVATOR LABII SUPERIORIS
AU11	NASOLABIAL DEEPENER			ZYGOMATICUS MINOR
AU6	LIP CORNER PULLER			ZYGOMATICUS MAJOR











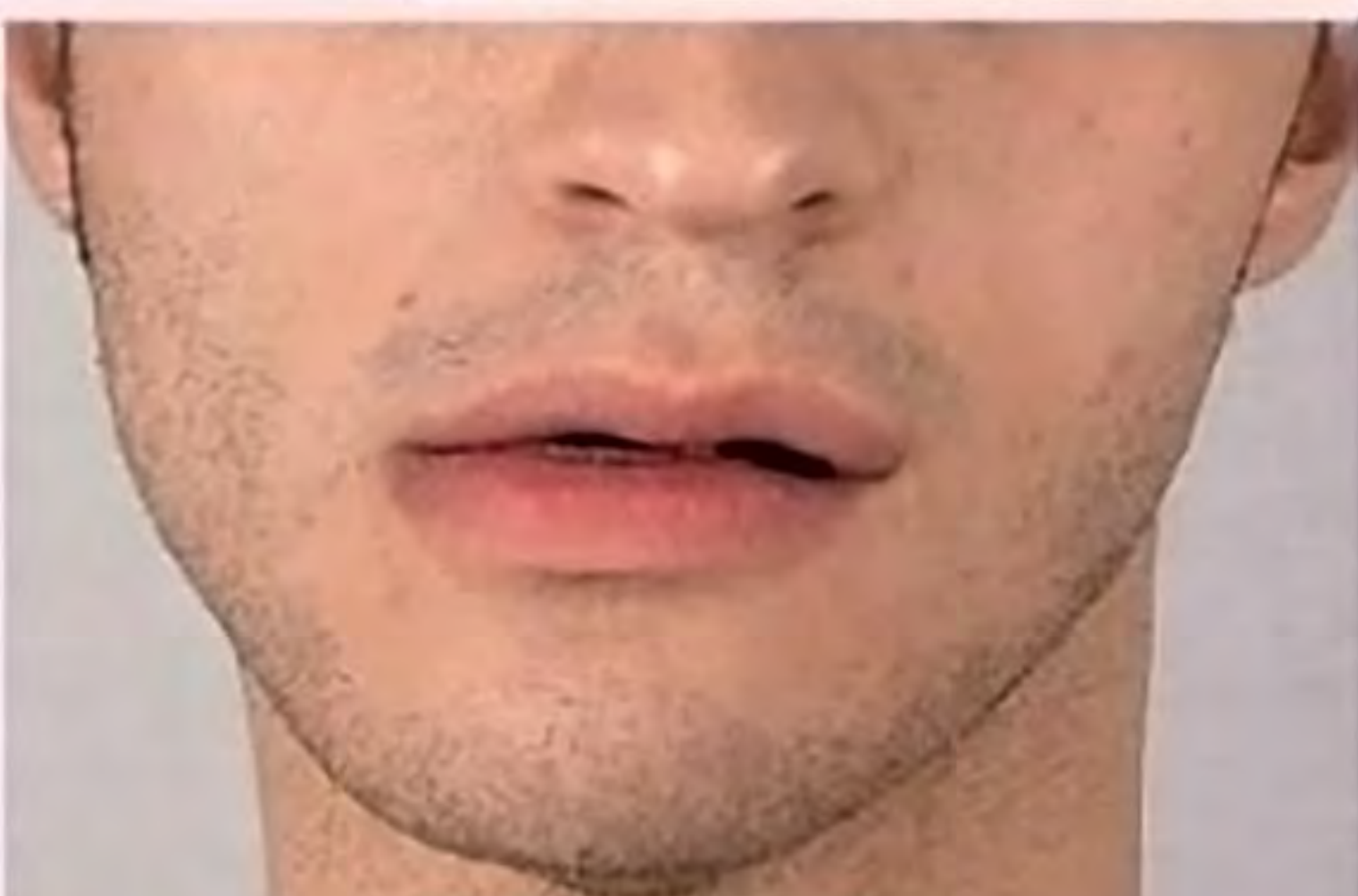
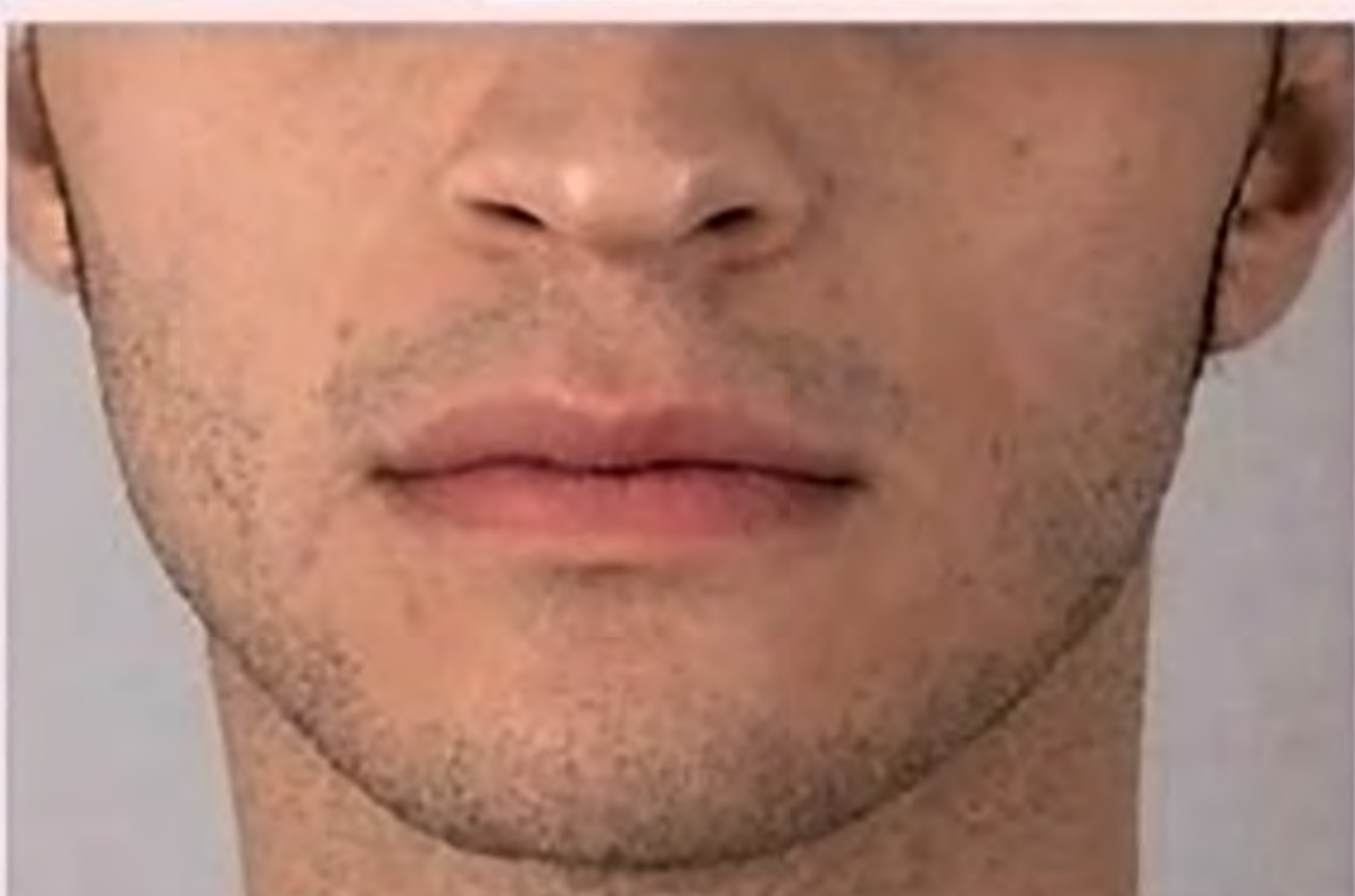
FACIAL ACTION CODING SYSTEM

AU NUMBER	FACS NAME	PRACTICE IMAGES	NEUTRALS FOR PRACTICE IMAGES	MUSCULAR BASIS
AU7	SHARP LIP PULLER			LEVATOR ANGULI ORIS
AU14	DIMPLER			BUCCINATOR
AU15	LIP CORNER DEPRESSOR			DEPRESSOR ANGULI ORIS
AU16	LOWER LIP DEPRESSOR			DEPRESSOR LABII INFERIORIS
AU17	CHIN RAISER			MENTALIS
AU18	LIP PUCKER			ORBICULARIS ORIS <i>(incisivii labii superioris and incisivii labii inferioris fibers)</i>













FACIAL ACTION CODING SYSTEM

AU NUMBER	FACS NAME	PRACTICE IMAGES	NEUTRALS FOR PRACTICE IMAGES	MUSCULAR BASIS
AU19	TONGUE SHOW			GENIOGLOSSUS MEDIAL PTERYGOID MASSETER
AU20	LIP STRETCHER			RISORIIUS PLATYSMA
AU21	NECK TIGHTENER			PLATYSMA
AU22	LIP FUNNELER			ORBICULARIS ORIS
AU11	LIP TIGHTENER			ORBICULARIS ORIS
AU6	LIP PRESSOR			ORBICULARIS ORIS









FACIAL ACTION CODING SYSTEM

AU NUMBER	FACS NAME	PRACTICE IMAGES	NEUTRALS FOR PRACTICE IMAGES	MUSCULAR BASIS
AU25	LIPS PART			DEPRESSOR LABII INFERIORIS
AU26	JAW DROP			MASSETER TEMPORALIS MEDIAL PTERYGOID
AU27	MOUTH STRETCH			PTERYGOIDS DIGASTRIC
AU28	LIP SUCK			ORBICULARIS ORIS
AU29	JAW THRUST			PTERYGOIDS MASSETER
AU30	JAW SIDeways			PTERYGOIDS MASSETER TEMPORALIS






FACIAL ACTION CODING SYSTEM

AU NUMBER	FACS NAME	PRACTICE IMAGES	NEUTRALS FOR PRACTICE IMAGES	MUSCULAR BASIS
AU31	JAW CLENCHER			MASSETER
AU32	[LIP] BITE			MASSETER
AU33	[CHEEK] BLOW			BUCCINATOR ORBICULARIS ORIS MENTALIS
AU34	[CHEEK] PUFF			ORBICULARIS ORIS BUCCINATOR MENTALIS DEPRESSOR SEPTI NASI
AU35	[CHEEK] SUCK			BUCCINATOR
AU36	TONGUE BULGE			PTERYGOIDS MASSETER GENIOGLOSSUS

FACIAL ACTION CODING SYSTEM











AU NUMBER	FACS NAME	PRACTICE IMAGES	NEUTRALS FOR PRACTICE IMAGES	MUSCULAR BASIS
AU37	LIP WIPE			PTERYGOIDS MASSETER GENIOGLOSSUS
AU38	NOSTRIL DILATOR			NASALIS (alar portion) DILATOR NARIS ANTERIOR DEPRESSOR SEPTI NASI
AU39	NOSTRIL COM-PRESSOR			NASALIS (transverse portion) COMPRESSOR NARIUM MINOR
AU41	LID DROP			Relaxation of: LEVATOR PALPEBRAE SUPERIORIS
AU42	SLIT			Separate Strand of AU 4 DEPRESSOR SUPERCILII
AU43	EYES CLOSED			Relaxation of: LEVATOR PALPEBRAE SUPERIORIS

FACIAL ACTION CODING SYSTEM

AU NUMBER	FACS NAME	PRACTICE IMAGES	NEUTRALS FOR PRACTICE IMAGES	MUSCULAR BASIS
AU44	SQUINT			Separate Strand of AU 4 CORRUGATOR SUPERCILII
AU45	BLINK			Relaxation of LEVATOR PALPEBRAE SUPERIORIS Contraction of ORBICULARIS OCULI (palpebral portion)
AU46	WINK			ORBICULARIS OCULI

FACIAL ACTION CODING SYSTEM

EYE MOVEMENT CODES

AU NUMBER	FACS NAME	PRACTICE IMAGES	NEUTRALS FOR PRACTICE IMAGES	MUSCULAR BASIS
AU61	EYES TURN LEFT			MEDIAL RECTUS (right eye) LATERAL RECTUS (left eye)
AU62	EYES TURN RIGHT			MEDIAL RECTUS (left eye) LATERAL RECTUS (right eye)
AU63	EYES UP			SUPERIOR RECTUS INFERIOR OBLIQUE
AU64	EYES DOWN			INFERIOR RECTUS SUPERIOR OBLIQUE
AU66	CROSS-EYED			MEDIAL RECTUS

SPECIAL THANKS TO

Akio Hayashi
Alan Lam
Alina Zepeda
Audrey Champoux
Benjamin Asnis
Birgit Vlk
Brigitte Samson
Chad Renfro
Chieh Ying Yu
Coraima Jimenez
Daniel Bachmann
Daniela Staples
David Fourrage
David Hackl
Del Walker
Ekaterina Gudkina
Elizabeth a Evans
Enrique Romero
Erick Beebe
Erick Sosa
Fara Otonia
Federico Carbajal
Frank Dzidowski
Genshi Tatenuma
Georgette Huard
Gilles-Alexandre Deschaud
Guillaume Vanson
Hashimoto Shota
Heinrich Tabertshofer
Hirohito Mikami
Ibrahim A Al Twejry
Ichiro Sasai
Ignacio Luis De Redin
Ingrid Oertli
Isaac Vanier
James Endo
Javier Gallego Lerena
Jeffrey Warren Park
Jeremy Tabor
Joanne Helm
John Mcmurrough
Joni Hautala
Julie Oertli
Kajsa Oestlund
Kenichi Nishida
Kent Nelson

SPECIAL THANKS TO

Kevin Ly
 Kevin Walsh
 Kota Takayama
 Lars Nohrstedt
 Leah Lloyd
 Lenka Czereova
 Li Xu Kjjgo
 Linda West
 Margaret Schwirian
 Mary Cotter
 Masahiro Inoue
 Masato Nishida
 Matteo Vasco
 Matthew Thai
 Michael Durlak
 Michael Maczuga
 Moritoshi Okazaki
 Naoki Terai
 Natalia Yarovaya
 Noble Woods
 Paolo Acuna
 Patrick Switzer
 Philip Garrett
 Raffaele Pisoni
 Ronald Kury
 Ronald Monteiro
 Rose Malone
 Ruth Hutchinson
 Saskia Schultz
 Sebastien Kern
 Sebastien Levieux
 Shanne Soriano
 Shen Jin
 Simone Doreian
 Simone Nania
 So Pilu
 Steven Larson
 Steven Shearer
 Takaaki Shiratori
 Takahiro Minazumi
 Takuya Kaneko
 Tomohisa Fukui
 Veronica Quirell
 Yohei Yamada
 Yoshiko Oiwa

SPECIAL THANKS TO SUPPORTERS ALL OVER THE WORLD

KICKSTARTER

Adán Ruiz
Amber Parker
Alan Friend

Barbara Brown
Rusty Croft

Jacob Thomas
Joseph Lacap
Magnus Fagerberg
Shawna Bass
Vicente Sosa

Jennifer De Weber

Cyber Valdez
Fernando Alves
Guilherme Augusto
Monica Lang

Lelde Muehlenbachs

Adam Schuman
Aksel Fleuriau-Moscoe
Alex Manzanares
Allan Ferreira
Ander Lizarralde Zuloagas
Anthony Perrett
Apollo Okamura
Artur Paprocki
Bambi Anderson
Benedikt Sedlmair
Brian Arbogast
Brian Olmstead
Bryce Frits
Charlotte Cullen
Chris Lee
Christophe Stampe
Curt Binder
Delam Erdociain
Dennis Alfrey

Edgar Villasenor
 Edmund Woodward
 Eleanor Rigg
 Eric Solomon
 Eva Wohn
 Greg Opalinski
 Holly Osburn
 Ian Peters
 Jaco Snyman
 Jakob Lindner
 Jean Chan
 Jihyun Lee
 John Archdeacon
 Jon Chambers
 Jorge Fernández
 Juan Carlos Avila
 Julianne McCartney
 Kai Bracher
 Karen Fralich
 Keenan R Purk
 Kevin Elhart
 Kevin Fackler
 Kevin Field
 Kevin Penrod
 Kimberly Shpunder
 Kousuke Sakata
 Krystal Sae Eua
 Laia Aubaó
 Luis Reyes
 Lulie Tanett
 Mark Wickham
 Michael Lee
 Mitchell Stankowicz
 Miwako Moriguchi
 Pat Garley
 Rachel Chang
 Ramiro Haro
 Ramiro Haro
 Richie Nocom
 Rie Ito
 Rob Clifford
 Robert Walkine
 Ryan Close
 Sam Lennox
 Satyen Tripathi
 Sean Mc Laughlin
 Shingo Kobayashi

Shino Kotani
Trang Nguyen
Vanessa Sebastian

Adolfo Pizarro
Ben Knapp
Daina Eby
David Firth
Donella Lay
Ellen Going-Jacobs
Ellie Shuster
Flavio Cerqueira
Gabriela Alvarez
Gene Van
Jason Barnidge
Jim Licaretz
Kamil Trocinski
Kim Deok-Hyun
Lee Wallace
Liliana Troy
Marcel Gohla
Marcos Rezende
Matthew Freeman
Mitch Cockrill
Morgan Rudluf
Nancy Little
Naomi Hatchman
Patrick Kenney
Phebe Hemphill
Pierre Ramond
Richard Streitmatter
Ron Chan
Rueben Dodds
Ryan French

Adam Esat
Alex Bodnar
Alfonso Romero
Ali Lo
Andreia Leal
Andy Nolan
Annie Tempest
Attakarn Vachiravuthichai
Brian Thomas
Camosseto Stephane
Carl Benson
Chris Lai

Chris Stillwell
 Christian Malan
 Christopher Dean
 Christopher T. Day
 Craig Mooney
 David Greenberg
 Davide La Sala
 Dawn Schiller
 Eric Blondin
 Guy-Olivier Deveau
 Hyejin Kang
 Imago Edizioni
 Jason Hill
 Jay Arrera
 Josephine Tan
 Justin Jenkins
 Kam Yu
 Kenneth Doyle
 Kieran Osullivan
 Livingston Datkowitz
 Mark Williams
 Marlyse Comte
 Martin De Zoete
 Mathieu Goulet
 Matthew Tan
 Maxim Gazendam
 Means Smith
 Michael W. Stieber
 Michael Ware
 Miguel Guerrero
 Miriam Shapiro
 Oliver Yeung
 Pascal Huber
 Ricardo Graham
 Rob Callicotte
 Sabine Nicolas
 Sebastien Zar
 Sergi Caballer
 Shin'ichi Wada
 Tay Guang
 Tiffany Yung
 Toubanc Diane
 Willard Korfhage
 William Vaughan
 Youri Vandeveld
 Zaid Salman

This book is thorough, complete and absolutely beautiful. The use of 3D models to show what's happening under the skin makes the information so much easier to visualize. Uldis has the ability to filter information to the key bits that will help artists make better art. And he does it in a comprehensible way with simple illustrations. This is a book that doesn't spend much time on a bookshelf. It's a reference companion you'll keep coming back to and leave on your desk. A friend you'll carry in your backpack for years as you embark on the exciting journey of facial anatomy.



Stan Prokopenko

Artist and Founder at *Proko.com*
www.stanprokopenko.com
Art Education – www.Proko.com

For anyone who is interested in solidifying their knowledge of the human face and all its complexities, this book is for you. This will forever be part of my pool of reference whenever I create work that deals with facial anatomy and expression.



Giovanni Nakpil

Character Artist
www.gionakpil.com

The arrival of the digital era and 3D modeling offers vast opportunities and challenges in teaching and learning. I am very pleased to see that editors have now brought their expertise to this brilliant guide with innovative and original interpretation of muscle anatomy. Authors have created an important resource for students and teachers. This well-written book provides coverage of a number of important issues and techniques not commonly treated in a didactic manner and specifically not covered in most introductory anatomy books. Overall a brilliant piece of work! I wish I had had this book when I was a student...



Peteris Stradins

Associate Professor, *MD, PhD*
Chief of Cardiac Surgery Department of
Pauls Stradins Clinical University Hospital

